DOI: 10.5455/2320-1770.ijrcog20150256

Case Report

# A 'never before' presentation of a common Mullerian abnormality

## Bindu Bajaj<sup>1</sup>, Sunil Kumar Bajaj<sup>2</sup>\*, Harsha S. Gaekwad<sup>1</sup>, Ritu Misra<sup>2</sup>

<sup>1</sup>Department of Gynaecology & Obstetrics, V M Medical College & Safdarjung Hospital, New Delhi, India

**Received:** 15 December 2014 **Accepted:** 11 January 2015

## \*Correspondence:

Dr. Sunil Kumar Bajaj,

E-mail: drskbajaj@rediffmail.com

**Copyright:** © the author(s), publisher and licensee Medip Academy. This is an open-access article distributed under the terms of the Creative Commons Attribution Non-Commercial License, which permits unrestricted non-commercial use, distribution, and reproduction in any medium, provided the original work is properly cited.

## **ABSTRACT**

Transvaginal septum is one of uncommon Mullerian anomalies which may lead to infertility. We all depend so often on HSG and MRI for investigating these infecund patients. Here we bring out how a distended vaginal cavity with contrast mimicked the uterine cavity on HSG misleading the clinician. The septum was missed on MRI too initially. A simple surgical correction and the patient was able to conceive in her very first cycle.

Keywords: Mullerian anomalies, High transvaginal septum, Infertility

## INTRODUCTION

Congenital anomalies of the Müllerian duct reflect some of the most intriguing challenges that infertility consultants encounter. They span from agenesis/duplication of uterus and/or vagina to minor uterine cavity abnormalities at the other end of spectrum. Although incidence of Mullerian anomalies in general population is not uncommon, a high transvaginal septum – a vertical fusion defect (different from imperforate hymen) is rarely seen. One such case being investigated for infertility is reported here, the diagnosis of which was unnoticed all along, but once made required simple surgical intervention with excellent outcome.

### **CASE REPORT**

Presented here is an interesting case of a 30 year old lady married for 6 years, cohabiting for the same period and not able to conceive.

On examination she was of average built for her age.

Her menstrual cycles were normal 3/30 days with average flow. She had achieved menarche at the age of 13 years.

There was no history of tuberculosis /thyroid disorder in the past. Her husband was in a white collar job and there was no coital difficulty. There was no history of any genital infection, or spinal trauma in the past. The patient had undergone thorough investigations in a premier tertiary level hospital earlier. Her HSG was done two months prior, which showed uterus to be of normal shape and size. Fallopian tubes could not be visualised, and there was no peritoneal spill present. Diagnosis of B/L tubal block was made. General physical examination and systemic examination were unremarkable. On local exam her vagina was 2" long and vault had 2 small holes at the top, only a needle tip could be negotiated through the left hole, while a uterine sound followed by EB curette could be inserted through the right hole. There was no feeling of resistance of internal os of cervix. Uterine cervical length was 5.5 cm.

There was a feeling as if the utero-cervical canal was hypo plastic, no endometrial tissue was obtained and only saline wash was taken for AFB culture. Uterus could be felt with difficulty with per rectal exam.

Husband's semen analysis was normal.

<sup>&</sup>lt;sup>2</sup>Department of Radiodiagnosis, V M Medical College & Safdarjung Hospital, New Delhi, India

Hormone assay was normal, (LH - 1.54 IU/L., FSH - 2.5 IU/L., prolactin - 19.48  $\mu$ g/L, and TSH - 3.38 mIU/L).

X ray chest was normal.

EB was inadequate; TB PCR on menstrual blood was negative. Ultrasound showed normal sized uterus with ET 7.2 mm and normal ovaries. After visualising uterus on ultrasound on her own the author made another attempt for EB without success.

Patient was taken up for diagnostic laparo-hysteroscopy under general anaesthesia.

At laparoscopy, normal size uterus with normal looking fallopian tubes was visualised. As hysterocope was put through the right hole and we were struggling to find the cervical canal, lo and behold!! A normal cervix was visualised at the farther end. Diagnosis of transverse vaginal septum was made. The vagina was incised from site of hysteroscopy hole and the process of chrome pertubation done. Bilateral tubes were patent.

Retrospectively it was realised that the earlier HSG done, was nothing but vagina ballooned with dye!!! The cervix had never been reached.

HSG, which was wrongly interpreted as normal uterus, in fact only demonstrated distended vagina that had a shape resembling multipara uterine cavity. The point missed out was that a nulliparous uterine cavity is much smaller and narrower (Figure 1).

MRI was also reported to be normal initially but a careful review later revealed presence of septum in upper 1/3 of vagina just caudal to external os (Figure 2).

Once the problem was identified and corrective surgery performed patient was able to conceive in the very first cycle following surgery-end of a six year long wait (Figure 3 & 4).

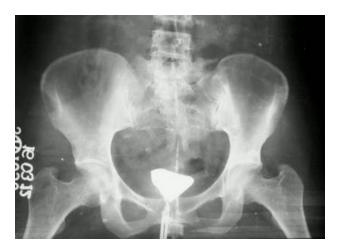

Figure 1: Hysterosalpingogram showing contrast filled vagina mimicking uterine cavity.

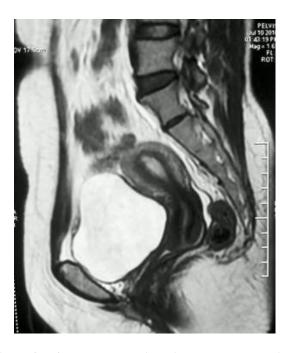

Figure 2: T2WI-MRI showing high transverse vaginal septum (arrow).

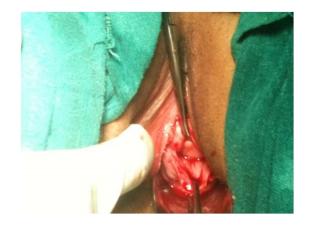

Figure 3: Clinical photograph showing High transverse vaginal septum obscuring cervix before incision.

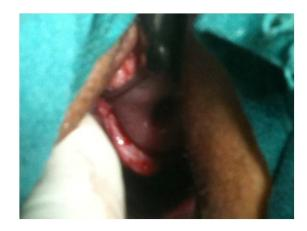

Figure 4: Clinical photograph showing shining cervix peeping through incised and retracted edges of transverse vaginal septum (arrow).

#### DISCUSSION

A transvaginal septum (TVS) is a type of rare congenital utero-vaginal anomaly (class II under the Rock and Adam classification). This is a type of vertical fusion defect. A transverse vaginal septum may either be perforate (incomplete) - more common or imperforate (compete) and result from varying degrees of failure in reabsorption of the tissue between the vaginal plate and the caudal aspect of the fused Mullerian ducts. The recanalisation or vacuolation, as this is called is usually complete by 20<sup>th</sup> week of embryogenesis.

The TVS may occur in isolation or may be associated with other Mullerian abnormalities such as bicornuate uterus (Figure 5).



Figure 5: Line diagram showing high transverse vaginal septum.

The condition, first reported by Dclaunay in 1877,<sup>1</sup> has reported incidence of 1 in 30000 to 84000 females.<sup>2-4</sup> Usual presentation is complete amenorrhoea. However in perforated incomplete TVS, infertility may be the only feature as in our case. It is common to have endometriosis in total or even partial transverse septum. Dysperunia is another presentation of partial septum.

The condition needs to be differentiated from imperforate hymen. In the adult, a transverse vaginal septum adjacent to the cervix is quite thick. In addition adjacent vaginal segment may be underdeveloped. In contrast Hymen is a membrane separating the vaginated caudal end of the fused paramesonephric ducts from the evaginated urogenital sinus. The hymen may persist if centrally placed epithelial cells do not degenerate. Accumulated menstrual blood may cause the bluish bulge of membranous hymen seen on speculum examination. Imperforate Hymen does not constitute Mullerian anomaly

The septum may be of complete/incomplete/perforate variety. Usually the septae are about 1 cm thick and located at junction of upper 1/3<sup>rd</sup> and lower 2/3<sup>rd</sup> of vagina (46%), Some are located in mid vagina (40%) and few (14%) reported in lower vagina.<sup>5</sup> he more cranially located vaginal septa are relatively thicker and are fibro muscular in nature.

An autosomal recessive gene has been found responsible in some cases of Amish descent. This gene as yet unidentified is reported to occur on chromosome band 20p12.<sup>6-7</sup>

HSG has no role in diagnosis of transverse vaginal septum. MRI is useful in demonstrating obstructed vagina, exact localisation of the septum and thickness of the septum to plan surgical approach in these cases. Collapse vagina is difficult to visualise and may need to be distended with ultrasound gel or tampon.

The successful pregnancy in surgically corrected height tranverse vaginal septum has been reported to be 25% in John Hopkin study. This compares poorly with reported 86% pregnancy success in surgically corrected hymen patients.<sup>8</sup>

Funding: No funding sources Conflict of interest: None declared Ethical approval: Not required

#### REFERENCES

- Delaunay. Etude sur le cloisonnement tranversal du vagin complet et incomplete d'origine congenital. Paris: Thesis; 1977.
- Lodi A. Contributo clinic statastico sulle malformazioni dell vagina osservate nella clinica obstetrica e glinecologica di milano dal 1906 al 1950. Ann Obstet Gynecol. 1951;73:1246.
- 3. Wenof M, Reyniak JV, Novendestern J, Castadot MJ. Transverse vaginal septum. Obstet Gynecol. 1971;54:326.
- 4. Polasek PM, Erikson LD, Stanhope CR. Transverse vaginal septum associated with tubal atresia. Mayo Clin Proc. 1995;70:965-8.
- Tommaso Falcone, William W. Hurd. The septum. In: Tommaso Falcone, William W. Hurd, eds. Clinical Reproductive: Medicine and Surgery. 7th ed. Philadelphia, PA, USA: Mosby Elsevier, JF Keneddy Blvd, Ste; 2007.
- 6. McKusick VA. Transverse vaginal septum (hydrometrocolpos). Birth Defects Orig Artic Ser. 1971;7:326-7.
- 7. Kenneth L. Becke. Amish descent. In: Kenneth L. Becke, eds. Principles and Practice of Endocrinology and Metabolism. Philadelphia, PA, USA: Lippincott Williams & Wilkins; 2001: 869.
- 8. Rock JA, Zacur HA, Dlugi AM, Jones HW Jr, TeLinde RW. Pregnancy success following surgical correction of imperforate hymen and complete transverse vaginal septum. Obstet Gynecol. 1982;59:448.

DOI: 10.5455/2320-1770.ijrcog20150256 **Cite this article as:** Bajaj B, Bajaj SK, Gaekwad HS, Misra R. A 'never before' presentation of a common Mullerian abnormality. Int J Reprod Contracept Obstet Gynecol 2015;4:277-9