# Management of Hydrocephalus in Posterior Fossa Tumors in Children. An Experience of 30 Cases at Govt: Lady Reading Hospital Department of Neurosurgery, Peshawar

ABDUL AZIZ KHAN, MUMTAZ ALI, KHALID KHAN ZADA Fazli Ghaffar, Muhammad Ali

Department of Neurosurgery, Lady Reading Hospital, Peshawar

# ABSTRACT

Treatment of hydrocephalus in posterior fossa tumors in children is debatable issue especially in developing countries like Pakistan where the patients present very late. It depends upon the clinical presentations of patients and duration of hydrocephalus. In this regard hospital records of all children with posterior fossa tumors treated in our center during 2005-2008 were reviewed. Patient's demographic and diagnostic data were analyzed. Chai square test was applied to compare the frequencies of post operative complications in various groups. In our series of 30 patients, 15 were male and 15 were female with equal male to female ratio 1:1. Ten patients with hydrocephalus were treated with External ventricular drain (EVD) per-operative while fifteen patients were treated with pre-operative VP shunt. Five patients did not have any treatment for hydrocephalus. It was proved that in our setup, pre-operative shunting is the best way of management of hydrocephalus in posterior fossa tumors.

Keywords: Posterior Fossa Tumors, Hydrocephalus. External ventricular drain, ventriculoperitoneal shunt.

Abbreviations: External ventricular drain (EVD), Ventriculoperitoneal shunt (VP Shunt), Intracranial pressure (ICP).

## **INTRODUCTION**

Treatment of hydrocephalus in posterior cranial fossa tumors in children is still a matter of controversy. The child with hydrocephalus in a primary brain tumor may be considered to have two distinctly different diseases which complicate one another and contribute to the complex picture of increasing intracranial pressure (ICP): 1) tumor itself, and 2) hydrocephalus.<sup>1</sup>

Changes in cerebral blood flow that result from an increase in ICP and ventricular dilatation must also be considered in the pathogenesis of disease.<sup>2</sup>

To manage the complicating effects of hydrocephalus, some neurosurgeons, such as Cushing, used to place separate burr holes routinely in the operations on the posterior fossa tumors to drain the ventricles in the old days.<sup>2,3</sup>

With improvements in the preoperative diagnosis of hydrocephalus and shunting procedures, neurosurgeons suggested shunting before tumor extraction.<sup>4-8</sup> Ventricular decompression may result in sudden dec-

rease in ICP, and some cases have been reported to develop epidural hematoma, which has an ominous consequence.<sup>9-11</sup>

The percentage of preoperative shunting in hydrocephalic posterior fossa tumors have been quite variable in different studies and depends on the policy of the center where the study is done: 79%,<sup>12,13</sup> 10%<sup>14</sup> and 91%.<sup>15,16</sup> The complications of shunting have raised the question of its application and some studies suggest that preoperative shunting makes the subsequent tumor excision even more difficult and hazardous and causes several problems, so they suggest that preoperative shunting for posterior fossa tumors is not frequently indicated.<sup>17</sup> It has also been suggested that in developing countries, where the disease is usually diagnosed in the later stages and the increase in ICP is more severe at the time of diagnosis, preoperative shunting is advisable.<sup>9,15,18</sup>

Some of the cases that have not undergone preoperative shunting will need it after the operation. By studying these cases it was found that young age, presence of cerebrospinal fluid (CSF) leakage, and septic meningitis were among the factors that increase the risk of post operative shunting.<sup>16,19</sup> Here we present the result of our experience in the management of hydrocephalic posterior fossa tumors in children.

## MATERIALS AND METHODS

Hospital records of all infants and children with posterior cranial fossa tumor that were treated in Lady Reading Hospital, Peshawar during the period of 2005-2008 were reviewed. Information regarding demographic data, diagnostic findings, therapeutic procedures and postoperative period of the patients were extracted from their hospital records. Most of the patients were operated by same team of doctors, and the shunting technique did not change during the study period. Descriptive analysis was performed to determine the frequency of shunting procedures and postoperative complications in different groups.

Comparison between the rates of postoperative complications in different shunting groups were made by Chai square test using SPSS for windows version 10. The outcome variables used in this study were postoperative complications including CSF leak, septic meningitis, persistent hydrocephalus and pseudomeningocele. We did not compare long-term survival in different shunting groups because it was mostly affected by the tumor type, tumor location and the extent of its resection; any associations made between shunting procedure and long-term outcome of the patients could be confounded by these factors and would make the judgment difficult.

#### **RESULTS**

#### **Sex Incidence**

Out of total (n=30) patients 15 were male and 15 were female giving male to female ratio 1:1 (Fig. 1).

## Age Incidence

The mean age of the patient in our study was 9.2 years SD  $\pm 3.37$ . With pre-dominance between the age 7 to 10 years (40%).

#### **Incidence of Tumours**

The incidence of various posterior fossa tumors in our series as shown in Figure 2 and 3. Medulloblastoma n = 12 (40%), Astrocytoma n = 10 (33.3%),

Ependymoma n = 6 (20%), Teratoma n = 1 (3.3%), Dermoid n = 1 (3.3%).

#### Complications

The incidence of various post operative complications are Cerebellar Mutisim, with Cerebellar Ataxia n = 4 (13.3%), Meningitis n = 2 (6.6%), CSF Leak n = 2 (6.6%), Post operative Hydrocephalus n = 2 (6.6%) and 7th Cranial Nerve Palsy n = 1 (3.3%).

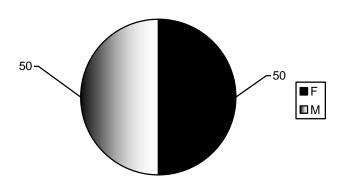

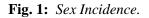

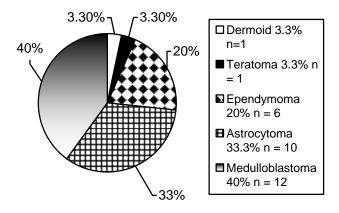

Fig. 2: Frequency of Tumors.

#### **Clinical Features**

The most frequent clinical findings in non-hydrocephalic patients were sixth cranial nerve palsy and diplopia followed by headache, papilledema and ataxia. In the hydrocephalic patients the most frequently encountered clinical findings were headache, nausea, vomiting and papilledema followed by ataxia, diplopia and pyramidal signs.

# Treatment

Among 30 hydrocephalic patients, 15 (50%) underwent preoperative shunting and 10 (35%) patients. External Ventricular Drain (EVD) was done per operatively while in 5 patients non of the diversion procedure was applied.

Corticosteroids were administered at least a week preoperatively. Two of 5 cases who had Astrocytoma and did not undergo any shunting procedure met major postoperative morbidity (hemorrhage in the operative bed, CF leak, septic meningitis). Another patient had a multitude of postope-

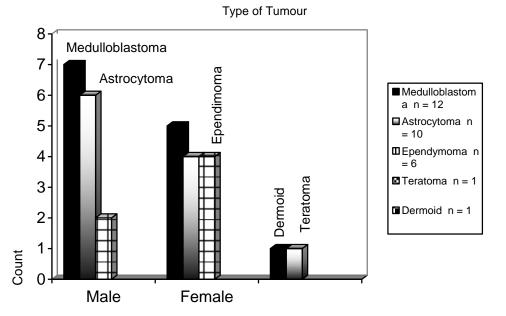

Fig. 3: Incidence of Tumors in Various Age Group.

|                        |                           | Complications |            |                             |                        |                      | Total |
|------------------------|---------------------------|---------------|------------|-----------------------------|------------------------|----------------------|-------|
|                        |                           | CSF Leak      | Meningitis | Persistant<br>Hydrocephalus | Pseudo-<br>meningocele | No Compli-<br>cation |       |
| Surgical<br>Procedures | Pre operative<br>VP Shunt | 3             | 1          | 1                           | 1                      | 9                    | 15    |
|                        | EVD                       | 3             | 2          | 2                           | 1                      | 2                    | 10    |
|                        | None                      | 1             |            | 1                           | 1                      | 2                    | 5     |
| Total                  |                           | 7             | 3          | 4                           | 3                      | 13                   | 30    |

|  | Table 1: | Surgical | Procedures | * Complic | cations C | rosstabulation. |
|--|----------|----------|------------|-----------|-----------|-----------------|
|--|----------|----------|------------|-----------|-----------|-----------------|

Chi square Test P Value = 0.664

rative complications and a resultant delayed persistent hydrocephalus in the follow-up period, which needed a VP shunt. Two patients received prophylactic postoperative shunting prior to radiotherapy to hinder a probable future hydrocephalus. We also determined the percentage of CSF leak, septic meningitis, persistent hydrocephalus and pseudomeningocele in the postoperative period in different shunting groups. Persistent hydrocephalus or pseudomeningocele in the preoperative shunting group was significantly lower that the other two categories. During the follow-up visits of the 17 patients who had a permanent shunt, 15 preoperative and 2 postoperative, 5 patients had shunt malfunction and 1 cases had shunt infection, all of whom needed a replacing VP shunt. None of the patients with preoperative shunting developed upward cerebellar herniation. EVD was performed in 10 cases with hydrocephalic posterior fossa tumors: 3 had Medullolbastoma (MB), 3 had astrocytoma, 2 had ependymoma and 1 case each of teratoma and dermoid. Regrettably, the incidence of deleterious early complications in the selected group was unproportionately higher than the preoperative shunting group (Table).

# DISCUSSION

The association of hydrocephalus with brain tumors is well known but its incidence is not clear. A study showed that astrocytoma results in hydrocephalus in 50% in midline location and 20% in hemispheric locations.<sup>15</sup> A study of Brain Stem glioma (BSG) showed that hydrocephalus is present in 20 – 30% of cases,<sup>22</sup> other studies showed a higher incidence of hydrocephalus in brainstem tumors.<sup>23,24</sup> Studies on cerebellar and fourth ventricular tumors show invariable presence of hydrocephalus.<sup>24</sup> Studies in developing countries also show a very high incidence of hydrocephalus in brain tumor patients that may be due to delay in diagnosis of the disease.<sup>15,18</sup>

In most instances, the complicating hydrocephalus is responsible for the symptoms and signs that brings the child with a brain tumor to the neurosurgeon.<sup>1,25</sup> Papilledema and visual impairment, seizure and impaired consciousness are among the problems caused by hydrocephalus. Papilledema that has been described in association with hydrocephalus in many studies<sup>2,6,15</sup> responds very well to preoperative shunting.<sup>23</sup> Some studies have shown the association between seizure and hydrocephalus and its amiable response to CSF drainage.<sup>23,26,27</sup>

Some disadvantages have been mentioned for preoperative shunting in the literature.<sup>11</sup> These disadvantages are upward cerebellar herniation,<sup>20</sup> tumor hemorrhage<sup>25</sup> and dissemination of tumor cells through shunting systems.<sup>20</sup> However, the exact definition and real association of these phenomena to shunting procedure has been questioned in other studies<sup>1,25</sup> particularly in a developing country, where most of the cases are diagnosed with delay and when a severe hydrocephalus is present.

Some studies have suggested that preoperative shunting can be encouraged <sup>18</sup>. In our limited study group, the majority of patients had hydrocephalus (99 of 108 cases) with tumor. These tumors constitute a heterogeneous group of disorders with diverse living and disease free survivals, histological type, extent of resection of the primary tumors, and the patient's age at presentation. It looks as if increased ICP demonstrates a different entity in these tumors and hence calls for an exclusive approach. In the case of concomitant hydrocephalus, our findings are in favor of performing a preoperative shunting procedure. A VA shunt or preferably a VP shunt can significantly decrease the pressure of the tense posterior fossa and cater for a more appropriate approach for the tumor removal. The surgeon's interpretation of total or near total extraction of the tumor bulk is more closely correlated with postoperative CT diagnostic findings when operating field is decompressed. Our study emphasizes some hints regarding shunting procedures:

- It significantly abates the rates of postoperative CSF leak and formation of pseudomeningocele. These adverse effects make the patient prone to septic meningitis and protracted surgical wound healing.
- 2) There was no discrepancies in cases of contusion, upward cerebellar herniation and life- threatening intracranial hemorrhage between those who received preoperative shunting and those who did not.
- 3) The rate of long-term shunt malfunction and infection were not statistically significant in our study (16 of 18). We missed the number of peritoneal seeding in the VP shunt group as the records did not recite autopsy findings. Nevertheless, there was no report of death due to macroscopic abdominal metastasis.
- 4) A gradual decrease in the ICP for the posterior fossa tumors is more favorable than an abrupt change. The preoperative mortality rate was considerably lower in patients with hydrocephalus who underwent preoperative shunting contrasted with those who had either EVD or no shunt at all despite hydrocephalus.

## CONSLUSION

Increased ICP in posterior cranial fossa tumors implies a chronic process which should be addressed independently of that for the native primary tumor. Prophylactic shunting in non-hydrocephalic patients who undergo preoperative radiotherapy and/or multi-agent chemotherapy is not warranted. In conclusion, the results of this study also showed that the group of patients with preoperative shunting had significantly less postoperative complications, and a considerable percentage of those without preoperative shunting needed it later in the course of their disease. Therefore, these results are in favor of preoperative shunting.

> Correspondence Address: Dr. Addul Aziz Khan Department of Neurosurgery Lady Reading Hospital, Peshawar

#### REFERENCES

- Raimondi AJ, Tomita T. Hydrocephalus and infratentorial tumors. Incidence, clinical picture, and treatment. J Neurosurg. 1981 Aug; 55 (2): 174-182.
- 2. Cushing H. Experiences with the cerebellar astrocytoma. A clinical review of seventy-six cases. Surg Gynecol Obster. 1931; 52: 129-204.
- Wilson CB. Diagnosis and surgical treatment of childhood brain tumors. Cancer. 1975 Mar; 35 (3 suppl): 950-956.
- Albright L, Reigel DH. Management of hydrocephalus secondary to posterior fossa tumors. J Neurosurg. 1977 Jan; 46 (1): 52-55.
- 5. Cinalli G. Alternatives to shunting. Childs Nerv Syst. 1999 Nov; 15 (11-12): 718-731.
- Gol A, McKissock W. The cerebellar astrocytomas: a report on 98 verified cases. J Neurosurg. 1959 May; 16 (3): 287-296.
- Hekmatpanah J, Mullan S. Ventriculo-caval shunt in the management of posterior fossa tumors. J Neurosurg. 1967 Jun; 26 (6): 609-613.
- Modha A, Vassilyadi M, George A, Kuehn S, Hsu E, Ventureyra EC. Medulloblastoma in children—the Ottawa experience. Childs Nerv Syst. 2000 Jun; 16 (6): 341-350.
- 9. Dias MS, Albright AL. Management of hydrocephalus complicating childhood posterior fossa tumors. Pediatr Neurosci. 1989; 15 (6): 283-289.
- Fiorillo A, Maggi G, Martone A, Migliorati R, D'Amore R, Alfieri E, Greco N, Cirillo S, Marano I. Shuntrelated abdominal metastases in an infant with medulloblastoma: long-term remission by systemic chemotherapy and surgery. J Neurooncol. 2001 May; 52 (3): 273-276.

- Vaquero J, Cabezudo JM, de Sola RG, Nombela L. Intratumoral hemorrhage in posterior fossa tumors after ventricular drainage. Report of two cases. J Neurosurg. 1981 Mar; 54 (3): 406-408.
- Kumar V, Phipps K, Harkness W, Hayward RD. Ventriculo-peritoneal shunt requirement in children with posterior fossa tumours: an 11-year audit. Br J Neurosurg. 1996 Oct; 10 (5): 467-470.
- Simernitskii BP, Spiridonov IV. [Shunt surgery in occlusive processes in the posterior cranial fossa of children]. Zh Vopr Neirokhir Im N N Burdenko. 1987 May-Jun; (3): 22-26. Russian.
- Boratynski W, Wocjan J, Przasnek S, Wilamska E. [Indications for the shunt treatment of children with cerebellar astrocytoma]. Neurol Neurochir Pol. 1992; Suppl 1:100-105. Polish.
- 15. Gol A. Cerebellar astrocytomas in children. Am J Dis Child. 1963 Jul; 106: 21-24.
- 16. Sainte-Rose C, Cinalli G, Roux FE, Maixner R, Chumas PD, Mansour M, Carpentier A, Bourgeois M, Zerah M, Pierre-Kahn A, Renier D. Management of hydrocephalus in pediatric patients with posterior fossa tumors: the role of endoscopic third ventriculostomy. J Neurosurg. 2001 Nov; 95 (5): 791-797.
- 17. Goel A. Whither preoperative shunts for posterior fossa tumours? Br J Neurosurg. 1993; 7 (4): 395-399.
- Griwan MS, Sharma BS, Mahajan RK, Kak VK. Value of precraniotomy shunts in children with posterior fossa tumours. Childs Nerv Syst. 1993 Dec; 9 (8): 462-465.
- 19. Culley DJ, Berger MS, Shaw D, Geyer R. An analysis of factors determining the need for ventriculoperitoneal shunts after posterior fossa tumor surgery in children. Neurosurgery. 1994 Mar; 34 (3): 402-407.
- 20. Hoffman HJ, Hendrick EB, Humphreys RP. Metastasis via ventriculoperitoneal shunt in patients with medul-loblastoma. J Neurosurg. 1976 May; 44 (5): 562-566.