created two groups of patients based upon the performed treatment: (1) patients (n=10) treated with a circular external fixator, mean age 42 years (min 17, max 72); (2) patients treated with a retrograde nail, mean age 61 years (min 47, max 74). The indication to the retrograde nail treatment as an alternative to the external fixation was given using the following criteria: (a) impossibility to put a prosthesis on the joint; (b) type of deformity; (c) previous arthrodesis surgery; (d) patient refusing E.F. treatment.

Results In both groups we achieved the deformity correction, the complete tibiotarsic joint fusion, and the recovery of the limb functionality (evaluated using a AOFAS chart). The residual ipometry was ranging between 1 and 2.5 cm. In all patients the tibial and talar articular surfaces were prepared (open surgery). In the group treated with an external fixator, the consolidating time was averaging 2.5 months (min 2 max 3.5). In the group of patients treated with a retrograde nail, the consolidating time was longer, 4 months (min 3 max 6), and it was related to the talus conditions, not to the deformity severity. In both groups, no patient underwent an iliac transplant.

Conclusions The external fixation allows the execution of the arthrodesis independently from the tibiotarsic bone stock. The treatment can be an immediate correction, a gradual one, or associated to a bone transport, if necessary. The external fixation is mostly indicated in complex deformities, with a severe lack of bone stock, and in reviews of previous arthrodesis. The retrograde nail allows an immediate correction of the deformity, but requires more residual bone stock of the talus. In case of an insufficient bone stock, the nail stability is precarious or risky. The arthrodesis and the deformity correction with a retrograde nail, may result into an ipometry of more than 3 cm, that will require further surgical techniques.

Suggested readings

- Salem KH, Kinzl L, Schmelz A (2006) Ankle arthrodesis using Ilizarov ring fixators: a review of 22 cases. Foot Ankle Int 27:764–770
- Niinimaki TT, Klemola TM, Leppilahti JI (2007) Tibiocalcaneal arthrodesis with a compressive retrograde intramedullary nail: a report of 34 consecutive patients. Foot Ankle Int 28:431–434

Peritalar release according to Simons for treatment of congenital clubfoot: medium-term clinical and X-ray results

L. Murena¹, C. Ratti², F. D'Angelo¹, M.F. Surace¹, E. Vulcano¹, G. Zatti³

¹Dipartimento di Scienze Orthopediche e Traumatologiche, Università dell'Insubria (Varese, IT);

²Unità di Ortopedia, Ospedale Sant'Anna (Como, IT);

³Dipartimento di Ortopedia e Traumatologia, Ospedale San Gerardo (Monza, IT)

Introduction The objective of the present study is to evaluate medium-term results of the Simons procedure for the treatment of congenital clubfoot.

Material and methods Fifteen patients affected by III degree congenital talipes equinovarus (TEV) were treated surgically. TEV was bilateral in seven cases, thus the total number of operated feet were 22. The patients underwent peritalar release according to Simons, and were evaluated postoperatively with antero-posterior and lateral view X-rays. Clinical and radiological follow-up was at mean 6.7 years (range 2–13 years). Clinical and morpho-functional evaluations were performed in agreement with Manes and Laaveg/Ponseti. Also, all patients were evaluated at standard X-ray two-projection stress views, photopodogram and baropodometric exam.

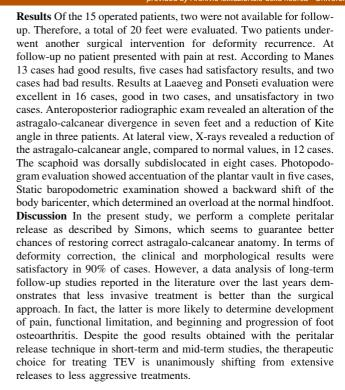

Fractures of the calcaneus: sinus tarsi access

R. Spagnolo, G. Fioretta, L. Valenti

Orthopaedics and Trauma Department, Desio Hospital (Desio, Milan, IT)

Introduction The calcaneus is the main tarsal bone, it is complex and represents the most important part for the supporting base of the foot. The most common treatment is open reduction and internal fixation (ORIF), but unsuccessful cases are not infrequent. We used a minimally invasive technique which also permits to treat complex fractures decreasing the complications. It is important to underline that the primary objectives to be gained are to restore the congruity of the posterior facet and of the subtalar joint, and the height of the calcaneus (Bohler's angle), to re-establish the integrity of calcaneocuboid joint, to decompress retro-peroneal space and to avoid varus or valgus deformity.

Material and methods From January 2002 to December 2006 we treated 39 calcaneus fractures in 29 patients, 22 males and 7 females, in ten cases bilateral in polytraumatized patients; the mean age was 44 years (range 24–64). The time from injury to surgery ranged between 5 and 13 days. The preoperative planning foresees common X-rays with lateral and axial projections and the CT scan. The fractures were subdivided according to Sanders classification and they resulted to be type II in 19 cases, type III in 13 and type IV in 7 cases; open fractures were excluded from our study.

Results The mean follow-up was 39 months (range 24–41). Bohler and Gissane angles were restored in 90–97% of Sanders type II and III fractures and in 15% of type IV; height and thickness were restored in 87–95% of Sanders type II and III fractures, and 19% of type IV. According to Maryland foot score the mean score was 87 in type II, 83 in type III and 60 in type IV fractures; 10 fractures resulted excellent, 19 good, 7 not satisfactory and 3 bad. The reduction of the

