

University of Groningen

Assessing the prognostic value of tumor-infiltrating CD57+ cells in advanced stage head and neck cancer using QuPath digital image analysis

de Rooter, Emma J.; Bisheshar, Sangeeta K.; de Roest, Reinout H.; Wesseling, Frederik W.R.; Hoebbers, Frank J.P.; van den Hout, Mari F.C.M.; Leemans, C. René; Brakenhoff, Ruud H.; de Bree, Remco; Terhaard, Chris H.J.

Published in:
Virchows Archiv

DOI:
[10.1007/s00428-022-03323-6](https://doi.org/10.1007/s00428-022-03323-6)

IMPORTANT NOTE: You are advised to consult the publisher's version (publisher's PDF) if you wish to cite from it. Please check the document version below.

Document Version
Publisher's PDF, also known as Version of record

Publication date:
2022

[Link to publication in University of Groningen/UMCG research database](#)

Citation for published version (APA):

de Rooter, E. J., Bisheshar, S. K., de Roest, R. H., Wesseling, F. W. R., Hoebbers, F. J. P., van den Hout, M. F. C. M., Leemans, C. R., Brakenhoff, R. H., de Bree, R., Terhaard, C. H. J., & Willems, S. M. (2022). Assessing the prognostic value of tumor-infiltrating CD57+ cells in advanced stage head and neck cancer using QuPath digital image analysis. *Virchows Archiv*, 481, 223-231. <https://doi.org/10.1007/s00428-022-03323-6>

Copyright

Other than for strictly personal use, it is not permitted to download or to forward/distribute the text or part of it without the consent of the author(s) and/or copyright holder(s), unless the work is under an open content license (like Creative Commons).

The publication may also be distributed here under the terms of Article 25fa of the Dutch Copyright Act, indicated by the "Taverne" license. More information can be found on the University of Groningen website: <https://www.rug.nl/library/open-access/self-archiving-pure/taverne-amendment>.

Take-down policy

If you believe that this document breaches copyright please contact us providing details, and we will remove access to the work immediately and investigate your claim.



Assessing the prognostic value of tumor-infiltrating CD57+ cells in advanced stage head and neck cancer using QuPath digital image analysis

Emma J. de Ruiter^{1,2} · Sangeeta K. Bishesar^{1,3} · Reinout H. de Roest⁴ · Frederik W. R. Wesseling⁵ · Frank J. P. Hoebbers⁵ · Mari F. C. M. van den Hout⁶ · C. René Leemans⁴ · Ruud H. Brakenhoff⁴ · Remco de Bree⁷ · Chris H. J. Terhaar⁸ · Stefan M. Willems^{1,3}

Received: 5 November 2021 / Revised: 7 March 2022 / Accepted: 7 April 2022
© The Author(s) 2022

Abstract

This study aimed to assess the prognostic value of intratumoral CD57+ cells in head and neck squamous cell carcinoma (HNSCC) and to examine the reproducibility of these analyses using QuPath. Pretreatment biopsies of 159 patients with HPV-negative, stage III/IV HNSCC treated with chemoradiotherapy were immunohistochemically stained for CD57. The number of CD57+ cells per mm² tumor epithelium was quantified by two independent observers and by QuPath, software for digital pathology image analysis. Concordance between the observers and QuPath was assessed by intraclass correlation coefficients (ICC). The correlation between CD57 and clinicopathological characteristics was assessed; associations with clinical outcome were estimated using Cox proportional hazard analysis and visualized using Kaplan-Meier curves. The patient cohort had a 3-year OS of 65.8% with a median follow-up of 54 months. The number of CD57+ cells/mm² tumor tissue did not correlate to OS, DFS, or LRC. N stage predicted prognosis (OS: HR 0.43, $p = 0.008$; DFS: HR 0.41, $p = 0.003$; LRC: HR 0.24, $p = 0.007$), as did WHO performance state (OS: HR 0.48, $p = 0.028$; LRC: 0.33, $p = 0.039$). Quantification by QuPath showed moderate to good concordance with two human observers (ICCs 0.836, CI 0.805–0.863, and 0.741, CI 0.692–0.783, respectively). In conclusion, the presence of CD57+ TILs did not correlate to prognosis in advanced stage, HPV-negative HNSCC patients treated with chemoradiotherapy. Substantial concordance between human observers and QuPath was found, confirming a promising future role for digital, algorithm driven image analysis.

Keywords Head and neck squamous cell carcinoma (HNSCC) · Tumor-infiltrating lymphocytes (TILs) · NK cells · Prognostic biomarkers · Digital pathology · QuPath

Introduction

Head and neck squamous cell carcinomas (HNSCC) comprise a heterogeneous group of malignancies originating from the mucosa of the nasal and oral cavity, nasopharynx,

✉ Emma J. de Ruiter
e.j.deruiter-2@umcutrecht.nl

¹ Department of Pathology, University Medical Center Utrecht, Heidelberglaan 100, 3584, CX, Utrecht, The Netherlands

² Department of Pathology, University Medical Center Utrecht, H04.312, 3508, GA, Utrecht, The Netherlands

³ Department of Pathology, University Medical Center Groningen, Groningen, The Netherlands

⁴ Department of Otolaryngology/Head and Neck Surgery, Amsterdam University Medical Center, Vrije Universiteit

Amsterdam, Cancer Center Amsterdam, Amsterdam, The Netherlands

⁵ Department of Radiation Oncology (MAASTRO), GROW – School for Oncology and Developmental Biology, Maastricht University Medical Centre, Maastricht, The Netherlands

⁶ Department of Pathology, Maastricht University Medical Center, Maastricht, The Netherlands

⁷ Department of Head and Neck Surgical Oncology, University Medical Center Utrecht, Utrecht, The Netherlands

⁸ Department of Radiotherapy, University Medical Center Utrecht, Utrecht, The Netherlands

oropharynx, hypopharynx, and larynx [1]. Approximately 60% of HNSCC patients have an advanced stage of disease at the time of diagnosis [2]. Treatment of advanced stage HNSCC requires a multidisciplinary approach, using combinations of surgery, radiotherapy, chemotherapy, and targeted therapies. Despite numerous developments in therapeutic options, the prognosis of head and neck cancer patients remains poor: 5-year survival rates range from 56 to 62% for all clinical stages combined and 15–50% of HNSCC patients face locoregional failure, strongly contributing to morbidity and mortality [3–6]. Availability of reliable biomarkers predicting which patients are at risk for recurrent disease is essential for optimizing treatment for individual patients.

In recent decades, it has become clear that tumor behavior and response to therapy are largely influenced by the interaction between tumor cells and their tumor microenvironment (TME), and numerous studies have examined the possibility to employ the immune system in cancer treatment and diagnostics. Natural killer (NK) cells have recently become an increasingly investigated target. Because of their major histocompatibility complex (MHC)-unrestricted cytotoxic ability, cytokine production, and immunologic memory, NK cells are considered to be a distinct group of anti-tumor response cells, combining functions of both the innate and adaptive immune system [7]. Agents specifically targeting inhibitory receptors on the surface of NK cells, such as monalizumab and lirilumab, have shown mild success rates in cancer treatment [8]. Also checkpoint inhibitors that are already FDA-approved, such as certain PD-1/PD-L1 and CTLA-4 inhibitors, enhance NK cell-mediated cytotoxicity [9–11]. Furthermore, NK cells are able to enhance the effect of therapy with monoclonal antibodies through antibody-dependent cell-mediated cytotoxicity (ADCC) through cross-linking with CD16 [12, 13].

CD57 is an immune marker expressed on the cell membrane of differentiated T cells and NK cells [14]. In T cells, CD57 is expressed on cells with a terminally differentiated phenotype, characterized by increased cytotoxicity and impaired proliferative capability [15]. CD57+ NK cells comprise a subset of mature NK cells with increased cytotoxicity, characterized by upregulation of CD16 and degranulation markers CD107a, granzyme B, and perforin [16]. As an indicator for maturation and increased cytotoxicity of immune effector cells, CD57 might be an interesting biomarker in the anti-tumor immune response. In this study, we investigate its prognostic value in a cohort of HPV-negative, advanced stage HNSCC patients treated with chemoradiotherapy. In the quantitative evaluation of tissue-based biomarkers, digital image analysis plays an increasingly important role. The use of digital pathology has numerous advantages for research, education, and

diagnostics. Currently, scanning technology, image processing, and image understanding algorithms are coming together to fully put digital image analysis into practice [17–20]. Tissue-based biomarker studies could strongly benefit from digital image analysis. They usually involve manual scoring of immunohistochemically stained tissue slides or tissue microarrays (TMAs), a laborious approach conducted by pathologists or researchers, with inevitable inaccuracies due to intraobserver and interobserver variability [21]. The availability of robust digital image analysis software could reduce time and costs and at the same time increase accuracy and reproducibility. QuPath is an open source software platform for digital pathology and image analysis. Several studies assessed the robustness and reproducibility of QuPath, generally confirming its usability for tissue-based biomarker studies [22].

The aim of this study was twofold: first to assess the prognostic value of CD57+ tumor infiltrating lymphocytes (TILs) in head and neck tumors; and second to investigate the reproducibility of these analyses using QuPath digital image analysis.

Methods

Patients and clinical data This study was conducted using a consecutive, retrospective cohort of HNSCC patients, which was partly described before [23]. The cohort consisted of patients that were treated at the University Medical Center (UMC) Utrecht, the Amsterdam University Medical Center (location VUmc), and the Maastricht University Medical Center between January 2009 and December 2014. The following inclusion criteria were applied: (1) stage III or IV, HPV-negative oropharyngeal, hypopharyngeal, and laryngeal squamous cell carcinoma; (2) treatment with radiotherapy with concomitant cisplatin or carboplatin with curative intent; and (3) availability of tumor tissue and clinical data on survival outcome. Patients treated with surgical resection of the tumor, or having distant metastases at diagnosis, previous treatment with radiotherapy to the head and neck area, or a prognosis-affecting second primary tumor or prior malignancy were excluded.

For each patient, the following clinicopathological data were collected: age, sex, performance status, comorbidity, prior malignancies, tobacco and alcohol usage, tumor localization, tumor stage (TNM-7), T stage, N stage, total radiation dose, and total chemotherapy dose. Comorbidity was scored using the Adult Comorbidity Evaluation-27 (ACE-27) [24]. Performance status was scored using the WHO classification [25].

Treatment protocol Standard treatment regimen existed of a total radiation dose of 70 Gy to the primary tumor and

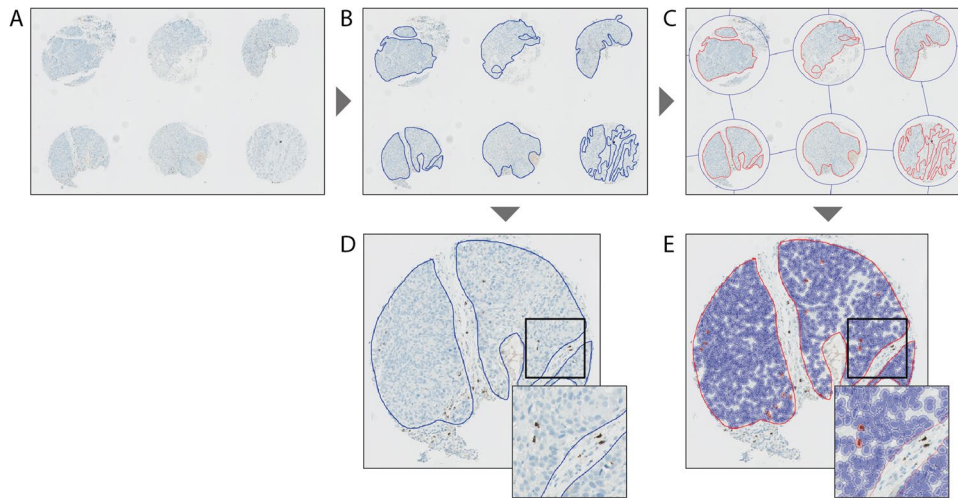

Fig. 1 Immunohistochemical analysis of the presence of CD57+ cells. **(A)** Stained sections of the TMA were digitized. **(B)** For each TMA core, the tumor epithelium was digitally annotated. **(C)** TMA cores were identified using QuPath's TMA dearranger function and tumor annotations were imported in QuPath. **(D)** Within the anno-

tated area, the number of CD57-positive cells were independently scored by two head and neck researchers. **(E)** Positive cells within the annotated area were counted using the *Positive Cell Detection* command.

involved lymph nodes in 35 fraction of 2 Gy, and a total dose of 46–57.75 Gy on the elective lymph nodes, in combination with cisplatin in a total dose of 300 mg/m² body surface area in three divided doses every 3 weeks.

Tissue microarray construction and immunohistochemistry Formalin-fixed, paraffin-embedded (FFPE) pretreatment biopsies of all included patients were collected in a tissue microarray (TMA) as described before [23]. In short, sections of the FFPE blocks were stained with hematoxylin and eosin (H&E) and assessed by a dedicated head and neck pathologist (SMW) to mark representative tumor regions. For each patient, three 0.6-mm tissue cores were obtained randomly from the assigned area of the FFPE blocks and collected in a TMA. The TMA blocks were cut into 4- μ m sections, which were immunohistochemically stained for CD57 (NK1; 1:20; Novocastra). Stainings were performed using a Ventana Bench Mark XT Autostainer (Ventana Medical Systems, Tucson, AZ, USA).

HPV detection Only HPV-negative tumors were included in this study. Oropharyngeal tumors were considered HPV-negative if less than 70% of tumor cells stained positive for p16^{INK4a} by immunohistochemistry (JC8, 1:1200, Immunologic). P16-positive tumors were tested for the presence of HPV-DNA by PCR and were excluded when high-risk HPV-DNA was detected [23, 26]. All hypopharyngeal and laryngeal tumors were considered HPV-negative.

Immunohistochemical analysis by two observers Stained sections of the TMA were digitized using Aperio Scanscope

XT slide scanner at a magnification of 40 \times (Fig. 1A). For each TMA core, the tumor epithelium was digitally annotated by a dedicated head and neck pathologist (SMW) using Aperio ImageScope 12.1 (Fig. 1B). Within this annotated area, the number of CD57+ TILs was independently scored by two head and neck cancer researchers (EDR and SB), who were blinded for clinical outcome (Fig. 1D). The number of intratumoral CD57+ TILs per mm² tumor was calculated by dividing the summed number of the three corresponding TMA cores by the total tumor area of the three cores. For the observer score, the average of the two scores per core was used. Tumors were considered eligible for inclusion if at least two TMA cores were assessable and if the total annotated tumor area was more than 0.1 mm².

Immunohistochemical analysis by QuPath TMA cores were identified using QuPath's TMA dearranger function (QuPath version 0.1.6). The annotations used for the manual scoring were imported into QuPath (Fig. 1C). Before analysis, color deconvolution was applied using the *Estimate Stain Vectors* command on a representative TMA core; the same vectors were used across all TMAs. Positive cells within the annotated area were counted using the *Positive Cell Detection* command (Fig. 1E). The total number of positive cells within the annotated area was obtained. A script was generated and run on all individual TMA slides to automate the detection process

Outcome measures The association between the number of CD57+ TILs/mm² and overall survival (OS), disease-free survival (DFS), and locoregional control (LRC) was

investigated by a Cox proportional hazards model. OS was defined as the number of days between the first day of treatment and the date of death, DFS as the number of days between the first day of treatment and the date of recurrence of disease or the date of death, and LRC as the number of days between the first day of treatment and the date of local or regional recurrence. Patients without an event were censored at the date of their last visit to the clinic.

Statistical analysis Correlations between CD57 and clinical variables were assessed by Mann-Whitney *U* tests for dichotomous clinical variables, Kruskal-Wallis tests for clinical variables stratified in more than two groups, and Spearman correlation for continuous clinical variables. Correlations with OS, DFS, and LRC were assessed using Cox proportional hazards regression in Rstudio (version 1.1.456) using the survival and survminer packages. In order to perform the regression analysis, CD57+ cell counts were log transformed by taking their \log_2 . The predictive value of CD57 was visualized by a Kaplan-Meier curve comparing tumors with high and low CD57+ cell count stratified by the median value; hazard ratio (HR) and *p*-value accompanying the Kaplan-Meier curves were calculated using log rank tests. Intraclass correlation coefficients (ICC) between different TMA cores from the same patient were calculated using SPSS (SPSS statistics 26.0.0.1) based on a mean-rating ($k = 3$), absolute-agreement, 2-way mixed effects model [27]. Concordance between the observers' results and the results generated using QuPath was estimated by intraclass correlation coefficients (ICC). ICCs between the scores of individual TMA cores were calculated based on a mean-rating ($k = 2$), absolute-agreement, 2-way random effects model using Rstudio [27]. In order to assess the correlations with clinical variables and survival, and ICC between different TMA cores from the same patient, the average score of the two observers was used.

Results

Patient characteristics The patient cohort consisted of 159 patients, among which 72 oropharyngeal, 56 hypopharyngeal, and 31 laryngeal cancer patients, with a 3-year OS of 65.8%, and a median duration of follow-up of 54 months. Clinical characteristics of the patient cohort are summarized in Table 1.

All patients were treated with radiotherapy in combination with a platinum-based chemotherapeutic agent. Most patients received cisplatin; five patients were treated with carboplatin instead of cisplatin. A total of 16 patients were initially treated with cisplatin but switched to carboplatin due to adverse events. In total, 26 patients discontinued

Table 1 Patient characteristics

Age (years)	Mean (SD)	59.2	(6.2)	
Sex	Male	98	(61.6%)	
	Female	61	(38.4%)	
WHO performance status	0	39	(23.9%)	
	1	98	(61.6%)	
	2	5	(3.1%)	
	Unknown	19	(11.3%)	
ACE-27 comorbidity score	None (0)	54	(34.0%)	
	Mild (1)	78	(49.1%)	
	Moderate (2)	26	(16.4%)	
	Severe (3)	1	(0.6%)	
Prior malignancy		12	(7.5%)	
	HNSCC	3	(1.9%)	
	Other	9	(5.7%)	
Tobacco use	Current	114	(71.7%)	
	Former	38	(23.9%)	
	Never	6	(3.8%)	
	Unknown	1	(0.6%)	
Smokackyears	Mean (SD)	40.0	(17.9)	
Alcohol	Current	107	(67.3%)	
	1–3/day	53	(33.3%)	
	≥4/day	54	(34.0%)	
	Former	34	(21.4%)	
	Never	16	(10.1%)	
	Unknown	2	(1.3%)	
Tumor location	Oropharynx	72	(45.3%)	
	Hypopharynx	56	(35.2%)	
	Larynx	31	(19.5%)	
T stage	T1	4	(2.5%)	
	T2	29	(18.2%)	
	T3	59	(37.1%)	
	T4a	53	(33.3%)	
	T4b	14	(8.8%)	
	N stage	N0	22	(13.8%)
	N1	22	(13.8%)	
	N2a	11	(6.9%)	
	N2b	52	(32.7%)	
	N2c	45	(28.3%)	
	N3	6	(3.8%)	
	Unknown	1	(0.6%)	
TNM stage	III	30	(18.9%)	
	IVa	111	(69.8%)	
	IVb	18	(11.3%)	
Chemotherapy completed	Yes	117	(73.6%)	
	Switch	16	(10.1%)	
	No	26	(16.4%)	
Treatment outcome	No recurrence	104	(65.4%)	
	Residue/recurrence	Locoregional	41	(25.8%)
		Distant	30	(18.9%)

treatment after two doses of cisplatin, thereby receiving a total dose of 200 mg/m² body surface area.

Immunostaining of CD57 on pretreatment biopsies and correlation with clinicopathological characteristics The median number of CD57+ TILs in this cohort was 17.1 cells/mm²

(interquartile range: 8.8–40.3). The median of the \log_2 transformed number was 2.9 (interquartile range: 2.3–3.7). Concordance between TMA cores from the same patients was moderate to good (ICC: 0.78, 95% confidence interval (CI): 0.69–0.84). No correlations between CD57 and clinicopathological characteristics were observed (Table 2).

Correlation between CD57+ cells and treatment outcome The outcome of all survival analyses is shown in Table 3. No significant correlations were found between the presence of CD57+ TILs and OS, DFS, or LRC. Kaplan-Meier curves visualizing the prognostic value of CD57 are shown in Supplementary Fig. 1. Due to lack of correlation between CD57+ cell count and survival data, no multivariate analysis was performed.

Correlation between clinicopathological characteristics and treatment outcome The clinical variables that correlated to treatment outcome in our cohort were N stage and WHO performance status. N0 and N1 patients showed significantly better OS (HR 0.43, 95%CI 0.23–0.80, $p = 0.010$), DFS (HR 0.41, 95%CI 0.23–0.74, $p = 0.004$), and LRC (HR 0.24, 95%CI 0.085–0.68, $p = 0.007$) than N2 and N3 patients. Patients with a WHO performance of 0 or 1 showed significantly better OS (HR 0.48, 95%CI 0.25–0.93, $p = 0.028$) and LRC (HR 0.33, 95%CI 0.12–0.94, $p = 0.034$) than patients with a WHO performance status of 2 or higher.

Table 2 Correlation between CD57 and clinicopathological characteristics. For each subgroup, the median CD57 count, interquartile ranges, and p -values are displayed

	CD57	p
Age		
	$r = 0.135$	0.09
Sex		
Male	20.8 [9.0–38.7]	0.20
Female	15.9 [4.1–41.3]	
ACE-27		
None/mild	17.0 [8.8–40.6]	0.96
Moderate/severe	20.0 [8.8–34.4]	
WHO		
<2	21.0 [5.4–77.2]	0.25
≥2	16.1 [8.8–36.6]	
Tumor location		
Oropharynx	16.1 [8.2–40.6]	0.66
Hypopharynx	20.1 [5.8–40.9]	
Larynx	11.9 [9.0–25.7]	
T stage		
T1–3	18.0 [9.1–40.8]	0.27
T4	16.8 [3.1–40.3]	
N stage		
N0–1	19.8 [8.9–39.9]	0.99
N2–3	16.9 [8.6–41.6]	

Concordance between observers and QuPath Concordance between the two observers was excellent (ICC 0.924, CI 0.907–0.937). Concordance between the two observers and QuPath was moderate to good (ICC QuPath versus observer 1: 0.836, CI 0.805–0.863; ICC QuPath versus observer 2: 0.741, IC 0.692–0.783). Concordance between observers and QuPath on a patient level is visualized in Fig. 2, which shows the mean CD57+ cell count for each individual patient sorted by mean CD57+ cell count of the two observers. Discrepancies between QuPath and the two observers were mainly observed in TMA cores with profound background staining, artifacts, or multiple positive cells clustering together.

Discussion

In this study, we assessed the prognostic value of CD57+ TILs in pretreatment biopsies of HNSCC patients using QuPath's open source software platform for digital pathology and image analysis.

CD57 is an immune marker expressed on the cell membrane of differentiated T cells and NK cells. CD57 expression on NK cells characterizes a mature cell subset with increased cytotoxicity, linked to enhanced tumor surveillance. The presence of peripheral or intratumoral CD57+ NK cells has been associated to better outcomes in several cancer types [28]. Also in HNSCC, a meta-analysis of Bisheshar et al. showed that general NK cell markers CD56 and CD57 as well as some activating NK cell receptors correlated with better overall survival [29]. The clinical implications of CD57 expression on T cells seem to be more ambiguous. CD57+ T cells comprise a subset of senescent T cells with preservation of potent effector functions, however seeming incapable to inhibit the growth of malignant cells: accumulation of CD8+CD57+ TILs in the peripheral blood was associated to decreased survival in renal cell carcinoma, melanoma, and gastric carcinoma [14, 30–32]. The role of CD57+ T cells in the TME remains unclear. In our patient cohort, no correlation was found between the presence of CD57+ TILs in HNSCC and OS, DFS, or LRC. These results differ from the literature so far: several studies assessed the prognostic value of CD57 in HNSCC, and a meta-analysis showed that the accumulation of CD57+ TILs was correlated to a favorable prognosis in HNSCC patients [29, 33–38]. However, most studies used small patient cohorts with a high heterogeneity regarding tumor stage, location, or treatment modality. Besides, none of the studies accounted for HPV-status in their analyses.

Karpathiou et al. investigated the prognostic role of CD57 in a patient cohort most similar to ours in terms of tumor stage and location. They did find the presence of CD57+ TILs to be prognostically favorable, especially

Table 3 Correlation between intratumoral CD57+ and treatment outcome. Hazard ratios (HR), 95% confidence interval (95%CI), and *p*-values are displayed

Marker	Comparison	No. of cases	HR	95%CI	<i>p</i> -value
Overall survival					
CD57	Per 1 increase (log ₂)	159	0.96	(0.81–1.15)	0.68
Tumor location	Larynx	159	Ref		
	Oropharynx		1.96	(0.97–3.95)	0.073
	Hypopharynx		1.22	(0.58–2.57)	0.61
T stage	T1–3 vs T4	159	0.76	(0.47–1.22)	0.26
N stage	N0–1 vs N2–3	159	0.43	(0.23–0.80)	0.008
Age	Per year increase	159	0.99	(0.96–1.03)	0.73
Sex	Male vs female	159	1.35	(0.81–2.25)	0.28
ACE-27	<2 vs ≥2	159	0.84	(0.45–1.58)	0.60
WHO	<2 vs ≥2	141	0.48	(0.25–0.93)	0.028
Disease-free survival					
CD57	Per 1 increase (log ₂)	159	0.99	(0.84–1.17)	0.91
Tumor location	Larynx	159	Ref		
	Oropharynx		1.71	(0.90–3.26)	0.11
	Hypopharynx		1.27	(0.64–2.50)	0.49
T stage	T1–3 vs T4	159	0.86	(0.55–1.35)	0.52
N stage	N0–1 vs N2–3	159	0.41	(0.23–0.74)	0.003
Age	Per year increase	159	1.00	(0.96–1.03)	0.85
Sex	Male vs female	159	1.30	(0.82–2.07)	0.27
ACE-27	<2 vs ≥2	159	0.99	(0.54–1.79)	0.97
WHO	<2 vs ≥2	141	0.60	(0.33–1.07)	0.083
Locoregional control					
CD57	Per 1 increase (log ₂)	159	1.17	(0.92–1.49)	0.19
Tumor location	Larynx	159	Ref		
	Oropharynx		2.19	(0.83–5.78)	0.11
	Hypopharynx		1.36	(0.48–3.85)	0.57
T stage	T1–3 vs T4	159	0.78	(0.43–1.50)	0.48
N stage	N0–1 vs N2–3	159	0.24	(0.085–0.68)	0.007
Age	Per year increase	159	1.00	(0.95–1.05)	0.88
Sex	Male vs female	159	0.96	(0.53–1.94)	0.96
ACE-27	<2 vs ≥2	159	1.76	(0.63–4.95)	0.29
WHO	<2 vs ≥2	141	0.33	(0.12–0.94)	0.039

when located intraepithelially or at the tumor border [35]. However, almost all patients included in their study were surgically treated, often in combination with (neo)adjuvant chemotherapy or chemoradiotherapy, while all patients in our study were treated by definitive chemoradiotherapy only. It was shown in some cancer types that (chemo) radiotherapy affects the tumor microenvironment and is able to enhance the anti-tumor immune response, which could mean that the pre-treatment composition of the tumor microenvironment is of less importance in non-surgically treated patients [39–42]. However, several studies did show an association between the pre-treatment presence of immune cells and (chemo) radiotherapy outcome [43–45].

Another possible explanation for the difference between the results of this study and the literature is that we exclusively included HPV-negative tumors. None of the studies

mentioned above accounted for HPV status in their analyses, although several of them included a substantial number of oropharyngeal tumors. This is remarkable, because HPV-positive and HPV-negative tumors are considered as different disease entities [46, 47]; and, more importantly, HPV-positive tumors are associated with both a better prognosis and a more immunogenic tumor microenvironment [48–50]. Therefore, HPV status could be a confounder if not corrected for and might explain the lack of prognostic value of CD57 in our cohort. Investigating the difference in CD57+ TILs between HPV-positive and HPV-negative tumors, and their relation with prognosis, would contribute to the understanding of the prognostic value of CD57 in both subtypes of HNSCC. Furthermore, we only investigated the prognostic value of the presence of intratumoral CD57+ and not of CD57+ TILs in the tumor stroma. This might have led

Fig. 2 Visualization of the concordance between the two observers and QuPath. Plotted are the mean CD57+ cell counts per patient. Patients are ordered by the mean CD57+ cell counts of the two observers



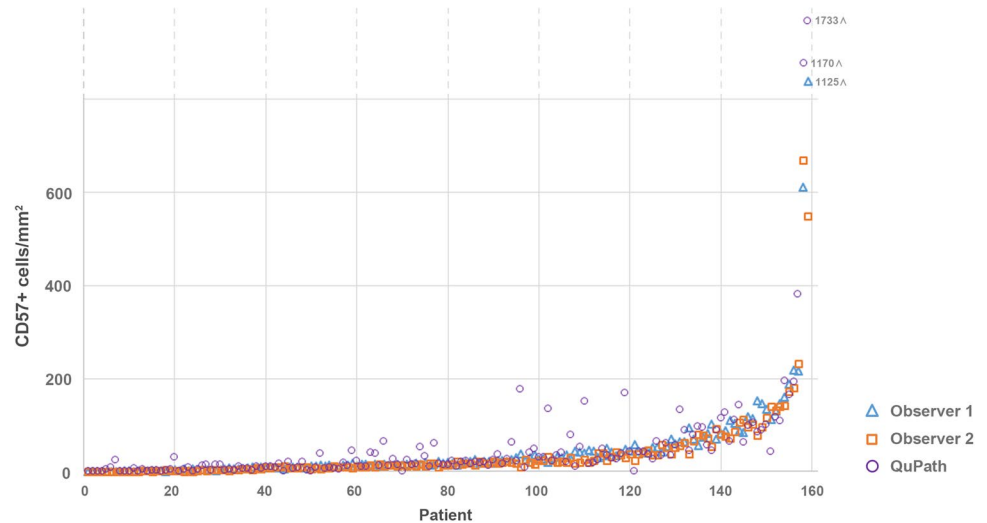

to differences with the literature, as some studies report on CD57 in the stroma or tumor border only, or in all compartments combined. However, some studies specifically report a correlation between intratumoral CD57+ TILs in the tumor nests and prognosis.

Furthermore, in this study, a TMA was used instead of whole tissue slides. It has been shown that immune cells can be distributed unequally through the TME, suggesting that intratumor heterogeneity could play a role in the results of this study. However, three cores were taken per tumor specimen, which accounts for heterogeneity within the tumor biopsy [51]. A bigger restraint might be the limitation in the usage of patient material in the first place. As all patients in this cohort were treated with primary chemoradiotherapy, only small pre-treatment biopsies were available for research. It has to be noted that this does not only apply to research, but has to be taken into consideration in diagnostics as well.

Lastly, an important point of discussion is the use of CD57 as single marker in assessing TILs in the TME. This obviously has disadvantages, most importantly the inability to discriminate between specific immune cell subsets. However, single-marker immunohistochemistry has important advantages as well: it is relatively easy to establish, to perform, and to analyze, especially compared to double or multiplex immunohistochemistry or immunofluorescence. This makes single markers more reproducible and accessible, which we believe are important requirements for prognostic and predictive biomarkers to be used in clinical practice. Furthermore, many studies present research on single markers, which makes it easier to compare results to the current literature. Nonetheless, differentiating between NK cells and T cells might be important because of their possibly opposing functions and this could be an explanation for our negative findings.

The second aim of this study was to assess the reliability of the quantification of immunohistochemically stained immune cells using digital pathology and image analysis platform QuPath. In this study, it was shown that QuPath's positive cell detection function could easily identify CD57+ TILs in previously annotated tumor tissue. Observer scores were highly concordant, which is supported by Fig. 2. Concordance between the human observers and QuPath was moderate to good. As displayed in Fig. 2, QuPath had some outliers compared to the human observers. The largest deviations were observed in TMA cores with profound background staining, artifacts, or multiple positive cells clustering together. Manual selection of representative regions of interest could optimize the software's performance and accuracy.

In conclusion, this study did not provide evidence for a prognostic role of the presence of intratumoral CD57+ TILs in HNSCC. Furthermore, our results confirm a promising future role for digital, algorithm-driven image analysis of immunohistochemically stained tissue slides in both research and diagnostics.

Supplementary Information The online version contains supplementary material available at <https://doi.org/10.1007/s00428-022-03323-6>.

Author contribution Emma J. de Ruiter, Sangeeta K. Bishesar, and Stefan M. Willems designed, performed, and analyzed the research. Reinout H. de Roest, Ruud H. Brakenhoff, and C. René Leemans contributed to the collection of tumor specimens and clinical data from patients treated in the Amsterdam UMC, location VUmc. Frederik W.R. Wesseling, Frank J.P. Hoebbers, and Mari F.C.M. van den Hout contributed to the collection of tumor specimens and clinical data from patients treated in the Maastricht University Medical Center. Emma J. de Ruiter, Stefan M. Willems, Remco de Bree, and Chris H.J. Terhaard contributed to the collection of tumor specimens and clinical data from patients treated in the UMC Utrecht. Emma J. de Ruiter and Stefan M. Willems wrote the manuscript. All authors read and approved the final manuscript.

Funding This study was supported by the Dutch Cancer Society (project number: A6C 7072).

Declarations

For this study, only anonymous archival leftover pathology material was used. Therefore, no informed consent is required according to Dutch legislation (www.fedora.org), as the use of redundant tissue for research purposes is part of the standard treatment agreement with patients in our center [52]. The use of anonymous archival leftover material was approved by the Biobank Research Ethics Committee of the UMC Utrecht (protocol number 18-233).

Conflict of interest The authors declare no competing interests.

This article is licensed under a Creative Commons Attribution 4.0 International License, which permits use, sharing, adaptation, distribution and reproduction in any medium or format, as long as you give appropriate credit to the original author(s) and the source, provide a link to the Creative Commons licence, and indicate if changes were made. The images or other third party material in this article are included in the article's Creative Commons licence, unless indicated otherwise in a credit line to the material. If material is not included in the article's Creative Commons licence and your intended use is not permitted by statutory regulation or exceeds the permitted use, you will need to obtain permission directly from the copyright holder. To view a copy of this licence, visit <http://creativecommons.org/licenses/by/4.0/>.

References

- Haddad RI, Shin DM (2008) Recent advances in head and neck cancer. *N Engl J Med* 359(11):1143–1154. <https://doi.org/10.1056/NEJMra0707975>
- van Harten MC, de Ridder M, Hamming-Vrieze O, Smeele LE, Balm AJ, van den Brekel MW (2014) The association of treatment delay and prognosis in head and neck squamous cell carcinoma (HNSCC) patients in a Dutch comprehensive cancer center. *Oral Oncol* 50(4):282–290. <https://doi.org/10.1016/j.oraloncology.2013.12.018>
- Chang JH, Wu CC, Yuan KS, Wu ATH, Wu SY (2017) Locoregionally recurrent head and neck squamous cell carcinoma: incidence, survival, prognostic factors, and treatment outcomes. *Oncotarget* 8(33):55600–55612. <https://doi.org/10.18632/oncotarget.16340>
- Ho AS, Kraus DH, Ganly I, Lee NY, Shah JP, Morris LG (2014) Decision making in the management of recurrent head and neck cancer. *Head Neck* 36(1):144–151. <https://doi.org/10.1002/hed.23227>
- Matta A, Ralhan R (2009) Overview of current and future biologically based targeted therapies in head and neck squamous cell carcinoma. *Head Neck Oncol* 1:6. <https://doi.org/10.1186/1758-3284-1-6>
- Reyes-Gibby CC, Anderson KO, Merriman KW, Todd KH, Shete SS, Hanna EY (2014) Survival patterns in squamous cell carcinoma of the head and neck: pain as an independent prognostic factor for survival. *J Pain* 15(10):1015–1022. <https://doi.org/10.1016/j.jpain.2014.07.003>
- Khan M, Arooj S, Wang H (2020) NK cell-based immune checkpoint inhibition. *Front Immunol* 11:167. <https://doi.org/10.3389/fimmu.2020.00167>
- Moretta L, Bottino C, Pende D, Vitale M, Mingari MC, Moretta A (2004) Different checkpoints in human NK-cell activation. *Trends Immunol* 25(12):670–676. <https://doi.org/10.1016/j.it.2004.09.008>
- Cao Y, Wang X, Jin T, Tian Y, Dai C, Widarma C et al (2020) Immune checkpoint molecules in natural killer cells as potential targets for cancer immunotherapy. *Signal Transduct Target Ther* 5(1):250. <https://doi.org/10.1038/s41392-020-00348-8>
- Oyer JL, Gitto SB, Altomare DA, Copik AJ (2018) PD-L1 blockade enhances anti-tumor efficacy of NK cells. *Oncoimmunology* 7(11):e1509819. <https://doi.org/10.1080/2162402X.2018.1509819>
- Dong W, Wu X, Ma S, Wang Y, Nalin AP, Zhu Z et al (2019) The mechanism of anti-PD-L1 antibody efficacy against PD-L1-negative tumors identifies NK cells expressing PD-L1 as a cytolytic effector. *Cancer Discov* 9(10):1422–1437. <https://doi.org/10.1158/2159-8290.CD-18-1259>
- Habif G, Crinier A, Andre P, Vivier E, Narni-Mancinelli E (2019) Targeting natural killer cells in solid tumors. *Cell Mol Immunol* 16(5):415–422. <https://doi.org/10.1038/s41423-019-0224-2>
- Lo Nigro C, Macagno M, Sangiolo D, Bertolaccini L, Aglietta M, Merlano MC (2019) NK-mediated antibody-dependent cell-mediated cytotoxicity in solid tumors: biological evidence and clinical perspectives. *Ann Transl Med* 7(5):105. <https://doi.org/10.21037/atm.2019.01.42>
- Kared H, Martelli S, Ng TP, Pender SL, Larbi A (2016) CD57 in human natural killer cells and T-lymphocytes. *Cancer Immunol Immunother* 65(4):441–452. <https://doi.org/10.1007/s00262-016-1803-z>
- Larbi A, Fulop T (2014) From “truly naive” to “exhausted senescent” T cells: when markers predict functionality. *Cytometry A* 85(1):25–35. <https://doi.org/10.1002/cyto.a.22351>
- Lopez-Verges S, Milush JM, Pandey S, York VA, Arakawa-Hoyt J, Pircher H et al (2010) CD57 defines a functionally distinct population of mature NK cells in the human CD56dimCD16+ NK-cell subset. *Blood* 116(19):3865–3874. <https://doi.org/10.1182/blood-2010-04-282301>
- Hamilton PW, Bankhead P, Wang Y, Hutchinson R, Kieran D, McArt DG et al (2014) Digital pathology and image analysis in tissue biomarker research. *Methods* 70(1):59–73. <https://doi.org/10.1016/j.ymeth.2014.06.015>
- Baidoshvili A, Bucur A, van Leeuwen J, van der Laak J, Kluijn P, van Diest PJ (2018) Evaluating the benefits of digital pathology implementation: time savings in laboratory logistics. *Histopathology* 73(5):784–794. <https://doi.org/10.1111/his.13691>
- Rojo MG, Rolon E, Calahorra L, Garcia FO, Sanchez RP, Ruiz F et al (2008) Implementation of the Business Process Modelling Notation (BPMN) in the modelling of anatomic pathology processes. *Diagn Pathol* 3 Suppl 1:S22. <https://doi.org/10.1186/1746-1596-3-S1-S22>
- Bankhead P, Fernandez JA, McArt DG, Boyle DP, Li G, Loughrey MB et al (2018) Integrated tumor identification and automated scoring minimizes pathologist involvement and provides new insights to key biomarkers in breast cancer. *Lab Invest* 98(1):15–26. <https://doi.org/10.1038/labinvest.2017.131>
- Varga Z, Diebold J, Dommann-Scherrer C, Frick H, Kaup D, Noske A et al (2012) How reliable is Ki-67 immunohistochemistry in grade 2 breast carcinomas? A QA study of the Swiss Working Group of Breast- and Gynecopathologists. *PLoS One* 7(5):e37379. <https://doi.org/10.1371/journal.pone.0037379>
- Loughrey MB, Bankhead P, Coleman HG, Hagan RS, Craig S, McCorry AMB et al (2018) Validation of the systematic scoring of immunohistochemically stained tumour tissue microarrays using QuPath digital image analysis. *Histopathology* 73(2):327–338. <https://doi.org/10.1111/his.13516>
- de Ruiter EJ, de Roest RH, Brakenhoff RH, Leemans CR, de Bree R, Terhaard CHJ et al (2020) Digital pathology-aided assessment of tumor-infiltrating T lymphocytes in advanced stage, HPV-negative head and neck tumors. *Cancer Immunol Immunother* 69(4):581–591. <https://doi.org/10.1007/s00262-020-02481-3>

24. Piccirillo JF (1995) Inclusion of comorbidity in a staging system for head and neck cancer. *Oncology (Williston Park)* 9(9):831–836 discussion 41, 45–8
25. Oken MM, Creech RH, Tormey DC, Horton J, Davis TE, McFadden ET et al (1982) Toxicity and response criteria of the Eastern Cooperative Oncology Group. *Am J Clin Oncol* 5(6):649–655
26. Smeets SJ, Hesselink AT, Speel EJ, Haesevoets A, Snijders PJ, Pawlita M et al (2007) A novel algorithm for reliable detection of human papillomavirus in paraffin embedded head and neck cancer specimen. *Int J Cancer* 121(11):2465–2472. <https://doi.org/10.1002/ijc.22980>
27. Koo TK, Li MY (2016) A guideline of selecting and reporting intraclass correlation coefficients for reliability research. *J Chiropr Med* 15(2):155–163. <https://doi.org/10.1016/j.jcm.2016.02.012>
28. Nielsen CM, White MJ, Goodier MR, Riley EM (2013) Functional significance of CD57 expression on human NK cells and relevance to disease. *Front Immunol* 4:422. <https://doi.org/10.3389/fimmu.2013.00422>
29. Bisheshar SK, De Ruiter EJ, Devriese LA, Willems SM (2020) The prognostic role of NK cells and their ligands in squamous cell carcinoma of the head and neck: a systematic review and meta-analysis. *Oncoimmunology* 9(1):1747345. <https://doi.org/10.1080/2162402X.2020.1747345>
30. Akagi J, Baba H (2008) Prognostic value of CD57(+) T lymphocytes in the peripheral blood of patients with advanced gastric cancer. *Int J Clin Oncol* 13(6):528–535. <https://doi.org/10.1007/s10147-008-0789-8>
31. Characiejus D, Pasukoniene V, Jonusauskaite R, Azlauskaite N, Aleknavicius E, Mauricas M et al (2008) Peripheral blood CD8highCD57+ lymphocyte levels may predict outcome in melanoma patients treated with adjuvant interferon-alpha. *Anticancer Res* 28(2B):1139–1142
32. Characiejus D, Pasukoniene V, Kazlauskaite N, Valuckas KP, Petraitis T, Mauricas M et al (2002) Predictive value of CD8highCD57+ lymphocyte subset in interferon therapy of patients with renal cell carcinoma. *Anticancer Res* 22(6B):3679–3683
33. Fang J, Li X, Ma D, Liu X, Chen Y, Wang Y et al (2017) Prognostic significance of tumor infiltrating immune cells in oral squamous cell carcinoma. *BMC Cancer* 17(1):375. <https://doi.org/10.1186/s12885-017-3317-2>
34. Fraga CA, de Oliveira MV, Domingos PL, Botelho AC, Guimaraes AL, Teixeira-Carvalho A et al (2012) Infiltrating CD57+ inflammatory cells in head and neck squamous cell carcinoma: clinicopathological analysis and prognostic significance. *Appl Immunohistochem Mol Morphol* 20(3):285–290. <https://doi.org/10.1097/PAI.0b013e318228357b>
35. Karpathiou G, Casteillo F, Giroult JB, Forest F, Fournel P, Monaya A et al (2017) Prognostic impact of immune microenvironment in laryngeal and pharyngeal squamous cell carcinoma: Immune cell subtypes, immuno-suppressive pathways and clinicopathologic characteristics. *Oncotarget* 8(12):19310–19322. <https://doi.org/10.18632/oncotarget.14242>
36. Santos EM, Rodrigues de Matos F, Freitas de Moraes E, Galvao HC, de Almeida FR (2019) Evaluation of Cd8+ and natural killer cells defense in oral and oropharyngeal squamous cell carcinoma. *J Craniomaxillofac Surg* 47(4):676–681. <https://doi.org/10.1016/j.jcms.2019.01.036>
37. Taghavi N, Bagheri S, Akbarzadeh A (2016) Prognostic implication of CD57, CD16, and TGF-beta expression in oral squamous cell carcinoma. *J Oral Pathol Med* 45(1):58–62. <https://doi.org/10.1111/jop.12320>
38. Zancope E, Costa NL, Junqueira-Kipnis AP, Valadares MC, Silva TA, Leles CR et al (2010) Differential infiltration of CD8+ and NK cells in lip and oral cavity squamous cell carcinoma. *J Oral Pathol Med* 39(2):162–167. <https://doi.org/10.1111/j.1600-0714.2009.00792.x>
39. Homma Y, Taniguchi K, Murakami T, Nakagawa K, Nakazawa M, Matsuyama R et al (2014) Immunological impact of neoadjuvant chemoradiotherapy in patients with borderline resectable pancreatic ductal adenocarcinoma. *Ann Surg Oncol* 21(2):670–676. <https://doi.org/10.1245/s10434-013-3390-y>
40. Klug F, Prakash H, Huber PE, Seibel T, Bender N, Halama N et al (2013) Low-dose irradiation programs macrophage differentiation to an iNOS(+)/M1 phenotype that orchestrates effective T cell immunotherapy. *Cancer Cell* 24(5):589–602. <https://doi.org/10.1016/j.ccr.2013.09.014>
41. Lim YJ, Koh J, Kim S, Jeon SR, Chie EK, Kim K et al (2017) Chemoradiation-induced alteration of programmed death-ligand 1 and CD8(+) tumor-infiltrating lymphocytes identified patients with poor prognosis in rectal cancer: a matched comparison analysis. *Int J Radiat Oncol Biol Phys* 99(5):1216–1224. <https://doi.org/10.1016/j.ijrobp.2017.07.004>
42. Teng F, Mu D, Meng X, Kong L, Zhu H, Liu S et al (2015) Tumor infiltrating lymphocytes (TILs) before and after neoadjuvant chemoradiotherapy and its clinical utility for rectal cancer. *Am J Cancer Res* 5(6):2064–2074
43. Balermipas P, Michel Y, Wagenblast J, Seitz O, Weiss C, Rodel F et al (2014) Tumour-infiltrating lymphocytes predict response to definitive chemoradiotherapy in head and neck cancer. *Br J Cancer* 110(2):501–509. <https://doi.org/10.1038/bjc.2013.640>
44. Matsutani S, Shibutani M, Maeda K, Nagahara H, Fukuoka T, Nakao S et al (2018) Significance of tumor-infiltrating lymphocytes before and after neoadjuvant therapy for rectal cancer. *Cancer Sci* 109(4):966–979. <https://doi.org/10.1111/cas.13542>
45. Pelekanou V, Carvajal-Hausdorf DE, Altan M, Wasserman B, Carvajal-Hausdorf C, Wimberly H et al (2017) Effect of neoadjuvant chemotherapy on tumor-infiltrating lymphocytes and PD-L1 expression in breast cancer and its clinical significance. *Breast Cancer Res* 19(1):91. <https://doi.org/10.1186/s13058-017-0884-8>
46. Dok R, Nuyts S (2016) HPV Positive head and neck cancers: molecular pathogenesis and evolving treatment strategies. *Cancers (Basel)* 8(4). <https://doi.org/10.3390/cancers8040041>
47. Westra WH, Lewis JS Jr (2017) Update from the 4th edition of the World Health Organization classification of head and neck tumours: oropharynx. *Head Neck Pathol* 11(1):41–47. <https://doi.org/10.1007/s12105-017-0793-2>
48. Nasman A, Romanitan M, Nordfors C, Grun N, Johansson H, Hammarstedt L et al (2012) Tumor infiltrating CD8+ and Foxp3+ lymphocytes correlate to clinical outcome and human papillomavirus (HPV) status in tonsillar cancer. *PLoS One* 7(6):e38711. <https://doi.org/10.1371/journal.pone.0038711>
49. van Kempen PM, van Bockel L, Braunius WW, Moelans CB, van Olst M, de Jong R et al (2014) HPV-positive oropharyngeal squamous cell carcinoma is associated with TIMP3 and CADM1 promoter hypermethylation. *Cancer Med* 3(5):1185–1196. <https://doi.org/10.1002/cam4.313>
50. Ward MJ, Thirdborough SM, Mellows T, Riley C, Harris S, Suchak K et al (2014) Tumour-infiltrating lymphocytes predict for outcome in HPV-positive oropharyngeal cancer. *Br J Cancer* 110(2):489–500. <https://doi.org/10.1038/bjc.2013.639>
51. Goethals L, Perneel C, Debuquoy A, De Schutter H, Borghys D, Ectors N et al (2006) A new approach to the validation of tissue microarrays. *J Pathol* 208(5):607–614. <https://doi.org/10.1002/path.1934>
52. van Diest PJ (2002) No consent should be needed for using leftover body material for scientific purposes. *For. BMJ* 325(7365):648–651