# Western University

# Scholarship@Western

**Paediatrics Publications** 

**Paediatrics Department** 

1-1-2014

# Linkage analysis and exome sequencing identify a novel mutation in KCTD7 in patients with progressive myoclonus epilepsy with ataxia

Sali M.K. Farhan Robarts Research Institute

Lisa M. Murphy
Robarts Research Institute

John F. Robinson Robarts Research Institute

Jian Wang Robarts Research Institute

Victoria M. Siu Schulich School of Medicine & Dentistry, vmsiu@uwo.ca

See next page for additional authors

Follow this and additional works at: https://ir.lib.uwo.ca/paedpub

# Citation of this paper:

Farhan, Sali M.K.; Murphy, Lisa M.; Robinson, John F.; Wang, Jian; Siu, Victoria M.; Rupar, C. Anthony; Prasad, Asuri N.; Boycott, Kym; Friedman, Jan; Michaud, Jacques; Bernier, Francois; Brudno, Michael; Fernandez, Bridget; Knoppers, Bartha; Samuels, Mark; Scherer, Steve; and Hegele, Robert A., "Linkage analysis and exome sequencing identify a novel mutation in KCTD7 in patients with progressive myoclonus epilepsy with ataxia" (2014). *Paediatrics Publications*. 2148.

https://ir.lib.uwo.ca/paedpub/2148

# **Authors** Sali M.K. Farhan, Lisa M. Murphy, John F. Robinson, Jian Wang, Victoria M. Siu, C. Anthony Rupar, Asuri N. Prasad, Kym Boycott, Jan Friedman, Jacques Michaud, Francois Bernier, Michael Brudno, Bridget Fernandez, Bartha Knoppers, Mark Samuels, Steve Scherer, and Robert A. Hegele



# Linkage analysis and exome sequencing identify a novel mutation in KCTD7 in patients with progressive myoclonus epilepsy with ataxia

\*†Sali M. K. Farhan, \*Lisa M. Murphy, \*John F. Robinson, \*Jian Wang, †‡§Victoria M. Siu, †‡§ C. Anthony Rupar, §¶Asuri N. Prasad, FORGE Canada Consortium, and \*†Robert A. Hegele

Epilepsia, 55(9):e106–e111, 2014 doi: 10.1111/epi.12730



Sali Farhan is a PhD Candidate in the Department of Biochemistry at the Robarts Research Institute, Western University, London, Ontario, Canada.

#### **SUMMARY**

Epilepsy affects approximately 1% of the world's population. Genetic factors and acquired etiologies, as well as a range of environmental triggers, together contribute to epileptogenesis. We have identified a family with three daughters affected with progressive myoclonus epilepsy with ataxia. Clinical details of the onset and progression of the neurologic presentation, epileptic seizures, and the natural history of progression over a 10-year period are described. Using autozygosity genetic mapping, we identified a high likelihood homozygous region on chromosome 7p12.1-7q11.22. We subsequently applied whole-exome sequencing and employed a rare variant prioritization analysis within the homozygous region. We identified p. Tyr276Cys in the potassium channel tetramerization domain-containing seven gene, KCTD7, which is expressed predominantly in the brain. Mutations in this gene have been implicated previously in epileptic phenotypes due to disturbances in potassium channel conductance. Pathogenicity of the mutation was supported by bioinformatic predictive analyses and variant cosegregation within the family. Further biologic validation is necessary to fully characterize the pathogenic mechanisms that explain the phenotypic causes of epilepsy with ataxia in these patients.

KEY WORDS: Whole-exome sequencing, Epilepsy, KCTD7.

Globally, 70 million people are living with some form of epilepsy, a neurologic condition characterized by recurrent seizures due to abnormal excessive or synchronous neuronal activity in the brain. <sup>1</sup> Epilepsy is multifactorial in its causa-

Accepted June 17, 2014; Early View publication July 24, 2014.

\*Robarts Research Institute, Schulich School of Medicine and Dentistry, Western University, London, Ontario, Canada; †Department of Biochemistry, Schulich School of Medicine and Dentistry, Western University, London, Ontario, Canada; ‡Medical Genetics Program, Department of Pediatrics, London Health Sciences Centre, London, Ontario, Canada; §Children's Health Research Institute, London Health Sciences Centre, London, Ontario, Canada; and ¶Division of Clinical Neurological Sciences, Department of Pediatrics, London Health Sciences Centre, London, Ontario, Canada

Address correspondence to Robert A. Hegele, Blackburn Cardiovascular Genetics Laboratory, North Robarts Research Institute, Western University, 4288A-1151 Richmond Street, London, ON, Canada N6A 5B7. E-mail: hegele@robarts.ca

Wiley Periodicals, Inc.
© 2014 International League Against Epilepsy

tion, and its chronic nature results in a considerable economic burden estimated at around \$100 million per year in North America.<sup>2</sup> Common forms of epilepsy tend to be complex disorders in which a number of genes and environmental factors together contribute to epileptogenesis.<sup>3</sup> Conversely, some relatively rare forms of epilepsy are monogenic.<sup>4</sup>

Next-generation sequencing (NGS) technologies have successfully identified the cause of nearly 200 disorders since 2009.<sup>5</sup> Briefly, NGS is a rapid and cost-effective sequencing approach that can be applied to study any genetic disease.<sup>5</sup> One subtype of NGS, whole-exome sequencing (WES), sequences only coding variants and has been a particularly robust diagnostic tool for monogenic disorders.<sup>5</sup> Herein we describe our methods of identifying the probable cause of a rare disease designated as epilepsy with ataxia using genetic mapping and WES.



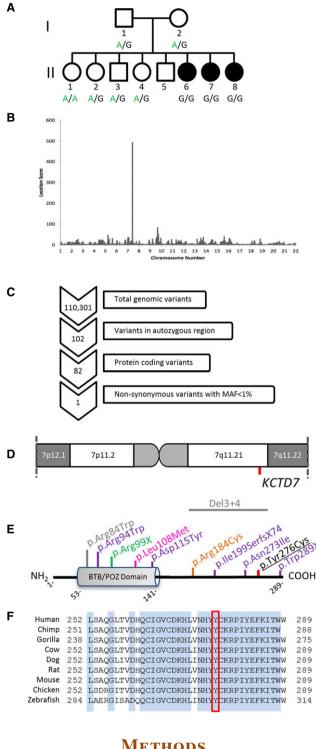

# Methods

Detailed methods are available online (Data S1).

# RESULTS

# Clinical description of epilepsy with ataxia

The three sisters are the youngest of eight children born to a nonconsanguineous Low German-speaking Mennonite

# Figure I.

(A) Family pedigree with three daughters affected with epilepsy with ataxia. Squares depict males and circles depict females. Affected individuals are shaded. (B) Genome-wide autozygosity mapping generated a high priority region on chromosome 7 with a high location score. (C) Whole-exome sequencing produced one rare, nonsynonymous variant (minor allele frequency [MAF] <1%). (**D**) KCTD7 is located on chromosome 7q11.21 within the autozygous region. (E) BTB/POZ domain is the only known functional domain in the KCTD7 protein. Several mutations have been reported in KCTD7: mutations in green, purple, pink, orange, and black were observed in a Moroccan, Turkish, Pakistani, Mexican, and Mennonite subjects, respectively. Gray represents unknown ethnicity. Del3+4 refers to the complete deletion of exons three and four (F) Multiple protein alignments of KCTD7 demonstrate high homology of amino acid residue p.Tyr276 (shown in red box) across a set of divergent species. The residues shaded in blue indicate fully conserved residues.

couple originally from Durango, Mexico (Fig. 1A, Table S1).

#### Case I

The oldest of three siblings, this patient became symptomatic at age 2 years when she first presented with seizures. Prior to the onset of seizures, signs of developmental delay, such as walking at 19 months and speech limited to single words, were evident. The initial seizures were associated with febrile events, and later afebrile generalized clonic seizures were reported without any obvious provocative triggers. The generalized seizures were associated with uprolling of the eveballs and clonic activity in all four limbs: the seizures were varied in duration but were self-limited. Postictal hemibody weakness was reported for variable periods. Additional seizure types including sudden head and shoulder drops associated with loss of posture and falls as well as episodes of staring and unresponsiveness were also reported after the onset of afebrile seizures. Following the onset of seizures, developmental regression was noted, with loss of expressive language skills and eventual progression to a nonverbal state, with limited comprehension of spoken language. The first neurologic assessment disclosed the presence of significant hypotonia, motor incoordination, and gait ataxia. There were no signs of ocular movements, nystagmus, or cranial nerve deficits. By age 7 years, seizure control was vastly improved on a combination of lamotrigine (6 mg/kg/day) and clonazepam (0.02-0.05 mg/kg/ day). However, neurologic examination confirmed the presence of multifocal myoclonus and development of pyramidal signs (hyperreflexia, extensor plantar responses). A mild right hemiparesis was also noted and was explained by identification of a small epidural hematoma sustained during a fall associated with myoclonic astatic seizure. Addition of levetiracetam (35 mg/kg/day) significantly improved control of myoclonus and drop attacks. Between age 9 and 14 years, there were additional signs of progression, with

# S. M. K. Farhan et al.

loss of independent ambulation, incontinence, with inability to feed independently and manage activities of independent living.

#### Case II

During her first evaluation at age 3 years, this patient was reported to have had normal development of milestones until age 2 years. She then showed generalized clonic seizure activity, head and shoulder drops, and staring spells associated with eyelid fluttering. She began to show developmental regression after the onset of seizures, and lost expressive speech and had significant sialorrhea (drooling). Neurologic examination disclosed findings similar to her elder sibling: moderately increased tone in lower extremities, hyperreflexia, and gait ataxia. Her seizures were well controlled on a combination of valproic acid (15-20 mg/kg) and clonazepam (0.03-0.05 mg/kg). Since the age of 5 years her seizures have remained well controlled, but her gait and myoclonus have continued to worsen. However, she retains the ability to walk and feed herself.

#### Case III

The youngest of three affected siblings, this patient presented with a generalized seizure at 15 months. Prior to this, she showed signs of developmental delay in walking but had a vocabulary of several words. She has continued to experience both febrile and afebrile events and occasional head drops, but no observed staring spells. Her seizures have remained relatively easy to control with monotherapy (valproic acid) initially, and with the appearance of myoclonic jerks clonazepam was added. The patient is currently 12 years of age, with mild neurologic symptoms compared to her sisters with respect to gait and coordination. She is capable of independent ambulation, and she can feed and dress herself. She is cognitively delayed, and has limited expressive speech, but unlike her older sibling she has yet to show further decline in her functioning.

# Electroencephalography (EEG) features

All three siblings share similarities in their seizure phenotype and electroencephalographic findings (Figs. S1–S4). Background rhythms show poor organization and diffuse nonspecific slowing. In the early stages, abundant paroxysmal bursts of generalized spike wave discharges were prominent, however, with improving seizure control and increasing serial recordings showed multiple independent spike foci and regional expression of epileptiform activity distributed over bilateral central, temporal and parietal electrode chains, often with shifting asymmetry. In the instance of a single staring spell associated with behavioral arrest captured during a recording, the EEG showed focal spikes, with a posterior distribution and ictal rhythms that spread progressively from the occipital regions to become generalized with an abrupt onset and offset. All three siblings

showed a photoparoxysmal response on photic stimulation, which was self-limited in nature (Figs. S1–S4).

# Gene and mutation mapping

Although the family is unaware of any consanguinity, we modeled an autosomal recessive disease inheritance given the known founder effect within the Mennonite community. Genome-wide autozygosity mapping generated a high priority locus on chromosome 7p12.1-7q11.22, ~14.3 Mb in length with a significant location score of 492 (Fig. 1B). Next, we performed WES and employed a nonsynonymous rare variant filtering analysis (Fig. 1C). We identified a novel variant within the autozygous region: g.661041-76A>G, c.827A>G, p.Tyr276Cys in KCTD7 (NM\_153033. 4), the potassium channel tetramerization domain-containing seven gene, which is expressed predominantly in the brain, specifically in cortical neurons, in granular and pyramidal cell layers of the hippocampus, and in cerebellar Purkinje cells, and is involved in hyperpolarization of the cell membrane via interaction with a component of the ubiquitin ligase complex (Fig. 1D). 6-8 It is notable that 11 other pathogenic variants have been reported in KCTD7, all of which have been implicated in progressive myoclonus epilepsy (Fig. 1E, Table 1). 6,8–11 Recently, this variant was misreported as p.Thr276Cys in a consanguineous family; herein, we rectify the misannotation of the mutation in KCTD7 and the family kinship. 12

We performed subsequent variant validation analysis and observed *KCTD7* p.Tyr276Cys to cosegregate with disease status in the family (Fig. 1A). All three affected individuals are homozygous for the variant and unaffected siblings are either heterozygous or homozygous for the wild-type allele. As expected, both parents are heterozygous. Furthermore, *KCTD7* p.Tyr276Cys was consistently predicted to be damaging by multiple in silico analyses, suggesting that deviation from the wild-type amino acid residue may disrupt protein function (Fig. 1F). The NHLBI ESP Exome Variant Server, which is a publicly available repository of >6,500 individuals, reported the minor allele frequency of p.Tyr276Cys in *KCTD7* to be 0.008% in the general population, a very low carrier frequency, as expected, given the few reports of patients presenting with epilepsy with ataxia.

# Discussion

The epilepsy phenotype in the three siblings followed over 10 years shows a distinctive natural history. Features of the first phase include motor and speech delay prior to onset of seizures. In the second phase, initial complex febrile seizures evolve into multiple seizures types including generalized clonic seizures, atypical absences, and myoclonic head and shoulder drops. Developmental regression involving loss of language is accompanied by prominent ataxia, incoordination, and nonepileptic myoclonus. There appears to be a plateau in the third phase lasting several

|                                  |                    |                               | Table I. K                    | ey features                    | of all reporte                      | Key features of all reported patients with KCTD7 mutations | h KCTD7 mu                    | tations                       |                               |              |                            |
|----------------------------------|--------------------|-------------------------------|-------------------------------|--------------------------------|-------------------------------------|--|-------------------------------|-------------------------------|-------------------------------|--------------|----------------------------|
|                                  | Blumkin            | Kousi                         | Krabichler                    | Van Bogaert                    |                                     | Kousi  | Staropoli                     | Kousi                         | Kousi                         |              | Kousi                      |
| Study                            | et al.<br>(2012)'' | et al.<br>(2012) <sup>8</sup> | et al.<br>(2012) <sup>9</sup> | et al.<br>(2007) <sup>10</sup> | Kousi et al.<br>(2012) <sup>8</sup> | et al.<br>(2012) <sup>8</sup>                              | et al.<br>(2012) <sup>6</sup> | et al.<br>(2012) <sup>8</sup> | et al.<br>(2012) <sup>8</sup> | Current      | et al. (2012) <sup>8</sup> |
| No. of patients                  | _                  | -                             | -                             | 8                              | 2                                   | _  | 2                             | 2 (from two                   | _                             | · ĸ          | 2                          |
| carrying same<br>listed mutation |                    |                               |                               |                                |                                     |  |                               | separate<br>families)         |                               |              |                            |
| In study<br>Sex                  | Σ                  | Σ                             | Σ                             | F, F, F                        | π̈                                  | Σ  | π̈                            | Σ                             | Σ                             | F, F, F      | Σ                          |
| Age of onset                     | 01                 | 01                            | 01                            | 16-24                          | 12–24                               | 12–24  | 6-8                           | 6-12                          | 12–24                         | 15-24        | 12–24                      |
| (months)                         |                    |                               |                               |                                |                                     |  |                               |                               |                               |              |                            |
| Ethnicity                        | Unknown            | Turkish                       | Turkish                       | Moroccan                       | Pakistani                           | Turkish  | Mexican                       | Turkish                       | Turkish                       | Mennonite    | Turkish                    |
| KCTD7                            | I) p.Arg84Trp      | p.Arg94Trp                    | p.Arg94Trp                    | p.Arg99X                       | p.Leu108Met                         | I) p.Asp115Tyr   | p.Arg184Cys                   | p.lle199SerfsX74              | p.Asn273lle                   | p.Tyr276Cys  | p.Trp289X                  |
| mutation                         | 2) Del exons 3+4   |                               |                               |                                |                                     | 2) p.Asn273Ile   |                               |                               |                               |              |                            |
| Zygosity of                      | Compound           | Homozygous Homozygous         | Homozygous                    | Homozygous                     | Homozygous                          | Compound   | Homozygous                    | Homozygous                    | Homozygous                    | Homozygous   | Homozygous                 |
| patient(s)                       | heterozygous       |                               |                               |                                |                                     | heterozygous   |                               |                               |                               |              |                            |
| Consanguineous                   | Š                  | Š                             | Yes                           | Yes                            | Yes                                 | <sub>2</sub>   | °                             | First family: yes;            | <sub>8</sub>                  | <sub>2</sub> | Yes                        |
| marriage of                      |                    |                               |                               |                                |                                     |  |                               | second                        |                               |              |                            |
| parent                           |                    |                               |                               |                                |                                     |  |                               | family: no                    |                               |              |                            |
| Presenting                       | Myoclonic          | Myoclonic                     | Myoclonic                     | Myoclonic                      | Myoclonic                           | Myoclonic  | Myoclonic                     | Myoclonic                     | Myoclonic                     | Myoclonic    | Myoclonic,                 |
| symptoms                         | seizures, oral     | atonic                        | seizures,                     | seizures,                      | and atonic                          | seizures,  | seizures,                     | seizures,                     | seizures                      | seizures,    | generalized                |
|                                  | automatisms,       |                               | tonic                         | hypotonic                      | seizures                            | generalized  | spasticity                    | generalized                   |                               | tonic        | tonic-clonic               |
|                                  | severe             |                               | episodes,                     |                                |                                     | tonic-clonic   | and                           | tonic–clonic                  |                               | episodes,    | seizures                   |
|                                  | dysarthria,        |                               | hypotonia,                    |                                |                                     | seizures   | vision loss                   | seizures                      |                               | dysarthria   |                            |
|                                  | opsoclonus-like    |                               | dystonia,                     |                                |                                     |  |                               |                               |                               |              |                            |
|                                  | eye movements      |                               | dyskinesia                    |                                |                                     |  |                               |                               |                               |              |                            |
| Ataxia                           | Yes                | Š                             | <sup>o</sup> N                | Yes                            | Yes                                 | Yes  | S <sub>o</sub>                | Yes                           | Yes                           | Yes          | Yes                        |
| Cognitive                        | Impaired           | Impaired                      | Impaired                      | Impaired                       | Impaired                            | Impaired   | Impaired                      | Impaired                      | Impaired                      | Impaired     | Impaired                   |
| functions                        |                    |                               |                               |                                |                                     |  |                               |                               |                               |              |                            |

# S. M. K. Farhan et al.

years, wherein seizure control improves. Late deterioration was seen in the most severely affected child, involving loss of ambulation and incontinence. There is considerable variability in the severity of symptoms across the three siblings, with the youngest being most mildly affected and not yet having experienced significant deterioration in function.

The EEG features again suggest an evolution that mirrors the clinical neurologic progression, with abundant multifocal spikes as well as generalized epileptiform activity in the initial stages, followed in later years by a more regional expression of spike wave activity. Photic stimulation is associated with the development of photoparoxysmal responses that are self-limited and do not outlast the stimulus train. The seizures appear to respond particularly well to treatment with several agents alone or in combination, including valproic acid, lamotrigine, clonazepam, and levetiracetam. The latter has been particularly helpful in reducing myoclonic seizures and falls. The clinical presentation and progression share some features with other progressive myoclonus epilepsy syndromes such as neuronal ceroid lipofuscinoses.<sup>6</sup>

KCTD7 is a member of the KCTD gene family. 4 The family of proteins shares an N-terminal BTB/POZ domain that demonstrates sequence homology to the TI domain in voltage-gated potassium channels.<sup>6</sup> To date, there have been 11 KCTD7 mutations identified in 19 different patients presenting with some form of progressive myoclonus epilepsy (Table 1). These patients have similar clinical presentations including myoclonic seizures and cognitive impairment; however, only a subset of these patients have ataxia and/or dystonia, which may suggest that that disorder is more severe depending on the type of mutation and its genomic location (Table 1). Of interest, all 11 mutations identified are within the coding region of KCTD7, with 5 in its known functional domain, BTB/POZ; however, mutations within the BTB/ POZ domain do not necessarily result in a clinically different phenotype. Given the genetic heterogeneity of progressive myoclonus epilepsy, there are 11 commercially available gene tests that screen for mutations in KCTD7 among other genes, in many childhood-onset epilepsyassociated disorders, which act as rapid and economical diagnostic tools for the practicing clinician (Table S2).

In summary, we have identified a novel homozygous variant in *KCTD7*, which is predominantly expressed in the brain. Mutations in this gene have been implicated previously in epileptic phenotypes due to disturbances in potassium channel conductance; therefore, our results further support the role of KCTD7 in epileptic seizures.

# ACKNOWLEDGMENTS

We thank and acknowledge the consent and cooperation of the family members. We extend our gratitude to the FORGE Canada Consortium: Finding of Rare Disease Genes in Canada; Steering Committee: Kym Boycott (leader; University of Ottawa), Jan Friedman (co-lead; University of British Columbia), Jacques Michaud (co-lead; Université de Montréal), Francois Bernier (University of Calgary), Michael Brudno (University of Toronto), Bridget Fernandez (Memorial University), Bartha Knoppers (McGill University), Mark Samuels (Université de Montréal), and Steve Scherer (University) of Toronto). We would like to thank Janet Marcadier (Clinical Coordinator) and Chandree Beaulieu (Project Manager) for their contributions to the infrastructure of the FORGE Canada Consortium. This research was supported by the Canadian Institutes of Health Research (project grants MOP-13430, MOP-79523, CTP-79853 to R.A.H.), the Heart and Stroke Foundation of Ontario (project grants NA-6059, T-6018, PRG-4854 to R.A.H.), the Government of Canada through Genome Canada, the Canadian Institutes of Health Research, and the Ontario Genomics Institute (OGI-049).

# **DISCLOSURE**

The authors have no conflicts of interest to declare. We also confirm that we have read the Journal's position on issues involved in ethical publication and affirm that this report is consistent with those guidelines.

# REFERENCES

- 1. Fisher RS, van Emde Boas W, Blume W, et al. Epileptic seizures and epilepsy: definitions proposed by the International League Against Epilepsy (ILAE) and the International Bureau for Epilepsy (IBE). *Epilepsia* 2005;46:470–472.
- Tator C, Bray G, Morin D. The CBANCH report—the burden of neurological diseases, disorders, and injuries in Canada. *Can J Neurol* Sci 2007;34:268–269.
- Buono RJ. Genome wide association studies (GWAS) and common forms of human epilepsy. Epilepsy Behav 2013;28(Suppl. 1):S63–S65.
- Deng H, Xiu X, Song Z. The molecular biology of genetic-based epilepsies. Mol Neurobiol 2013;49:352–367.
- Boycott KM, Vanstone MR, Bulman DE, et al. Rare-disease genetics in the era of next-generation sequencing: discovery to translation. *Nat Rev Genet* 2013:14:681–691.
- Staropoli JF, Karaa A, Lim ET, et al. A homozygous mutation in KCTD7 links neuronal ceroid lipofuscinosis to the ubiquitinproteasome system. Am J Hum Genet 2012;91:202–208.
- Azizieh R, Orduz D, Van Bogaert P, et al. Progressive myoclonic epilepsy-associated gene KCTD7 is a regulator of potassium conductance in neurons. *Mol Neurobiol* 2011;44:111–121.
- Kousi M, Anttila V, Schulz A, et al. Novel mutations consolidate KCTD7 as a progressive myoclonus epilepsy gene. J Med Genet 2012;49:391–399
- Krabichler B, Rostasy K, Baumann M, et al. Novel mutation in potassium channel related gene KCTD7 and progressive myoclonic epilepsy. Ann Hum Genet 2012;76:326–331.
- Van Bogaert P, Azizieh R, Desir J, et al. Mutation of a potassium channel-related gene in progressive myoclonic epilepsy. *Ann Neurol* 2007:61:579–586.
- Blumkin L, Kivity S, Lev D, et al. A compound heterozygous missense mutation and a large deletion in the KCTD7 gene presenting as an opsoclonus-myoclonus ataxia-like syndrome. *J Neurol* 2012;259:2590–2598.
- Sawyer SL, Schwartzentruber J, Beaulieu CL, et al. Exome sequencing as a diagnostic tool for pediatric-onset ataxia. *Hum Mutat* 2013;35:45–49.

# SUPPORTING INFORMATION

Additional Supporting Information may be found in the online version of this article:

**Figure S1.** Patient 1. A snapshot of the EEG recording at age 11 years of age, abundant multifocal independent spikes, as well as synchronized, bihemispheric generalized

# KCTD7 Mutation in Epilepsy with Ataxia

spike waves superimposed on slow background rhythms with superimposed fast rhythms (beta frequencies) attributable to a benzodiazepine effect.

**Figure S2.** Patient 1. At 14 years of age, on a coronal montage, generalized 2–3 Hz multiphasic spike and wave discharges with a predominant distribution over midline parasagittal and bitemporal regions.

**Figure S3.** Patient 3. Excess fast background rhythms are seen, with focal repetitive spike and waves in the right hemi-

sphere, and wave maxima over C4, P4, and T4-T6 electrodes.

**Figure S4.** Patient 3. At 6 Hz flash frequency a generalized and self-limited photoparoxysmal response is seen

**Table S1.** Clinical description of patients with epilepsy with ataxia.

**Table S2**. Available gene tests for mutations in *KCTD7*. **Data S1.** Patients and methods.