

**CASE REPORT** 

# When three is not a magic number – a case of native triple-valve endocarditis caused by *Streptococcus agalactiae*

Darren Borg, Dillon Mintoff, Jeremy Fleri Soler, Tiziana Felice, Maryanne Caruana

We present a case of a 47-year-old female who presented with septic shock and a hyperosmolar hyperketotic state, accompanied by episodes of unresponsiveness. As part of the extensive investigations which took place, a transoesophageal echocardiogram (TOE) revealed infective endocarditis of the tricuspid, pulmonary and aortic valves. Blood cultures showed evidence of bacteraemia with Streptococcus agalactiae.

After an initial improvement on intravenous antibiotics, the patient's condition deteriorated following multiple septic emboli to the lungs from the pulmonary valve vegetation, leading to urgent referral for valve replacement. A mechanical aortic, tissue pulmonary and tricuspid valve replacements were performed in a tertiary centre in the United Kingdom. The postoperative course was complicated by recurrent infections of the sternotomy wound with eventual wound dehiscence and overwhelming sepsis.

Darren Borg\* MD (Melit.) MRCP (UK)

Department of Medicine

Mater Dei Hospital

Msida, Malta

darrenborg498@gmail.com

Dillon Mintoff MD (Melit.) MRCP (UK)

Department of Medicine

Mater Dei Hospital

Msida, Malta

Jeremy Fleri Soler MD (Melit.) MRCP (UK)

**Department of Cardiology** 

Mater Dei Hospital

Msida, Malta

Tiziana Felice MD(Melit.) MRCP(UK)

MSc(Melit.)

Department of Cardiology

Mater Dei Hospital

Msida, Malta

Maryanne Caruana M.D.(Melit.),

Ph.D.(Melit.), F.R.C.P.(Edin.), F.E.S.C..

Department of Cardiology

Mater Dei Hospital

Msida, Malta

\*Corresponding Author

The Editorial Board retains the copyright of all material published in the Malta Medical Journal. Any reprint in any form of any part will require permission from the Editorial Board. Material submitted to the Editorial Board will not be returned, unless specifically requested.

## **INTRODUCTION**

Infective endocarditis (IE) is a rare condition associated with a high mortality, with a global incidence of between 1.5 to 11.6 cases per 100,000 people.<sup>1</sup> Multiple valve involvement in IE is associated with higher risk of heart failure, perivalvular complications and need for surgical intervention.<sup>2</sup> Multiple risk factors are associated, however the most recognised include intravenous drug use (IVDU), valvular heart defects and valve prostheses.<sup>3</sup>

#### **CASE REPORT**

A 47-year-old female, who was known to suffer from Diabetes Mellitus, Type Ш obesity hypoventilation syndrome and poor dental hygiene, presented with haemodynamic originally compromise secondary to sepsis, as well as a hyperosmolar hyperketotic state. There was no history of valvular/structural heart disease or IVDU. The hyperosmolar hyperketotic state was controlled after optimisation of insulin treatment and the blood glucose was kept in tight control all throughout hospital stay.

The patient was noted to have episodes of unresponsiveness, leading to investigations to exclude a cardiogenic cause, including transthoracic echocardiogram which revealed multiple valvular vegetations. A subsequent TOE confirmed a large vegetation on the pulmonary valve (Figure 1) resulting in severe pulmonary regurgitation, infective involvement of the tricuspid valve with a torn chorda (Figure 2) resulting in a flail septal leaflet and severe tricuspid regurgitation, as well as infection of the aortic valve resulting in cusp retraction and severe eccentric aortic regurgitation. Blood cultures cultivated Streptococcus agalactiae, which was sensitive to Ceftriaxone and Vancomycin. Despite treatment, multiple episodes of septic embolization to the lungs occurred, causing a fluctuating clinical course.

Figure 1 TOE showing the pulmonary valve vegetation

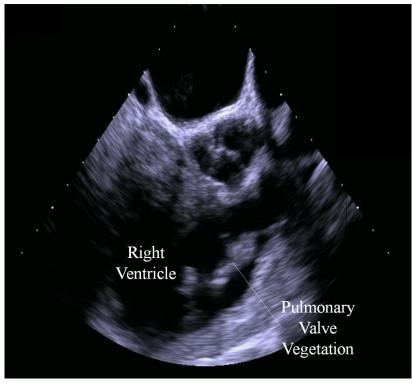

Figure 2 TOE showing torn tricuspid valve chorda tendinae

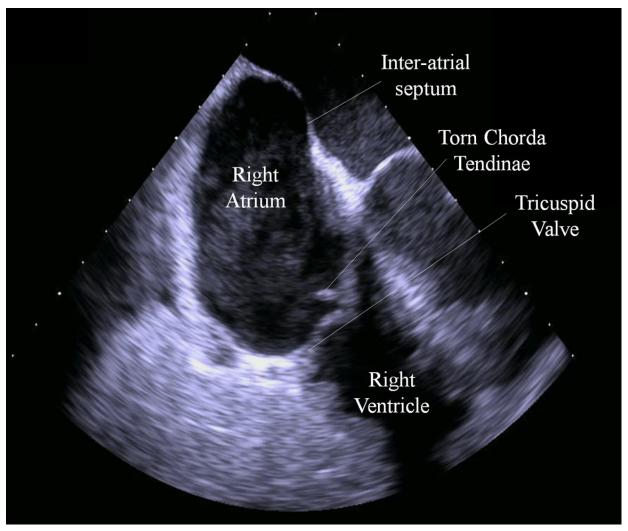

The patient was transferred to a tertiary centre in the United Kingdom for mechanical aortic, tissue pulmonary and tricuspid valve replacements. Intraoperatively, debridement of an area adjacent to the atrio-ventricular node took place. Implantation of a dual chamber pacemaker was performed in view of postoperative complete heart block.

After arrival back to Malta, following a short period of stability, recurrent infections of the sternotomy wound led to wound dehiscence, in turn leading to septic shock with disseminated intravascular coagulation and acute kidney injury which led to the patient's death.

## **DISCUSSION**

# **Incidence and Aetiology**

Multivalvular IE accounts for approximately 15% of all IE cases.<sup>4</sup> The majority (70%) of multivalvular IE patients require surgical intervention,<sup>5</sup> with the most common indications being heart failure, uncontrolled infection despite antibiotic treatment, large and mobile vegetations, abscess formation and embolisation events. The main risk factors for multivalvular IE are IVDU (or chronic intravenous access), previous history of IE, history of invasive procedures, endocardial devices (such as pacemakers), congenital heart disease or pre-

existing valvular disease;<sup>3</sup> none of which were present in our patient's history.

# Microbiology

Staphylococci spp., Streptococci spp., and Enterococci spp. are the causative agents in over 80% of all IE cases.3 In our patient's case, Streptococcus agalactiae was the culprit organism. S. agalactiae is a Gram-positive coccus (Group B Streptococcus) which commonly affects neonates, pregnant patients and those with immunosuppression (cancer, patients on active chemotherapy, cirrhosis and also those with diabetes mellitus). IE is however not a common presentation of infection by this organism. In *S. agalactiae*-associated IE, there is a significant mortality and morbidity from complications, as well as an increased risk of septic embolization,<sup>6</sup> as was demonstrated in our patient. *S. agalactiae* endocarditis is associated with a mortality rate as high as 56%.<sup>7</sup>

## **CONCLUSION**

As demonstrated by our case, multivalvular IE is associated with high morbidity and mortality, which tend to persist even after successful surgical valve replacement.

#### **REFERENCES**

- Abdulhak AAB, Baddour LM, Erwin PJ, et al. Global and regional burden of infective endocarditis, 1990-2010: a systematic review of the literature. Glob Heart 2014;9(1):131-43
- López J, Revilla A, Vilacosta I, et al. Multiple-valve infective endocarditis: clinical, microbiologic, echocardiographic, and prognostic profile. Medicine (Baltimore) 2011;90(4):231-36
- Murdoch DR, Corey GR, Hoen B, et al. Clinical Presentation, Etiology and Outcome of Infective Endocarditis in the 21st Century: The International Collaboration on Endocarditis-Prospective Cohort Study. Arch Intern Med 2009;169(5):463-73

- Selton-Suty C, Doco-Lecompte T, Bernard Y, et al. Clinical and microbiologic features of multivalvular endocarditis. Curr Infect Dis Rep 2010;12(4):237-43
- Sik Kim T, Na CY, Sae Oh S, et al. Single and Multiple Valve Surgery in Native Valve Infective Endocarditis. Korean J Thorac Cardiovasc Surg 2013;46(4):256-64
- Sambola A., Miro JM, Tornos MP, et al. Streptococcus agalactiae Infective Endocarditis: Analysis of 30 Cases and Review of the Literature, 1962–1998. Clinical Infectious Diseases 2002;34(12):1576–84
- Ya'goub L, Rehan L, Parikh S, Enriquez J. Streptococcus Agalactiae Infective Endocarditis in a Healthy Middleaged Man: Uncommon but Life-threatening. Cureus 2018;10(5):e2632