Childhood haemorrhagic stroke: a 7-year singlecentre experience

Lucia Gerstl,¹ Katharina Badura,¹ Florian Heinen,¹ Raphael Weinberger,² Aurelia Peraud,³ Franziska Dorn,⁴ Michaela V Bonfert,¹ Steffen Berweck,^{1,5} Finbar J O'Callaghan⁶

► Additional material is published online only. To view please visit the journal online (http://dx.doi.org/10.1136/ archdischild-2018-316749).

¹Department of Paediatric Neurology and Developmental Medicine, LMU Munich, University Hospital, Dr. von Hauner Children's Hospital, Munich, Germany ²Division of Epidemiology, LMU Munich, Institute of Social Paediatrics and Adolescent Medicine, Munich, Germany ³Department of Paediatric Neurosurgery, University Hospital Ulm, Ulm, Germany ⁴Department of Neuroradiology, LMU Munich, University Hospital, Munich, Germany ⁵Department of Neuropaediatrics and Neurorehabilitation, Schön Klinik Vogtareuth, Vogtareuth, Germany ⁶University College London,

Institute of Child Health, Clinical Neuroscience Section, London, UK

Correspondence to

Professor Finbar J O'Callaghan, University College London, Institute of Child Health, Clinical Neuroscience Section, London WC1N 1EH, UK; f.o'callaghan@ucl.ac.uk

Received 21 December 2018 Revised 29 April 2019 Accepted 20 May 2019 Published Online First 20 June 2019

Check for updates

© Author(s) (or their employer(s)) 2019. No commercial re-use. See rights and permissions. Published by BMJ.

To cite: Gerstl L, Badura K, Heinen F, *et al. Arch Dis Child* 2019;**104**:1198–1202.

ABSTRACT Background In recent years, there has been increasing research interest in improving diagnostic and management protocols in childhood arterial ischaemic stroke (AIS). However, childhood stroke comprises, in approximately equal parts, both arterial ischaemic and haemorrhagic stroke (HS).

Objective The aim of this study was to focus on the aetiology, clinical presentation, treatment and short-term outcome of children with spontaneous intracranial bleeding in a university hospital and elucidate differences to childhood AIS.

Design We performed a retrospective analysis of electronic medical records of children (28 days–18 years) diagnosed with HS between 2010 and 2016. **Results** We included 25 children (male child, n=11) with a median age of 8 years 1 month. The most common clinical presentations were vomiting (48%), headache (40%) and altered level of consciousness (32%). In more than half of the patients, HS was caused by vascular malformations. Other risk factors were brain tumour, coagulopathy and miscellaneous severe underlying diseases. Aetiology remained unclear in one child. Therapy was neurosurgical in most children (68%). Two patients died, 5 patients needed further (rehabilitation) treatment and 18 children could be discharged home.

Conclusions HS differs from AIS in aetiology (vascular malformations as number one risk factor), number of risk factors ('mono-risk' disease), clinical presentation (vomiting, headache and altered level of consciousness) and (emergency) therapy.

INTRODUCTION

Childhood stroke occurs with an incidence of 1,3-8/100 000 children/year, approximately as often as brain tumours, and is among the top 10 of mortality in children.¹⁻⁴ Primary strokes may be either arterial ischaemic strokes (AIS) that are caused by a blocked arterial supply or venous (=cerebralvenous sinus thrombosis) or haemorrhagic, when they are defined as non-traumatic spontaneous intracranial bleeding. There has been increasing research activity in the field of childhood AIS in recent years. Understanding the underlying pathological mechanisms (eg, focal cerebral arteriopathy), acute treatment options (eg, intravenous thrombolysis and mechanical thrombectomy) and reducing the time gap between clinical onset and diagnosis by using appropriate imaging modalities are examples of ongoing research.⁵⁻¹¹ There

What is already known on this topic?

- Haemorrhagic stroke (HS) in children is rare, but constitutes approximately 40% of all childhood strokes and may lead to significant morbidity and mortality.
- Vascular malformations are the most common underlying risk factors for spontaneous intracranial bleeding in childhood.
- (Interventional) neuroradiology and neurosurgery play a crucial role in the neurovascular treatment team.

What this study adds?

- Symptoms vary by age (headache in children and seizures and non-specific symptoms in infants)
- Compared with arterial ischaemic stroke, HS is a mono-risk disease.
- Paediatricians are the first medical contact person for children with headache, vomiting and altered level of conciousness—the most presenting symptoms of HS.
- The development of paediatric stroke recognition tools should provide information about both ischaemic and HS.
- Intracranial bleeding due to a vascular malformation is rare in infants and young children and requires thorough diagnostic workup with a paediatric expertise.

has been less research interest in and awareness of haemorrhagic stroke (HS), although it accounts for almost half of all childhood strokes.

Therefore, we aimed to describe a paediatric cohort with HS with respect to clinical presentation, aetiology and short-term outcome and point out the differences to childhood AIS. These data could support paediatricians in their clinical assessment and diagnostic investigation of children presenting with possible HS.

METHOD

We performed a retrospective review of electronic medical records of children with HS in a tertiary university children's hospital in Munich, Germany between January 2010 and December 2016. This university children's hospital provides, together with another university hospital and two other children's hospitals, acute medical advice for 231.510



	Arch Dis Child: first published as 10.1136/archdischild-2018-3
Muenchen. Protected by copyright.	 Downloaded from http://adc.bmj.
	com/ on October 5, 2022 at Universitaetsbibliothek der LMU

Table 1 ICD-10 codes for case identification		
ICD-10 code		
161.X (161.0-161.9)	Intracerebral haemorrhage	
160.X (160.0-160.9)	Subarachnoid haemorrhage	
162.9	Intracranial haemorrhage (non-traumatic), unspecified	
164	Stroke, not specified as haemorrhage or infarction	
167.5	Moyamoya disease	
167.1	Cerebral aneurysm, non-ruptured	
Q28.2	Arteriovenous malformation of cerebral vessels	
Q28.3	Other malformations of cerebral vessels	
D18.0	Haemangioma, intracranial	
D43.X+R58	Neoplasm of uncertain or unknown behaviour of brain and central nervous system+haemorrhage, not elsewhere classified	
C71.X+R58	Malignant neoplasm of brain+haemorrhage, not elsewhere classified	
ICD 10. Internetional Classification of Diseases Tanth Devision		

ICD-10, International Classification of Diseases, Tenth Revision.

children from 0 to 18 years (overall population of Munich in 2017: 1.456.039).¹²

Inclusion criterion was the diagnosis of an HS defined as spontaneous, non-traumatic intracranial bleeding (intraparenchymal, ventricular or subarachnoid) in children and adolescents (\geq 28 days of life \leq 18 years). As it remains unclear whether children who bleed in a brain tumour are subsumed under the term 'haemorrhagic stroke', we decided only to include those patients with a brain tumour, who bled into the brain parenchyma, ventricles or subarachnoid space. Exclusion criteria were perinatal/ neonatal haemorrhage (<28 days of life), primary subdural or epidural bleeding, traumatic intracranial bleeding, haemorrhagic transformation of AIS or secondary HS due to venous infarction.

Patients eligible for inclusion were identified via ICD-10 codes (International Classification of Diseases, Tenth Revision) given by the treating paediatrician. In order to ensure a complete data collection as possible, we used a broad spectrum of ICD-10 codes (see table 1).

In total, 290 children were identified applying the abovementioned ICD-10 criteria and their electronic medical records were further reviewed to see whether they met the inclusion– exclusion criteria as shown in figure 1.

Collected information included demographic data, clinical presentation, aetiology, imaging modality, acute treatment and short-term outcome with respect to discharge from hospital.

RESULTS

Patients

The study group consisted of 25 patients. Sex ratio was m:f=0.8:1. Median age at the time of bleeding was 8 years 1 month (range 1 month-16 years 9 months).

Clinical presentation

The presenting features of the children are presented in tables 2 and 3.

Most children presented with vomiting (48%), headache (40%) and altered level of consciousness (32%), followed by seizures (28%), brainstem symptoms (16%) and acute hemiparesis (12%). One child, receiving extracorporeal membrane oxygenation on the intensive care unit, showed signs of increased intracranial pressure. All three infants (ie, <1 year of age) with

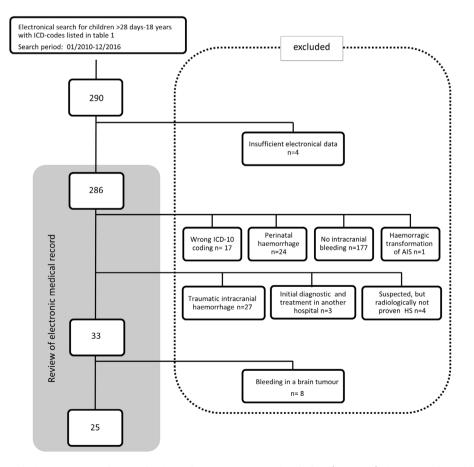

Figure 1 Overview of inclusion-exclusion process. HS, haemorrhagic stroke; ICD-10, International Classification of Disease, Tenth Revision.

Table 2 Basic demographic and clinical data (n=25) children with HS			
Variable	n (%)		
Sex (male)	11 (44)		
Age (years)			
<1	3 (12)		
1–5 6–18	4 (16)		
First event	18 (72) 23 (92)		
Symptoms	25 (52)		
Vomiting	12 (48)		
Headache	10 (40)		
Altered level of conciousness	8 (32)		
Brainstem symptoms	4 (16)		
Seizure	7 (28)		
Hemiparesis Ataxia	3 (12) 2 (8)		
Facial palsy	1 (4)		
Other cranial nerve symptoms	2 (8)		
Speech deficit	1 (4)		
Irritability	1 (4)		
Fever	1 (4)		
Signs of increased intracranial pressure No symptoms, incidental finding	1 (4) 3 (12)		
First Imaging			
cCT/cCTA	16 (64)		
cMRI/cMRA	7 (28)		
Cranial ultrasound	1 (4)		
Unknown	1 (4)		
Aetiology	C (2.4)		
AVM Cavernoma	6 (24) 7 (28)		
Brain tumour	5 (20)		
Others (coagulopathy, infection, medication and	7 (28)		
malignancy)			
Treatment			
Conservative	7 (28)		
Endovascular	1 (4)		
Neurosurgery Discharge	17 (68)		
Further rehabilitation/treatment in a hospital	5 (20)		
Home	18 (72)		
Died	2 (8)		

AVM, arteriovenous malformations; cCT/cCTA, coronary CT/coronary CT angiography; HS, haemorrhagic stroke; MRA, magnetic resonance angiography.

intracranial bleeding presented with vomiting. One infant also had seizures.

Three children suffered a 'silent' stroke, meaning that the haemorrhage was an incidental finding in otherwise indicated neuroimaging. The reasons for neuroimaging were: (i) routine MRI screening in a child with known multiple cavernoma; (ii) MRI in a child with a suspected transient ischaemic attack (clinical symptoms were not explained by the diagnosed cavernoma: localisation of the cavernoma: right frontal lobe; clinical symptoms: speech disturbance and right-sided hemiparesis) and (iii) a CT scan in a child to exclude cerebral oedema after cardiopulmonary resuscitation.

Aetiology

Vascular malformations were the most common underlying aetiology (n=13), but did not occur as haemorrhage in children in the first year of life. We identified six children with haemorrhage due to arteriovenous malformations (AVM) and seven children with cavernoma, but no patient with bleeding from an

Table 3 Vascular diseases (n=13) children with vascular diseases				
	n (%)			
	AVN (N=6)	Cavernoma (N=7)		
Sex (male)	1 (17)	4 (57)		
Age (years)				
<1 1–5 6–18	 2 (33) 4 (67)	– 1 (14) 6 (86%)		
Symptoms				
Headache Seizure Altered level of conciousness Hemiparesis Facial palsy Other cranial nerve symptoms Brainstem symptoms Vomiting Speech deficit No symptoms, incidental finding	3 (50) 2 (40) 3 (50) 2 (40) 1 (17) 2 (40) 1 (17) 4 (67) 1 (17)	2 (29) 4 (57) - - - - 2 (29) 2 (29)		
First imaging				
cCT/cCTA cMRI/cMRA Unknown	4 (67) 2 (33) -	1 (14) 5 (71) 1 (14)		
Conventional angiography	4 (67)	1 (14)		
Emergency Treatment	2 (22)			
Neurosurgery/craniectomy Treatment	2 (33)	-		
Neurosurgery Endovascular Conservative	5 (83) 1 (17) -	5 (71) 2 (29)		
Familial	-	2 (29)		
Discharge				
Further rehabilitation/ treatment in a hospital Discharged home	1 (17%) 5 (83)	– 7 (100)		
AVM, arteriovenous malformations: cCT/cCTA, coronary CT/coronary CT				

AVM, arteriovenous malformations; cCT/cCTA, coronary CT/coronary CT angiography; MRA, magnetic resonance angiography.

intracranial aneurysm. Further characteristics of these patients with vascular malformation are provided in table 3.

Patients with a brain tumour who bled into parenchyma or ventricles represent the second largest group (n=5). Brain tumours were histopathologically classified as glioblastoma, medulloblastoma, diffuse astrocytoma (WHO II), primitive neuroectodermal tumour (PNET) and atypical teratoid/rhabdoid tumour (ATRT).

There were two patients with an underlying coagulopathy: one had idiopathic thrombocytopenic purpura (thrombocyte count $3000/\mu$ L) and the other had vitamin K deficiency due to infantile obstructive cholangiopathy. Both patients with coagulopathy were younger than 1 year.

Other aetiologies included severe acute infection (herpes simplex virus (HSV) encephalitis; n=1), chronic lung disease of unknown aetiology with multiorgan failure in the course of a septic shock (n=1) and haemato-oncological diseases (n=2; hepatocellular carcinoma with brain metastases (n=1), acute myeloid leukaemia and pulmonary invasive aspergillosis with need of cardiopulmonary resuscitation (n=1)). In one child, the underlying aetiology for the spontaneous ventricular bleeding remained unclear besides extensive diagnostic workup including CT, CT angiography, magnetic resonance angiography (MRA), conventional cerebral angiography (CCA) and laboratory testing for coagulation problems and vasculitis.

With respect to the number of risk factors: 20 patients had a single risk factor, 4 patients had presumed multiple risk factors

secondary to severe underlying disease, and 1 child had no known risk factor.

Treatment

Treatment decision was based on the initial presentation of the child and underlying aetiology. Seventeen patients underwent neurosurgical intervention, 1 patient endovascular (embolisation of an AVM) and 7 children conservative treatment.

Short-term outcome

In our cohort, two patients died. Both patients suffered from a severe underlying disease (severe chronic lung disease and infantile obstructive cholangiopathy) with intracranial bleeding as a result of an extremely complicated course of the primary disease. Most patients could be discharged home (n=18). Five children had further in-hospital treatments or were transferred to a rehabilitation clinic.

Neurological examination at the time of discharge was normal in 13 children. Neurological deficits in the other patients were hemiparesis \pm facial palsy (n=8), ataxia (n=1), speech disturbance (n=1) and impaired short-term memory (n=1). One patient had multiple severe neurological sequelae after a brainstem bleeding. One small infant showed no neurological deficit but had a poor prognosis due to a malignant brain tumour (ATRT) without response to chemotherapy. Our collected data do not provide any information about the long-term outcome.

DISCUSSION

Treatment of children with HS is not only the preserve of neurosurgeons and interventional neuroradiologists and should involve paediatricians/paediatric neurologists. It is the paediatrician's responsibility as the first medical contact to know when to think about HS and what to do as the first diagnostic steps in uncovering the most likely underlying aetiologies.

In our cohort, most children presented with vomiting, headache and an altered level of consciousness. This result is similar to literature where the headache is one of the main presenting symptoms.^{13–23} Headache is very frequently reported in children and adolescents in the general population and is one of the most common reasons for patients seeking medical advice from paediatricians. Sometimes it may be difficult to decide which child with a headache needs more extensive investigations because they may have intracranial bleeding. However, as de Ribaupierre *et al* suggest, every headache that is described as 'worst' and/or has a 'sudden' onset as well as every headache with concomitant focal neurological deficits should immediately lead to further investigations.¹⁷

In younger children in whom headache may/could not be the leading (communicated) symptom, the clinical presentation of HS may be more non-specific. Presenting symptoms may include vomiting, irritability, reduced level of consciousness or seizures. It also follows that well-known stroke recognition tools like the FAST test, featuring the leading symptoms in AIS (facial palsy, hemiparesis and speech disturbance), are not applicable in children with HS. To increase awareness for both ischaemic and HS, the paediatric stroke working group of the Ludwig-Maximilians-University Munich developed a pocket card for paediatricians called MERCS (Munich early recognition of childhood stroke) highlighting leading symptoms for both stroke types on the front and back of the pocket card (see the online supplemental material).

In our cohort, a cranial CT as first imaging was performed in 64% of the children. CT remains the imaging modality of the first choice in a clinically unstable child with a reduced level

of consciousness. CT is widely available, quick and usually does not require anaesthesia in children. It provides information about the type of bleeding (intraparenchymal vs ventricular vs subarachnoid), the size of the haemorrhage and the presence of mass effect and sometimes reveals information about aetiology-all of which is essential information to guide emergency neurosurgical treatment. Outside the emergency situation, an MRI/MRA is required as part of the diagnostic workup to identify or exclude a vascular malformation as an underlying cause and-with respect to the known insufficient diagnostic yield of non-invasive imaging-in some cases (especially in patients with unknown aetiology) a CCA is necessary.²⁴ But even a complete imaging and laboratory diagnostic workup may fail to detect the underlying reason for the bleeding (in our cohort n=1). One reason could be that the vascular anomaly is obliterated by the haemorrhage and therefore 'invisible' in post hoc investigations. Diagnostic workup may also remain incomplete in patients with an unfavourable outcome.

With respect to the underlying risk factors, our study concurs with the published literature: vascular diseases are the predominant risk factor for intracranial bleeding in a paediatric population (52% in our study vs 7%–91% in the literature).^{13–23} In our cohort, vascular malformation was more common in elder children and was not present in the first year of life. This is relevant information with reference to the required diagnostic workup, as investigation for coagulation problems, infections and malignancies (including brain tumours) then become more important in the younger age group. Aneurysms, as one of the three main vascular risk factors besides AVM and cavernoma, were not described in our cohort, probably due to the small cohort size. In some children, intracranial haemorrhage is described as the initial symptom of a brain tumour.^{18 20} The definition of HS related to a brain tumour is imprecise and not consistent. We decided to exclude patients who bled into a brain tumour (n=8) and only described patients with a brain tumour who bled into the brain parenchyma, the ventricles or subarachnoid space (n=5). One study with high percentages of children with a brain tumour as an underlying aetiology included patients who had bled into a brain tumour.¹⁸ One other study did not provide clear information about whether haemorrhage was into or outside the brain tumour, merely describing it as being associated with a brain tumour.²⁰ Nevertheless, the proportion of children with a brain tumour as an underlying disease (20%) in our cohort remains high compared with other studies (up to 15%). As our university hospital is a centre for paediatric oncology and haematology, this may be the reason for the higher percentages compared with non-specialised clinics. With respect to the number of risk factors, HS differs from AIS: while childhood AIS is known to be a 'multiple risk' disease and requires extensive diagnostic workup, most children with HS show a single risk factor with exception of children with severe underlying multiorgan diseases and complex medical treatment prior the intracranial haemorrhage. Apart from that, the percentage of the so-called cryptogenic strokes seems lower in HS compared with AIS.

An intracranial haemorrhage is a possible but rare complication in patients with HSV encephalitis.²⁵ Hypotheses regarding the underlying pathological mechanisms include the presence of a small vessel vasculitis, raised intracranial pressure or damaged brain tissue being more vulnerable to bleeding or a combination of both altered parenchyma and vessels. It is important to know, that the bleeding may occur even in children treated with antiviral agents and the treating paediatrician should have a bleeding complication in mind in every child who has a secondary neurological deterioration. The patient in our cohort with HSV was a 15-year-old boy with an acute clinical deterioration (worst headache, nausea and sinus bradycardia) and large haemorrhage in the temporal lobe on day 4 after admission and the initiation of antiviral treatment with acyclovir.

This was not an epidemiological study and therefore the patient population studied will have been subject to selection biases that influenced their referral to our hospital. For example, Ludwig-Maximilians-University Hospital is a paediatric onclogy centre and the relatively high incidence of malignancy as an underlying cause of HS probably reflects this selection bias. Other selection biases, like the referral of adolescents to adult stroke units or neurosurgery departments, may be applied, but we believe that the range of underlying aetiologies that we found reflect the true range even if the proportions may have been different in a population-based study.

Our retrospective study only provides data about the shortterm outcome. At the end of the acute care phase, 52% of the patients had no neurological deficit and 72% could be discharged home. But without using a standardised neurological examination instrument like the Pediatric Stroke Outcome Measure and because of missing short-term or long-term follow-up data, these results are barely comparable to other studies. Beslow et al found an abnormal neurological examination after a median follow-up time of 3.5 months in 71% of children after HS.¹⁵ Recently, a rehabilitation centre-based retrospective study focused on the long-term outcome of 128 children after childhood AIS and HS. In general, they saw better motor neurological, functional and academic outcomes after HS (vs AIS) at time of discharge from the rehabilitation department.²⁶ However, at time of discharge (median time since the stroke of 4.7 months), 59.3% of children with HS showed some degree of motor deficit and 35.8% required special education after a median follow-up period of 43 months. Further prospective studies or registrybased data are required to capture all children with childhood HS in order to describe accurately long-term outcomes and how these outcomes are influenced by underlying aetiology, acute treatment and rehabilitative treatment after discharge from the acute hospital setting.

CONCLUSION

HS constitutes approximately 40% of all childhood strokes and may lead to significant morbidity and mortality. The knowledge of the leading clinical symptoms, aetiology and necessary diagnostic steps are essential for quick emergency management and professional discussion in a multidisciplinary neurovascular team. As HS differs from AIS in most aspects, the training of caregivers should not be limited to the recognition of AIS and the development of paediatric stroke recognition tools should include basic information about the clinical presentation of children with intracranial bleeding. With respect to further research, a first important step for comparable cohort studies should be a clear definition of HS in the paediatric population and consistent use of ICD-10 coding.

Contributors LG and FJO: conceptualised and designed the study. FJO: supervised all aspects of the work. LG, KB and FJO: analysis and interpretation of the data. RW: performed statistical analysis. LG: drafted the initial manuscript. FH, AP, FD, MB and SB: interpretation of the data and reviewed and revised the manuscript. All authors approved the final manuscript as submitted.

Funding The authors have not declared a specific grant for this research from any funding agency in the public, commercial or not-for-profit sectors.

Competing interests None declared.

Patient consent for publication Not required.

Ethics approval The study was approved by the ethics committee and data protection commissioner of the Medical Faculty of the Ludwig-Maximilians-University Munich, Nr 756 – 16 (06-12-16).

Provenance and peer review Not commissioned; externally peer reviewed.

REFERENCES

- Fullerton HJ, Wu YW, Zhao S, et al. Risk of stroke in children: ethnic and gender disparities. *Neurology* 2003;61:189–94.
- 2 Giroud M, Lemesle M, Gouyon JB, et al. Cerebrovascular disease in children under 16 years of age in the city of Dijon, France: a study of incidence and clinical features from 1985 to 1993. J Clin Epidemiol 1995;48:1343–8.
- 3 Lynch JK, Hirtz DG, DeVeber G, et al. Report of the National Institute of Neurological Disorders and Stroke workshop on perinatal and childhood stroke. *Pediatrics* 2002;109:116–23.
- 4 Mallick AA, Ganesan V, Kirkham FJ, et al. Childhood arterial ischaemic stroke incidence, presenting features, and risk factors: a prospective population-based study. Lancet Neurol 2014;13:35–43.
- 5 Fullerton HJ, Hills NK, Elkind MS, et al. Infection, vaccination, and childhood arterial ischemic stroke: Results of the VIPS study. *Neurology* 2015;85:1459–66.
- 6 Gerstl L, Olivieri M, Heinen F, et al. Successful mechanical thrombectomy in a threeyear-old boy with cardioembolic occlusion of both the basilar artery and the left middle cerebral artery. Eur J Paediatr Neurol 2016;20:962–5.
- 7 Kirton A, deVeber G. Paediatric stroke: pressing issues and promising directions. *Lancet Neurol* 2015;14:92–102.
- 8 Mallick AA, Ganesan V, Kirkham FJ, et al. Diagnostic delays in paediatric stroke. J Neurol Neurosurg Psychiatry 2015;86:917–21.
- 9 Rafay MF, Pontigon AM, Chiang J, et al. Delay to diagnosis in acute pediatric arterial ischemic stroke. Stroke 2009;40:58–64.
- 10 Rivkin MJ, deVeber G, Ichord RN, *et al.* Thrombolysis in pediatric stroke study. *Stroke* 2015;46:880–5.
- 11 Steinlin M, Mackay MT. Emergency management of ischemic stroke in children. Curr Treat Options Neurol 2015;17:349.
- 12 Bayerisches Landesamt für Statistik. 2017 https://wwwstatistikbayernde/statistik/ gebiet_bevoelkerung/bevoelkerungsstand/indexhtml - link_2.
- 13 Abbas Q, Merchant QU, Nasir B, *et al.* Spectrum of Intracerebral Hemorrhage in Children: A Report from PICU of a Resource Limited Country. *Crit Care Res Pract* 2016;2016:1–4.
- 14 Aydinli N, Tatli B, Calişkan M, et al. Stroke in childhood: experience in Istanbul, Turkey. J Trop Pediatr 2006;52:158–62.
- Beslow LA, Licht DJ, Smith SE, *et al*. Predictors of outcome in childhood intracerebral hemorrhage: a prospective consecutive cohort study. *Stroke* 2010;41:313–8.
- 16 Blom I, De Schryver EL, Kappelle LJ, et al. Prognosis of haemorrhagic stroke in childhood: a long-term follow-up study. Dev Med Child Neurol 2003;45:233–9.
- 17 de Ribaupierre S, Rilliet B, Cotting J, et al. A 10-year experience in paediatric spontaneous cerebral hemorrhage: which children with headache need more than a clinical examination? *Swiss Med Wkly* 2008;138:59–69.
- 18 Lanthier S, Carmant L, David M, et al. Stroke in children: the coexistence of multiple risk factors predicts poor outcome. *Neurology* 2000;54:371–8.
- 19 Laugesaar R, Kolk A, Uustalu U, et al. Epidemiology of childhood stroke in Estonia. Pediatr Neurol 2010;42:93–100.
- 20 Lo WD, Lee J, Rusin J, et al. Intracranial hemorrhage in children: an evolving spectrum. Arch Neurol 2008;65:1629–33.
- 21 Meyer-Heim AD, Boltshauser E. Spontaneous intracranial haemorrhage in children: aetiology, presentation and outcome. *Brain Dev* 2003;25:416–21.
- 22 Paonessa A, Limbucci N, Tozzi E, et al. Radiological strategy in acute stroke in children. Eur J Radiol 2010;74:77–85.
- 23 Yock-Corrales A, Varela-Bulgarelli F, Barboza C, et al. Presentation of Acute Childhood Stroke in a Tertiary Pediatric Emergency Department. *Pediatr Emerg Care* 2016:1.
- 24 Liu AC, Segaren N, Cox TS, et al. Is there a role for magnetic resonance imaging in the evaluation of non-traumatic intraparenchymal haemorrhage in children? *Pediatr Radiol* 2006;36:940–6.
- 25 ElShimy G, Mariyam Joy C, Berlin F, *et al*. Intracranial Hemorrhage Complicating Herpes Simplex Encephalitis on Antiviral Therapy: A Case Report and Review of the Literature. *Case Rep Infect Dis* 2017;2017:1–5.
- 26 Yvon E, Lamotte D, Tiberghien A, et al. Long-term motor, functional, and academic outcome following childhood ischemic and hemorrhagic stroke: A large rehabilitation center-based retrospective study. *Dev Neurorehabil* 2018;21:83–90.