

Wheeze in the time of COVID: Overcoming obstacles to an unusual diagnosis.

Mhairi Barclay¹, Silviu I Buderu², Andrew Bush^{3,4}, Mat Daniel⁵, Simon Jordan², Alexandra Rice⁶, Nigel Ruggins⁷, Thomas Semple^{8,9}, Alan R Smyth¹⁰.

¹ Nottingham University Hospitals NHS Trust, Nottingham Children's Hospital, Nottingham, UK.

² Royal Brompton and Harefield NHS Foundation Trust, Thoracic Surgery, London, UK.

³ Imperial College London, Centre for Paediatrics and Child health and National Heart and lung institute, London, UK.

⁴ Royal Brompton and Harefield NHS Foundation Trust, Paediatric Respiratory Medicine, London, UK.

⁵ Nottingham University Hospitals NHS Trust, Ear, Nose and Throat surgery, Nottingham, UK.

⁶ Royal Brompton and Harefield NHS Foundation Trust, Department of Histopathology, London, UK.

⁷ Royal Derby Hospital, Derbyshire Children's Hospital, Derby, UK.

⁸ Royal Brompton and Harefield NHS Foundation Trust, Department of Radiology, London, UK.

⁹ Imperial College London, Centre for Paediatrics and Child Health, London, UK.

¹⁰ Lifespan & Population Health, School of Medicine, University of Nottingham and NIHR Biomedical Research Centre, Nottingham, UK.

Corresponding Author:

Mhairi Barclay

Nottingham Children's Hospital, Queen's Medical Centre, Nottingham University Hospitals NHS Trust, Derby Road, Nottingham, UK, NG7 2UH.

mhairi.barclay@nhs.net

Key words: Paediatric Lung disease, Rare lung diseases, Bronchoscopy, Thoracic surgery, Histology/Cytology

Word Count: 1837, excluding in text citations

Abstract

This case is an example of a rare cause of a common clinical presentation (persistent lobar collapse with wheeze). We describe patient management from primary care through to a national thoracic referral centre. We highlight the importance of objective testing to support an asthma diagnosis and the need to consider alternative or additional diagnoses if a patient does not respond to treatment or the clinical course is unexpected. We highlight the importance of follow-up xray to review persistence or resolution of atelectasis, which was significantly delayed in this case due to COVID-19 restrictions. Though rare, an endobronchial tumour should be considered if atelectasis persists and when planning endoscopy for a presumed foreign body, especially if the clinical history and patient factors make a foreign body less likely. Greater awareness of this as a differential may expedite diagnoses for patients in future. We show how virtual, multi-centre, multi-disciplinary meetings can aid rapid diagnosis, surgical planning and coordination of follow-up across centres.

MB, Paediatric Specialist Trainee

A previously well 11 year old girl presented to primary care, with abrupt onset of shortness of breath and wheeze. She had a history of infantile eczema and her mother had childhood asthma and hay fever. In primary care, she was diagnosed with asthma and prescribed salbutamol, beclomethasone and montelukast, with little improvement. Nine months later, she was admitted via the emergency department of a district general hospital with an exacerbation of symptoms. She was systemically well with no fever or oxygen requirement but a persistent cough. She was noted to have bilateral polyphonic wheeze, reduced air entry and crackles at the right base with dull percussion notes. Her chest radiograph (Figure 1a) showed dense right middle and lower lobe collapse. She received salbutamol and a short course of oral clarithromycin and prednisolone.

After two weeks, her symptoms had not resolved with reported daily wheeze. No wheeze was heard on auscultation but she coughed throughout the consultation and was switched to inhaled fluticasone. A month later, despite symptomatic improvement, crackles and reduced air entry were still heard at the right base. Repeat chest radiograph showed persistent right middle and lower lobe collapse, therefore a 2 week course of co-amoxiclav was prescribed. Her subsequent planned follow-up and her

repeat chest radiograph (paramount to review persistence or resolution of atelectasis) was cancelled due to the COVID-19 pandemic. Seven months later, a recurrence of shortness of breath on exertion and wheeze, associated with fever and haemoptysis prompted review. These worsening symptoms, combined with an absence of radiological improvement, led to a tertiary respiratory referral.

ARS, Consultant Respiratory Paediatrician & MD, Consultant Paediatric Otorhinolaryngologist

Initial results showed a microcytic, hypochromic anaemia with raised white cells. Immune workup showed suboptimal *Haemophilus influenzae* type B antibodies but was otherwise normal. Examination revealed no wheeze or crackles but bronchial breathing at the right base. Given the persistent atelectasis, it was important to exclude an inhaled foreign body, although the team acknowledged this would be less likely in a neurologically intact older child with no history of choking. Foreign body aspiration can however mimic other illnesses such as asthma or pneumonia and diagnosis can be delayed.

Rigid bronchoscopy is traditionally the preferred intervention for suspected foreign body aspiration with high reported success rates (1). Flexible bronchoscopy has been suggested, as first line, if the evidence of foreign body aspiration is less convincing (2), however success rates for foreign body removal with flexible bronchoscopy are variable (1). A secure airway, with a laryngeal mask or endotracheal tube, is strongly recommended and rigid bronchoscopy should be available immediately in the event of difficult extraction or complications (1).

We proceeded with joint rigid and flexible bronchoscopy by the Ear, Nose and Throat and Respiratory Teams. This revealed a mass in the bronchus intermedius, close to the right main bronchus (Figure 1b), thought to be granulation tissue obscuring a foreign body. Attempts to remove the obstruction with biopsy forceps failed and so this initial endoscopy was abandoned, with a plan to repeat the procedure after systemic antibiotics and corticosteroids. Though rare, an endobronchial tumour was an important differential diagnosis given the persistent atelectasis, rarity of foreign body in this age group and findings on bronchoscopy.

MB, Paediatric Specialist Trainee

A chest CT, initially booked to follow the bronchoscopy, was postponed to enable assessment of the right middle and lower lobes after removal of the obstruction. The long history of collapse increased the risk of progression to bronchiectasis (3). The histology from this initial bronchoscopy showed inflammatory granulation tissue. Microscopy and culture from the bronchoalveolar lavage samples was positive for *Neisseria*, *Streptomyces* and *Gemella* species which were described as mixed upper respiratory tract flora and not thought to be pathogenic. The samples were negative for tuberculosis, fungi and SARS-COV-2 coronavirus.

ARS, Consultant Respiratory Paediatrician & MD, Consultant Paediatric Otorhinolaryngologist

A second bronchoscopy was performed after 1 week of intravenous Co-amoxiclav, Dexamethasone for 48 hours prior to the procedure and cautious chest physiotherapy. The mass was again visualised in the same position and a balloon catheter was advanced beyond it, inflated and withdrawn in an unsuccessful attempt to dislodge it. The mass was debulked and sent for further histology. The rare diagnosis of an endobronchial tumour was now thought more likely. A virtual MDT meeting enabled sharing of information, images and opinion which expedited referral and transfer of the patient to a national referral centre.

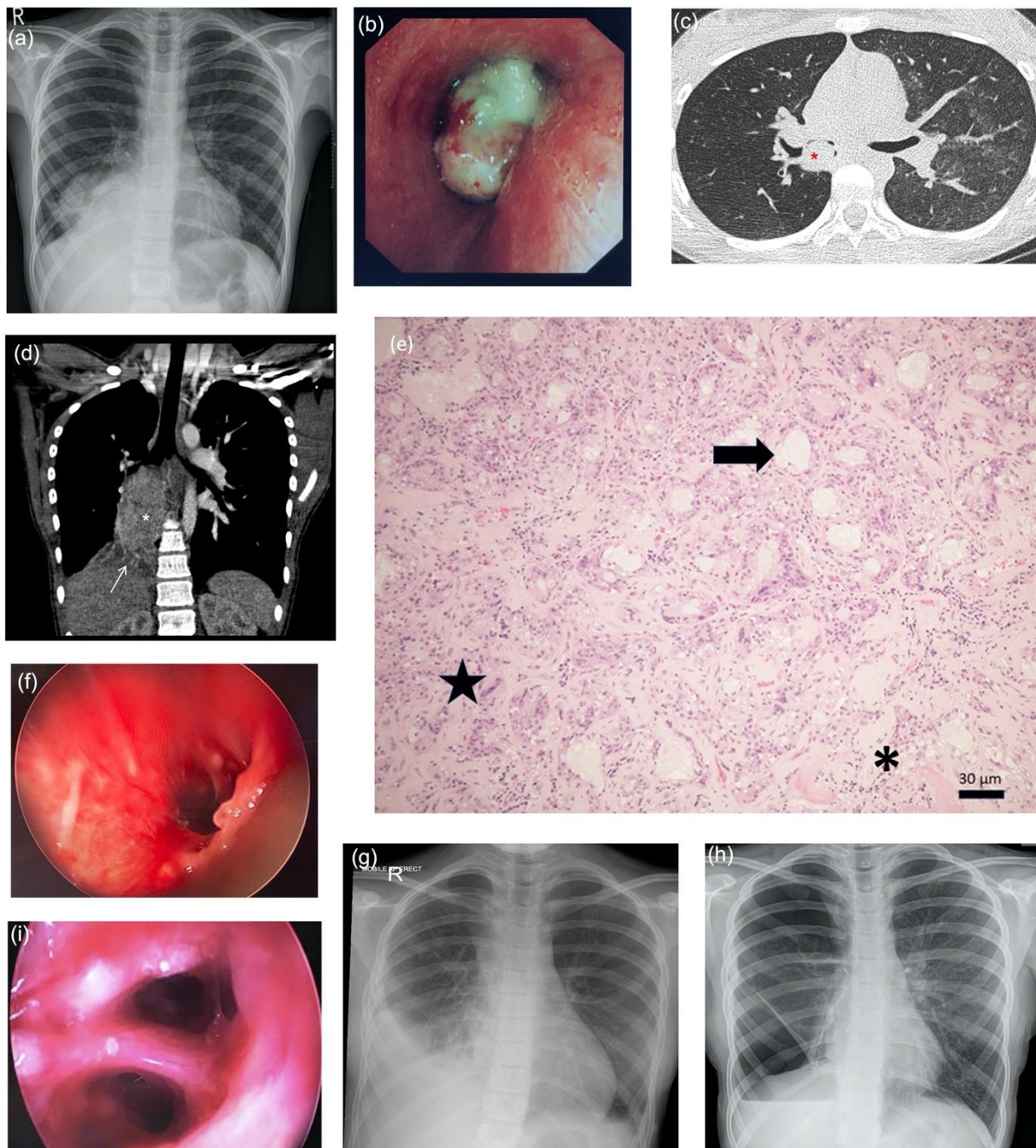

Figure 1 (a) Chest radiograph with dense right middle and lower lobe collapse. (b) Mass in the bronchus intermedius, close to the right main bronchus, seen on bronchoscopy, thought to be granulation tissue, obscuring an underlying foreign body. (c) Axial CT section on lung window settings demonstrates the mass within the bronchus intermedius (*) and patchy ground glass opacification in the left lung (in keeping with aspirated blood from recent haemoptysis). (d) Coronal reconstruction on soft tissue windows from post-contrast CT demonstrates an enhancing soft tissue mass (*) with mucocoeles within the obstructed bronchi distal to the mass (linear low attenuation areas indicated with an arrow). (e) Tumour with predominantly tubular architecture composed of mildly atypical clear (asterix), mucinous (arrow head) and squamoid (star) cells, in keeping with low grade mucoepidermoid carcinoma (Haematoxylin and Eosin, x100). (f) Bronchoscopy image immediately after resection to ensure patency. (g) Chest radiograph following

removal of right-sided chest drain showing moderate sized pleural effusion. **(h)** Chest radiograph just over 3 weeks post-operatively showing right hilar surgical clips and a large right sided hydropneumothorax. **(i)** Follow-up Bronchoscopy 5 months post-operatively showing fully opened bronchus with no granulomas.

TS, Consultant Radiologist in paediatric and adult cardiothoracic imaging

The initial chest radiograph (Figure 1a) shows a blunted right costophrenic angle, easily misinterpreted as a pleural effusion. The absence of a visible horizontal fissure however, in combination with a dense triangular lower lobe collapse and separate superimposed density is in keeping with right middle and lower lobe collapse. The blunted costophrenic recess is secondary to upper lobe hyperexpansion, filling the lost space. This appearance, highly suggestive of a bronchus intermedius obstruction, should prompt further investigation. Where a mass is a possibility, contrast injection is extremely useful. CT performed at our centre showed a mass in the bronchus intermedius which enhanced avidly, but did not demonstrate calcification or any further differentiating feature (Figures 1c and 1d). More common entities with an enhancing mass include inflammatory myofibroblastic or carcinoid tumours, but, although very rare at this age, a more malignant tumour should always be considered.

AR, Consultant Thoracic and Cardiothoracic Transplant Pathologist

Both biopsies taken at the tertiary centre were initially reported as inflammatory granulation tissue. A second opinion from a histopathologist at the national referral centre on the tissue from the second biopsy concluded that although the appearances were atypical, the material was not suitable for diagnosis. A further biopsy performed at the national referral centre showed fragments of inflamed and ulcerated mucosa infiltrated by tumour composed of tubules and solid nests of tumour cells. The tumour cells comprised a mix of mildly atypical clear, mucinous and squamoid cells (Figure 1e). The stroma showed hyalinization and focal areas of calcification. There was no necrosis or mitosis. The appearances were consistent with low grade Mucoepidermoid Carcinoma (MEC). Cytogenetic studies confirmed the presence of a MAML2-CRTC1 fusion which is characteristic of these tumours.

Primary lung tumours are rare in children, accounting for <1% of new childhood cancer diagnoses annually. MEC accounts for 9-10% of primary lung malignancies in childhood and adolescence, with pleuropulmonary blastomas, carcinoid tumours and bronchogenic carcinomas comprising the majority of the rest (4). Paediatric MEC is

mainly described in case reports and case series. Pulmonary MEC is typically an exophytic polypoid mass arising from submucosal bronchial glands that develops along the tracheobronchial tree and causes bronchial obstruction. The tumour is strongly associated with a t(11;19) translocation, commonly involving CRTC1 and MAML2. Tumours can be graded into low, intermediate and high grades, based on a number of grading systems, the more commonly used being the WHO and Brandwein grading systems (4). Both are based on assessment of the predominant cell type, architecture and presence of aggressive features including mitotic count, nuclear atypia, necrosis and invasive spread.

SJ and SB, Consultant Thoracic surgeons

Following the diagnosis of MEC, we used the radiology images to plan surgery. At operation we found the tumour was completely blocking the bronchus intermedius. We performed a right middle and lower lobectomy with sleeve re-implantation of the right upper lobe bronchus, in order to achieve clear margins but avoid a pneumonectomy. Bronchoscopy immediately post re-section ensured bronchus patency (Figure 1f). Resection with negative margins is the mainstay of treatment for tracheobronchial MEC and is mostly curative, with adjuvant chemotherapy or radiotherapy reserved for recurrence. Prognosis in young people, where the majority of cases are low grade, is generally excellent. Our surgical approach was to achieve complete resection of the tumour but preserve as much lung parenchyma as possible. This will optimise prognosis, whilst minimising long term sequelae associated with pneumonectomy such as kyphoscoliosis or functional limitations.

MB, Paediatric Specialist Trainee

A right-sided chest drain was removed 2 days after surgery and her subsequent chest radiograph showed a moderate sized pleural effusion (Figure 1g). A virtual multidisciplinary meeting, involving both the local tertiary centre and the national referral centre, allowed careful planning of follow-up for safe discharge 4 days after surgery. Just over three weeks post-operatively, a pneumothorax was detected at local follow-up (Figure 1h). Again, virtual conferencing facilitated planning and she was re-admitted to the national referral centre for Video-assisted thoracoscopic surgery and drain insertion, which was placed on suction. She was discharged a week later

with the drain and a Heimlich valve *in situ*, necessitated by a persistent pneumothorax. This was removed after 16 days, following radiological resolution of the pneumothorax.

She continues to be followed up by Respiratory, Oncology and Surgical teams at both the tertiary hospital and national referral centre but is expected to make a full recovery. Her respiratory symptoms have resolved. She is back at school full-time and is participating in sports. Her follow-up bronchoscopy showed a complete patent right main bronchus to upper lobe bronchus, and an end-to-end partially telescoped anastomosis (Figure 1i).

AB, Professor of Paediatrics and Paediatric Respiriology

This young lady's 'asthma' symptoms may have been due to fixed airway narrowing, related to her endobronchial tumour. Atypical features include sudden onset, persisting chest radiograph abnormalities and poor response to initial treatment. In these circumstances, alternative diagnoses should be considered including inhaled foreign body and rare diagnoses such as endobronchial tumour. Greater awareness of an endobronchial tumour as a differential diagnosis, especially in a context where inhaled foreign body is unlikely, may expedite diagnoses and thus appropriate treatment for patients in future.

As recommended in NICE guidelines, objective testing would have helped confirm or refute the diagnosis of asthma and would comprise spirometry (with bronchodilator reversibility), combined with measurement of exhaled nitric oxide (5). Although debate exists regarding the role of spirometry in paediatric asthma diagnosis (6), a demonstration of fixed airways obstruction may have urged earlier consideration of alternative diagnoses in this patient. Given her persistent xray changes however, spirometry may well have been difficult to interpret. At the time of subsequent follow-up, these procedures were considered aerosol-generating in both the hospital trusts the patient was treated and so spirometry was not performed as the necessary precautions were not yet in place to ensure safety due to COVID-19.

A lack of response to multiple courses of antibiotics makes uncomplicated bacterial pneumonia unlikely and should prompt clinicians to look for other underlying causes in an afebrile, non-septic child. Follow-up was interrupted and her diagnosis and

treatment were delayed by the COVID-19 pandemic due to cancellations. Crucially, her follow-up CXR was cancelled; follow-up radiographs are paramount for atelectasis to review persistence or resolution.

Despite the challenges faced, the COVID-19 pandemic also brought opportunities for improved coordination of care. The use of virtual conferencing software has enabled multi-disciplinary team meetings across centres to share radiology images, histology and expertise. This has facilitated communication and the coordination of care in reaching a diagnosis, planning for surgery and follow-up thereafter.

REFERENCES

1. Eber E, Antón-Pacheco JL, de Blic J, Doull I, Faro A, Nenna R, et al. ERS statement: interventional bronchoscopy in children. *Eur Respir J*. 2017;50(6):1–19.
2. Righini CA, Morel N, Karkas A, Reyt E, Ferretti K, Pin I, et al. What is the diagnostic value of flexible bronchoscopy in the initial investigation of children with suspected foreign body aspiration? *Int J Pediatr Otorhinolaryngol*. 2007;71(9):1383–90.
3. Shlizerman L, Mazzawi S, Rakover Y, Ashkenazi D. Foreign body aspiration in children: The effects of delayed diagnosis. *Am J Otolaryngol - Head Neck Med Surg*. 2010;31(5):320–4.
4. World Health Organisation, International Agency for research on cancer, International Academy of Pathology. *Thoracic Tumours: WHO Classification of Tumours*. 5th ed. International Agency for Research on Cancer; 2021.
5. The National Institute for Health and Care Excellence (NICE). *Asthma: diagnosis, monitoring and chronic asthma management*. NICE Guid [Internet]. 2017;(November):1–38. Available from: www.nice.org.uk/guidance/ng80
6. Murray C, Foden P, Lowe L, Durrington H, Custovic A, Simpson A. Diagnosis of asthma in symptomatic children based on measures of lung function: an analysis of data from a population-based birth cohort study. *Lancet Child*

Adolesc Heal [Internet]. 2017;1(2):114–23. Available from:
[http://dx.doi.org/10.1016/S2352-4642\(17\)30008-1](http://dx.doi.org/10.1016/S2352-4642(17)30008-1)

Contributors:

"MB prepared the manuscript and oversaw the formatting, editing and review of the manuscript in its final form. ARS was the supervising consultant who supported MB. ARS and AB provided content input, edited the manuscript and reviewed it in its final form. TS and AR provided content input, provided and formatted radiology and pathology figures respectively, edited the manuscript and reviewed it in its final form. SB provided content input, bronchoscopy images and reviewed the manuscript in its final form. SJ, MD and NR were responsible for the care of the patient and reviewed the manuscript in its final form. All authors were involved in the patient's care."

Competing Interests:

ARS reports grants and speaker honoraria from Vertex as well as expenses and personal fees from Vertex, outside the submitted work. In addition, ARS has a patent issued "Alkyl quinolones as biomarkers of Pseudomonas aeruginosa infection and uses thereof". The other authors had no competing interests to declare.