



## Case Report

## A rare case of benign vulvovaginal leiomyoma: Case report and literature review



Paxshan Ashraf Muhammed<sup>a</sup>, Hawnaz Atta Karim<sup>a</sup>, Nasrin Ghafar Majeed<sup>a</sup>,  
Kosar Shirwan Tahir<sup>a</sup>, Shnow Hussain Abdullah<sup>a</sup>, Jeza M. Abdul Aziz<sup>a,b,\*</sup>,  
Abdelrahman M. Makram<sup>c,d</sup>, Nguyen Tien Huy<sup>e,\*\*</sup>

<sup>a</sup> Baxshin Research Center, Baxshin Hospital, Sulaimani, Kurdistan Region, Iraq

<sup>b</sup> Medical Laboratory Science, College of Health Sciences, University of Human Development, Sulaimani, Kurdistan Region, Iraq

<sup>c</sup> School of Public Health, Imperial College London, London, United Kingdom

<sup>d</sup> Faculty of Medicine, October 6 University, Giza, Egypt

<sup>e</sup> School of Tropical Medicine and Global Health, Nagasaki University, 1-12-4 Sakamoto, Nagasaki, 852-8523, Japan

## ARTICLE INFO

## Keywords:

Vulvovaginal leiomyoma  
Vaginal wall mass  
Benign tumor  
Case report  
Literature review

## ABSTRACT

**Introduction:** Smooth muscle tumors of the vulva are more difficult to diagnose and are frequently mistaken as Bartholin cysts prior to surgery.

**Case presentation:** A 41-year-old female presented with a left vulvar mass that increased in size compared to the previous year. The patient had normal urination and a regular menstrual cycle. The presentation was not associated with dyspareunia, abnormal bleeding, and signs of infection (e.g., fever, vaginal discharge). The history of any sexually transmitted disease was inconclusive. There was also no family history of malignancy. Physical examination showed a solitary swelling mass, measuring 5 × 2 cm in the left labia majora at the site of the Bartholin gland. The mass was firm in consistency, partially movable, and non-tender with no inguinal lymphadenopathy. Histopathology after surgical removal revealed a benign vulvar leiomyoma.

**Discussion:** Labia majora leiomyoma at the site of the Bartholin gland is rather uncommon. Some cases can develop into atypical leiomyoma or even leiomyosarcoma with local tissue infiltration.

**Conclusion:** If the clinical picture is unusual, it is better to send the patient for ultrasound and MRI to exclude other causes followed by performing wide local surgical excision of the mass to allow proper histopathological and/or immunohistochemistry examination to differentiate between benign and malignant tumors.

## 1. Introduction

Leiomyoma of the vulva is a rare and benign smooth muscle tumor (SMT), first described as “myoma” by Rudolf Virchow in 1854 [1,2]. This tumor can derive from smooth muscle within erectile tissue, the dartos muscle, the erector pili muscle, the round ligament, or blood vessel walls [3]. Morphological features of smooth muscle tumors of the vulva are non-specific, often resembling other soft tissue tumors of the vulva, which can lead to misdiagnosis of these tumors as Bartholin cysts, abscesses, or other benign conditions [3,4]. In this study, a rare case of vulvovaginal leiomyoma in the left labia majora is reported. This report has been written in accordance with the SCARE criteria guidelines for case reports [5].

## 2. Case presentation

A 41-year-old female, gravida 1, para 1, presented with a left-sided vulvar mass that increased in size compared to the previous year. There were no signs of infection such as fever or vaginal discharge, dyspareunia, irregular menstrual cycles, abnormal bleeding, or a history of malignancy in the family. The patient also reported no history of disrupted urination or sexually transmitted diseases. However, the patient was experiencing discomfort at the perineum, especially in sitting and walking.

\* Corresponding author. Baxshin Research Center, Baxshin Hospital, Sulaimani, Kurdistan Region, Iraq.

\*\* Corresponding author. School of Tropical Medicine and Global Health, Nagasaki University, Japan.

E-mail addresses: [jeza1981@gmail.com](mailto:jeza1981@gmail.com) (J.M. Abdul Aziz), [tienhuy@nagasaki-u.ac.jp](mailto:tienhuy@nagasaki-u.ac.jp) (N.T. Huy).

### 3. Clinical findings

Physical examination revealed a solitary swelling measuring  $5 \times 2$  cm in the lower part of the left labia majora at the site of the Bartholin gland. The mass was firm in consistency, partially movable, non-tender with no inguinal lymphadenopathy.

### 4. Diagnostic assessment

Ultrasonography showed a solid mass in the posterior vaginal wall, normal uterine size, homogenous myometrium, no focal myometrial lesion, no intrauterine fibroid, and normal ovaries with no cystic or solid lesions, and no pelvic free fluid.

### 5. Therapeutic intervention

As a result, the Gyn-Oncologist at the private Baxshin Hospital decided to remove the tumor surgically. A Foley catheter was firstly introduced in the urethra for protecting the latter. Under spinal anesthesia, a two cm incision was made, and a firm encapsulated mass was successfully excised and sent for histopathological examination. Then, the incision was closed using interrupted sutures. The operation took about 45 minutes.

### 6. Postoperative mass examination

A macroscopic examination of the removed tissue showed a gray mass measuring  $3.5 \times 3.0 \times 1.5$  cm. On the cut section, the mass was solid and gray-white. Microscopically, it was a well-defined, cellular tumor that was composed of bundles of epithelioid spindle cells showing mild pleomorphic nuclei with prominent nucleoli and very low mitotic activity (1–2 mitosis) per high power field (HPF) without necrosis, suggesting vaginal leiomyoma (Fig. 1). Immunohistochemical studies revealed that tumor cells were strongly positive for smooth muscle actin (SMA) and positive for calponin, which confirmed that the tumor was comprised of smooth muscle tumor cells. There was also no evidence of atypia or necrosis. The tumor was diagnosed as vulvar leiomyoma based on histologic features and immunohistochemistry.

### 7. Follow-up and recurrence

The patient was discharged without further difficulties, and there was no sign of recurrence during an eight-month follow-up period.

### 8. Discussion

Though leiomyoma is widespread in the uterus, it is uncommon in the vulva, ovaries, urethra, and urinary bladder [6]. Vulvar myoma can occur at any age and is mostly misdiagnosed until surgical excision is done followed by microscopic and/or immunohistochemical examinations are done (Table 1).

Because both vulvar leiomyoma and Bartholin's cyst share some of the same presenting symptoms, such as a painless lump and swelling of the area, vulvar leiomyoma is frequently misdiagnosed and the most common preoperative diagnosis was Bartholin's gland cyst [7]. The current case also clinically diagnosed Bartholin cyst. The direction of the labia minora and the consistency of the cyst can help distinguish between Bartholin's cyst and vulvar leiomyoma. An everted labia minora and soft consistency of the cyst suggest Bartholin's cyst, whereas an inverted labia minora and a hard consistency of the cyst suggest vulvar leiomyoma [8]. Vulval leiomyoma can also be found hidden by another pathology or present in the clitoris [9,10].

The differentiation between benign and malignant forms of smooth muscle tumor of the vulva is a major diagnostic challenge, as many vulval lesions have similar appearances, making it difficult to identify benign from malignant lesions by gross inspection [11,12]. In both cases, spindle-shaped cells are organized in fascicles with interdigitation in herring bone or whorl formations. Large size and infiltrative margins indicate a higher risk of recurrence and possible malignancy [13]. Recurrence was more likely if at least three of the following features were found: (i) five cm in diameter or larger; (ii) had five or more mitotic figures per 10 HPFs; (iii) an infiltrative margin; (iv) moderate to severe cytological atypia. The neoplasm was considered leiomyosarcoma if all features were present [2,14,15]. The fundamental criterion for distinguishing them is mitotic activity, which is a typical leiomyoma is below (3/HPF) [15]. In our case, the tumor cells were strongly positive for smooth muscle actin and calponin. Also, it was five cm in diameter but with low mitotic activity 1–2/HPF.

Leiomyoma of the vulva should not be regarded as safe unless a histopathological examination is done [16]. Out of Nielsen et al. 25 cases of vulval leiomyomas, four and five were found atypical or sarcomas, respectively. One case even died of a leiomyosarcoma of the vulva [17]. Therefore, it is recommended to surgically remove any vulval mass for proper histological and immunological examination [8–10,17–20]. This should be performed after proper ultrasonographic examination or even magnetic resonance imaging to determine preoperative soft tissue invasion [18] and to differentiate between a Bartholin



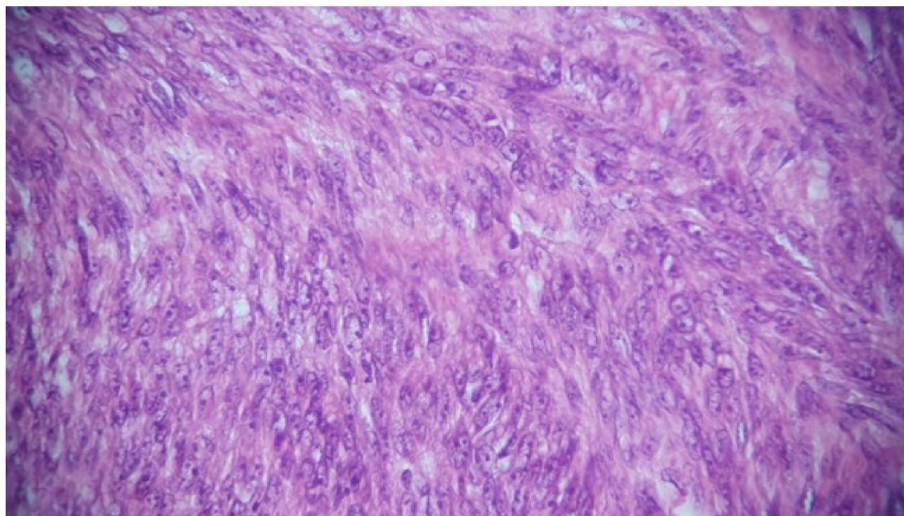

**Fig. 1.** Microscopic examination revealed a well-defined cellular tumor composed of bundles of epithelioid spindle cells showing mild pleomorphic nuclei with prominent nucleoli, diagnosed with vulvovaginal leiomyoma.

**Table 1**  
A summary of some studies that reported vulvar leiomyoma.

Reference	Age in years	Diagnosis before surgery	Investigations before surgery	Treatment	Months of follow-up	Recurrence
Aguilera Martínez et al. [23]	44	NR	NR	Surgery	NR	NR
Al Azzam et al. [24]	15	Bartholinitis	None	Surgery	NR	NR
Ammouri et al. [21]	30	NR	U/S	Surgery	24	No
Aneiros et al. [25]	26	NR	NR	Surgery	NR	NR
Chang et al. [8]	50	Bartholin gland cyst	None	Failed oral cephalixin followed by surgery	2	No
Celik et al. [26]	73	None	None	Surgery	NR	NR
Fontinele et al. [18]	14	Benign mass	U/S	Surgery	NR	NR
Francis et al. [27]	56	Bartholin gland carcinoma	None	Surgery	NR	NR
Guyen et al. [28]	67	Fibrous histiocytoma or vulvar carcinoma	U/S, punch biopsy	Surgery	NR	NR
Heller et al. [19]	30s	Bartholin gland cyst	None	Surgery	NR	NR
Hopkins-Luna et al. [29]	45	Bartholin gland abscess	None	Failed antibiotics followed by surgery	NR	NR
Jang et al. [4]	45	Bartholin gland cyst or abscess	U/S	Surgery	10	No
Kajiwara et al. [30]	29	Probable leiomyoma	U/S and FNAC	Surgery	NR	No
Katenkamp & Stiller [31]	71	None	None	Surgery	NR	NR
Khandeparkar et al. [32]	38	Spindle cell lipoma or leiomyoma	FNAC	Surgery	6	No
Kim et al. [33]	35	None	U/S, MRI	Surgery	NR	NR
Koc et al. [34]	47	Bartholin gland mass	MRI	Surgery	12	No
Kothandaraman et al. [20], <sup>a</sup>	63	Malignant peripheral nerve sheath tumor	Wedge biopsy, U/S, contrast CT	Surgery	8	NR
Kumar et al. [35]	42	Ulcerative leiomyoma	Biopsy	Surgery	NR	No
Kurdi et al. [2]	46	Bartholin gland cyst	None	Surgery	NR	NR
Kurdoglu et al. [36]	39	Leiomyoma	None	Surgery including laparotomy	NR	NR
Nemoto et al. [37]	40	Bartholin gland abscess	CT, barium enema, IVP	Surgery	18	No
Neri et al. [12]	41	Bartholin gland cyst or abscess	None	Surgery	NR	NR
Ngo & Haertsch [13]	27	NR	MRI	Surgery	30	No
Nielsen et al. [17]	52	NR	NR	NR	189	No
	34	NR	NR	NR	180	No
	47	NR	NR	NR	54	No
	26	NR	NR	NR	41	No
	47	NR	NR	NR	24	No
	19	NR	NR	NR	15	No
	20	NR	NR	NR	120	Yes
	17	NR	NR	NR	11	No
	45	NR	NR	NR	8	No
	43	NR	NR	NR	8	No
	45	NR	NR	NR	5	No
	41	NR	NR	NR	1	No
	24	NR	NR	NR	NR	NR
	17	NR	NR	NR	NR	NR
	42	NR	NR	NR	NR	NR
	40	NR	NR	NR	NR	NR
Pandey et al. [7]	20	Bartholin gland cyst or abscess	None	Antibiotics followed by excision of the mass	NR	NR
Pitukjironnakorn et al. [38]	25	Bartholin gland cyst	None	Surgery	NR	NR
Reyad et al. [11]	41	NR	None	Surgery	NR	NR
Siegle & Cartmell [39]	30	NR	NR	NR	NR	NR
Sloboda & Molnar [40]	NR	NR	NR	Surgery	NR	NR
Sultana & Humayun [1]	45	Bartholin gland cyst	None	Surgery	NR	NR
Taraschi et al. [9,10]	39	Bartholin gland cyst	Gestational U/S	Bartholin gland cystectomy followed by excision for the mass	NR	NR
Tavares et al. [41]	32	Bartholin gland cyst	None	Surgery	12	No
Topolovec et al. [15]	26	Malignant Bartholin gland tumor	NR	Surgery	NR	NR
Youssef et al. [3]	39	None	U/S, tumor markers	Surgery	NR	NR
Zhao et al. [42]	30	Bartholin gland cyst	None	Surgery	14	No
Zhou et al. [43]	29	Bartholin gland cyst	None	Surgery	29	No

**Abbreviations:** NR (not reported); FNAC (fine needle aspiration cytology); U/S (ultrasonography); CT (computerized tomography); IVP (intravenous pyelogram).

<sup>a</sup> This case was thought to be a malignant recurrence of neurofibroma that was removed four years before the new presentation.

gland cyst and a leiomyoma [7]. Counseling the patient preoperatively about the risk of recurrence should also be done [18].

The causes of vulvar leiomyoma are still unknown, but estrogens and progesterone are believed to play a role in tumor proliferation, given that fibroids rarely arise before menarche and frequently disappear after

menopause [6,21]. It is also important to highlight that Tavassoli and Norris observed it is unlikely that the tumor will change in its growth or invasion during pregnancy [22].

Although this is not the first case of vulvar leiomyoma, we performed an extensive literature search to further investigate the prevalence,

diagnostic options, and treatment of this uncommon neoplasm. It is, however, a limitation that our review was not performed systematically.

## 9. Conclusion

Labia majora leiomyoma at the site of the Bartholin gland is rather an uncommon neoplasm that should not be ignored the clinical practice. The tumor may be found a leiomyosarcoma and lead to the death of the patient. Accordingly, careful examination to exclude other differential diagnoses such as Bartholin gland cyst should be done. An unusual clinical picture should warrant sending the patient for ultrasound and/or MRI to exclude malignancy, followed by surgical excision of the mass with a safety margin of the surrounding normal tissue to allow for proper histopathological and immunohistochemistry examinations. Although recurrence is not common, counseling of the patient should be done preoperatively.

## Ethical approval

Approval is not necessary for a case report in our locality.

## Sources of funding

No source to be stated.

## Registration of research studies

According to the previous recommendation, registration is not required for the case report.

## Guarantor

Jeza M.Abdul Aziz is the Guarantor of submission.

## Consent

Written informed consent was obtained from the patient for publication of this case report and accompanying images. A copy of the written consent is available for review by the Editor-in-Chief of this journal on request.

## Patient consent

Written informed consent was obtained from the patient for publication of this case report and accompanying images. A copy of the written consent is available for review by the Editor-in-Chief of this journal on request.

## Source of funding

None.

## Ethical approval

None.

## Authors' contribution

JMA and NTH contributed to the study conceptualization. JMA, NTH, and AMM reviewed the literature and wrote the manuscript. PAM, NGM, HAK, and KST managed and followed the patient up. All authors edited and approved the final version of the manuscript.

## Research registration

None.

## Provenance and peer review

Not commissioned, externally peer-reviewed.

## Declaration of competing interest

There is no conflict to be declared.

## Appendix A. Supplementary data

Supplementary data to this article can be found online at <https://doi.org/10.1016/j.amsu.2022.103720>.

## References

- [1] R. Sultana, S. Humayun, Labial leiomyoma, *J. Coll. Phys. Surg. Pakistan: JCPSP* 25 (4) (2015) 294–295.
- [2] S. Kurdi, A.S. Arafat, M. Almegbel, M. Aladham, Leiomyoma of the vulva: a diagnostic challenge case report, *Case Rep. Obstet. Gynecol.* 2016 (2016), 8780764.
- [3] A. Youssef, K. Neji, M. M'Barki, F. Ben Amara, M. Malek, H. Reziga, Leiomyoma of the vulva, *La Tunisie medicale* 91 (1) (2013) 78–80.
- [4] S.H. Jang, H.D. Cho, J.H. Lee, H.J. Lee, S.A. Hong, H. Ahn, et al., Vulvar epithelioid leiomyoma with myxoid change: a case report and literature review, *Medicine* 98 (42) (2019), e17423.
- [5] R.A. Agha, T. Franchi, C. Sohrabi, G. Mathew, A. Kerwan, A. Thoma, et al., The SCARE 2020 guideline: updating consensus surgical CAse REport (SCARE) guidelines, *Int. J. Surg.* 84 (2020) 226–230.
- [6] N. Fasih, A.K. Prasad Shanbhogue, D.B. Macdonald, M.A. Fraser-Hill, D. Papadatos, A.Z. Kielar, et al., Leiomyomas beyond the uterus: unusual locations, rare manifestations, *Radiographics: Rev. Publ. Radiol. Soc. North Am. Inc.* 28 (7) (2008) 1931–1948.
- [7] D. Pandey, J. Shetty, A. Saxena, P.S. Srilatha, Leiomyoma in vulva: a diagnostic dilemma, *Case Rep. Obstet. Gynecol.* 2014 (2014), 386432.
- [8] C.H. Chang, P.C. Li, Y.H. Hsu, D.C. Ding, Vulvar myoma: a case report and review of literature, *Taiwan. J. Obstet. Gynecol.* 60 (5) (2021) 924–926.
- [9] G. Taraschi, D. Aguiar, J.C. Tille, P. Petignat, J. Abdulkadir, Clitoral leiomyoma in a premenopausal woman: a case report, *BMC Wom. Health* 20 (1) (2020) 89.
- [10] G. Taraschi, D. Aguiar, J.C. Tille, P. Petignat, J. Abdulkadir, Correction to Clitoral leiomyoma in a premenopausal woman: a case report, *BMC Wom. Health* 20 (1) (2020) 110.
- [11] M.M. Reyad, M.R. Gazvani, M.M. Khine, A rare case of primary leiomyoma of the vulva, *J. Obstet. Gynecol.: J. Inst. Obstet. Gynaecol.* 26 (1) (2006) 73–74.
- [12] A. Neri, Y. Peled, D. Braslavski, Vulvar leiomyoma, *Acta Obstet. Gynecol. Scand.* 72 (3) (1993) 221–222.
- [13] Q. Ngo, P. Haertsch, Vulvar leiomyoma in association with gastrointestinal leiomyoma, *Aust. N. Z. J. Obstet. Gynaecol.* 51 (5) (2011) 468–469.
- [14] M.M. Reyad, M.R. Gazvani, M.M. Khine, A rare case of primary leiomyoma of the vulva, *J. Obstet. Gynaecol.* 26 (1) (2006) 73–74.
- [15] Z. Topolovec, M. Mrcela, M. Milojkovic, S. Sijanovic, J. Topolovec, D. Curzik, et al., Pleomorphic vulvar leiomyoma with local invasive behavior, *Coll. Antropol.* 26 (2) (2002) 571–575.
- [16] F. Gonzalez-Bugatto, M.J. Anon-Requena, M.A. Lopez-Guerrero, J.M. Baez-Perea, J.L. Bartha, B. Hervias-Vivancos, Vulvar leiomyosarcoma in Bartholin's gland area: a case report and literature review, *Arch. Gynecol. Obstet.* 279 (2) (2009) 171–174.
- [17] G.P. Nielsen, A.E. Rosenberg, F.C. Koerner, R.H. Young, R.E. Scully, Smooth-muscle tumors of the vulva. A clinicopathological study of 25 cases and review of the literature, *Am. J. Surg. Pathol.* 20 (7) (1996) 779–793.
- [18] D. Fontinele, L.H.C. Silva, S.C. Vieira, F. Pinheiro, G.A. Nunes, Leiomyoma of the vulva: case report, *J. Pediatr. Adolesc. Gynecol.* (2021), <https://doi.org/10.1016/j.jpjg.2021.10.020>. In press.
- [19] D.S. Heller, Z. Jameel, P. Lespinasse, Leiomyoma of the vulva, *J. Low. Genit. Tract Dis.* 20 (3) (2016) e42–e43.
- [20] K. Kothandaraman, G. Dorairajan, M. Subbaiah, L.N. Dorairajan, B.A. Badhe, A. Keepanasseril, Recurrent leiomyoma of the vulva mimicking peripheral nerve sheath tumour, *BMJ Case Rep.* 12 (12) (2019).
- [21] S. Ammouri, C. Elkarkri, N. Zeraidi, A. Lakhdar, A. Baydada, Vulvar leiomyoma: a case report, *Pan Afr. Med. J.* 32 (2019) 208.
- [22] F.A. Tavassoli, H.J. Norris, Smooth muscle tumors of the vulva, *Obstet. Gynecol.* 53 (2) (1979) 213–217.
- [23] V. Aguilera Martinez, M.E. Perez Santana, Contreras Avila, L. Mde, E. Mendoza, Vulvar leiomyoma. Report of a case, *Ginecolog. Obstet. Mex.* 79 (6) (2011) 382–385.
- [24] M. Al Azzam, J.M. Orrell, D.P. Vasey, Vulval leiomyoma with a myxoid hyaline stroma, *J. Obstet. Gynecol.: J. Inst. Obstet. Gynaecol.* 24 (8) (2004) 936.
- [25] J. Aneiros, E. Beltrán, R. Garcia del Moral, F.F. Nogales Jr., Epithelioid leiomyoma of the vulva, *Diagn. Gynecol. Obstet.* 4 (4) (1982) 351–356.
- [26] H. Celik, F.D. Bildircin, M. Kefeli, E. Yavuz, A. Kokcu, Labial leiomyoma growing gradually in the vulva of an elderly woman, *J. Obstet. Gynecol.: J. Inst. Obstet. Gynaecol.* 32 (8) (2012) 816.
- [27] S.A. Francis, F.L. Wilcox, M. Sissons, Bartholin's gland leiomyoma: a diagnostic and management dilemma, *J. Obstet. Gynaecol. Res.* 38 (6) (2012) 941–943.

- [28] S. Guven, D. Esinler, M.C. Salman, M. Gultekin, A. Ayhan, Recurrent vulval leiomyoma in a postmenopausal patient mimicking vulvar carcinoma, *J. Obstet. Gynecol.: J. Inst. Obstet. Gynaecol.* 25 (7) (2005) 732–733.
- [29] A.M. Hopkins-Luna, D.C. Chambers, M.D. Goodman, Epithelioid leiomyoma of the vulva, *J. Natl. Med. Assoc.* 91 (3) (1999) 171–173.
- [30] H. Kajiwara, M. Yasuda, G. Yahata, I. Yamauchi, S. Satoh, T. Hirasawa, et al., Myxoid leiomyoma of the vulva: a case report, *Tokai J. Exp. Clin. Med.* 27 (3) (2002) 57–64.
- [31] D. Katenkamp, D. Stiller, Unusual leiomyoma of the vulva with fibroma-like pattern and pseudoelastin production, *Virchows Arch. A Pathol. Anat. Histol.* 388 (3) (1980) 361–368.
- [32] S.G. Khandeparkar, S. Deshmukh, P.D. Bhayekar, A rare case of lipoleiomyoma of the vulva: cytological and immunohistopathological study, *J. Midlife Health* 4 (4) (2013) 238–240.
- [33] H.R. Kim, B.H. Yi, H.K. Lee, H.S. Hong, M.H. Lee, H.H. Lee, et al., Vulval epithelioid leiomyoma in a pregnant woman, *J. Obstet. Gynecol.: J. Inst. Obstet. Gynaecol.* 33 (2) (2013) 210–211.
- [34] O. Koc, N. Sengul, S. Gurel, Perineal leiomyoma mimicking complex Bartholin mass, *Int. Urogynecol. J.* 21 (4) (2010) 495–497.
- [35] S. Kumar, S. Agrawal, K. Jayant, S.A. Shankargowda, Large clitoral leiomyoma in a forty-two years old premenopausal woman, *Nephro-Urol. Mon.* 6 (3) (2014), e17022.
- [36] M. Kurdoglu, Z. Kurdoglu, S. Ozen, Giant pedunculated leiomyoma of the vulva in full-term pregnancy: is spontaneous vaginal delivery possible? *Arch. Gynecol. Obstet.* 283 (3) (2011) 673–674.
- [37] T. Nemoto, M. Shinoda, K. Komatsuzaki, T. Hara, M. Kojima, T. Ogihara, Myxoid leiomyoma of the vulva mimicking aggressive angiomyxoma, *Pathol. Int.* 44 (6) (1994) 454–459.
- [38] S. Pitukkijronnakorn, P. Leelachaikul, A. Chittachoen, Labial leiomyoma: a case report, *J. Med. Assoc. Thai.* 88 (1) (2005) 118–119.
- [39] J.C. Siegle, L. Cartmell, Vulvar leiomyoma associated with estrogen/progestin therapy. A case report, *J. Reprod. Med.* 40 (2) (1995) 147–148.
- [40] L. Sloboda, E. Molnar, [Leiomyoma of Bartholin's gland], *Jugosl. Ginekol. Opstet.* 16 (5–6) (1976) 371–372.
- [41] K. Tavares, T. Moscovitz, M. Tcherniakovsky, L.M. Pompei, C.E. Fernandes, Differential diagnosis between Bartholin cyst and vulvar leiomyoma: case report, *Rev. Bras. Ginecol. Obstet.* 39 (8) (2017) 433–435.
- [42] T. Zhao, X. Liu, Y. Lu, Myxoid epithelial leiomyoma of the vulva: a case report and literature review, *Case Rep. Obstet. Gynecol.* 2015 (2015), 894830.
- [43] J. Zhou, B.K. Ha, D. Schubeck, M. Chung-Park, Myxoid epithelioid leiomyoma of the vulva: a case report, *Gynecol. Oncol.* 103 (1) (2006) 342–345.