

This is a provisional PDF only. Copyedited and fully formatted version will be made available soon.



ISSN: 0015-5659

e-ISSN: 1644-3284

Axonal quantification of the white matter association fasciculi in cerebral hemispheres of cow (*Bos taurus*), pig (*Sus scrofa domesticus*) and rabbit (*Oryctolagus cuniculus*)

Authors: M. Guerrero, I. Romero, C. Sandoval, A. Gaibor-Pazmiño, A. Noroña, V. Zurita, M. del Sol, N. E. Ottone

DOI: 10.5603/FM.a2021.0116

Article type: Original article

Submitted: 2021-07-22

Accepted: 2021-08-23

Published online: 2021-11-05

This article has been peer reviewed and published immediately upon acceptance. It is an open access article, which means that it can be downloaded, printed, and distributed freely, provided the work is properly cited.

Articles in "Folia Morphologica" are listed in PubMed.

Axonal quantification of the white matter association fasciculi in cerebral hemispheres of cow (*Bos taurus*), pig (*Sus scrofa domesticus*) and rabbit (*Oryctolagus cuniculus*)

M. Guerrero et al., Quantification of brain white matter

M. Guerrero^{1, 2}, I. Romero^{2, 3}, C. Sandoval^{4, 5}, A. Gaibor-Pazmiño¹, A. Noroña¹, V. Zurita¹, M. del Sol^{2, 6}, N.E. Ottone^{2, 3, 7}

¹Laboratory of Anatomy, Faculty of Medical Sciences, Universidad Central del Ecuador, Quito, Ecuador

²Doctoral Program in Morphological Sciences, Faculty of Medicine, Universidad de La Frontera, Temuco, Chile

³Faculty of Health Sciences, Department of Diagnostic Processes and Evaluation, School of Nutrition, Universidad Católica de Temuco, Temuco, Chile

⁴Escuela de Tecnología Médica, Facultad de Salud, Universidad Santo Tomás, Los Carreras 753, Osorno, Chile

⁵Departamento de Ciencias Preclínicas, Facultad de Medicina, Universidad de La Frontera, Temuco, Chile

⁶Center of Excellence in Morphological and Surgical Studies (CEMyQ), Universidad de La Frontera, Temuco, Chile

⁷Laboratory of Plastination and Anatomical Techniques, Research Centre in Dental Sciences (CICO), Faculty of Dentistry, Universidad de La Frontera, Temuco, Chile

Address for correspondence: Dr. N.E. Ottone, Laboratory of Plastination and Anatomical Techniques, Research Centre in Dental Sciences (CICO), Dental School, Universidad de La Frontera, Temuco, Chile, e-mail: nicolas.ottone@ufrontera.cl

ABSTRACT

Cerebral white matter consists mainly of axons surrounded by myelin sheaths, which are grouped to form association, commissural, and projection fasciculi. The aim of our work was to quantify and compare under the microscope the axons of the white matter association fasciculi in the cerebral hemispheres of cow (*Bos taurus*), pig (*Sus scrofa domestica*) and rabbit (*Oryctolagus cuniculus*) indirectly by identification of their myelin sheaths. The samples were taken from 30 cerebral hemispheres: 10 cow, 10 pig and 10 rabbit (15 right and 15 left). They were obtained following a protocol based on the Talairach-Tournoux coordinate system for human and primate brains. The slides were stained with Luxol Fast Blue, observed by optical microscopy, and photographed at 600x. Samples were also prepared for observation in scanning transmission electron microscopy (STEM) with osmium tetroxide. The myelin sheaths/axons were counted with the ImageJ software. Statistically significant differences in the number of myelin sheaths per 410 μm^2 were found in the inferior and superior longitudinal fasciculi between the left and right hemispheres of cows, with predominance of the right hemisphere; and in the inferior occipitofrontal fasciculus of the rabbit with predominance of the left hemisphere. The use of animal models for experiments in the cerebral fasciculi, especially pig, could give us a greater understanding of the behavior of demyelinating and neurodegenerative diseases in humans.

Key words: axons, cerebral fasciculi, histological analysis, myelin sheaths, white matter

INTRODUCTION

Oligodendrocytes (OL) are one type of glial cells that provide support to the central nervous system (CNS), mainly by the formation of the myelin sheath. They extend into high numbers of branches and sub-branches expanding into sheets of myelin membranes that wrap around multiple neural axons. This myelin sheath facilitates the rapid saltatory conduction and insulation of the nerve cells [1]. It also promotes neuronal and axonal survival by secreting different types of neurotrophic factors [2-4].

Association fasciculi relate areas of the same hemisphere; the most representative are U-fasciculi, between neighboring gyri; superior longitudinal fasciculi (SLF), inferior longitudinal fasciculi (ILF), inferior occipitofrontal fasciculi (IOFF), and

uncinate fasciculi (UF), on the dorsolateral face; and cingulate fasciculi (CF) on the medial face. Commissural fasciculi relate the two hemispheres; the most important is the corpus callosum. Projection fasciculi relate the cerebral cortex with the basal ganglia; they include the internal capsule, corona radiata and optic radiations [5].

These fasciculi can be studied *in vivo* by functional magnetic resonance imaging (fMRI), by measuring the anisotropy of the diffusion of water molecules through the axons (diffusion tensor imaging – DTI) in the fasciculi or cerebral tracts (tractography) [6].

In recent years, tractography using DTI has renewed interest in further study of white matter, as it provides a great opportunity to study its architecture. Nevertheless, this imaging technique presents two difficulties: the first is that prediction of the diffusion of water molecules follows a Gaussian distribution, when this is not really the case; the second is that the mathematical model cannot explain or adequately represent the crossing of two or more groups of fibers, interpreting them as low anisotropy. These factors reduce the reliability of the observation [7,8].

Another way of studying the cerebral fasciculi is in post-mortem samples by dissection of tracts after preparation by Klingler's method [9-12]. Microscopic studies can be carried out in samples of this type, in which the number of axons per fiber can be quantified; and ultramicroscopic studies to analyze axonal ultrastructure. The protocols for the conservation of samples for studies of this type allow immunohistochemical and stereological research to evaluate degenerative neuropathological mechanisms in which the axons and fasciculi are involved, such as cognitive deterioration, Parkinson's disease, Alzheimer's disease, multiple sclerosis, and others [13]. Knowledge of adult NSCs both *in vitro* and *in vivo* proves to be directly pertinent to understand the capacity of the brain for self-repair, as well as yielding novel insights into brain disease research and treatment [14]

In these circumstances it is necessary to use animal models to obtain deeper, more detailed knowledge of their brains, and develop the skills to work on different segments of the brain. This will allow protocols to be established which can subsequently be applied successfully in human beings [15,16]. The object of this work was to quantify and compare under the microscope the axons of the white matter association fasciculi in the cerebral hemispheres of cow (*Bos taurus*), pig (*Sus scrofa*

domesticus) and rabbit (*Oryctolagus cuniculus*) models indirectly by identification of their myelin sheaths.

MATERIALS AND METHODS

The samples used in the present work were taken from 30 cerebral hemispheres: 10 cow, 10 pig and 10 rabbit (15 right and 15 left). The complete heads of the cow and pig specimens were acquired directly from slaughterhouses, while the rabbit heads were obtained from Animal Facility of the Universidad de La Frontera, Temuco, Chile. The approximate age of the specimens at death was 18 to 24 months for the cows, 5 to 6 months for the pigs and 2 to 3 months for rabbits. The study was approved by the Animal Ethics Committee of Universidad de La Frontera, Temuco, Chile. The brains were extracted, and the cuts fixed following the protocol described in Fig. 1.

The cuts of the samples were standardized following a protocol based on the Talairach and Tournoux coordinate system for human and primate brains [17], adapted for cow, pig, and rabbit brains (Fig. 2).

In each cut prepared, the area of interest was selected according to the fasciculus; three-dimensional location used the coronal, sagittal and horizontal planes of the coordinate system (Fig. 3). The cuts were placed in paraffin (Sigma-Aldrich Co., St. Louis, MO, USA) following the protocol specified in Fig. 4.

Five slides were obtained by microtomy from each sample block, each 8 μm thick, at 20 μm intervals. The samples were cut using a rotatory microtome (Leica RM2255). The slides were stained with Luxol Fast Blue (Merck, Darmstadt, Germany), following the protocol detailed in Fig. 5.

The slides were examined in an Olympus BX53F microscope (Olympus, Tokyo, Japan); photographs of the area of interest were taken at 600X magnification with the built-in DP21 camera (Olympus, Tokyo, Japan).

Samples were also prepared of the right and left inferior occipitofrontal fasciculi of a pig's brain, using glutaraldehyde 2.5% in phosphate buffer as the primary fixer for two weeks (Merck, Darmstadt, Germany), and post-fixing with osmium tetroxide buffered at 2% (Merck, Darmstadt, Germany), dehydrated with acetone (Merck, Darmstadt, Germany) in increasing concentrations from 30% to 100%, interspersed with staining by uranyl acetate (Merck, Darmstadt, Germany). The samples were set in

araldite resin (Merck, Darmstadt, Germany), also in increasing concentrations from 50% mixture with acetone to 100% and polymerized in an oven at 60 °C for two days. Cuts of 150 nm were prepared, using 300 mesh copper grids. The images were processed by scanning transmission electron microscopy (STEM) with a high vacuum Hitachi SU3500 electron microscope set for detection (Hitachi, Tokyo, Japan), with a working length of 5.7 mm x 7.00 k.

The myelin sheaths/axons of the different fasciculi were counted using the ImageJ software (National Institute of Health), with the photographs calibrated in μm . A field was selected from the most central part of the fasciculus from each of the five slides per fasciculus; a 5 x 4 cell grid (20 cells in total) was placed over the field and five randomly selected cells were counted. The total number of fibers per fasciculus field was calculated from the known total area (field), the mean number of myelin sheaths/axons counted and the area of each cell.

These data were entered in an excel matrix and processed statistically using the SPSS 22® statistics software (IBM SPSS Statistics, IBM Corp., Armonk, NY, USA). The means, standard deviation, variance, minimum and maximum values of the data were obtained, and the p-value of the Shapiro-Wilk test was calculated to demonstrate the normality of data distribution. Statistical analysis was carried out using Student's t-test to demonstrate the difference in the number of fibers in the fasciculi between brain hemispheres of each species studied. Error bar graphs were created to show the mean with 95% confidence interval. $p < 0.05$ was defined as the alpha error.

RESULTS

In the histological cuts observed through a light microscope with objective lens of 60x and ocular lens of 10x, the intense blue myelin sheaths can be seen surrounding the pale blue axons (Fig. 6A). Meanwhile, with the STEM electron microscope, the black myelin sheaths can be observed in more detail, surrounding the grey axons (Fig. 6B).

The histological cuts of the fasciculi of the dorsolateral and medial faces of the hemispheres of the cow brain presented slight variations in the distribution of the fibers in each hemisphere. While there are no significant differences between the pig's left and right hemispheres fasciculi; differences between the inferior occipitofrontal fasciculus

of the rabbit's left and right hemispheres was found ($p=0.020$) (Fig. 7). In addition, the 95% confidence interval (CI) of the cerebral fasciculi between hemispheres of the three species are shown (Fig. 8). The descriptive statistics values and the p values of the fasciculi in the cow brain hemispheres are shown in Table I. Student's t -test showed that there is a statistically significant difference between the inferior longitudinal fasciculus of the cow's left and right hemispheres ($p=0.003$): the mean number of myelin sheaths found in the horizontal cut of the right hemisphere was larger than the number found in the left hemisphere. A statistically significant difference was also found in the superior longitudinal fasciculus between the hemispheres ($p=0.008$): the mean number of myelin sheaths found in the horizontal cut of the right hemisphere was larger than found in the left hemisphere.

DISCUSSION

The present study started from the premises that it is possible to identify, isolate and relate the white matter fasciculi of the dorsolateral and medial faces of the brain hemispheres in the experimental animals used, namely: CF, IOFF, ILF, SLF, UF, using tract preparation and dissection techniques to recognize their form, distribution, size, and width [10,18-20].

One of the problems that had to be solved to obtain standardized histological samples of optimum quality and representativeness was finding the right site to make the cuts of each fasciculus, considering its distribution and its inter-relation and crossover with other fasciculi; reference points were therefore established from which the location and size could be standardized. Various standardized procedures with stable reference points were found in the scientific literature to facilitate access to brain structures in both animals and humans, e.g., Stereo-encephalotomy [21], the first stereotaxic atlas of the human brain; radiological, nuclear magnetic resonance (NMR), digital and 3D atlases; and the Co-Planar Stereotaxic Atlas of the Human Brain by Talairach and Tournoux [17].

Atlases of the brains of animal models were also reviewed, e.g., rat [22], rabbit [23,24], pig [19,25,26]. A common element in most of stereotaxic atlases is the selection of two reference points which are very stable in any mammal brain, whether gyrencephalic or lissencephaly; these are known as the anterior and posterior

commissures in humans, or the rostral and caudal commissures in animals. They are joined by a referential line, called the intercommissural line, and this line is crossed by perpendicular lines which also cross the commissures, known as vertical lines. These elements were basic for the construction of the Co-Planar Stereotaxic Atlas of the Human Brain of Talairach and Tournoux [17], which was the main reference used for obtaining the samples in this histological study.

Various protocols were tested for the dehydration and subsequent paraffinization of the cuts, considering that the sample blocks were fixed in buffered formalin for 15 days and not frozen. Several techniques have been developed to view the myelinated axons which abound in the CNS, depending on the nature of the study. Techniques exist which use the colloidal or Gallyas plate but produce variable results depending on the post-mortem handling of the tissue, the ambient temperature during physical development, the quality of the reagents used and the competence of the experimenter carrying out the technique [27]. There is also the osmium tetroxide technique; this is more frequently used for electron microscopy, since in a light microscope the myelin sheaths appear black, obscuring many cytoarchitectural characteristics of the axons. Histochemical methods for hydrophilic phospholipids are better used with frozen brain sections and are more useful for confirming the presence of products of myelin degeneration [28].

Staining with Luxol Fast Blue was selected because of the lipoprotein compounds contained in the myelin, which are resistant to organic solvents; associated with phospholipids they transfer the hydrophobic properties contained in the anionic heads of the polar lipids. These are retained in the myelin, which is more hydrophilic than fat but more hydrophobic than cytoplasm or collagen, producing a better view of the myelin sheaths surrounding the axons for the purposes of linear morphometry. This allows the cerebral fasciculi to be distinguished and their limits to be seen more clearly [28,29].

No works were found in the literature which describe histological analysis of the number of axons in the cerebral fasciculi; however, works were found using DTI which used probabilistic calculation of the anisotropy of water to find the direction and number of axonal fibers contained. The problem that arises here is that because it is a

probability, the numbers are not exact – the more so when the fibers change direction or cross other fasciculi [8,9,30].

The staining method used in the present study allowed us to count the myelin sheaths/axons in each fasciculus. It was found that in general the number of myelin sheaths/axons is symmetrical between the fasciculi of the left and right hemispheres of each species, except in the superior and inferior longitudinal fasciculi of the cow, where there was a clear predominance of the right hemisphere. This is consistent with a previous study by the authors, where a statistically significant difference was also found in the width of these fasciculi [31]. These findings would in theory corroborate the dominance of one hemisphere, in the areas of motor-auditive-visual coordination related with the superior longitudinal fasciculus; and olfactory-visual coordination related with the inferior longitudinal fasciculus.

Another aspect which merits special attention in future investigations, especially in the use of animal models for neuroscientific exploration, is that the number of myelin fibers per field explored in the cerebral fasciculi of the pig was greater than in the other animal models used. This reconfirms that the brain of this animal model bears more similarity to the human brain, which is why it has frequently been used for physio-pathological studies of Parkinson's disease, psychostimulant drugs, neurotransmitters, and anatomic-radiological correlation studies [25].

Limitations of the study

As this was a histological study, the main limitation is the fact that the structures studied were subjected to fixing substances which could alter the architecture of the brain structures studied. No calculations were applied to compensate any such alterations since all the structures were subjected to the same laboratory conditions.

CONCLUSIONS

The protocols proposed here, from the fixing of brain tissue to mounting and staining, the standardization of coordinates for sample extraction, and the procedure for counting myelin sheaths/axons, will allow these elements to be identified and compared between the different species studied. Reliable results can be obtained due to the rigor of the methods used, which may be beneficial for adapting the protocols of these

morphometric studies to post-mortem studies of human brains in pursuit of better understanding of the processes of degenerative diseases of the CNS like senile dementia, Alzheimer's disease, Parkinson's disease, multiple sclerosis, between others.

REFERENCES

1. Izrael M, Zhang P, Kaufman R, Shinder V, Ella R, Amit M, Itskovitz-Eldor J, Chebath J, Revel M. Human oligodendrocytes derived from embryonic stem cells: Effect of noggin on phenotypic differentiation in vitro and on myelination in vivo. *Mol Cell Neurosci*. 2007; 34(3):310-323, doi: <https://doi.org/10.1016/j.mcn.2006.11.008>
2. Keirstead HS, Nistor G, Bernal G, Totoiu M, Cloutier F, Sharp K, Steward O. Human embryonic stem cell-derived oligodendrocyte progenitor cell transplants remyelinate and restore locomotion after spinal cord injury. *J Neurosci*. 2005; 25(19): 4694-4705, doi: <https://doi.org/10.1523/JNEUROSCI.0311-05.2005>
3. Nistor GI, Totoiu MO, Haque N, Carpenter MK, Keirstead HS. Human embryonic stem cells differentiate into oligodendrocytes in high purity and myelinate after spinal cord transplantation. *Glia*. 2005; 49(3):385-396, doi: <https://doi.org/10.1002/glia.20127>
4. Adeeb N, Deep A, Hose N, Rezaei M, Fard SA, Tubbs RS, Yashar P, Liker MA, Kateb B, Mortazavi MM. Stem cell therapy for spinal cord injury: The use of oligodendrocytes and motor neurons derived from human embryonic stem cells. *Transl Res Anat*. 2015; 1:17-24, doi: <https://doi.org/10.1016/j.tria.2015.10.003>
5. Martino J, De Lucas EM. Subcortical anatomy of the lateral association fascicles of the brain: A review. *Clin Anat*. 2014; 27(4):563-569, doi: <https://doi.org/10.1002/ca.22321>
6. Melhem ER, Mori S, Mukundan G, Kraut MA, Pomper MG, van Zijl PCM. Diffusion tensor MR imaging of the brain and white matter tractography. *Am J Roentgenol*. 2002; 178(1):3-16, doi: <https://doi.org/10.2214/ajr.178.1.1780003>
7. Assaf Y, Pasternak O. Diffusion tensor imaging (DTI)-based white matter mapping in brain research: a review. *J Mol Neurosci*. 2008; 34(1):51-61, doi: <https://doi.org/10.1007/s12031-007-0029-0>
8. Catani M, Thiebaut de Schotten M. A diffusion tensor imaging tractography atlas for virtual *in vivo* dissections. *Cortex*. 2008; 44(8):1105-1132, doi: <https://doi.org/10.1016/j.cortex.2008.05.004>

9. Guerrero M, del Sol M, Ottone NE. Preparation of cerebral hemispheres for tracts dissection. *Int J Morphol*. 2019; 37(2):533-540, doi: <https://doi.org/10.4067/S0717-95022019000200533>
10. Pérez CJC, Gallegos SSP, Garduño PP, Reyes SG, Valderrama GMR, Herrera VI, Arteaga MSM, Herrera SP, Delgado RL. Estandarización del método Klingler y su visualización tridimensional. *Rev Hosp Jua Mex*. 2008; 75(2):99-108.
11. Silva SM, Andrade JP. Neuroanatomy: The added value of the Klingler method. *Ann Anat*. 2016; 208:187-193, doi: <https://doi.org/10.1016/j.aanat.2016.06.002>
12. Zemmoura I, Blanchard E, Raynal PI, Rousselot-Denis C, Destrieux C, Velut S. How Klingler's dissection permits exploration of brain structural connectivity? An electron microscopy study of human white matter. *Brain Struct Funct*. 2016; 221(5):2477-2486, doi: <https://doi.org/10.1007/s00429-015-1050-7>
13. Liu XB, Schumann CM. Optimization of electron microscopy for human brains with long-term fixation and fixed-frozen sections. *Acta Neuropathol Commun*. 2014; 2:42, doi: <https://doi.org/10.1186/2051-5960-2-42>
14. Abdissa D, Hamba N, Gerbi A. Review Article on adult neurogenesis in humans. *Transl Res Anat*. 2020; 20:100074, doi: <https://doi.org/10.1016/j.tria.2020.100074>
15. Fernández-Miranda JC, Rhoton Jr AL, Alvarez-Linera J, Kakizawa Y, Choi C, de Oliveira EP. Three-dimensional microsurgical and tractographic anatomy of the white matter of the human brain. *Neurosurg*. 2008; 62(6 Suppl 3):989-1028, doi: <https://doi.org/10.1227/01.Neu.0000297076.98175.67>
16. Ikeda K, Shoin K, Mohri M, Kijima T, Someya S, Yamashita J. Surgical indications and microsurgical anatomy of the transchoroidal fissure approach for lesions in and around the ambient cistern. *Neurosurg*. 2002; 50(5):1114-1120, doi: <https://doi.org/10.1097/00006123-200205000-00030>
17. Talairach J, Tournoux P. Co-planar stereotaxic atlas of the human brain. 3-dimensional proportional system: An approach to cerebral imaging. Georg Thieme, New York 1998.
18. Andronikou S. White Matter Tracts. In: Andronikou S. (ed.). *See Right Through Me. An Imaging Anatomy Atlas*. Springer, Amsterdam 2012.
19. Pascalau R, Szabo B. Fibre dissection and sectional study of the major porcine cerebral white matter tracts. *Anat Histol Embryol*. 2017; 46(4):378-390, doi: <https://doi.org/10.1111/ahc.12280>
20. Shah A, Jhawar SS, Goel A. Analysis of the anatomy of the Papez circuit and adjoining limbic system by fiber dissection techniques. *J Clin Neurosci*. 2012; 19(2):289-298, doi: <https://doi.org/10.1016/j.jocn.2011.04.039>

21. Spiegel EA, Wycis HT, Freed H. Stereoccephalotomy: thalamotomy and related procedures. *JAMA*. 1952; 148(6):446-451, doi: <https://doi.org/10.1001/jama.1952.02930060028009>
22. Paxinos J, Watson C. *The Rat Brain in Stereotaxic Coordinates*. 5th ed. Elsevier Academic Press, Hoboken 2005.
23. Muñoz-Moreno E, Arbat-Plana A, Batalle D, Soria G, Illa M, Prats-Galino A, Eixarch E, Gratacos E. A magnetic resonance image-based atlas of the rabbit brain for automatic parcellation. *PLoS One*. 2013; 8(7):e67418, doi: <https://doi.org/10.1371/journal.pone.0067418>
24. Sawyer CH, Everett JW, Green JD. The rabbit diencephalon in stereotaxic coordinates. *J Comp Neurol*. 1954; 101(3):801-824, doi: <https://doi.org/10.1002/cne.901010307>
25. Andersen F, Watanabe H, Bjarkam C, Danielsen EH, Cumming P, DaNeX Study Group. Pig brain stereotaxic standard space: mapping of cerebral blood flow normative values and effect of MPTP-lesioning. *Brain Res Bull*. 2005; 66(1):17-29, doi: <https://doi.org/10.1016/j.brainresbull.2005.02.033>
26. Félix B, Léger ME, Albe-Fessard D, Marcilloux JC, Rampin O, Laplace JP. Stereotaxic atlas of the pig brain. *Brain Res Bull*. 1999; 49(1-2):1-137, doi: [https://doi.org/10.1016/s0361-9230\(99\)00012-x](https://doi.org/10.1016/s0361-9230(99)00012-x)
27. Pistorio AL, Hendry SH, Wang X. A modified technique for high-resolution staining of myelin. *J Neurosci Methods*. 2006; 153(1):135-146, doi: <https://doi.org/10.1016/j.jneumeth.2005.10.014>
28. Carriel V, Campos A, Alaminos M, Raimondo S, Geuna S. Staining methods for normal and regenerative myelin in the nervous system. *Methods Mol Biol*. 2017; 1560:207-218, doi: https://doi.org/10.1007/978-1-4939-6788-9_15
29. Kiernan JA. Histochemistry of staining methods for normal and degenerating myelin in the central and peripheral nervous systems. *J Histotechnol*. 2013; 30(2):87-106, doi: <https://doi.org/10.1179/his.2007.30.2.87>
30. Bürgel U, Amunts K, Hoemke L, Mohlberg H, Gilsbach JM, Zilles K. White matter fiber tracts of the human brain: three-dimensional mapping at microscopic resolution, topography and intersubject variability. *Neuroimage*. 2006; 29(4):1092-1105, doi: <https://doi.org/10.1016/j.neuroimage.2005.08.040>
31. Guerrero M, Veuthey C, del Sol M, Ottone NE. Dissection of white matter association fasciculi in cow (*Bos taurus*), pig (*Sus scrofa domestica*) and rabbit (*Oryctolagus cuniculus*) brains. *Anat Histol Embryol*. 2020; 49(4):550-562, doi: <https://doi.org/10.1111/ahc.12561>

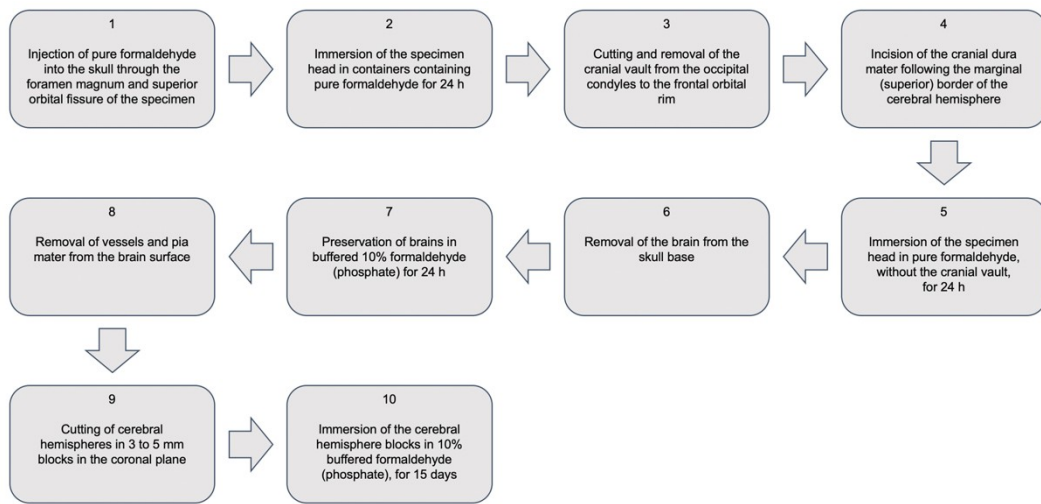

Figure 1. Protocol used to fix the cerebral hemispheres of cow, pig (1-6), and preparation of the sample for histological analysis (7-10).

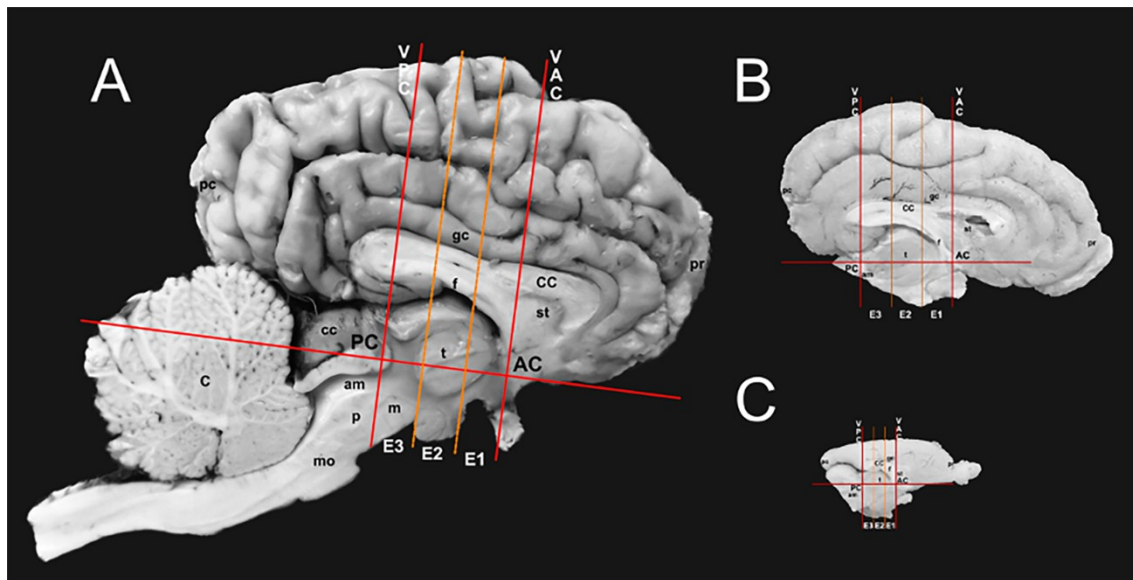

Figure 2. Talairach & Tournoux standardized coordinate system for humans and primates, modified for the histological study of the association fasciculi of cow (A), pig (B) and rabbit (C) brains. The AC point (Rostral Commissure) is located on the lower border of the commissure. The PC point (Caudal Commissure) is located on the upper

edge of the commissure. When these points join, the AC-PC line is formed; perpendicular to it, the vertical lines VAC and VPC are drawn and between them is the space E (coronal sections) which has been divided into three thirds. The parallel vertical lines are the cut lines for histological samples of the association fasciculi. Block E3 corresponds to the area of histological interest of the cingulate fasciculus, the superior longitudinal fasciculus, and the inferior longitudinal fasciculus; block E2 corresponds to the area of histological interest of the inferior occipitofrontal fasciculus and block E1 corresponds to the area of histological interest of the uncinate fasciculus.



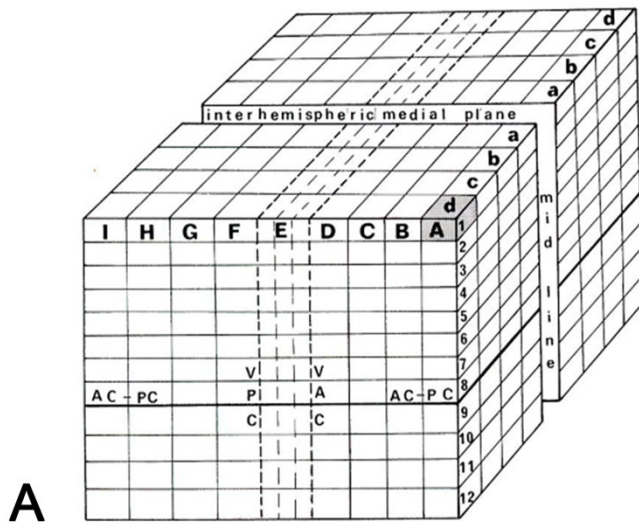

A



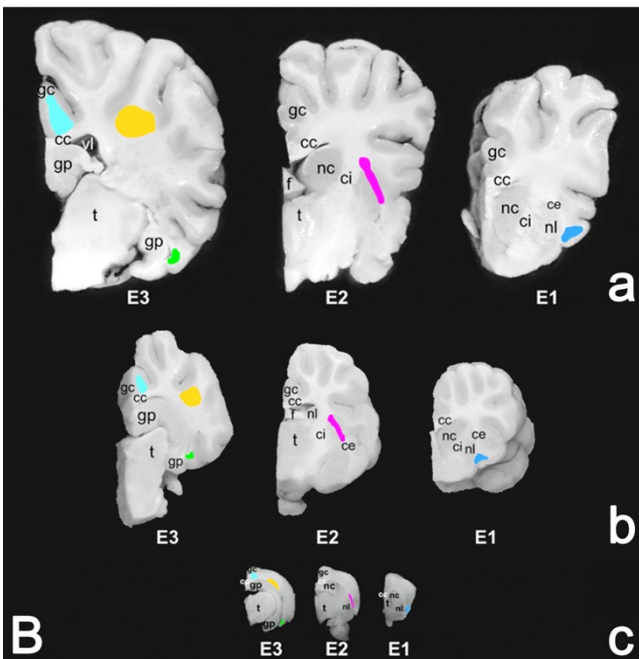

B

a

b

c

Figure 3. A. The principal planes of Talairach and Tournoux can be divided by nine coronal planes (A-I), by four sagittal planes (a-d) and by twelve horizontal planes (1-12). Regardless of the individual hemispherical sizes, each hemisphere will consist of a total of $9 \times 12 \times 4 = 432$ voxels. The relative voxel sizes of A-D, F-I, a-d and 1-12 are made at your convenience, respecting the proportions: $\frac{1}{4}$ rostral and caudal to E in the coronal plane; $\frac{1}{4}$ medially a-d in the sagittal plane; $\frac{1}{8}$ towards the dorsal of the AC-PC line in the horizontal plane; $\frac{1}{4}$ ventrally of the AC-PC line in the horizontal plane. **B.** According to the Talairach & Tournoux standardized coordinate system for the brain, the area of histological interest, for the sections of the association fasciculi, for this study would be found at the following coordinates: Light blue: Cingulate fasciculus: in the coronal E3 plane; in the sagittal plane 5-6; horizontally a. Red: Inferior occipitofrontal fasciculus: in the coronal plane E3; in the sagittal plane 6-7; in horizontal plane b-c. Green: Inferior longitudinal fasciculus: in the E3 coronal plane; in the sagittal plane 9-10; in horizontal plane b-c. Yellow: Superior longitudinal fasciculus: in the E2 coronal plane; in the sagittal plane 8-9; horizontal plane a-b. Blue: Uncinate fasciculus: in the E1 coronal plane; in the sagittal plane 9-10; in horizontal plane b-c. cc: corpus callosum; gp: gyrus parahippocampalis; gc: cingulum; st: septum telencephalic; f: fornix; t: thalamus; nc: nucleus caudatus; ci: internal capsule; ce: outer capsule; nl: nucleus lentiformis; vl: ventriculus lateralis.

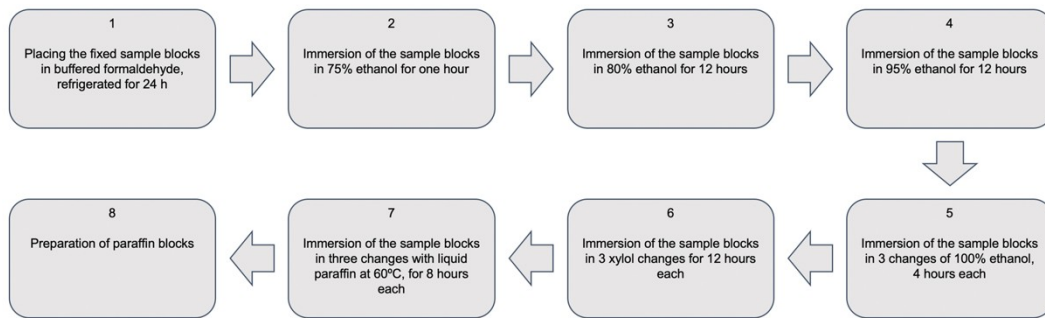

Figure 4. Paraffinization protocol for brain section samples.

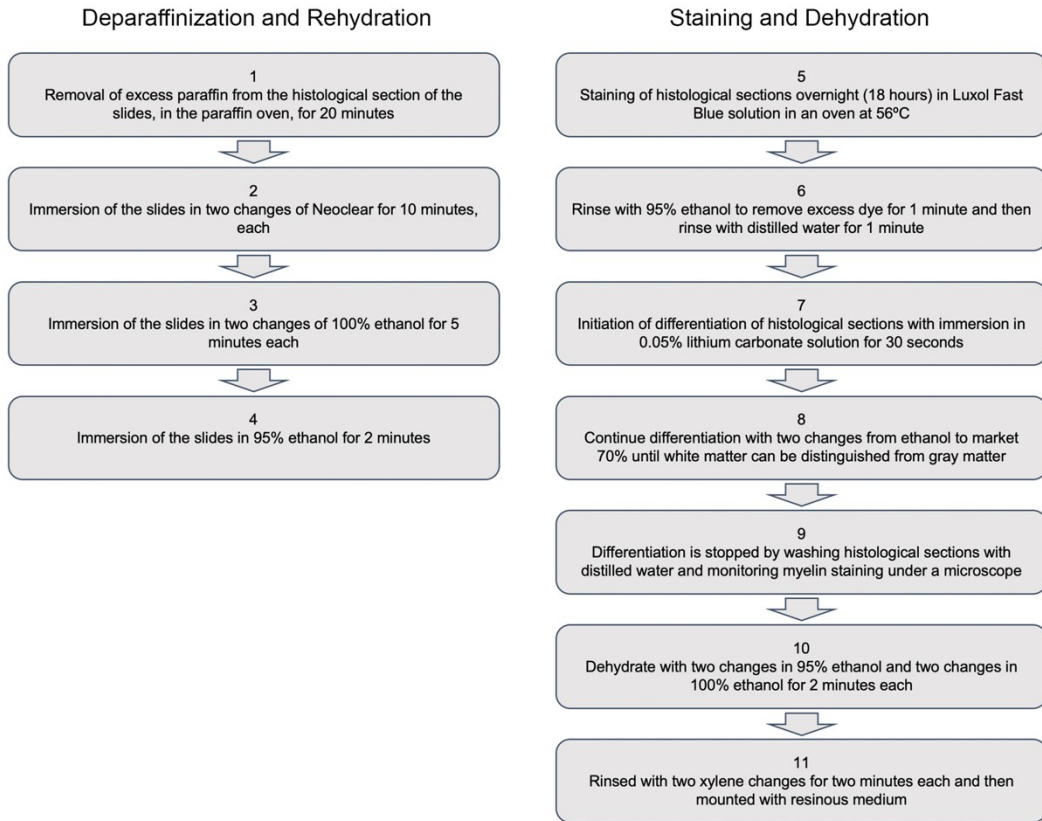

Figure 5. Protocol for deparaffinization, staining and hydration of the histological sections. Luxol Fast Blue technique was used for staining.

Figure 6. A. Photomicrograph of a histological section at 600x (objective lens 60x) of the area of interest of the pig's z cingulate fasciculus where axons (light blue color) can be seen cut transversely with their myelin sheaths (dark blue color) forming small circles your surroundings. Stain: Luxol Fast Blue. **B.** Ultramicrophotography of a histological section processed in STEM (7k), of the area of interest of the pig's cingulate fasciculus where the transversely cut myelin sheaths with black coloration (black arrowhead) can be seen forming circles around the fiber nervous (gray color). Osmium Tetroxide.

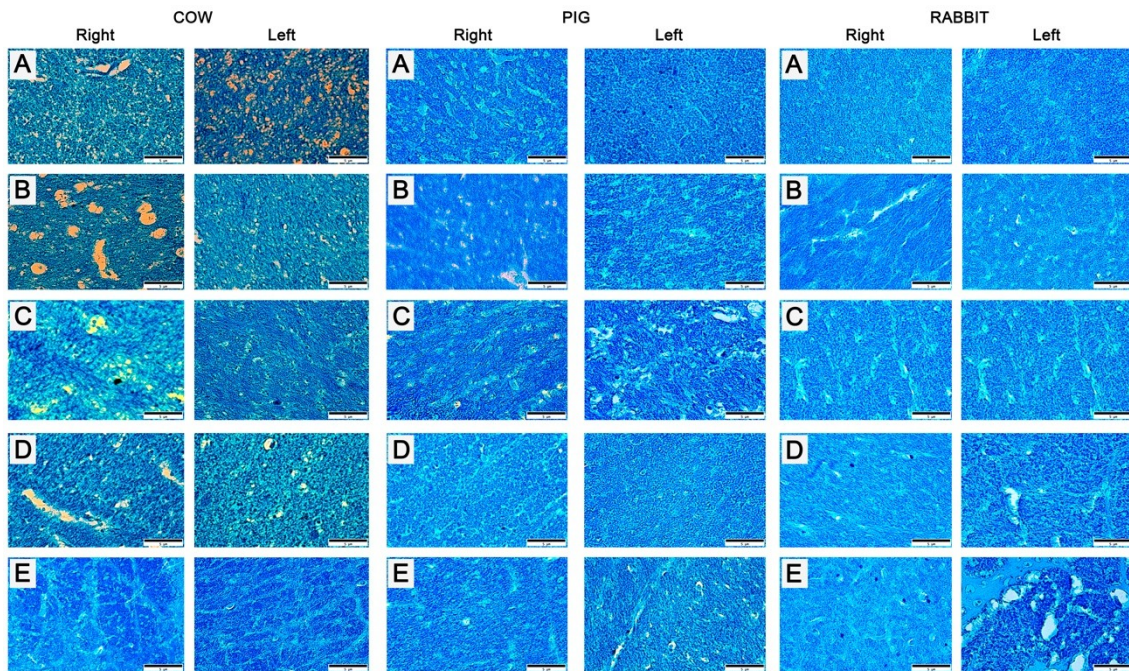

Figure 7. Cow. Microphotographs of histological sections at 600x (60x objective lens) of cow cerebral hemispheres where the myelin sheaths (of an intense blue color) can be seen surrounding the myelinated axons (of light blue color) of the fasciculi. $410 \mu\text{m}^2$ area of interest. A: Cingulate fasciculus; B: Inferior occipitofrontal fasciculus; C: inferior longitudinal fasciculus; D: Superior longitudinal fasciculus; E: uncinata fasciculus. Staining: Luxol fast blue. **Pig.** Microphotographs of histological sections at 600x (60x objective lens) of the cerebral hemispheres of pigs, where the myelin sheaths (of an intense blue color) can be seen surrounding the myelinated axons (of light blue color) of the fasciculi. $410 \mu\text{m}^2$ area of interest. A: Cingulate fasciculus; B: Inferior occipitofrontal fasciculus; C: inferior longitudinal fasciculus; D: Superior longitudinal fasciculus; E: uncinata fasciculus. Staining: Luxol fast blue. **Rabbit.** Microphotographs of histological sections at 600x (60x objective lens) of rabbit cerebral hemispheres where the myelin sheaths (of an intense blue color) can be seen surrounding the myelinated axons (of light blue color) of the fasciculi. $410 \mu\text{m}^2$ area of interest. A: Cingulate fasciculus; B: Inferior occipitofrontal fasciculus; C: inferior longitudinal fasciculus; D: Superior longitudinal fasciculus; E: uncinata fasciculus. Staining: Luxol fast blue.

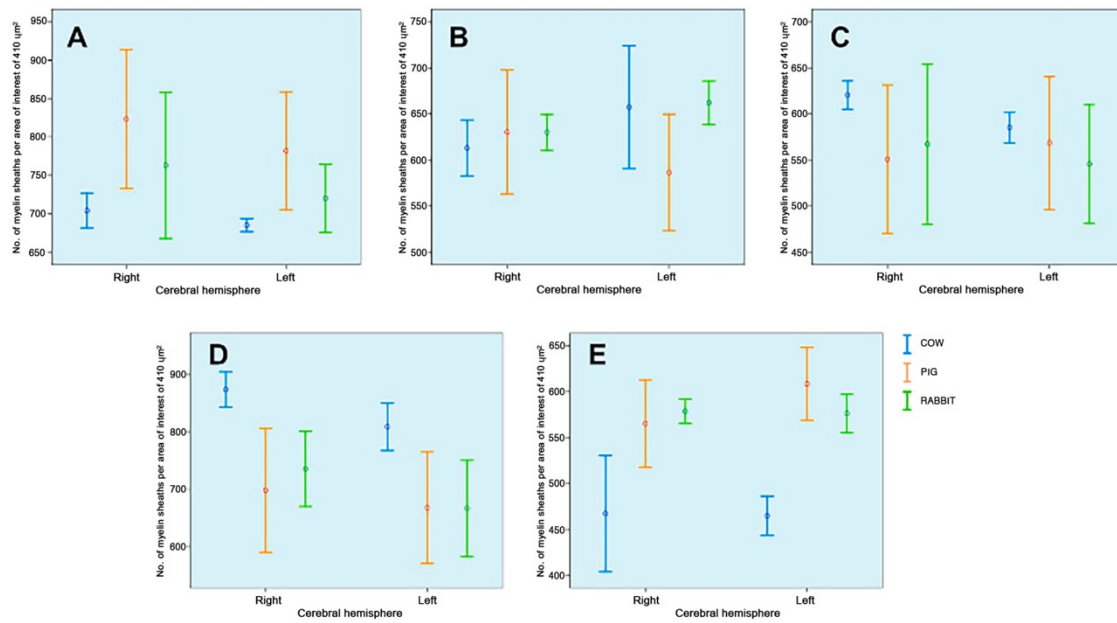

Figure 8. Comparison of the mean and 95% confidence interval of CF (A), IOFF (B), ILF (C), SLF (D) and UF (E), between the cerebral hemispheres of cow, pig, and rabbit. Statistically significant differences can be seen in the mean values of ILF and SLF myelin sheaths in cattle; and the mean values of the rabbit IOFF myelin sheaths.

Table I. Statistical values of the number of myelin sheaths per 410 μm^2 field in cross sections of the association brain fasciculi of the cow.

Fasciculus	Right hemisphere (n=5)					Left hemisphere (n=5)					p
	Mean \pm SD	S ²	Min	Max	S-W	Mean \pm SD	S ²	Min	Max	S-W	
CF	704 \pm 18.3	334.0	690	733	0.152	685 \pm 6.8	46.5	674	692	0.403	0.061
IOFF	613 \pm 24.5	602.0	592	640	0.052	657 \pm 53.9	2902.3	602	741	0.575	0.132
ILF	621 \pm 12.5	155.3	611	642	0.081	585 \pm 13.5	183.3	567	598	0.404	0.003
SLF	874 \pm 24.9	621.3	837	899	0.568	809 \pm 33.4	1113.2	774	855	0.617	0.008
UF	467 \pm 51.0	2602.2	425	547	0.279	465 \pm 17.2	295.7	445	484	0.506	0.923

Mean \pm SD: mean plus / minus standard deviations; S²: variance; S-W: Shapiro-Wilks's test; p: probability value of the comparison of means between the cerebral hemispheres. CF: cingulate fasciculus; IOFF: inferior occipitofrontal fasciculus; ILF: inferior longitudinal fasciculus; SLF: superior longitudinal fasciculus; UF: uncinata fasciculus.

Table II. Statistical values of the number of myelin sheaths per 410 μm^2 field in cross sections of the association brain fasciculi of the pig.

Fasciculus	Right hemisphere (n=5)					Left hemisphere (n=5)					p
	Mean \pm SD	S ²	Min	Max	S-W	Mean \pm SD	S ²	Min	Max	S-W	
CF	823 \pm 73.0	5331.8	698	872	0.041	782 \pm 62	3844.2	693	862	0.95	0.173
IOFF	630 \pm 54.4	2961.3	551	698	0.965	586 \pm 50.8	2585.3	531	652	0.656	0.223
ILF	551 \pm 65.0	4221.2	496	655	0.291	568 \pm 58.3	3399.3	490	631	0.748	0.664
SLF	698 \pm 87.0	7568.0	600	790	0.346	668 \pm 78.3	6136.5	584	751	0.260	0.582
UF	565 \pm 38.3	1463.7	521	611	0.380	609 \pm 32.0	1023.3	560	638	0.384	0.088

Mean \pm SD: mean plus / minus standard deviations; S²: variance; S-W: Shapiro-Wilks's test; p: probability value of the comparison of means between the cerebral hemispheres. CF: cingulate fasciculus; IOFF: inferior occipitofrontal fasciculus; ILF: inferior longitudinal fasciculus; SLF: superior longitudinal fasciculus; UF: uncinata fasciculus.

Table III. Statistical values of the number of myelin sheaths per 410 μm^2 field in cross sections of the association brain fasciculi of the rabbit.

Fasciculus	Right hemisphere (n=5)					Left hemisphere (n=5)					p
	Mean \pm SD	S ²	Min	Max	S-W	Mean \pm SD	S ²	Min	Max	S-W	
CF	763 \pm 76.8	5905.5	688	883	0.441	720 \pm 35.9	1286.0	678	768	0.922	0.290
IOFF	630 \pm 15.7	247.0	603	643	0.096	662 \pm 19.1	364.2	642	684	0.326	0.020
ILF	567 \pm 70.1	4920.7	492	661	0.733	546 \pm 52.0	2698.8	486	621	0.743	0.595
SLF	735 \pm 52.8	2789.3	684	795	0.149	667 \pm 67.6	4574.7	610	752	0.114	0.112
UF	579 \pm 10.6	113.3	569	596	0.273	576 \pm 16.9	284.2	558	594	0.258	0.795

Mean \pm SD: mean plus / minus standard deviations; S²: variance; S-W: Shapiro-Wilks's test; p: probability value of the comparison of means between the cerebral hemispheres. CF: cingulate fasciculus; IOFF: inferior occipitofrontal fasciculus; ILF: inferior longitudinal fasciculus; SLF: superior longitudinal fasciculus; UF: uncinata fasciculus.