

Ockham's Razor for a Retinal Lesion and Acromegaly and Breaking the Vicious Circle

Beata Rak-Makowska,^{1,2} Bernard Khoo,^{3,4} Piya Sen Gupta,^{1,5} P.Nicholas Plowman,⁶ Ashley B. Grossman,^{1,4} and Márta Korbonits¹

¹Centre for Endocrinology, William Harvey Research Institute, Barts and the London School of Medicine and Dentistry, Queen Mary University of London, London, UK

²Medical University of Warsaw, Department of Internal Medicine and Endocrinology, Warsaw, Poland

³Department of Endocrinology, Division of Medicine, University College London, Royal Free Hospital, London, UK

⁴NET Unit, ENETS Centre of Excellence, Royal Free Hospital, London, UK

⁵Department of Diabetes and Endocrinology, Guy's and St Thomas' NHS Foundation Trust, London, UK

⁶Department of Radiotherapy/Clinical Oncology, St. Bartholomew's Hospital, London, UK

Correspondence: Márta Korbonits, MD, PhD, Centre for Endocrinology, William Harvey Research Institute, Barts and the London School of Medicine and Dentistry, Queen Mary University of London, Charterhouse Square, London EC1M 6BQ, UK. Email: m.korbonits@qmul.ac.uk

Abstract

Acromegaly due to ectopic secretion of growth hormone-releasing hormone (GHRH) is rare. Treatment consists of surgical removal of the primary tumor, cytostatic therapy, “cold” or radioactive somatostatin analogue treatment, and medical therapy for acromegaly, if needed. A 53 year-old female had an ocular lesion noted on a routine optician visit, originally considered to be an ocular melanoma. She had a bronchial carcinoid successfully removed 22 years previously. She had acromegalic features with an enlarged pituitary gland on magnetic resonance imaging and, additionally, metastatic lesions in her bones, liver, and thyroid gland. Elevated GHRH levels (>250× upper limit of normal) suggested a metastatic lung neuroendocrine tumor secreting GHRH. Cold and radioactive somatostatin analogue therapy reduced both GHRH and insulin-like growth factor 1 (IGF-1) levels, but normalization of the biochemical markers of acromegaly was only achieved after pegvisomant was introduced. Complete control of IGF-1 was achieved, and this may have hindered the growth of the metastatic lesions as well, as the patient remains well 13 years after the diagnosis of metastatic disease and 35 years after the original lung operation. A gradual rise in prolactin levels over last 4 years was noted, which is likely due to the prolonged effect of GHRH on prolactin-secreting cells. The diagnosis of this case applied the law of parsimony from the Ockham's razor principle. We consider that breaking the vicious circle of IGF-1 feeding the metastatic tumor was key for the long-term outcome of this case.

Key Words: acromegaly, GHRH, neuroendocrine tumor, bronchial carcinoid, pegvisomant

Growth hormone-releasing hormone (GHRH)-secreting tumors are rare causes of acromegaly/gigantism [1–3]. Neuroendocrine tumors (NETs), predominantly in the lung [4–10] and pancreas [4, 9, 11–14], represent the vast majority of the cases, but the gastrointestinal tract [15, 16], thymus [17, 18], pheochromocytomas [19–21], mediastinal paragangliomas [22], teratomas [23], hypothalamic [24] or pituitary [25] gangliocytomas, diffuse B-cell lymphoma [26], and even a pituitary tumor [27] have been shown to be the source of GHRH. The majority of GHRH-secreting pancreatic NET patients have the MEN1 syndrome, some starting in childhood causing gigantism [3]. A germline *MAX* mutation has also been described with ectopic GHRH from a pheochromocytoma [28]. GHRH can be coexpressed with other neuropeptides, such as calcitonin or adrenocorticotropic hormone, in the latter cases causing both acromegaly and Cushing's syndrome [23, 29]. To date, over 90 GHRH-associated acromegaly cases have been reported in the English-language literature [22, 30].

We describe here a patient who presented with a metastatic bronchial carcinoid causing acromegaly. She has been

successfully treated to date with a “cold” and radiolabeled somatostatin analogue and a growth hormone receptor antagonist over a period of 13 years and currently remains with a good quality of life and stable disease.

Case Presentation

A 53-year-old woman was referred to an ophthalmologist due to a suspicious retinal lesion in her left eye, identified at a routine visit to her optician (Fig. 1). The suspicion of amelanotic melanoma was raised, and radiotherapy was planned. However, the orbital magnetic resonance imaging (MRI) also revealed an enlarged pituitary gland (Fig. 1). Biochemical testing showed an increased elevated bilirubin (52 µmol/L; normal range 1.71–20.5 µmol/L) and borderline raised alkaline phosphatase (145 IU/L; normal range 20–140 IU/L). Abdominal ultrasound revealed multiple liver lesions suggesting metastases, but this finding was not thought to be consistent with metastases from such a small ocular primary tumor. In addition, plain chest radiology exhibited sclerotic changes in the fifth rib and volume loss in the right hemithorax.

Received: 21 March 2022. Editorial Decision: 19 May 2022. Corrected and Typeset: 9 June 2022

© The Author(s) 2022. Published by Oxford University Press on behalf of the Endocrine Society.

This is an Open Access article distributed under the terms of the Creative Commons Attribution-NonCommercial-NoDerivs licence (<https://creativecommons.org/licenses/by-nc-nd/4.0/>), which permits non-commercial reproduction and distribution of the work, in any medium, provided the original work is not altered or transformed in any way, and that the work is properly cited. For commercial re-use, please contact journals.permissions@oup.com

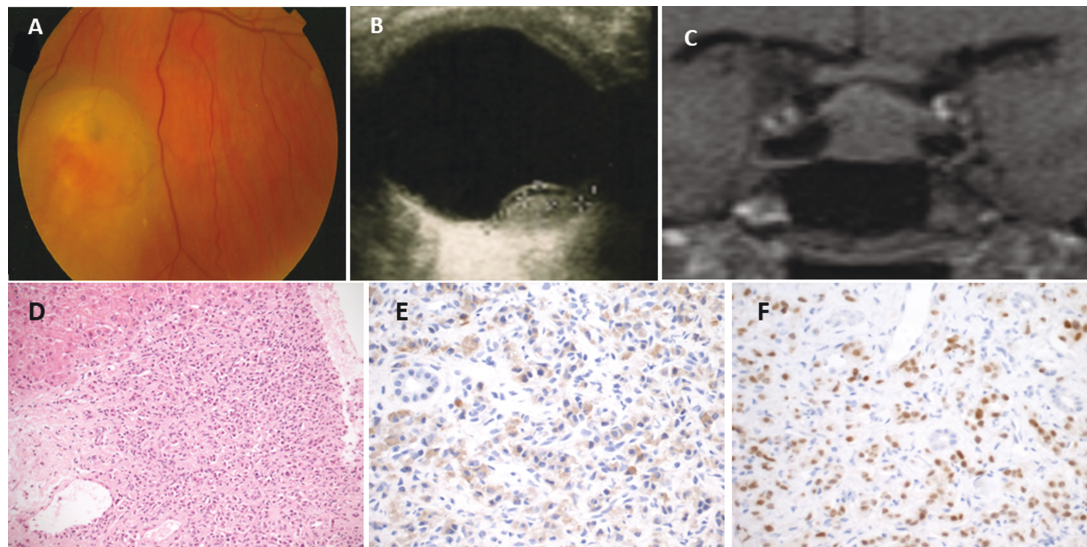

Figure 1. (A) Fundal examination in the left eye with a round pink lesion. (B) Ultrasound of the left bulb with 2.4 mm retinal elevation. (C) Coronal T1 magnetic resonance imaging image in September 2008 exhibiting an enlarged pituitary gland with hypointense signal in close distance to the optic chiasm to but not compressing the nerves. (D-F) Histopathology slides showing highly vascular neuroendocrine neoplasm favoring a lung primary origin. (D) Hematoxylin and eosin staining (20× magnification). (E) Positive immunohistochemical staining for chromogranin. (F) Positive immunohistochemical staining for thyroid transcription factor 1, suggesting the primary lung source.

The patient was referred to Oncology, where further review of her history revealed that she had had a bronchial carcinoid removed from her right lung 22 years previously. Since that time she had been in a good health. Computed tomography of the chest and the abdomen was performed, which exhibited multiple hypervascular lesions in liver, a right adrenal nodule (adenoma appearance), and sclerotic bone lesions, suggestive of metastases. Liver biopsy confirmed the presence of a highly vascular neuroendocrine neoplasm suggestive of a lung primary origin (Fig. 1) with low Ki-67 labeling index < 1% (not shown). The clinical picture was highly suggestive of a metastatic NET. At that time, however, there was clearly no evidence of neoplastic lung disease on plain chest X-ray and on chest computed tomography. No meta-iodobenzylguanidine-avid disease was observed on ^{123}I -meta-iodobenzylguanidine single-photon emission computed tomography. In the light of the diagnosis of a metastatic lung carcinoid, she was initiated on chemotherapy in 2009 with lomustine and capecitabine, but this had to be discontinued due to thrombocytopenia.

She was at that point referred to Endocrinology, where she gave a history of increased sweating, snoring, and difficulty with ring tightness and fatigue as well as increased shoe size over the preceding 3 years. Physical examination revealed striking facial and acral acromegalic features: as neither she nor her partner had noticed any obvious facial changes, these were clearly long-standing. Visual fields were full to confrontation. Endocrine testing demonstrated an elevated serum insulin-like growth factor 1 (IGF-1) level of 768 $\mu\text{g/L}$ (normal age-adjusted range, 81–225 $\mu\text{g/L}$) (Fig. 2), and a lack of GH suppression after a glucose load with a nadir GH level of 15 $\mu\text{g/L}$. Both chromogranin A and B levels were elevated (904 pmol/L, normal range < 60 pmol/L, and 171 pmol/L, normal range 150 pmol/L, respectively). Urinary 24-hour 5-hydroxyindoleacetic acid excretion was normal. Pituitary MRI showed an enlarged fossa with a homogeneous T2-hypointense content, 15.7 mm in transverse diameter (Fig. 3). Plasma GHRH was markedly elevated at 8315 ng/L (normal range < 30 ng/L, >300 ng/L indicates ectopic secretion) (Fig. 2).

An ^{111}In -radioreceptor single-photon emission computed tomography scan revealed somatostatin receptor-positive bone and liver metastatic disease with no clear signs of lung disease, while a technetium 99m-methyl diphosphonate bone scan revealed multiple metastatic bone lesions in the thorax, lumbar spine, ribs, and humerus. The patient was initiated on monthly pamidronate and 10 mg octreotide-long-acting release, the latter then being gradually increased to 30 mg/month. This reduced her IGF-1 initially from 3× upper limit of normal (ULN) to 1.2× ULN and GHRH from 277× ULN to 109× ULN. Her pituitary showed significance shrinkage.

Outcome and Follow-up

A year after the somatostatin analogue treatment was initiated her IGF-1 increased to 2× ULN (Fig. 2), and pegvisomant treatment (50 mg weekly) was started, which immediately normalized her IGF-1 level. However, to treat her underlying disease she received 3 cycles of peptide receptor radionuclide therapy with ^{90}Y -octreotide: ^{90}Y -edotreotide (Onalta, Molecular Insight Pharmaceuticals, Cambridge, MA, USA) was infused intravenously over 10 to 15 minutes in 3 individual doses of 4.4 GBq (120 mCi) administered in 6- to 9-week cycles to a total cumulative dose of 13.3 GBq (360 mCi) in 2011–2012. The first dose dramatically reduced GHRH levels from 182× ULN to 9× ULN before and after the first dose. In the subsequent years, GHRH has remained stable between 10× to 20× ULN levels, while her IGF-1 remained within or close to the normal range. Both the clinical picture and the pituitary MRI showed remission of her acromegaly. Chromogranin A and B levels also were reduced (chromogranin A from 904 to 220 pmol/L).

The combined somatostatin analogue and pegvisomant therapy allowed for good control of the secondary acromegaly (Fig. 2), with the pegvisomant dose increased to 50 mg twice weekly in 2018. Her bone and liver lesions have remained stable, while the ocular lesion shrank from the original 2.4 mm to 0.8 mm in height.

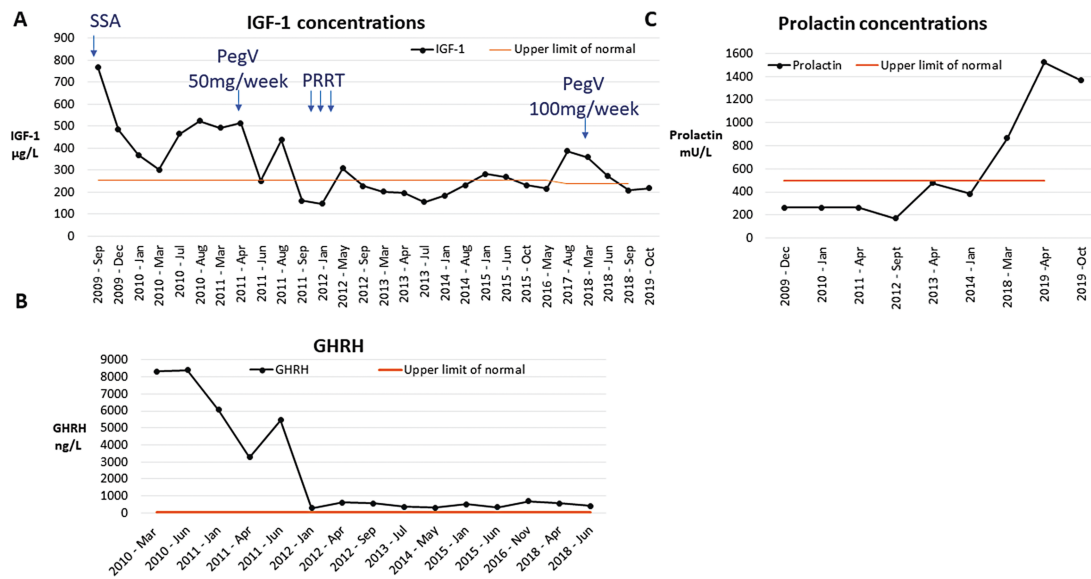

Figure 2. Insulin-like growth factor 1 (A), growth hormone-releasing hormone (B), and prolactin (C) levels since 2009. Orange lines show upper limit of normal range. Abbreviations: GHRH, growth hormone-releasing hormone; IGF-1, insulin-like growth factor; PegV, start of pegvisomant treatment; PRRT, treatment with peptide receptor radionuclide therapy; SSA, start of somatostatin analogue treatment.

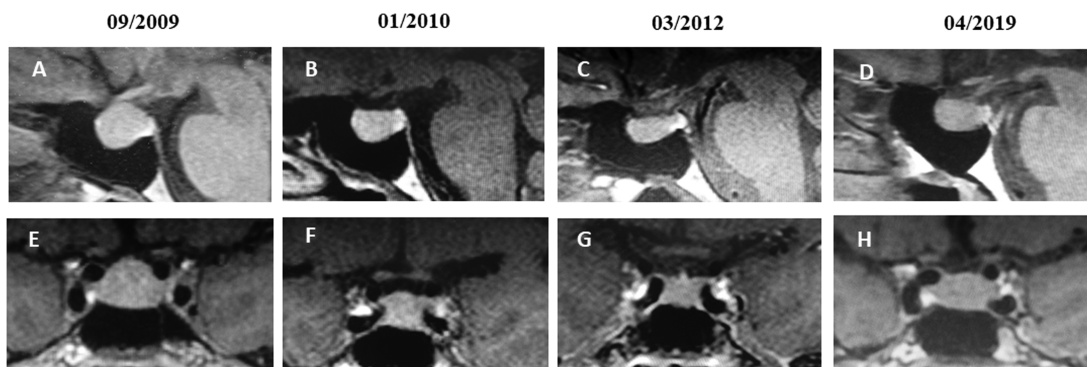

Figure 3. The magnetic resonance images of the pituitary gland exhibiting pituitary mass shrinkage in sagittal and coronal views. (A and E) Before treatment. (B and F) After somatostatin analogue treatment started. (C and G) Under treatment before increase in prolactin levels. (D and H) Under treatment with elevated prolactin levels.

While previously in the normal range, her prolactin level has gradually increased and since 2018 became abnormally high (Fig. 2). She was not taking any medication that could increase prolactin levels and had normal thyroid function. The latest MRI scan shows a pituitary gland slightly enlarged compared to 2012 (still significantly smaller than at diagnosis) and still shows hypointensity on T2 imaging (Fig. 3).

Additional Issues

- Due to the slightly elevated bilirubin but otherwise normal liver function tests we suspected Gilbert syndrome, and a homozygous *UGT1A* variant was identified. She did not develop liver enzyme elevations at the start of her pegvisomant therapy. Moreover, she was diagnosed with gallstones, before administration of “cold” somatostatin analogue, which have not progressed during treatment.
- In 2011, she has developed diabetes and is currently controlled on metformin and linagliptin. Her dyslipidemia is controlled with atorvastatin therapy. Since 2017 she has needed medication to control her blood pressure.

- She had repeated rectal and colon polyps (2010, 2014, and 2021), and a 4 cm tubulovillous sigmoid adenoma with focal high-grade dysplasia was removed in 2013, with recurrence in 2014 and 2021.
- She has chronic anemia since 1 year after her last peptide receptor radionuclide therapy dose and has lost weight gradually from 61 kg at diagnosis to 55 kg currently over the last 13 years.
- Due to increasing back pain, in 2015 she had received 30 Gy external beam palliative radiotherapy to the T3-T10 spinal lesions in 10 sessions, with good pain relief.
- In 2021 she had a 30-minute episode with memory loss and black spot on her vision. She was started on clopidogrel as a precautionary measure.

Discussion

Acromegaly due to ectopic secretion of GHRH represents <1% of all patients with acromegaly. It is usually diagnosed by the presence of acromegaly in a patient with a NET and

elevated circulating GHRH. Ectopic secretion of GHRH leads to pituitary hyperplasia manifesting either as a normal or enlarged homogeneous pituitary rather than an adenoma, sometimes with a normal MRI scan [30, 31]. Surgical removal of the NET is the optimal treatment, but any residual excess GHRH secretion can usually be treated with somatostatin analogue therapy [11, 22, 32].

The notable features of this case are the exceptionally long time (22 years) before the tumor demonstrated symptomatic recurrence (although clearly the acromegaly must have been present for many years, and the metastatic disease is likely to have been present at the time of primary lung surgery), the presenting feature of an ocular metastasis (typical of NETs [33]), the initial tumor and endocrine responses to cold and radiolabeled somatostatin analogue, long-term tumor stabilization, the emergence of hyperprolactinemia after prolonged GHRH secretion, and, finally, the use of pegvisomant in acromegaly due to a GHRH-secreting metastatic NET.

In terms of therapy, the use of somatostatin analogues is important in this context, as they are both able to inhibit GH release direct from the hyperplastic pituitary, while also, as in this case, being able to inhibit GHRH secretion from the tumor. Radiolabeled ^{90}Y -octreotide was used in 2011 to control the tumor, while currently ^{177}Lu -labeled analogues are in primary use [34]. However, over time, there was clear evidence of escape. We demonstrate here that the addition of pegvisomant to the somatostatin analogue is valuable, as it was able to control the endocrine features of the tumor and with normalizing IGF-1 potentially reducing tumor growth. This combined therapy, breaking the hypothetical vicious circle of IGF-1 feeding the tumor (Fig. 4), has produced good biochemical control of her acromegaly for the next 5 years. According to RECIST criteria, the patient has demonstrated stable disease of most liver and bone metastases (since 2009), with slight diameter reductions for a few liver lesions (visible in 2010, 2011, and 2014), as well as the detection of some new metastases in the liver (2013) and 2 in the bones (2014), which are suggestive of some disease progression. In April 2018, due to increasing levels of IGF-1,

the weekly dose of pegvisomant was doubled, again with a good biochemical response.

Another novelty of our case is also the observation of a progressive rise in prolactin associated with poorer control of acromegaly caused by the GHRH-secreting tumor. GHRH may stimulate release of prolactin secretion not only in patients with acromegaly but also in healthy individuals, especially at high doses [35-37]. Experimental data in transgenic mice support these data, as excess GHRH leads to high prolactin levels [38], while lack of GHRH results in both GH and prolactin deficiency [39]. We believe that the prolonged GHRH stimulation has caused a slow trophic effect on lactotroph cells, and over the years, this has led to slow-rising prolactin levels and some re-enlargement of the gland.

Recent data suggest that patients with pituitary hyperplasia due to a GHRH-secreting tumor show a hypointense T2-weighted MRI signal, which can normalize when GHRH levels return to normal [40]. Our case, with a hypointense T2 signal both at diagnosis and more recently when the GHRH level is still 10× ULN, supports this observation.

William of Ockham, a Franciscan philosopher, theologian, political writer, and a late scholastic thinker from the 13th century, established principle of Ockham's razor (also spelled Occam's razor), called the "law of economy" or "law of parsimony" (*Lex parsimoniae*). He suggested that "entities are not to be multiplied beyond necessity." In our case, the multiple abnormalities in this patient—an ocular lesion, enlarged pituitary gland, acromegalic physical appearance, elevated IGF-1, and multiple metastasis with a history of lung operation—can all be explained by a single disease, hence fitting Ockham's principle perfectly (Fig. 5).

In conclusion, we have presented a patient with a bronchial carcinoid who represented 22 years later with an ocular metastasis and was found to have clinical acromegaly, widespread metastatic disease, and grossly elevated levels of GHRH. The prolonged high GHRH levels resulted in a modest prolactin rise over the course of the disease. She was treated with somatostatin analogue injections, radiolabeled octreotide, and, eventually, pegvisomant, with long-term control of both her NET and acromegaly.

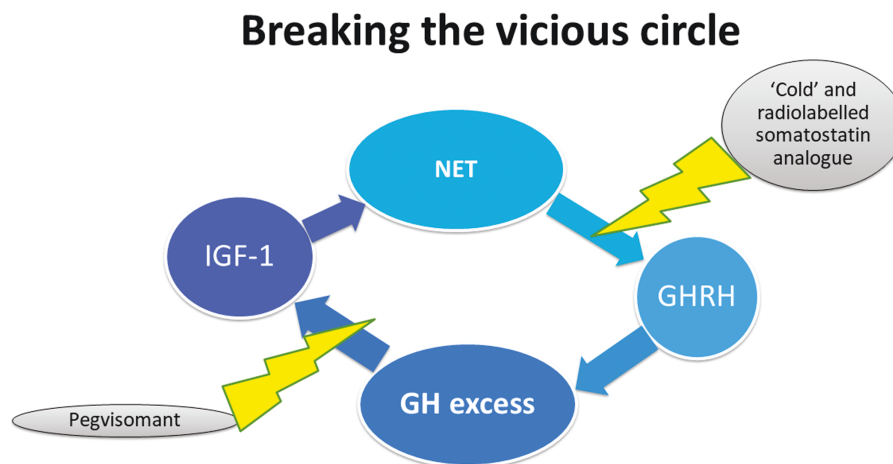

Figure 4. We hypothesize that high insulin-like growth factor 1 (IGF-1) is supporting tumor growth in this case; therefore, reducing tumor burden with cold and radiolabeled somatostatin analogues and reducing IGF-1 levels with pegvisomant helps to break the vicious circle. Abbreviations: GH, growth hormone; GHRH, growth hormone-releasing hormone; IGF-1, insulin-like growth factor; NET, neuroendocrine tumor.

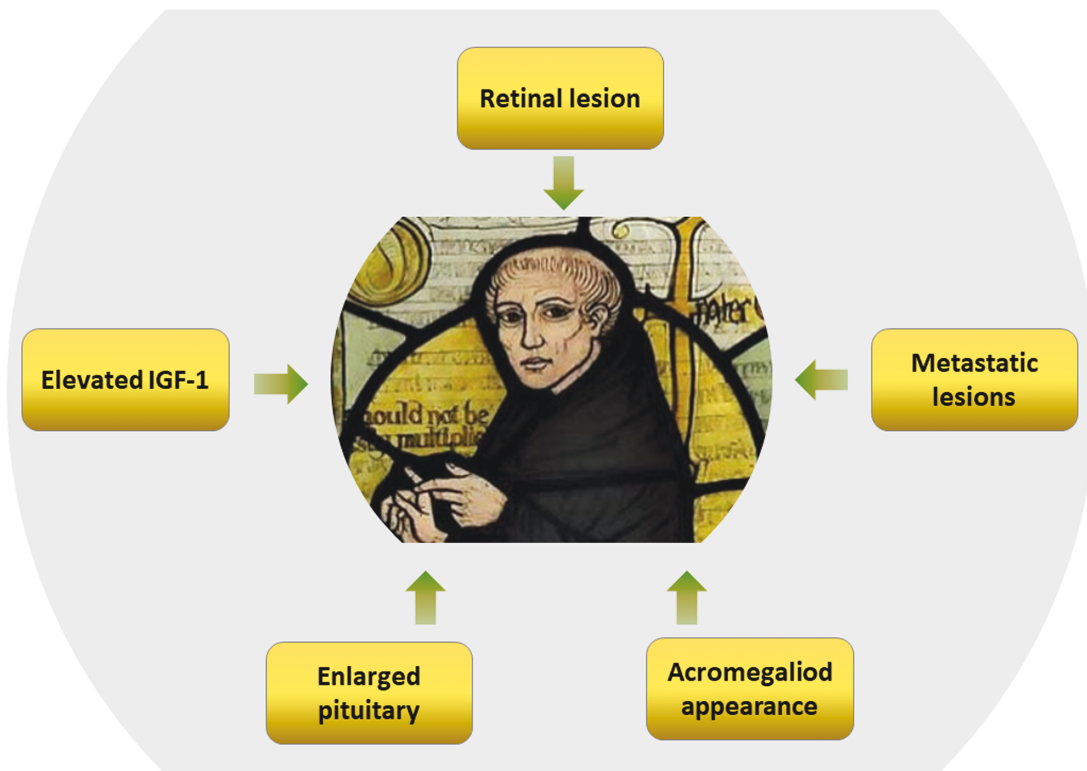

Figure 5. Ockham's razor—multiple presenting abnormalities are unified by a single diagnosis representing the law of parsimony. The image of Sir William of Ockham was adapted from Britannica (<https://www.britannica.com/topic/Occams-razor>).

Acknowledgments

We are grateful for Prof Francois Bonneville for the review of the MRI images. We are grateful for Pfizer to provide pegvisomant on a compassionate basis for the initial treatment of this patient. We are grateful to the patient, who gave written consent to be included into our clinical study with local Ethics Committee permission and has given full consent to publish her case history.

Funding

This manuscript was prepared during the internship obtained by B.R. as part of financing the doctoral scholarship ETIUDA from the National Science Centre of Poland UMO-2018/28/T/NZ5/00304.

Disclosures

M.K. has received lecture fees from Ipsen, Novartis, Recordati, and Pfizer and grant support from Pfizer. The other authors have nothing to disclose.

Data Availability

Original data generated and analyzed during this study are included in this published article or in the data repositories listed in the references.

References

1. Sassolas G, Chayvialle JA, Partensky C, *et al*. Acromegaly, clinical expression of the production of growth hormone releasing factor in pancreatic tumors. *Ann Endocrinol (Paris)*. 1983;44(6):347-354.
2. Thorner MO, Rivier J, Speiss J. Human pancreatic tumor growth hormone-releasing factor selectively stimulates growth hormone secretion in man. *Lancet*. 1983;321(8314-8315):24-28.
3. Srirangam Nadhamuni V, Iacovazzo D, Evanson J, *et al*. GHRH secretion from a pancreatic neuroendocrine tumor causing gigantism in a patient with MEN1. *Endocrinol Diabetes Metab Case Rep*. 2021;2021(1):20-0208.
4. Biermasz NR, Smit JW, Pereira AM, Frolich M, Romijn JA, Roelfsema F. Acromegaly caused by growth hormone-releasing hormone-producing tumors: long-term observational studies in three patients. *Pituitary*. 2007;10(3):237-249. doi:10.1007/s11102-007-0045-7
5. Butler PW, Cochran CS, Merino MJ, Nguyen DM, Schrupp DS, Gorden P. Ectopic growth hormone-releasing hormone secretion by a bronchial carcinoid tumor: clinical experience following tumor resection and long-acting octreotide therapy. *Pituitary*. 2012;15(2):260-265. doi:10.1007/s11102-010-0226-7
6. Mai M, Tonjes A, Trantakis C, Wittekind C, Stumvoll M, Fuhrer D. Hirsutism and multinodular goiter in a 40-year-old female watchmaker. *Internist (Berl)*. 2013;54(9):1137-1140. doi:10.1007/s00108-013-3351-3
7. Rojo Alvaro J, Pineda Arribas JJ, Anda Apinaniz E, Perez Garcia L, Lafita Tejedor J, Forga Llenas L. Ectopic acromegaly due to a bronchial carcinoid. *An Sist Sanit Navar*. 2013;36(3):563-567. doi:10.4321/s1137-66272013000300022
8. Cheung KK, Chow FC, Lo AW. "Open-and-close" pituitary surgery in an acromegalic man presenting with excessive sweatiness. *BMJ Case Rep*. 2016;2016:bcr2016215183. <https://casereports.bmj.com/content/2016/bcr-2016-215183.info>
9. Kyriakakis N, Trouillas J, Dang MN, *et al*. Diagnostic challenges and management of a patient with acromegaly due to ectopic growth hormone-releasing hormone secretion from a bronchial carcinoid tumour. *Endocrinol Diabetes Metab Case Rep*. 2017;2017:16-0104. <https://www.ncbi.nlm.nih.gov/pmc/articles/PMC5292981/>
10. Stelmachowska-Banas M, Glogowski M, Vasiljevic A, Raverot V, Raverot G, Zgliczynski W. Ectopic acromegaly due to growth

- hormone-releasing hormone secretion from bronchial carcinoid causing somatotroph hyperplasia and partial pituitary insufficiency. *Pol Arch Intern Med.* 2019;129(3):208-210.
11. Garby L, Caron P, Claustrat F, *et al.* Clinical characteristics and outcome of acromegaly induced by ectopic secretion of growth hormone-releasing hormone (GHRH): a French nationwide series of 21 cases. *J Clin Endocrinol Metab.* 2012;97(6):2093-2104. doi:10.1210/jc.2011-2930
 12. Saleem TF, Santhanam P, Hamoudeh E, Hassan T, Faiz S. Acromegaly caused by growth hormone releasing hormone (GHRH) secreting tumor in multiple endocrine neoplasia (MEN-1). *W V Med J.* 2012;108(2):26-30.
 13. Sala E, Ferrante E, Verrua E, *et al.* Growth hormone-releasing hormone-producing pancreatic neuroendocrine tumor in a multiple endocrine neoplasia type 1 family with an uncommon phenotype. *Eur J Gastroenterol Hepatol.* 2013;25(7):858-862. doi:10.1097/MEG.0b013e32835f433f
 14. Zornitzki T, Rubinfeld H, Lysy L, *et al.* pNET co-secreting GHRH and calcitonin: ex vivo hormonal studies in human pituitary cells. *Endocrinol Diabetes Metab Case Rep.* 2016;2016(1):150134. doi:10.1530/EDM-15-0134
 15. Leveston SA, McKeel DW Jr, Buckley PJ, *et al.* Acromegaly and Cushing's syndrome associated with a foregut carcinoid tumor. *J Clin Endocrinol Metab.* 1981;53(4):682-689. doi:10.1210/jcem-53-4-682
 16. Colak Ozbey N, Kapran Y, Bozboru A, Erbil Y, Tascioglu C, Asa SL. Ectopic growth hormone-releasing hormone secretion by a neuroendocrine tumor causing acromegaly: long-term follow-up results. *Endocr Pathol.* 2009;20(2):127-132. doi:10.1007/s12022-009-9067-1
 17. Jansson J-O, Svensson J, Bengtsson B-A, *et al.* Acromegaly and Cushing's syndrome due to ectopic production of GHRH and ACTH by a thymic carcinoid tumour: in vitro responses to GHRH and GHRP-6. *Clin Endocrinol (Oxf).* 1998;48(2):243-250.
 18. Boix E, Pico A, Pinedo R, Aranda I, Kovacs K. Ectopic growth hormone-releasing hormone secretion by thymic carcinoid tumour. *Clin Endocrinol (Oxf).* 2002;57(1):131-134. doi:10.1046/j.1365-2265.2002.01535.x
 19. Roth KA, Wilson DM, Eberwine J, *et al.* Acromegaly and pheochromocytoma: a multiple endocrine syndrome caused by a plurihormonal adrenal medullary tumor. *J Clin Endocrinol Metab.* 1986;63(6):1421-1426. doi:10.1210/jcem-63-6-1421
 20. Vieira Neto L, Taboada GF, Correa LL, *et al.* Acromegaly secondary to growth hormone-releasing hormone secreted by an incidentally discovered pheochromocytoma. *Endocr Pathol.* 2007;18(1):46-52. doi:10.1007/s12022-007-0006-8
 21. Mumby C, Davis JR, Trouillas J, Higham CE. Pheochromocytoma and acromegaly: a unifying diagnosis. *Endocrinol Diabetes Metab Case Rep.* 2014;2014(1):140036. doi:10.1530/EDM-14-0036
 22. Ghazi AA, Amirbaigloo A, Dezfooli AA, *et al.* Ectopic acromegaly due to growth hormone releasing hormone. *Endocrine.* 2013;43(2):293-302. doi:10.1007/s12020-012-9790-0
 23. Babiker T, Kyrodinou E, Berney DM, Gurnell M, Drake WM, Brooke A. Acromegaly and Cushing's syndrome caused by a neuroendocrine tumor arising within a sacrococcygeal teratoma. *Clin Case Rep.* 2017;5(11):1768-1771. doi:10.1002/ccr3.1148
 24. Asa SL, Scheithauer BW, Bilbao JM, *et al.* A case for hypothalamic acromegaly: a clinicopathological study of six patients with hypothalamic gangliocytomas producing growth hormone-releasing factor. *J Clin Endocrinol Metab.* 1984;58(5):796-803.
 25. Teramoto S, Tange Y, Ishii H, Goto H, Ogino I, Arai H. Mixed gangliocytoma-pituitary adenoma containing GH and GHRH co-secreting adenoma cells. *Endocrinol Diabetes Metab Case Rep.* 2019;2019(1):19-0099.
 26. Ravindra VM, Raheja A, Corn H, *et al.* Primary pituitary diffuse large B-cell lymphoma with somatotroph hyperplasia and acromegaly: case report. *J Neurosurg.* 2017;126(5):1725-1730. doi:10.3171/2016.5.JNS16828
 27. Matsuno A, Katakami H, Sanno N, *et al.* Pituitary somatotroph adenoma producing growth hormone (GH)-releasing hormone (GHRH) with an elevated plasma GHRH concentration: a model case for autocrine and paracrine regulation of GH secretion by GHRH. *J Clin Endocrinol Metab.* 1999;84(9):3241-3247. doi:10.1210/jcem.84.9.6008
 28. Seabrook AJ, Harris JE, Velosa SB, *et al.* Multiple endocrine tumors associated with germline MAX mutations: multiple endocrine neoplasia type 5? *J Clin Endocrinol Metab.* 2021;106(4):1163-1182. doi:10.1210/clinem/dgaa957
 29. Tadokoro R, Sato S, Otsuka F, *et al.* Metastatic pancreatic neuroendocrine tumor that progressed to ectopic adrenocorticotrophic hormone (ACTH) syndrome with growth hormone-releasing hormone (GHRH) production. *Intern Med.* 2016;55(20):2979-2983. doi:10.2169/internalmedicine.55.6827
 30. Borson-Chazot F, Garby L, Raverot G, Claustrat F, Raverot V, Sassolas G. Acromegaly induced by ectopic secretion of GHRH: a review 30 years after GHRH discovery. *Ann Endocrinol (Paris).* 2012;73(6):497-502. doi:10.1016/j.ando.2012.09.004
 31. Sano T, Asa SL, Kovacs K. Growth hormone-releasing hormone-producing tumors: clinical, biochemical, and morphological manifestations. *Endocr Rev.* 1988;9(3):357-373. doi:10.1210/edrv-9-3-357
 32. Lack EE, Harris GB, Eraklis AJ, Vawter GF. Primary bronchial tumors in childhood. A clinicopathologic study of six cases. *Cancer.* 1983;51(3):492-497. doi:10.1002/1097-0142(19830201)51:3<492::aid-cnrcr2820510322>3.0.co;2-w
 33. Isidori AM, Kaltsas G, Frajese V, *et al.* Ocular metastases secondary to carcinoid tumors: the utility of imaging with [(123)I] meta-iodobenzylguanidine and [(111)In]DTPA pentetate. *J Clin Endocrinol Metab.* 2002;87(4):1627-1633. doi:10.1210/jcem.87.4.8407
 34. Strosberg JR, Caplin ME, Kunz PL, *et al.* (177)Lu-Dotatate plus long-acting octreotide versus high dose long-acting octreotide in patients with midgut neuroendocrine tumours (NETTER-1): final overall survival and long-term safety results from an open-label, randomised, controlled, phase 3 trial. *Lancet Oncol.* 2021;22(12):1752-1763.
 35. Gelato MC, Pescovitz OH, Cassarola F, Loriaux L, Merriam GR. Dose-response relationships for the effects of growth hormone-releasing factor (1-44)-NH₂ in young adult men and women. *J Clin Endocrinol Metab.* 1984;59(2):197-201.
 36. Losa M, Schopohl J, König A, Müller OA, von Werder K. Growth hormone (GH) and prolactin responses to repetitive administration of GH-releasing hormone in acromegaly. *J Clin Endocrinol Metab.* 1986;63(2):475-480. doi:10.1210/jcem-63-2-475
 37. Watanobe H, Tamura T. A re-evaluation of the prolactin-releasing activity of growth hormone-releasing hormone in acromegaly in vivo. *Neuropeptides.* 1995;28(2):73-78. doi:10.1016/0143-4179(95)90078-0
 38. Asa SL, Kovacs K, Stefanescu L, *et al.* Pituitary adenomas in mice transgenic for growth hormone-releasing hormone. *Endocrinology.* 1992;131(5):2083-2089. doi:10.1210/endo.131.5.1425411
 39. Le Tissier PR, Carmignac DF, Lilley S, *et al.* Hypothalamic growth hormone-releasing hormone (GHRH) deficiency: targeted ablation of GHRH neurons in mice using a viral ion channel transgene. *Mol Endocrinol.* 2005;19(5):1251-1262. doi:10.1210/me.2004-0223
 40. Potorac J, Bonneville JF, Daly AF, *et al.* MRI characteristics of the pituitary gland in acromegaly due to ectopic GHRH secretion from a neuroendocrine tumor: detailed analysis of 30 cases. *J Clin Endocrinol Metab.* Published May 4, 2022;dgac274. doi:10.1210/clinem/dgac274. Online ahead of print