# Journal of Mind and Medical Sciences

Volume 9 | Issue 1 Article 9

2022

# The benign mimickers of carcinoma on breast MRI

Irmak Durur-Subasi

Istanbul Medipol University, International Faculty of Medicine, isubasi@medipol.edu.tr

Adem Karaman

Ataturk University, School of Medicine, Department of Radiology, Erzurum, Turkey

Elif Demirci

Ataturk University, School of Medicine, Department of Pathology, Erzurum, Turkey

Sare Sipal

Ataturk University, School of Medicine, Department of Pathology, Erzurum, Turkey

Mufide Nuran Akcay

Ataturk University, School of Medicine, Department of General Surgery, Erzurum, Turkey

Follow this and additional works at: https://scholar.valpo.edu/jmms



Part of the Oncology Commons, Radiology Commons, and the Surgery Commons

#### **Recommended Citation**

Durur-Subasi, Irmak; Karaman, Adem; Demirci, Elif; Sipal, Sare; and Akcay, Mufide Nuran (2022) "The benign mimickers of carcinoma on breast MRI," Journal of Mind and Medical Sciences: Vol. 9: lss. 1, Article 9.

DOI: 10.22543/7674.91.P96101

Available at: https://scholar.valpo.edu/jmms/vol9/iss1/9

This Review Article is brought to you for free and open access by ValpoScholar. It has been accepted for inclusion in Journal of Mind and Medical Sciences by an authorized administrator of ValpoScholar. For more information, please contact a ValpoScholar staff member at scholar@valpo.edu.

https://scholar.valpo.edu/jmms/ https://proscholar.org/jmms/

ISSN: 2392-7674

# The benign mimickers of carcinoma on breast MRI

Irmak Durur-Subasi<sup>1,2\*</sup>, Adem Karaman<sup>2</sup>, Elif Demirci<sup>3</sup>, Sare Sipal<sup>3</sup>, Mufide Nuran Akcay<sup>4</sup>

- <sup>1</sup>Istanbul Medipol University, International Faculty of Medicine, Department of Radiology, Istanbul, Turkey
- <sup>2</sup>Ataturk University, School of Medicine, Department of Radiology, Erzurum, Turkey
- <sup>3</sup>ATATURK UNIVERSITY, SCHOOL OF MEDICINE, DEPARTMENT OF PATHOLOGY, ERZURUM, TURKEY
- <sup>4</sup>Ataturk University, School of Medicine, Department of General Surgery, Erzurum, Turkey

#### ABSTRACT

The similarity between benign and malignant pathologies on magnetic resonance imaging (MRI) and a wide-ranging variability of the lesions from benign proliferative changes to invasive breast carcinoma cause a lower and wide-ranging specificity of breast MRI relative to its surpass sensitivity.

A wide range of tissue components such as the skin, the adipose tissue, vascular and neural tissues, connective tissues, glandular tissues, ducts, and muscle tissues are found here all together.

This pictorial review was aimed at deliberating benign mimickers of breast carcinoma on MRI and trying to call attention to the overlapping and distinctive features.

# 

Category: Review

Received: December 08, 2021 Accepted: January 14, 2022 Published: April 10, 2022

#### Keywords:

breast tumors, breast carcinoma, breast, magnetic resonance imaging

# \*Corresponding author:

Irmak Durur-Subasi

Istanbul Medipol University, International Faculty of Medicine, Department of Radiology, Istanbul, Turkey

E-mail: isubasi@medipol.edu.tr

### Introduction

Magnetic resonance imaging (MRI) reaches a very high sensitivity in the detection of invasive breast cancer due to the typical appearance of malignant tumors, contrast kinetics and improved anatomic detail of the MRI with its high spatial resolution and the contrast-to-noise ratio. Contrary to the high sensitivity of MRI, the specificity is considered to be lower depending on several influences. One of them is the similarity of imaging findings between benign and malignant breast lesions. The wide variety of the lesions can contribute to this issue [1,2].

This pictorial review focuses on the nearness of benign breast pathologies to primary breast carcinoma in terms of MRI findings. Many of the lesions can be recognized only histologically.

# Discussion

Adenomyoepithelioma

Adenomyoepithelioma arises from both myoepithelial and epithelial cells of the breast lobules and ducts. Most

cases of the tumors are of benign origin. Benign adenomyoepitheliomas can display all suspicious features of breast carcinoma such as spiculated margins, a round shape, a fast enhancement, and a plateau kinetic pattern on the MRI [1] (Figure 1). The precise diagnosis can be made by biopsy only. The mitosis number by histopathology defines the exact malignant or benign characteristics of the lesion.

#### Amyloidosis

Amyloidosis of the breast is the accumulation of serum amyloid and it can be primary or secondary. Primary amyloidosis is idiopathic and the secondary one is triggered by a primary inflammatory pathology. The last one is the most seen form. Amyloidosis may be clinically a subtle or a stiff mass, along with extensive painfulness, and a peau d'orange look could also be seen. On the MRI, the tubular lesions, low T1, and high T2-short tau inversion recovery (STIR) signal, no enhancement, some weak marginal late enhancement can all be encountered [2]. The bizarre appearances can be appreciated as suspicious findings and the diagnosis is made by means of the histopathologic examination (Figure 2).

To cite this article: Irmak Durur-Subasi, Adem Karaman, Elif Demirci, Sare Sipal, Mufide Nuran Akcay. The benign mimickers of carcinoma on breast MRI. *J Mind Med Sci.* 2022;9(1):96-101. doi: 10.22543/7674.91.P96101

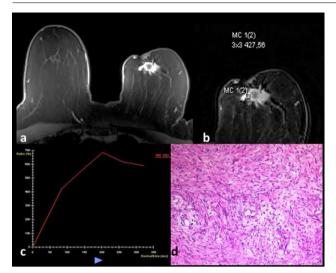

**Figure 1** (a-d). A 55-year-old female patient with adenomyoepithelioma. A spiculated subareolar mass at the left breast (a). It causes nipple retraction and parenchymal distortion and contains central necrosis. The kinetic analysis shows the wash-out pattern (b, c). Although these findings are compatible with the BI-RADS category 5 lesion, the histopathological examination shows the benign spindle cell type adenomyoepithelioma (d).

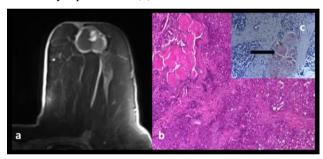

**Figure 2** (a-c). A 48-year-old female patient with invasive papillary carcinoma. Post-contrast T1 weighed image shows a complex cystic mass at the subareolar region of the left breast (a). An enhancing nodule is seen at the anterolateral part of the tumors and the lateral component has an intense content. The wall of the tumor is also enhancing. Histopathology shows invasive papillary carcinoma and amyloid accumulation in the tumor (b). The arrow shows a Congo red positive area (A-HEX200 and B-Congo-RedX200) (c).

# Angiolipoma

The breast angiolipoma is a rare lesion and contains mature adipose tissue and capillary vasculatures [3]. The peripheral enhancement and the rapid washout pattern due to peripherally located capillary vasculatures can cause suspicious appearances [3]. Lesions can be differentiated from breast carcinomas and angiosarcomas by means of histopathology only.

# Apocrine Metaplasia

Apocrine metaplasia is composed of distended epithelial cells with abundant pink cytoplasm and round uniform nuclei with noticeable nucleoli. It can be realized

in benign and malignant breast pathologies and it is a common histopathological finding in MRI-detected breast lesions [4]. Apocrine metaplasia improves the contrast enrichment, T2 brightness, and diffusion restriction [4] (Figure 3). Apocrine metaplasia frequently exists in the epithelial covering of cysts in gross cystic disease and it may be linked with painfulness and irregular nodularity that vary during the menstrual cycle.

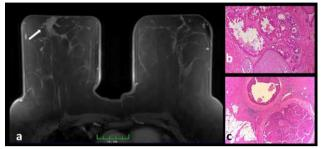

**Figure 3** (a-c). A 33-year-old female patient with apocrine metaplasia and atypical ductal hyperplasia. A palpable abnormality and no suspicious findings on the ultrasonography lead to an advanced evaluation by means of MRI. An irregular, minimally enhancing, superficially located, asymmetrical glandular intensity (arrow) at the outer part of the right breast has been detected (a). The histopathological analysis shows apocrine metaplasia and atypical ductal hyperplasia (b, c).

#### **Breast Abscesses**

Breast abscesses are complications of the infectious or inflammatory processes. Its irregular morphology, peripheral and intense enhancement pattern, suspicious plateau or wash-out kinetics, diffusion characteristics may lead to misinterpretation. It is vital to evaluate MRIs from this perspective. Necrotic debris and viscosity within the abscess cavity, fibroblastic inflammatory proliferation and inflammatory cell migration within the abscess wall can show diffusion restriction [5] (Figure 4). The clinical scenario, the treatment response, and the histopathologic examination will help make the final diagnosis.

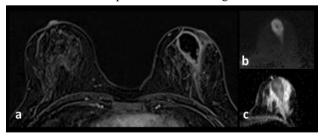

**Figure 4** (a-c). Breast abscess on the left side. Peripheral enhancement, irregular internal borders, central necrosis (a), and diffusion restriction are seen (b, c).

# Diabetic Mastopathy

This tumor-like proliferation of fibrous tissue is an occasional condition and it mostly affects patients with Type I diabetes. On imaging studies, it may simulate carcinoma by parenchymal distortion and spiculated boundaries [6]. No enhancement, slight heterogeneous

enhancement, patchy or diffuse homogeneous enhancement, a gradual kinetic pattern could also be encountered.

#### Fat Necrosis

Fat necrosis can mimic malignancy on MRI with irregular borders, parenchymal distortion, peripheral enhancement, and wash-out kinetic patterns. A relevant clinical history, the central fatty portion, the "black hole" finding can be considered an accurate diagnosis. However, typical features not always come across and biopsy may be necessary.

#### Fibroadenoma and Fibroadenoma-related Conditions

Fibroadenoma is a mostly detected benign lesion after fibrocystic changes. The myxoid fibroadenoma is generally a circumscribed, T2-hyperintense mass with unenhancing septations (Figure 5). The enhancement pattern may be fast and robust and generally progressive [7]. The suspicious plateau or washout enhancement patterns can be faced as well. The centrifugal progression of enhancement from the center to the periphery may be misunderstood as an irregular mass in the early phases [7,8]. The degree of fibrosis in fibroadenomas can affect the amount of enhancement. Fibrosis can cause a weak or partial enhancement (Figure 6). This type of fibroadenomas may be more prominent on conventional sequences, can show bizarre appearances on contrast-enhanced images, and requires synchronized evaluation of both conventional sequences and contrast-enhanced images.

Fibroadenomas with infarction or mastopathy may cause suspicious imaging findings and may require biopsy (Figure 7).

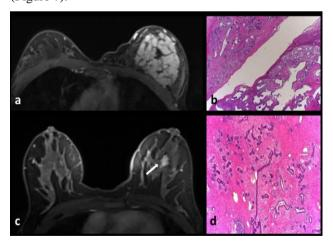

**Figure 5** (a-d). A 21-year-old woman with a giant fibroadenoma Post-contrast T1-weighed image shows a circumscribed, intensely enhancing mass with nonenhancing septations (a) The histopathologic examination reveals fibroadenoma having a benign phyllodes component (H-E x100) (b) A 28-year-old patient with a left central irregular mass (arrow) (c) and histopathologic analysis reveal benign fibroadenoma (H-E x100) (d).

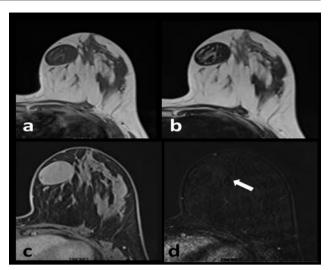

**Figure 6** (a-d). A 43-year-old female patient with fibroadenoma. The mass is located at the inner part of the left breast, heterogeneously hypointense on both T1 (a) and T2 (b), which shows vague enhancement (c, d).

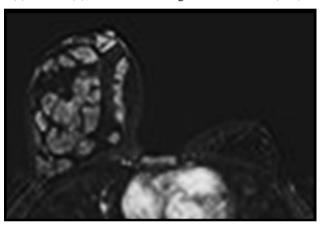

**Figure 7**. An 18-year-old female patient with huge fibroadenoma. The mass fully occupies and enlarges the right breast. The normally appearing left breast is small in size.

# Fibrocystic Changes

The fibrocystic breast has a wide-ranging spectrum of morphology and kinetics on the MRI, with a mass lesion or a non-mass like regional enhancing lesion or a focus. Regular, lobulated, or spiculated margins, suspicious kinetics with wash-out or plateau patterns, heterogeneous and homogeneous enhancement can all be seen and biopsy may be required [9].

#### **Fibromatosis**

Fibromatosis of the breast is a benign fibroblastic disease with no metastatic possibility, but a high propensity to relapse. The mass is isointense to muscle on T1-weighed images and heterogeneously hypo-iso-hyperintense on T2. The bright areas can be correlated with the prominent myxoid change, and the low-intensity area is correlated with condensed collagenous matter. The kinetic pattern has a generally benign progression [10,11]. The lesions are typically irregular.

#### Juvenile Papillomatosis

Juvenile papillomatosis (Swiss cheese disease) is an occasional, benign, and proliferative disease. It has been reported to be associated with carcinoma in up to 15% of the cases. The MRI findings of juvenile papillomatosis are multiple, bilateral, well-bordered complex cystic breast masses, cystic ductal dilatations with thick, nodular ductal walls, and clusters of solid lesions (Figure 8). The dynamic evaluation shows continuous and plateau patterns [12].

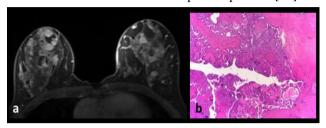

**Figure 8** (a, b). A 26-year-old patient with juvenile papillomatosis. Complex cystic lesions and multiple nodules are seen (a). The histopathologic examination confirms the diagnosis (H-E x100) (b).

### Idiopathic Granulomatous Mastitis

It can be seen as a mass lesion or a non-mass-like enhancement on MRI. Irregular and spiculated contours, homogenous-heterogeneous-rim enhancement can all be seen [13,14] (Figure 9). Lesions can display both non-suspicious and suspicious kinetic patterns. Diffusion restriction is seen.

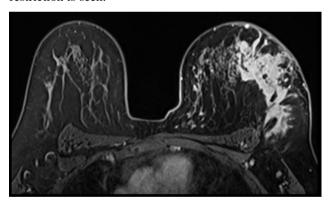

**Figure 9.** A 38-year-old woman with idiopathic granulomatous mastitis. A swollen left breast. Regional intense enhancement is seen in the outer part. Subtle skin alterations are seen.

The MRI will reveal skin edema, skin abscess, fistula tracts, parenchymal edema, necrosis-abscess, dilated-enhanced canals with intense contents, and lymphadenopathy. Advanced MRI findings have been described for idiopathic granulomatous mastitis. The T1 perfusions on the MRI findings of the disease are similar to those of malignant lesions [15].

# Intraductal Papilloma-Intraductal Papillomatosis

Papillary breast lesions comprise a heterogeneous group and consists of a fibrovascular center,

myoepithelium layer and outer cuboidal or columnar epithelium. Papillary lesions are classified as papillomas (solitary intraductal papilloma, multiple papillomas, papillomatosis, and juvenile papillomatosis), sclerosing papillary lesions, intraductal papillary carcinomas and invasive papillary carcinomas.

Solitary intraductal papillomas are usually located in the retroareolar region. On the MRI, an enhancing nodule, uniform enhancement, irregular morphology, washout, or plateau kinetics can be encountered. Intraductal papillomatosis or multiple intraductal papillomas arise from the terminal ductal lobular units and hence are generally peripherally located in the breast. They are usually associated with atypia, preinvasive, or invasive carcinoma. In addition to the suspicious findings of solitary papilloma, intraductal papillomatosis can show complex cystic morphology, non-mass like enhancement, and ductal wall enhancement patterns.

### Intramammary Lymph Node

Intramammary lymph nodes generally have a wash-out kinetic pattern and diffusion restriction. Therefore, they must be differentiated from malignant nodules. Additionally, they are potential sites of locoregional spread for ipsilateral breast carcinoma [16].

#### Lactating Adenoma

Lactating adenomas are rare tumors and they usually exist as breast lumps in pregnancy or lactation. Morphologically, they are identical to fibroadenomas. However, they may contain milk-filled branching ducts. Histologically, cells with a vacuolated cytoplasm surrounding the secretory lobules of lactating adenoma or milk cause T1-hyperintensity. The lactating adenoma may look bright on T1, T2, and STIR. Secretory lobules show rigorous enhancement like lactational changes and may show a wash-out pattern, possibly due to augmented vascular properties [16] (Figure 10).

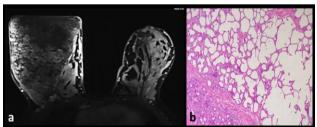

**Figure 10** (a, b). A 36-year-old with lactating adenoma. A huge mass enlarged during pregnancy. The mass fills and enlarges the right breast. After delivery, the surgical excision and the histopathology of the lesion are consistent with the diagnosis.

### Phyllodes tumors

Generally, a Phyllodes tumor has analogous imaging characteristics to a fibroadenoma. A tumor's size  $\geq 3$  cm, irregular configuration, micro-lobulated boundaries,

intense enhancement, and necrosis on the MRI were suggestive of phyllodes tumors [17] (Figure 11). A histopathological analysis should be performed.

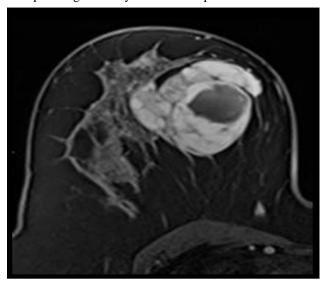

**Figure 11**. A 45-year-old female patient with a phyllodes tumor. The huge mass shows macrolobulated contours and central necrosis.

#### Pseudoangiomatous stromal hyperplasia

Pseudoangiomatous stromal hyperplasia (PASH) is a benign disease of the breast showing a complex web of slit-like spaces lined by slender spindle cells in stromal hyperplasia. A focal or segmental clumped enhancement, and irregular masses can be encountered [18].

# Unilateral Lactation

The lactational breast changes are the increase in glandular tissue size, diffuse T2 signal rise, fast early enhancement, an early plateau (Figure 12). MRI findings may be confused with infection, inflammation, or inflammatory carcinoma [19].

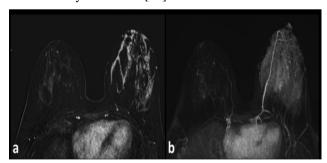

**Figure 12** (a-b). Unilateral lactation causes the intense enhancement of the left breast on post-contrast T1 weighed image (a) and maximum intensity projection (b).

# Sclerosing Adenosis

Sclerosing adenosis is a benign proliferative condition of the terminal duct lobular units characterized by an increased number of acini and their glands. A wash-out kinetic pattern has been reported [20].

Surgery and Radiotherapy

Post-radiation changes of edematous changes at the breast skin and parenchyma have been described. A postsurgical seroma also shrinks and architectural distortion and fibrosis remain. Stability in these findings usually occurs within 3 years after the treatment [21,22].

# **Conclusions**

As a result, the breast can host many benign, borderline or malignant lesions. These lesions may mimic one another, perhaps due to their origin or their similar natures, or our imaging technology. Today, in this environment where an increase in the incidence of breast cancer is observed, it seems important to carefully evaluate the MRI, an advanced imaging that is able to refer patients to biopsy when necessary.

# Conflict of interest disclosure

There are no known conflicts of interest in the publication of this article. The manuscript was read and approved by all authors.

# Compliance with ethical standards

Any aspect of the work covered in this manuscript has been conducted with the ethical approval of all relevant bodies and that such approvals are acknowledged within the manuscript. Ethics approval and consent to participate: 03.07.2014-12.

# Acknowledgments

The education of a physician continues throughout lifetime. I have to thank my professors, assistants, and patients who have trained me on this path. In these COVID-19 days, everything is for life, everything is for humanity. Dr. IDS

# Author contribution statement

IDS, AK, ED, SS, MNA drafted and revised the manuscript, provided exemplar cases and prepared the figures, read and approved the final manuscript.

# References

- Ruiz-Delgado ML, López-Ruiz JA, Eizaguirre B, Saiz A, Astigarraga E, Fernández-Temprano Z. Benign adenomyoepithelioma of the breast: imaging findings mimicking malignancy and histopathological features. *Acta Radiol*. 2007 Feb;48(1):27-9. doi: 10.1080/02841850601080432
- O'Brien J, Aherne S, McCormack O, Jeffers M, McInerney D. MRI features of bilateral amyloidosis of breast. *Breast J.* 2013;19(3):338-9. doi: 10.1111/tbj.12110

- 3. Killian JK, Merino M, Bondy C, Bakalov V, Chow C. MRI of angiolipoma of the breast in Turner's syndrome. *AJR Am J Roentgenol*. 2004 Dec;183(6):1843-4. doi: 10.2214/ajr.183.6.01831843
- Gao Y, Dialani V, DeBenedectis C, Johnson N, Brachtel E, Slanetz P. Apocrine Metaplasia Found at MR Biopsy: Is There Something to be Learned? *Breast* J. 2017 Jul;23(4):429-435. doi: 10.1111/tbj.12755
- Durur-Subasi I, Durur-Karakaya A, Karaman A, Seker M, Demirci E, Alper F. Is the necrosis/wall ADC ratio useful for the differentiation of benign and malignant breast lesions? *Br J Radiol*. 2017 May;90(1073): 20160803. doi: 10.1259/bjr.20160803
- Accurso A, Della Corte GA, Rocco N, Varone V, Buonaiuto R, Compagna R, Tari DU, Amato B, Riccardi A. Unusual breast lesion mimicking cancer: diabetic mastopathy. *Int J Surg*. 2014;12 Suppl 1:S79-82. doi: 10.1016/j.ijsu.2014.05.048
- 7. Kuhl CK. Concepts for differential diagnosis in breast MR imaging. *Magn Reson Imaging Clin N Am*. 2006 Aug;14(3):305-28, v. doi: 10.1016/j.mric.2006.07.002
- 8. Lazar AL, Vulturar R, Fodor A, et al. The molecular mechanisms linking metabolic syndrome to endometrial and breast cancers. *J Mind Med Sci.* 2021; 8(2):167-178. doi: 10.22543/7674.82.P167178
- Chen JH, Nalcioglu O, Su MY. Fibrocystic change of the breast presenting as a focal lesion mimicking breast cancer in MR imaging. *J Magn Reson Imaging*. 2008 Dec;28(6):1499-505. doi: 10.1002/jmri.21455
- 10. Xu Y, Liu P, Lu H, Zhang S, Zhu Y. Imaging manifestation of mammary fibromatosis. *Breast J*. 2013 Nov-Dec;19(6):673-5. doi: 10.1111/tbj.12188
- Gurushantappa Yalagachin, Nishanth Lakshmikantha, Sanjay B. Mashal. Prevalence of nodular goiter in patients with breast diseases. *J Clin Invest Surg.* 2020; 5(2):91-95. doi: 10.25083/2559.5555/5.2/91.95
- Durur-Subasi I, Alper F, Akcay MN, Demirci E, Gundogdu C. Magnetic resonance imaging findings of breast juvenile papillomatosis. *Jpn J Radiol*. 2013 Jun;31(6):419-23. doi: 10.1007/s11604-013-0197-5
- 13. Durur-Subasi I. DW-MRI of the breast: a pictorial review. *Insights Imaging*. 2019 Jun 3;10(1):61. doi: 10.1186/s13244-019-0745-3

- 14. van Oers H, Schlebusch L. Indicators of psychological distress and body image disorders in female patients with breast cancer. *J Mind Med Sci.* 2020;7(2):179-187. doi: 10.22543/7674.72.P179187
- Ucar EA, Durur-Subasi I, Yilmaz KB, Arikok AT, Hekimoglu B. Quantitative perfusion parameters of benign inflammatory breast pathologies: A descriptive study. *Clin Imaging*. 2020 Dec;68:249-256. doi: 10.1016/j.clinimag.2020.08.024
- 16. Durur-Subasi I, Durur-Karakaya A, Alper F, Karaman A, Kılıc RM, Sipal S, Demirci E, Akcay MN. Breast lesions with high signal intensity on T1-weighted MR images. *Jpn J Radiol*. 2013 Oct;31(10):653-61. doi: 10.1007/s11604-013-0239-z
- 17. Duman L, Gezer NS, Balcı P, Altay C, Başara I, Durak MG, Sevinç AI. Differentiation between Phyllodes Tumors and Fibroadenomas Based on Mammographic Sonographic and MRI Features. *Breast Care (Basel)*. 2016 Apr;11(2):123-7. doi: 10.1159/000444377
- 18. Jones KN, Glazebrook KN, Reynolds C. Pseudoangiomatous stromal hyperplasia: imaging findings with pathologic and clinical correlation. *AJR Am J Roentgenol*. 2010 Oct;195(4):1036-42. doi: 10.2214/AJR.09.3284
- Marinescu SA, Bejinariu CG, Şapte E, Marinaş MC, Giuglea C. Complications related to breast reconstruction after mastectomy using multiple surgical techniques - a national and international comparative analysis. *Rom J Morphol Embryol*. 2019;60(1):87-93.
- 20. Motofei IG. Biology of cancer; from cellular and molecular mechanisms to developmental processes and adaptation. *Semin Cancer Biol.* 2021 Oct 23:S1044-579X(21)00253-4. doi: 10.1016/j.semcancer.2021.10.003
- 21. Andrei CA, Scăunaşu RV, Simionescu AA, Burcoş T, Lupuşoru MD, Lica G. The incidence of haemorrhagic and thrombo-embolic events after breast cancer surgery in patients treated with pharmacological thromboprophylaxis. *J Clin Invest Surg*. 2019;4(1):10-18. doi: 10.25083/2559.5555/4.1/10.18
- 22. Miricescu D, Diaconu CC, Stefani C, Stanescu AMA, Totan A, Rusu IR, et al. The Serine/Threonine Protein Kinase (Akt)/ Protein Kinase B (PkB) Signaling Pathway in Breast Cancer. *J Mind Med Sci.* 2020;7(1): 34-39. doi: 10.22543/7674.71.P3439