World Journal of *Clinical Cases*

World J Clin Cases 2021 December 26; 9(36): 11122-11508





Published by Baishideng Publishing Group Inc

W J C C World Journal of Clinical Cases

Contents

Thrice Monthly Volume 9 Number 36 December 26, 2021

REVIEW

11122 Diet and microbiome in the beginning of the sequence of gut inflammation Ceballos D, Hernández-Camba A, Ramos L

MINIREVIEWS

11148 Stem cell therapy: A promising treatment for COVID-19

Zheng ZX

ORIGINAL ARTICLE

Case Control Study

- 11156 Association between serum Sestrin2 level and diabetic peripheral neuropathy in type 2 diabetic patients Mao EW, Cheng XB, Li WC, Kan CX, Huang N, Wang HS, Hou NN, Sun XD
- 11165 Plasma brain natriuretic peptide, platelet parameters, and cardiopulmonary function in chronic obstructive pulmonary disease

Guo HJ, Jiang F, Chen C, Shi JY, Zhao YW

Retrospective Cohort Study

Analysis of the incidence and influencing factors of hyponatremia before ¹³¹I treatment of differentiated 11173 thyroid carcinoma

Cao JJ, Yun CH, Xiao J, Liu Y, Wei W, Zhang W

Retrospective Study

11183 Cognitive magnetic resonance imaging-ultrasound fusion transperineal targeted biopsy combined with randomized biopsy in detection of prostate cancer

Pang C, Wang M, Hou HM, Liu JY, Zhang ZP, Wang X, Zhang YQ, Li CM, Zhang W, Wang JY, Liu M

Nomogram based on inflammation-related markers for predicting survival of patients undergoing 11193 hepatectomy for hepatocellular carcinoma

Pu T, Li ZH, Jiang D, Chen JM, Guo Q, Cai M, Chen ZX, Xie K, Zhao YJ, Liu FB

- 11208 Association of frailty with in-hospital outcomes in elderly patients with heart failure Kang YP, Chen LY, Zhu JJ, Liu WX, Ma CS
- 11220 COVID-19 pandemic and exacerbation of ulcerative colitis Suda T, Takahashi M, Katayama Y, Tamano M
- 11228 Surgical perspectives of symptomatic omphalomesenteric duct remnants: Differences between infancy and beyond

Kang A, Kim SH, Cho YH, Kim HY



World Journal of Clinical Cases					
Contents Thrice Monthly Volume 9 Number 36 December 26, 20					
11237	Clustering cases of Chlamydia psittaci pneumonia mimicking COVID-19 pneumonia				
	Zhao W, He L, Xie XZ, Liao X, Tong DJ, Wu SJ, Liu J				
11248	Sodium nitroprusside injection immediately before balloon inflation during percutaneous coronary intervention				
	Yu Y, Yang BP				
11255	Machine learning approach to predict acute kidney injury after liver surgery				
	Dong JF, Xue Q, Chen T, Zhao YY, Fu H, Guo WY, Ji JS				
11265	Application effect for a care bundle in optimizing nursing of patients with severe craniocerebral injury				
	Gao Y, Liao LP, Chen P, Wang K, Huang C, Chen Y, Mou SY				
	Clinical Trials Study				
11276	Influence of pontic design of anterior fixed dental prosthesis on speech: A clinical case study				
	Wan J, Cai H, Wang T, Chen JY				
	Observational Study				
11285	Real-world data on the infliximab biosimilar CT-P13 (Remsima®) in inflammatory bowel disease				
	Huguet JM, Cortés X, Bosca-Watts MM, Aguas M, Maroto N, Martí L, Amorós C, Paredes JM				
11300	Correlation of periodontal inflamed surface area with glycemic status in controlled and uncontrolled type 2 diabetes mellitus				
	Anil K, Vadakkekuttical RJ, Radhakrishnan C, Parambath FC				
11311	Audiological characteristics and exploratory treatment of a rare condition of acute-otitis-media-associated sudden sensorineural hearing loss				
	Cao X, Yi HJ				
11320	Yield of testing for micronutrient deficiencies associated with pancreatic exocrine insufficiency in a clinical setting: An observational study				
	Jalal M, Campbell JA, Tesfaye S, Al-Mukhtar A, Hopper AD				
	Prospective Study				
11330	Birthing ball on promoting cervical ripening and its influence on the labor process and the neonatal blood gas index				
	Shen HC, Wang H, Sun B, Jiang LZ, Meng Q				
	CASE REPORT				
11338	Mucormycosis - resurgence of a deadly opportunist during COVID-19 pandemic: Four case reports				
	Upadhyay S, Bharara T, Khandait M, Chawdhry A, Sharma BB				
11346	Ductal breast carcinoma metastasized to the rectum: A case report and review of the literature				
	Ban B, Zhang K, Li JN, Liu TJ, Shi J				



World Journal of Clinical Cases					
Contents Thrice Monthly Volume 9 Number 36 December 26, 202					
11355	De Garengeot hernia with avascular necrosis of the appendix: A case report				
	Yao MQ, Yi BH, Yang Y, Weng XQ, Fan JX, Jiang YP				
11362	Mature mediastinal bronchogenic cyst with left pericardial defect: A case report				
	Zhu X, Zhang L, Tang Z, Xing FB, Gao X, Chen WB				
11369	Difficulties in diagnosing anorectal melanoma: A case report and review of the literature				
	Apostu RC, Stefanescu E, Scurtu RR, Kacso G, Drasovean R				
11382	Solid pseudopapillary neoplasm of the pancreas in a young male with main pancreatic duct dilatation: A case report				
	Nakashima S, Sato Y, Imamura T, Hattori D, Tamura T, Koyama R, Sato J, Kobayashi Y, Hashimoto M				
11392	Acute myocardial infarction in a young man with ankylosing spondylitis: A case report				
	Wan ZH, Wang J, Zhao Q				
11400	Acute appendicitis complicated by mesenteric vein thrombosis: A case report				
	Yang F, Guo XC, Rao XL, Sun L, Xu L				
11406	Inguinal endometriosis: Ten case reports and review of literature				
	Li SH, Sun HZ, Li WH, Wang SZ				
11419	Dramatic response to immunotherapy in an epidermal growth factor receptor-mutant non-small cell lung cancer: A case report				
	Li D, Cheng C, Song WP, Ni PZ, Zhang WZ, Wu X				
11425	Three-dimensional inlay-guided endodontics applied in variant root canals: A case report and review of literature				
	Yan YQ, Wang HL, Liu Y, Zheng TJ, Tang YP, Liu R				
11437	Ectopic pregnancy implanted under the diaphragm: A rare case report				
	Wu QL, Wang XM, Tang D				
11443	Ear ischemia induced by endovascular therapy for arteriovenous fistula of the sigmoid sinus: A case report				
	Li W, Zhang SS, Gao XR, Li YX, Ge HJ				
11448	Giant schwannoma of thoracic vertebra: A case report				
	Zhou Y, Liu CZ, Zhang SY, Wang HY, Nath Varma S, Cao LQ, Hou TT, Li X, Yao BJ				
11457	Severe digital ischemia coexists with thrombocytopenia in malignancy-associated antiphospholipid syndrome: A case report and review of literature				
	Chen JL, Yu X, Luo R, Liu M				
11467	Rare spontaneous extensive annular intramural esophageal dissection with endoscopic treatment: A case report				
	Hu JW, Zhao Q, Hu CY, Wu J, Lv XY, Jin XH				

Carta	World Journal of Clinical			
Conter	Thrice Monthly Volume 9 Number 36 December 26, 2021			
11475	Mucinous cystic neoplasm of the liver: A case report			
	Yu TY, Zhang JS, Chen K, Yu AJ			
11482	Retroperitoneal parasitic fetus: A case report			
	Xia B, Li DD, Wei HX, Zhang XX, Li RM, Chen J			
11487	De novo mutation loci and clinical analysis in a child with sodium taurocholate cotransport polypeptide deficiency: A case report			
	Liu HY, Li M, Li Q			
11495	Surgery for hepatocellular carcinoma with tumor thrombosis in inferior vena cava: A case report			
	Zhang ZY, Zhang EL, Zhang BX, Zhang W			
	LETTER TO THE EDITOR			

Advantages and issues of concern regarding approaches to peripheral nerve block for total hip 11504 arthroplasty

Crisci M, Cuomo A, Forte CA, Bimonte S, Esposito G, Tracey MC, Cascella M



Contents

Thrice Monthly Volume 9 Number 36 December 26, 2021

ABOUT COVER

Editorial Board Member of World Journal of Clinical Cases, Moises Rodriguez-Gonzalez, MD, Adjunct Professor, Senior Researcher, Department of Pediatric Cardiology, Hospital Universitario Puerta del Mar, Cadiz 11009, Spain. doctormoisesrodriguez@gmail.com

AIMS AND SCOPE

The primary aim of World Journal of Clinical Cases (WJCC, World J Clin Cases) is to provide scholars and readers from various fields of clinical medicine with a platform to publish high-quality clinical research articles and communicate their research findings online.

WJCC mainly publishes articles reporting research results and findings obtained in the field of clinical medicine and covering a wide range of topics, including case control studies, retrospective cohort studies, retrospective studies, clinical trials studies, observational studies, prospective studies, randomized controlled trials, randomized clinical trials, systematic reviews, meta-analysis, and case reports.

INDEXING/ABSTRACTING

The WJCC is now indexed in Science Citation Index Expanded (also known as SciSearch®), Journal Citation Reports/Science Edition, Scopus, PubMed, and PubMed Central. The 2021 Edition of Journal Citation Reports® cites the 2020 impact factor (IF) for WJCC as 1.337; IF without journal self cites: 1.301; 5-year IF: 1.742; Journal Citation Indicator: 0.33; Ranking: 119 among 169 journals in medicine, general and internal; and Quartile category: Q3. The WJCC's CiteScore for 2020 is 0.8 and Scopus CiteScore rank 2020: General Medicine is 493/793.

RESPONSIBLE EDITORS FOR THIS ISSUE

Production Editor: Ji-Hong Liu; Production Department Director: Xu Guo; Editorial Office Director: Jin-Lei Wang.

NAME OF JOURNAL	INSTRUCTIONS TO AUTHORS	
World Journal of Clinical Cases	https://www.wjgnet.com/bpg/gerinfo/204	
ISSN	GUIDELINES FOR ETHICS DOCUMENTS	
ISSN 2307-8960 (online)	https://www.wjgnet.com/bpg/GerInfo/287	
LAUNCH DATE	GUIDELINES FOR NON-NATIVE SPEAKERS OF ENGLISH	
April 16, 2013	https://www.wjgnet.com/bpg/gerinfo/240	
FREQUENCY	PUBLICATION ETHICS	
Thrice Monthly	https://www.wjgnet.com/bpg/GerInfo/288	
EDITORS-IN-CHIEF	PUBLICATION MISCONDUCT	
Bao-Gan Peng	https://www.wjgnet.com/bpg/gerinfo/208	
EDITORIAL BOARD MEMBERS	ARTICLE PROCESSING CHARGE	
https://www.wjgnet.com/2307-8960/editorialboard.htm	https://www.wjgnet.com/bpg/gerinfo/242	
PUBLICATION DATE December 26, 2021	STEPS FOR SUBMITTING MANUSCRIPTS https://www.wjgnet.com/bpg/GerInfo/239	
COPYRIGHT	ONLINE SUBMISSION	
© 2021 Baishideng Publishing Group Inc	https://www.f6publishing.com	

© 2021 Baishideng Publishing Group Inc. All rights reserved. 7041 Koll Center Parkway, Suite 160, Pleasanton, CA 94566, USA E-mail: bpgoffice@wjgnet.com https://www.wjgnet.com



W J C C World Journal of Clinical Cases

Submit a Manuscript: https://www.f6publishing.com

World J Clin Cases 2021 December 26; 9(36): 11448-11456

DOI: 10.12998/wjcc.v9.i36.11448

ISSN 2307-8960 (online)

CASE REPORT

Giant schwannoma of thoracic vertebra: A case report

Yu Zhou, Chao-Zong Liu, Shan-Yong Zhang, Hao-Yu Wang, Swastina Nath Varma, Lan-Qing Cao, Ting-Ting Hou, Xin Li, Bao-Jin Yao

ORCID number: Yu Zhou 0000-0002-3065-4625; Chao-Zong Liu 0000-0002-9854-4043; Shan-Yong Zhang 0000-0002-8576-9999; Hao-Yu Wang 0000-0002-3513-7037; Swastina Nath Varma 0000-0002-9449-8772; Lan-Qing Cao 0000-0002-2946-6053; Ting-Ting Hou 0000-0001-9010-2147; Xin Li 0000-0003-0553-0767; Bao-Jin Yao 0000-0002-7542-1585.

Author contributions: Zhou Y, Zhang SY and Yao BJ designed the study; Cao LQ and Li X collected the data; Zhou Y drafted the manuscript; Hou TT performed patient follow-up; Nath Varma S, Wang HY and Liu CZ edited the manuscript; Zhang SY and Yao BJ contributed equally to this work; all authors have read and approved the manuscript.

Informed consent statement: The patient agreed her medical records and images to be published. A written informed consent was obtained from the patient.

Conflict-of-interest statement: No conflict of interest exists in the submission of this manuscript.

CARE Checklist (2016) statement: The authors have read the CARE Checklist (2016), and the manuscript was prepared and revised according to the CARE Checklist (2016).

Supported by the TCM Clinical

Yu Zhou, College of Traditional Chinese Medicine, Changchun University of Chinese Medicine, Changchun 130000, Jilin Province, China

Chao-Zong Liu, Hao-Yu Wang, Swastina Nath Varma, Division of Surgery and Interventional Science, University College London, Royal National Orthopaedic Hospital, London Stanmore HA7 4LP, United Kingdom

Shan-Yong Zhang, Ting-Ting Hou, Department of Spinal Surgery, The Second Affiliated Hospital of Jilin University, Changchun 130000, Jilin Province, China

Lan-Qing Cao, Department of Pathology, The Second Affiliated Hospital of Jilin University, Changchun 130041, Jilin Province, China

Xin Li, Bao-Jin Yao, Jilin Ginseng Academy, Changchun University of Chinese Medicine, Changchun 130000, Jilin Province, China

Corresponding author: Bao-Jin Yao, PhD, Professor, Jilin Ginseng Academy, Changchun University of Chinese Medicine, No. 1035 Boshuo Road, Jingyue National High-tech Industrial Development Zone, Changchun 130000, Jilin Province, China. baojin.yao1983@yahoo.com

Abstract

BACKGROUND

It is relatively rare for schwannomas to invade bone, but it is very rare for a large mass to form concurrently in the paravertebral region. Surgical resection is the only effective treatment. Because of the extensive tumor involvement and the many important surrounding structures, the tumor needs to be fully exposed. Most of the tumors are completely removed by posterior combined open-heart surgery to relieve spinal cord compression, restore the stability of the spine and maximize the recovery of nerve and spinal cord function. The main objective of this article is to present a schwannoma that had invaded the T5 and T6 vertebral bodies and formed a large paravertebral mass with simultaneous invasion of the spinal canal and compression of the spinal cord.

CASE SUMMARY

A 40-year-old female suffered from intermittent chest and back pain for 8 years. Computed tomography and magnetic resonance imaging scans showed a paravertebral tumor of approximately 86 mm × 109 mm × 116 mm, where the adjacent T5 and T6 vertebral bodies were invaded by the tumor, the right intervertebral foramen was enlarged, and the tumor had invaded the spinal canal to compress the thoracic medulla. The preoperative puncture biopsy diagnosed a



Research Center for Bone diseases of Jilin Province (Grant No. 20180623048TC).

Country/Territory of origin: China

Specialty type: Surgery

Provenance and peer review:

Unsolicited article; Externally peer reviewed.

Peer-review model: Single blind

Peer-review report's scientific quality classification

Grade A (Excellent): 0 Grade B (Very good): B, B Grade C (Good): 0 Grade D (Fair): 0 Grade E (Poor): 0

Open-Access: This article is an open-access article that was selected by an in-house editor and fully peer-reviewed by external reviewers. It is distributed in accordance with the Creative Commons Attribution NonCommercial (CC BY-NC 4.0) license, which permits others to distribute, remix, adapt, build upon this work non-commercially, and license their derivative works on different terms, provided the original work is properly cited and the use is non-commercial. See: htt p://creativecommons.org/License s/by-nc/4.0/

Received: August 24, 2021 Peer-review started: August 24, 2021

First decision: September 29, 2021 Revised: October 8, 2021 Accepted: November 18, 2021 Article in press: November 18, 2021 Published online: December 26, 2021

P-Reviewer: Dasgupta R, Haddadi S S-Editor: Wang JL

L-Editor: Filipodia P-Editor: Wang JL



benign schwannoma. Complete resection of the tumor was achieved by a two-step operation. In the first step, the thoracic surgeon adopted a lateral approach to separate the thoracic tumor from the lung. In the second step, a spine surgeon performed a posterior midline approach to dissect the tumor from the vertebral junction through removal of the tumor from the posterior side and further resection of the entire T5 and T6 vertebral bodies. The large bone defect was reconstructed with titanium mesh, and the posterior root arch was nail-fixed. Due to the large amount of intraoperative bleeding, we performed tumor angioembolization before surgery to reduce and avoid large intraoperative bleeding. The postoperative diagnosis of benign schwannoma was confirmed by histochemical examination. There was no sign of tumor recurrence or spinal instability during the 2-year follow-up.

CONCLUSION

Giant schwannoma is uncommon. In this case, a complete surgical resection of a giant thoracic nerve sheath tumor that invaded part of the vertebral body and compressed the spinal cord was safe and effective.

Key Words: Giant schwannoma; Neurilemmoma; Spinal tumor; Surgery; Case report

©The Author(s) 2021. Published by Baishideng Publishing Group Inc. All rights reserved.

Core Tip: The main objective of this article is to present a schwannoma that invaded the T5 and T6 vertebral bodies and formed a large paravertebral mass with simultaneous invasion of the spinal canal and compression of the spinal cord. This large thoracic schwannoma was treated by thoracic surgeons and spinal surgeons in combination to provide more experience for clinical treatment.

Citation: Zhou Y, Liu CZ, Zhang SY, Wang HY, Nath Varma S, Cao LQ, Hou TT, Li X, Yao BJ. Giant schwannoma of thoracic vertebra: A case report. World J Clin Cases 2021; 9(36): 11448-11456

URL: https://www.wjgnet.com/2307-8960/full/v9/i36/11448.htm DOI: https://dx.doi.org/10.12998/wjcc.v9.i36.11448

INTRODUCTION

Schwannoma, also called Schwann cell tumor, The main sites of disease are the relatively superficial areas of the head and neck, trunk and extremities. The spine is also the most common clinical site, accounting for approximately 25% of spinal tumors. The tumor is usually located in the epidural area and rarely invades the subdural area along the nerve roots. It forms a "dumbbell" growth with intervertebral foramen expansion and oppression of adjacent bone and is often accompanied by hardened zone formation. The boundary is relatively clear, and tumor growth is relatively slow[1,2]. The main symptom is segmental pain.

Literature research found that due to the lack of sensitivity to radiation and chemotherapy, removal of the tumors completely is key to achieve a good treatment outcome. A good surgical treatment outcome is related to the choice of surgical approach and good prognosis after surgical treatment of the disease; there is less recurrence after complete resection, and the chance of malignancy is small[3]. However, there is no unified surgical approach standard for spinal schwannoma at present, especially for large schwannoma and the defect reconstruction following the removal of schwannoma. We recently successfully treated a patient with giant schwannoma. The main purpose of this paper is to report a case of large thoracic schwannoma treated by thoracic surgeons and spinal surgeons in combination in order to provide reference for clinical treatment.

CASE PRESENTATION

Chief complaints

A 40-year-old female suffered from intermittent chest and back pain for 8 years.

History of present illness

Intermittent chest and back pain discomfort for 8 years.

History of past illness

She reported that her chest and back pain had progressively worsened over the past 8 years but was not taken seriously.

Personal and family history

There was nothing special in her medical history, and she had no family history of the disease.

Physical examination

The specialist examination revealed right chest and back tenderness and percussion pain. Skin sensation was significantly reduced below the umbilical level. The muscle strength of both lower limbs was weakened, and the muscle tension was slightly increased. The bilateral hoffman sign was negative, while the babinski reflex was positive. The bilateral knee tendon reflex was hyperactive. Other physical examinations were normal.

Laboratory examinations

The results of routine blood tests and biochemical tests were normal. The pathological findings from other hospitals included (from tissue of a right lung puncture biopsy) soft tissue tumor, considered to be neurogenic, with relatively active focal cell proliferation, not excluding malignant potential. Immunohistochemical results: cytokeratin (-), vimentin (+), smooth muscle antibody (-), S-100 (+), Desmin (-), Ki67 (hot spot 10%), Bcl-2 (+), CD117 (-), discovered on gastrointestinal stromal tumors 1 (-), WT-1 plasma (+), and Calretinin (-). Given the aforementioned details, the preoperative diagnosis was benign schwannoma.

Imaging examinations

X-ray and computed tomography (CT) scans revealed that the bone shapes of T5 and T6 were irregular, with an irregular soft tissue density shadow inside, protruding into the thoracic cavity on the right side, approximately 87 mm × 93 mm × 121 mm, with an uneven internal density, where the CT value was approximately 12-35 HU. Bone destruction was seen in the vertebral bodies and right adnexa as well as part of the right ribs (Figure 1). Magnetic resonance imaging (MRI) revealed that the spinal canal and paravertebral space were occupied at the level of T5-6 vertebral bodies. They were irregular and had slightly longer T1-weighted (T1W) and T2-weighted (T2W) signals in the vertebral bodies with unclear boundaries. The right intervertebral foramen in the corresponding area was enlarged, adjacent bone was absorbed, the lesion extended to the right intervertebral foramen, invading the right paravertebral area, and grew to the right thoracic cavity, with a size of 86 mm × 109 mm × 116 mm. There were multiple round long T1W and T2W signals in the lesion in the right thoracic region. Lesions can be seen as patchy hyperintensity in diffusion-weighted imaging. The enhanced scan showed inhomogeneous enhancement with unenhanced areas. The MRI in Figures 2-6 shows the right pleural fluid.

FINAL DIAGNOSIS

The final diagnosis is schwannoma.

TREATMENT

Surgical treatment was performed by a combination of thoracic surgeons and spine surgeons. First, the thoracic surgeon removed the chest tumor as follows: the patient was placed in the right lateral position, a linear incision of approximately 20 cm long



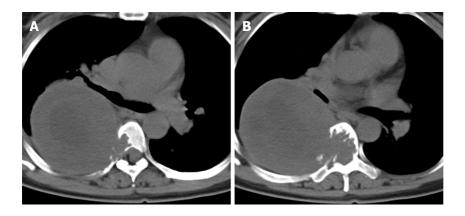

Figure 1 Axial computed tomography revealed bone destruction visible in the T5 (A) and T6 (B) vertebrae and the right accessory and part of the right rib, and irregular soft tissue density shadows were seen in the T5 and T6 vertebrae, which protruded into the thoracic cavity to the right.

was made on the posterior and lateral sides of the 5th rib, the subcutaneous muscles were incised layer by layer, and the chest cavity was on one-lung ventilation. The surface of the tumor is rich in blood supply, and the lesion is extensive, with adhesions to the middle lobe, lower lobe and diaphragm. Therefore, gradual blunt separation of the lesion from the lower lobe and diaphragm was performed. Because part of the middle lobe tissue could not be separated from the lesion, a wedge-shaped piece of lung tissue was removed along with the lesion, and a disposable linear cutter was used to suture the surface of the lesion. Thus, the lesion was completely removed in the thoracic cavity except for the spinal side. The thoracic cavity was then flushed, and the anesthesiologist was instructed to aspirate and blow the lung. A chest drain was left in the 7th intercostal space in the mid-axillary line, and the chest was closed. Intraoperative bleeding was approximately 150 mL.

In the next step, the patient was placed in the prone position, and the spine surgeon continued the operation. A central posterior median incision was made at T5-6, approximately 30 cm in length, and the paravertebral muscles were separated layer by layer to reveal the T2-9 spinous process, bilateral laminae, upper and lower articular processes, and the outer edges of the joints. After drilling the arch channel at T2-9 (except for the left side T5-6 and right side T4-7) with good fluoroscopy, a vertebral arch screw was screwed in, the 5th-7th intercostal nerve and blood vessels were ligated, and the bilateral 5th, 6th and 7th ribs next to the spine were occluded, especially the bilateral 6th rib (occluded for nearly 6 cm). These steps allowed the pleural tissue to be separated from the thoracic tumor so that the tumor could be removed. A pre-curved suitable longitudinal connecting rod was then placed in the left arch screw and fixed. After this, the paravertebral tissues were separated after occluding the T5 and T6 spinous processes and the vertebral plates, the segmental vessels were ligated, the dural sac and nerve roots were exposed, the T4/5 and T6/7 intervertebral discs were removed, and the T5 and T6 vertebral bodies were completely removed after scraping out the cartilage endplates. The removed spinal tumor and vertebral bodies were sent for pathological examination. Next, titanium mesh reconstruction and a posterior pedicle nailing system were performed, and the transverse beam was connected between T3/4 and T7/8 bilaterally. Reinforced fixation was performed. After physiological saline irrigation, vancomycin was left in the incision to prevent infection, the closed pleural cavity and spinal area drainage were left in place, and the incision was closed layer by layer. Intraoperative bleeding was approximately 800 mL. Intraoperative blood transfusion was 1000 mL.

OUTCOME AND FOLLOW-UP

The pathological result reported the presence of a spindle mesenchymal tumor cell (right thoracic canal and T5-6 vertebral body). In combination with the immunohistochemical staining results, this supported cellular schwannomas with active cell proliferation and vertebral tissue destruction. Immunohistochemical staining results were as follows: S-100 (+), SOX10 (+), Ki67 (positive rate 10%), synaptophysin (partial +), Neurofilament (-), smooth muscle antibody (-), Desmin (-), CD34 (-), CD117 (-), and discovered on gastrointestinal stromal tumors 1 (-). In this case, after 2 years of follow-



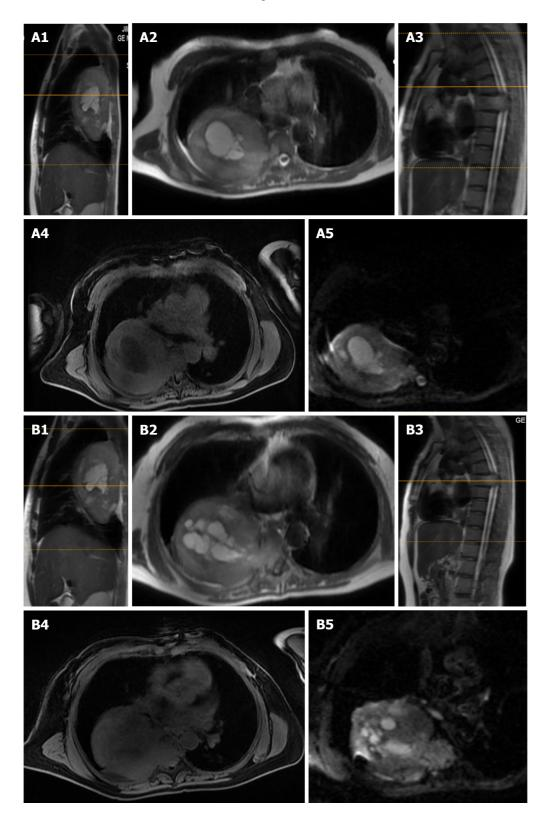

Figure 2 Sagittal and axial magnetic resonance imaging revealed tumor invasion at T5 (A1-4) and T6 (B1-4), and diffusion weighted imaging showed patchy high signals within the T5 (A5) and T6 (B5) lesions.

up, the patient was in good condition, and no recurrence was observed. Postoperatively, the patient was observed in the hospital for 2 wk without complications and was discharged with instructions to rest for 3 mo, wear a neck and chest brace and move around moderately to avoid trauma. Half a year after surgery, the Visual Analog Scale score decreased from 6 to 1, and the sf-36 score also significantly increased after surgery (Table 1).

Baishideng® WJCC | https://www.wjgnet.com

December 26, 2021 Volume 9 Issue 36

Table 1 Patients' 36-item short-form health survey component scores before and 2 yr after surgery							
	Preoperative	6 mo after surgery	2 yr after surgery				
Physical function	45	60	75				
Physical restriction	0	0	50				
Bodily pain	0	40	40				
General health	0	25	60				
Vitality	20	50	65				
Social function	25	62.5	87.5				
Emotional restriction	0	33.3	66.6				
Mental health	25	40	68				

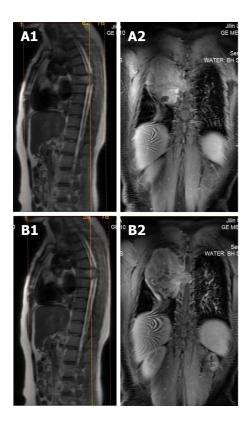

Figure 3 Sagittal and coronal magnetic resonance imaging revealed intravertebral occupancy at T6 (A1-2) and T5 (B1-2).

DISCUSSION

Schwannoma is the most common benign tumor of the spinal canal^[4]. Although large schwannoma is unusual, it clinically often occupies two to three vertebral canal segments due to its slow tumor growth. In the early stages, it does not have an obvious symptom because the tumor biological characteristics develop over time alongside expansive tumor growth, after which the symptoms present as oppressive nerve, spinal cord and nerve root pain, paresthesia, movement disorders and other symptoms. CT, MRI and other auxiliary examinations are often used to diagnose schwannomas inside and outside the spinal canal. Surgical resection of the tumor should be performed at an early stage when pathological fracture and instability of the spine may occur or when compression of vital organs and severe symptoms may occur. Since schwannomas are insensitive to radiotherapy and chemotherapy, surgical resection is also the main treatment for intraspinal extramedullary schwannomas, and radical complete resection of schwannomas is the gold standard for the treatment of this disease [2,5,6]. Surgical treatment can be performed to remove the tumor, relieve compression and restore the stability of the spine to improve the symptoms of patients, improve the quality of life and prevent recurrence[4].



Zaisbideng® WJCC | https://www.wjgnet.com

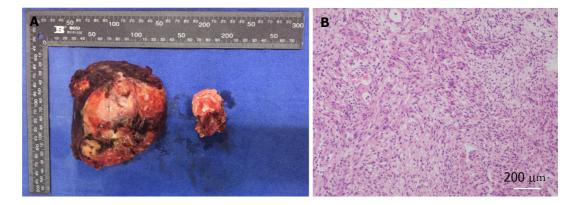

Figure 4 Histopathology of schwannomas. A Perioperative resection of the tumor (left side) and vertebral bodies (right side); B shows a hematoxylin and eosin-stained section (×100 magnification) of the tumor.

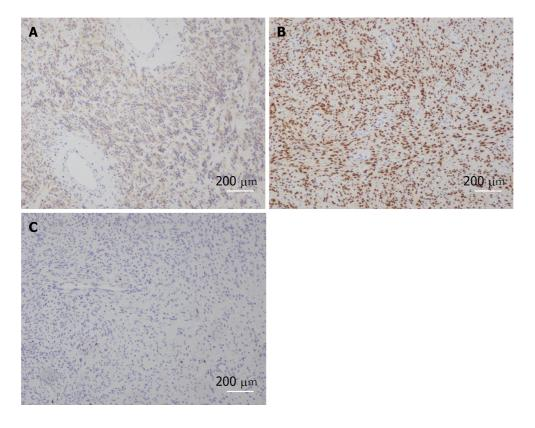

Figure 5 Histopathology of schwannomas. A-C: Immunofluorescence staining of 'the specific tissue' for S-100, SOX10 and Ki67.

In the study there was a heated discussion regarding the surgical approach of complete as well as incomplete resection, which is mainly due to the consideration of spinal stability[1], preservation of neurological function and controversy over the recurrence of nerve sheath tumors[7]. For locally invasive benign tumors, complete resection is recommended because there is a risk of recurrence without complete removal of the tumor. In contrast, incomplete resection has been adopted by some scholars when the tumor grows in the lumbar spine^[8,9], due to the consideration that removal of the tumor may sacrifice the nerve roots of its corresponding segment. They believe that not all nerve roots are invaded by the tumor and many exist in the "adherent" cases [10], so they do not remove the nerve root when removing tumors to avoid causing neurological deficits and believe that the few patients with neurological deficits mostly belong to other conditions such as nerve contusions. Some scholars think that tumors are not completely removed to avoid damage to the nerves and spinal cord[2], and only a very small percentage of patients require secondary surgery for tumor growth during long-term follow-up. Even in the literature[11,12], it was found that the recurrence rate is low, which does not mean that it does not occur. Therefore, doctors should fully inform patients and families to be prepared for all



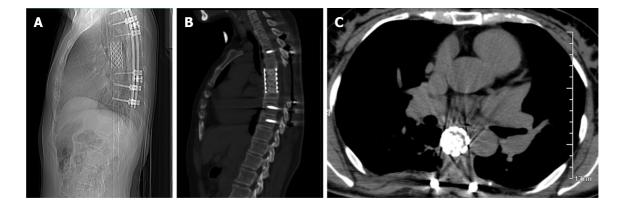

Figure 6 Nine months postoperative review, see internal fixation in place, no tumor recurrence found (A-C).

aspects of multiple surgeries when they are facing this type of disease. For example, some surgeries are too difficult and too challenging to try to remove the entire tumor completely within a single surgery, and incomplete resection cases tend to increase the chances of recurrence[13].

For the cases of giant schwannoma of the thoracic vertebra with bone destruction, due to the tumor invasion T5 and T6 that can be seen from imaging, the tumor destruction of vertebral bodies was extremely serious because it considerably affected the stability of the spine. In this case, it was not possible to remove completely the tumor via surgery with a single posterior approach. Thus, we used the joint operation method to treat this disease for the radical removal of the tumor and the invaded vertebral tissue. Vertebrae T5 and T6 were excised, and posterior fixation with a long segment pedicle screw system was performed by titanium mesh filling and artificial vertebral body implantation.

Since the destruction of spinal stability by this type of surgery is often devastating, the requirement for reconstruction is significantly higher than that of patients with degeneration and trauma. To prevent recurrence of the disease and to avoid the risk of physical injury and economic burden to the patients and their families, the tumor should be removed as thoroughly as possible through radical resection, while long segment posterior fixation should be performed to try to restore the stability of the spine[14]. Since the blood supply of the tumor surface capsule is relatively rich and the blood supply of the tumor is mainly concentrated at the input and output of the nerve bundle[15], special attention should be given to avoid destroying the capsule during surgery; otherwise, intractable bleeding may occur.

We suggest for these giant schwannomas that we can perform tumor angioembolization before surgery to reduce and avoid large intraoperative bleeding. Postoperative patients should rest for 3 mo, wear neck and chest braces, and perform moderate ground activities to avoid fatigue and other conditions.

CONCLUSION

Giant invasive spinal schwannomas are rare lesions, but their local aggressiveness and expansion in all directions can lead to bone destruction and tissue adhesion. Therefore, surgical planning is particularly important. This case proves that the removal of giant thoracic schwannomas is feasible through one-stage surgery through excision of the diseased tissue as standard and complete as possible. The surgical treatment of schwannomas is likely to have a good outcome, with a low rate of recurrence, a good prognosis and few malignant changes.

ACKNOWLEDGEMENTS

We would like to thank the patients and their families for their participation in this study.

REFERENCES

- Sridhar K, Ramamurthi R, Vasudevan MC, Ramamurthi B. Giant invasive spinal schwannomas: definition and surgical management. J Neurosurg 2001; 94: 210-215 [PMID: 11302622 DOI: 10.3171/spi.2001.94.2.0210]
- Altaş M, Cerçi A, Silav G, Sari R, Coşkun K, Balak N, Işik N, Elmaci I. Microsurgical management 2 of non-neurofibromatosis spinal schwannoma. Neurocirugia (Astur) 2013; 24: 244-249 [PMID: 23102980 DOI: 10.1016/j.neucir.2012.01.002]
- Seppälä MT, Haltia MJ, Sankila RJ, Jääskeläinen JE, Heiskanen O. Long-term outcome after 3 removal of spinal schwannoma: a clinicopathological study of 187 cases. J Neurosurg 1995; 83: 621-626 [PMID: 7674010 DOI: 10.3171/jns.1995.83.4.0621]
- 4 Lee SE, Chung CK, Kim HJ. Intramedullary schwannomas: long-term outcomes of ten operated cases. J Neurooncol 2013; 113: 75-81 [PMID: 23447118 DOI: 10.1007/s11060-013-1091-9]
- 5 Conti P, Pansini G, Mouchaty H, Capuano C, Conti R. Spinal neurinomas: retrospective analysis and long-term outcome of 179 consecutively operated cases and review of the literature. Surg Neurol 2004; 61: 34-43 [PMID: 14706374 DOI: 10.1016/s0090-3019(03)00537-8]
- Zou C, Smith KD, Liu J, Lahat G, Myers S, Wang WL, Zhang W, McCutcheon IE, Slopis JM, Lazar 6 AJ, Pollock RE, Lev D. Clinical, pathological, and molecular variables predictive of malignant peripheral nerve sheath tumor outcome. Ann Surg 2009; 249: 1014-1022 [PMID: 19474676 DOI: 10.1097/SLA.0b013e3181a77e9a
- Naganawa T, Miyamoto K, Hosoe H, Suzuki N, Shimizu K. Hemilaminectomy for removal of 7 extramedullary or extradural spinal cord tumors: medium to long-term clinical outcomes. Yonsei Med J 2011; 52: 121-129 [PMID: 21155044 DOI: 10.3349/ymj.2011.52.1.121]
- Celli P. Treatment of relevant nerve roots involved in nerve sheath tumors: removal or preservation? 8 Neurosurgery 2002; 51: 684-92 [PMID: 12188946 DOI: 10.1097/00006123-200209000-00012]
- 9 Karekezi C, Egu K, Djoubairou BO, Boutarbouch M, Ouahabi AE. Unusual cause of non-discogenic sciatica: Foraminal lumbar root schwannoma. Surg Neurol Int 2014; 5: S208-S210 [PMID: 25184102 DOI: 10.4103/2152-7806.137755]
- 10 Celli P, Trillò G, Ferrante L. Spinal extradural schwannoma. J Neurosurg Spine 2005; 2: 447-456 [PMID: 15871485 DOI: 10.3171/spi.2005.2.4.0447]
- Lu DC, Dhall SS, Mummaneni PV. Mini-open removal of extradural foraminal tumors of the lumbar 11 spine. J Neurosurg Spine 2009; 10: 46-50 [PMID: 19119932 DOI: 10.3171/2008.10.SPI08377]
- Kagaya H, Abe E, Sato K, Shimada Y, Kimura A. Giant cauda equina schwannoma. A case report. 12 Spine (Phila Pa 1976) 2000; 25: 268-272 [PMID: 10685494 DOI: 10.1097/00007632-200001150-00021
- 13 Vadivelu S, Prasad P, Adesina AM, Kim E, Luerssen TG, Jea A. Giant invasive spinal schwannoma in children: a case report and review of the literature. J Med Case Rep 2013; 7: 289 [PMID: 24377829 DOI: 10.1186/1752-1947-7-2891
- Disch AC, Schaser KD, Melcher I, Luzzati A, Feraboli F, Schmoelz W. En bloc spondylectomy 14 reconstructions in a biomechanical in-vitro study. Eur Spine J 2008; 17: 715-725 [PMID: 18196295 DOI: 10.1007/s00586-008-0588-v]
- Russell SM. Preserve the nerve: microsurgical resection of peripheral nerve sheath tumors. 15 Neurosurgery 2007; 61: 113-7 [PMID: 17876241 DOI: 10.1227/01.neu.0000289724.89588.bc]





Published by Baishideng Publishing Group Inc 7041 Koll Center Parkway, Suite 160, Pleasanton, CA 94566, USA Telephone: +1-925-3991568 E-mail: bpgoffice@wjgnet.com Help Desk: https://www.f6publishing.com/helpdesk https://www.wjgnet.com

