

University of Groningen

## A Rare Case of Epstein-Barr Virus-Positive T-Cell Lymphoma in the Skin of an Immunocompromised Patient

van Eijk, Larissa E; Koldijk, Marjolein J; van Kester, Marloes S; Diepstra, Arjan; Diercks, Gilles F H

*Published in:*  
American journal of dermatopathology

*DOI:*  
[10.1097/DAD.0000000000002048](https://doi.org/10.1097/DAD.0000000000002048)

**IMPORTANT NOTE: You are advised to consult the publisher's version (publisher's PDF) if you wish to cite from it. Please check the document version below.**

*Document Version*  
Publisher's PDF, also known as Version of record

*Publication date:*  
2022

[Link to publication in University of Groningen/UMCG research database](#)

*Citation for published version (APA):*

van Eijk, L. E., Koldijk, M. J., van Kester, M. S., Diepstra, A., & Diercks, G. F. H. (2022). A Rare Case of Epstein-Barr Virus-Positive T-Cell Lymphoma in the Skin of an Immunocompromised Patient. *American journal of dermatopathology*, 44(2), E19-E22. <https://doi.org/10.1097/DAD.0000000000002048>

### Copyright

Other than for strictly personal use, it is not permitted to download or to forward/distribute the text or part of it without the consent of the author(s) and/or copyright holder(s), unless the work is under an open content license (like Creative Commons).

The publication may also be distributed here under the terms of Article 25fa of the Dutch Copyright Act, indicated by the "Taverne" license. More information can be found on the University of Groningen website: <https://www.rug.nl/library/open-access/self-archiving-pure/taverne-amendment>.

### Take-down policy

If you believe that this document breaches copyright please contact us providing details, and we will remove access to the work immediately and investigate your claim.

Downloaded from the University of Groningen/UMCG research database (Pure): <http://www.rug.nl/research/portal>. For technical reasons the number of authors shown on this cover page is limited to 10 maximum.

# A Rare Case of Epstein-Barr Virus–Positive T-Cell Lymphoma in the Skin of an Immunocompromised Patient

Larissa E. van Eijk, MD,\* Marjolein J. Koldijk, MD,† Marloes S. van Kester, MD, PhD,†  
Arjan Diepstra, MD, PhD,\* and Gilles F. H. Diercks, MD, PhD\*

**Abstract:** Immunodeficiency-associated lymphoproliferative disorders are associated with latent infection by Epstein-Barr virus (EBV). Most cases of EBV-positive immunodeficiency-associated lymphoproliferative disorders arise from B cells, although some are of T-cell or natural killer origin. Cutaneous involvement is unusual and sporadically reported in the literature. We describe a rare case of an EBV-positive T-cell lymphoma presenting in the skin of a 32-year-old woman using adalimumab for neurosarcoidosis.

**Key Words:** Epstein-Barr virus, immunodeficiency, cutaneous T-cell lymphoma, adalimumab

(*Am J Dermatopathol* 2022;44:e19–e22)

## INTRODUCTION

Epstein-Barr virus (EBV)-related lymphoproliferative disorders (LPDs) occur in immunocompromised individuals, including those who use immunosuppressive medication. Most cases arise from B cells, and cutaneous localization is rare. Herein, we present a rare case of an EBV-associated lymphoproliferation of T-cell lineage that was initially discovered in the skin of a female patient using adalimumab—a tumor necrosis factor-alpha inhibitor—for neurosarcoidosis.

## CASE REPORT

A 32-year-old woman presented to the dermatology outpatient clinic with 2, solitary, red-brown, heavily indurated, crusted plaques located on the trunk (Fig. 1). The plaques presented 1 month after increasing the dosage of adalimumab, which was started 11 months ago. In addition, a maculopapular rash was observed on the trunk, which presented 1 week after switching adalimumab to infliximab. A skin biopsy from the abdominal plaque demonstrated epidermal necrosis and a superficial and deep infiltrate consisting of histiocytes and small-to-medium-sized lymphocytes with an occasional aspect of larger blast cells and some nuclear pleomorphism (Figs. 2 and 3). Immunohistochemically, the infiltrate consisted of CD3-positive

T-lymphocytes with retained expression of CD2 and CD4, whereas the expression of both CD5 and CD7 was lost. The infiltrate was positive for granzyme B but negative for T-cell intracellular antigen-1, CD30, CD56, myeloperoxidase, and PAX-5. The CD20 stain showed almost no admixture of B lymphocytes. The atypical infiltrate was positive for EBV-encoded messenger RNA (EBER), demonstrated by in situ hybridization (Fig. 4). T-cell receptor clonality analysis demonstrated a monoclonal T-cell population.

Additional examinations were planned for staging, including bone marrow biopsy and positron emission tomography-computed tomography (CT). In the meantime, however, the patient developed symptoms of extreme fatigue and difficult micturition along with dark-colored urine, for which she was admitted to the internal medicine inpatient ward. Blood examination showed anemia, thrombocytopenia, decreased haptoglobin levels, and greatly increased ferritin levels, consistent with a hemophagocytic syndrome associated with the EBV-positive T-cell lymphoma. Due to the urgent need for rapid diagnostic examination, CT was performed, which showed extensive systemic abnormalities suspicious of lymphoma localization, including in the lung, liver, adrenal, and renal parenchyma, diffusely in subcutaneous tissue, as well as thoracic and abdominal lymphadenopathy. The later performed positron emission tomography-CT confirmed this and showed additional evidence of lymphoma involvement in the orbit, spleen, bone marrow, cutis, muscles, and possibly also the heart. Bone marrow biopsy was positive for lymphoma involvement and hemophagocytosis. The EBV load in the plasma at this time was 239,000,000 copies per milliliter.

The patient underwent chemotherapy with CHOEP (cyclophosphamide, doxorubicin, vincristine, etoposide, and



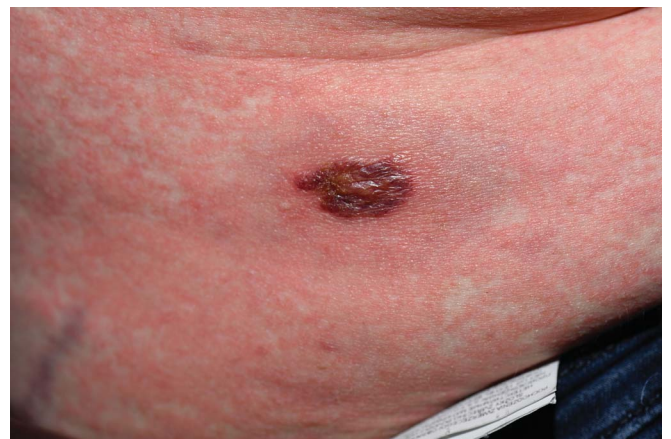

**FIGURE 1.** Dermatologic examination shows an indurated erythematous to brown-colored plaque on the trunk, with a subtle blue halo. The background shows the maculopapular rash induced by infliximab.

From the \*Department of Pathology and Medical Biology, Division of Pathology, University of Groningen, University Medical Center Groningen, Groningen, the Netherlands; and †Department of Dermatology, University of Groningen, University Medical Center Groningen, Groningen, the Netherlands.

The authors declare no conflicts of interest.

Written informed consent to use medical data for scientific research was obtained from the next of kin of the patient.

Correspondence: Gilles F. H. Diercks, MD, PhD, Department of Pathology and Medical Biology, Division of Pathology, University of Groningen, University Medical Center Groningen, Hanzplein 1, Groningen 9700 RB, the Netherlands (e-mail: g.f.h.diercks@umcg.nl).

Copyright © 2021 Wolters Kluwer Health, Inc. All rights reserved.

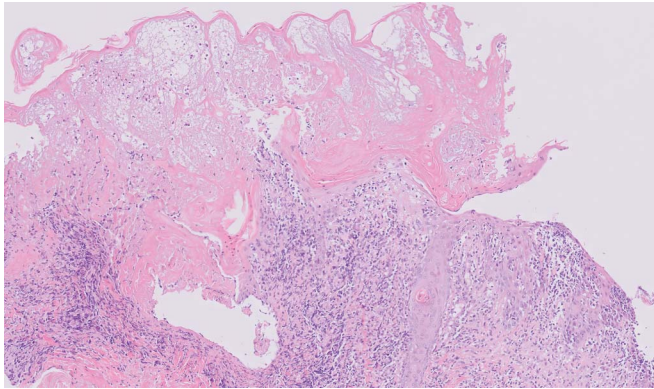

**FIGURE 2.** Skin biopsy of the abdominal lesion showing epidermal necrosis and a lymphohistiocytic infiltrate [hematoxylin and eosin stain,  $\times 100$ ].

prednisolone), resulting in a reduction of lymphoma lesions after 9 days of therapy. Unfortunately, during the course of CHOEP therapy, the patient developed cellulitis of the left upper leg and became septic. Despite extensive treatment with a variety of antibiotics, her situation deteriorated and she eventually died 4 weeks after the initial presentation. Autopsy was not performed.

## DISCUSSION

Immunodeficiency is an important factor in the pathogenesis of LPDs. The World Health Organization distinguishes 4 categories of immunodeficiency-associated LPDs (IA-LPDs): posttransplant LPDs, lymphomas associated with HIV infection, LPDs associated with primary immune disorders, and other iatrogenic immunodeficiency-associated LPDs.<sup>1</sup> Methotrexate is the most common agent associated with LPDs, although other immunosuppressive agents have been reported, including thiopurines, tumor necrosis factor antagonists, and cyclosporine.<sup>2,3</sup> The case we reported here developed an LPD after increasing the dosage of adalimumab. The development of various types of LPDs in patients treated with adalimumab has been previously described in other case



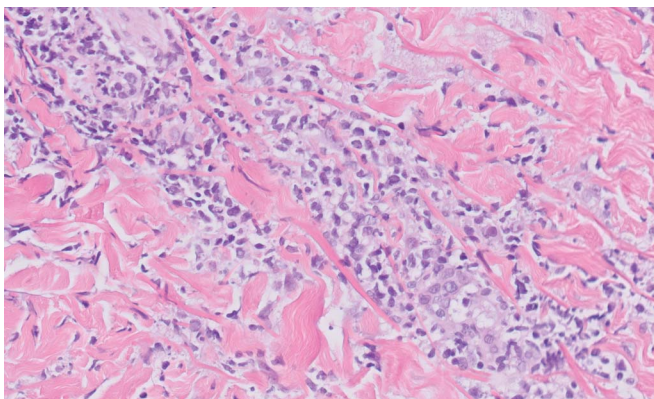

**FIGURE 3.** A close-up of the atypical infiltrate showing small-to-medium-sized lymphocytes with an occasional aspect of larger blast cells and some nuclear pleomorphism (hematoxylin and eosin stain,  $\times 400$ ).

reports, including Hodgkin lymphoma,<sup>4,5</sup> mycosis fungoides,<sup>6</sup> cutaneous anaplastic large cell lymphoma,<sup>7</sup> EBV-associated plasmablastic lymphoma,<sup>8</sup> hepatosplenic T-cell lymphoma,<sup>9</sup> and adult T-cell leukemia/lymphoma.<sup>10</sup> However, none of those studies reported on an EBV-positive T-cell lymphoma in the skin.

EBV is an important malignant transformation factor in the pathogenesis of IA-LPDs. In the general population, primary EBV infection results in an immune response that usually presents as asymptomatic or subclinical disease in young children to infectious mononucleosis in adolescents and adults.<sup>11</sup> After primary infection with EBV, the virus establishes a lifelong latent infection in B cells, which is controlled by cytotoxic T cells. However, intensive immunosuppression may result in disturbances in this surveillance by T cells, leading to uncontrolled proliferation of EBV-infected B cells, thereby potentially resulting in malignant transformation.<sup>12</sup> Thus, most EBV-associated IA-LPDs are of B-cell origin. However, T-cell lymphomas are normally not associated with EBV and occur less in the setting of immunodeficiency. It is unknown how often EBV enters T cells, but rare T-cell lymphomas expressing EBV antigens have previously been described in the posttransplant setting, sometimes with localization in the skin.<sup>13–17</sup> In addition, Fardet et al<sup>18</sup> described the case of a large T-cell EBV-positive LPD in the skin of a 15-year-old boy diagnosed with AIDS. The use of adalimumab in our patient may add to the immune deficiency–related causes of EBV-positive T-cell LPDs. Although previous studies have discussed the use of immunosuppressive medication and its association with EBV-positive T-cell lymphomas, cutaneous involvement thereof was rarely reported.<sup>19</sup>

Although our patient used adalimumab, EBV-positive T-cell LPDs are not always associated with immunodeficiency. Differential diagnostic considerations include hydroa vacciniforme–like LPD (HV-LPD) and severe mosquito bite allergy—both cutaneous forms of chronic active EBV infection—as well as extranodal NK/T-cell lymphoma, nasal type, and angioimmunoblastic T-cell lymphoma. However, these entities contain several distinctive features not present in our case. For example, hydroa vacciniforme–like LPD normally occurs in sun-exposed skin, severe mosquito bite allergy is characterized by NK-cell lymphocytosis, extranodal NK/T-cell lymphoma, and nasal types are either from NK cell or CD8<sup>+</sup> T-cell lineage, and EBV-positive cells in angioimmunoblastic T-cell lymphoma are actually B cells within the T-cell proliferation.<sup>20</sup>

The exact mechanism that allows EBV to infect T cells remains undetermined. B-cell infection occurs via binding of gp350—a viral glycoprotein—to the complement receptor CD21 or (the more recently described) CD35,<sup>21</sup> in addition to attachment of viral gp42 to HLA class II.<sup>22</sup> Interestingly, previous studies reported on CD21 expression—albeit to a lesser extent—on peripheral T cells,<sup>23,24</sup> thymocytes,<sup>25</sup> and thymic emigrants,<sup>26</sup> which may account for T-cell infection by EBV and the lower incidence of EBV-associated T-cell LPDs in comparison to B-cell LPDs. In line, in a study using a neutralizing-antibody assay, both viral gp350 and CD21 were demonstrated to be required for infection of T cells by



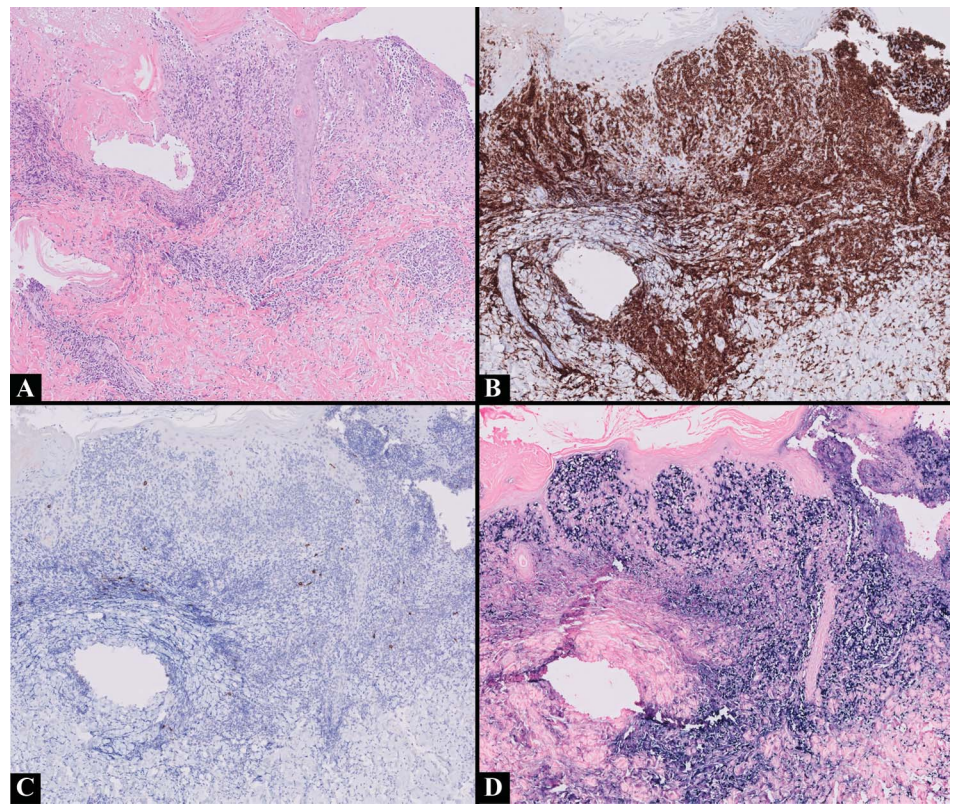

**FIGURE 4.** A, Close-up of the T-cell lymphoproliferation in the skin (hematoxylin and eosin stain,  $\times 50$ ). B, Immunohistochemistry for CD3 was positive in the lymphocytic infiltrate (CD3,  $\times 50$ ). C, Immunohistochemistry for CD20 showing almost no admixture of B lymphocytes (CD20,  $\times 50$ ). D, The atypical infiltrate was positive for EBV, demonstrated by in situ hybridization infiltrate (EBER,  $\times 50$ ).

EBV.<sup>27</sup> Above findings provide a potential mechanism involved in the development of the EBV-positive T-cell LPD in our patient.

To conclude, this is the first report describing an EBV-associated T-cell lymphoma with cutaneous involvement in a patient using adalimumab for neurosarcoidosis. Importantly, pathologists should become aware of this diagnostic possibility and similar cases may follow in the future.

## REFERENCES

1. Swerdlow SH, Campo E, Harris NL, et al. *Chapter 13: Immunodeficiency-Associated Lymphoproliferative Disorders. WHO Classification of Tumours of Haematopoietic and Lymphoid Tissues*. 4th ed. Lyon, France: International Agency for Research on Cancer; 2017:335–352.
2. Lemaitre M, Kirchgessner J, Rudnichi A, et al. Association between use of thiopurines or tumor necrosis factor Antagonists alone or in combination and risk of lymphoma in patients with inflammatory bowel disease. *JAMA*. 2017;318:1679–1686.
3. Urano Y, Ohe R, Yamada A, et al. Other iatrogenic immunodeficiency-associated lymphoproliferative disorders, diffuse large B-cell lymphoma type, in a patient with behçet's disease treated with cyclosporine A. *Case Rep Oncol*. 2020;13:1145–1151.
4. Rodriguez AA, Kerner J, Luna-Fineman S, et al. Hodgkin lymphoma following adalimumab for the treatment of Crohn's disease in an adolescent. *Dig Dis Sci*. 2014;59:2403–2405.
5. Alballa N, Alyousef A, Alamari A, et al. Hodgkin's lymphoma in a patient on adalimumab treatment for psoriasis. *AME Case Rep*. 2018;2:49.
6. Alberdi T, Baldwin B. Development of cutaneous T-cell lymphoma during adalimumab monotherapy: a case report. *J Am Acad Dermatol*. 2015; 72:AB157.
7. Hruska CJ, Bertoli RJ, Young YD, et al. Primary cutaneous anaplastic large cell lymphoma in a patient receiving adalimumab. *JAAD Case Rep*. 2015;1:56–59.
8. Liu L, Charabaty A, Ozdemirli M. EBV-associated plasmablastic lymphoma in a patient with Crohn's disease after adalimumab treatment. *J Crohns Colitis*. 2013;7:e118–e119.
9. Deepak P, Sifuentes H, Sherid M, et al. T-cell non-Hodgkin's lymphomas reported to the FDA AERS with tumor necrosis factor-alpha (TNF- $\alpha$ ) inhibitors: results of the REFURBISH study. *Am J Gastroenterol*. 2013;108:99–105.
10. Bittencourt AL, Oliveira PD, Bittencourt VG, et al. Adult T-cell leukemia/lymphoma triggered by adalimumab. *J Clin Virol*. 2013;58:494–496.
11. Cohen JI. Epstein-Barr virus infection. *N Engl J Med*. 2000;343:481–492.
12. Kerr JR. Epstein-Barr virus (EBV) reactivation and therapeutic inhibitors. *J Clin Pathol*. 2019;72:651–658.
13. Omori N, Narai H, Tanaka T, et al. Epstein-Barr virus-associated T/NK cell-type central nervous system lymphoma which manifested as a post-transplantation lymphoproliferative disorder in a renal transplant recipient. *J Neurooncol*. 2008;87:189–191.
14. Leblond V, Sutton L, Dorent R, et al. Lymphoproliferative disorders after organ transplantation: a report of 24 cases observed in a single center. *J Clin Oncol*. 1995;13:961–968.
15. Tsai DE, Aquil NA, Vogl DT, et al. Successful treatment of T-cell post-transplant lymphoproliferative disorder with the retinoid analog bexarotene. *Am J Transpl*. 2005;5:2070–2073.
16. Lye WC. Successful treatment of Epstein-Barr virus-associated T-cell cutaneous lymphoma in a renal allograft recipient: case report and review of the literature. *Transpl Proc*. 2000;32:1988–1989.
17. Wallet-Faber N, Bodemer C, Blanche S, et al. Primary cutaneous Epstein-Barr virus-related lymphoproliferative disorders in 4 immunosuppressed children. *J Am Acad Dermatol*. 2008;58:74–80.
18. Fardet L, Blanche S, Brousse N, et al. Cutaneous EBV-related lymphoproliferative disorder in a 15-year-old boy with AIDS: an unusual clinical presentation. *J Pediatr Hematol Oncol*. 2002;24:666–669.

19. Satou A, Tsuzuki T, Nakamura S. Other iatrogenic immunodeficiency-associated lymphoproliferative disorders with a T- or NK-cell phenotype. *J Clin Exp Hematop*. 2019;59:56–63.
20. Hue SS, Oon ML, Wang S, et al. Epstein-Barr virus-associated T- and NK-cell lymphoproliferative diseases: an update and diagnostic approach. *Pathology*. 2020;52:111–127.
21. Ogembo JG, Kannan L, Ghiran I, et al. Human complement receptor type 1/CD35 is an Epstein-Barr Virus receptor. *Cell Rep*. 2013;3:371–385.
22. Li Q, Spriggs MK, Kovats S, et al. Epstein-Barr virus uses HLA class II as a cofactor for infection of B lymphocytes. *J Virol*. 1997;71:4657–4662.
23. Fischer E, Delibrias C, Kazatchkine MD. Expression of CR2 (the C3dg/EBV receptor, CD21) on normal human peripheral blood T lymphocytes. *J Immunol*. 1991;146:865–869.
24. Levy E, Ambrus J, Kahl L, et al. T lymphocyte expression of complement receptor 2 (CR2/CD21): a role in adhesive cell-cell interactions and dysregulation in a patient with systemic lupus erythematosus (SLE). *Clin Exp Immunol*. 1992;90:235–244.
25. Tsoukas CD, Lambris JD. Expression of CR2/EBV receptors on human thymocytes detected by monoclonal antibodies. *Eur J Immunol*. 1988;18:1299–1302.
26. Pekalski ML, García AR, Ferreira RC, et al. Neonatal and adult recent thymic emigrants produce IL-8 and express complement receptors CR1 and CR2. *JCI Insight*. 2017;2:e93739.
27. Smith NA, Coleman CB, Gewurz BE, et al. CD21 (complement receptor 2) is the receptor for Epstein-Barr virus entry into T cells. *J Virol*. 2020;94:e00428–e00520.