



## University of Groningen

Diffuse plane normolipaemic xanthomatosis as a manifestation of monoclonal gammopathy Morsink, Linde M.; Nijhof, Inger S.

Published in: British Journal of Haematology

DOI:

10.1111/bjh.16141

IMPORTANT NOTE: You are advised to consult the publisher's version (publisher's PDF) if you wish to cite from it. Please check the document version below.

Document Version Publisher's PDF, also known as Version of record

Publication date:

Link to publication in University of Groningen/UMCG research database

Citation for published version (APA):

Morsink, L. M., & Nijhof, I. S. (2019). Diffuse plane normolipaemic xanthomatosis as a manifestation of monoclonal gammopathy. British Journal of Haematology, 187(4), 411. https://doi.org/10.1111/bjh.16141

Copyright

Other than for strictly personal use, it is not permitted to download or to forward/distribute the text or part of it without the consent of the author(s) and/or copyright holder(s), unless the work is under an open content license (like Creative Commons).

The publication may also be distributed here under the terms of Article 25fa of the Dutch Copyright Act, indicated by the "Taverne" license. More information can be found on the University of Groningen website: https://www.rug.nl/library/open-access/self-archiving-pure/taverneamendment.

Take-down policy

If you believe that this document breaches copyright please contact us providing details, and we will remove access to the work immediately and investigate your claim.

Downloaded from the University of Groningen/UMCG research database (Pure): http://www.rug.nl/research/portal. For technical reasons the number of authors shown on this cover page is limited to 10 maximum.

Download date: 12-10-2022

## Diffuse plane normolipaemic xanthomatosis as a manifestation of monoclonal gammopathy

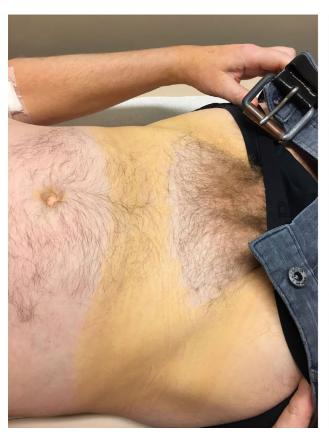

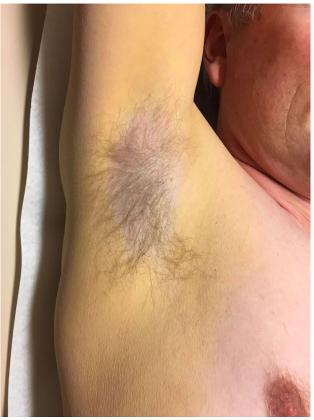

A 48-year-old male presented with progressive yellow colourisation of his skin in the axillary and inguinal regions (images). His blood count, renal function tests, calcium, cholesterol and triglyceride levels were normal, but serum protein electrophoresis showed an immunoglobulin G kappa monoclonal protein. Complement C4 levels were undetectable, with normal C3 and low C1 esterase inhibitor levels. No skeletal lesions were detected on computed tomography and bone marrow contained 1% monoclonal plasma cells. Skin biopsy showed no amyloidosis, but aggregates of foamy macrophages intradermally, compatible with diffuse plane normolipaemic xanthomatosis, associated with a monoclonal gammopathy. Pathogenesis involves the monoclonal protein

forming immune complexes with lipoproteins in the skin with subsequent precipitation, followed by phagocytosis by macrophages; there is simultaneous activation of the classic complement pathway resulting in low levels of C4 and C1 esterase inhibitor (Szalat *et al*, 2011). The patient has received no treatment so far and is currently clinically well.

## Linde M. Morsink<sup>1</sup> (D) and Inger S. Nijhof<sup>2</sup>

<sup>1</sup>Department of Haematology, University Medical Centre Groningen, Groningen, the Netherlands and <sup>2</sup>Department of Haematology, Amsterdam University Medical Centre, Amsterdam, the Netherlands.

E-mail: linde.morsink@gmail.com

## **REFERENCE**

Szalat, R., Arnulf, B., Karlin, L., Rybojad, M., Asli, B., Malphettes, M., Galicier, L., Vignon-

Pennamen, M.D., Harel, S., Cordoliani, F., Fuzibet, J.G., Oksenhendler, E., Clauvel, J.P., Brouet, J.C. & Fermand, J.P. (2011) Pathogenesis and

treatment of xanthomatosis associated with monoclonal gammopathy. *Blood*, **118**, 3777–3784.

© 2019 The Authors. *British Journal of Haematology* published by British Society for Haematology First published online 12 August 2019 and John Wiley & Sons Ltd. *British Journal of Haematology*, 2019, **187**, 411 doi: 10.1111/bjh.16141 This is an open access article under the terms of the Creative Commons Attribution-NonCommercial License, which permits use, distribution and reproduction in any medium, provided the original work is properly cited and is not used for commercial purposes.

