

Thomas Jefferson University Jefferson Digital Commons

Department of Neurosurgery Faculty Papers

Department of Neurosurgery

3-19-2021

Intradural extramedullary capillary hemangioma of the cauda equina: case report of a rare spinal tumor.

Liam P Hughes

Garrett Largoza

Thiago S Montenegro

Caio M Matias

Anthony Stefanelli

See next page for additional authors

Follow this and additional works at: https://jdc.jefferson.edu/neurosurgeryfp

Part of the Neurology Commons, and the Surgery Commons

Let us know how access to this document benefits you

This Article is brought to you for free and open access by the Jefferson Digital Commons. The Jefferson Digital Commons is a service of Thomas Jefferson University's Center for Teaching and Learning (CTL). The Commons is a showcase for Jefferson books and journals, peer-reviewed scholarly publications, unique historical collections from the University archives, and teaching tools. The Jefferson Digital Commons allows researchers and interested readers anywhere in the world to learn about and keep up to date with Jefferson scholarship. This article has been accepted for inclusion in Department of Neurosurgery Faculty Papers by an authorized administrator of the Jefferson Digital Commons. For more information, please contact: JeffersonDigitalCommons@jefferson.edu.

Authors Liam P Hughes, Garrett La and James S Harrop	argoza, Thiago S Monto	enegro, Caio M Matia	s, Anthony Stefanelli,	, Mark T Curtis,

Intradural Extramedullary Capillary Hemangioma of the Cauda Equina: Case Report of a Rare Spinal Tumor

Liam P. Hughes BA¹, Garrett Largoza BA¹, Thiago S. Montenegro MD¹, Caio M. Matias MD PhD¹, Anthony Stefanelli MD¹, Mark T. Curtis MD PhD², James S. Harrop MD¹

- 1. Department of Neurological Surgery, Thomas Jefferson University Hospital, Philadelphia, PA.
- 2. Department of Pathology, Thomas Jefferson University Hospital, Philadelphia, PA.

Liam.Hughes@students.jefferson.edu

Abstract:

Introduction: Intradural extramedullary capillary hemangiomas of the cauda equina are exceedingly rare, with only 20 previous cases reported. In the adult population, these tumors are rare and can arise in the central and peripheral nervous systems from the dura or spinal nerve roots. Intradural capillary hemangiomas of the cauda equina can yield symptoms such as lower extremity weakness, pain, and bladder and bowel dysfunction. The clinical symptomology and surgical management of this rare spinal lesion are reviewed in this case report.

<u>Case Presentation:</u> A 50-year-old male presented with progressive bilateral lower extremity weakness for 2 years, with recent bladder and bowel dysfunction. On physical exam, strength was symmetrically impaired in both lower extremities. Pre-operative magnetic resonance imaging (MRI) of the lumbar spine demonstrated a gadolinium-enhanced intradural lesion at the L4 level. Laminectomy was performed and the lesion was resected. Histopathological analysis determined that the tumor demonstrated features consistent with a capillary hemangioma.

<u>Discussion:</u> Clinically, patients with capillary hemangiomas of the cauda equina present with space-occupying compressive deficits, including progressive low back and lower extremity pain, motor deficits, paresthesias, sensory loss, and bowel and bladder dysfunction. Acute presentation can transpire following a hemorrhagic episode, although this is more associated with cavernous rather than capillary hemangiomas. Our patient demonstrated non-acute, progressive weakness, and late-onset bladder and bowel dysfunction. This report demonstrates that this rare lesion should be included in the differential diagnosis of cauda equina lesions.

Introduction

Capillary hemangiomas are benign tumors typically encountered as soft tissue or cutaneous lesions in the pediatric population [1]. In the adult population, these tumors are rare and can arise in the central and peripheral nervous systems from the dura or spinal nerve roots [1,2]. Intradural capillary hemangiomas of the spine can occur in the lower lumbar region, causing cauda equina syndrome symptoms such as lower extremity weakness, pain, and bladder and bowel dysfunction [3,4]. To date, less than 20 previous reports describing intradural capillary hemangiomas in the cauda equina have been reported (**Table.1**) [4-7]. The clinical symptomology and surgical management of this rare spinal lesion are reviewed in this case report.

Case Presentation

A 50-year-old male presented with progressive bilateral lower extremity weakness for 2 years. He also reported that recently he had developed bladder and bowel dysfunction. His past medical history was relevant for peripheral neuropathy secondary to type 2 diabetes mellitus. On the physical exam, strength was symmetrically impaired in both lower extremities, particularly in the quadriceps (4/5), anterior tibialis (1/5), extensor hallucis longus (1/5), and gastrocnemius (3/5). Sensory examination demonstrated signs of diabetic neuropathy in all four extremities. Patellar and Achilles reflexes were diminished bilaterally at 1+ and 0, respectively. Pre-operative magnetic resonance imaging (MRI) of the lumbar spine demonstrated a gadolinium-enhanced intradural lesion of approximately 1cm at the L4 level, as well as short pedicles suggestive of congenital central stenosis at the L3-L5 levels (**Fig.1**).

A L3-L5 laminectomy was performed, and after the thecal sac was opened, an ovoid intradural lesion was identified. Following meticulous arachnoid dissection, the cauda equina was

separated from the tumor, except for a nerve root that could be seen entering and exiting the lesion. Intraoperative neurophysiological monitoring (IONM) was performed with somatosensory evoked potentials (SSEPs) and electromyography (EMG), and stimulation of the tumor capsule elicited a response in the anterior tibialis, gastrocnemius, and sacral rootlets. The area with the least conductivity in those groups was opened. The great majority of the lesion was resected. Only the fibrotic capsule, which had the neural tissue along its course, was left behind, and there was no change in IONM signals.

The tumor demonstrated features consistent with a capillary hemangioma, as it contained lobules consisting of small vessels lined by single layers of CD31 and ERG positive endothelial cells (**Fig.2**). Mitotic figures were not apparent. S-100 immunohistochemical staining of the tissue sample was also positive at the periphery of the tumor, demonstrating areas of adhesion to the adjacent peripheral nerve root. The patient was discharged on the 5th postoperative day with bilateral improvement in the motor function (quadriceps (5/5), anterior tibialis (right: 2/5; left: 1/5), extensor hallucis longus (1/5), and gastrocnemius (4/5), as well as improvement in sensation in both the lower extremities.

Discussion

Vascular tumors represent 2-7% of intraspinal tumors [8]. Intradural extramedullary capillary hemangiomas of the cauda equina are exceedingly rare, with less than 20 previous cases reported. Of these reported cases, epidemiological findings demonstrate that the highest frequency of tumor occurrence is in males between the age of 40 to 60 [4]. Intradural capillary hemangiomas can arise from the inner surface of the dura, the pia, or from the vasculature of the nerve roots [8].

Clinically, patients with capillary hemangiomas of the cauda equina present with spaceoccupying compressive deficits, including progressive low back and lower extremity pain, motor
deficits, paresthesias, sensory loss, and bowel and bladder dysfunction [7]. Acute presentation
can transpire following a hemorrhagic episode, although this is more associated with cavernous
rather than capillary hemangiomas [1,8]. If possible, early resection is recommended due to the
risk of hemorrhagic conversion, causing rapid neurological deterioration [4]. Our patient
demonstrated non-acute, progressive weakness, and late-onset bladder and bowel dysfunction
consistent with typical findings of the cauda equina lesions. The bilateral weakness that our
patient demonstrated was most likely due to the compounding effects that the space occupying
tumor had on the patient's history of lumbar stenosis.

Management is through surgical resection of the tumor, with full or partial resection being determined by the degree of nerve root involvement. Slight worsening of neurological status has been documented immediately after surgery due to surgical manipulation of the cord. Long-term neurological improvement is typically observed post-operatively, as symptoms usually stem from mass effect alone due to the tumor's non-infiltrative nature [4,8]. If partial resection is performed, patient follow-up is important to monitor recurrence. In our case, total resection was achieved, and neurological improvement was seen on the 5th post-operative day.

Histopathological findings demonstrate lobules with capillary-sized vessels lined with flattened endothelium. The lesions are typically surrounded by a fibrous capsule. The tumor cells stain strongly for endothelial markers such as CD31, CD34, and ERG, and can stain positive for neuron-specific enolase and S-100 as well [8]. On MRI, capillary hemangiomas characteristically show homogeneous hyperintensity post-gadolinium administration, although

6

this finding is not specific, which makes histopathological analysis critical to definitive diagnosis

[1,4].

In conclusion, there are limited descriptions of intradural extramedullary capillary hemangiomas

of the cauda equina in documented literature. This report demonstrates the clinical presentation,

as well as the surgical management, and remarks that this rare lesion should be included in the

differential diagnosis of cauda equina lesions.

Acknowledgements: None.

COI: The authors declare that they have no conflict of interest.

Funding: None.

References:

- 1. Roncaroli F, Scheithauer BW, Krauss WE. Capillary hemangioma of the spinal cord: Report of four cases. *J Neurosurg Spine*. 2000; 93: 148–151.
- 2. Mastronardi L, Guiducci A, Frondizi D, Carletti S, Spera C, Maira G. Intraneural capillary hemangioma of the cauda equina. *Eur Spine J.* 1997; 6: 278–280.
- 3. Roncaroli F, Scheithauer BW, Krauss WE. Hemangioma of spinal nerve root. *J Neurosurg Spine*. 1999; 91: 175–180.
- 4. Liu J, Kim K, Lee-Way J, Lee DJ. Intradural extramedullary capillary hemangioma of the cauda equina: Case report and literature review. *Surg Neurol Int.* 2015; 6: 127.
- 5. Fish C, Sy J, Wong JH-Y. Capillary Hemangioma of the Cauda Equina with High Mitotic Activity: Case Report and Review of the Literature. 2019;4(1):3.
- 6. Pignotti F, Coli A, Fernandez E, Montano N. Capillary hemangioma of the cauda equina. Surg Neurol Int. 2015;6. doi:10.4103/2152-7806.162551
- 7. Unnithan AKA, Joseph TP, Gautam A, Shymole V. Case report of lumbar intradural capillary hemangioma. *Surg Neurol Int.* 2016; 7: S139–S141.
- 8. Miri SM, Habibi Z, Hashemi M, Meybodi A, Tabatabai SA. Capillary hemangioma of cauda equina: a case report. *Cases J.* 2009; 2: 80.

Table 1: Reported cases of capillary hemangiomas of the cauda equina.

Author and Year	Number of	Gender, Age	Level
	Cases		
Mastronardi et al., 1997	1	M, 41	L5
Zander et al., 1998	1	F, 51	L4-5
Holtzman et al., 1999	1	F, 56	L4
Roncaroli et al., 1999	8	Not reported, range of	Cauda equina
		40-62	(levels not reported)
Roncaroli et al., 2000	1	M, 74	L2-3
Ghazi et al., 2006	1	M, 42	L3-4
Ganapathy et al., 2008	1	M, 17	L2-3
Miri et al., 2009	1	M, 20	L3
Jin et al., 2015	1	M, 53	L3-4
Pignotti et al., 2015	1	F, 45	L2
Unnithan et al., 2016	1	F, 54	L4-5
Fish et al., 2019	1	F, 27	L4-5
Present case	1	M, 50	L4

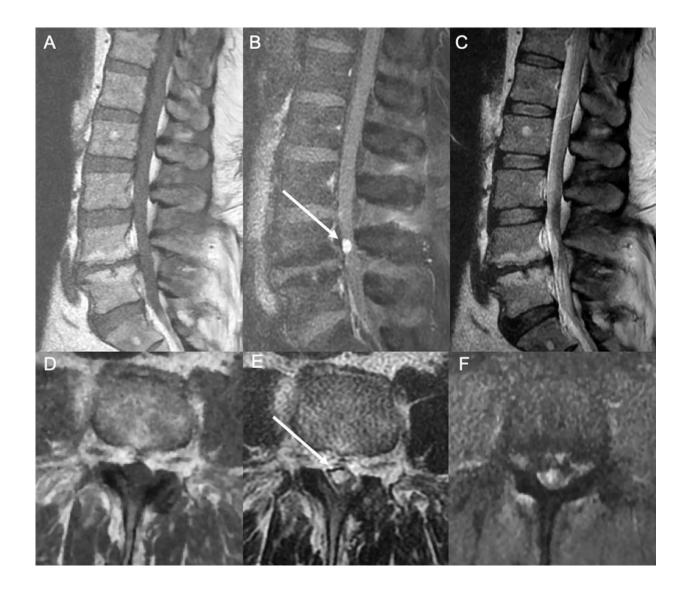

Figure 1. Pre-operative MRI demonstrating enhancement after gadolinium injection (B and E) and compression of the cauda equina at the level of L4 vertebral body. Sagittal (A) and axial (D) T1-weighted images pre-injection show an isointense signal. Sagittal (C) and axial (F) T2-weighted images pre-injection show hyperintense signal.

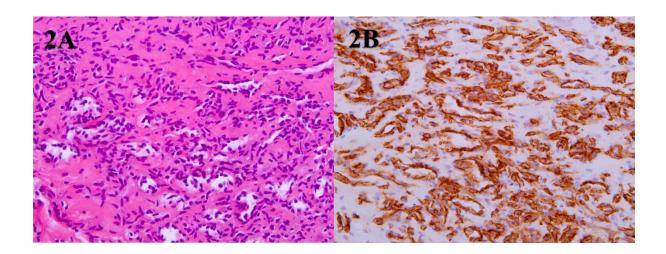

Figure. 2: (A) Hematoxylin & Eosin stain of capillary hemangioma. (B) CD31 stain highlighting endothelial cells.