



**Universiteit
Leiden**
The Netherlands

Thermal ablation combined with transarterial chemoembolization for hepatocellular carcinoma: what is the right treatment sequence?

Hendriks, P.; Sudiono, D.R.; Schaapman, J.J.; Coenraad, M.J.; Tushuizen, M.E.; Takkenberg, R.B.; ... ; Burgmans, M.C.

Citation

Hendriks, P., Sudiono, D. R., Schaapman, J. J., Coenraad, M. J., Tushuizen, M. E., Takkenberg, R. B., ... Burgmans, M. C. (2021). Thermal ablation combined with transarterial chemoembolization for hepatocellular carcinoma: what is the right treatment sequence? *European Journal Of Radiology*, 144. doi:10.1016/j.ejrad.2021.110006

Version: Publisher's Version

License: [Creative Commons CC BY 4.0 license](#)

Downloaded from: <https://hdl.handle.net/1887/3264143>

Note: To cite this publication please use the final published version (if applicable).



Thermal ablation combined with transarterial chemoembolization for hepatocellular carcinoma: What is the right treatment sequence?

P. Hendriks^{a,*}, D.R. Sudiono^b, J.J. Schaapman^c, M.J. Coenraad^c, M.E. Tushuizen^c, R. B. Takkenberg^d, T.T.M. Oosterveer^a, L.F. de Geus-Oei^{a,e}, O.M. van Delden^f, M.C. Burgmans^a

^a Department of Radiology, Leiden University Medical Center, Leiden, the Netherlands

^b Department of Radiology, NWZ Hospital Group, Alkmaar, the Netherlands

^c Department of Gastroenterology and Hepatology, Leiden University Medical Center, Leiden, the Netherlands

^d Department of Gastroenterology and Hepatology, Amsterdam UMC, Amsterdam, the Netherlands

^e Biomedical Photonic Imaging Group, University of Twente, the Netherlands

^f Department of Radiology, Amsterdam University Medical Center, Amsterdam, the Netherlands

ARTICLE INFO

Keywords:

Hepatocellular carcinoma
Chemoembolization
Drug eluting beads
Thermal ablation
Radiofrequency ablation
Microwave ablation
Oncology
Interventional radiology

ABSTRACT

Background: The combination treatment regimen of thermal ablation (TA) and transarterial chemoembolization (TACE) has gained a place in treatment of hepatocellular carcinoma (HCC) lesions > 3 cm unsuitable for surgery. Despite a high heterogeneity in the currently used treatment protocols, the pooled results of combined treatments seem to outperform those of TA or TACE alone. TACE preceding TA has been studied extensively, while results of the reverse treatment sequence are lacking. In this retrospective cohort study we compared the two treatment sequences.

Patients and methods: 38 patients (median age: 68.5 yrs (range 40–84), male: 34, liver cirrhosis: 33, early stage HCC: 21, intermediate stage HCC: 17) were included in two tertiary referral centers, of whom 27 were treated with TA and adjuvant TACE (TA + TACE). The other 11 patients received TA with neoadjuvant TACE (TACE + TA). Overall survival (OS), time to progression (TTP) and local tumor progression (LTP) free survival were determined for the entire cohort and compared between the two treatment sequences.

Results: The median OS of all patients was 52.7 months and the median time to LTP was 11.5 months (censored for liver transplantation). No differences were found with respect to OS between the two treatment sequences. Median time to LTP for TACE + TA was 23.6 months and 8.1 months for TA + TACE ($p = 0.19$).

Discussion: No statistical differences were found for OS, TTP and time to LTP between patients treated with TA combined with neoadjuvant or adjuvant TACE.

1. Introduction

Thermal ablation (TA) is an established treatment for hepatocellular carcinoma (HCC) and considered treatment of choice in HCC lesions < 2 cm, as local tumor progression (LTP) rates are comparable to those after surgical resection [1]. Surgical resection remains the treatment of first choice in larger lesions due to better local control, but carries a high risk of complications, especially in patients with cirrhosis and portal hypertension [2]. In patients who are not suitable candidates for surgical resection, TA or transarterial chemoembolization (TACE) are considered alternative therapies, depending on the tumor characteristics, tumor location, liver function, portal hypertension, performance status [3].

In order to decrease LTP rates after TA treatments of HCC lesions > 3 cm, Lencioni et al. published a first pilot study on the combination of TA with adjuvant TACE (TA + TACE) in 2008 [4]. Subsequent studies most commonly used the reversed sequence of neo-adjuvant TACE before TA (TACE + TA) and confirmed the potential benefit of the combined therapy [5,6]. Over the last decade, the treatment combination has been adopted in many clinical practices. The latest European and American guidelines on HCC management mention the potential benefit of combining TA with TACE for larger lesions, although large phase III trials and validation in western patient populations are lacking [7,8].

A meta-analysis was published on the combined treatment effect of TACE + TA vs. TA alone [9]. The authors included 8 studies in which

* Corresponding author at: Department of Radiology, Leiden University Medical Center, P.O. Box 9600, 2300 RC Leiden, the Netherlands.

E-mail address: p.hendriks@lumc.nl (P. Hendriks).

<https://doi.org/10.1016/j.ejrad.2021.110006>

Received 4 September 2021; Received in revised form 18 October 2021; Accepted 21 October 2021

Available online 26 October 2021

0720-048X/© 2021 The Author(s). Published by Elsevier B.V. This is an open access article under the CC BY license (<http://creativecommons.org/licenses/by/4.0/>).

648 patients were evaluated and significantly better hazard ratios with respect to overall survival (OS) and recurrence free survival were found. Most of the included studies were cohort studies, but the results were also confirmed by a randomized controlled trial from China [10]. Although the evidence for the use of combined TA and TACE treatment in either sequence is growing, treatment schedules are currently heterogeneous and unconcise in the optimal interval between TA and TACE. Moreover, there is a paucity of studies directly comparing the treatment sequences.

In 2009, the combined treatment regimen was adopted in our clinical practices. Adjuvant TACE after TA was the initial treatment sequence. This was later changed to neoadjuvant TACE prior to TA, due to growing clinical evidence for that treatment sequence. In this retrospective cohort study we compared the effectiveness of both treatment regimens in terms of local tumor control, time to progression (TTP) and OS.

2. Methodology

2.1. Patients

This was a retrospective cohort study performed in two academic tertiary referral centers. Between January 2009 and April 2020, 38 patients were treated with a combination of TA and TACE and had a minimum follow up duration of one year. All patients had de novo unresectable HCC, diagnosed in accordance with the European Association for the Study of the Liver (EASL) guidelines [7]. Consensus on combined treatment with TACE and TA was reached in multidisciplinary tumor board meetings for all patients, attended by at least a hepatologist, surgeon, (interventional) radiologist, pathologist and oncologist. The preferred treatment order was changed from adjuvant TACE to neoadjuvant TACE prior to TA in 2015 in both centres.

Selection criteria for undergoing the treatments included a Child-Pugh classification of A or B and Eastern Cooperation Oncology Group (ECOG) performance status of < 2. Ineligibility criteria were radiologic evidence of vascular invasion into portal/hepatic vein branches, extrahepatic metastases, severe liver dysfunction (Child-Pugh C), significant and uncorrectable coagulopathy (International Normalized Ratio (INR) > 1.7, platelet count < 50 * 10⁹/mm³).

2.2. Thermal ablation

Percutaneous TA was performed under general anesthesia with image guidance using ultrasound and/or CT. Three different radiofrequency ablation (RFA) systems were used throughout the study period, of which two were single electrode systems (3 cm exposed tip Covidien (Medtronic Covidien, Fridley, Minnesota, USA) and StarBurst XL (Angiodynamics, Amsterdam, The Netherlands)) and one multiple electrodes switch-control system (3 or 4 cm exposed Cooltip (Covidien)). Two microwave ablation (MWA) systems were used: Amica (HS Hospital Service, Rome, Italy) and Emprint (Covidien/Medtronic, Minneapolis, USA). Immediate intraprocedural post-ablation contrast-enhanced computed tomography (CECT) was performed on a 16 or 64 slice spiral CT-scanner. Technical success was defined as 'complete coverage of the tumor by the ablation necrosis as assessed by juxta-positioning of pre- and procedural cross-sectional images and absence of tumor enhancement on the immediate post-ablation CECT'. Immediate re-ablation was performed when no technical success was reached at the first attempt.

2.3. Transarterial chemoembolization

Using a transfemoral approach, selective angiography was performed of the common, lobar and (sub)segmental hepatic arteries. Contrast-enhanced cone-beam computed tomography (CBCT) was performed in most patients to assess the local vascular tumor supply (XperCT, Philips Healthcare, Best, The Netherlands). Catheter positions were chosen as selective as possible and 100–300 µm and 300–500 µm

DC Beads were used, loaded with a maximum of 75 mg of doxorubicin per vial (Boston Scientific, Natick, Massachusetts, USA) and up to 150 mg of doxorubicin per patient. In early years of this study, both 100–300 µm and 300–500 µm were used. The treatment protocol was later changed to 100–300 µm beads only, as evidence came available that smaller beads penetrate more distally and may thus cause more extensive tumor necrosis. Endpoints for the treatment were arterial flow stasis or the total infusion of DC Beads with up to 150 mg of doxorubicin. Hepatic angiography was performed immediately after embolization and technical success was defined as the successful delivery of the DC Beads with absence of tumor blush on the last angiogram.

2.4. Follow-up

Imaging was performed 6 weeks after TA and then continued every 3 months until untreatable disease or death, using dynamic gadolinium enhanced magnetic resonance imaging (GE-MRI) or CECT. In one centre, FU was reduced to every 6 months after 2 years of complete remission. Local tumor progression (LTP) was defined as the presence of tumor enhancement on a follow-up scan within or directly bordering the treated tumor. LTP was distinguished from distant intrahepatic recurrence or extrahepatic metastatic disease. Included patients had at least one year follow-up. Patients were followed until death, last follow-up or the end of the study (08-2021).

2.5. Outcomes

Effectivity was evaluated as Time to LTP, TTP of any kind (LTP, intrahepatic metastases or distant metastases) and OS. Complications were evaluated according to the Common Terminology Criteria for Adverse Effects (CTCAE) version 5.0.

2.6. Statistical analysis

Statistical analyses were performed using RStudio 1.4.1106. Continuous variables were compared using an unpaired *t*-test for normally distributed, continuous variables and Mann-Whitney U for non-normally distributed data. The Chi-square test was used to compare categorical variables.

Univariate and multivariate Cox's proportional hazards models were used to evaluate the predictive factors of survival. The factors age, sex, cirrhosis, ECOG score, Child-Pugh score, number of lesions, lesion size, BCLC stage, treatment order, and liver transplantation after treatment were evaluated. Factors with a *p*-value < 0.2 in the univariate analyses were considered to be potential predictors of survival and were further analysed in the multivariate analysis.

Survival analyses for OS, TTP and time to LTP were performed using Kaplan Meier estimates. Starting point was set at the date of treatment completion. Censoring was applied in comparative survival analyses to patients that underwent liver transplantation, and in all Kaplan-Meier analyses for cases that were lost to follow up. Moreover, survival was censored for patients who were still alive at the closeout date. Differences in OS, TTP and LTP free survival were tested for using the log-rank test. *P*-values of <0.05 were considered statistically significant.

3. Results

3.1. Baseline characteristics

Baseline characteristics of all patients are shown in Table 1. In total 38 patients were included with a median age of 68.5 years old, of which 34 were male. Underlying liver cirrhosis was found in 33 patients, all with Child-Pugh A cirrhosis. Most patients had 1 lesion (*n* = 21), 15 patients had 2 lesions and 2 patients had 3 lesions. The median tumor size of the largest lesion was 40 mm (range: 21–69 mm). An example of both treatment sequences can be found in Fig. 1.

Table 1
Patient characteristics of analyzed patients.

		Total		TA + TACE		TACE + TA		p-value
Total		38		27		11		
Age (years)	median (range)	68.5	(40–84)	65	(40–84)	70	(54–78)	0.351
Sex	male	34	89.5%	23	85.2%	11	100%	0.238
Center	Center 1	31	81.6%	23	85.2%	8	72.7%	0.370
	Center 2	7	18.4%	4	14.8%	3	27.3%	
Cirrhosis	yes	33	86.8%	22	81.5%	10	90.1%	0.429
Etiology of cirrhosis*	Hepatitis B	4		4		0		
	Hepatitis C	11		6		5		
	Alcoholic liver disease	16		11		5		
	NASH	6		3		2		
	Other	3		3		0		
Child-Pugh	A5	22	66.7%	18	81.8%	4	36.4%	<0.001*
	A6	11	33.3%	4	18.2%	7	63.6%	
ECOG score	0	33	86.8%	23	85.2%	10	90.9%	0.636
	1	5	13.2%	4	14.8%	1	9.1%	
BCLC stage	early	21	55.3%	13	48.1%	8	72.7%	0.167
	intermediate	17	44.7%	14	51.9%	3	27.3%	
Number of lesions	1	21	55.3%	13	48.1%	8	72.7%	0.216
	2	15	39.4%	13	48.1%	2	18.2%	
	3	2	5.3%	1	3.8%	1	9.1%	
Size largest lesion (mm)	median (range)	40	(21–69)	43	(30–69)	37	(21–55)	0.034*
Type of TA	RFA	33	86.8%	25	92.6%	8	72.7%	0.100
	MWA	5	13.2%	2	7.4%	3	27.3%	
Size TACE particles	100–300 µm	32		25		7		
	300–500 µm	6		5		1		
	Unknown	5		2		3		
Dose of doxorubicin (mg)	median (range)	50	(25–100)	50	(25–100)	67.5	(25–100)	0.510
Consecutive treatments	Thermal ablation	15	39.5%	12	44.4%	3	27.3%	0.272
	Liver transplantation	12	31.6%	10	37.0%	2	18.2%	0.231
	TACE	11	28.9%	8	29.6%	3	27.3%	0.334
	TARE	3	7.9%	3	11.1%	0	–	<0.001*
	Sorafenib	9	23.7%	8	29.6%	1	9.1%	0.237
Year of treatment	2009–2014	25	65.8%	24	88.9%	1	9.1%	<0.001*
	2015–2020	13	34.2%	3	11.1%	10	90.9%	

NASH = Non-alcoholic steatohepatitis, ECOG = Eastern Cooperative Oncology Group, BCLC = Barcelona Clinic for Liver Cancer, TA = Thermal ablation, RFA = Radiofrequency ablation, MWA = Microwave ablation, TACE = Transarterial chemoembolization, TARE = Transarterial radioembolization. *More etiological factors could apply to one patient. *Statistically significant.

Statistically significant differences between the two cohorts of different treatment sequences were found with respect to Child-Pugh score (higher for patients treated with neo-adjuvant TACE, $p < 0.001$), lesion size (larger for patients treated with adjuvant TACE, $p = 0.034$), the use of TARE as consecutive treatment (used more often in patients treated with adjuvant TACE) and year of treatment (the treatment sequence changed from adjuvant TACE to neoadjuvant TACE). All details can be found in Table 1. Data on the TACE particle size were missing in 5 patients. In 5 patients, both small sized (100–300 µm) and larger sized (300–500 µm) particles were used.

3.2. Cox proportional hazards model

Table 2 shows the results of the univariate and multivariate analysis for survival. BCLC stage and liver transplantation were the only covariates that showed a p-value < 0.2 in the univariate analysis. After multivariate analysis, only liver transplantation contributed significantly to survival with a hazard ratio of 0.05 (CI 95%: 0.01–0.27) and p-value of < 0.001 .

3.3. Treatment outcome

Technical success of TA and TACE was achieved in all patients. Two out of 38 patients were lost to follow-up. The median survival was 52.7 months for all patients. Fig. 2 demonstrates the corresponding Kaplan-Meier curve. The 1-year, 2-year, 3-year, 4 year and 5-year OS are respectively 86.5%, 62.3.1%, 55.5%, 51.2% and 47.0%.

Disease progression occurred in 28/38 patients with a median TTP of 4.8 months. LTP occurred in 20/38 patients. Median time to LTP was 11.5 months. Fig. 3 shows the corresponding TTP and time to LTP

curves, censored for liver transplantation.

3.4. Treatment sequence

Adjuvant TACE was performed after TA in 27/38 patients with an average interval of 3.52 days (SD = 6.81). In the other 11 patients, patients first underwent neoadjuvant TACE followed by TA with an average interval of 30.73 days (SD = 25.15). OS curves were similar between those groups ($p = 0.68$). Median TTP was 12.8 months for TACE + TA and 2.8 months for TA + TACE ($p = 0.30$). Time to LTP was 23.6 months for TACE + TA and 8.1 months for TA + TACE ($p = 0.19$) The corresponding Kaplan-Meier curves can be found in Fig. 4.

3.5. Complications

One grade CTCAE 5.0 grade 5 complication occurred. In a patient who was treated for a large (47 mm) HCC lesion in the liver dome. This procedure was complicated by a right sided pneumothorax for which a chest tube was inserted. The next day, super selective TACE was performed. Five days later, the patient developed sepsis as a result of *E. coli* peritonitis. Despite treatment with percutaneous drainage and antibiotics, the patient died 23 days after TA as a result of sepsis and hepatorenal syndrome. Two patients developed a liver abscess days after ablation, which were successfully treated with percutaneous drainage and antibiotics (CTCAE 5.0 grade 3 and 4). Moreover 6 complications were graded 1 or 2 (mostly post-TACE symptoms). All grade 2–5 complications ($n = 6$) were reported in patients who underwent adjuvant TACE.

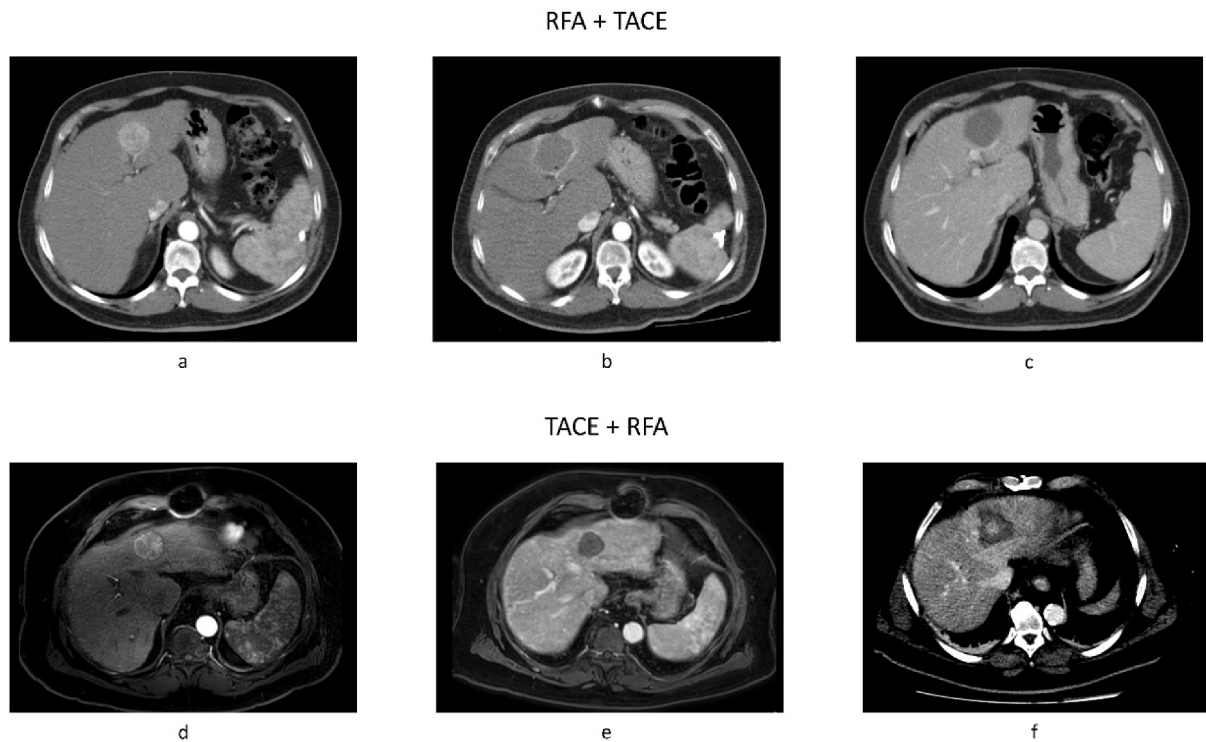

Fig. 1. Two cases of patients treated with different treatment sequences. Adjuvant TACE was used in the first case (A: diagnostic CT, B: post-ablation CT, C: post TACE CT) Neo-adjuvant TACE was used in the second case (D: pre-treatment gadolinium-enhanced MRI in arterial phase, E: pre-treatment gadolinium-enhanced MRI in portal venous phase, F: post-treatment CT scan).

Table 2
Univariate and multivariate analysis for survival.

	HR (95% CI)	p-value	HR (95% CI)	p-value
Age	1.03 (0.99–1.07)	0.178		
Sex	0.98 (0.28–3.46)	0.976		
Cirrhosis	1.15 (0.33–4.03)	0.830		
ECOG score	1.75 (0.39–7.85)	0.466		
BCLC stage	0.54 (0.21–1.36)	0.190	1.65 (0.59–4.61)	0.337
Child Pugh	1.79 (0.67–4.82)	0.246		
Number of Lesions	0.65 (0.30–1.39)	0.264		
Lesion size	1.02 (0.99–1.05)	0.239		
Treatment sequence	1.24 (0.44–3.52)	0.684		
Liver transplantation	0.07 (0.01–0.31)	<0.001	0.05 (0.01–0.27)	<0.001

HR = hazard ratio, CI = confide interval, ECOG = eastern cooperative oncology group, BCLC = Barcelona clinic for liver cancer.

3.6. Consecutive treatments

Liver transplantation was performed in 12/38 patients treated with the combined regimen of TA and TACE. The median time to transplantation was 419 days (range: 183–1373 days). In one transplanted patient, recurrent disease was found 3 years after transplantation. No disease progression was found in all other transplanted patients. Details on all other consecutive treatments can be found in [Table 1](#).

4. Discussion

In this retrospective cohort study, we evaluated the effect of combined TA and TACE treatment on OS, TTP and time to LTP. In the multivariate analysis of survival, only liver transplantation as consecutive treatment turned out to be an independent covariate. In the Kaplan-Meier analysis, median time to LTP was 23.6 months for TACE + TA and 8.1 months for TA + TACE ($p = 0.19$). No statistical difference was found between the groups, but local tumor control can be considered a goal itself as combined TA and TACE can be used as bridging therapy to liver transplantation [11].

The median OS of 52.7 months corresponds to expected OS for early and intermediate stage HCC patients according to the BCLC criteria [3]. [Table 3](#) shows an overview of clinical trials studying the TA + TACE treatment combinations with respect to treatment protocol and clinical outcomes. Our results are in general comparable to those of other clinical studies. Very limited data are available on the combination of TA followed by TACE. One clinical study was found comparing TA + TACE with TACE + TA by El Dorry et al. and they found median disease-free survival of 17.1 months for TACE + TA vs 23.2 months for TA + TACE ($p > 0.05$) [12]. These results confirm our results as no statistical differences were found. Uncensored, the TTP in our study was 14.2 months, which is slightly lower than in the study by El Dorry et al.

As shown in [Table 3](#), considerable heterogeneity exist between the treatment protocols in the various studies. Besides the sequence of both treatments, variability exists in patient selection, interval between the treatments, type of ablation (RFA and/or MWA) and type of TACE (conventional TACE (cTACE) or drug-eluting bead TACE (DEB-TACE)). Most clinical evidence is available for the use of TACE + TA. The rationale for this treatment sequence is that TACE causes vessel occlusion and reduced tumor perfusion, potentially resulting in volume reduction, reduction of ‘heat-sink’ and larger ablation zones [13]. A less studied alternative is TA + TACE. TA causes hyperemia in the liver parenchyma surrounding the area of coagulation necrosis and this

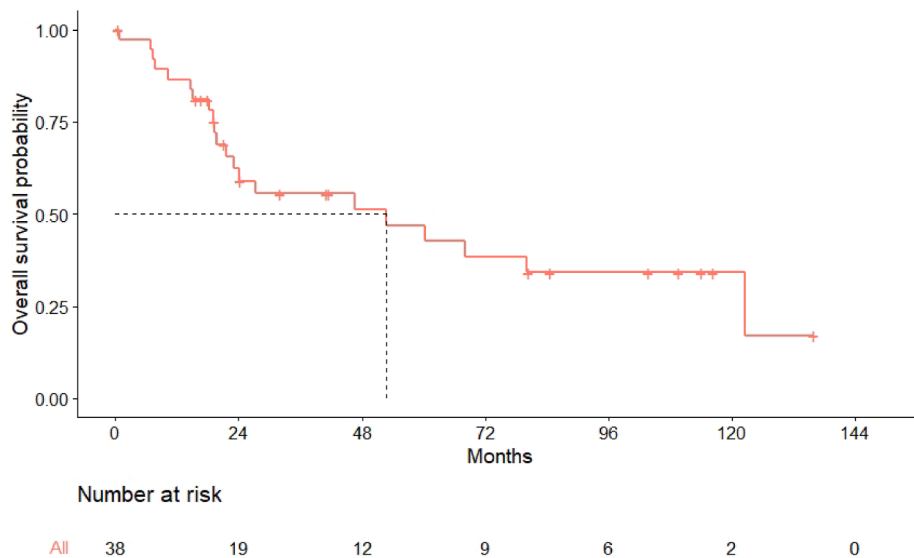

Fig. 2. Kaplan-Meier overall survival function of all patients treated with combined TA + TACE.

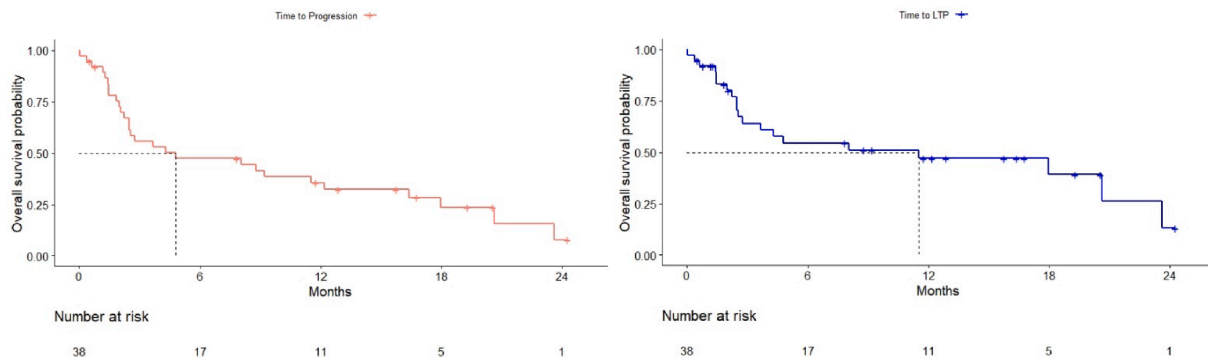

Fig. 3. Left: Kaplan-Meier analysis of the TTP, censored for liver transplantation. Right: Kaplan-Meier analysis of the Time to LTP, censored for liver transplantation.

hyperemia is utilized to target residual tumor cells or satellite lesions. It is hypothesized that by performing TACE within several days after TA, the hyperemia will cause preferential flow and high uptake of chemoembolic drugs in the tissue surrounding the ablation. Furthermore, insufficiently heated tumor tissue may have reduced cell resistance to drugs used in TACE [13]

In our study, RFA and MWA were used interchangeably. The available literature indicates that OS is comparable between the two techniques, but differences between RFA and MWA may affect the combinational effect when ablation is combined with TACE [14–17]. Compared to RFA, MWA is less susceptible to heat-sink and tissue perfusion. This may reduce the added value of TACE in a neoadjuvant setting. Also, ablation times are shorter with MWA and intratumoral temperatures tend to be higher. Both factors would potentially influence the degree of hyperemia that occurs in the surrounding liver parenchyma after ablation. This may potentially reduce the efficacy of TACE in an adjuvant setting [14–17].

With respect to TACE technique, patients in our study underwent TACE with drug eluting beads (DEB-TACE) rather than conventional TACE (cTACE). After cTACE, lipiodol causes visualization of the targeted lesion on a non-contrast CT-scan, which may help needle positioning when TA is performed after TACE. Although limited evidence suggests DEB-TACE may yield better local control when used as single therapy [18,19], the influence of different TACE techniques when combined with TA has not been studied. Further research is warranted to determine how synergy between TA and TACE is best achieved.

The main limitations of this study are its limited number of included

patients and its retrospective nature. Comparative analysis to a matching group from our own institutions was not performed as the selection criteria for the combined treatment regimen was distinctly different from patients undergoing either TA or TACE only. Instead, we chose to validate our results with evidence available from other studies to TA and TACE combined treatments and to perform a comparative analysis within our own cohort only between the treatment sequences. Comparison between the two groups was hampered by the low number of patients, in particular in the TACE + TA group.

5. Conclusion

There is growing evidence for the combined treatment regimen of TA and TACE for HCC lesions > 3 cm. The vast majority of clinical evidence is available on TACE as a neoadjuvant treatment prior to TA. Our retrospective clinical data contributes to this field as we have compared the two treatment sequences in a western cohort. No difference in OS or LTP was found between the TA with adjuvant TACE and TA with neoadjuvant TACE groups.

CRediT authorship contribution statement

P. Hendriks: Conceptualization, Data curation, Formal analysis, Investigation, Methodology, Writing – original draft. **D.R. Sudiono:** Conceptualization, Data curation, Writing – original draft. **J.J. Schaaapman:** Data curation, Writing – original draft. **M.J. Coenraad:** Methodology, Resources, Writing – review & editing. **M.E. Tushuizen:**

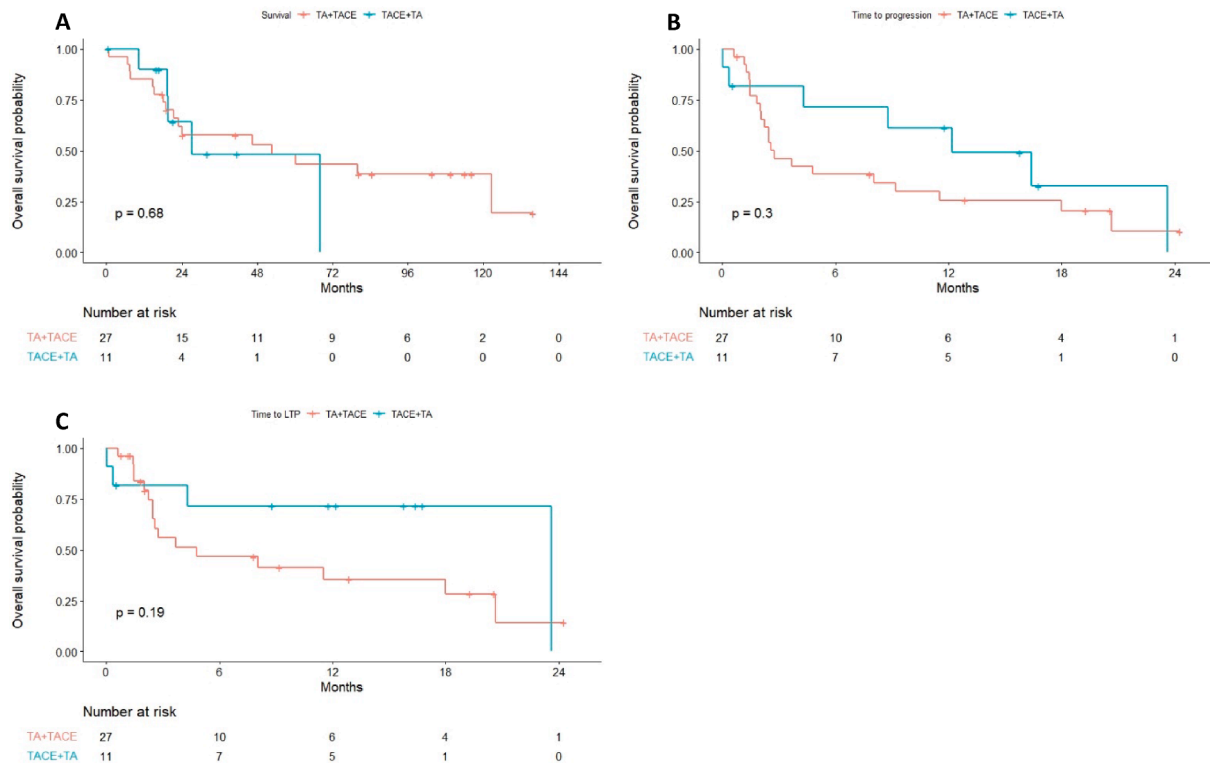

Fig. 4. Kaplan-Meier curves of differences between treatment sequences TA + TACE (orange) and TACE + TA (turquoise). A: overall survival. B: Time to progression. C: Time to local tumor progression.

Table 3

Overview of treatment regimens and clinical outcomes of previous studies. All survival data are in months. OS = Overall survival, PFS = Progression free survival, TTP = Time to progression, RFA = radiofrequency ablation, MWA = microwave ablation, DEB-TACE = drug-eluting beads transarterial chemoembolization, cTACE = conventional transarterial chemoembolization.

Article	Lesion size	Treatment	Interval	Overall Survival (OS in %)			Progression Free Survival (PFS in %)			Median/ Mean OS	Median/ Mean TTP
				1 year	2 year	3 year	1 year	2 year	3 year		
Lencioni et al. [4]	5.0 cm (3.3–7.0)	RFA + DEB-TACE	<24 h	–	–	–	–	–	–	–	
Sheta et al. [17]	4.2–5.6	RFA + cTACE	same session	–	–	–	–	–	–	–	
	4.8–5.6	MWA + cTACE	same session	–	–	–	–	–	–	–	
Wang et al. [20]	1.5–10 cm	RFA + cTACE	1–2 months	83.1	55.7	43.7	–	–	–	–	
El Dorry et al. [12]	–	RFA + TACE*	same session	100	74	–	–	–	–	23.2	
		TACE* + RFA	same session	85	64	–	–	–	–	17.1	
Lin et al. [21]	3–5 cm	TACE* + RFA	1 week	90.6	72	53.1	75	50	34	–	
Peng et al. [10]	<7 cm	cTACE + RFA	<2 weeks	92.6	66.6	–	79.4	60.6	–	–	
Morimoto et al. [22]	3.1–5.0 cm	cTACE + RFA	same day	100	93	93	67	19	–	–	
Shibata et al. [23]	0.8–3.0 cm	cTACE + RFA	1 week	100	100	84.8	85.6	82.4	82.4	–	
Yan et al. [24]	1.1–15.6	cTACE + RFA	1–14 days	–	–	–	–	–	–	46	
Zhang et al. [25]	3.75 (SD: 1.21)	DEB-TACE + RFA	1–2 weeks	97.5	84.7	66.1	75	51.7	35.4	–	
Liu et al. [26]	<5 cm	cTACE + RFA	7–15 days	76.2	–	37.1	43.2	–	18	27.6	
Sun et al. [27]	<7 cm	cTACE + RFA	1 week	94.4	–	70.8	76.4	–	37.1	–	
Abdelaziz et al. [15]	4.6 ± 1.9 cm	cTACE + RFA	<2 weeks	–	–	–	73.1	40.6	16.2	–	
	4.2 ± 1.9 cm	cTACE + MWA	<2 weeks	–	–	–	83.3	64.7	64.7	–	
Zhu et al. [28]	2.7 (2.1–4.8)	DEB-TACE + RFA	1–3 months	–	–	–	–	–	–	12.5	

*Type of TACE not specified.

Methodology, Resources, Writing – review & editing. **R.B. Takkenberg:** Resources, Writing – review & editing. **T.T.M. Oosterveer:** Data curation, Formal analysis, Writing – review & editing. **L.F. de Geus-Oei:**

Methodology, Supervision, Writing – review & editing. **O.M. van Del-den:** Data curation, Resources, Supervision, Writing – review & editing. **M.C. Burgmans:** Conceptualization, Investigation, Methodology,

Resources, Supervision, Writing – review & editing.

Declaration of Competing Interest

The authors declare that they have no known competing financial interests or personal relationships that could have appeared to influence the work reported in this paper.

References

- [1] T. Livraghi, F. Meloni, M. Di Stasi, E. Rolle, L. Solbiati, C. Tinelli, S. Rossi, Sustained complete response and complications rates after radiofrequency ablation of very early hepatocellular carcinoma in cirrhosis: Is resection still the treatment of choice? *Hepatology* 47 (1) (2008) 82–89.
- [2] R. Lencioni, L. Crocetti, Local-regional treatment of hepatocellular carcinoma, *Radiology* 262 (1) (2012) 43–58.
- [3] A. Forner, M. Reig, J. Bruix, Hepatocellular carcinoma, *The Lancet* 391 (10127) (2018) 1301–1314.
- [4] R. Lencioni, L. Crocetti, P. Petruzzi, C. Vignali, E. Bozzi, C. Della Pina, I. Bargellini, D. Cioni, F. Oliveri, P. De Simone, C. Bartolozzi, M. Brunetto, F. Filipponi, Doxorubicin-eluting bead-enhanced radiofrequency ablation of hepatocellular carcinoma: a pilot clinical study, *J. Hepatol.* 49 (2) (2008) 217–222.
- [5] X. Yin, L. Zhang, Y.-H. Wang, B.-H. Zhang, Y.-H. Gan, N.-L. Ge, Y.-i. Chen, L.-X. Li, Z.-G. Ren, Transcatheter arterial chemoembolization combined with radiofrequency ablation delays tumor progression and prolongs overall survival in patients with intermediate (BCLC B) hepatocellular carcinoma, *BMC Cancer* 14 (1) (2014), <https://doi.org/10.1186/1471-2407-14-849>.
- [6] T. Yamanaka, K. Yamakado, H. Takaki, A. Nakatsuka, K. Shiraki, H. Hasegawa, Y. Takei, K. Takeda, Ablative zone size created by radiofrequency ablation with and without chemoembolization in small hepatocellular carcinomas, *Jpn. J. Radiol.* 30 (7) (2012) 553–559.
- [7] P.R. Galle, A. Forner, J.M. Llovet, V. Mazzaferro, F. Piscaglia, J.-L. Raoul, P. Schirmacher, V. Vilgrain, EASL clinical practice guidelines: management of hepatocellular carcinoma, *J. Hepatol.* 69 (1) (2018) 182–236.
- [8] J.K. Heimbach, L.M. Kulik, R.S. Finn, C.B. Sirlin, M.M. Abecassis, L.R. Roberts, A. X. Zhu, M.H. Murad, J.A. Marrero, AASLD guidelines for the treatment of hepatocellular carcinoma, *Hepatology* 67 (1) (2018) 358–380.
- [9] Q.-W. Chen, H.-F. Ying, S. Gao, Y.-H. Shen, Z.-Q. Meng, H. Chen, Z. Chen, W.-J. Teng, Radiofrequency ablation plus chemoembolization versus radiofrequency ablation alone for hepatocellular carcinoma: a systematic review and meta-analysis, *Clin. Res. Hepatol. Gastroenterol.* 40 (3) (2016) 309–314.
- [10] Z.-W. Peng, Y.-J. Zhang, M.-S. Chen, et al., Radiofrequency ablation with or without transcatheter arterial chemoembolization in the treatment of hepatocellular carcinoma: a prospective randomized trial, *J. Clin. Oncol.* 31 (2012) 426–432.
- [11] V. Mazzaferro, J.M. Llovet, R. Miceli, S. Bhoori, M. Schiavo, L. Mariani, T. Camerini, S. Roayaie, M.E. Schwartz, G.L. Grazi, R. Adam, P. Neuhaus, M. Salizzoni, J. Bruix, A. Forner, L. De Carlis, U. Cillo, A.K. Burroughs, R. Troisi, M. Rossi, G.E. Gerunda, J. Lerut, J. Belghiti, I. Boin, J. Gugenheim, F. Rochling, B. Van Hoek, P. Majno, Predicting survival after liver transplantation in patients with hepatocellular carcinoma beyond the Milan criteria: a retrospective, exploratory analysis, *Lancet Oncol.* 10 (1) (2009) 35–43.
- [12] A.K. El Dorry, M.K. Shaker, N.F. El-Fouly, et al., Effectiveness of combined therapy radiofrequency ablation/transarterial chemoembolization versus transarterial chemoembolization/radiofrequency ablation on management of hepatocellular carcinoma, *Eur. J. Gastroenterol. Hepatol.* (2020).
- [13] R. Iezzi, M. Pompili, A. Posa, G. Coppola, A. Gasbarrini, L. Bonomo, Combined locoregional treatment of patients with hepatocellular carcinoma: State of the art, *World J. Gastroenterol.* 22 (2016) 1935–1942.
- [14] R. Vasanani, M. Ginsburg, O. Ahmed, T. Doshi, J. Hart, H. Te, T.G. Van Ha, Radiofrequency and microwave ablation in combination with transarterial chemoembolization induce equivalent histopathologic coagulation necrosis in hepatocellular carcinoma patients bridged to liver transplantation, *Hepatobiliary Surgery Nutr.* 5 (3) (2016) 225–233.
- [15] A.O. Abdelaziz, A.H. Abdelmaksoud, M.M. Nabeel, et al., Transarterial chemoembolization combined with either radiofrequency or microwave ablation in management of hepatocellular carcinoma, *Asian Pacific J. Cancer Prevent.: APJCP* 18 (2017) 189–194.
- [16] L.M. Thornton, R. Cabrera, M. Kapp, M. Lazarowicz, J.D. Vogel, B.B. Toskich, Radiofrequency vs microwave ablation after neoadjuvant transarterial bland and drug-eluting microsphere embolization for the treatment of hepatocellular carcinoma, *Curr. Probl. Diagn. Radiol.* 46 (6) (2017) 402–409.
- [17] E. Sheta, F. El-Kalla, M. El-Gharib, A. Kobtan, M. Elhendawy, S. Abd-El salam, L. Mansour, I. Amer, Comparison of single-session transarterial chemoembolization combined with microwave ablation or radiofrequency ablation in the treatment of hepatocellular carcinoma: a randomized-controlled study, *Eur. J. Gastroenterol. Hepatol.* 28 (10) (2016) 1198–1203.
- [18] P. Wen, S.-D. Chen, J.-R. Wang, Y.-H. Zeng, Comparison of treatment response and survival profiles between drug-eluting bead transarterial chemoembolization and conventional transarterial chemoembolization in Chinese hepatocellular carcinoma patients: a prospective cohort study, *Oncol. Res.* 27 (5) (2019) 583–592.
- [19] Y.-S. Liu, C.-Y. Lin, M.-T. Chuang, C.-Y. Lin, Y.-S. Tsai, C.-K. Wang, M.-C. Ou, Five-year outcome of conventional and drug-eluting transcatheter arterial chemoembolization in patients with hepatocellular carcinoma, *BMC Gastroenterol.* 18 (1) (2018), <https://doi.org/10.1186/s12876-018-0848-1>.
- [20] Y.H. Wang, J.F. Liu, F. Li, et al., Radiofrequency ablation combined with transarterial chemoembolization for unresectable primary liver cancer, *Chin. Med. J.* 122 (2009) 889–894.
- [21] J.J. Lin, W. Wu, X.F. Jiang, X.J. Jin, L.J. Lu, L.W. Bao, Clinical outcomes of radiofrequency ablation combined with transcatheter arterial chemoembolization for the treatment of hepatocellular carcinoma: a single-center experience, *Zhonghua zhong liu za zhi [Chin J. Oncol.]* 35 (2013) 144–147.
- [22] M. Morimoto, K. Numata, M. Kondou, A. Nozaki, S. Morita, K. Tanaka, Midterm outcomes in patients with intermediate-sized hepatocellular carcinoma, *Cancer* 116 (23) (2010) 5452–5460.
- [23] T. Shibata, H. Isoda, Y. Hirokawa, S. Arizono, K. Shimada, K. Togashi, Small hepatocellular carcinoma: is radiofrequency ablation combined with transcatheter arterial chemoembolization more effective than radiofrequency ablation alone for treatment? *Radiology* 252 (3) (2009) 905–913.
- [24] L. Yan, Y. Ren, K. Qian, X. Kan, H. Zhang, L. Chen, B. Liang, C. Zheng, Sequential transarterial chemoembolization and early radiofrequency ablation improves clinical outcomes for early-intermediate hepatocellular carcinoma in a 10-year single-center comparative study, *BMC Gastroenterol.* 21 (1) (2021), <https://doi.org/10.1186/s12876-021-01765-x>.
- [25] Y. Zhang, M.-W. Zhang, X.-X. Fan, D.-F. Mao, Q.-H. Ding, L.-H. Zhuang, S.-Y. Lv, Drug-eluting beads transarterial chemoembolization sequentially combined with radiofrequency ablation in the treatment of untreated and recurrent hepatocellular carcinoma, *World J. Gastrointestinal Surg.* 12 (8) (2020) 355–368.
- [26] W. Liu, H. Xu, X. Ying, D. Zhang, L. Lai, L. Wang, J. Tu, J. Ji, Radiofrequency ablation (RFA) combined with transcatheter arterial chemoembolization (TACE) for patients with medium-to-large hepatocellular carcinoma: a retrospective analysis of long-term outcome, *Med. Sci. Monitor: Int. Med. J. Exp. Clin. Res.* 26 (2020), <https://doi.org/10.12659/MSM.923263>.
- [27] Y. Sun, S. Ji, H. Ji, L. Liu, C. Li, Clinical efficacy analysis of transcatheter arterial chemoembolization (TACE) combined with radiofrequency ablation (RFA) in primary liver cancer and recurrent liver cancer, *J. BUON: Off. J. Balkan Union Oncol.* 24 (2019) 1402–1407.
- [28] D. Zhu, D. Yuan, Z. Wang, S. Chen, Efficacy of drug-eluting bead transarterial chemoembolization (DEB-TACE) combined with radiofrequency ablation versus DEB-TACE alone in Chinese hepatocellular carcinoma patients, *Medicine* 98 (2019).