



UvA-DARE (Digital Academic Repository)

The Artisan aphakia intraocular lens in the paediatric eye

Sminia, M.L.

Publication date
2012

[Link to publication](#)

Citation for published version (APA):

Sminia, M. L. (2012). *The Artisan aphakia intraocular lens in the paediatric eye*. [Thesis, fully internal, Universiteit van Amsterdam].

General rights

It is not permitted to download or to forward/distribute the text or part of it without the consent of the author(s) and/or copyright holder(s), other than for strictly personal, individual use, unless the work is under an open content license (like Creative Commons).

Disclaimer/Complaints regulations

If you believe that digital publication of certain material infringes any of your rights or (privacy) interests, please let the Library know, stating your reasons. In case of a legitimate complaint, the Library will make the material inaccessible and/or remove it from the website. Please Ask the Library: <https://uba.uva.nl/en/contact>, or a letter to: Library of the University of Amsterdam, Secretariat, Singel 425, 1012 WP Amsterdam, The Netherlands. You will be contacted as soon as possible.

ADDENDUM

FOLLOW-UP FORM

FOLLOW-UP FORM FOR FUTURE STUDIES ON THE ARTISAN APHAKIA IOL

It is in the best interest of our patients to share the knowledge and the broad experience with the Artisan aphakia IOL that we, paediatric ophthalmologists in the Netherlands, (have) gather(ed). In this thesis we presented the encouraging long-term outcome data of 37 paediatric eyes after Artisan aphakia IOL implantation. Analysis of larger data sets may result in more definite conclusions.

While performing the studies presented in this thesis and while analysing the results reported in this thesis, we composed a data set of which we feel it should be included in a follow-up form for future studies on the Artisan aphakia IOL. An example of the follow-up form can be found below.

Future studies on the outcome after Artisan aphakia IOL implantation in paediatric eyes should focus on eyes with a loss of capsular support due to (surgical) trauma, Marfan syndrome and lens dislocation due to other systemic disorders or isolated eye diseases. We suggest that children aged 4 to 16 years are included in future studies.

Many ophthalmic investigations require a cooperative patient that is capable to sit upright and concentrate for some time. Therefore a reliable and complete data set can only be obtained in children of approximately 4 years and older. However, also in children younger than 4 years of age it is advised to perform as many tests as possible.



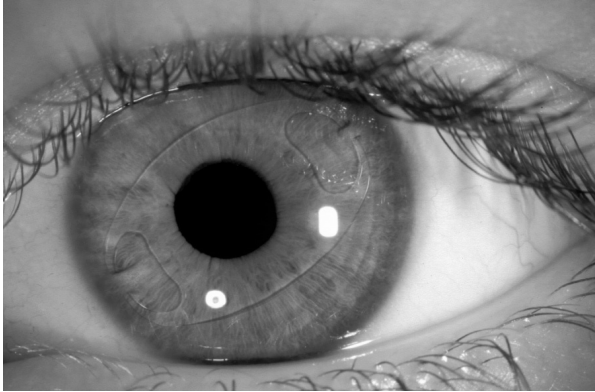

Patient characteristics

patient number
date of birth
male/ female

Surgery

operated eye OD/ OS
indication for surgery
date of the surgery
serial number Artisan IOL
IOL power
target refraction
positioning of IOL
peroperative complications/ notes

Assesment	preop	at 0-6 mo	at 6 mo	at 12 mo	Every year
clinical parameters* (<i>slitlamp</i>)	x	x	x	x	x
iris and IOL characteristics** (<i>slitlamp</i>)	x + AS image	x	x +AS image	x +AS image	x +AS image
endothelial assessment, including endothelial cell counts, morphology and central corneal thickness (<i>non contact specular microscope</i>)	x		x	x	x
axial eye length, including anterior chamber depth (<i>IOL master</i>)	x		x	x	x
refractive error and keratometry (<i>autorefractor/ retinoscope</i>)	x	x	x	x	x

*BSCVA, binocular function, stereopsis (TNO/Titmus), eye position, corneal clarity and diameter, anterior chamber clarity, IOP, funduscopy

** iris transillumination, iris atrophy and location, grip claws/ earring claw, iridodonesis, phakodonesis/ pseudophakodonesis, pupil distortion, IOL centration
anterior segment (AS) images: Overall anterior segment photograph, using diffuse illumination, magnification 6 or 10, with slitlamp camera. See image.