



THE UNIVERSITY *of* EDINBURGH

Edinburgh Research Explorer

Ocular tuberculosis

Citation for published version:

Mitchell, J, Ganis, L, Blacklock, B, Petrushkin, H, Hope, J & Gunn-Moore, D 2020, 'Ocular tuberculosis: More than 'Of Mice and Men'', *Ocular Immunology and Inflammation*, pp. 1-5.
<https://doi.org/10.1080/09273948.2020.1797116>

Digital Object Identifier (DOI):

[10.1080/09273948.2020.1797116](https://doi.org/10.1080/09273948.2020.1797116)

Link:

[Link to publication record in Edinburgh Research Explorer](#)

Document Version:

Peer reviewed version

Published In:

Ocular Immunology and Inflammation

General rights

Copyright for the publications made accessible via the Edinburgh Research Explorer is retained by the author(s) and / or other copyright owners and it is a condition of accessing these publications that users recognise and abide by the legal requirements associated with these rights.

Take down policy

The University of Edinburgh has made every reasonable effort to ensure that Edinburgh Research Explorer content complies with UK legislation. If you believe that the public display of this file breaches copyright please contact openaccess@ed.ac.uk providing details, and we will remove access to the work immediately and investigate your claim.





Ocular tuberculosis: More than 'Of Mice and Men'

Journal:	<i>Ocular Immunology and Inflammation</i>
Manuscript ID	NOII-2020-0428.R1
Manuscript Type:	Letter to the Editor
Date Submitted by the Author:	08-Jul-2020
Complete List of Authors:	Mitchell, Jordan; The Royal (Dick) School of Veterinary Studies and The Roslin Institute, Division of Veterinary Clinical Sciences Ganis, Laura; Barts Health NHS Trust, Blacklock, Benjamin; The Royal (Dick) School of Veterinary Studies and The Roslin Institute, Division of Veterinary Clinical Sciences Petrushkin, Harry ; Moorfields Eye Hospital NHS Foundation Trust, Uveitis and Scleritis service Hope, Jayne; The Royal (Dick) School of Veterinary Studies and The Roslin Institute Gunn-Moore, Danielle; The Royal (Dick) School of Veterinary Studies and The Roslin Institute
Keywords:	ocular, tuberculosis, zoonosis, uveitis, feline, bovine

SCHOLARONE™
Manuscripts

1
2
3
4
5
6
7
8
9
10
11
12
13
14
15
16
17
18
19
20
21
22
23
24
25
26
27
28
29
30
31
32
33
34
35
36
37
38
39
40
41
42
43
44
45
46
47
48
49
50
51
52
53
54
55
56
57
58
59
60

Ocular tuberculosis: More than ‘Of Mice and Men’

Authors:

Jordan L Mitchell¹, BVM&S MRCVS
Laura Ganis², BSc MBBS
Benjamin T Blacklock¹, BVSc (Hons) DipIECVO MRCVS
Harry Petrushkin^{3,4}, PhD FRCOphth
Jayne C Hope¹, BSc PhD FRBSB
Danièle A Gunn-Moore¹, BSc (Hons) BVM&S PhD MANZCVS FHEA FRBSB FRCVS RCVS Specialist
in Feline Medicine

Affiliations:

- 1. Royal (Dick) School of Veterinary Studies and The Roslin Institute, The University of Edinburgh, Easter Bush, Midlothian, EH25 9RG, UK
- 2. The Royal London Hospital, Barts Health NHS Trust, Whitechapel Road, Whitechapel, London, E1 1FR, UK
- 3. Uveitis and Scleritis Service, Moorfields Eye Hospital Foundation Trust, 162 City Road, London, EC1V 2PD, UK
- 4. Rheumatology Department, Great Ormond Street Hospital, Great Ormond Street, London, WC1N 3JH, UK

ORCID iD:

Jordan L Mitchell: 0000-0001-6755-3214
Laura Ganis: 0000-0003-4269-3581
Harry Petrushkin: 0000-0002-4662-2994
Jayne C Hope: 0000-0001-6573-6172
Danièle A Gunn-Moore: 0000-0003-2088-503X

Corresponding Author Address Details:

Jordan L Mitchell
Email: jordan.mitchell@ed.ac.uk
Postal address (work): The Roslin Institute, The University of Edinburgh, Easter Bush, Midlothian, EH25 9RG

Funding Details: Jordan Mitchell is supported by a Biotechnology and Biological Sciences Research Council (BBSRC) studentship (BB/M010996/1). Jayne Hope is funded by BBSRC Institute Strategic Programme funding (BB/P013740/1 & BBS/E/D/20002174).

Word Count: 1651 (excluding abstract, keywords and references)

Abstract

Tuberculosis (TB), caused by infection with members of the *Mycobacterium tuberculosis*-complex, is one of the oldest known infectious disease entities, resulting in the death of millions of humans each year. It also results in a substantial degree of morbidity and mortality in animal species. Extrapulmonary TB is well-recognised in humans, and the eye is one site that can be affected. Studies seeking to understand ocular TB have often relied on animal models; however, these have their limitations and may not truly reflect what happens in humans. We wish to raise awareness among ophthalmologists and vision scientists of naturally occurring cases of ocular TB in animals, namely cattle and domestic cats, and the possibilities of gaining further understanding of this presentation of TB by adopting a collaborative approach. This will hopefully improve outcomes for both human and animal patients.

Keywords: ocular, tuberculosis, zoonosis, uveitis, feline, bovine

1
2
3
4
5
6
7
8
9
10
11
12
13
14
15
16
17
18
19
20
21
22
23
24
25
26
27
28
29
30
31
32
33
34
35
36
37
38
39
40
41
42
43
44
45
46
47
48
49
50
51
52
53
54
55
56
57
58
59
60

Ocular tuberculosis: More than ‘Of Mice and Men’

Tuberculosis (TB), predominantly caused by *Mycobacterium (M.) tuberculosis*, remains the largest single infectious cause of death in humans, with 10 million individuals becoming ill with TB in 2018 and a reported 1.5 million TB-related deaths.¹ Although predominantly an infection of the lungs, extrapulmonary TB accounted for 15% of the 7 million incident cases of TB recorded in 2018;¹ one site that can become affected is the eye. Ocular TB (OTB) is thought to originate from haematogenous dissemination of bacteria from a site of primary infection *i.e.* the lungs to the eye,² and while every ocular tissue can become affected,³ choroidal tubercles are the most common presentation of disease.⁴

There has been renewed interest in animal models of OTB, and the advantages and limitations of these have recently been reviewed.⁵ Animal models allow us to ask questions that would not be possible in human studies; however, these host-pathogen interactions could be deemed artificial, they may not truly reflect the progression of disease in humans, and the ethics of using experimental research animals should be considered. Progress has been made in the use of *in vitro* models, although further development is required to allow complete exploration of such a complex structure.⁶ Following the review by Basu *et al.*,⁵ we propose that naturally occurring cases of OTB in animals may provide more meaningful results than current animal models, and through this communication we seek to raise awareness of these infections; human and veterinary medicine benefit when they work alongside one another, and a shared understanding and interest in this field could greatly assist all patients, whether they ambulate on two limbs or four.

While TB refers to infection with members of the *M. tuberculosis*-complex,^{7, 8} non-tuberculous mycobacteria can also cause ocular disease in humans^{9, 10} and animals.¹¹⁻¹⁵ Reports of OTB in animals are often limited to small case studies, resulting in gaps in our knowledge of the dynamics of these infections, as well as species-to-species variation. Of the species susceptible to developing TB, cattle are the obvious animal to investigate further, given the high prevalence of bovine TB (bTB) in parts of the world such as the United Kingdom and the Republic of Ireland.¹⁶ The most common cause of bTB is *M. bovis*, which can also cause disease in humans;¹ resultantly, the term “zoonotic TB” has been used for *M. bovis* infections in humans.¹⁷ One of the benefits of using cattle to study OTB is the highly homologous immunopathology between bTB and human TB.^{18, 19} While reports of OTB in cattle are rare,²⁰⁻²² preliminary studies by the authors have shown ocular signs present in a number of eyes taken

from animals infected with *M. bovis* (Figure 1) (unpublished data). Clinically, ocular bTB presents similarly to disease in humans, with silent choroidal granulomas which can result in a subretinal exudate and retinal detachment.^{20, 21} Disease is thought to originate from haematogenous dissemination of bacteria from the lungs, mirroring the proposed route of human ocular infection. Anterior uveitis and keratitis have also been reported.^{20, 22} Further work is required to establish the prevalence of ocular bTB, as well as provide more detailed descriptions of the macrophenotypic presentations of disease, but cattle may prove a useful animal model in the future.

An often-overlooked species to investigate further would be the domestic cat. Once considered a historical disease associated with the consumption of raw milk from tuberculous cows, feline TB has been increasingly recognised in Great Britain in recent years,^{23, 24} and is of importance because of the potential zoonotic risk.²⁵ Feline TB is caused by infection with either *M. bovis* or the vole bacillus, *M. microti*;²³ of note, cats appear highly resistant to infection with *M. tuberculosis*.²⁶ Feline TB typically presents as a nodular cutaneous disease; pulmonic involvement is putatively due to haematogenous spread of bacteria from the site of primary infection.²⁷ Genetically *M. microti* is very similar to *M. bovis*-BCG,²⁸ and historically it was used in TB vaccinations for humans as it had been assumed to be avirulent,²⁹ as it lacks key virulence factors encoded on the region of difference 1 (RD-1) locus of the genome.^{30, 31} These RD-1 factors have traditionally been thought of as key for mycobacterial virulence, yet the extent of disease due to *M. microti* in the domestic cat,³²⁻³⁴ and other species such as dogs,³⁵ goats,³⁶ meerkats,³⁷ alpaca and badgers,²⁹ shows this pathogen can have devastating consequences. Additionally, a small number of cases of *M. microti* TB have also been recorded in humans.³⁸

In Great Britain, just over 6% of cats with mycobacterial disease present with ocular signs,²³ which can result from infection with both tuberculous and non-tuberculous mycobacteria.³⁹⁻⁴⁴ Unlike in humans and cattle, cases of feline OTB typically present as clinically fulminant disease with active lesions,^{39, 44} and the consequences of untreated disease can be devastating. Feline OTB has been recognised since the early 20th century, with reports featuring in prominent medical ophthalmology journals,⁴⁵ and there has been recent renewed interest in this disease entity.⁴⁴ Most cases of OTB appear to result from *M. bovis* infection, though *M. microti*-associated disease has also been identified.⁴⁴ Cases often present with signs attributable to uveitis, which can vary from localised findings including scleral injection, corneal oedema, aqueous flare and a swollen iris to subtle changes associated with pain, namely hyporexia and lethargy;⁴⁴ these changes may be subtle and not readily appreciated. Fundoscopic

examination typically identifies solitary choroidal tubercles or tuberculomas (Figure 2).⁴⁴ Retinal detachment often accompanies choroidal lesions, with an associated subretinal exudate and haemorrhage; these cats will typically present with fixed, dilated pupils and are non-visual.^{39, 44, 45} Secondary complications of uncontrolled uveitis, such as cataract formation and glaucoma, have also been recorded.^{39, 44} Other phenotypes seen in humans, such as serpiginous-like choroiditis and retinal vasculitis have not been documented in cats with OTB; although retinal vasculitis is a classical finding in cats with ocular manifestations of feline infectious peritonitis.⁴⁶ Corneal and conjunctival granulomas have been recorded in cats,⁴⁴ but lesions affecting tissues other than the uvea or retina are less common. Histologically, granulomatous to pyogranulomatous inflammation is the dominant finding in feline OTB lesions,⁴⁴ however multinucleated giant cells, a hallmark of tuberculous lesions in other species, including those affecting ocular tissues,⁴⁷ are rare in cats.^{44, 48} Cases of feline OTB may present with or without systemic disease.^{39, 44, 49}

Of the other species susceptible to TB, naturally occurring disease is only frequently identified in South American camelids (SAC),⁵⁰ lions⁵¹ and badgers;^{52, 53} while reports of OTB in SAC are lacking, the authors are aware of possible cases in the United Kingdom and investigations into these are ongoing (Dr S. J. Moore, personal communication, 18 June 2020). The pathology of OTB in lions appears similar to domestic cats, with reports of *M. bovis* causing granulomatous uveitis and subsequent retinal detachment.⁵⁴ As for SAC, OTB has not been reported in badgers. Cases of canine TB are uncommon, and dogs appear to be more resistant to mycobacterial infections compared to cats, but they are susceptible to *M. tuberculosis*,⁵⁵ posing a risk to human health.⁵⁶ Ocular involvement in canine TB is rare, with lesions most often present within the choroid.⁵⁷ Psittacines can also develop disease due to *M. tuberculosis* infection, where it can result in retro-orbital infection⁵⁸ or tubercles on the nictitating membrane as part of a disseminated disease process.⁵⁹ Disseminated disease resulting in OTB has also been observed in pigs²¹ and non-human primates;⁶⁰ sometimes ocular signs may be the only observed clinical finding. Determining the extent of disease is essential for the appropriate treatment of both human and animal cases.^{2, 44, 61}

The exact pathogenesis of ocular involvement in TB in animal species is unknown; it could mirror human infection, with haematogenous seeding of bacteria from a primary site of infection to the eye, it may result from direct ocular injury or it could be a sterile inflammatory response to infection elsewhere in the body. Our ongoing studies are exploring the histopathology and immunology of feline TB lesions to

expand our knowledge of host-pathogen interactions, the extent to which ocular structures are affected (Figure 3), and whether infectious agents are present within the eye. Antigenic mimicry between *M. bovis*-BCG and retinal antigens may be the cause of uveitis, chorioretinitis, other retinopathies and optic neuropathy in some humans;⁶²⁻⁶⁶ it is unknown whether this phenomenon occurs in other species. The difference between knowing whether the eye contains infectious organisms, or if the clinical signs signify local hypersensitivity, could influence the management of OTB across all species.^{65, 66} While most cases of human OTB are presumptive, diagnosed with the eye *in situ* and treated with systemic anti-mycobacterial therapy,^{2, 61} the diagnosis of feline OTB is often achieved on histopathology of the enucleated globe. Anti-mycobacterial treatment is then given to target any residual, or systemic infection. If such cases can be successfully identified and treated without requiring enucleation, as achieved with humans, this may provide a more positive outcome for cats and their owners. For human ophthalmologists, these findings could identify more appropriate, spontaneous models to study the pathology of OTB. They could also facilitate diagnosing these infections,⁶⁷ as well as inform whether prolonged courses of systemic anti-mycobacterial therapy are necessary for successfully treating OTB or whether treating the inflammatory component of the disease is sufficient if the pathology is not driven by active infection.^{65, 66}

Ocular TB should not be thought of as solely a human disease; while not identical, this condition is also recognised in many species including cattle and cats. The underlying immunopathology of TB is similar between humans and cattle, and this species may provide more beneficial insights to OTB than the laboratory animal species currently used. While the feline immune response to mycobacterial infection differs from that of humans,⁴⁸ comparative studies can be undertaken to ask what similarities and differences are observed, why this happens and subsequently what can be done to improve outcomes for both species. The best way to combat these zoonotic infections is not to divide knowledge between the species, but to share our collective understanding for the benefit of all.

Acknowledgements: We would like to thank Dr Emma Scurrall for providing tissue samples and histopathological interpretation, Dr Jo Moore and Professor Sheila Crispin for their clinical input and advice and the veterinary staff, owners and pets who have contributed to ongoing research into mycobacterial disease at The University of Edinburgh.

1
2
3
4
5
6
7
8
9
10
11
12
13
14
15
16
17
18
19
20
21
22
23
24
25
26
27
28
29
30
31
32
33
34
35
36
37
38
39
40
41
42
43
44
45
46
47
48
49
50
51
52
53
54
55
56
57
58
59
60

Disclosure of Interest: The authors report no conflict of interest.

1. World Health Organization. Global Tuberculosis Report 2019. Geneva 2019.
2. Albert DM, Raven ML. Ocular Tuberculosis. Microbiology spectrum. 2016;4(6).
3. Thompson MJ, Albert DM. Ocular Tuberculosis. Archives of Ophthalmology. 2005;123(6):844-9.
4. Helm CJ, Holland GN. Ocular tuberculosis. Survey of Ophthalmology. 1993;38(3):229-56.
5. Basu S, Rao N, Elkington P. Animal Models of Ocular Tuberculosis: Implications for Diagnosis and Treatment. Ocular Immunology and Inflammation. 2020:1-7.
6. Elkington P, Lerm M, Kapoor N, Mahon R, Pienaar E, Huh D, et al. In Vitro Granuloma Models of Tuberculosis: Potential and Challenges. The Journal of Infectious Diseases. 2019;219(12):1858-66.
7. Rodriguez-Campos S, Smith NH, Boniotti MB, Aranaz A. Overview and phylogeny of *Mycobacterium tuberculosis* complex organisms: Implications for diagnostics and legislation of bovine tuberculosis. Research in Veterinary Science. 2014;97(S):S5-S19.
8. Dippenaar A, Parsons SDC, Sampson SL, van Der Merwe RG, Drewe JA, Abdallah AM, et al. Whole genome sequence analysis of *Mycobacterium suricattae*. Tuberculosis. 2015;95(6):682-8.
9. Girgis DO, Karp CL, Miller D. Ocular infections caused by non-tuberculous mycobacteria: update on epidemiology and management. Clinical & Experimental Ophthalmology. 2012;40(5):467-75.
10. Kuznetcova T, Sauty A, Herbot C. Uveitis with occult choroiditis due to *Mycobacterium kansasii*: limitations of interferon-gamma release assay (IGRA) tests (case report and mini-review on ocular non-tuberculous mycobacteria and IGRA cross-reactivity). International Ophthalmology. 2012;32(5):499-506.
11. Rowlatt UF, Roe FJC. Generalized Tuberculosis in a South American Frog *Leptodactylus pentadactylus*. Pathologia Veterinaria. 1966;3(5):451-60.
12. Pocknell AM, Miller BJ, Neufel JL, Grahn BH. Conjunctival Mycobacteriosis in Two Emus (*Dromaius novaehollandiae*). Veterinary Pathology. 1996;33(3):346-8.
13. Leifsson PS, Olsen SN, Larsen S. Ocular tuberculosis in a horse. Veterinary Record. 1997;141(25):651-4.
14. Lucas J, Lucas A, Furber H, James G, Hughes MS, Martin P, et al. *Mycobacterium genavense* infection in two aged ferrets with conjunctival lesions. Australian Veterinary Journal. 2000;78(10):685-9.
15. Evely MM, Donahue JM, Sells SF, Loynachan AT. Ocular mycobacteriosis in a red-bellied piranha, *Pygocentrus nattereri* Kner. Journal of Fish Diseases. 2011;34(4):323-6.
16. Allen AR, Skuce RA, Byrne AW. Bovine Tuberculosis in Britain and Ireland - A Perfect Storm? the Confluence of Potential Ecological and Epidemiological Impediments to Controlling a Chronic Infectious Disease. Frontiers in Veterinary Science. 2018;5:109.
17. Dean AS, Forcella S, Olea-Popelka F, Idrissi AE, Glaziou P, Benyahia A, et al. A roadmap for zoonotic tuberculosis: a One Health approach to ending tuberculosis. The Lancet Infectious Diseases. 2018;18(2):137-8.
18. Waters WR, Palmer MV, Thacker TC, Davis WC, Sreevatsan S, Coussens P, et al. Tuberculosis Immunity: Opportunities from Studies with Cattle. Clinical and Developmental Immunology. 2011;2011:768542.
19. Waters WR, Maggioli MF, McGill JL, Lyashchenko KP, Palmer MV. Relevance of bovine tuberculosis research to the understanding of human disease: Historical perspectives, approaches, and immunologic mechanisms. Veterinary Immunology and Immunopathology. 2014;159(3-4):113-32.
20. Aroch I, Ofri R, Sutton GA. Ocular Manifestations of Systemic Diseases. In: Maggs DJ, Miller PE, Ofri R, editors. Slatter's Fundamentals of Veterinary Ophthalmology. 4th ed. St Louis, MO: Elsevier; 2008. p. 374-418.

21. Cullen CL, Webb AA. Ocular Manifestations of Systemic Disease. Part 4: Food Animals. In: Gelatt KN, Gilger BC, Kern TJ, editors. *Veterinary Ophthalmology*. 5 ed. Chichester, UK: John Wiley & Sons, Inc; 2013. p. 2071-101.
22. Aline MS, Eduardo MN, Guilherme K, Eldinê GMN, David D, Glauco José NG, et al. Tuberculosis of the central nervous system in cattle in Paraíba, Brazil. *Pesquisa Veterinária Brasileira*. 2018;38(11):2092-8.
23. Gunn-Moore DA, McFarland SE, Brewer JI, Crawshaw TR, Clifton-Hadley RS, Kovalik M, et al. Mycobacterial disease in cats in Great Britain: I. Culture results, geographical distribution and clinical presentation of 339 cases. *Journal of Feline Medicine and Surgery*. 2011;13(12):934-44.
24. Broughan JM, Downs SH, Crawshaw TR, Upton PA, Brewer J, Clifton-Hadley RS. *Mycobacterium bovis* infections in domesticated non-bovine mammalian species. Part 1: Review of epidemiology and laboratory submissions in Great Britain 2004–2010. *The Veterinary Journal*. 2013;198(2):339-45.
25. O'Connor CM, Abid M, Walsh AL, Behbod B, Roberts T, Booth LV, et al. Cat-to-Human Transmission of *Mycobacterium bovis*, United Kingdom. *Emerging Infectious Diseases*. 2019;25(12):2284-6.
26. Francis J. Tuberculosis in animals and man: a study in comparative pathology. London: Cassell; 1958.
27. Gunn-Moore DA. Feline mycobacterial infections. *The Veterinary Journal*. 2014 Aug;201(2):230-8.
28. Pym AS, Brodin P, Brosch R, Huerre M, Cole ST. Loss of RD1 contributed to the attenuation of the live tuberculosis vaccines *Mycobacterium bovis* BCG and *Mycobacterium microti*. *Molecular Microbiology*. 2002;46(3):709-17.
29. Smith NH, Crawshaw T, Parry J, Birtles RJ. *Mycobacterium microti*: More Diverse than Previously Thought. *Journal of Clinical Microbiology*. 2009;47(8):2551-9.
30. Brodin P, Eiglmeier K, Marmiesse M, Billault A, Garnier T, Niemann S, et al. Bacterial Artificial Chromosome-Based Comparative Genomic Analysis Identifies *Mycobacterium microti* as a Natural ESAT-6 Deletion Mutant. *Infection and Immunity*. 2002;70(10):5568-78.
31. Frota CC, Hunt DM, Buxton RS, Rickman L, Hinds J, Kremer K, et al. Genome structure in the vole bacillus, *Mycobacterium microti*, a member of the *Mycobacterium tuberculosis* complex with a low virulence for humans. *Microbiology*. 2004;150(5):1519-27.
32. Rüfenacht S, Bögli-Stuber K, Bodmer T, Jaunin VF, Jmaa DC, Gunn-Moore DA. *Mycobacterium microti* infection in the cat: a case report, literature review and recent clinical experience. *Journal of Feline Medicine and Surgery*. 2011;13(3):195-204.
33. Michelet L, de Cruz K, Zanella G, Aaziz R, Bulach T, Karoui C, et al. Infection with *Mycobacterium microti* in animals in France. *Journal of Clinical Microbiology*. 2015;53(3):981-5.
34. Lalor SM, Clark S, Pink J, Parry A, Scurrrell E, Fitzpatrick N, et al. Tuberculosis joint infections in four domestic cats. *JFMS Open Reports*. 2017;3:1-8.
35. Deforges L, Boulouis HJ, Thibaud JL, Boulouha L, Sougakoff W, Blot S, et al. First isolation of *Mycobacterium microti* (Llama-type) from a dog. *Veterinary Microbiology*. 2004;103(3-4):249-53.
36. Michelet L, de Cruz K, Phalente Y, Karoui C, Hénault S, Beral M, et al. *Mycobacterium microti* Infection in Dairy Goats, France. *Emerging Infectious Diseases*. 2016;22(3):569-70.
37. Palgrave CJ, Benato L, Eatwell K, Laurenson IF, Smith NH. *Mycobacterium microti* Infection in Two Meerkats (*Suricata suricatta*). *Journal of Comparative Pathology*. 2012;146(2-3):278-82.
38. Panteix G, Gutierrez MC, Boschioli ML, Rouviere M, Plaidy A, Pressac D, et al. Pulmonary tuberculosis due to *Mycobacterium microti*: a study of six recent cases in France. *Journal of Medical Microbiology*. 2010;59(8):984-9.
39. Formston C. Retinal detachment and bovine tuberculosis in cats. *Journal of Small Animal Practice*. 1994;35(1):5-8.
40. Dietrich U, Arnold P, Guscetti F, Pfyffer GE, Spiess B. Ocular manifestation of disseminated *Mycobacterium simiae* infection in a cat. *Journal of Small Animal Practice*. 2003;44(3):121-5.
41. Davies JL, Sibley JA, Myers S, Clark EG, Appleyard GD. Histological and genotypical characterization of feline cutaneous mycobacteriosis: a retrospective study of formalin-fixed paraffin-embedded tissues. *Veterinary Dermatology*. 2006;17(3):155-62.
42. Fyfe JA, McCowan C, O'Brien CR, Globan M, Birch C, Revill P, et al. Molecular Characterization of a Novel Fastidious Mycobacterium Causing Lepromatous Lesions of the Skin, Subcutis, Cornea, and Conjunctiva of Cats Living in Victoria, Australia. *Journal of Clinical Microbiology*. 2008;46(2):618.
43. O'Brien CR, Malik R, Globan M, Reppas G, McCowan C, Fyfe JA. Feline leprosy due to *Candidatus 'Mycobacterium tarwinense'*: Further clinical and molecular characterisation of 15

- previously reported cases and an additional 27 cases. *Journal of Feline Medicine and Surgery*. 2017;19(5):498-512.
44. Stavinohova R, O'Halloran C, Newton JR, Oliver JAC, Scurrrell E, Gunn-Moore DA. Feline Ocular Mycobacteriosis: Clinical Presentation, Histopathological Features, and Outcome. *Veterinary Pathology*. 2019;56(5):749-60.
 45. Lawford JB, Neame H. Binocular Choroidal Tuberculosis with Detachment of the Retina in Two Kittens. *British Journal of Ophthalmology*. 1923;7(7):305-13.
 46. Ziłkowska N, Paździor-Czapula K, Lewczuk B, Mikulska-Skupień E, Przybylska-Gornowicz B, Kwiecińska K, et al. Feline Infectious Peritonitis: Immunohistochemical Features of Ocular Inflammation and the Distribution of Viral Antigens in Structures of the Eye. *Veterinary Pathology*. 2017;54(6):933-44.
 47. Wroblewski KJ, Hidayat AA, Neafie RC, Rao NA, Zapor M. Ocular Tuberculosis: A Clinicopathologic and Molecular Study. *Ophthalmology*. 2011;118(4):772-7.
 48. Kipar A, Schiller I, Baumgärtner W. Immunopathological studies on feline cutaneous and (muco)cutaneous mycobacteriosis. *Veterinary Immunology and Immunopathology*. 2003;91(3):169-82.
 49. Gow AG. What is your diagnosis? *Journal of Small Animal Practice*. 2006;47(8):484-5.
 50. Pesciaroli M, Alvarez J, Boniotti MB, Cagiola M, Di Marco V, Marianelli C, et al. Tuberculosis in domestic animal species. *Research in Veterinary Science*. 2014;97:S78-S85.
 51. Sylvester TT, Martin LER, Buss P, Loxton AG, Hausler GA, Rossouw L, et al. Prevalence and Risk Factors for *Mycobacterium bovis* Infection in African Lions (*Panthera leo*) in the Kruger National Park. *Journal of Wildlife Diseases*. 2017;53(2):372-6.
 52. Corner LAL, Murphy D, Gormley E. *Mycobacterium bovis* Infection in the Eurasian Badger (*Meles meles*): the Disease, Pathogenesis, Epidemiology and Control. *Journal of Comparative Pathology*. 2011;144(1):1-24.
 53. Fitzgerald SD, Kaneene JB. Wildlife Reservoirs of Bovine Tuberculosis Worldwide: Hosts, Pathology, Surveillance, and Control. *Veterinary Pathology*. 2013;50(3):488-99.
 54. Viljoen IM, van Helden PD, Millar RP. *Mycobacterium bovis* infection in the lion (*Panthera leo*): Current knowledge, conundrums and research challenges. *Veterinary Microbiology*. 2015;177(3-4):252-60.
 55. Botelho A, Perdigão J, Canto A, Albuquerque T, Leal N, Macedo R, et al. Pre-Multidrug-Resistant *Mycobacterium tuberculosis* Beijing Strain Associated with Disseminated Tuberculosis in a Pet Dog. *Journal of Clinical Microbiology*. 2014;52(1):354-6.
 56. Posthaus H, Bodmer T, Alves L, Oevermann A, Schiller I, Rhodes SG, et al. Accidental infection of veterinary personnel with *Mycobacterium tuberculosis* at necropsy: A case study. *Veterinary Microbiology*. 2011;149(3-4):374-80.
 57. Snider WR. Tuberculosis in Canine and Feline Populations: Review of the Literature. *The American Review of Respiratory Disease*. 1971;104(6):877-87.
 58. Woerper MS, Rosskoph WJ, editors. Retro-orbital *Mycobacterium tuberculosis* infection in a yellow-naped Amazon parrot (*Amazona ocreocephala europalliat*). *Proceedings of the 1983 Annual Meeting of the Association of Avian Veterinarians*; 1983.
 59. Ackerman LJ, Benbrook SC, Walton BC. *Mycobacterium tuberculosis* Infection in a Parrot (*Amazona farinosa*). *The American Review of Respiratory Disease*. 1974;109(3):388-90.
 60. West CS, Vainisi SJ, Vygantas CM, Beluhan FZ. Intraocular Granulomas Associated with Tuberculosis in Primates. *Journal of the American Veterinary Medical Association*. 1981;179(11):1240-4.
 61. Testi I, Agrawal R, Mahajan S, Agarwal A, Gunasekeran DV, Raje D, et al. Tubercular Uveitis: Nuggets from Collaborative Ocular Tuberculosis Study (COTS)-1. *Ocular Immunology and Inflammation*. 2019:1-9.
 62. Wertheim M, Astbury N. Bilateral uveitis after intravesical BCG immunotherapy for bladder carcinoma. *British Journal of Ophthalmology*. 2002;86(6):706.
 63. Garip A, Diedrichs-Möhring M, Thurau SR, Deeg CA, Wildner G. Uveitis in a Patient Treated with Bacille-Calmette-Guérin. *Ophthalmology*. 2009;116(12):2457-62.e2.
 64. Uppal GS, Shah AN, Tossounis CM, Tappin MJ. Bilateral Panuveitis following Intravesical BCG Immunotherapy for Bladder Carcinoma. *Ocular Immunology and Inflammation*. 2010;18(4):292-6.
 65. Agrawal R, Gunasekeran DV, Agarwal A, Carreño E, Aggarwal K, Gupta B, et al. The Collaborative Ocular Tuberculosis Study (COTS)-1: A Multinational Description of the Spectrum of Choroidal Involvement in 245 Patients with Tubercular Uveitis. *Ocular Immunology and Inflammation*. 2018:1-11.

66. Agrawal R, Betzler B, Testi I, Mahajan S, Agarwal A, Gunasekaran DV, et al. The Collaborative Ocular Tuberculosis Study (COTS)-1: A Multinational Review of 165 Patients with Tubercular Anterior Uveitis. *Ocular Immunology and Inflammation*. 2020:1-11.
67. Agarwal A, Agrawal R, Gunasekaran DV, Raje D, Gupta B, Aggarwal K, et al. The Collaborative Ocular Tuberculosis Study (COTS)-1 Report 3: Polymerase Chain Reaction in the Diagnosis and Management of Tubercular Uveitis: Global Trends. *Ocular Immunology and Inflammation*. 2019;27(3):465-73.
68. Rhodes SG, Gruffydd-Jones T, Gunn-Moore D, Jahans K. Adaptation of IFN-gamma ELISA and ELISPOT tests for feline tuberculosis. *Veterinary Immunology and Immunopathology*. 2008;124(3):379-84.

Figure Captions

Figure 1: Fundoscopic examination of the eye from a cow with confirmed *Mycobacterium bovis* infection showing a choroidal granuloma (black arrow).

Figure 2: Fundoscopic examination of the eye of a cat with suspected tuberculosis, showing a choroidal granuloma (black arrow) within the region of the non-tapetal fundus. (Image courtesy of David Gould MRCVS).

Figure 3: Haematoxylin and eosin stained section of the globe from a cat diagnosed with *Mycobacterium bovis* by interferon-gamma release assay testing⁶⁸. There is evidence of granulomatous to pyogranulomatous chorioretinitis (black arrow) extending into the anterior uvea (red arrow); there is also blockage of the drainage angle (white arrow). The retina is detached (blue arrow) and there is posterior rupture of the lens capsule (purple arrow), with subsequent neutrophilic phakitis. Scale bar = 1mm. Magnification x18.

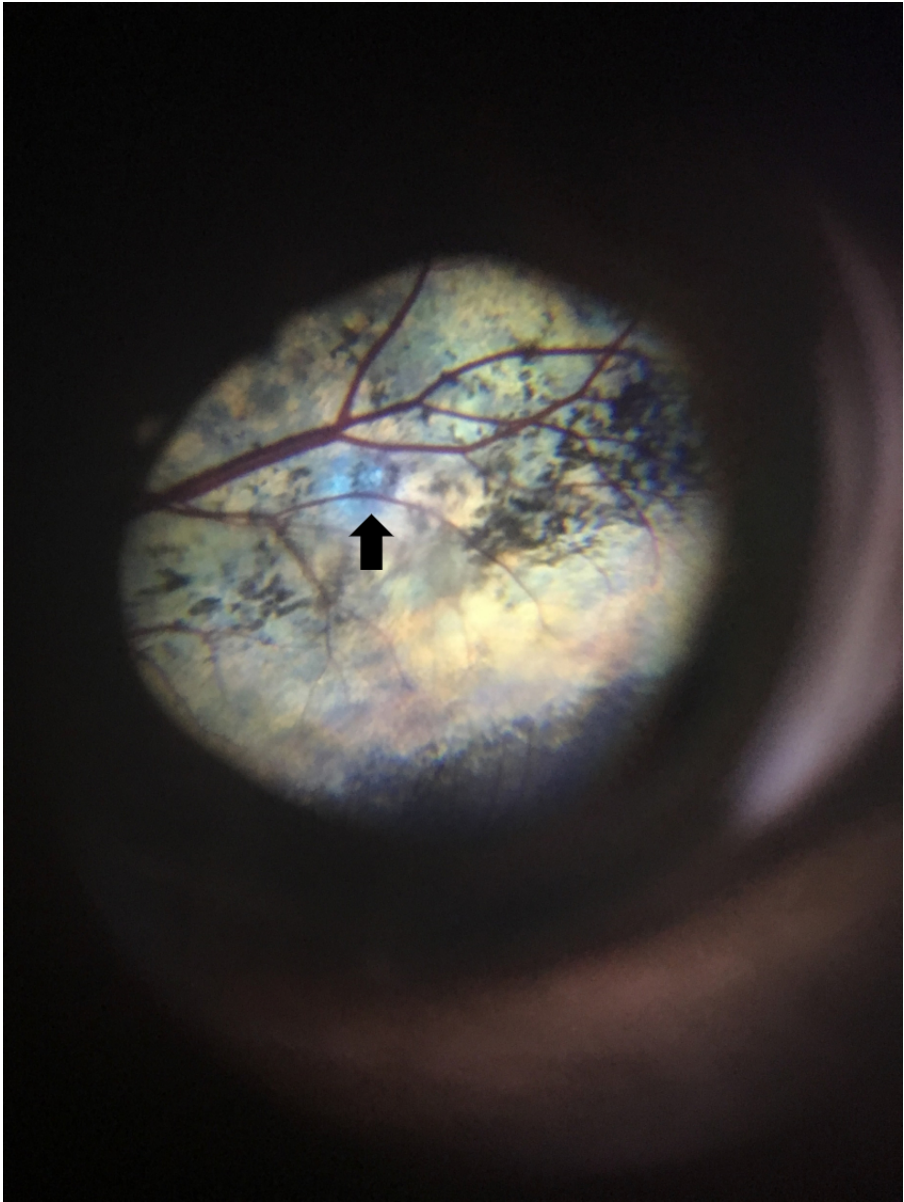

Figure 1: Fundoscopic examination of the eye from a cow with confirmed *Mycobacterium bovis* infection showing a choroidal granuloma (black arrow).

71x95mm (300 x 300 DPI)

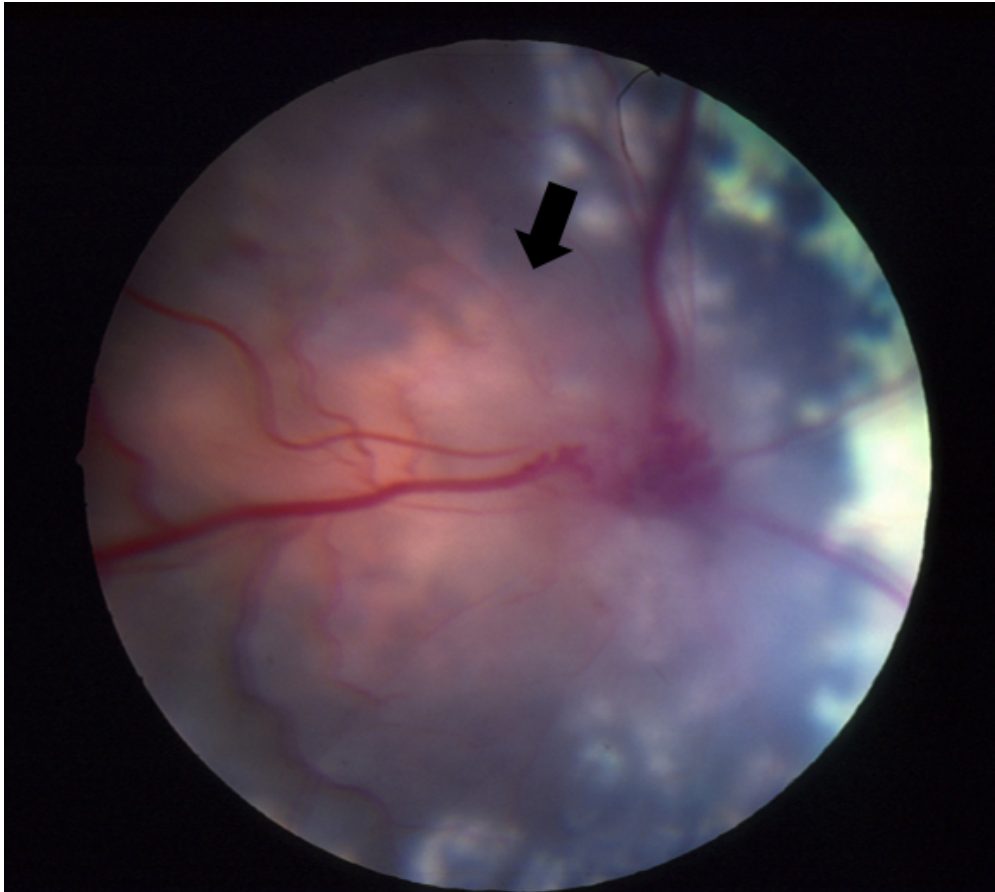

Figure 2: Fundoscopic examination of the eye of a cat with suspected tuberculosis, showing a choroidal granuloma (black arrow) within the region of the non-tapetal fundus. (Image courtesy of David Gould MRCVS).

49x43mm (300 x 300 DPI)

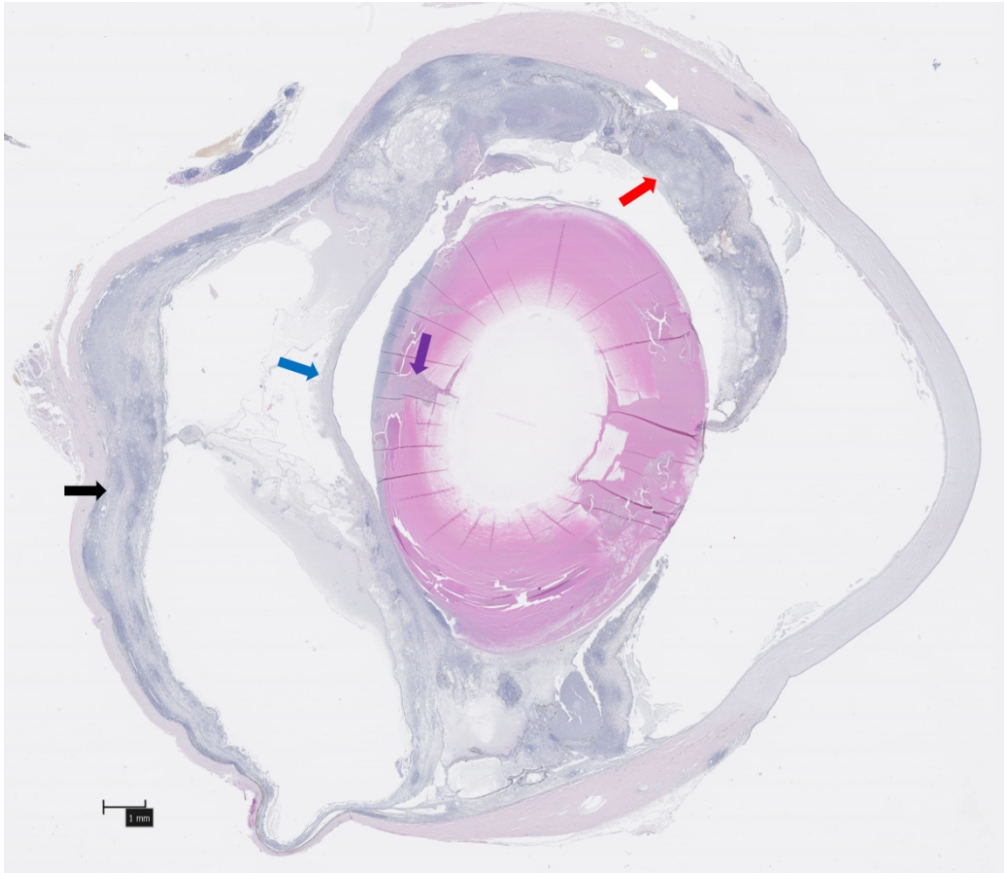

Figure 3: Haematoxylin and eosin stained section of the globe from a cat diagnosed with *Mycobacterium bovis* by interferon-gamma release assay testing⁶⁸. There is evidence of granulomatous to pyogranulomatous chorioretinitis (black arrow) extending into the anterior uvea (red arrow); there is also blockage of the drainage angle (white arrow). The retina is detached (blue arrow) and there is posterior rupture of the lens capsule (purple arrow), with subsequent neutrophilic phacitis. Scale bar = 1mm. Magnification x18.

99x86mm (300 x 300 DPI)