Onset of Dandy-Walker Syndrome in Adult following Head Trauma: A Case Report.

Makio Kaminogo,¹⁾ Akira Ochi,¹⁾ Jiro Moroki,²⁾ Shobu Shibata¹⁾

1) Department of Neurosurgery, Nagasaki University School of Medicine

2) Department of Neurosurgery, Yamaguchi Central Hospital, Yamaguchi

Although head trauma is suggested to precipitate hydrocephalus in adult-onset Dandy Walker syndrome (DWS), the clear mechanism is not verified. A 56-year-old female recovered completely after evacuation of acute epidural hematoma until development of dementia 7 days after operation. At day 20, she underwent ventriculo-peritoneal shunting to treat progressive hydrocephalus and has been free from neurologic symptoms for 2 years. The serial CT examinations indicate that after head trauma without subarachnoid hemorrhage, hydrocephalus can develop in a case of previously silent DWS. Rapid changes of intracranial pressure in trauma may affect cerebrospinal fluid outflow through a DWS-related valve mechanism at the foramina of Luschka, which results in hydrocephalus.

Key words: Dandy Walker syndrome, hydrocephalus, head trauma, and adult

Introduction

The Dandy-Walker syndrome (DWS) is developmental anomaly consisting of a posterior fossa cyst (cystic dilation of the fourth ventricle) and hypoplasia of the cerebellar vermis.^{1,2)} Clinical expression of DWS usually occurs early in life, its major manifestations are caused by hydrocephalus which is considered a consequence, not a part, of the DWS.^{1:3)} Occasionally, patients first become symptomatic with increased intracranial pressure in adult life.^{4:9)} Head trauma has been suggested to precipitate such hydrocephalus in adults,⁶⁾ but the

Address Correspondence : Makio Kaminogo, M.D. Department of Neurosurgery, Nagasaki University School of Medicine 1-7-1 Sakamoto, Nagasaki, 852-8501 Japan TEL : +81-95-849-7375, FAX : +81-95-849-7378 E-mail : kaminogo@net.nagasaki-u.ac.jp pathophysiology of DWS-associated hydrocephalus in relation to head trauma has not been clarified. We present an adult with DWS in whom symptomatic hydrocephalus developed soon after evacuation of an acute epidural hematoma.

Case report

A 56-year-old female was referred to us because of altered consciousness (Glasgow Coma Scale: E3, V4, M6) and mild right hemiparesis developing about 12 hrs after head trauma. She had a normal developmental history and had been in good health. She fell down secondfloor stairs late one evening and consulted a local physician immediately afterward. No neurologic deficit was evident, and she returned home after treatment of a left parietal scalp laceration. She returned to the physician the next morning because of progressive headache and drowsiness, and was referred urgently to us. In addition to the left parietal scalp laceration, a soft tissue mass about 3 cm in diameter was found in the occipital area. Her head circumference measured 57.3 cm. (After full recovery, she indicated that she had been aware of the occipital mass prior to injury but had not asked a physician about it.) Computed tomography (CT) on admission demonstrated a left epidural hematoma, a small contusion in the right temporal lobe, a large posterior fossa cyst, hypoplasia of the vermis, an occipital bone defect, and a cystic scalp mass communicating with the posterior fossa cyst through the bone defect. No subarachnoid hemorrhage (SAH) or hydrocephalus was evident (Fig. 1). The epidural hematoma was evacuated immediately. During surgery the dura mater was opened to examine the brain surface, but no subdural hematoma or SAH was disclosed. Consciousness became clear and left hemiparesis disappeared on the day following surgery, when CT indicated that decompression had been obtained both supratentorially and

54

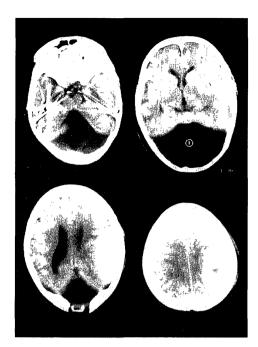

Fig. 1 Computed tomograms on admission (12 hrs after head trauma). A left epidural hematoma, a small contusion in the right temporal lobe, a posterior fossa cyst communicating with the fourth ventricle, hypoplasia of the vermis, an occipital bone defect, and an occipital meningocele communicating with the posterior fossa cyst were revealed.

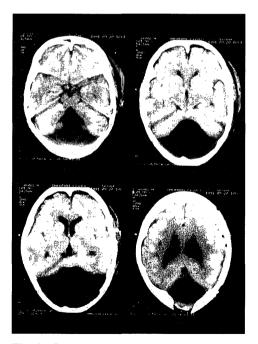

Fig. 2 Computed tomograms on the day after evacuation of the hematoma. Enlargement of the subdural or subarachnoid space was depicted infratentorially.

Makio Kaminogo et al.: Adult Onset of Dandy-Walker Syndrome

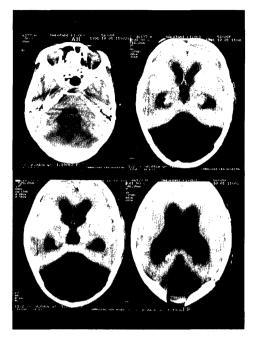

Fig. 3 Computed tomograms 13 days after head injury revealed hydrocephalus and enlargement of the posterior fossa cyst.

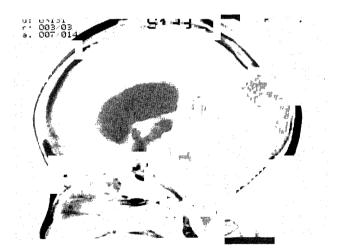

Fig. 4 Magnetic resonance imaging shortly before ventriculoperitoneal shunt placement verified patency of the aqueduct and indicated anterior displacement of the brainstem due to enlargement of the posterior fossa cyst.

infratentorially according to enlargement of subdural and / or subarachnoid spaces (Fig. 2). Six days after the head injury, she again began to complain of headache and nausea, and disorientation and urinary incontinence were noted at about day 10. CT on day 13 revealed dilation of lateral and third ventricles (Fig. 3). The posterior fossa cyst also had enlarged. She underwent ventriculo-peritoneal (V-P) shunting on day 20 after patency of the aqueduct had been verified using magnetic resonance imaging (MRI, Fig. 4). Postoperatively her neurologic symptoms resolved and her occipital scalp mass became smaller. MRI 10 days after shunting revealed patency of the aqueduct, hypoplasia of the corpus callosum, and disappearance of previously noted anterior displacement of the brainstem (Fig. 5). She was discharged with no neurologic deficit 17 days after V-P shunt placement. Follow-up CT demonstrated reduction in size of the lateral ventricles (Fig. 6). The posterior fossa cyst also was smaller. She remained asymptomatic with a normal neurologic examination 2 years after surgery.

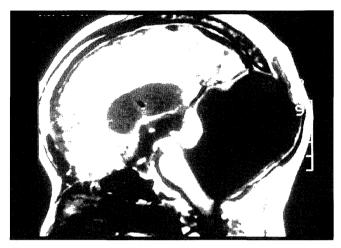

Fig. 5 Magnetic resonance imaging 10 days after shunt placement revealed patency of the aqueduct somewhat more clearly than Figure 4. Hypoplasia of the corpus callosum and reversal of anterior brainstem displacement also were depicted.

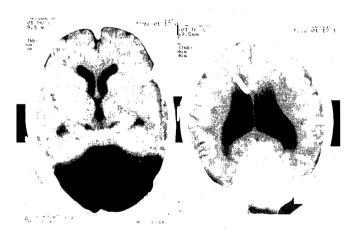

Fig. 6 Follow-up computed tomograms 3 months after shunting demonstrated normal size of the anterior horns of the lateral ventricle and of the third ventricle, although the bodies of the lateral ventricles were somewhat large.

Discussion

In most cases of DWS, especially in children, symptoms and signs are caused by hydrocephalus.^{3, 10, 11)} which results from but is not part of the malformation.¹⁻³⁾ Late onset of symptomatic hydrocephalus in adult life occasionally has been reported,^{6, 8, 9, 12)} these cases follow one of two patterns, either new appearance of hydrocephalus with normal head circumference11) or loss of compensation in early arrested hydrocephalus with a large head.^{4, 5, 7, 13, 14)} The etiology of the late-onset cases is not clear, but in some reported cases head trauma had preceded onset of symptomatic hydrocephalus. Lipton et al. reviewed seven cases of adult-onset DWS, pointing out that hydrocephalus appeared to be precipitated by minor head trauma in two of the seven patients.⁶⁾ On reviewing previous reports of DWS following head trauma, we noted that several cases were discovered incidentally by neuroradiologic examination after head injury. Some of these patients exhibited no neurologic symptoms,¹⁵⁾ while others had neurologic signs or symptoms not related to DWS.16-18)

Three well-documented DWS cases exhibited symptomatic hydrocephalus after head trauma (Table). Two manifested papilledema 2 to 3 weeks after minor head injury.^{5, 8)} The third patient, with pre-existing mild mental retardation, exhibited gradually progressing impairment of recent memory and of vision including diplopia.¹³⁾ However, little documentation of actual onset of hydrocephalus was available in these three cases. Ours is the first report of adult-onset DWS with onset of symptoms of hydrocephalus after head trauma in which serial CT and MRI were performed in the acute posttraumatic stage.

In the present case, head circumference was normal and no developmental delay was evident. CT immediately after evacuation of the hematoma revealed normal size of the third ventricle and the anterior horns of the lateral ventricles, though the bodies of the lateral ventricle was slightly enlarged (probably because of the hypoplastic corpus callosum). These findings suggested that hydrocephalus did not develop until after head trauma in our case. Occipital meningocele such as in our patient is not a rare accompanying malformation in DWS.¹⁹⁾ She had been aware of the occipital mass but did not consult a physician, because it did not progressively enlarge. As it shrank significantly after V-P shunting and was covered with normal skin and thick subcutaneous tissue, we did not repair it.

Posttraumatic hydrocephalus is not common complication of head injuries. Cardoso et al. retrospectively reviewed 2374 severely head injured patients and

Source	Age/Sex	Head trauma	Size of head	Developmental delay	ICP* elevation	Cerebellar or brainstem signs	Clinical evolution
Sahr (8)	16y.o./M	neck-strength	?	(-)	(+)	(+)	acute
Coleman	17y.o./M	collision with	relatively	(-)	(+)	(-)	acute
et al (5)		other boy	large				
Stovall	30y.o./M	struck by car	large	(+)	(-)	(+)	chronic
et al (13)		while walking	(67.3 cm)				

Table. Adult onset of symptomatic hydrocephalus following head trauma in Dandy-Walker syndrome

ICP*, intracranial pressure

pointed out that hydrocephalus demonstrating large ventricles without enlargement of the sulci and new development of symptoms was found only in 17 patients (0.7%).20) They also pointed out that SAH and intracranial infection following head injury were the major causes of the traumatic hydrocephalus.²⁰⁾ However, intraoperative findings and CT imagings did not indicate the apparent SAH to induced subsequent hydrocephalus. Moreover, there was no evidence of inflammation causing hydrocephalus. Since arachnoid cysts can bleed after minor trauma, unsupported vessels around the occipital cyst are postulated to tear easily resulting in hemorrhage into the posterior fossa cyst or the subdural or subarachnoid space in the posterior fossa. Such bleeding may be responsible for disturbance of cerebrospinal fluid (CSF) outflow from the fourth ventricle to the perimedullary subarachnoid space or CSF flow within the subarachnoid space. Hirsch et al. point out that hydrocephalus develops frequently in the 2 months following birth and postulate that bleeding at the time of delivery also may represent an important cause of infantile-onset DWS.³⁾ However, no neuroradiologic verification is available for this hypothesis. While the present case is the first in which CT was reported from the acute stage of head trauma in a patient with DWS who subsequently developed symptomatic hydrocephalus, CT did not demonstrate intracranial hemorrhage which would interfere with CSF flow. In one of the three reported cases, CSF was examined by lumbar puncture in the acute posttraumatic stage; again, no subarachnoid hemorrhage was verified.⁸⁾ Massive cerebral contusion and cerebral edema can be also proposed as causes of blockage of CSF flow in subarachnoid space, however, serial CT examinations indicated only small cerebral contusion in our patient.

A second explanation is that after head trauma obstructive mechanisms other than bleeding develop in the CSF outlets from the fourth ventricle to the subarachnoid space. Foramina leading from the ventricular system are not typically patent in patients with DWS; the foramen of Magendie reportedly is obstructed in most cases. CSF is speculated to exit via an undetectable outlet or patent foramina of Luschka.²⁾ Alternatively, the foramina of Luschka may be patent intermittently, with a ball-valve mechanism.²¹⁾ In one adult-onset case related to head trauma, intraoperative inspection indicated that neither the foramen of Magendie nor the foramina of Luschka appeared patent.⁵⁾ In that case, head trauma was postulated to directly affect CSF outflow which previously had been maintained through incompletely occluded foramina. In our case, CT the day after the evacuation of hematoma revealed widening of the subdural or subarachnoid space in the posterior fossa, an indication of rapid decompression in the posterior fossa following evacuation of the epidural hematoma. Compression and subsequent decompression of the foramina of Luschka may have occurred with Makio Kaminogo et al. : Adult Onset of Dandy-Walker Syndrome

development of epidural hematoma, and its evacuation, affecting the valve mechanisms in the foramina of Luschka to result in hydrocephalus. Symptoms due to increased intracranial pressure appeared after a neckstrength contest in one reported case.⁸⁾ Since increased venous and CSF pressure can occur during exertion, this transient change in ICP also may have interfered with a complicated valvular communication in the foramina of Luschka.

Yet, another explanation for delayed onset of hydrocephalus is that silent aqueductal stenosis may become symptomatic after head trauma, since aqueductal stenosis has accompanied DWS in some cases.¹¹⁾ However, in the present case, MRI disclosed patency of the aqueduct and the occipital meningocele communicating with the occipital cyst shrank after V-P shunt placement, indicating good communication between the lateral ventricles and the occipital cyst.

In summary, the present study cannot precisely demonstrate the cause of DWS-associated hydrocephalus developing after head trauma in adult life. However, CT indicated that hydrocephalus may develop after head trauma without SAH or intracystic hemorrhage in an adult case of previously asymptomatic DWS. Valvular communicating mechanisms in the foramina of Luschka may be vulnerable to transient changes in ICP accompanying head trauma.

References

- Gardner E, O'Rahilly R, Prolo D. The Dandy-Walker and Arnold-Chiari malformations. Clinical, developmental, and teratological considerations. Arch Neurol 32:393-407, 1975
- 2) Raybaud C. Cystic malformations of the posterior fossa. Abnormalities associated with the development of the roof of the fourth ventricle and adjacent meningeal structures. J Neuroradiology 9:103-133, 1982

- 3) Hirsch JF, Pierre-Kahn A, Renier D, Sainte-Rose C, Hoppe-Hirsch E. The Dandy-Walker malformation. A review of 40 cases. J Neurosurg 61:515-522, 1984
- 4) Cohen I. Agenesis of the cerebellum (verified by operation). J Mt Sinai Hosp 8:441-446, 1942
- 5) Coleman CC, Troland CE. Case reports and technical notes. Congenital atresia of the foramina of Luschka and Magendie. With report of two cases of surgical cure. J Neurosurg 5:84-88, 1948
- Lipton HL, Preziosi TJ, Moses H. Adult onset of the Dandy-Walker syndrome. Arch Neurol 35:672-674, 1978
- 7) Maloney AFJ. Two cases of congenital atresia of the foramina of Magendie and Luschka. J Neurol Neurosurg Psychiat 17:134-138, 1954
- 8) Sahs AL. Congenital anomaly of the cerebellar vermis. Arch Pathol 32:52-63, 1941
- 9) Sato K, Kubota T, Nakamura Y. Adult onset of the Dandy-Walker syndrome. Brit J Neurosurg 10:109-112, 1996
- (0) Maria BL, Zinreich SJ, Carson BC, Rosenbaum AE, Freeman JM. Dandy-Walker syndrome revisited. *Pediat Neurosci* 13:45-51, 1987
- 11) Osenbach RK, Menezes AH. Diagnosis and management of the Dandy-Walker malformation: 30 years of experience. *Pediatr Neurosurg* 18:179-189, 1992
- 12) Engelhard HH, Meyer JR. Adult-onset presentation of Dandy-Walker variant in siblings. Surg Neurol 44:43-47, 1995
- 13) Stovall JM, Venkatesh R. Magnetic resonance imaging of an adult with the Dandy-Walker syndrome. J Natl Med Assoc 80:1241-1247, 1988
- 14) Walker AE. A case of congenital atresia of the foramina of Luschka and Magendie. J Neuropathol Exp Neurol 3:368-373, 1994
- Yamamoto Y, Waga S. Asymptomatic Dandy-Walker variant in an adult. Surg Neurol 22:241-242, 1984
- 16) Cone AM. Head injury in an adult with previously undiagnosed Dandy-Walker syndrome. A review of the condition and discussion of its anaesthetic implications. *Anaesth Intens Care* 23:613-615, 1995
- 17) Ishimitsu H, Namba S, Nakasone S. An adult case of a Dandy-Walker syndrome. *Brain and Nerve* 31:583-589, 1979 (abstract in English)
- 18) Whittern CA Jr, Wise BL. Hydrocephalus syndrome. Obstruction of the foramina of the fourth ventricle. Am J Dis Child 103:87-92, 1962
- Bindal AK, Storrs BB, McLone DG. Occipital meningoceles in patients with the Dandy-Walker syndrome. *Neurosurgery* 28:844-847, 1991
- Cardoso ER, Galdbraith S. Posttraumatic hydrocephalus. A retrospective review. Surg Neurol 23:261-264, 1985
- 21) Fischer EG. Dandy-Walker syndrome: an evaluation of surgical treatment. J Neurosurg 39:615-621, 1973