Original article

Macrophage-dominant sialadenitis in HTLV-I-associated myelopathy post living-donor liver transplantation.

Hideki Nakamura¹, Tatsuki Ichikawa², Tatsufumi Nakamura³, Atsushi Kawakami¹, Naoki Iwamoto¹, Toshihisa Matsuzaki², Hisamitsu Miyaaki², Satoshi Yamasaki¹, Hiroaki Ida¹, Susumu Eguchi⁴, Tomayoshi Hayashi⁵, Kazuhiko Nakao², Takashi Kanematsu⁴, and Katsumi Eguchi¹

¹Unit of Translational Medicine, Department of Immunology and Rheumatology, Nagasaki University Graduate School of Biomedical Sciences, ²Department of Gastroenterology and Hepatology, ³Department of Molecular Microbiology and Immunology, Nagasaki University Graduate School of Biomedical Sciences, ⁴Department of Surgery, Nagasaki University Graduate School of Biomedical Sciences, ⁵Department of Pathology, Nagasaki University Hospital

Address for reprint requests and correspondence: Hideki Nakamura,

Department of Immunology and Rheumatology, Unit of Translational Medicine, Nagasaki University Graduate School of Biomedical Sciences, 1-7-1 Sakamoto, Nagasaki City, Nagasaki 852-8501, JAPAN Phone: 81-95-819-7262 Fax: 81-958-49-7270 E-mail: nakamura_hideki911@yahoo.co.jp, nhideki@nagasaki-u.ac.jp Email address lists: TI; ichikawa@net.nagasaki-u.ac.jp, TN; tatsu@net.nagasaki-u.ac.jp, AK :atsushik@net.nagasaki-u.ac.jp, NI; naoki iwa@hotmail.com, TM; tmatsuzaki6@hotmail.com, HM; miyaaki-hi@umin.ac.jp, SY; syama@nagasaki-u.ac.jp, HI; idah@net.nagasaki-u.ac.jp, SE; sueguchi@nagasaki-u.ac.jp, TK; toma@net.nagasaki-u.ac.jp, AN; kazuhiko@net.nagasaki-u.ac.jp, TK; kanematu@net.nagasaki-u.ac.jp, and KE; eguchi@net.nagasaki-u.ac.jp

A short title: Sialadenitis in HAM post LDLT

Key words: Sialadenitis, HTLV-I infection, hepatitis C virus, Sjögren's syndrome, Macrophage

Introduction

Both hepatitis C virus (HCV) and human T-cell virus type I (HTLV-I) have been reported to be associated with the onset of Sjögren's syndrome (SS) (1, 2). Since HCV infection demonstrates exocrine dysfunction along with sialadenitis, the American-European Consensus Group for SS excluded HCV infection in diagnosis of SS (3). We have previously reported that an epidemiologic study showed a high prevalence of SS in anti-HTLV-I antibody positive subjects (4). In this case, a complication of HAM after living-donor liver transplantation (LDLT) has recently been reported (5). Here, we additionally report the emergence of unusual sialadenitis in this patient.

Case report

The complication of HAM in this patient was already reported by Soyama et al.(5). Briefly, LDLT was performed for the patient who had suffered from decompensated liver cirrhosis due to HCV infection in August 2002. Both the patient and his younger sister as a donor were seropositive for anti-HTLV-I antibody. Immediately after LDLT in October 2002, interferon (IFN) α -2b with ribavirin were administered after recurrence of the HCV infection was confirmed,

but HAM appeared 18 months after LDLT. Though pegylated IFN α -2b with ribavirin were administered for 48 weeks against the HCV infection, no response was observed with the recurrence of active hepatitis.

When the patient was admitted to the Department of Gastroenterology for determination of the therapeutic strategy in September 2008, xerostomia was newly detected. The clinical manifestations of HAM, including spastic gait and bladder symptoms, since the last diagnosis of HAM was confirmed. Elevation of aspartate aminotransferase (53 IU/l), alanine aminotransferase (47 IU/l), and IgG (2630 mg/dl) were observed with normal total bilirubin (0.7 mg/dl). Type IV collagen and quantitative HCV ribonucleoprotein were elevated to 290 ng/ml (normal; ≤ 140) and 7.1 log IU/ml (normal; undetected) with reduced total branch chain amino acids (285 µmol/l; normal: 379-688). A liver biopsy, which had resulted in a hospital admission in September 2008, showed chronic hepatitis with fibrous enlargement of the portal area, inflammatory cell infiltration, and piecemeal necrosis. The relative copy number of HTLV-I against β-globin in peripheral blood sample was $2.56 \times 10^2/10^4$ cells by real-time polymerase chain reaction. Along with xerostomia, both the Saxon test (1.1 g/2 minutes; <2g:positive) and Schirmer test (3mm/5 minutes; <5mm: positive) were positive with

negative results for anti-SS-A/SS-B antibodies and sialography. However, minor salivary gland biopsy (Fig. 1A) demonstrated more than 60 counts of mononuclear cells infiltration, which were confirmed as dominant infiltration of macrophages. Although the patient showed signs of xerostomia, positive exocrine dysfunction, and mononuclear cell infiltration into the minor salivary gland (MSG), SS was excluded according to the criteria determined by the American-European Consensus Group (3). Immunohistochemistry using monoclonal antibodies for MSG demonstrated positive staining of CD68 on the infiltrating mononuclear cells (Fig. 1B). Compared to the prevalence of CD68, the prevalence of CD4 (Fig. 1C) or CD8 (Fig. 1D) was less than that of CD68, macrophage. Major histocompatibility (MHC) class II was found in humal tonsil as a positive control (Fig. 1E) and MNCs in the MSG of this patient (Fig. 1F). Written informed consent for use of the biopsy specimen was obtained from the patient.

Discussion

HCV-related SS is reported to be characterized by a high prevalence of cryoglobulinemia with a low frequency of anti-SS-A/SS-B antibodies (6). In our

case, sialadenitis without SS-related autoantibodies is compatible with the characteristics of HCV-related SS. However, HCV infection usually shows infiltration of CD4+ T lymphocytes into the MSG, which is incompatible with the present macrophagic infiltration. Furthermore, it has previously been reported that IFNs have the potential to cause autoimmune diseases such as autoimmune thyroid diseases, systemic lupus erythematosus, rheumatoid arthritis, or SS (7, 8). Unoki et al reported that administration of IFN-alpha-2b for a patient with type C chronic active hepatitis induced SS with sicca symptoms and elevation of autoantibodies, suggesting IFN per se had a potential to form autoimmune disorders in patients with viral hepatitis (9).

With regard to HTLV-I infection, prognosis of HTLV-I-positive renal transplant recipients was previously reported (10), in which both living-related cadaveric kidneys from HTLV-I carriers could and be used for HTLV-I-seropositive recipients because low occurrence of adult-T cell leukemia was observed. HTLV-I is also one of the candidates for trigger of sialadenistis. We have previously reported a high prevalence of SS in patients with HAM (2). However, the phenotype of predominant mononuclear cells found in HAM-SS patients was CD4+ T lymphocytes, which was similar to the type of mononuclear cells in HTLV-I-seronegative SS patients. Previously, Ishiguro et al (11) established a rat model of HTLV-I infection, in which massive foamy macrophages infiltrated the spinal cord and clinical manifestations of the rat resembled those of HAM patients. Meanwhile, our patient showed macrophage-dominant MNC infiltration into the MSG. Although the pathogenesis of the rat model might be different from that of human HAM because lymphocytic infiltration is an apparent characteristic of HAM patients, an unrecognized trigger might have induced infiltration of macrophages into the MSG in our patient.

Graft-versus-host-disease (GVHD) is considered to be a candidate cause of sialadenitis. Fujiwara et al **(12) have** previously reported sialadenitis in experimental GVHD in an animal model, in which the nonirradiated mice into which spleen cells were injected developed chronic GVHD. In their report, sialadenitis dominantly with CD4+ T lymphocytes was observed, although with a low frequency of macrophages, B cells, or plasma cells. However, chronic GVHD has rarely been reported after LDLT. Sun et al **(13)** reported a case of GVHD 4 months after cadaveric liver transplantation. In their report, the patient showed gastrointestinal symptoms, which was determined as T lymphocyte infiltration by the colonic biopsy.

In summary, the mechanism by which sialadenitis is induced remains to be clarified. However, both active hepatitis and HAM might have the potential for viral-induced recruitment of mononuclear infiltration. Furthermore, double viral infection might provoke a strong eliminating reaction compared to single viral infection. Though an antiviral reaction is considered to be raised by innate immunity through toll-like receptors (14), intense antigen-presentation capacity might be yielded by induction of macrophages.

All authors declare no conflicts of interest in this paper.

Abbreviations; GVHD; graft-versus-host-disease, HAM; HTLV-I-associated myelopathy, IFN; interferon, LDLT; living-donor liver transplantation, MSG; minor salivary gland, SS; Sjögren's syndrome

References

1. Ramos-Casals M, Loustaud-Ratti V, De Vita S, Zeher M, Bosch JA, Toussirot E et al. Sjögren syndrome associated with hepatitis C virus: a multicenter analysis of 137 cases. Medicine (Baltimore). 2005;84:81-89.

2. Nakamura H, Kawakami A, Tominaga M, Hida A, Yamasaki S, Migita K et al. Relationship between Sjögren's syndrome and human T-lymphotropic virus type I infection: follow-up study of 83 patients. J Lab Clin Med. 2000;135:139-144.

3. Vitali C, Bombardieri S, Jonsson R, Moutsopoulos HM, Alexander EL,

Carsons SE et al. Classification criteria for Sjögren's syndrome: a revised version of the European criteria proposed by the American-European Consensus Group. Ann Rheum Dis. 2002;61:554-558.

4. Terada K, Katamine S, Eguchi K, Moriuchi R, Kita M, Shimada H et al. Prevalence of serum and salivary antibodies to HTLV-1 in Sjögren's syndrome. Lancet. 1994; 22;344(8930):1116-1119.

5. Soyama A, Eguchi S, Takatsuki M, Ichikawa T, Moriuchi M, Moriuchi H et al. Human T-cell leukemia virus type I-associated myelopathy following living-donor liver transplantation. Liver Transpl. 2008;14:647-650. 6. Ramos-Casals M, De Vita S, Tzioufas AG.. Hepatitis C virus, Sjögren's syndrome and B-cell lymphoma: linking infection, autoimmunity and cancer. Autoimmun Rev. 2005;4:8-15.

7. Wilson LE, Widman D, Dikman SH, Gorevic PD. Autoimmune disease complicating antiviral therapy for hepatitis C virus infection. Semin Arthritis Rheum. 2002;32:163-173,.

8. Bhakri H, Sriskandan K, Davis T, Pettingale K, Tee D. Recombinant gamma interferon and autoimmune thyroid disease. Lancet. 1985;2(8452):457.

9. Unoki H, Moriyama A, Tabaru A, Masumoto A, Otsuki M. Development of Sjögren's syndrome during treatment with recombinant human interferon-alpha-2b for chronic hepatitis C. J Gastroenterol. 1996;31:723-7.

Nakamura N, Tamaru S, Ohshima K, Tanaka M, Arakaki Y, Miyauchi T.
Prognosis of HTLV-I-positive renal transplant recipients. Transplant Proc.
2005;37:1779-82.

11. Ishiguro N, Abe M, Seto K, Sakurai H, Ikeda H, Wakisaka A et al. A rat model of human T lymphocyte virus type I (HTLV-I) infection. 1. Humoral antibody response, provirus integration, and HTLV-I-associated myelopathy/tropical spastic paraparesis-like myelopathy in seronegative HTLV-I carrier rats. J Exp Med. 1992;176:981-989.

12. Fujiwara K, Sakaguchi N, Watanabe T. Sialoadenitis in experimental graft-versus-host disease. An animal model of Sjögren's syndrome. Lab Invest. 1991;65:710-718.

13. Sun B, Zhao C, Xia Y, Li G, Cheng F, Li J et al. Late onset of severe graft-versus-host disease following liver transplantation. Transpl Immunol. 2006;16(3-4):250-253.

14. Kawai T, Akira S. Antiviral signaling through pattern recognition receptors.J Biochem. 2007;141:137-145.

Figure legends

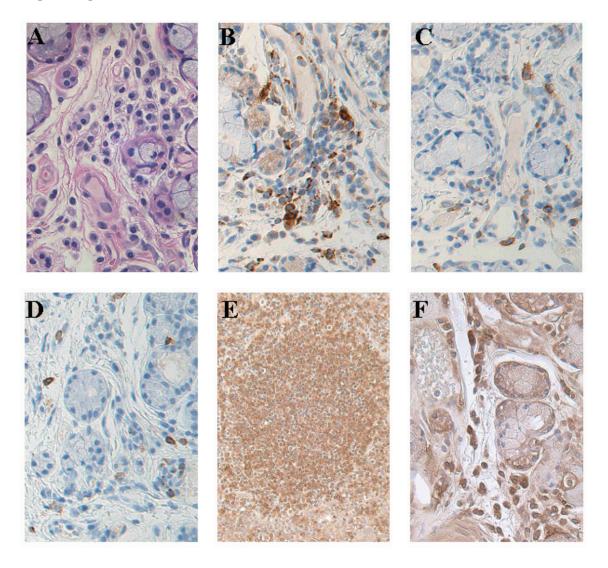

Figure 1 Phenotypic markers expressed in the minor salivary gland (MSG). Immunohistochemistry was performed for formalin-fixed, paraffin-embedded sections (3 μm thick) from the MSG using the streptavidin-biotin method. Primary antibodies were used as follows; A:hematoxylin eosin staining, B: CD68, C: CD4, D: CD8, E: MHC class II staining in human tonsil (positive control), F: MHC class II staining of the MSG of the patient (Original magnification; A-D, F: x200, E: x100) Hematoxylin was used as a counterstain.