



Combined Endodontic and Surgical Management of Twin Rooted Maxillary Lateral Incisor with a Palatogingival Groove

Arshad Hasan a*, Javeria Ali Khan b

a Department of Operative Dentistry, Dow Dental College, Dow University of Health Sciences, Baba-e-Urdu Road Karachi, Pakistan

ARTICLE INFO

ABSTRACT

Article Type: Case Report

Received: 05 May 2018 Revised: 01 Jun 2018 Accepted: 12 Jun 2018 doi: 10.22037/iej.v13i3.21366

*Corresponding author: Arshad Hasan, Department of Operative Dentistry, Dow Dental College, Dow University of Health Sciences, Baba-e-Urdu Road Karachi, Pakistan.

E-mail: arshad.hasan@duhs.edu.pk

A case of unusual anatomy in a maxillary lateral incisor is presented. A 20-year old female presented with failing endodontics. Clinical examination and radiographs revealed poorly obturated maxillary left lateral incisor with an untreated patent second root and a palatogingival groove. A decision was made to treat the tooth non-surgically. After removing gutta-percha from main canal, the orifice of second root could not be located from inside the chamber. After determining the position of this root to be mesial and palatal to main canal, gingival tissue was removed from mesio-palatal side and access was extended to include the cingulum and orifice was located mesio-palatally. This canal was mechanically prepared and both canals were filled with calcium hydroxide. Three weeks later when symptoms subsided, the canals were obturated using the warm vertical technique. However, patient returned after a month complaining of pain and pus discharge. The tooth was surgically retreated; the enucleation was performed without root end resection. Patient returned after two years and reported complete healing but with mild discoloration of crown which was treated with walking bleach technique.

Keywords: Aberrant Anatomy; Accessory Root; Maxillary Lateral Incisor; Retreatment; Two Roots

Introduction

nowledge of normal and aberrant root canal anatomy is a pre-requisite for successful outcome of endodontic treatment. Maxillary lateral incisor has a high incidence of pulpal anatomy variations most common of which are palatogingival groove (PGG) and dens invaginatus [1]. The presence of more than one canal has also been reported but two separate roots in this tooth with a concomitant palatogingival groove are rare and only occasionally reported previously. It has been suggested that presence of PGG may be an attempt by the Hertwig's Epithelial Root Sheath (HERS) to form a separate root [2, 3]. The reported incidence of PGG in maxillary lateral incisor is 3%, while the incidence of two separate roots in maxillary lateral incisor is not known [4]. A literature search on PubMed revealed 29 case reports (33 cases) of two separate roots in this tooth, with each report suggesting different treatment options (Table 1) [3, 5-32]. The smaller, accessory root was either retained and root can be treated or extracted. The decision to retain or extract the root depends on many variables most important of which are patency

of the canal, presence of palatogingival groove with concomitant periodontal defect and esthetics. Esthetics may be compromised if removal of this root results in loss of papilla due to loss of interproximal bone between central and lateral incisor [33]. On the other hand, removal may be necessary to allow for orthodontic tooth alignment [31]. This case report presents non-surgical and surgical re-treatment of bi-rooted maxillary lateral incisor, its clinical, radiographic features and its follow-up after 2 years. In the absence of three dimensional imaging, the guess work of canal location resulted in sacrificing of part of cingulum and overlying gingiva since the orifice was found outside the pulp chamber. This report also describes the 2-year follow-up of the case and internal bleaching that was performed to correct discoloration of tooth on follow-up.

Case Report

A 20 year-old female patient was referred to the Department of Operative Dentistry, Dow Dental College, complaining of pain in a previously treated left maxillary lateral incisor. Clinically there was

 $\it Table~1.$ Summary of case reports on maxillary lateral incisor with two roots

	Associated Accessory Accessory Follow- Accessory Follow- Full Accessory Follow- Full F									
	Author	Journal	Year	Developmental Defect	Treatment	Accessory Root	up	Full text		
1	Sykaras [5]	000	1972	N/A	N/A	Retained	N/A	no		
2	Peikoff and Trott [6]	JOE	1977	PGG	Extraction	Removed	N/A	yes		
3	Christie et. al. [7]	JOE	1981	PGG	Orthograde RCT of both roots	Retained	48	yes		
4	Christie et. al. [7]	JOE	1981	Dens	Orthograde and Retrograde RCT of Accessory root only	Retained	12	yes		
5	Fried and Winter [8]	Periodontal Case Rep	1984	N/A	N/A	N/A	N/A	no		
6	Peikoff et. al. [3]	JOE	1985	PGG	Extraction	Removed		yes		
7	Vire [9]	000	1985	N/A	Extraction	Removed	N/A	yes		
8	Sabala [10]	J Okla Dent Assoc	1986	N/A	N/A	N/A	N/A	no		
9	Greenfeld and Cambruzzi [11]	000	1986	Dens	Orthograde RCT of accessory canal. Main canal not treated	Retained	24	yes		
10	Greenfeld & Cambruzzi [11]	000	1986	Dens	Orthograde RCT and accessory root removed	Removed	12	yes		
11	Yoshikawa et al. [12]	J Osaka Dent Uni	1987	N/A	N/A	N/A	N/A	no		
12	Hatton and Ferrillo [13]	JOE	1989	N/A	Orthograde RCT of main root and Retrograde RCT of accessory root	Retained	12	yes		
13	Fabra-Campos [14]	JOE	1990	PGG	Orthograde RCT of both roots	Retained	36	yes		
14	Pecora and Santana [15]	Braz Dent J	1991	N/A	Orthograde RCT of both roots	Retained	N/A	yes		
15	Platt [16]	Gen Dent	1995	N/A	N/A	N/A	N/A	no		
16	Peix-Sanchez and Minana-Laliga [17]	IEJ	1999	2 canals in accessory root	Orthograde RCT of both roots	Retained	11	yes		
17	Wei <i>et al</i> . [18]	J Periodontol	1999	PGG	Orthograde RCT of main canal, accessory root removed, PGG removed by radiculoplasty	Removed	12x7	yes		
18	Collins [19]	Aus Endod J	2001	No	Incomplete Orthograde RCT	Retained	0	yes		
19	Low and Chan [20]	Aus Endod J	2004	No	Orthograde RCT for both roots	Retained	6	yes		
20	Low and Chan [20]	Aus Endod J	2004	Possible PGG	Orthograde RCT for both roots	Retained	6	yes		
21	Yavuz et al. [21]	JOE	2008	No	Orthograde RCT of main root, accessory root removed	Removed	12	yes		
22	Venugopal and Srirekha [22]	Annals Ess Dent	2010	N/A	Orthograde RCT of main root and accessory root removed	Removed	6	yes		
23	Ravindranath et al. [23]	Gen Dent	2011	N/A	N/A	N/A	N/A	no		
24	Dexton et al. [24]	J Conserv Dent	2011	N/A	Orthograde Re Treatment	Retained	24	yes		
25	Gandhi et al. [25]	IEJ	2011	PGG	Orthograde RCT of main canal, accessory root removed, Radiculoplasty and	Removed	12	yes		

					GIC restoration of PGG			
26	Singh Matta [26]	Iran Endod J	2012	Pit over cingulum	Orthograde RCT of both roots	Retained	12	yes
27	Mohan et al. [27]	Contemp clin dent	2012	No	Orthograde RCT of both roots	Retained	N/A	yes
28	Rajput et al. [28]	Ind J Dent Res	2012	PGG	Orthograde RCT of both canals, restoration of PGG with GIC	Retained	18	yes
29	Lee et al. [32]	Rest Dent Endo	2013	PGG	Orthograde retreatment of main root and Orthograde RCT of accessory root	Retained	6	yes
30	Lee et al. [32]	Rest Dent Endo	2013	Main canal c shaped	Orthograde RCT of both roots	Retained	6	yes
31	Hoseini and Abbaszadegan [29]	J Dent Shiraz Univ Med Sci	2014	Pit over cingulum	Orthograde RCT of both roots	Retained	6	yes
32	Aminsobhani and Meraji [30]	J Dent Tehran Uni	2015	N/A	Orthograde Retreatment of main root and orthograde RCT of accessory root	Retained	16	yes
33	Çalışkan <i>et al</i> . [31]	Iran Endod J	2016	Dens	Accessory root removed only	no	84	yes

N/A: Not Available, PGG: Palato Gingival Groove, Dens: Dens Invaginatus, GIC: Glass Ionomer Cement

pain on percussion without a discharging sinus and normal mobility. The clinical crown was wider than the contralateral with an unusual cervical depression mesially (Figure 1B and C). Periodontal examination (CP 12 periodontal probe, Hu Friedy) revealed a 5 mm isolated probing defect on the palatal aspect with an associated shallow palatogingival groove (Figure 1F). Cold test (Roeko Endo Frost, Coltene/Whaledent Pvt Ilt, Mumbai India) revealed that the lateral incisor was non vital, while the adjacent central incisor and canine were vital. Radiographically, there was poorly obturated canal associated with a periapical radiolucency (periapical index score 5) and an untreated accessory root with a patent canal (Figures 1A and D) [34]. A diagnosis of previous inadequate treatment and a chronic apical periodontitis secondary to an un-treated canal was made. It was decided to perform a non-surgical endodontic retreatment. An informed consent was taken from the patient.

All treatments were performed under a magnification 2.5× loupes and an overhead light source (Tao's Optics, Nanjing, China). After administering local anesthesia of Lidocaine 2% with 1:100000 epinephrine (Medicaine Houns Co. Ltd, Korea), a rubber dam was placed. Restorative material from access cavity was removed with a round diamond bur (size ISO 001/016 Mani, Japan) and previous root filling was removed with ProTaper retreatment files (Dentsply Maillefer, Ballaigues, Switzerland). However, the orifice of accessory root could not be found with this conventional access. Main canal was filled with calcium hydroxide (Calcipast, Cerkamed, Stalowa Wola, Poland) and access cavity was restored with Cavit (ESPE-Premier, Norristown, PA, USA) and patient was

recalled after a week. On subsequent appointments, the access was modified by extending more gingivally to involve the cingulum while some gingival tissue was also removed to expose the cingulum completely (Figure 2C). Attempts to locate the accessory canal often resulted in placing the files into the periodontal ligaments of furcation between the two roots.

After much efforts, the canal orifice was eventually located on mesio palatal aspect of modified access cavity with a mesially angulated #10 K-file (SybronEndo Corporation, Orange, CA, USA) (Figure 2D). Working length was established with electronic apex locator (Locapex Five, Ionyx, Blanquefort, France) and verified radiographically. Canal preparation was performed with ProTaper rotary NiTi instruments according to manufacturer instructions (Dentsply Maillefer, Ballaigues, Switzerland). Canal was copiously irrigated between the use of each file with 5.25% sodium hypochlorite (CHLORAXID 5.25%, Cerkamed, Stalowa Wola, Poland). Subsequently, both canals were dried and calcium hydroxide was placed and access cavity closed with a temporary restorative material (Cavit™, 3M, Maplewood, Minnesota, USA) (Figure 3C).

Patient reported after three weeks. By this time all the symptoms had subsided. It was decided to obturate both the canals. After local anesthesia and rubber dam isolation, canals were irrigated with sodium hypochlorite to remove the dressing and dried with paper points. Canals were obturated with warm vertical technique using an obturation device (Elements Obturation Unit, Kerr Corporation, Orange, CA, USA)

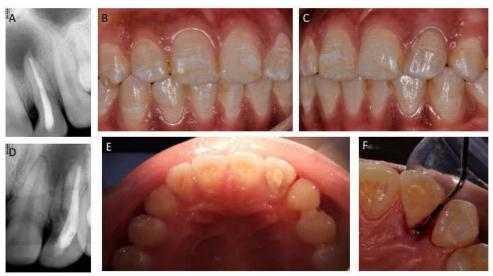

Figure 1. A) Pre-operative Radiograph with a periapical radiolucency and a hint of additional root; *B)* Frontal view of right maxillary incisor; *C)* Frontal view of left maxillary incisor; it was longer occlusogingivally and wider mesiodistally than its contralateral; *D)* Mesial shift view revealed the accessory root and associated radiolucency; *E)* Palatogingival groove is present below cingulum; *F)* A periodontontal defect of 5 mm

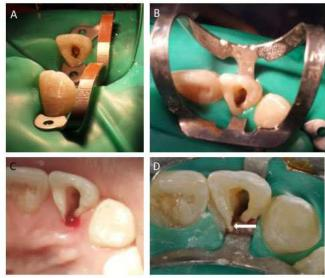

Figure 2. A) Initial access after removing restorative material; *B*) Access modified lingually; orifice of accessory root was still not located; *C*) Removal of gingival tissue with a round bur; *D*) Arrow shows the location of accessory orifice on the mesiopalatal aspect

and a resin based sealer (AH-Plus, Dentsply Maillefer, Ballaigues, Switzerland) (Figure 3D). Access cavity was restored with a flowable composite resin (Filtek flow, 3M, Maplewood, Minnesota, USA). At this point, the surgical correction of palatogingival groove was deferred since some tooth structure was already sacrificed in attempts to locate the accessory orifice.

Patient returned after a month for recall visit and complained of recurring pain and pus discharge. At the time of visit, no sinus tract

was detected. Based on symptoms of pain, it was decided to perform surgical retreatment. On next visit a full thickness mucoperiosteal flap was raised with one relieving incision involving the distal papilla of canine (Figure 4A). A defect in buccal plate could be seen located around the apex of accessory root. After further osteotomy of buccal plate, the periapical lesion was enucleated. The lesion was found to have no attachment to the either root and was removed quiet easily (Figure 4B). Due to this fact we decided not to perform root end resection. The bony window was filled with an irradiated allograft (Rocky Mountain Tissue Bank, S. Peoria, Aurora, Colorado, USA) and covered with a resorbable collagen membrane (BioMend, Warsaw, Indiana, USA) (Figure 4C). Sling suturing technique using 3.0 silk sutures (Glysilk, Huailyin Medical Instruments Factory, China) was used for primary closure and simple interrupted sutures were used for relieving incision (Figure 4F). Post-operative instructions were given and patient was recalled. The stitches were removed after a week. On a 2-year follow-up patient reported complete absence of symptoms, reduced periodontal probing depth on palatal aspect and radiographic signs of complete healing but with mild discoloration of clinical crown (Figures 5A and B). The discoloration was treated with a walking bleach technique using sodium perborate powder.

Discussion

Management of a maxillary lateral incisor with two separate roots has been reported previously and an exhaustive summary is presented (Table 1). We excluded those case reports from this list that presented with two canals in the same root, fusion with

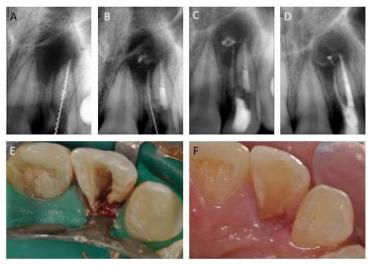

Figure 3. A) Working length radiograph for the main canal; *B)* Working length radiograph for the accessory root; *C)* Intra-canal medicament; *D)* Post-obturation radiograph; *E)* Access cavity after obturation; *F)* Restored access cavity

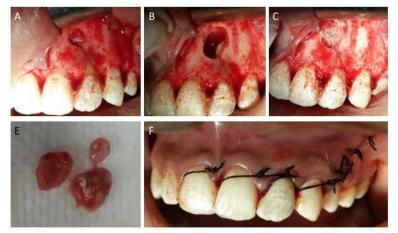

Figure 4. A) View of the surgical field reveals absent cortical plate at apical area, a bony dehiscence is also present on the lateral incisor; *B)* Granulation tissue completely removed; *C)* Bony cavity filled with bone graft; *D)* The removed tissue; *E)* Sling sutures were used

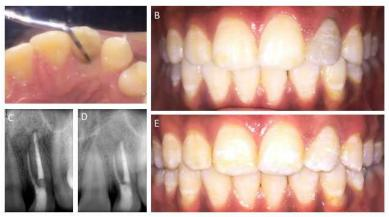

Figure 5. A) 2 year follow-up, reduced probing depth; *B*) Discoloration of the crown was present; *C*) 1 year follow-up radiograph; *D*) 2 year follow-up radiograph; *E*) Walking bleach was used to remove discoloration

supernumerary or standalone dens invaginatus without presence of accessory root [35-37]. It is evident from this review that either the accessory root was root treated and retained or extracted. The decision for extraction may be necessary if the accessory root is not patent. However, every effort must be spent to retain it if a radiographically visible canal is present. Removal of this root might result in an unesthetic outcome, *i.e.* loss of interdental papilla due to loss of interdental bone height. It has been reported previously that position of interdental papilla is influenced by the height of interdental bone [38]. In our case, the loss of papilla was avoided by retention of accessory root. Yavuz *et al.* [39] reported slight loss of papilla in their case where the accessory root was removed due to lack of patency.

In the present case report, endodontic treatment failure occurred because of lack of knowledge of the two roots as mostly maxillary lateral incisor is associated with a single root [40]. This led to persistent pain and infection in the tooth. When pre-operative radiographs with different angulations were taken, two roots were clearly visible. In such cases conebeam computed tomography (CBCT) is very useful tool but due to the unavailability in our set up, it was not used.

The presence of palatogingival groove was probably not related to the patient's symptoms. We found increased probing depth on palatal surface at the area of bifurcation. However, since the probing depth returned to normal after treatment completion and remained stable at 2-year follow-up, it is likely that the groove did not contribute to the periodontal defect. Withers also reported that every groove is not responsible for periodontal destruction [41]. However, Wei *et al.* [18] reported that the presence of furcation in a birooted incisor further complicates the treatment outcome in the presence of a palatogingival groove. Furthermore, it is likely that in our case the groove terminated at cemento-enamel junction similar to the case reported by Wei *et al.* [18]. Since no flap was raised on the palatal aspect, this finding could not be confirmed.

The orifice of accessory root was found to be entirely dissociated with the pulp chamber of primary canal. It has been suggested that the palato-gingival groove was a failed attempt to form a second root and it may lead to formation of an entirely distinct pulp space [42]. In the absence of a three dimensional imaging, exact location of the orifice may be extremely difficult to find. An operating microscope may aid in location; however, it was not available. Instead, a magnification 2.5× loupes and an overhead light source was used. The access outline of our case seems very similar to that reported by Low *et al.* [20].

The question whether tooth was associated with a true cyst or pocket cyst remains unanswered as the specimen for biopsy was lost.

Conclusion

The successful negotiation of accessory root of maxillary lateral incisor and its surgical treatment resulted in a favorable outcome for the patient after 2 years of un-eventful healing period. This case points towards the importance of pre-operative assessment of number of roots and canal configuration with different angulated radiographs and need of CBCT in special circumstances which are all prerequisite for successful endodontic treatment.

Acknowledgment

The author Arshad Hasan received honorarium for conducting hands-on workshops and free samples from Dentsply.

Conflict of Interest: 'None declared'.

References

- 1. Hargreaves KM, Cohen S, Berman LH, Rotstein I. Cohen's pathways of the pulp. Eleventh edition. ed.
- Simon JH, Glick DH, Frank AL. Predictable endodontic and periodontic failures as a result of radicular anomalies. Oral Surg Oral Med Oral Pathol 1971;31(6):823-6.
- 3. Peikoff MD, Perry JB, Chapnick LA. Endodontic failure attributable to a complex radicular lingual groove. J Endod 1985;11(12):573-7.
- 4. Pecora JD, da Cruz Filho AM. Study of the incidence of radicular grooves in maxillary incisors. Braz Dent J 1992;3(1):11-6.
- 5. Sykaras SN. A two-rooted maxillary lateral incisor. Oral Surg Oral Med Oral Pathol 1972;34(2):349.
- 6. Peikoff MD, Trott JR. An endodontic failure caused by an unusual anatomical anomaly. J Endod 1977;3(9):356-9.
- 7. Christie WH, Peikoff MD, Acheson DW. Endodontic treatment of two maxillary lateral incisors with anomalous root formation. J Endod 1981;7(11):528-34.
- 8. Fried IL, Winter AA. Diagnosis and treatment of a two-rooted maxillary lateral incisor. Periodontal Case Rep 1984;6(2):40-4.
- 9. Vire DE. Two-rooted maxillary lateral incisor. Oral Surg Oral Med Oral Pathol 1985;59(3):321.
- 10. Sabala CL, Roane JB. Beware the maxillary lateral incisor. J Okla Dent Assoc 1986;76(4):36-7, 40.
- 11. Greenfeld RS, Cambruzzi JV. Complexities of endodontic treatment of maxillary lateral incisors with anomalous root formation. Oral Surg Oral Med Oral Pathol 1986;62(1):82-8.
- 12. Yoshikawa M, Hosomi T, Sakiyama Y, Toda T. Endodontic therapy for a permanent maxillary lateral incisor having two roots. J Osaka Dent Univ 1987;21(2):87-91.
- 13. Hatton JF, Ferrillo PJ, Jr. Successful treatment of a two-canaled maxillary lateral incisor. J Endod 1989;15(5):216-8.
- 14. Fabra-Campos H. Failure of endodontic treatment due to a palatal gingival groove in a maxillary lateral incisor with talon cusp and two root canals. J Endod 1990;16(7):342-5.

- 15. Pecora JD, Santana SV. Maxillary lateral incisor with two rootscase report. Braz Dent J 1992;2(2):151-3.
- Platt JA. A two-rooted maxillary lateral incisor. Gen Dent 1995;43(1):72.
- 17. Peix-Sanchez M, Minana-Laliga R. A case of unusual anatomy: a maxillary lateral incisor with three canals. Int Endod J 1999;32(3):236-40.
- Wei PC, Geivelis M, Chan CP, Ju YR. Successful treatment of pulpal-periodontal combined lesion in a birooted maxillary lateral incisor with concomitant palato-radicular groove. A case report. J Periodontol 1999;70(12):1540-6.
- Collins IJ. Maxillary lateral incisor with two roots. Aust Endod J 2001;27(1):37-8.
- Low D, Chan AW. Unusual maxillary lateral incisors: case reports. Aust Endod J 2004;30(1):15-9.
- Yavuz MS, Keles A, Ozgoz M, Ahmetoglu F. Comprehensive treatment of the infected maxillary lateral incisor with an accessory root. J Endod 2008;34(9):1134-7.
- 22. Venugopal P, Srirekha A. An endodontic mishap in maxillary lateral incisor with two roots: A case report. Annals Essences Dent 2010;2(3).
- 23. Ravindranath M, Neelakantan P, Subba Rao CV. Maxillary lateral incisor with two roots: a case report. Gen Dent 2011;59(1):68-9.
- Dexton AJ, Arundas D, Rameshkumar M, Shoba K. Retreatodontics in maxillary lateral incisor with supernumerary root. J Conserv Dent 2011;14(3):322-4.
- 25. Gandhi A, Kathuria A, Gandhi T. Endodontic-periodontal management of two rooted maxillary lateral incisor associated with complex radicular lingual groove by using spiral computed tomography as a diagnostic aid: a case report. Int Endod J 2011;44(6):574-82.
- 26. Singh Matta M. Two rooted maxillary lateral incisor: a case report. Iran Endod J 2012;7(4):215-8.
- 27. Mohan AG, Rajesh EAV, George L, Sujathan, Josy SA. Maxillary lateral incisors with two canals and two separate curved roots. Contemp Clin Dent 2012;3(4):519-21.
- 28. Rajput A, Talwar S, Chaudhary S, Khetarpal A. Successful management of pulpo-periodontal lesion in maxillary lateral incisor with palatogingival groove using CBCT scan. Indian J Dent Res 2012;23(3):415-8.
- Hoseini A, Abbaszadegan A. Endodontic treatment of a maxillary lateral incisor with two roots; a case report with 6 months follow-up. J Dent (Shiraz) 2014;15(4):204-7.
- Aminsobhani M, Meraji N. A Case of Successful Retreatment of a Maxillary Lateral Incisor with a Supernumerary Root. J Dent (Tehran) 2015;12(10):784-8.

- Caliskan MK, Asgary S, Tekin U, Guneri P. Amputation of an Extraroot with an Endodontic Lesion in an Invaginated Vital Maxillary Lateral Incisor: A Rare Case with Seven-year Follow-up. Iran Endod J 2016;11:138-41.
- 32. Lee MH, Ha JH, Jin MU, Kim YK, Kim SK. Endodontic treatment of maxillary lateral incisors with anatomical variations. Restorative dentistry & endodontics 2013;38(4):253-7.
- 33. Chen ST, Darby IB, Reynolds EC, Clement JG. Immediate Implant Placement Postextraction Without Flap Elevation. J Periodontol 2008;80:163-72.
- 34. Ørstavik D, Kerekes K, Eriksen HM. The periapical index: A scoring system for radiographic assessment of apical periodontitis. Dent Traumatol 1986;2(1):20-34.
- 35. Sivolella S, Bressan E, Mirabal V, Stellini E, Berengo M. Extraoral endodontic treatment, odontotomy and intentional replantation of a double maxillary lateral permanent incisor: case report and 6-year follow-up. Int Endod J 2008;41(6):538-46.
- 36. Thompson BH, Portell FR, Hartwell GR. Two root canals in a maxillary lateral incisor. J Endod 1985;11(8):353-5.
- 37. Subbiya A, Geethapriya N, Pradeepkumar AR, Vivekanandhan P. An Unusual Type II Dens Invaginatus with Calcified Canals in a Maxillary Lateral Incisor-A Case Report. J Clin Diagn Res 2013;7(9):2084-5.
- 38. Tarnow DP, Magner AW, Fletcher P. The Effect of the Distance From the Contact Point to the Crest of Bone on the Presence or Absence of the Interproximal Dental Papilla. J Periodontol 1992;63:995-6.
- Yavuz MS, Keles A, Ozgoz M, Ahmetoglu F. Comprehensive treatment of the infected maxillary lateral incisor with an accessory root. J Endod 2008;34:1134-7.
- 40. Vertucci FJ. Root canal anatomy of the human permanent teeth. Oral Surg Oral Med Oral Pathol 1984;58(5):589-99.
- Withers JA, Brunsvold MA, Killoy WJ, Rahe AJ. The Relationship of Palato-Gingival Grooves to Localized Periodontal Disease. J Periodontol 1981;52(1):41-4.
- 42. Goon WW, Carpenter WM, Brace NM, Ahlfeld RJ. Complex facial radicular groove in a maxillary lateral incisor. J Endod 1991;17(5):244-8.

Please cite this paper as: Hasan A, Ali Khan J. Combined Endodontic and Surgical Management of Twin Rooted Maxillary Lateral Incisor with a Palatogingival Groove. Iran Endod J. 2018;13(3):413-9. Doi: 10.22037/iej.v13i3.21366.