

8-1-2021

Genetic deletion of interleukin-15 is not associated with major structural changes following experimental post-traumatic knee osteoarthritis in rats

Ermina Hadzic
Schulich School of Medicine & Dentistry

Garth Blackler
Schulich School of Medicine & Dentistry

Holly Dupuis
Schulich School of Medicine & Dentistry

Stephen James Renaud
Schulich School of Medicine & Dentistry

Christopher Thomas Appleton
Schulich School of Medicine & Dentistry

See next page for additional authors

Follow this and additional works at: <https://ir.lib.uwo.ca/boneandjointpub>



Part of the [Medicine and Health Sciences Commons](#)

Citation of this paper:



Hadzic, E.; Blackler, G.; Dupuis, H.; Renaud, S.J.; Appleton, C.T.; Beier, F. Genetic Deletion of Interleukin-15 Is Not Associated with Major Structural Changes Following Experimental Post-Traumatic Knee Osteoarthritis in Rats. *Appl. Sci.* 2021, *11*, 7118. <https://doi.org/10.3390/app11157118>

Authors

Ermina Hadzic, Garth Blackler, Holly Dupuis, Stephen James Renaud, Christopher Thomas Appleton, and Frank Beier

Article

Genetic Deletion of Interleukin-15 Is Not Associated with Major Structural Changes Following Experimental Post-Traumatic Knee Osteoarthritis in Rats

Ermina Hadzic ^{1,2,*} , Garth Blackler ^{1,2,3}, Holly Dupuis ^{1,2}, Stephen James Renaud ⁴, Christopher Thomas Appleton ^{1,2,5} and Frank Beier ^{1,2,*} 

- ¹ Department of Physiology and Pharmacology, Schulich School of Medicine & Dentistry, Western University, 1151 Richmond St., London, ON N6A 3K7, Canada; gblackle@uwo.ca (G.B.); hkipp@uwo.ca (H.D.); Tom.Appleton@sjhc.london.on.ca (C.T.A.)
- ² Bone and Joint Institute, Western University, 1151 Richmond St., London, ON N6A 3K7, Canada
- ³ Department of Microbiology and Immunology, Schulich School of Medicine & Dentistry, Western University, 1151 Richmond St., London, ON N6A 3K7, Canada
- ⁴ Department of Anatomy and Cell Biology, Schulich School of Medicine & Dentistry, Western University, 1151 Richmond St., London, ON N6A 3K7, Canada; stephen.renaud@schulich.uwo.ca
- ⁵ Department of Medicine, Schulich School of Medicine & Dentistry, Western University, 1151 Richmond St., London, ON N6A 3K7, Canada
- * Correspondence: ehadzic2@uwo.ca (E.H.); fbeier@uwo.ca (F.B.)



Citation: Hadzic, E.; Blackler, G.; Dupuis, H.; Renaud, S.J.; Appleton, C.T.; Beier, F. Genetic Deletion of Interleukin-15 Is Not Associated with Major Structural Changes Following Experimental Post-Traumatic Knee Osteoarthritis in Rats. *Appl. Sci.* **2021**, *11*, 7118. <https://doi.org/10.3390/app11157118>

Academic Editors: Paolo Alberton and Emeline Perrier-Groult

Received: 7 July 2021

Accepted: 29 July 2021

Published: 31 July 2021

Publisher's Note: MDPI stays neutral with regard to jurisdictional claims in published maps and institutional affiliations.



Copyright: © 2021 by the authors. Licensee MDPI, Basel, Switzerland. This article is an open access article distributed under the terms and conditions of the Creative Commons Attribution (CC BY) license (<https://creativecommons.org/licenses/by/4.0/>).

Abstract: Post-traumatic osteoarthritis (PTOA) is a degenerative joint disease, leading to articular cartilage breakdown, osteophyte formation, and synovitis, caused by an initial joint trauma. Pro-inflammatory cytokines increase catabolic activity and may perpetuate inflammation following joint trauma. Interleukin-15 (IL-15), a pro-inflammatory cytokine, is increased in OA patients, although its roles in PTOA pathophysiology are not well characterized. Here, we utilized *Il15* deficient rats to examine the role of IL-15 in PTOA pathogenesis in an injury-induced model. OA was surgically induced in *Il15* deficient Holtzman Sprague-Dawley rats and control wild-type rats to compare PTOA progression. Semi-quantitative scoring of the articular cartilage, subchondral bone, osteophyte size, and synovium was performed by two blinded observers. There was no significant difference between *Il15* deficient rats and wild-type rats following PTOA-induction across articular cartilage damage, subchondral bone damage, and osteophyte scoring. Similarly, synovitis scoring across six parameters found no significant difference between genetic variants. Overall, IL-15 does not appear to play a key role in the development of structural changes in this surgically-induced rat model of PTOA.

Keywords: interleukin-15; post-traumatic osteoarthritis; articular cartilage; synovial joint; transgenic rats

1. Introduction

Osteoarthritis (OA) is a musculoskeletal disorder that presents a significant global burden, with over 303 million cases of hip and knee OA, which is expected to increase [1]. OA is a disorder of the entire joint, initially categorized by abnormal joint tissue metabolism and later by structural joint tissue changes. Each tissue reacts to the disease both independently and in response to changes in neighbouring tissue, resulting in joint pathologies including cartilage degeneration, subchondral bone remodeling, osteophyte formation, and synovial inflammation [2]. Post-traumatic osteoarthritis (PTOA) is a subtype of OA that develops after joint trauma, such as meniscal or ligament injury, and occurs most often in the lower extremities [3]. PTOA is estimated to account for 12% of all lower extremity OA cases, with costs of about USD 3 billion annually [4]. Although PTOA may affect any joint, knees and ankles are the most commonly affected [3].

A proposed mechanism of PTOA is the perpetuation of inflammation, in which some patients are unable to resolve the acute inflammation following joint injury and thus

develop chronic inflammation with symptomatic PTOA [5]. Inflammation in arthritis is typically associated with rheumatoid arthritis (RA), a systemic disease with joint swelling and damage, although it plays a role in OA as well [6,7]. OA inflammation is distinctly different from RA in many ways, with OA having lower levels of inflammatory proteins, less pronounced synovitis, and no response to conventional biologics used in RA, to name a few [7]. OA is characterized by a chronic, low grade form of inflammation that involves pro-inflammatory cytokine release, such as interleukin 1 (IL-1) and tumor necrosis factor alpha (TNF α) [7,8]. Pro-inflammatory cytokines are present in healthy synovium, although there seems to be a higher presence of anti-inflammatory cytokines that successfully suppress inflammation, suggesting there is an imbalance in OA [9]. In fact, levels of IL-1 β and TNF are increased in the synovial fluid, synovium, subchondral bone, and cartilage of the OA joint [10]. The prolonged increase in these pro-inflammatory cytokines within the joint leads to an increase in expression of downstream catabolic factors, such as matrix metalloproteinases (MMPs) [11]. These MMPs are zinc-dependent enzymes that play a major role in extracellular matrix (ECM) degradation through the cleavage of type II collagen and other ECM components (e.g., aggrecan, fibronectin, and laminin) [12].

Unfortunately, cytokine-based OA treatment has not been successful, which may be due to multiple factors (i.e., drug penetration and disease stage), but most importantly could be due to the pleiotropic nature of cytokines [8,13]. Many cytokines have overlapping actions due to shared receptors and downstream signaling pathways, making cytokine treatment difficult if targeting one individual cytokine [13]. The inflammation of the synovium, termed synovitis, is an important aspect in this perpetuation of inflammation model, as the failure to resolve this inflammation results in drastic changes to the resident cells, leading to hyperplasia, angiogenesis, and infiltrates within the synovial membrane. Infiltrating cells, such as T-cells, B-cells, plasma cells, and macrophages, then contribute to further destruction of the cartilage matrix and subchondral bone [14].

Interleukin-15 (IL-15) is a pro-inflammatory cytokine that is crucial for natural killer cell (NK) ontogeny and CD8 T cell memory [15]. IL-15 is widely expressed by monocytes, macrophages, dendritic cells, fibroblasts, epithelial cells, and skeletal muscle [16]. There are three receptors for IL-15: (1) the specific IL-15R α , (2) the shared IL-2/IL-15R β , and (3) the common IL-15R γ , binding IL-15, -2, -4, -7, and -19. IL-15 has a high affinity for the IL-15 α chain but can only transduce signals in the presence of the IL-15R β and γ receptors, for which there is intermediate affinity. Important downstream signaling pathways include JAK1/STAT3, JAK3/STAT5, and NF- κ B [15]. Additionally, IL-15 signaling plays a vital role in the bone turnover process. IL-15R α ensures efficient osteoblast/osteoclast coupling, as well as determining osteoblast phosphate homeostasis and mineralization capacity [17]. Female *Il15ra*^{-/-} mice have impaired osteoclast activity and are protected from age related trabecular bone loss when ovariectomized [18]. Indeed, single nucleotide polymorphisms (SNP) of IL-15R α positively correlate to total bone volume, as well as cortical bone volume [19]. Overall, IL-15 plays an important role in many body tissues and processes.

Although the role of IL-15 in RA pathology has been more established, it needs to be studied separately in OA due to their differing pathological presentations [20]. IL-15 protein and mRNA levels are reported to be significantly increased in patients with OA compared to the control group [21]. Further, Scanzello et al. (2009) found that IL-15 protein levels are higher in the synovial fluid during early OA compared to late stage, suggesting a role for IL-15 in the early stages of the disease [22]. Interestingly, another study found a positive correlation between SNPs in the human IL-15R α gene and prevalence of symptomatic OA [23]. Additionally, serum IL-15 levels independently correlate to pain intensity as measured by the Western Ontario McMaster University Osteoarthritis Index (WOMAC) pain score, although they do not correlate with Kellgren–Lawrence (KL) radiographic severity [24]. The increase of IL-15 in the synovial fluid of OA patients is also positively correlated to other pro-inflammatory cytokines, as well as MMP activity [25]. Specifically, Tao and colleagues (2015) demonstrated a strong correlation between MMP-7

serum levels and IL-15 [21]. A recent study showed that IL-15R α is present on chondrocytes, and treatment with IL-15 in vitro causes an increase in MMP1 and -3 release, but does not alter generation of soluble glycosaminoglycan (GAG) fragments [23]. Therefore, IL-15 may play a role in OA pathogenesis through an increase in pro-inflammatory activity that results in increased MMP activity. This MMP activity may then lead to increased tissue breakdown, and thus more pain and other symptoms.

In the present study, we investigated the role of IL-15 in the development of structural joint changes related to knee PTOA using a well-established rat model of surgically-induced PTOA in *Il15*^{-/-} rats and control *Il15*^{+/+} rats. We hypothesized that *Il15*^{-/-} rats would demonstrate a slower progression of PTOA compared to *Il15*^{+/+} rats.

2. Materials and Methods

2.1. Animals and Surgery

Holtzman Sprague-Dawley rats possessing a 7 base pair frameshift deletion in the second exon of *Il15* were utilized, as described previously (Figure 1) [26]. These rats do not produce mature IL-15 protein and were bred in-house. Rats were housed in a temperature- and humidity-controlled room (20–25 °C, 40–60%), with good ventilation. Water and standard rat chow were freely available. Rats were housed in colony cages and on a standard 12 h light/dark cycle. Male *Il15*^{+/+} and *Il15*^{-/-} rats were then randomly allocated to either a surgical group (N = 15/genotype) or control (N = 9/genotype). The surgical group underwent anterior cruciate ligament transection with destabilizing medial meniscus (ACLT-DMM) surgery on the right knee at 9.5 weeks old, as described by Appleton et al. (2007) with one modification to reduce the speed of joint damage progression in this model [27]. Instead of performing partial medial meniscectomy, the medial meniscus was destabilized by transecting the medial meniscotibial ligament. Surgical anesthesia was induced using 5% isoflurane, then decreased to 2% for maintenance. Ampicillin (40 mg/kg) was administered subcutaneously as a prophylactic antibiotic, and slow release Buprenorphine (1 mg/mL) was administered subcutaneously as a post-operative analgesic. A sham surgery is normally performed, with joint arthrotomy but no cruciate or meniscotibial ligament transection, although it was not used here as we did not want to induce any inflammation in the control group. Instead, we utilized age-matched surgically-naive rats as the control condition. Weights were measured daily for the first 4 days post-operatively, and then weekly. All rats were euthanized by asphyxiation with CO₂ 8 weeks after PTOA induction. All animal experiments were in accordance with the Canadian Council on Animal Care guidelines and were approved by the Animal Use Subcommittee at Western University (2019-029).

2.2. Histopathology and Scoring

Right knees were dissected and fixed in 4% paraformaldehyde at 4 °C overnight. Decalcification with Decal StatTM (StatLab, Baltimore, MD, USA) and Formical-2000TM (StatLab, Baltimore, MD, USA) was carried out on coronally bisected joints. Following processing and paraffin embedding, knees were frontally sectioned at 6 μ m. Surface decalcification with Decal StatTM was used as required. The centre of the joint was analyzed by staining 3–5 serial sections, 200 μ m apart, stained in 0.04% Toluidine Blue for cartilage and bone histopathology or with Hematoxylin and Eosin (H&E) for synovial histopathology analysis. Slides were randomized and blinded for scoring by 2 observers.

Toluidine Blue stained sections were analyzed using the Osteoarthritis Research Society International (OARSI) rat histopathologic system [28,29]. Cartilage degeneration, subchondral bone damage, and osteophytes were graded in four knee quadrants—Medial Femoral Condyle (MFC), Medial Tibial Plateau (MTP), Lateral Femoral Condyle (LFC), and Lateral Tibial Plateau (LTP). For each animal, a score per parameter was assigned based on the summed score for the slides, where there is a maximum score of 75 for total cartilage damage, 25 for subchondral bone damage, and 20 for osteophyte scores.

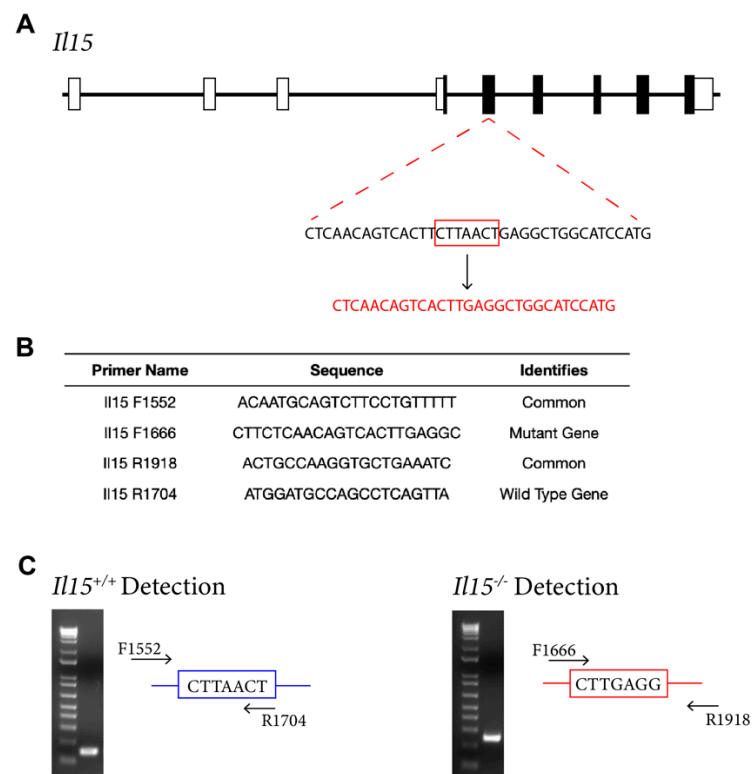

Figure 1. Genetically modified Holtzmann Sprague-Dawley rats. Holtzmann Sprague-Dawley rats were genetically modified via zinc finger nucleases (ZFN) by Dr. Renaud to delete *Il15* [26]. (A) The second coding exon of the rat *Il15* gene was targeted via ZFN. Non-coding exon regions are represented with white boxes, coding exon regions with black boxes. The red box outlines the ZFN target sequence, which resulted in a 7-nucleotide deletion and subsequent frameshift (red text) for the *Il15*^{-/-} rats. (B,C) Four primers from Sigma-Aldrich were used to genotype the rats through PCR. The reverse primer (R1704) was specific to *Il15*^{+/+} rats and produced a 152-bp band in combination with F1552. The forward primer (F1666) was specific to *Il15*^{-/-} rats and produced a 252bp-band in combination with R1918.

H&E-stained sections were analyzed using a six parameter synovial scoring system, assessing synovial lining thickness, sub-synovial infiltration, fibrin deposition, vascularization, fibrosis, and perivascular edema [30]. Scoring was assessed separately in the medial and lateral parapatellar, superior, and inferior compartments (6 compartments total). Each synovial histopathology parameter was assigned a score of 0 (none) to 3 (severe). Final scores for each synovial histopathology parameter were calculated for each animal by summation of the mean score (3–5 slides per knee) from each of the 6 joint compartments, producing a maximum score of 18.

2.3. Statistical Analysis

Statistical analyses were performed in GraphPad Prism v.8.2 and IBM SPSS Statistics v.23. SPSS was used for Cohen's kappa and Chi-Squared analysis, and Prism for any remaining statistics. Cohen's kappa was run for inter-rater reliability of cartilage degeneration, subchondral bone damage, and synovitis scoring. The Chi-Squared test of independence with Cramer's V was run between groups for the presence of osteophytes. Normality was assessed via the D'Agostino & Pearson test. A two-way analysis of variance (ANOVA) with Tukey's multiple comparison test was run for all OARSI histological scoring. Synovitis scores were analyzed using a one-way ANOVA with Tukey's multiple comparison test, or the Kruskal–Wallis with Dunn's multiple comparison test, depending on normality. Weight was compared using a two-way ANOVA with repeated measures, and Tukey's multiple comparison test. $p < 0.05$ was considered statistically significant.

3. Results

3.1. No Differences in Weight Gain between Surgical Groups or Genotypes

In order to study PTOA in the rat model, OA was surgically induced at 9.5 weeks of age via ACLT-DMM surgery. Age-matched rats that did not have any kind of surgery were used as the controls, termed the Naive group. In order to assess whether surgery affected weight of $Il15^{+/+}$ or $Il15^{-/-}$ rats, all animals were weighed daily for the first 4 days post-operation (or timepoint start in the case of the Naive group), then weekly until the end of the 8 weeks. There was no significant weight difference between any groups at any timepoints (Figure 2). The $Il15^{+/+}$ PTOA rats were the only group to lose weight during the first 4 days post-op, although the change in weight in $Il15^{+/+}$ PTOA rats was not significantly different compared to the remaining groups. Additionally, $Il15^{-/-}$ rats, in both the PTOA and Naive groups, trend towards weighing less than the $Il15^{+/+}$, although this was not statistically significant ($Il15^{+/+}$ and $Il15^{-/-}$ PTOA mean difference = 26.00, 95% CI [-14.59, 66.59] and Naive mean difference = 29.78, 95% CI [-32.42, 91.98]). The general health of all animals was deemed to be good, with no adverse events observed following surgery or otherwise.

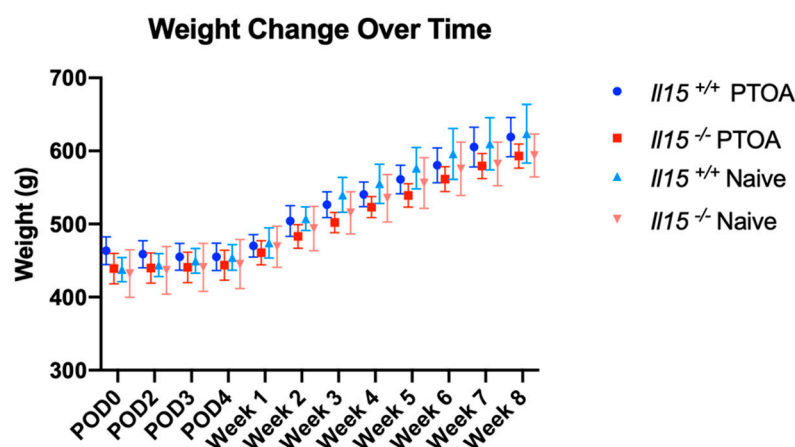

Figure 2. All groups gained weight similarly over the 8 weeks. Weight, in grams (g), was measured daily for the first 4 days post-operation, and then weekly for 8 weeks. A two-way ANOVA with repeated measures and Tukey's multiple comparison was run post-hoc. There was no significant difference between the groups at any timepoint, with all groups steadily gaining weight throughout the experiment. (N = 15 rats/PTOA group, and N = 9 rats/Naive group, $p > 0.05$, data represented are mean with 95% CI).

3.2. Cartilage Damage after Surgery Is Not Affected by Genotype

Following tissue collection, OARSI histological analysis was carried out by two scorers, using a semi-quantitative scoring system with a scale from 0 (no damage) to 5 (severe damage) to quantify articular cartilage damage across four quadrants. Further, the cartilage in each quadrant was assessed in three equal zones, with scores summed in order to represent the total cartilage damage (maximum total of 15). Reliability testing of cartilage histopathology scores revealed a weighted kappa score was 0.71, 95% CI [0.45, 0.51], demonstrating substantial rater agreement, according to the Landis and Koch (1977) guidelines [31]. The PTOA groups had evidence of cartilage damage (Figure 3), but the Naive groups did not (Figure 4). As expected, all PTOA groups had significantly higher OARSI scores compared to the Naive groups, which was more pronounced in the medial femoral and tibial cartilage, with the highest scores in the MTP (Figure 5). However, damage across the articular cartilage was not significantly different between $Il15^{+/+}$ PTOA and $Il15^{-/-}$ PTOA rats. The Naive group did not show consistent evidence of articular cartilage damage, which was consistent between genotypes. Zonal analysis revealed that Zone 2 (middle part of the plateau/condyle) had significantly higher scores for the PTOA group, although this was also non-significant when comparing $Il15^{+/+}$ to $Il15^{-/-}$ animals. Overall, while

surgery induced clear structural changes in articular cartilage, damage does not appear to be significantly different between *Il15^{+/+}* PTOA and *Il15^{-/-}* PTOA rats.

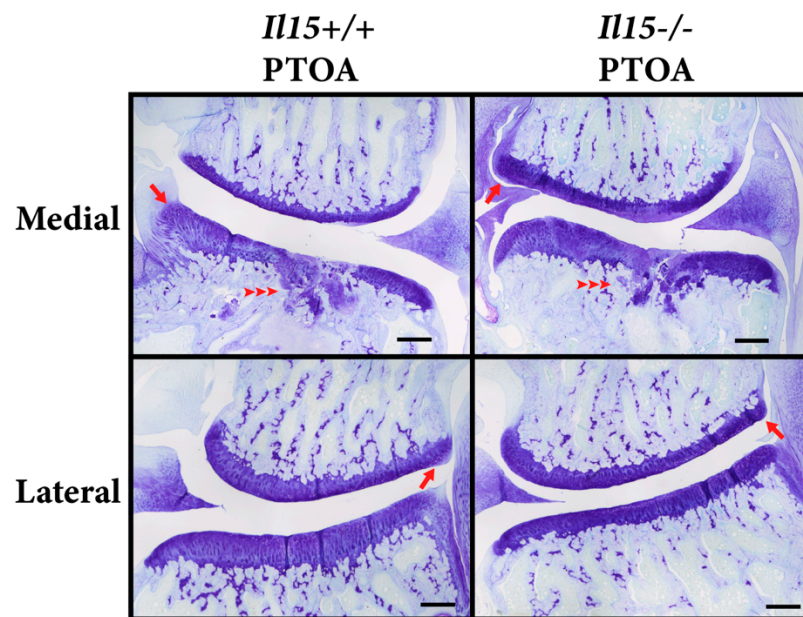

Figure 3. Representative histological images demonstrate greatest damage in the medial compartment of the PTOA group. Representative images of toluidine blue-stained paraffin sections of rat knees, demonstrating that the PTOA group had the greatest damage in the medial aspect as seen by osteophytes (red arrow), cartilage loss, and subchondral bone damage (red arrow heads). This damage was not significantly different between the *Il15^{+/+}* PTOA and *Il15^{-/-}* PTOA rats. Images taken at 4× magnification, scale bars represent 200 μm (N = 15 rats/PTOA group).

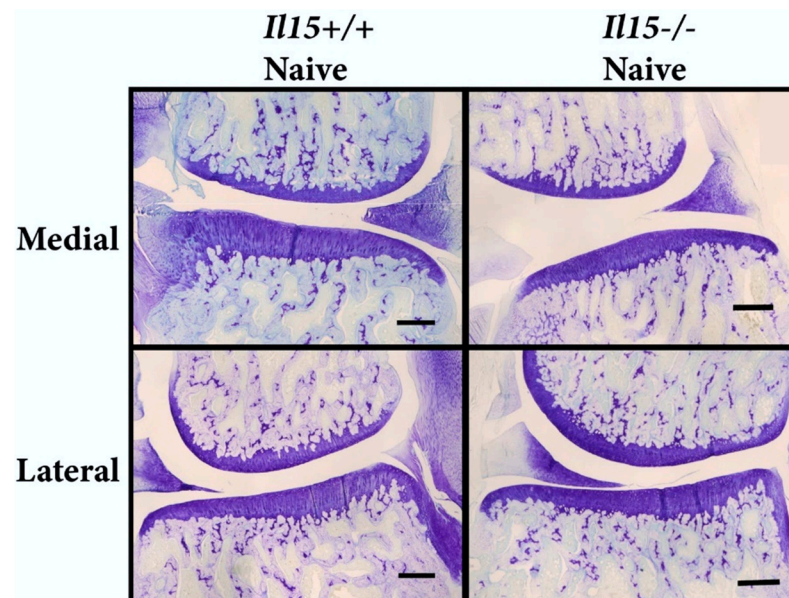

Figure 4. Representative histological images demonstrate healthy joint tissues in Naive rats. Representative images of toluidine blue-stained paraffin sections of rat knees, demonstrating that the Naive group had no significant differences between genotypes and appeared healthy. Semi-quantitative scoring demonstrates no significant damage to the articular cartilage, subchondral bone, and osteophyte formation. Images were taken at 4× magnification, scale bars represent 200 μm (N = 9 rats/Naive group).

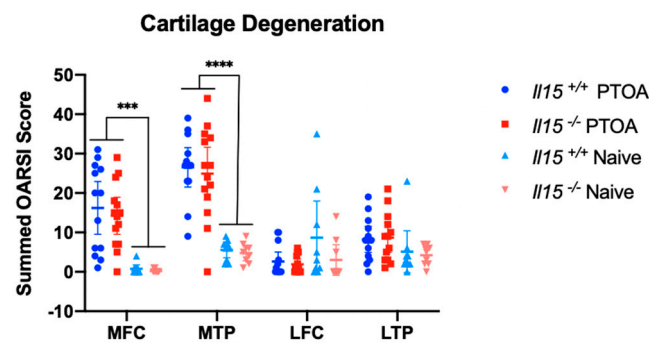

Figure 5. Cartilage damage is not significantly different between *Il15*^{+/+} PTOA and *Il15*^{-/-} PTOA rats. Animals either underwent ACLT-DMM surgery to induce PTOA or served as control with no surgery (Naive). Semi-quantitative scoring (scale 0–5) of toluidine blue-stained paraffin sections was used to determine the extent of cartilage damage in the joint via 4 compartments; medial femoral condyle (MFC), medial tibial plateau (MTP), lateral femoral condyle (LFC), and lateral tibial plateau (LTP). Two-way ANOVA with Tukey’s multiple comparison test was used for statistical analysis; data represents mean with 95% CI. There was no significant difference in the summed scores between the *Il15*^{+/+} PTOA and *Il15*^{-/-} PTOA groups. The PTOA groups scored significantly higher than the Naive groups in the medial compartment. (***) $p < 0.001$, (****) $p < 0.0001$, $N = 15$ rats/PTOA group and 9 rats/Naive group).

3.3. Subchondral Bone Damage and Osteophytes Is Similar between Genotypes after Surgery

Subchondral bone damage was assessed similarly to the articular cartilage damage, with a semi-quantitative score from 0–5. There was almost perfect inter-rater agreement in this parameter, with a weighted kappa of 0.86, 95% CI [0.60, 0.69], using the guidelines by Landis and Koch [31]. Only the medial tibial plateau demonstrated significantly higher scores in the PTOA groups compared to the Naive groups (Figure 6). The OARSI scores between the *Il15*^{+/+} PTOA and *Il15*^{-/-} PTOA rats were not significantly different in any of quadrants. The Naive group did not have consistent evidence of subchondral bone damage, which was consistent between genetic variants (Figure 6). Osteophytes were analyzed by recording the presence or absence by both raters, and subsequently measured by one rater. The presence of osteophytes was analyzed first, revealing a significant relationship between groups and osteophyte presence in the medial compartment (Figure 7A). Further analysis found this to be a strong association in both the medial femur and tibia, with the PTOA groups more likely to present with osteophytes (Cramer’s $V = 0.64$ and 0.60 , respectively). In the lateral compartment, the same relationship was present in only the femoral condyle, with a moderate association (Cramer’s $V = 0.43$). Examination of the osteophyte size reveals no significant difference between the *Il15*^{+/+} PTOA and *Il15*^{-/-} PTOA rats in the OARSI scores. Similarly, there is no significant difference within the Naive group (Figure 7B). Overall, there was no significant difference in the severity of subchondral bone damage or osteophytes between the *Il15*^{+/+} PTOA and *Il15*^{-/-} PTOA rats. Generally, OARSI scoring revealed greater OA damage in the medial compartment of the PTOA group (Figure 3), with healthy tissue in the Naive group (Figure 4).

3.4. Synovitis Is Not Affected by IL15 Genotype

Synovitis was similarly assessed using a semi-quantitative six-parameter scoring system. A score from 0 (none) to 3 (severe) was given across six compartments (medial and lateral parapatellar, superior, and inferior compartments) for six parameters: (1) synovial lining thickness, (2) sub-synovial infiltration, (3) surface fibrin deposition, (4) vascularization, (5) fibrosis, and (6) perivascular edema. Inter-rater reliability testing reveals substantial to almost perfect agreement, with a weighted kappa ranging from 0.67 to 0.85 across the six parameters [31]. As expected, signs of severe synovitis including vascularization, fibrosis, and vascular edema were similar between PTOA and Naive groups at this early stage of PTOA development. In keeping with early stage PTOA development,

only the sub-synovial infiltrate and surface fibrin scores were increased in PTOA animals. However, there was no clear difference between genetic strains (Figure 8). There was no significant statistical difference between the *Il15*^{+/+} and *Il15*^{-/-} PTOA rats across all six parameters (Figure 9). Overall, synovitis did not clearly differ between the *Il15*^{+/+} PTOA and *Il15*^{-/-} PTOA rats 8 weeks after PTOA induction.

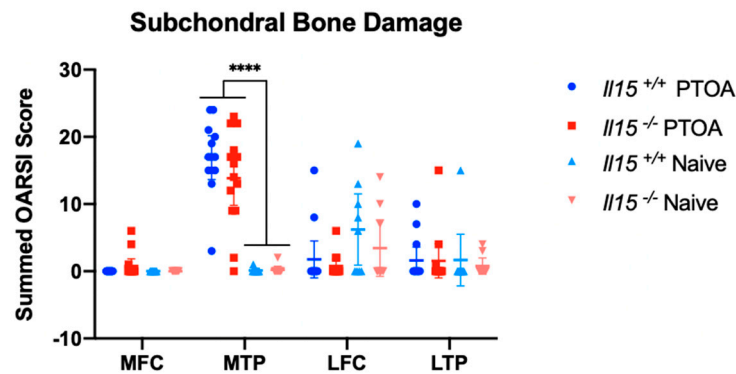

Figure 6. Subchondral bone damage is not significantly different between *Il15*^{+/+} PTOA and *Il15*^{-/-} PTOA rats. Rats either underwent ACLT-DMM surgery to induce PTOA or served as a control with no surgery (Naive). Semi-quantitative scoring (scale 0–5) was used to determine the extent of subchondral bone damage in the joint via 4 compartments: medial femoral condyle (MFC), medial tibial plateau (MTP), lateral femoral condyle (LFC), and lateral tibial plateau (LTP). Two-way ANOVA with Tukey’s multiple comparison test was used for statistical analysis; data represents mean with 95% CI. There was no significant difference in summed scores between the *Il15*^{+/+} PTOA and *Il15*^{-/-} PTOA groups. The PTOA groups scored significantly higher than the Naive groups only in the MTP. (**** $p < 0.0001$, $N = 15$ rats/PTOA group and 9 rats/Naive).

A Medial Osteophyte Chi Squared Crosstabulation

Group		MFC		MTP		Total
		No	Yes	No	Yes	
<i>Il15</i> ^{-/-} PTOA	Count	5	9	3	11	28
	Expected Count	8.7	5.3	4.4	9.6	28.0
<i>Il15</i> ^{-/-} Naive	Count	9	0	4	5	18
	Expected Count	5.6	3.4	2.8	6.2	18.0
<i>Il15</i> ^{+/+} PTOA	Count	5	8	0	13	26
	Expected Count	8.1	4.9	4.0	9.0	26.0
<i>Il15</i> ^{+/+} Naive	Count	9	0	7	2	18
	Expected Count	5.6	3.4	2.8	6.2	18.0
Total	Count	28	17	14	31	90
	Expected Count	28.0	17.0	14.0	31.0	90.0

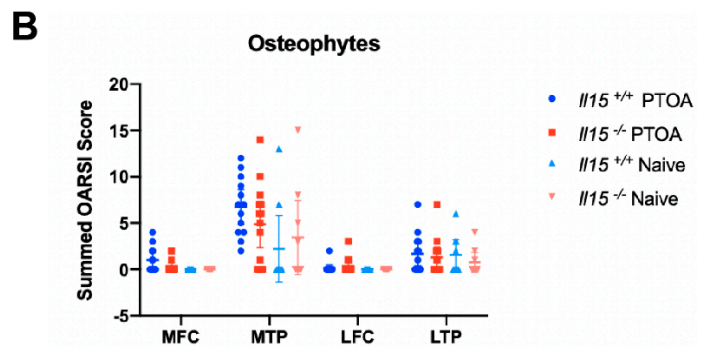

Figure 7. Osteophyte size is not significantly different between *Il15*^{+/+} PTOA and *Il15*^{-/-} PTOA rats. Animals either underwent ACLT-DMM surgery to induce PTOA or served as control with no surgery (Naive). Osteophytes were analyzed for absence/presence and size in the 4 compartments: medial femoral condyle (MFC), medial tibial plateau (MTP), lateral femoral condyle (LFC), and lateral tibial plateau (LTP). (A) Presence of osteophytes was determined and agreed upon by two scorers. Chi-squared analysis with Cramer’s V established that the PTOA groups were strongly associated with osteophyte presence in the medial compartment, and moderately associated in the LFC, with no significance in the LTP. (MFC = χ^2 (3, $N = 45$) = 18.24, $p < 0.0001$, Cramer’s V = 0.64, MTP = χ^2 (3, $N = 45$) = 16.38, $p < 0.005$, Cramer’s V = 0.60, LFC = χ^2 (6, $N = 45$) = 16.90, $p < 0.05$, Cramer’s V = 0.43, LTP = χ^2 (3, $N = 45$) = 7.05, $p > 0.05$). (B) Two-way ANOVA with Tukey’s multiple comparison test was run, and data represents mean with 95% CI. There was no significant difference in the summed scores between the *Il15*^{+/+} PTOA and *Il15*^{-/-} PTOA groups ($p > 0.05$, $N = 15$ rats/PTOA group and 9 rats/Naive group).

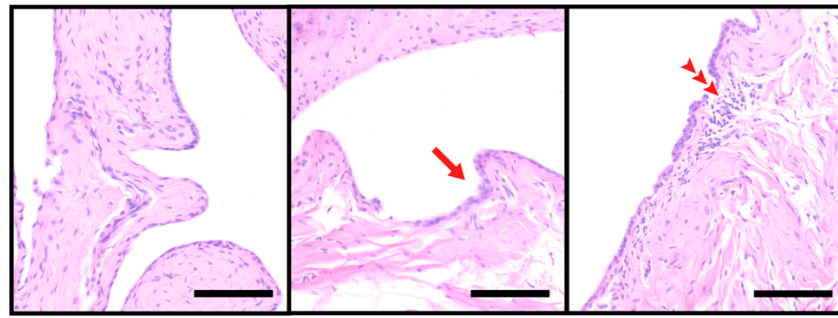

Figure 8. Representative images of synovitis in the PTOA group. Histological images of the synovitis, as demonstrated by surface fibrin and sub-synovial infiltration, found in the PTOA animals. Healthy synovium (first box) is presented as a comparison and represents Naive tissue. Surface fibrin (red arrow) and sub-synovial infiltration (red arrowheads) were found significantly more in the PTOA group compared to the Naive, but was not different between genetic variants. Images take at 20× magnification, scale bars represent 100 μm (N = 15 rats/PTOA group and N = 9 rats/Naive group).

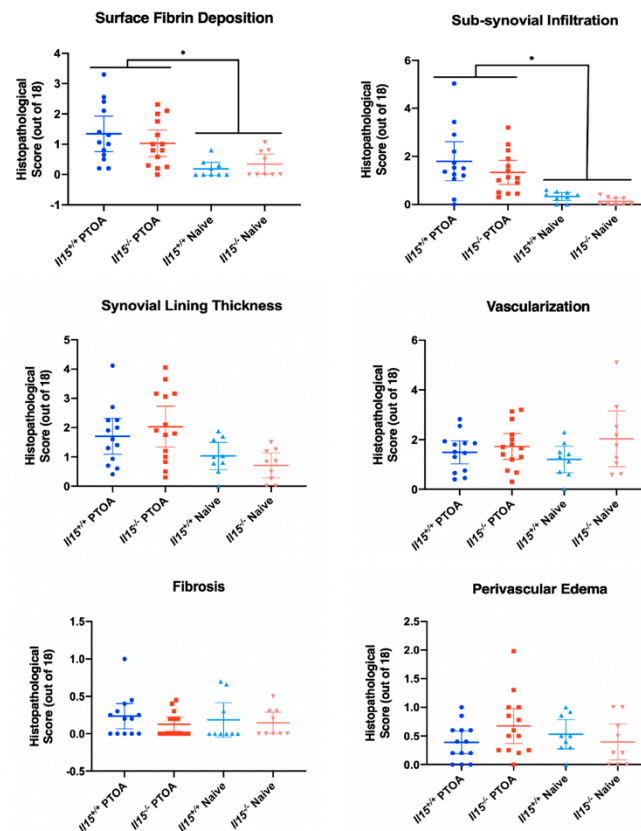

Figure 9. Synovitis is not significantly different between $II15^{+/+}$ PTOA and $II15^{-/-}$ PTOA rats. Rats either underwent ACLT-DMM surgery to induce PTOA or served as control with no surgery (Naive). Semi-quantitative scoring was used to assess synovitis across 6 parameters, ranging from 0 (none) to 3 (severe), measured in 6 zones (medial and lateral parapatellar, superior, and inferior compartments). A one-way ANOVA with Tukey's multiple comparison test or the Kruskal-Wallis with Dunn's multiple comparison test was run, depending on normality. Data represents mean with 95% CI. Analysis reveals that the PTOA group had scored significantly higher for sub-synovial infiltration and surface fibrin, although there was no significant difference between genetic strains. The remaining 4 parameters were non-significant across all groups (* $p < 0.05$, N = 15 rats/PTOA group and 9 rats/Naive group).

4. Discussion

Cytokine activity is a well-defined research area in OA, offering many potential therapeutic targets to be explored. Interleukin-15 (IL-15), a pro-inflammatory cytokine, with important roles in innate immunity, has increased levels in OA tissue and can potentially increase catabolic activity within the joint. Our study utilized a Holtzman Sprague-Dawley male global *Il15*^{-/-} model to study the contribution of IL-15 in PTOA progression. Our work demonstrated that *Il15*^{-/-} rats present with normal joint morphology in the absence of surgery and display similar structural features of PTOA to their *Il15*^{+/+} counterparts. Through the analysis of cartilage damage, subchondral bone damage, osteophyte formation, and synovitis we did not see any significant differences between genotypes, suggesting that IL-15 does not play a vital role in PTOA progression in this rat model, at least at the stage investigated. These data do not support our initial hypothesis.

Weight was recorded as a measure of general health, especially for the PTOA group following surgery. There was no significant difference in weight at any timepoint between all groups, similar to the findings from Renaud et al. (2017) who compared weight of *Il15*^{+/+} and *Il15*^{-/-} female rats [26]. Even though the *Il15*^{+/+} PTOA rats lost weight during the first 4 days post-op, this loss was not statistically significant, and they continued to gain weight in the weeks following. Interestingly, the *Il15*^{-/-} rats, in both the PTOA and Naive groups, consistently weighed less than their *Il15*^{+/+} counterparts, although not enough to reach statistical significance. *Il15*^{-/-} mice have varied in their reported weight differences in the literature; for example, Kennedy et al. (2000) reported that *Il15*^{-/-} mice were not significantly different in body weight compared to *Il15*^{+/+} mice, but another study reported that female *Il15*^{-/-} mice weighed less [32,33]. Similarly, studies using *Il15Rα*^{-/-} mice have conflicting reports of weight, either reporting similar weights or a decrease in weight in mutants compared to controls [34,35]. Interestingly, *Il15*^{-/-} mice on a high fat diet are resistant to diet-induced weight gain due to increased thermogenic capacity in brown and beige fat cells [36]. Our male *Il15*^{-/-} rats trend towards weighing less, perhaps due to a similar increased thermogenic capacity, although not enough to reach statistical significance at the timepoints used in our study.

In order to assess PTOA progression, ACLT-DMM surgery was utilized in both *Il15*^{-/-} and *Il15*^{+/+} rats. Early stage PTOA was successfully induced 8 weeks following surgery, as determined by statistically higher scores for cartilage damage, subchondral bone damage, and osteophyte presence compared to the Naive group. As expected, the damage was generally contained to the more weight bearing medial compartment. There is also evidence of synovitis developing in the PTOA group, as they scored significantly higher for sub-synovial infiltration and surface fibrin deposition, compared to the Naive group. Overall, ACLT-DMM surgery successfully induced early PTOA.

Inconsistent with our hypothesis, there was no significant difference between the *Il15*^{-/-} and *Il15*^{+/+} PTOA rats, indicating that IL-15 may not play a vital role in rat PTOA pathophysiology. This finding is also inconsistent with previous studies that found a relationship between IL-15 activity and OA, which may be due to a few factors. Firstly, it is possible that the rodent model is not ideal for translating studies in IL-15, as current literature on IL-15 and OA has exclusively been reported from human studies [21–25]. Additionally, our study examined only the 8-week timepoint, but the activity of IL-15 may be more robust at an earlier or end stage of disease. Another pitfall could be due to differing OA phenotypes. The current literature examining IL-15 and OA has excluded patients with a history of traumatic joint injury [21–25], thus excluding PTOA, which could be another reason for the lack of significance between groups in our study. IL-15 may play a more vital role in other OA phenotypes, such as primary OA, where risk factors such as aging and metabolic syndrome may have effects on OA pathophysiology that involve IL-15, but were not examined in this study. Research utilizing *Il15*^{-/-} mice on a high fat diet revealed an important role for IL-15 in metabolic syndrome, as it seems to promote chronic inflammation in adipose tissue [36]. Perhaps the inflammatory role of IL-15 is more substantial in metabolic OA than in PTOA. Finally, the redundant and pleiotropic

nature of cytokines could explain why the absence of IL-15 did not cause a change in PTOA progression. This is partly due to the ability of cytokines to signal through multiple receptor complexes and shared receptors; for example, IL-15 has a shared β receptor with IL-2 and a common γ receptor shared by five interleukins [15]. IL-15 additionally activates similar signaling cascades to other cytokines, namely IL-2 [16]. Therefore, redundancy with other cytokines presented a challenge to our study. Additionally, the activity of IL-15 on catabolic factors, like MMPs, may be more indirect, as suggested by recent work by Warner and colleagues (2020). Chondrocytes treated with IL-15 in vitro demonstrate a delayed release of MMP-1 and -3, compared to $\text{TNF}\alpha$, which may point to an indirect effect of IL-15 on these MMPs [23]. Therefore, the action of IL-15 to increase catabolic activity in the joint may be taken over by another cytokine when IL-15 is absent, especially if this activity is indirect.

IL-15 is critical for NK cell maturation and functional activity [16]. *Il15*^{-/-} rats are therefore deficient in NK cells, which was successfully demonstrated by work from Renaud and colleagues (2017) [26]. Interestingly, NK cells have been demonstrated to be a main infiltrating lymphocyte in the synovial tissue of OA patients with a functionally distinct phenotype from peripheral blood NK cells. Further, OA synovial fluid contains both NK-cell chemoattractants and NK-cell activating cytokines [37]. Recent work has characterized the CD56⁺/CD16⁻ NK cells as the main NK phenotype found in OA synovial fluid, expressing higher levels of granzyme A and correlating to higher pro-inflammatory cytokine levels [38]. Our work did not demonstrate a significant difference in the sub-synovial infiltration of *Il15*^{-/-} rats even though there was a NK-cell deficiency. This may be due to previously discussed factors, such as species difference and timepoint, as the above mentioned studies examined human synovial tissue at the disease end stage. Regardless, a further examination of NK-cell activity in our rat PTOA model would be of great benefit.

It is important to consider the limitations involved in this work. Many of these limitations were due to the laboratory shutdown during the COVID-19 pandemic, which intervened with completion of additional in vivo experiments. Our work also lacked immunohistochemistry (IHC) or other molecular data, we attempted to demonstrate IL-15 presence in the joint through IHC. Since IL-15 is mandatory for NK cell maturation we targeted perforin, a pore-forming protein found in NK cells, as a surrogate marker for IL-15 activity [15,16]. Unfortunately, we were not able to obtain convincing data using this approach. Future work would benefit from an optimized method of IL-15 detection in the joint through immunohistochemistry in order to assess the expression of IL-15 in the rodent joint. As previously discussed, exploring multiple timepoints and perhaps a metabolic or aging OA model could be beneficial to exploring the role of IL-15 in OA. Pain and behavioral responses could not be fully assessed in our model due to restrictions, and so future studies should therefore include an examination of pain in this model. In addition, we were only able to study male rats, so inclusion of female rats in future studies would be beneficial.

Further, the use of a solely in vivo model limits the scope of our work in understanding the mechanisms of IL-15 in a more complex manner. An in vitro model studying primary rat or human synoviocytes that are treated with IL-15 would be of interest, investigating the effects and mechanism of IL-15 in the synovium. Finally, our ACLT-DMM model is invasive and does not perfectly mimic the injuries associated with PTOA in patients. Future work could utilize a non-invasive model, where the ACL is ruptured via tibial compression in order to induce PTOA [38,39].

Overall, while our work did not demonstrate a significant difference in IL-15 and PTOA, there are still many avenues to explore with IL-15 to elucidate its potential role in OA pathogenesis.

Author Contributions: Conceptualization, E.H. and F.B.; methodology, E.H., S.J.R., C.T.A. and F.B.; software, N/A.; validation, E.H. and F.B.; formal analysis, E.H., F.B. and C.T.A.; investigation, E.H., G.B. and H.D.; resources, E.H., G.B. and S.J.R.; data curation, E.H.; writing—original draft preparation, E.H.; writing—review and editing, G.B., H.D., S.J.R., C.T.A. and F.B.; visualization, E.H.; supervision, S.J.R., C.T.A. and F.B.; project administration, F.B.; funding acquisition, F.B. All authors have read and agreed to the published version of the manuscript.

Funding: This research received no external funding.

Institutional Review Board Statement: The study was conducted according to the guidelines of the Declaration of Helsinki, and approved by the Animal Use Subcommittee of Western University (2019-029).

Informed Consent Statement: Not applicable.

Data Availability Statement: Data is contained within this article.

Acknowledgments: The authors would like to thank all members of the Beier lab for ongoing support. F.B. is the Canada Research Chair in Musculoskeletal Research. Work in the Beier laboratory is supported by operating grants from the Canadian Institute of Health Research (Grant #332438).

Conflicts of Interest: The authors declare no conflict of interest.

References

1. Safiri, S.; Kolahi, A.-A.; Smith, E.; Hill, C.; Bettampadi, D.; Mansournia, M.A.; Hoy, D.; Ashrafi-Asgarabad, A.; Sepidarkish, M.; Almasi-Hashiani, A.; et al. Global, regional and national burden of osteoarthritis 1990–2017: A systematic analysis of the Global Burden of Disease Study 2017. *Ann. Rheum. Dis.* **2020**, *79*, 819–828. [CrossRef]
2. Osteoarthritis Cartilage. Standardization of Osteoarthritis Definitions. Available online: <https://oarsi.org/research/standardization-osteoarthritis-definitions> (accessed on 12 March 2021).
3. Thomas, A.C.; Hubbard-Turner, T.; Wikstrom, E.A.; Palmieri-Smith, R.M. Epidemiology of posttraumatic osteoarthritis. *J. Athl. Train.* **2017**, *52*, 491–496. [CrossRef]
4. Brown, T.D.; Johnston, R.C.; Saltzman, C.L.; Marsh, J.L.; Buckwalter, J.A. Posttraumatic osteoarthritis: A first estimate of incidence, prevalence, and burden of disease. *J. Orthop. Trauma* **2006**, *20*, 739–744. [CrossRef] [PubMed]
5. Lieberthal, J.; Sambamurthy, N.; Scanzello, C. Inflammation in joint injury and post-traumatic osteoarthritis. *Osteoarthr. Cartil.* **2015**, *23*, 1825–1834. [CrossRef] [PubMed]
6. Firestein, G.S. Evolving concepts of rheumatoid arthritis. *Nature* **2003**, *423*, 356–361. [CrossRef] [PubMed]
7. Robinson, W.H.; Lepus, C.M.; Wang, Q.; Raghu, H.; Mao, R.; Lindstrom, T.M.; Sokolove, J. Low-grade inflammation as a key mediator of the pathogenesis of osteoarthritis. *Nat. Rev. Rheumatol.* **2016**, *12*, 580–592. [CrossRef] [PubMed]
8. Kapoor, M.; Martel-Pelletier, J.; Lajeunesse, D.; Pelletier, J.-P.; Fahmi, H. Role of proinflammatory cytokines in the pathophysiology of osteoarthritis. *Nat. Rev. Rheumatol.* **2010**, *7*, 33–42. [CrossRef] [PubMed]
9. Smith, M.D. The normal synovium. *Open Rheumatol. J.* **2011**, *5*, 100–106. [CrossRef]
10. Martel-Pelletier, J.; Lajeunesse, D.; Pelletier, J.P. *Arthritis and Allied Conditions: A Textbook of Rheumatology*, 15th ed.; Lippincott Williams & Wilkins: Baltimore, MD, USA, 2005; ISBN 978-07-8174-671-7.
11. Wojdasiewicz, P.; Poniatowski, Ł.; Szukiewicz, D. The role of inflammatory and anti-inflammatory cytokines in the pathogenesis of osteoarthritis. *Mediat. Inflamm.* **2014**, *2014*, 1–19. [CrossRef]
12. Mehana, E.-S.E.; Khafaga, A.F.; El-Blehi, S.S. The role of matrix metalloproteinases in osteoarthritis pathogenesis: An updated review. *Life Sci.* **2019**, *234*, 116786. [CrossRef]
13. Ozaki, K.; Leonard, W.J. Cytokine and cytokine receptor pleiotropy and redundancy. *J. Biol. Chem.* **2002**, *277*, 29355–29358. [CrossRef]
14. Bhattacharjee, P.; Chandrasekharan, U. The joint synovium: A critical determinant of articular cartilage fate in inflammatory joint diseases. *Semin. Cell Dev. Biol.* **2017**, *62*, 86–93. [CrossRef] [PubMed]
15. Fehniger, T.; Caligiuri, M.A. Interleukin 15: Biology and relevance to human disease. *Blood* **2001**, *97*, 14–32. [CrossRef]
16. Patidar, M.; Yadav, N.; Dalai, S.K. Interleukin 15: A key cytokine for immunotherapy. *Cytokine Growth Factor Rev.* **2016**, *31*, 49–59. [CrossRef]
17. Loro, E.; Ramaswamy, G.; Chandra, A.; Tseng, W.-J.; Mishra, M.K.; Shore, E.M.; Khurana, T.S. IL15RA is required for osteoblast function and bone mineralization. *Bone* **2017**, *103*, 20–30. [CrossRef] [PubMed]
18. Djaafar, S.; Pierroz, D.D.; Chicheportiche, R.; Zheng, X.X.; Ferrari, S.L.; Ferrari-Lacraz, S. Inhibition of T cell-dependent and RANKL-dependent osteoclastogenic processes associated with high levels of bone mass in interleukin-15 receptor-deficient mice. *Arthritis Rheum.* **2010**, *62*, 3300–3310. [CrossRef]
19. Pistilli, E.E.; Devaney, J.M.; Gordish-Dressman, H.; Bradbury, M.K.; Seip, R.L.; Thompson, P.D.; Angelopoulos, T.J.; Clarkson, P.M.; Moyna, N.M.; Pescatello, L.S.; et al. Interleukin-15 and interleukin-15R α SNPs and associations with muscle, bone, and predictors of the metabolic syndrome. *Cytokine* **2008**, *43*, 45–53. [CrossRef] [PubMed]

20. Yang, X.-K.; Xu, W.-D.; Leng, R.-X.; Liang, Y.; Liu, Y.-Y.; Fang, X.-Y.; Feng, C.-C.; Li, R.; Cen, H.; Pan, H.-F.; et al. Therapeutic potential of IL-15 in rheumatoid arthritis. *Hum. Immunol.* **2015**, *76*, 812–818. [[CrossRef](#)]
21. Tao, Y.; Qiu, X.; Xu, C.; Sun, B.; Shi, C. Expression and correlation of matrix metalloproteinase-7 and interleukin-15 in human osteoarthritis. *Int. J. Clin. Exp. Pathol.* **2015**, *8*, 9112–9118. [[PubMed](#)]
22. Scanzello, C.; Umoh, E.; Pessler, F.; Diaz-Torne, C.; Miles, T.; DiCarlo, E.; Potter, H.; Mandl, L.; Marx, R.; Rodeo, S.; et al. Local cytokine profiles in knee osteoarthritis: Elevated synovial fluid interleukin-15 differentiates early from end-stage disease. *Osteoarthr. Cartil.* **2009**, *17*, 1040–1048. [[CrossRef](#)]
23. Warner, S.C.; Nair, A.; Marpadga, R.; Chubinskaya, S.; Doherty, M.; Valdes, A.M.; Scanzello, C.R. IL-15 and IL15RA in osteoarthritis: Association with symptoms and protease production, but not structural severity. *Front. Immunol.* **2020**, *11*, 1385. [[CrossRef](#)] [[PubMed](#)]
24. Sun, J.-M.; Sun, L.-Z.; Liu, J.; Su, B.-H.; Shi, L. Serum interleukin-15 levels are associated with severity of pain in patients with knee osteoarthritis. *Dis. Markers* **2013**, *35*, 203–206. [[CrossRef](#)]
25. Koh, S.; Chan, C.; Teo, S.; Singh, S.; Merican, A.; Ng, W.; Abbas, A.; Kamarul, T. Elevated plasma and synovial fluid interleukin-8 and interleukin-18 may be associated with the pathogenesis of knee osteoarthritis. *Knee* **2020**, *27*, 26–35. [[CrossRef](#)] [[PubMed](#)]
26. Renaud, S.J.; Scott, R.; Chakraborty, D.; Rumi, M.A.K.; Soares, M.J. Natural killer-cell deficiency alters placental development in rats†. *Biol. Reprod.* **2016**, *96*, 145–158. [[CrossRef](#)]
27. Appleton, C.T.G.; McErlain, D.D.; Pitelka, V.; Schwartz, N.; Bernier, S.M.; Henry, J.L.; Holdsworth, D.W.; Beier, F. Forced mobilization accelerates pathogenesis: Characterization of a preclinical surgical model of osteoarthritis. *Arthritis Res.* **2007**, *9*, R13. [[CrossRef](#)] [[PubMed](#)]
28. Gerwin, N.; Bendele, A.; Glasson, S.; Carlson, C. The OARSI histopathology initiative—Recommendations for histological assessments of osteoarthritis in the rat. *Osteoarthr. Cartil.* **2010**, *18*, S24–S34. [[CrossRef](#)] [[PubMed](#)]
29. Appleton, C.T.G.; Usmani, S.E.; Pest, M.A.; Pitelka, V.; Mort, J.S.; Beier, F. Reduction in disease progression by inhibition of transforming growth factor α -CCL2 signaling in experimental posttraumatic osteoarthritis. *Arthritis Rheumatol.* **2015**, *67*, 2691–2701. [[CrossRef](#)] [[PubMed](#)]
30. Minten, M.J.M.; Blom, A.; Snijders, G.F.; Kloppenburg, M.; van den Hoogen, F.H.J.; den Broeder, A.A. Exploring longitudinal associations of histologically assessed inflammation with symptoms and radiographic damage in knee osteoarthritis: Combined results of three prospective cohort studies. *Osteoarthr. Cartil.* **2019**, *27*, 71–79. [[CrossRef](#)] [[PubMed](#)]
31. Landis, J.R.; Koch, G.G. The measurement of observer agreement for categorical data. *Biometrics* **1977**, *33*, 159–174. [[CrossRef](#)]
32. Kennedy, M.K.; Glaccum, M.; Brown, S.N.; Butz, E.A.; Viney, J.L.; Embers, M.; Matsuki, N.; Charrier, K.; Sedger, L.; Willis, C.R.; et al. Reversible defects in natural killer and memory Cd8 T cell lineages in interleukin 15-deficient mice. *J. Exp. Med.* **2000**, *191*, 771–780. [[CrossRef](#)]
33. Manohar, M.; Kandikattu, H.K.; Verma, A.K.; Mishra, A. IL-15 regulates fibrosis and inflammation in a mouse model of chronic pancreatitis. *Am. J. Physiol. Gastrointest Liver Physiol.* **2018**, *315*, G954–G965. [[CrossRef](#)]
34. He, Y.; Wu, X.; Khan, R.S.; Kastin, A.J.; Cornelissen-Guillaume, G.G.; Hsueh, H.; Robert, B.; Halberg, F.; Pan, W. IL-15 Receptor deletion results in circadian changes of locomotor and metabolic activity. *J. Mol. Neurosci.* **2010**, *41*, 315–321. [[CrossRef](#)] [[PubMed](#)]
35. Pistilli, E.E.; Bogdanovich, S.; Garton, F.; Yang, N.; Gulbin, J.P.; Conner, J.D.; Anderson, B.G.; Quinn, L.S.; North, K.; Ahima, R.S.; et al. Loss of IL-15 receptor α alters the endurance, fatigability, and metabolic characteristics of mouse fast skeletal muscles. *J. Clin. Investig.* **2011**, *121*, 3120–3132. [[CrossRef](#)]
36. Lacraz, G.; Rakotoarivelo, V.; Labbé, S.M.; Vernier, M.; Noll, C.; Mayhue, M. Deficiency of interleukin-15 confers resistance to obesity by diminishing inflammation and enhancing the thermogenic function of adipose tissues. *PLoS ONE* **2016**, *11*, e0162995.
37. Huss, R.S.; Huddleston, J.L.; Goodman, S.B.; Butcher, E.C.; Zabel, B.A. Synovial tissue-infiltrating natural killer cells in osteoarthritis and periprosthetic inflammation. *Arthritis Rheum* **2010**, *62*, 3799–3805. [[CrossRef](#)] [[PubMed](#)]
38. Jaime, P.; García-Guerrero, N.; Estella, R.; Pardo, J.; García-Alvarez, F.; Martínez-Lostao, L. CD56⁺/CD16[−] natural killer cells expressing the inflammatory protease granzyme A are enriched in synovial fluid from patients with osteoarthritis. *Osteoarthr. Cartil.* **2017**, *25*, 1708–1718. [[CrossRef](#)]
39. Maerz, T.; Kurdziel, M.D.; Davidson, A.A.; Baker, K.C.; Anderson, K.; Matthew, H. Biomechanical characterization of a model of noninvasive, traumatic anterior cruciate ligament injury in the rat. *Ann. Biomed. Eng.* **2015**, *43*, 2467–2476. [[CrossRef](#)] [[PubMed](#)]