





# Universidade Nova de Lisboa Instituto de Higiene e Medicina Tropical

Reservoirs of zoonotic leishmaniosis: the role played by domestic cats

André Duarte Belchior Pereira

TESE PARA A OBTENÇÃO DO GRAU DE DOUTOR EM CIÊNCIAS BIOMÉDICAS, ESPECIALIDADE EM PARASITOLOGIA

SETEMBRO, 2021



# Universidade Nova de Lisboa Instituto de Higiene e Medicina Tropical

# Reservoirs of zoonotic leishmaniosis: the role played by domestic cats

Autor: André Duarte Belchior Pereira

Orientador: Inv.ª Doutora Carla Alexandra Soares Maia

**Coorientadores:** Prof. Doutor Ricardo Manuel Soares Parreira Professora Doutora Lenea Maria da Graça Campino

Tese apresentada para cumprimento dos requisitos necessários à obtenção do grau de Doutor em Ciências Biomédicas, especialidade em Parasitologia

Apoio financeiro de Fundação para a Ciência e a Tecnologia, através da bolsa de doutoramento SFRH/BD/116516/2016 e da unidade de investigação e desenvolvimento UID/Multi/04413/2019 (Global Health and Tropical Medicine)

### **Bibliographic elements**

# Published articles in peer-reviewed international scientific journals directly related to the research work presented in this thesis:

- <u>Pereira, A.</u> & Maia, C. (2021) *Leishmania* infection in cats and feline leishmaniosis: an updated review with a proposal of a diagnosis algorithm and prevention guidelines. *Current Research in Parasitology & Vector-Borne Diseases*. 1, 100035. https://doi.org/10.1016/j.crpvbd.2021.100035.
- <u>Pereira, A.</u>, Parreira, R., Cristóvão. J.M., Vitale, F., Bastien, P., Campino, L.& Maia, C. (2021) *Leishmania infantum* strains from cats are similar in biological properties to canine and human strains. *Veterinary Parasitology*. 298, 109531. <u>https://doi.org/10.1016/j.vetpar.2021.109531</u>.
- <u>Pereira, A.</u>, Parreira, R., Cristóvão, J.M., Castelli, G., Bruno, F., Vitale, F., Campino, L. & Maia, C. (2020) Phylogenetic insights on *Leishmania* detected in cats as revealed by nucleotide sequence analysis of multiple genetic markers. *Infection, Genetics and Evolution*. 77, 104069. <u>https://doi.org/10.1016/j.meegid.2019.104069</u>.
- <u>Pereira, A.</u>, Valente, J., Parreira, R., Critóvão, J.M., Azinheira, S., Campino, L. & Maia, C. (2019) An unusual case of feline leishmaniosis with involvement of the mammary glands. *Topics in Companion Animal Medicine*. 37, 100356. https://doi.org/10.1016/j.tcam.2019.100356.
- Pereira, A., Cristóvão, J.M., Vilhena, H., Martins, Â., Cachola, P., Henriques, J., Coimbra, M., Catarino, A., Lestinova, T., Spitzova, T., Volf, P., Campino, L. & Maia, C. (2019) Antibody response to *Phlebotomus perniciosus* saliva in cats naturally exposed to phlebotomine sand flies is positively associated with *Leishmania* infection, *Parasites and Vectors*. 12 (1), 128. <u>https://doi.org/10.1186/s13071-019-3376-0</u>.

# Published article in peer-reviewed international scientific journals partially related with the research work presented in this thesis:

<u>Pereira, A.</u>, Ayhan, N., Cristóvão, J.M., Vilhena, H., Martins, Â., Cachola, P., Henriques, J., Coimbra, M., Catarino, A., Lestinova, T., Spitzova, T., Volf, P., Campino, L., Charrel, R. & Maia, C. (2019) Antibody response to Toscana virus and Sandfly fever Sicilian virus in cats naturally exposed to phlebotomine sand fly bites in Portugal. *Microorganisms*. 7 (9), 339. https://doi.org/10.3390/microorganisms7090339.

# Communications in scientific meetings directly related with the research work presented in this thesis:

- <u>Pereira, A.</u> (2021) Diagnosis of *Leishmania infantum* in domestic cats (*Felis catus*). *Global Health & Tropical Medicine Sessions*. April 21, Online. Oral presentation.
- <u>Pereira, A.</u>, Cristóvão, J., Lestinova, T., Spitova, T., Parreira, R., Volf, P., Campino, L. & Maia, C. (2020) Avaliação da exposição de gatos domésticos a picadas de *Phlebotomus perniciosus* e sua associação com a infeção por *Leishmania*. *XI Jornadas Científicas do Instituto de Higiene e Medicina Tropical*. December 10, Lisbon, Portugal. Poster presentation.
- <u>Pereira, A.</u>, Parreira, R., Campino, L. & Maia, C. (2020) First evidence of *Leishmania* major infection in a cat in Western Europe. *Encontro de Ciência e Tecnologia em Portugal*. November 2-4, Lisbon, Portugal. Poster presentation.
- <u>Pereira, A.</u>, Parreira, R., Cristóvão, J.M., Castelli, G., Bruno, F., Vitale, F., Campino, L., Maia, C. (2020) What can genes tell us about Leishmania detected in cats? 2<sup>nd</sup> *International Caparica Congress on Leishmaniais*, October 26-28, Caparica, Portugal. Oral presentation.
- <u>Pereira, A.</u>, Parreira, R., Cristóvão, J.M., Castelli, G., Bruno, F., Vitale, F., Campino, L. & Maia C. (2019) Caracterização genética de *Leishmania* spp. em gatos domésticos. *X Jornadas Científicas do Instituto de Higiene e Medicina Tropical*. December 12, Lisbon, Portugal. Oral presentation.
- <u>Pereira, A.</u>, Parreira, R., Campino, L. & Maia, C. (2019) Feline antibody response to *Phlebotomus perniciosus* saliva and its association with *Leishmania* infection. *NOVA Science Day.* September 18, Lisbon, Portugal. Poster presentation.

- <u>Pereira, A.</u>, Ayhan, N., Cristóvão, J.M., Volf, P., Campino, L., Charrel, R. & Maia C. (2019) Antibody response to Toscana virus, sandfly fever Sicilian virus and *Phlebotomus perniciosus* saliva in cats naturally exposed to sand fly bites. 10<sup>th</sup> *International Symposium on Phlebotomine Sandflies*. July 15-19, Galápagos, Ecuador. Oral presentation.
- <u>Pereira, A.</u>, Parreira, R., Cristóvão, J., Castelli, G., Bruno, F., Vitale, F., Campino, L. & Maia, C. (2019) Assessment of genetic diversity of *Leishmania donovani* complex strains isolated from cats. *Encontro de Ciência e Tecnologia em Portugal*. July 8 to 10, Lisbon, Portugal. Poster presentation.
- <u>Pereira, A.</u>, Cristóvão, J.M., Vilhena, H., Martins, Â., Cachola, P., Henriques, J., Coimbra, M., Catarino, A., Lestinova, T., Spitzova, T., Volf, P., Campino, L. & Maia, C. (2019) Antibody response to *Phlebotomus perniciosus* saliva in cats naturally exposed to phlebotomine sand flies is positively associated with *Leishmania* infection. 14<sup>th</sup> Symposium of the Companion Vector-Borne Diseases (CVBD®) World Forum. March 25 to 28, Trieste, Italy. Oral presentation.
- <u>Pereira, A.</u>, Parreira, R., Critstóvão, J., Campino, L. & Maia, C. (2018) Infeção por Leishmania em gatos da Área Metropolitana de Lisboa. *IX Jornadas Científicas do* Instituto de Higiene e Medicina Tropical. December 12, Lisbon, Portugal. Poster presentation.
- <u>Pereira, A.</u>, Valente, J., Parreira, R., Girão, M., Cristóvão, J., Azinheira, S., Campino, L. & Maia C. (2018) A case of feline leishmaniosis with involvement of mammary glands. *1<sup>st</sup> International Caparica Congress on Leishmaniais*. October 29 to 31, Costa da Caparica, Portugal. Oral presentation.

To God To my dear grandfather Duarte To my cat Charles

#### Acknowledgements

The work presented in this doctoral thesis would not have been achieved without the collective effort of many people.

First, I would like to start by expressing my deep gratitude to my supervisor, Dr Carla Maia, for the privilege of her friendship, for believing in me from the start, and for being one of the most important "pillars" of my scientific career. I thank her for her enthusiastic encouragement and all support and guidance.

I would like to acknowledge my co-supervisor, Dr Ricardo Parreira, for his friendship, unlimited support, and sharing of his priceless knowledge. Undoubtedly, he will always be a scientific reference for me.

I am also very grateful to my co-supervisor, Professor Lenea Campino, for the opportunity to work in the Leishmaniosis Laboratory and for all advice and pertinent suggestions that largely contribute to the improvement of this work.

I am deeply grateful to Dr José Meireles and Dr Alexandre Leitão, members of the tutorial commission, for their availability, advice, enthusiastic help, and encouragement.

I would like to thank Dr Sofia Cortes and Mr José Cristóvão from the Leishmaniosis Laboratory Group for their friendship and invaluable help.

To Ms Ana Catarino, Ms Ângela Martins, Dr Hugo Vilhena, Mr Joaquim Henriques, Ms Mónica Coimbra, Ms Patrícia Cachola and their respective veterinary teams, for providing biological samples from cats.

To the veterinarians Mr Franscisco Ferraz, Ms Joana Valente, Mr Pedro Francisco, Ms Raquel Mesquita and Ms Sofia Coelho, for their invaluable effort to provide biological samples and clinical information of feline leishmaniosis cases.

I also would like to acknowledge collaborators of Casa dos Animais de Lisboa, Canil Municipal de Sintra, Centro de Apoio Animal de Oeiras and Associação Animais de Rua for their total availability and tireless help in collecting biological samples from stray cats. To Professor Petr Volf and Dr Jan Votypka of Charles University, Czech Republic, who kindly provided salivary gland homogenates of *Phlebotomus perniciosus* and DNA extracts of *Leishmania* reference strains.

I would like to express my gratitude to Professor Patrick Bastien of National Reference Centre for Leishmanioses of the University Hospital Center of Montpellier, France, and to Dr Fabrizio Vitale of OIE Leishmaniasis Reference laboratory of the Istituto Zooprofilattico Sperimentale della Sicilia, Italy, who kindly sent some of the *Leishmania* strains used in this study.

To Dr Marta Martins for generously sharing her cell culture expertise.

My sincere thanks to Professors, Researchers and Graduate students that I had the privilege to interact and learn from.

My last words of gratitude are addressed to my family. To my grandparents, Olga, Teresa and Anibal for being the source of my motivation. To my parents, Dulce and João, for all the opportunities to make my dreams come true. To my siblings, Carolina and Tomás, for their unconditional support. To my wife Sónia, for encouraging me to never give up, her total support, love, and sacrifice so I could accomplish this professional goal.

To all, I give my heartfelt thank you.

#### Resumo

A leishmaniose zoonótica causada por *Leishmania infantum* é um problema grave de saúde pública e veterinária. Contrariamente aos cães, universalmente considerados como principais hospedeiros reservatórios de *L. infantum*, os gatos domésticos (*Felis catus*) foram apontados durante anos como hospedeiros acidentais, cuja relevância para a manutenção e transmissão do parasita seria nula. No entanto, o acumular de evidências contrárias mudou o paradigma ao ponto de estes felídeos serem, atualmente, considerados como possíveis hospedeiros reservatórios de *L. infantum*. Neste contexto, este projeto doutoral teve como objetivo clarificar o papel dos gatos na epidemiologia da leishmaniose zoonótica através da (*i*) avaliação da exposição dos gatos aos vetores de *L. infantum*; (*ii*) determinação da proporção de gatos infetados em focos endémicos; (*iii*) caracterização da infeção por *Leishmania* em gatos através de acompanhamento clínico e parasitológico; (*iv*) realização de tipagem molecular dos parasitas isolados de gatos; e (*v*) avaliação do comportamento *in vitro* e infecciosidade *ex vivo* de estirpes felinas.

Anticorpos contra a saliva de Phlebotomus perniciosus foram identificados em 47,7 % (167/350) dos gatos testados, sendo significativamente mais frequente em animais mais velhos e em amostras obtidas durante a época de transmissão (maio a outubro). A presença de anticorpos contra a saliva de P. perniciosus foi associada à infeção por Leishmania em gatos. O ácido desoxirribonucleico (DNA) de Leishmania e/ou anticorpos contra o parasita foram identificados em 7,4 % dos gatos que vivem em focos endémicos. Não foram identificados quaisquer fatores de risco associados à infeção felina. Diagnosticou-se leishmaniose clínica num gato com infeção retroviral (vírus da leucemia felina) concomitante, apresentando sinais clínicos incomuns. A infeção seguiu um padrão crónico e insidioso, sendo refratária à monoterapia com alopurinol. A remissão dos sinais clínicos apenas foi conseguida após tratamento combinado com antimoniato de meglumina. A análise de sequências parciais de citocromo b, glucose-6-fosfato desidrogenase, proteína de choque térmico 70 e espaços intergénicos do DNA ribossomal, revelou que as estirpes isoladas de gatos são geneticamente idênticas a estirpes de L. infantum isoladas de cães, humanos e vetores. Além disso, o DNA de L. major e de parasitas híbridos L. major/L. donovani sensu lato foi detetado em dois gatos de diferentes regiões de Portugal Continental. As estirpes felinas apresentaram um perfil de crescimento in vitro, reposta adaptativa a condições de stress e suscetibilidade a compostos leishmanicidas e leishmaniostáticos, semelhante à de estirpes de L. infantum isoladas de cães e humanos. Os macrófagos de origem felina foram permissivos à infeção ex vivo com parasitas isolados de gatos, cães e humanos, que por sua vez apresentaram semelhante capacidade de infeção de macrófagos felinos, caninos e humanos.

Em adição, um algoritmo de diagnóstico para suporte de decisão clínica e um conjunto de orientações para evitar a infeção por *Leishmania* em gatos, são propostos.

Pela interceção dos dados epidemiológicos, moleculares, clínicos e experimentais obtidos no decorrer do presente projeto doutoral, pode-se concluir que *Felis catus* cumpre todos os critérios estabelecidos pela Organização Mundial de Saúde para ser reconhecida como uma espécie hospedeira reservatória de *L. infantum*.

**Palavras-chave:** gato, *Felis catus*, hospedeiro reservatório, *Leishmania infantum*, leishmaniose zoonótica.

### Abstract

Zoonotic leishmaniosis caused by *Leishmania infantum* is a serious veterinary and public health problem. Contrarily to dogs, universally considered the main reservoir hosts of *L. infantum*, domestic cats (*Felis catus*) were regarded for years as accidental hosts whose relevance for parasite maintenance and transmission was nil. However, the accumulation of contrary evidence has shifted the paradigm to the point that these felids are now considered as probable additional reservoir hosts of *L. infantum*. In this context, this doctoral project aimed to clarify the role played by cats in the epidemiology of zoonotic leishmaniosis by: (*i*) assessing the exposure of cats to *L. infantum* vectors; (*ii*) determining the proportion of infected cats in endemic foci; (*iii*) characterising the *Leishmania* infection in cats through clinical and parasitological follow-up; (*iv*) performing molecular typing of the parasites isolated from cats; and (*v*) evaluating the *in vitro* fitness and *ex vivo* infectiousness of feline *Leishmania* strains.

Antibodies to Phlebotomus perniciosus saliva were found in 47.7 % of the cats tested (167/350) and were significantly more frequent in older animals and samples collected during the transmission season (May to October). The presence of antibodies to P. perniciosus saliva was associated with Leishmania infection in cats. Leishmania deoxyribonucleic acid (DNA) and/or antibodies to the parasite were identified in 7.4 % of cats living in endemic foci. No risk factors associated with feline infection were found. Clinical leishmaniosis was diagnosed in a cat with concomitant regressive retroviral infection (feline leukaemia virus) showing unusual clinical signs. The infection followed a chronic, and insidious, pattern and was refractory to allopurinol monotherapy. Remission of clinical signs was only achieved after combined treatment with meglumine antimoniate. Analysis of cytochrome b, glucose-6-phosphate dehydrogenase, heat-shock protein 70, and internal transcribed spacers of ribosomal DNA partial sequences revealed that strains isolated from cats are genetically identical to those of well-characterised L. infantum strains isolated from dogs, humans, and vectors. Also, the DNA of L. major and L. major/L. donovani sensu lato hybrid parasites was detected in two cats from different regions of mainland Portugal. Feline strains presented a similar in vitro growth profile, adaptative response to stress conditions, and susceptibility to antileishmanial drugs to that of L. infantum strains isolated from dogs and humans. Macrophages of feline origin were similarly permissive to ex vivo infection with parasites isolated from cats, dogs, and humans, which also showed an identical ability to infect feline, canine, and human macrophages.

In addition, a diagnostic algorithm for clinical decision support and a set of prevention guidelines to avoid *Leishmania* infection in cats is herein proposed.

By interception of the epidemiological, molecular, clinical, and experimental data obtained during this doctoral project, it can be concluded that *Felis catus* fulfilled all criteria established by the World Health Organization to be recognised as a reservoir host species.

Keywords: cat, Felis catus, reservoir host, Leishmania infantum, zoonotic leishmaniosis.

# Table of contents

Acknowledgements	vii
Resumo	ix
Abstract	X
Table of contents	xi
List of figures	XV
Chapter 1	XV
Chapter 2	XV
Chapter 3	XV
Chapter 4	XV
Chapter 5	xvi
List of tables	xvii
Chapter 1	xvii
Chapter 2	xvii
Chapter 4	xvii
Chapter 5	xvii
List of abbreviations	xviii
Chapter 1. General introduction	1
1. The pathogen: Leishmania	2
1.1. Morphology	2
1.2. Current taxonomy	
1.3. Genome	б
2. The hosts	7
2.1. Invertebrate hosts	7
2.1.1. Biology	7
2.1.2. Salivary compounds as biomarkers of vector exposure and L	eishmania infection 8
2.2. Vertebrate hosts	
2.2.1. Incrimination of reservoir hosts	
3. Life cycle	
4. Epidemiology of human leishmaniosis	
5. <i>Leishmania</i> infection in cats and feline leishmaniosis	
5.1. Abstract	
5.2. Introduction	

5.3. Search strategy, eligibility, and review	
5.4. Aetiology, distribution, and risk factors	
5.5. Immunopathogenesis	
5.6. Clinical presentation and clinicopathological findings	
5.7. Diagnosis	
5.8. Treatment and prognosis	
5.9. Prophylaxis and control	
5.10. Public health considerations	
10. Conclusion	
6. Objectives and experimental design	
7. Rerefences	
Chapter 2. Estimation of Leishmania infection prevalence in cats and	l exposure to
phlebotomine sand flies	
1. Abstract	
1.1. Background	
1.2. Results	
1.3. Conclusions	
2. Background	
3. Methods	
3.1. Animals and samples	
3.2. <i>Phlebotomus perniciosus</i> salivary glands and detection of anti- <i>P</i> . <i>p</i> saliva antibodies	
3.3. Detection of anti-Leishmania IgG	
3.4. DNA extraction and PCR amplification	
3.5. Statistical analysis	
4. Results	
5. Discussion	
6. Conclusions	
8. References	
Chapter 3. Feline leishmaniosis: clinical and parasitological follow-up	p99
1. Abstract	
2. Introduction	
3. Case presentation	
4. Discussion	

5. Conclusion	108
6. References	108
Chapter 4. Genetic characterisation of <i>Leishmania</i> detected in cats	111
1. Abstract	112
2. Introduction	113
3. Material and methods	114
3.1. Cats	114
3.2. Laboratory strains	114
3.3. DNA extraction, amplification and sequencing	118
3.4. Sequence analysis and phylogenetics	120
4. Results	121
5. Discussion	125
7. References	131
8. Supplementary data	136
Chapter 5. In vitro fitness and ex vivo infectiousness of feline Leishmania strains	
-	
1. Abstract	142
2. Introduction	143
2. Materials and Methods	144
2.1. Parasites	144
2.2. In vitro growth kinetics and metacyclogenesis	146
2.3. In vitro thermal stress assay	146
2.4. In vitro nutritional stress assay	146
2.5. In vitro oxidative stress assay	147
2.6. In vitro drug susceptibility assay	147
2.7. Ex vivo macrophage infection assay	149
2.8. Statistical analysis	150
3. Results	151
3.1. Growth kinetics and metacyclogenesis	151
3.2. Thermal, nutritional, and oxidative stresses	153
3.3. Drug susceptibility	153
3.4. Macrophage infection pattern	154
3.5. Clustering in multivariate data	155
4. Discussion	156

5. Conclusions	
7. References	
8. Supplementary data	
Chapter 6. General discussion and conclusions	
Chapter 6. General discussion and conclusions	

# List of figures

## Chapter 1

Figure 1. Schematic representation of a promastigote and an amastigote of <i>Leishman</i>	
<b>Figure 2</b> . Hypothetical model illustrating the immune response in a vertebrate h recurrently exposed to phlebotomine sand fly bites.	nost
<b>Figure 3.</b> Schematic life cycle of <i>Leishmania</i> species. Circular arrows represent multiplicative stages. Red drop depicts successive blood meals.	sent
Figure 4. Status of endemicity of human cutaneous leishmaniosis (CL) worldwide 2018.	
Figure 5. Status of endemicity of human visceral leishmaniosis (VL) worldwide in 20	
Figure 6. Flow diagram of study searching and selection process.	. 22
Figure 7. Worldwide distribution of Leishmania infection in cats (Felis sp.)	. 24
Figure 8. Proposed diagnostic algorithm for clinically healthy cats used as blood dom	ors
or for breeding, and cats with suspected leishmaniosis.	. 50
Figure 9. Flowchart of the experimental design	. 59

## Chapter 2

**Figure 1.** Predicted probability of the presence of antibodies against *Phlebotomus perniciosus* saliva related with cat age and phlebotomine sand fly activity period.......91

## Chapter 3

Figure 1. Cytology of the fine-needle aspirate from an eyelid nodule	102
Figure 2. (A) Breast yellow-brown coloured fluid collected by fine-needle aspira	tion. (B)
Cytology of the breast fluid.	104
Figure 3. Maximum likelihood phylogenetic unrooted trees based on unambiguo	ous <i>cytB</i> ,
hsp70 and ITS-rDNA sequences alignments.	105

## Chapter 4

Supplementary Figure 2. Phylogenetic unrooted tree based on unambiguous g6pdh
sequences alignment (942 nt) using the HKY+G model of evolution, assuming a relaxed
molecular clock
Supplementary Figure 3. Phylogenetic unrooted tree inferred based on unambiguous
hsp70 sequences alignment (649 nt) using the TrN+G model of evolution, a strict
molecular clock
Supplementary Figure 4. Phylogenetic unrooted tree inferred based on unambiguous
ITS-rDNA sequences alignment (918 nt) using the HKY+G model of evolution, assuming
a relaxed molecular clock
Supplementary Figure 5. Principal coordinate analysis 2D plot of the unedited cytB,
g6pdh, hsp70 and ITS-rDNA sequences alignments

## Chapter 5

Figure 1. Growth kinetics and metacyclogenesis of cultured promastigotes under optimal
laboratory conditions
Figure 2. Dendrogram of cluster analysis using the nearest-neighbour hierarchical
clustering method and considering the squared Euclidean distance as a dissimilarity
measure between strains
Supplementary Figure 1. Promastigotes growth behaviour at 28°C for 2, 24, 48 and 192
h
Supplementary Figure 2. Promastigotes growth behaviour at 33°C for 2, 24, 48 and 192
h
Supplementary Figure 3. Promastigotes growth behaviour at 20°C for 2, 24, 48 and 192
h
Supplementary Figure 4. Promastigotes growth behaviour at 37°C for 2, 24, 48 and 192
h
Supplementary Figure 5. Promastigotes growth behaviour at 40°C for 2, 24, 48 and 192
h
Supplementary Figure 6. Effect of nutrient depletion on promastigotes growth
behaviour
Supplementary Figure 7. Parasite viability (%) of the feline, canine, and human L.
infantum strains exposed to hydrogen peroxide (H2O2)
Supplementary Figure 8. Parasite viability (%) and IC <sub>50</sub> values for antileishmanial drugs
in susceptibility assays with the feline, canine, and human L. infantum strains
Supplementary Figure 9. Ex vivo infectivity of the feline, canine, and human L. infantum
strains assessed using distinct monocyte-derived primary macrophages

## List of tables

#### Chapter 1

Table 1. Revised taxonomy of the genus Leishmania	4
Table 2. Leishmaniosis in the Old World: aetiology, geographical distribution, vector	s,
reservoir hosts, transmission type and clinical forms1	5
Table 3. Leishmaniosis in the New World: aetiology, geographical distribution, vector	s,
reservoir hosts, transmission type and clinical forms1	6
Table 4. Epidemiological studies on the frequency of Leishmania infection in cats (Fel	is
sp.) in the Old World	25
Table 5. Epidemiological studies on the frequency of Leishmania infection in cats (Fel	is
sp.) in the New World	31
Table 6. Frequency of clinical signs in domestic cats (Felis catus) with clinic	al
leishmaniosis caused by Leishmania infantum	39
Table 7. Frequency of clinicopathological abnormalities in domestic cats (Felis catu	s)
with leishmaniosis caused by Leishmania infantum4	12
Table 8. Common laboratory tests performed for diagnostic of Leishmania infection	in
domestic cats (Felis catus)	17
Table 9. Treatment regimens used for feline leishmaniosis	53

#### Chapter 2

#### Chapter 4

<b>Table 1.</b> List of nucleotide sequences included in phylogenetic analyses.       115
Table 2. PCR protocols performed for detection and characterisation of Leishmania
DNA119

#### Chapter 5

Table 1. Characterisation of the eleven Leishmania strains included in the study	<sup>,</sup> 145
Table 2. List of drugs used for in vitro susceptibility assays.	148

# List of abbreviations

AHCC	Active hexose correlated compounds
AKI	Acute kidney injury
ALT	Alanine aminotransferase
BLAST	Basic local alignment search tool
BSAVA	British Small Animal Veterinary Association
CAG	Crude antigen
CanL	Canine leishmaniosis
Ch1	Chitinase
CI	Confidence interval
CL	Cutaneous leishmaniosis
COII	Cytochrome oxidase II
cRPMI	Complete RPMI medium
CSV	Comma-separated value
cytB	Cytochrome b
DAT	Direct agglutination test
	D (11)
DB	Dot blot
DB df	Dot blot Degrees of Freedom
df	Degrees of Freedom
df DMSO	Degrees of Freedom Dimethyl sulfoxide
df DMSO DPX	Degrees of Freedom Dimethyl sulfoxide Dibutyl phthalate polystyrene xylene
df DMSO DPX EDTA	Degrees of Freedom Dimethyl sulfoxide Dibutyl phthalate polystyrene xylene Ethylenediamine tetraacetic acid
df DMSO DPX EDTA ELISA	Degrees of Freedom Dimethyl sulfoxide Dibutyl phthalate polystyrene xylene Ethylenediamine tetraacetic acid Enzyme-linked immunosorbent assay
df DMSO DPX EDTA ELISA EU	Degrees of Freedom Dimethyl sulfoxide Dibutyl phthalate polystyrene xylene Ethylenediamine tetraacetic acid Enzyme-linked immunosorbent assay ELISA units
df DMSO DPX EDTA ELISA EU F.	Degrees of Freedom Dimethyl sulfoxide Dibutyl phthalate polystyrene xylene Ethylenediamine tetraacetic acid Enzyme-linked immunosorbent assay ELISA units <i>Felis</i>
df DMSO DPX EDTA ELISA EU F. FBS	Degrees of Freedom Dimethyl sulfoxide Dibutyl phthalate polystyrene xylene Ethylenediamine tetraacetic acid Enzyme-linked immunosorbent assay ELISA units <i>Felis</i> Fetal bovine serum
df DMSO DPX EDTA ELISA EU F. FBS FCoV	Degrees of Freedom Dimethyl sulfoxide Dibutyl phthalate polystyrene xylene Ethylenediamine tetraacetic acid Enzyme-linked immunosorbent assay ELISA units <i>Felis</i> Fetal bovine serum Feline coronavirus
df DMSO DPX EDTA ELISA EU F. FBS FCoV FeL	Degrees of Freedom Dimethyl sulfoxide Dibutyl phthalate polystyrene xylene Ethylenediamine tetraacetic acid Enzyme-linked immunosorbent assay ELISA units <i>Felis</i> Fetal bovine serum Feline coronavirus Feline leishmaniosis
df DMSO DPX EDTA ELISA EU F. FBS FCoV FeL FITC	Degrees of Freedom Dimethyl sulfoxide Dibutyl phthalate polystyrene xylene Ethylenediamine tetraacetic acid Enzyme-linked immunosorbent assay ELISA units <i>Felis</i> Fetal bovine serum Feline coronavirus Feline leishmaniosis Fluorescein isothiocyanate
df DMSO DPX EDTA ELISA EU F. FBS FCoV FeL FITC FIV	Degrees of Freedom Dimethyl sulfoxide Dibutyl phthalate polystyrene xylene Ethylenediamine tetraacetic acid Enzyme-linked immunosorbent assay ELISA units <i>Felis</i> Fetal bovine serum Feline coronavirus Feline leishmaniosis Fluorescein isothiocyanate Feline immunodeficiency virus

FNB	Fine-needle biopsy
g6pdh	Glucose-6-phosphate dehydrogenase
gp63	Metalloprotease gp63
$H_2O_2$	Hydrogen peroxide
HAART	Highly active antiretroviral therapy
HIV	Human immunodeficiency virus
HRM	High resolution melt
IC50	Half-maximal inhibitory concentration
IFAT	Immunofluorescence antibody test
IFN-γ	Interferon-gamma
IgG	Immunoglobulin G
IHA	Indirect hemagglutination
IHC	Immunohistochemistry
IL	Interleukin
IQR,	Interquartile interval
ITS1	Internal transcriber spacer 1
ITS2	Internal transcriber spacer 2
ITS-rDNA	Internal transcribed spacers and 5.8 ribosomal DNA
IU	Internacional unit
kDNA	Kinetoplast minicircle DNA
L.	Leishmania
Lu.	Lutzomyia
MCL	Mucocutaneous leishmaniosis
MTT	3-(4,5-dimethylthiazol-2-yl)-2,5-diphenyltetrazolium bromide
NA	Not available
NaCl	Sodium chloride
NCBI	National Center for Biotechnology Information
nPCR	Nested PCR
NUTS	Nomenclature of Units for Territorial Statistics
OIE	World Organisation for Animal Health
OR	Odds ratio
OU	Both eyes

р	p-value
<i>P</i> .	Phlebotomus
PBS	Phosphate-buffered saline
PBS-Tw	PBS plus Tween 20
PCR	Polymerase chain reaction
PKDL	Post-kala-azar dermal leishmaniosis
РО	Per os
Prot A	Protein A
PSG	Promastigote secretory gel
qPCR	Quantitative real-time PCR
RFLP	Restriction fragment length polymorphism
rK39	Recombinant K39
RNA	Ribonucleic acid
ROC	Receiver operating characteristic curve
ROS	Reactive oxygen species
RR	Reference range
<i>S</i> .	Sergentomyia
s.l.	Sensu lato
S.S.	Sensu stricto
Sb <sup>III</sup>	Trivalent antimony
$\mathbf{Sb}^{\mathbf{V}}$	Pentavalent antimony
SC	Subcutaneous
SGH	Salivary gland homogenate
SODe	Superoxide dismutase excreted
sp.	Species (singular)
spp.	Species (plural)
SSU-rDNA	Small subunit ribosomal DNA
Syn.	Synonymous
Th-0	T-helper 0 cells
Th-1	T-helper 1 cells
Th-2	T-helper 2 cells
ΤΝΓ-α	Tumour necrosis factor-alpha

- USA United States of America
- V. Viannia
- VL Visceral leishmaniosis
- WB Western blot
- WHO World Health Organization

# **CHAPTER 1**

### **General introduction**

#### Part of this chapter (section 5) is based on the review article:

<u>Pereira, A.</u> & Maia, C. (2021) *Leishmania* infection in cats and feline leishmaniosis: an updated review with a proposal of a diagnosis algorithm and prevention guidelines. *Current Research in Parasitology & Vector-Borne Diseases*. 1, 100035. <u>https://doi.org/10.1016/j.crpvbd.2021.100035</u>.

## 1. The pathogen: Leishmania

#### 1.1. Morphology

*Leishmania* are eukaryotic single-celled protozoan parasites, which are found in two primary morphological forms: the promastigote in the invertebrate host and the amastigote in the vertebrate host (Sunter & Gull, 2017) (Figure 1).

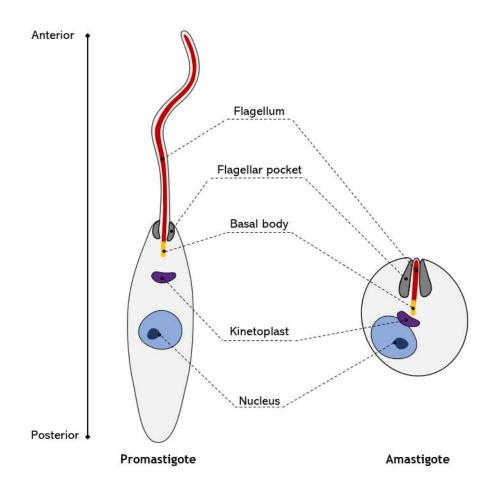

Figure 1. Schematic representation of a promastigote and an amastigote of *Leishmania* (author's original).

The promastigote form is characterised by an elongated body of 15 to 20  $\mu$ m in length and 1.5 to 3.5  $\mu$ m in width and an anterior prominent free flagellum of variable size. The nucleus is oval and situated centrally. Amastigotes are round or ovoid bodies about 2–6  $\mu$ m in diameter, with a rudimentary flagellum and a large, typically eccentric, nucleus (Gramiccia & Di Muccio, 2018).

In both forms, a modified mitochondrion, called the kinetoplast, appears anterior to the nucleus as a dense disk-shaped structure that is directly associated with the basal body from which the flagellum emerges through the flagellar pocket. This invagination of the cell membrane is the only site capable of exocytosis and endocytosis (Wheeler, Sunter & Gull, 2016; Sunter & Gull, 2017).

#### 1.2. Current taxonomy

According to Akhoundi *et al.* (2016) the genus *Leishmania* Ross, 1903 belongs to the Kingdom Protista Heackel, 1996; Phylum Euglenozoa Cavalier-Smith, 1993; Class Kinetoplastea Honigberg, 1963; Subclass Metakinetoplastina Vickerman, 2004; Order Trypanosomatida Kent, 1880; Family Trypanosomatidae Döflein, 1901; and Subfamily Leishmaniinae Makloves and Lukeš, 2012.

The genus *Leishmania* is divided into the Euleishmania and Paraleishmania sections (Cupolillo *et al.*, 2000). The Euleishmania section includes all species (spp.) classified within the subgenera *Leishmania*, *Mundinia, Sauroleishmania* and *Viannia* (Schönian *et al.*, 2018), while the Paraleishmania section comprises the former *Endotrypanum* genus and some *Leishmania* spp. (Akhoundi *et al.*, 2016). Currently, more than 50 species of *Leishmania* are described in the literature (Table 1) (Akhoundi *et al.*, 2017). Nevertheless, some cases of synonymy have been revealed, and taxonomy simplification have been argued for (Schönian, Mauricio & Cupolillo, 2010; Maurício, 2018).

Genus	Section	Subgenus	Species complex	Species	Simplified species nomenclature <sup>*</sup>
Leishmania Euleishmania	Euleishmania	Leishmania	L. donovani complex	L. archibaldi <sup>a</sup>	L. donovani
				L. chagasi <sup>b</sup>	
				L. donovani <sup>a</sup>	
				L. infantum <sup>b</sup>	
			L. major complex	L. arabica	L. major
				L. gerbilli	
				L. major	
				L. turanica	
			L. mexicana complex	L. amazonensis <sup>c</sup>	L. mexicana
				L. aristidesi	
				L. forattinii	
				L. garnhami <sup>c</sup>	
				L. mexicana <sup>d</sup>	
				L. pifanoi <sup>d</sup>	
				L. venezuelensis	
				L. waltoni	
			L. tropica complex	L. aethiopica	L. tropica
			<b>1</b>	L. killicki <sup>e</sup>	
				L. tropica <sup>e</sup>	
		Mundinia		L. enrietti	
				L. macropodum	
				L. martiniquensis	
				L. orientalis	
				L. sp. (Ghana)	
		Sauroleishmania		L. adleri	
				L. agamae	
				L. ceramodactyli	
				L. chameleonis	
				L. davidi	
				L. gulikae	
				L. gymnodactyli	
				L. helioscopi	
				L. hemidactyli	

Table 1. Revised taxonomy of the genus Leishmania (adapted from Akhoundi et al., 2017; Jariyapan et al., 2018; Maurício, 2018).

CHAPTER 1 General introduction

	Viannia	L. braziliensis complex	L. henrici L. hoogstraali L. nicollei L. phrynocephali L. platycephala L. senegalensis L. sofieffi L. tarentolae L. zmeevi L. zuckermani L. sp. I L. sp. I L. braziliensis	L. braziliensis	
		L. guyanensis complex	L. peruviana L. guyanensis	L. guyanensis	
		, or y and a set of the	L. panamensis		
			L. shawi		
			L. lainsoni		
			L. lindenbergi		
			L. naiffi		
			L. utigensis		
Paraleishmania			Endotrypanum** monterogeii		
			E. schaudinni		
			L. colombiensis		
			L. deanei		
			L. equatorensis		
			L. herreri		
			L. hertigi		

<sup>a-e</sup> Considered synonymous species; \* purposed by Maurício (2018); \*\* suggested as subgenus by Maurício (2018).

#### 1.3. Genome

Trypanosomatids have peculiar genomic features compared to other eukaryotes, such as a kinetoplast, genes without introns, a nucleus with polycistronic transcripts and small chromosomes with high gene density (Akhoundi *et al.*, 2017).

*Leishmania* parasites are mostly diploid organisms presenting two genomic pools, the nucleus and the kinetoplast (Díaz & Ponte-Sucre, 2018).

The nuclear genome is organised in 36 chromosomes for the members of the subgenera *Leishmania* except for *L. mexicana* complex, which has 34. The species within the subgenus *Vianna* has 35 chromosomes whereas those within the subgenus *Sauroleishmania* has 38 (Romano *et al.*, 2014; Cantacessi *et al.*, 2015; Akhoundi *et al.*, 2017).

The kinetoplast genome comprises a vast network of catenated circular deoxyribonucleic acid (DNA) molecules, known as kinetoplast DNA (kDNA). The circular DNA present within the kinetoplast is of two types: minicircles and maxicircles. Minicircles usually range from 0.8 to 1.0 kilobase pairs (kb), are heterogeneous in sequence, and are present in several thousand copies, making up to 95 % of kDNA. They encode guide RNA molecules involved in RNA editing. In contrast, maxicircles are present in a few dozen copies of approximately 23 kb and present an analogous structure to mitochondrial DNA of other eukaryotes (Lukeš *et al.*, 2002; Akhoundi *et al.*, 2017).

*Leishmania* reproduction is primarily asexual via clonal propagation (Rogers *et al.*, 2014). Nonetheless, several studies have provided strong evidence for the occurrence of genetic exchanges, sometimes referred to as a meiotic-like sexual cycle, within and between different *Leishmania* spp., during cyclical development in the phlebotomine sand fly vector (Akopyants *et al.*, 2009; Rogers *et al.*, 2014; Romano *et al.*, 2014; Inbar *et al.*, 2019). Experimental hybrid progeny present full genomic complement from both parents, with loss of heterozygosity at some loci and uniparental retention of maxicircle kDNA (Akopyants *et al.*, 2009; Romano *et al.*, 2014).

# 2. The hosts

### 2.1. Invertebrate hosts

*Leishmania* parasites are typically transmitted through the bite of phlebotomine sand flies (Diptera; Psychodidae; Phlebotominae) belonging to the genus *Phlebotomus* in the Old World and *Lutzomyia* in the New World (Dvorak, Shaw & Volf, 2018) (see section 4.).

Formal incrimination of a phlebotomine sand fly species as a vector is based on five widely accepted criteria (WHO, 2010):

- i. The vector must be anthropophilic.
- ii. The vector feeding preferences must include reservoir hosts in zoonotic transmission cycles.
- iii. The vector must be infected in nature with the same *Leishmania* spp. as occurs in humans.
- iv. The vector must support the complete development of the parasite it transmits after the infecting blood meal has been digested.
- v. The vector must be able to transmit the protozoan by bite to a susceptible host.

### 2.1.1. Biology

Briefly, phlebotomine sand flies are small, hairy insects with a body length rarely exceeding 3 mm. They can be found in different parts of the world and types of habitats, from below sea level to over 3,000 m in altitude. Their life cycle is exclusively terrestrial and comprises complete metamorphosis (holometabolous development) through four developmental stages: egg, larva (four instars), pupa and adult (Killick-Kendrick, 1999; Maroli *et al.*, 2013).

The activity of adult phlebotomine sand flies is crepuscular and is affected mainly by temperature and rainfall. Both sexes feed on natural sources of sugars (such as plant sap and nectar) and aphid honeydew. However, females are also hematophagous to successfully produce progeny (Killick-Kendrick, 1999; Maroli *et al.*, 2013).

# 2.1.2. Salivary compounds as biomarkers of vector exposure and *Leishmania* infection

During a blood meal (occurring by telmophagy or pool feeding), the skin of the vertebrate host is damaged by the phlebotomine sand fly's proboscis, and a cocktail of bioactive molecules is inoculated *via* saliva. Some of these salivary compounds called sialogenins have anti-hemostatic, anti-inflammatory and immunomodulatory properties that successfully assist the phlebotomine sand fly female in finishing the blood meal (Lestinova *et al.*, 2017). Moreover, most sialogenins are immunogenic, eliciting cellular and humoral immune responses in mammals, as shown in Figure 2.

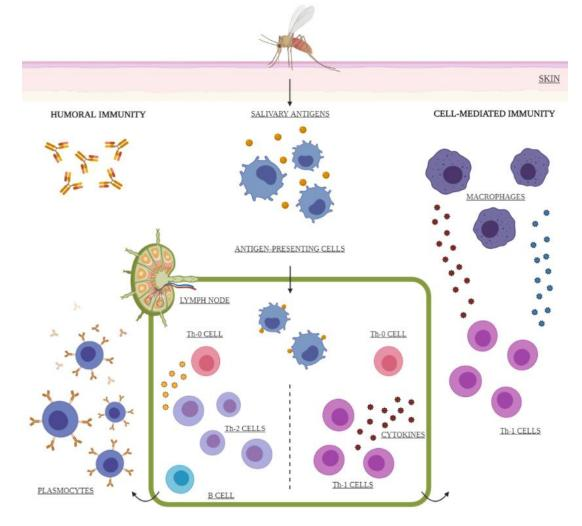

**Figure 2**. Hypothetical model illustrating the immune response in a vertebrate host recurrently exposed to phlebotomine sand fly bites. Eight-pointed stars represent examples of the main cytokines expressed in this model, namely interleukin 4 (yellow), interleukin 12 (red) and interferon-gamma (blue). Abbreviations: Th, T helper cell. (adapted from Lestinova *et al.*, 2017).

The role of phlebotomine sand fly saliva in *Leishmania* transmission was demonstrated for the first time by Titus & Ribeiro (1988). To date, several studies have corroborated that the saliva of phlebotomine sand flies can exacerbate *Leishmania* infection in naïve hosts (reviewed by Lestinova *et al.*, 2017). This phenomenon, called the "enhancing effect", results in severe disease manifestations and an increase in parasite burden (Gomes & Oliveira, 2012).

The use of anti-saliva antibodies as biomarkers of exposure to hematophagous invertebrates and risk of infection appears to be an additional epidemiolocal tool, which may support the design and implementation of new strategies to reduce the incidence of vector-borne diseases in endemic areas (Doucoure *et al.*, 2015).

Exposure to phlebotomine sand flies' bites induce the production of speciesspecific antibodies [mainly from the immunoglobulin class or isotype G (IgG)] in humans and other animals (reviewed by Andrade & Teixeira, 2012). Also, the levels of anti-saliva IgG have been positively correlated with exposure intensity in rodents/lagomorphs (Martín-Martín, Molina & Jiménez, 2015), dogs (Hostomska *et al.*, 2008) and humans (Clements *et al.*, 2010), and decreases significantly after the last contact with phlebotomine sand flies.

In endemic areas, high levels of anti-saliva IgG specific to *Lu. intermedia*, *P. papatasi* and *P. sergenti* were detected in human patients presenting active cutaneous leishmaniosis (CL), suggesting their use as a risk biomarker of CL (Rohousova *et al.*, 2005; de Moura *et al.*, 2007; Marzouki *et al.*, 2011). In humans living in Latin American countries endemic for visceral leishmaniosis (VL), a positive correlation has been suggested between the presence of anti-*Lutzomyia longipalpis* saliva IgG antibodies and the development of delayed-type hypersensitivity to *Leishmania* antigens (Gomes *et al.*, 2002; Aquino *et al.*, 2010). The use of *P. perniciosus* saliva IgG as a biomarker of *L. infantum* infection in dogs remains controversial. Indeed, positive (Maia *et al.*, 2020), negative (Vlkova *et al.*, 2011) or no correlations (Kostalova *et al.*, 2017) between the levels of anti-*P. perniciosus* saliva IgG and anti-*L. infantum* IgG have been reported in dogs in endemic areas.

#### 2.2. Vertebrate hosts

Parasites of the genus *Leishmania* can infect a wide range of vertebrate species, most of which are mammals. Epidemiologically, vertebrates can be divided into primary reservoir hosts, secondary reservoir hosts, or accidental hosts (Maia, Dantas-Torres & Campino, 2018).

A primary reservoir host is responsible for maintaining the parasite indefinitely in nature, in the absence of any other host species, and usually does not show obvious signs of infection. In contrast, a secondary reservoir host may also serve as an infection source for vectors and increases parasite transmissibility but cannot maintain parasite transmission in the absence of the primary reservoir host. Lastly, an accidental host is a host that, despite being susceptible to infection, does not usually transmit the parasite to vectors and therefore plays no essential role in the ecological system in which the parasite is maintained indefinitely in nature (Quinnell & Courtenay, 2009; Maia, Dantas-Torres & Campino, 2018).

#### 2.2.1. Incrimination of reservoir hosts

The mere presence of *Leishmania* parasites in a vertebrate host, even in large numbers, is not enough to recognise the latter as a reservoir. In this context, and according to the World Health Organization (WHO) (2010), six criteria should be fulfilled to incriminate a mammal species as a reservoir host of *Leishmania* spp.:

- i. A reservoir host is likely to be sufficiently abundant and long-lived to provide a significant food source for phlebotomine sand flies.
- ii. Intense host-phlebotomine sand fly contact is necessary.
- iii. The proportion of individuals that become infected during their lifetime is usually considerable.
- iv. The course of infection in a reservoir host should be long enough, and the infection should be sufficiently non-pathogenic to allow the parasites to survive any non-transmission season.
- v. Parasites should be available in the skin or the blood in sufficient numbers to be taken up by a phlebotomine sand fly.
- vi. Parasites in reservoir hosts must be the same as those in humans.

# 3. Life cycle

In nature, *Leishmania* parasites have a digenetic life cycle, alternating between a vertebrate host and an insect vector (Figure 3).

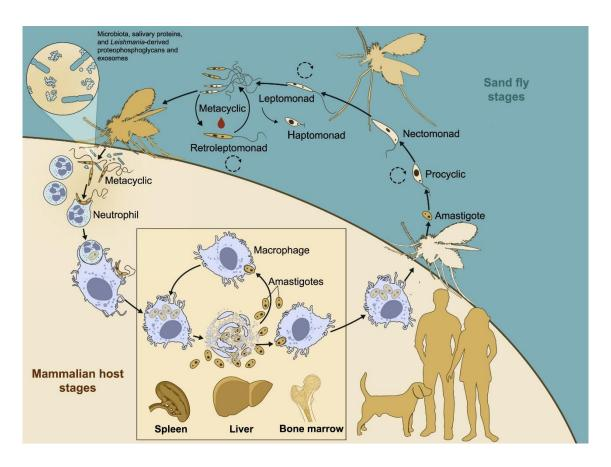

**Figure 3**. Schematic life cycle of *Leishmania* species. Circular arrows represent multiplicative stages. Red drop depicts successive blood meals. (adapted from Serafim, Iniguez & Oliveira, 2020).

The following descriptions are focused on the parasites belonging to the subgenus *Leishmania*, for which the most consistent and detailed information is available. During a blood meal on an infected host, a female phlebotomine sand fly acquires *Leishmania* amastigotes located in phagocytes. The change in conditions moving from the mammalian host to the phlebotomine sand fly midgut, such as the decrease in temperature and increase in pH, triggers the development of the parasites in the vector (Dostálová & Volf, 2012). The amastigotes differentiate into weakly motile forms called procyclic promastigotes, which multiply intensively by binary fission in the blood meal surrounded by the peritrophic matrix (*i.e.*, an acellular mesh of proteins and chitin secreted by the

midgut epithelium which protects the blood meal from digestive proteases and prevents parasites migration anteriorly) (Secundino et al., 2005; Dvorak, Shaw & Volf, 2018). Around 2-3 days later, procyclic promastigotes begin to slow their replication and differentiate into elongated, strongly motile nectomonad promastigotes (Bates, 2007). After the disintegration of the peritrophic matrix by the action of chitinases, nectomonad promastigotes attach by flagella to the microvilli of the midgut epithelium to avoid being expelled during defecation (Ramalho-Ortigão et al., 2005; Sádlová & Volf, 2009; Dostálová & Volf, 2012). Following detachment, nectomonad promastigotes migrate towards the thoracic portion of the midgut and later differentiate into leptomonad promastigotes (shorter forms that resume replication) (Bates, 2007; Dostálová & Volf, 2012), which are responsible for the production and secretion of promastigote secretory gel (PSG) (*i.e.*, a proteophosphoglycan-rich, mucin-like gel that acts as a plug obstructing the midgut and pharynx) (Rogers, Chance & Bates, 2002; Rogers, 2012). Some of the nectomonad/leptomonad promastigotes differentiate into haptomonad promastigotes. The latter attach via hemidesmosomes to the cuticular lining of the stomodeal valve (i.e., the junction between the thoracic midgut and foregut), forming an extensive spherical structure that occludes the valve (Wakid & Bates, 2004; Dvorak, Shaw & Volf, 2018). Haptomonad promastigotes and PSG are responsible for the so-called "blocked fly" effect, forcing infected phlebotomine sand flies to regurgitate parasites (Bates, 2018). Finally, some of the leptomonad promastigotes differentiate into metacyclic promastigotes, which are small, highly motile flagellated infective forms, pre-adapted for survival in the vertebrate host (Bates, 2007). In matured infections, metacyclic promastigotes are typically concentrated in the anterior part of the midgut, on the edge of PSG plug (Dvorak, Shaw & Volf, 2018).

For several years metacyclic promastigotes were considered as the terminal development stage inside the vector. However, Serafim *et al.* (2018) recently demonstrated that a second uninfected blood meal by a *Leishmania*-infected phlebotomine sand fly triggers de-differentiation of metacyclic promastigotes (*i.e.*, those that were not transmitted to the vertebrate host) into retroleptomonad promastigotes. These leptomonad-like forms rapidly multiply and differentiate into metacyclic promastigotes following successive blood meals (reverse metacyclogenesis), enhancing vector infectiousness (Bates, 2018; Serafim *et al.*, 2018).

When the infected phlebotomine sand fly takes another blood meal, the metacyclic promastigotes are directly deposited into the bite wound together with insect saliva and midgut content, including PSG, microbiota, and exosomes (Dvorak, Shaw & Volf, 2018). In the skin, the metacyclics are phagocytised by polymorphonuclear and mononuclear phagocytes, and inside them differentiate (*i.e.*, within the parasitophorous vacuoles) into amastigotes (Serafim, Iniguez & Oliveira, 2020). Once within macrophages (main host cells), the amastigotes multiply actively by binary fission. Following the multiplication phase, the macrophage membrane ruptures, and the parasites are released; free amastigotes in circulation can then infect other phagocytes present in the skin and/or spread through the circulatory system to several internal organs, such as the bone marrow, liver, and spleen (Serafim, Iniguez & Oliveira, 2020). The cycle is completed when amastigotes are taken up by a competent vector.

## 4. Epidemiology of human leishmaniosis

From an epidemiological point of view, leishmaniosis (or "leishmaniasis") can be classified according to the reservoir source of human infection as either an anthroponotic (*i.e.*, when the source is an infected human) or zoonotic disease (*i.e.*, when the source is a non-human vertebrate) (Hubálek, 2003).

All continents, except Antarctica, have endemic areas for human leishmaniosis, in a total of 98 countries and three territories (Alvar *et al.*, 2012). Human leishmaniosis is still one of the world's most neglected diseases, affecting mainly the poorest people in low-income countries, and is associated with malnutrition, poor housing, population displacement, weak immune system, and lack of financial resources (WHO, 2010). Globally, over 1 billion people are potentially at risk of developing leishmaniosis (WHO, 2017b).

At least 20 species of *Leishmania* are known to be pathogenic to humans, and several species of phlebotomine sand flies are implicated in their transmission (*i.e.*, about 100 species are proven or suspected vectors) (Gradoni, 2018) (Table 2 and 3). Human leishmaniosis is primarily zoonotic except for *L. donovani* and *L. tropica*, although non-human reservoir hosts may hypothetically exist for both species across Africa and Asia (reviewed by Maia, Dantas-Torres & Campino, 2018). Leishmaniosis in humans consists

of two primary clinical forms (or syndromes): self-healing or chronic CL and lifethreatening VL, also known as kala-azar. Other clinical forms occur more rarely and include localised leishmanial lymphadenopathy, localised mucosal leishmaniosis, mucocutaneous leishmaniosis (MCL), diffuse and disseminated CL, and post-kala-azar dermal leishmaniosis (PKDL) (Gradoni, 2018). Clinical outcomes are determined by the interplay of the infecting species, host genetic factors and immune status (Colmenares *et al.*, 2002).

## General introduction

**Table 2.** Leishmaniosis in the Old World: aetiology, geographical distribution, vectors, reservoir hosts, transmission type and clinical forms (WHO, 2010; Maroli *et al.*, 2013; Ready, 2013; Kwakye-Nuako *et al.*, 2015; Maia, Leelayoova *et al.*, 2017; Burza, Croft & Boelaert, 2018; Jariyapan *et al.*, 2018; Maia, Dantas-Torres & Campino, 2018; Bongiorno *et al.*, 2019; Chanmol *et al.*, 2019).

Leishmania species	Geographical distribution	Proven or suspected vector	Proven or suspected reservoir	Transmission – Clinical form
L. donovani	Bangladesh; Bhutan; Chad; China; Cyprus; Djibouti; Ethiopia; India; Iraq; Israel; Kenya; Nepal; Saudi Arabia; Somalia; Sri Lanka; Sudan; Uganda; Ukraine; Yemen	P. alexandri; P. argentipes; P. celiae; P. chinensis s.l.; P. longiductus; P. martini; P. orientalis; P. vansomerenae	Dogs; Humans; Mongooses; Rodents	Anthroponotic – CL*; VL
L. infantum	Afghanistan; Albania; Algeria; Armenia; Azerbaijan; Bosnia and Herzegovina; Bulgaria; Central African Republic; China; Croatia; Cyprus; Egypt; France; Gambia; Georgia; Greece; Iran; Iraq; Israel; Italy; Jordan; Kazakhstan; Kosovo; Kyrgyzstan; Lebanon; Libya; Macedonia; Malta; Mauritania; Monaco; Montenegro; Morocco; Oman; Pakistan; Palestine; Portugal; Romania; Saudi Arabia; Senegal; Slovenia; Spain; Sudan; Syria; Tunisia; Turkey; Turkmenistan; Ukraine; Uzbekistan; Yemen	P. alexandri; P. ariasi; P. balcanicus; P. chinensis; P. duboscqi; P. galileus; P. halepensis; P. kandelakii; P. kandelakii; P. langeroni; P. longicuspis; P. longiductus; P. major s.1.; P. neglectus; P. perfiliewi s.1.; P. perniciosus; P. sichuanensis; P. smirnovi; P. syriacus; P. tobbi; P. transcaucasicus; P. turanicus; P. wui	Canids, Cats, Lagomorphs, Rodents	Zoonotic – CL <sup>*</sup> ; VL
L. major	Afghanistan; Algeria; Azerbaijan; Burkina Faso; Cameroon; Chad; Egypt; Ethiopia; Georgia; Gambia; Ghana; Guinea; Guinea-Bissau; India; Iran; Iraq; Israel; Jordan; Kazakhstan; Kenya; Kuwait; Libya; Mali; Mauritania; Mongolia; Morocco; Niger; Nigeria; Oman; Pakistan; Palestine; Saudi Arabia; Senegal; Sudan; Syria; Tunisia; Turkmenistan; Uzbekistan; Yemen	P. ansarii; P. bergeroti; P. caucasicus; P. duboscqi; P. mongolensis; P. papatasi; P. perniciosus; P. salehi; S. darlingi; S. garnhami	Rodents	Zoonotic – CL
L. aethiopica	Ethiopia; Kenya	P. aculeatus; P. longipes; P. pedifer; P. sergenti	Hyraxes; Rodents	Zoonotic - CL
L. tropica	Afghanistan; Algeria; Azerbaijan; Egypt; Ethiopia; Greece; India; Iran; Iraq; Israel; Jordan; Kenya; Libya; Morocco; Namibia; Pakistan; Palestine; Saudi Arabia; Syria; Tunisia; Turkey; Turkmenistan; Uzbekistan Yemen	P. aculeatus; P. arabicus; P. chabaudi; P. grovei; P. guggisbergi; P. perniciosus; P. rossi; P. saevus; P. sergenti; P. similis	Dogs; Humans; Hyraxes; Rodents	Anthroponotic – CL
L. martiniquensis	Myanmar; Thailand	S. barraudi; S. gemmea	Rodents	Zoonotic - CL; VL
L. orientalis	Thailand	Biting midges	Unknown	Zoonotic** – CL; VL
L. sp. (Ghana)	Ghana	Unknown	Unknown	Zoonotic** - CL

\*Rarely; \*\*Suspected.

Abbreviations: L., Leishmania; P., Phlebotomus; S., Sergentomyia; s.l., sensu lato; sp., species; syn., synonymous; CL, cutaneous leishmaniosis; VL, visceral leishmaniosis.

**Table 3.** Leishmaniosis in the New World: aetiology, geographical distribution, vectors, reservoir hosts, transmission type and clinical forms (WHO, 2010; Maroli *et al.*, 2013; Ready, 2013; Shaw *et al.*, 2015; Burza, Croft & Boelaert, 2018; Leelayoova *et al.*, 2017; Maia, Dantas-Torres & Campino, 2018).

Leishmania species	Geographical distribution	Proven or suspected vector	Proven or suspected reservoir	Transmission – Clinical form
L. infantum	Argentina; Bolivia; Brazil; Colombia; Costa Rica; El Salvador; Guatemala; Honduras; Mexico; Nicaragua; Paraguay; United States of America; Venezuela	Lu. almerioi; Lu. cruzi; Lu. evansi; Lu. forattinii; Lu. longipalpis s.l.; Lu. migonei; Lu. pseudolongipalpis; Lu. sallesi	Canids; Cats; Marsupials	Zoonotic – CL <sup>*</sup> ; VL
L. amazonensis	Argentina; Bolivia; Brazil; Colombia; Costa Rica; Ecuador; French Guiana; Peru; Suriname; Venezuela	Lu. flaviscutellata; Lu. longipalpis; Lu. nuneztovari anglesi; Lu. olmeca nociva; Lu. olmeca reducta; Lu. youngi	Marsupials; Rodents	Zoonotic – CL
L. mexicana	Belize; Colombia; Costa Rica; Ecuador; Guatemala; Mexico; United States of America; Venezuela	Lu. anthophora; Lu. ayacuchensis; Lu. columbiana; Lu. cruciata; Lu. diabolica; Lu. flaviscutellata; Lu. migonei; Lu. olmeca bicolor; Lu. olmeca olmeca; Lu. ovallesi; Lu. panamensis; Lu. shannoni; Lu. ylephiletor	Dogs; Marsupials; Rodents	Zoonotic – CL
L. venezuelensis	Venezuela	Lu. olmeca bicolor	Cats	Zoonotic - CL
L. waltoni	Dominican Republic	Lu. christophei	Unknoun	Zoonotic** – CL
L. martiniquensis	French West Indies	Unknown	Rodents	Zoonotic - CL; VL
L. braziliensis	Argentina; Belize; Bolivia; Brazil; Colombia; Costa Rica; Ecuador; French Guiana; Guatemala; Honduras; Mexico; Nicaragua; Panama; Paraguay; Peru; Venezuela	Lu. ayrozai; Lu. carrerai; Lu. columbiana; Lu. complexa; Lu. cruciata; Lu. edwardsi; Lu. fischeri; Lu. gomezi; Lu. intermedia; Lu. Ilanosmartinsi; Lu. migonei s.l.; Lu. neivai; Lu. nuneztovari anglesi; Lu. ovallesi; Lu. panamensis; Lu. paraensis; Lu. pescei; Lu. pessoai; Lu. pia; Lu. shawi; Lu. spinicrassa; Lu. tejadai; Lu. townsendi; Lu. trinidadensis; Lu. wellcomei; Lu. whitmani; Lu. ylephiletor; Lu. youngi; Lu. yucumensis	Dogs; Equids; Marsupials; Rodents	Zoonotic – CL
L. peruviana	Peru	Lu. Ayacuchensis; Lu. peruensis s.l.; Lu. verrucarum s.l.	Dogs; Marsupials; Rodents	Zoonotic - CL
L. guyanensis	Argentina; Bolivia; Brazil; Colombia; Ecuador; French Guiana; Guyana; Peru; Suriname; Venezuela	Lu. anduzei; Lu. ayacuchensis; Lu. longiflocosa; Lu. migonei; Lu. shawi; Lu. umbratilis; Lu. whitmani	Edentats; Marsupials; Rodents	Zoonotic - CL
L. panamensis	Colombia; Costa Rica; Ecuador; Guatemala; Honduras; Nicaragua; Panama	Lu. cruciata; Lu. edentula; Lu. gomezi; Lu. hartmanni; Lu. panamensis; Lu. sanguinaria; Lu. trapidoi; Lu. ylephiletor; Lu. yuilli	Dogs; Edentates; Marsupials; Procyonids; Rodents	Zoonotic – CL

L. shawi	Brazil	Lu. whitmani	Edentates; Primates; Procyonids	Zoonotic - CL
L. lainsoni	Bolivia; Brazil; French Guiana; Peru; Suriname	Lu. nuneztovari anglesi; Lu. ubiquitalis	Rodents	Zoonotic - CL
L. naiffi	Brazil; French Guiana; Panama	Lu. amazonensis; Lu. ayrozai; Lu. paraensis; Lu. squamiventris; Lu. trapidoi	Armadillos; Edentates	Zoonotic - CL
L. lindenbergi	Brazi	Lu. antunesi	Unknown	Zoonotic** - CL
L. colombiensis	Colombia; Panama; Venezuela	Lu. hartmanni; Lu. gomezi; Lu. panamensis	Edentates	Zoonotic - CL

\*Rarely; \*\*Suspected.

Abbreviations: L., Leishmania; Lu., Lutzomyia; s.l., sensu lato; syn., synonymous; CL, cutaneous leishmaniosis; VL, visceral leishmaniosis.

Cutaneous leishmaniosis is the most common form of leishmaniosis and is characterised by the formation of skin lesions that are typically either self-healing or easy to treat, despite being disfiguring (Boelaert & Sundar, 2013). Some 85 % of the estimated 600,000-1,000,000 annual cases occur in Afghanistan, Algeria, Bolivia, Brazil, Colombia, Iran, Iraq, Pakistan, Syria, and Tunisia (Figure 4) (WHO, 2020). Forced migration has a dramatic impact on the incidence of CL, with imported cases being relatively common in non-endemic countries (Gradoni, 2018). Several species have been implicated as aetiologic agents of CL, although those mainly responsible are *L. aethiopica*, *L. major* and *L. tropica* in the Old World and *L. amazonensis*, *L. braziliensis*, *L. guyanensis* and *L. mexicana* in the New World. Nonetheless, up to 10 % of CL cases progress to more severe clinical forms, such as MCL (mainly caused by *L. braziliensis* and *L. panamensis*) which is characterised by destructive lesions of the nasal septum, lips, and palate (Burza, Croft & Boelaert, 2018). Over 90 % of MCL cases occur in Bolivia, Brazil, Ethiopia, and Peru (WHO, 2020).

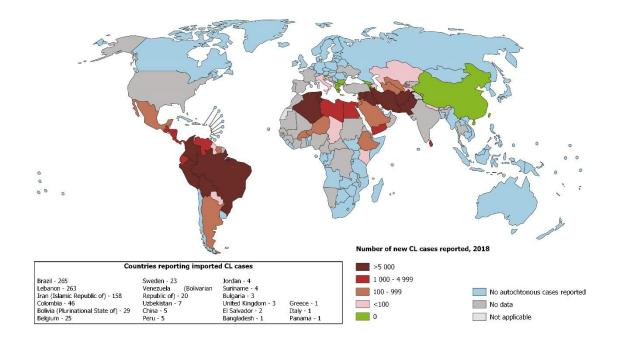

**Figure 4.** Status of endemicity of human cutaneous leishmaniosis (CL) worldwide in 2018 (retrieved from <u>https://www.who.int/leishmaniasis/burden/en/</u>).

Visceral leishmaniosis is a systemic form that is usually fatal if left untreated and is caused by parasites taxonomically classified within the *L. donovani* complex (Boelaert & Sundar, 2013). The World Health Organization estimates VL incidence to be in the

range of 50,000-90,000 cases per year (WHO, 2017b). In 2018, 10 countries (*i.e.*, Brazil, China, Ethiopia, India, Iraq, Kenya, Nepal, Somalia, South Sudan, and Sudan) reported more than 95 % of the worldwide cases of VL (Figure 5). Nevertheless, VL remains endemic in more than 50 countries, including Portugal (WHO, 2017a; 2020). Immunosuppression represents a significant risk factor for VL development. The epidemiological impact of immunosuppression on VL has been well demonstrated by the effect of the human immunodeficiency virus (HIV) epidemic in the re-emergence of VL in southern Europe in the late 1990s (van Griensven *et al.*, 2014). Thanks to the wide-scale introduction of highly active antiretroviral therapy (HAART), the incidence of VL-HIV cases has been declining in Europe in the past few years (WHO, 2017a).

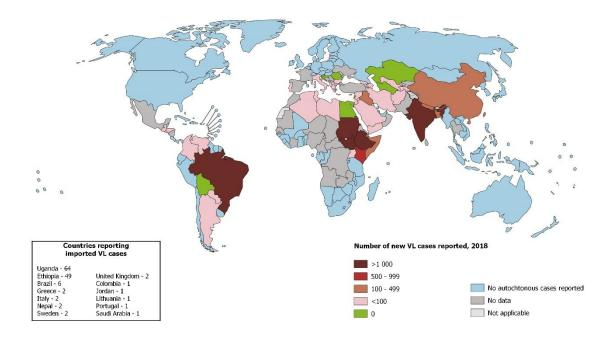

**Figure 5.** Status of endemicity of human visceral leishmaniosis (VL) worldwide in 2018 (retrieved from <u>https://www.who.int/leishmaniasis/burden/en/</u>).

## 5. Leishmania infection in cats and feline leishmaniosis

This section is based on the review article:

Pereira, A. & Maia, C. (2021) *Leishmania* infection in cats and feline leishmaniosis: an updated review with a proposal of a diagnosis algorithm and prevention guidelines. *Current Research in Parasitology & Vector-Borne Diseases*. 1, 100035. https://doi.org/10.1016/j.crpvbd.2021.100035.

## 5.1. Abstract

Leishmaniosis is a vector-borne disease caused by protozoans of the genus Leishmania, which are transmitted to vertebrates, including cats, through the bites of female phlebotomine sand flies. An increasing number of epidemiological and experimental studies concerning Leishmania infection in cats, as well as case reports of clinical leishmaniosis in these felids, have been published in recent years. In the present study, a comprehensive review was made by sourcing the National Library of Medicine resources to provide updated data on epidemiology, immunopathogenesis, diagnosis, treatment, and prevention of feline leishmaniosis. Cats were found infected with Leishmania parasites worldwide, and feline leishmaniosis appears as an emergent disease mostly reported in countries surrounding the Mediterranean Sea and in Brazil. Cats with impaired immunocompetence seem to have a higher risk of developing clinical disease. The main clinical and clinicopathological findings are dermatological lesions and hypergammaglobulinemia, respectively. Diagnosis of feline leishmaniosis remains a challenge for veterinarians, in part, due to the lack of diagnosis support systems. For this reason, a diagnostic algorithm for clinical decision support is proposed. No evidencebased treatment protocols are currently available, and these remain empirically based. Control measures are limited and scarce. Thus, a set of prevention guidelines are herein suggested.

**Keywords:** cats, diagnosis algorithm, feline leishmaniosis, *Leishmania*, prevention guidelines, treatment.

## 5.2. Introduction

Leishmaniosis is a disease that affects humans and both domestic and wild animals worldwide and is caused by protozoa of the genus *Leishmania*. The infection typically occurs through the bite of female phlebotomine sand flies of the genera *Phlebotomus* in the Old World and *Lutzomyia* in the New World (WHO, 2010).

In contrast to dogs, cats had been considered for several years as accidental hosts resistant to leishmaniosis. Nevertheless, this felid now appears as a relevant piece within the ecological system in which *Leishmania* parasites are maintained indefinitely (Asfaram, Fakhar & Teshnizi, 2019). Feline *Leishmania* infection has frequently been reported in endemic areas of South America, Southern Europe and Western Asia, and the number of reported cases of feline leishmaniosis has been increasing in recent years (Pereira *et al.*, 2019b; Baneth *et al.*, 2020; da Costa-Val *et al.*, 2020; Fernandez-Gallego *et al.*, 2020).

The present review aimed to provide updated information concerning the epidemiology of *Leishmania* infection in cats and clinical management of feline leishmaniosis (FeL) with emphasis on immunopathogenesis, diagnosis, treatment, prognosis, and prevention, as well as the development of an algorithm to assist diagnosis and delineate strategic guidelines to prevent feline infection.

## 5.3. Search strategy, eligibility, and review

A comprehensive literature search was performed on 10 March 2021 by sourcing of National Library Medicine through PubMed resources (https://pubmed.ncbi.nlm.nih.gov/) using the following Boolean string: ("leishmania" [MeSH Terms] OR "leishmania" [All Fields] OR "leishmanias" [All Fields] OR OR "leishmaniae"[All Fields] ("leishmaniasis"[MeSH Terms] OR "leishmaniasis" [All Fields] OR "leishmaniosis" [All Fields] OR "leishmaniases" [All Fields])) AND ("cat"[All Fields] OR ("felis"[MeSH Terms] OR "felis"[All Fields]) OR ("felidae" [MeSH Terms] OR "felidae" [All Fields] OR "felid" [All Fields] OR "felids" [All Fields]) OR ("cats" [MeSH Terms] OR "cats" [All Fields] OR "felines" [All Fields] OR "felidae"[MeSH Terms] OR "felidae"[All Fields] OR "feline"[All Fields])). Search results were saved as a comma-separated value (CSV) file, subsequently imported into Microsoft® Excel®. Study eligibility was manually assessed by two independent

investigators in a blinded manner. Only available original research articles concerning *Leishmania* infection in cats were retained, including those published in languages other than English (Figure 6). Except for the epidemiological section (which included data from all *Leishmania* spp. in felids belong to the *Felis* genus), the present review refers exclusively to infection of domestic cats (*Felis catus*) by *L. donovani* (sensu lato). Although this complex is formally comprised of *L. donovani* (sensu stricto), *L. chagasi*, and *L. infantum*, for the remainder of this review, *L. infantum* will be used to refer strictly to feline infection by *L. donovani* (s.l.).

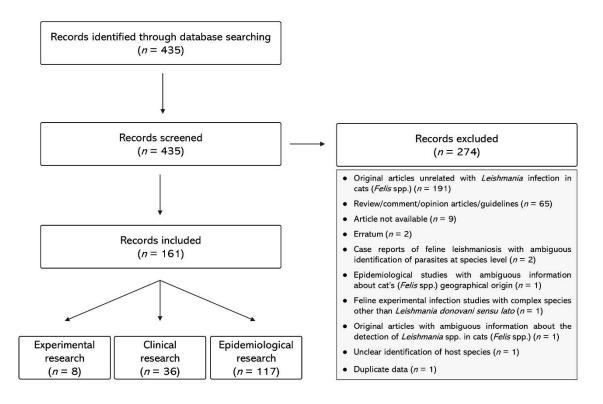

Figure 6. Flow diagram of study searching and selection process.

### 5.4. Aetiology, distribution, and risk factors

To date, six species belonging to the subgenus *Leishmania* and one to the subgenus *Viannia* have been identified in domestic cats (*F. catus*) through DNA or isoenzyme-based typing methods (Figure 7):

- i. L. (L.) amazonensis in Brazil (de Souza et al., 2005; Carneiro et al., 2020).
- ii. L. (L.) infantum in Brazil (Schubach et al., 2004; de Souza et al., 2005; da Silva et al., 2008; Vides et al., 2011; Sobrinho et al., 2012; de Morais et

al., 2013; Benassi et al., 2017; Metzdorf et al., 2017; Marcondes et al.,
2018; Rocha et al., 2019; Berenguer et al., 2020; da Costa-Val et al.,
2020), southern Europe (Ayllón et al., 2008; Maia, Nunes & Campino,
2008; Tabar et al., 2008; Maia et al., 2010; Millán et al., 2011; Ayllón et
al., 2012; Chatzis et al., 2014a; Maia et al., 2014; Maia et al., 2015b;
Persichetti et al., 2016; Attipa et al., 2017a; Diakou et al., 2017; Otranto
et al., 2017; Persichetti et al., 2018; Colella et al., 2019; Ebani et al., 2020;
Pereira et al., 2019c, Pereira et al., 2020), western Europe (Ozon et al.,
1998; Pratlong et al., 2004; Pocholle et al., 2012; Richter, Schaarschmidt-Kiener & Krudewig, 2014) and western Asia (Hatam et al., 2010; Dincer
et al., 2017; Karakuş et al., 2019; Asgari et al., 2020; Baneth et al., 2020).

- iii. L. (L.) major in Portugal (Pereira et al., 2020) and Turkey (Paşa et al., 2015).
- iv. L. (L.) mexicana in the USA (Craig et al., 1986; Trainor et al., 2010; Minard et al., 2017) and Venezuela (Rivas et al., 2018).
- v. L. (L.) tropica in western Asia (Paşa et al., 2015; Can et al., 2016; Akhtardanesh et al., 2017).
- vi. L. (L.) venezuelensis in Venezuela (Bonfante-Garrido et al., 1991).
- vii. L. (V.) braziliensis in Brazil (Schubach et al., 2004; da Costa-Val et al., 2020) and French Guiana (Rougeron et al., 2011).

Besides, the DNA of *L. infantum* and putative *L. major/L. donovani* s.l. hybrid parasites were detected in wild cats (*Felis silvestris*) in Spain (Del Río *et al.*, 2014) and in a domestic cat in mainland Portugal (Pereira *et al.*, 2020), respectively.

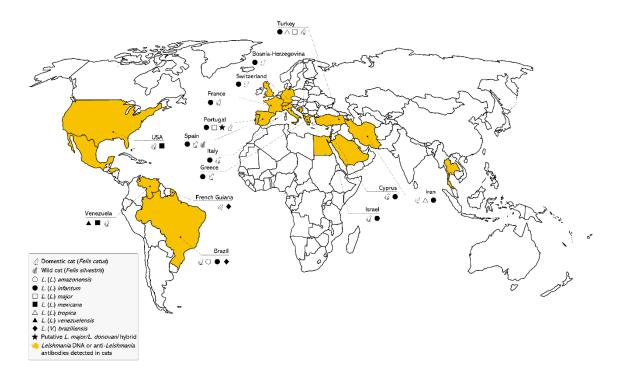

Figure 7. Worldwide distribution of Leishmania infection in cats (Felis sp.) (Author's original).

The proportion of cats infected with or exposed to *Leishmania* has been assessed in several epidemiological studies through parasitological, serological, or molecular methods (Tables 4 and 5). However, reported values vary greatly (from 0 to >70 %) and appear to be influenced by local endemicity, sampling bias and heterogeneity/performance of diagnostic methodologies (mainly cut-off, target gene and sample used for testing).

Country	Study	Sampling year	Species (origin)	No. tested	Method (test, cut-off/target gene)	Sample	% Positive (species) <sup>a</sup>
Albania	(Silaghi et al., 2014)	2008-2010	F. catus (stray)	146	Serological (IFAT, 1:64)	Serum	0.7 (L. infantum)
			· · · ·		Molecular (qPCR, kDNA)	Whole blood	0
Angola	(Lopes et al., 2017)	2014-2016	F. catus (domestic)	102	Serological (DAT, 1:100)	Serum	0
Bosnia and Herzegovina	(Colella et al., 2019)	2017	F. catus (domestic)	5	Serological (IFAT)	Serum	0
Tierzegovina				1 <sup>b</sup>	Molecular (qPCR, kDNA) Molecular (PCR, kDNA) Molecular (qPCR, ITS2)	Whole blood Whole blood Whole blood	20 (Leishmania spp.) 100 (L. infantum) 100 (L. infantum)
Cyprus	(Attipa et al., 2017b)	2014	F. catus (domestic/shelter)	164 174	Serological (ELISA, 32 EU) Molecular (qPCR, kDNA)	Serum Whole blood	4.4 (L. infantum) 2.3 (L. infantum)
Egypt	(Michael et al., 1982)	na	F. catus (stray)	80	Serological (IHA)	Serum	3.8 (Leishmania spp.)
-871	(Morsy <i>et al.</i> , 1988)	na	F. catus (stray)	28	Serological (IHA)	Serum	3.6 (Leishmania spp.)
	(Morsy & Abou el Seoud, 1994)	na	<i>F. catus</i> (domestic/stray)	60	Serological (IHA, 1:32)	Serum	10 ( <i>Leishmania</i> spp.)
Germany	(Schäfer et al., 2021)	2012-2020	F. catus (domestic)	624	Serological (IFAT, 1:64)	Serum	4.0 (Leishmania spp.)
Greece	(Chatzis <i>et al.</i> , 2014a, 2014b)	2009-2011	F. catus (domestic)	100	Parasitological (cytology)	Bone marrow Lymph node Skin	0 0 0
					Serological (ELISA, 0.145)	Serum	1.0 (Leishmania spp.)
					Serological (IFAT, 1:10) Molecular (PCR, kDNA)	Serum Bone marrow	10 (Leishmania spp.) 16.0 (L. infantum)
						Whole blood	13.0 ( <i>L. infantum</i> )
				99 96	Molecular (PCR, kDNA)	Skin Conjunctival swab	13.1 ( <i>L. infantum</i> ) 3.1 ( <i>L. infantum</i> )
	(Diakou <i>et al.</i> , 2017)	2015	F. catus (stray)	96 148	Serological (IFAT, 1:80)	Serum	6.1 (L. infantum)
	(Diakou <i>ei ui.</i> , 2017)	2015	r. caus (suay)	140	Molecular (nPCR, SSU)	Whole blood	6.1 ( <i>L. infantum</i> ) 6.1 ( <i>L. infantum</i> )
	(Diakou, Papadopoulos & Lazarides, 2009)	na	F. catus (stray)	284	Serological (ELISA)	Serum	3.9 ( <i>Leishmania</i> spp.)
	(Morelli <i>et al.</i> , 2020)	na	F. catus	153	Serological (IFAT, 1:80)	Serum	2.0 (L. infantum)
Iran	(Mohebali et al., 2017)	2013-2015	F. catus (stray)	103 4 <sup>b</sup>	Serological (DAT, 1:320) Parasitological (cytology)	Serum Liver Spleen	3.9 (L. infantum) 25.0 (L. infantum) 25.0 (L. infantum)

Table 4. Epidemiological studies on the frequency of Leishmania infection in cats (Felis spp.) in the Old World.

			4 <sup>b</sup>	Parasitological (culture)	Liver Spleen	0
			1 <sup>b</sup>	Molecular (nPCR, ITS2)	Liver Spleen	100 (L. infantum) 100 (L. infantum)
(Akhtardanesh et al., 2020)	2016	F. catus (stray)	180	Molecular (nPCR, kDNA)	Whole blood	13.9 (L. infantum)
(Asgari et al., 2020)	2016-2018	F. catus (stray)	174	Serological (DAT, 1:100)	Serum	17.2 ( <i>L. infantum</i> )
				Serological (ELISA) Molecular (nPCR, kDNA)	Serum Buffy coat	27.6 (L. infantum) 20.7 (L. infantum)
(Sarkari et al., 2009)	na	F. catus (stray)	40	Serological (DAT, 1:20)	Serum	20.7 (L. infantum) 20 (L. infantum)
(Surkuri et u., 2009)	nu	r. canas (stray)	10	Serological (IFAT, 1:10)	Serum	25.0 ( <i>L. infantum</i> )
(Hatam et al., 2010)	na	F. catus (stray)	40	Parasitological (cytology)	Liver	2.5 (Leishmania spp.)
(					Spleen	2.5 ( <i>Leishmania</i> spp.)
				Parasitological (culture)	Liver	7.5 (Leishmania spp.)
					Spleen	2.5 (Leishmania spp.)
				Molecular (PCR, kDNA	Liver	7.5 (L. infantum)
				х -	Spleen	5.0 (L. infantum)
(Fatollahzadeh et al., 2016)	na	F. catus (stray)	65	Parasitological (cytology)	Liver	0
					Spleen	0
				Parasitological (culture)	Liver	0
				<b>-</b>	Spleen	0
				Serological (DAT, 1:320)	Serum	23.1 (L. infantum)
				Molecular (PCR, kDNA)	Spleen	0
(Akhtardanesh et al., 2017)	na	F. catus (stray)	60	Serological (ELISA)	Serum	6.7 (L. infantum)
				Molecular (nPCR, 7SL RNA)	Whole blood	16.7 (L. infantum)
						1.7 ( <i>L. tropica</i> )
(Otranto et al., 2019)	2008	F. catus (stray)	207	Molecular (qPCR, kDNA)	Whole blood	0
(Nasereddin, Salant &	1999-2000	F. catus (domestic/stray)	104	Serological (ELISA)	Serum	6.7 (L. infantum)
Abdeen, 2008)	2010	= /11			â	<b></b>
(Baneth et al., 2020)	2018	F. catus (shelter)	67	Serological (ELISA, 0.4)	Serum	75.0 ( <i>L. infantum</i> )
				Molecular (qPCR, kDNA)	Whole blood	16.0 ( <i>L. infantum</i> )
				Molecular (HRMPCR, ITS1)	Whole blood	0
	2002 2004		202		a	160(1.16)
(Vita <i>et al.</i> , 2005)	2002-2004	F. catus (domestic/stray)	203 11 <sup>b</sup>	Serological (IFAT, 1:40)	Serum	16.3 ( <i>L. infantum</i> )
			115	Molecular (PCR)	Lymph node	100 (L. infantum)
(2 - 1 - 1 - 1 - 2012)	2008 2010	E entre (street)	233	Samala at a 1 (IEAT 1.40)	Whole blood	45.5 ( <i>L. infantum</i> )
(Spada et al., 2013)	2008-2010	F. catus (stray)	233	Serological (IFAT, 1:40)	Serum Whole blood	25.3 (L. infantum) 0
(Morganti et al., 2019)	2010-2016	F. catus (shelter/stray)	286	Molecular (qPCR, kDNA) Serological (IFAT, 1:40)	Serum	0 9.1 ( <i>L. infantum</i> )
(Worganii <i>et al.</i> , 2019)	2010-2010	F. calus (shellel/stray)	280	Molecular (nPCR, SSU)	Buffy coat	9.1 (L. injanium)
				wolceulai (IIFCK, SSU)	Conjunctival swab	0 15.7 (L. infantum)
(Dedola et al., 2018)	2011-2013	F. catus (domestic)	90	Serological (IFAT, 1:40)	Serum	10 (L. infantum)
(Deciona er un., 2010)	2011-2013	r. canas (domestic)	20	Molecular (nPCR, ITS)	Whole blood	5.5 ( <i>L. infantum</i> )
(Veronesi et al., 2016)	2011-2014	F. silvestris (wild)	21	Molecular (gPCR, <i>COII</i> )	Spleen	0
(					-r	-

Iraq

Israel

Italy

### CHAPTER 1

General introduction

(Persichetti et al., 2016)	2012-2013	F. catus (domestic)	42	Serological (IFAT, 1:80)	Serum	2.4 (L. infantum)
				Molecular (qPCR, kDNA)	Whole blood	7.1 ( <i>L. infantum</i> )
(Persichetti et al., 2018)	2012-2013	F. catus (domestic)	197	Parasitological (cytology)	Whole blood	0
				Serological (IFAT, 1:80)	Serum	9.6 (L. infantum)
				Molecular (qPCR, kDNA)	Conjunctival swab	1.5 (L. infantum)
			181	Molecular (qPCR, kDNA)	Lymph node	1.7 (L. infantum)
			143	Molecular (qPCR, kDNA)	Urine	2.1 (L. infantum)
			197	Molecular (qPCR, kDNA)	Oral Swab	1.5 (L. infantum)
					Whole blood	2.0 (L. infantum)
(Spada et al., 2016)	2014	F. catus (stray)	90	Serological (IFAT, 1:40)	Serum	30 (L. infantum)
				Molecular (qPCR, kDNA)	Conjunctival swab	0
					Lymph node	1.1 ( <i>L. infantum</i> )
					Whole blood	1.1 (L. infantum)
(Brianti et al., 2017)	2015	F. catus (domestic)	159	Serological (IFAT, 1:80)	Serum	9.4 (L. infantum)
				Molecular (qPCR, kDNA)	Conjunctival swab	3.8 (L. infantum)
					Whole blood	7.5 (L. infantum)
(Otranto <i>et al.</i> , 2017)	2015-2016	F. catus (domestic)	330	Serological (IFAT, 1:40)	Serum	25.7 (L. infantum)
(,,				Molecular (qPCR, kDNA)	Conjunctival swab	1.8 (L. infantum)
				(1 - ) )	Whole blood	2.1 (L. infantum)
(Abbate et al., 2019)	2015-2017	F. silvestris (wild)	11	Molecular (qPCR, kDNA)	Lymph	0
				(1 - , , , , ,	node/skin/spleen	
(Priolo et al., 2019)	2016-2017	F. catus (domestic/stray)	66	Serological (ELISA)	Serum	17.0 (L. infantum)
× · · ·				Serological (IFAT, 1:80)	Serum	14.0 (L. infantum)
				Molecular (qPCR, kDNA)	Whole blood	4.0 (L. infantum)
(Spada et al., 2020)	2016-2018	F. catus (stray)	102	Serology (IFAT, 1:80)	Serum	4.9 (L. infantum)
			117	Molecular (qPCR, kDNA)	Conjunctival swab	0
			115	Molecular (qPCR, kDNA)	Lymph node	4.3 (L. infantum)
			109	Molecular (qPCR, kDNA)	Whole blood	0
(Urbani et al., 2020)	2017	F. catus (domestic)	152	Serological (IFAT, 1:80)	Serum	11.8 (L. infantum)
			150	Molecular (qPCR, kDNA)	Conjunctival swab	0
					Hair	0.7 ( <i>L. infantum</i> )
			146	Molecular (qPCR, kDNA)	Whole blood	0
(Iatta et al., 2019)	2017-2018	F. catus (domestic)	2659	Serological (IFAT, 1:80)	Serum	3.3 (L. infantum)
				Molecular (qPCR, kDNA)	Whole blood	0.8 (L. infantum)
(Ebani et al., 2020)	2018-2019	F. catus (stray)	85	Serological (IFAT)	Serum	2.4 (Leishmania spp.)
				Molecular (PCR, SSU)	Blood <sup>c</sup>	5.9 (Leishmania spp.)
(Persichetti et al., 2017)	2013	na	76	Serological (ELISA, 40 EU)	Serum	2.6 (L. infantum)
				Serological (IFAT, 1:80)	Serum	17.1 (L. infantum)
				Serological (WB)	Serum	18.4 (L. infantum)
			21 <sup>b</sup>	Serological (ELISA, 40 EU)	Serum	100 (L. infantum)
				Serological (IFAT, 1:80)	Serum	95.2 (L. infantum)
				Serological (WB)	Serum	100 (L. infantum)
(Poli et al., 2002)	na	F. catus (domestic)	110	Serological (IFAT, 1:80)	Serum	0.9 (Leishmania spp.)
(Morelli et al., 2019)	na	F. catus (domestic)	167	Serological (IFAT, 1:80)	Serum	3.0 ( <i>L. infantum</i> )
(Morelli et al., 2020)	na	F. catus	116	Serological (IFAT, 1:80)	Serum	4.3 (L. infantum)
				-		

Portugal	(Duarte <i>et al.</i> , 2010) (Maia, Nunes & Campino, 2008)	2003-2005 2004	F. catus (stray) F. catus (stray)	180 20	Serology (IFAT, 1:40) Serological (IFAT, 1:64)	Serum Serum	0.6 ( <i>L. infantum</i> ) 0
	2008)			23	Molecular (PCR, ITS1)	Blood on filter paper	30.4 (Leishmania spp.)
				25	Molecular (PCR, kDNA)	Blood on filter paper	30.4 ( <i>Leishmania</i> spp.)
				4 <sup>b</sup>	Molecular (PCR-RFLP, ITS1)	Blood on filter paper	100 (L. infantum)
	(Cardoso et al., 2010)	2004-2008	F. catus (domestic)	316	Serological (DAT, 1:100)	Serum	1.9 ( <i>L. infantum</i> )
	(				Serological (ELISA)	Serum	2.8 (L. infantum)
	(Maia et al., 2010)	2007-2008	F. catus (domestic/stray)	76	Serological (IFAT, 1:64)	Serum	1.3 ( <i>Leishmania</i> spp.)
	(			138	Molecular (PCR, kDNA)	Whole blood	20.3 ( <i>L. infantum</i> )
	(Maia et al., 2015a)	2011-2014	F. catus (domestic/stray)	271	Serological (DAT, 1:100)	Serum	3.7 (L. infantum)
	(Maia <i>et al.</i> , 2014)	2012-2013	F. catus (domestic/stray)	649	Molecular (nPCR, SSU)	Whole blood	9.9 (Leishmania spp.)
	(Pereira <i>et al.</i> , 2019a, 2019b, 2020)	2017-2018	<i>F. catus</i> (domestic/ shelter/stray)	373	Serological (IFAT, 1:64)	Serum	1.6 ( <i>Leishmania</i> spp.)
	_0_0)			465	Molecular (nPCR, SSU)	Buffy coat	5.4 (Leishmania spp.)
				25 <sup>b</sup>	Molecular (nPCR, $cvtB$ )	Buffy coat	12.0 ( <i>L. donovani</i> s.l.)
						<b>y</b>	4.0 (L. major)
							4.0 (L. major/L. donovani
							s.1.) <sup>f</sup>
					Molecular (PCR, g6pdh)	Buffy coat	4.0 (L. donovani s.l.)
					Molecular (nPCR, hsp70)	Buffy coat	12.0 (L. donovani s.1.)
							4.0 ( <i>L. major/L. donovani</i> s.1.) <sup>f</sup>
					Molecular (nPCR, ITS)	Buffy coat	12.0 ( <i>L. donovani</i> s.l.) 4.0 ( <i>L. major</i> )
	(Neves et al., 2020)	2018-2019	F. catus (domestic)	141	Serological (DAT, 1:100)	Serum	0
	(Vilhena et al., 2013)	na	F. catus (domestic)	320	Molecular (qPCR, kDNA)	Whole blood	0.3 ( <i>L. infantum</i> )
			× ,				
Portugal/Spain	(Mesa-Sanchez et al., 2020)	2015-2020	F. catus (domestic) <sup>g</sup>	173	Molecular (nPCR, SSU)	Whole blood	0
Qatar	(Lima et al., 2019)	2016-2018	F. catus (domestic/stray)	79	Molecular (qPCR, kDNA)	Whole blood/on dried	1.3 (Leishmania spp.)
Quim	(Elilla el al., 2017)	2010 2010	r. cuius (doniesile/strug)	.,	Molecular (qr eft, kbr(r))	spot	1.5 (Ecisiniana spp.)
						spor	
Saudi Arabia	(Morsy, Aldakhil & el- Bahrawy, 1999)	na	F. margarita (wild)	10	Parasitological (cytology)	Liver	20 (Leishmania spp.)
	2 and (19, 1999)					Spleen	40 (Leishmania spp.)
					Serological (IHA, 1:64)	Serum	40 ( <i>Leishmania</i> spp.)
Spain	(Del Río <i>et al.</i> , 2014)	2001-2006	Felis silvestris (wild)	4	Molecular (qPCR, kDNA)	Liver and/or spleen	25.0 (L. infantum)
Srum	(2011000000, 2011)	2001 2000	· eus surestris (mild)	1 <sup>b</sup>	Molecular (PCR, ITS2)	Liver and/or spleen	100 (L. infantum)
	(Martín-Sánchez et al., 2007)	2003-2004	F. catus (domestic)	183	Serological (IFAT, 1:40)	Serum	28.3 (Leishmania spp.)
	(		()		Molecular (PCR-ELISA,	Whole blood	25.7 ( <i>L. infantum</i> )
					kDNA)		· · · ·

### CHAPTER 1

General introduction

			7 <sup>b</sup>	Parasitological (culture)	Leucoconcentrate	0 (2.0 (L.:
(Ayllón et al., 2008)	2005-2006	F. catus (domestic)	233	Parasitological (cytology) Serological (IFAT, 1:100)	Leucoconcentrate Serum	42.9 (Leishmania spp.) 1.3 (L. infantum)
$(A x^{11} \delta n \ s \epsilon \ s l \ 2012)$	2005 2009	E astus (domestic/stress)	680	Molecular (PCR, kDNA) Serological (IFAT, 1:50)	Whole blood Serum	0.4 ( <i>L. infantum</i> ) 3.7 ( <i>L. infantum</i> )
(Ayllón et al., 2012)	2005-2008	F. catus (domestic/stray)	080	Molecular (PCR, kDNA)	Whole blood	0.6 (L. infantum)
(Tabar <i>et al.</i> , 2008)	2006	F. catus (domestic)	100	Molecular (qPCR, kDNA)	Whole blood	3.0 ( <i>L. infantum</i> )
(Sherry et al., 2011)	2008	F. catus (shelter)	105	Serological (ELISA)	Serum	13.2 (L. infantum)
			104	Molecular (qPCR, kDNA)	Whole blood	8.7 (L. infantum)
(Millán et al., 2011)	2008-2009	F. catus (stray)	83	Serological (WB)	Serum	15.7 ( <i>L. infantum</i> )
			73 14 <sup>b</sup>	Molecular (PCR, kDNA)	Blood and/or spleen	25.6 ( <i>L. infantum</i> )
			14"	Molecular (PCR-RFLP, kDNA)	Blood and/or spleen	100 (L. infantum)
(Miró et al., 2014)	2012-2013	F. catus (stray)	346	Serological (IFAT, 1:100)	Serum	3.2 (L. infantum)
			57 <sup>d</sup>	Molecular (nested-PCR, ITS1)	Whole blood	0
				Molecular (nested-PCR, SSU)	Whole blood	0
(Risueño et al., 2018)	2013-2015	F. silvestris (wild)	2	Molecular (qPCR, kDNA)	Skin	50 (L. infantum)
	2014 2015		215		Other organs <sup>e</sup>	0
(Marenzoni <i>et al.</i> , 2018)	2014-2015 2014-2017	F. catus (domestic)	31 <sup>g</sup> 249	Molecular (PCR, kDNA) Serological (IFAT, 1:100)	Whole blood Serum	0 4.8 (L. infantum)
(Montoya <i>et al.</i> , 2018a)	2014-2017	F. catus (stray)	249	Molecular (PCR, ITS)	Skin/whole blood	$\begin{array}{c} 4.8 \ (L. \ infantum) \\ 0 \end{array}$
(Priolo <i>et al.</i> , 2019)	2016-2017	F. catus (domestic/stray)	113	Serological (ELISA)	Serum	0 7.0 (L. infantum)
(11010 cr u., 2017)	2010 2017	1. cuius (domestic/stray)	115	Serological (IFAT, 1:80)	Serum	19.0 ( <i>L. infantum</i> )
				Molecular (qPCR, kDNA)	Whole blood	5.0 (L. infantum)
(Villanueva-Saz et al., 2021)	2020	F. catus (stray)	114	Serological (ELISA, 13 EU)	Serum	16.7 (L. infantum)
(Solano-Gallego et al., 2007)	na	F. catus (domestic/stray)	445	Serological (ELISA-IgG, 53 EU)	Serum	5.3 (L. infantum)
				Serological (ELISA-Prot A, 44 EU)	Serum	6.3 (L. infantum)
(Alcover et al., 2020)	na	F. catus (wild)	1	Molecular (qPCR, kDNA)	Liver	100 (Leishmania spp.)
					Skin	100 (Leishmania spp.)
			•		Spleen	100 (Leishmania spp.)
(Miró <i>et al.</i> , 2011)	na	F. catus (breeding)	20	Serological (IFAT, 1:100)	Serum	15.0 ( <i>L. infantum</i> )
(Moreno $et al., 2014$ ) (Moreno $et al., 2018$ b)	na	<i>F. catus</i> (stray) <i>F. catus</i> (stray)	43	Serological (IFAT, 1:50) Serological (IFAT, 1:100)	Serum Serum	4.3 ( <i>L. infantum</i> )
(Montoya <i>et al.</i> , 2018b)	na	F. calus (stray)		Serological (IFA1, 1:100)	Serum	0
(Sukmee et al., 2008)	2006	F. catus	15	Serological (DAT; 1:100)	Serum	60 (Leishmania spp.)
			9 <sup>b</sup>	Molecular (PCR, ITS1)	Whole blood	0
	2012	- / · · ·		Molecular (PCR, kDNA)	Whole blood	0
(Junsiri et al., 2017)	2013	F. catus (domestic)	250	Serological (ELISA, 0.2)	Serum	5.6 (L. infantum)
(Kanakaan at al. 2007)		-	5	Molecular (PCR, kDNA)	Whole blood	0 (Leichwanis and )
(Kongkaew et al., 2007)	na	na	5 1 <sup>b</sup>	Serological (DAT, 1:100) Molecular (PCR)	Serum Whole blood	20 ( <i>Leishmania</i> spp.) 0
			1	molecular (i City)	more brood	U U
(Dincer et al., 2015)	2013	F. catus (domestic/shelter)	22	Molecular (nPCR, kDNA)	Whole blood	4.5 (L. infantum)

Thailand

Turkey

	(Karakuş <i>et al.</i> , 2019)	2014 2015 2016	F. catus (stray)	5 8 6	Molecular (nPCR, SSU) Molecular (qPCR, ITS1) Molecular (qPCR, ITS1)	Conjunctival swab Conjunctival swab Conjunctival swab	0 12.5 (L. infantum) 0
	(Dincer et al., 2016)	2015	F. catus (domestic/shelter)	50	Molecular (nPCR, kDNA)	na	0
	(Dinçer et al., 20121)	na	F. catus (domestic)	1	Serological (IFAT)	Serum	0
	(Paşa et al., 2015)	na	F. catus (domestic)	147	Molecular (qPCR, ITS1)	Whole blood	2.7 (L. major)
							8.8 (L. tropica)
					Molecular (qPCR, hsp70)	Whole blood	2.0 (L. major)
							2.7 (L. tropica)
							2.7 (Leishmania spp.)
	(Can et al., 2016)	na	F. catus (shelter)	1101	Serological (ELISA)	Serum	10.8
					Serological (IFAT, 1:40)	Serum	15.2
					Molecular (qPCR, ITS1)	Whole blood	0.1 ( <i>L. tropica</i> )
					Molecular (nPCR, kDNA)	Whole blood	0.1 ( <i>L. infantum</i> )
							0.5 (L. tropica)
UK	(Persichetti et al., 2017)	2013	F. catus	64	Serological (ELISA, 40 EU)	Serum	1.6 (L. infantum)
					Serological (IFAT, 1:80)	Serum	0
					Serological (WB)	Serum	3.1 (L. infantum)
Uzbekistan	(Kovalenko et al., 2011)	na	F. catus	1	Serological (ELISA)	Serum	0

<sup>a</sup> Species defined according to the original study; <sup>b</sup> previously identified as positive by another test; <sup>c</sup> DNA extracted from the sediment obtained after centrifugation of the blood samples; <sup>d</sup> Seropositive for *L. infantum* and/or for feline retrovirus (feline leukemia virus and/or feline immunodeficiency virus); <sup>e</sup> not specified; <sup>f</sup> putative hybrid; <sup>g</sup> cats eligible for blood donation.

Abbreviations: COII, cytochrome oxidase II; cytB, cytochrome b; DAT, direct agglutination test; ELISA, enzyme-linked immunosorbent assay; EU, ELISA units; F., Felis; g6pdh, glucose-6-phosphate dehydrogenase; HRMPCR, high resolution melt PCR; hsp70, heat-shock protein 70; IFAT, immunofluorescence antibody test; IgG, Immunoglobulin G; IHA, indirect hemagglutination; ITS, internal transcriber spacers; ITS1, internal transcriber spacer 1; ITS2, internal transcriber spacer 2; kDNA, kinetoplast minicircle DNA; L., Leishmania; na, not available; nPCR, nested-PCR; PCR, one-step PCR (polymerase chain reaction); Prot A, Protein A; qPCR, real-time PCR; RFLP, restriction fragment length polymorphism; s.l., sensu lato; SSU, small subunit ribosomal DNA; WB, western blot.

Country	Study	Sampling year	Species (origin)	No. tested	Method (test, cut-off/target gene)	Sample	% Positive (species) <sup>a</sup>
Brazil	(de Matos <i>et al.</i> , 2018)	2004-2014	F. catus	679	Serological (ELISA)	Serum	43.4 (Leishmania spp.)
Diali	(de Maios et al., 2010)	2004 2014	1. cams	017	Serological (IFAT, 1:40)	Serum	15.8 (Leishmania spp.)
	(Figueiredo et al., 2009)	2005	F. catus (domestic)	43	Serological (ELISA)	Serum	2.4 ( <i>Leishmania</i> spp.)
	(1 Iguenedo er un, 2003)	2005	r: caras (domestic)	15	Serological (IFAT, 1:40)	Serum	0.0
	(Coelho <i>et al.</i> , 2011a)	2007-2009	F. catus	70	Serological (ELISA)	Serum	4.2 (Leishmania spp.)
	(Coomo er un, 2011u)	2007 2009	1. cams	10	Serological (IFAT, 1:40)	Serum	0.0 ( <i>Leishmania</i> spp.)
	(Vides et al., 2011)	2008-2009	F. catus	55	Parasitological (cytology)	Bone marrow	12.7 (Leishmania spp.)
	(11des et al., 2011)	2000 2007	1. Canab	55	i ulusitologicui (cytology)	Liver	3.6 ( <i>Leishmania</i> spp.)
						Lymph node	5.5 ( <i>Leishmania</i> spp.)
						Spleen	7.3 ( <i>Leishmania</i> spp.)
					Parasitological (IHC)	Skin	16.4 ( <i>Leishmania</i> spp.)
					Serological (ELISA, 0.277)	Serum	25.4 ( <i>Leishmania</i> spp.)
					Serological (IFAT, 1:40)	Serum	10.9 (Leishmania spp.)
				3	Molecular (qPCR, gp63)	Whole blood	100.0 ( <i>L. chagasi</i> )
	(Cardia et al., 2013)	2010	F. catus (shelter/stray)	386	Serological (IFAT, 1:40)	Serum	0.5 ( <i>Leishmania</i> spp.)
	(Silva <i>et al.</i> , 2014)	2010	<i>F. catus</i> (domestic/shelter)	153	Serological (ELISA)	Serum	3.9 (L. infantum)
	(de Sousa Oliveira <i>et al.</i> ,	2010	F. catus	52	Molecular (PCR, kDNA)	Conjunctival swab	13.5 (Leishmania spp.)
	(de Sousa Onvena er ur., 2015)	2012	r. caus	52	Molecular (I CR, RDIVA)	Conjunctival swab	15.5 (Leisnnania spp.)
	(de Sousa <i>et al.</i> , 2014)	2013	F. catus (domestic/stray)	151	Serological (IFAT, 1:40)	Serum	6.6 (L. infantum)
	(Metzdorf <i>et al.</i> , 2017)	2013-2014	<i>F. catus</i> (domestic/shelter)	100	Parasitological (cytology)	Bone marrow	4.0 ( <i>Leishmania</i> spp.)
	(110120011 01 01., 2017)	2013 2011	r: caras (domestic/sherter)	100	f utustiologicui (cytology)	Lymph node	4.0 ( <i>Leishmania</i> spp.)
						Whole blood	4.0 ( <i>Leishmania</i> spp.)
					Molecular (PCR-RFLP,	Bone marrow	6.0 ( <i>L. infantum</i> )
					kDNA)	Done mariow	0.0 (E. injunium)
						Lymph node	3.0 (L. infantum)
						Whole blood	4.0 ( <i>L. infantum</i> )
	(Leonel et al., 2020)	2014	F. catus (shelter)	94	Serological (ELISA)	Serum	31.9 (Leishmania spp.)
	(,,)		()		Serological (IFAT, 1:40)	Serum	29.8 (Leishmania spp.)
					Molecular (PCR, kDNA)	Conjunctival swab	0.0
						Whole blood	0.0
	(Marcondes et al., 2018)	2014-2015	F. catus (domestic/shelter)	50 <sup>b</sup>	Parasitological (cytology)	Bone marrow	14.0 (Leishmania spp.)
	(,,,		()		Molecular (qPCR, kDNA)	Bone marrow	86.0 (L. infantum)
						Whole blood	72.0 ( <i>L. infantum</i> )
	(Rocha et al., 2019)	2016-2017	F. catus (domestic)	105	Serological (IFAT, 1:40)	Serum	30.5 ( <i>L. infantum</i> )
	· · · · · · · · · · · · · · · · · · ·		······,	'	Molecular (PCR, CH1)	Whole blood	2.9 ( <i>L. infantum</i> )
					Molecular (PCR, ITS1)	Whole blood	5.7 (L. infantum)
	(Pedrassani et al., 2019)	2017	F. catus (domestic)	30	Serological (IFAT, 1:80)	Serum	6.6 (L. infantum)
	(		()		Molecular (PCR, kDNA)	Whole blood	0.0 0.0
	(Berenguer et al., 2020)	2017	F. catus (domestic)	128	Molecular (PCR, kDNA)	Conjunctival swab	0.0
	(_ stengaet et an, 2020)	_017				Whole blood	0.8 ( <i>L. infantum</i> )

Table 5. Epidemiological studies on the frequency of *Leishmania* infection in cats (*Felis* spp.) in the New World.

(Bezerra et al., 2019)	2017-2018	F. catus (domestic)	91	Molecular (PCR, kDNA) Serological (IFAT, 1:40) Molecular (PCR, kDNA)	Lymph node Serum Whole blood	33.3 ( <i>L. infantum</i> ) 15.4 ( <i>Leishmania</i> spp.) 0.0
(da Silva et al., 2008)		F. catus (domestic)	8	Molecular (PCR, kDNA) Serological (IFAT, 1:40)	Serum	25.0 (Leishmania spp.)
(da Silva <i>el al.</i> , 2008)	na	F. calus (domestic)	8 3	Molecular (multiplex PCR,	Whole blood	66.7 ( <i>Leishmania</i> spp.)
				kDNA)		
			2 <sup>b</sup>	Molecular (DB)	Whole blood	100 (L. chagasi)
(Bresciani et al., 2010)	na	F. catus (domestic)	283	Parasitological (cytology)	Lymph node	0.7 (Leishmania spp.)
				Serological (IFAT, 1:40)	Serum	0.0
(da Silveira Neto et al., 2011)	na	F. catus (shelter)	130	Serological (CAG-ELISA, 0.449)	Serum	23.0 (Leishmania spp.)
				Serological (FML-ELISA, 0.215)	Serum	13.3 (Leishmania spp.)
				Serological (rK39-ELISA, 0.347)	Serum	15.9 (Leishmania spp.)
(Coelho et al., 2011b)	na	F. catus (domestic)	52	Parasitological (cytology)	Bone marrow	0.0
					Lymph node	3.8 (Leishmania spp.)
					Spleen	0.0
				Molecular (PCR, kDNA)	Bone marrow	0.0
					Lymph node	3.8 (L. chagasi)
					Spleen	1.9 (L. chagasi)
(Sobrinho et al., 2012)	na	F. catus (shelter/stray)	302	Parasitological (Cytology)	Bone marrow	7.0 (Leishmania spp.)
		· · · · · ·			Lymph node	7.9 (Leishmania spp.)
				Serological (ELISA, 0.301)	Serum	13.0 (Leishmania spp.)
				Serological (IFAT, 1:40)	Serum	4.6 (Leishmania spp.)
			5 <sup>b</sup>	Molecular (qPCR, gp63)	Whole blood	100 (L. infantum)
(de Morais et al., 2013)	na	F. catus (domestic)	5	Molecular (qPCR, kDNA)	Whole blood	80.0 (L. infantum)
				Molecular (PCR, kDNA)	Whole blood	80.0 (L. infantum)
(Braga et al., 2014)	na	F. catus (domestic)	50	Serological (IFAT, 1:40)	Serum	4.0 (Leishmania spp.)
(Braga, Langoni & Lucheis, 2014)	na	F. catus	100	Parasitological (culture)	Whole blood	2.0 (Leishmania spp.)
				Serological (IFAT, 1:40)	Serum	15.0 (Leishmania spp.)
				Molecular, PCR, kDNA)	Whole blood	0.0
(Oliveira et al., 2015)	na	F. catus (domestic)	443	Serological (DAT, 1:40)	Serum	5.6 (Leishmania spp.)
				Serological (IFAT, 1:40)	Serum	4.1 (Leishmania spp.)
(Benassi et al., 2017)	na	F. catus (domestic/stray)	108	Molecular (PCR, kDNA)	Conjunctival swab	1.9 (Leishmania spp.)
					Whole blood	0.0
				Molecular (qPCR, kDNA)	Conjunctival swab	1.9 (Leishmania spp.)
					Whole blood	0.0
			2 <sup>b</sup>	Molecular (PCR, ITS1)	Conjunctival swab	50.0 (L. infantum)
(Coura et al., 2018)	na	F. catus (shelter)	100	Parasitological (cytology)	Bone marrow	0.0
				Parasitological (culture)	Bone marrow	0.0
				Serological (IFAT, 1:40)	Serum	54.0 (Leishmania spp.)
			54 <sup>b</sup>	Molecular (PCR, kDNA)	Bone marrow/skin	0.0
(da Costa-Val et al., 2020)	na	F. catus (domestic)	64	Serological (ELISA, 0.955)	Serum	29.8 (Leishmania spp.)
			64	Molecular (PCR, kDNA)	Conjunctival swab	6.3 (Leishmania spp.)

General introduction

				64 8 <sup>b</sup>	Molecular (PCR, kDNA) Molecular (PCR-RFLP, ITS1)	Oral swab Conjunctival swab Oral swab	4.7 (Leishmania spp.) 12.5 (L. infantum) 37.5 (L. infantum) 12.5 (L. braziliensis)
Honduras	(Mccown & Grzeszak, 2010)	na	F. catus (stray)	12	Serological (IFAT, 1:32)	Serum	25.0 (L. donovani)
Mexico	(Longoni et al., 2012)	2008-2009	F. catus (stray)	95	Serological (ELISA-H)	Serum	5.3 (L. baziliensis) 13.7 (L. infantum) 1.1 (L. mexicana)
					Serological (ELISA-SODe)	Serum	11.6 ( <i>L. baziliensis</i> ) 22.1 ( <i>L. infantum</i> ) 10.5 ( <i>L. mexicana</i> )
					Serological (WB)	Serum	10.5 ( <i>L. baziliensis</i> ) 20.0 ( <i>L. infantum</i> ) 10.5 ( <i>L. mexicana</i> )
Venezuela	(Viettri et al., 2018)	na	na	5	Molecular (nested-PCR, ITS1) Molecular (nPCR, <i>SSU</i> - rDNA)	Blood on filter paper Blood on filter paper	20.0 ( <i>Leishmania</i> spp.) 20.0 ( <i>Leishmania</i> spp.)
	(Rivas et al., 2018)		F. catus (domestic/stray)	6	Parasitological (cytology)	Skin lesions	66.7 (Leishmania spp.)
				5	Parastiological (histology)	Skin lesions	80.0 (Leishmania spp.)
				5	Parasitological (IHC)	Skin lesions	100 (Leishmania spp.)
				30	Serological (ELISA, 15.3 EU)	Serum	6.7 (L. braziliensis)
					Serological (ELISA, 15.3 EU)	Serum	6.7 ( <i>L. infantum</i> )
					Serological (WB)	Serum	33.3 (L. braziliensis)
					Serological (WB)	Serum	33.3 (L. infantum)
				31	Molecular (qPCR, kDNA)	Whole blood	9.7 (Leishmania spp.)
				5	Molecular (qPCR, kDNA)	Skin lesions	100 (Leishmania spp.)
				. 1	Molecular (qPCR, ITS1)	Skin lesions	40.0 ( <i>L. mexicana</i> )
				2 <sup>b</sup>	Molecular (PCR-RFLP, ITS1)	Skin lesions	50.0 ( <i>L. mexicana</i> )
	(Paniz Mondolfi et al., 2019)	na	na	12	Molecular (nPCR, <i>cytB</i> )	Skin lesions	83.3 ( <i>L. mexicana</i> )
							16.7 (Leishmania spp.)

<sup>a</sup> Species defined according to the original study; <sup>b</sup> previously identified as positive by another test, <sup>c</sup> cats with lymphadenomegaly.

Abbreviations: CAG, crude antigen; CH1, chitinase; *cytB*, cytochrome b; DAT, direct agglutination test; DB, dot blot; ELISA, enzyme-linked immunosorbent assay; EU, ELISA units; *F.*, *Felis*; FML, fucose–mannose ligand; *gp63*, metalloprotease gp63; H, total parasite extract; IFAT, immunofluorescence antibody test; IHC, immunohistochemistry; ITS1, internal transcriber spacer 1; kDNA, kinetoplast minicircle DNA; *L., Leishmania*; na, not available; nPCR, nested-PCR; PCR, one-step PCR (polymerase chain reaction); qPCR, real time-PCR; RFLP, restriction fragment length polymorphism; rK39, recombinant K39; SODe - superoxide dismutase excreted; SSU, small subunit ribosomal DNA; WB, western blot.

Specific antibodies or *Leishmania* DNA have been mostly detected in domestic cats living in endemic areas of South America, the Mediterranean Region and western Asia. Some studies also suggest that wild cats from Spain (Del Río *et al.*, 2014; Risueño *et al.*, 2018) and sand cats (*Felis margarita*) from Saudi Arabia (Morsy, Aldakhil & el-Bahrawy, 1999) are frequently exposed to *Leishmania* infection.

In non-endemic countries, as seen in dogs, feline *Leishmania* infection has been particularly associated with cats travelling to or rehomed from southern Europe and Brazil (Rüfenacht *et al.*, 2005; Richter, Schaarschmidt-Kiener & Krudewig, 2014; Maia & Cardoso, 2015; Schäfer *et al.*, 2021). Also, antibodies to *Leishmania* were detected in three domestic cats living in the United Kingdom, but in all cases, the travel and clinical history were unknown (Persichetti *et al.*, 2017).

Although blood transfusion is regarded as a probable non-vector-borne transmission pathway of *Leishmania* in cats, no feline infection cases by this parasite (screened by PCR) were identified among eligible blood donors (Marenzoni *et al.*, 2018; Mesa-Sanchez *et al.*, 2020).

Several factors have been highlighted as possibly associated with Leishmania infection in cats based on univariate analysis, including old age (Akhtardanesh et al., 2017; Junsiri et al., 2017; Morganti et al., 2019; Asgari et al., 2020), male sex (Cardoso et al., 2010; Sobrinho et al., 2012; Montoya et al., 2018a; Asgari et al., 2020; Latrofa et al., 2020), non-neutered status (Otranto et al., 2017; Latrofa et al., 2020), presence of clinical or clinicopathological abnormalities (such as crusting skin lesions, leukopaenia, increase in alanine aminotransferase [ALT] levels, lymphadenomegaly, lymphocytosis and neutrophilia) (Ayllón et al., 2008; Sherry et al., 2011; Sobrinho et al., 2012; Spada et al., 2013; Akhtardanesh et al., 2017; Otranto et al., 2017; Latrofa et al., 2020), concomitant infections (such as feline coronavirus [FCoV], feline immunodeficiency virus [FIV], feline leukaemia virus [FeLV] and Toxoplasma gondii) (Sherry et al., 2011; Sobrinho et al., 2012; Spada et al., 2013, 2016; Montoya et al., 2018a), geographical area/local environment (such as altitude and rural areas) (Nasereddin, Salant & Abdeen, 2008; Cardoso et al., 2010; Asgari et al., 2020), lifestyle (such as access to the outdoors) (Rocha et al., 2019) and cohabitation with dogs (Rocha et al., 2019; Morelli et al., 2020). Epidemiological studies using logistic regression models (a powerful analytic research tool that avoids confounding effects) have evidenced that being adult (Iatta *et al.*, 2019; Akhtardanesh *et al.*, 2020), males (Iatta *et al.*, 2019; Akhtardanesh *et al.*, 2020), non-neutered (Iatta *et al.*, 2019), or with concomitant infections by FeLV (Martín-Sánchez *et al.*, 2007; Sherry *et al.*, 2011; Spada *et al.*, 2013; Akhtardanesh *et al.*, 2020), FIV (Iatta *et al.*, 2019; Akhtardanesh *et al.*, 2020), "*Candidatus* Mycoplasma turicensis" or *Hepatozoon* spp. (Attipa *et al.*, 2017b) have an increased risk for *Leishmania* infection.

## 5.5. Immunopathogenesis

In dogs, several studies have provided evidence demonstrating that the course of L. infantum infection is directly linked to the immune response. Development of progressive disease in susceptible dogs is typically characterised by high antibody levels and an impaired ability to mount a strong and effective cell-mediated response characterised by the expression of interferon-gamma (IFN- $\gamma$ ), tumour necrosis factoralpha (TNF-α), and interleukin (IL)-2 (reviewed by Maia and Campino, 2018). However, very limited data are available on the pathogenesis of leishmaniosis in cats. Experimental studies involving intravenous/intraperitoneal inoculation of axenic promastigotes suggest that cats are hypothetically less susceptible to developing disease by L. infantum when compared to dogs, despite also presenting a long-lasting parasitaemia (Kirkpatrick, Farrell & Goldschmidt, 1984; Akhtardanesh et al., 2018). Recently, Priolo et al. (2019) demonstrated that cats naturally exposed to L. infantum infection produce IFN-y following ex vivo blood stimulation with parasite antigens, as reported in dogs (Solano-Gallego et al., 2016). This finding suggests that Leishmania parasites can elicit a protective cell-mediated immune response in cats. The only study assessing the role of the complement system in feline L. infantum infection showed that, contrary to humans and dogs, cat's proteins are consumed by parasites in the lectin pathway, which hypothetically may justify their low predisposition to develop clinical disease (Tirado et al., 2021).

## 5.6. Clinical presentation and clinicopathological findings

Feline leishmaniosis caused by *L. infantum* is mostly reported in adult (median age: 7 years; range: 2-21 years) domestic-short hair cats living in or travelling to endemic countries of southern Europe and Brazil. The disease has a chronic course and may be manifested by a plethora of clinical signs and/or clinicopathological abnormalities, which are summarised in Tables 6 and 7, respectively. About one-third of cats with leishmaniosis showed concomitant infections/diseases including FIV (Hervás *et al.*, 2001; Poli *et al.*, 2002; Pennisi *et al.*, 2004; Grevot *et al.*, 2005; Pocholle *et al.*, 2012; Pimenta *et al.*, 2015; Fernandez-Gallego *et al.*, 2020), FeLV (Poli *et al.*, 2002; Grevot *et al.*, 2004), *Toxoplasma gondii* (Pennisi *et al.*, 2005), *pemphigus foliaceus* (Rüfenacht *et al.*, 2005), neoplasia (Grevot *et al.*, 2005; Pocholle *et al.*, 2005; Pocholle *et al.*, 2005), neoplasia (Grevot *et al.*, 2005; Pocholle *et al.*, 2005), neoplasia (Grevot *et al.*, 2005; Pocholle *et al.*, 2005), *pemphigus foliaceus* (Rüfenacht *et al.*, 2005), neoplasia (Grevot *et al.*, 2005; Pocholle *et al.*, 2005), neoplasia (Grevot *et al.*, 2005; Pocholle *et al.*, 2005), neoplasia (Grevot *et al.*, 2005; Pocholle *et al.*, 2005), 2020).

Dermatological disorders were found in about 75 % of reported clinical cases. Although uncommon, they may occur in the apparent absence of other obvious signs of disease (Fernandez-Gallego et al., 2020). Nodular dermatitis seems to be the main cutaneous lesion associated with FeL and is typically found on the eyelids (Hervás et al., 2001; Richter, Schaarschmidt-Kiener & Krudewig, 2014; Pimenta et al., 2015; Leal et al., 2018; Pereira et al., 2019c; Fernandez-Gallego et al., 2020; Silva et al., 2020). Erosive/ulcerative dermatitis is another clinical finding suggestive of FeL and has been identified on the head (Hervás et al., 2001; Grevot et al., 2005; Coelho et al., 2010; Pocholle et al., 2012; Maia et al., 2015b; Basso et al., 2016; Brianti et al., 2019; Headley et al., 2019; Fernandez-Gallego et al., 2020), extremities (Rüfenacht et al., 2005; Coelho et al., 2010; Basso et al., 2016; Fernandez-Gallego et al., 2020; Silva et al., 2020), trunk (Pocholle et al., 2012; Fernandez-Gallego et al., 2020), and over bony prominences (Hervás et al., 1999). Although less frequent, some cats with clinical leishmaniosis showed onychogryphosis (da Silva et al., 2010; Headley et al., 2019), a rather specific sign of canine leishmaniosis (CanL) (Maia & Campino, 2018). Generalised or focal lymphadenopathy appears as a common finding in FeL (Hervás et al., 1999, 2001; Poli et al., 2002; Savani et al., 2004; Pennisi et al., 2004; Maroli et al., 2007; da Silva et al., 2010; Brianti *et al.*, 2019; Fernandez-Gallego *et al.*, 2020; Silva *et al.*, 2020) as well as non-specific signs including lethargy/depression (Poli *et al.*, 2002; Pennisi *et al.*, 2004; Leiva *et al.*, 2005; Rüfenacht *et al.*, 2005; Marcos *et al.*, 2009; Pocholle *et al.*, 2012; Richter, Schaarschmidt-Kiener & Krudewig, 2014; Fernandez-Gallego *et al.*, 2020), anorexia/inappetence (Pennisi *et al.*, 2004; Rüfenacht *et al.*, 2005; Marcos *et al.*, 2005; Marcos *et al.*, 2009; Fernandez-Gallego *et al.*, 2020), and weigh loss (Ozon *et al.*, 1998; Hervás *et al.*, 1999; Pennisi *et al.*, 2004; Savani *et al.*, 2004; da Silva *et al.*, 2010; Fernandez-Gallego *et al.*, 2020).

Approximately one-fourth of cats with clinical leishmaniosis showed uveitis (Hervás et al., 2001; Pennisi et al., 2004; Verneuil, 2013; Richter, Schaarschmidt-Kiener & Krudewig, 2014; Pimenta et al., 2015; Leal et al., 2018; Pereira et al., 2019c; Fernandez-Gallego et al., 2020), stomatitis (Hervás et al., 2001; Leiva et al., 2005; Maroli et al., 2007; Verneuil, 2013; Maia et al., 2015b; Migliazzo et al., 2015; Fernandez-Gallego et al., 2020) and/or cardiorespiratory signs such as dyspnoea/tachypnoea, pallor, abnormal respiratory sounds, nasal discharge and sneezing (Hervás et al., 2001; Pennisi et al., 2004; Marcos et al., 2009; da Silva et al., 2010; Richter et al., 2014; Maia et al., 2015b; Migliazzo et al., 2015; Basso et al., 2016; Leal et al., 2018; Headley et al., 2019; Altuzarra et al., 2020; Silva et al., 2020). Musculoskeletal (i.e., muscle atrophy; da Silva et al., 2010), neurological (i.e., ataxia; Fernandez-Gallego et al., 2020), and urogenital (*i.e.*, vaginal bleeding; Maia et al., 2015) signs were also occasionally described, but in some cases, they appear to be secondary to concomitant diseases (Maia et al., 2015b; Fernandez-Gallego et al., 2020). Other clinical manifestations rarely found and which may represent a further diagnostic challenge to veterinarians include: depigmentation (Rüfenacht et al., 2005; Pocholle et al., 2012), cutaneous bloody cyst (Pennisi et al., 2004), pruritus (Rüfenacht et al., 2005; Pocholle et al., 2012), footpad hyperkeratosis (Fernandez-Gallego et al., 2020), hepatomegaly (Pennisi et al., 2004; Leiva et al., 2005), splenomegaly (Poli et al., 2002; Leal et al., 2018), bruising (Maia et al., 2015), mastitis (Pereira et al., 2019c), chorioretinitis (Pennisi et al., 2004; Fernandez-Gallego et al., 2020), corneal opacification (Hervás et al., 2001; Pimenta et al., 2015), glaucoma (Leiva et al., 2005; Richter, Schaarschmidt-Kiener & Krudewig, 2014), blepharitis (Brianti et al., 2019), chemosis (Fernandez-Gallego et al., 2020), ocular masses (Hervás et al., 2001), glossitis (Fernandez-Gallego et al., 2020), jaundice (Hervás et al., 1999; Fernandez-Gallego *et al.*, 2020), abdominal distension (Leiva *et al.*, 2005), and vomiting/diarrhoea (Hervás *et al.*, 1999; Fernandez-Gallego *et al.*, 2020).

Table 6. Frequency of clinical signs in domestic cats (Felis catus) with clinical leishmaniosis caused by Leishmania infantum.

Basso et al., 2016; Atipa et al., 2017a; Leal et al., 2018; Brianti et al., 2019; Headley et al., 2019; Gallego et al., 2020; Silva et al., 2020;Erosive/ulcerative skin disease37Scaling/crusting21Ozo: Silva et al., 2020; Silva et al., 2020;Alopecia12Ophophory Premisi et al., 2019; Fernalez-Gallego et al., 2020;Alopecia12Ophophory Premisi et al., 2019; Fernalez-Gallego et al., 2020;Onychogryphois6G(Hervis et al., 1999; Pennisi et al., 2010; Reineacht et al., 2020)Onychogryphois6G(Rüfenacht et al., 2010; Headley et al., 2014; Rüfenacht et al., 2005; Coelho et al., 2010)Bloody cysi4Pergimention4Rüfenacht et al., 2005; Pocholle et al., 2012)Puritus4Rüfenacht et al., 2005; Pocholle et al., 2012)Puritus4Rüfenacht et al., 2005; Pocholle et al., 2012)Puritus2Fernandez-Gallego et al., 2020;General/miscellaneousLymphadenomegaly27Hervis et al., 1999, 2001; Poli et al., 2004; Savani et al., 2004; Maroli et al., 2007; da Silva et al., 2019;Anorexia/mappetence21Orgen et al., 2020; Riftenacht et al., 2005; Marcos et al., 2009; Pennisi et al., 2004; Savani et al., 2004; Maroli et al., 2007; da Silva et al., 2020;General/miscellaneous2Lymphadenomegaly27Hervis et al., 1999; Hervis et al., 2004; Hermandez-Gallego et al., 2020; Marcos et al., 2009; Pennisi et al., 2004; Savani et al., 2004; Kavani et al., 2006; Fernandez-Gallego et al., 2020;Anorexia/m	storical or physical signs	Frequency (%) <sup>a</sup>	Reference				
Nodules       38       (Poli et al., 2002; Savani et al., 2004; Rüfenacht et al., 2005; Richter, Schaarschmidt-Kiener & Krudewig, 2014; Diene Basso et al., 2016; Attinge et al., 2019; Dervis et al., 2004; Rüfenacht et al., 2         Erosive/ulcerative skin disease       37       (Ozon et al., 1998; Hervis et al., 2019; Dervis et al., 2004; Rüfenacht et al., 2         Scaling/crusting       21       (Ozon et al., 2004; Rüfenacht et al., 2       2016; Brinni et al., 2004; Rüfenacht et al., 2019; Dervis et al., 2000; Rüfenacht et al., 2019; Headley et al., 2019; Dervis et al., 2000; Rüfenacht et al., 2005; Coelho et al., 2010; da Silva et al., 2         Alopecia       12       (Hervis et al., 2006; Rüfenacht et al., 2005; Fernandez-Gallego et al., 2020)         Onychogryphosis       6       (da Silva et al., 2005; Pocholle et al., 2012)         Pentitis< tal., 2004; Rüfenacht et al., 2005; Pocholle et al., 2012)	rmatological						
Erosive/ulcerative skin disease       37       (Ozon et al., 1998; Hervás et al., 2001; Pennisi et al., 2004; Grevot et al., 2005; Rifenacht et al., 201; Cochole et al., 2012; Maia et al., 2015; Baisso et al., 2015; Brianti et al., 2019; Hervás et al., 2020)         Scaling/crusting       21       (Ozon et al., 1998; Hervás et al., 2020)         Alopecia       12       (Hervás et al., 1999; Hervás et al., 2004; Rüfenacht et al., 2005; Coelho et al., 2010; da Silva et al., 2010; Hendley et al., 2020)         Onychogryphosis       6       (da Silva et al., 2006; Pocholle et al., 2020)         Doychogryphosis       6       (da Silva et al., 2005; Pocholle et al., 2019)         Bloody cyst       4       (Rifenacht et al., 2005; Pocholle et al., 2012)         Purinus       4       (Rifenacht et al., 2005; Pocholle et al., 2012)         Purinus       4       (Rifenacht et al., 2005; Pocholle et al., 2012)         Purinus       4       (Rifenacht et al., 2005; Pocholle et al., 2012)         Purinus       4       (Rifenacht et al., 2005; Pocholle et al., 2012)         Purinus       4       (Rifenacht et al., 2005; Pocholle et al., 2012)         Purinus       2       (Pernandez-Gallego et al., 2020)         Ceneral/miscellaneomes       (Pernandez-Gallego et al., 2020; Pennisi et al., 2004; Savani et al., 2004; Maroli et al., 2007; da Silva et al., 2009; Pocholle et al., 2015; Fernandez-Gallego et al., 2010; Fernandez-Gallego et al., 2010; Marcos et al., 2009; Poc	Nodules	38	(Poli et al., 2002; Savani et al., 2004; Rüfenacht et al., 2005; Richter, Schaarschmidt-Kiener & Krudewig, 2014; Pimenta et al., 2015 Basso et al., 2016; Attipa et al., 2017a; Leal et al., 2018; Brianti et al., 2019; Headley et al., 2019; Pereira et al., 2019c; Fernandez- Gallego et al., 2020; Silva et al., 2020)				
et al., 2019; Fernandez-Gallego et al., 2020)Alopecia12Onychogryphosis6(da Silva et al., 2019; Heanley et al., 2019; Rüfenacht et al., 2005; Fernandez-Gallego et al., 2020)Bloody cyst4(Pennisi et al., 2004)Depigmentation4Rüfenacht et al., 2005; Socholle et al., 2012)Pruritus4(Rüfenacht et al., 2005; Socholle et al., 2012)Pruritus4(Rüfenacht et al., 2005; Socholle et al., 2012)Pruritus4(Rüfenacht et al., 2005; Socholle et al., 2012)Footpad hyperkeratosis2(Fernandez-Gallego et al., 2020)General/miscellaneousLymphadenomegaly27(Hervás et al., 1999, 2001; Poli et al., 2002; Rüfenacht et al., 2005; Rüfenacht et al., 2009; Rüfenacht et al., 2009; Rüfenacht et al., 2009; Pocholle et al., 2020)Anorexia/inappetence21(Poli et al., 2004; Rüfenacht et al., 2005; Rüfenacht et al., 2000; Rüf	Erosive/ulcerative skin disease	37	(Ozon et al., 1998; Hervás et al., 1999; Hervás et al., 2001; Pennisi et al., 2004; Grevot et al., 2005; Rüfenacht et al., 2005; Coelho et al., 2010; Pocholle et al., 2012; Maia et al., 2015b; Basso et al., 2016; Brianti et al., 2019; Headley et al., 2019; Fernandez-Gallego et al., 2010; Pocholle et al., 2012; Maia et al., 2015b; Basso et al., 2016; Brianti et al., 2019; Headley et al., 2019; Fernandez-Gallego et al., 2010; Pocholle et al., 2012; Maia et al., 2015b; Basso et al., 2016; Brianti et al., 2019; Headley et al., 2019; Fernandez-Gallego et al., 2010; Pocholle et al., 2012; Maia et al., 2015b; Basso et al., 2016; Brianti et al., 2019; Headley et al., 2019; Fernandez-Gallego et al., 2010; Pocholle et al., 2012; Maia et al., 2015b; Basso et al., 2016; Brianti et al., 2019; Headley et al., 2019; Fernandez-Gallego et al., 2010; Pocholle et al., 2012; Maia et al., 2015b; Basso et al., 2016; Brianti et al., 2019; Headley et al., 2019; Fernandez-Gallego et al., 2010; Pocholle et al., 2012; Maia et al., 2015b; Basso et al., 2016; Brianti et al., 2019; Headley et al., 2019; Fernandez-Gallego et al., 2010; Pocholle et al., 2012; Maia et al., 2015b; Basso et al., 2016; Brianti et al., 2019; Headley et al., 2019; Fernandez-Gallego et al., 2010; Pocholle et al., 2010; Po				
Onychogryphosis6(da Silva et al., 2010; Headley et al., 2019)Bloody cyst4(Pennisi et al., 2004)Depigmentation4(Riffenacht et al., 2005; Pocholle et al., 2012)Prurius4(Riffenacht et al., 2005; Pocholle et al., 2012)Postale hyperkeratosis2(Fernandez-Gallego et al., 2020;General/miscellaneousLymphadenomegaly27(Hervás et al., 1999, 2001; Poli et al., 2002; Pennisi et al., 2004; Savani et al., 2004; Maroli et al., 2007; da Silva et al., 20Lethargy/depression25(Poli et al., 2002; Pennisi et al., 2004; Leiva et al., 2005; Marcos et al., 2009; Pocholle et al., 2020)Anorexia/inappetence21(Pennisi et al., 2004; Rifenacht et al., 2005; Marcos et al., 2009; Pocholle et al., 2020)Meight loss21(Ozon et al., 1994; Hervás et al., 1999; Pennisi et al., 2004; Leiva et al., 2004; da Silva et al., 2010; Fernandez-Gallego et al., 2020)Hyperthermia12(Leiva et al., 2005; Barcos et al., 2004; da Silva et al., 2010; Fernandez-Gallego et al., 2020)Hyperthermia12(Leiva et al., 2005; Basso et al., 2005; Savani et al., 2004; da Silva et al., 2010; Fernandez-Gallego et al., 2020)Hyperthermia12(Leiva et al., 2005; Basso et al., 2016; Headley et al., 2019; Fernandez-Gallego et al., 2020)Hyperthermia12(Leiva et al., 2005; Leal et al., 2015; Pernandez-Gallego et al., 2020)Hyperthermia12(Leiva et al., 2016; Headley et al., 2016; Fernandez-Gallego et al., 2020)Hyperthermia12(Leiva et al., 2015; Pernandez-Gallego et al., 2020)Mastitis2(Pernisi et	Scaling/crusting	21	(Ozon et al., 1998; Hervás et al., 1999; Pennisi et al., 2004; Rüfenacht et al., 2005; Coelho et al., 2010; da Silva et al., 2010; Headley				
Blody cyst       4       (Pennisi et al., 2004)         Depigmentation       4       (Rifenacht et al., 2005; Pocholle et al., 2012)         Purtius       4       (Rifenacht et al., 2005; Pocholle et al., 2012)         Pustule/papule       4       (Rifenacht et al., 2005; Pocholle et al., 2012)         Pustule/papule       4       (Rifenacht et al., 2005; Pocholle et al., 2012)         Footpad hyperkeratosis       2       (Fernandez-Gallego et al., 2020)         General/miscellaneous       (Hervás et al., 209; Pennisi et al., 2004; Savani et al., 2004; Maroli et al., 2007; da Silva et al., 2009; Pocholle et al., 2009; Cholle et al., 2009; Pocholle et al	Alopecia	12	(Hervás et al., 1999; Pennisi et al., 2004; Rüfenacht et al., 2005; Fernandez-Gallego et al., 2020)				
Depigrentation4(Rüfenacht et al., 2005; Pocholle et al., 2012)Puritius4(Rüfenacht et al., 2005; Pocholle et al., 2012)Pustule/papule4(Rüfenacht et al., 2005; Pocholle et al., 2012)Footpad hyperkeratosis2(Fernandez-Gallego et al., 2020)General/miscellaneous	Onychogryphosis	6	(da Silva <i>et al.</i> , 2010; Headley <i>et al.</i> , 2019)				
Depigrentation4(Rüfenacht et al., 2005; Pocholle et al., 2012)Puritius4(Rüfenacht et al., 2005; Pocholle et al., 2012)Pustule/papule4(Rüfenacht et al., 2005; Pocholle et al., 2012)Footpad hyperkeratosis2(Fernandez-Gallego et al., 2020)General/miscellaneous	Bloody cyst	4	(Pennisi <i>et al.</i> , 2004)				
Privitus4(Rüfenacht et al., 2005; Pocholle et al., 2012) (Rüfenacht et al., 2005; Pocholle et al., 2012) (Fernandez-Gallego et al., 2020)General/miscellaneous-Lymphadenomegaly27(Hervás et al., 1999, 2001; Poli et al., 2002; Silva et al., 2004; Savani et al., 2004; Maroli et al., 2007; da Silva et al., 2019; Fernandez-Gallego et al., 2020)Lethargy/depression25(Poli et al., 2019; Fernandez-Gallego et al., 2000; Silva et al., 2005; Marcos et al., 2009; Pocholle et al., 2007; Marcos et al., 2009; Cennisi et al., 2004; Leiva et al., 2005; Marcos et al., 2009; da Silva et al., 2009; Pocholle et al., 2007; Marcos et al., 2009; da Silva et al., 2009; Pocholle et al., 2000; Marcos et al., 2009; Cennisi et al., 2004; Rüfenacht et al., 2005; Marcos et al., 2009; da Silva et al., 2010; Fernandez-Gallego et al., 2020)Meight loss21(Pennisi et al., 2004; Rüfenacht et al., 2004; Savani et al., 2004; da Silva et al., 2010; Fernandez-Gallego et al., 2020)Hyperthermia12(Leiva et al., 2005; Basso et al., 2016; Headley et al., 2019; Fernandez-Gallego et al., 2020)GocularUveitis27(Maia et al., 2019c)Occular-Uveitis27(Hervás et al., 2019; Pernisi et al., 2014; Verneuil, 2013; Richter, Schaarschmidt-Kiener & Krudewig, 2014; Pimenta et al., 2018; Pereira et al., 2019; Fernandez-Gallego et al., 2020)Corneal ocdema10(Hervás et al., 2019; Piennatet-Gallego		4					
Pustule/papule4(Rüfenacht et al., 2005; Pocholle et al., 2012)Footpad hyperkeratosis2(Fernandez-Gallego et al., 2020)General/nicscellaneous27(Hervás et al., 1999, 2001; Poli et al., 2002; Pennisi et al., 2004; Savani et al., 2004; Maroli et al., 2007; da Silva et al., et al., 2019; Fernandez-Gallego et al., 2020; Silva et al., 2020; Silva et al., 2003; Marcos et al., 2009; Pocholle et al., 20 Schaarschmidt-Kiener & Krudewig, 2014; Fernandez-Gallego et al., 2020)Anorexia/inappetence21(Pennisi et al., 2004; Leiva et al., 2005; Marcos et al., 2010; Fernandez-Gallego et al., 2020)Morekia/inappetence21(Pennisi et al., 2004; Kifenacht et al., 2004; Savani et al., 2004; da Silva et al., 2010; Fernandez-Gallego et al., 2020)Weight loss21(Dorn et al., 1998; Hervás et al., 1999; Pennisi et al., 2004; Savani et al., 2004; da Silva et al., 2010; Fernandez-Gallego et al., 2020)Hyperthermia12(Leiva et al., 2005; Basso et al., 2016; Headley et al., 2019; Fernandez-Gallego et al., 2020)Hepatomegaly4(Penisi et al., 2004; Leiva et al., 2005)Splenomegaly4(Penisi et al., 2015)Mastitis2(Pereira et al., 2015)Occular2(Hervás et al., 2015; Pennist et al., 2004; Verneuil, 2013; Richter, Schaarschmidt-Kiener & Krudewig, 2014; Pimenta et al., 2010;Corneal ocdema10(Hervás et al., 2015; Pernandez-Gallego et al., 2020)Conjunctivitis8(Migliazzo et al., 2015; Pernandez-Gallego et al., 2020)Conjunctivitis4(Pennisi et al., 2015; Pernandez-Gallego et al., 2020)Conjunctivitis4(Migliazzo et al., 2015; Pernandez-		4					
Footpad hyperkeratosis2(Fernandez-Gallego et al., 2020)General/miscellaneousLymphadenomegaly27(Hervás et al., 1999, 2001; Poli et al., 2002; Pennisi et al., 2004; Savani et al., 2004; Maroli et al., 2007; da Silva et al., et al., 2019; Fernandez-Gallego et al., 2020)Lethargy/depression25(Poli et al., 2002; Pennisi et al., 2004; Leiva et al., 2005; Rüfenacht et al., 2005; Marcos et al., 2009; Pocholle et al., 2020)Anorexia/inappetence21(Pennisi et al., 2004; Rüfenacht et al., 2005; Marcos et al., 2010; Fernandez-Gallego et al., 2020)Weight loss21(Ozon et al., 1998; Hervás et al., 1999; Pennisi et al., 2004; Savani et al., 2004; da Silva et al., 2010; Fernandez-Gallego et al., 2020)Hyperthermia12(Leiva et al., 2005; Basso et al., 2016; Headley et al., 2019; Fernandez-Gallego et al., 2020)Hyperthermia12(Leiva et al., 2005; Leal et al., 2005)Splenomegaly4(Poli et al., 2005; Leal et al., 2005)Splenomegaly4(Poli et al., 2005; Leal et al., 2018)Masitiis2(Pereira et al., 2019; Fernandez-Gallego et al., 2020)OcularUveitis27Uveitis27(Hervás et al., 2019; Pennisi et al., 2004; Verneuil, 2013; Richter, Schaarschmidt-Kiener & Krudewig, 2014; Pimenta et Leal et al., 2019; Fernandez-Gallego et al., 2020)Corneal oedema10(Hervás et al., 2019; Fernandez-Gallego et al., 2020)Conjunctivitis8(Migliazzo et al., 2015; Fernandez-Gallego et al., 2020)Conjunctivitis4(Pennisi et al., 2004; Fernandez-Gallego et al., 2020)Coneal opacification4(Hervás et a	Pustule/papule	4					
General/niscellaneous Lymphadenomegaly27(Hervás et al., 1999, 2001; Poli et al., 2002; Pennisi et al., 2004; Savani et al., 2004; Maroli et al., 2007; da Silva et al., et al., 2019; Fernandez-Gallego et al., 2020)Lethargy/depression25(Poli et al., 2002; Pennisi et al., 2004; Leiva et al., 2005; Rifenacht et al., 2005; Marcos et al., 2009; Pocholle et al., 20 Schaarschmidt-Kiener & Krudewig, 2014; Fernandez-Gallego et al., 2000)Anorexia/inappetence21(Pennisi et al., 2004; Riffenacht et al., 2005; Marcos et al., 2010; Fernandez-Gallego et al., 2010)Weight loss21(Ozon et al., 1998; Hervás et al., 1999; Pennisi et al., 2004; Savani et al., 2010; Fernandez-Gallego et al., 2020)Hyperthermia12(Leiva et al., 2005; Basso et al., 2016; Headley et al., 2004; Savani et al., 2000)Hepatomegaly4(Poli et al., 2002)Huperthermia12(Leiva et al., 2005; Basso et al., 2016; Headley et al., 2019; Fernandez-Gallego et al., 2020)Mastitis2(Pennisi et al., 2005)Splenomegaly4(Poli et al., 2005; Leal et al., 2016)Mastitis2(Pereira et al., 2015)Occular2(Hervás et al., 2010; Pennisi et al., 2004; Verneuil, 2013; Richter, Schaarschmidt-Kiener & Krudewig, 2014; Pimenta et Leal et al., 2018; Pereira et al., 2019; Fernandez-Gallego et al., 2020)Corneal oedema10(Hervás et al., 2001; Pinenta et al., 2015; Fernandez-Gallego et al., 2020)Comeal opacification4(Pennisi et al., 2001; Pinenta et al., 2015; Fernandez-Gallego et al., 2020)Comeal opacification4(Pennisi et al., 2001; Pinenta et al., 2015; Fernandez-Gallego et al., 2020) <td></td> <td>2</td> <td></td>		2					
b T here 0 00et al., 2019; Fernandez-Gallego et al., 2020; Silva et al., 2003Lethargy/depression25(Poli et al., 2002; Pennisi et al., 2004; Leiva et al., 2005; Ritfenacht et al., 2005; Marcos et al., 2009; Pocholle et al., 200 Schaarschmidt-Kiener & Krudewig, 2014; Fernandez-Gallego et al., 2020)Anorexia/inappetence21(Pennisi et al., 2004; Ritfenacht et al., 2005; Marcos et al., 2010; Fernandez-Gallego et al., 2020)Weight loss21(Ozon et al., 1998; Hervás et al., 1999; Pennisi et al., 2004; Savani et al., 2004; da Silva et al., 2010; Fernandez-Gallego Silva et al., 2020)Hyperthermia12(Leiva et al., 2005; Basso et al., 2016; Headley et al., 2019; Fernandez-Gallego et al., 2020)Hepatomegaly4(Pennisi et al., 2002; Lei et al., 2005)Splenomegaly4(Poli et al., 2002; Lei et al., 2005)Mastitis2(Pereira et al., 2015b)OcularUveitis27Uveitis27(Hervás et al., 2001; Pernandez-Gallego et al., 2020)Corneal oedema10(Hervás et al., 2015; Fernandez-Gallego et al., 2020)Conjunctivitis8(Migiazzo et al., 2015; Briant et al., 2015; Fernandez-Gallego et al., 2020)Comeal opacification4(Pennisi et al., 2001; Pirmenta et al., 2015; Fernandez-Gallego et al., 2020)							
Schaarschmidt-Kiener & Krudewig, 2014; Fernandez-Gallego et al., 2020)Anorexia/inappetence21Weight loss21(Dzon et al., 1998; Hervás et al., 2005; Marcos et al., 2009; da Silva et al., 2001; Fernandez-Gallego et al., 2020)Weight loss21(Dzon et al., 1998; Hervás et al., 1999; Pennisi et al., 2004; Savani et al., 2004; da Silva et al., 2010; Fernandez-GallegoHyperthermia12(Leiva et al., 2005; Basso et al., 2016; Headley et al., 2019; Fernandez-Gallego et al., 2020)Hepatomegaly4(Poli et al., 2002; Leal et al., 2005)Splenomegaly4(Poli et al., 2002; Leal et al., 2018)Bruising2(Maia et al., 2015b)Mastitis2OccularUveitis27(Hervás et al., 2001; Pennisi et al., 2004; Verneuil, 2013; Richter, Schaarschmidt-Kiener & Krudewig, 2014; Pimenta et al., 2019; Fernandez-Gallego et al., 2020)Corneal oedema10(Hervás et al., 2001; Brianti et al., 2015; Brianti et al., 2019; Fernandez-Gallego et al., 2020)Conjunctivitis8(Migliazzo et al., 2015; Brianti et al., 2019; Fernandez-Gallego et al., 2020)Corneal opacification4(Pervás et al., 2004; Fernandez-Gallego et al., 2020)	Lymphadenomegaly	27	(Hervás et al., 1999, 2001; Poli et al., 2002; Pennisi et al., 2004; Savani et al., 2004; Maroli et al., 2007; da Silva et al., 2010; Brianti et al., 2019; Fernandez-Gallego et al., 2020; Silva et al., 2020)				
Weight loss21(Ozon et al., 1998; Hervás et al., 1999; Pennisi et al., 2004; Savani et al., 2004; da Silva et al., 2010; Fernandez-Galleg Silva et al., 2020)Hyperthermia12(Leiva et al., 2005; Basso et al., 2016; Headley et al., 2019; Fernandez-Gallego et al., 2020)Hepatomegaly4(Pennisi et al., 2005; Basso et al., 2016; Headley et al., 2019; Fernandez-Gallego et al., 2020)Splenomegaly4(Poli et al., 2002; Leal et al., 2005)Bruising2(Maia et al., 2015; D)Mastitis2(Perira et al., 2019c)Ocular(Hervás et al., 2001; Pennisi et al., 2019; Fernandez-Gallego et al., 2020)Corneal oedema10(Hervás et al., 2001; Pimenta et al., 2015; Fernandez-Gallego et al., 2020)Conjunctivitis8(Migliazzo et al., 2015; Brianti et al., 2019; Fernandez-Gallego et al., 2020)Corneal opacification4(Pennisi et al., 2001; Pimenta et al., 2015)	Lethargy/depression	25	(Poli et al., 2002; Pennisi et al., 2004; Leiva et al., 2005; Rüfenacht et al., 2005; Marcos et al., 2009; Pocholle et al., 2012; Richter, Schaarschmidt-Kiener & Krudewig, 2014; Fernandez-Gallego et al., 2020)				
Silva et al., 2020)Hyperthermia12Leiva et al., 2005; Basso et al., 2016; Headley et al., 2019; Fernandez-Gallego et al., 2020)Hepatomegaly4(Pennisi et al., 2004; Leiva et al., 2005)Splenomegaly4(Poli et al., 2002; Leal et al., 2018)Bruising2Mastitis2OcularUveitis27(Hervás et al., 2001; Pennisi et al., 2019c; Fernandez-Gallego et al., 2020)Corneal oedema10Conjunctivitis8Conjunctivitis8Migliazzo et al., 2001; Pennisi et al., 2019; Fernandez-Gallego et al., 2020)Chorioretinitis4(Pennisi et al., 2004; Fernandez-Gallego et al., 2020)Corneal opacification4(Hervás et al., 2001; Pimenta et al., 2015; Fernandez-Gallego et al., 2020)	Anorexia/inappetence	21	(Pennisi et al., 2004; Rüfenacht et al., 2005; Marcos et al., 2009; da Silva et al., 2010; Fernandez-Gallego et al., 2020)				
Hepatomegaly4(Pennisi et al., 2004; Leiva et al., 2005)Splenomegaly4(Poli et al., 2002; Leal et al., 2018)Bruising2(Maia et al., 2015b)Mastitis2(Pereira et al., 2019c)Ocular2(Hervás et al., 2001; Pennisi et al., 2004; Verneuil, 2013; Richter, Schaarschmidt-Kiener & Krudewig, 2014; Pimenta et al., 2019c; Fernandez-Gallego et al., 2020)Corneal oedema10(Hervás et al., 2001; Pimenta et al., 2015; Fernandez-Gallego et al., 2020)Conjunctivitis8(Migliazzo et al., 2004; Fernandez-Gallego et al., 2020)Chorioretinitis4(Pennisi et al., 2004; Fernandez-Gallego et al., 2020)Corneal opacification4(Hervás et al., 2001; Pimenta et al., 2015)	Weight loss	21	(Ozon et al., 1998; Hervás et al., 1999; Pennisi et al., 2004; Savani et al., 2004; da Silva et al., 2010; Fernandez-Gallego et al., 2020; Silva et al., 2020)				
Splenomegaly4(Poli et al., 2002; Leal et al., 2018)Bruising2(Maia et al., 2015b)Mastitis2(Pereira et al., 2019c)OcularUveitis27(Hervás et al., 2001; Pennisi et al., 2004; Verneuil, 2013; Richter, Schaarschmidt-Kiener & Krudewig, 2014; Pimenta et al., 2018; Pereira et al., 2019c; Fernandez-Gallego et al., 2020)Corneal oedema10(Hervás et al., 2001; Pimenta et al., 2015; Fernandez-Gallego et al., 2020)Conjunctivitis8(Migliazzo et al., 2015; Brianti et al., 2019; Fernandez-Gallego et al., 2020)Chorioretinitis4(Pennisi et al., 2004; Fernandez-Gallego et al., 2020)Corneal opacification4(Hervás et al., 2001; Pimenta et al., 2015)	Hyperthermia	12	(Leiva et al., 2005; Basso et al., 2016; Headley et al., 2019; Fernandez-Gallego et al., 2020)				
Bruising       2       (Maia et al., 2015b)         Mastitis       2       (Pereira et al., 2019c)         Ocular       Uveitis       27       (Hervás et al., 2001; Pennisi et al., 2004; Verneuil, 2013; Richter, Schaarschmidt-Kiener & Krudewig, 2014; Pimenta et al., 2018; Pereira et al., 2019c; Fernandez-Gallego et al., 2020)         Corneal oedema       10       (Hervás et al., 2001; Pimenta et al., 2015; Fernandez-Gallego et al., 2020)         Conjunctivitis       8       (Migliazzo et al., 2015; Brianti et al., 2019; Fernandez-Gallego et al., 2020)         Chorioretinitis       4       (Pennisi et al., 2004; Fernandez-Gallego et al., 2020)         Corneal opacification       4       (Hervás et al., 2001; Pimenta et al., 2015)	Hepatomegaly	4	(Pennisi et al., 2004; Leiva et al., 2005)				
Bruising2(Maia et al., 2015b) (Pereira et al., 2019c)Ocular	Splenomegaly	4	(Poli et al., 2002; Leal et al., 2018)				
Ocular       Querter an, 2004; Verneuil, 2013; Richter, Schaarschmidt-Kiener & Krudewig, 2014; Pimenta e Leal et al., 2001; Pennisi et al., 2004; Verneuil, 2013; Richter, Schaarschmidt-Kiener & Krudewig, 2014; Pimenta e Leal et al., 2018; Pereira et al., 2019c; Fernandez-Gallego et al., 2020)         Corneal oedema       10       (Hervás et al., 2001; Pimenta et al., 2015; Fernandez-Gallego et al., 2020)         Conjunctivitis       8       (Migliazzo et al., 2015; Brianti et al., 2019; Fernandez-Gallego et al., 2020)         Chorioretinitis       4       (Pennisi et al., 2004; Fernandez-Gallego et al., 2020)         Corneal opacification       4       (Hervás et al., 2001; Pimenta et al., 2015)		2	(Maia et al., 2015b)				
Uveitis27(Hervás et al., 2001; Pennisi et al., 2004; Verneuil, 2013; Richter, Schaarschmidt-Kiener & Krudewig, 2014; Pimenta e Leal et al., 2018; Pereira et al., 2019c; Fernandez-Gallego et al., 2020)Corneal oedema10(Hervás et al., 2001; Pimenta et al., 2015; Fernandez-Gallego et al., 2020)Conjunctivitis8(Migliazzo et al., 2015; Brianti et al., 2019; Fernandez-Gallego et al., 2020)Chorioretinitis4(Pennisi et al., 2004; Fernandez-Gallego et al., 2020)Corneal opacification4(Hervás et al., 2001; Pimenta et al., 2015)	Mastitis	2	(Pereira <i>et al.</i> , 2019c)				
Leal et al., 2018; Pereira et al., 2019c; Fernandez-Gallego et al., 2020)Corneal oedema10(Hervás et al., 2001; Pimenta et al., 2015; Fernandez-Gallego et al., 2020)Conjunctivitis8(Migliazzo et al., 2015; Brianti et al., 2019; Fernandez-Gallego et al., 2020)Chorioretinitis4(Pennisi et al., 2004; Fernandez-Gallego et al., 2020)Corneal opacification4(Hervás et al., 2001; Pimenta et al., 2015)	cular						
Corneal oedema10(Hervás et al., 2001; Pimenta et al., 2015; Fernandez-Gallego et al., 2020)Conjunctivitis8(Migliazzo et al., 2015; Brianti et al., 2019; Fernandez-Gallego et al., 2020)Chorioretinitis4(Pennisi et al., 2004; Fernandez-Gallego et al., 2020)Corneal opacification4(Hervás et al., 2001; Pimenta et al., 2015)	Uveitis	27	(Hervás et al., 2001; Pennisi et al., 2004; Verneuil, 2013; Richter, Schaarschmidt-Kiener & Krudewig, 2014; Pimenta et al., 2015; Leal et al., 2018; Pereira et al., 2019c; Fernandez-Gallego et al., 2020)				
Conjunctivitis8(Migliazzo et al., 2015; Brianti et al., 2019; Fernandez-Gallego et al., 2020)Chorioretinitis4(Pennisi et al., 2004; Fernandez-Gallego et al., 2020)Corneal opacification4(Hervás et al., 2001; Pimenta et al., 2015)	Corneal oedema	10					
Chorioretinitis4(Pennisi et al., 2004; Fernandez-Gallego et al., 2020)Corneal opacification4(Hervás et al., 2001; Pimenta et al., 2015)	Conjunctivitis	8					
Corneal opacification 4 (Hervás <i>et al.</i> , 2001; Pimenta <i>et al.</i> , 2015)		4					
	Corneal opacification	4					
	Glaucoma	4	(Leiva et al., 2005; Richter, Schaarschmidt-Kiener & Krudewig, 2014)				
Keratitis 4 (Richter, Schaarschmidt-Kiener & Krudewig, 2014; Fernandez-Gallego <i>et al.</i> , 2020)		4					
Blepharitis 2 (Brianti <i>et al.</i> , 2019)	Blepharitis	2					
Chemosis 2 (Fernandez-Gallego <i>et al.</i> , 2020)		2					
Masse 2 $(Hervás et al., 2001)$							

Gastrointestinal/abdominal

Stomatitis	21	(Hervás et al., 2001; Leiva et al., 2005; Maroli et al., 2007; Verneuil, 2013; Migliazzo et al., 2015; Maia et al., 2015b; Fernandez-Gallego et al., 2020)
Glossitis	4	(Fernandez-Gallego <i>et al.</i> , 2020)
Jaundice	4	(Hervás et al., 1999; Fernandez-Gallego et al., 2020)
Vomiting	4	(Hervás et al., 1999; Fernandez-Gallego et al., 2020)
Abdominal distension	2	(Leiva <i>et al.</i> , 2005)
Diarrhoea	2	(Fernandez-Gallego et al., 2020)
Cardiorespiratory		
Dispnoea/tachypnoea	12	(da Silva et al., 2010; Basso et al., 2016; Leal et al., 2018; Headley et al., 2019; Silva et al., 2020)
Pallor	10	(Hervás et al., 2001; Pennisi et al., 2004; Marcos et al., 2009; Richter, Schaarschmidt-Kiener & Krudewig, 2014; Maia et al., 2015b)
Abnormal respiratory sounds	4	(Leal et al., 2018; Altuzarra et al., 2020)
Nasal discharge	4	(Migliazzo et al., 2015; Altuzarra et al., 2020)
Sneezing	2	(Leal et al., 2018)
Musculoskeletal		
Muscle atrophy	2	(da Silva <i>et al.</i> , 2010)
Neurological		
Ataxia	2	(Fernandez-Gallego et al., 2020)
Urogenital		
Vaginal bleeding	2	(Maia <i>et al.</i> , 2015b)
a n = 52.		

Most consistent laboratory abnormalities found in FeL cases include anaemia (generally of the normochromic, normocytic type) (Hervás et al., 1999; Pennisi et al., 2004; Marcos et al., 2009; Richter, Schaarschmidt-Kiener & Krudewig, 2014; Pimenta et al., 2015; Pereira et al., 2019c; Fernandez-Gallego et al., 2020) and hyperproteinaemia with hypergammaglobulinaemia (Ozon et al., 1998; Herv et al., 1999; Pennisi et al., 2004; Poli et al., 2002; Leiva et al., 2005; Marcos et al., 2009; Richter et al., 2014; Basso et al., 2016; Leal et al., 2018; Brianti et al., 2019; Pereira et al., 2019c; Altuzarra et al., 2020; Fernandez-Gallego et al., 2020). The latter was detected in more than 80 % of sick cats and should be investigated as a possible biomarker of FeL. Leukocytosis (Ozon et al., 1998; da Silva et al., 2010; Fernandez-Gallego et al., 2020) and leukopaenia (Pennisi et al., 2004; Rüfenacht et al., 2005; Richter, Schaarschmidt-Kiener & Krudewig, 2014) are inconsistent findings, whereas thrombocytopenia (Pennisi et al., 2004; Marcos et al., 2009; Richter et al., 2014; Pimenta et al., 2015; Basso et al., 2016; Pereira et al., 2019c) and azotaemia (Pennisi et al., 2004; Leiva et al., 2005; Marcos et al., 2009; Leal et al., 2018; da Silva et al., 2010; Fernandez-Gallego et al., 2020) have been frequently reported. About a quarter of the sick cats presented proteinuria (Marcos et al., 2009; Leal et al., 2018; Fernandez-Gallego et al., 2020), suggesting a possible association between FeL and kidney disease as described in dogs. Recently, Chatzis et al. (2020) observed that cats infected with Leishmania parasites had higher concentrations of inorganic phosphorus than non-infected cats, reinforcing this assumption. Mild increases of liver enzyme activities are also described (Fernandez-Gallego et al., 2020), but less frequently than in cases of CanL (Maia & Campino, 2018).

Parameter	Frequency (%) <sup>a</sup>	Reference
Hemogram		
Anaemia	31	(Hervás et al., 1999; Pennisi et al., 2004; Marcos et al., 2009; Richter, Schaarschmidt-Kiener & Krudewig, 2014; Pimenta et al., 2015; Pereira et al., 2019c; Fernandez-Gallego et al., 2020)
Neutrophilia	19	(Poli <i>et al.</i> , 2002; Leiva <i>et al.</i> , 2005; da Silva <i>et al.</i> , 2010; Verneuil, 2013; Fernandez-Gallego <i>et al.</i> , 2020; Silva <i>et al.</i> , 2020)
Thrombocytopenia	17	(Pennisi et al., 2004; Marcos et al., 2009; Richter, Schaarschmidt-Kiener & Krudewig, 2014; Pimenta et al., 2015; Basso et al., 2016; Pereira et al., 2019c)
Leukocytosis	10	(Ozon et al., 1998; da Silva et al., 2010; Fernandez-Gallego et al., 2020)
Leukopaenia	10	(Pennisi et al., 2004; Rüfenacht et al., 2005; Richter, Schaarschmidt-Kiener & Krudewig, 2014)
Eosinophilia	7	(Ozon et al., 1998; Hervás et al., 1999; Altuzarra et al., 2020)
Neutropaenia	5	(Marcos et al., 2009; Fernandez-Gallego et al., 2020)
Lymphopaenia	2	(Rüfenacht <i>et al.</i> , 2005)
Monocytosis	2	(Leiva $et al., 2005$ )
Blood chemistry	-	(2014) (2007)
Hyperproteinaemia	36	(Ozon et al., 1998; Hervás et al., 1999; Poli et al., 2002; Pennisi et al., 2004; Pimenta et al., 2015; Attipa et al., 2017a; Leal et al., 2018; Pereira et al., 2019c; Brianti et al., 2019; Fernandez-Gallego et al., 2020)
Hyperglobulinaemia	31	(Pennisi et al., 2004; Leiva et al., 2005; Richter, Schaarschmidt-Kiener & Krudewig, 2014; Pimenta et al., 2015 Brianti et al., 2019; Altuzarra et al., 2020)
Azotaemia	21	(Pennisi et al., 2004; Leiva et al., 2005; Marcos et al., 2009; da Silva et al., 2010; Leal et al., 2018; Fernandez-Gallego et al., 2020)
Hypoalbuminaemia	10	(Hervás et al., 1999; Rüfenacht et al., 2005; Richter, Schaarschmidt-Kiener & Krudewig, 2014; Fernandez-Gallego et al., 2020)
Hyperglycaemia	8	(Leiva et al., 2005; Richter, Schaarschmidt-Kiener & Krudewig, 2014; Fernandez-Gallego et al., 2020)
Bilirubinaemia	5	(Fernandez-Gallego et al., 2020)
Hyperphosphataemia	3	(Fernandez-Gallego et al., 2020)
Hypophosphataemia	3	(Fernandez-Gallego et al., 2020)
Increased alanine aminotransferase	3	(Fernandez-Gallego <i>et al.</i> , 2020)
Increased aspartate transaminase	3	
Increased creatinine kinase	3	(Fernandez-Gallego <i>et al.</i> , 2020)
Protein electrophoresis		
Hypergammaglobulinaemia	84	(Ozon et al., 1998; Hervás et al., 1999; Poli et al., 2002; Pennisi et al., 2004; Leiva et al., 2005; Marcos et al., 2009; Richter, Schaarschmidt-Kiener & Krudewig, 2014; Basso et al., 2016; Leal et al., 2018; Brianti et al.,
		2019; Pereira et al., 2019c; Altuzarra et al., 2020; Fernandez-Gallego et al., 2020)
Increased $\alpha_2$ globulins	13	(Basso et al., 2016; Fernandez-Gallego <i>et al.</i> , 2020)
Hyperbetaglobulinaemia	3	(Hervás <i>et al.</i> , 1999)
Urinalysis	2	
Proteinuria	25	(Marcos et al., 2009; Leal et al., 2018; Fernandez-Gallego et al., 2020)
Bilirubinuria	4	(Marcos et al., 2009) Leaf et al., 2018, Perhandez-Ganego et al., 2020)
Glycosuria	т 1	(Leiva <i>et al.</i> , 2005)
Hemogram $n = 42$ : Blood chemistry		

Table 7. Frequency of clinicopathological abnormalities in domestic cats (*Felis catus*) with leishmaniosis caused by *Leishmania infantum*.

<sup>a</sup> Hemogram, n = 42; Blood chemistry, n = 39; Serum protein electrophoresis, n = 32; Urianalysis, n = 24.

## 5.7. Diagnosis

Clinical presentation combined with epidemiological context may lead to suspicion of FeL, but for a definitive diagnosis, *Leishmania*-specific laboratory tests are required (Table 8). These include direct tests (cytology, histology, immunohistochemistry, culture, and PCR), demonstrating the presence of the parasite or its components, and indirect tests (serology) assessing the host's response to infection.

Cytology is strongly advised in cats presenting erosive/ulcerative skin disease, nodular lesions and/or lymphadenomegaly (Herv et al., 1999; Poli et al., 2002; Savani et al., 2004; Coelho et al., 2010; Richter et al., 2014; Maia et al., 2015b; Pimenta et al., 2015; Basso et al., 2016; Attipa et al., 2017a; Leal et al., 2018; Brianti et al., 2019; Headley et al., 2019; Pereira et al., 2019c; Silva et al., 2020). Material for diagnosis can be obtained by fine-needle biopsy (with or without aspiration), scraping or imprinting. The presence of *Leishmania* parasites has been demonstrated in cytological examinations of feline nodular lesions (Poli et al., 2002; Savani et al., 2004; Richter et al., 2014; Basso et al., 2016; Pimenta et al., 2015; Attipa et al., 2017a; Leal et al., 2018; Brianti et al., 2019; Pereira et al., 2019c; Fernandez-Gallego et al., 2020; Silva et al., 2020), erosive/ulcerative lesions (Maia et al., 2015b; Headley et al., 2019; Fernandez-Gallego et al., 2020; Silva et al., 2020), whole-blood (Marcos et al., 2009; Metzdorf et al., 2017), buffy coat/leucoconcentrate (Martín-Sánchez et al., 2007; Marcos et al., 2009), lymph nodes (Hervás et al., 1999; Poli et al., 2002; Pennisi et al., 2004; Bresciani et al., 2010; Coelho et al., 2010, 2011b; Vides et al., 2011; Sobrinho et al., 2012; Metzdorf et al., 2017; Berenguer et al., 2020; Fernandez-Gallego et al., 2020; Silva et al., 2020), bone marrow (Pennisi et al., 2004; Marcos et al., 2009; Vides et al., 2011; Sobrinho et al., 2012; Metzdorf et al., 2017; Marcondes et al., 2018; Fernandez-Gallego et al., 2020), liver (Vides et al., 2011; Mohebali et al., 2017; Fernandez-Gallego et al., 2020), spleen (Vides et al., 2011; Mohebali et al., 2017; Fernandez-Gallego et al., 2020), nasal exudate (Migliazzo et al., 2015), corneal impression (Pimenta et al., 2015), and inflammatory breast fluid (Pereira et al., 2019c). Cytologic preparations consistent with FeL typically have a cell composition characteristic of pyogranulomatous, granulomatous or lymphoplasmacytic inflammation (Poli et al., 2002; Headley et al., 2019; Pereira et al., 2019c). Similar patterns are reported in histological studies on feline paraffin-embedded specimens (Poli et al., 2002; Navarro et al., 2010; Migliazzo et al., 2015; Di Mattia et al., 2018; Leal et al., 2018; Altuzarra et al., 2020). Nevertheless, compared with cytology, histology has the main advantage of providing more detailed diagnostic information on the tissue architecture, which allow to determine if parasites are indeed associated with lesions (Paltrinieri et al., 2016). Immunohistochemistry may be further performed to confirm the presence of Leishmania organisms in biological samples obtained from cats (Poli et al., 2002; Navarro et al., 2010; Migliazzo et al., 2015). Based on histological and immunohistochemical examinations, it has been observed that this parasite may invade several feline organs/tissues such as skin (Ozon et al., 1998; Poli et al., 2002; Grevot et al., 2005; Rüfenacht et al., 2005; Attipa et al., 2017a; Rivas et al., 2018; Fernandez-Gallego et al., 2020; Silva et al., 2020), nasal and oral mucosa (Pennisi et al., 2004; Migliazzo et al., 2015; Leal et al., 2018), eyes (Hervás et al., 2001; Fernandez-Gallego et al., 2020), nasopharynx (Leal et al., 2018), stomach (Hervás et al., 1999), liver (Hervás et al., 1999; Silva et al., 2020), kidneys (Ozon et al., 1998), spleen (Hervás et al., 1999; Grevot et al., 2005; Marcos et al., 2009; Maia et al., 2015b; Fernandez-Gallego et al., 2020; Silva et al., 2020), bone marrow (Ozon et al., 1998; Pimenta et al., 2015; Silva et al., 2020), and lymph nodes (Hervás et al., 1999), and may also be associated with neoplasia (Grevot et al., 2005; Rüfenacht et al., 2005; Pocholle et al., 2012; Maia et al., 2015b; Altuzarra et al., 2020).

Parasite culture is an accurate test allowing conclusive diagnosis of active infection. However, this test is not suitable for rapid diagnosis and is restricted to specialised laboratories. Parasite culture is a starting point for parasite identification and characterisation by isoenzyme electrophoresis (Pratlong *et al.*, 2004). Viable parasites have been isolated from whole blood (Pocholle *et al.*, 2012), nodular lesions (Poli et al., 2002; Basso et al., 2016), liver (Maia *et al.*, 2015b; Silva *et al.*, 2020), spleen (Maia *et al.*, 2015b; Silva *et al.*, 2020), spleen (Maia *et al.*, 2015b; Silva *et al.*, 2007; Maia *et al.*, 2015b; Basso *et al.*, 2016; Silva *et al.*, 2020), and bone marrow (Silva *et al.*, 2020) of cats with leishmaniosis.

Polymerase chain reaction (PCR)-based tests has been allowed the identification of *Leishmania* DNA in several feline samples, including whole blood (Marcos *et al.*, 2009; Pocholle *et al.*, 2012; Pimenta *et al.*, 2015; Basso *et al.*, 2016; Attipa *et al.*, 2017a; Brianti *et al.*, 2019; Fernandez-Gallego *et al.*, 2020; Silva *et al.*, 2020), buffy coat (Pereira *et al.*, 2019c), conjunctival and oral swabs (Migliazzo *et al.*, 2015; Brianti *et al.*, 2019; da

Costa-Val et al., 2020), hair (Urbani et al., 2020), skin (Rüfenacht et al., 2005; da Silva et al., 2010; Richter et al., 2014; Maia et al., 2015b; Basso et al., 2016; Fernandez-Gallego et al., 2020; Silva et al., 2020), nasal tissue (Leal et al., 2018), liver (Maia et al., 2015b; Silva et al., 2020), spleen (Savani et al., 2004; Coelho et al., 2010; da Silva et al., 2010; Maia et al., 2015b; Pimenta et al., 2015; Silva et al., 2020; Fernandez-Gallego et al., 2020), kidneys (da Silva et al., 2010), lymph nodes (Poli et al., 2002; Pennisi et al., 2004; Coelho et al., 2010; ; da Silva et al., 2010; Maia et al., 2015b; Migliazzo et al., 2015; Pimenta et al., 2015; Silva et al., 2020), bone marrow (da Silva et al., 2010; Richter, Schaarschmidt-Kiener & Krudewig, 2014; Pimenta et al., 2015; Silva et al., 2020; Fernandez-Gallego et al., 2020), and inflammatory breast fluid (Pereira et al., 2019c). Conventional PCR, nested PCR, and real-time PCR (qPCR) targeting kinetoplast minicircle DNA (kDNA) or the small subunit ribosomal DNA (SSU-rDNA) multicopy genes have been widely used in routine veterinary practise for FeL diagnosis (Pimenta et al., 2015; Pereira et al., 2019c; Brianti et al., 2019) as well as in epidemiological studies concerning Leishmania infection in cats (Vilhena et al., 2013; Maia et al., 2014; Pereira et al., 2020). Nevertheless, two-step PCR when used to amplify stretches of multicopy genes has increased the sensitivity of detection and should be preferred for sample testing under suboptimal conditions (*i.e.*, where the parasite load tends to be low) such as when whole blood is used (Pereira et al., 2020). On the other hand, quantitative qPCR may further provide information about the amount of parasite DNA present in the sample (Galluzzi et al., 2018). This aspect is particularly relevant for monitoring the efficacy of anti-Leishmania treatments (Pocholle et al., 2012; Basso et al., 2016). However, it is important to highlight that a PCR positive result may only reflect a transient infection and, for this reason, should be carefully interpreted in a clinical context. PCR products may be followed subsequently analysed by restriction enzyme digestion (*i.e.*, restriction fragment length polymorphism) and/or DNA sequencing for parasite species identification (Metzdorf et al., 2017; Pereira et al., 2020).

The most common serological tests used to detect anti-*Leishmania* antibodies in cats are based on enzyme-linked immunosorbent assay (ELISA) and immunofluorescent antibody test (IFAT). The latter is considered as the reference test for the serodiagnosis of canine and human leishmaniosis (WHO, 2010; OIE, 2018). Persichetti *et al.* (2017) established 1:80 serum dilution as IFAT cut-off for FeL serodiagnosis, and demonstrated

that this test helps to detect subclinical or early *Leishmania* infections in cats. More recently, Iatta *et al.* (2020) validated IFAT as an accurate test to assess the exposure of cats to *L. infantum*, reporting positive and negative predictive values of 80.7 % and 89.9 %, respectively. Compared to IFAT, ELISA (cut-off 40 ELISA units) presents a better performance for the serodiagnosis of clinical FeL (Persichetti *et al.*, 2017). Western blot analysis is mainly intended for research and is rarely available in routine practice. However, this test seems to offer the best diagnostic performance (considering an 18 kDa band as a marker for positivity) to detect antibodies against *L. infantum* in cats (Persichetti *et al.*, 2017). Direct agglutination test has also occasionally been used in both clinical and epidemiological contexts for serological diagnosis of FeL (Pimenta *et al.*, 2015; Asgari *et al.*, 2020). Some authors have considered a cut-off value of 1:100 to distinguish infected from uninfected cats (Kongkaew *et al.*, 2007; Cardoso *et al.*, 2010; Maia *et al.*, 2015a; Lopes *et al.*, 2017; Asgari *et al.*, 2020; Neves *et al.*, 2020). Indirect hemagglutination was exclusively performed in epidemiological studies in domestic cats in Egypt (Michael *et al.*, 1982; Morsy *et al.*, 1988; Morsy & Abou el Seoud, 1994).

Cats with clinical leishmaniosis tend to present high antibody levels (Richter *et al.*, 2014; Maia *et al.*, 2015b; Pimenta *et al.*, 2015; Basso *et al.*, 2016), and specific treatment frequently leads to the reduction of anti-*Leishmania* antibodies (Pennisi *et al.*, 2004; Richter *et al.*, 2014; Basso *et al.*, 2016; Pereira *et al.*, 2019c). In some cases, an increase of antibody titres was associated with clinical relapse. Nevertheless, it is essential to emphasise that a positive serological result formally only reflects exposure to pathogens and should be interpreted in a clinical context (Paltrinieri *et al.*, 2016).

In conclusion, the diagnosis of FeL can be a real challenge for veterinarians and is seldom considered during the differential diagnosis. Therefore, the algorithm illustrated in Figure 8 is proposed for clinically healthy cats used as blood donors or for breeding purposes, and for cats with suspected leishmaniosis.

Type/test	Aim	Confirmation of clinical disease	Confirmation of subclinical disease	Preferential sample	Advantages	Disadvantages	Observations
Parasitological Cytology	Detection of parasites	+++	+	<ul> <li>Bone-marrow (FNB)</li> <li>Lymph node (FNB)</li> <li>Nodular lesions (FNB)</li> <li>Erosive/ulcerative skin lesions (Scraping)</li> </ul>	<ul> <li>Does not require specific laboratory equipment</li> <li>Low cost</li> <li>Rapid</li> <li>High specificity</li> </ul>	-Requires experienced observers - Strictly qualitative - Not suitable for identification at species level	- Amastigotes can be found in both intracellular and extracellular areas
Histopathology	Detection of parasites	+++	+	- Skin/ocular lesions - Bone marrow - Lymph-nodes - Spleen	<ul> <li>Preserves structure and maintains tissue pathology</li> <li>High specificity</li> <li>Good sensitivity using IHC</li> </ul>	<ul> <li>Invasive</li> <li>Requires experienced observers</li> <li>Requires specific laboratory equipment</li> <li>More laborious and time- consuming</li> <li>IHC is not widely available</li> <li>Only qualitative</li> <li>Not suitable for identification at the species level</li> </ul>	
Parasite culture	Isolation of viable parasites	++	+	<ul> <li>Biopsy lesions</li> <li>Bone marrow</li> <li>Lymph node</li> </ul>	<ul> <li>Provide parasites for further analysis</li> <li>Confirms active infection</li> <li>High specificity</li> </ul>	<ul> <li>Labour-intensive</li> <li>Restricted to specialised reference</li> <li>laboratories</li> <li>Up to more than 30 days to provide a result</li> <li>Only qualitative</li> <li>Not suitable for identification at species level</li> </ul>	- Aseptic sampling should be ensured - Biopsy sample must be homogenised in saline or culture medium under sterile conditions

Table 8. Common laboratory tests performed for diagnostic of *Leishmania* infection in domestic cats (*Felis catus*).

# CHAPTER 1

## General introduction

Molecular PCR	Detection of parasite DNA	+++	+++	- Biopsy lesions - Bone marrow - Lymph node	<ul> <li>Allows identification at species level</li> <li>High sensitivity and specificity</li> </ul>	<ul> <li>Transient infection cannot be excluded</li> <li>Requires specific laboratory equipment</li> <li>Requires vigilance against false- positive results</li> <li>Only qualitative</li> <li>Expensive</li> </ul>	<ul> <li>Protocols targeting multicopy genes are preferable for diagnosis</li> <li>Nested-PCR has more sensitivity than conventional PCR</li> </ul>
qPCR	Detection of parasite DNA	+++	+++	- Biopsy lesions - Bone marrow - Lymph node	<ul> <li>Allows identification at species level</li> <li>High sensitivity and specificity</li> <li>Quantification of parasite load</li> <li>Reduced cross-contamination probability</li> <li>Valuable for treatment follow-up</li> <li>Qualitative/quantitative</li> </ul>	<ul> <li>Transient infection cannot be excluded</li> <li>Standardised methods to parasite load quantification may not be offered by some laboratories.</li> <li>Expensive</li> </ul>	- Protocols targeting multicopy genes are preferable for diagnosis
Serological ELISA	Detection of specific antibodies	+++	++	- Serum - Plasma	<ul> <li>Valuable for treatment follow-up</li> <li>Relatively low cost</li> <li>Qualitative/quantitative</li> </ul>	<ul> <li>Possible cross- reactivity</li> <li>Difficult to assess results at threshold of positivity</li> <li>Not suitable for unambiguous identification at species level</li> </ul>	- Established cut-off (40 EU)
IFAT	Detection of specific antibodies	++	+++	- Serum - Plasma	<ul> <li>Valuable for treatment follow-up</li> <li>Relatively low cost</li> <li>Qualitative/quantitative</li> </ul>	-Requires experienced observer - Subjective interpretation - Possible cross- reactivity - Not suitable for unambiguous	<ul> <li>Reference method for the serodiagnosis of human and canine leishmanioses</li> <li>Established cut-off (1:80)</li> </ul>

#### General introduction

						identification at species level	
Western Blot	Detection of specific antibodies	+++	+++	- Serum - Plasma	- High sensitivity and specificity	<ul> <li>Labour-intensive</li> <li>Expensive</li> <li>Not available in routine practice</li> </ul>	- Marker for positivity: 18 kDA band

Abbreviations: ELISA, enzyme-linked immunosorbent assay; EU, ELISA units; FNB, fine-needle biopsy; IFAT, immunofluorescence antibody test; IHC, immunohistochemistry, KDa, kilodaltons; PCR, conventional/nested polymerase chain reaction; qPCR, real time polymerase chain reaction; WB, western blot. +++, recommended test; ++ suitable test; +, limited test.

General introduction

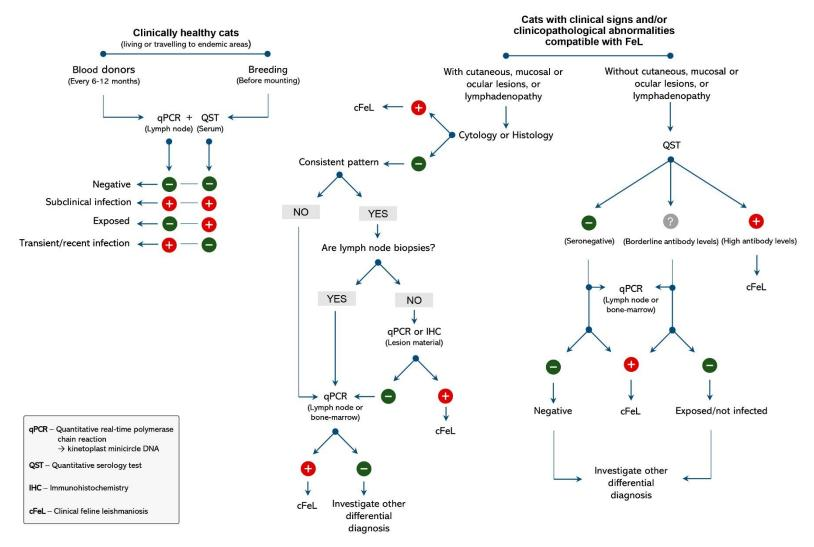

Figure 8. Proposed diagnostic algorithm for clinically healthy cats used as blood donors or for breeding, and cats with suspected leishmaniosis.

## 5.8. Treatment and prognosis

Treatment should be considered only after confirmation of disease (see section 6.). Although several treatment regimens have been empirically used for FeL (Table 9), no controlled studies about their efficacy and safety have yet been performed. Long-term administration of allopurinol as monotherapy is the most common regimen prescribed for FeL (Pennisi et al., 2004; Leiva et al., 2005; Rüfenacht et al., 2005; Marcos et al., 2009; Pocholle et al., 2012; Richter et al., 2014; Maia et al., 2015b; Migliazzo et al., 2015; Pimenta et al., 2015; Basso et al., 2016; Attipa et al., 2017a; Leal et al., 2018; Brianti et al., 2019; Pereira et al., 2019c; Altuzarra et al., 2020; Fernandez-Gallego et al., 2020). This drug is generally well-tolerated, but possible cases of cutaneous adverse reactions (Leal et al., 2018; Brianti et al., 2019), coprostasis (Maia et al., 2015b), and elevated liver enzymes (Rüfenacht et al., 2005) have been sporadically reported. Favourable results (*i.e.*, clinical cure or improvement of clinical status) with allopurinol as monotherapy have been commonly obtained (Pennisi et al., 2004; Leiva et al., 2005; Rüfenacht et al., 2005; Pocholle et al., 2012; Richter, Schaarschmidt-Kiener & Krudewig, 2014; Migliazzo et al., 2015; Pimenta et al., 2015; Attipa et al., 2017a; Altuzarra et al., 2020; Fernandez-Gallego et al., 2020). Nevertheless, relapse after discontinuation or low-dose administration (Pennisi et al., 2004; Leiva et al., 2005; Brianti et al., 2019; Pereira et al., 2019c) and no or poor response to allopurinol therapy have been occasionally reported, even in cats with no apparent history of concomitant infections or immunosuppressive therapies (Rüfenacht et al., 2005; Marcos et al., 2009; Basso et al., 2016; Fernandez-Gallego et al., 2020). Therefore, the combination of meglumine antimoniate and allopurinol has been proposed for FeL treatment, appearing to be more effective (Basso et al., 2016; Pereira et al., 2019c), but acute kidney injury has already been reported (Leal et al., 2018). Although controversial, this drug is suspected of inducing nephrotoxicity in dogs (reviewed by Roura et al., 2021). Thus, its use in cats with altered renal function should be carefully considered. Meglumine antimoniate plus ketoconazole was used in a cat with cutaneous and systemic signs of FeL, resulting in apparent clinical cure (Hervás et al., 1999). Miltefosine was recently used as an alternative to meglumine antimoniate in an azotemic cat, resulting in rapid clinical improvement (Leal et al., 2018). In this case, transient vomiting episodes were reported in the first week of treatment but were managed using antiemetics (i.e., maropitant). Nevertheless, Fernandez-Gallego et al. (2020) recently reported a case of FeL with concomitant FIV infection not responsive to miltefosine plus allopurinol (combination therapy). Pennisi *et al.* (2004) reported treatment failure in a seropositive cat for FIV, *T. gondii* and *B. henselae* suffering from leishmaniosis. In this case, three distinct regimens were used (*i.e.*, metronidazole plus spiramycin, fluconazole and itraconazole) (Pennisi *et al.*, 2004). In another cat with leishmaniosis associated with an invasive squamous cell carcinoma, domperidone was used after unsuccessful allopurinol monotherapy, but clinical signs remained after one month of treatment (Maia *et al.*, 2015b). The dietary supplement active hexose correlated compounds (AHCC) was recently suggested as a possible alternative maintenance therapy to allopurinol (Leal *et al.*, 2018). Surgical removal of lesions was also reported as an additional therapeutic approach (Hervás *et al.*, 2001; Rüfenacht *et al.*, 2005; Basso *et al.*, 2016).

Like in dogs, *Leishmania* parasites may persist in treated cats (Pocholle *et al.*, 2012; Pimenta *et al.*, 2015; Attipa *et al.*, 2017a), suggesting that treatment may lead to clinical cure but may not eliminate the infection.

Overall, FeL has a good prognosis even in cases with underlying viral infections (*i.e.*, FIV or FeLV) (Hervás *et al.*, 1999; Pennisi *et al.*, 2004; Rüfenacht *et al.*, 2005; Richter *et al.*, 2014; Migliazzo *et al.*, 2015; Pimenta *et al.*, 2015; Basso *et al.*, 2016; Attipa *et al.*, 2017a; Leal *et al.*, 2018; Pereira *et al.*, 2019c; Altuzarra *et al.*, 2020; Fernandez-Gallego *et al.*, 2020). On the other hand, panleukopaenia, acute kidney injury and lack of treatment seem to be critical factors associated with poor prognosis (Ozon *et al.*, 1998; Hervás *et al.*, 1999; Poli *et al.*, 2002; Pennisi *et al.*, 2004; Pimenta *et al.*, 2015; Fernandez-Gallego *et al.*, 2020).

CHAPTER 1 General introduction

## **Table 9.** Treatment regimens used for feline leishmaniosis.

Туре	Drug (regimen and dose)	Outcome	Adverse reactions <sup>a</sup>	Issues to consider	Reference
Monotherapy	Allopurinol (10-30 mg/kg or 100 mg/cat PO q12-24h; for long-term)	Variable (no response to clinical cure)	Increased liver enzymes; coprostasis <sup>b</sup> ; toxidermia	Secondary xanthine urolithiasis has been reported in dogs	(Pennisi <i>et al.</i> , 2004; Rüfenacht <i>et al.</i> , 2005; Marcos <i>et al.</i> , 2009; Pocholle <i>et al.</i> , 2012; Richter, Schaarschmidt-Kiener & Krudewig, 2014; Maia <i>et al.</i> , 2015b; Migliazzo <i>et al.</i> , 2015; Pimenta <i>et al.</i> , 2015; Basso <i>et al.</i> , 2016; Attipa <i>et al.</i> , 2017a; Leal <i>et al.</i> , 2018; Pereira <i>et al.</i> , 2019c; Brianti <i>et al.</i> , 2019; Altuzarra <i>et al.</i> , 2020; Fernandez-Gallego <i>et al.</i> , 2020)
	Domperidone (0.5 mg/kg PO q24h for 1 month)	No improvement	Not reported	Immunomodulatory drug used on prevention and treatment of CanL	(Maia et al., 2015b)
	Fluconazole (5 mg/kg PO	No response	Not reported	May be hepatotoxic	(Pennisi et al., 2004)
	q24h for 2 months) Itraconazole (50 mg/cat PO q24h for 2 months)	No response	Not reported	Hepatotoxic drug; may lead to suppression of adrenal function	(Pennisi et al., 2004)
Combination therapy	Meglumine antimoniate (50 mg/kg SC q24h for 25 days)	Not applicable	AKI - suspected	Treatment stopped due to AKI development; painful to administer; may be nephrotoxic (controversial)	(Leal et al., 2018)
	Meglumine antimoniate (300 mg/cat SC q24h for 4 months)	Resolution of clinical signs	See previous line	See previous line	(Fernandez-Gallego et al., 2020)
	Meglumine antimoniate (50 mg/kg SC q24h for 30 days) plus allopurinol (10 mg/kg PO q12-24h for long-term)	Variable (partial resolution of clinical signs to clinical cure)	See meglumine antimoniate and allopurinol monotherapy	Proposed for FeL refractory cases	(Pimenta et al., 2015; Basso et al., 2016; Pereira et al., 2019c; Fernandez-Gallego et al., 2020)
	Meglumine antimoniate (5 mg/kg SC q24h) plus ketoconazole (10 mg/kg q24h); 3 cycles of 4 weeks, 10 days apart	Resolution of lesions	Not reported; see meglumine antimoniate monotherapy	According to BSAVA (2020) ketoconazole is not recommended for cats	(Hervás et al., 1999)
	Metronidazole (25 mg/kg PO q24h for 35 days) plus spiramycin (150,000 IU/kg PO q24h for 35 days)	No response	Not reported		(Pennisi <i>et al.</i> , 2004)

Miltefosine (2 mg/kg PO q24h for 28 days) plus AHCO (½ tablet once daily for long- term)	U	Transient vomiting associated with miltefosine administration	Miltefosine licenced formulations for CanL contain propylene glycol which can hypothetically induce Heinz body haemolytic anaemia in cats (Pennisi & Persichetti, 2018)	(Leal <i>et al.</i> , 2018)
Miltefosine (2 mg/kg PO q24h for 28 days) plus allopurinol (10 mg/kg PO q12 for long-term)	No response	See previous line	See previous line	(Fernandez-Gallego et al., 2020)

<sup>a</sup> Reported during treatment of cats with clinical leishmaniosis; <sup>b</sup> associated with high doses (50 mg/kg q24h).

Abbreviations: AHCC, active hexose correlated compounds; AKI, acute kidney injury; CanL, canine leishmanosis; FeL, feline leishmaniosis; IU, internacional unit; PO, per os; SC, subcutaneous.

#### **5.9.** Prophylaxis and control

No vaccines or drugs preventing leishmaniosis are currently available for use in cats, and most repellents avoiding infection in dogs are toxic to these felids. In endemic areas, cats are frequently exposed to phlebotomine sand fly bites, and this is associated with an increased risk of Leishmania infection (Pereira et al., 2019b). Chemoprophylaxis may be achieved by using a matrix collar containing 10 % imidacloprid and 4.5 % flumethrin. This formulation showed to be safe and effective in reducing infection risk by L. infantum in cats (Brianti et al., 2017). Nevertheless, keeping cats indoors from dusk to dawn during the period of vector activity (April to November in Mediterranean areas; see Alten et al., 2016), as well as using physical barriers such as nets (i.e., mesh size – 1,240 holes/in<sup>2</sup>) on windows and doors (Faiman, Cuño & Warburg, 2009) may eschew exposure to phlebotomine sand fly bites, thereby minimising the risk of Leishmania infection. Spraying with residual insecticides on walls and roofs of human houses and animal shelters has been proposed as an additional measure for preventing CanL (Maroli et al., 2010). However, their use in environments with cats should be carefully considered since most of these products contain compounds (*i.e.*, pyrethrins or pyrethroids) that can induce feline toxicosis. Isoxazolines, namely afoxolaner and fluralaner, have been regarded as a new promising class of drugs for controlling CanL and human leishmaniosis in endemic areas (Miglianico et al., 2018; Bongiorno et al., 2020; Queiroga et al., 2020). A spot-on formulation of fluralaner (112.5-500 mg) is licensed for ectoparasite (*i.e.*, ticks, fleas, and mites) control in cats. This systemic insecticide induced long-term mortality of Lutzomyia longipalpis and Phlebotomus perniciosus (vectors of L. infantum in the New and Old Worlds, respectively) after feeding on treated dogs (Bongiorno et al., 2020; Queiroga et al., 2020). Similar results are expected to be observed in cats. Although studies are undoubtedly needed, this drug may also hypothetically represent an affordable indirect method for reducing Leishmania infection in cats in endemic areas. The detection and treatment of cats with leishmaniosis is also likely a beneficial control measure, as they may serve as a source of infection to phlebotomine sand fly vectors (Maroli et al., 2007; da Silva et al., 2010; Mendonça et al., 2020). In the absence of evidence indicating otherwise, Leishmania-infected cats should not be used for breeding or as blood donors due to the potential risk of transmission through blood transfusion and venereal/congenital infection, as reported in dogs (Owens *et al.*, 2001; Naucke & Lorentz, 2012).

In summary, and according to the current knowledge, the following prophylactic measures are proposed to prevent and control feline infection:

- i. In endemic areas, keeping cats indoors from dusk to dawn during the phlebotomine sand fly season should be encouraged.
- ii. Use of physical barriers on houses and animal shelters located in endemic areas with high vector density.
- iii. Use of a matrix collar containing 10 % imidacloprid and 4.5 % flumethrin as well topical solutions containing 112.5-500 mg of fluralaner in cats living in or travelling to (cover the time of travel) endemic areas during the known transmission season.
- iv. After the return from endemic areas, cats should be clinically evaluated and tested.
- v. Cats eligible for breeding and blood transfusion should be periodically tested.
- vi. Infected cats should not be used for breeding or as blood donors.
- vii. Cats with leishmaniosis should be treated and periodically monitored.

## 5.10. Public health considerations

Zoonotic visceral leishmaniosis (ZVL) caused by *L. infantum* is a life-threatening human disease endemic in the Mediterranean Basin, the Middle East, western Asia, and Brazil (WHO, 2010). Domestic dogs are considered the primary source of human infection, which typically occurs *via* the bites of female phlebotomine sand flies (WHO, 2010). Nevertheless, during the last years, cats have been deserved attention due to their potential enrolment in ZVL epidemiology, appearing now as possible primary or secondary reservoir hosts (Asfaram, Fakhar & Teshnizi, 2019). This hypothesis arises by the following reasons (Maroli *et al.*, 2007; da Silva *et al.*, 2010; GfK, 2016; Pereira *et al.*, 2019b, 2019c; Carneiro *et al.*, 2020; Fernandez-Gallego *et al.*, 2020; Mendonça *et al.*, 2020; Pereira *et al.*, 2020):

- i. Cats are frequently exposed to the bites of competent vectors.
- ii. Cats are naturally susceptible to *L. infantum* infection.
- iii. Feline infection often runs a subclinical course.
- iv. Parasites are frequently found in the skin and blood of infected cats.
- v. Naturally infected cats are infectious to competent vectors.
- vi. Naturally infected cats may be the source of infection to other mammals through competent vectors.
- vii. Strains of feline origin seem to be indistinguishable from those isolated from dogs, humans, and competent vectors.
- viii. Cats are among the most popular animals owned as a pet.
- ix. Cats are often present in domestic/peridomestic areas where transmission cycles occur.

#### **10.** Conclusion

In the last few years, several studies concerning *Leishmania* infection in cats have been conducted. Feline leishmaniosis has also gained importance appearing nowadays as an emergent disease. Nevertheless, its immunopathogenesis is poorly known. This protozoonosis is manifested by a broad spectrum of clinical signs and clinicopathological abnormalities, which, associated with the lack of standardised protocols, makes its diagnosis even more challenging for veterinarians. In this review, a diagnostic algorithm for FeL is proposed for clinical decision support. Treatment options currently available are empirical and suboptimal. The main form to prevent disease is to avoid infection. However, in contrast to dogs, very limited options are currently available to keep infective sand flies away from cats. Thus, a set of prevention guidelines were herein suggested.

## 6. Objectives and experimental design

The general objective of this PhD research project was to evaluate the putative role played by domestic cats (*Felis catus*) in the epidemiology of zoonotic leishmaniosis caused by *L. infantum*. For this purpose, the following specific objectives were set:

- i. Assess the exposure of cats to proven phlebotomine sand fly vectors of *L*. *infantum*.
- ii. Determine the proportion of *Leishmania* infection in cats in endemic *foci*.
- iii. Follow-up naturally infected cats (through clinical and parasitological examination).
- iv. Genetic characterisation of Leishmania strains isolated from cats.
- v. Assess the phenotypic behaviour of *L. infantum* strains isolated from cats under optimal, stress, and drug conditions.
- vi. Evaluate the infectivity of feline strains of *L. infantum* for feline, canine, and human host cells (macrophages).

The experimental design underlying the objectives outlined above is illustrated in Figure 9.

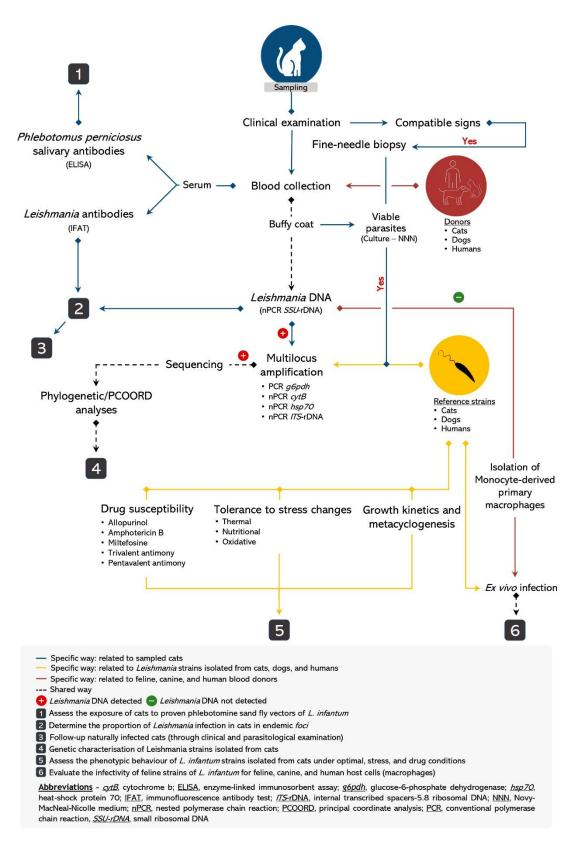

Figure 9. Flowchart of the experimental design.

## 7. References

- Abbate, J.M., Arfuso, F., Napoli, E., Gaglio, G., *et al.* (2019) *Leishmania infantum* in wild animals in endemic areas of southern Italy. *Comparative Immunology, Microbiology and Infectious Diseases*. 67, 101374.
- Akhoundi, M., Kuhls, K., Cannet, A., Votýpka, J., *et al.* (2016) A historical overview of the classification, evolution, and dispersion of *Leishmania* parasites and sandflies. *PLOS Neglected Tropical Diseases*. e0004349.
- Akhoundi, M., Downing, T., Votýpka, J., Kuhls, K., *et al.* (2017) *Leishmania* infections: Molecular targets and diagnosis. *Molecular Aspects of Medicine*. 57, 1–29.
- Akhtardanesh, B., Sharifi, I., Mohammadi, A., Mostafavi, M., et al. (2017) Feline visceral leishmaniasis in Kerman, southeast of Iran: Serological and molecular study. J Vector Borne Dis. 54 (1), 96–102.
- Akhtardanesh, B., Kheirandish, R., Sharifi, I., Mohammadi, A., *et al.* (2018) Low susceptibility of domestic cats to experimental *Leishmania infantum* infection. *Journal of vector borne diseases.* 55 (3), 230–234.
- Akhtardanesh, B., Moeini, E., Sharifi, I., Saberi, M., et al. (2020) Leishmania infection in cats positive for immunodeficiency virus and feline leukemia virus in an endemic region of Iran. Veterinary Parasitology: Regional Studies and Reports. 20, 100387.
- Akopyants, N.S., Kimblin, N., Secundino, N., Patrick, R., et al. (2009) Demonstration of genetic exchange during cyclical development of *Leishmania* in the sand fly vector. *Science*. 324 (5924), 265–268.
- Alcover, M.M., Ribas, A., Guillén, M.C., Berenguer, D., et al. (2020) Wild mammals as potential silent reservoirs of *Leishmania infantum* in a Mediterranean area. *Preventive Veterinary Medicine*. 175, 104874.
- Alten, B., Maia, C., Afonso, M.O., Campino, L., et al. (2016) Seasonal dynamics of phlebotomine sand fly species proven vectors of mediterranean leishmaniasis caused by *Leishmania infantum*. PLoS neglected tropical diseases. 10 (2), e0004458.
- Altuzarra, R., Movilla, R., Roura, X., Espada, Y., et al. (2020) Computed tomographic features of destructive granulomatous rhinitis with intracranial extension secondary to leishmaniasis in a cat. Veterinary Radiology & Ultrasound. 61 (6), E64–E68.
- Alvar, J., Vélez, I.D., Bern, C., Herrero, M., *et al.* (2012) Leishmaniasis worldwide and global estimates of its incidence. *PLoS ONE*. 7 (5) e35671.
- Andrade, B.B. & Teixeira, C.R. (2012) Biomarkers for exposure to sand flies bites as tools to aid control of leishmaniasis. *Frontiers in Immunology*. 3, 121.
- Aquino, D.M.C., Caldas, A.J.M., Miranda, J.C., Silva, A.A.M., *et al.* (2010) Short report: Epidemiological study of the association between anti-*Lutzomyia longipalpis* saliva antibodies and development of delayed-type hypersensitivity to *Leishmania* antigen. *American Journal of Tropical Medicine and Hygiene.* 83 (4), 825–827.

- Asfaram, S., Fakhar, M. & Teshnizi, S.H. (2019) Is the cat an important reservoir host for visceral leishmaniasis? A systematic review with meta-analysis. *Journal of Venomous Animals and Toxins Including Tropical Diseases*. 25, e20190012.
- Asgari, Q., Mohammadpour, I., Bozorg-Ghalati, F., Motazedian, M.H., *et al.* (2020) Alarming: high prevalence of *Leishmania infantum* infection in cats from southern Iran based on molecular and serological methods. *Annals of parasitology*. 66 (2), 143– 156.
- Attipa, C., Neofytou, K., Yiapanis, C., Martínez-Orellana, P., et al. (2017a) Follow-up monitoring in a cat with leishmaniosis and coinfections with *Hepatozoon felis* and ' *Candidatus* Mycoplasma haemominutum'. *Journal of Feline Medicine and Surgery Open Reports*. 3 (2), 205511691774045.
- Attipa, C., Papasouliotis, K., Solano-Gallego, L., Baneth, G., *et al.* (2017b) Prevalence study and risk factor analysis of selected bacterial, protozoal and viral, including vector-borne, pathogens in cats from Cyprus. *Parasites and Vectors*. 10 (1).
- Van der Auwera, G., Maes, I., De Doncker, S., Ravel, C., *et al.* (2013) Heat-shock protein 70 gene sequencing for *Leishmania* species typing in European tropical infectious disease clinics. *Eurosurveillance*. 18 (30), 20543.
- Ayllón, T., Tesouro, M.A., Amusategui, I., Villaescusa, A., et al. (2008) Serologic and molecular evaluation of *Leishmania infantum* in cats from central Spain. Annals of the New York Academy of Sciences. 1149, 361-364.
- Ayllón, T., Diniz, P.P.V.P., Breitschwerdt, E.B., Villaescusa, A., et al. (2012) Vectorborne diseases in client-owned and stray cats from Madrid, Spain. Vector-Borne and Zoonotic Diseases. 12 (2), 143–150.
- Baneth, G., Nachum-Biala, Y., Zuberi, A., Zipori-Barki, N., et al. (2020) Leishmania infection in cats and dogs housed together in an animal shelter reveals a higher parasite load in infected dogs despite a greater seroprevalence among cats. Parasites and Vectors. 13 (1), 115.
- Basso, M.A., Marques, C., Santos, M., Duarte, A., et al. (2016) Successful treatment of feline leishmaniosis using a combination of allopurinol and N-methyl- glucamine antimoniate. *Journal of Feline Medicine and Surgery Open Reports*. 2 (1), 205511691663000.
- Bates, P.A. (2007) Transmission of *Leishmania* metacyclic promastigotes by phlebotomine sand flies. *International journal for parasitology*. 37 (10), 1097–1106.
- Bates, P.A. (2018) Revising *Leishmania*'s life cycle. *Nature microbiology*. 3 (5), 529–530.
- Benassi, J.C., Benvenga, G.U., Ferreira, H.L., Pereira, V.F., et al. (2017) Detection of Leishmania infantum DNA in conjunctival swabs of cats by quantitative real-time PCR. Experimental Parasitology. 177, 93–97.
- Berenguer, L.K.A.R., Gomes, C.F.C. de A., Nascimento, J. de O., Bernardi, J.C.M., *et al.* (2020) *Leishmania infantum* infection in a domestic cat: a real threat or an occasional finding? *Acta Parasitologica*. 10.1007/s11686-020-00294-z.

- Bezerra, J.A.B., De Medeiros Oliveira, I.V.P., Yamakawa, A.C., Nilsson, M.G., et al. (2019) Serological and molecular investigation of *Leishmania* spp. infection in cats from an area endemic for canine and human leishmaniasis in northeast Brazil. *Revista Brasileira de Parasitologia Veterinaria*. 28 (4), 790–796.
- Boelaert, M. & Sundar, S. (2013) Leishmaniasis. In: Jeremy Farrar, Peter Hotez, Thomas Junghanss, Gagandeep Kang, et al. (eds.). *Manson's Tropical Diseases*. 23<sup>rd</sup> edition. Missouri, Elsevier Saunders. pp. 631–651.
- Bonfante-Garrido, R., Urdaneta, I., Urdaneta, R. & Alvarado, J. (1991) Natural infection of cats with *Leishmania* in Barquisimeto, Venezuela. *Transactions of the Royal Society of Tropical Medicine and Hygiene*. 85 (1), 53.
- Bongiorno, G., Di Muccio, T., Bianchi, R., Gramiccia, M., et al. (2019) Laboratory transmission of an Asian strain of *Leishmania tropica* by the bite of the southern European sand fly *Phlebotomus perniciosus*. International Journal for Parasitology. 49 (6), 417–421.
- Bongiorno, G., Meyer, L., Evans, A., Lekouch, N., *et al.* (2020) A single oral dose of fluralaner (Bravecto®) in dogs rapidly kills 100% of blood-fed *Phlebotomus perniciosus*, a main visceral leishmaniasis vector, for at least 1 month after treatment. *Medical and Veterinary Entomology*. 34 (2), 240–243.
- Braga, A.R.C., Corrêa, A.P.F.L., Camossi, L.G., Da Silva, R.C., et al. (2014) Coinfection by *Toxoplasma gondii* and *Leishmania* spp. in domestic cats (felis catus) in state of mato grosso do sul. *Revista da Sociedade Brasileira de Medicina Tropical*. 47 (6), 796–797.
- Braga, A.R.C., Langoni, H. & Lucheis, S.B. (2014) Evaluation of canine and feline leishmaniasis by the association of blood culture, immunofluorescent antibody test and polymerase chain reaction. 20 (1), 5.
- Bresciani, K.D.S., Serrano, A.C.M., Matos, L.V.S. de, Savani, E.S.M.M., et al. (2010) Ocorrência de Leishmania spp. em felinos do município de Araçatuba, SP. Revista Brasileira de Parasitologia Veterinária. 19 (02), 127–129.
- Brianti, E., Falsone, L., Napoli, E., Gaglio, G., *et al.* (2017) Prevention of feline leishmaniosis with an imidacloprid 10%/flumethrin 4.5% polymer matrix collar. *Parasites and Vectors.* 10 (1), 334.
- Brianti, E., Celi, N., Napoli, E., Abbate, J.M., *et al.* (2019) Treatment and long-term follow-up of a cat with leishmaniosis. *Parasites & Vectors.* 12 (1), 121.
- BSAVA (2020) *Small Animal Formulary*. 10<sup>th</sup> edition. Fergus Allerton (ed.). Gloucester, British Small Animal Veterinary Association. Part A.
- Burza, S., Croft, S.L. & Boelaert, M. (2018) Leishmaniasis. *The Lancet*. 392 (10151), 951-970.
- Can, H., Döşkaya, M., Özdemir, H.G., Şahar, E.A., et al. (2016) Seroprevalence of Leishmania infection and molecular detection of Leishmania tropica and Leishmania infantum in stray cats of İzmir, Turkey. Experimental Parasitology. 167, 109–114.

- Cantacessi, C., Dantas-Torres, F., Nolan, M.J. & Otranto, D. (2015) The past, present, and future of *Leishmania* genomics and transcriptomics. *Trends in parasitology*. 31 (3), 100–108.
- Cardia, D.F.F., Camossi, L.G., Neto, L. da S., Langoni, H., et al. (2013) Prevalence of Toxoplasma gondii and Leishmania spp. infection in cats from Brazil. Veterinary Parasitology. 197 (3–4), 634–637.
- Cardoso, L., Lopes, A.P., Sherry, K., Schallig, H., *et al.* (2010) Low seroprevalence of *Leishmania infantum* infection in cats from northern Portugal based on DAT and ELISA. *Veterinary Parasitology*. 174 (1–2), 37–42.
- Carneiro, L.A., Vasconcelos dos Santos, T., do Rêgo Lima, L.V. do R., Ramos, P.K.S., et al. (2020) First report on feline leishmaniasis caused by *Leishmania* (*Leishmania*) amazonensis in Amazonian Brazil. Veterinary Parasitology: Regional Studies and Reports. 19, 100360.
- Chanmol, W., Jariyapan, N., Somboon, P., Bates, M.D., et al. (2019) Development of Leishmania orientalis in the sand fly Lutzomyia longipalpis (Diptera: Psychodidae) and the biting midge Culicoides soronensis (Diptera: Ceratopogonidae). Acta Tropica. 199, 105157.
- Chatzis, M.K., Andreadou, M., Leontides, L., Kasabalis, D., *et al.* (2014a) Cytological and molecular detection of *Leishmania infantum* in different tissues of clinically normal and sick cats. *Veterinary Parasitology*. 202 (3–4), 217–225.
- Chatzis, M.K., Leontides, L., Athanasiou, L. V., Papadopoulos, E., *et al.* (2014b) Evaluation of indirect immunofluorescence antibody test and enzyme-linked immunosorbent assay for the diagnosis of infection by *Leishmania infantum* in clinically normal and sick cats. *Experimental parasitology*. 147, 54–59.
- Chatzis, M.K., Xenoulis, P.G., Leontides, L., Kasabalis, D., *et al.* (2020) Evaluation of clinicopathological abnormalities in sick cats naturally infected by *Leishmania infantum*. *Heliyon*. 6 (10), e05177.
- Clements, M.F., Gidwani, K., Kumar, R., Hostomska, J., *et al.* (2010) Measurement of recent exposure to *Phlebotomus argentipes*, the vector of indian visceral leishmaniasis, by using human antibody responses to sand fly saliva. *American Journal of Tropical Medicine and Hygiene*. 82 (5), 801–807.
- Coelho, W.M.D., de Lima, V.M.F., do Amarante, A.F.T., Langoni, H., et al. (2010) Occurrence of Leishmania (Leishmania) chagasi in a domestic cat (Felis catus) in Andradina, São Paulo, Brazil: Case report. Revista Brasileira de Parasitologia Veterinaria. 19 (4), 256–258.
- Coelho, W.M.D., Do Amarante, A.F.T., De Carvalho Apolinário, J., Coelho, N.M.D., et al. (2011a) Seroepidemiology of *Toxoplasma gondii*, *Neospora caninum*, and *Leishmania* spp. infections and risk factors for cats from Brazil. *Parasitology Research*. 109 (4), 1009–1013.
- Coelho, W.M.D., Richini-Pereira, V.B., Langoni, H. & Bresciani, K.D.S. (2011b) Molecular detection of *Leishmania* sp. in cats (*Felis catus*) from Andradina Municipality, São Paulo State, Brazil. *Veterinary Parasitology*. 176 (2–3), 281–282.

- Colella, V., Hodžić, A., Iatta, R., Baneth, G., et al. (2019) Zoonotic leishmaniasis, Bosnia and Herzegovina. *Emerging Infectious Diseases*. 25 (2), 385-386.
- Colmenares, M., Kar, S., Goldsmith-Pestana, K. & McMahon-Pratt, D. (2002) Mechanisms of pathogenesis: Differences amongst *Leishmania* species. *Transactions* of the Royal Society of Tropical Medicine and Hygiene. 96 (Suppl. 1), S3-7.
- da Costa-Val, A.P., Coura, F.M., Barbieri, J. de M., Diniz, L., *et al.* (2020) Serological study of feline leishmaniasis and molecular detection of *Leishmania infantum* and *Leishmania braziliensis* in cats (*Felis catus*). *Revista Brasileira de Parasitologia Veterinaria.* 29 (2), 1–12.
- Coura, F.M., Passos, S.K.P., Pelegrino, M. de O.F., Leme, F. de O.P., et al. (2018) Serological, molecular, and microscopic detection of *Leishmania* in cats (*Felis catus*) in Belo Horizonte, Minas Gerais State, Brazil. *Revista Brasileira de Parasitologia Veterinaria*. 27 (4), 570–574.
- Craig, M.T., Barton, C.L., Mercer, S.H., Droleskey, B.E., *et al.* (1986) Dermal leishmaniasis in a texas cat. *American Journal of Tropical Medicine and Hygiene*. 35 (6), 1100–1102.
- Cruz, I., Cañavate, C., Rubio, J.M., Morales, M.A., et al. (2002) A nested polymerase chain reaction (Ln-PCR) for diagnosing and monitoring *Leishmania infantum* infection in patients co-infected with human immunodeficiency virus. *Transactions of* the Royal Society of Tropical Medicine and Hygiene. 96 (Suppl. 1), S185-189.
- Cupolillo, E., Medina-Acosta, E., Noyes, H., Momen, H., et al. (2000) A revised classification for *Leishmania* and *Endotrypanum*. *Parasitology Today*. 16 (4), 142–144.
- Dedola, C., Zobba, R., Varcasia, A., Visco, S., et al. (2018) Serological and molecular detection of *Leishmania infantum* in cats of Northern Sardinia, Italy. *Veterinary Parasitology: Regional Studies and Reports*. 13, 120–123.
- Del Río, L., Chitimia, L., Cubas, A., Victoriano, I., et al. (2014) Evidence for widespread Leishmania infantum infection among wild carnivores in L. infantum periendemic northern Spain. Preventive Veterinary Medicine. 113 (4), 430–435.
- Di Mattia, D., Fondevila, D., Abramo, F. & Fondati, A. (2018) A retrospective histopathological, immunohistochemical and molecular study of the presence of Leishmania spp. in the skin of cats with head and neck ulcerative dermatitis. *Veterinary Dermatology*. 29 (3), 212-e76.
- Diakou, A., Papadopoulos, E. & Lazarides, K. (2009) Specific anti-Leishmania spp. antibodies in stray cats in Greece. Journal of Feline Medicine and Surgery. 11 (8), 728–730.
- Diakou, A., Di Cesare, A., Accettura, P.M., Barros, L., *et al.* (2017) Intestinal parasites and vector-borne pathogens in stray and free-roaming cats living in continental and insular Greece Christian Johnson (ed.). *PLoS neglected tropical diseases*. 11 (1), e0005335.

- Díaz E. & Ponte-Sucre, A. (2018) Leishmaniasis: The biology of a parasite. In: Alicia Ponte-Sucre & Maritza Padrón-Nieves (eds.). Drug resistance in Leishmania parasites

   consequences, molecular mechanism and possible treatments. 2<sup>nd</sup> edition. Switzerland, Springer International Publishing. pp. 1–16.
- Dincer, E., Ozkul, A., Gargari, S. & Ergunay, K. (2015) Potential Animal Reservoirs of Toscana Virus and Coinfections with *Leishmania infantum* in Turkey. *The American Journal of Tropical Medicine and Hygiene*. 92 (4), 690–697.
- Dincer, E., Karapinar, Z., Oktem, M., Ozbaba, M., *et al.* (2016) Canine infections and partial S segment sequence analysis of toscana virus in Turkey. *Vector-Borne and Zoonotic Diseases.* 16 (9), 611–618.
- Dostálová, A. & Volf, P. (2012) *Leishmania* development in sand flies: parasite-vector interactions overview. *Parasites and Vectors*. 5 (1), 1–12.
- Doucoure, S., Cornelie, S., Drame, P.M., Marie, A., et al. (2015) Biomarkers of vector bites: Arthropod immunogenic salivary proteins in vector-borne diseases control. In: Victor Preedy & Vinood Patel (eds.). General methods in biomarker research and their applications. London, Springer International Publishing. pp. 1177–1205.
- Duarte, A., Castro, I., Pereira da Fonseca, I.M., Almeida, V., et al. (2010) Survey of infectious and parasitic diseases in stray cats at the Lisbon Metropolitan Area, Portugal. Journal of Feline Medicine and Surgery. 12 (6), 441–446.
- Dvorak, V., Shaw, J. & Volf, P. (2018) Parasite biology: the vectors. In: F Bruschi & L Gradoni (eds.). *The leishmaniases: old neglected tropical diseases*. Austria, Springer Verlag. pp. 31–77.
- Ebani, V.V., Guardone, L., Marra, F., Altomonte, I., *et al.* (2020) Arthropod-borne pathogens in stray cats from northern italy: A serological and molecular survey. *Animals.* 10 (12), 1–16.
- Faiman, R., Cuño, R. & Warburg, A. (2009) Control of phlebotomine sand flies with vertical fine-mesh nets. *Journal of Medical Entomology*. 46 (4), 820–831.
- Fatollahzadeh, M., Khanmohammadi, M., Bazmani, A., Mirsamadi, N., et al. (2016) Survey of feline visceral leishmaniasis in Azarshahr area, north west of Iran, 2013. *Journal of Parasitic Diseases*. 40 (3), 683–687.
- Fernandez-Gallego, A., Feo Bernabe, L., Dalmau, A., Esteban-Saltiveri, D., et al. (2020) Feline leishmaniosis: diagnosis, treatment and outcome in 16 cats. *Journal of Feline Medicine and Surgery*. 22 (10), 993–1007.
- Figueiredo, F.B., Bonna, I.C.F., Nascimento, L.D., Da Costa, T., et al. (2009) Avaliação sorológica para detecção de anticorpos anti-*Leishmania* em cães e gatos no bairro de Santa Rita de Cássia, Município de Barra Mansa, Estado do Rio de Janeiro. *Revista da Sociedade Brasileira de Medicina Tropical*. 42 (2), 141–145.
- Galluzzi, L., Ceccarelli, M., Diotallevi, A., Menotta, M., et al. (2018) Real-time PCR applications for diagnosis of leishmaniasis. *Parasites and Vectors*. 11 (1), 1–13.
- GfK (2016) *Pet ownership*. Available from: https://cdn2.hubspot.net/hubfs/2405078/cms-

pdfs/fileadmin/user\_upload/country\_one\_pager/nl/documents/global-gfk-survey\_pet-ownership\_2016.pdf [Accessed: 12 April 2021].

- Gomes, R. & Oliveira, F. (2012) The immune response to sand fly salivary proteins and its influence on *Leishmania* immunity. *Frontiers in Immunology*. 3, 110.
- Gomes, R.B., Brodskyn, C., de Oliveira, C.I., Costa, J., et al. (2002) Seroconversion against Lutzomyia longipalpis saliva concurrent with the development of anti– Leishmania chagasi delayed-type hypersensitivity. The Journal of Infectious Diseases. 186 (10), 1530–1534.
- Gradoni, L. (2018) A brief introduction to leishmaniasis epidemiology. In: F Bruschi & L Gradoni (eds.). *The leishmaniases: old neglected tropical diseases*. Austria, Springer Verlag. pp. 1–13.
- Grevot, A., Jaussaud Hugues, P., Marty, P., Pratlong, F., *et al.* (2005) Leishmaniosis due to *Leishmania infantum* in a FIV and FeLV positive cat with a squamous cell carcinoma diagnosed with histological, serological and isoenzymatic methods. *Parasite*. 12 (3), 271–275.
- Hatam, G.R., Adnani, S.J., Asgari, Q., Fallah, E., et al. (2010) First Report of Natural Infection in Cats with *Leishmania infantum* in Iran. Vector-Borne and Zoonotic Diseases. 10 (3), 313–316.
- Headley, S.A., Pimentel, L.A., de Amorim, I.F.G., Amude, A.M., et al. (2019) Immunohistochemical characterization of cutaneous leishmaniasis in cats from Central-west Brazil. Veterinary Parasitology: Regional Studies and Reports. 17, 100290.
- Herrera, G., Hernández, C., Ayala, M.S., Flórez, C., et al. (2017) Evaluation of a multilocus sequence typing (MLST) scheme for *Leishmania (Viannia) braziliensis* and *Leishmania (Viannia) panamensis* in Colombia. Parasites & Vectors. 10 (1), 236.
- Hervás, J., Chacón-M De Lara, F., Sdnchez-Isarria, M.A., Pellicer, S., et al. (1999) Two cases of feline visceral and cutaneous leishmaniosis in Spain. Journal of Feline Medicine and Surgery.1 (2), 101-105.
- Hervás, J., Chacón-Manrique De Lara, F., López, J., Gómez-Villamandos, J.C., et al. (2001) Granulomatous (pseudotumoral) iridociclitis associated with leishmaniasis in a cat. Veterinary Record. 149 (20), 624–625.
- Hostomska, J., Rohousova, I., Volfova, V., Stanneck, D., et al. (2008) Kinetics of canine antibody response to saliva of the sand fly *Lutzomyia longipalpis*. Vector borne and zoonotic diseases. 8 (4), 443–450.
- Hubálek, Z. (2003) Emerging human infectious diseases: Anthroponoses, zoonoses, and sapronoses. *Emerging Infectious Diseases*. 9 (3) 403–404.
- Iatta, R., Furlanello, T., Colella, V., Tarallo, V.D., et al. (2019) A nationwide survey of Leishmania infantum infection in cats and associated risk factors in Italy. PLoS Neglected Tropical Diseases. 13 (7), e0007594.

- Iatta, R., Trerotoli, P., Lucchese, L., Natale, A., *et al.* (2020) Validation of a new immunofluorescence antibody test for the detection of *Leishmania infantum* infection in cats. *Parasitology Research*. 119 (4), 1381–1386.
- Inbar, E., Shaik, J., Iantorno, S.A., Romano, A., *et al.* (2019) Whole genome sequencing of experimental hybrids supports meiosis-like sexual recombination in *Leishmania*. *PLOS Genetics.* 15 (5), e1008042.
- Jariyapan, N., Daroontum, T., Jaiwong, K., Chanmol, W., *et al.* (2018) *Leishmania* (*Mundinia*) *orientalis* n. sp. (Trypanosomatidae), a parasite from Thailand responsible for localised cutaneous leishmaniasis. *Parasites and Vectors.* 11 (1), 351.
- Junsiri, W., Wongnarkpet, S., Chimnoi, W., Kengradomkij, C., *et al.* (2017) Seroprevalence of *Leishmania* infection in domestic animals in Songkhla and Satun provinces, southern Thailand. *Tropical Biomedicine*. 34 (2), 352–362.
- Karakuş, M., Arserim, S.K., Erişöz Kasap, Ö., Pekağırbaş, M., *et al.* (2019) Vector and reservoir surveillance study in a canine and human leishmaniasis endemic area in most western part of Turkey, Karaburun. *Acta Tropica*. 190, 177–182.
- Kato, H., Cáceres, A.G. & Hashiguchi, Y. (2016) First evidence of a hybrid of *Leishmania* (*Viannia*) braziliensis/L. (V.) peruviana DNA detected from the phlebotomine sand fly Lutzomyia tejadai in Peru. PLoS neglected tropical diseases. 10 (1), e0004336.
- Killick-Kendrick, R. (1999) The biology and control of phlebotomine sand flies. *Clinics in Dermatology*. 17 (3) 279–289.
- Kirkpatrick, C.E., Farrell, J.P. & Goldschmidt, M.H. (1984) Leishmania chagasi and L. donovani: experimental infections in domestic cats. Experimental Parasitology. 58 (2), 125–131.
- Kongkaew, W., Siriarayaporn, P., Leelayoova, S., Supparatpinyo, K., *et al.* (2007) Autochthonous visceral leishmaniasis: a report of a second case in Thailand. *Southeast Asian Journal of Tropical Medicine and Public Health.* 38 (1), 8–12.
- Kostalova, T., Lestinova, T., Maia, C., Sumova, P., *et al.* (2017) The recombinant protein rSP03B is a valid antigen for screening dog exposure to *Phlebotomus perniciosus* across foci of canine leishmaniasis. *Medical and veterinary entomology.* 31 (1), 88–93.
- Kovalenki, D.A., Nayrova, R.M., Ponomareva, V.I., Fatullaeva, A.A., et al., (2011) Human and canine visceral leishmaniasis in the Papsky District, Namangan Region, Uzbekistan: seroepidemiological and seroepizootological surveys. *Meditsinskaya Parazitologiya i Parazitarnye Bolezni*. 3, 32-37.
- Kwakye-Nuako, G., Mosore, M.-T., Duplessis, C., Bates, M.D., *et al.* (2015) First isolation of a new species of *Leishmania* responsible for human cutaneous leishmaniasis in Ghana and classification in the *Leishmania enriettii* complex. *International Journal for Parasitology*. 45 (11), 679-684.
- Latrofa, M.S., Iatta, R., Toniolo, F., Furlanello, T., *et al.* (2020) A molecular survey of vector-borne pathogens and haemoplasmas in owned cats across Italy. *Parasites and Vectors*. 13 (1), 116.

- Leal, R.O., Pereira, H., Cartaxeiro, C., Delgado, E., *et al.* (2018) Granulomatous rhinitis secondary to feline leishmaniosis: report of an unusual presentation and therapeutic complications. *JFMS open reports*. 4 (2), 2055116918811374.
- Leelayoova, S., Siripattanapipong, S., Manomat, J., Piyaraj, P., et al. (2017) Leishmaniasis in Thailand: A review of causative agents and situations. American Journal of Tropical Medicine and Hygiene. 96 (3), 534–542.
- Leiva, M., Lloret, A., Peña, T. & Roura, X. (2005) Therapy of ocular and visceral leishmaniasis in a cat. *Veterinary Ophthalmology*. 8 (1), 71–75.
- Leonel, J.A.F., Vioti, G., Alves, M.L., Benassi, J.C., *et al.* (2020) Leishmaniasis in cat shelters: a serological, molecular and entomological study. *Transboundary and Emerging Diseases*. 67 (5), 2013–2019.
- Lestinova, T., Rohousova, I., Sima, M., de Oliveira, C.I., *et al.* (2017) Insights into the sand fly saliva: blood-feeding and immune interactions between sand flies, hosts, and *Leishmania*. *PLoS neglected tropical diseases*. 11 (7), e0005600.
- Lima, C., Colella, V., Latrofa, M.S., Cardoso, L., et al. (2019) Molecular detection of Leishmania spp. in dogs and a cat from Doha, Qatar. Parasites and Vectors. 12 (1), 125.
- Longoni, S.S., López-Cespedes, A., Sánchez-Moreno, M., Bolio-Gonzalez, M.E., et al. (2012) Detection of different *Leishmania* spp. and *Trypanosoma cruzi* antibodies in cats from the Yucatan Peninsula (Mexico) using an iron superoxide dismutase excreted as antigen. *Comparative Immunology, Microbiology and Infectious Diseases*. 35 (5), 469–476.
- Lopes, A.P., Oliveira, A.C., Granada, S., Rodrigues, F.T., *et al.* (2017) Antibodies to *Toxoplasma gondii* and *Leishmania* spp. in domestic cats from Luanda, Angola. *Veterinary Parasitology*. 239, 15–18.
- Lukeš, J., Guilbride, D.L., Votýpka, J., Zíková, A., *et al.* (2002) Kinetoplast DNA network: evolution of an improbable structure. *Eukaryotic Cell.* 1 (4), 495–502.
- Maia, C. & Campino, L. (2018) Biomarkers associated with Leishmania infantum exposure, infection, and disease in dogs. Frontiers in Cellular and Infection Microbiology. 8, 302.
- Maia, C. & Cardoso, L. (2015) Spread of *Leishmania infantum* in Europe with dog travelling. *Veterinary Parasitology*. 213 (1–2), 2–11.
- Maia, C., Nunes, M. & Campino, L. (2008) Importance of cats in zoonotic leishmaniasis in Portugal. *Vector-Borne and Zoonotic Diseases*. 8 (4), 555–560.
- Maia, C., Gomes, J., Cristóvão, J., Nunes, M., et al. (2010) Feline Leishmania infection in a canine leishmaniasis endemic region, Portugal. Veterinary parasitology. 174 (3– 4), 336–340.
- Maia, C., Ramos, C., Coimbra, M., Bastos, F., *et al.* (2014) Bacterial and protozoal agents of feline vector-borne diseases in domestic and stray cats from southern Portugal. *Parasites and Vectors*. 7 (1), 115.

- Maia, C., Ramos, C., Coimbra, M., Cardoso, L., et al. (2015a) Prevalence of Dirofilaria immitis antigen and antibodies to Leishmania infantum in cats from southern Portugal. Parasitology international. 64 (2), 154–156.
- Maia, C., Sousa, C., Ramos, C., Cristóvão, J.M., *et al.* (2015b) First case of feline leishmaniosis caused by *Leishmania infantum* genotype E in a cat with a concurrent nasal squamous cell carcinoma. *JFMS open reports*. 1 (2), 2055116915593969.
- Maia, C., Dantas-Torres, F. & Campino, L. (2018) Parasite biology: the reservoir hosts.
  In: F Bruschi & L Gradoni (eds.). *The leishmaniases: old neglected tropical diseases*.
  Austria, Springer Verlag. pp. 79–106.
- Maia, C., Cristóvão, J., Pereira, A., Kostalova, T., *et al.* (2020) Monitoring *Leishmania* infection and exposure to *Phlebotomus perniciosus* using minimal and non-invasive canine samples. *Parasites & Vectors.* 13 (1), 119.
- Marcondes, M., Hirata, K.Y., Vides, J.P., Sobrinho, L.S.V., *et al.* (2018) Infection by Mycoplasma spp., feline immunodeficiency virus and feline leukemia virus in cats from an area endemic for visceral leishmaniasis. *Parasites and Vectors*. 11 (1), 131.
- Marcos, R., Santos, M., Malhaõ, F., Pereira, R., *et al.* (2009) Pancytopenia in a cat with visceral leishmaniasis. *Veterinary Clinical Pathology*. 38 (2), 201–205.
- Marenzoni, M.L., Lauzi, S., Miglio, A., Coletti, M., et al. (2018) Comparison of three blood transfusion guidelines applied to 31 feline donors to minimise the risk of transfusion-transmissible infections. *Journal of Feline Medicine and Surgery*. 20 (8), 663–673.
- Maroli, M., Pennisi, M.G., Di Muccio, T., Khoury, C., *et al.* (2007) Infection of sandflies by a cat naturally infected with *Leishmania infantum*. *Veterinary Parasitology*. 145 (3–4), 357–360.
- Maroli, M., Gradoni, L., Oliva, G., Castagnaro, M., *et al.* (2010) Guidelines for prevention of leishmaniasis in dogs. *Journal of the American Veterinary Medical Association.* 236 (11), 1200–1206.
- Maroli, M., Feliciangeli, M.D., Bichaud, L., Charrel, R.N., *et al.* (2013) Phlebotomine sandflies and the spreading of leishmaniases and other diseases of public health concern. *Medical and Veterinary Entomology*. 27 (2), 123–147.
- Martín-Martín, I., Molina, R. & Jiménez, M. (2015) Kinetics of anti-*Phlebotomus perniciosus* saliva antibodies in experimentally bitten mice and rabbits. *PLoS ONE*. 10 (11), e0140722.
- Martín-Sánchez, J., Acedo, C., Muñoz-Pérez, M., Pesson, B., et al. (2007) Infection by Leishmania infantum in cats: epidemiological study in Spain. Veterinary Parasitology. 145 (3–4), 267–273.
- Marzouki, S., Ben Ahmed, M., Boussoffara, T., Abdeladhim, M., et al. (2011) Characterization of the antibody response to the saliva of *Phlebotomus papatasi* in people living in endemic areas of cutaneous leishmaniasis. *American Journal of Tropical Medicine and Hygiene*. 84 (5), 653–661.

- de Matos, A.M.R.N., Caldart, E.T., Ferreira, F.P., Monteiro, K.C., *et al.* (2018) Antibodies anti-trypanosomatides in domestic cats in Paraná: who is at highest risk of infection? *Revista Brasileira de Parasitologia Veterinaria*. 27 (2), 232–236.
- Maurício, I. (2018) Leishmania taxonomy. In: F Bruschi & L Gradoni (eds.). *The leishmaniases: old neglected tropical diseases*. Austria, Springer Verlag. pp. 15–30.
- Mccown, M. & Grzeszak, B. (2010) Zoonotic and infectious disease surveillance in Central America: Honduran feral cats positive for *Toxoplasma*, *Trypanosoma*, *Leishmania*, *Rickettsia*, and Lyme disease. J Spec Oper Med. 10 (3), 41–43.
- Mendonça, I.L. de, Batista, J.F., Lopes, K.S.P. do P., Magalhães Neto, F. das C.R., et al. (2020) Infection of *Lutzomyia longipalpis* in cats infected with *Leishmania infantum*. *Veterinary Parasitology*. 280, 109058.
- Mesa-Sanchez, I., Ferreira, R.R.F., Cardoso, I., Morais, M., *et al.* (2020) Transfusion transmissible pathogens are prevalent in healthy cats eligible to become blood donors. *Journal of Small Animal Practice*. Available from: doi:10.1111/jsap.13257.
- Metzdorf, I.P., da Costa Lima, M.S., de Fatima Cepa Matos, M., de Souza Filho, A.F., *et al.* (2017) Molecular characterization of *Leishmania infantum* in domestic cats in a region of Brazil endemic for human and canine visceral leishmaniasis. *Acta Tropica*. 166, 121–125.
- Michael, S.A., Morsy, T.A., El-Seoud, A.F. & Saleh, M.S. (1982) Leishmaniasis antibodies in stray cats in Ismailiya Governorate, Egypt. *Journal of the Egyptian Society of Parasitology*. 12 (1), 283–286.
- Migliazzo, A., Vitale, F., Calderone, S., Puleio, R., et al. (2015) Feline leishmaniosis: a case with a high parasitic burden. *Veterinary Dermatology*. 26 (1), 69–70.
- Miglianico, M., Eldering, M., Slater, H., Ferguson, N., et al. (2018) Repurposing isoxazoline veterinary drugs for control of vector-borne human diseases. Proceedings of the National Academy of Sciences of the United States of America. 115 (29), E6920– 6926.
- Millán, J., Zanet, S., Gomis, M., Trisciuoglio, A., et al. (2011) An investigation into alternative reservoirs of canine leishmaniasis on the endemic island of Mallorca (Spain). *Transboundary and Emerging Diseases*. 58 (4), 352–357.
- Minard, H.M., Daniel, A.K., Pool, R.R., Snowden, K.F., et al. (2017) Pathology in practice. Journal of the American Veterinary Medical Association. 251 (1), 57–59.
- Miró, G., Hernández, L., Montoya, A., Arranz-Solís, D., et al. (2011) First description of naturally acquired *Tritrichomonas foetus* infection in a Persian cattery in Spain. *Parasitology Research*. 109 (4), 1151–1154.
- Miró, G., Rupérez, C., Checa, R., Gálvez, R., *et al.* (2014) Current status of *L. infantum* infection in stray cats in the Madrid region (Spain): Implications for the recent outbreak of human leishmaniosis? *Parasites and Vectors*. 7 (1), 112.
- Mohebali, M., Malmasi, A., Khodabakhsh, M., Zarei, Z., et al. (2017) Feline leishmaniosis due to Leishmania infantum in Northwest Iran: the role of cats in

endemic areas of visceral leishmaniosis. Veterinary Parasitology: Regional Studies and Reports. 9, 13–16.

- Montoya, A., García, M., Gálvez, R., Checa, R., *et al.* (2018a) Implications of zoonotic and vector-borne parasites to free-roaming cats in central Spain. *Veterinary Parasitology*. 251, 125–130.
- Montoya, A., Miró, G., Saugar, J.M., Fernández, B., *et al.* (2018b) Detection and molecular characterization of *Acanthamoeba* spp. in stray cats from Madrid, Spain. *Experimental Parasitology.* 188, 8–12.
- de Morais, R.C.S., Gonçalves, S. da C., Costa, P.L., da Silva, K.G., *et al.* (2013) Detection of *Leishmania infantum* in animals and their ectoparasites by conventional PCR and real time PCR. *Experimental & applied acarology*. 59 (4), 473–481.
- Morelli, S., Crisi, P.E., Di Cesare, A., De Santis, F., *et al.* (2019) Exposure of clientowned cats to zoonotic vector-borne pathogens: clinic-pathological alterations and infection risk analysis. *Comparative Immunology, Microbiology and Infectious Diseases.* 66, 101344.
- Morelli, S., Colombo, M., Dimzas, D., Barlaam, A., *et al.* (2020) *Leishmania infantum* seroprevalence in cats from touristic areas of Italy and Greece. *Frontiers in Veterinary Science*. 7, 616566.
- Moreno, I., Álvarez, J., García, N., de la Fuente, S., *et al.* (2014) Detection of anti-*Leishmania infantum* antibodies in sylvatic lagomorphs from an epidemic area of Madrid using the indirect immunofluorescence antibody test. *Veterinary Parasitology*. 199 (3–4), 264–267.
- Morganti, G., Veronesi, F., Stefanetti, V., Di Muccio, T., *et al.* (2019) Emerging feline vector-borne pathogens in Italy. *Parasites and Vectors*. 12 (1), 193.
- Morsy, T.A. & Abou el Seoud, S.M. (1994) Natural infection in two pet cats in a house of a zoonotic cutaneous leishmaniasis patient in Imbaba area, Giza Governorate, Egypt. *Journal of the Egyptian Society of Parasitology*. 24 (1), 199–204.
- Morsy, T., Aldakhil, M.A. & el-Bahrawy, A. (1999) Natural *Leishmania* infection in sand cats captured in Riyadh district, Saudi Arabia. *Journal of the Egyptian Society of Parasitology*. 29 (1), 69-74.
- Morsy, T.A., Michael, S.A., Makhlouf, M. & Sibai, M. (1988) *Leishmania* infection sought in non human hosts in Suez Governorate, Egypt. *J Egypt Soc Parasitol*. 18 (2), 539–545.
- de Moura, T.R., Oliveira, F., Novais, F.O., Miranda, J.C., *et al.* (2007) Enhanced *Leishmania braziliensis* infection following pre-exposure to sandfly saliva. *PLoS Neglected Tropical Diseases*. 1 (2), e84.
- Nasereddin, A., Salant, H. & Abdeen, Z. (2008) Feline leishmaniasis in Jerusalem: Serological investigation. *Veterinary Parasitology*. 158 (4), 364–369.
- Naucke, T.J. & Lorentz, S. (2012) First report of venereal and vertical transmission of canine leishmaniosis from naturally infected dogs in Germany. *Parasites and Vectors*. 5 (1), 67.

- Navarro, J.A., Sánchez, J., Peñafiel-Verdú, C., Buendía, A.J., et al. (2010) Histopathological lesions in 15 cats with leishmaniosis. *Journal of Comparative Pathology*. 143 (4), 297–302.
- Neves, M., Lopes, A.P., Martins, C., Fino, R., *et al.* (2020) Survey of *Dirofilaria immitis* antigen and antibodies to *Leishmania infantum* and *Toxoplasma gondii* in cats from Madeira Island, Portugal. *Parasites and Vectors*. 13 (1), 117.
- OIE (2018) Leishmaniosis. In: Manual of diagnostic tests and vaccines for terrestrial animals. pp. 491–502.
- Oliveira, G.C., Paiz, L.M., Menozzi, B.D., Lima, M. de S., et al. (2015) Antibodies to Leishmania spp. in domestic felines. Revista Brasileira de Parasitologia Veterinaria. 24 (4), 464–470.
- Otranto, D., Napoli, E., Latrofa, M.S., Annoscia, G., et al. (2017) Feline and canine leishmaniosis and other vector-borne diseases in the Aeolian Islands: pathogen and vector circulation in a confined environment. Veterinary Parasitology. 236, 144–151.
- Otranto, D., Iatta, R., Baneth, G., Cavalera, M.A., *et al.* (2019) High prevalence of vectorborne pathogens in domestic and wild carnivores in Iraq. *Acta Tropica*. 197, 105058.
- Owens, S.D., Oakley, D.A., Marryott, K., Hatchett, W., et al. (2001) Transmission of visceral leishmaniasis through blood transfusions from infected English Foxhounds to anemic dogs. *Journal of the American Veterinary Medical Association*. 219 (8), 1076– 1083.
- Ozon, C., Marty, P., Pratlong, F., Breton, C., *et al.* (1998) Disseminated feline leishmaniosis due to *Leishmania infantum* in Southern France. *Veterinary Parasitology*. 75 (2–3), 273–277.
- Paltrinieri, S., Gradoni, L., Roura, X., Zatelli, A., *et al.* (2016) Laboratory tests for diagnosing and monitoring canine leishmaniasis. *Veterinary Clinical Pathology*. 45 (4), 552–578.
- Paniz Mondolfi, A.E., Colmenares Garmendia, A., Mendoza Pérez, Y., Hernández-Pereira, C.E., et al. (2019) Autochthonous cutaneous leishmaniasis in urban domestic animals (*Felis catus/Canis lupus familiaris*) from central-western Venezuela. Acta Tropica. 191, 252–260.
- Parvizi, P., Mauricio, I., Aransay, A.M., Miles, M.A., *et al.* (2005) First detection of *Leishmania major* in peridomestic *Phlebotomus papatasi* from Isfahan province, Iran: comparison of nested PCR of nuclear ITS ribosomal DNA and semi-nested PCR of minicircle kinetoplast DNA. *Acta Tropica*. 93 (1), 75–83.
- Paşa, S., Tetik Vardarlı, A., Erol, N., Karakuş, M., et al. (2015) Detection of Leishmania major and Leishmania tropica in domestic cats in the Ege Region of Turkey. Veterinary Parasitology. 212 (3–4), 389–392.
- Pedrassani, D., Biolchi, J., Gonçalves, L.R., Mendes, N.S., et al. (2019) Molecular detection of vector-borne agents in cats in Southern Brazil. Revista Brasileira de Parasitologia Veterinaria. 28 (4), 632–643.

- Pennisi, M.G. & Persichetti, M.F. (2018) Feline leishmaniosis: is the cat a small dog? *Veterinary Parasitology*. 251, 131–137.
- Pennisi, M.G., Venza, M., Reale, S., Vitale, F., *et al.* (2004) Case Report of leishmaniasis in four cats. *Veterinary Research Communications*. 28 (Suppl. 1), 363-366.
- Pereira, A., Ayhan, N., Cristóvão, J.M.J.M., Vilhena, H., et al. (2019a) Antibody response to Toscana virus and sandfly fever sicilian virus in cats naturally exposed to phlebotomine sand fly bites in Portugal. *Microorganisms*. 7 (9), 339.
- Pereira, A., Cristóvão, J.M., Vilhena, H., Martins, Â., et al. (2019b) Antibody response to *Phlebotomus perniciosus* saliva in cats naturally exposed to phlebotomine sand flies is positively associated with *Leishmania* infection. *Parasites & Vectors*. 12 (1), 128.
- Pereira, A., Valente, J., Parreira, R., Cristovão, J.M.J.M., et al. (2019c) An Unusual Case of Feline Leishmaniosis With Involvement of the Mammary Glands. *Topics in Companion Animal Medicine*. 37, 100356.
- Pereira, A., Parreira, R., Cristóvão, J.M., Castelli, G., *et al.* (2020) Phylogenetic insights on *Leishmania* detected in cats as revealed by nucleotide sequence analysis of multiple genetic markers. *Infection, Genetics and Evolution*. 77, 104069.
- Persichetti, M.-F., Solano-Gallego, L., Serrano, L., Altet, L., *et al.* (2016) Detection of vector-borne pathogens in cats and their ectoparasites in southern Italy. *Parasites & vectors*. 9 (1), 247.
- Persichetti, M.F., Solano-Gallego, L., Vullo, A., Masucci, M., et al. (2017) Diagnostic performance of ELISA, IFAT and Western blot for the detection of anti-*Leishmania infantum* antibodies in cats using a Bayesian analysis without a gold standard. *Parasites and Vectors*. 10 (1), 119.
- Persichetti, M.F., Pennisi, M.G., Vullo, A., Masucci, M., *et al.* (2018) Clinical evaluation of outdoor cats exposed to ectoparasites and associated risk for vector-borne infections in southern Italy. *Parasites & vectors*. 11 (1), 136.
- Pimenta, P., Alves-Pimenta, S., Barros, J., Barbosa, P., et al. (2015) Feline leishmaniosis in Portugal: 3 cases (year 2014). Veterinary Parasitology: Regional Studies and Reports. 1–2, 65–69.
- Pocholle, E., Reyes-Gomez, E., Giacomo, A., Delaunay, P., et al. (2012) A case of feline leishmaniasis in the south of France. Parasite. 19 (1), 77–80.
- Poli, A., Abramo, F., Barsotti, P., Leva, S., *et al.* (2002) Feline leishmaniosis due to *Leishmania infantum* in Italy. *Veterinary Parasitology*. 106 (3), 181–191.
- Pratlong, F., Rioux, J.A., Marry, P., Faraut-Gambarelli, F., *et al.* (2004) Isoenzymatic analysis of 712 strains of *Leishmania infantum* in the south of France and relationship of enzymatic polymorphism to clinical and epidemiological features. *Journal of Clinical Microbiology*. 42 (9), 4077–4082.
- Priolo, V., Martínez-Orellana, P., Pennisi, M.G., Masucci, M., *et al.* (2019) *Leishmania infantum*-specific IFN-γ production in stimulated blood from cats living in areas where canine leishmaniosis is endemic. *Parasites & Vectors.* 12 (1), 133.

- Queiroga, T.B.D., Ferreira, H.R.P., dos Santos, W.V., de Assis, A.B.L., *et al.* (2020) Fluralaner (Bravecto®) induces long-term mortality of *Lutzomyia longipalpis* after a blood meal in treated dogs. *Parasites and Vectors.* 13 (1), 609.
- Quinnell, R.J. & Courtenay, O. (2009) Transmission, reservoir hosts and control of zoonotic visceral leishmaniasis. *Parasitology*. 136 (14), 1915–1934.
- Ramalho-Ortigão, J.M., Kamhawi, S., Joshi, M.B., Reynoso, D., et al. (2005) Characterization of a blood activated chitinolytic system in the midgut of the sand fly vectors *Lutzomyia longipalpis* and *Phlebotomus papatasi*. *Insect Molecular Biology*. 14 (6), 703–712.
- Ready, P.D. (2013) Biology of phlebotomine sand flies as vectors of disease agents. *Annual Review of Entomology*. 58 (1), 227–250.
- Richter, M., Schaarschmidt-Kiener, D. & Krudewig, C. (2014) Ocular signs, diagnosis and long-term treatment with allopurinol in a cat with leishmaniasis. *Schweizer Archiv fur Tierheilkunde*. 156 (6), 289–294.
- Risueño, J., Ortuño, M., Pérez-Cutillas, P., Goyena, E., *et al.* (2018) Epidemiological and genetic studies suggest a common *Leishmania infantum* transmission cycle in wildlife, dogs and humans associated to vector abundance in Southeast Spain. *Veterinary Parasitology*. 259, 61–67.
- Rivas, A.K., Alcover, M., Martínez-Orellana, P., Montserrat-Sangrà, S., *et al.* (2018) Clinical and diagnostic aspects of feline cutaneous leishmaniosis in Venezuela. *Parasites and Vectors.* 11 (1), 141.
- Rocha, A.V.V.O., Moreno, B.F.S., Cabral, A.D., Louzeiro, N.M., et al. (2019) Diagnosis and epidemiology of *Leishmania infantum* in domestic cats in an endemic area of the Amazon region, Brazil. *Veterinary Parasitology*. 273, 80–85.
- Rogers, M.E. (2012) The role of *Leishmania* proteophosphoglycans in sand fly transmission and infection of the mammalian host. *Frontiers in Microbiology*. 3, 223.
- Rogers, M.E., Chance, M.L. & Bates, P.A. (2002) The role of promastigote secretory gel in the origin and transmission of the infective stage of *Leishmania mexicana* by the sandfly *Lutzomyia longipalpis*. *Parasitology*. 124 (5), 495–507.
- Rogers, M.B., Downing, T., Smith, B.A., Imamura, H., et al. (2014) Genomic confirmation of hybridisation and recent inbreeding in a vector-isolated *Leishmania* population. *PLoS Genetics*. 10 (1), e1004092.
- Rohousova, I., Ozensoy, S., Ozbel, Y. & Volf, P. (2005) Detection of species-specific antibody response of humans and mice bitten by sand flies. *Parasitology*. 130 (5), 493– 499.
- Romano, A., Inbar, E., Debrabant, A., Charmoy, M., et al. (2014) Cross-species genetic exchange between visceral and cutaneous strains of *Leishmania* in the sand fly vector. *Proceedings of the National Academy of Sciences*. 111 (47), 16808–16813.
- Rougeron, V., Catzeflis, F., Hide, M., De Meeus, T., *et al.* (2011) First clinical case of cutaneous leishmaniasis due to *Leishmania (Viannia) braziliensis* in a domestic cat from French Guiana. *Veterinary Parasitology*. 181 (2–4), 325–328.

- Roura, X., Cortadellas, O., Day, M.J., Benali, S.L., *et al.* (2021) Canine leishmaniosis and kidney disease: Q&A for an overall management in clinical practice. *Journal of Small Animal Practice*. 62 (1), E1–19.
- Rüfenacht, S., Sager, H., Müller, N., Schaerer, V., *et al.* (2005) Two cases of feline leishmaniosis in Switzerland. *Veterinary Record.* 156 (17), 542–545.
- Sádlová, J. & Volf, P. (2009) Peritrophic matrix of *Phlebotomus duboscqi* and its kinetics during *Leishmania major* development. *Cell and Tissue Research*. 337 (2), 313–325.
- Sarkari, B., Hatam, G.R., Adnani, S.J. & Asgari, Q. (2009) Seroprevalence of feline leishmaniasis in areas of Iran where *Leishmania infantum* is endemic. *Annals of Tropical Medicine and Parasitology*. 103 (3), 275–277.
- Savani, E.S.M.M., De Oliveira Camargo, M.C.G., De Carvalho, M.R., Zampieri, R.A., et al. (2004) The first record in the Americas of an autochthonous case of *Leishmania* (*Leishmania*) infantum chagasi in a domestic cat (*Felis catus*) from Cotia County, São Paulo State, Brazil. Veterinary Parasitology. 120 (3), 229–233.
- Schäfer, I., Kohn, B., Volkmann, M. & Müller, E. (2021) Retrospective evaluation of vector-borne pathogens in cats living in Germany (2012–2020). *Parasites and Vectors*. 14 (1), 123.
- Schönian, G., Mauricio, I. & Cupolillo, E. (2010) Is it time to revise the nomenclature of Leishmania? *Trends in Parasitology*. 26 (10), 466–469.
- Schönian, G., Lukeš, J., Stark, O. & Cotton, J.A. (2018) Molecular evolution and phylogeny of *Leishmania*. In: Alicia Ponte-Sucre & Maritza Padrón-Nieves (eds.). Drug Resistance in Leishmania Parasites – Consequences, Molecular Mechanism and Possible Treatments. Second edi. Switzerland, Springer International Publishing. pp. 19–57.
- Schubach, T.M.P., Figueiredo, F.B., Pereira, S.A., Madeira, M.F., et al. (2004) American cutaneous leishmaniasis in two cats from Rio de Janeiro, Brazil: first report of natural infection with Leishmania (Viannia) braziliensis. Transactions of the Royal Society of Tropical Medicine and Hygiene. 98 (3), 165–167.
- Secundino, N.F.C., Eger-Mangrich, I., Braga, E.M., Santoro, M.M., et al. (2005) Lutzomyia longipalpis peritrophic matrix: Formation, structure, and chemical composition. Journal of Medical Entomology. 42 (6), 928–938.
- Serafim, T.D., Iniguez, E. & Oliveira, F. (2020) Leishmania infantum. Trends in Parasitology. 36 (1), 80-81.
- Serafim, T.D., Coutinho-Abreu, I. V., Oliveira, F., Meneses, C., et al. (2018) Sequential blood meals promote *Leishmania* replication and reverse metacyclogenesis augmenting vector infectivity. *Nature Microbiology*. 3 (5), 548–555.
- Shaw, J., Pratlong, F., Floeter-Winter, L., Ishikawa, E., et al. (2015) Characterization of Leishmania (Leishmania) waltoni n. sp. (Kinetoplastida: Trypanosomatidae), the parasite responsible for diffuse cutaneous leishmaniasis in the Dominican Republic. American Journal of Tropical Medicine and Hygiene. 93 (3), 552–558.

- Sherry, K., Miró, G., Trotta, M., Miranda, C., et al. (2011) A serological and molecular study of *Leishmania infantum* infection in cats from the island of Ibiza (Spain). Vector-Borne and Zoonotic Diseases. 11 (3), 239–245.
- Silaghi, C., Knaus, M., Rapti, D., Kusi, I., *et al.* (2014) Survey of *Toxoplasma gondii* and *Neospora caninum*, haemotropic mycoplasmas and other arthropod-borne pathogens in cats from Albania. *Parasites and Vectors*. 7 (1), 62.
- da Silva, A.V.M., de Souza Cândido, C.D., de Pita Pereira, D., Brazil, R.P., *et al.* (2008) The first record of American visceral leishmaniasis in domestic cats from Rio de Janeiro, Brazil. *Acta Tropica*. 105 (1), 92–94.
- Silva, R. de C.N., Ramos, R.A.N., Pimentel, D. de S., Oliveira, G.M. de A., *et al.* (2014) Detection of antibodies against *Leishmania infantum* in cats (*Felis catus*) from the state of Pernambuco, Brazil. *Revista da Sociedade Brasileira de Medicina Tropical*. 47 (1), 108–109.
- Silva, R.B.S., Portela, R. de A., Arruda, L.F.B., Ferreira, J. da S., et al. (2020) Natural infection by *Leishmania infantum* in domestic cats (*Felis catus*) in a municipality of moderate transmission in the Brazilian semi-arid region. *Revista Brasileira de Parasitologia Veterinaria*. 29 (4), 1–10.
- da Silva, S.M., Rabelo, P.F.B., Gontijo, N. de F., Ribeiro, R.R., *et al.* (2010) First report of infection of *Lutzomyia longipalpis* by *Leishmania (Leishmania) infantum* from a naturally infected cat of Brazil. *Veterinary Parasitology*. 174 (1–2), 150–154.
- da Silveira Neto, L., Sobrinho, L.S.V., Martins, C.O., Machado, R.Z., *et al.* (2011) Use of crude, FML and rK39 antigens in ELISA to detect anti-*Leishmania* spp. antibodies in *Felis catus. Veterinary Parasitology*. 177 (3–4), 374–377.
- Sobrinho, L.S.V., Rossi, C.N., Vides, J.P., Braga, E.T., et al. (2012) Coinfection of Leishmania chagasi with Toxoplasma gondii, Feline Immunodeficiency Virus (FIV) and Feline Leukemia Virus (FeLV) in cats from an endemic area of zoonotic visceral leishmaniasis. Veterinary Parasitology. 187 (1–2), 302–306.
- Solano-Gallego, L., Rodríguez-Cortés, A., Iniesta, L., Quintana, J., et al. (2007) Crosssectional serosurvey of feline leishmaniasis in ecoregions around the Northwestern Mediterranean. American Journal of Tropical Medicine and Hygiene. 76 (4), 676-680.
- Solano-Gallego, L., Montserrrat-Sangrà, S., Ordeix, L. & Martínez-Orellana, P. (2016) *Leishmania infantum*-specific production of IFN-γ and IL-10 in stimulated blood from dogs with clinical leishmaniosis. *Parasites and Vectors*. 9 (1), 317.
- de Sousa, K.C.M., Herrera, H.M., Domingos, I.H., Campos, J.B.V., *et al.* (2014) Detecção sorológica de *Toxoplasma gondii*, *Leishmania infantum* e *Neospora caninum* em gatos de uma área endêmica para leishmaniose no Brasil. *Revista Brasileira de Parasitologia Veterinaria*. 23 (4), 449–455.
- de Sousa Oliveira, T.M.F., Pereira, V.F., Benvenga, G.U., Martin, M.F.A., *et al.* (2015) Conjunctival swab PCR to detect Leishmania spp. in cats. *Revista Brasileira de Parasitologia Veterinaria.* 24 (2), 220–222.

- de Souza, A.I., Barros, E.M.S., Ishikawa, E., Novaes Ilha, I.M., *et al.* (2005) Feline leishmaniasis due to *Leishmania (Leishmania) amazonensis* in Mato Grosso do Sul State, Brazil. *Veterinary Parasitology*. 128 (1–2), 41–45.
- Spada, E., Proverbio, D., Migliazzo, A., Della Pepa, A., *et al.* (2013) Serological and molecular evaluation of *Leishmania infantum* infection in stray cats in a nonendemic area in Northern Italy . *ISRN Parasitology*. 2013, 1–6. Available from: doi:10.5402/2013/916376.
- Spada, E., Canzi, I., Baggiani, L., Perego, R., et al. (2016) Prevalence of Leishmania infantum and co-infections in stray cats in northern Italy. Comparative Immunology, Microbiology and Infectious Diseases. 45, 53–58.
- Spada, E., Perego, R., Vitale, F., Bruno, F., *et al.* (2020) Feline leishmania spp. Infection in a non-endemic area of Northern Italy. *Animals*. 10 (5), 817.
- Sukmee, T., Siripattanapipong, S., Mungthin, M., Worapong, J., *et al.* (2008) A suspected new species of Leishmania, the causative agent of visceral leishmaniasis in a Thai patient. *International Journal for Parasitology*. 38 (6), 617–622. Available from: doi:10.1016/j.ijpara.2007.12.003.
- Sunter, J. & Gull, K. (2017) Shape, form, function and *Leishmania* pathogenicity: from textbook descriptions to biological understanding. *Open biology*. 7 (9), 170165.
- Tabar, M.D., Altet, L., Francino, O., Sánchez, A., *et al.* (2008) Vector-borne infections in cats: Molecular study in Barcelona area (Spain). *Veterinary Parasitology*. 151 (2– 4), 332–336.
- Tirado, T.C., Bavia, L., Ambrosio, A.R., Campos, M.P., *et al.* (2021) A comparative approach on the activation of the three complement system pathways in different hosts of visceral leishmaniasis after stimulation with *Leishmania infantum*. *Developmental and Comparative Immunology*. 120, 104061.
- Titus, R. & Ribeiro, J. (1988) Salivary gland lysates from the sand fly *Lutzomyia longipalpis* enhance *Leishmania* infectivity. *Science*. 239 (4845), 1306–1308.
- Trainor, K.E., Porter, B.F., Logan, K.S., Hoffman, R.J., *et al.* (2010) Eight cases of feline cutaneous leishmaniasis in Texas. *Veterinary Pathology*. 47 (6), 1076–1081.
- Urbani, L., Tirolo, A., Salvatore, D., Tumbarello, M., *et al.* (2020) Serological, molecular and clinicopathological findings associated with *Leishmania infantum* infection in cats in Northern Italy. *Journal of Feline Medicine and Surgery*. 22 (10), 935–943.
- Van Griensven, J., Carrillo, E., López-Vélez, R., Lynen, L., et al. (2014) Leishmaniasis in immunosuppressed individuals. *Clinical Microbiology and Infection*. 20 (4), 286– 299.
- Verneuil, M. (2013) Leishmaniose oculaire féline: à propos d'un cas. Journal Francais d'Ophtalmologie. 36 (4), E67–72.
- Veronesi, F., Ravagnan, S., Cerquetella, M., Carli, E., et al. (2016) First detection of Cytauxzoon spp. infection in European wildcats (Felis silvestris silvestris) of Italy. Ticks and Tick-borne Diseases. 7 (5), 853–858.

- Vides, J.P., Schwardt, T.F., Sobrinho, L.S.V., Marinho, M., *et al.* (2011) *Leishmania chagasi* infection in cats with dermatologic lesions from an endemic area of visceral leishmaniosis in Brazil. *Veterinary Parasitology*. 178 (1–2), 22–28.
- Viettri, M., Herrera, L., Aguilar, C.M., Morocoima, A., et al. (2018) Molecular diagnosis of *Trypanosoma cruzi/Leishmania* spp. coinfection in domestic, peridomestic and wild mammals of Venezuelan co-endemic areas. *Veterinary Parasitology: Regional Studies* and Reports. 14, 123–130.
- Vilhena, H., Martinez-Díaz, V.L., Cardoso, L., Vieira, L., et al. (2013) Feline vectorborne pathogens in the north and centre of Portugal. Parasites & vectors. 6 (1), 99.
- Villanueva-Saz, S., Giner, J., Tobajas, A.P., Pérez, M.D., et al. (2021) Serological evidence of SARS-CoV-2 and co-infections in stray cats in Spain. *Transboundary and Emerging Diseases*. 10.1111/tbed.14062.
- Vita, S., Santori, D., Aguzzi, I., Petrotta, E., *et al.* (2005) Feline leishmaniasis and ehrlichiosis: Serological investigation in abruzzo region. *Veterinary Research Communications*. 29 (2), 319–321.
- Vlkova, M., Rohousova, I., Drahota, J., Stanneck, D., et al. (2011) Canine antibody response to *Phlebotomus perniciosus* bites negatively correlates with the risk of *Leishmania infantum* transmission. Paul Andrew Bates (ed.). *PLoS neglected tropical diseases*. 5 (10), e1344.
- Wakid, M.H. & Bates, P.A. (2004) Flagellar attachment of *Leishmania* promastigotes to plastic film *in vitro*. *Experimental Parasitology*. 106 (3–4), 173–178.
- Wheeler, R.J., Sunter, J.D. & Gull, K. (2016) Flagellar pocket restructuring through the Leishmania life cycle involves a discrete flagellum attachment zone. *Journal of Cell Science*. 129 (4), 854–867.
- WHO (2010) Control of the Leishmaniasis: report of the WHO Expert Committee on the Control of Leishmaniases. WHO Technical Report Series.
- WHO (2017a) Manual on case management and surveillance of the leishmaniases in the WHO European Region. Available from: http://www.euro.who.int/pubrequest [Accessed: 29 December 2020].
- WHO (2017b) Unveiling the neglect of leishmaniasis. [Online]. Available from: https://www.who.int/leishmaniasis/Unveiling\_the\_neglect\_of\_leishmaniasis\_infogra phic.pdf?ua=1. [Accessed: 29 December 2020].
- WHO (2020) Leishmaniasis. 2020. Available from: https://www.who.int/en/newsroom/fact-sheets/detail/leishmaniasis [Accessed: 26 December 2020].
- Zemanová, E., Jirků, M., Mauricio, I.L., Horák, A., et al. (2007) The Leishmania donovani complex: genotypes of five metabolic enzymes (ICD, ME, MPI, G6PDH, and FH), new targets for multilocus sequence typing. International Journal for Parasitology. 37 (2), 149–160.

# **CHAPTER 2**

Estimation of *Leishmania* infection prevalence in cats and exposure to phlebotomine sand flies

#### This chapter is based on the research article:

Pereira, A., Cristóvão, J.M., Vilhena, H., Martins, Â., Cachola, P., Henriques, J., Coimbra, M., Catarino, A., Lestinova, T., Spitzova, T., Volf, P., Campino, L. & Maia, C. (2019) Antibody response to *Phlebotomus perniciosus* saliva in cats naturally exposed to phlebotomine sand flies is positively associated with *Leishmania* infection. *Parasites and Vectors*. 12(1), 128. <u>https://doi.org/10.1186/s13071-019-3376-0</u>.

## 1. Abstract

## 1.1. Background

Zoonotic leishmaniosis, caused by the protozoan *Leishmania infantum*, is a public and animal health problem in Asia, Central and South America, the Middle East and the Mediterranean Basin. Several phlebotomine sand fly species from the subgenus *Larrousius* are vectors of *L. infantum*. Data from dogs living in endemic areas of leishmaniosis support the use of antibody responses to phlebotomine sand fly saliva as an epidemiological biomarker for monitoring vector exposure. The aim of this study was to analyse the exposure of cats to phlebotomine sand flies using detection of IgG antibodies to *Phlebotomus perniciosus* saliva. The association between phlebotomine sand fly exposure and the presence of *Leishmania* infection was also investigated.

## 1.2. Results

IgG antibodies to *P. perniciosus* saliva were detected in 167 (47.7 %) out of 350 cats; higher antibody levels were present in sera collected during the period of phlebotomine sand fly seasonal activity (OR = 19.44, 95 % CI: 9.84-38.41). Cats of age 12-35 months had higher antibody levels than younger ones (OR = 3.56, 95 % CI: 1.39-9.16), this difference was significant also with old cats (for 36-95 months old OR = 9.43, 95 % CI: 3.62-24.48, for older than 95 months, OR = 9.68, 95 % CI: 3.92-23.91). *Leishmania* spp. DNA was detected in the blood of 24 (6.9 %) cats, while antibodies to *L. infantum* were detected in three (0.9 %). Only one cat was positive to *Leishmania* by both techniques. Cats presenting IgG antibodies to *P. perniciosus* had a significantly higher risk to be positive for *Leishmania* infection.

## **1.3.** Conclusions

To our knowledge, this is the first study demonstrating anti-*P. perniciosus* antibodies in cats. The evaluation of the contact of this animal species with the vector is important for the development of prophylactic measures directed to cats, with the aim of reducing the prevalence of infection in an endemic area. Therefore, studies evaluating whether the use of imidacloprid/flumethrin collars reduces the frequency of *P. perniciosus* bites in cats are needed. It is also important to evaluate if there is a correlation between the number of phlebotomine sand fly bites and IgG antibody levels.

Estimation of Leishmania infection prevalence in cats and exposure to phlebotomine sand flies

**Keywords:** antibodies, cat, *Leishmania infantum*, *Phlebotomus perniciosus*, saliva, Portugal.

## 2. Background

Zoonotic leishmaniosis, caused by the protozoan *Leishmania infantum*, is a serious public and animal health problem in several countries of Asia, Central and South America, the Middle East, and the Mediterranean Basin. Domestic dogs are the major hosts of the parasite and the main domestic reservoir hosts for human infection. Nevertheless, the number of feline leishmaniosis reports and subclinical *L. infantum* infections in cats living in endemic areas has increased in recent years [1]. In fact, there is an increasing trend to consider cats as a potential primary or secondary reservoir host of *L. infantum*, rather than being an accidental host [2]. This assumption is based on several premises, namely natural susceptibility to infection, suitability to serve as a blood source for phlebotomine sand flies, infectivity to the vector, and close contact with humans where the peridomestic and domestic transmission cycles of the parasite occur [3].

*Leishmania* parasites are transmitted by phlebotomine sand flies (Diptera: Psychodidae). During the blood meal, immunogenic components present in phlebotomine sand fly saliva are injected into the vertebrate host leading to the development of anti-saliva antibodies [4]. Data from dogs living in endemic areas of leishmaniosis caused by *L. infantum* suggest the use of antibody responses to salivary antigens as an epidemiological biomarker for monitoring vector exposure [5-11]. The levels of specific IgG antibodies against phlebotomine sand fly saliva positively correlate with the number of blood-fed sand flies [6-12] and decays after the end of phlebotomine sand fly seasonal activity [7, 10].

In the Old World, *L. infantum* is transmitted by several phlebotomine sand fly species belonging to the subgenus *Larrossius*, of which *Phlebotomus perniciosus* is the principal vector in the west part of Mediterranean, including Portugal [13]. Portugal is endemic for canine leishmaniosis [14] and hypoendemic for human visceral leishmaniosis [15]. Feline leishmaniosis [16] and *L. infantum* infection in cats have been documented

in Portugal [17-20]. The phlebotomine sand fly season usually lasts from May until late October [13, 21, 22].

The aim of this work was to analyse the exposure of cats to phlebotomine sand flies through the detection of antibodies to *P. perniciosus* saliva, and to assess associated risk factors. The possible association between phlebotomine sand fly exposure and the presence of *Leishmania* infection was also investigated.

#### 3. Methods

#### 3.1. Animals and samples

From April to December 2017, a total of 350 cats with access to the outdoors from veterinary medical centres, animal shelters and from colonies (captured under the scope of trap-neuter-return programs) from Portugal, were studied. Cats were from three continental Portuguese NUTS II (Nomenclature of Units for Territorial Statistics): Centre (Coimbra and Guarda regions; n = 61), Lisbon (Lisbon and Setúbal regions; n = 266) and the Algarve region (n = 23).

Peripheral blood (1-2 ml) was obtained by cephalic or jugular venipuncture from each animal and collected into EDTA and serum-separating tubes. Serum and buffy coat were obtained by centrifugation and stored at -20 °C until use in serological analyses and DNA extraction, respectively.

Whenever available, data on sex, breed, fur length, age, reproductive status, lifestyle, use of insecticides/acaricides, co-habitation with other animals, presence of concomitant diseases and of clinical signs compatible with leishmaniosis (*i.e.*, anorexia, muscular atrophy, dermatological manifestations, exercise intolerance, fever, dyspnea, epistaxis, spleen/hepatomegaly, gingivostomatitis, gastrointestinal alterations, lameness, lymphadenopathy, lethargy, ocular manifestations, pale mucous membranes polyuria/polydipsia or weight loss) were recorded for each cat.

# **3.2.** *Phlebotomus perniciosus* salivary glands and detection of anti-*P. perniciosus* saliva antibodies

Salivary gland homogenate (SGH) was obtained by dissecting salivary glands from 4–6 days-old *P. perniciosus* females reared under standard conditions [23]. Groups

Estimation of Leishmania infection prevalence in cats and exposure to phlebotomine sand flies

of 20 salivary glands were pooled in 20 mM Tris buffer with 150 mM NaCl and then kept lyophilized at 4 °C until used.

Anti-P. perniciosus IgG was measured in all sera samples by indirect enzymelinked immunosorbent assay (ELISA). The ELISA was performed in accordance with previous studies [7] with minor modifications. Briefly, flat-bottom microtiter plates (Nunc; VWR, Radnor, Pennsylvania, U.S.A.) were coated with P. perniciosus SGH (0.2 salivary gland per well) in 20 mM carbonate-bicarbonate buffer (pH 9, 100 µl/well) and incubated overnight at 4 °C. The plates were washed with PBS + 0.05 % Tween 20 (PBS-Tw) and blocked with 6 % (w/v) low fat dry milk diluted in PBS-Tw at 37 °C for 60 min. Feline sera diluted 1/50 in 2 % (w/v) low fat dry milk/PBS-Tw was added to the wells (100 µl/well) after washing twice with PBS-Tw. After 90 min incubation at 37 °C, the plates were washed with PBS-Tw and incubated at 37 °C for 45 min with secondary antibodies [AAI26P; Bio-Rad (AbD Serotec), Hercules, California, U.S.A.] (100 µl/well) diluted 1:5000 in PBS-Tw. Following another washing cycle, the ELISA was developed using orthophenylendiamine (P23938; Sigma-Aldrich, St. Louis, Missouri, U.S.A.) (0.5 mg/ml) in a phosphate citrate buffer (pH 5.5) with 0.001 % hydrogen peroxide (30 %; Merck, Darmstadt, Germany). The reaction was stopped after 5 min with 10 % sulphuric acid and absorbance (OP value) was measured at 492 nm using a NanoQuant (Infinite M200 Pro; Tecan, Zürich, Switzerland). Each serum was tested in duplicate. Wells without serum (but coated with SGH) were used as blanks while sera from cats living in non-endemic countries, namely Germany and Switzerland, served as negative controls. The cut-off value was calculated by the addition of three standard deviations to the mean optical density of the control sera.

#### 3.3. Detection of anti-Leishmania IgG

Anti-*Leishmania* antibodies were determined in sera by the immunofluorescence antibody test (IFAT) as previously described [18]. Briefly, a *L. infantum* MON-1 (MCAN/PT/05/IMT-373) suspension of 10<sup>7</sup> promastigotes was used as antigen and the anti-cat IgG (whole molecule)-FITC (F4262; Sigma-Aldrich, St. Louis, Missouri, U.S.A.) was used in a dilution of 1:20. A serum sample from a seropositive cat (IFAT titre 1:1204) was used as positive control [16] while the serum sample of a cat from a non-endemic country of leishmaniosis was used as negative control. The IFAT cut-off value was established at a serum dilution of 1:64 (the same as used in the laboratory for dogs) [24].

#### **3.4. DNA extraction and PCR amplification**

DNA was extracted from buffy coat using the High Pure PCR Template Preparation Kit (Roche Diagnostics GmbH, Mannheim, Germany) according to the manufacturer's instructions. Detection of *Leishmania* DNA was done using a nested PCR protocol with primers targeting the small subunit ribosomal RNA (*SSU* rRNA) gene [25]. A positive control containing *L. infantum* MON-1 (MHOM/PT/88/IMT318) DNA and a negative control without DNA template were included in each amplification. The DNA amplicons were resolved by conventional electrophoresis on 1.5 % agarose gels stained with Green Safe Premium (Nzytech, Lisbon, Portugal), using a 100 bp DNA ladder as a molecular weight marker, then visualized under UV illumination.

#### **3.5. Statistical analysis**

An exploratory and descriptive data analysis was conducted for the main variables of the dataset. Cats were considered infected with Leishmania if they tested positive for at least one of the techniques (i.e., PCR or IFAT). For the quantitative variable "age in months", the normality and the homogeneity of variance were evaluated using Kolmogorov-Smirnov/Shapiro-Wilk tests and the Levenne test, respectively. When these prerequisites were not valid, the non-parametric Mann-Whitney test was used. To explore the associations between qualitative variables and to compare proportions a Chi-square test, the alternative Fisher's exact test or the Freeman-Halton test was performed. Confidence intervals (95 % CI) for proportions were obtained by the Wilson method. This initial approach was followed by multivariate analysis that was developed to evaluate, in an integrated way, possible factors associated with the presence of antibodies against P. perniciosus saliva and with the presence of Leishmania DNA and/or antibodies to the parasite (outcome variables). First, crude odds ratios (OR crude) and 95 % CIs were obtained by a simple logistic regression model to screen the effect of each explanatory variable on the outcome variables. In a second step, explanatory variables with a P-value  $\leq 0.2$  in the univariate analysis were selected and included in the multiple logistic regression model. Finally, a backward stepwise elimination procedure was implemented, using a *P*-value  $\leq 0.05$  as the criterion for variables to remain in the model. The Hosmer

& Lemeshow goodness-of-fit test, residual analysis and determination of the area under the receiver operating characteristic curve (ROC) were performed. All statistical analyses were conducted using IBM® SPSS® Statistics version 25.0 and OpenEpi version 3.01 software.

#### 4. Results

Antibodies to *Phlebotomus perniciosus* saliva (cut-off  $\geq 0.173$ ) were detected in 167 (47.7 %) sera (Table 1). One hundred and seven (73.8 %) and 72 (35.8 %) blood samples of domestic and stray cats, respectively, were collected during phlebotomine sand fly activity. There were significant differences between the ELISA result and the seven variables studied: (i) age group ( $\gamma^2 = 38.335$ , df = 3, P < 0.001); (ii) fur length ( $\gamma^2 = 38.335$ , df = 3, P < 0.001); (iii) fur length ( $\gamma^2 = 38.335$ , df = 3, P < 0.001); (iii) fur length ( $\gamma^2 = 38.335$ , df = 3, P < 0.001); (iii) fur length ( $\gamma^2 = 38.335$ , df = 3, P < 0.001); (iii) fur length ( $\gamma^2 = 38.335$ , df = 3, P < 0.001); (iii) fur length ( $\gamma^2 = 38.335$ , df = 3, P < 0.001); (iii) fur length ( $\gamma^2 = 38.335$ , df = 3, P < 0.001); (iii) fur length ( $\gamma^2 = 38.335$ , df = 3, P < 0.001); (iii) fur length ( $\gamma^2 = 38.335$ , df = 3, P < 0.001); (iii) fur length ( $\gamma^2 = 38.335$ , df = 3, P < 0.001); (iii) fur length ( $\gamma^2 = 38.335$ ) (iii) fur length (iii) fur 6.229, df = 1, P = 0.043; (iii) lifestyle ( $\chi^2 = 31.806$ , df = 1, P < 0.001); (iv) region ( $\chi^2 = 1$ ) 14.246, df = 2, P < 0.001; (v) reproductive status ( $\chi^2 = 47.881$ , df = 1, P < 0.001); (vi) the use of acaricides/insecticides ( $\chi^2 = 20.516$ , df = 1, P < 0.001); and (vii) phlebotomine period activity ( $\chi^2 = 102.048$ , df = 1, P < 0.001). According to the multivariate logistic regression models, factors with a predicting effect on the presence of antibodies to P. perniciosus (Table 2) were age and phlebotomine activity period (Figure 1). First, cats of 12–35 months had 3.56 higher odds (95 % CI: 1.39–9.16;  $\chi^2_{Wald} = 6.953$ , df = 1, P = 0.008) of presenting antibodies to P. perniciosus saliva than younger ones. This difference remained significant with higher magnitude when comparing young cats with those 36-95 months-old (OR = 9.43, 95 % CI: 3.62–24.48;  $\chi^2_{Wald}$  = 21.224, df = 1, P < 0.001) and those older than 95 months (OR = 9.68, 95 % CI: 3.92–23.91;  $\chi^2_{Wald}$  = 24.222, df = 1, P < 0.001). Secondly, sera collected during the period of phlebotomine sand fly seasonal activity exhibited nearly 19 times higher odds of having IgG antibody levels than those collected outside phlebotomine sand fly season (95 % CI: 9.84–38.41;  $\chi^2_{Wald} = 72.947$ , df = 1, P < 0.001).

*Leishmania* infection was detected in 26 cats (7.7 %): *Leishmania* spp. DNA was detected using a set of general primers that target *SSU* rRNA in the blood samples of 24 (6.9 %) cats, while antibodies to *L. infantum* were detected in three (0.9 %) sera.

Only one cat was positive to *Leishmania* by both techniques. No significant differences were detected in positivity to *L. infantum* among all the variables/categories studied (Table 1).

Table 1. Prevalence of Leishmania (molecular and/or serological) and antibodies to Phlebotomus perniciosus saliva in cats from three regions of mainland Portugal.

Variable/Categories		Antibodies to P. perniciosus saliva			Antibodies to Leishmania and/or parasite DNA			
	Tested cats	Positive cats	95 % CI	<i>P</i> -value	Positive cats	95 % CI	<i>P</i> -value	
Sex, <i>n</i> (%)	349			$0.111 \ (\chi^2 = 2.535,  df = 1)$			0.468 ( $\chi^2 = 0.526$ , $df = 1$ )	
Female	191 (54.7)	84 (44.0)	37.1–51.1		16 (8.4)	5.2-13.2		
Male	158 (45.3)	83 (52.5)	44.8-60.2		10 (6.3)	3.5–11.3		
Age, median (IQR)	36 (12–96)	72 (24–121)		<0.001 (Z = -6.379)	28 (8–96)		0.301 (Z = -1.034)	
Age group, $n$ (%)	310			$<0.001 (\chi^2 = 38.335, df = 3)$			1.866 ( $\chi^2 = 1.866, df = 3$ )	
2–11 months	70 (22.6)	16 (22.9) <sup>a,b</sup>	14.6-34.0		7 (10.0)	4.9–19.2		
12–35 months	67 (21.6)	25 (37.3) <sup>c</sup>	26.7-49.3		6 (9.0)	4.2–18.2		
36–95 months	85 (27.4)	39 (45.9) <sup>a,d</sup>	35.7–56.4		4 (4.7)	1.8-11.5		
More than 95 months	88 (28.4)	62 (70.5) <sup>b,c,d</sup>	60.2–79.0		6 (6.8)	3.2-14.1		
Reproductive status, n (%)	334			$<0.001 (\chi^2 = 47.881, df = 1)$			0.693 ( $\chi^2 = 0.156$ , $df = 1$ )	
Entire	216 (64.7)	72 (33.3)	27.4–39.9		14 (6.5)	3.9–10.6		
Neutered	118 (35.3)	86 (72.9)	64.2-80.1		9 (7.6)	4.1–13.9		
Breed, <i>n</i> (%)	347			0.811 ( $\chi^2 = 0,057 df = 1$ )			$0.635^{f}$	
Defined	18 (5.2)	9 (50.0)	29.0-71.0		2 (11.1)	3.1-32.8		
Mongrel	329 (94.8)	155 (47.1)	41.8-52.5		24 (7.3)	5.0-10.6		
Fur lenght, n (%)	349			0.013 ( $\chi^2 = 6.229, df = 1$ )			$0.191^{\rm f}$	
Short	310 (88.8)	141 (45.5)	40.0–51.0		21 (6.8)	4.5-10.1		
Medium or long	39 (11.2)	26 (66.7)	51.0-79.4		5 (12.8)	5.6-26.7		
Lifestyle, <i>n</i> (%)	346			$<0.001 (\chi^2 = 31.806, df = 1)$			0.522 ( $\chi^2 = 0.411, df = 1$ )	
Domestic	145 (41.9)	95 (65.5)	57.5-72.8		12 (8.3)	4.8–13.9		
Shelter/stray	201 (58.1)	70 (34.8)	28.6-41.6		13 (6.5)	3.8-10.8		
Region, $n$ (%)	350			0.001 ( $\chi^2 = 14.246, df = 2$ )			$0.467^{\mathrm{f}}$	
Centre	61 (17.4)	41 (67.2) <sup>e</sup>	54.7-77.7		5 (8.2)	3.6-17.8		

Lisbon metropolitan area	266 (76.0)	112 (42.1) <sup>e</sup>	36.3-48.1		18 (6.8)	5.6-26.7	
Algarve	23 (6.6)	14 (60.9)	40.8–77.8		3 (13.0)	4.5-32.1	
Other animals, $n$ (%)	343	( , , ,		$0.149 (\gamma^2 = 2.082, df = 1)$	- ( )		0.197 <sup>f</sup>
No	39 (11.4)	23 (59.0)	43.4–72.9	<b>v</b> , , , , ,	5 (12.8)	5.6-26.7	
Yes	304 (88.6)	142 (46.7)	41.2-52.3		21 (6.9)	4.6-10.3	
Ectoparasiticides, n (%)	332			$<0.001 (\chi^2 = 20.516, df = 1)$			0.147 ( $\chi^2 = 2.101, df = 1$ )
No	257 (77.4)	102 (39.7)	33.9–45.8		15 (5.8)	3.6–9.4	
Yes	75 (22.6)	52 (69.3)	58.2-78.6		8 (10.7)	5.5-19.7	
Clinical signs, n (%)	350			0.137 ( $\chi^2 = 2.212, df = 1$			0.899 ( $\chi^2 = 0.899, df = 1$ )
No	252 (72.0)	114 (45.2)	39.2–51.4		19 (7.5)	4.9–11.5	
Yes	98 (28.0)	53 (54.1)	44.3-63.6		7 (7.1)	3.5-14.0	
Concomitant diseases, <i>n</i> (%)	181			$0.185 \ (\chi^2 = 1.760,  df = 1)$			$0.384 \ (\chi^2 = 0.759,  df = 1)$
No	99 (54.7)	62 (62.6)	52.8-71.5		11 (11.1)	6.3–18.8	
Yes	82 (45.3)	59 (72.0)	61.4-80.5		6 (7.3)	3.4–15.1	
Phlebotomine activity period, $n$ (%)	350			$<0.001 \ (\chi^2 = 102.048, df = 1)$			0.156 ( $\chi^2 = 2.016$ , $df = 1$ )
No	168 (48.0)	33 (19.6)	14.3–26.3		9 (5.4)	2.8–9.9	
Yes	182 (52.0)	134 (73.6)	66.8–79.5	$0.398 \ (\chi^2 = 5.148,  df = 5)$	17 (9.3)	5.9–14.5	0.653 ( $\chi^2 = 3.308$ , $df = 5$ )
May	25 (7.1)	20 (80.0)	60.9–91.1		3 (12.0)	2.5-31.2	
June	20 (5.7)	14 (70.0)	48.1-85.5		1 (5.0)	0.9–23.6	
July	22 (6.3)	20 (90.9)	72.2–97.5		2 (9.1)	2.5-27.8	
August	18 (5.1)	13 (72.2)	49.1-87.5		0 (0.0)	0.0–17.6	
September	24 (6.9)	17 (70.8)	50.8-85.1		2 (8.3)	2.3-25.9	
October	73 (20.9)	50 (68.5)	57.1-78.0		9 (12.3)	6.6–21.8	
Total, <i>n</i> (%)	350	167 (47.7)	42.5–52.9		26 (7.4)	5.1-10.7	

 $a P = 0.003 (\chi^2 = 8.832, df = 1); b P < 0.001 (\chi^2 = 35.110, df = 1); c P < 0.001 (\chi^2 = 16.860, df = 1); d P = 0.001 (\chi^2 = 10.680, df = 1); c P < 0.001 (\chi^2 = 12.530, df = 1); f Fisher's exact test or Freeman-Halton test.$ 

Abbreviations: CI, confidence interval; IQR, interquartile interval (quartile 1 - quartile 3).

**Table 2.** Presence of antibodies against *Phlebotomus perniciosus* saliva: odds-ratios, 95 % confidence intervals and significances, obtained by simple (OR crude) and multiple (OR adjusted) logistic regression models.

Variable/categories	OR crude	95 % CI	<i>P</i> -value	OR adjusted	95 % CI	<i>P</i> -value
Sex <sup>b</sup>						
Female <sup>a</sup>						
Male	1.41	0.92-2.15	$0.112 (\chi^2_{\text{Wald}} = 2.528, df = 1)$			
Age group						
2–11 months <sup>a</sup>			$<0.001 \ (\chi^2 w_{ald} = 35.190, df = 3)$			$<0.001 \ (\chi^2_{Wald} = 29.553, df = 3)$
12-35 months	2.01	0.95-4.24	$0.067 (\chi^2_{\text{Wald}} = 3.360, df = 1)$	3.56	1.39–9.16	$0.008 \ (\chi^2_{Wald} = 6.953, df = 1)$
36–95 months	2.86	1.42-5.78	$0.003 \ (\chi^2_{\text{Wald}} = 8.608,  df = 1)$	9.43	3.62-24.48	$<0.001 \ (\chi^2_{Wald} = 21.224, df = 1)$
More than 95 months	8.05	3.91-16.56	$<0.001 \ (\chi^2 w_{ald} = 32.070, df = 1)$	9.68	3.92-23.91	$<0.001 \ (\chi^2 w_{ald} = 24.222, df = 1)$
Reproductive status <sup>b</sup>						
Entire <sup>a</sup>						
Neutered	5.38	3.28-8.82	$<0.001 \ (\chi^2_{Wald} = 44.393, df = 1)$			
Breed <sup>b</sup>						
Defined <sup>a</sup>						
Mongrel	0.89	0.35-2.30	$0.811 \ (\chi^2_{\text{Wald}} = 0.057,  df = 1)$			
Fur lenght <sup>b</sup>						
Short <sup>a</sup>						
Medium or long	2.40	1.19-4.84	$0.015 (\chi^2_{\text{Wald}} = 5.953, df = 1)$			
Lifestyle <sup>b</sup>						
Domestic <sup>a</sup>						
Shelter/stray	0.28	0.180-0.44	$<0.001 \ (\chi^2 w_{ald} = 30.684, df = 1)$			
Region <sup>b</sup>						
Centre <sup>a</sup>			$0.001 \ (\chi^2_{\text{Wald}} = 13.693, df = 2)$			
Lisbon metropolitan area	0.36	0.20-0.64	$0.001 \ (\chi^2_{\text{Wald}} = 11.957, df = 1)$			
Algarve	0.76	0.28-2.05	$0.586 (\chi^2_{\text{Wald}} = 0.297, df = 1)$			

Other animals <sup>b</sup>						
No <sup>a</sup>						
Yes	0.61	0.31-1.20	$0.152 (\chi^2 w_{ald} = 2.053, df = 1)$			
Ectoparasiticides <sup>b</sup>						
No <sup>a</sup>						
Yes	3.44	1.98–5.96	$<0.001 \ (\chi^2_{Wald} = 19.290, df = 1)$			
Clinical signs <sup>b</sup>						
No <sup>a</sup>						
Yes	1.43	0.89–2.28	$0.138 (\chi^2 w_{ald} = 2.203, df = 1)$			
Concomitant diseases <sup>b</sup>						
No <sup>a</sup>						
Yes	1.53	0.82 - 2.88	$0.186 (\chi^2 w_{ald} = 1.751, df = 1)$			
Phlebotomine activity period <sup>b</sup>						
No <sup>a</sup>						
Yes	11.42	6.90–18.90	$<0.001 \ (\chi^2_{Wald} = 89.858, df = 1)$	19.44	9.84–38.41	$<0.001 (\chi^2 w_{ald} = 72.947, df = 1)$
an c by 11 1	1.1	1 1 1	4			

<sup>a</sup>Reference category; <sup>b</sup>Variable that did not have a statistically significant association in the fitted model.

Abbreviations: OR, odds ratio; CI, confidence interval.

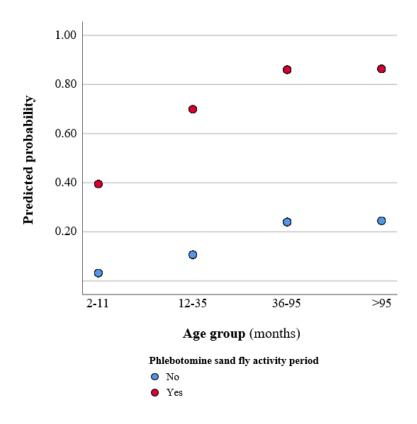

**Figure 1.** Predicted probability of the presence of antibodies against *Phlebotomus perniciosus* saliva related with cat age and phlebotomine sand fly activity period.

*Leishmania* DNA or specific antibodies to the parasite were detected in 18 cats seropositive to phlebotomine sand fly saliva. Of these 18 cats, all but one had a blood sample taken during phlebotomine sand fly activity. Cats presenting IgG antibodies to *P*. *perniciosus* had significantly higher risk ( $\chi^2_{Wald} = 4.893$ , df = 1, P = 0.027; OR = 2.64, 95 % CI: 1.12–6.25) of being infected with *Leishmania* (Table 3).

Table 3. Association between the presence of antibodies to *Phlebotomus perniciosus* saliva and a serological and/or molecular positive result for *Leishmania*.

Variable/categories	Antibodies to Leishmania and/or parasite DNA									
			Chi-Square test		Simple logistic regression model					
	Tested cats, n (%)	Positive cats, n (%)	95% CI	<i>P</i> -value	OR	95 % CI	<i>P</i> -value			
Phlebotomus perniciosus saliva	350			$0.022 (\chi^2 = 5.212, df = 1)$						
Seronegative <sup>a</sup>	183 (52.3)	8 (4.4)	2.2-8.4							
Seropositive	167 (47.7)	18 (10.8)	6.9–16.4		2.64	1.12-6.25	0.027 ( $\chi^2_{Wald} = 4.893, df = 1$ )			

<sup>a</sup>Reference category.

Abbreviations: CI, confidence interval; OR, odds ratio.

### 5. Discussion

To our knowledge, this study describes for the first time feline antibody response against *P. perniciosus* saliva in cats naturally exposed to phlebotomine sand flies. The detection of antibodies to *P. perniciosus* in 47.7 % of sera shows that cats are frequently bitten by this species of sand fly, which is the most abundant *Phlebotomus* species in the three studied Portuguese regions [13, 26]. The presence of IgGs in 73.6 % of sera tested during phlebotomine activity period corroborates the results obtained in dogs from the Lisbon Metropolitan Area, where antibodies to *P. perniciosus* SGH were detected in 181 (75.1 %) out of 241 animals at the beginning of phlebotomine sand fly season (*i.e.*, October) [27].

Previous studies have demonstrated that canine antibodies to phlebotomine sand fly-saliva correlate with biting intensity, fluctuate within phlebotomine sand fly season and decline significantly after the end of the biting season [6, 7, 12], emphasizing their usefulness as biomarkers for evaluating the exposure to phlebotomine sand flies and efficacy of vector control campaigns [4, 28].

In the present study, two non-casual associations were observed in the univariate analysis, namely the presence of a higher percentage of *P. perniciosus* antibodies in domestic and treated cats with ectoparasiticides than in stray and untreated cats, respectively. The reasons for these non-casual associations can be explained with the fact that most (73.8 %; 107/145) of the blood samples of the domestic cats with access to the outdoors were taken during the exposure period to phlebotomine sand fly bites, while only 35.8 % (72/201) of stray cats were sampled during phlebotomine sand fly season activity. On the other hand, the fact that cats treated with ectoparasiticides did not show a lower prevalence of positivity to *P. perniciosus* saliva than untreated cats was not entirely surprising because the only repellents effective against phlebotomine sand flies, the pyrethroids, are toxic to cats, with the exception of flumethrin. However, the application of imidacloprid/flumethrin collars in cats is still quite low in Portugal [29]. Nevertheless, and despite the lack of repellent effect of the most common ectoparasiticides applied to cats, they can potentially prevent parasite transmission from treated animals to other vertebrate hosts.

However, based on multivariate analysis, the presence of *P. perniciosus* antibodies in the peripheral blood of cats was neither associated with lifestyle nor with the use of ectoparasiticides, suggesting that these two variables are confounders. These results reinforce the importance of multivariate analysis in addressing confounding in epidemiological studies [30]. Based on this analysis, an association between IgG positivity and phlebotomine sand fly seasonal activity was observed in the present study, being significantly higher between May and October, than during winter months, when phlebotomine sand flies are inactive, suggesting that feline antibodies to saliva are relatively short-living. Unfortunately, no data are available for cats regarding the kinetics of specific antibodies to phlebotomine sand fly saliva or their correlation with the number of phlebotomine sand fly bites; therefore, it is not possible to precisely correlate feline antibodies against sand fly SGH and the seasonal abundance of *P. perniciosus*.

In cats, the antibody levels to *P. perniciosus* saliva were significantly increased with age group, suggesting accumulative exposure of older animals to sand fly bites. A similar positive correlation has repeatedly been demonstrated in dogs [8] which is probably related to the re-exposure of vertebrate hosts to phlebotomine sand flies following antigenic priming in the previous seasons. Interestingly, cats presenting antibodies to saliva were significantly more at risk of being positive to *Leishmania* infection. Whether saliva antigens could be used as biomarkers for *Leishmania* infection remains controversial, since both positive [7, 10, 11] and negative [6] associations between anti-*P. perniciosus* SGH antibodies and active *L. infantum* infection have been observed in dogs from endemic areas of leishmaniosis [4].

Regarding *Leishmania* infection, antibodies to the parasite or its DNA were detected in 26 cats (7.7 %). The positivity of detection of *Leishmania* DNA (6.9 %) was higher than the 0.3 % previously obtained in the north and centre of Portugal [17], but lower than the one (9.9 %) obtained in the south of the country [19], reinforcing that the rate of *Leishmania* infection is dynamic over time, depending on the density of proven vector population and on the number of infected vertebrate hosts.

Antibodies to *Leishmania* were detected by IFAT in 3 cats (0.9 %), which is also in agreement with previous studies performed in domestic and stray cats from the Lisbon Metropolitan Area [18, 20] but lower than the 3.8 % of seropositivity obtained in cats

from the Algarve region [31]. This strengthens the assumption that IFAT might not be sensitive enough to detect *Leishmania* infection in cats, or at least in those subclinically infected [2, 32].

### 6. Conclusions

To our knowledge, this is the first study demonstrating the development of anti-*P. perniciosus* saliva antibodies in cats. Due to the potential role of this animal species in sustaining and spreading *L. infantum* infection, the evaluation of the contact of cats with the vector is important in the development of prophylactic measures directed to cats with the aim of reducing the prevalence of infection in an endemic area. Further studies are needed to evaluate if there is a correlation between the number of phlebotomine sand fly bites and the dynamics of antibody production and if the use of imidacloprid/flumethrin collars reduces the frequency of *P. perniciosus* bites and *L. infantum* positivity in cats.

#### Ethics statement

The procedures were approved by the Ethical Committee of IHMT and for the Portuguese veterinary authorities as complying with Portuguese legislation for the protection of animals (Decree-Law no. 113/2013). Consent was obtained from the legal detainer, *i.e.*, the owner of the cat or the person in charge of the rescue associations for stray cats.

### 8. References

- 1. Pennisi M-G, Cardoso L, Baneth G, Bourdeau P, Koutinas A, Miró G, et al. LeishVet update and recommendations on feline leishmaniosis. Parasit Vectors. 2015;8:302.
- Maia C, Campino L. Can domestic cats be considered reservoir hosts of zoonotic leishmaniasis? Trends Parasitol. 2011;27:341–4.
- Maia C, Dantas-Torres F, Campino L. Parasite biology: the reservoir hosts. In: Bruschi F, Gradoni L, editors. The Leishmaniases: old neglected tropical diseases. Basel: Springer; 2018. p.79–106.
- 4. Lestinova T, Rohousova I, Sima M, de Oliveira CI, Volf P. Insights into the sand fly saliva: blood-feeding and immune interactions between sand flies, hosts, and *Leishmania*. PLoS Negl Trop Dis. 2017;11:e0005600.
- 5. Teixeira C, Gomes R, Collin N, Reynoso D, Jochim R, Oliveira F, et al. Discovery of markers of exposure specific to bites of *Lutzomyia longipalpis*, the vector of *Leishmania infantum chagasi* in Latin America. PLoS Negl Trop Dis. 2010;4:e638.
- 6. Vlkova M, Rohousova I, Drahota J, Stanneck D, Kruedewagen EM, Mencke N, et al. Canine antibody response to Phlebotomus perniciosus bites negatively correlates with the risk of *Leishmania infantum* transmission. PLoS Negl Trop Dis. 2011;5:e1344.
- Kostalova T, Lestinova T, Sumova P, Vlkova M, Rohousova I, Berriatua E, et al. Canine antibodies against salivary recombinant proteins of *Phlebotomus perniciosus*: a longitudinal study in an endemic focus of canine leishmaniasis. PLoS Negl Trop Dis. 2015;9:e0003855.
- Kostalova T, Lestinova T, Maia C, Sumova P, Vlkova M, Willen L, et al. The recombinant protein rSP03B is a valid antigen for screening dog exposure to *Phlebotomus perniciosus* across foci of canine leishmaniasis. Med Vet Entomol. 2017;31:88–93.
- 9. Solcà MS, Andrade BB, Abbehusen MMC, Teixeira CR, Khouri R, Valenzuela JG, et al. Circulating biomarkers of immune activation, oxidative stress and inflammation characterize severe canine visceral leishmaniasis. Sci Rep. 2016;6:32619.
- Quinnell RJ, Soremekun S, Bates PA, Rogers ME, Garcez LM, Courtenay O. Antibody response to sand fly saliva is a marker of transmission intensity but not disease progression in dogs naturally infected with *Leishmania infantum*. Parasit Vectors. 2018;11:7.
- 11. Velez R, Spitzova T, Domenech E, Willen L, Cairó J, Volf P, et al. Seasonal dynamics of canine antibody response to *Phlebotomus perniciosus* saliva in an endemic area of *Leishmania infantum*. Parasit Vectors. 2018;11:545.
- 12. Hostomska J, Rohousova I, Volfova V, Stanneck D, Mencke N, Volf P. Kinetics of canine antibody response to saliva of the sand fly *Lutzomyia longipalpis*. Vector Borne Zoonotic Dis. 2008;8:443–50.
- 13. Alten B, Maia C, Afonso MO, Campino L, Jiménez M, González E, et al. Seasonal dynamics of phlebotomine sand fly species proven vectors of Mediterranean

leishmaniasis caused by *Leishmania infantum*. PLoS Negl Trop Dis. 2016;10:e0004458.

- 14. Cortes S, Vaz Y, Neves R, Maia C, Cardoso L, Campino L. Risk factors for canine leishmaniasis in an endemic Mediterranean region. Vet Parasitol. 2012;189:189–96.
- 15. Alvar J, Vélez ID, Bern C, Herrero M, Desjeux P, Cano J, et al. Leishmaniasis worldwide and global estimates of its incidence. PLoS One. 2012;7:e35671.
- Maia C, Sousa C, Ramos C, Cristóvão JM, Faísca P, Campino L. First case of feline leishmaniosis caused by *Leishmania infantum* genotype E in a cat with a concurrent nasal squamous cell carcinoma. JFMS Open Rep. 2015;1:2055116915593969.
- 17. Vilhena H, Martinez-Díaz VL, Cardoso L, Vieira L, Altet L, Francino O, et al. Feline vector-borne pathogens in the north and centre of Portugal. Parasit Vectors. 2013;6:99.
- Maia C, Gomes J, Cristóvão J, Nunes M, Martins A, Rebêlo E, et al. Feline Leishmania infection in a canine leishmaniasis endemic region, Portugal. Vet Parasitol. 2010;174:336–40.
- 19. Maia C, Ramos C, Coimbra M, Bastos F, Martins A, Pinto P, et al. Bacterial and protozoal agents of feline vector-borne diseases in domestic and stray cats from southern Portugal. Parasit Vectors. 2014;7:115.
- Maia C, Nunes M, Campino L. Importance of cats in zoonotic leishmaniasis in Portugal. Vector-Borne Zoonotic Dis. 2008;8:555–60.
- Maia C, Dionísio L, Afonso MO, Neto L, Cristóvão JM, Campino L. *Leishmania* infection and host-blood feeding preferences of phlebotomine sandflies and canine leishmaniasis in an endemic European area, the Algarve Region in Portugal. Mem Inst Oswaldo Cruz. 2013;108:481–7.
- 22. Branco S, Alves-Pires C, Maia C, Cortes S, Cristovão JMS, Gonçalves L, et al. Entomological and ecological studies in a new potential zoonotic leishmaniasis focus in Torres Novas municipality, Central Region, Portugal. Acta Trop. 2013;125:339–48.
- 23. Volf P, Volfova V. Establishment and maintenance of sand fly colonies. J Vector Ecol. 2011;36:S1–9.
- 24. Maia C, Nunes M, Cristóvão J, Campino L. Experimental canine leishmaniasis: clinical, parasitological and serological follow-up. Acta Trop. 2010;116:193–9.
- 25. Cruz I, Cañavate C, Rubio JM, Morales MA, Chicharro C, Laguna F, et al. A nested polymerase chain reaction (Ln-PCR) for diagnosing and monitoring *Leishmania infantum* infection in patients co-infected with human immunodeficiency virus. Trans R Soc Trop Med Hyg. 2002;96(Suppl. 1):S185–9.
- Pereira M. Identificação e densidade das espécies flebotomínicas no concelho de Coimbra: vectores de leishmanioses. Coimbra: Faculdade de Ciências da Universidade de Coimbra; 2008.
- Cristóvão J. Monitorização do risco de exposição à leishmaniose zoonótica. Lisbon: Instituto de Higiene e Medicina Tropical, Universidade Nova de Lisboa; 2015.

- 28. Brodskyn CI, Kamhawi S. Biomarkers for zoonotic visceral leishmaniasis in Latin America. Front Cell Infect Microbiol. 2018;8:245.
- 29. Pereira A, Martins Â, Brancal H, Vilhena H, Silva P, Pimenta P, et al. Parasitic zoonoses associated with dogs and cats: a survey of Portuguese pet owners' awareness and deworming practices. Parasit Vectors. 2016;9:245.
- 30. Jager KJ, Zoccali C, MacLeod A, Dekker FW. Confounding: what it is and how to deal with it. Kidney Int. 2008;73:256–60.
- Maia C, Ramos C, Coimbra M, Cardoso L, Campino L. Prevalence of *Dirofilaria immitis* antigen and antibodies to *Leishmania infantum* in cats from southern Portugal. Parasitol Int. 2015;64:154–6.
- 32. Chatzis MK, Leontides L, Athanasiou L V, Papadopoulos E, Kasabalis D, Mylonakis M, et al. Evaluation of indirect immunofluorescence antibody test and enzyme-linked immunosorbent assay for the diagnosis of infection by *Leishmania infantum* in clinically normal and sick cats. Exp Parasitol. 2014;147:54–9.

# **CHAPTER 3**

# Feline leishmaniosis: clinical and parasitological follow-up

#### This chapter is based on the research article:

Pereira, A., Valente, J., Parreira, R., Cristóvão, J.M., Azinheira, S., Campino, L. & Maia, C. (2019) An unusual case of feline leishmaniosis with involvement of the mammary glands. *Topics in Companion Animal Medicine*. 37, 100356. https://doi.org/10.1016/j.tcam.2019.100356.

# 1. Abstract

We report an unusual case of leishmaniosis with the involvement of mammary glands in an old cat with what seemed to be a concurrent regressive feline leukaemia virus infection. *Leishmania donovani* complex parasites were identified for the first time in inflammatory breast fluid during a clinical recurrence manifested about four years after the first diagnosis of feline leishmaniosis. Combined treatment with allopurinol and meglumine antimoniate resulted in clinical cure of mammary lesion and a concurrent uveitis.

**Keywords**: cat, leishmaniosis, *Leishmania donovani* complex, mammary glands, feline leukaemia virus.

# 2. Introduction

Feline leishmaniosis (FeL) caused by *Leishmania donovani* complex parasites is a zoonotic vector-borne disease regarded as emergent in Southern European countries.<sup>1</sup> Most of the infected cats are asymptomatic, and the clinical disease has been commonly associated with immunological disorders due to concomitant retroviral infections [*i.e.*, feline immunodeficiency virus (FIV) and feline leukaemia virus (FeLV)], iatrogenic immunosuppression, neoplasia or diabetes mellitus.<sup>2</sup> Generalized lymphadenomegaly and mucocutaneous lesions are the most frequent clinical features found in FeL cases, whereas clinicopathological changes typically include hyperproteinaemia with hypergammaglobulinemia.<sup>1</sup> Nonetheless, unusual forms of FeL have been reported in the last years,<sup>3,4</sup> making diagnosis and treatment of this disease a further challenge to veterinarians. Here, we describe a case of FeL in which *Leishmania* parasites were detected in fine-needle aspiration (FNA) inflammatory breast fluid, during long-term administration of allopurinol.

# 3. Case presentation

An 8-year-old female neutered domestic shorthair cat was presented in February 2014 to a private veterinary hospital in the Lisbon Metropolitan Area, Portugal, due to the presence of palpebral nodules in both eyes. The cat had been adopted from a shelter 1 month before, and the past medical history was unknown. General physical examination

Feline leishmaniosis: clinical and parasitological follow-up

was unremarkable apart from the nodules. Body condition score (BCS) was characterized as ideal (BCS 4/9; weight 3.7 kg).<sup>5</sup> Differential diagnosis included infectious disease (eg. histoplasmosis, leishmaniosis, or mycobacteriosis), neoplasia (eg. apocrine cystadenoma, mastocytoma, or melanoma), sterile nodular granuloma, and xanthoma. A peripheral blood sample was obtained for complete blood cell count, serum biochemistry profile (*i.e.*, alkaline phosphatase, alanine aminotransferase, creatinine, glucose, and urea), serum protein electrophoresis, FeLV p27 antigen, and anti-FIV antibodies detection (Uranotest FeLV/FIV, Urano Vet SL, Spain), and anti-*Leishmania* antibodies [immunofluorescence antibody test (IFAT)] detection. A FNA of the nodular lesions was carried out for cytologic assessment.

Abnormalities found included thrombocytopenia [95 x  $10^3$  cell/L, reference range (RR) 150-500 x 10<sup>3</sup> cell/L] and mild hyperproteinemia (8.0 g/dL, RR 5.7-7.9 g/dL) with hypergammaglobulinemia (3.9)g/dL, RR 1.3-2.2 g/dL). The rapid immunochromatographic test was negative for FIV but positive for FeLV. However, this positive result for P27 antigenemia was not supported by an ELISA test performed by an external laboratory in the same blood sample. This negative p27 antigen (Enzyme-linked immunosorbent assay) ELISA test result, combined with FeLV proviral genome detection by real-time PCR (qPCR), confirmed a regressive FeLV infection.<sup>6</sup> Serological testing for *Leishmania* was positive (titer 320; cut-off  $\geq$  80), and the FNA cytology revealed the presence of several basophilic structures compatible with *Leishmania* amastigotes (L. amastigotes), not only in the cytoplasm of macrophages but also free from the cells (Figure 1).

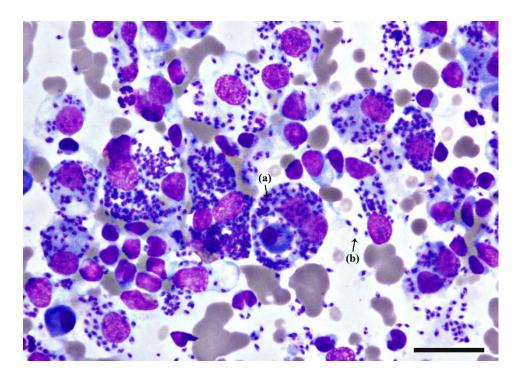

**Figure 1.** Cytology of the fine-needle aspirate from an eyelid nodule. Macrophages with numerous intracellular (A) and extracellular (B) organisms compatible with *Leishmania* amastigotes (Giemsa, scale bar =  $50 \mu$ m).

Further, a bacteriological analysis was suggested but, unfortunately, declined by the owners. Treatment with allopurinol was initiated (approximately 10 mg/kg PO q12h; Zyloric, Faes Farma, Spain). Two months later, the nodular lesions were resolved, but the total protein concentration increased (9.3 g/dL), including the gamma-globulin fraction (4.1 g/dL). The above monotherapy regimen was maintained. No follow-ups were done due to the absence of the owners' compliance, but in December 2017 the cat was presented for assessment of ocular lesions. According to the owners, the allopurinol treatment had been maintained, but only with half of the prescribed dosage (approx. 5 mg/kg PO q12h). On ophthalmic examination, clinical signs compatible with bilateral anterior uveitis were found, including blepharospasm, photophobia, seromucous discharge, mild conjunctival hyperemia, protrusion of the nictitating membrane, diffuse corneal oedema, diffuse iris thickening, rubeosis iridis and keratic precipitates in the anterior chamber of both eyes. Fluorescein dye test was negative. Abnormal blood cell count results included mild microcytic normochromic anemia [red blood cell 4.9 x 10<sup>12</sup>] cell/L, RR 4.6-10.2 x 10<sup>12</sup> cell/L; haematocrit 18.4 %, RR 26.0-47.0 %; haemoglobin 6.2 g/dL, RR 8.5-15.3 g/dL; mean corpuscular volume 37.7 fL, RR 38.0-54.0 fL; mean corpuscular haemoglobin concentration 335 g/L, RR 290.0-360.0 g/L; red blood cell

Feline leishmaniosis: clinical and parasitological follow-up

volume distribution width - standard deviation 32.1 fL, RR 26.4-43.1 fL], thrombocytopenia (39 x 10<sup>9</sup> cell/L, RR 100-515 x 10<sup>9</sup> cell/L), as well as leukopenia (2.7 x 10<sup>9</sup> cell/L, RR 5.5-19.5 x 10<sup>9</sup> cell/L) with neutropenia (.5 x 10<sup>9</sup> cell/L, RR 3.1-12.5 x 10<sup>9</sup> cell/L) and monocytopenia (.05 x 10<sup>9</sup> cell/L, RR .07-1.3 x 10<sup>9</sup> cell/L). The protein profile analysis revealed that the hyperproteinaemia (10.1 g/dL) worsened with a slight increase of gamma-globulins (4.2 g/dL). FeLV infection, monitored by both ELISA and qPCR assays, remained as regressive (i.e., positive FeLV proviral DNA detection and negative p27 antigen ELISA test<sup>6</sup>) and the IFAT anti-Leishmania serum antibody titer continued to be positive (512, cut-off  $\geq 64$ ). The following treatment was prescribed to the cat: prednisolone acetate 1 % (2 drops OU q12h for 30 days; Frisolona Forte, Allergan, Ireland), meloxicam (.05 mg/kg PO q24h for 15 days; Meloxidyl, Ceva, France) and allopurinol (approx. 10 mg/kg PO q12h). The owners did not attend to the programmed clinical re-evaluations, but according to them (by telephone), the cat condition had improved. In January 2018, the cat was presented for prostration. The bilateral uveitis persisted. On physical examination, clinical signs suggestive of a right inguinal mammary gland inflammation were identified. Breast inspection was carried out with the cat in lateral recumbency. The skin was oedematous, slightly hot and with colour change (*i.e.*, bluish). On palpation, the mammary gland was enlarged and softly consistent. No nipple discharge was noted. Approximately 5 ml of a breast yellow-brown coloured fluid was collected by FNA (Figure 2A). The cytology analysis of this fluid showed the presence of basophilic forms compatible with L. amastigotes in the cytoplasm of macrophages (Figure 2B).

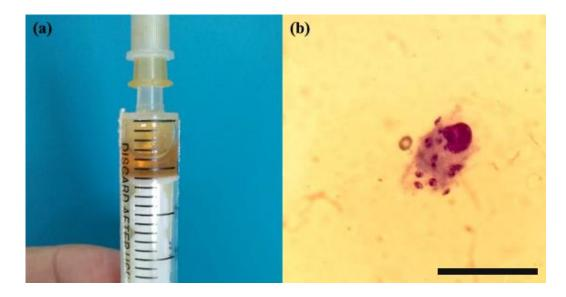

**Figure 2.** (A) Breast yellow-brown coloured fluid collected by fine-needle aspiration. (B) Cytology of the breast fluid. Macrophage with numerous intracellular organisms compatible with *Leishmania* amastigotes (Giemsa, scale bar =  $50 \mu$ m).

Genomic DNA was extracted from both buffy coat and inflammatory breast fluid samples. *Leishmania* DNA was detected in both samples using a nested PCR assay with genus-specific primers for the small ribosomal DNA (*SSU*-rDNA).<sup>7</sup> For further parasite characterization, 3 additional nested-PCR assays were performed, using specific primers targeting sections of the *Leishmania* cytochrome b,<sup>8</sup> heat shock protein 70<sup>9</sup> and internal transcribed spacers and 5.8 ribosomal DNA.<sup>10</sup> The obtained PCR amplicons were sequenced, and their nucleotide sequences (analyzed with the BLASTn tool - http://blast.ncbi.nlm.nih.gov/Blast.cgi), revealed 100 % identity (covering 100 % of both queries) with homologues belonging to the *L. donovani* complex. Additionally, phylogenetic inferences following a maximum likelihood approach run under the GTR+F+I evolutionary model were carried out using MEGA v6.<sup>11</sup> These analyses undeniably placed the obtained sequences in monophyletic clusters composed only by sequences of *L. donovani* complex reference strains, supported by high bootstrap values (Figure 3).

Feline leishmaniosis: clinical and parasitological follow-up

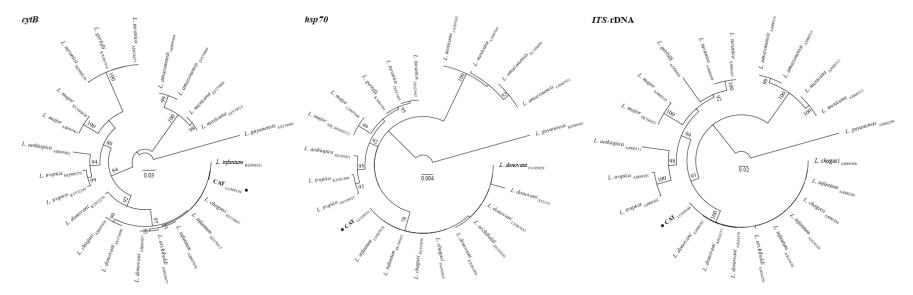

**Figure 3.** Maximum likelihood phylogenetic unrooted trees based on unambiguous *cytB*, *hsp70* and *ITS*-rDNA sequences alignments. At specific branch nodes, bootstrap values (from 1000 random replicates of the original datasets)  $\geq$ 75 % are shown. The size bar in the number of nucleotide substitutions per site. The trees were rooted using *Leishmania guyanensis* sequences (outgroup). Sequences of reference strains are identified by their accession number (underscore). The sequences obtained in this study are indicated with "•" and their accession number underscored.

Treatment with meglumine antimoniate (50 mg/kg SC q24h for 30 consecutive days; Glucantime, Merial, France) was started and the allopurinol posology (approx. 10 mg/kg PO q12h) maintained. During the treatment, no adverse reactions or renal function abnormalities (evaluated by the measurement of creatinine and urea concentrations, urine protein to creatinine ratio, and urine specific gravity) were observed. Six months after the end of the meglumine antimoniate treatment the cat was re-evaluated. Both mastitis and uveitis were cured, the *SSU*-rDNA PCR from buffy coat was negative, and the IFAT antibody titer decreased (64, cut-off  $\geq$ 64). Long-term therapy with allopurinol (approx. 10 mg/kg PO q12h) was adopted for the maintenance of remission of FeL.

## 4. Discussion

To the author's knowledge, this is the first detection of *L. donovani* complex parasites in inflammatory breast fluid of a cat. The FeL diagnosis was supported by cytology, IFAT and PCR. Additionally, the phylogenetic analysis of cytochrome b, heat shock protein 70 and internal transcribed spacers and 5.8 ribosomal DNA sequences resulted in the unequivocal implication of the *L. donovani* complex. The parasites within this complex, which were recently considered as a single species, *L. donovani*,<sup>12</sup> have been responsible for all FeL cases reported in Europe.<sup>2</sup>

Coexistence of leishmaniosis and retroviral infections has also been reported in cats and humans.<sup>1,13</sup> Viremic FeLV-infected cats may develop immunosuppression like that observed in human immunodeficiency virus-infected individuals,<sup>14</sup> where the reported rates of treatment failure and recurrence of leishmaniosis are high.<sup>15</sup> Although the impact of regressive FeLV infections on the health of cats is largely unknown,<sup>6</sup> it has been demonstrated that this latent infection can also be responsible for a variety of hematopoietic disorders, including myelosuppression, as a direct result of FeLV provirus integration into the genome of the host cell.<sup>14</sup> However, these disorders were not observed in this case. Clinical FeL is sometimes associated with potentially impaired immunocompetence, and in approximately half of the cases mucocutaneous lesions, lymphadenomegaly, and/or hypergammaglobulinemia are present.<sup>2</sup>

Despite the absence of data to allow a reliable comparison between the clinical presentation of leishmaniosis in cats with/without related concurrent disorders, the

Feline leishmaniosis: clinical and parasitological follow-up

coexistence of infectious/noninfectious diseases seem to contribute to a misrepresentation of the underlying disease.<sup>1</sup> In this case, *Leishmania* parasites were implicated in both eyelid nodules and mammary gland inflammation, as revealed by cytological and PCR evaluations. In cats, lesions associated with the presence of the parasites were previously reported in several tissues.<sup>1,3</sup> The detection of parasites in mammary glands was only described in naturally infected dogs <sup>16</sup> and in humans.<sup>17</sup> In this case, a mastitis either secondary to neoplasia or to bacterial infection with migration of inflammatory cells infected with Leishmania cannot be ruled out. However, and despite no bacterial culture was performed, neither structures compatible with bacteria nor the presence of polymorphonuclear neutrophils were observed in the FNA sample. Additionally, no cells with malignant characteristics were present in the cytology. The ocular and hematological abnormalities found in the present case cannot be caused by Leishmania infection due to the concurrent FeLV infection.<sup>14</sup> As FeLV-infected cats usually do not show hypergammaglobulinemia,<sup>14</sup> the increased level of gamma-globulins observed in serum protein electrophoresis was probably induced by Leishmania infection.<sup>2</sup> Nonetheless, the presence of other concurrent diseases such as feline bartonellosis or feline infectious peritonitis cannot be formally excluded. In fact, these diseases can also result in hypergammaglobulinemia and uveitis.<sup>18,19</sup> However, ex juvantibus, we confirmed a causative role of Leishmania infection in the development not only of eyelid nodules in 2014 but also of uveitis and mastitis about four years later.

Empirical treatment of FeL with allopurinol has been effective in most cases.<sup>2</sup> The initial monotherapy prescribed was well tolerated but, as previously reported,<sup>2,20,21</sup> did not result in clearance of infection. Although there are no studies regarding the susceptibility of parasites of *Leishmania donovani* complex isolated from cats to allopurinol, the resistance to this compound associated with disease relapse has been demonstrated in strains isolated from dogs.<sup>22</sup> Additionally, FeL clinical recurrence as a result of halved allopurinol posology, which was given to the cat during an approximately 3-year period, cannot be formally ruled out.

On the other hand, and despite side effects such as dermatological reactions caused by allopurinol and renal injury caused by both allopurinol and meglumine antimoniate have already been described,<sup>1,3,21</sup> the combined use of these two compounds resulted in a decrease in antibody titer and in clinical cure of uveitis and mastitis with no

overt adverse effects. Indeed, compounds with leishmanicidal activity such as meglumine antimoniate have been given in combination with allopurinol for the treatment of FeL refractory cases.<sup>20</sup>

# 5. Conclusion

A four year follow up of a cat with FeL confirms the chronic course of the disease and the possibility of clinical recurrence with manifestations other than those seen at disease onset. Interestingly the parasite can be found associated with mastitis.

# 6. References

- Pennisi MG, Persichetti MF. Feline leishmaniosis: is the cat a small dog? *Vet Parasitol* 251:131–137, 2018
- Pennisi M-G, Cardoso L, Baneth G, et al. LeishVet update and recommendations on feline leishmaniosis. *Parasit Vectors* 8:302, 2015
- Leal RO, Pereira H, Cartaxeiro C, et al. Granulomatous rhinitis secondary to feline leishmaniosis: report of an unusual presentation and therapeutic complications. *JFMS Open Reports* 4, 2018.2055116918811374
- Maia C, Sousa C, Ramos C, Cristóvão JM, Faísca P, Campino L. First case of feline leishmaniosis caused by *Leishmania infantum* genotype E in a cat with a concurrent nasal squamous cell carcinoma. *JFMS Open Reports* 1, 2015. 2055116915593969
- 5. WSAVA Global Nutrition Comittee. Body Condition Score, 2013
- Westman M, Malik R, Norris J. Diagnosing feline immunodeficiency virus (FIV) and feline leukaemia virus (FeLV) infection: an update for clinicians. *Aust Vet J* 97:47– 55, 2019
- Cruz I, Cañavate C, Rubio JM, et al. A nested polymerase chain reaction (Ln-PCR) for diagnosing and monitoring *Leishmania infantum* infection in patients co-infected with human immunodeficiency virus. *Trans R Soc Trop Med Hyg* 96:S185-189, 2002
- 8. Myint CK, Asato Y, Yamamoto YI, et al. Polymorphisms of cytochrome b gene in *Leishmania* parasites and their relation to types of cutaneous leishmaniasis lesions in

Feline leishmaniosis: clinical and parasitological follow-up

Pakistan. J Dermatol 35:76-85, 2008

- Van der Auwera G, Maes I, De Doncker S, et al. Heat-shock protein 70 gene sequencing for *Leishmania* species typing in European tropical infectious disease clinics. *Euro Surveill* 18:20543, 2013
- Parvizi P, Mauricio I, Aransay AM, Miles MA, Ready PD. First detection of *Leishmania major* in peridomestic *Phlebotomus papatasi* from Isfahan province, Iran: comparison of nested PCR of nuclear ITS ribosomal DNA and semi-nested PCR of minicircle kinetoplast DNA. *Acta Trop* 93:75–83, 2005
- Tamura K, Stecher G, Peterson D, Filipski A, Kumar S. MEGA6: Molecular Evolutionary Genetics Analysis Version 6.0. *Mol Biol Evol* 30:2725–2729, 2013
- Maurício I. Leishmania taxonomy. In: Bruschi F, Gradoni L, editors. *The Leishmaniases: Old Neglected Tropical Diseases*, Austria: Springer Verlag; 2018. p. 15–30.
- Alvar J, Aparicio P, Aseffa A, et al. The Relationship between leishmaniasis and AIDS: the second 10 years. *Clin Microbiol Rev* 21:334–359, 2008
- Hartmann K. Clinical aspects of feline retroviruses: a review. *Viruses* 4:2684–2710, 2012.
- van Griensven J, Carrillo E, López-Vélez R, Lynen L, Moreno J. Leishmaniasis in immunosuppressed individuals. *Clin Microbiol Infect* 20:286–299, 2014.
- 16. Boechat VC, Mendes Junior AAV, Madeira MF, et al. Occurrence of *Leishmania infantum* and associated histological alterations in the genital tract and mammary glands of naturally infected dogs. *Parasitol Res* 115:2371–2379, 2016.
- Alimoglu E, Ceken K, Cassano E, Durum Y, Pestereli E. Breast involvement in visceral leishmaniasis. *J Clin Ultrasound* 37:531–533, 2009.
- Tasker S. Diagnosis of feline infectious peritonitis: Update on evidence supporting available tests. *J Feline Med Surg* 20:228–243, 2018.
- 19. Whittemore JC, Hawley JR, Radecki SV, Steinberg JD, Lappin MR. *Bartonella* species antibodies and hyperglobulinemia in privately owned cats. *J Vet Intern Med*

**26:**639–644, 2012

- 20. Basso MA, Marques C, Santos M, et al. Successful treatment of feline leishmaniosis using a combination of allopurinol and N-methyl-glucamine antimoniate. JFMS Open Reports 2, 2016.2055116916630002
- 21. Brianti E, Celi N, Napoli E, et al. Treatment and long-term follow-up of a cat with leishmaniosis. *Parasit Vectors* **12:**121, 2019
- 22. Yasur-Landau D, Jaffe CL, David L, Baneth G. Allopurinol resistance in *Leishmania infantum* from dogs with disease relapse. *PLoS Negl Trop Dis* **10**:e0004341, 2016

# **CHAPTER 4**

## Genetic characterisation of Leishmania detected in cats

#### This chapter is based on the research article:

Pereira, A., Parreira, R., Cristóvão, J.M., Castelli, G., Bruno, F., Vitale, F., Campino, L. & Maia, C. (2020) Phylogenetic insights on *Leishmania* detected in cats as revealed by nucleotide sequence analysis of multiple genetic markers. *Infection, Genetics and Evolution*. 77, 104069. <u>https://doi.org/10.1016/j.meegid.2019.104069</u>.

# 1. Abstract

Cats have been found infected by the same Leishmania species that also infect dogs and humans in both the New and Old Worlds, and their role as additional reservoir hosts of L. infantum has been previously suggested. Currently, the genetic diversity of *Leishmania* spp. detected in cats is poorly understood. In this cross-sectional study, the partial nucleotide sequences of four gene markers (cytB, g6pdh, hsp70 and ITS-rDNA) were explored to investigate the genetic diversity and the phylogenetic relationships of Leishmania parasites detected in cats. A total of 25 cat buffy coat samples where the presence of Leishmania SSU-rDNA was revealed by PCR (from a convenience sample of 465 cats screened), as well as six Leishmania strains previously isolated from cats, were included in this study. Phylogenetic analyses showed that the majority of Leishmania parasites detected in cats did not display distinctive genetic features, sharing the same genetic types with L. infantum strains isolated from humans, dogs and phlebotomine sand flies. Unexpectedly, DNA of L. major and/or of a L. major/L. donovani sensu lato hybrid was detected in buffy coat samples of two cats from different regions of Portugal. However, a mix infection hypothesis cannot be formally excluded. To our knowledge, this study represents the first evidence for the presence of DNA of Leishmania hybrid parasites in cats. The results reported here not only reinforce the idea that cats play a role in the epidemiology of zoonotic leishmaniosis but also indicate the circulation of L. major and/or L. major/L. donovani s.l. hybrid parasites in Portugal. Also, whenever sequencing of whole Leishmania genomes regularly cannot be accomplished, and while their complete genomes remain under-represented in the nucleotide sequence databases, the combined use of multiple genetic markers, including kinetoplast maxicircle DNA, seems to be essential for typing of *Leishmania* parasites.

**Keywords:** cat, *Leishmania* species, genetic diversity, molecular epidemiology, phylogeny.

# 2. Introduction

Leishmaniosis is a widespread neglected disease caused by kinetoplastid protozoa of the genus *Leishmania*, which is typically transmitted to humans and other mammals by the bite of infected female phlebotomine sand flies (WHO, 2010). The clinical manifestations of the disease are not only largely diverse but also partially correlated with the causative species, ranging from a benign cutaneous form to a lethal visceral illness (WHO, 2010). At least 21 *Leishmania* species have been recognised as being pathogenic to humans (Akhoundi et al., 2016). Additionally, the occurrence of natural infecting hybrids has also been reported (Delgado et al., 1997; Odiwuor et al., 2011; Ravel et al., 2006).

In the Old World, parasites belonging to the so-called *L. donovani* species complex [synonym sensu lato (s.l.)] are mainly associated with visceral leishmaniosis (VL), while both *L. tropica* and *L. major* parasites are associated with cutaneous leishmaniosis (CL) (WHO, 2010). Apart from dogs, cats also seem to play a role in the maintenance, and dissemination, of human and animal leishmaniosis due to *L. infantum* (Maia and Campino, 2011). The incidence of cases of feline leishmaniosis has increased during the last years, to the point where it is now regarded as an emerging feline disease in endemic areas of *L. infantum* (Pennisi and Persichetti, 2018).

Since the 1980s, the multilocus enzyme electrophoresis (MLEE) typing method has been widely used for classification of *Leishmania* parasites, remaining, up to the present day, the gold standard genetic typing approach for these parasites (WHO, 2010). However, this method has several limitations, from requiring bulk cultures of parasites to providing insufficient information on their evolution and genomic plasticity, namely deterring the identification of hybridisation events. As a result, over the last years, several molecular-based methods have become increasingly relevant, not only for diagnosis of infections caused by *Leishmania* but also for assessing their genetic diversity, through a combination of both high sensitivity and species-specificity (Schönian et al., 2011). More recently, the development of molecular typing systems, such as multilocus sequence typing (MLST), have provided new insights into the classification of *Leishmania* and a clarification of their phylogenetic relationships. Based on these methods, several cases of species-synonymy have been revealed (Akhoundi et al., 2017), including the four species previously recognised as belonging to *L. donovani* complex (*i.e.*. *L. archibaldi*, *L. chagasi*, *L. donovani* and *L. infantum*) which were recently considered as a single species, *L. donovani* (Maurício, 2018).

The bulk of phylogenetic studies have focused on strains of human or canine origin (Cortes et al., 2014), while very few of them involve the analysis of *Leishmania* genetic material obtained from cats (Ceccarelli et al., 2018).

Therefore, the aim of this study was the characterisation and assessment of the phylogenetic relationships between strains of *Leishmania* on the basis of the analysis of partial cytochrome b (*cytB*), glucose-6-phosphate dehydrogenase (*g6pdh*), heat-shock protein 70 (*hsp70*) and internal transcribed spacers-5.8 ribosomal DNA sequences (*ITS*-rDNA) using different analytical approaches. These sequences were either PCR-amplified directly from cat biological samples, or laboratory strains of feline origin, previously isolated in vitro.

# 3. Material and methods

### 3.1. Cats

Between February 2017 and August 2018, a total of 465 cats (convenience sampling) from veterinary medical centres, animal shelters and colonies (captured under the scope of trap-neuter-return programs) from three distinct regions of mainland Portugal [*i.e.*, Center, n = 73; the Lisbon Metropolitan Area (LMA), n = 344; and the Algarve, n = 48], were studied. Peripheral blood samples were obtained from each animal by cephalic or jugular venipuncture, and the blood collected (1-2 ml) placed into tubes with EDTA. After centrifugation, the buffy coat samples were separated from the liquid fraction, and then stored at -20°C until DNA extraction. This study also included the use of DNA extracts prepared in a previous epidemiological study focused on the assessment of exposure of cats to the bites of phlebotomine sand flies (Pereira et al., 2019).

### 3.2. Laboratory strains

The DNA of a total of 21 strains previously classified by isoenzymatic and/or molecular typing methods as *L. infantum* (n = 15), *L. donovani* (n = 2), *L. major* (n = 2), and *L. tropica* (n = 2) was included in this study (Table 1).

CHAPTER 4 Genetic characterisation of *Leishmania* detected in cats

Taxon <sup>a</sup>	Laboratory code	y code International code	Zymodeme	Country	Host	Gene (accession numbers)			
						cytB	g6pdh	hsp70	ITS-rDNA
L. (L.) donovani complex	G322 <sup>b,c</sup>			Portugal	Felis catus	LC460182			
_	G338 <sup>b</sup>			Portugal	Felis catus	LC460183		LC459320	LC459345
	G435 <sup>b</sup>			Portugal	Felis catus	LC460184		LC459321	LC459346
	IMT422	MFEL/PT/18/IMT422		Portugal	Felis catus	LC460175	LC459291	LC459313	LC459338
L. archibaldi	GEBRE1	MHOM/ET/72/GEBRE1	MON-82	Ethiopia	Homo sapiens	AB434677	DQ449780		
	LEM3429	MHOM/SD/97/LEM3429	MON-35	Sudan	Homo sapiens		DQ449793		AJ634358
	LEM3463	MHOM/SD/97/LEM3463	MON-258	Sudan	Homo sapiens		DQ449794	FN395030	AJ634359
L. chagasi	ARL	MHOM/BR/07/ARL		Brazil	Homo sapiens			FN395037	
	LEM590	MHOM/BR/74/LEM590		Brazil	Homo sapiens	EF579897			
	M9702	MHOM/BR/85/M9702	MON-1	Brazil	Homo sapiens				AJ000306
	MAIKE	MCAN/BR/06/MAIKE	IOC/Z1	Brazil	Canis familiaris			FN395035	
	PP75	MHOM/BR/74/PP75	MON-1	Brazil	Homo sapiens	AB095959			AJ000304
	WC	MHOM/BR/07/WC	IOC/Z1	Brazil	Homo sapiens			FN395036	
L. donovani	1S	MHOM/SD/68/1S		Sudan	Homo sapiens			FN395027	AJ000293
	2S-25M-C2	MHOM/SD/62/2S-25M-C2		Sudan	Homo sapiens	AB095957			
	BPK275	MHOM/NP/03/BPK275		Nepal	Homo sapiens	LC460189	LC459301	LC459326	LC459351
	DD8	MHOM/IN/80/DD8 <sup>d</sup>	MON-2	India	Homo sapiens	EF579896	DQ449795	KX061894	AJ000292
	DEVI	MHOM/IN/00/DEVI	MON-2	India	Homo sapiens		DQ449778	FN395028	AJ634376
	GILANI	MHOM/SD/82/GILANI	MON-30	Sudan	Homo sapiens		DQ449781	FN395029	AJ634369
	HU3	MHOM/ET/67/HU3	MON-18	Ethiopia	Homo sapiens	KT972276		X52314	
	IMT180	MHOM/PT/92/IMT180	MON-18	Portugal	Homo sapiens	LC460166	LC459282	LC459304	LC459329
	LEM3946	MCAN/SD/00/LEM3946	MON-274	Sudan	Canis familiaris		DQ449786		AJ634356
	LRC-L51	MHOM/IN//LRC-L51	MON-18	India	Homo sapiens			LN907834	
	LRC-L53	MHOM/KE/55/LRC-L53	MON-36	Kenya	Homo sapiens			LN907835	
	SC23	MHOM/IN/54/SC23	MON-38	India	Homo sapiens		DQ449785		AJ634375
	THAK35	MHOM/IN/96/THAK35	MON-2	India	Homo sapiens		DQ449779		AJ634377
L. infantum	2147	MFEL/IT/10/2147		Italy	Felis catus	LC460176	LC459292	LC459314	LC459339
	6827	MFEL/IT/08/6827		Italy	Felis catus	LC460177	LC459293	LC459315	LC459340
	10816	MFEL/IT/02/10816	MON-1	Italy	Felis catus	LC460178	LC459294	LC459316	LC459341
	12022	MFEL/IT/99/12022		Italy	Felis catus	LC460179	LC459295	LC459317	LC459342
	33861	MFEL/IT/05/33861		Italy	Felis catus	LC460180	LC459296	LC459318	LC459343
	3S	MHOM/SD/62/3S	MON-81	Sudan	Homo sapiens		DQ449787		AJ634361
	BUCK	MHOM/MT/85/BUCK	MON-78	Malta	Homo sapiens		DQ449784	FN395031	AJ634350
	CRE69	MCAN/GR/94/CRE69		Greece	Canis familiaris	EF579913			
	GS7	MHOM/CN/93/GS7		China	Homo sapiens	HQ908261			
	IMT163	MHOM/PT/89/IMT163	MON-1	Portugal	Homo sapiens	LC460164	LC459280	LC459302	LC459327
	IMT169	IARI/PT/89/IMT169	MON-1	Portugal	Phlebotomus ariasi	LC460165	LC459281	LC459303	LC459328
	IMT181	MHOM/PT/92/IMT181	MON-24	Portugal	Homo sapiens	LC460167	LC459283	LC459305	LC459330
	IMT189	IPER/PT/93/IMT189	MON-1	Portugal	Phlebotomus perniciosus	LC460168	LC459284	LC459306	LC459331
	IMT202	MHOM/PT/94/IMT202	MON-29	Portugal	Homo sapiens	LC460169	LC459285	LC459307	LC459332
	IMT205	MCAN/PT/94/IMT205	MON-1	Portugal	Canis familiaris	LC460170	LC459286	LC459308	LC459333

## **Table 1.** List of nucleotide sequences included in phylogenetic analyses.

#### CHAPTER 4

#### Genetic characterisation of Leishmania detected in cats

	IMT229 IMT241 IMT276 IMT405 IPT1 ISS800 ITM-AP263 LEM75 LEM189 LEM935 LEM3472 LRC-L720	MCAN/PT/97/IMT229 MHOM/PT/98/IMT241 MCAN/PT/01/IMT276 MFEL/PT/13/IMT405 MHOM/TN/80/IPT1 <sup>4</sup> MHOM/IT/1993/ISS800 MHOM/IT/1993/ISS800 MHOM/FR/78/LEM75 MHOM/FR/78/LEM189 MCAN/ES/86/LEM189 MCAN/ES/86/LEM935 MHOM/SD/97/LEM3472 MCAN/IL/97/LEC-L720	MON-1 MON-1 MON-1 MON-1 MON-188 MON-1 MON-1 MON-11 MON-77 MON-267	Portugal Portugal Portugal Tunisia Italy Morocco France France Spain Sudan Israel	Canis familiaris Homo sapiens Canis familiaris Felis catus Homo sapiens Homo sapiens Homo sapiens Homo sapiens Canis familiaris Homo sapiens Canis familiaris	LC460171 LC460172 LC460173 LC460174 AB095958	LC459287 LC459288 LC459289 LC459290 DQ449791 DQ449770 DQ449783 DQ449797 DQ449792	LC459309 LC459310 LC459311 LC459312 FN395033 LN907838	LC459334 LC459335 LC459336 LC459337 AJ000289 AJ634354 AJ634359 AJ634351 AJ634355 AJ634370
L. (L.) major complex									
L. arabica	JISH220	MPSA/SA/83/JISH220 <sup>d</sup>	MON-99	Saudi Arabia	Psammomys obesus	AB434685			
L. gerbilli	E-11 GERBILLI KD-87555	MRHO/SU/87/E-11 MRHO/CN/60/GERBILLI <sup>d</sup> MRHO/UZ/87/KD-87555	MON-272 MON-22	EX-USSR China Uzbekistan	Rhombomys opimus Rhombomys opimus Rhombomys opimus	KX061914	DQ449800	HF586355 KX061901	AJ300486
L. major	5-ASKH CLONE31 CRE1 FRIEDLIN G240 <sup>b</sup> G322 <sup>b,c</sup> LCB33 LV561 NEAL-P PT-115 VIN	MHOM/SU/73/5-ASKH <sup>4</sup> MHOM/IR/16/CLONE31 MHOM/IQ/86/CRE1 MHOM/IL/80/FRIEDLIN MHOM/SD/03/LCB33 MHOM/IL/67/LV561 MRHO/SU/59/NEAL-P MHOM/EC/88/PT-115 MHOM/TM//VIN	MON-4 MON-26 MON-74 MON-76 MON-4	EX-USSR Iran Iraq Israel Portugal Portugal Sudan Israel EX-USSR Ecuador Turkmenistan	Homo sapiens Homo sapiens Homo sapiens Felis catus Felis catus Homo sapiens Homo sapiens Rhombomys sp. Homo sapiens Homo sapiens	AB095961 KU680830 LC460181 LC460185 LC460186 AB095970	MF109351 XM_001686045 LC459297 LC459298	LN907840 XM_001684512 LC459319 HF586346 LC459322 LC459323	AJ000310 FR796423 LC459344 LC459347 LC459348 AJ272383
L. turanica	CLONE3720 KXG-2 KXG-11 MNR-3 MNR-13 QITAI-15	MRHO/SU/80/CLONE3720 MRHO/CN/88/KXG-2 MRHO/CN/87/KXG-11 MRHO/MN/84/MNR-3 MRHO/MN/84/MNR-13 MRHO/CN/92/QITAI-15	LON-59	EX-USSR China China Mongolia Mongolia China	Rhombomys sp. Rhombomys sp. Rhombomys sp. Rhombomys sp. Rhombomys sp. Rhombomys sp.	AB434675 HQ908256	JX970982 JX021341	JX021443 JX021442	AJ000307 AJ000309
L. (L.) mexicana complex									
L. amazonensis	LAV003 M1841 M1845 M2269 WR369	MHOM/GF/02/LAV003 MPRO/BR/72/M1841 MPRO/BR/72/M1845 MHOM/BR/73/M2269 <sup>d</sup> MHOM/PA/80/WR369	MON-41 MON-132	French Guiana Brazil Brazil Brazil Panama	Homo sapiens Proechimys sp. Proechimys sp. Homo sapiens Homo sapiens	EF579909 HM439238 AB095964	AY099298	LN907831 EU599090	AJ000316 AJ000315
L. aristidesi	GML	MORY/PA/69/GML	MON-133	Panama	Oryzomys sp.	AB434678			

#### CHAPTER 4

Genetic characterisation of Leishmania detected in cats

L. garnhami	JAP78	MHOM/VE/76/JAP78d	MON-41	Venezuela	Homo sapiens	AB095965		EU599092	
L. mexicana	BEL21 CRE47 EC103-CL8 GO22 SOLIS U1103	MHOM/BZ/82/BEL21 <sup>d</sup> MHOM/MX/93/CRE47 MHOM/EC/87/EC103-CL8 MHOM/GT/86/GO22 MHOM/MX/85/SOLIS MHOM/GT/2001/U1103	MON-156 MON-110 MON-152	Belize Mexico Ecuador Guatemala Mexico Guatemala	Homo sapiens Homo sapiens Homo sapiens Homo sapiens Homo sapiens Homo sapiens	EF579906 EF579915	FR799586	LN907841 LN907842	AJ000312 AJ000313
L. pifanoi	LL1	MHOM/VE/57/LL1 <sup>d</sup>	MON-40	Venezuela	Homo sapiens	AB434679			
L. (L.) tropica complex									
L. aethiopica	1470 L100 NLB107-08	MHOM/ET/94/1470 MHOM/ET/72/L100 <sup>d</sup> MHOM/KE//NLB107-08	MON-14	Ethiopia Ethiopia Kenya	Homo sapiens Homo sapiens Homo sapiens	AB095962		FN395021 FN395019	AJ000311
L. killicki	LEM163	MHOM/TN/86/LEM163	MON-8	Tunisia	Homo sapiens	AB434676			
L. tropica	DD7 K27 LRC-L747 NLB297 ROSSI-II SINGER VEDHA	MHOM/IN/79/DD7 MHOM/SU/74/K27 <sup>d</sup> ISER/IL/02/LRC-L747 MHOM/KE/84/NLB297 IROS/NA/76/ROSSI-II MHOM/IL/80/SINGER MHOM/IR/99/VEDHA	MON-60 MON-54 MON-53	India EX-USSR Israel Kenya Namibia Israel Turkey	Homo sapiens Homo sapiens Phlebotomus sergenti Homo sapiens Phlebotomus rossi Homo sapiens Homo sapiens	HQ908270 LC460188 KT972245 LC460187	DQ449801 LC459300 LC459299	FN395025 KX061899 LC459325 LN907846 LC459324	LC459350 AJ000301 AJ000302 LC459349
L. (V.) braziliensis complex									
L. braziliensis	M2904	MHOM/BR/75/M2904 <sup>d</sup>	MON-165	Brazil	Homo sapiens	AB095966			
L. peruviana	LC39	MHOM/PE/84/LC39 <sup>d</sup>	MON-128	Peru	Homo sapiens	AB433282			
L. (V.) guyanensis complex									
L. guyanensis	LEM85 M4147	MHOM/GF/79/LEM85 <sup>d</sup> MHOM/BR/75/M4147	MON-45	French Guiana Brazil	Homo sapiens Homo sapiens		AY099300	HF586362	AJ000299
L. panamensis	LS94 NEL3 PSC-1	MHOM/PA/71/LS94 <sup>d</sup> MHOM/CR/87/NEL3 MHOM/PA/94/PSC-1	MON-47	Panama Costa Rica Panama	Homo sapiens Homo sapiens Homo sapiens		CP009389	EU599094	AJ000298

<sup>a</sup> Species as defined by the depositors; <sup>b</sup> Strain not isolated; <sup>c</sup> Putative hybrid; <sup>d</sup> WHO reference strain.

Abbreviations: *cytB*, cytochrome *b*; g6pdh, glucose-6-phosphate dehydrogenase; *hsp70*, heat-shock protein 70; *ITS*-rDNA, internal transcribed spacers-5.8 ribosomal DNA; *SSU*-rRNA, small subunit ribosomal DNA; bp, base pars; *L.*, *Leishmania*; *V.*, *Viannia*.

### 3.3. DNA extraction, amplification and sequencing

Genomic DNA was extracted from buffy coat samples using the High Pure Template Preparation Kit (Roche Diagnostics GmbH, Germany) according to the manufacturer's instructions. The presence of *Leishmania* DNA in cat samples was firstly screened using a nested-PCR protocol with primers targeting the small ribosomal DNA (*SSU*-rDNA) (Table 2). For further molecular characterisation of both *SSU*-rDNA positive samples and laboratory-isolated feline *Leishmania* strains, multiple PCR-based assays using specific primers targeting sections of *cytB*, *g6pdh*, *hsp70*, and *ITS*-rDNA, were performed (Table 2). In all amplification reactions, positive (*L. infantum* MON-1; MHOM/PT/88/IMT318) and negative (without DNA) controls were included. PCR products were visualised under UV illumination after electrophoresis on 1.5 % agarose gels stained with GreenSafe Premium (Nzytech, Portugal), and their migration compared to that of a 100 bp DNA ladder (Nzytech, Portugal). The obtained amplicons were purified and sequenced by Sanger's method (STABVida, Portugal), using as sequencing primers those used for DNA amplification. Genetic characterisation of Leishmania detected in cats

Target gene	Primer sequence (5'-3')	Amplicon size	Reaction setup	Thermocycling conditions	Reference
cytB <sup>a</sup>	1 <sup>st</sup> PCR Fw: AGCGGAGAGRARAGAAAAGG Rev: CTACAATAAACAAATCATAATATRCAATT 2 <sup>nd</sup> PCR Fw: GGTGTAGGTTTTAGTYTAGG Rev: GYTCRCAATAAAATGCAAATC	919 bp 568 bp	25 μl reaction: 5 μl of DNA; 0.8 μM of each primer; 12.5 μl of NZYTaq 2 x Green Master Mix 25 μl reaction: 5 μl of 1 <sup>st</sup> PCR product <sup>b</sup> ; 0.8 μM of each primer; 12.5 μl of NZYTaq 2 x Green Master Mix	95 °C - 3 min; 45 cycles [94 °C - 1 min; 48 °C - 1 min; 72 °C - 1 min]; 72 °C - 5 min 95 °C - 3 min; 45 cycles [94 °C - 1 min; 48 °C - 1 min; 72 °C - 1 min]; 72 °C - 5 min	(Kato, Cáceres & Hashiguchi, 2016; Herrera <i>et</i> <i>al.</i> , 2017)
g6pdh	Fw: ATGTCGGAAGAGCAGTCT Rev: TCACAGCTTATTCGAGGGAA	1689 bp	25 μl reaction: 5 μl of DNA; 0.4 μM of each primer; 12.5 μl of NZYTaq 2 x Green Master Mix	96 °C - 5 min; 45 cycles [96 °C - 1 min; 50 °C - 1 min; 72 °C - 90 s]; 72 °C - 10 min	(Zemanová <i>et al.</i> , 2007)
hsp70	1 <sup>st</sup> PCR Fw: GGACGCCGGCACGATTKCT Rev: CCTGGTTGTTGTTCAGCCACTC 2 <sup>nd</sup> PCR Fw: GACAACCGCCTCGTCACGTTC Rev: GTCGAACGTCACCTCGATCTGC	1286 bp 741 bp	25 μl reaction: 5 μl of DNA; 0.8 μM of each primer; 12.5 μl of NZYTaq 2 x Green Master Mix 25 μl reaction: 5 μl of 1 <sup>st</sup> PCR product <sup>b</sup> ; 0.4 μM of each primer; 12.5 μl of NZYTaq 2 x Green Master Mix	95 °C - 5 min; 45 cycles [94 °C - 40 seg; 61 °C - 1 min; 72 °C - 2 min]; 72 °C - 10 min 95 °C - 5 min; 45 cycles [94 °C - 40 s; 65 °C - 1 min; 72 °C - 1 min]; 72 °C - 10 min	(Van der Auwera <i>et</i> <i>al.</i> , 2013)
<i>ITS</i> -rDNA	1 <sup>st</sup> PCR Fw: GCTGTAGGTGAACCTGCAGCAGCTGGATCATT Rev: GCGGGTAGTCCTGCCAAACACTCAGGTCTG	Variable	25 μl reaction: 5 μl of DNA; 0.2 μM of each primer; 12.5 μl of NZYTaq 2 x Green Master Mix	94 °C - 3 min; 45 cycles [94 °C - 30 s; 58 °C - 30 s; 72 °C - 90 s]; 72 °C - 10 min	(Parvizi <i>et al.</i> , 2005)
	2 <sup>nd</sup> PCR Fw: GCAGCTGGATCATTTTCC Rev: AACACTCAGGTCTGTAAAC	Variable	25 $\mu$ l reaction: 5 $\mu$ l of 1 <sup>st</sup> PCR product <sup>b</sup> ; 0.2 $\mu$ M of each primer; 12.5 $\mu$ l of NZYTaq 2 x Green Master Mix	94 °C - 3 min; 45 cycles [94 °C - 30 s; 58 °C - 30 s; 72 °C - 90 s]; 72 °C - 10 min	
<i>SSU</i> -rDNA	1 <sup>st</sup> PCR Fw: GGTTCCTTTCCTGATTTACG Rev: GGCCGGTAAAGGCCGAATAG	603 bp	30 μl reaction: 10 μl of DNA; 0.5 μM of each primer; 12.5 μl of NZYTaq 2 x Green Master Mix	94 °C - 5 min; 35 cycles [94 °C - 30 s; 60 °C - 30 s; 72 °C - 30 seg]; 72 °C - 10 min	(Cruz <i>et al.</i> , 2002)
	2 <sup>nd</sup> PCR Fw: TCCATCGCAACCTCGGTT Rev: AAAGCGGGCGCGGGTGCTG	358 bp	25 μl reaction: 5 μl of 1 <sup>st</sup> PCR product <sup>c</sup> ; 0.6 μM of each primer; 12.5 μl of NZYTaq 2 x Green Master Mix	94 °C - 5 min; 32 cycles [94 °C - 30 s; 65 °C - 30 min; 72 °C - 30 seg]; 72 °C - 10 min	

Table 2. PCR protocols performed for detection and characterisation of *Leishmania* DNA.

<sup>a</sup> PCR protocol designed in the course of this study; <sup>b</sup> PCR product was previously diluted 1:50 in nuclease-free water; <sup>c</sup> PCR product was previously diluted 1:200 in nuclease-free water.

Abbreviations: *cytB*, cytochrome b; *g6pdh*, glucose-6-phosphate dehydrogenase; *hsp70*, heat-shock protein 70; *ITS*-rDNA, internal transcribed spacers-5.8 ribosomal DNA; *SSU*-rRNA, small subunit ribosomal DNA; bp, base pars.

#### 3.4. Sequence analysis and phylogenetics

Nucleotide (nt) sequence similarity searches were performed with the BLASTn tool (http://blast.ncbi.nlm.nih.gov/Blast.cgi). Multiple sequence alignments of nt datasets were carried out using the iterative G-INS-i refinement method as implemented in MAFFT v7 (Katoh and Standley, 2013). The resulting alignments were treated via Gblocks (Castresana, 2000) with the most stringent options selected (except for ITSrDNA alignment where more permissive edition conditions were used), followed by their manual correction taking into account the encoding reading frame (except for ITS-rDNA). The alignments of coding genes sequences (*i.e.*, cytB, g6pdh and hsp70) were also concatenated using FaBox (Villesen, 2007). The evolutionary information contained in each aligned dataset (phylogenetic signal) was assessed by likelihood-mapping (Strimmer and von Haeseler, 1997) using TREE-PUZZLE v5.3 (Schmidt et al., 2002). Phylogenetic trees were inferred by Maximum Likelihood (ML) and Bayesian methods under fitted evolutionary models, selected based on the corrected Akaike information criterion, as implemented in jModelTest v2 (Darriba et al., 2012). Maximum likelihood phylogenetic trees were constructed using MEGA v6 (Tamura et al., 2013), and the stability of the obtained trees topologies assessed by the bootstrap test with 1000 replicates. For Bayesian phylogenetic inference, the BEAST v1.10.4 (Suchard et al., 2018) software was used to estimate the posterior probability distribution through Markov chain Monte Carlo (MCMC) sampling. Two independent MCMC were run until  $1 \ge 10^8$  generations were sampled, and the first 10 % sampled trees discarded as burn-in before Maximum Clade Credibility trees were constructed. For each case, convergence was assessed with Tracer v1.7.1 (available at http://beast/bio/ed.ac.uk/Tracer), ensuring that all effective sample size (ESS) values were above 200, after the burn-in removal step. Default priors were considered, except for the molecular clock models. The clock hypothesis of each dataset was analysed through the molecular clock likelihood-ratio test, as implemented in MEGA v6 (Tamura et al., 2013). The generated trees were edited for display using FigTree v1.4.3 (available at http://tree.bio.ed.ac.uk/software/figtree/). Further, alternative potential evolutionary paths were also investigated by the analyses of phylogenetic networks inferred from NeighborNet methods. Split-networks were produced from Kimura-2 parameter distance matrices using SplitsTree v4.14.8 (Kloepper and Huson, 2008). Intraspecific phylogenies of L. donovani complex concatenated data was additionally

explored through the construction of median-joining networks obtained using Network 5.0.1.1 (available at http://www.fluxus-engineering.com/sharenet\_rn.htm). Finally, principal coordinate analyses were carried out using the PCOORD software (available at http://www.hiv.lanl.gov/content/sequence/PCOORD/PCOORD.html). Small differences between the analysed sequences were emphasised with the use of unedited alignments. This tool yields 2D plots in which the main patterns of evolutionary affinities are visualised on two orthogonal axes.

The nt sequences obtained during this study were deposited in the DDBJ/ENA/GenBank under the accession numbers LC459280-LC459351 and LC460164-LC460189. The additional sequences of reference strains used in phylogenetic analyses were downloaded from public sequence databases, and their respective accession numbers are listed in Table 1.

## 4. Results

A PCR product of the expected size was amplified from buffy coat samples of 25 (5.4 %; n = 465) cats using genus-specific primers targeting *Leishmania SSU*-rDNA. However, successful amplification by PCR of the sequences of any of the other genetic markers under analysis (cytB, g6pdh, hsp70 and ITS-rDNA) could merely confirm the presence of the parasite's DNA in five of them (20.0 %; n = 25). These included n = 5*cytB*, n = 4 hsp70, n = 4 ITS-rDNA, while only a g6pdh segment-specific amplicon was obtained from one of the analysed buffy coats. Sequences derived from three cats from LMA were identified as belonging to *L. donovani* complex, based on *g6pdh* and/or *cytB*, hsp70 and ITS-rDNA sequence analysis using MegaBlast. Additionally, one single sequence amplified from another cat from LMA was identified as L. major based on cytB and ITS-rDNA BLASTn sequence searches. Finally, the cytB and hsp70 sequences obtained from a cat from the Algarve showed 100 % identity (covering 100 % of both query sequences) with homologous sequences of L. donovani/infantum and L. major, respectively. For each of 21 reference strains used in this study, cytB, g6pdh, hsp70 and ITS-rDNA target regions were successfully amplified and sequenced. The respective accession numbers are listed in Table 1.

To further extend the characterisation of these sequences, phylogenetic analyses were performed using ML, Bayesian and NeighborNet methods. An initial cladistic analysis of each gene fragment showed that all the Leishmania sequences obtained from cats (indicated with "\*") segregating within the subgenus Leishmania (Supplementary Figures 1, 2, 3 and 4). The majority of these sequences segregated together with those of Leishmania donovani complex reference-strains in a monophyletic cluster with high statistical support, regardless of the target gene or phylogenetic inference method used. Within the Leishmania donovani complex, the existence of intra-groups was suggested in all trees, but none of them evidenced monophyly for the L. archibaldi/donovani and L. chagasi/infantum species. In contrast, both cytB and ITS-rDNA sequences amplified from a cat from the LMA segregated in a robust monophyletic cluster, exclusively composed by sequences of reference strains of L. major (Supplementary Figures 1 and 4). Nonetheless, the paraphyletic structure of the L. major species complex was suggested by the analysis of *cytB* and *ITS*-rDNA datasets (Supplementary Figures 1 and 4). Contradictory topological tree-segregation results were observed for the sequences obtained from a cat from the Algarve. The trees based on cytB and hsp70 data supported their segregation in two different phylogenetic lineages, where the obtained sequences clustered together within the L. donovani complex and the L. major radiation, respectively (Supplementary Figures 1 and 3). To better understand the phylogenetic relationships shared by L. donovani complex sequences derived from cats, additional analyses were inferred from a concatenated alignment (2061 bp-long) of partial sequences of three different protein-coding genes (*i.e.*, cytB, g6pdh and hsp70). The concatenated tree based on ML and Bayesian methods highly supported the monophyly of L. donovani complex (Figure 1A).

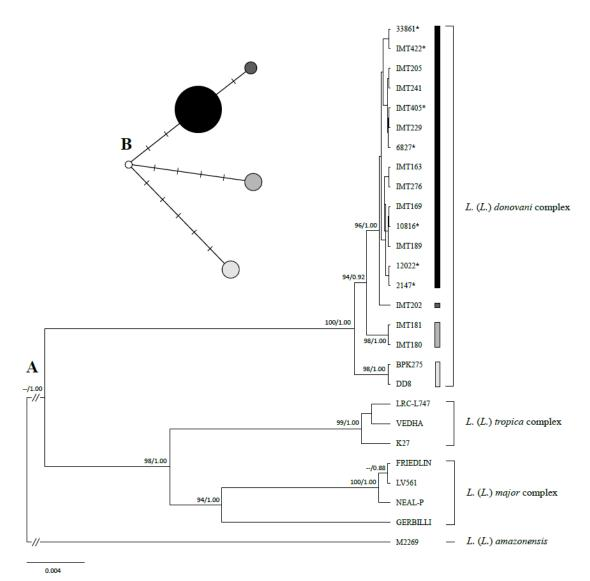

**Figure 1.** Phylogenetic analysis based on unambiguous *cytB*, *g6pdh* and *hsp70* concatenated sequences alignment (2061 nt). (A) Phylogenetic unrooted tree generated using the GTR+G+I model of evolution, assuming a strict molecular clock. At specific branch nodes, bootstrap values (from 1000 random replicates of the original datasets)  $\geq 75$  % and/or posterior probabilities  $\geq$  0.80 are shown. Bootstrap/posterior probability values below these limits are indicated by "–". The size bar indicates the number of nucleotide substitutions per site. The tree was rooted with *Leishmania amazonensis* sequences (outgroup). The sequences of strains detected/isolated from cats are identified with "\*". (B) Median-joining network of *L. donovani* complex. The area of circles is proportionally related to the frequency of the gene type. Each gene type is indicated with different levels of grey shading. The gene polymorphisms are indicated in the branches by dashes. The median vector is indicated by a white circle and represents a hypothetical ancestor.

Within this, three distinct groups were formed, two of them exclusively composed by sequences of reference strains of *L. donovani* and *L. infantum*, respectively. The last one included all sequences amplified from cat samples. Further, phylogenetic networks were obtained from the same gene-segments/concatenated datasets. The *Leishmania* relationships consistently displayed by cladistics analyses were also recovered from the networks (data showed only for the concatenated dataset; Figure 2).

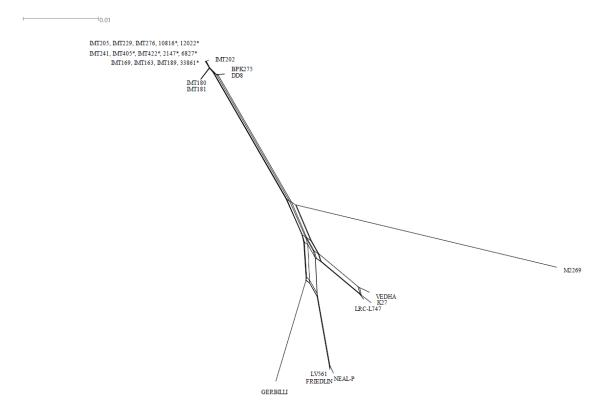

**Figure 2.** Split-network based on unambiguous *cytB*, *g6pdh* and *hsp70* concatenated sequences alignment (2061 nt). Distances were calculated using the K2P model of evolution. The sequences of strains detected/isolated from cats are identified with "\*".

Moreover, based on the concatenated median-joining network of *L. donovani* complex sequences, four distinct gene types were recognized, all of them connected by a median vector (Figure 1B). The most frequent gene type had the majority of sequences of *L. infantum* reference strains used in this study and all sequences obtained from cats. This gene type occupied an intermediate position between IMT202 and IMT180/IMT181 gene types and was separated by seven mutational steps from the BPK275/DD8 gene type.

Despite this analysis, it should be stated that all datasets used were somewhat limited in the number of sequences they contain, especially in what regards the number of operational taxonomic units included in the L. donovani complex (for which a sequence for the chosen genetic markers could be obtained or found in the public nucleotide sequence databases). Moreover, analysis of the phylogenetic signal for each of these datasets was also shown to be sub-optimal. Indeed, likelihood mapping showed that the percentage of totally resolved sequence quartets (of the total number of possible quartets in 1000 replicates of the sequence data used) concerning the analysis of the cytB, g6pdh, hsp70, ITS-rDNA, and cytB-g6pdh-hsp70 concatenated datasets corresponded to 78.9 %, 64.8 %, 64.6 %, 58.4 %, and 56.7 %, respectively. While these values did not usually limit the segregation of the sequences used into the expected main genetic lineages, they may explain the paraphyletic structure of the L. major complex cluster in the cytB and ITS-rDNA trees and the inability to resolve the L. donovani complex into clear subclusters. In fact, the low resolution of this species complex is also evident when, in addition to phylogenetic inference, the sequence data were analysed by multivariate statistics using principal coordinate analysis (Supplementary Figure 5), which allows the identification of meaningful patterns in sequence data without a priori knowledge about them, summarizing sequence variation in a limited number of axis (or dimensions).

Once again, PCOORD revealed limited resolving power to separate the analysed sequences into distinct subsets. Moreover, regardless of the dataset used, all the sequences amplified from cats clustered with all the other. Therefore, and as far as the analysed genetic markers could reveal, feline strains do not evidence any particular genetic feature setting them apart from those of vector, human, or canine origin.

## 5. Discussion

The MLEE has been considered the baseline of *Leishmania* species identification, however, due to a few technical limitations, only a small number of strains isolated from cats were typed by this method (Maia et al., 2015; Pennisi et al., 2015). Indeed, the classification of *Leishmania* parasites at the species level in both clinical cases of feline infection and epidemiological studies, has been commonly based on the detection of species-specific antibodies and/or DNA using species-specific primers (Can et al., 2016; Leal et al., 2018; Pennisi et al., 2015). In this study, regions of four different genetic

markets (*cytB*, *g6pdh*, *hsp70* and *ITS*-rDNA) were analyzed to investigate the phylogenetic relationships and the genetic diversity of *Leishmania* strains detected/isolated from cats.

The SSU-rDNA PCR assay performed to screen cat blood samples for the presence of Leishmania DNA showed to be more sensitive than the remaining PCR assays used for characterisation of these parasites. In fact, PCR assays targeting conserved regions of SSU-rDNA and kinetoplast minicircle DNA have been demonstrated to be among the most sensitive methods for detection of Leishmania DNA, mainly as a result of their high gene copy number per parasite cell (Akhoundi et al., 2017; Albuquerque et al., 2017; Lachaud et al., 2002). However, these targets display only a few phylogenetically informative sites, allowing the identification of leishmanial parasites only at the genus and/or subgenus level (Schönian et al., 2011). On the other hand, cytB, g6pdh, hsp70 and/or ITS-rDNA genes have been suggested to be used for better discrimination of Leishmania species worldwide (Asato et al., 2009; Dávila and Momen, 2000; Fraga et al., 2010; Zemanová et al., 2007). The hsp70 and ITS-rDNA have been identified as the markers with the highest discriminative power at both interspecies and intraspecies levels, and the cytB as one of the most specific and sensitive for detection/identification of Leishmania spp. (Akhoundi et al., 2017; Kuhls and Mauricio, 2019). Although less commonly analysed than the markers referred above, *g6pdh* has, nonethless, already been used in MLST schemes (Herrera et al., 2017; Zemanová et al., 2007; Zhang et al., 2013), including those devised for inferring the phylogenetic structure of the Leishmania donovani complex (Zemanová et al., 2007).

Herein, the PCR-assays employed for partial amplification of these genes showed to be 100 % sensitive with template DNA obtained directly from several cultured strains of *L. donovani* complex, *L. major* and *L. tropica*. On the other hand, the sensitivity of these PCR-protocols was considerably lower using cat buffy coat samples considered positive to *Leishmania* based on the amplification of *SSU*-rDNA by PCR. In this study, the results obtained for *cytB* are most probably due to a combination of a high copy number template with a two-step PCR protocol, while a lower copy number template and a less sensitive amplification protocol (one-step PCR) explain those obtained for *g6pdh*. These observations reinforce the importance of combining, whenever possible, two-step PCR assays with primers targeting multicopy genes especially in samples, such as blood,

where the parasite load tends to be low (Sundar and Singh, 2018). The detection of *Leishmania* DNA was tentatively optimised using buffy coat samples since, as far as dogs are concerned, the detection of *Leishmania* nucleic acids has been shown to be more efficient from the latter than from whole blood (Maia et al., 2010).

In general, phylogenetic relationships reconstructed from both singular gene and concatenated nucleotide sequences alignments are topologically congruent, and in agreement with the main taxonomic groups comprised in the classical classification of Leishmania parasites (Akhoundi et al., 2016). As previously demonstrated, the genetic targets used in this study showed to be polymorphic enough to allow clear discrimination between Leishmania parasites at the complex level (Asato et al., 2009; Dávila and Momen, 2000; Fraga et al., 2010; Zemanová et al., 2007). The exception was the L. major complex, where a statistically supported monophyletic origin was consistently demonstrated only for L. major sensu stricto, regardless of the genetic markers analysed, as also observed in other studies (Bravo-Barriga et al., 2016; Dávila and Momen, 2000; Van der Auwera et al., 2013). On the contrary, phylogenetic trees based on cytB, hsp70, and ITS-rDNA sequences place L. gerbilli, L. turanica and L. arabica (the other members of the L. major complex) in either a paraphyletic position to L. major (cytB and ITS-rDNA trees; Supplementary Figures 1 and 4), or clustering with it in a monophyletic assemblage which is not, however, supported by either bootstrap or posterior probability (hsp70 tree; Supplementary Figure 3).

Phylogenetic analyses of the concatenated sequences showed that the majority of parasites found in cats belonged to the *L. donovani* complex. In addition, and as far as the sequence data indicated, none of the analysed sequences evidenced any distinctive feature associated with feline *Leishmania* parasites, segregating among those isolated from dogs, humans and phlebotomine sand flies in all kinds of analyses (Figure 1B). This absence of segregation of *Leishmania* genetic markers into feline-specific types was also indirectly demonstrated by principal coordinate analysis (Figure 3).

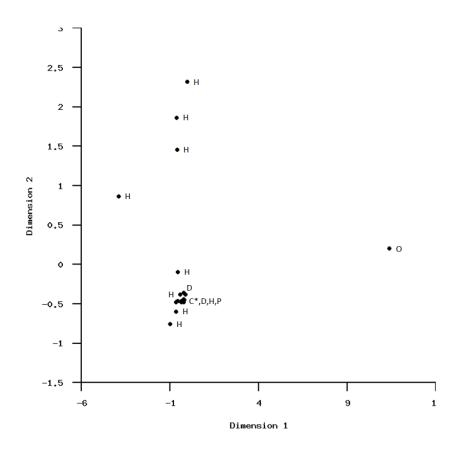

**Figure 3.** Principal coordinate analysis 2D plot of the unedited *cytB*, *g6pdh* and *hsp70* concatenated sequences alignment. The first two axes cover 90.4 % of variation. C\*, D, H and P letters corresponding to sequences of *Leishmania donovani* complex strains detected in cats, dogs, humans and phlebotomine sand flies, respectively. Sequences of *L. amazonensis* (strain M2269) were used as outgroup and are indicated by "O".

In the last few years, cats have been regarded as possible additional reservoirs of *L. infantum* (Akhtardanesh et al., 2018; Maia and Campino, 2011). The feline infection with *L. infantum* has been confirmed using molecular tools in several countries of Eurasia (Akhtardanesh et al., 2017; Can et al., 2016; Pennisi et al., 2015).

Although the feline strains of *Leishmania* were not formally identified as *L*. *infantum*, this study contributes with new insights in the epidemiology of zoonotic visceral leishmaniosis reinforcing the possible role played by cats.

Over the years four different species (*i.e.*, *L. archibaldi*, *L. chagasi*, *L. donovani* and *L. infantum*) have been described as belonging to the *L. donovani* complex, but several molecular studies have supported their synonymy (Maurício, 2018). Additionally, the occurrence of genetic recombination within this complex has been shown (Mauricio

et al., 2006). The recognition of L. donovani (syn. L. archibaldi) and L. infantum (syn. L. chagasi) as the only two valid species is now accepted by most researchers, but once again, according to the phylogenetic species concept (Tibayrenc, 2006), their monophyly has not been shown to be consistent (Maurício, 2018). In the present study, the formation of L. donovani and L. infantum specific-clusters seemed to be influenced by the number of representative sequences included in the phylogenetic analyses. The concatenated tree suggested the monophyly of the L. donovani and L. infantum clusters, but when the sequences obtained from the IMT180 and IMT181 strains [identified by MLEE as L. donovani MON-18 (Campino et al., 1994) and L. infantum MON-24 (Cortes et al., 2014), respectively] were included in the analyses, an additional monophyletic cluster, exclusively composed by them, and supported by both high bootstrap and posterior probability values, was formed (Figure 1B). Moreover, the correspondent median-joining network indicated that these strains had the same genetic type (Figure 1A). Due to the absence of consistent phylogenetic or diagnostic markers for any of the recognised L. donovani complex species, some researchers have been suggesting a need to rethink the genetic characterisation of *Leishmania* based on whole-genome sequencing data (Van der Auwera et al., 2011). Nonetheless, the recognition of the L. donovani complex as a single species (L. donovani) as recently proposed by Maurício (2018), is in agreement with the results reported in the present study.

Unexpectedly, the phylogenetic analyses also suggested the presence of both *L.major/L. donovani* complex in an adult cat from the Algarve and *L. major* in a young cat from the LMA. These results highlighted the employment of *cytB* in MLST schemes for the identification of *Leishmania* parasites, not only due to their specificity and sensitivity but also to its uniparental inheritance feature (Herrera et al., 2017). As hybrids present full genomic complements from both parents, except for the kinetoplast maxicircle DNA (Akopyants et al., 2009), the partial amplification of both *L. donovani* complex *cytB* and *L. major hsp70* from a cat, using non-restrictive primers, highly supports its infection by *L.major/L. donovani* s.l. hybrid parasites. Nonetheless, in formal terms, the hypothesis of a *L.major/L. donovani* s.l. mix infection cannot be formally ruled out, especially since they have previously been described in humans (Babiker et al., 2018). On the other hand, the concordant sequence identity results obtained from both *cytB* and nuclear *ITS*-rDNA targets suggests that the other cat

harboured DNA of *L. major* parasites. Nevertheless, the infection by hybrids should also not be formally excluded because their genetic inheritance can occur with loss of heterozygosity at some loci (Romano et al., 2014).

Zoonotic CL caused by *L. major* is dispersed in several countries from West to Northern Africa, the Middle East and Central Asia (WHO, 2010). Although rodents are the proven reservoirs of *L. major*, the parasite DNA has recently been identified in the blood of cats in Turkey (Paşa et al., 2015). The detection of DNA of *L. major* and/or *L. major/L. donovani* s.l. hybrids in cat's buffy coat samples collected out of sand fly seasonal activity (Alten et al., 2016; Branco et al., 2013; Maia et al., 2013) suggests a real infection. Also, taking into account the previous isolation of *L. major/L. infantum* hybrids from autochthonous human cases (Ravel et al., 2006), as well as the detection of *L. major* DNA in the phlebotomine sand fly *Sergentomyia minuta* (Campino et al., 2013), the present results reinforce the possible circulation of these parasites in Portugal. Ecoepidemiological and phylogenetic studies are needed to clarify the possible maintenance and transmission of both *L. major* and *Leishmania* hybrids parasites, focusing on their isolation and typing, ideally relying on whole-genome sequences from *Leishmania* strains isolated from both sand flies and vertebrate hosts.

Nevertheless, and from a public health point of view, official notification of all cutaneous and visceral human clinical cases, together with *Leishmania* species identification, should be encouraged by the European health services.

## Ethics statement

The procedures were approved by the Ethical Committee of IHMT and for the Portuguese veterinary authorities as complying with Portuguese legislation for the protection of animals (Decree-Law no. 113/2013). Consent was obtained from the legal detainer, *i.e.*, the owner of the cat or the person in charge of the rescue associations for stray cats.

# 7. References

- Akhoundi, M., Downing, T., Votýpka, J., Kuhls, K., Lukeš, J., Cannet, A., Ravel, C., Marty, P., Delaunay, P., Kasbari, M., Granouillac, B., Gradoni, L., Sereno, D., 2017. *Leishmania* infections: Molecular targets and diagnosis. Mol. Aspects Med. 57, 1–29.
- Akhoundi, M., Kuhls, K., Cannet, A., Votýpka, J., Marty, P., Delaunay, P., Sereno, D., 2016. A historical overview of the classification, evolution, and dispersion of -*Leishmania* parasites and sandflies. PLoS Negl. Trop. Dis. 10, e0004349.
- Akhtardanesh, B., Kheirandish, R., Sharifi, I., Mohammadi, A., Mostafavi, A., Mahmoodi, T., Ebrahimi, M., 2018. Low susceptibility of domestic cats to experimental *Leishmania infantum* infection. J. Vector Borne Dis. 55, 230–234.
- Akhtardanesh, B., Sharifi, I., Mohammadi, A., Mostafavi, M., Hakimmipour, M., Pourafshar, N.G., 2017. Feline visceral leishmaniasis in Kerman, southeast of Iran: serological and molecular study. J. Vector Borne Dis. 54, 96–102.
- Akopyants, N.S., Kimblin, N., Secundino, N., Patrick, R., Peters, N., Lawyer, P., Dobson, D.E., Beverley, S.M., Sacks, D.L., 2009. Demonstration of genetic exchange during cyclical development of *Leishmania* in the sand fly vector. Science 324, 265–8.
- Albuquerque, A., Campino, L., Cardoso, L., Cortes, S., 2017. Evaluation of four molecular methods to detect *Leishmania* infection in dogs. Parasit. Vectors 10, 57.
- Asato, Y., Oshiro, M., Myint, C.K., Yamamoto, Y., Kato, H., Marco, J.D., Mimori, T., Gomez, E.A.L., Hashiguchi, Y., Uezato, H., 2009. Phylogenic analysis of the genus *Leishmania* by cytochrome b gene sequencing. Exp. Parasitol. 121, 352–361.
- Babiker, A.M., Ravagnan, S., Fusaro, A., Hassan, M.M., Bakheit, S.M., Mukhtar, M.M., Cattoli, G., Capelli, G., 2014. Concomitant infection with *Leishmania donovani* and *L. major* in single ulcers of cutaneous leishmaniasis patients from Sudan. J. Trop. Med. 2014, 170859.
- Badirzadeh, A., Mohebali, M., Sabzevari, S., Ghafoori, M., Arzamani, K., Seyyedin, M., Hashemi, S.A., 2018. Case Report: First coinfection report of mixed *Leishmania infantum/Leishmania major* and human immunodeficiency virus-acquired immune deficiency syndrome: report of a case of disseminated cutaneous leishmaniasis in Iran. Am. J. Trop. Med. Hyg. 98, 122–125.
- Bravo-Barriga, D., Parreira, R., Maia, C., Afonso, M.O., Blanco-Ciudad, J., Serrano, F.J., Pérez-Martín, J.E., Gómez-Gordo, L., Campino, L., Reina, D., Frontera, E., 2016. Detection of *Leishmania* DNA and blood meal sources in phlebotomine sand flies (Diptera: Psychodidae) in western of Spain: Update on distribution and risk factors associated. Acta Trop. 164, 414–424.
- Campino, L., Cortes, S., Dionísio, L., Neto, L., Afonso, M.O., Maia, C., 2013. The first detection of *Leishmania major* in naturally infected *Sergentomyia minuta* in Portugal. Mem. Inst. Oswaldo Cruz 108, 516–8.

- Campino, L., Santos-Gomes, G., Pratlong, F., Dedet, J.P., Abranches, P., 1994. The isolation of *Leishmania donovani* MON-18, from an AIDS patient in Portugal: possible needle transmission. Parasite 1, 391–392.
- Can, H., Döşkaya, M., Özdemir, H.G., Şahar, E.A., Karakavuk, M., Pektaş, B., Karakuş, M., Töz, S., Caner, A., Döşkaya, A.D., İz, S.G., Özbel, Y., Gürüz, Y., 2016. Seroprevalence of *Leishmania* infection and molecular detection of *Leishmania tropica* and *Leishmania infantum* in stray cats of İzmir, Turkey. Exp. Parasitol. 167, 109–114.
- Castresana, J., 2000. Selection of conserved blocks from multiple alignments for their use in phylogenetic analysis. Mol. Biol. Evol. 17, 540–52.
- Ceccarelli, M., Diotallevi, A., Andreoni, F., Vitale, F., Galluzzi, L., Magnani, M., 2018. Exploiting genetic polymorphisms in metabolic enzymes for rapid screening of *Leishmania infantum* genotypes. Parasit. Vectors 11, 572.
- Cortes, S., Maurício, I.L., Kuhls, K., Nunes, M., Lopes, C., Marcos, M., Cardoso, L., Schönian, G., Campino, L., 2014. Genetic diversity evaluation on Portuguese *Leishmania infantum* strains by multilocus microsatellite typing. Infect. Genet. Evol. 26, 20–31.
- Cruz, I., Cañavate, C., Rubio, J.M., Morales, M.A., Chicharro, C., Laguna, F., Jiménez-Mejías, M., Sirera, G., Videla, S., Alvar, J., Spanish HIV-*Leishmania* Study Group, 2002. A nested polymerase chain reaction (Ln-PCR) for diagnosing and monitoring *Leishmania infantum* infection in patients co-infected with human immunodeficiency virus. Trans. R. Soc. Trop. Med. Hyg. 96 Suppl 1, S185-9.
- Darriba, D., Taboada, G.L., Doallo, R., Posada, D., 2012. jModelTest 2: more models, new heuristics and parallel computing. Nat. Methods 9, 772–772.
- Dávila, A.M., Momen, H., 2000. Internal-transcribed-spacer (ITS) sequences used to explore phylogenetic relationships within *Leishmania*. Ann. Trop. Med. Parasitol. 94, 651–4.
- Delgado, O., Cupolillo, E., Bonfante-Garrido, R., Silva, S., Belfort, E., Grimaldi Júnior, G., Momen, H., 1997. Cutaneous leishmaniasis in Venezuela caused by infection with a new hybrid between *Leishmania (Viannia) braziliensis* and *L. (V.)* guyanensis. Mem. Inst. Oswaldo Cruz 92, 581–2.
- Fraga, J., Montalvo, A.M., De Doncker, S., Dujardin, J.-C., Van der Auwera, G., 2010. Phylogeny of *Leishmania* species based on the heat-shock protein 70 gene. Infect. Genet. Evol. 10, 238–245.
- Herrera, G., Hernández, C., Ayala, M.S., Flórez, C., Teherán, A.A., Ramírez, J.D., 2017. Evaluation of a Multilocus Sequence Typing (MLST) scheme for *Leishmania* (*Viannia*) braziliensis and Leishmania (*Viannia*) panamensis in Colombia. Parasit. Vectors 10, 236.
- Kato, H., Cáceres, A.G., Hashiguchi, Y., 2016. First Evidence of a hybrid of *Leishmania* (*Viannia*) braziliensis/L. (V.) peruviana DNA detected from the phlebotomine sand fly Lutzomyia tejadai in Peru. PLoS Negl. Trop. Dis. 10, e0004336.

- Katoh, K., Standley, D.M., 2013. MAFFT multiple sequence alignment software version 7: improvements in performance and usability. Mol. Biol. Evol. 30, 772–80.
- Kloepper, T.H., Huson, D.H., 2008. Drawing explicit phylogenetic networks and their integration into SplitsTree. BMC Evol. Biol. 8, 22.
- Kuhls, K., Mauricio, I., 2019. Phylogenetic studies, in: *Leishmania*: methods and protocols. Humana Press, New York, pp. 9–68.
- Lachaud, L., Marchergui-Hammami, S., Chabbert, E., Dereure, J., Dedet, J.P., Bastien, P., 2002. Comparison of six PCR methods using peripheral blood for detection of canine visceral leishmaniasis. J. Clin. Microbiol. 40, 210–5.
- Leal, R.O., Pereira, H., Cartaxeiro, C., Delgado, E., Peleteiro, M. da C., Pereira da Fonseca, I., 2018. Granulomatous rhinitis secondary to feline leishmaniosis: report of an unusual presentation and therapeutic complications. JFMS open reports 4, 2055116918811374.
- Maia, C., Campino, L., 2011. Can domestic cats be considered reservoir hosts of zoonotic leishmaniasis? Trends Parasitol. 27, 341–4.
- Maia, C., Nunes, M., Cristóvão, J., Campino, L., 2010. Experimental canine leishmaniasis: Clinical, parasitological and serological follow-up. Acta Trop. 116, 193–199.
- Maia, C., Sousa, C., Ramos, C., Cristóvão, J.M., Faísca, P., Campino, L., 2015. First case of feline leishmaniosis caused by *Leishmania infantum* genotype E in a cat with a concurrent nasal squamous cell carcinoma. JFMS open reports 1, 2055116915593969.
- Maurício, I., 2018. *Leishmania* taxonomy, in: Bruschi, F., Gradoni, L. (Eds.), The Leishmaniases: Old neglected tropical diseases. Springer Verlag, Austria, pp. 15–30.
- Mauricio, I.L., Yeo, M., Baghaei, M., Doto, D., Pratlong, F., Zemanova, E., Dedet, J.-P., Lukes, J., Miles, M.A., 2006. Towards multilocus sequence typing of the *Leishmania donovani* complex: Resolving genotypes and haplotypes for five polymorphic metabolic enzymes (ASAT, GPI, NH1, NH2, PGD). Int. J. Parasitol. 36, 757–769.
- Odiwuor, S., De Doncker, S., Maes, I., Dujardin, J.-C., Van der Auwera, G., 2011. Natural *Leishmania donovani/Leishmania aethiopica* hybrids identified from Ethiopia. Infect. Genet. Evol. 11, 2113–2118.
- Parvizi, P., Mauricio, I., Aransay, A.M., Miles, M.A., Ready, P.D., 2005. First detection of *Leishmania major* in peridomestic *Phlebotomus papatasi* from Isfahan province, Iran: comparison of nested PCR of nuclear ITS ribosomal DNA and semi-nested PCR of minicircle kinetoplast DNA. Acta Trop. 93, 75–83.
- Paşa, S., Tetik Vardarlı, A., Erol, N., Karakuş, M., Töz, S., Atasoy, A., Balcıoğlu, İ.C., Emek Tuna, G., Ermiş, Ö. V., Ertabaklar, H., Özbel, Y., 2015. Detection of *Leishmania major* and *Leishmania tropica* in domestic cats in the Ege Region of Turkey. Vet. Parasitol. 212, 389–392.
- Pennisi, M.-G., Cardoso, L., Baneth, G., Bourdeau, P., Koutinas, A., Miró, G., Oliva, G., Solano-Gallego, L., 2015. LeishVet update and recommendations on feline leishmaniosis. Parasit. Vectors 8, 302.

- Pennisi, M.G., Persichetti, M.F., 2018. Feline leishmaniosis: Is the cat a small dog? Vet. Parasitol. 251, 131–137.
- Pereira, A., Cristóvão, J.M., Vilhena, H., Martins, Â., Cachola, P., Henriques, J., Coimbra, M., Catarino, A., Lestinova, T., Spitzova, T., Volf, P., Campino, L., Maia, C., 2019. Antibody response to Phlebotomus perniciosus saliva in cats naturally exposed to phlebotomine sand flies is positively associated with *Leishmania* infection. Parasit. Vectors 12, 128.
- Ravel, C., Cortes, S., Pratlong, F., Morio, F., Dedet, J.-P., Campino, L., 2006. First report of genetic hybrids between two very divergent *Leishmania* species: *Leishmania infantum* and *Leishmania major*. Int. J. Parasitol. 36, 1383–1388.
- Romano, A., Inbar, E., Debrabant, A., Charmoy, M., Lawyer, P., Ribeiro-Gomes, F., Barhoumi, M., Grigg, M., Shaik, J., Dobson, D., Beverley, S.M., Sacks, D.L., 2014. Cross-species genetic exchange between visceral and cutaneous strains of *Leishmania* in the sand fly vector. Proc. Natl. Acad. Sci. 111, 16808–16813.
- Schmidt, H.A., Strimmer, K., Vingron, M., von Haeseler, A., 2002. TREE-PUZZLE: maximum likelihood phylogenetic analysis using quartets and parallel computing. Bioinformatics 18, 502–4.
- Schönian, G., Kuhls, K., Mauricio, I.L., 2011. Molecular approaches for a better understanding of the epidemiology and population genetics of *Leishmania*. Parasitology 138, 405–425.
- Strimmer, K., von Haeseler, A., 1997. Likelihood-mapping: a simple method to visualize phylogenetic content of a sequence alignment. Proc. Natl. Acad. Sci. U. S. A. 94, 6815–9.
- Suchard, M.A., Lemey, P., Baele, G., Ayres, D.L., Drummond, A.J., Rambaut, A., 2018. Bayesian phylogenetic and phylodynamic data integration using BEAST 1.10. Virus Evol. 4, vey016.
- Sundar, S., Singh, O.P., 2018. Molecular diagnosis of visceral leishmaniasis. Mol. Diagn. Ther. 22, 443–457.
- Tamura, K., Stecher, G., Peterson, D., Filipski, A., Kumar, S., 2013. MEGA6: Molecular Evolutionary Genetics Analysis Version 6.0. Mol. Biol. Evol. 30, 2725–2729.
- Tibayrenc, M., 2006. The species concept in parasites and other pathogens: a pragmatic approach? Trends Parasitol. 22, 66–70.
- Van der Auwera, G., Fraga, J., Montalvo, A.M., Dujardin, J.-C., 2011. *Leishmania* taxonomy up for promotion? Trends Parasitol. 27, 49–50.
- Van der Auwera, G., Maes, I., De Doncker, S., Ravel, C., Cnops, L., Van Esbroeck, M., Van Gompel, A., Clerinx, J., Dujardin, J.C., 2013. Heat-shock protein 70 gene sequencing for *Leishmania* species typing in European tropical infectious disease clinics. Euro Surveill. 18, 20543.
- Villesen, P., 2007. FaBox: an online toolbox for fasta sequences. Mol. Ecol. Notes 7, 965–968.

- WHO, 2010. Control of the Leishmaniasis: Report of the Who Expert Committee on the Control of Leishmaniases. WHO Technical Report Series.
- Zemanová, E., Jirků, M., Mauricio, I.L., Horák, A., Miles, M.A., Lukeš, J., 2007. The *Leishmania donovani* complex: Genotypes of five metabolic enzymes (ICD, ME, MPI, G6PDH, and FH), new targets for multilocus sequence typing. Int. J. Parasitol. 37, 149–160.
- Zhang, C.-Y., Lu, X.-J., Du, X.-Q., Jian, J., Shu, L., Ma, Y., 2013. Phylogenetic and evolutionary analysis of chinese *Leishmania* isolates based on multilocus sequence typing. PLoS One 8, e63124.

## 8. Supplementary data

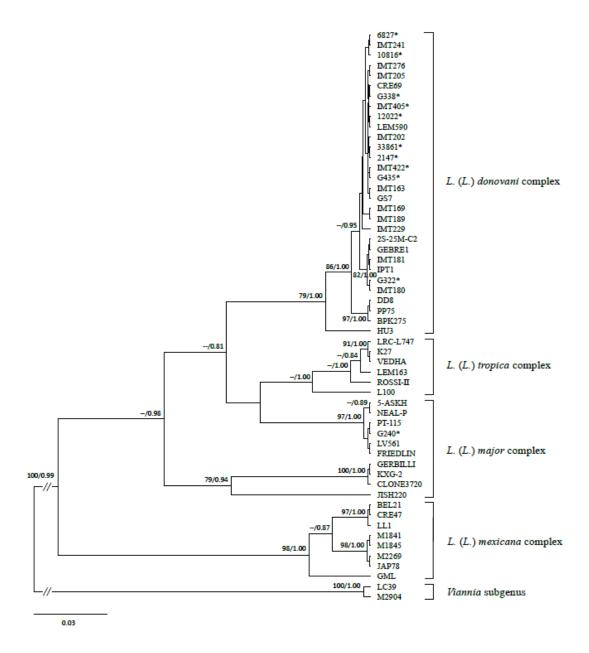

**Supplementary Figure 1.** Phylogenetic unrooted tree based on unambiguous *cytB* sequences alignment (470 nt) using the HKY+G model of evolution, assuming a strict molecular clock. At specific branch nodes, bootstrap values (from 1000 random replicates of the original datasets)  $\geq$  75 % and/or posterior probabilities  $\geq$  0.80 are shown. Bootstrap/posterior probability values below these limits are indicated by "–". The size bar indicates the number of nucleotide substitutions per site. The tree was rooted with *Viannia* subgenus sequences (outgroup). The sequences of strains detected/isolated from cats are identified with "\*".

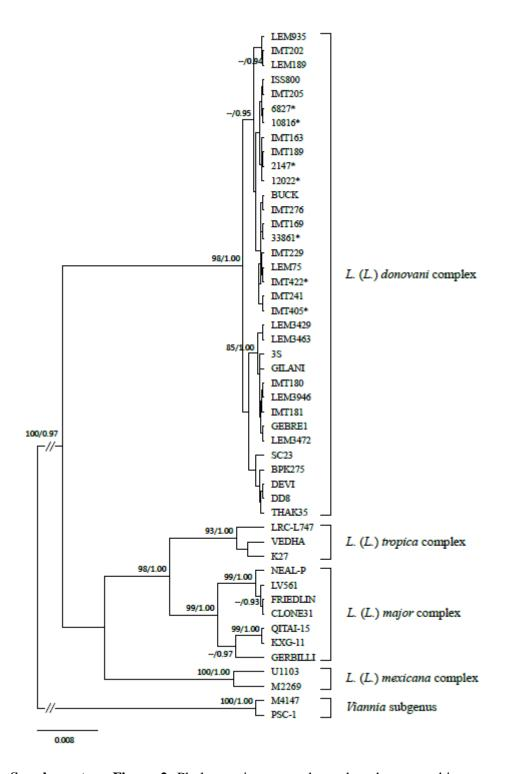

**Supplementary Figure 2.** Phylogenetic unrooted tree based on unambiguous g6pdh sequences alignment (942 nt) using the HKY+G model of evolution, assuming a relaxed molecular clock. At specific branch nodes, bootstrap values (from 1000 random replicates of the original datasets)  $\geq$ 75 % and/or posterior probabilities  $\geq$  0.80 are shown. Bootstrap/posterior probability values below these limits are indicated by "–". The size bar indicates the number of nucleotide substitutions per site. The tree was rooted with *Viannia* subgenus sequences (outgroup). The sequences of strains detected/isolated from cats identified with "\*".

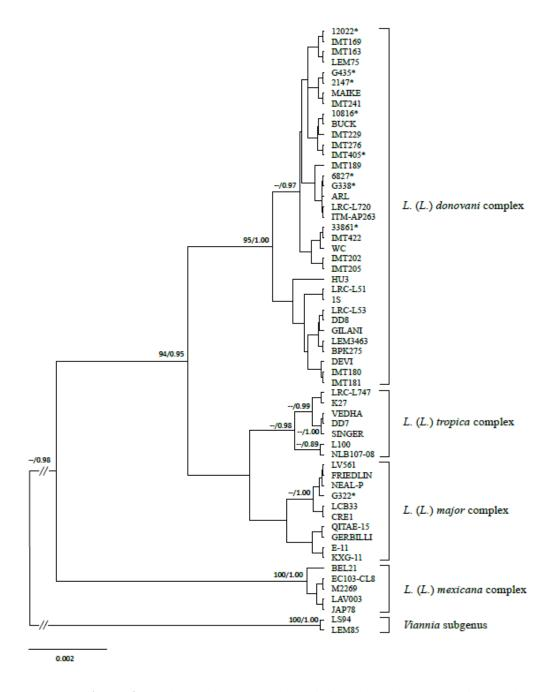

**Supplementary Figure 3.** Phylogenetic unrooted tree inferred based on unambiguous hsp70 sequences alignment (649 nt) using the TrN+G model of evolution, a strict molecular clock. At specific branch nodes, bootstrap values (from 1000 random replicates of the original datasets)  $\geq$  75 % and/or posterior probabilities  $\geq$  0.80 are shown. Bootstrap/posterior probability values below these limits are indicated by "–". The size bar indicates the number of nucleotide substitutions per site. The tree was rooted with *Viannia* subgenus sequences (outgroup). The sequences of strains detected/isolated from cats are identified with "\*".

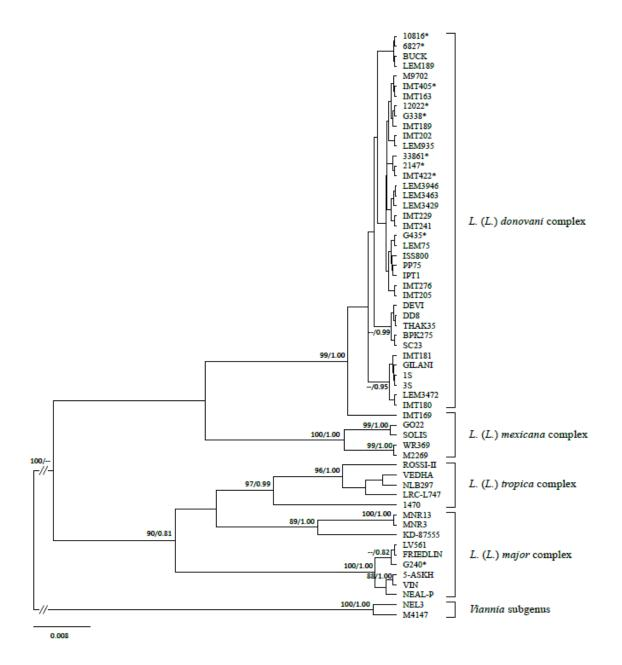

**Supplementary Figure 4.** Phylogenetic unrooted tree inferred based on unambiguous *ITS*-rDNA sequences alignment (918 nt) using the HKY+G model of evolution, assuming a relaxed molecular clock. At specific branch nodes, bootstrap values (from 1000 random replicates of the original datasets)  $\geq 75$  % and/or posterior probabilities  $\geq 0.80$  are shown. Bootstrap/posterior probability values below these limits are indicated by "–". The size bar indicates the number of nucleotide substitutions per site. The tree was rooted with *Viannia* subgenus sequences (outgroup). The sequences of strains detected/isolated from cats are identified with "\*".

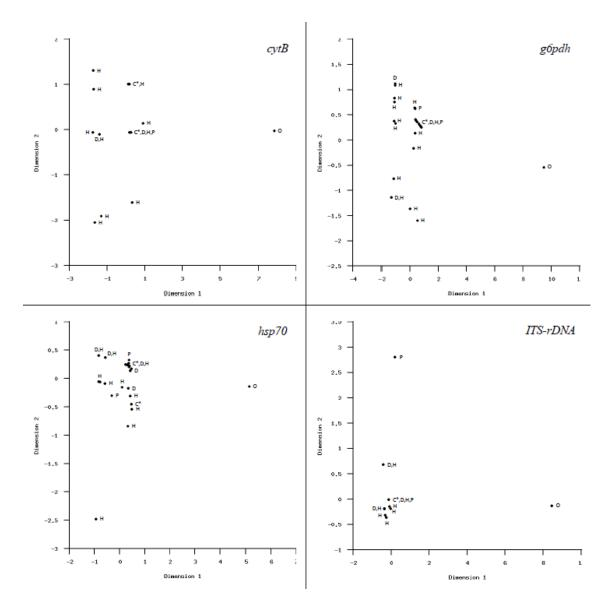

**Supplementary Figure 5.** Principal coordinate analysis 2D plot of the unedited *cytB*, *g6pdh*, *hsp70* and *ITS*-rDNA sequences alignments. The first two axes cover, respectively, 74.2, 90.3, 78.1 and 84.4 % of variation.  $C^*$ , D, H and P letters corresponding to sequences of *Leishmania donovani* complex strains detected in cats, dogs, humans and phlebotomine sand flies, respectively. Sequences of *L. amazonensis* (strain M2269) were used as outgroup and are indicated by "O".

# **CHAPTER 5**

In vitro fitness and ex vivo infectiousness of feline Leishmania strains

#### This chapter is based on the research article:

Pereira, A., Parreira, R., Cristóvão. J.M., Vitale, F., Bastien, P., Campino, L. & Maia, C. (2021) Leishmania infantum strains from cats are similar in biological properties to canine and human strains. *Veterinary Parasitology*. 298, 109531. https://doi.org/10.1016/j.vetpar.2021.109531.

## 1. Abstract

Zoonotic visceral leishmaniosis is a worldwide severe disease caused by *Leishmania infantum*, a protozoan that has phlebotomine sand flies as vectors and dogs as primary reservoir hosts. Over the last few decades, cats have been regarded as an indisputable piece within the ecological system in which L. infantum is maintained indefinitely. However, little is known about feline strains, including their phenotypic plasticity and infectivity. In this study, the phenotypic behaviour of seven L. infantum feline strains was compared to those of well-characterised counterparts isolated from two dogs and two humans in terms of growth profile, adaptive capacity under several stress conditions, susceptibility to antileishmanial drugs, and infectivity to host cells. Feline strains displayed a similar growth profile, survival capacity, and ability to infect feline, canine, and human monocyte-derived primary macrophages. Furthermore, multivariate cluster analysis suggested that most strains studied did not display distinctive phenotypic features. To our knowledge, this is the first study to analyse the phenotypic behaviour of feline L. infantum strains. This study brings new insights into the hypothetical role of cats as reservoir hosts of *L. infantum* since the parasites found in them are phenotypically identical to those of dogs and humans. However, further studies on the transmission dynamics should be encouraged to fully establish the status of cats in the maintenance of L. infantum foci.

**Keywords:** cat, disease reservoirs, *Leishmania*, leishmaniosis, parasitic sensitivity tests, phenotype.

In vitro fitness and ex vivo infectiousness of feline Leishmania strains

## 2. Introduction

Leishmaniosis is a neglected vector-borne disease that results from infection with protozoan parasites of the genus *Leishmania*, which are typically transmitted to mammalian hosts through the bite of phlebotomine sand flies (WHO, 2010).

The infection outcome depends on the invading species of *Leishmania*, host genetics, and immune status, ranging from asymptomatic to fatal systemic disease (Bañuls et al., 2011). In humans, two primary clinical forms are prevalent worldwide: cutaneous leishmaniosis and visceral leishmaniosis (VL) (Burza et al., 2018; Gradoni, 2018). The latter is the most serious form of the disease and is caused by *L. donovani* and *L. infantum* (both grouped in the *L. donovani* complex) (WHO, 2010). In addition, *L. donovani* is typically recognised as anthroponotic and *L. infantum* as zoonotic, with dogs (*Canis lupus familiaris*) acting as the main reservoir hosts (Quinnell and Courtenay, 2009). Nevertheless, an increasing number of clinical cases of feline leishmaniosis (FeL) and subclinical *L. infantum* infections in cats (*Felis catus*) have been reported in recent years, mostly in Southern Europe where canine leishmaniosis is endemic (Pennisi et al., 2015; Spada et al., 2020).

There is growing evidence that these felids may be involved in maintaining L. *infantum* in both domestic and peridomestic habitats (see review Maia et al., 2018). This hypothesis has built on the fact that cats (i) are naturally susceptible to L. *infantum* but usually do not present clinical signs or develop clinicopathological abnormalities; (ii) are a suitable blood source for phlebotomine sand flies; (iii) maintain parasites with genetic and biochemical features similar to those isolated from both humans and dogs; (iv) often have viable parasites in the skin and blood; and (v) are popular household pets. Nonetheless, crucial issues await clarification in order to formally incriminate cats as reservoir hosts of *L. infantum*.

As previously shown, the studies focusing on phenotypic plasticity and infectivity of *Leishmania* spp. may bring further data relating to parasite infectivity, pathogenicity, evolution, and bioecological dynamics. However, most of them have focused on strains isolated from humans, dogs, or phlebotomine sand flies (Vanaerschot et al., 2010; Cortes et al., 2018; Araújo et al., 2020; Mas et al., 2020). Therefore, this study aimed to assess the phenotypic behaviour of *L. infantum* strains of feline origin when compared to that of well-characterised strains isolated from dogs and humans, in terms of growth profile, adaptive capacity under thermal, nutritional and oxidative stress conditions, and susceptibility to antileishmanial drugs as well as infectivity.

## 2. Materials and Methods

## 2.1. Parasites

A total of 11 *L. infantum* strains isolated from cats, dogs, and humans (identified with the prefix C, D and H, respectively) were studied (Table 1). *Leishmania* strains were provided by the French National Reference Centre for Leishmanioses (n = 5) (Pr Patrick Bastien) and the collection of "*Leishmania*" of the Biological Resources Centre of the Academic Hospital (CHU) of Montpellier (BRC-Leish – http://www.parastiologie.univmontp1.fr/cryobanque.htm) (Username BIOBANKS - BB-0033-00052); by the Centro di Referenza Nazionale per le Leishmaniosi (C.Re.Na.L.) – Istituto Zooprofilattico Sperimentale della Sicilia, Italy (n = 5) (Dr Fabrizio Vitale); and by the Instituto de Higiene e Medicina Tropical – Universidade NOVA de Lisboa, Portugal (n = 1).

Promastigotes were maintained at 24 °C in RPMI-1640 medium (Sigma-Aldrich, USA) supplemented with 20 % (v/v) heat-inactivated fetal bovine serum (FBS) (Sigma-Aldrich), 2 mM L-Glutamine (Sigma-Aldrich), 100 U/mL penicillin and 100  $\mu$ g/mL streptomycin (Sigma-Aldrich) (cRPMI<sup>20</sup>). All strains used in this study were sub-cultured for 10-20 passages.

In vitro fitness and ex vivo infectiousness of feline Leishmania strains

Species, zymodeme	Laboratory code	International code <sup>b</sup>	Host	Geographic origin	Reference
L. infantum	2147	MFEL/IT/10/2147	Cat	Italy	(Pereira et al., 2020)
L. infantum	6827	MFEL/IT/08/6827	Cat	Italy	(Pereira et al., 2020)
L. infantum, MON-1	10816	MFEL/IT/02/10816	Cat	Italy	(Pereira et al., 2020)
L. infantum	12022	MFEL/IT/99/12022	Cat	Italy	(Pereira et al., 2020)
L. infantum	33861	MFEL/IT/05/33861	Cat	Italy	(Pereira et al., 2020)
L. infantum, MON-1	IMT405	MFEL/PT/13/IMT405	Cat	Portugal	(Maia et al., 2015)
L. infantum <sup>a</sup>	IMT422	MFEL/PT/18/IMT422	Cat	Portugal	(Pereira et al., 2020)
L. infantum, MON-1	IMT229	MCAN/PT/97/IMT229	Dog	Portugal	(Cortes et al., 2014)
L. infantum, MON-1	IMT373	MCAN/PT/05/IMT373	Dog	Portugal	(Maia et al., 2013)
L. infantum, MON-1	IMT184	MHOM/PT/93/IMT184	Human	Portugal	(Maia et al., 2013)
L. infantum, MON-1	IMT369	MHOM/PT/2004/IMT369	Human	Portugal	(Maia et al., 2013)

**Table 1.** Characterisation of the eleven *Leishmania* strains included in the study.

<sup>a</sup> Originally classified as *Leishmania donovani* sensu lato; <sup>b</sup> According to the World Health Organization.

#### 2.2. In vitro growth kinetics and metacyclogenesis

Promastigotes in the logarithmic growth phase (log-phase) were inoculated in cRPMI<sup>20</sup> at a final density of 1.0 x 10<sup>5</sup> parasites/mL, plated in quadruplicate in 24-well flat-bottom plates (VWR®, USA) and incubated (ICP 600, Memmert, Germany) at 24 °C for 12 consecutive days. Growth curves were obtained by daily quantification of viable promastigotes using a Neubauer chamber (Heinz Herenz, Germany). For morphometric characterisation, promastigotes were harvested from day 1 to day 12 and washed with 1x phosphate-buffered saline solution (PBS). After centrifugation (1000 x g; 10 min; 4 °C), the cell pellets were suspended in FBS and spread onto microscope slides. Air-dried smears were fixed with methanol, stained with 5 % (v/v) Giemsa, and examined by bright-field microscopy at 1000 x magnification (Eclipse 80i, Nikon, Japan). Cell body and flagellum lengths of 100 randomly selected promastigotes were measured for each time point using NIS-Elements Basic Research v3.20.00 (Nikon). Metacyclic forms were identified according to Alexandre et al. (2020) (*i.e.*, body length <14  $\mu$ m and flagellum/cell body length ratio ≥2).

#### 2.3. In vitro thermal stress assay

Log-phase promastigotes suspended in cRPMI<sup>20</sup> ( $1.0 \times 10^5$  parasites/mL) were plated in quadruplicate in 24-well flat-bottom plates and incubated at 20, 28, 33, 37, and 40 °C for 2, 24, 48, and 192 h to assess the effect of temperature on the growth rate of parasites. After incubation under each thermal stress condition, the cultures were kept at 24 °C until completing a total of 12 days. Parasite density was determined every 24 h from day 0 to day 12, using a Neubauer chamber.

#### 2.4. In vitro nutritional stress assay

Log-phase promastigotes suspended in PBS with 75, 50, and 25 % (v/v) cRPMI<sup>20</sup> at a final density of  $1.0 \times 10^5$  parasites/mL were plated in quadruplicate in 24-well flatbottom plates and incubated at 24 °C for 12 consecutive days to evaluate the effect of nutrient depletion on the growth rate of parasites. Parasite density was determined every 24 h using a Neubauer chamber.

## 2.5. In vitro oxidative stress assay

Log-phase promastigotes suspended in cRPMI<sup>20</sup> (final density of 5.0 x  $10^6$  parasites/mL) were plated in quadruplicate in 96-well flat-bottom plates (VWR) with increasing concentrations (*i.e.*, 0.11, 0.21, 0.43, 0.85, 1.70 and 3.40 mM) of hydrogen peroxide (H<sub>2</sub>O<sub>2</sub>; Merck®, Germany), and incubated at 24 °C for 24 h, to explore the effect of reactive oxygen species (ROS) on parasite growth. Parasite viability was determined using a MTT [3-(4,5-dimethylthiazol-2-yl)-2,5-diphenyltetrazolium bromide] (M2128, Sigma-Aldrich) tetrazolium reduction assay as described by Cortes et al. (2018) with some modifications. Briefly, the MTT substrate was prepared in PBS and added to each well at a final concentration of 5 mg/ml. After incubation (37 °C; 2-4 h), the plates were centrifuged at 1000 x g for 30 mins at 0 °C. The supernatant was removed, and the precipitated formazan crystals were dissolved by adding dimethyl sulfoxide (200 µL; DMSO; Merck). The quantity of formazan was measured by recording changes in absorbance at 595 nm using a microplate spectrophotometer (TRIAD Multi-Mode Microplate Reader; Dynex Technologies, USA). For each strain, three independent experiments were performed.

#### 2.6. In vitro drug susceptibility assay

Log-phase promastigotes suspended in cRPMI<sup>20</sup> (final density of 5.0 x  $10^6$  parasites/mL) were plated in 96-well flat-bottom plates with increasing concentrations of antileishmanial reference drugs (Table 2). After 48 h of incubation at 24 °C, MTT was added, and parasite viability was determined as previously described. Three independent assays were carried out to determine the half-maximal inhibitory concentration (IC<sub>50</sub>) of each strain.

**Table 2.** List of drugs used for *in vitro* susceptibility assays.

Drug (supplier)	Incubation time	Stock solution solvent	Final concentration (range) <sup>a</sup>	
Allopurinol (Atral-Cipan, Portugal)	48 h	Sodium hydroxide, 1N	0.37-11.8 mM	
Amphotericin B (Sigma-Aldrich, USA)	48 h	RPMI-1640 medium	21.1-865.7 nM	
Miltefosine (Zentaris, Germany)	48 h	RPMI-1640 medium	7.7-245.4 μM	
Trivalent antimony (Sigma-Aldrich, USA <sup>b</sup> )	48 h	Hydrochloric acid, 4M	19.3-616.0 µM	
Pentavalent antimony (Boehringer Ingelheim Animal Health, Portugal) <sup>c</sup>	48 h	NA	12.8-409.9 mM	

<sup>a</sup> Prepared as successive 1:2 serial dilutions of the different drugs in RPMI-1640 complete medium; <sup>b</sup> Obtained from antimony trichloride; <sup>c</sup> Obtained from meglumine antimoniate (Glucantime).

Abbreviations: NA, not applicable.

### 2.7. Ex vivo macrophage infection assay

Peripheral blood mononuclear cells (PBMCs) were isolated from heterogeneous groups of feline, canine, and human Leishmania-negative [i.e., for which no Leishmania SSU-rDNA was detected by nested-PCR (Pereira et al., 2020)] healthy donors using the density gradient separation method described by Dagur and McCoy (2015) with modifications. Briefly, anticoagulated blood in EDTA was diluted 1:2 in PBS, layered onto Histopaque-1077 (Sigma-Aldrich), and centrifuged at 400 x g for 30 min at 22 °C. The PBMCs were harvested, washed once with PBS, and incubated for 5 min at 4 °C with an ammonium-chloride-potassium lysing buffer to promote erythrocyte lysis. After incubation, the cells were washed twice with PBS and resuspended in RPMI-1640 medium supplemented with 10 % (v/v) heat-inactivated FBS, 2 mM L-Glutamine, 100 U/mL penicillin, and 100 µg/mL streptomycin (cRPMI<sup>10</sup>). Viable cells [identified by the trypan blue exclusion method (Strober, 2015)] were counted using a Neubauer chamber, seeded at a concentration of  $1.0 \times 10^6$  cells/mL in tissue culture treated flasks (T25; VWR) and incubated at 37 °C in a humidified atmosphere of 5 % CO<sub>2</sub>-95 % air (Heracell 150i; Thermo Scientific, USA). On the 3rd day of incubation, non-adherent cells were removed, and the culture medium was replaced. Three days later, the monocyte-derived macrophages were washed twice with PBS, and a non-enzymatic dissociation solution (i.e., ice-cold PBS with 2.5 mM EDTA) was added. Cells were inspected using an inverted microscope and incubated on ice until most of them were detached and individualised (30 min on average). The remaining adherent cells were gently detached by a cell-scraper (VWR). After harvesting, the cells were washed once with PBS and resuspended in cRPMI<sup>10</sup>. Viable macrophages were counted and seeded at a concentration of 2.5 x 10<sup>4</sup> cells/well in duplicate in a 16 well Nunc Lab-Tek Chamber Slide system (Thermo Scientific). The cells were incubated at 37 °C in a humidified atmosphere of 5 % CO2-95 % air for 24 h and further infected with stationary phase promastigotes at a 5:1 parasite/host cell ratio for 24 h (Maia et al., 2007). After incubation, the slides were washed twice with PBS to remove non-internalised promastigotes, were fixed with methanol, and stained with 5 % (v/v) Giemsa. The cells were mounted in dibutyl phthalate polystyrene xylene (DPX, Merck<sup>®</sup>) and counted by bright-field microscopy (CKX41, Olympus, Japan) at 1000 x magnification. The percentage of infected cells and the number of amastigotes per infected cell were assessed as previously described (Maia et al., 2007). The infection index was determined by the multiplication of both parameters to estimate the overall parasite burden, as described by Cortes et al. (2018). For each strain, two independent experiments were performed.

#### 2.8. Statistical analysis

Statistical analyses were carried out using IBM SPSS Statistics v26.0 and GraphPad Prism v8.0.1. The coefficient of variation (CV) was used to measure the dispersion of continuous variables. In high dispersion cases, the results were reported as median with interquartile range (Q1-Q3) rather than arithmetic mean with standard deviation (Whitley and Ball, 2002). D'Agostino-Pearson and Shapiro-Wilk tests were performed to analyse normality, while homoscedasticity was assessed by Bartlett's and Brown-Forsythe tests. If assumptions of parametric tests were not valid, non-parametric tests were used. One-way ANOVA, Welch's/Brown-Forsythe or Kruskal-Wallis tests were performed for comparing parasite densities under stress conditions, IC<sub>50</sub> values between strains, and *ex vivo* infection data. Whenever significant differences (p < 0.05) were found, multiple comparisons were conducted using Holme-Sidak, Tamhane T2, or Dunn's tests, respectively.

A multivariate cluster analysis was performed after these initial approaches to identify hidden group structures in the dataset. (*i.e.*, if feline strains display distinct phenotypic features from those of human or canine origin). The variables for describing strains in clusters were standardised and included parasite density/viability under stress conditions (thermal, nutritional, and oxidative), the inhibitory effect of drugs, and infection index. Strains were grouped using the nearest-neighbour (single linkage) hierarchical clustering method, considering the squared Euclidean distance as a dissimilarity measure between strains. The number of distinct clusters to retain in the final model was determined based on the  $R^2$  criterion described by Maroco (2014). The classification of each strain in the retained clusters was further refined using the *k*-means algorithm.

In vitro fitness and ex vivo infectiousness of feline Leishmania strains

## 3. Results

## 3.1. Growth kinetics and metacyclogenesis

Most strains analysed showed similar growth patterns (Fig. 1), entering the logphase after a day in culture and achieving the stationary phase after the 3rd or 4th day. Strain C-33861 reached the highest parasite density (above 1.0 x  $10^6$  parasites/mL between the 3rd and 5th days) among those studied. In contrast, H-IMT369 and D-IMT373 did not exceed 5.0 x  $10^5$  parasites/mL/day. Strains D-IMT373, D-IMT229, and C-IMT422, presented a consistent parasitic density during the stationary phase, with the latter showing a considerably higher proportion of viable parasites from day 3 onwards. Metacyclic forms appeared between days 3-6 and were systematically identified (for all strains) until day 12. In the last third of this period, these forms comprised about 20 % of the total number of observed promastigotes. In strains C-10816, C-33861, and H-IMT369, the percentage of metacyclics exceeded 40 % in the last 2-3 days.

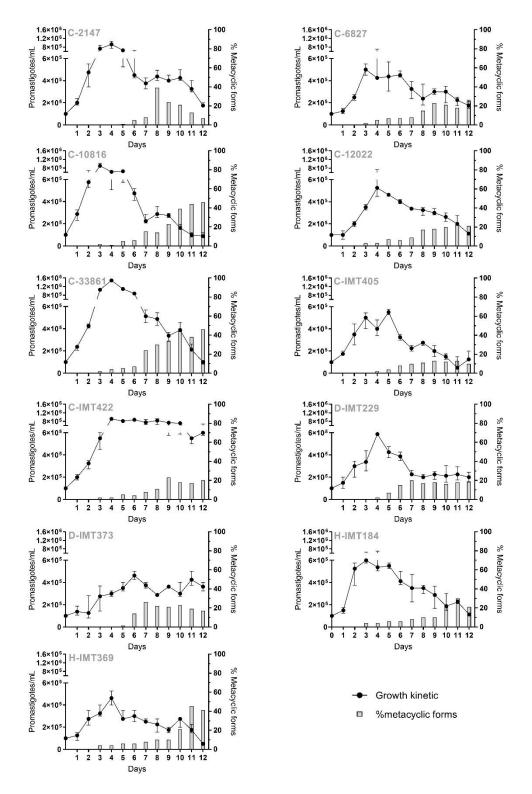

**Figure 1.** Growth kinetics and metacyclogenesis of cultured promastigotes under optimal laboratory conditions. Results are expressed as median values and interquartile range (Q1-Q3) of four replicates. Prefixes C, D and H, refer to strains isolated from cats, dogs, and humans, respectively.

## 3.2. Thermal, nutritional, and oxidative stresses

Based on the results of bivariate statistics, several significant differences were observed between the studied strains under thermal, nutritional, and oxidative stress conditions (Supplementary Figs. S1-S7). However, none of these differences reflected distinctive features associated with the host source (*i.e.*, cat, dog, or human). Overall, a short exposure (*i.e.*,  $\leq$ 24h) to temperatures ranging from 28-33 °C promoted log-phase growth and a more rapid entry into the stationary phase (Supplementary Figs. S1 and S2). In contrast, after 192 h at 20 °C, all strains entered the log-phase later but remained viable until the end of each assay (Supplementary Fig. S3). Strain C-10816 showed a significantly higher ability to grow at lower temperatures when compared to several others (namely C-6827, p = 0.046; C-12022, p < 0.001; C-IMT405, p < 0.001; D-IMT229, *p* <0.001; D-IMT373, *p* <0.001; and H-IMT369, *p* <0.001; Supplementary Fig. S3). Most strains were not substantially affected by extreme nutrient depletion (i.e., 25 % of cRPMI<sup>20</sup>; Supplementary Fig. S6), although D-IMT229 and C-IMT405 were significantly more susceptible to nutrient depletion than C-2147 (p < 0.001), C-10816 (p < 0.001), C-33861 (p = 0.037 and 0.010, respectively), C-IMT422 (p < 0.001) and D-IMT373 (p =0.003 and 0.008, respectively). Furthermore, the feline strain C-IMT422 systematically reached the highest parasitic densities, regardless of the percentage of growth medium available (*i.e.*, 25-75 % cRPMI<sup>20</sup>). Data from the analysis of the impact of oxidative stress on cellular growth revealed that all strains had a similar susceptibility to exogenously added H<sub>2</sub>O<sub>2</sub> in a concentration-dependent manner (Supplementary Fig. S7). Strain C-2147 was significantly less susceptible (p = 0.049) than H-IMT369 at 0.85 mM. At the highest concentrations (*i.e.*,  $\geq$ 1.70 mM), no strain presented cellular viability higher than 15 %.

#### 3.3. Drug susceptibility

*Leishmania* strains C-2147 and C-6827 showed a significant higher susceptibility to allopurinol (IC<sub>50</sub> = 0.72 and 0.64 mM, respectively) than C-10816 (IC<sub>50</sub> = 1.41 mM; p = 0.008), C-12022 (IC<sub>50</sub> = 1.39 mM; p = 0.010), C-IMT405 (IC<sub>50</sub> = 1.59 mM; p < 0.001) and H-IMT184 (IC<sub>50</sub> = 1.46 mM; p = 0.010) (Supplementary Fig. 8A). On the other hand, strains C-IMT422 and D-IMT229 presented the highest IC<sub>50</sub> amphotericin values (307.50 and 273.70 nM, respectively) and seemed to be significantly less susceptible (p = 0.009

and 0.042, respectively) to this drug than C-10816 (IC<sub>50</sub> = 129.6 nM; Supplementary Fig. 8B). The IC<sub>50</sub> values for miltefosine ranged from 8.97 to 47.7 mM. The highest value was obtained for C-2147, while C-IMT422 showed the lowest (p < 0.003; Supplementary Fig. 8C). When considering the effect of pentavalent antimony (Sb<sup>V</sup>) on cell growth, C-6827 disclosed the lowest susceptibility to this compound. This strain presented a significantly higher IC<sub>50</sub> (73.2 mM) than C-10816 (62.2 mM; p = 0.003), C-12022 (74.3 mM; p = 0.007), C-33861 (62.6 mM; p = 0.008), C-IMT422 (74.7 mM; p = 0.017) and D-IMT229 (84.8 mM; p = 0.016) (Supplementary Fig. 8D). No significant differences were identified between strains exposed to trivalent antimony (Sb<sup>III</sup>; Supplementary Fig. 8E).

#### **3.4. Macrophage infection pattern**

The percentage of macrophages infected with strains isolated from cats, dogs, and humans was relatively homogenous (Supplementary Fig. 9A). However, H-IMT369 showed a significantly higher ability to infect feline macrophages than H-IMT184 (80.0 % vs 56.5 % of infected macrophages, respectively; p < 0.037). Strain H-IMT369 was also significantly more infectious to human-derived macrophages (80.0 % of infected cells) than several other strains (*i.e.*, C-IMT405, p = 0.006; C-IMT422, p = 0.009; D-IMT229, p = 0.009; and D-IMT373, p = 0.001;  $\leq 52.5$  % of infected macrophages). Among those strains isolated from cats, C-12022 was the most effective regarding the invasion of feline macrophages with a mean of  $4.7 \pm 1.3$  amastigotes per infected cell (Supplementary Fig. 9B). Nevertheless, when the latter was compared with those of canine and human origin, no significant differences were observed at a 5 % significance level. A statistically significant difference (p < 0.001) was, however, observed between the mean value of parasite load per infected dog macrophage between strains H-IMT184 ( $4.4 \pm 0.0$ ) and C-33861 ( $1.7 \pm 0.0$ ). On the other hand, strains C-IMT405 and C-12022 showed the highest values of intracellular parasite load  $(4.0 \pm 0.8 \text{ and } 3.6 \pm 0.3 \text{ amastigotes per infected cell})$ respectively) while C-33861 and C-IMT422 showed the lowest (1.6  $\pm$  0.2 and 1.1  $\pm$  0.2 amastigotes per infected cell, respectively). Nevertheless, based on infection index values, no differences were evidenced between the Leishmania strains regarding their ability to infect canine and feline macrophages (Supplementary Fig. 9C). Strain H-IMT369 had a significantly higher infection index for human macrophages  $(270.8 \pm 55.3)$ than several other strains, including C-2147 (124.5  $\pm$  12.9; p = 0.021), C-10816 (99.7  $\pm$  In vitro fitness and ex vivo infectiousness of feline Leishmania strains

27.1; p = 0.005), C-33861 (66.3 ± 18.9; p < 0.001), C-IMT422 (44.9 ± 9.6; p < 0.001) and D-IMT229 (120.1 ± 17.0; p = 0.016).

#### 3.5. Clustering in multivariate data

According with  $R^2$  criteria, 4 clusters were retained that explained 71 % of the total variance ( $R^2 = 0.71$ ; k = 3). Cluster 1 was the largest and comprised most studied strains, namely 3 isolated from cats, 2 from dogs, and 2 from humans (Figure 2). The feline strains C-33861 and C-IMT422 grouped in Cluster 2, while 12022 and 2147 formed the Clusters 3 and 4, respectively.

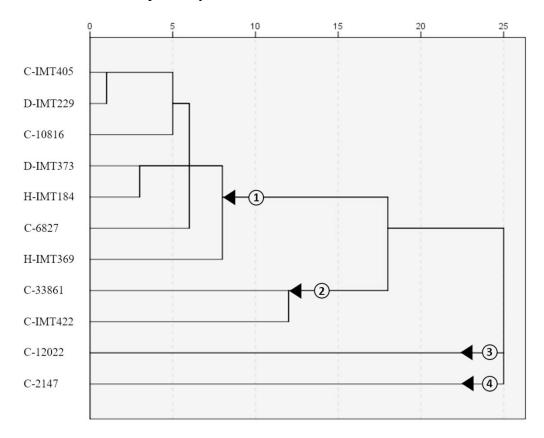

**Figure 2.** Dendrogram of cluster analysis using the nearest-neighbour hierarchical clustering method and considering the squared Euclidean distance as a dissimilarity measure between strains. The horizontal axis represents the distance or dissimilarity between clusters identified at specific branch nodes by a number. Prefixes C, D and H, refer to strains isolated from cats, dogs, and humans, respectively.

## 4. Discussion

Over the last two decades, cats have raised the interest of many researchers due to their potential role in maintaining, and disseminating, human and animal leishmaniosis. According to Asfaram et al. (2019), these felids can hypothetically act as primary or secondary reservoir hosts for human infection caused by *L. infantum*. Nevertheless, several criteria must be fulfilled to formally incriminate a given species as a reservoir host. These include a confirmation that the parasites from an infected animal are indistinguishable from those isolated from humans (Maia et al., 2018).

In the present study, we compared the phenotypic behaviour and infectiousness of several parasitic strains of feline, canine and human origin, previously identified as L. infantum (Cortes et al., 2014; Maia et al., 2015; Franssen et al., 2020; Pereira et al., 2020). Recently, Pereira et al. (2020) demonstrated (i.e., based on the analysis of four distinct target genes) that L. infantum strains of feline origin share the same genetic type as those isolated from humans, dogs (primary reservoir hosts), and both Phlebotomus ariasi and Phlebotomus perniciosus (proven vector species). Whilst a phenotype is a detectable expression of a genotype, it may be widely modulated by epigenetic and environmental factors (Mideo and Reece, 2012; Afrin et al., 2019). In this context, the phenotypic characterisation of promastigotes cultured in vitro can contribute to a better understanding of the dynamics of leishmaniosis and its clinical outcomes (Cortes et al., 2012; Vanaerschot et al., 2010; Cortes et al., 2018; Mas et al., 2020). In this study, the analysis of growth kinetics and metacyclogenesis profiles showed no apparent differences among promastigotes of feline, canine, and human origin. These results are in agreement with those recently described for L. infantum strains isolated from different hosts (i.e., humans, dogs, and P. perniciosus) from endemic areas (Araújo et al., 2020; Mas et al., 2020). Moreover, the parasite's ability to proliferate appeared to be unrelated to differentiation to metacyclic forms. Contrary to initial belief, it was previously demonstrated that proliferation, and metacyclogenesis, are independently regulated (Serafim et al., 2012). Overall, the proportion of metacyclic promastigotes increased gradually from day 3-4 onwards, reaching the highest density around day 10, following the pattern previously reported for in vitro cultured L. infantum promastigotes (Gossage et al., 2003).

On the other hand, the ability of *Leishmania* parasites to withstand the wide range of hostile and changeable conditions encountered throughout their life cycle has been explored as an indicator of virulence (Zilberstein and Shapira, 1994; Cortes et al., 2012; Mas et al., 2020). Several statistically significant differences were found between the strains analysed in the course of this study after exposure to different stress conditions (*i.e.*, thermal, nutritional and oxidative). However, none of them suggested any specific features associated with feline *L. infantum* parasites. In general, data from the analysis of thermal stress suggest that parasites from cats multiply well at higher temperatures, a feature that is known to be shared by viscerotropic species, including *L. infantum* (Callahan et al., 1996).

On the other hand, although well-tolerated, the exposure to lower temperatures resulted in slower parasite growth, a finding shared by most strains isolated from cats, dogs, and humans. Hlavacova et al. (2013) observed that the canine strain D-IMT373 developed well in specimens of *Lutzomyia longipalpis* and *P. perniciosus* (natural vectors) experimentally maintained at 20 °C [optimal temperature range from 24 to 28 °C; (Volf and Volfova, 2011)]. Thus, these results highlight the apparent ability of *L. infantum* strains from cats to potentially develop a heavy late-stage infection in natural vectors even at 20 °C. The decreasing concentration of nutrients did not clearly affect growth of most strains analysed, but significant differences were mainly observed among feline strains, suggesting distinct metabolic needs that seem to be unrelated to the origin of the host from which they were isolated. In contrast, all strains were susceptible to H<sub>2</sub>O<sub>2</sub> in a concentration-dependent manner, as previously described for *L. infantum* promastigotes of human origin (Cortes et al., 2018), suggesting their vulnerability to host-derived oxygen radicals.

Allopurinol, amphotericin B, miltefosine, and pentavalent antimonials are the antileishmanial drugs recommended for the treatment of canine leishmaniosis and/or human VL caused by *L. infantum* (WHO, 2010; Solano-Gallego et al., 2011). Although off-label, most of these drugs have also been used in FeL cases (Leal et al., 2018; Pereira et al., 2019). Drug resistance has been extensively described in human leishmaniosis and more scarcely in the canine disease (Ponte-Sucre et al., 2017; Campino and Maia, 2018). Nevertheless, no data are available on resistance to antileishmanial drugs in cats. The amastigote-macrophage model is currently the gold standard for *in vitro* drug resistance

detection (Baek et al., 2020). However, it presents several technical limitations compared to assays using promastigotes, which are easy to perform, fast, and robust (Maia et al., 2013; Baek et al., 2020). Therefore, in the current study, the susceptibility of *Leishmania* promastigotes of feline, canine and human origin to the drugs mentioned above was estimated from a dose-response curve, using and *in vitro* system.

Significant differences in allopurinol susceptibility were observed mainly between *Leishmania* strains of feline origin, which may be attributed to intrinsic differences in drug sensitivities without any host species-specific association. The allopurinol IC<sub>50</sub> values obtained for parasites isolated from cats  $(1.17 \pm 0.36 \text{ mM})$  were similar to those from treated asymptomatic dogs  $(1.97 \pm 1.3 \text{ mM}; \text{Yasur-Landau et al.}, 2016)$ , indicating a high susceptibility of feline strains to this drug. Although allopurinol has been effective in several FeL cases (Pennisi et al., 2015), its use as monotherapy should be revised since *in vitro* experimental selection of allopurinol-resistant *L. infantum* promastigotes was easily achieved (Yasur-Landau et al., 2017).

Overall, strains isolated from cats, dogs, and humans presented an identical susceptibility to amphotericin B. The range of IC<sub>50</sub> values obtained (129.6-307.5 nM) appeared to be related to that previously reported for *L. infantum* strains isolated from both dogs and humans from Portugal (40,0-250,0 nM; Maia et al., 2013), as well as from dogs from an urban area of Alger (Algeria) (108.2-443.7 nM; Aït-Oudhia et al., 2012). In contrast, IC<sub>50</sub> of studied strains was considerably lower compared to that observed for an *L. infantum/L. major* hybrid (710.0 nM) isolated from an immunocompromised human patient following treatment with antileishmanial drugs, including amphotericin B (Maia et al., 2013). Although amphotericin B seems to be effective against feline strains of *Leishmania*, its use in the treatment of FeL cases should not be equated so as to avoid drug resistance selection to the first option for treatment of human VL due to *L. infantum* in the Old World (WHO, 2010).

Finally, and as far as the resistance to miltefosine was regarded, strain C-2147 presented the highest IC<sub>50</sub> (*i.e.*, 47.7  $\pm$  5.1). Interestingly, values greater than 40  $\mu$ M were recently reported for a naturally miltefosine-resistant strain (*i.e.*, MHOM/FR/2005/LEM5159) (Van Bockstal et al., 2020), and although the existence of a resistance profile among feline strains cannot be formally excluded, it should be carefully

considered. On the one hand, in the study cited above, promastigotes were exposed to miltefosine for an extended period (72 h *vs* 48 h), and the exact  $IC_{50}$  was not provided. Instead, in this study, the  $IC_{50}$  obtained for strain C-2147 was neither significantly different from that calculated for most other feline strains, nor from all strains isolated from dogs and humans. Thus, further studies using the amastigote-macrophage model are needed, as it better reflects the *in vivo* infection scenario (Hefnawy et al., 2017). Nevertheless, miltefosine seems to be a possible option for the medical management of FeL, as recently proposed by Leal et al. (2018).

The feline strain C-6827 was significantly less susceptible to  $Sb^{V}$  than most studied strains, with an IC<sub>50</sub> similar to that calculated for the *L. infantum* H-IMT369, a strain isolated from a human patient following treatment with meglumine antimoniate (a  $Sb^{V}$  based drug; Glucantime) (Maia et al., 2013). However, when the parasites were exposed to the active trivalent form of this compound ( $Sb^{III}$ ) no significant differences were revealed among the studied strains. For antileishmanial activity,  $Sb^{V}$  must be reduced to  $Sb^{III}$ , which is more toxic to the parasites (Ponte-Sucre et al., 2017). This fact was also reflected in this study, where the IC<sub>50</sub> values calculated for  $Sb^{III}$  were approximately 100 times lower than  $Sb^{V}$ , considering identical assay conditions. Thus, these results suggest the *a priori* absence of any resistance for this drug among feline strains. Clinical outcomes corroborate this hypothesis since the use of meglumine antimoniate in FeL cases has commonly resulted in clinical cure (Pennisi et al., 2015; Basso et al., 2016; Pereira et al., 2019).

Both immortalised cell lines and primary cells have long been used as *in vitro* models for studying the infectivity of *L. donovani* complex parasites (Maia et al., 2007; Vanaerschot et al., 2010; Araújo et al., 2020; Mas et al., 2020). Although cell lines appear to be more useful (i.e, easy to use, cost-effective, avoids many ethical objections, unlimited supply of material, and reproducibility results), it is known that biological changes resulting from serial passages may jeopardise their physiological importance (Kaur and Dufour, 2012). For this reason, monocyte-derived primary macrophages were used in the present study. Monocytes were isolated from a mix of peripheral blood collected from heterogeneous donors (*i.e.*, distinct breeds and/or sex and age) to promote a widely genotypic and phenotypic representativity of feline, canine, and human populations. Overall, when compared to those isolated from dogs and humans,

Leishmania strains isolated from cats showed a similar ability to infect feline, canine, and human macrophages. Focusing on feline strains, the percentage of infected cells and the number of amastigotes per infected cell were identical to those calculated for macrophages derived from human peripheral blood when infected with canine and human L. infantum (Maia et al., 2007; Mas et al., 2020). On the other hand, feline macrophages appeared to be permissive not only to strains isolated from cats but also from dogs and humans. These results were not altogether surprising since a previous study using similar assay conditions reported a comparable capacity of canine and human strains to infect distinct macrophage types (Maia et al., 2007). Nevertheless, it is important to highlight that the studied strains were subjected to successive periods of in vitro cultivation. This issue should be addressed in future studies since a high number of *in vitro* passages has been significantly correlated with loss of L. infantum virulence (Moreira et al., 2012). In addition, a divergence between in vitro and in vivo infectivity of L. infantum strains has been occasionally reported (Araújo et al., 2020; Mas et al., 2020). Therefore, further studies will be required to determine whether the reported findings are also validated in vivo in animal models of VL.

Multivariate cluster analysis has frequently been used to provide evidence for or against clustering structure in large data sets (Liao et al., 2016). In the present study, the formation of clusters seemed to be influenced by the over-representativity of strains isolated from cats. However, overall, it appears that feline strains are phenotypically identical to those isolated from dogs and humans.

#### 5. Conclusions

To our knowledge, this is the first study assessing the phenotypic behaviour of feline *L. infantum* strains. A similar growth pattern, response to stress conditions, susceptibility to antileishmanial drugs, and infectivity was shared by strains isolated from cats, dogs, and humans. The findings herein reported provide a starting point for studying the virulence of *Leishmania* parasites of feline origin and contribute to the clarification of the hypothetical role of cats as reservoir hosts of the aetiological agent of zoonotic visceral leishmaniasis. Nevertheless, further epidemiological studies on transmission dynamics should be encouraged to fully establish the status of cats in the maintenance of *L. infantum* foci.

#### Ethics statement

This study was approved by the Ethical Committee of the IHMT (authorisation no. 10.20) as complying with Portuguese legislation for animal protection (Decree-Law no. 113/2013). Consent for blood collection was obtained from volunteers directly or, in the case of animals, from the legal detainer.

### 7. References

- Afrin, F., Khan, I., Hemeg, H.A., 2019. *Leishmania*-host interactions-an epigenetic paradigm. Front. Immunol. 10, 492.
- Aït-Oudhia, K., Gazanion, E., Sereno, D., Oury, B., Dedet, J.P., Pratlong, F., Lachaud, L., 2012. *In vitro* susceptibility to antimonials and amphotericin B of *Leishmania infantum* strains isolated from dogs in a region lacking drug selection pressure. Vet. Parasitol. 187, 386–393.
- Alexandre, J., Sadlova, J., Lestinova, T., Vojtkova, B., Jancarova, M., Podesvova, L., Yurchenko, V., Dantas-Torres, F., Brandão-Filho, S.P., Volf, P., 2020. Experimental infections and co-infections with *Leishmania braziliensis* and *Leishmania infantum* in two sand fly species, *Lutzomyia migonei* and *Lutzomyia longipalpis*. Sci. Rep. 10, 1– 8.
- Araújo, T.F., Calarga, A.P., Zorgi, N.E., Rangel, O., Levy, C.E., Giorgio, S., 2020. Phenotype evaluation of human and canine isolates of *Leishmania infantum*. Comp. Immunol. Microbiol. Infect. Dis. 73, 101551.
- Asfaram, S., Fakhar, M., Teshnizi, S.H., 2019. Is the cat an important reservoir host for visceral leishmaniasis? A systematic review with meta-analysis. J. Venom. Anim. Toxins Incl. Trop. Dis. 25, e20190012.
- Baek, K.H., Piel, L., Rosazza, T., Prina, E., Späth, G.F., No, J.H., 2020. Infectivity and drug susceptibility profiling of different leishmania-host cell combinations. Pathogens 9, 393.
- Bañuls, A.L., Bastien, P., Pomares, C., Arevalo, J., Fisa, R., Hide, M., 2011. Clinical pleiomorphism in human leishmaniases, with special mention of asymptomatic infection. Clin. Microbiol. Infect. 17, 1451–1461.
- Basso, M.A., Marques, C., Santos, M., Duarte, A., Pissarra, H., Carreira, L.M., Gomes, L., Valério-Bolas, A., Tavares, L., Santos-Gomes, G., Pereira da Fonseca, I., 2016. Successful treatment of feline leishmaniosis using a combination of allopurinol and Nmethyl-glucamine antimoniate. J. Feline Med. Surg. Open Reports 2, 205511691663000.
- Burza, S., Croft, S.L., Boelaert, M., 2018. Leishmaniasis. Lancet 392, 951-970.
- Callahan, H.L., Portal, I.F., Bensinger, S.J., Grogl, M., 1996. *Leishmania* spp: Temperature sensitivity of promastigotes *in vitro* as a model for tropism *in vivo*. Exp. Parasitol. 84, 400–409.

- Campino, L., Maia, C., 2018. The role of reservoirs: canine leishmaniasis. In: Ponte-Sucre, A., Padron-Nieves, M., Diaz, E. (Eds.), Drug resistance in *Leishmania* parasites consequences, molecular mechanism and possible treatments. Springer Verlag, Viena, pp. 59–83.
- Cortes, S., Esteves, C., Maurício, I., Maia, C., Cristovão, J.M., Miles, M., Campino, L., 2012. *In vitro* and *in vivo* behaviour of sympatric *Leishmania* (V.) *braziliensis*, *L*. (V.) *peruviana* and their hybrids. Parasitology 139, 191–199.
- Cortes, S., Maurício, I.L., Kuhls, K., Nunes, M., Lopes, C., Marcos, M., Cardoso, L., Schönian, G., Campino, L., 2014. Genetic diversity evaluation on Portuguese *Leishmania infantum* strains by multilocus microsatellite typing. Infect. Genet. Evol. 26, 20–31.
- Cortes, S., Albuquerque-Wendt, A., Maia, C., Carvalho, M., Lima, I.A., de Freitas, L.A.R., Dos-Santos, W.L.C., Campino, L., 2018. Elucidating *in vitro* and *in vivo* phenotypic behaviour of *L. infantum/L. major* natural hybrids. Parasitology 146, 580– 587.
- Dagur, P.K., McCoy, J.P., 2015. Collection, storage, and preparation of human blood cells. Curr. Protoc. Cytom. 2015, 5.1.1-5.1.16.
- Franssen, S.U., Durrant, C., Stark, O., Moser, B., Downing, T., Imamura, H., Dujardin, J.C., Sanders, M.J., Mauricio, I., Miles, M.A., Schnur, L.F., Jaffe, C.L., Nasereddin, A., Schallig, H., Yeo, M., Bhattacharyya, T., Alam, M.Z., Berriman, M., Wirth, T., Schönian, G., Cotton, J.A., 2020. Global genome diversity of the *Leishmania donovani* complex. Elife 9, e51243.
- Gossage, S.M., Rogers, M.E., Bates, P.A., 2003. Two separate growth phases during the development of *Leishmania* in sand flies: implications for understanding the life cycle. Int. J. Parasitol. 33, 1027–1034.
- Gradoni, L., 2018. A brief introduction to leishmaniasis epidemiology. In: Bruschi, F., Gradoni, L. (Eds.), The leishmaniases: old neglected tropical diseases. Springer Verlag, Austria, pp. 1–14.
- Hefnawy, A., Berg, M., Dujardin, J.-C., De Muylder, G., 2017. Exploiting knowledge on *Leishmania* drug resistance to support the quest for new drugs. Trends Parasitol. 33, 162–174.
- Hlavacova, J., Votypka, J., Volf, P., 2013. The effect of temperature on *Leishmania* (Kinetoplastida: Trypanosomatidae) development in sand flies. J. Med. Entomol. 50, 1–4.
- Kaur, G., Dufour, J.M., 2012. Cell lines: valuable tools or useless artifacts. Spermatogenesis 2, 1–5.
- Leal, R.O., Pereira, H., Cartaxeiro, C., Delgado, E., Peleteiro, M. da C., Pereira da Fonseca, I., 2018. Granulomatous rhinitis secondary to feline leishmaniosis: report of an unusual presentation and therapeutic complications. JFMS open reports 4, 2055116918811374.

- Liao, M., Li, Y., Kianifard, F., Obi, E., Arcona, S., 2016. Cluster analysis and its application to healthcare claims data: A study of end-stage renal disease patients who initiated hemodialysis. BMC Nephrol. 17, 25.
- Maia, C., Rolão, N., Nunes, M., Gonçalves, L., Campino, L., 2007. Infectivity of five different types of macrophages by *Leishmania infantum*. Acta Trop. 103, 150–155.
- Maia, C., Nunes, M., Marques, M., Henriques, S., Rolão, N., Campino, L., 2013. In vitro drug susceptibility of *Leishmania infantum* isolated from humans and dogs. Exp. Parasitol. 135, 36–41.
- Maia, C., Ramos, C., Coimbra, M., Cardoso, L., Campino, L., 2015. Prevalence of *Dirofilaria immitis* antigen and antibodies to *Leishmania infantum* in cats from southern Portugal. Parasitol. Int. 64, 154–6.
- Maia, C., Dantas-Torres, F., Campino, L., 2018. Parasite biology: the reservoir hosts. In: Bruschi, F., Gradoni, L. (Eds.), The leishmaniases: old neglected tropical diseases. Springer Verlag, Austria, pp. 79–106.
- Maroco, J., 2014. Cluster Analysis, in: Maroco, J. (Ed.), Statistical Analysis with SPSS Statistics. Report Number, pp. 529–564.
- Mas, A., Martínez-Rodrigo, A., Orden, J.A., Viñals, L.M., Domínguez-Bernal, G., Carrión, J., 2020. A further investigation of the leishmaniosis outbreak in Madrid (Spain): low-infectivity phenotype of the *Leishmania infantum* BOS1FL1 isolate to establish infection in canine cells. Vet. Immunol. Immunopathol. 230, 110148.
- Mideo, N., Reece, S.E., 2012. Plasticity in parasite phenotypes: Evolutionary and ecological implications for disease. Future Microbiol. 7, 17–24.
- Moreira, D., Santarém, N., Loureiro, I., Tavares, J., Silva, A.M., Amorim, A.M., Ouaissi, A., Cordeiro-da-Silva, A., Silvetsre, R. 2012. Impact of continuous axenic cultivation in *Leishmania infantum* virulence. PLoS Negl. Trop. Dis. 6, e1469.
- Pennisi, M.-G., Cardoso, L., Baneth, G., Bourdeau, P., Koutinas, A., Miró, G., Oliva, G., Solano-Gallego, L., 2015. LeishVet update and recommendations on feline leishmaniosis. Parasit. Vectors 8, 302.
- Pereira, A., Valente, J., Parreira, R., Cristovão, J.M.J.M., Azinheira, S., Campino, L., Maia, C., 2019. An unusual case of feline leishmaniosis with involvement of the mammary glands. Top. Companion Anim. Med. 37, 2017–2020.
- Pereira, A., Parreira, R., Cristóvão, J.M., Castelli, G., Bruno, F., Vitale, F., Campino, L., Maia, C., 2020. Phylogenetic insights on *Leishmania* detected in cats as revealed by nucleotide sequence analysis of multiple genetic markers. Infect. Genet. Evol. 77, 104069.
- Ponte-Sucre, A., Gamarro, F., Dujardin, J.C., Barrett, M.P., López-Vélez, R., García-Hernández, R., Pountain, A.W., Mwenechanya, R., Papadopoulou, B., 2017. Drug resistance and treatment failure in leishmaniasis: a 21<sup>st</sup> century challenge. PLoS Negl. Trop. Dis. 11, e0006052.
- Quinnell, R.J., Courtenay, O., 2009. Transmission, reservoir hosts and control of zoonotic visceral leishmaniasis. Parasitology. 136, 1915-1934.

- Serafim, T.D., Figueiredo, A.B., Costa, P.A.C., Marques-da-Silva, E.A., Gonçalves, R., de Moura, S.A.L., Gontijo, N.F., da Silva, S.M., Michalick, M.S.M., Meyer-Fernandes, J.R., de Carvalho, R.P., Uliana, S.R.B., Fietto, J.L.R., Afonso, L.C.C., 2012. *Leishmania* metacyclogenesis is promoted in the absence of purines. PLoS Negl. Trop. Dis. 6, e1833.
- Solano-Gallego, L., Mirá, G., Koutinas, A., Cardoso, L., Pennisi, M.G., Ferrer, L., Bourdeau, P., Oliva, G., Baneth, G., 2011. LeishVet guidelines for the practical management of canine leishmaniosis. Parasites and Vectors 4, 86.
- Spada, E., Perego, R., Vitale, F., Bruno, F., Castelli, G., Tarantola, G., Baggiani, L., Magistrelli, S., Proverbio, D., 2020. Feline *Leishmania* spp. infection in a non-endemic area of Northern Italy. Animals 10, 817.
- Strober, W., 2015. Trypan Blue Exclusion Test of Cell Viability. Curr. Protoc. Immunol. 111, A3.B.1-A3.B.3.
- Van Bockstal, L., Bulté, D., Hendrickx, S., Sadlova, J., Volf, P., Maes, L., Caljon, G., 2020. Impact of clinically acquired miltefosine resistance by *Leishmania infantum* on mouse and sand fly infection. Int. J. Parasitol. Drugs Drug Resist. 13, 16–21.
- Vanaerschot, M., Maes, I., Ouakad, M., Adaui, V., Maes, L., de Doncker, S., Rijal, S., Chappuis, F., Dujardin, J.C., Decuypere, S., 2010. Linking *in vitro* and *in vivo* survival of clinical *Leishmania donovani* strains. PLoS One 5, e12211.
- Volf, P., Volfova, V., 2011. Establishment and maintenance of sand fly colonies. J. Vector Ecol. 36, S1–S9.
- Whitley, E., Ball, J., 2002. Statistics review 1: Presenting and summarising data. Crit. Care. 6, 66-71.
- WHO, 2010. Control of the Leishmaniasis: Report of the Who Expert Committee on the Control of Leishmaniases. WHO Technical Report Series.
- Yasur-Landau, D., Jaffe, C.L., Doron-Faigenboim, A., David, L., Baneth, G., 2017. Induction of allopurinol resistance in *Leishmania infantum* isolated from dogs. PLoS Negl. Trop. Dis. 11, e0005910.
- Zilberstein, D., Shapira, M., 1994. The Role of pH and Temperature in the Development of *Leishmania* parasites. Annu. Rev. Microbiol. 48, 449–470.

## 8. Supplementary data

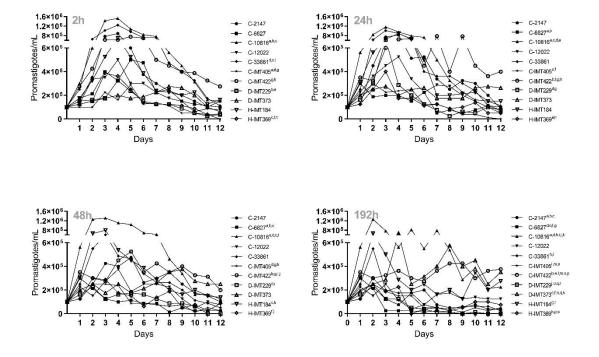

**Supplementary Figure 1.** Promastigotes growth behaviour at 28°C for 2, 24, 48 and 192 h. Results are expressed as median values of four replicates. Superscripted letters represent significant differences (p < 0.05) from the pairwise comparisons. Prefixes C, D and H, refer to strains isolated from cats, dogs, and humans, respectively.

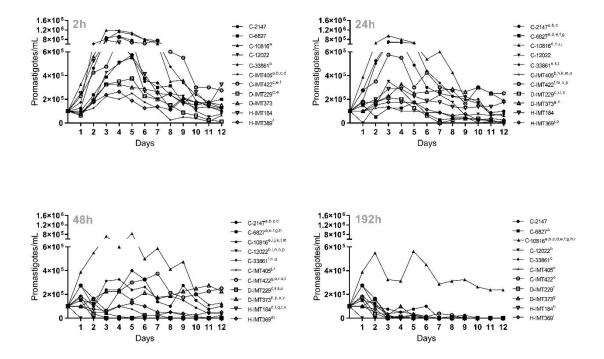

**Supplementary Figure 2.** Promastigotes growth behaviour at 33°C for 2, 24, 48 and 192 h. Results are expressed as median values of four replicates. Superscripted letters represent significant differences (p < 0.05) from the pairwise comparisons. Prefixes C, D and H, refer to strains isolated from cats, dogs, and humans, respectively.

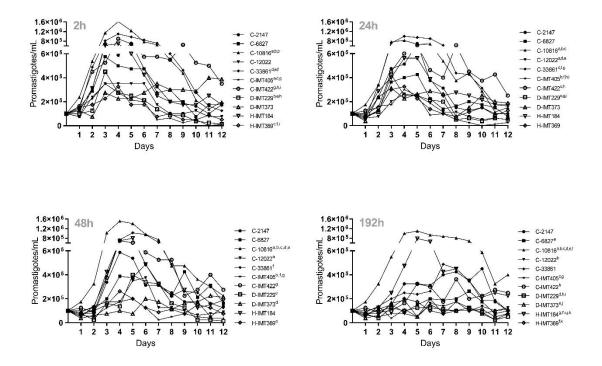

**Supplementary Figure 3.** Promastigotes growth behaviour at 20°C for 2, 24, 48 and 192 h. Results are expressed as median values of four replicates. Superscripted letters represent significant differences (p < 0.05) from the pairwise comparisons. Prefixes C, D and H, refer to strains isolated from cats, dogs, and humans, respectively.

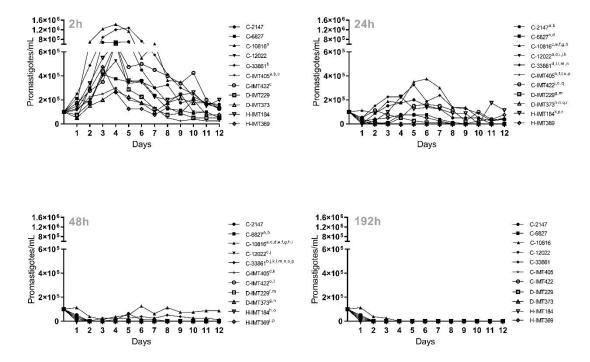

**Supplementary Figure 4.** Promastigotes growth behaviour at 37°C for 2, 24, 48 and 192 h. Results are expressed as median values of four replicates. Superscripted letters represent significant differences (p < 0.05) from the pairwise comparison. Prefixes C, D and H, refer to strains isolated from cats, dogs, and humans, respectively.

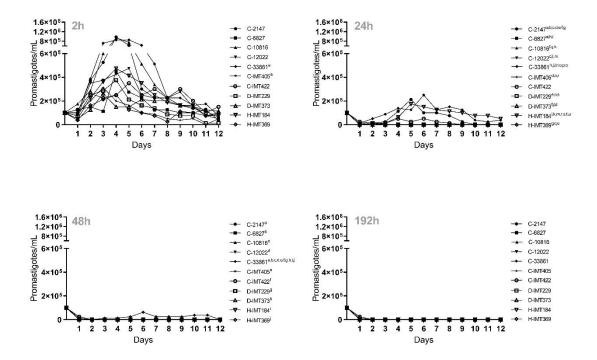

**Supplementary Figure 5.** Promastigotes growth behaviour at 40°C for 2, 24, 48 and 192 h. Results are expressed as median values of four replicates. Superscripted letters represent significant differences (p < 0.05) from the pairwise comparison. Prefixes C, D and H, refer to strains isolated from cats, dogs, and humans, respectively.

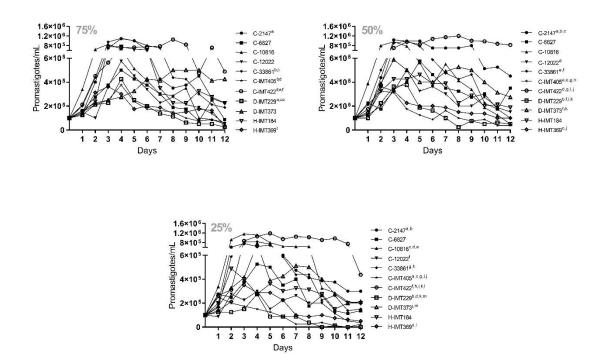

**Supplementary Figure 6**. Effect of nutrient depletion on promastigotes growth behaviour. The percentage of complete RPMI-1640 medium used (v/v) is indicated in each graph's upper left corner. Results are expressed as median values of four replicates. Superscripted letters represent significant differences (p < 0.05) from the pairwise comparison. Prefixes C, D and H, refer to strains isolated from cats, dogs, and humans, respectively.

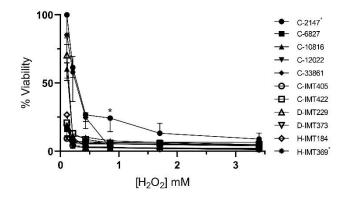

**Supplementary Figure 7.** Parasite viability (%) of the feline, canine, and human *L infantum* strains exposed to hydrogen peroxide (H<sub>2</sub>O<sub>2</sub>). Results are expressed as median values and interquartile range (Q1-Q3) of four replicates and three independent assays. \* Statistically significant difference (p < 0.05) revealed after pairwise comparison. Prefixes C, D and H, refer to strains isolated from cats, dogs, and humans, respectively.

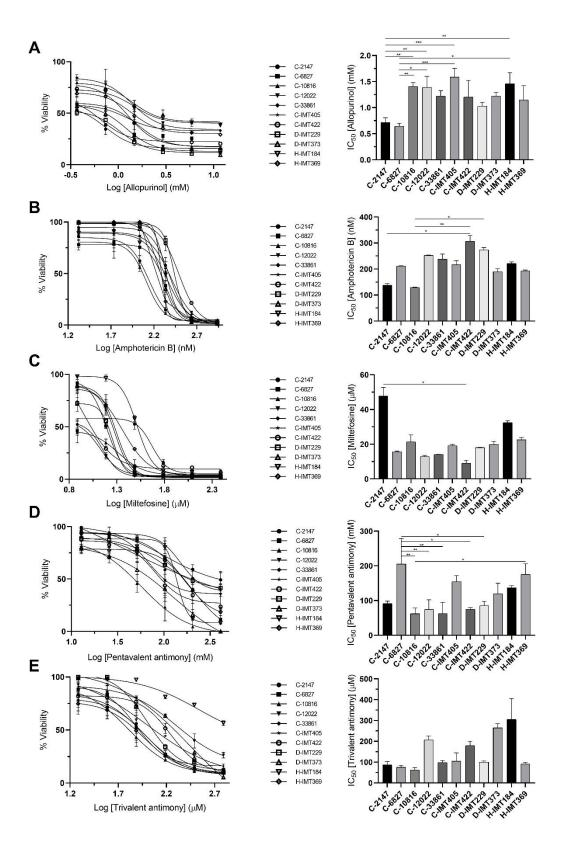

**Supplementary Figure 8.** Parasite viability (%) and IC<sub>50</sub> values for antileishmanial drugs in susceptibility assays with the feline, canine, and human *L. infantum* strains. Results are expressed as mean values and standard deviation of four replicates and three independent assays. A, allopurinol; B, amphotericin B; C, miltefosine; D, pentavalent antimony; E, trivalent antimony. \* p < 0.05; \*\* p < 0.01; \*\*\* p < 0.001. Prefixes C, D and H, refer to strains isolated from cats, dogs, and humans, respectively.

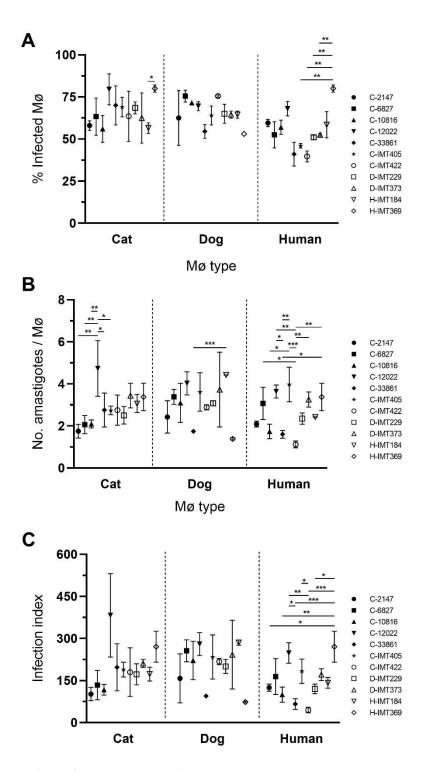

**Supplementary Figure 9.** *Ex vivo* infectivity of the feline, canine, and human *L. infantum* strains assessed using distinct monocyte-derived primary macrophages. The percentage of infected cells (A) and the number of parasites per infected cell (B) were shown. The infection index was determined by multiplying the individual data from (A) by (B). Results are expressed as mean values and standard deviation of two replicates and two independent assays. \* p < 0.05; \*\* p < 0.01; \*\*\* p < 0.001. Prefixes C, D and H, refer to strains isolated from cats, dogs, and humans, respectively.

## **CHAPTER 6**

General discussion and conclusions

This doctoral project was developed around a focal question: <u>What is the role of</u> <u>domestic cats in the epidemiology of zoonotic leishmaniosis?</u>

Zoonotic leishmaniosis caused by *L. infantum* is a severe vector-borne disease affecting humans and other mammals worldwide. Disease control requires an integrated "One Health" approach in which identifying key reservoir hosts is crucial. In this context, dogs have attracted most research interests for years due to their *status* as primary domestic reservoir hosts for human infection by *L. infantum*. Nevertheless, there is accumulating evidence that other mammals than dogs may also have a relevant role in maintaining this zoonotic species in domestic and peridomestic environments (Cardoso *et al.*, 2021). Among domestic mammals, cats are considered the most probable additional reservoir hosts of *L. infantum* (Asfaram, Fakhar & Teshnizi, 2019). Despite the increasing trend to regard cats as more than an occasional source of infection, there are several criteria that, according to the WHO (2010), must be fulfilled to incriminate a mammal species as a reservoir host of *Leishmania* spp.:

## "A reservoir host is likely to be sufficiently abundant and long-lived to provide a significant food source for sand flies."

Following dogs, cats are the second most popular animals owned as pets worldwide (GfK, 2016) and are often present in areas where the peridomestic and domestic transmission cycles of the parasite occur (Maia *et al.*, 2010; Iatta *et al.*, 2019; Rocha *et al.*, 2019). Also, these felids are among the blood-feeding preferences of phlebotomine sand flies in endemic areas of zoonotic leishmaniosis caused by *L. infantum* (Abbate *et al.*, 2020).

#### "Intense host-sand fly contact is necessary."

In this thesis (**Chapter 2**), the cats' exposure to phlebotomine sand flies was assessed for the first time by quantifying specific IgG antibodies against *P. perniciosus* saliva. This approach has been proven to be a reliable way to monitor vector exposure in natural dog populations in endemic areas (Velez *et al.*, 2018; Maia *et al.*, 2020). About half of sampled cats showed antibodies to *P. perniciosus* saliva, which strongly suggests that cats in endemic foci have intense contact with the principal vector species of *L*.

infantum in the Western Mediterranean region. Moreover, the detection of antibodies to P. perniciosus saliva was significantly higher in adult cats suggesting a recurrent and accumulative exposure to L. infantum vectors. Nevertheless, feline antibodies to saliva seem to be relatively short-living. This conclusion is based on the association between IgG positive and sampling period, with cats during phlebotomine sand fly activity showing significantly higher levels of antibodies to P. perniciosus saliva than during winter months. Similar observations have been reported in dogs from endemic areas (Kostalova et al., 2015; Velez et al., 2018; Maia et al., 2020). However, further longitudinal studies in cat populations are needed to provide solid evidence about the seasonal dynamics of feline antibody response to vectors and correlation type between antibody production and the number of phlebotomine sand fly bites. Also, the ability of repellents licenced for use in cats to reduces the frequency of *P. perniciosus* bites and subsequently L. infantum infection should be addressed in future works. In the present study, it was concluded that infected cats are frequently exposed to phlebotomine sand fly bites. Recent research has demonstrated that the treatment of dogs with isoxazolines might be a powerful strategy to control zoonotic vector-borne diseases such as leishmaniosis (Miglianico et al., 2018; Bongiorno et al., 2020; Queiroga et al., 2020). Considering that, cats may be a source of infection to proven vectors of L. infantum (Maroli et al., 2007; da Silva et al., 2010; Mendonça et al., 2020), it is relevant to assess if the use of isoxazolines in these felids reduces pool-infected vectors in endemic areas of zoonotic leishmaniosis.

# "The proportion of individuals that become infected during their lifetime is usually considerable."

Still, in **Chapter 2**, the propotion of infected cats in endemic foci was estimated using serological and molecular tests. Based on the combined results, approximately seven out of every 100 cats sampled were infected by, or had been exposed to, *Leishmania* parasites. This proportion was similar to those obtained in the most extensive epidemiological survey performed in cats in Portugal so far (Maia *et al.*, 2014). However, the proportion of feline *Leishmania* infection in endemic countries, including Portugal, is widely variable [from 0 to >70 %; (Baneth *et al.*, 2020; Neves *et al.*, 2020)] and appears to be influenced by heterogeneity/performance of diagnostic methodologies (mainly cut-off, target gene and sample used for testing) and sampling bias (Cardoso *et al.*, 2021).

Sampling bias was, undoubtfully, a limitation of the current study as feline samples were obtained by convenience, which compromised the extrapolation of results to the target population (*i.e.*, which means that results cannot extrapolated to cats in endemic foci). Therefore, large-scale longitudinal studies using sampling methods based on the probability theory and different diagnostic tests (*i.e.*, molecular and serological) should be used to determine the true prevalence and incidence of feline *Leishmania* infection in endemic foci.

## "Parasites should be available in the skin or the blood in sufficient numbers to be taken up by a sand fly."

The results herein reported (Chapter 2) suggest that Leishmania parasites are relatively common in the peripheral blood of cats (i.e., an conclusion made by the detection of *Leishmania* DNA using PCR tests), including those without clinical signs compatible with leishmaniosis. Indeed, L. infantum DNA has been frequently found in the blood and skin of cats in endemic areas (Maia et al., 2010; Chatzis et al., 2014; Marcondes et al., 2018). Nevertheless, xenodiagnosis and parasite culture are the most reliable mehtods to confirm whether mammals harbour parasites and that the protozoa are viable (Paltrinieri et al., 2016). Unfortunately, none of the blood samples incubated on Novy-MacNeal-Nicolle medium led to the isolation of viable parasites, here which were only identified in cultures of lymph node biopsies from a cat with clinical leishmaniosis. However, there seems to be no doubt that domestic cats harbour parasites in the skin and blood in sufficient numbers to infect vectors due to the following reasons: (i) Leishmania infantum has been isolated from different biological samples of feline origin, including blood (Pocholle et al., 2012) and skin (Poli et al., 2002; Basso et al., 2016); and (ii) it has been demonstrated that naturally infected cats are infectious to proven vectors of L. infantum in both the New and Old Worlds (Maroli et al., 2007; da Silva et al., 2010; Mendonça et al., 2020).

"The course of infection in a reservoir host should be long enough and the infection should be sufficiently non-pathogenic to allow the parasites to survive any non-transmission season."

In this thesis (**Chapter 3**), the clinical and parasitological follow-up of a naturally infected cat was described. Unfortunately, most screened animals were strays, which

severely compromised the objective of monitoring the course of Leishmania infection in cats. In the remaining cases (i.e., non-stray cats which tested positive for Leishmania DNA or antibodies during the screening phase), there was a lack of compliance by owners or the animals died and were excluded. The exception was an adult cat with clinical leishmaniosis and concurrent regressive FeLV infection, which was continuously followed over a year. Only a small percentage of infected cats develop clinical disease, which is frequently associated with impaired immunocompetence due to concomitant infectious, debilitating diseases or immunosuppressive therapies (Pennisi & Persichetti, 2018). In the followed case, a chronic and insidious pattern of infection was identified, and for the first time, the presence of parasites in cats' inflammatory breast fluid was reported. Allopurinol monotherapy had an unsuccessful outcome, but when combined with meglumine antimoniate resulted in clinical remission. Also, the cat remained seropositive, but no Leishmania DNA was found in blood samples six months after the end of the combined treatment. Nevertheless, it has been demonstrated in previous studies that Leishmania parasites might persist in treated cats (Pocholle et al., 2012; Pimenta et al., 2015; Attipa et al., 2017), suggesting that treatment may lead to clinical cure but may not eliminate the infection, as seen in dogs. Moreover, the development of acute fatal systemic disease in cats has been reported in rare cases, which may indicate that even in sick cats, the infection is sufficiently non-pathogenic to ensure parasite survival during long periods in the host.

#### "The parasites in reservoir hosts must be the same as those in humans."

In this thesis (**Chapter 4**), it was demonstrated (using a MLST-based approach) that strains isolated from cats were genetically similar to those of *L. infantum* isolated from humans (accidental hosts), dogs (proven primary reservoirs), and *P. ariasi* and *P. perniciosus* (proven vectors). However, the monophyly of *L. donovani* and *L. infantum* was not consistently revealed, and thereby feline strains could only be identified as *L. donovani* sensu lato. Indeed, this species complex has been the subject of controversy in recent decades due to several taxonomic inconsistencies, that included the description of *L. archibaldi* and *L. chagasi* as separate species from *L. donovani* and *L. infantum*, respectively (Maurício, 2018). Moreover, there is evidence confirming the occurrence of genetic recombination within the *L. donovani* complex (Rogozin *et al.*, 2020). Consequently, no markers have been found that can provide unambiguous identification

of any species within the *L. donovani* complex. Thus, for diagnosis purposes and epidemiological studies, Maurício (2018) suggested that it may be more helpful to recognise this complex as a single species, *L. donovani*. However, Franssen *et al.* (2020) analysed the whole-genome of 151 *L. donovani* complex strains recently and demonstrated that *L. infantum* and *L. donovani* are not, in fact, synonymous species. However, the same authors confirmed the existence of highly divergent *L. donovani* complex strains whose identity at the species level is debatable (Franssen *et al.*, 2020). Therefore, a high-resolution view of the entire genome of *Leishmania* strains isolated from cats needs to be delivered by future works.

The detection of DNA of *L. major* and putative *L. major/L. donovani* complex hybrid parasites among screened cats was an unexpected finding which reinforces their possible circulation in Southern Europe (Ravel *et al.*, 2006; Campino *et al.*, 2013), bringing new challenges for futures epidemiological studies.

Since ecological interactions shape parasite traits (Mideo & Reece, 2012), the phenotypic profile of genetically defined *L. donovani* s.l. strains isolated from cats was also characterised (**Chapter 5**). Overall, feline strains showed similar behaviour to *L. infantum* strains isolated from humans and dogs under optimal and stressed growth conditions as well as exposure to drugs. Moreover, it was also demonstrated that parasite strains isolated from cats can infect different types of macrophages (*i.e.*, of canine, feline, and human origin) in an identical way to those isolated from dogs and humans. Additionally, feline macrophages were found to be permissive not only to strains isolated from cats but also to strains isolated from dogs and humans. Some statistically significant differences were observed between the studied strains using different assays, but none of them suggested any specific features associated with parasites isolated from cats. As a result, it can be deduced that *L. infantum* strains isolated from cats, dogs and humans share similar phenotypes.

The absence of *in vivo* studies should be regarded as a limitation of the current study. This type of studies is useful to provide deeper knowledge about infectivity of *Leishmania* strains (Cortes *et al.*, 2018; Araújo *et al.*, 2020; Mas *et al.*, 2020). Furthermore, epigenetic changes are also associated with *Leishmania* phenotypic variation (Kamhawi & Serafim, 2020). Therefore, future studies should be performed to

elucidate *in vivo* behaviour of *L. infantum* strains isolated from cats as well as to uncovered possible epigenetic mechanisms underlying infection by these parasites.

By integrating knowledge at different levels (*i.e.*, epidemiological, molecular, experimental, and clinical data) it can be concluded that cats fulfilled all criteria to be recognised as reservoir hosts.

In addition, new insights into the diagnosis and prevention of feline *Leishmania* infection are provided in this doctoral thesis, through the development of a pioneering diagnostic algorithm for clinical decision support and establishment of a set of prevention guidelines.

Although crucial issues concerning the role of cats in the epidemiology of zoonotic leishmaniosis were settled in this thesis, there are still some outstanding questions that will need to be addressed in the future:

- How often are cats in endemic foci bitten by phlebotomine sand flies?
- What is the true proportion of cats infected with *L. infantum* in endemic foci?
- Can cats ensure parasite transmission in the absence of dogs in endemic areas where both hosts occur sympatrically?
- Can the proportion of new human and animal cases of *L. infantum* in endemic foci owed to transmission from cats be determined?
- Can cats coinfected with *L. infantum* and FIV be more infectious to proven vectors and contribute to transmission as "super-spreaders" in endemic foci?
- Do cats treated with anti-leishmanial drugs remain infectious to phlebotomine sand flies?
- In cats, can isoxazolines reduce pool-infected vectors in endemic foci?
- What is the impact of stray populations of cats on the spread of zoonotic leishmaniosis?
- Can Leishmania infection in cats be transmitted by non-vectorial ways?
- Can markers be developed to assess resistance and susceptibility of cats to leishmaniosis?
- Do *L. infantum* strains isolated from cats display the same genetic composition of those isolated from humans, dogs, and phlebotomine sand flies?
- How does the immune system of cats respond to *Leishmania* infection?
- What is the *in vivo* infectivity and virulence of *L. infantum* strains isolated from cats?
- Which factors are associated with feline leishmaniosis susceptibility, resistance, and severity?
- Can a vaccine be developed to avoid feline leishmaniosis and block transmission from cats?

## 2. References

- Abbate, J.M., Maia, C., Pereira, A., Arfuso, F., *et al.* (2020) Identification of trypanosomatids and blood feeding preferences of phlebotomine sand fly species common in Sicily, Southern Italy. *PLoS ONE*. 15 (3), 1–16.
- Araújo, T.F., Calarga, A.P., Zorgi, N.E., Rangel, O., et al. (2020) Phenotype evaluation of human and canine isolates of *Leishmania infantum*. Comparative Immunology, Microbiology and Infectious Diseases. 73, 101551.
- Asfaram, S., Fakhar, M. & Teshnizi, S.H. (2019) Is the cat an important reservoir host for visceral leishmaniasis? A systematic review with meta-analysis. *Journal of Venomous Animals and Toxins Including Tropical Diseases*. 25, e20190012.
- Attipa, C., Neofytou, K., Yiapanis, C., Martínez-Orellana, P., et al. (2017) Follow-up monitoring in a cat with leishmaniosis and coinfections with *Hepatozoon felis* and ' *Candidatus* Mycoplasma haemominutum'. *Journal of Feline Medicine and Surgery Open Reports*. 3 (2), 205511691774045.
- Baneth, G., Nachum-Biala, Y., Zuberi, A., Zipori-Barki, N., et al. (2020) Leishmania infection in cats and dogs housed together in an animal shelter reveals a higher parasite load in infected dogs despite a greater seroprevalence among cats. Parasites and Vectors. 13 (1), 115.
- Basso, M.A., Marques, C., Santos, M., Duarte, A., et al. (2016) Successful treatment of feline leishmaniosis using a combination of allopurinol and N-methyl-glucamine antimoniate. *Journal of Feline Medicine and Surgery Open Reports*. 2 (1), 205511691663000.
- Bongiorno, G., Meyer, L., Evans, A., Lekouch, N., *et al.* (2020) A single oral dose of fluralaner (Bravecto®) in dogs rapidly kills 100% of blood-fed *Phlebotomus perniciosus*, a main visceral leishmaniasis vector, for at least 1 month after treatment. *Medical and Veterinary Entomology*. 34 (2), 240–243.
- Campino, L., Cortes, S., Dionísio, L., Neto, L., et al. (2013) The first detection of Leishmania major in naturally infected Sergentomyia minuta in Portugal. Memorias do Instituto Oswaldo Cruz. 108 (4), 516–518.
- Cardoso, L., Schallig, H., Persichetti, M.F. & Pennisi, M.G. (2021) New epidemiological aspects of animal leishmaniosis in europe: the role of vertebrate hosts other than dogs. *Pathogens*. 10 (3), 307.
- Chatzis, M.K., Andreadou, M., Leontides, L., Kasabalis, D., *et al.* (2014) Cytological and molecular detection of *Leishmania infantum* in different tissues of clinically normal and sick cats. *Veterinary Parasitology*. 202 (3–4), 217–225.
- Cortes, S., Albuquerque-Wendt, A., Maia, C., Carvalho, M., et al. (2018) Elucidating in vitro and in vivo phenotypic behaviour of *L. infantum/L. major* natural hybrids. *Parasitology*. 146 (5), 580–587.
- Franssen, S.U., Durrant, C., Stark, O., Moser, B., *et al.* (2020) Global genome diversity of the *Leishmania donovani* complex. *eLife*. 9, e51243.

- GfK (2016) *Pet ownership*. Available from: https://cdn2.hubspot.net/hubfs/2405078/cmspdfs/fileadmin/user\_upload/country\_one\_pager/nl/documents/global-gfk-survey\_petownership\_2016.pdf [Accessed: 12 April 2021].
- Iatta, R., Furlanello, T., Colella, V., Tarallo, V.D., et al. (2019) A nationwide survey of Leishmania infantum infection in cats and associated risk factors in Italy. PLoS Neglected Tropical Diseases. 13 (7), e0007594.
- Kamhawi, S. & Serafim, T.D. (2020) *Leishmania*: a maestro in epigenetic manipulation of macrophage inflammasomes. *Trends in Parasitology*. 36 (6), 498–501.
- Kostalova, T., Lestinova, T., Sumova, P., Vlkova, M., et al. (2015) Canine antibodies against salivary recombinant proteins of *Phlebotomus perniciosus*: a longitudinal study in an endemic focus of canine leishmaniasis. *PLOS Neglected Tropical Diseases*. 9 (6), e0003855.
- Maia, C., Gomes, J., Cristóvão, J., Nunes, M., et al. (2010) Feline Leishmania infection in a canine leishmaniasis endemic region, Portugal. Veterinary parasitology. 174 (3– 4), 336–340.
- Maia, C., Ramos, C., Coimbra, M., Bastos, F., *et al.* (2014) Bacterial and protozoal agents of feline vector-borne diseases in domestic and stray cats from southern Portugal. *Parasites and Vectors*. 7 (1), 115.
- Maia, C., Cristóvão, J., Pereira, A., Kostalova, T., *et al.* (2020) Monitoring *Leishmania* infection and exposure to *Phlebotomus perniciosus* using minimal and non-invasive canine samples. *Parasites & Vectors.* 13 (1), 119.
- Marcondes, M., Hirata, K.Y., Vides, J.P., Sobrinho, L.S.V., *et al.* (2018) Infection by *Mycoplasma* spp., feline immunodeficiency virus and feline leukemia virus in cats from an area endemic for visceral leishmaniasis. *Parasites and Vectors*. 11 (1), 131.
- Maroli, M., Pennisi, M.G., Di Muccio, T., Khoury, C., et al. (2007) Infection of sandflies by a cat naturally infected with *Leishmania infantum*. Veterinary Parasitology. 145 (3–4), 357–360.
- Mas, A., Martínez-Rodrigo, A., Orden, J.A., Viñals, L.M., et al. (2020) A further investigation of the leishmaniosis outbreak in Madrid (Spain): low-infectivity phenotype of the Leishmania infantum BOS1FL1 isolate to establish infection in canine cells. Veterinary Immunology and Immunopathology. 230, 110148.
- Maurício, I. (2018) Leishmania taxonomy. In: F Bruschi & L Gradoni (eds.). *The leishmaniases: old neglected tropical diseases*. Austria, Springer Verlag. pp. 15–30.
- Mendonça, I.L. de, Batista, J.F., Lopes, K.S.P. do P., Magalhães Neto, F. das C.R., et al. (2020) Infection of *Lutzomyia longipalpis* in cats infected with *Leishmania infantum*. *Veterinary Parasitology*. 280, 109058.
- Mideo, N. & Reece, S.E. (2012) Plasticity in parasite phenotypes: Evolutionary and ecological implications for disease. *Future Microbiology*. 7 (1), 17–24.

- Miglianico, M., Eldering, M., Slater, H., Ferguson, N., *et al.* (2018) Repurposing isoxazoline veterinary drugs for control of vector-borne human diseases. *Proceedings of the National Academy of Sciences of the United States of America*. 115 (29), E6920–6926.
- Neves, M., Lopes, A.P., Martins, C., Fino, R., *et al.* (2020) Survey of *Dirofilaria immitis* antigen and antibodies to *Leishmania infantum* and *Toxoplasma gondii* in cats from Madeira Island, Portugal. *Parasites and Vectors*. 13 (1), 117.
- Paltrinieri, S., Gradoni, L., Roura, X., Zatelli, A., *et al.* (2016) Laboratory tests for diagnosing and monitoring canine leishmaniasis. *Veterinary Clinical Pathology*. 45 (4), 552–578.
- Pennisi, M.G. & Persichetti, M.F. (2018) Feline leishmaniosis: is the cat a small dog? *Veterinary Parasitology*. 251, 131–137.
- Pimenta, P., Alves-Pimenta, S., Barros, J., Barbosa, P., et al. (2015) Feline leishmaniosis in Portugal: 3 cases (year 2014). Veterinary Parasitology: Regional Studies and Reports. 1–2, 65–69.
- Pocholle, E., Reyes-Gomez, E., Giacomo, A., Delaunay, P., *et al.* (2012) A case of feline leishmaniasis in the south of France. *Parasite*. 19 (1), 77–80.
- Poli, A., Abramo, F., Barsotti, P., Leva, S., *et al.* (2002) Feline leishmaniosis due to *Leishmania infantum* in Italy. *Veterinary Parasitology*. 106 (3), 181–191.
- Queiroga, T.B.D., Ferreira, H.R.P., dos Santos, W.V., de Assis, A.B.L., *et al.* (2020) Fluralaner (Bravecto®) induces long-term mortality of *Lutzomyia longipalpis* after a blood meal in treated dogs. *Parasites and Vectors*. 13 (1), 609.
- Ravel, C., Cortes, S., Pratlong, F., Morio, F., *et al.* (2006) First report of genetic hybrids between two very divergent *Leishmania* species: *Leishmania infantum* and *Leishmania major*. *International Journal for Parasitology*. 36 (13), 1383–1388.
- Rocha, A.V.V.O., Moreno, B.F.S., Cabral, A.D., Louzeiro, N.M., et al. (2019) Diagnosis and epidemiology of *Leishmania infantum* in domestic cats in an endemic area of the Amazon region, Brazil. *Veterinary Parasitology*. 273, 80–85.
- Rogozin, I.B., Charyyeva, A., Sidorenko, I.A., Babenko, V.N., *et al.* (2020) Frequent recombination events in *Leishmania donovani*: mining population data. *Pathogens*. 9 (7), 1–12.
- da Silva, S.M., Rabelo, P.F.B., Gontijo, N. de F., Ribeiro, R.R., *et al.* (2010) First report of infection of *Lutzomyia longipalpis* by *Leishmania (Leishmania) infantum* from a naturally infected cat of Brazil. *Veterinary Parasitology*. 174 (1–2), 150–154.
- Velez, R., Spitzova, T., Domenech, E., Willen, L., et al. (2018) Seasonal dynamics of canine antibody response to *Phlebotomus perniciosus* saliva in an endemic area of *Leishmania infantum. Parasites & vectors.* 11 (1), 545.
- WHO (2010) Control of the Leishmaniasis: Report of the WHO Expert Committee on the Control of Leishmaniases.. WHO Technical Report Series.