

Universidade Federal do Rio Grande Do Sul
Faculdade de Medicina
Programa de Pós-Graduação em Ciências Médicas: Endocrinologia

Marta Amaro da Silveira Duval

Papel da calcitonina pós-operatória no manejo do carcinoma medular de tireoide.

Porto Alegre
2021

Marta Amaro da Silveira Duval

Papel da calcitonina pós-operatória no manejo do carcinoma medular de tireoide.

Tese de Doutorado apresentada ao Programa de Pós-Graduação em Ciências Médicas: Endocrinologia da Universidade Federal do Rio Grande do Sul como requisito parcial para obtenção do título de Doutor em Endocrinologia.

Orientadora: Prof. Dr. Ana Luiza Maia

**Porto Alegre
2021**

CIP - Catalogação na Publicação

Duval, Marta Amaro da Silveira
Papel da calcitonina pós-operatória no manejo do
carcinoma medular de tireoide. / Marta Amaro da
Silveira Duval. -- 2021.
21 f.
Orientadora: Ana Luiza da Silva Maia.

Tese (Doutorado) -- Universidade Federal do Rio
Grande do Sul, Faculdade de Medicina, Programa de
Pós-Graduação em Ciências Médicas: Endocrinologia,
Porto Alegre, BR-RS, 2021.

1. Carcinoma Medular de Tireoide. 2. Calcitonina
pós-operatória indetectável como um preditor de
sobrevida livre de doença no CMT. I. Maia, Ana Luiza
da Silva, orient. II. Título.

AGRADECIMENTOS

À minha orientadora, Profa. Dra. Ana Luiza Maia, por ter contribuído muito para o meu crescimento profissional. Agradeço também a dedicação e todas as palavras de apoio, incentivo e amizade.

Aos colegas e amigos do Grupo de Tireoide, pela grande parceria, disponibilidade, colaboração e por todos os momentos compartilhados.

Aos meus pais, Gastão Fernandes Duval Neto e Maria da Graça Amaro da Silveira Duval, e aos meus irmãos, Fábio, Flávia e Priscila, por terem sempre me apoiado e serem os responsáveis pela minha criação e por muitas das minhas escolhas.

Ao meu esposo, Juliano Spada, por toda compreensão e apoio incondicional, me dando a segurança necessária para que eu pudesse realizar este trabalho.

Às minhas filhas, Clara e Marina, que chegaram durante o desenvolvimento deste trabalho e participaram ativamente desta etapa, me trazendo grande felicidade e uma enorme motivação para buscar e realizar os meus sonhos.

Esta Tese de Doutorado segue o formato proposto pelo Programa de Pós-Graduação em Ciências Médicas: Endocrinologia, Faculdade de Medicina, Universidade Federal do Rio Grande do Sul, sendo apresentada na forma de dois manuscritos sobre o tema da tese:

- Artigo de revisão: Medullary thyroid carcinoma beyond surgery: advances, challenges, and perspectives.

Lucieli Ceolin; Marta Amaro da Silveira Duval; Antônio Felipe Benini; Carla Vaz Ferreira and Ana Luiza Maia.

Endocrine-Related Cancer. v.26, p.499 - 518, 2019. Impact factor: 4.8.

- Artigo original: Undetectable postoperative calcitonin is a strong predictor of long-term disease-free survival in medullary thyroid carcinoma.

Marta Amaro da Silveira Duval; André Borsatto Zanella; Laura Marmitt; José Miguel Dora; Mateus Espíndola; Antonio Felipe Benini; Marli Viapiana Camelier; Daniel Bulzico; Fernanda Accioly de Andrade; Paulo Alonso Alves Júnior; Rossana Corbo; Fernanda Vaisman; Rafael Selbach Scheffel; Ana Luiza Maia.

Dados preliminares do artigo original da presente tese foram apresentados nos seguintes eventos científicos:

- XIX Encontro Brasileiro de Tireoide, 2020, Goiania/GO

Undetectable postoperative calcitonin as a prognostic marker for long term disease-free survival in MTC patients: A cohort analysis.

Trabalho vencedor do Prêmio Jovem Cientista (Apresentação oral)

- 13 Congresso de Endocrinologia e Metabologia da Região Sul, 2019, Gramado/RS.

Avaliação da calcitonina pós-operatória indetectável com preditor de cura em pacientes com carcinoma medular de tireoide.

- XVIII Encontro Brasileiro de Tireoide, 2018, Campos do Jordão/SP

Calcitonina pós-operatória como fator prognóstico em pacientes com carcinoma medular de tireoide.

- ENDO 2018, Chicago/EUA.

Postoperative Calcitonin As Prognostic Factor In Medullary Thyroid Cancer

Além dos artigos já citados, ao longo do período do doutorado foram desenvolvidos os seguintes trabalhos:

- Tratamento do Carcinoma Medular de Tireoide. Marta Amaro da Silveira Duval e Ana Luiza Maia. Endocrinologia Clínica, sétima edição, Lucio Vilar, 2021.
- Laura Marmitt, Marta A. D. S. Duval, André B. Zanella, Carla V. Ferreira, Antônio F. Benini, Marli V. Camelier, Lucieli Ceolin, Ana Luiza S. Maia. Impacto do rastreamento genético em crianças e adolescentes com neoplasia endócrina múltipla tipo 2: vinte anos de experiência de um centro de referência. 13 Congresso de Endocrinologia e Metabologia da Região Sul, 2019, Gramado/RS.
- Duval MADS, Zanella AB, Cristo AP, Faccin CS, Graudenz MS, Maia AL. Impact of Serum TSH and Anti-Thyroglobulin Antibody Levels on Lymph Node Fine-Needle Aspiration Thyroglobulin Measurements in Differentiated Thyroid Carcinoma Patients. European Thyroid Journal, v. 6, p. 292-297, 2017.

LISTA DE ABREVIATURAS E SIGLAS

| | |
|---------|---|
| ARTN | Artemin |
| CA 19.9 | Carbohydrate Antigen |
| CEA | Carcinoembryonic Antigen |
| CLA | Cutaneous Lichen Amyloidosis |
| C-MET | Hepatocyte Growth Factor |
| DRS | Dynamic Risk Stratification |
| DT | Doubling Time |
| EBRT | External Beam Radiation Therapy |
| FMTC | Familial Medullary Thyroid Carcinoma |
| FNA | Fine Needle Aspiration |
| GDNF | Glial Cell Line Derived Neurotrophic Factor |
| HCPA | Hospital de Clínicas de Porto Alegre |
| HD | Hirschsprung's Disease |
| HGF | Hepatocyte Growth Factor |
| HPT | Hyperparathyroidism |
| INCA | Brazilian National Cancer Institute |
| LD | Linkage Disequilibrium |
| LN | Lymph Node |
| MEN2 | Multiple Endocrine Neoplasia Type 2 |
| MKI | Multikinase Inhibitors |
| MTC | Medullary Thyroid Cancer |
| NRTN | Neurturin |

| | |
|-------|---|
| OS | Overall Survival |
| ORR | Objective Response Rate |
| PDK1 | Pyruvate Dehydrogenase Kinase Isozyme 1 |
| PDL1 | Programmed Death Ligand 1 |
| PFS | Progression-free Survival |
| PHEO | Pheochromocytoma |
| POCal | Postoperative Calcitonin |
| PSPN | Persephin |
| RET | REarranged during Transfection |
| ROC | Receiver Operating Characteristic |
| TKI | Tyrosine Kinase Inhibitors |
| TSH | Thyrotropin |
| US | Ultrasound |
| VEGF | Vascular Endothelial Growth Factor |

SUMÁRIO

| | |
|--|----|
| PARTE I - Medullary thyroid carcinoma beyond surgery: advances, challenges, and perspectives. | 10 |
| PARTE II - Undetectable postoperative calcitonin is a strong predictor of long-term disease-free survival in medullary thyroid carcinoma..... | 31 |
| CONSIDERAÇÕES FINAIS | 62 |

Parte I

MEDULLARY THYROID CARCINOMA BEYOND SURGERY: ADVANCES, CHALLENGES, AND PERSPECTIVES

Artigo publicado no Endocrine-Related Cancer 2019, 26:499 - 518.

Medullary Thyroid Carcinoma beyond Surgery: Advances, Challenges, and Perspectives.

Lucieli Ceolin, Marta Amaro da Silveira Duval, Antônio Felipe Benini, Carla Vaz Ferreira, Ana Luiza Maia

Thyroid Unit, Endocrine Division, Hospital de Clínicas de Porto Alegre, Universidade Federal do Rio Grande do Sul, Porto Alegre, RS, Brasil.

Running Title: Medullary thyroid carcinoma beyond surgery

Keywords: Medullary thyroid cancer, tyrosine kinase inhibitor, molecular target therapy

Correspondence: Prof. Ana Luiza Maia

Thyroid Unit, Endocrinology Division

Hospital de Clínicas de Porto Alegre

Rua Ramiro Barcelos, 2350

CEP 90035-003 – Porto Alegre, RS, Brasil.

Phone/Fax: 55- 51- 33310207

E-mail: almaia@ufrgs

ABSTRACT

Medullary thyroid carcinoma (MTC) is a rare type of tumor that originates from thyroid C-cells and accounts for 2-4% of all malignant thyroid neoplasms. MTC may occur sporadically or be inherited, as part of the MEN 2 syndrome. Germ-line mutations of the *RET* (REarranged during Transfection) proto-oncogene cause hereditary cancer, whereas somatic *RET* mutations and, less frequently, *RAS* mutations have been described in sporadic MTC samples. Since early surgery with complete resection of tumor mostly determines the likelihood of attaining cure for MTC, the broader use of *RET* genetic screening has dramatically changed the prognostic of gene carriers in hereditary MTC. Nevertheless, despite recent advances, the management of advanced, progressive MTC remains challenging. The multikinase inhibitors (MKI), vandetanib and cabozantinib, were approved for the treatment of progressive or symptomatic MTC, and several other compounds have exhibited variable efficacy. Although these drugs have been shown to improve progression-free survival, no MKI has been shown to increase overall survival. As these drugs are nonselective, significant off-target toxicities may occur, limiting achievement of the required TK-specific inhibition. Recently, next-generation small-molecule TKI has been developed. These TKI are specifically designed for highly potent and selective targeting of oncogenic *RET* alterations, making them promising drugs for the treatment of advanced MTC. Here, we summarize the current understanding of the intracellular signaling pathways involved in MTC pathogenesis as well as the therapeutic approaches and challenges for the management of advanced MTC, focusing on targeted molecular therapies.

INTRODUCTION

Medullary thyroid carcinoma (MTC) is a malignant tumor originating in parafollicular or C-cells of the thyroid. The main secretory product of MTC is calcitonin, a specific and highly sensitive biomarker that is produced by normal and neoplastic C-cells. Neoplastic C-cells also produce the carcinoembryonic antigen (CEA). These molecules are widely used markers for the diagnosis, prognosis, and follow-up of MTC patients.

The overall frequency of MTC is not well established, but it has recently shown an increase from 0.14 to 0.21 per 100,000 population between 1983 and 2012 in the USA (Randle, et al. 2017). The prevalence is ~2% of all thyroid malignancies, 0.4–1.4% of all thyroid nodules, and it is detected in ~0.14% thyroids of subjects submitted to autopsy (Lim, et al. 2017; Tuttle, et al. 2014; Valle and Kloos 2011). The clinical presentation is mainly in the fourth and fifth decades of life with a small, but statistically significant, increase in diagnosis at a mean age from 50 to 54 years (Randle et al. 2017). MTC accounts for 13.4% of the total deaths attributable to thyroid cancer (Modigliani, et al. 1998).

Approximately 35% of patients with MTC who present with a palpable thyroid nodule have cervical metastases, and ~13% have distant metastases (Kebebew, et al. 2005; Roman, et al. 2006). The reported 10-year disease-specific mortality rate for MTC varies from 13.5 to 38% (Girelli, et al. 1998; Kuo, et al. 2018). The tumor stage at the time of diagnosis and the possibility of a complete surgical resection mostly determine the likelihood of attaining a cure for MTC. The classical main prognostic factors are age, tumor size, local and distant metastases, somatic M918T mutations, calcitonin, and CEA doubling times (Meijer, et al. 2010).

MTC presents as sporadic (75–80%) or inherited tumors (20–25%). Hereditary MTC appears as part of the MEN 2 syndrome. MTC is extremely rare in children, making the probability of a hereditary form very high. Germ-line mutations of the *RET* (REarranged during Transfection) proto-oncogene cause hereditary cancer, whereas somatic *RET* mutations are frequently present in sporadic disease (Eng, et al. 1995; Mulligan 2018). *RET* encodes a transmembrane receptor, and point-activating *RET* mutations promote

continuous phosphorylation of a distinct set of tyrosine residues, triggering intracellular signaling pathways responsible for cell survival, differentiation, and proliferation (Figure 1).

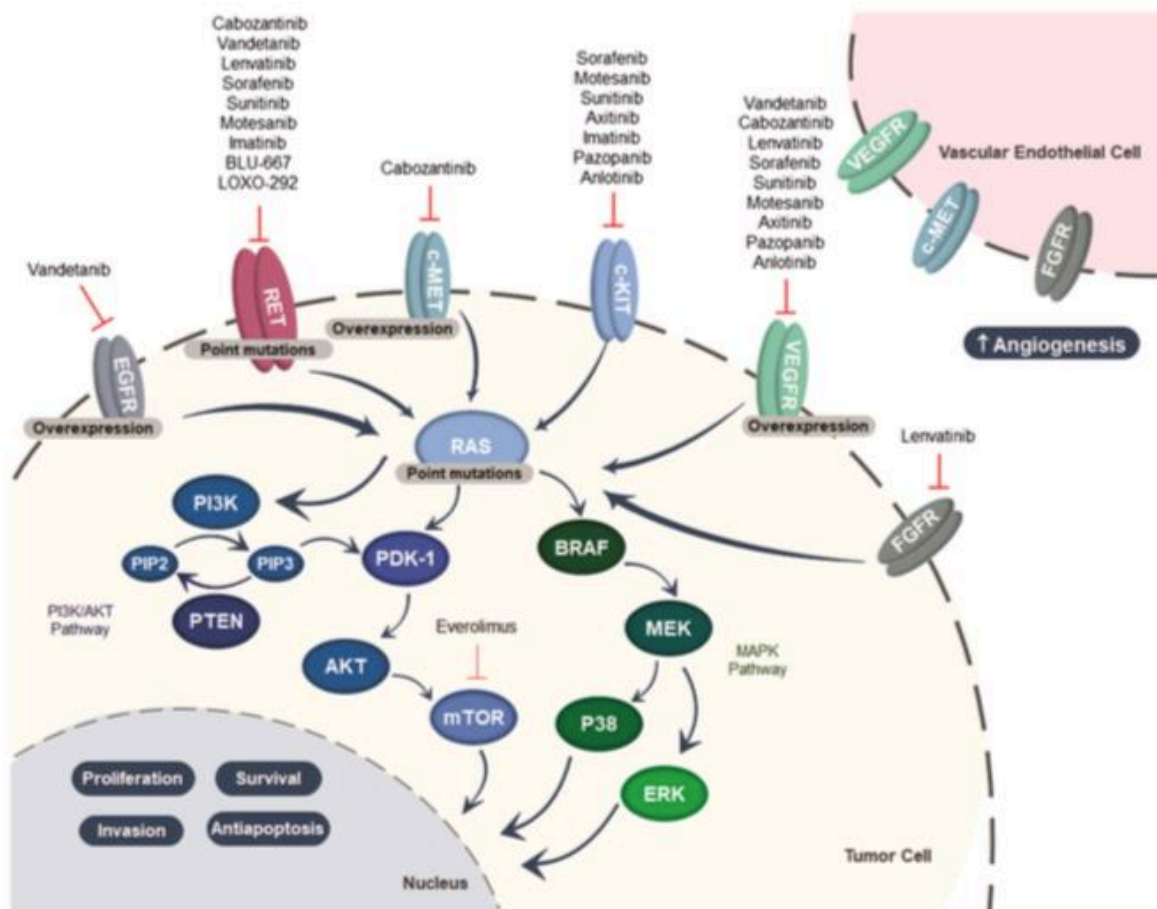

Figure 1. Illustration of the activated pathways and genetic aberrations involved in medullary thyroid cancer, as well as the molecular targeted-related compounds.

CLINICAL PRESENTATION AND GENOTYPE-RELATED PHENOTYPES

Hereditary MTC is usually associated with C-cell hyperplasia, multicentric, and bilateral (Schmid 2015), while the diagnosis of sporadic forms tends to be late, generally in the fifth or sixth decade of life (Heshmati, et al. 1997). Lymph node metastases occur in at least 35% of MTC patients at diagnosis, while distant metastases occur in approximately 20% of cases. A minority of patients with MTC present systemic manifestations that include diarrhea, flushing, or painful bone metastases (Elisei, et al. 2008; Hannah-Shmouni, et al. 2016; Kebebew, et al. 2000).

Hereditary MTC is inherited as an autosomal dominant syndrome that involves other endocrine neoplasias, with a variable degree of expressivity and an age-related penetrance, named multiple endocrine neoplasia type 2 (MEN 2). Interestingly, MEN 2 syndrome is classically defined by the occurrence of multicentric tumor formation in organs in which the *RET* proto-oncogene is expressed. This idea emerged because thyroid C cells have long been considered to be derived from neural crest cells. However, recent lineage-tracing experiments in mouse embryos have demonstrated that thyroid C-cell precursors are derived from anterior endoderm, specifically from the pharyngeal pouches from which the ultimobranchial bodies develop (Johansson, et al. 2015). These surprising results may disprove the current concept of a neural crest origin of thyroid C cells and would have implications for understanding coincidental tumorigenesis of MTC, pheochromocytoma (PHEO) and hyperparathyroidism (HPT), revealing new paths for investigation of the involved molecular mechanisms (Nilsson and Williams 2016).

The MEN 2 syndrome is classified according to the involved organs as multiple endocrine neoplasia type 2A (MEN 2A) and multiple endocrine neoplasia type 2B (MEN 2B) (Pelizzo, et al. 2007; Wells, et al. 2015). MEN 2A constitutes approximately 70–80% of all MEN 2 cases and classically includes four subtypes: Classical MEN 2A, MEN 2A associated with cutaneous lichen amyloidosis (CLA), MEN 2A and Hirschsprung's disease (HD), and familial medullary thyroid carcinoma (FMTC). Classical MEN 2A is characterized by the presence of MTC (95%), PHEO (30–50%) and HPT (10–20%). MEN 2A with CLA, a pruriginous lesion in the scapular region characterized by amyloid deposition, and MEN 2A with HD, caused by the absence of autonomic ganglia in the terminal hindgut that results in colonic dilatation, obstipation, and constipation are rare variants of the disease (Decker, et al. 1998; Gagel, et al. 1989).

Previously, considered a freestanding syndrome, FMTC, characterized by the presence of an inheritable MTC with no association with other endocrine neoplasia, is now regarded as a variant of the MEN 2A spectrum, in which the clinical presentation of MTC occurs later, and the prognosis is more favorable in comparison to the other forms of MTC. The reclassification into MEN 2A resulted from the concern that premature categorization of a family with FMTC could lead to a failure to identify a PHEO.

The clinical course of MTC in patients with MEN 2A is variable, and the disease progression is associated with codon-specific mutations in the *RET* proto-oncogene (Eng, et al. 1996a; Machens, et al. 2003). Approximately 98% of MEN 2A is associated with *RET* mutations in the cysteine-rich extracellular domain, particularly in exons 10 and 11, codons 609, 611, 618, 620, and 634, which is responsible for at least 85% of MEN 2A cases and correlated with the presence of PHEO, HPT, and CLA (Eng, et al. 1996b; Maciel, et al. 2019; Raue and Frank-Raue 2009; Scapineli, et al. 2016). Amino acid change in the intracellular domain of *RET* in exon 13 (codons 768,790 and 791), exon 14 (codons 804 and 844) and exon 15 (codon 891) are less frequent. Mutations in exon 8 (codon 533) is rare, but they have been described in a large Brazilian family (Da Silva, et al. 2003) and are most prevalent in familial cases in the Greek population (Maciel et al. 2019; Sarika, et al. 2015). In 2-5% of cases of apparently hereditary MTC no *RET* mutations are found (Leboulleux, et al. 2004). Of note, whole exome sequencing has recently identifies a germline *MET* mutation in two siblings with hereditary wild-type *RET* MTC (Sponziello et al., 2018).

A distinct MTC biological behavior, characterized by reduced aggressiveness and an older mean age at diagnosis, has been described for MEN 2A associated with mutations in noncysteine codons comparatively to mutations in cysteine codons (Raue and Frank-Raue 2009), and mutations in codon 611 tend to give rise to slow tumor progression than mutations in codons 618 and 620 (Machens, et al. 2018). On the other hand, more advanced stage and increasing risk of metastases correlated with mutations in codon position (609→620) near the juxtamembrane domain (Frank-Raue, et al. 2011). Interestingly, specific nucleotide and amino acid exchanges seem to have an impact on tumor behavior and aggressiveness in patients harboring codon 634 mutations (Punales, et al. 2003). Of interest, a case of aggressive sporadic MTC with a somatic *RET* C634R mutation and germ-line synonymous C630C mutation was reported.

Expression analysis has shown increased levels of *RET* transcript in C630C/C634R compared with that observed in 7 MTCs harboring only C634 mutations, suggesting that synonymous mutations can contribute to cancer progression (Pecce, et al. 2018).

The MEN 2B accounts for approximately 5% of the cases of MEN 2 and is characterized by a single phenotype, which includes diffuse ganglioneuromatosis of the tongue, lips, eyes, and gastrointestinal tract, marfanoid habitus, and alacrimia. MEN 2B patients present with MTC (90%), PHEO (45%), ganglioneuromatosis (100%), and Marfanoid habitus (65%). MTC in the setting of MEN 2B develops earlier and has a more aggressive course compared with MTC in other MEN 2 subtypes (Brandi, et al. 2001; Makri, et al. 2018). A specific mutation in *RET* exon 16, M918T, is almost invariably associated with MEN 2B and usually presents MTC development a few years after birth. Other mutations rarely associated with MEN 2B have been reported at codon 883 of exon 15; however, MTC in A883F carriers seems to present a more indolent course in comparison to M918T carriers (Mathiesen, et al. 2017). Double *RET* mutations involving codons 804/806, 804/778 or 804/904 have also been described (Kasprzak, et al. 2001; Kihara, et al. 2014; Menko, et al. 2002). A recent large, multicenter study has shown that over 80% of the cases of MEN 2B are *de novo RET* mutations, implying that the majority of children will be diagnosed after the recommended age of thyroidectomy. These observations highlight the importance to educate pediatricians and other health care providers to recognize the early nonendocrine manifestations of the disease (Castinetti, et al. 2019).

Sporadic MTC

The molecular mechanisms involved in sporadic MTC have not yet been clarified. Approximately 23–66% of sporadic MTC presents the somatic *RET* M918T mutation. Also, mutations in codons 618, 603, 634, 768, 804, and 883 and partial deletion of the *RET* gene have been described in a few tumors (Dvorakova, et al. 2008; Elisei, et al. 2008; Romei, et al. 2016). However, the mutations are not uniform throughout the tumor, suggesting that sporadic MTC might have a polyclonal origin or that these mutations are secondary events of MTC tumorigenesis (Eng, et al. 1996b; Romei, et al. 2018).

In addition to gain-of-function *RET* mutations, several *RET* variants have been associated with an increased risk of development or progression of MTC (Ceolin, et al. 2012a; Ceolin, et al. 2012b). Nevertheless, the mechanism by which these variants modulate MTC pathogenesis remains unclear. The exchange of bases in the DNA molecule may create an alternative splicing site, leading to the synthesis of a truncated protein, erroneous ligand binding, micro-RNA binding, or a change in mRNA structure and stability as well as in the number of copies (Borrego, et al. 1999). It is also possible that this neutral variant is in Linkage disequilibrium (LD) with an as yet unknown functional variant. Indeed, it has been shown that the S836S polymorphism is in LD with the intronic IVS1-126G>T variant found to be overrepresented in a cohort of sporadic MTC patients (Fernandez, et al. 2006). LD between *RET* S836S and 3' untranslated region (UTR) variants has also been demonstrated. Of note, the *RET* mRNA sequence carrying the S836S/3'UTR haplotype presents higher structural and thermodynamic stability, suggesting a functional involvement of the 3'UTR variant allele in the posttranscriptional control of *RET* (Ceolin, et al. 2016). Sporadic MTC patients present higher DNA methylation levels compared to those with the inherited form or control individuals, which might suggest an epigenetic contribution to MTC tumorigenesis (Ceolin, et al. 2018). Moreover, epigenetic-related gene profiling shows significant increases of histone methyltransferases genes, which are involved in transcriptional regulation of gene expression, in patients with aggressive MTC (Sponziello, et al. 2014).

DIAGNOSIS AND PROGNOSTIC MARKERS

The clinical presentation of MTC traditionally consists of a palpable thyroid nodule, which may be solitary or appears in the context of a multinodular goiter. Subsequently, the diagnosis is performed through the typical diagnostic work-up of thyroid nodules (Haugen, et al. 2016). The routine use of serum calcitonin in the evaluation of thyroid nodules is not a consensus; the European Thyroid Society recommends it, but not the American Thyroid Association or Brazilian Society of Endocrinology (Maia, et al. 2014; Schlumberger, et al. 2012; Wells et al. 2015). There was an agreement that, in certain situations, such as

patients considered for less than total thyroidectomy or with suspicious cytology not consistent with papillary thyroid cancer, serum calcitonin measurement should be considered; In these situations, serum calcitonin presents a positive predictive value of 100% if > 100 pg/mL and 5% if between 10 and 100 pg/mL (Tormey, et al. 2017; Turk, et al. 2017; Wells et al. 2015). Besides, calcitonin measurement in the fine-needle aspiration (FNA) washout might be an additional tool when FNA biopsy findings are inconclusive or undetermined (Trimboli, et al. 2014). Nevertheless, one should keep in mind that false positive results have been reported in selected cases (Massaro, et al. 2009; Trimboli, et al. 2012).

Calcitonin is the most important MTC marker, as it is useful for diagnosis, surgical planning, follow-up, and prognosis. When compared to FNA biopsy for MTC diagnosis, calcitonin presents higher sensibility (nearly 100%) and specificity (95%) (Bugalho, et al. 2005). High levels of calcitonin may also occur in other medical conditions such as chronic kidney failure, hyperparathyroidism, neuroendocrine neoplasms, lung and prostate tumors and autoimmune thyroiditis (Karanikas, et al. 2004; Rosario and Calsolari 2016). Preoperative basal serum calcitonin correlates with the tumor size and extent of lymph node metastasis. Levels higher than 20, 50, 200, and 500 pg/mL were associated, respectively, with metastases to lymph nodes in the ipsilateral central and ipsilateral lateral neck, the contralateral central neck, the contralateral lateral neck, and the upper mediastinum. A biochemical cure is very unlikely in patients with preoperative serum calcitonin levels higher than 1000 pg/mL (Machens and Dralle 2010; Wells et al. 2015).

The diagnosis of hereditary MTC usually occurs in advanced stages on index cases, taking into account the development at early ages and the asymptomatic nature of the disease in the initial stages. However, the diagnosis is made in early stages or even in a premalignant phase in family members, due to the broad recommendation of genetic screening in all MEN 2 patients. Indeed, the molecular test of proband's relatives is of paramount importance since the earlier diagnosis and treatment increase the likelihood of cure of MTC (Punales, et al. 2008; Skinner, et al. 2005). Depending on the *RET* mutation, the MTC risk is classified as highest (M918T), high (C634F/G/R/S/W/Y and A883F) or moderate (all others), changing the time for initiating calcitonin level measurements and prophylactic thyroidectomy. Biochemical calcitonin monitoring might demarcate a "window of opportunity" for pre-emptive thyroidectomy without

central node dissection. For individuals harboring highest risk mutations, thyroidectomy should be performed early in life. For carriers of high-risk mutations, the thyroid surgery should be recommended before 5 years of age whereas those carrying moderate risk mutations might be followed every 6-12 months until serum calcitonin levels became elevated (Wells et al. 2015). Of interest, recent studies indicate that some mutations, classified as moderate risk by the ATA (codons 768, 790, 804), have a more indolent clinical course with a five-year-long expectant observation period under the premise that calcitonin levels remain within reference limits (Machens et al. 2018; Wells et al. 2015). Moreover, in a series of MEN 2A gene-carrier patients followed in a referral center in Italy, basal calcitonin levels below 60 pg/ml were always associated to an intrathyroidal MTC (Elisei, et al. 2012). These observations might suggest that the ideal timing for prophylactic thyroid surgery could be individualized, taking into account patient age, type of mutation, biomarkers and imaging exams. Stimulation calcitonin tests might be useful in the decision-making process regarding prophylactic surgery (Elisei, et al. 2012; Jarzab, et al. 2013). Nevertheless, although extensively used in the past, recent studies found a similar accuracy between basal and stimulated calcitonin levels, indicating that the new serum calcitonin assays with improved functional sensitivity decrease the significance of stimulation tests (Elisei, et al. 2012; Mian, et al. 2014).

THERAPEUTIC STRATEGIES

Surgery is the only curative treatment for MTC. Total thyroidectomy with central lymph node dissection is the procedure of choice and, depending on the serum calcitonin levels, and pre-operative cervical US imaging, a more extensive surgery with lateral neck dissection should be considered (Maia et al. 2014; Wells 2018; Wells et al. 2015). Patients with intrathyroidal tumor have a 10-year survival rate of 95.6%, whereas patients with regional stage disease or distant metastasis at diagnosis present overall survival rates of 75.5% and 40%, respectively (Roman et al. 2006). Interestingly, the absolute number of lymph node metastases seems to impact on the chances of biochemical cure after additional surgical

intervention. Scollo et al., (2003) have shown higher rates of calcitonin normalization in patients with less than 10 metastatic lymph nodes, as compared with those present a large number (57 vs. 4%) (Scollo, et al. 2003). Recently, Sosa J. and colleagues (2017) proposed a more accurate TNM risk stratification and potential treatment selection, lowering the risk of overtreatment for patients with stage I MTC. Based on the proposed new TNM grouping, the 5-year overall survival was 94% for stage I, 86% for stage II, 69% for stage III and 35% for stage IV (Sosa, et al. 2017). Patients with persistent or recurrent MTC localized to the neck are candidates for repeat neck operations. However, in the presence of widespread regional or metastatic disease, extensive surgery is not associated with a higher cure rate, and less aggressive procedures should be considered (Randle et al. 2017; Wells 2018). Patients with incidental, sporadic MTC and no evidence of residual disease might be safely observed after less extensive resections (Randle et al. 2017).

The presence and volume of residual disease should be assessed through calcitonin measurements to define the appropriate treatment and follow-up strategy after thyroid surgery. The ATA guidelines recommend investigation for distant metastases if serum calcitonin levels are above 500 pg/mL preoperatively or 150 pg/mL post-total thyroidectomy. Neck and chest CT, liver MRI, bone scintigraphy, and eventually [18F]-fluorodeoxyglucose (18F-FDG) PET-CT might be used to investigate distant metastases. The sensitivities of these tests for detecting metastatic disease vary from 50-80%, with a lower likelihood of identifying metastatic disease in those individuals with discrete calcitonin elevation (Giraudet, et al. 2007; Wells et al. 2015). Of interest, a recent study, which evaluated the performance of 68Ga PET-CT in detecting MTC lesions, indicates that it is highly sensitive in identifying bone lesions and could be a substitute for a bone scan and MRI (Castroneves, et al. 2018).

In the postoperative period, calcitonin and CEA may require weeks to reach their lowest levels, so the measurement should be performed at least 2 to 3 months after surgery. Since serum calcitonin and CEA levels may either persist steadily high for years or rapidly increases, the calculations of their doubling times (DT; available at the ATA website <http://www.thyroid.org/thyroid-physicians-professionals/calculators/thyroid-cancer-carcinoma/>) are more accurate to evaluate the disease progression. The 5-year and 10-year survival rates are 25 and 8%, respectively, when the doubling time is less than 6

months, and 92 and 37%, respectively, when the doubling time ranges from 6 months to 2 years. The calcitonin doubling time correlates with the survival and tumor recurrence rates, providing a better predictor of survival, whereas the CEA doubling time seems to be more useful for predicting prognosis (Meijer et al. 2010).

Recently, it has been shown that dynamic risk stratification is an excellent and useful tool to acquire prognostic information and can be used to modify the initial risk estimates by the classical TNM staging. The 5-year and 10-year recurrence rates vary from less than 1 to 8.5% in patients who achieve an excellent response, defined as an undetectable calcitonin level after surgery. Furthermore, the nomenclature excellent, biochemical incomplete and structural incomplete response, which has been successfully used to characterize the response to therapy and predict the clinical outcome in differentiated thyroid cancer, has also been shown to be useful in MTC (Choi, et al. 2018; Kwon, et al. 2016; Lindsey, et al. 2015).

Other potential prognostic markers have been studied in recent years. Classically used as a marker for pancreatic neoplasms, higher levels of carbohydrate antigen (CA19.9) have been reported in patients with very aggressive MTC disease, low calcitonin levels, and increased CEA levels (Elisei, et al. 2013a; Milman, et al. 2011). Based on an evaluation of serum CA19.9 levels in patients with advanced structural recurrent/persistent MTC, an elevated serum CA 19.9 value appears to be a predictive factor for poor prognosis and identifies those cases with a higher risk of short-term mortality (Elisei, et al. 2015). CA19.9 has also been shown to be associated with an advanced disease stage in a small pilot study (Milman, et al. 2015). However, in a study conducted by our group, immunohistochemical analysis of CA19.9 was not associated with age, sex, calcitonin, CEA, or local or distant metastases (CVF Vargas, L Ceolin, AF Benine, MS Graudenz & AL Maia, unpublished observations).

GENERAL THERAPEUTIC APPROACH IN METASTATIC MEDULLARY THYROID CARCINOMA

When evaluating a patient with advanced MTC, the following questions should be considered during decision-making: Is the patient symptomatic or asymptomatic? Is the loco-regional disease

controlled? Where are the metastases located? Are there lesions that require intervention due to imminent risk or associated symptoms? What is the speed of metastatic disease progression? Unfortunately, it is not always possible to get a definitive answer for some of these questions.

For patients with locally advanced disease that is not amenable to surgery or those who present distant metastasis, there is no effective therapeutic, curative option. Chemotherapy and external beam radiation therapy for the metastatic cervical recurrent disease have limited response rates (Brierley and Tsang 1996; Nocera, et al. 2000). The response rate to cytotoxic chemotherapy seems to be approximately 20%, with most studies performed on limited numbers of patients and without robust evaluation criteria such as RECIST (Hadoux and Schlumberger 2017). External beam radiation therapy (EBRT) may be recommended to improve locoregional control in patients at high risk of cervical relapse. Few studies have shown an improvement in locoregional control but no survival benefit, confirming that although neck disease can be controlled in high-risk patients, the progression of distant disease and subsequent death are still a significant problem (Brierley and Sherman 2012; Call, et al. 2013; Martinez, et al. 2010; Schwartz, et al. 2008).

Upon planning the therapeutic strategy, it is essential to keep in mind that some patients with metastatic MTC present indolent disease and good long-term prognosis, whereas others develop a progressive disease that requires close evaluation for immediate treatment. The schematic flowchart (Figure 2) summarizes a therapeutic strategy to metastatic MTC. Expectant management can be appropriated for asymptomatic individuals with indolent, low burden disease whereas urgent therapy might be indicated in the presence of lesions which are associated with a high risk of serious complications, such as large brain metastases, a spinal cord compression or a lesion growing into an airway, or bone metastases with an imminent risk of fracture. Embolization or cryoablation may be beneficial in selected cases to decrease the tumor burden, pain, or refractory diarrhea associated with liver metastases (Fromigue, et al. 2006). Localized EBRT and/or bisphosphonates administration should be considered for painful bone metastases or prevention of skeletal-related events (Beuselinck, et al. 2012; Farooki, et al. 2012).

Patients with advanced MTC may experience paraneoplastic debilitating diarrhea due to hypersecretion of calcitonin, VIP (Cox, et al. 1979), or increases on intestinal motility (Rambaud, et al. 1988). Antimotility agents (loperamide or codeine) may be initially used as first-line therapy. Further options for unsuccessful cases include somatostatin analogs (Mahler, et al. 1990; Zatelli, et al. 2006). For those patients with extensive liver metastases, surgical resection, percutaneous radiofrequency ablation, or arterial chemoembolization of might be considered in an attempt to reduce the calcitonin levels (Fromigue et al. 2006). The most common ectopic hormones, CRH or ACTH, can rarely cause paraneoplastic Cushing's syndrome (0.7% cases), accounting for up to 2-6% of ectopic Cushing's syndrome cases (Barbosa, et al. 2005). Until recently, the management of this challenging situation, associated extreme morbidity and mortality, was limited to surgical removal of metastatic disease, medical therapy with anti-adrenal compounds or bilateral adrenalectomy. Nevertheless, recent reports indicate successful treatment of MTC-related Cushing syndrome with TKIs (Barroso-Sousa, et al. 2014; Nella, et al. 2014).

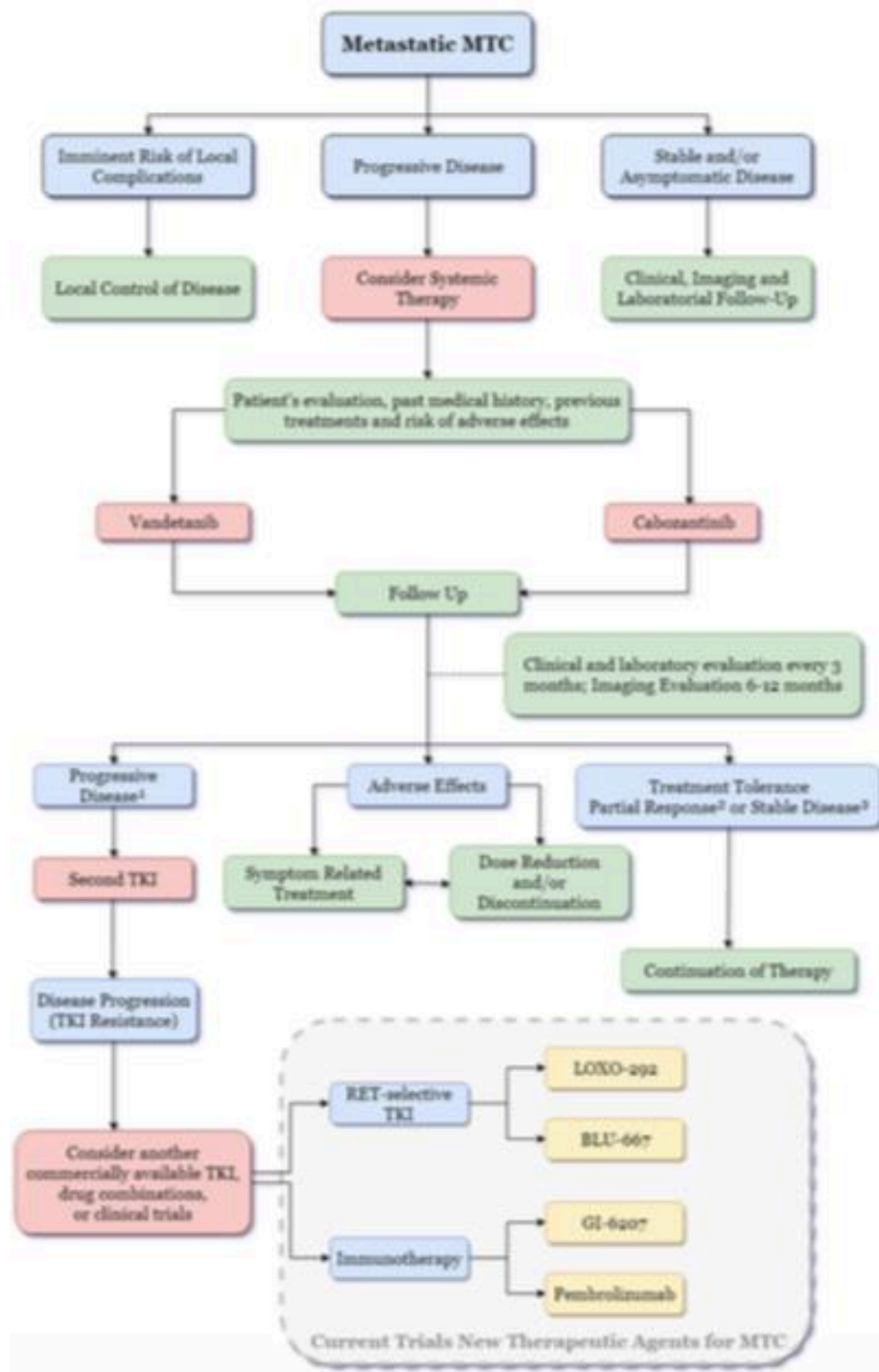

Figure 2. Schematic flowchart for the management of patients with metastatic MTC.

SYSTEMIC THERAPY FOR ADVANCED MEDULLARY THYROID CARCINOMA

General overview

Cumulative knowledge regarding the distinct signaling pathways and multiple genetic abnormalities involved in the pathogenesis of cancer has allowed the development of targeted molecular therapies. Protein kinases are characterized by their ability to catalyze the phosphorylation of tyrosine amino acid residues in proteins, activating the various intracellular signaling pathways, cell proliferation, differentiation, migration, and anti-apoptosis. Therefore, tyrosine kinase inhibitors (TKIs) may provide a therapeutic benefit in cancer by blocking tyrosine kinase-dependent oncogenic pathways. TKIs can be specific to inhibit one or several tyrosine-kinase receptors (multikinase inhibitors, MKIs), (Broekman, et al. 2011; Lemmon and Schlessinger 2010).

SIGNALING PATHWAYS IMPLICATED IN MEDULLARY THYROID CANCER

Uncontrolled tyrosine kinase receptor activation is one of the primary mechanisms of cancer development and progression. In normal thyroid C cells, signaling pathways such as RET, RAS/MAPK, PI3K, c-MET, and mTOR modulate a wide range of intracellular processes, including cell proliferation, differentiation, migration, and apoptosis. Diverse molecular-driven alterations in these signaling pathways are involved in thyroid carcinogenesis (Mulligan 2014; Santarpia, et al. 2010). The role of RET tyrosine kinase receptor in MTC pathogenesis has been well documented. Vascular endothelial growth factor (VEGF) and hepatocyte growth factor (c-MET), as well as their tyrosine kinase receptors, are overexpressed in MTC and play critical roles in pathogenesis, progression, and disease recurrence (Capp, et al. 2010; Papotti, et al. 2000).

RET Pathway

Hereditary MTC is caused by gain-of-function mutations of the RET receptor that lead to constitutive RET kinase activity. In this oncogenic mechanism, MEN 2A-related mutations activate RET by inducing disulfide-linked homodimerization, in which a cysteine residue is mutated to a noncysteine residue, and a partner cysteine that is involved in the formation of a disulfide bond become free and form an aberrant intermolecular disulfide bond between two mutants RET. In MEN 2B mutations, which occur in the tyrosine kinase 2 domain, RET is activated in monomeric form, probably due to a conformational change in the catalytic core of the kinase domain. These mutations increased ATP-binding and kinase activity, allowing robust activation of downstream signals (Mulligan 2018).

The *RET* gene was identified in 1985 by Takahashi and cols, mapping on 10q11.2 and containing 21 exons spanning a region of 55,000 bp (Takahashi, et al. 1985). RET is a member of the cadherin superfamily and encodes a tyrosine kinase receptor, which is a cell-surface molecule that transduces signals for cell growth, proliferation, differentiation, migration, survival, and apoptosis. RET proteins are derived from a single polypeptide core of 120 kDa and modified to 150 kDa and 170 kDa by post-translational glycosylation. Only the fully mature glycosylated 170-kDa RET protein isoform is present on the cell surface, whereas the immature 150-kDa isoform is confined to the Golgi (Takahashi, et al. 1993; Takahashi, et al. 1991). Alternative splicing of the RET gene results in the RET51, RET43 and RET9 isoforms, which differ at their carboxyl termini (Carter, et al. 2001; Myers, et al. 1995; Tahira, et al. 1990).

The RET receptor comprises three domains: an extracellular, a transmembrane, and an intracellular domain. The extracellular domain includes regions that are homologous to the cadherin family of cell adhesion (cadherin-like) molecules that induce and stabilize conformational changes needed for interactions with the ligands and coreceptors and a large region enriched in cysteine residues (cysteine-rich region), which is responsible for the tertiary structure and formation of dimers. The intracellular domain contains two tyrosine-kinase domains (TK1 and TK2) that are separated by 28 amino acids. These subdomains contain the tyrosine residues are phosphorylated during receptor activation and are involved in the activation

of the signaling pathways (Takahashi, et al. 1988). The tyrosine residues 905, 1015, 1062 are conserved in all three RET isoforms, but the tyrosine residue 1096 is present only in the long (RET 51) isoform.

RET is a receptor tyrosine kinase essential for the normal development and maturation of different tissues. Under normal conditions, RET is activated by a group of proteins of the glial cell line-derived neurotrophic factor (GDNF) family ligands (GFLs), including GDNF, neurturin (NRTN), artemin (ARTN), and persephin (PSPN). RET does not directly bind to GFLs, requiring an additional coreceptor, a GDNF family receptor- α (GFR α). The GFL-GFR α complex binds to RET, inducing RET dimerization and a subsequent autophosphorylation on multiple tyrosine residues within the intracellular tyrosine kinase domain (Airaksinen and Saarma 2002).

Studies using transgenic mouse models have demonstrated that *Ret* oncogenes can drive MTC development. Mice expressing *Ret*-C634R or *Ret*-M918T under the control of the calcitonin gene promoter developed MTC (Acton, et al. 2000; Michiels, et al. 1997). Additionally, transgenic mice carrying *Ret*-C634R under the control of a ubiquitous viral promoter developed MTC, suggesting that murine C-cells are highly susceptible to RET-mediated transformation (Kawai, et al. 2000). However, knock-in of the M918T mutation into the mouse endogenous *Ret* gene caused CCH but not MTC, suggesting that, in the background of a normally expressed *Ret*-mutant allele, the accumulation of secondary genetic alterations is required for the development of MTC (Smith-Hicks, et al. 2000).

Interestingly, RET protein has been shown to induce cell death in the absence of their ligands (GFL-GFR α), while in the presence of their ligands a completely different signal is transduced. In the absence of ligand, RET exerts pro-apoptotic activity, and the addition of GDNF is then sufficient to block RET apoptotic activity. This finding implies that a single mutation may simultaneously induce increased mitogenic signaling and reduce pro-apoptotic activity (Bordeaux, et al. 2000).

RAS Pathway

RAS gene mutations have been found in 0-68% *RET*-negative MTC (Ciampi, et al. 2013; Moura, et al. 2015; Moura, et al. 2011), and a recent meta-analysis has shown that the *RAS* mutation appears to lack significant prognostic value in predicting tumor aggressiveness (Vuong, et al. 2018). In our center, we identified a mutation in exon 2 of *H-RAS* in 3.8% of patients with sporadic MTC, 70% of whom were positive for somatic M918T in *RET* (CV Ferreira & AL Maia, unpublished observations). The oncogenic *RAS* mutations and mutations in other components of the *RAS*/MAPK signaling pathway appear to be mutually exclusive events in most tumors, indicating that the deregulation of Ras-dependent signaling is an essential requirement for tumorigenesis (Ciampi et al. 2013; Moura et al. 2011; Nikiforova, et al. 2013).

RAS genes (*H-RAS*, chromosome 11; *K-RAS*, chromosome 12; and *N-RAS*, chromosome 1) encode highly related G-proteins that play a central role in intracellular signal transduction by activation of the MAPK and other signaling pathways, such as PI3K/AKT (Fernandez-Medarde and Santos 2011; Santarpia et al. 2010). The *H-RAS*, *K-RAS*, and *N-RAS* genes all have a similar exonic structure, and therefore all probably derive from a common, spliced ancestral gene (Shimizu, et al. 1983).

The molecular mechanism proposed for *RAS*-derived tumorigenesis is the constitutive activation of distinct pathways that are linked to the functional control of a vast assortment of cellular outcomes, including cell cycle progression, growth, migration, cytoskeletal changes, apoptosis, and senescence (Fernandez-Medarde and Santos 2011; Santarpia et al. 2010). The ras-mutated protein mediates its effects on cellular proliferation in part by activation of a cascade of kinases: RAF (A-RAF B-RAF and C-RAF), dual-specificity mitogen-activated protein kinases (MEK1/2), extracellular signal-regulated kinases (ERK1/2) and p38 mitogen-activated protein kinase. *RAS* also activates the PI3K pathway via direct interaction with the catalytic subunit of the protein. PI3K activation leads to the accumulation of the 2nd messenger, phosphatidylinositol 3,4,5-trisphosphate (PIP3), resulting in pyruvate dehydrogenase kinase isozyme 1 (PDK1) and v-akt murine thymoma viral oncogene homolog (AKT) activation (Krasilnikov 2000; Vojtek and Der 1998).

MET Pathway

Overexpression of MET and co-expression of HGF-MET has been reported in MTC tumors and has been associated with multifocality (Papotti, et al. 2000; Ricarte-Filho, et al. 2009). Silencing of the *MET* proto-oncogene has resulted in impairment of the execution of the fully invasive growth program in vitro, lack of tumor growth and decreased generation of experimental metastases in vivo (Corso, et al. 2008). Crosstalk has been demonstrated between MET and RET at transcriptional and signaling levels, leading to the promotion of thyroid cell transformation and invasive phenotypes (Bentzien, et al. 2013; Cassinelli, et al. 2009).

The *MET* proto-oncogene is located on chromosome 7q21-31 and encodes a single-pass tyrosine kinase protein. MET kinase is a cell surface receptor for hepatocyte growth factor (HGF), a cytokine that conveys a unique combination of pro-migratory, anti-apoptotic, and mitogenic signals expressed in the epithelial cells of many organs during embryogenesis and in adulthood (liver, pancreas, prostate, kidney, muscle, and bone marrow) (Cooper and Spaulding 1984; Gonzatti-Haces, et al. 1986; Park, et al. 1986). In tumor cells, MET activation triggers a diverse series of signaling cascades resulting in cell growth, proliferation, invasion, and protection against apoptosis (Birchmeier, et al. 2003; Liu, et al. 2008). Signaling for growth and mitogenesis occurs via the RAS-MAPK signaling pathway and plays an essential role in the epithelial-to-mesenchymal transition that results from loss of intracellular adhesion via cadherins and integrins, with a change in cell shape (Boccaccio and Comoglio 2006).

mTOR pathway

The oncogenic RET activity in MTC seems to be partially modulated by overactivation of the PI3K/Akt/mTOR pathway (Drosten, et al. 2004). Interestingly, studies have shown that mTOR has a higher activation in lymph node metastases than in primary MTC and that the expression of eIF4E has a strong correlation with the tumor stage, suggesting a role of mTOR in tumor progression (Kouvaraki, et al. 2011;

Tamburrino, et al. 2012). Besides, mTOR activation appears to be an early event in C-cell transformation, playing a role early in the MTC tumorigenic process (Tamburrino et al. 2012).

The *mTOR* gene is located on chromosome 1p36.22 and contains 60 exons. *mTOR* encodes a serine/threonine kinase, in the family of phosphatidylinositol kinase-related kinases, which is involved in the regulation of cell proliferation, apoptosis, the cell cycle, angiogenesis, metabolism, and protein synthesis (Meric-Bernstam and Gonzalez-Angulo 2009). mTOR functions as part of 2 structurally and functionally distinct signaling complexes: mTOR complex 1 (mTORC1), which consists of mTOR, mammalian LST8 (mLST8), proline-rich Akt substrate 40 (PRAS40), and raptor; mTOR complex 2 (mTORC2), which includes of mTOR, mLST8 (GβL), mSIN1, PRR5 (protor), and Rictor (Jacinto, et al. 2006; Martin, et al. 2008; Wulfschlegel, et al. 2006).

The deregulation of mTOR pathway activation is observed in several types of cancer. The main pathway of mTOR activation is PI3K / Akt. Specific growth factors are responsible for stimulating RTKs that lead to PI3K / Akt activation. Once stimulated these receptors PI3K is recruited and catalyzes the conversion of phosphatidylinositol 4,5-bisphosphate (PIP2) to phosphatidylinositol 3,4,5-triphosphate (PIP3) and thus activates Akt. The control of Akt activation and, consequently of mTOR, is done by PTEN, a tumor suppressor that converts PIP3 to PIP2 thus inhibiting the activation of Akt (Meric-Bernstam and Gonzalez-Angulo 2009; Sekulic, et al. 2000).

MOLECULAR TARGET THERAPY: MULTIKINASE INHIBITORS

The advances in knowledge of the molecular mechanisms and intracellular signaling pathways involved in MTC pathogenesis have allowed the development of target therapy, promoting noteworthy developments and new perspectives on metastatic MTC therapy.

Several multikinase inhibitors (MKI) compounds have been tested for MTC treatment, including motesanib (Schlumberger, et al. 2009), sorafenib (de Castroneves, et al. 2016; Lam, et al. 2010), sunitinib (Carr, et al. 2010), axitinib (Cohen, et al. 2008), imatinib (de Groot, et al. 2007), pazopanib (Bible, et al.

2014), anlotinib (Sun, et al. 2018), lenvatinib (Schlumberger, et al. 2016), vandetanib (Wells, et al. 2012), and cabozantinib (Elisei, et al. 2013b) (Figure 1). Because patients with metastatic MTC may present indolent disease and long life expectancy, prospective trials use surrogates than overall survival (OS) to evaluate drug efficacy. The objective response rate (ORR) and the progression-free survival (PFS) are the most used outcomes since they show a better correlation with OS (Hadoux and Schlumberger 2017).

Vandetanib and cabozantinib are the only MKIs approved for advanced MTC treatment. The first approved compound, vandetanib, selectively targets RET, VEGF, and epidermal growth factor (EGF) receptors (Wedge, et al. 2002). The efficacy of vandetanib was evaluated in 331 individuals with metastatic MTC who were randomized to receive vandetanib (300 mg) or placebo (Wells et al. 2012). The results showed a significant increase in PFS in the vandetanib-treated group [30.2 vs. 19.2 months; HR=0.46, 95% CI=0.31–0.69]. Vandetanib has also been successfully used to treat children with MEN 2B (Fox, et al. 2013). The second approved compound, cabozantinib, is a c-MET, VEGFR2, and RET MKI. A randomized study of 330 individuals with documented MTC progression demonstrated a significant increase in PFS in the cabozantinib-treated group (11.2 vs. 4.0 months; HR=0.28, 95% CI=0.19–0.40, $P<0.0001$) (Elisei et al. 2013b). The effect of vandetanib or cabozantinib on the survival of MTC patients remains unknown, but interim analyses have not revealed any differences between the two drug-treated and placebo groups (Elisei et al. 2013b; Wells et al. 2012).

Lenvatinib, an MKI of the VEGFR-1, 2, and 3, FGFR-1–4, PDGFR α , RET, and KIT signaling networks, was evaluated in a phase 2 trial. Fifty-nine patients with unresectable progressive MTC were included in that study. The disease control rate was 80% (95% CI: 67–89%), which is the highest reported rate to date. Of interest, the objective response rate (ORR) was similar between patients with (35%) and without (36%) prior anti-VEGFR therapy, confirming the lack of cross-resistance among MKIs (Schlumberger et al. 2016).

Given that RET and RAS activate the PI3K/AKT/mTOR pathway, a small phase 2 trial was conducted to evaluate the efficacy of everolimus, an mTOR inhibitor approved for the treatment of neuroendocrine tumors and renal cell carcinoma, in patients with progressive metastatic or inoperable MTC

(Schneider, et al. 2015). Seven patients were enrolled, of whom five (71%) showed stable disease. The median PFS was 33 weeks, and none objective responses were observed. Similar findings were observed in another everolimus phase 2 trial that included 9 MTC patients (Lim, et al. 2013), indicating that everolimus alone has limited activity against MTC. Nevertheless, promising data have been reported from a phase 2 trial in patients with progressive, advanced thyroid cancer who received everolimus in combination with sorafenib (Sherman, et al. 2016). In another report, everolimus was prescribed in addition to vandetanib in a patient who presented disease progression and was observed a 25% tumor reduction (Heilmann, et al. 2016). The combination of RET- kinase inhibitors and mTOR inhibitors might be an exciting dual targeting strategy, but it awaits further evaluation in clinical trials.

A limitation of MKI therapy is that the tumor cells might develop an escape mechanism, allowing the tumor to start to grow again after a variable period of treatment. This phenomenon is independent of the type of MKI used or tumor treated (Arao, et al. 2011). Secondary mutations in the kinase domains that sterically block the binding of MKIs, usually downstream from the TKI target, or in parallel pathways that result in a mechanism to bypass the action of the drug, have been demonstrated in other tumors, but is still unclear in MTC (Liu, et al. 2018; Viola, et al. 2016). Interestingly, a suggestive case of an acquired *RET* V804M gatekeeper resistance mutation to vandetanib has been described (Subbiah, et al. 2018b). In such cases, a second MKI might be considered. Of note, the discontinuation of an MKI treatment could lead to a rapid increase in tumor growth and disease progression (Resteghini, et al. 2017; Trimboli, et al. 2018).

MUTATIONAL PROFILE AND RESPONSE TO MULTIKINASE INHIBITOR THERAPY

Several recent studies have indicated the potential clinical relevance of the identification of oncogenic driver alterations on molecular target therapeutic strategy. In the Phase III trial of vandetanib, patients with sporadic MTC harboring a somatic *RET* M918T mutation had a higher response rate to vandetanib as compared with patients without this mutation (54.5 vs. 32%), although the results were inconclusive due to the small sample size (Wells et al. 2012).

In the cabozantinib phase III trial, patients with *RET* mutation exhibited a longer PFS when compared with the placebo group (60 vs. 20 weeks), with the subgroup of patients harboring *RET* M918T achieving the greatest PFS (61 vs. 17 weeks). Patients with RAS mutations treated with cabozantinib also exhibited a longer PFS when compared with those treated with placebo (Sherman et al. 2016). Subsequent exploratory analyses have shown a statistically nonsignificant increase in the OS on the group who received cabozantinib as compared with placebo. Of note, the most significant benefits of cabozantinib treatment were observed in patients with *RET* M918T positive tumors (Schlumberger, et al. 2017). Despite these findings, there is no specific recommendation for treatment based on *RET* status. Some patients without documented *RET* mutations have benefited from MKI therapy. In vitro studies have shown that *RET* codon 804 and 806 mutations confer resistance to vandetanib therapy (Carlomagno, et al. 2009; Carlomagno, et al. 2004).

MTC is a highly vascularized tumor, and overexpression of VEGF and its co-receptors have already been shown in MTC samples (Capp et al. 2010). Angiogenesis is critical for tumor growth, and the MKI anti-angiogenic effect is likely to play a role in response to therapy. Of interest, angiogenesis appears to be more intense in *RET* positive tumors, a feature that might increase their susceptibility to antiangiogenic treatment (Verrienti, et al. 2016).

THE CHOICE OF THE FIRST-LINE DRUG

The chronic use and side-effect profiles of MKIs must be taken into account when selecting patients since it is not clear which patients will benefit the most from TKI therapy. The criteria for initiating therapy include a high tumor burden and a rapid rate of disease progression, tumor involvement that threatens vital structures that cannot be managed by localized therapy. Only a selected group of patients with metastatic MTC should be considered for systemic therapy (Figure3).

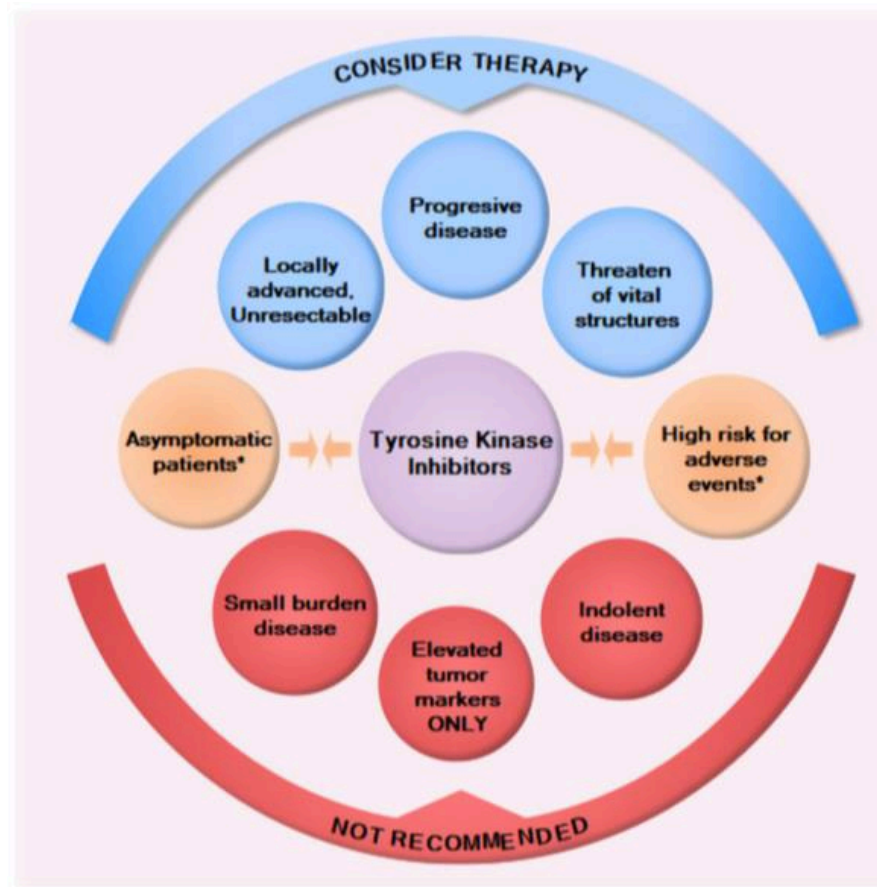

Figure 3. Schematic diagram of the main aspects of disease presentation to be considered before recommend or not MKI therapy in patients with metastatic MTC.

Despite the established benefits of MKI for PFS, it is essential to consider the several adverse effects often noticed during their use and how much they can impact the patients' life quality. The majority of MKI-related adverse events are familiar among the different drugs. The most frequent adverse events are diarrhea, rash, fatigue, and nausea. The most common AEs are usually of mild intensity (grade 1 or 2) and can be easily prevented or managed with symptom-related treatment, but in a non-negligible percentage of cases, dose reduction (up to 79% for cabozantinib and 35% for vandetanib) was needed in clinical trials (Elisei et al. 2013b; Viola et al. 2016). MKI-induced hypothyroidism is also frequent and requires an increase in the levothyroxine dose. Adverse events might be severe or life-threatening (G3–G4) in 5–10% of cases. MKI-related grade 5 adverse events have also been reported (de Groot, et al. 2007; Elisei, et al. 2013b; Lam, et

al. 2010; Scheffel, et al. 2013; Schlumberger et al. 2016; Schlumberger et al. 2009; Wells et al. 2012). Of interest, recent studies examining the use of vandetanib and sorafenib outside of a clinical trial have reported similar adverse event profiles (Chougnet, et al. 2015; de Castroneves et al. 2016).

In addition to the different side effect profiles of the MKIs, the attending physician must also take into account the patient's risk factors, past medical history, and adverse effect tolerance (Maia, et al. 2017). Particular caution should be taken when prescribing MKIs for patients with a medical history of hemoptysis and hemorrhages, tumor invading vital structures of the neck, radiation treatment of the neck or mediastinum since they may be at higher risk for hemorrhages and fistula formation, a rare but life-threatening antiangiogenic MKI adverse event (Blevins, et al. 2014). Vandetanib carries a higher risk for prolongation of the QT interval and should be avoided in patients with heart conduction disorders (Cabanillas, et al. 2014; Massicotte, et al. 2013). The use of vandetanib would be a better choice for patients whose occupation requires the use of the hands (e.g., carpenters, musicians) since the hand-foot syndrome is a common side effect of cabozantinib (Bastholt, et al. 2016). The management of side-effects related to MKI is essential to maximize clinical benefits and increase the patient's quality of life (Bastholt, et al. 2016; Grande, et al. 2013).

SELECTIVE TYROSINE KINASE INHIBITORS

Despite the advances in the management of metastatic MTC in the last decade, the clinical experience with the MKIs has been somewhat disappointing. While MKIs have increased the PFS, there was no improvement in OS. Virtually, all studies have shown a relatively low rate of partial responses, absence of complete response, and eventual tumor progression due to drug resistance. These drawbacks of MKI therapy may be partially explained by 'off-target' side-effects that limit the drug doses and consequently the degree of RET-specific inhibition. The vast and common adverse effects of MKIs results from concurrent inhibition of other targets, such as VEGFR2/KDR and lead to dose reductions or discontinuation (Romei et. al., 2016, Wells et. al., 2018). Recently, new next-generation small-molecule

TKIs designed for highly potent and selective targeting of oncogenic RET alterations have been developed with the goal of promote a potent RET pathway inhibition and improve the pharmacokinetic properties of the currently available MKIs (Subbiah et. al., 2018).

LOXO-292 and BLU-667

LOXO-292 is an orally bioavailable compound, selective and highly active RET inhibitor in preclinical models of RET-altered cancers *in vitro* and *in vivo*. In contrast to MKIs, LOXO-292 retains nanomolar potency against various RET alterations, with potential antineoplastic activity. A phase 1 study was designed to evaluate the safety, tolerability, pharmacokinetics and preliminary anti-tumor activity of LOXO-292 in patients with advanced solid tumors. The study included 82 patients, including 29 RET-mutant MTC tumors. The ORR in MTC patients was 45% (CI 95%: 24-68%). Tumor reduction was achieved in (9/20) 49% of MTC tumors, including a patient with a *RET* V804M mutation, and MKI pretreated patients. Ninety percent (19/24) of the MTCs had a $\geq 50\%$ decrease in serum calcitonin. Overall, the compound appeared to be well tolerated among the patients. AEs ($\geq 10\%$) were fatigue (20%), diarrhea (16%), constipation (15%), dry mouth (12%), nausea (12%) and dyspnea (11%). Only two treatment-related AEs \geq grade 3 were reported: tumor lysis syndrome (DLT) and increased ALT. Most MTC patients (93%; 27/29) remained on treatment (Subbiah et al. 2018b). ClinicalTrials.gov Identifier: NCT03157128.

BLU-667 is also a highly selective RET inhibitor. *In vitro*, BLU-667 demonstrated ≥ 10 -fold increased potency over approved MKIs against oncogenic *RET* variants and resistance mutants. *In vivo*, BLU-667 potently inhibited the growth of thyroid cancer xenografts driven by various *RET* mutations and fusions without VEGFR-2 inhibition. To investigate the clinical impact of BLU-667, a phase I, first-in-human, the dose-escalation study was conducted. Fifty-one patients were enrolled with unresectable advanced solid tumors. Of them, 29 patients were found to have *RET*-mutant MTC. Overall, BLU-667 appeared to be well tolerated among the patients. The most common AE was grade1 constipation (23%). Grades 3 to 4 AEs were also found, including hypertension (8%) and neutropenia (4%). Additional AEs

included fatigue, diarrhea and a decrease in white blood cells (2% each). There were no reports of grades 4/5 AEs (Subbiah, et al. 2018a). Of note, the closest BLU-667 kinase off-target identified was Janus kinase 1 (JAK1). The side effects of JAK inhibition (reduced reticulocytes, red blood cells, neutrophils/monocytes) has not observed among the patients tested, suggesting the preferential activity of BLU-667 for RET versus JAK. ClinicalTrials.gov Identifier: NCT03037385.

IMMUNOTHERAPY

In the last few years, immunotherapy has transitioned from a promising to a well-established option as an oncological treatment for several types of malignancies, acting as an immune checkpoint inhibitor (Emens, et al. 2017). Preclinical studies on MTC have revealed potential new treatments through the use of immunotherapy (Naoum, et al. 2018). Several ongoing trials are investigating this type of therapy, including a phase II trial studying a therapy directed toward cells presenting CEA (GI-6207), a therapy focused on programmed death ligand 1 (PDL1) with the use of pembrolizumab (Arasanz, et al. 2017). Despite the lack of published results regarding the efficacy of these compounds on advanced MTC, all of these drugs have the potential to serve as new treatments.

CONCLUSION AND PERSPECTIVES

MTC is a very rare cancer with a good prognosis when diagnosed at early stages. For patients with advanced or metastatic disease, there is no effective therapeutic, curative option. In recent years, MKI therapy led to increases in the PFS, but no changes in the OS has been demonstrated to date. These compounds commonly cause toxicity, and it is crucial to establish an appropriate stratification of the clinical risk of patients to whom these drugs will be administered. The relatively low rate of partial responses and eventual tumor progression indicate the need to synergistic combinations of therapeutic targets whereas significant off-target toxicities may occur, limiting the degree of TKI-specific inhibition. Recently, next-

generation small-molecule TKIs designed for highly potent and selective targeting of oncogenic RET alterations have been developed, and with the emergence of immunotherapy as an effective cancer treatment, there is hope for new promising drugs for the treatment of advanced MTC.

Financial support and sponsorship

This work was supported by grants from Coordenação de Aperfeiçoamento de Pessoal de Nível Superior (CAPES), Conselho Nacional de Desenvolvimento Científico e Tecnológico (CNPq), Fundação de Amparo à Pesquisa do Estado do Rio Grande do Sul (FAPERGS), and Fundo de Incentivo a Pesquisa e Eventos (FIPE), Hospital de Clínicas de Porto Alegre.

Conflicts of interest

A.L.M. has served as an advisor/speaker for Sanofi-Genzyme within the past 2 years. A.L.M. and C.V.F.V. have served as principal investigator and coordinator, respectively, in multicenter studies for Astra-Zeneca and Sanofi-Genzyme within the past 2 years. L.C., A.F.B., and M.A.S.D. have no conflicts of interest.

References

- Acton DS, Velthuyzen D, Lips CJ & Hoppener JW 2000 Multiple endocrine neoplasia type 2B mutation in human RET oncogene induces medullary thyroid carcinoma in transgenic mice. *Oncogene* **19** 3121-3125.
- Airaksinen MS & Saarma M 2002 The GDNF family: signaling, biological functions and therapeutic value. *Nat Rev Neurosci* **3** 383-394.
- Arao T, Matsumoto K, Furuta K, Kudo K, Kaneda H, Nagai T, Sakai K, Fujita Y, Tamura D, Aomatsu K, et al. 2011 Acquired drug resistance to vascular endothelial growth factor receptor 2 tyrosine kinase inhibitor in human vascular endothelial cells. *Anticancer Res* **31** 2787-2796.
- Arasanz H, Gato-Canas M, Zuazo M, Ibanez-Vea M, Breckpot K, Kochan G & Escors D 2017 PD1 signal transduction pathways in T cells. *Oncotarget* **8** 51936-51945.
- Barbosa SL, Rodien P, Leboulleux S, Niccoli-Sire P, Kraimps JL, Caron P, Archambeaud-Mouvieroux F, Conte-Devolx B, Rohmer V & Groupe d'Etude des Tumeurs E 2005 Ectopic adrenocorticotrophic hormone-syndrome in medullary carcinoma of the thyroid: a retrospective analysis and review of the literature. *Thyroid* **15** 618-623.
- Barroso-Sousa R, Lerario AM, Evangelista J, Papadia C, Lourenco DM, Jr., Lin CS, Kulcsar MA, Fragoso MC & Hoff AO 2014 Complete resolution of hypercortisolism with sorafenib in a patient with advanced medullary thyroid carcinoma and ectopic ACTH (adrenocorticotrophic hormone) syndrome. *Thyroid* **24** 1062-1066.
- Bastholt L, Kreissl MC, Fuhrer D, Maia AL, Locati LD, Maciel L, Wu Y, Heller KN, Webster A & Elisei R 2016 Effect of an Outreach Programme on Vandetanib Safety in Medullary Thyroid Cancer. *Eur Thyroid J* **5** 187-194.
- Bentzien F, Zuzow M, Heald N, Gibson A, Shi Y, Goon L, Yu P, Engst S, Zhang W, Huang D, et al. 2013 In vitro and in vivo activity of cabozantinib (XL184), an inhibitor of RET, MET, and VEGFR2, in a model of medullary thyroid cancer. *Thyroid* **23** 1569-1577.
- Beuselink B, Wolter P, Karadimou A, Elaidi R, Dumez H, Rogiers A, Van Cann T, Willems L, Body JJ, Berkens J, et al. 2012 Concomitant oral tyrosine kinase inhibitors and bisphosphonates in advanced renal cell carcinoma with bone metastases. *Br J Cancer* **107** 1665-1671.
- Bible KC, Suman VJ, Molina JR, Smallridge RC, Maples WJ, Menefee ME, Rubin J, Karlin N, Sideras K, Morris JC, 3rd, et al. 2014 A multicenter phase 2 trial of pazopanib in metastatic and progressive medullary thyroid carcinoma: MC057H. *J Clin Endocrinol Metab* **99** 1687-1693.
- Birchmeier C, Birchmeier W, Gherardi E & Vande Woude GF 2003 Met, metastasis, motility and more. *Nat Rev Mol Cell Biol* **4** 915-925.
- Boccaccio C & Comoglio PM 2006 Invasive growth: a MET-driven genetic programme for cancer and stem cells. *Nat Rev Cancer* **6** 637-645.
- Bordeaux MC, Forcet C, Granger L, Corset V, Bidaud C, Billaud M, Bredesen DE, Edery P & Mehlen P 2000 The RET proto-oncogene induces apoptosis: a novel mechanism for Hirschsprung disease. *EMBO J* **19** 4056-4063.
- Borrego S, Saez ME, Ruiz A, Gimm O, Lopez-Alonso M, Antinolo G & Eng C 1999 Specific polymorphisms in the RET proto-oncogene are over-represented in patients with Hirschsprung disease and may represent loci modifying phenotypic expression. *J Med Genet* **36** 771-774.
- Brandi ML, Gagel RF, Angeli A, Bilezikian JP, Beck-Peccoz P, Bordi C, Conte-Devolx B, Falchetti A, Gheri RG, Libroia A, et al. 2001 Guidelines for diagnosis and therapy of MEN type 1 and type 2. *J Clin Endocrinol Metab* **86** 5658-5671.
- Blevins DP, Dadu R, Hu M, Baik C, Balachandran D, Ross W, Gunn B & Cabanillas ME. 2014 Aerodigestive fistula formation as a rare side effect of antiangiogenic tyrosine kinase inhibitor therapy for thyroid cancer. *Thyroid*. **24** 918-22
- Brierley J & Sherman E 2012 The role of external beam radiation and targeted therapy in thyroid cancer. *Semin Radiat Oncol* **22** 254-262.

- Brierley JD & Tsang RW 1996 External radiation therapy in the treatment of thyroid malignancy. *Endocrinol Metab Clin North Am* **25** 141-157.
- Broekman F, Giovannetti E & Peters GJ 2011 Tyrosine kinase inhibitors: Multi-targeted or single-targeted? *World J Clin Oncol* **2** 80-93.
- Bugalho MJ, Santos JR & Sobrinho L 2005 Preoperative diagnosis of medullary thyroid carcinoma: fine needle aspiration cytology as compared with serum calcitonin measurement. *J Surg Oncol* **91** 56-60.
- Cabanillas ME, Hu MI & Jimenez C 2014 Medullary thyroid cancer in the era of tyrosine kinase inhibitors: to treat or not to treat--and with which drug--those are the questions. *J Clin Endocrinol Metab* **99** 4390-4396.
- Call JA, Caudill JS, McIver B & Foote RL 2013 A role for radiotherapy in the management of advanced medullary thyroid carcinoma: the mayo clinic experience. *Rare Tumors* **5** e37.
- Capp C, Wajner SM, Siqueira DR, Brasil BA, Meurer L & Maia AL 2010 Increased expression of vascular endothelial growth factor and its receptors, VEGFR-1 and VEGFR-2, in medullary thyroid carcinoma. *Thyroid* **20** 863-871.
- Carlomagno F, Guida T, Anaganti S, Provitera L, Kjaer S, McDonald NQ, Ryan AJ & Santoro M 2009 Identification of tyrosine 806 as a molecular determinant of RET kinase sensitivity to ZD6474. *Endocr Relat Cancer* **16** 233-241.
- Carlomagno F, Guida T, Anaganti S, Vecchio G, Fusco A, Ryan AJ, Billaud M & Santoro M 2004 Disease associated mutations at valine 804 in the RET receptor tyrosine kinase confer resistance to selective kinase inhibitors. *Oncogene* **23** 6056-6063.
- Carr LL, Mankoff DA, Goulart BH, Eaton KD, Capell PT, Kell EM, Bauman JE & Martins RG 2010 Phase II study of daily sunitinib in FDG-PET-positive, iodine-refractory differentiated thyroid cancer and metastatic medullary carcinoma of the thyroid with functional imaging correlation. *Clin Cancer Res* **16** 5260-5268.
- Carter MT, Yome JL, Marcil MN, Martin CA, Vanhorne JB & Mulligan LM 2001 Conservation of RET proto-oncogene splicing variants and implications for RET isoform function. *Cytogenet Cell Genet* **95** 169-176.
- Cassinelli G, Favini E, Degl'Innocenti D, Salvi A, De Petro G, Pierotti MA, Zunino F, Borrello MG & Lanzi C 2009 RET/PTC1-driven neoplastic transformation and proinvasive phenotype of human thyrocytes involve Met induction and beta-catenin nuclear translocation. *Neoplasia* **11** 10-21.
- Castinetti F, Waguespack SG, Machens A, Uchino S, Hasse-Lazar K, Sanso G, Else T, Dvorakova S, Qi XP, Elisei R, et al. 2019 Natural history, treatment, and long-term follow up of patients with multiple endocrine neoplasia type 2B: an international, multicentre, retrospective study. *Lancet Diabetes Endocrinol* **7** 213-220.
- Castroneves LA, Coura Filho G, de Freitas RMC, Salles R, Moyses RA, Lopez RVM, Pereira MAA, Tavares MR, Jorge AAL, Buchpiguel CA, et al. 2018 Comparison of 68Ga PET/CT to Other Imaging Studies in Medullary Thyroid Cancer: Superiority in Detecting Bone Metastases. *J Clin Endocrinol Metab* **103** 3250-3259.
- Ceolin L, Goularte APP, Ferreira CV, Romitti M & Maia AL 2018 Global DNA methylation profile in medullary thyroid cancer patients. *Exp Mol Pathol* **105** 110-114.
- Ceolin L, Romitti M, Siqueira DR, Vaz Ferreira C, Oliboni Scapineli J, Assis-Brazil B, Vieira Maximiliano R, Dias Amarante T, de Souza Nunes MC, Weber G, et al. 2016 Effect of 3'UTR RET Variants on RET mRNA Secondary Structure and Disease Presentation in Medullary Thyroid Carcinoma. *PLoS One* **11** e0147840.
- Ceolin L, Siqueira DR, Ferreira CV, Romitti M, Maia SC, Leiria L, Crispim D, Ashton-Prolla P & Maia AL 2012a Additive effect of RET polymorphisms on sporadic medullary thyroid carcinoma susceptibility and tumor aggressiveness. *Eur J Endocrinol* **166** 847-854.
- Ceolin L, Siqueira DR, Romitti M, Ferreira CV & Maia AL 2012b Molecular basis of medullary thyroid carcinoma: the role of RET polymorphisms. *Int J Mol Sci* **13** 221-239.

- Choi JB, Lee SG, Kim MJ, Kim TH, Ban EJ, Lee CR, Lee J, Kang SW, Jeong JJ, Nam KH, et al. 2018 Dynamic risk stratification in medullary thyroid carcinoma: Single institution experiences. *Medicine (Baltimore)* **97** e9686.
- Chougnnet CN, Borget I, Leboulleux S, de la Fouchardiere C, Bonichon F, Criniere L, Niccoli P, Bardet S, Schneegans O, Zanetta S, et al. 2015 Vandetanib for the treatment of advanced medullary thyroid cancer outside a clinical trial: results from a French cohort. *Thyroid* **25** 386-391.
- Ciampi R, Mian C, Fugazzola L, Cosci B, Romei C, Barollo S, Cirello V, Bottici V, Marconcini G, Rosa PM, et al. 2013 Evidence of a low prevalence of RAS mutations in a large medullary thyroid cancer series. *Thyroid* **23** 50-57.
- Cohen EE, Rosen LS, Vokes EE, Kies MS, Forastiere AA, Worden FP, Kane MA, Sherman E, Kim S, Bycott P, et al. 2008 Axitinib is an active treatment for all histologic subtypes of advanced thyroid cancer: results from a phase II study. *J Clin Oncol* **26** 4708-4713.
- Cooper E & Spaulding SW 1984 Histone and high mobility group protein phosphorylation in the thyroid: regulation by cyclic nucleotides. *Endocrinology* **115** 2324-2331.
- Corso S, Migliore C, Ghiso E, De Rosa G, Comoglio PM & Giordano S 2008 Silencing the MET oncogene leads to regression of experimental tumors and metastases. *Oncogene* **27** 684-693.
- Cox TM, Fagan EA, Hillyard CJ, Allison DJ & Chadwick VS 1979 Role of calcitonin in diarrhoea associated with medullary carcinoma of the thyroid. *Gut* **20** 629-633.
- Da Silva AM, Maciel RM, Da Silva MR, Toledo SR, De Carvalho MB & Cerutti JM 2003 A novel germ-line point mutation in RET exon 8 (Gly(533)Cys) in a large kindred with familial medullary thyroid carcinoma. *J Clin Endocrinol Metab* **88** 5438-5443.
- de Castroneves LA, Negrao MV, de Freitas RM, Papadia C, Lima JV, Jr., Fukushima JT, Simao EF, Kulcsar MA, Tavares MR, Jorge AA, et al. 2016 Sorafenib for the Treatment of Progressive Metastatic Medullary Thyroid Cancer: Efficacy and Safety Analysis. *Thyroid* **26** 414-419.
- de Groot JW, Zonnenberg BA, van Ufford-Mannesse PQ, de Vries MM, Links TP, Lips CJ & Voest EE 2007 A phase II trial of imatinib therapy for metastatic medullary thyroid carcinoma. *J Clin Endocrinol Metab* **92** 3466-3469.
- Decker RA, Peacock ML & Watson P 1998 Hirschsprung disease in MEN 2A: increased spectrum of RET exon 10 genotypes and strong genotype-phenotype correlation. *Hum Mol Genet* **7** 129-134.
- Drosten M, Hilken G, Bockmann M, Rodicker F, Mise N, Cranston AN, Dahmen U, Ponder BA & Putzer BM 2004 Role of MEN2A-derived RET in maintenance and proliferation of medullary thyroid carcinoma. *J Natl Cancer Inst* **96** 1231-1239.
- Dvorakova S, Vaclavikova E, Sykorova V, Vcelak J, Novak Z, Duskova J, Ryska A, Laco J, Cap J, Kodetova D, et al. 2008 Somatic mutations in the RET proto-oncogene in sporadic medullary thyroid carcinomas. *Molecular and Cellular Endocrinology* **284** 21-27.
- Elisei R, Cosci B, Romei C, Bottici V, Renzini G, Molinaro E, Agate L, Vivaldi A, Faviana P, Basolo F, et al. 2008 Prognostic significance of somatic RET oncogene mutations in sporadic medullary thyroid cancer: a 10-year follow-up study. *J Clin Endocrinol Metab* **93** 682-687.
- Elisei R, Lorusso L, Piaggi P, Torregrossa L, Pellegrini G, Molinaro E, Agate L, Bottici V, Pani F, Cacciato Insilla A, et al. 2015 Elevated level of serum carbohydrate antigen 19.9 as predictor of mortality in patients with advanced medullary thyroid cancer. *Eur J Endocrinol* **173** 297-304.
- Elisei R, Lorusso L, Romei C, Bottici V, Mazzeo S, Giani C, Fiore E, Torregrossa L, Insilla AC, Basolo F, et al. 2013a Medullary thyroid cancer secreting carbohydrate antigen 19-9 (Ca 19-9): a fatal case report. *J Clin Endocrinol Metab* **98** 3550-3554.
- Elisei R, Romei C, Renzini G, Bottici V, Cosci B, Molinaro E, Agate L, Cappagli V, Miccoli P, Berti P, et al. 2012 The timing of total thyroidectomy in RET gene mutation carriers could be personalized and safely planned on the basis of serum calcitonin: 18 years experience at one single center. *J Clin Endocrinol Metab* **97** 426-435.
- Elisei R, Schlumberger MJ, Muller SP, Schoffski P, Brose MS, Shah MH, Licitra L, Jarzab B, Medvedev V, Kreissl MC, et al. 2013b Cabozantinib in progressive medullary thyroid cancer. *J Clin Oncol* **31** 3639-3646.

- Emens LA, Ascierto PA, Darcy PK, Demaria S, Eggermont AMM, Redmond WL, Seliger B & Marincola FM 2017 Cancer immunotherapy: Opportunities and challenges in the rapidly evolving clinical landscape. *Eur J Cancer* **81** 116-129.
- Eng C, Clayton D, Schuffenecker I, Lenoir G, Cote G, Gagel RF, van Amstel HK, Lips CJ, Nishisho I, Takai SI, et al. 1996a The relationship between specific RET proto-oncogene mutations and disease phenotype in multiple endocrine neoplasia type 2. International RET mutation consortium analysis. *JAMA* **276** 1575-1579.
- Eng C, Mulligan LM, Healey CS, Houghton C, Frilling A, Raue F, Thomas GA & Ponder BA 1996b Heterogeneous mutation of the RET proto-oncogene in subpopulations of medullary thyroid carcinoma. *Cancer Res* **56** 2167-2170.
- Eng C, Mulligan LM, Smith DP, Healey CS, Frilling A, Raue F, Neumann HP, Pfragner R, Behmel A, Lorenzo MJ, et al. 1995 Mutation of the RET protooncogene in sporadic medullary thyroid carcinoma. *Genes Chromosomes Cancer* **12** 209-212.
- Farooki A, Leung V, Tala H & Tuttle RM 2012 Skeletal-related events due to bone metastases from differentiated thyroid cancer. *J Clin Endocrinol Metab* **97** 2433-2439.
- Fernandez-Medarde A & Santos E 2011 Ras in cancer and developmental diseases. *Genes Cancer* **2** 344-358.
- Fernandez RM, Pecina A, Antinolo G, Navarro E & Borrego S 2006 Analysis of RET polymorphisms and haplotypes in the context of sporadic medullary thyroid carcinoma. *Thyroid* **16** 411-417.
- Fox E, Widemann BC, Chuk MK, Marcus L, Aikin A, Whitcomb PO, Merino MJ, Lodish M, Dombi E, Steinberg SM, et al. 2013 Vandetanib in children and adolescents with multiple endocrine neoplasia type 2B associated medullary thyroid carcinoma. *Clin Cancer Res* **19** 4239-4248.
- Frank-Raue K, Rybicki LA, Erlic Z, Schweizer H, Winter A, Milos I, Toledo SP, Toledo RA, Tavares MR, Alevizaki M, et al. 2011 Risk profiles and penetrance estimations in multiple endocrine neoplasia type 2A caused by germline RET mutations located in exon 10. *Hum Mutat* **32** 51-58.
- Fromigue J, De Baere T, Baudin E, Dromain C, Leboulleux S & Schlumberger M 2006 Chemoembolization for liver metastases from medullary thyroid carcinoma. *J Clin Endocrinol Metab* **91** 2496-2499.
- Gagel RF, Levy ML, Donovan DT, Alford BR, Wheeler T & Tschen JA 1989 Multiple endocrine neoplasia type 2a associated with cutaneous lichen amyloidosis. *Ann Intern Med* **111** 802-806.
- Giraudet AL, Vanel D, Leboulleux S, Auperin A, Dromain C, Chami L, Ny Tovo N, Lumbroso J, Lassau N, Bonniaud G, et al. 2007 Imaging medullary thyroid carcinoma with persistent elevated calcitonin levels. *J Clin Endocrinol Metab* **92** 4185-4190.
- Girelli ME, Nacamulli D, Pelizzo MR, De Vido D, Mian C, Piccolo M & Busnardo B 1998 Medullary thyroid carcinoma: Clinical features and long-term follow-up of seventy-eight patients treated between 1969 and 1986. *Thyroid* **8** 517-523.
- Gonzatti-Haces M, Park M, Dean M, Blair DG & Vande Woude GF 1986 The human met oncogene is a member of the tyrosine kinase family. *Princess Takamatsu Symp* **17** 221-232.
- Grande E, Kreissl MC, Filetti S, Newbold K, Reinisch W, Robert C, Schlumberger M, Tolstrup LK, Zamorano JL & Capdevila J 2013 Vandetanib in advanced medullary thyroid cancer: review of adverse event management strategies. *Adv Ther* **30** 945-966.
- Hadoux J & Schlumberger M 2017 Chemotherapy and tyrosine-kinase inhibitors for medullary thyroid cancer. *Best Pract Res Clin Endocrinol Metab* **31** 335-347.
- Hannah-Shmouni F, Stratakis CA & Koch CA 2016 Flushing in (neuro)endocrinology. *Rev Endocr Metab Disord* **17** 373-380.
- Haugen BR, Alexander EK, Bible KC, Doherty GM, Mandel SJ, Nikiforov YE, Pacini F, Randolph GW, Sawka AM, Schlumberger M, et al. 2015 American Thyroid Association Management Guidelines for Adult Patients with Thyroid Nodules and Differentiated Thyroid Cancer: The American Thyroid Association Guidelines Task Force on Thyroid Nodules and Differentiated Thyroid Cancer. *Thyroid* **26** 1-133.

- Heilmann AM, Subbiah V, Wang K, Sun JX, Elvin JA, Chmielecki J, Sherman SI, Murthy R, Busaidy NL, Subbiah I, et al. 2016 Comprehensive Genomic Profiling of Clinically Advanced Medullary Thyroid Carcinoma. *Oncology* **90** 339-346.
- Heshmati HM, Gharib H, van Heerden JA & Sizemore GW 1997 Advances and controversies in the diagnosis and management of medullary thyroid carcinoma. *Am J Med* **103** 60-69.
- Jacinto E, Facchinetti V, Liu D, Soto N, Wei S, Jung SY, Huang Q, Qin J & Su B 2006 SIN1/MIP1 maintains rictor-mTOR complex integrity and regulates Akt phosphorylation and substrate specificity. *Cell* **127** 125-137.
- Jarzab B, Szpak-Ulczo S, Wloch J, Czarniecka A & Krajewska J 2013 Timing and criteria for prophylactic thyroidectomy in asymptomatic RET carriers - the role of Ct serum level. *Thyroid Res* **6 Suppl 1** S9.
- Johansson E, Andersson L, Ornros J, Carlsson T, Ingesson-Carlsson C, Liang S, Dahlberg J, Jansson S, Parrillo L, Zoppoli P, et al. 2015 Revising the embryonic origin of thyroid C cells in mice and humans. *Development* **142** 3519-3528.
- Karanikas G, Moameni A, Poetzi C, Zettinig G, Kaserer K, Bieglmayer C, Niederle B, Dudczak R & Pirich C 2004 Frequency and relevance of elevated calcitonin levels in patients with neoplastic and nonneoplastic thyroid disease and in healthy subjects. *J Clin Endocrinol Metab* **89** 515-519.
- Kasprzak L, Nolet S, Gaboury L, Pavia C, Villabona C, Rivera-Fillat F, Oriola J & Foulkes WD 2001 Familial medullary thyroid carcinoma and prominent corneal nerves associated with the germline V804M and V778I mutations on the same allele of RET. *J Med Genet* **38** 784-787.
- Kawai K, Iwashita T, Murakami H, Hiraiwa N, Yoshiki A, Kusakabe M, Ono K, Iida K, Nakayama A & Takahashi M 2000 Tissue-specific carcinogenesis in transgenic mice expressing the RET proto-oncogene with a multiple endocrine neoplasia type 2A mutation. *Cancer Res* **60** 5254-5260.
- Kebebew E, Greenspan FS, Clark OH, Woeber KA & Grunwell J 2005 Extent of disease and practice patterns for medullary thyroid cancer. *J Am Coll Surg* **200** 890-896.
- Kebebew E, Ituarte PH, Siperstein AE, Duh QY & Clark OH 2000 Medullary thyroid carcinoma: clinical characteristics, treatment, prognostic factors, and a comparison of staging systems. *Cancer* **88** 1139-1148.
- Kihara M, Miyauchi A, Yoshida H, Yamada O, Masuoka H, Yabuta T, Higashiyama T, Fukushima M, Ito Y, Kobayashi K, et al. 2014 Tandem Germline RET Mutations in a Family Pathogenetic for Multiple Endocrine Neoplasia 2B, Confirmed by a Natural Experiment. *Eur Thyroid J* **3** 272-277.
- Kouvaraki MA, Liakou C, Paraschi A, Dimas K, Patsouris E, Tseleni-Balafouta S, Rassidakis GZ & Moraitis D 2011 Activation of mTOR signaling in medullary and aggressive papillary thyroid carcinomas. *Surgery* **150** 1258-1265.
- Krasilnikov MA 2000 Phosphatidylinositol-3 kinase dependent pathways: the role in control of cell growth, survival, and malignant transformation. *Biochemistry (Mosc)* **65** 59-67.
- Kuo EJ, Sho S, Li N, Zanoeco KA, Yeh MW & Livhits MJ 2018 Risk Factors Associated With Reoperation and Disease-Specific Mortality in Patients With Medullary Thyroid Carcinoma. *JAMA Surg* **153** 52-59.
- Kwon H, Kim WG, Sung TY, Jeon MJ, Song DE, Lee YM, Yoon JH, Chung KW, Hong SJ, Baek JH, et al. 2016 Changing trends in the clinicopathological features and clinical outcomes of medullary thyroid carcinoma. *J Surg Oncol* **113** 152-158.
- Lam ET, Ringel MD, Kloos RT, Prior TW, Knopp MV, Liang J, Sammet S, Hall NC, Wakely PE, Jr., Vasko VV, et al. 2010 Phase II clinical trial of sorafenib in metastatic medullary thyroid cancer. *J Clin Oncol* **28** 2323-2330.
- Leboulleux S, Baudin E, Travagli JP & Schlumberger M 2004 Medullary thyroid carcinoma. *Clin Endocrinol (Oxf)* **61** 299-310.
- Lemmon MA & Schlessinger J 2010 Cell signaling by receptor tyrosine kinases. *Cell* **141** 1117-1134.
- Lim H, Devesa SS, Sosa JA, Check D & Kitahara CM 2017 Trends in Thyroid Cancer Incidence and Mortality in the United States, 1974-2013. *JAMA* **317** 1338-1348.

- Lim SM, Chang H, Yoon MJ, Hong YK, Kim H, Chung WY, Park CS, Nam KH, Kang SW, Kim MK, et al. 2013 A multicenter, phase II trial of everolimus in locally advanced or metastatic thyroid cancer of all histologic subtypes. *Ann Oncol* **24** 3089-3094.
- Lindsey SC, Ganly I, Palmer F & Tuttle RM 2015 Response to initial therapy predicts clinical outcomes in medullary thyroid cancer. *Thyroid* **25** 242-249.
- Liu X, Shen T, Mooers BHM, Hilberg F & Wu J 2018 Drug resistance profiles of mutations in the RET kinase domain. *Br J Pharmacol* **175** 3504-3515.
- Liu X, Yao W, Newton RC & Scherle PA 2008 Targeting the c-MET signaling pathway for cancer therapy. *Expert Opin Investig Drugs* **17** 997-1011.
- Machens A & Dralle H 2010 Biomarker-based risk stratification for previously untreated medullary thyroid cancer. *J Clin Endocrinol Metab* **95** 2655-2663.
- Machens A, Lorenz K, Weber F & Dralle H 2018 Genotype-specific progression of hereditary medullary thyroid cancer. *Hum Mutat* **39** 860-869.
- Machens A, Niccoli-Sire P, Hoegel J, Frank-Raue K, van Vroonhoven TJ, Roehrer HD, Wahl RA, Lamesch P, Raue F, Conte-Devolx B, et al. 2003 Early malignant progression of hereditary medullary thyroid cancer. *N Engl J Med* **349** 1517-1525.
- Maciel RMB, Camacho CP, Assumpcao LVM, Bufalo NE, Carvalho AL, de Carvalho GA, Castroneves LA, de Castro FM, Jr., Ceolin L, Cerutti JM, et al. 2019 Genotype and phenotype landscape of MEN2 in 554 medullary thyroid cancer patients: the BrasMEN study. *Endocr Connect* **8** 289-298.
- Mahler C, Verhelst J, de Longueville M & Harris A 1990 Long-term treatment of metastatic medullary thyroid carcinoma with the somatostatin analogue octreotide. *Clin Endocrinol (Oxf)* **33** 261-269.
- Maia AL, Siqueira DR, Kulcsar MA, Tincani AJ, Mazeto GM & Maciel LM 2014 Diagnosis, treatment, and follow-up of medullary thyroid carcinoma: recommendations by the Thyroid Department of the Brazilian Society of Endocrinology and Metabolism. *Arq Bras Endocrinol Metabol* **58** 667-700.
- Maia AL, Wajner SM & Vargas CV 2017 Advances and controversies in the management of medullary thyroid carcinoma. *Curr Opin Oncol* **29** 25-32.
- Makri A, Akshintala S, Derse-Anthony C, Widemann B, Stratakis CA, Glod J & Lodish M 2018 Multiple Endocrine Neoplasia Type 2B Presents Early in Childhood but Often Is Undiagnosed for Years. *J Pediatr* **203** 447-449.
- Martin J, Masri J, Bernath A, Nishimura RN & Gera J 2008 Hsp70 associates with Rictor and is required for mTORC2 formation and activity. *Biochem Biophys Res Commun* **372** 578-583.
- Martinez SR, Beal SH, Chen A, Chen SL & Schneider PD 2010 Adjuvant external beam radiation for medullary thyroid carcinoma. *J Surg Oncol* **102** 175-178.
- Massaro F, Dolcino M, Degrandi R, Ferone D, Mussap M, Minuto F & Giusti M 2009 Calcitonin assay in wash-out fluid after fine-needle aspiration biopsy in patients with a thyroid nodule and border-line value of the hormone. *J Endocrinol Invest* **32** 308-312.
- Massicotte MH, Borget I, Broutin S, Baracos VE, Leboulleux S, Baudin E, Paci A, Deroussent A, Schlumberger M & Antoun S 2013 Body composition variation and impact of low skeletal muscle mass in patients with advanced medullary thyroid carcinoma treated with vandetanib: results from a placebo-controlled study. *J Clin Endocrinol Metab* **98** 2401-2408.
- Mathiesen JS, Habra MA, Bassett JHD, Choudhury SM, Balasubramanian SP, Howlett TA, Robinson BG, Gimenez-Roqueplo AP, Castinetti F, Vestergaard P, et al. 2017 Risk Profile of the RET A883F Germline Mutation: An International Collaborative Study. *J Clin Endocrinol Metab* **102** 2069-2074.
- Meijer JA, le Cessie S, van den Hout WB, Kievit J, Schoones JW, Romijn JA & Smit JW 2010 Calcitonin and carcinoembryonic antigen doubling times as prognostic factors in medullary thyroid carcinoma: a structured meta-analysis. *Clin Endocrinol (Oxf)* **72** 534-542.
- Menko FH, van der Luijt RB, de Valk IA, Toorians AW, Sepers JM, van Diest PJ & Lips CJ 2002 Atypical MEN type 2B associated with two germline RET mutations on the same allele not involving codon 918. *J Clin Endocrinol Metab* **87** 393-397.
- Meric-Bernstam F & Gonzalez-Angulo AM 2009 Targeting the mTOR signaling network for cancer therapy. *J Clin Oncol* **27** 2278-2287.

- Mian C, Perrino M, Colombo C, Cavedon E, Pennelli G, Ferrero S, De Leo S, Sarais C, Cacciatore C, Manfredi GI, et al. 2014 Refining calcium test for the diagnosis of medullary thyroid cancer: cutoffs, procedures, and safety. *J Clin Endocrinol Metab* **99** 1656-1664.
- Michiels FM, Chappuis S, Caillou B, Pasini A, Talbot M, Monier R, Lenoir GM, Feunteun J & Billaud M 1997 Development of medullary thyroid carcinoma in transgenic mice expressing the RET protooncogene altered by a multiple endocrine neoplasia type 2A mutation. *Proc Natl Acad Sci U S A* **94** 3330-3335.
- Milman S, Arnold JL, Price M, Negassa A, Surks MI, Fleischer N & Whitney KD 2015 Medullary Thyroid Cancer That Stains Negative for Ca 19-9 Has Decreased Metastatic Potential. *Endocr Pract* **21** 590-594.
- Milman S, Whitney KD & Fleischer N 2011 Metastatic medullary thyroid cancer presenting with elevated levels of CA 19-9 and CA 125. *Thyroid* **21** 913-916.
- Modigliani E, Cohen R, Campos JM, Conte-Devolx B, Maes B, Boneu A, Schlumberger M, Bigorgne JC, Dumontier P, Leclerc L, et al. 1998 Prognostic factors for survival and for biochemical cure in medullary thyroid carcinoma: results in 899 patients. The GETC Study Group. Groupe d'etude des tumeurs a calcitonine. *Clin Endocrinol (Oxf)* **48** 265-273.
- Moura MM, Cavaco BM & Leite V 2015 RAS proto-oncogene in medullary thyroid carcinoma. *Endocr Relat Cancer* **22** R235-252.
- Moura MM, Cavaco BM, Pinto AE & Leite V 2011 High prevalence of RAS mutations in RET-negative sporadic medullary thyroid carcinomas. *J Clin Endocrinol Metab* **96** E863-868.
- Mulligan LM 2014 RET revisited: expanding the oncogenic portfolio. *Nature Reviews Cancer* **14** 173-186.
- Mulligan LM 2018 65 YEARS OF THE DOUBLE HELIX: Exploiting insights on the RET receptor for personalized cancer medicine. *Endocr Relat Cancer* **25** T189-T200.
- Myers SM, Eng C, Ponder BA & Mulligan LM 1995 Characterization of RET proto-oncogene 3' splicing variants and polyadenylation sites: a novel C-terminus for RET. *Oncogene* **11** 2039-2045.
- Naoum GE, Morkos M, Kim B & Arafat W 2018 Novel targeted therapies and immunotherapy for advanced thyroid cancers. *Mol Cancer* **17** 51.
- Nella AA, Lodish MB, Fox E, Balis FM, Quezado MM, Whitcomb PO, Derdak J, Kebebew E, Widemann BC & Stratakis CA 2014 Vandetanib successfully controls medullary thyroid cancer-related Cushing syndrome in an adolescent patient. *J Clin Endocrinol Metab* **99** 3055-3059.
- Nikiforova MN, Wald AI, Roy S, Durso MB & Nikiforov YE 2013 Targeted next-generation sequencing panel (ThyroSeq) for detection of mutations in thyroid cancer. *J Clin Endocrinol Metab* **98** E1852-1860.
- Nilsson M & Williams D 2016 On the Origin of Cells and Derivation of Thyroid Cancer: C Cell Story Revisited. *Eur Thyroid J* **5** 79-93.
- Nocera M, Baudin E, Pellegriti G, Cailleux AF, Mechelany-Corone C & Schlumberger M 2000 Treatment of advanced medullary thyroid cancer with an alternating combination of doxorubicin-streptozocin and 5 FU-dacarbazine. Groupe d'Etude des Tumeurs a Calcitonine (GETC). *Br J Cancer* **83** 715-718.
- Papotti M, Olivero M, Volante M, Negro F, Prat M, Comoglio PM & DiRenzo MF 2000 Expression of Hepatocyte Growth Factor (HGF) and its Receptor (MET) in Medullary Carcinoma of the Thyroid. *Endocr Pathol* **11** 19-30.
- Park M, Gonzatti-Haces M, Dean M, Blair DG, Testa JR, Bennett DD, Copeland T, Oroszlan S & Vande Woude G 1986 The met oncogene: a new member of the tyrosine kinase family and a marker for cystic fibrosis. *Cold Spring Harb Symp Quant Biol* **51 Pt 2** 967-975.
- Pecce V, Sponziello M, Damante G, Rosignolo F, Durante C, Lamartina L, Grani G, Russo D, di Gioia CR, Filetti S, et al. 2018 A synonymous RET substitution enhances the oncogenic effect of an in-cis missense mutation by increasing constitutive splicing efficiency. *PLoS Genet* **14** e1007678.
- Pelizzo MR, Boschin IM, Bernante P, Toniato A, Piotto A, Pagetta C, Nibale O, Rampin L, Muzzio PC & Rubello D 2007 Natural history, diagnosis, treatment and outcome of medullary thyroid cancer: 37 years experience on 157 patients. *Eur J Surg Oncol* **33** 493-497.

- Punales MK, da Rocha AP, Meotti C, Gross JL & Maia AL 2008 Clinical and oncological features of children and young adults with multiple endocrine neoplasia type 2A. *Thyroid* **18** 1261-1268.
- Punales MK, Graf H, Gross JL & Maia AL 2003 RET codon 634 mutations in multiple endocrine neoplasia type 2: variable clinical features and clinical outcome. *J Clin Endocrinol Metab* **88** 2644-2649.
- Rimbaud JC, Jian R, Flourie B, Hautefeuille M, Salmeron M, Thuillier F, Ruskone A, Florent C, Chaoui F & Bernier JJ 1988 Pathophysiological study of diarrhoea in a patient with medullary thyroid carcinoma. Evidence against a secretory mechanism and for the role of shortened colonic transit time. *Gut* **29** 537-543.
- Randle RW, Balentine CJ, Levenson GE, Havlena JA, Sippel RS, Schneider DF & Pitt SC 2017 Trends in the presentation, treatment, and survival of patients with medullary thyroid cancer over the past 30 years. *Surgery* **161** 137-146.
- Raue F & Frank-Raue K 2009 Genotype-phenotype relationship in multiple endocrine neoplasia type 2. Implications for clinical management. *Hormones (Athens)* **8** 23-28.
- Resteghini C, Cavalieri S, Galbiati D, Granata R, Alfieri S, Bergamini C, Bossi P, Licitra L & Locati LD 2017 Management of tyrosine kinase inhibitors (TKI) side effects in differentiated and medullary thyroid cancer patients. *Best Pract Res Clin Endocrinol Metab* **31** 349-361.
- Ricarte-Filho JC, Ryder M, Chitale DA, Rivera M, Heguy A, Ladanyi M, Janakiraman M, Solit D, Knauf JA, Tuttle RM, et al. 2009 Mutational profile of advanced primary and metastatic radioactive iodine-refractory thyroid cancers reveals distinct pathogenetic roles for BRAF, PIK3CA, and AKT1. *Cancer Res* **69** 4885-4893.
- Roman S, Lin R & Sosa JA 2006 Prognosis of medullary thyroid carcinoma: demographic, clinical, and pathologic predictors of survival in 1252 cases. *Cancer* **107** 2134-2142.
- Romei C, Ciampi R, Casella F, Tacito A, Torregrossa L, Ugolini C, Basolo F, Materazzi G, Vitti P & Elisei R 2018 RET mutation heterogeneity in primary advanced medullary thyroid cancers and their metastases. *Oncotarget* **9** 9875-9884.
- Romei C, Ciampi R & Elisei R 2016 A comprehensive overview of the role of the RET proto-oncogene in thyroid carcinoma. *Nat Rev Endocrinol* **12** 192-202.
- Rosario PW & Calsolari MR 2016 Usefulness of Serum Calcitonin in Patients Without a Suspicious History of Medullary Thyroid Carcinoma and with Thyroid Nodules Without an Indication for Fine-Needle Aspiration or with Benign Cytology. *Horm Metab Res* **48** 372-376.
- Santarpia L, Myers JN, Sherman SI, Trimarchi F, Clayman GL & El-Naggar AK 2010 Genetic alterations in the RAS/RAF/mitogen-activated protein kinase and phosphatidylinositol 3-kinase/Akt signaling pathways in the follicular variant of papillary thyroid carcinoma. *Cancer* **116** 2974-2983.
- Sarika HL, Papathoma A, Garofalaki M, Saltiki K, Pappa T, Pazaitou-Panayiotou K, Anastasiou E & Alevizaki M 2015 Genetic screening of patients with medullary thyroid cancer in a referral center in Greece during the past two decades. *Eur J Endocrinol* **172** 501-509.
- Scapinelli JO, Ceolin L, Punales MK, Dora JM & Maia AL 2016 MEN 2A-related cutaneous lichen amyloidosis: report of three kindred and systematic literature review of clinical, biochemical and molecular characteristics. *Fam Cancer* **15** 625-633.
- Scheffel RS, Dora JM, Siqueira DR, Burtet LM, Cerski MR & Maia AL 2013 Toxic cardiomyopathy leading to fatal acute cardiac failure related to vandetanib: a case report with histopathological analysis. *Eur J Endocrinol* **168** K51-54.
- Schlumberger M, Bastholt L, Dralle H, Jarzab B, Pacini F, Smit JW & European Thyroid Association Task F 2012 2012 European thyroid association guidelines for metastatic medullary thyroid cancer. *Eur Thyroid J* **1** 5-14.
- Schlumberger M, Elisei R, Muller S, Schoffski P, Brose M, Shah M, Licitra L, Krajewska J, Kreissl MC, Niederle B, et al. 2017 Overall survival analysis of EXAM, a phase III trial of cabozantinib in patients with radiographically progressive medullary thyroid carcinoma. *Ann Oncol* **28** 2813-2819.

- Schlumberger M, Jarzab B, Cabanillas ME, Robinson B, Pacini F, Ball DW, McCaffrey J, Newbold K, Allison R, Martins RG, et al. 2016 A Phase II Trial of the Multitargeted Tyrosine Kinase Inhibitor Lenvatinib (E7080) in Advanced Medullary Thyroid Cancer. *Clin Cancer Res* **22** 44-53.
- Schlumberger MJ, Elisei R, Bastholt L, Wirth LJ, Martins RG, Locati LD, Jarzab B, Pacini F, Daumerie C, Droz JP, et al. 2009 Phase II study of safety and efficacy of motesanib in patients with progressive or symptomatic, advanced or metastatic medullary thyroid cancer. *J Clin Oncol* **27** 3794-3801.
- Schmid KW 2015 Histopathology of C Cells and Medullary Thyroid Carcinoma. *Recent Results Cancer Res* **204** 41-60.
- Schneider TC, de Wit D, Links TP, van Erp NP, van der Hoeven JJ, Gelderblom H, van Wezel T, van Eijk R, Morreau H, Guchelaar HJ, et al. 2015 Beneficial Effects of the mTOR Inhibitor Everolimus in Patients with Advanced Medullary Thyroid Carcinoma: Subgroup Results of a Phase II Trial. *Int J Endocrinol* **2015** 348124.
- Schwartz DL, Rana V, Shaw S, Yazbeck C, Ang KK, Morrison WH, Rosenthal DI, Hoff A, Evans DB, Clayman GL, et al. 2008 Postoperative radiotherapy for advanced medullary thyroid cancer--local disease control in the modern era. *Head Neck* **30** 883-888.
- Scollo C, Baudin E, Travagli JP, Caillou B, Bellon N, Leboulleux S & Schlumberger M 2003 Rationale for central and bilateral lymph node dissection in sporadic and hereditary medullary thyroid cancer. *J Clin Endocrinol Metab* **88** 2070-2075.
- Sekulic A, Hudson CC, Homme JL, Yin P, Otterness DM, Karnitz LM & Abraham RT 2000 A direct linkage between the phosphoinositide 3-kinase-AKT signaling pathway and the mammalian target of rapamycin in mitogen-stimulated and transformed cells. *Cancer Res* **60** 3504-3513.
- Sherman SI, Clary DO, Elisei R, Schlumberger MJ, Cohen EE, Schoffski P, Wirth LJ, Mangeshkar M, Aftab DT & Brose MS 2016 Correlative analyses of RET and RAS mutations in a phase 3 trial of cabozantinib in patients with progressive, metastatic medullary thyroid cancer. *Cancer* **122** 3856-3864.
- Shimizu K, Goldfarb M, Suard Y, Perucho M, Li Y, Kamata T, Feramisco J, Stavnezer E, Fogh J & Wigler MH 1983 Three human transforming genes are related to the viral ras oncogenes. *Proc Natl Acad Sci U S A* **80** 2112-2116.
- Skinner MA, Moley JA, Dille WG, Owzar K, DeBenedetti MK & Wells SA, Jr. 2005 Prophylactic thyroidectomy in multiple endocrine neoplasia type 2A. *N Engl J Med* **353** 1105-1113.
- Smith-Hicks CL, Sizer KC, Powers JF, Tischler AS & Costantini F 2000 C-cell hyperplasia, pheochromocytoma and sympathoadrenal malformation in a mouse model of multiple endocrine neoplasia type 2B. *EMBO J* **19** 612-622.
- Sosa JA, Duh QY & Doherty G 2017 Striving for Clarity About the Best Approach to Thyroid Cancer Screening and Treatment: Is the Pendulum Swinging Too Far? *JAMA Surg* **152** 721-722.
- Sponziello M, Durante C, Boichard A, Dima M, Puppini C, Verrienti A, Tamburrano G, Di Rocco G, Redler A, Lacroix L, et al. 2014 Epigenetic-related gene expression profile in medullary thyroid cancer revealed the overexpression of the histone methyltransferases EZH2 and SMYD3 in aggressive tumours. *Molecular and Cellular Endocrinology* **392** 8-13.
- Subbiah V, Gainor JF, Rahal R, Brubaker JD, Kim JL, Maynard M, Hu W, Cao Q, Sheets MP, Wilson D, et al. 2018a Precision Targeted Therapy with BLU-667 for RET-Driven Cancers. *Cancer Discov* **8** 836-849.
- Subbiah V, Velcheti V, Tuch BB, Ebata K, Busaidy NL, Cabanillas ME, Wirth LJ, Stock S, Smith S, Lauriault V, et al. 2018b Selective RET kinase inhibition for patients with RET-altered cancers. *Ann Oncol* **29** 1869-1876.
- Sun Y, Du F, Gao M, Ji Q, Li Z, Zhang Y, Guo Z, Wang J, Chen X, Wang J, et al. 2018 Anlotinib for the Treatment of Patients with Locally Advanced or Metastatic Medullary Thyroid Cancer. *Thyroid* **28** 1455-1461.
- Tahira T, Ishizaka Y, Itoh F, Sugimura T & Nagao M 1990 Characterization of ret proto-oncogene mRNAs encoding two isoforms of the protein product in a human neuroblastoma cell line. *Oncogene* **5** 97-102.

- Takahashi M, Asai N, Iwashita T, Isomura T, Miyazaki K & Matsuyama M 1993 Characterization of the ret proto-oncogene products expressed in mouse L cells. *Oncogene* **8** 2925-2929.
- Takahashi M, Buma Y, Iwamoto T, Inaguma Y, Ikeda H & Hiai H 1988 Cloning and expression of the ret proto-oncogene encoding a tyrosine kinase with two potential transmembrane domains. *Oncogene* **3** 571-578.
- Takahashi M, Buma Y & Taniguchi M 1991 Identification of the ret proto-oncogene products in neuroblastoma and leukemia cells. *Oncogene* **6** 297-301.
- Takahashi M, Ritz J & Cooper GM 1985 Activation of a novel human transforming gene, ret, by DNA rearrangement. *Cell* **42** 581-588.
- Tamburrino A, Molinolo AA, Salerno P, Chernock RD, Raffeld M, Xi L, Gutkind JS, Moley JF, Wells SA, Jr. & Santoro M 2012 Activation of the mTOR pathway in primary medullary thyroid carcinoma and lymph node metastases. *Clin Cancer Res* **18** 3532-3540.
- Tormey WP, Byrne B, Hill AD, Sherlock M & Thompson CJ 2017 Should serum calcitonin be routinely measured in patients presenting with thyroid nodule? *Minerva Endocrinol* **42** 306-310.
- Trimboli P, Castellana M, Virili C, Giorgino F & Giovanella L 2018 Efficacy of Vandetanib in Treating Locally Advanced or Metastatic Medullary Thyroid Carcinoma According to RECIST Criteria: A Systematic Review and Meta-Analysis. *Front Endocrinol (Lausanne)* **9** 224.
- Trimboli P, Cremonini N, Ceriani L, Saggiorato E, Guidobaldi L, Romanelli F, Ventura C, Laurenti O, Messuti I, Solaroli E, et al. 2014 Calcitonin measurement in aspiration needle washout fluids has higher sensitivity than cytology in detecting medullary thyroid cancer: a retrospective multicentre study. *Clin Endocrinol (Oxf)* **80** 135-140.
- Trimboli P, Rossi F, Baldelli R, Laurenti O, Nigri G, Ventura C, Appetecchia M, Attanasio D, Romanelli F, Guidobaldi L, et al. 2012 Measuring calcitonin in washout of the needle in patients undergoing fine needle aspiration with suspicious medullary thyroid cancer. *Diagn Cytopathol* **40** 394-398.
- Turk Y, Makay O, Ozdemir M, Ertunc G, Demir B, Icoz G, Akyildiz M & Yilmaz M 2017 Routine calcitonin measurement in nodular thyroid disease management: is it worthwhile? *Ann Surg Treat Res* **92** 173-178.
- Tuttle RM, Haddad RI, Ball DW, Byrd D, Dickson P, Duh QY, Ehya H, Haymart M, Hoh C, Hunt JP, et al. 2014 Thyroid carcinoma, version 2.2014. *J Natl Compr Canc Netw* **12** 1671-1680; quiz 1680.
- Valle LA & Kloos RT 2011 The prevalence of occult medullary thyroid carcinoma at autopsy. *J Clin Endocrinol Metab* **96** E109-113.
- Verrienti A, Tallini G, Colato C, Boichard A, Checquolo S, Pecce V, Sponziello M, Rosignolo F, de Biase D, Rhoden K, et al. 2016 RET mutation and increased angiogenesis in medullary thyroid carcinomas. *Endocr Relat Cancer* **23** 665-676.
- Viola D, Valerio L, Molinaro E, Agate L, Bottici V, Biagini A, Lorusso L, Cappagli V, Pieruzzi L, Giani C, et al. 2016 Treatment of advanced thyroid cancer with targeted therapies: ten years of experience. *Endocr Relat Cancer* **23** R185-205.
- Vojtek AB & Der CJ 1998 Increasing complexity of the Ras signaling pathway. *J Biol Chem* **273** 19925-19928.
- Vuong HG, Odate T, Ngo HTT, Pham TQ, Tran TTK, Mochizuki K, Nakazawa T, Katoh R & Kondo T 2018 Clinical significance of RET and RAS mutations in sporadic medullary thyroid carcinoma: a meta-analysis. *Endocr Relat Cancer* **25** 633-641.
- Wedge SR, Ogilvie DJ, Dukes M, Kendrew J, Chester R, Jackson JA, Boffey SJ, Valentine PJ, Curwen JO, Musgrove HL, et al. 2002 ZD6474 inhibits vascular endothelial growth factor signaling, angiogenesis, and tumor growth following oral administration. *Cancer Res* **62** 4645-4655.
- Wells SA, Jr. 2018 Advances in the management of MEN2: from improved surgical and medical treatment to novel kinase inhibitors. *Endocr Relat Cancer* **25** T1-T13.
- Wells SA, Jr., Asa SL, Dralle H, Elisei R, Evans DB, Gagel RF, Lee N, Machens A, Moley JF, Pacini F, et al. 2015 Revised American Thyroid Association guidelines for the management of medullary thyroid carcinoma. *Thyroid* **25** 567-610.

Wells SA, Jr., Robinson BG, Gagel RF, Dralle H, Fagin JA, Santoro M, Baudin E, Elisei R, Jarzab B, Vasselli JR, et al. 2012 Vandetanib in patients with locally advanced or metastatic medullary thyroid cancer: a randomized, double-blind phase III trial. *J Clin Oncol* **30** 134-141.

Wullschleger S, Loewith R & Hall MN 2006 TOR signaling in growth and metabolism. *Cell* **124** 471-484.

Zatelli MC, Piccin D, Tagliati F, Bottoni A, Luchin A, Vignali C, Margutti A, Bondanelli M, Pansini GC, Pelizzo MR, et al. 2006 Selective activation of somatostatin receptor subtypes differentially modulates secretion and viability in human medullary thyroid carcinoma primary cultures: potential clinical perspectives. *J Clin Endocrinol Metab* **91** 2218-2224.