Systematic review and meta analysis

Role of the halo sign in the assessment of giant cell arteritis: a systematic review and meta-analysis

Alwin Sebastian^{1,2}, Fiona Coath () ³, Sue Innes², Jo Jackson², Kornelis S. M. van der Geest () ⁴ and Bhaskar Dasgupta^{1,2}

Abstract

Objectives This systematic review and meta-analysis aimed to evaluate the diagnostic value of the halo sign in the assessment of GCA.

Methods A systematic literature review was performed using MEDLINE, EMBASE and Cochrane central register databases up to August 2020. Studies informing on the sensitivity and specificity of the US halo sign for GCA (index test) were selected. Studies with a minimum of five participants were included. Study articles using clinical criteria, imaging such as PET-CT and/or temporal artery biopsy (TAB) as the reference standards were selected. Meta-analysis was conducted with a bivariate model.

Results The initial search yielded 4023 studies. Twenty-three studies (patients n = 2711) met the inclusion criteria. Prospective (11 studies) and retrospective (12 studies) studies in academic and non-academic centres were included. Using clinical diagnosis as the standard (18 studies) yielded a pooled sensitivity of 67% (95% CI: 51, 80) and a specificity of 95% (95% CI: 89, 98%). This gave a positive and negative likelihood ratio for the diagnosis of GCA of 14.2 (95% CI: 5.7, 35.5) and 0.375 (95% CI: 0.22, 0.54), respectively. Using TAB as the standard (15 studies) yielded a pooled sensitivity of 63% (95% CI: 50, 75) and a specificity of 90% (95% CI: 81, 95).

Conclusion The US halo sign is a sensitive and specific approach for GCA assessment and plays a pivotal role in diagnosis of GCA in routine clinical practice.

Registration PROSPERO 2020 CRD42020202179.

Key words: giant cell arteritis, ultrasound, halo sign, glucocorticoids, systematic review

Key messages

- Compared with previous meta-analyses, the halo sign had similar sensitivity (67%) but higher specificity (95%).
- Higher specificity might potentially reflect improved technique and equipment.
- Studies showed design heterogenicity; we recommend that future researchers adopt multicentre prospective standardized study protocols.

¹Department of Rheumatology, Southend University Hospital, Mid and South Essex University Hospital Groups, Westcliff-On-Sea, ²School of Sport, Rehabilitation and Exercise Sciences, University of Essex, Colchester, Essex, ³Department of Rheumatology, Norfolk and Norwich University Hospitals NHS Foundation Trust, Norwich, Norfolk, UK and ⁴Department of Rheumatology and Clinical Immunology, University Medical Centre Groningen, University of Groningen, Groningen, The Netherlands

Submitted 13 April 2021; accepted 9 August 2021

Correspondence to: Alwin Sebastian, Southend University Hospital, Prittlewell Chase, Southend-on-Sea, Westcliff-on-Sea, Essex SS0 0RY, UK. E-mail: alwinuk@yahoo.co.uk

Introduction

GCA is a form of large vessel vasculitis, which can cause critical ischaemia. Associated retinal ischaemia can lead to permanent blindness in ~15–25% of patients, making it a medical emergency [1]. However, making a diagnosis of GCA can be challenging, because none of the symptoms or laboratory findings have perfect sensitivity or specificity for the disease [2]. The ACR 1990 classification criteria for GCA have been developed

This is an Open Access article distributed under the terms of the Creative Commons Attribution License (http://creativecommons.org/licenses/by/4.0/), which permits unrestricted reuse, distribution, and reproduction in any medium, provided the original work is properly cited.

for research purposes, but have limited specificity for GCA in daily clinical practice [3].

Since the publication of the ACR Classification criteria, ultrasonography has been shown to play a pivotal role in the diagnosis of GCA, with the most specific finding being the halo sign, a circumferential hypoechoic vessel wall thickening around the lumen, most probably attributable to vessel wall oedema [4] and intimal hyperplasia [5]. GCA predominantly involves the external carotid artery and its branches, such as the temporal arteries (cranial GCA), the aorta, subclavian and axillary arteries [6]. Traditionally, glucocorticoids (GCs) have been the mainstay of treatment for GCA [7], although cohort studies and the GiACTA trial showed only 15-20% sustained remission with GCs alone [8]. Current guidelines suggest starting GCs immediately in patients where GCA is strongly suspected, pending investigation, to prevent serious ischaemic complications [9]. Long-term use of high-dose GCs can lead to severe adverse effects, such as hypertension, hyperglycaemia, osteoporosis, Cushingoid changes, mood disturbance, electrolyte imbalance, cataracts and glaucoma, but this is not an exhaustive list [9, 10]. Therefore, a prompt and accurate diagnosis is vital to ensure that vision is preserved whilst avoiding unnecessary exposure to a potentially toxic treatment [11]. GCA fast-track clinics have been shown to reduce permanent visual loss by facilitating a rapid specialist clinical assessment with US of the temporal and/or axillary arteries [1, 12].

Historically, a positive temporal artery biopsy (TAB) has been the gold standard test for a histological diagnosis of GCA [13, 14]. However, TAB is invasive and lacks sensitivity [15]. This deficiency is particularly true with extra-cranial involvement, where access to histological samples has obvious practical constraints and is usually identified incidentally following cardiovascular surgery [15]. Non-invasive imaging techniques, including US, MRI and PET-CT, are readily able to identify these patients [2, 16, 17]. The EULAR recommends US of temporal and/or axillary arteries as the first imaging modality for suspected predominantly cranial GCA, where adequate expertise and equipment are available [18]. US is safe, non-invasive and has high sensitivity. It is a relatively quick procedure, often used as a point-of-care test, well tolerated by patients, with a growing body of evidence for its use in follow-up [19]. At present, a noncompressible halo sign is the main finding on US of active GCA patients [4, 13, 20]. The accuracy and criterion validity of US in the diagnosis of GCA was investigated in several studies [19, 21-23]. A meta-analysis of prospective studies compared the final diagnosis of GCA with temporal artery US, showing a pooled sensitivity of 77% and a pooled specificity of 96% [24].

US also allows for assessment of the intimal media complex and measurement of intimal medial thickness (IMT). Although no definite consensus has been reached, studies suggest that at the age of 70 years, a normal temporal artery has an IMT of \sim 0.2 mm, whereas abnormal or inflamed temporal arteries have an IMT

range between 0.5 and 0.9 mm [18, 25]. Axillary arteries of patients aged ~70 years have a normal IMT of \sim 0.6 mm, whereas patients with extra-cranial (large vessel) GCA have a mean IMT of 1.6-1.7 mm [25, 26]. An axillary artery IMT of 1.0 mm was determined as a cutoff value to discriminate between a normal and abnormal artery by Schäfer et al. [25]. Currently, US assessment of suspected GCA patients is reported in a dichotomous manner (positive or negative). However, a range of extent and severity of these findings can be observed in the temporal and axillary arteries [27]. A recent post hoc prospective study of a quantitative ultrasonographic halo score, which combines the grade and extent of halos seen in temporal arteries, their branches and axillary arteries in GCA, has shown value as a marker of disease activity and ocular ischaemia [3]. Whether the halo score might be of help with diagnosis, prognosis and GCA monitoring is being tested in an ongoing prospective multicentre study of patients presenting with new GCA (HAS-GCA study; NIHR IRAS# 264294) [13].

This systematic review and meta-analysis focused on evaluation of the clinical role of the halo sign in managing a clinically suspected GCA population and ascertaining the areas that warrant further exploration. This study also updates estimates of diagnostic accuracy, because newer studies have been published using modern US equipment.

Methods

For this literature review and meta-analysis, we followed the format of population, intervention, comparator and outcome (PICO) [28] (Supplementary Table S1, available at *Rheumatology Advances in Practice* online) and guidelines of (PRISMA-DTA) Preferred Reporting Items for Systematic Reviews and Meta-Analyses [29, 30]. This study protocol was registered with the international prospective register of systematic reviews (PROSPERO 2020 CRD42020202179). No ethical approval or informed consent was required.

Literature search

The literature was searched systematically by two investigators (A.S. and F.C.) using a broad search of different databases; MEDLINE, EMBASE and Cochrane central registry (Supplementary Table S2, available at *Rheumatology Advances in Practice* online). These databases were searched for original primary studies that examined the sensitivity and specificity of the halo sign, demonstrated by temporal artery and/or axillary artery ultrasonography for GCA diagnosis, published in English, from their inception dates until August 2020. The search terms included giant cell arteritis, temporal arteritis, diagnostic imaging, imaging, ultrasound, ultrasonography, halo sign and temporal artery biopsy. An experienced medical librarian carried out the complete search.

Study selection and eligibility criteria

The titles and abstracts were screened by two independent reviewers (A.S. and F.C.). Full texts were assessed independently by two reviewers (A.S. and F.C.). Any disagreement between reviewers was resolved by consensus or, if consensus could not be obtained, by consulting a third reviewer (K.S.M.v.d.G.), who made the final decision.

We included prospective and retrospective crosssectional or longitudinal studies and randomized controlled trials of GCA, conducted in single or multicentre settings, provided the patients had temporal and/or axillary artery US performed for diagnosis. We included studies: (1) containing patients with suspected GCA; (2) using clinical diagnosis, an imaging test (US/PET-CT) and/or TAB as the reference standard for GCA; (3) in which US was performed at any time from the clinical suspicion of GCA; and (4) in which at least five patients had GCA and at least five did not have GCA. Case reports, case series, conference abstracts and casecontrol studies were excluded because specificity could not be evaluated. Adult human subjects (age \geq 50 years), clinically classified as suspected GCA, were included. The reference standard clinical diagnosis of GCA was considered when the treating clinician-suspected GCA based on clinical criteria such as age >50 years, abnormal blood markers (CRP >5 mg/l, ESR >30 mm/h), unequivocal cranial symptoms of GCA and/or PMR symptoms and evidence of GCA by imaging (US/PET-CT) or positive TAB. All the participants must have had a temporal artery and/or axillary artery US to look for the halo sign and/or compression sign, occlusion and stenosis. Moreover, TAB was also used as a reference standard separately.

Data collection

Study characteristics and data from 2×2 tables (true positive, false negative, false positive or true negative) were extracted by one reviewer (A.S.) and checked by a second reviewer (F.C.). If no consensus could be obtained, a third reviewer (K.S.M.v.d.G.) made the final decision. A standard data sheet was used to collect information on study characteristics. Authors of studies were not contacted. In the event of potential overlap of patients between studies from the same hospital, data were obtained from the most extensive study for the meta-analysis. When multiple reference standards were used in the same study, the clinical diagnosis was used as the primary reference standard for the data analysis. The other was used for sub-group analysis. Any disagreement between reviewers was either resolved by consensus or by consulting a third reviewer (K.S.M.v.d.G.).

Quality assessment

The risk of bias was evaluated by two reviewers (A.S. and F.C.) with the quality assessment of diagnostic accuracy studies (QUADAS-2) tool [31]. Any disagreement

between reviewers was resolved through discussion with other review authors (S.I., J.J. and B.D.). The QUADAS-2 tool focuses on the bias and applicability of study results regarding patient selection, the index test, the reference standard, and study flow and timing [31].

Statistical analysis

The sensitivity and specificity of the halo sign, along with their 95% CIs, were calculated for each study, and the total sample size of reviews was plotted. Study heterogeneity was examined visually by plotting sensitivity and specificity in forest plots and receiver operating characteristics (ROC) space [32]. We used hierarchical logistic regression modelling (bivariate model) (Supplementary Fig. S1, available at *Rheumatology Advances in Practice* online) to determine pooled estimates of diagnostic accuracy parameters (i.e. sensitivity, specificity, diagnostic odds ratio and likelihood ratios). STATA v.15 software was used for the statistical analysis and creating hierarchical summary receiver-operating characteristic (HSROC) plots. Forest plots were created in Review MANAGER v.5.3.

Results

Study characteristics

The initial search yielded 4023 unique studies. Based on title/abstract screening, 106 articles were selected for full-text screening. Twenty-three articles were selected for the systematic review and meta-analysis [15, 24, 33–53]. The flow of information through the review is illustrated in the PRISMA flow diagram [54, 55] (Fig. 1).

A total of 2711 subjects were collected from 23 studies, and their characteristics are summarized in the study characteristics table (Table 1). There were 12 retrospective and 11 prospective studies performed at academic and non-academic centres. Clinical diagnosis was the most commonly used reference standard, whereas some reports presented TAB as the reference standard. A variable proportion of patients underwent unilateral or bilateral temporal artery US assessment (Table 2). The clinical diagnosis was based mainly on clinical and laboratory findings, imaging and/or TAB results. In the studies using clinical diagnosis as a reference standard (18 studies), all patients were reviewed to ensure the clinical diagnosis was not later revised. The majority of studies assessed the cranial arteries alone (15 studies), whereas others evaluated both cranial and extra-cranial arteries (eight studies). Most of the GCA studies tested the halo sign as a main lesion to define vasculitis. Other US signs addressed (mostly in combination with the halo sign) were stenosis and occlusion [33, 39, 43, 50] and the compression sign [24, 40]. Two studies reported the compression sign [24, 40], and four studies reported stenosis and occlusion along with halo sign [33, 39, 43, 50]. Fifteen studies used TAB [15, 33, 34, 39, 41-46, 48-50, 52, 53], and two studies used the compression sign [24, 40] as reference. More than half

Fig. 1 PRISMA flow diagram

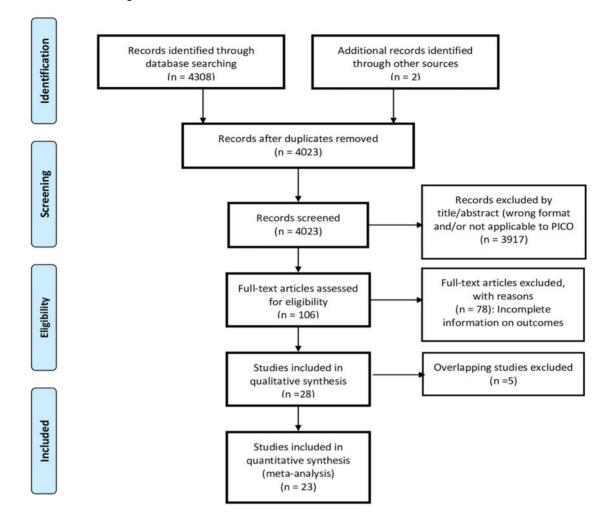

of the publications examined colour duplex US with frequencies of 5–15 MHz. The US specifications are summarized in Table 2.

Evaluation of bias

Patient selection and flow of timing were the primary sources of bias (Fig. 2). Studies using TAB as the reference standard might have contributed to the selection bias, because there would be a strong initial clinical suspicion to request this invasive test. Studies using ACR 1990 clinical criteria as the diagnosis standard were at high risk of bias, because the index test could have altered the initial clinical decision. The flow of timing had a considerable amount of risk of bias, because the index test was performed at various time periods from the initial clinical suspicion of GCA. Additional data and details on the risk of bias assessment are summarized in Fig. 2 and Supplementary Fig. S2, available at *Rheumatology Advances in Practice* online. For the QUADAS-2 scale

for diagnostic accuracy studies, the quality is reported in Supplementary Table S3, available at *Rheumatology Advances in Practice* online.

Meta-analysis

Results of the pooled estimates for US signs of GCA in comparison to the clinical diagnosis or TAB as reference standard are summarized in Table 3. All 23 studies (n = 2711 patients) investigated the value of the halo sign in comparison to the clinical diagnosis \pm TAB, yielding a pooled sensitivity of 67% (95% CI: 51, 80) and a specificity of 95% (95% CI: 89%, 98%). This gave a positive and negative likelihood ratio for the diagnosis of GCA of 14.2 (95% CI: 5.7, 35.5) and 0.35 (95% CI: 0.22, 0.54), respectively (Fig. 3A). When analysed, the halo sign with TAB as standard yielded a pooled sensitivity of 63% (95% CI: 50, 75) and a specificity of 90% (95% CI: 81, 95). The halo sign against TAB as standard revealed a positive likelihood ratio of 6.06 (95% CI: 3.34,

Author (year) (number of patients)	Journal	Period of patients' inclusion	Study design	Hospital setting	Speciality identi- fying patients	Speciality refer- ring patients	Included patients (patients undergoing)	Conse- cutive patients	Avoiding case- control	Lab results reported be- fore treatment	Type of ref- erence standard	Test per- formed in every pa- tient with clinical diagnosis	Focus di- agnostic testing (arteries)
Schmidt <i>et al.</i> (1997) [43] (<i>n</i> = 112)	Rheumatology	January 1994 to October 1996		Retrospective	Academic	Ophthalmology department	Primary care and hospital departments	TAB	Yes	Yes l	Unclear	Clinical diag- nosis (+TAB)	TAB, US
Cranial Nesher <i>et al.</i> (2002) [52] (<i>n</i> = 69)	The Journal of Rheumatology	Unclear (2-year time span)	Prospective	Academic	Central imaging registry	Unclear	SU	Yes	Yes	Yes	Clinical diag- nosis	TAB, US	Cranial
Salvarani <i>et al.</i> (2002) [48] (<i>n</i> = 86)	Annals of Internal Medicine January 1998 to October 1999	January 1998 to October 1999	Prospective	Academic	Central pathol- ogy/surgery	Unclear	TAB	Yes	Yes	Unclear	-b	TAB, PET- CT, CTA	Cranial and extra- cranial
Lesar <i>et al.</i> (2002) [46] (<i>n</i> = 32)	Journal of Vascular surgery	November 1997 to April 2001	Prospective	Academic	Central imaging registry	Unclear	NS	Yes	Yes	L AN		TAB, US	Cranial
Reinhard <i>et al.</i> (2004) [49] (<i>n</i> = 83)	Clinical and Experimental Rheumatology	July 2002	Prospective	Academic	Multiple hospital departments	Unclear	Clinical evaluation	Yes	Yes	NA	Clinical diag- nosis /⊥TΔR/	TAB, US	Cranial
Romera-Villegas <i>et al.</i> (2004) [42] (<i>n</i> = 68)	Clinical Rheumatology	May 1998 to November 2002		Retrospective	Academic	Central pathol- ogy/surgery registry	Unclear	TAB	Yes	Yes l	Unclear	TAB	TAB, US
Cranial Karahaliou <i>et al.</i> (2006) [35] (<i>n</i> = 55)	Arthritis Research & Therapy	2000–2004	Prospective	Academic	Multiple hospital departments	Unclear	Clinical evaluation	Yes	Yes	Unclear	Clinical diagnosis	SU	Cranial
Lopez et al. (2009) [34] $(n = 47)$	Clinical and Experimental Rheumatology	March 2003 to July 2006		Retrospective	Academic	Central pathol- ogy/surgery registry	Unclear	TAB	Yes	Yes	NA	Clinical diag- nosis (+TAB)	TAB
Cranial Maldini <i>et al.</i> (2010) [33] $(n=31)$	Journal of Nuclear Medicine	January 2002 to September 2008		Retrospective	Academic	Central imaging registry	Unclear	PET	Yes	Yes	Unclear	Clinical diag- nosis (+TAB)	TAB
Cranial and extra-cranial Pfenninger <i>et al.</i> (2012) [44] (<i>n</i> = 57)	Journal of Rheumatology	January 1999 to February 2011		Retrospective	Non-academic	Central pathol- ogy/surgery registry	Unclear	TAB	Yes	Yes	Unclear	TAB	TAB
Cranial Aschwanden <i>et al.</i> 1901 of 1941 (n – 80)	Ultraschall in der Medizin	March 2009 to Sentember 2011	Prospective	Academic	Multiple hospital	Unclear	NS	Yes	Yes	NA	Clinical	SU	Cranial
Black <i>et al.</i> (2013) [38] $(n = 50)$	International Journal of Rheumatic diseases	September 2003 to September 2011		Retrospective	Academic	Central imaging registry	Primary care and hospital department	SU	Yes	Yes	NA	Clinical diagnosis	SU
Cranial Muratore <i>et al.</i> (2013) [45] (<i>n</i> = 160)	British Journal of Rheurnatology	2002-2010		Retrospective	Academic	Central pathol- ogy/surgery registry	Primary care	TAB	Yes	Yes	Unclear	TAB	TAB
Cranial Aschwanden <i>et al.</i> (2015) [40] (<i>n</i> = 60)	Clinical and Experimental Rheumatoloov	October 2011 to December 2012	Prospective	Academic	Multiple hospital departments	Unclear	clinical; evaluation	Yes	Yes	NA	Clinical diagnosis	SU	Cranial
Croft et al. (2015) [37] $(n = 87)$	Journal of the Royal College of Physicians of Edinburgh	January 2005 to January 2014		Retrospective	Academic	Central imaging registry	Unclear	SU	Yes	Yes	NA	Clinical diagnosis	SU
Cranial and extra-cranial			Prospective			Unclear	TAB	Yes	Yes	Yes		TAB, US	

(continued)

TABLE 1 Study characteristics and general information

ntinued	number of
õ	ear) (n
н щ	r (y its)
TABL	Autho patien

Author (year) (number of patients)	Journal	Period of patients' inclusion	Study design	Hospital setting	Speciality identi- fying patients	Speciality refer- ring patients	Included patients (patients undergoing)	Conse- cutive patients	Avoiding case- control	Lab results reported be- fore treatment	Type of ref- erence standard	Test per- formed in every pa- tient with clinical diagnosis	Focus di- agnostic testing (arteries)
Luqmani <i>et al.</i> (2016) [15] (<i>n</i> = 381)	Health Technology Assessment	June 2010 to July 2016		Non-academic and academic	Multiple hospital departments						Clinical diag- nosis (+TAR)		Cranial and extra- cranial
Bilyk <i>et al.</i> (2017) [39] (n = 71)	American Ophthalmological society	2017 (14 months)		Retrospective	Academic	Central imaging registry	Unclear	SU	YES	Yes	NA	Clinical diag- nosis (+TAB)	TAB, US
Cranial and extra-cranial Porto <i>et al.</i> (2018) [<mark>50</mark>] (<i>n</i> = 56)	Rheumatology clinica	February 2015 to July Prospective 2016	Prospective	Academic	Central pathol- ogy/surgery registrv	Unclear	TAB	Yes	Yes	Unclear	Clinical diag- nosis (+TAB)	TAB, US	Cranial
Nielsen <i>et al.</i> (2019) [51] (<i>n</i> = 90)	Rheumatology	October 2014 to June 2018	Prospective	Academic	Rheumatology department	Unclear	Clinical evaluation	Yes	Yes	AN	Clinical diagnosis	PET-CT, US	Cranial and extra- cranial
Sammel <i>et al.</i> (2019) [47] <i>Rheumatology</i> $(n = 6)$	Rheumatology	May 2016 to July 2018	Prospective	Academic	Rheumatology department	Unclear	Clinical evaluation	Yes	Yes	NA	Clinical diagnosis	NS	Cranial
Sommer <i>et al.</i> (2019) [41] (<i>n</i> = 68) Cranial	Clinical and Experimental Ophthalmology	2015-2017		Retrospective	Academic	Ophthalmology department	Hospital department	TAB	Yes	Yes	Jnclear	TAB	TAB
Mukhtyar <i>et al.</i> (2019) [53] (<i>n</i> = 25)	Clinical Rheumatology	March 2013		Retrospective	Academic	Muttiple hospital departments	Unclear	TAB and Yes US	Yes	Yes	Yes	Clinical diag- nosis (+TAB)	TAB, US
cranial and extra-cranial cranial and extra-cranial Hop ef al. (2020) [36] (n = 113) Cranial and extra-cranial arteries	Rheumatology	January 2013 to November 2017		Retrospective	Academic	Central imaging registry	Unclear	SN	Yes	Yes	Unclear	Clinical diagnosis	SU

TAB: temporal artery biopsy.

specifications
SU
2
TABLE

Author (year)	Manufacturer	Equipment model	Type of probe	Probe fre- quency (MHz)	Unilateral/bilat- eral TA assessment	Unilateral/bilat- Axillary artery eral TA assessment assessment	Index test	Halo thickness	Time from clinical as- sessment to US
Schmidt <i>et al.</i> (1997) [43]	ATL Bothell	Ultramark 9HDI	9HDI Linear	5-10	Bilateral	Yes	Halo, stenosis/ occlusion	Yes	10 days
Nesher <i>et al.</i> (2002) [52]	Acuson	Sequoia 512	Linear	15–8	Uni/bilateral	No	Halo	Yes	3 days
Salvarani <i>et al.</i> (2002) [48]	Àcuson	Aspen	Linear	5-10	Bilateral	No	Halo	Yes I	NA .
Lesar <i>et al.</i> (2002) [46]	ATL Ultrasound	ATL 5000	Linear	7–5	Uni/bilateral	No	Halo, stenosis	NA I	NA
Reinhard <i>et al.</i> (2004) [4 <mark>9</mark>]	ATL, Bothell	HDI 5000	Linear	5-10	Unilateral	No	Halo	NA	6 days
Romera-Villegas et al. (2004) [42]Philip Bothell	2]Philip Bothell	HDI 5000	Linear	5-10	Unilateral	Yes	Halo	INA	NA
Karahaliou <i>et al.</i> (2006) [35]	General Electric	LA39	Linear array	7-10	Uni/bilateral	Yes	Halo, stenosis	Yes	3 months
Lopez <i>et al.</i> (2009) [34]	Toshiba	Aplio-80	Linear	5-10	Uni/bilateral	No	Halo, stenosis	Yes .	1-10 days
Maldini e <i>t al.</i> (2010) [<mark>33</mark>]	ATLToshiba	Apogee 800/ Aplio 80	Pencil probe	5/7.5	Uni/bilateral	No	Halo, stenosis/ occlusion	BA	30 days
Pfenninger <i>et al.</i> (2012) [44]	Toshiba	Aplio 80 (SSA- 770)	Linear	5-10	Uni/bilateral	Yes	Halo	Yes (6 months
Aschwanden <i>et al.</i> (2012) [24]	Philips, Best,	iU22 Duplex	Linear	5-17	Uni/bilateral	No	Halo/	NA	NA
	The Netherlands						compression		
Black <i>et al. (</i> 2013) [38]	Philips HDI, 5000 Philips 1U22	iU22 Duplex	Linear	17	Uni/bilateral	No	Halo	NA	NA
Muratore <i>et al.</i> (2013) [4 <mark>5</mark>]	ATL Ultrasound ATL HDI 5000	ATL HDI 5000	Linear	7–5	Uni/bilateral	No	Halo, stenosis	Yes	NA
Aschwanden <i>et al.</i> (2015) [40]	Philips Best, Netherlands	lu22 Duplex	Linear	5-17	Uni/bilateral		Halo/ compression		NA
Croft <i>et al.</i> (2015) [37]	Hitachi Medical Hitachi H	Hitachi HA700	Multi-D linear	13-5	Uni/bilateral	No	Halo	Yes	3 months
Luamani e <i>t al.</i> (2016) [15]	NA	NA	Multi-D linear	10/6	Uni/bilateral	Yes	Halo	Yes	10 days
Bilyk <i>et al.</i> (2017) [39]	Mylab Twice	LA435	Multi-D linear	22–12.5	Uni/bilateral	Yes	Halo, stenosis/ occlusion	Yes	NA
Porto <i>et al.</i> (2018) [50]	Mindray Z6	Mindray Z6	A7L4P linear	5-10	Uni/bilateral	No	Halo, stenosis/ occlusion	NA	3 months
Nielsen <i>et al.</i> (2019) [51]	Hitachi	HI VISION Avius	Avius EUP-L75	5-18	Uni/bilateral	Yes	Halo	Yes	3 months
Sammel <i>et al.</i> (2019) [47]	NA	NA	NA	NA	Uni/bilateral	No	NA	NA	NA
Sommer <i>et al.</i> (2019) [41]	Philips	Affiniti	Linear	5-10	Bilateral	No	NA	NA NA	NA
Mukhtyar <i>et al.</i> (2019) [53]	Toshiba		Linear	4–14	Uni/bilateral		Halo		7 days
Hop <i>et al.</i> (2020) [36]	Siemens Healthineers	ACUSON S2000	S2000 18L6 high density	9–16	Uni/bilateral	Yes	Halo	Yes	6 months
NA: not assessed.									

Fig. 2 Overall Summary of QUADAS-2 items

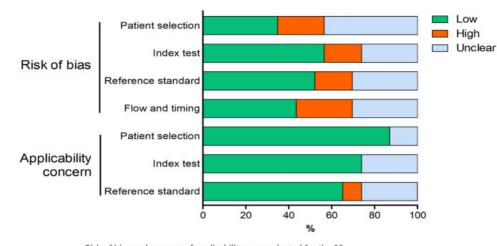

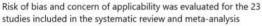

11.0) and a negative likelihood ratio of 0.41 (95% CI: 0.30, 0.56) (Fig. 3B). The analysis of the combined US signs (halo sign, stenosis or occlusion) in comparison to clinical diagnosis or TAB (four studies, n = 270) resulted in a sensitivity of 52% (95% CI: 18, 84) and specificity of 81% (95% CI: 64, 91) (Supplementary Fig. S3A, available at Rheumatology Advances in Practice online). The combination of halo sign and stenosis (four studies, n = 230) resulted in a sensitivity of 43% (95% CI: 12, 80) and specificity of 85% (95% CI: 66, 94) (Supplementary Fig. S3B, available at Rheumatology Advances in Practice online). Authors of two studies (n = 140, both with low risk of bias), from the same research group, investigated the compression sign [24, 40] and described sensitivities between 77 and 79% and a specificity of 100% of the compression sign when compared with the clinical diagnosis of cranial GCA. When comparing the studies done before 2010 (seven studies) and after 2010 (11 studies), later studies showed higher sensitivity of 71% (earlier studies, 63%) and similar specificity 96% (earlier studies, 95%) (Supplementary Table S4, available at Rheumatology Advances in Practice online).

Forest plots and HSROC curves indicated that clinical diagnosis or TAB as a standard had limited heterogeneity, whereas halo sign with stenosis and occlusion or halo with stenosis showed high between-study heterogeneity (Supplementary Fig. S1, available at *Rheumatology Advances in Practice* online).

Discussion

This systematic review and meta-analysis evaluated the role of the halo sign in the assessment of GCA. When compared with previous meta-analysis, the diagnostic performance of the halo sign for the diagnosis of cranial GCA was of similar sensitivity (67% vs 68-77%) [19, 22, 23, 56], but higher specificity (95% vs 81-96%) [19, 22, 23, 56]. When combining the halo sign with occlusion or stenosis, the present study showed lower sensitivity (52% vs 78%) [56] and higher specificity (81% vs 79%) [56]. This discrepancy could be attributable to the inclusion of high-quality studies and exclusion of overlapping studies, and might also be related to better equipment, with 5-15 MHz probes used in the earlier studies. Another reason could be that occlusion and stenosis are not assessed routinely, as mentioned in OMERACT, and more work is certainly needed to standardize the definition of these findings. A recent study showed that when combining the GCA pre-test probability score with the halo sign, the sensitivity increases to between 94 and 100% [57].

The present study also showed a comparable diagnostic accuracy of the halo sign compared with TAB. US might be a more thorough GCA assessment than TAB, because it allows for detailed analysis of the temporal arteries along their entire length, minimizing the effect of skip lesions [58]. TAB is also an invasive procedure, which can have procedural complications, and is not readily available for re-assessment of the artery if relapse occurs. In line with these findings, a review by Schmidt et al. [59] reported that biopsy has a relatively low yield compared with US in GCA diagnosis. The statistical findings of the present study indicate that the halo sign is a useful tool that could be incorporated in everyday clinical practice, because US is costeffective and provides more accurate and specific results for the assessment of GCA. The findings of the TABUL study provided significant results for the specificity and sensitivity of the halo sign in GCA assessment,

Role of h	alo sign	in a	assessment	of	GCA
-----------	----------	------	------------	----	-----

with values of 69% and 82%, respectively [15]. It asserts that the use of US in GCA assessment is highly dependent on the halo sign, because it determines the presence of an area of inflammation in the arteries. A recent publication of the novel halo score, graded with the halo thickness, confirms that the halo sign and halo count are significantly correlated with inflammatory markers, ocular ischaemia and intimal hyperplasia on TAB [3].

Limitations of this systematic review and metaanalysis are the inclusion of both prospective and retrospective observational studies. The retrospective studies might have contributed to bias in analysis of the final data. It has not been possible to evaluate the specific issues related to US operator and image interpretation variability [60]. The reviews did not present inter-rater/ intra-rater reliability data. Different sonographic skill levels of the rheumatologists or sonographers might have had an impact on the final results. When the colour intensity is more robust, such as in smaller vessels, it is easier to distinguish the dark, hypoechoic halo sign [56]. Other malignant conditions, ANCA vasculitis, infections or poor US technique, can give rise to a false-positive halo [52]. A further issue was the methodologies used between the studies. Studies concluding that US is superior to TAB in diagnosis of GCA vary in their design [35, 46]. We included studies if they had US performed >2 weeks from the initial clinical suspicion of GCA, although they would have been exposed to a high dose of CSs, which might reduce the halo thickness and accuracy of US. When the ACR classification criteria for GCA were applied as the reference standard [22, 61], the meta-analyses reported a lower sensitivity and a higher specificity of the halo sign for GCA diagnosis. However, these criteria were designed for classification and research purposes and are inadequate for diagnosis of GCA in clinical practice [21]. Therefore, ACR criteria as the reference standard could be a limiting factor in the present study.

Conclusion

This meta-analysis shows that the US halo sign has a significant role in the assessment and diagnosis of GCA. US is a sensitive and specific approach for GCA assessment, which seems to be improving with better equipment and user familiarity with US techniques. However, the studies analysed showed heterogeneity in their design and outcomes. Therefore, it is recommended that future researchers conduct multicentre prospective studies for analysing the effectiveness of the halo sign in the assessment of GCA, with a stan-dardized study protocol.

Study concept and design: A.S., F.C., K.S.M.v.d.G., S.I. and B.D.; data collection: A.S. and F.C.; statistical analysis and data interpretation: A.S., F.C., J.J. and K.S.M.v.d.G.; all authors reviewed the manuscript content and gave the final approval of the version.

TABLE 3 Meta-analysis of diagnostic accuracy of US signs for a diagnosis of GCA

Index test	Reference standard Number of patients	Number of patients	Number of studies	Positive likelihood Negative likeli- Sensitivity, % ratio (95% Cl) hood ratio (95% (95% Cl) Cl)	Negative likeli- Sensitivit hood ratio (95% CI) CI)	Sensitivity, % (95% CI)	Specificity, % (95% Cl)	DOR (95% CI)
Halo sign	Clinical diagnosis ±TAB	1502	18	14.21 (5.7, 35.5)	0.35 (0.22, 0.54)	67 (51-80)	95 (89, 98)	40.9 (12.1, 137.5
Halo sign	TAB	1209	15	6.06 (3.34, 11.0)	0.41 (0.30, 0.56)	63 (50, 75)	90 (81, 95)	14.7 (7.3, 29.6)
Halo sign ± ste-	Clinical diagnosis/TAB	270	4	2.70 (0.71, 10.26)	0.60 (0.24, 1.51)	52 (18, 84)	81 (64, 91)	4.5 (0.48, 42.6)
occlusion								
Halo sign ± stenosis	Clinical diagnosis/TAB	230	4	2.92 (0.90, 9.46)	0.67 (0.73, 3.04)	43 (12, 80)	85 (66, 94)	4.4 (0.71, 26.6)

final diagnosis made

the

<u>ര</u>

temporal artery biopsy was also performed in some studies with the clinical diagnosis as the reference standard for GCA. Clinical diagnosis

according to the ACR criteria or physician diagnosis. DOR: diagnostic odds ratio; TAB: temporal artery biopsy

∢

Fig. 3 Forest plot of the sensitivity and specificity of the temporal artery US-derived halo sign for GCA

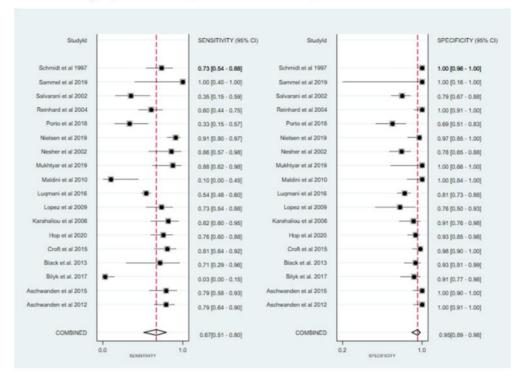

A Halo Sign (Clinical diagnosis as standard)

B Halo Sign (Temporal artery biopsy as standard)

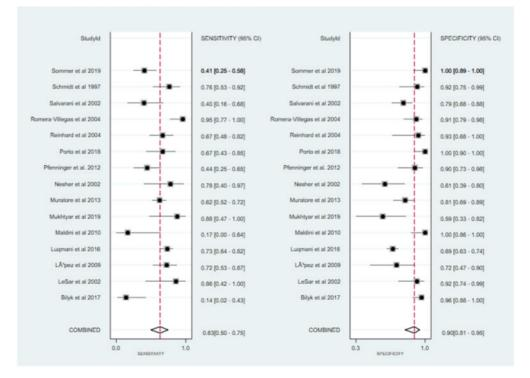

(A) Studies with the clinical diagnosis as the reference standard for GCA. Temporal artery biopsy was performed in part of these studies. (B) Studies with the temporal artery biopsy as the reference standard for GCA.

Acknowledgements

All authors would like to thank the Southend University Hospital librarian Mrs Karen Morgan for her extensive support with the literature search. A.S. received an international educational (Bresnihan-Molloy) fellowship grant from the Royal College of Physicians of Ireland.

Funding: No specific funding was received from any bodies in the public, commercial or not-for-profit sectors to carry out the work described in this article.

Disclosure statement: B.D. reports grants and personal fees from Roche, personal fees from GSK, BMS, Sanofi and Abbie, outside the submitted work. K.S.M.v.d.G. reports grants from the Mandema Stipend and the Dutch Society for Rheumatology, and personal fees from Roche, outside the submitted work. The remaining authors have declared no conflicts of interest.

Data availability statement

All data relevant to the study are included in the article. All authors agree to make materials, data and associated protocols promptly available to readers if requested.

Supplementary data

Supplementary data are available at *Rheumatology Advances in Practice* online.

References

- 1 Patil P, Williams M, Maw WW *et al.* Fast track pathway reduces sight loss in giant cell arteritis: results of a longitudinal observational cohort study. Clin Exp Rheumatol 2015;33(2 Suppl 89):S-103-6.
- 2 Van Der Geest KSM, Sandovici M, Brouwer E, MacKie SL. Diagnostic accuracy of symptoms, physical signs, and laboratory tests for giant cell arteritis: a systematic review and meta-analysis. JAMA Intern Med 2020;180: 1295–304.
- 3 Van Der Geest KSM, Borg F, Kayani A *et al.* Novel ultrasonographic Halo Score for giant cell arteritis: assessment of diagnostic accuracy and association with ocular ischaemia. Ann Rheum Dis 2020;79:393–9.
- 4 Schmidt WA, Kraft HE, Völker L, Vorpahl K, Gromnica-Ihle EJ. Colour doppler sonography to diagnose temporal arteritis. Lancet 1995;345:866.
- 5 van der Geest KSM, Wolfe K, Borg F et al. Ultrasonographic Halo Score in giant cell arteritis: association with intimal hyperplasia and ischaemic sight loss. Rheumatology (Oxford) 2020;60:4361–66.
- 6 Mackie SL, Dasgupta B, Hordon L et al.; UK GCA Consortium. Ischaemic manifestations in giant cell arteritis are associated with area level socio-economic deprivation, but not cardiovascular risk factors. Rheumatology (Oxford) 2011;50:2014–22.

- 7 Birkhead NC, Wagener HP, Shick RM. Treatment of temporal arteritis with adrenal corticosteroids: results in fifty-five cases in which lesion was proved at biopsy. J Am Med Assoc 1957;163:821–7.
- 8 Stone JH, Tuckwell K, Dimonaco S et al. Glucocorticoid dosages and acute-phase reactant levels at giant cell arteritis flare in a randomized trial of tocilizumab. Arthritis Rheumatol 2019;71:1329–38.
- 9 Mackie S, Neill L, Byrne D. British Society for Rheumatology guideline on diagnosis and treatment of giant cell arteritis. Rheumatology (Oxford) 2020;59: e163–4.
- 10 Bley TA, Wieben O, Uhl M *et al.* High-resolution MRI in giant cell arteritis: imaging of the wall of the superficial temporal artery. AJR Am J Roetgenol 2005; 184:283–7.
- 11 Pouncey AL, Yeldham G, Magan T *et al.* Temporal artery ultrasound versus temporal artery biopsy for giant cell arteritis. Cochrane Database Syst Rev 2018;CD013199.
- 12 Diamantopoulos AP, Haugeberg G, Lindland A, Myklebust G. The fast-track ultrasound clinic for early diagnosis of giant cell arteritis significantly reduces permanent visual impairment: Towards a more effective strategy to improve clinical outcome in giant cell arteritis? Rheumatology (Oxford) 2016;55:66–70.
- 13 Sebastian A, van der Geest KSM, Coath F et al. Halo score (temporal artery, its branches and axillary artery) as a diagnostic, prognostic and disease monitoring tool for Giant Cell Arteritis (GCA). BMC Rheumatol 2020;4:35.
- 14 Dasgupta B, Borg FA, Hassan N *et al.*; BSR and BHPR Standards, Guidelines and Audit Working Group. BSR and BHPR guidelines for the management of giant cell arteritis. Rheumatology (Oxford) 2010;49:1594–7.
- 15 Luqmani R, Lee E, Singh S *et al.* The role of ultrasound compared to biopsy of temporal arteries in the diagnosis and treatment of giant cell arteritis (TABUL): a diagnostic accuracy and cost-effectiveness study. Health Technol Assess 2016;20:1–238.
- 16 Brack A, Martinez-Taboada V, Stanson A, Goronzy JJ, Weyand CM. Disease pattern in cranial and large-vessel giant cell arteritis. Arthritis Rheum 1999;42:311–7.
- 17 Schmidt WA, Seifert A, Gromnica-Ihle E, Krause A, Natusch A. Ultrasound of proximal upper extremity arteries to increase the diagnostic yield in large-vessel giant cell arteritis. Rheumatology (Oxford) 2008;47: 96–101.
- 18 Dejaco C, Ramiro S, Duftner C *et al.* EULAR recommendations for the use of imaging in large vessel vasculitis in clinical practice. Ann Rheum Dis 2018;77: 636–43.
- 19 Arida A, Kyprianou M, Kanakis M, Sfikakis PP. The diagnostic value of ultrasonography-derived edema of the temporal artery wall in giant cell arteritis: a second meta-analysis. BMC Musculoskelet Disord 2010;11:44.
- 20 Coath F, Gillbert K, Griffiths B *et al.* Giant cell arteritis: new concepts, treatments and the unmet need that remains. Rheumatology 2019;58:1316.
- 21 Karassa FB, Matsagas MI, Schmidt WA, Ioannidis JPA. Meta-analysis: test performance of ultrasonography for giant-cell arteritis. Ann Intern Med 2005;142:359–69.

- 22 Ball EL, Walsh SR, Tang TY, Gohil R, Clarke JMF. Role of ultrasonography in the diagnosis of temporal arteritis. Br J Surg 2010;97:1765–71.
- 23 Duftner C, Dejaco C, Sepriano A et al. Imaging in diagnosis, outcome prediction and monitoring of large vessel vasculitis: a systematic literature review and meta-analysis informing the EULAR recommendations. RMD Open 2018;4:e000612.
- 24 Aschwanden M, Daikeler T, Kesten F et al. Temporal artery compression sign – a novel ultrasound finding for the diagnosis of giant cell arteritis. Ultraschall der Medizin 2013;34:47–50.
- 25 Schäfer VS, Chrysidis S, Dejaco C *et al.* Assessing vasculitis in giant cell arteritis by ultrasound: results of OMERACT patient-based reliability exercises. J Rheumatol 2018;45:1289–95.
- 26 Schäfer VS, Juche A, Ramiro S, Krause A, Schmidt WA. Ultrasound cut-off values for intima-media thickness of temporal, facial and axillary arteries in giant cell arteritis. Rheumatology (Oxford) 2017;56:1632.
- 27 Chrysidis S, Duftner C, Dejaco C *et al.* Definitions and reliability assessment of elementary ultrasound lesions in giant cell arteritis: a study from the OMERACT large vessel vasculitis ultrasound working group. RMD Open 2018;4:e000598.
- 28 Isaac CA, Franceschi A. EBM: Evidence to practice and practice to evidence. J Eval Clin Pract 2008;14:656–9.
- 29 Salameh JP, Bossuyt PM, McGrath TA *et al.* Preferred reporting items for systematic review and meta-analysis of diagnostic test accuracy studies (PRISMA-DTA): explanation, elaboration, and checklist. BMJ 2020;370: m2632.
- 30 McInnes MDF, Moher D, Thombs BD *et al.*; and the PRISMA-DTA Group. Preferred reporting items for a systematic review and meta-analysis of diagnostic test accuracy studies the PRISMA-DTA statement. JAMA 2018; 319:388–96.
- 31 Whiting PF, Rutjes AWS, Westwood ME et al.; QUADAS-2 Group. Quadas-2: a revised tool for the quality assessment of diagnostic accuracy studies. Ann Intern Med 2011;155:529–36.
- 32 Hooft L, Scholten RJPM. Cochrane handbook for systematic reviews of diagnostic test accuracy. Inleid Evidence-Based Med 2018.
- 33 Maldini C, Dépinay-Dhellemmes C, Tra TTS *et al.* Limited value of temporal artery ultrasonography examinations for diagnosis of giant cell arteritis: analysis of 77 subjects. J Rheumatol 2010;37:2326–30.
- 34 Pérez López J, Solans Laqué R, Bosch Gil JA et al. Colour-duplex ultrasonography of the temporal and ophthalmic arteries in the diagnosis and follow-up of giant cell arteritis. Clin Exp Rheumatol 2009;27:S77–82.
- 35 Karahaliou M, Vaiopoulos G, Papaspyrou S *et al.* Colour duplex sonography of temporal arteries before decision for biopsy: a prospective study in 55 patients with suspected giant cell arteritis. Arthritis Res Ther 2006;8: R116.
- 36 Hop H, Mulder DJ, Sandovici M et al. Diagnostic value of axillary artery ultrasound in patients with suspected

giant cell arteritis. Rheumatology (Oxford) 2020;59: 3676–9.

- 37 Croft AP, Thompson N, Duddy MJ *et al.* Cranial ultrasound for the diagnosis of giant cell arteritis. A retrospective cohort study. J R Coll Physicians Edinb 2015;45:268–72.
- 38 Black R, Roach D, Rischmueller M, Lester SL, Hill CL. The use of temporal artery ultrasound in the diagnosis of giant cell arteritis in routine practice. Int J Rheum Dis 2013;16:352–7.
- 39 Bilyk JR, Murchison AP, Leiby BT *et al.* The utility of color duplex ultrasonography in the diagnosis of giant cell arteritis: a prospective, masked study. (An American ophthalmological society thesis). Trans Am Ophthalmol Soc 2018;115:T9.
- 40 Aschwanden M, Imfeld S, Staub D *et al.* The ultrasound compression sign to diagnose temporal giant cell arteritis shows an excellent interobserver agreement. Clin Exp Rheumatol 2015;33:S-113–5.
- 41 Sommer F, Spörl E, Herber R, Pillunat LE, Terai N. Predictive value of positive temporal artery biopsies in patients with clinically suspected giant cell arteritis considering temporal artery ultrasound findings. Graefes Arch Clin Exp Ophthalmol 2019;257:2279–84.
- 42 Romera-Villegas A, Vila-Coll R, Poca-Dias V, Cairols-Castellote MA. The role of color duplex sonography in the diagnosis of giant cell arteritis. J Ultrasound Med 2004;23:1493–8.
- 43 Schmidt WA, Kraft HE, Vorpahl K, Völker L, Gromnica-Ihle EJ. Color duplex ultrasonography in the diagnosis of temporal arteritis. N Engl J Med 1997;337:1336–42.
- 44 Pfenninger L, Horst A, Stuckmann G, Flury R, Stürmer J. Comparison of histopathological findings with duplex sonography of the temporal arteries in suspected giant cell arteritis. Klin Monbl Augenheilkd 2012;229: 369–73.
- 45 Muratore F, Boiardi L, Restuccia G et al. Comparison between colour duplex sonography findings and different histological patterns of temporal artery. Rheumatology (Oxford) 2013;52:2268–74.
- 46 LeSar CJ, Meier GH, DeMasi RJ et al. The utility of color duplex ultrasonography in the diagnosis of temporal arteritis. J Vasc Surg 2002;36:1154–60.
- 47 Sammel AM, Hsiao E, Schembri G *et al.* Diagnostic accuracy of positron emission tomography/computed tomography of the head, neck, and chest for giant cell arteritis: a prospective, double-blind, cross-sectional study. Arthritis Rheumatol 2019;71:1319–28.
- 48 Salvarani C, Silingardi M, Ghirarduzzi A *et al.* Is duplex ultrasonography useful for the diagnosis of giant-cell arteritis? Ann Intern Med 2002;137:232–8.
- 49 Reinhard M, Schmidt D, Hetzel A. Color-coded sonography in suspected temporal arteritis—experiences after 83 cases. Rheumatol Int 2004;24:340–6.
- 50 González Porto SA, Silva Díaz MT, Reguera Arias A *et al.* A comparative study of Doppler ultrasound against temporal artery biopsy in the diagnosis of giant cell arteritis. Reumatol Clínica (Engl Ed) 2020;16:313–8.

- 51 Nielsen BD, Hansen IT, Keller KK *et al.* Diagnostic accuracy of ultrasound for detecting large-vessel giant cell arteritis using FDG PET/CT as the reference. Rheumatology (Oxford) 2020;59:2062–73.
- 52 Nesher G, Shemesh D, Mates M, Sonnenblick M, Abramowitz HB. The predictive value of the halo sign in color Doppler ultrasonography of the temporal arteries for diagnosing giant cell arteritis. J Rheumatol 2002;29: 1224–6.
- 53 Mukhtyar C, Myers H, Scott DGI, Misra A, Jones C. Validating a diagnostic GCA ultrasonography service against temporal artery biopsy and long-term clinical outcomes. Clin Rheumatol 2020;39:1325–9.
- 54 Shamseer L, Moher D, Clarke M, PRISMA-P Group *et al.* Preferred reporting items for systematic review and meta-analysis protocols (prisma-p) 2015: elaboration and explanation. BMJ 2015;350:g7647.
- 55 Moher D, Liberati A, Tetzlaff JA. PRISMA 2009 flow diagram. The PRISMA statement. BMJ 2009;339.
- 56 Rinagel M, Chatelus E, Jousse-Joulin S et al. Diagnostic performance of temporal artery ultrasound for the diagnosis

of giant cell arteritis: a systematic review and meta-analysis of the literature. Autoimmun Rev 2019;18:56–61.

- 57 Sebastian A, Tomelleri A, Kayani A *et al.* Probabilitybased algorithm using ultrasound and additional tests for suspected GCA in a fast-track clinic. RMD Open 2020;6: e001297.
- 58 Diamantopoulos AP, Haugeberg G, Hetland H et al. Diagnostic value of color doppler ultrasonography of temporal arteries and large vessels in giant cell arteritis: a consecutive case series. Arthritis Care Res (Hoboken) 2014;66:113–9.
- 59 Schmidt WA. Ultrasound in the diagnosis and management of giant cell arteritis. Rheumatology (Oxford) 2018;57(Suppl 2):ii22–31.
- 60 Schmidt WA. Doppler ultrasonography in the diagnosis of giant cell arteritis. Clin Exp Rheumatol 2000; 18:S40–2.
- 61 Rao JK, Allen NB, Pincus T. Limitations of the 1990 American College of Rheumatology classification criteria in the diagnosis of vasculitis. Ann Intern Med 1998;129: 345–52.