

## PDF hosted at the Radboud Repository of the Radboud University Nijmegen

The following full text is a publisher's version.

For additional information about this publication click this link.

<https://hdl.handle.net/2066/231547>

Please be advised that this information was generated on 2021-11-05 and may be subject to change.



Review

# The Role of Speckle Strain Echocardiography in the Diagnosis of Early Subclinical Cardiac Injury in Cancer Patients—Is There More Than Just Left Ventricle Global Longitudinal Strain?

Michal Laufer-Perl <sup>1</sup>, Dan Gilon <sup>2,3</sup>, Livia Kapusta <sup>4,5</sup> and Zaza Iakobishvili <sup>6,\*</sup>

<sup>1</sup> Department of Cardiology, Tel-Aviv Sourasky Medical Center, Affiliated to the Sackler School of Medicine, Tel Aviv University, Tel Aviv 6423906, Israel; michalpela@gmail.com

<sup>2</sup> Heart Institute, Faculty of Medicine, Hadassah-Hebrew University Medical Center, Hebrew University, Jerusalem 90000, Israel; dangi@ekmd.huji.ac.il

<sup>3</sup> Shamir Medical Center (Assaf Harofeh), Department of Cardiology, Rishon Lezion 7528809, Israel

<sup>4</sup> Pediatric Cardiology Unit, Dana-Dwek Hospital, Tel-Aviv Sourasky Medical Center, Affiliated to the Sackler School of Medicine, Tel Aviv University, Tel Aviv 6423906, Israel; liviak@tlmvc.gov.il

<sup>5</sup> Department of Pediatrics Cardiology, Amalia Children's Hospital, Radboud University Medical Centre, 6500 HB Nijmegen, The Netherlands

<sup>6</sup> Department of Community Cardiology, Tel Aviv Jaffa District, Clalit Health Fund, and Faculty of Health Sciences, Ben-Gurion University of the Negev, Beer-Sheva 8499000, Israel

\* Correspondence: zaza.iakobishvili@gmail.com; Tel.: +972-54-492-8209

**Abstract:** With the improvement in survival rate, cardiotoxicity has emerged as a significant adverse effect of cancer therapy. Early diagnosis of subclinical cardiac injury may allow the initiation of cardioprotective therapy and preventing the interruption of optimal cancer therapy and the development of irreversible cardiac dysfunction. In this article, we review the role of two-dimensional speckle tracking echocardiography (2D-STE), beyond the common left ventricle global longitudinal strain in the diagnosis of early subclinical cardiac injury in patients treated with cancer therapies.

**Keywords:** cardiotoxicity; cardio-oncology; speckle tracking; global longitudinal strain; left atrial strain; right ventricle strain; diastolic strain



**Citation:** Laufer-Perl, M.; Gilon, D.; Kapusta, L.; Iakobishvili, Z. The Role of Speckle Strain Echocardiography in the Diagnosis of Early Subclinical Cardiac Injury in Cancer Patients—Is There More Than Just Left Ventricle Global Longitudinal Strain? *J. Clin. Med.* **2021**, *10*, 154. <https://doi.org/10.3390/jcm10010154>

Received: 28 November 2020

Accepted: 31 December 2020

Published: 5 January 2021

**Publisher's Note:** MDPI stays neutral with regard to jurisdictional claims in published maps and institutional affiliations.



**Copyright:** © 2021 by the authors. Licensee MDPI, Basel, Switzerland. This article is an open access article distributed under the terms and conditions of the Creative Commons Attribution (CC BY) license (<https://creativecommons.org/licenses/by/4.0/>).

## 1. Introduction

Over the last several decades, the advance in cancer therapies has led to a significant increase in survival rate, with over 16 million cancer survivors in the United States to date [1]. The improvement in survival has exposed the scope of long-term side effects, with cardiovascular disease (CVD) being a leading cause of morbidity and mortality [2]. Although anthracyclines (ANT) are still considered as the most familiar cardiotoxic drugs [3], monoclonal antibodies against human epidermal growth factor receptor 2 (HER2), vascular endothelial growth factor inhibitors (VEGFi), tyrosine kinase inhibitors (TKI), proteasome inhibitors (PI), immune checkpoint inhibitors (ICIs) and mediastinal radiation have been all recognized to have cardiotoxic effect [4,5]. The most common definition of cardiotoxicity is cancer therapeutics-related cardiac dysfunction (CTRCD) which is based on left ventricular Ejection Fraction (LVEF) evaluation [3,6]. Cardiotoxicity it is not limited solely to left ventricle (LV) dysfunction, but can be expressed as acute coronary syndrome, arrhythmias, valvular disease, pericardial disease, systemic and pulmonary hypertension [5,7].

Numerous studies have shown that detection of early cardiac injury is crucial and may lead to full or partial recovery of the LV function with early intervention, either by adjusting the cancer therapy or by initiating cardioprotective treatment [3,8,9]. Currently, two-dimensional (2D) echocardiography is the method of choice for the evaluation of cardiotoxicity during cancer therapy, using mainly LVEF assessment [6]. LVEF has a number of limitations, including inter- and intra-observer variability, load-dependency and changes

evident only after significant myocardial damage occurs. Therefore, there is a need for a more sensitive tool for the detection of small subclinical changes in cardiac function [6,10]. Both three-dimensional (3D) echocardiography and cardiac magnetic resonance (CMR) have improved inter- and intra-observer variability, with higher sensitivity and lower false-negative rate and are therefore more reliable and accurate tools in the assessment of LVEF and cardiac function in cancer patients [11,12]. Despite their advantages both exams are not routinely used for the assessment of patients treated with cancer therapies due to the lack of accessibility, trained staff and relatively high cost.

In recent years, there is a rising use of 2D speckle tracking echocardiography (2D-STE), for the measurement of myocardial deformation as a marker of contractility and elasticity [6]. The use of 2D-STE is feasible, partially by using automated image analysis. However, since 2D-STE strongly depends on image quality, visual check should be performed constantly. Furthermore, 2D-STE is considered angle-independent, comparing to LVEF and in contrast to tissue Doppler imaging [13] and has the ability to differentiate active versus passive movement [14]. Two-dimensional-STE has a number of limitations including load dependency as it decreases in the presence of decreased preload, increased afterload and increased heart rate [13]. Importantly, cut-off values for myocardial dysfunction are vendor-specific [15]. It is strongly recommended to use the same ultrasound machine and the same 2D speckle-tracking software for longitudinal analysis evaluation and follow up [16]. Recently, vendor-independent software packages (TOMTEC Imaging Systems GMBH, Germany) showed improved correlation between the measured values using different vendors. Currently, global longitudinal strain (GLS) is considered to be a sensitive marker of cardiac injury in cancer patients [6,12,17], yet other 2D-STE utilities should be explored.

In this paper we focus on present and future role of 2D-STE, beyond the commonly used LV GLS, for the early diagnosis of subclinical cardiac injury in patients treated with cancer therapies.

## 2. LV Global Longitudinal Strain

Longitudinal strain is derived from apical images reflecting the changes in the distance between two segments of the heart relative to their baseline distance apart [18] (Figure 1). LV GLS was reported to be a marker of subclinical LV dysfunction with high correlation to CMR measurements [19] and stronger association with prognosis, compared to LVEF, in non-cancer population [14,20]. Other observational studies showed the potential use of LV GLS reduction as a predictor for LVEF reduction in cancer patients [21,22] and in the prevention of the cessation of cancer therapies [23]. The benefit of LV GLS reduction as an early marker for cardiac injury was seen both in patients treated with ANT [24,25], as well as in other cancer populations [17,26], including patients diagnosed with ICIs-related myocarditis [27]. Recently, Pourier et al. [28] showed that strain values decreased during ANT treatment and an ongoing reduction were seen at the latest follow-up (>5 years after therapy with ANT) with preserved cardiac function. Accordingly, it is considered as the optimal parameter for the early detection of subclinical LV dysfunction by the Society of Echocardiography and the European Association of Cardiovascular Imaging [6].

Overall, the accepted normal cutoff value for LV GLS is  $\leq -18\%$  [12]. A study by Negishi et al. [29] showed that the stronger predictor of CTRCD development was a LV GLS relative reduction of 11% and above during cancer therapy. Whereas relative reduction below 8% is considered not meaningful, a relative reduction above 15% is clinically significant. The latter is supported by the recent position statements [12]. While abnormal baseline or relative changes in LV GLS has been well studied and described as predictors for LV dysfunction and worse prognosis [12], there is little evidence to support initiation of cardioprotective therapy guided by GLS changes [3,30]. The recently published multicenter randomized SUCCOUR trial was designed to compare whether LV GLS versus LVEF-guided approach for cardioprotective therapy initiation will prevent LVEF reduction and CTRCD development [31]. Overall, 307 patients exposed to ANT

therapy and had additional heart failure risk, were included. Significant LV GLS relative reduction was determined as  $\geq 12\%$  for the initiation of cardioprotective treatment. At a 1-year follow-up, while no significant change in LVEF was observed between the two arms, fewer patients were diagnosed with CTRCD in the LV GLS-guided group and LVEF was higher. This important trial support for the first time the use of LV GLS for the initiation of cardioprotective therapy and the need for more randomized trials [31].



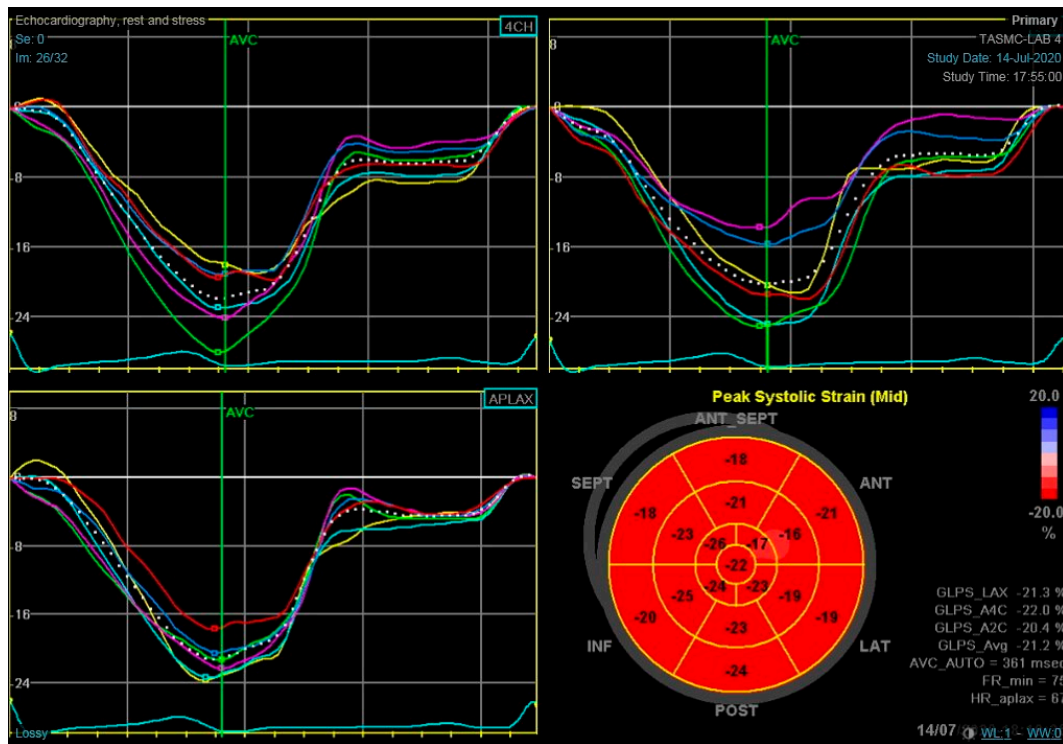

**Figure 1.** Left ventricle global longitudinal strain measurement GLS was assessed in three apical views, 4 chamber, 2 chamber and 3 chamber views, with 6 segments measured per each view (presented in the different colors), with a total of 18 segments per each exam.

### 3. LV Circumferential and Radial Strain

Both LV global circumferential strain (LV GCS) ( $-20.9\%$  to  $-27.8\%$ , mean  $-23.3\%$ ) and LV radial strain (LV GRS) ( $35.1\%$  to  $59.0\%$ , mean  $47.3\%$ ) have wide range of normal values [32]. The lower reproducibility of these measurements, mainly LV GRS, makes the identification of changes during or post cancer therapy challenging. Emerging data have shown that LV GCS is decreased during ANT therapy [33] and can predict cardiotoxicity development [34]. In cancer survivors, LV GCS and LV GRS were consistently abnormal, in the presence of normal LVEF. Although a reduction in peak systolic LV GRS of 6% to 17% [34] may indicate early myocardial changes, these changes have been less consistent with the development of LV dysfunction or heart failure comparing to LV GLS [14,34]. A systemic review evaluating 1504 patients during or after cancer chemotherapy concluded that the clinical value of LV GCS and LV GRS in predicting cardiotoxicity is limited and that LV GLS appears to be the preferred measurement [20].

### 4. Multi-Layers Strain

Commonly, the myocardial wall is subdivided into an epicardial, mid-myocardial, and endocardial layers. However, the clinical value of layer-specific assessment is questionable, mainly due to low visibility of the wall for tracking [13]. Although contractile force is greater in the endocardial layer than in the epicardial layer [35], it is also more susceptible to injury due to its higher energy requirements. Previous studies have demonstrated that

layer specific strain is more accurate for discriminating the various intensities of transmural scarring compared to CMR [36]. Layer-specific strain analysis provides additional information on disease progression compared to LV GLS alone in cases of heart failure, hypertensive cardiomyopathy, aortic stenosis, and ischemia [35,37]. In a recent study by Chang et al. [38] LV endocardial strain was significantly reduced after three cycles of ANT therapy compared to epicardial strain, despite no significant changes in routine LV systolic and diastolic parameters. The decline in endocardial values prior to LVEF changes suggests that myocardial injury begins from the endocardial layer. However, according to the 2014 European Association of Cardiovascular Imaging (EACVI) expert consensus statement reduction was seen in all three strain layers of the myocardium with no specific preference [6,24]. To date the value of layer-specific strain in cancer patients is considered limited and contradicting [20] and therefore there is no recommendation for its use for surveillance.

### 5. Diastolic Strain

Diastolic dysfunction is considered common among cancer patients; yet no clear evidence has shown that it can predict future LV systolic dysfunction [6]. Diastolic strain has the advantages of being less angle dependent and evaluating directly the relaxation of the ventricles rather than indirect measurements of filling pressures. Using 2D-STE for the evaluation of diastolic function, specifically global diastolic strain rate, has been shown to have prognostic value regarding cardiovascular morbidity and mortality in the general population [39,40]. However, information is lacking in cancer patients [41]. A study by Stoodley et al. showed changes in diastolic strain rate among breast cancer patients treated with chemotherapy with association for LV dysfunction development [41]. Recently, Hochstadt et al. evaluated the role of diastolic strain time and slope, measuring manually the lengthening of the myocardium during diastole (Figure 2). Among cancer patients, diastolic strain time and slope showed high correlation to the routine diastolic echocardiography parameters. Furthermore, change in Diastolic strain time and slope was associated with systolic dysfunction development [42,43]. Due to limited data and small trials, diastolic strain is not currently performed as part of the routine evaluation of 2D-STE in cancer population.

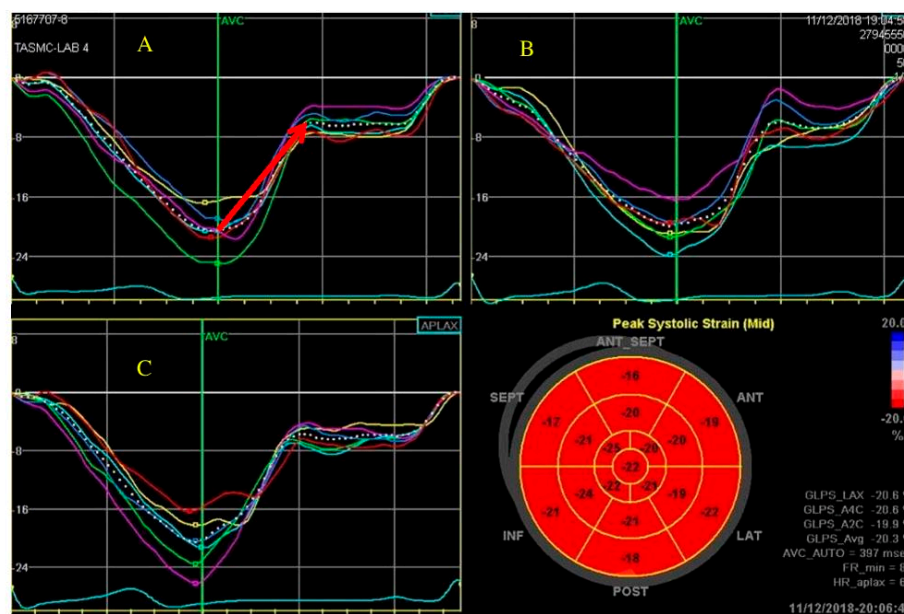

**Figure 2.** Diastolic strain time (Dst) measurement. Dst was evaluated by measuring manually the time of lengthening (ms) of the myocardium during diastole, from the point of aortic valve closure (AVC) throughout the isovolumic relaxation time and early diastolic, until the plateau of the curve. Dst was assessed in three apical views, 4 chamber (A), 2 chamber (B) and 3 chamber (C) views, with 6 segments measured per each view (presented in the different colors), with a total of 18 segments per each exam. The red arrow shows how the measurement was performed manually for the average of the 6 segments in the 4-chamber view.



## 6. Left Atrial Strain

The left atrium (LA) plays an important role in the regulation of filling pressure and LV diastolic function. The LA functions as a reservoir to blood returning from the pulmonary veins, as a conduit to blood flowing during early diastole to the LV and as a pump contracting in late diastole (Figure 3). Left atrial strain (LAS) provide a more accurate evaluation of the diastolic function, compared to the routine echocardiographic parameters [44], as determined by invasive measurement (wedge pressure) [45]. LAS evaluation is considered more feasible as it can be calculated from a single apical four-chamber view and is independent to mitral valve pathology. Decreased LAS, with LAS reservoir (LASr) specifically, was found useful in predicting cardiovascular outcomes in healthy and heart failure populations [46,47]. LASr value below 35% is considered as diastolic dysfunction [48]. A recent study conducted on pediatric patients after ANT therapy found a significant decrease in LAS [49]. In contrast, Santoro et al. did not find significant changes in LAS among adult patients during ANT exposure [50]. Furthermore, to date there is no data regarding the predictive value of relative change in LAS on cardiac outcomes.

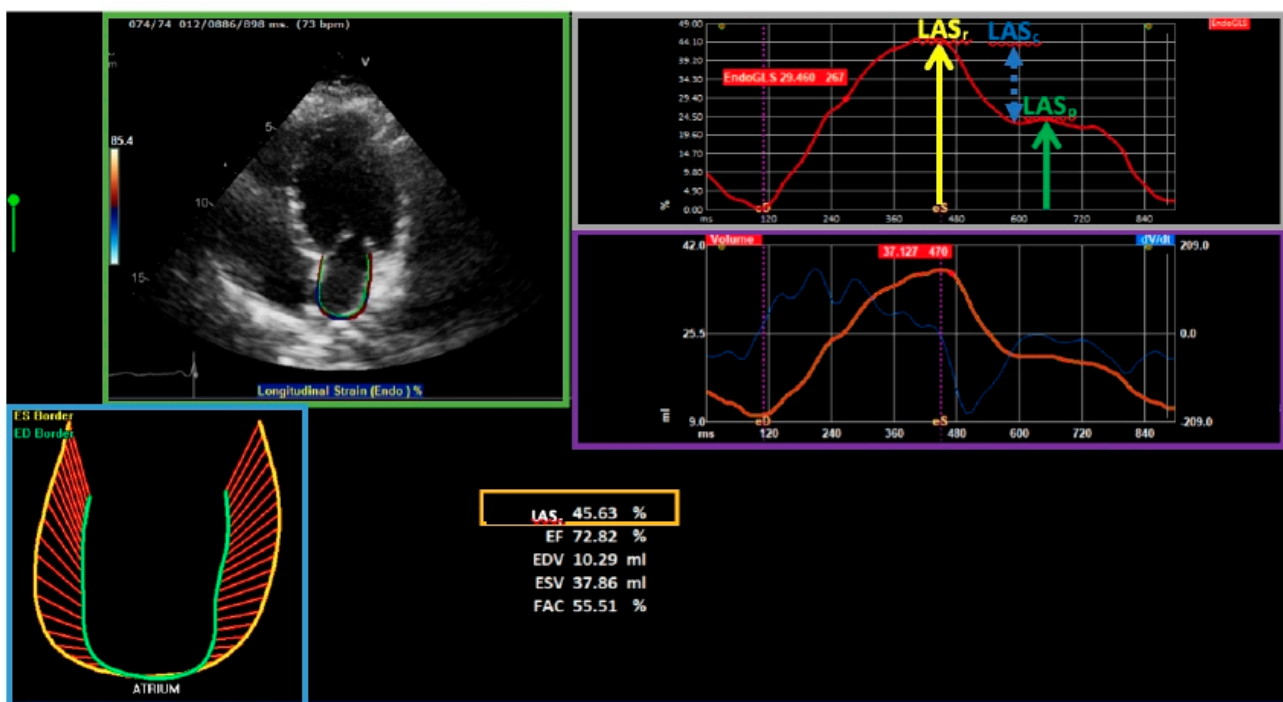

**Figure 3.** Left atrial strain measurement. Region of interest of the left atrial endocardial border, from the mitral annulus level to the pulmonary veins and/or LA appendage orifice, up to the opposite mitral annulus side were assessed. LASr = left atrial strain during reservoir phase (yellow arrow); LASc = left atrial strain during conduit phase (blue dot arrow); LASp = left atrial strain during atrial contraction phase (green arrow).

## 7. Right Ventricle Strain

There is a rising interest in the use of RV global longitudinal strain (RV GLS) in different populations, with an observation of reduced RV GLS in both preserved and reduced heart failure patients [51] (Figure 4). Data on RV dysfunction in cancer patients remain limited and currently the prognostic value of RV dysfunction is unknown [6]. This may be the result of the inaccurate methods of RV evaluation, including fractional area changes and tricuspid annular plane systolic excursion (TAPSE). A number of studies showed that RV GLS and RV free wall longitudinal strain (RV FWLS) decrease during cancer treatment [52,53]. RV GLS impairment seems to develop almost simultaneously with LV GLS impairment in breast cancer patients. However, the long-term prognostic implications of RV deformation mechanics are unknown. In breast cancer patients receiving

ANT, the decline of RV FWLS correlated significantly with the development of dyspnea, independently of LV systolic and diastolic function [54]. Furthermore, in patients with stage III non-small-cell lung cancer under concurrent chemotherapy and radiotherapy, the baseline and change of RV FWLS have been proven to be an independent predictor of all-cause mortality, with worse prognosis in patients presenting with a RV FWLS  $\geq 10.1\%$  decrease [55].



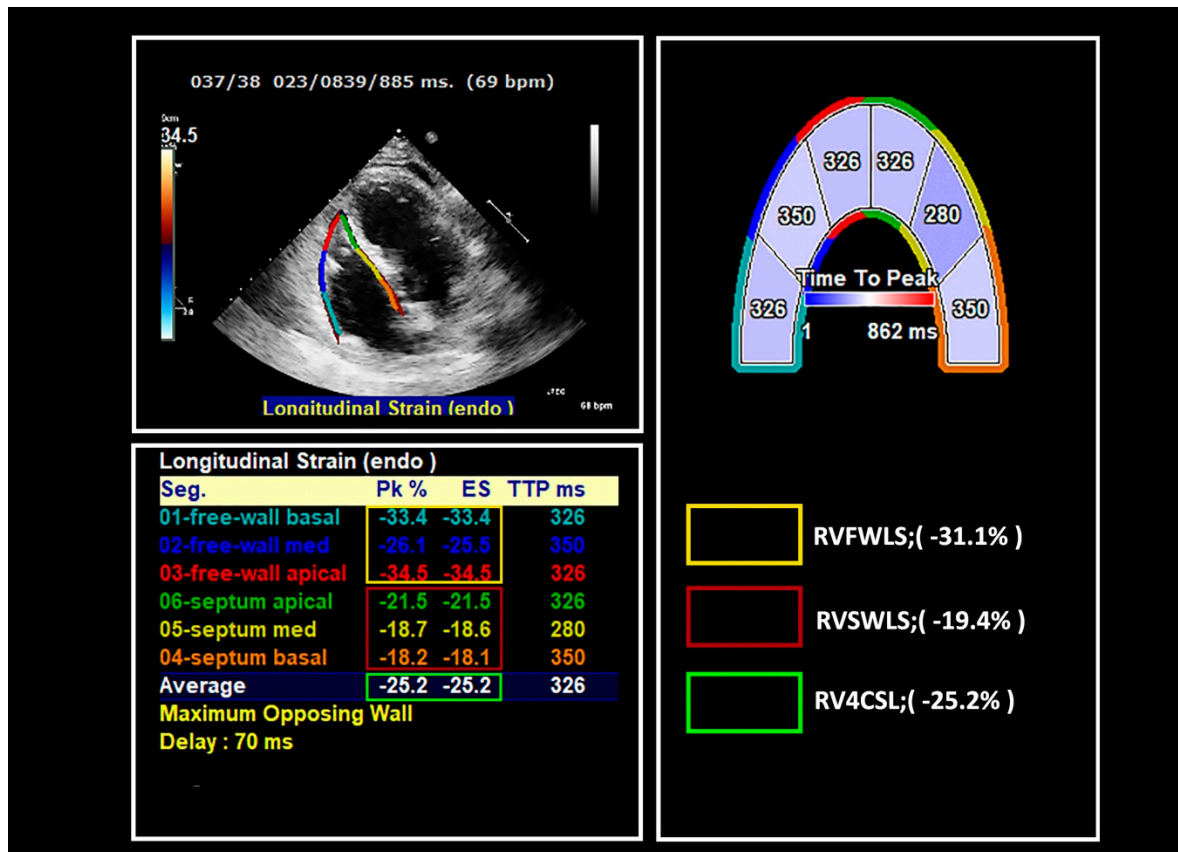

**Figure 4.** Right ventricle strain measurement. Region of interest of the right ventricle (RV) was defined by the endocardial border at the lateral tricuspid annulus level to the medial tricuspid annulus level. Then, the software automatically divided the apical right chamber views in 6 segments (three separate basal, mid and septal RV free wall strain traces, and three separate basal, mid and septal RV septal wall strain traces) and mathematically calculated RV global 4-chamber contour (RV4CSL) by averaging values of equal segment strain. Peak strain was defined as the peak value during entire heart cycle that may coincide with end-systolic peak or may appear after aortic valve closure. End systole (ES) was defined by the tricuspid valve opening time or by nadir of volume curve as surrogate. Segmental longitudinal strain curves. Note, free-wall strain segments are usually higher than septal strain segments.

The normal cut-off value of RV GLS is considered  $-18.2\%$  and above [51]. The proposed cutoff value of relative percent decrease RV GLS to identify cardiotoxicity is considered  $14.8\%$  and above, similar to that of LV GLS [3].

Clearly, the role of RV is emerging as a marker of cardiac injury in cancer patients and may be at least as frequent as LV injury. However, its prognostic value remains to be proven by large prospective studies.

### 8. Right Atrial Strain

Wright et al. [56] evaluated the correlation between right atrial strain (RAS) measurement and invasive measurement of right atrial pressure (RAP), showing an association with right atrial (RA) size, right ventricle (RV) systolic function and inferior vena cava (IVC) size. Among HF patients, RA conduit and reservoir function are independent predictors of

mortality [57]. To the best of our knowledge there is no data regarding the role of RAS as predictor for early acute cardiotoxicity development in cancer patients.

## 9. Conclusions

CV imaging prior to the beginning of cancer therapy provides estimation of pre-existing cardiac damage and establishes baseline information for future changes. Currently there are recommendation for baseline and serial LVEF follow-up only among patients treated with ANT and trastuzumab (a type of HER2 targeted therapy) [58], however, these recommendations are not consistently applied. Recently a position paper by the Heart Failure Association (HFA), EACVI and European Society of Cardiology (ESC) recommended a more frequent and personalized echocardiography surveillance according to the specific cancer therapy [12]. However, LVEF screening remains sub-optimal and decision concerning the interruption of potentially lifesaving therapy should not rely solely on LVEF changes.

2D-STE is a reliable and sensitive marker of early cardiac injury with a high availability, low cost, no radiation and no nephrotoxic effect compared to other cardiac imaging modalities. It is recommended to use the same vendor's machine and software version during serial follow-up examinations [6]. Early reduction in myocardial deformation appears to forecast the development of subsequent cardiotoxicity, with 2D-STE and especially LV GLS being the most consistent parameter [20], even before LV function deteriorates.

While the high value of LV GLS is well recognized, 2D-STE has wide and less familiar modalities, specifically diastolic strain, LAS and RV GLS that are showing a promising role in the diagnosis of early sub-clinical cardiac injury in patients treated with cancer therapies. Future large randomized studies are needed in order to evaluate the role of all 2D-STE modalities in cancer patients, both as a routine surveillance as well as a dictating tool for the beginning of cardioprotective therapy.

**Author Contributions:** Conceptualization, M.L.-P., D.G., L.K. and Z.I.; Writing, M.L.-P., D.G., L.K. and Z.I.; Reviewing, M.L.-P., D.G., L.K. and Z.I. All authors have read and agreed to the published version of the manuscript.

**Funding:** This research received no external funding.

**Institutional Review Board Statement:** Not applicable.

**Informed Consent Statement:** Not applicable.

**Conflicts of Interest:** The authors declare no conflict of interest.

## References

1. Edwards, B.K.; Noone, A.M.; Mariotto, A.B.; Simard, E.P.; Boscoe, F.P.; Henley, S.J.; Jemal, A.; Cho, H.; Anderson, R.N.; Kohler, B.A.; et al. Annual Report to the Nation on the status of cancer, 1975–2010, featuring prevalence of comorbidity and impact on survival among persons with lung, colorectal, breast, or prostate cancer. *Cancer* **2014**, *120*, 1290–1314. [[CrossRef](#)]
2. Patnaik, J.L.; Byers, T.; DiGiuseppi, C.; Dabelea, D.; Denberg, T.D. Cardiovascular disease competes with breast cancer as the leading cause of death for older females diagnosed with breast cancer: A retrospective cohort study. *Breast Cancer Res.* **2011**, *13*, R64. [[CrossRef](#)]
3. Zamorano, J.L.; Lancellotti, P.; Rodriguez Munoz, D.; Aboyans, V.; Asteggiano, R.; Galderisi, M.; Habib, G.; Lenihan, D.J.; Lip, G.Y.H.; Lyon, A.R.; et al. 2016 ESC Position Paper on cancer treatments and cardiovascular toxicity developed under the auspices of the ESC Committee for Practice Guidelines: The Task Force for cancer treatments and cardiovascular toxicity of the European Society of Cardiology (ESC). *Eur. Heart J.* **2016**, *37*, 2768–2801. [[CrossRef](#)] [[PubMed](#)]
4. Lyon, A.R.; Yousaf, N.; Battisti, N.M.L.; Moslehi, J.; Larkin, J. Immune checkpoint inhibitors and cardiovascular toxicity. *Lancet Oncol.* **2018**, *19*, e447–e458. [[CrossRef](#)]
5. Chang, H.M.; Moudgil, R.; Scarabelli, T.; Okwuosa, T.M.; Yeh, E.T.H. Cardiovascular Complications of Cancer Therapy: Best Practices in Diagnosis, Prevention, and Management: Part 1. *J. Am. Coll. Cardiol.* **2017**, *70*, 2536–2551. [[CrossRef](#)] [[PubMed](#)]
6. Plana, J.C.; Galderisi, M.; Barac, A.; Ewer, M.S.; Ky, B.; Scherrer-Crosbie, M.; Ganame, J.; Sebag, I.A.; Agler, D.A.; Badano, L.P.; et al. Expert consensus for multimodality imaging evaluation of adult patients during and after cancer therapy: A report from the American Society of Echocardiography and the European Association of Cardiovascular Imaging. *J. Am. Soc. Echocardiogr.* **2014**, *27*, 911–939. [[CrossRef](#)] [[PubMed](#)]



7. Chang, H.M.; Okwuosa, T.M.; Scarabelli, T.; Okwuosa, T.T.M.; Yeh, E.T.H. Cardiovascular Complications of Cancer Therapy: Best Practices in Diagnosis, Prevention, and Management: Part 2. *J. Am. Coll. Cardiol.* **2017**, *70*, 2552–2565. [[CrossRef](#)] [[PubMed](#)]
8. Gulati, G.; Heck, S.L.; Ree, A.H.; Hoffmann, P.; Schulz-Menger, J.; Fagerland, M.W.; Gravdehaug, B.; von Knobelsdorff-Brenkenhoff, F.; Bratland, Å.; Storås, T.H.; et al. Prevention of cardiac dysfunction during adjuvant breast cancer therapy (PRADA): A 2 × 2 factorial, randomized, placebo-controlled, double-blind clinical trial of candesartan and metoprolol. *Eur. Heart J.* **2016**, *37*, 1671–1680. [[CrossRef](#)]
9. Hardaway, B.W. Adriamycin-associated cardiomyopathy: Where are we now? updates in pathophysiology, dose recommendations, prognosis, and outcomes. *Curr. Opin. Cardiol.* **2019**, *34*, 289–295. [[CrossRef](#)]
10. Eidem, B.W. Identification of anthracycline cardiotoxicity: Left ventricular ejection fraction is not enough. *J. Am. Soc. Echocardiogr.* **2008**, *21*, 1290–1292. [[CrossRef](#)]
11. Jordan, J.H.; Todd, R.M.; Vasu, S.; Hundley, W.G. Cardiovascular Magnetic Resonance in the Oncology Patient. *JACC Cardiovasc. Imaging* **2018**, *11*, 1150–1172. [[CrossRef](#)] [[PubMed](#)]
12. Celutkienė, J.; Pudil, R.; Lopez-Fernandez, T.; Grapsa, J.; Nihoyannopoulos, P.; Bergler-Klein, J.; Cohen-Solal, A.; Farmakis, D.; Tocchetti, C.G.; von Haehling, S.; et al. The role of cardiovascular imaging in cancer patients receiving cardiotoxic therapies: A Position statement on behalf of the Heart Failure Association (HFA), the European Association of Cardiovascular Imaging (EACVI) and the Cardio-Oncology Council of the European Society of Cardiology (ESC). *Eur. J. Heart Fail.* **2020**, *22*, 1504–1524. [[PubMed](#)]
13. Voigt, J.U.; Cvijic, M. 2- and 3-Dimensional Myocardial Strain in Cardiac Health and Disease. *JACC Cardiovasc. Imaging* **2019**, *12*, 1849–1863. [[CrossRef](#)] [[PubMed](#)]
14. Thavendiranathan, P.; Poulin, F.; Lim, K.D.; Plana, J.C.; Woo, A.; Marwick, T.H. Use of myocardial strain imaging by echocardiography for the early detection of cardiotoxicity in patients during and after cancer chemotherapy: A systematic review. *J. Am. Coll. Cardiol.* **2014**, *63*, 2751–2768. [[CrossRef](#)]
15. Mirea, O.; Pagourelas, E.D.; Duchenne, J.; Bogaert, B.; Thomas, J.D.; Badano, L.P.; Voigt, J.U.; EACVI-ASE-Industry Standardization Task Force. Variability and Reproducibility of Segmental Longitudinal Strain Measurement: A Report From the EACVI-ASE Strain Standardization Task Force. *JACC Cardiovasc. Imaging* **2018**, *11*, 15–24. [[CrossRef](#)]
16. Nagata, Y.; Takeuchi, M.; Mizukoshi, K.; Wu, V.C.; Lin, F.C.; Negishi, K.; Nakatani, S.; Otsuji, Y. Intervendor variability of two-dimensional strain using vendor-specific and vendor-independent software. *J. Am. Soc. Echocardiogr.* **2015**, *28*, 630–641. [[CrossRef](#)]
17. Laufer-Perl, M.; Arnold, J.H.; Mor, L.; Amrami, N.; Derakhshesh, M.; Moshkovits, Y.; Sadeh, B.; Arbel, Y.; Topilsky, Y.; Rozenbaum, Z. The association of reduced global longitudinal strain with cancer therapy-related cardiac dysfunction among patients receiving cancer therapy. *Clin. Res. Cardiol.* **2020**, *109*, 255–262. [[CrossRef](#)]
18. Voigt, J.U.; Pedrizzetti, G.; Lysyansky, P.; Marwick, T.H.; Houle, H.; Baumann, R.; Pedri, S.; Ito, Y.; Abe, Y.; Metz, S.; et al. Definitions for a common standard for 2D speckle tracking echocardiography: Consensus document of the EACVI/ASE/Industry Task Force to standardize deformation imaging. *J. Am. Soc. Echocardiogr.* **2015**, *28*, 183–193. [[CrossRef](#)]
19. Hare, J.L.; Brown, J.K.; Leano, R.; Jenkins, C.; Woodward, N.; Marwick, T.H. Use of myocardial deformation imaging to detect preclinical myocardial dysfunction before conventional measures in patients undergoing breast cancer treatment with trastuzumab. *Am. Heart J.* **2009**, *158*, 294–301. [[CrossRef](#)]
20. Verdonschot, J.A.J.; Merken, J.J.; Brunner-La Rocca, H.P.; Hazebroek, M.R.; Eurlings, C.G.M.J.; Thijssen, E.; Wang, P.; Weerts, J.; van Empel, V.; Schummers, G. Value of Speckle Tracking-Based Deformation Analysis in Screening Relatives of Patients With asymptomatic Dilated Cardiomyopathy. *JACC Cardiovasc. Imaging* **2020**, *13*, 549–558. [[CrossRef](#)]
21. Negishi, K.; Negishi, T.; Haluska, B.A.; Hare, J.L.; Plana, J.C.; Marwick, T.H. Use of speckle strain to assess left ventricular responses to cardiotoxic chemotherapy and cardioprotection. *Eur. Heart J. Cardiovasc. Imaging* **2014**, *15*, 324–331. [[CrossRef](#)] [[PubMed](#)]
22. Charbonnel, C.; Convers-Domart, R.; Rigaudeau, S.; Taksin, A.L.; Baron, N.; Lambert, J.; Ghez, S.; Georges, J.L.; Farhat, H.; Lambert, J.; et al. Assessment of global longitudinal strain at low-dose anthracycline-based chemotherapy, for the prediction of subsequent cardiotoxicity. *Eur. Heart J. Cardiovasc. Imaging* **2017**, *18*, 392–401. [[CrossRef](#)] [[PubMed](#)]
23. Santoro, C.; Esposito, R.; Lembo, M.; Sorrentino, R.; De Santo, I.; Luciano, F.; Casciano, O.; Giuliano, M.; De Placido, S.; Trimarco, B.; et al. Strain-oriented strategy for guiding cardioprotection initiation of breast cancer patients experiencing cardiac dysfunction. *Eur. Heart J. Cardiovasc. Imaging* **2019**, *20*, 1345–1352. [[CrossRef](#)] [[PubMed](#)]
24. Sawaya, H.; Sebag, I.A.; Plana, J.C.; Januzzi, J.L.; Ky, B.; Tan, T.C.; Cohen, V.; Banchs, J.; Carver, J.R.; Wiegers, S.E.; et al. Assessment of echocardiography and biomarkers for the extended prediction of cardiotoxicity in patients treated with anthracyclines, taxanes, and trastuzumab. *Circ. Cardiovasc. Imaging* **2012**, *5*, 596–603. [[CrossRef](#)] [[PubMed](#)]
25. Poterucha, J.T.; Kutty, S.; Lindquist, R.K.; Li, L.; Eidem, B.W. Changes in left ventricular longitudinal strain with anthracycline chemotherapy in adolescents precede subsequent decreased left ventricular ejection fraction. *J. Am. Soc. Echocardiogr.* **2012**, *25*, 733–740. [[CrossRef](#)]
26. Laufer-Perl, M.; Derakhshesh, M.; Milwidsky, A.; Mor, L.; Ravid, D.; Amrami, N.; Sherez, J.; Keren, G.; Topilsky, Y.; Arbel, Y. Usefulness of Global Longitudinal Strain for Early Identification of Subclinical Left Ventricular Dysfunction in Patients With Active Cancer. *Am. J. Cardiol.* **2018**, *122*, 1784–1789. [[CrossRef](#)]

27. Peleg Hasson, S.; Salwen, B.; Sivan, A.; Shamai, S.; Geva, R.; Merimsky, O.; Raphael, A.; Shmilovich, H.; Moshkovits, Y.; Kapusta, L.; et al. Re-introducing immunotherapy in patients surviving immune checkpoint inhibitors-mediated myocarditis. *Clin. Res. Cardiol.* **2020**. [[CrossRef](#)]
28. Pourier, M.S.; Mavinkurve-Groothuis, A.M.C.; Dull, M.M.; Weijers, G.; Loonen, J.; Bellersen, L.; de Korte, C.L.; Kapusta, L. Myocardial 2D Strain During Long-Term (>5 Years) Follow-Up of Childhood Survivors of Acute Lymphoblastic Leukemia Treated with Anthracyclines. *Am. J. Cardiol.* **2020**, *127*, 163–168. [[CrossRef](#)]
29. Negishi, K.; Negishi, T.; Hare, J.L.; Haluska, B.A.; Plana, J.C.; Marwick, T.H. Independent and incremental value of deformation indices for prediction of trastuzumab-induced cardiotoxicity. *J. Am. Soc. Echocardiogr.* **2013**, *26*, 493–498. [[CrossRef](#)]
30. Liu, J.; Banchs, J.; Mousavi, N.; Plana, J.C.; Scherrer-Crosbie, M.; Thavendiranathan, P.; Barac, A. Contemporary Role of Echocardiography for Clinical Decision Making in Patients During and After Cancer Therapy. *JACC Cardiovasc. Imaging* **2018**, *11*, 1122–1131. [[CrossRef](#)]
31. Thavendiranathan, P.; Negishi, T.; Somerset, E.; Negishi, K.; Penicka, M.; Lemieux, J.; Aakhus, S.; Miyazaki, S.; Shirazi, M.; Galderisi, M.; et al. Strain-Guided Management of Potentially Cardiotoxic Cancer Therapy. *J. Am. Coll. Cardiol.* **2020**, in press. [[CrossRef](#)] [[PubMed](#)]
32. Yingchoncharoen, T.; Agarwal, S.; Popovic, Z.B.; Marwick, T.H. Normal ranges of left ventricular strain: A meta-analysis. *J. Am. Soc. Echocardiogr.* **2013**, *26*, 185–191. [[CrossRef](#)] [[PubMed](#)]
33. Mavinkurve-Groothuis, A.M.; Marcus, K.A.; Pourier, M.; Loonen, J.; Feuth, T.; Hoogerbrugge, P.M.; de Korte, C.L.; Kapusta, L. Myocardial 2D strain echocardiography and cardiac biomarkers in children during and shortly after anthracycline therapy for acute lymphoblastic leukaemia (ALL): A prospective study. *Eur. Heart J. Cardiovasc. Imaging* **2013**, *14*, 562–569. [[CrossRef](#)]
34. Stoodley, P.W.; Richards, D.A.; Hui, R.; Boyd, A.; Harnett, P.R.; Meikle, S.R.; Clarke, J.; Thomas, L. Two-dimensional myocardial strain imaging detects changes in left ventricular systolic function immediately after anthracycline chemotherapy. *Eur. J. Echocardiogr.* **2011**, *12*, 945–952. [[CrossRef](#)]
35. Kang, Y.; Xiao, F.; Chen, H.; Wang, W.; Shen, L.; Zhao, H.; Shen, X.; Chen, F.; He, B. Subclinical Anthracycline-Induced Cardiotoxicity in the Long-Term Follow-Up of Lymphoma Survivors: A Multi-Layer Speckle Tracking Analysis. *Arq. Bras. Cardiol.* **2018**, *110*, 219–228. [[CrossRef](#)]
36. Altiok, E.; Neizel, M.; Tiemann, S.; Krass, V.; Becker, M.; Zwicker, C.; Koos, R.; Kelm, M.; Kraemer, N.; Schoth, F.; et al. Layer-specific analysis of myocardial deformation for assessment of infarct transmural: Comparison of strain-encoded cardiovascular magnetic resonance with 2D speckle tracking echocardiography. *Eur. Heart J. Cardiovasc. Imaging* **2013**, *14*, 570–578. [[CrossRef](#)] [[PubMed](#)]
37. Hamada, S.; Schroeder, J.; Hoffmann, R.; Altiok, E.; Keszei, A.; Almalla, M.; Napp, A.; Marx, N.; Becker, M. Prediction of Outcomes in Patients with Chronic Ischemic Cardiomyopathy by Layer-Specific Strain Echocardiography: A Proof of Concept. *J. Am. Soc. Echocardiogr.* **2016**, *29*, 412–420. [[CrossRef](#)]
38. Chang, W.T.; Feng, Y.H.; Kuo, Y.H.; Chen, W.Y.; Wu, H.C.; Huang, C.T.; Huang, T.L.; Chen, Z.C. Layer-specific distribution of myocardial deformation from anthracycline-induced cardiotoxicity in patients with breast cancer-From bedside to bench. *Int. J. Cardiol.* **2020**, *311*, 64–70. [[CrossRef](#)] [[PubMed](#)]
39. Lassen, M.C.H.; Biering-Sorensen, S.R.; Olsen, F.J.; Skaarup, K.G.; Tolstrup, K.; Qasim, A.N.; Møgelvang, R.; Jensen, J.S.; Biering-Sørensen, T. Ratio of transmitral early filling velocity to early diastolic strain rate predicts long-term risk of cardiovascular morbidity and mortality in the general population. *Eur. Heart J.* **2019**, *40*, 518–525. [[CrossRef](#)] [[PubMed](#)]
40. Morris, D.A.; Boldt, L.H.; Eichstadt, H.; Ozcelik, C.; Haverkamp, W. Myocardial systolic and diastolic performance derived by 2-dimensional speckle tracking echocardiography in heart failure with normal left ventricular ejection fraction. *Circ. Heart Fail.* **2012**, *5*, 610–620. [[CrossRef](#)]
41. Stoodley, P.W.; Richards, D.A.; Boyd, A.; Hui, R.; Harnett, P.R.; Meikle, S.R.; Clarke, J.L.; Thomas, L. Altered left ventricular longitudinal diastolic function correlates with reduced systolic function immediately after anthracycline chemotherapy. *Eur. Heart J. Cardiovasc. Imaging* **2013**, *14*, 228–234. [[CrossRef](#)] [[PubMed](#)]
42. Hochstadt, A.; Arnold, J.; Rosen, R.; Sherez, C.; Sherez, J.; Mor, L.; Derakhshesh, M.; Moshkovits, Y.; Merdler, I.; Arbel, Y.; et al. Diastolic strain time as predictor for systolic dysfunction among patients with active breast cancer. *Echocardiography* **2020**, *37*. [[CrossRef](#)] [[PubMed](#)]
43. Hochstadt, A.; Arnold, J.; Rosen, R.; Sherez, C.; Sherez, J.; Mor, L.; Moshkovits, Y.; Merdler, I.; Szekely, Y.; Arbel, Y.; et al. Longitudinal diastolic strain slope as an early sign for systolic dysfunction among patients with active cancer. *Clin. Res. Cardiol.* **2020**. [[CrossRef](#)] [[PubMed](#)]
44. Morris, D.A.; Belyavskiy, E.; Aravind-Kumar, R.; Kropf, M.; Frydas, A.; Braunauer, K.; Marquez, E.; Krisper, M.; Lindhorst, R.; Osmanoglou, E.; et al. Potential Usefulness and Clinical Relevance of Adding Left Atrial Strain to Left Atrial Volume Index in the Detection of Left Ventricular Diastolic Dysfunction. *JACC Cardiovasc. Imaging* **2018**, *11*, 1405–1415. [[CrossRef](#)]
45. Cameli, M.; Sparla, S.; Losito, M.; Righini, F.M.; Menci, D.; Lisi, M.; D’Ascenzi, F.; Focardi, M.; Favilli, R.; Pierli, C.; et al. Correlation of Left Atrial Strain and Doppler Measurements with Invasive Measurement of Left Ventricular End-Diastolic Pressure in Patients Stratified for Different Values of Ejection Fraction. *Echocardiography* **2016**, *33*, 398–405. [[CrossRef](#)]
46. Kebed, K.Y.; Addetia, K.; Lang, R.M. Importance of the Left Atrium: More Than a Bystander? *Heart Fail. Clin.* **2019**, *15*, 191–204. [[CrossRef](#)]

47. Freed, B.H.; Daruwalla, V.; Cheng, J.Y.; Aguilar, F.G.; Beussink, L.; Choi, A.; Klein, D.A.; Dixon, D.; Baldrige, A.; Rasmussen-Torvik, L.J.; et al. Prognostic Utility and Clinical Significance of Cardiac Mechanics in Heart Failure With Preserved Ejection Fraction: Importance of Left Atrial Strain. *Circ. Cardiovasc. Imaging* **2016**, *9*. [[CrossRef](#)]
48. Singh, A.; Addetia, K.; Maffessanti, F.; Mor-Avi, V.; Lang, R.M. LA Strain for Categorization of LV Diastolic Dysfunction. *JACC Cardiovasc. Imaging* **2017**, *10*, 735–743. [[CrossRef](#)]
49. Patel, N.R.; Chyu, C.K.; Satou, G.M.; Halnon, N.J.; Nguyen, K.L. Left atrial function in children and young adult cancer survivors treated with anthracyclines. *Echocardiography* **2018**, *35*, 1649–1656. [[CrossRef](#)]
50. Santoro, C.; Arpino, G.; Esposito, R.; Lembo, M.; Paciolla, I.; Cardalesi, C.; de Simone, G.; Trimarco, B.; De Placido, S.; Galderisi, M. 2D and 3D strain for detection of subclinical anthracycline cardiotoxicity in breast cancer patients: A balance with feasibility. *Eur. Heart J. Cardiovasc. Imaging* **2017**, *18*, 930–936. [[CrossRef](#)]
51. Wang, Y.; Zhang, P.; Liu, K.; Zhang, J.; Ma, X.; Li, L.; Li, M.; Liu, J. Evaluation of changes in right ventricular myocardial mechanical properties in breast cancer patients receiving pirarubicin using three-dimensional speckle tracking imaging. *Nan Fang Yi Ke Da Xue Xue Bao* **2018**, *38*, 1032–1038. [[PubMed](#)]
52. Calleja, A.; Poulin, F.; Khorolsky, C.; Shariat, M.; Bedard, P.L.; Amir, E.; Rakowski, H.; McDonald, M.; Delgado, D.; Thavendiranathan, P. Right Ventricular Dysfunction in Patients Experiencing Cardiotoxicity during Breast Cancer Therapy. *J. Oncol.* **2015**, *2015*, 609194. [[CrossRef](#)] [[PubMed](#)]
53. Keramida, K.; Farmakis, D.; Bingcang, J.; Sulemane, S.; Sutherland, S.; Bingcang, R.A.; Ramachandran, K.; Tzavara, C.; Charalampopoulos, G.; Filippiadis, D.; et al. Longitudinal changes of right ventricular deformation mechanics during trastuzumab therapy in breast cancer patients. *Eur. J. Heart Fail.* **2019**, *21*, 529–535. [[CrossRef](#)]
54. Chang, W.T.; Shih, J.Y.; Feng, Y.H.; Chiang, C.Y.; Kuo, Y.H.; Chen, W.Y.; Wu, H.C.; Cheng, J.T.; Wang, J.J.; Chen, Z.C. The Early Predictive Value of Right Ventricular Strain in Epirubicin-Induced Cardiotoxicity in Patients with Breast Cancer. *Acta Cardiol. Sin.* **2016**, *32*, 550–559. [[PubMed](#)]
55. Chen, L.; Huang, J.; Wu, W.; Ta, S.; Xie, X. The impact of right ventricular function on prognosis in patients with stage III non-small cell lung cancer after concurrent chemoradiotherapy. *Int. J. Cardiovasc. Imaging* **2019**, *35*, 1009–1017. [[CrossRef](#)]
56. Wright, L.M.; Dwyer, N.; Wahi, S.; Marwick, T.H. Association with right atrial strain with right atrial pressure: An invasive validation study. *Int. J. Cardiovasc. Imaging* **2018**, *34*, 1541–1548. [[CrossRef](#)]
57. Jain, S.; Kuriakose, D.; Edelstein, I.; Ansari, B.; Oldland, G.; Gaddam, S.; Javaid, K.; Manaktala, P.; Lee, J.; Miller, R.; et al. Right Atrial Phasic Function in Heart Failure with Preserved and Reduced Ejection Fraction. *JACC Cardiovasc. Imaging* **2019**, *12*, 1460–1470. [[CrossRef](#)]
58. Curigliano, G.; Lenihan, D.; Fradley, M.; Ganatra, S.; Barac, A.; Blaes, A.; Herrmann, J.; Porter, C.; Lyon, A.R.; Lancellotti, P.; et al. Management of cardiac disease in cancer patients throughout oncological treatment: ESMO consensus recommendations. *Ann. Oncol.* **2020**, *31*, 171–190. [[CrossRef](#)]