

DOI: 10.5603/GP.2021.0163

## Evisceration of the small intestine through the vagina as a rare complication after laparoscopic pectopexy

Paulina Szymczak<sup>®</sup>, Dariusz G. Wydra<sup>®</sup>

Department of Gynecology, Gynecologic Oncology and Gynecologic Endocrinology Medical University of Gdansk, Poland

Key words: apical defect; pectopexy; pelvic organ prolapse; vaginal evisceration

Ginekologia Polska 2021; 92, 9: 673-674

A 63-year-old woman (gravida 2, para 2, body mass index of 34 kg/m<sup>2</sup>) presented with vomiting, diarrhea, lower abdominal pain and vaginal bulging symptoms was referred to the nearest, secondary referral hospital by emergency medical care providers. The presented symptoms appeared during the routine, daily activities. The patient had undergone laparoscopic pectopexy (LP) in our tertiary medical center 14 months previously due to stage IV apical prolapse (Fig.1). Moreover, she underwent total vaginal hysterectomy (TVH) eight years prior to LP. Vaginal examination revealed a small intestine protruding from the vagina. The patient was taken urgently to the operating room. Lower midline laparotomy showed a 5-cm perforation in the vaginal vault located medial to the site of mesh insertion. The mesh continued to be affixed to the vagina, causing tension. The eviscerated small fixation to the left and right iliopectineal ligaments (A, C), to the intestine was not incarcerated and could be reduced manually. The opened vaginal vault was accomplished with two

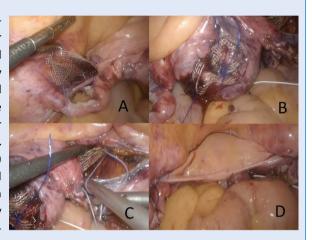

Figure 1. Procedure of laparoscopic pectopexy in our patient: mesh vaginal vault (B) and the final view (D) just before the end of the

layers of absorbable sutures (Vicryl 2.0). No further mesh repair or insertion was performed. The patient was discharged on postoperative day five. After two months, vaginal examination revealed an intact suture line at the vaginal vault and no evidence of apical defect recurrence or mesh-related problems.

To the best of our knowledge, this has been the first reported case of vaginal evisceration (VE) after LP. VE is defined as the disruption of the vaginal vault and extrusion of intraperitoneal contents [1]. Its incidence ranging from 0.14% to 4.1% [2]. In our patient, VE occurred spontaneously with gradually increasing intra-abdominal pressure and a thin, atrophic vaginal wall as the possible cause. The past TVH was an additional trigger factor. The literature offers modest data about severe LP complications [3]. Complications after LP described in the literature are presented in Supplementary Material S1 (see in Supp./Additional Files).

Apical vaginal support has since become the focus of clinical research. In the light of communications published by the United States Food and Drug Administration (U.S. FDA) regarding synthetic meshes, careful attention must be paid to complications such as mesh exposure, dyspareunia, organ perforation and urinary problems. Research on a modified, uterus-preserving pelvic organ prolapse (POP) procedures, fixing the mesh or autologous grafts to the anterior abdominal wall or sacrospinous ligaments and the uterus, are ongoing [4, 5]. So far, mesh exposure after LP occurred only in one study [6].

## Corresponding author:

Dariusz G. Wydra

Department of Gynecology, Gynecologic Oncology and Gynecologic Endocrinology, Medical University of Gdansk, 17 Smoluchowskiego St, 80–214 Gdansk, Poland phone: +48 58 584 40 50, e-mail: dwvdra@icloud.com

This article is available in open access under Creative Common Attribution-Non-Commercial-No Derivatives 4.0 International (CC BY-NC-ND 4.0) license, allowing to download articles and share them with others as long as they credit the authors and the publisher, but without permission to change them in any way or use them commercially.

In POP surgery, VE is mainly reported after sacrocolpopexy [7]. During sacrocolpopexy, the Y-shaped polypropylene mesh is attached to the vaginal walls and the anterior longitudinal ligament. In LP, a polyvinylidene fluoride monofilament mesh is sutured to iliopectineal ligaments and fixed to the vaginal vault. The mesh used in sacrocolpopexy has the larger contact area between the mesh and vaginal walls as compared to LP (approx. 52.75 cm² vs 12.25 cm², respectively) (Supplementary Material S2 see in Supp./Additional Files).

VE after LP constitutes a gynecological emergency. Careful attention to restore the normal vaginal axis, with a tension-free and meticulous mesh attachment to the vaginal vault or cervix is essential to prevent VE after LP. Vaginal estrogen therapy should be considered, if not contraindicated.

## Conflict of interest

The authors state that there are no conflicts of interest to disclose.

## **REFERENCES**

- 1. Gandhi P, Jha S. Review vaginal evisceration. The Obstetrician & Gynaecologist. 2011; 13: 231–237.
- 2. Nezhat C, Kennedy Burns M, Wood M, et al. Vaginal Cuff Dehiscence and Evisceration: A Review. Obstet Gynecol. 2018; 132(4): 972–985, doi: 10.1097/AOG.000000000002852, indexed in Pubmed: 30204700.
- 3. Szymczak P, Grzybowska ME, Wydra DG. Comparison of laparoscopic techniques for apical organ prolapse repair a systematic review of the literature. Neurourol Urodyn. 2019; 38(8): 2031–2050, doi: 10.1002/nau.24115, indexed in Pubmed: 31452267.
- 4. Śliwa J, Kryza-Ottou A, Zimmer-Stelmach A, et al. A new technique of laparoscopic fixation of the uterus to the anterior abdominal wall with the use of overfascial mesh in the treatment of pelvic organ prolapse. Int Urogynecol J. 2020; 31(10): 2165–2167, doi: 10.1007/s00192-020-04287-4, indexed in Pubmed: 32303776.
- 5. Chaus FM, Funk JT, Pangilinan J, et al. Total Autologous Fascia Lata Anterior and Apical Pelvic Organ Prolapse Repair: A New Technique and Initial Experience. Urology. 2020; 137: 190–195, doi: 10.1016/j.urology.2019.12.015, indexed in Pubmed: 31883878.
- 6. Astepe BS, Karsli A, Köleli I, et al. Intermediate-term outcomes of laparoscopic pectopexy and vaginal sacrospinous fi xation: a comparative study. Int Braz J Urol. 2019; 45(5): 999–1007, doi: 10.1590/S1677-5538.IBJU.2019.0103, indexed in Pubmed: 31408288.
- 7. Halwani Y, Nicolau-Toulouse V, Oakes J, et al. Transvaginal strangulated small intestinal hernia after abdominal sacrocolpopexy: case report and literature review. Hernia. 2013; 17(2): 279–283, doi: 10.1007/s10029-011-0848-3, indexed in Pubmed: 21761210.