

This is a provisional PDF only. Copyedited and fully formatted version will be made available soon.



ISSN: 0015-5659

e-ISSN: 1644-3284

A potential role of mesenchymal stem cells derived from human umbilical cord blood in ameliorating psoriasis-like skin lesion in the rats

Authors: S. S. Attia, M. Rafla, N. E. El-Nefiawy, H. F. Abdel Hamid, M. A. Amin, M. A. Fetouh

DOI: 10.5603/FM.a2021.0076

Article type: Original article

Submitted: 2021-05-22

Accepted: 2021-07-05

Published online: 2021-08-03

This article has been peer reviewed and published immediately upon acceptance. It is an open access article, which means that it can be downloaded, printed, and distributed freely, provided the work is properly cited.

Articles in "Folia Morphologica" are listed in PubMed.

A potential role of mesenchymal stem cells derived from human umbilical cord blood in ameliorating psoriasis-like skin lesion in the rats

S.S. Attia et al., Mesenchymal stem cell on psoriasis-like lesions

S.S. Attia, M. Rafla, N.E. El-Nefiawy, H.F. Abdel Hamid, M.A. Amin, M.A. Fetouh

Department of Anatomy and Embryology, Faculty of Medicine, Ain Shams University, Abbasia, Cairo, Egypt

Address for correspondence: Marwa A. Fetouh, MD, Department of Anatomy and Embryology, Faculty of Medicine, Ain Shams University, P.O. box 11381, Abbasia, Cairo, Egypt, tel. +202 01001092511, e-mail: marwa_ali@med.asu.edu.eg; marwaabdelmoneim42011@gmail.com

The work was conducted in Ain Shams - Faculty of Medicine.

Abstract

Background: Psoriasis is a common autoimmune inflammatory skin disease, with no clear cause, treated with topical agents and phototherapy to conventional immunosuppressant drugs and biologic agents. Stem cell therapy has showed significant interest in regenerative medicine. The aim of this study was to use mesenchymal stem cell (MSC) therapy compared to the topical application of the standard conventional corticosteroid cream.

Materials and methods: 40 male adult albino rats were used, divided into 4 groups, 10 rats each. Group I (control), Group II (Psoriasis-like lesions induced by usage of Aldara cream), Group III (treated with Betamethasone) and Group IV (treated with mesenchymal stem cells). Specimens were stained with Hematoxylin & Eosin, Masson's trichrome, immune-histochemical

technique for CD4, CD8 and CD31. Ultra-sections were prepared for transmission electron microscope examination.

Results: MSCs demonstrated efficacy in reduction of disease severity in the form of uniform epidermal thickness covered by a very thin keratin layer. Normally- arranged layers of epidermal layers, with a clear border demarcation was seen between the epidermis and the dermis with apparently intact basement membrane. TEM showed absence of gaps between the tightly connected cells of the basal layer and the resting basement membrane.

Conclusions: Application of MSCs raises hope for developing a new, safe and effective therapy for psoriatic patients, avoiding the side effects of betamethasone.

Key words: psoriasis, human umbilical cord-blood derived mesenchymal stem cells, rat, Imiquimod cream, CD4, CD8, CD31, electron microscopy

INTRODUCTION

Psoriasis is a common autoimmune chronic inflammatory skin disease, with no clear cause, that affects 2–3% of the world's population and greatly impairs the quality of life of affected individuals. Psoriasis vulgaris or plaque psoriasis, the most prevalent disease type, it is characterized by well-demarcated, red, scaly plaques. Psoriasis-affected skin has a thickened epidermis with scaly patches, due to excessive proliferation and aberrant differentiation of keratinocytes, and redness that is caused by increased dilatation of the dermal blood vessels, and infiltration of immune cells [1]

It is considered to be a systemic disease rather than one limited to the skin as in certain cases, the cutaneous immune response becomes no longer restricted to the skin and results in systemic inflammation leading to the development of comorbidities. The pathogenesis of psoriasis has an immunological basis. A central role is played by T helper (Th)1 and Th17 lymphocytes and by cytokines. Th17 cells are involved not only in psoriasis but also in other

autoimmune diseases, therefore the involvement of the immune system in psoriasis is widely accepted now [25].

The treatment varies, depending on disease severity, from topical agents and phototherapy to conventional immunosuppressant drugs and biologic agents. However, they are expensive and several adverse reactions have been also reported [14]. Therefore, there is an unmet need for the development of a safe and effective therapy.

Stem cell therapy has evoked great expectations and showed significant interest in regenerative medicine. Mesenchymal stem cells (MSCs) are multipotent non-hematopoietic stromal cells. They can be isolated from bone marrow, umbilical cord blood and adipose tissue [19]. Because of their ability to modulate immune responses, MSCs are considered to be a therapeutic approach for the treatment of patients with systemic lupus erythematosus, rheumatoid arthritis, graft-versus-host disease, Crohn's disease, and multiple sclerosis [41]; [8]; [10].

Reviewing the literature, few recent animal studies that investigated the potential use of stem cell therapy, of different origins, in the treatment of psoriasis were found. Human embryonic mesenchymal stem cells, adult human mesenchymal stem cells, and human umbilical cord derived mesenchymal stem cells were used by the authors respectively [21]; [36]; & [23].

Here, the present study was conducted to examine the therapeutic scope of the human umbilical cord derived mesenchymal stem cells (hUCB)- MSCs in the treatment of psoriasis using imiquimod (IMQ)-induced psoriasis rat model. Stem cell therapy was compared with the topical application of the standard conventional corticosteroid cream. (hUCB)- MSCs has been selected in the present study due to the lack of ethical considerations and the easy access to them following Lee et al. [23]. Light microscopic, immunohistochemical, transmission electron microscopic methods were utilized in this study in addition to morphometry and image analysis.

MATERIALS AND METHODS

Animals

40 male adult albino rats weighing 180 -200 g were obtained from Ain Shams University Faculty of Medicine research center (MASRI). Rats were housed in stainless steel cages, two rats per cage, and were left for a week before any intervention to acclimatize to experimental conditions. The rats were exposed to 12 hours light/dark cycle and allowed free access to food and water (*ad libitum*) with suitable environmental conditions and good ventilation.

Ethical consideration

All the experimental protocols were carried out in accordance with the guidelines approved by the Committee of Animal Research Ethics, Faculty of Medicine- Ain Shams University, which conforms to the legal requirements in Poland and EU Directive 2010/63/EU of the European Parliament and the Council of 22 September 2010 as well as the requirement of National Research Council 2011.

Materials

1- Imiquimod (IMQ, 5% cream, Aldara ®) in the form of sachets each containing 250 mg of cream purchased from MEDA pharmaceutical company, Sweden.

2- Betamethasone cream (0.05 % cream, Betamethasone ®) purchased from AMRIYA PHARM.IND, pharmaceutical company, Egypt.

3- Xanthan gum (vehicle of the aldara cream) purchased from Sigma chemical company (Cairo,Egypt) in the form of white dry powder. Two grams of xanthan gum were dissolved in 100 ml of normal saline.

Isolation and culture of hUCB-MSCs

Isolation and culture of hUCB–MSCs were performed in the Stem Cell unit, Faculty of Medicine, Cairo University. The umbilical cord blood (UCB) samples were obtained from the umbilical vein immediately after delivery, with the informed consent of the mother. The UCB samples were mixed with Hetasep solution (Stem Cell Technologies) at a ratio of 5:1, and then incubated at room temperature to deplete erythrocyte counts. The supernatant was collected carefully, and mononuclear cells were obtained using Ficoll density-gradient centrifugation at

2500 rpm for 20 minutes. The cells were washed twice in Phosphate buffered saline (PBS). Cells were seeded at a density of 2×10^5 to 2×10^6 cells/cm² on plates in growth media that consisted of D-media and 10% fetal bovine serum. After 3 days, non-adherent cells were removed. The adherent cells formed colonies and grew rapidly, showing spindle-shaped morphology [22].

Induction of psoriasis-like skin inflammation

Psoriasis-like skin inflammation was induced according to the method of Chen et al. [7]. Briefly, rats received a daily topical dose of 62.5 mg of Aldara ® cream (5%) containing 3.125 mg of imiquimod (IMQ) on the shaved back skin for 12 consecutive days to achieve the optimal inflammation. Every cream sachet is containing 250 mg of aldara cream (2ml) having 12.5mg of IMQ, therefore the required single dose will be quarter of a sachet (0.5ml) . IMQ application was in the middle portion of the median sagittal plane of the back of each animal.

Experimental groups

Rats were randomly divided into four groups, ten rats each:

Group I (Control): subdivided into: **Group IA (negative control):** included five rats that didn't receive any treatment. **Group IB (positive control):** included five rats that received a daily topical dose of 0.5 ml of the vehicle of the cream (Xanthan gum in normal saline 200mg/10ml) on the shaved back skin for 12 consecutive days used as a control group.

Group II (Psoriasis): Rats received a daily topical dose of 0.5 ml of Aldara ® cream (on the shaved back skin for 12 consecutive days.

Group III (Psoriasis + Betamethasone): Rats received a combination of treatments. A daily topical dose of 0.5 ml of Aldara ® cream on the shaved back skin for 12 consecutive days. Then, on the 6th day Betamethasone ® cream (0.05%) was applied twice daily till the 12th day [26].

Group IV (Psoriasis + hUCB-MSCs): Rats received a combination of treatments. A daily topical dose of 0.5 ml of Aldara ® cream on the shaved back skin for 12 consecutive days.

Then, on the 6th day rats received one subcutaneous MSCs injection (2×10^6) cells per injection within 2 ml of the media) at the 4 corners around the edge of the inflamed area of the skin [23].

Specimen collection:

On day 12 of the present experiment, animals were sacrificed using ether inhalation. Skin specimens were excised and some of them were fixed in 10% neutral formalin in water for 48 hours and processed for light microscopic examination, while other specimens were fixed immediately in 2.5% glutaraldehyde and processed for transmission electron microscopic examination.

Preparation of specimens for light microscopic examination

Serial paraffin sections of 5 μm thickness were cut and stained with Hematoxylin & Eosin and Masson's trichrome [11] for light microscopic examination.

Immunohistochemistry technique

The immunohistochemical staining was carried out using the avidine-biotin technique [2]. Samples from back skin (3 mm diameter) were immersed in TissueTek (Bayer), snap-frozen in liquid nitrogen, and stored at -80°C until use. Six-micrometer cryosections of snap-frozen skin were cut using a cryostat (Jung Frigocut 2800 E; Leica). Sections were fixed in acetone (Fluka Chemie) containing 0.5% H_2O_2 for 10 min at room temperature. Staining was performed essentially as described by Van der fits et al. [39]. Slides were incubated overnight at 4°C , or for 1 h at room temperature, with Primary antibodies (Abs) against the following antigens (Ags) or cell types: CD4, CD8, CD31. This was followed by incubation for 30 min with biotin-linked secondary donkey-anti-rabbit, goatanti-hamster, or rabbit-anti-rat Abs and peroxidase-linked avidin (Dako).

Preparation of skin specimens for TEM [2]

The tissues were cut in slices 1 mm^3 and fixed immediately in 2.5 % buffered glutaraldehyde (pH 7.4) for 24 hours. The specimens were rinsed twice in phosphate buffer 20 minutes each. The specimens were post fixed in 1% osmic acid for one hour. Then tissues were

washed twice in phosphate buffer, half an hour each. The specimen was put in a series of ascending grades of alcohol according to the following schedule: alcohol 50% for 10 min, alcohol 70% for 10 min, alcohol 80% for 10 min, alcohol 95% for 10 min, alcohol 100%, two changes 10 min each. Clearing was performed in propylene oxide for 20 min at room temperature. Infiltration was done using equal parts of propylene oxide and Epon 812 and left in infiltration medium overnight. The sections were embedded in epoxy resin embedding media.

Semi thin sectioning

The block is cut into semithin sections (1 μm) with a glass knife, using an ultramicrotome. The sections are then stained with Toluidine Blue for 25 seconds and examined by light microscope Olympus model BX51. Images were captured by camera Olympus model E-PM2 with 4608 x 3072-pixel format to determine the ultrathin area.

Ultrathin sectioning

Ultrathin sections were made at 50-70 nm using ultra-microtome SEO (Sumy Electron Optics) model UMTP-6M at thickness 90 nm, mounted on copper grids (200 mesh).

Sections were stained with double stain (Uranyl acetate 5% for 15 min followed by Lead citrate for 8 min).

Electronmicrographing

Finally, sections were examined by transmission electron microscope SEO (Sumy Electron Optics) model PEM-100, Faculty of Agriculture, Cairo University at different magnification. The photos were taken at 75 Kv. Photos were captured by CCD camera JENOPTIK model ProgRes MFcool.

Morphometric study and image analysis

H&E stained sections were used to assess the following parameters:

1. Thickness of the epidermis

2. Blood vessels count.
3. Inflammatory cells count.

“Image J” computer image analysis software version 1.40g was used to measure the previously mentioned parameters. For each of the previous entries, measurements were taken from six microscopic fields per slide, six slides per rat and six rats per group.

Counting the number of inflammatory cells per microscopic field was performed using the (X40) objective lens. Thickness of the epidermis and number of blood vessels per microscopic field were done using the (X10) objective lens.

Statistical analysis

Statistical analysis was done using the SPSS software (Statistical Package for Social Studies- version 13.0). One-way analysis of variance (ANOVA) was employed to compare means in different groups with each other. Bonferroni Post Hoc test was used to detect significance between every two individual groups.

The significance of the data was determined by the probability (*P*. value). $P > 0.05$ was considered non-significant. $P \leq 0.05$ was considered significant and $P \leq 0.001$ was considered highly significant [37]. Data was represented in tables and histograms, prepared by using MS Excel 2013.

RESULTS

Macroscopic results

At the end of the experiment macroscopic examination of the midback skin of the rats that was shaved at the beginning of the experiment revealed the following: in the control group heavy hair regrowth was observed after 12 days and the skin appeared normal. In group II where the skin was subjected to topical application of IMQ cream for 12 days, well demarcated

erythema with overlying scale like flakes (scaling) was found and hair regrowth was greatly hindered. In group III, the skin area that was subjected to betamethasone cream preceded by IMQ cream application revealed hair regrowth, no erythema but still there were some scales on the skin surface. In group IV, the skin area that was injected by subcutaneous MSCs preceded by IMQ cream application showed normal appearance of the skin with hair regrowth. No erythema or scales were observed (Fig.1).

Histological results

Group I (control)

Hematoxylin and eosin stained sections from the control rats revealed the epidermis and dermis layers. The epidermis was composed of stratified squamous epithelium with uniform thickness and lies on a wavy basement membrane. The border between the epidermis and dermis was clearly demarcated. The epidermis appeared to be arranged into four layers and covered by keratin scales. It was composed of stratum basale, the cells of stratum basale were columnar in shape with basophilic cytoplasm. Above this layer, the stratum spinosum layer consisted of polyhedral acidophilic cells with rounded nuclei. The third layer, stratum granulosum, showed numerous basophilic granules (keratohyalin granules) . Finally, the superficial stratum corneum appeared non-cellular and formed of acidophilic scales giving basket weave appearance. The underlying papillary layer of dermis showed fine collagen fibers, patent capillaries and many connective tissue cells. The inner reticular layer of dermis was composed of dense connective tissue rich in thick collagen fibers (Fig. 2).

Masson trichrome stained sections showed the papillary dermis with fine interlacing collagen fibers just below the epidermis. Deeper dense and thick wavy collagen fibers appeared in the reticular dermis (Fig.3).

Immunohistochemical staining with CD 31 revealed few, sporadic positively stained new vascular endothelial cells in the wall of the dermal blood vessels mainly in the papillary layer. The blood vessels appeared with thin wall and patent lumen (Fig. 4). Immunohistochemical staining with CD 8 antibody revealed negative immune reaction with very few, sporadic

positively stained cells in the dermis (Fig. 5). Immunohistochemical staining with CD 4 antibody showed negative reaction (Fig. 6).

Group II (IMQ cream group)

Hematoxylin and eosin stained sections from group II that was treated with IMQ cream for 12 days revealed apparent thickening of the epidermis (epidermal hyperplasia), elongation of the rete ridges and thinning of supra-papillary plates (Fig. 7). The granular layer of the epidermis in which terminal differentiation begins was greatly reduced or absent, consequently a stratum corneum formed incompletely differentiated keratinocytes that known as parakeratosis. Also, widening of the intercellular spaces between keratinocytes due to intercellular edema known as spongiosis was seen. The basement membrane between epidermis & dermis appeared irregular & discontinuous at some area with traversing inflammatory cells into the epidermis (Exocytosis). The underlying dermis showed increased angiogenesis and immune cell infiltration (Fig. 8).

Masson trichrome stained sections showed epidermal hyperplasia, elongation of the rete ridges. Also, numerous inflammatory cell infiltrate was seen particularly in the superficial dermis (Fig. 9)

Immunohistochemical staining with CD 31 revealed plenty of positively stained new vascular endothelial cells in the wall of the dermal blood vessels mainly in the papillary layer of dermis. The positive immune staining also was seen in some areas of the epidermis. (Fig. 10). Immunohistochemical staining with CD 8 antibody revealed positively immune stained CD8 cells in the papillary dermis. CD8 positive immune stained cells were visualized in the epidermis as well (Fig. 11). Immunohistochemical staining for CD 4 showed positively immune stained CD4 cells in the papillary dermis. Positive CD8 and CD4 cells were located mainly around and nearby blood vessels and both were visualized in the epidermis as well. (Fig. 12).

Group III (IMQ +Beta-methasone group)

Hematoxylin and eosin stained sections from the group that received betamethasone cream preceded by IMQ cream application revealed epidermis with uniform thickness covered with a thin layer of keratin. Elongation of the rete ridges into the underlying connective tissue of

dermis also was seen. The epidermis was composed of 4 layers. Stratum basale was formed of crowded low columnar basophilic cells with basal oval nuclei that showed some mitotic figures. Above this layer, stratum spinosum was present and consisted of few acidophilic polygonal cells with frequent pyknotic nuclei and vacuolations. Stratum granulosum consisted of 2 rows of spindle-shaped cells with basophilic granular cytoplasm. Finally, the stratum corneum appeared to be formed of acidophilic thick layer. No sharp demarcation line between epidermis & dermis was seen with travelling inflammatory cells into the epidermis. The underlying dermis showed frequent blood vessels and some collections of inflammatory cells (Fig. 13).

Masson trichrome stained sections showed crowded basal layer in the epidermis with many pyknotic nuclei in spongy layer. The underlying papillary dermis showed inflammatory cells particularly localized around the dermal blood vessels (Fig. 14, 15).

Immunohistochemical staining with antibody for endothelial cells of the blood vessels CD 31 antibody immune stained with Avidin- Biotin peroxidase method revealed moderate number of positively stained new vascular endothelial cells in the wall of the dermal blood vessels mainly in the papillary layer (Fig.16). Immunohistochemical staining for CD 8 antibody revealed few sporadic positively immune stained CD8 cells in the papillary dermis (Fig.17). Immunohistochemical staining for CD 4 antibody revealed positively immune stained CD4 cells in the papillary dermis. Positive cells were located mainly around and nearby blood vessels. (Fig.18).

Group IV (IMQ + hUCB-MSCs)

Hematoxylin and eosin stained sections from the group that received one subcutaneous umbilical cord derived mesenchymal stem cell (MSCs) injection preceded by IMQ cream revealed epidermis with uniform thickness that lied on a straight basement membrane and covered with a very thin keratin layer. The layers of the epidermis consisted of stratum basale which appeared as basophilic columnar cells resting on a straight continuous basement membrane, Stratum spinosum appeared as polyhedral acidophilic cells. Stratum granulosum appeared containing numerous basophilic granules. Stratum corneum was the most superficial acellular layers. A clear border demarcation was seen between the epidermis and the dermis with

apparently intact basement membrane. The underlying dermis showed few blood vessels and connective tissue cells (Fig.19).

Masson trichrome stained sections showed papillary layer of dermis containing fine interlacing collagen fibers. The reticular layer of dermis showed thick wavy collagen fibers. The sharp demarcation between the epidermis & dermis was evident (Fig.20).

Immunohistochemical staining with CD 31 revealed few, sporadic positively stained new vascular endothelial cells in the wall of the dermal blood vessels mainly in the papillary layer (Fig.21). Immunohistochemical staining for CD 8 and CD4 antibodies revealed negative immune reaction (Figs.22, 23).

Using transmission electron microscope, the epidermis of rat's skin of IMQ treated group II showed apparent proliferation of the epidermis with overcrowded basal layer which was loosely attached to the resting basement membrane. Wide intercellular spaces between the basal layer and large gaps between them and the underlying basement membrane were obviously seen. While in the MSCs treated group IV, there were no gaps seen between the tightly connected cells of the basal layer and the resting basement membrane (Figure 24). In IMQ treated group, the stratum basale cells resting on a basement membrane appeared irregular in shape with tendency of Mitosis and division of its dense nucleolus with wide intercellular spaces. The resting basement membrane showed large gaps and absence of hemidesmosomes connecting it to the basal layer. While in MSCs treated group the stratum basale cells appeared columnar in shape with elongated euchromatic nucleus and dense nucleolus. These cells have processes that were connected tightly together by desmosomes and were connected with the basement membrane by hemidesmosomes (Figure 25, 26, 27).

Morphometric results and statistics

Thickness of the epidermis

Measuring of the epidermal thickness in H&E stained sections under high power field of light microscope revealed highly statistically significant increase in the epidermal thickness in group II (IMQ-treated) and the betamethasone treated group III compared to the control (group I) ($p < 0.001$). In MSCs treated group IV, there was a highly significant decrease in the epidermal thickness as compared to group II (IMQ-treated) ($p < 0.001$). Histogram (1) and Table (1)

Blood vessels count

Counting the number of new blood vessels in H&E stained sections under low power field of light microscope, revealed highly statistically significant increase in the number of new blood vessel formation in group II (IMQ-treated), significant increase in betamethasone treated group III and non-significant increase in MSCs treated group IV, compared to the control (group I). While in betamethasone treated group III and MSCs treated group IV, there was a highly significant decrease in the number of new blood vessel formation as compared to group II (IMQ-treated) ($p < 0.001$). Histogram (2) and Table (1)

Inflammatory cells count

The numbers of inflammatory cells in H&E stained sections under high power field of light microscope, revealed highly statistically significant increase in the number of inflammatory cells in group II (IMQ-treated) and in betamethasone treated group III and non-significant increase in MSCs treated group IV compared to the control (group I). While in betamethasone treated group III and MSCs treated group IV, there was a highly significant decrease in the number of inflammatory cells as compared to group II (IMQ-treated) ($p < 0.001$). Histogram (3) and Table (1).

DISCUSSION

The current work was designed to investigate the possible effect of human umbilical cord derived mesenchymal stem cells (MSCs) versus conventional betamethasone cream treatment on imiquimod-induced psoriasis-like skin lesion in adult male albino rat model. Psoriasis appears to

be a uniquely human disease, it exclusively affects human among all animals with two reported exceptions; a rhesus monkey [24] and a cynomolgus monkey [40].

This lack of a suitable animal model has greatly hindered research into the pathogenesis and treatment of psoriasis. Over the past decades, numerous mouse models have been identified by genetic engineering and xenografting (human psoriatic skin grafted to immunodeficient mice) as an attempt to reproduce psoriasis. Extensive comparisons between these models have been made in different reviews [9]; [13]; [3]. However, not all these models reflect all clinical, histological and immunophenotypic characteristics of human psoriasis as described by Irfan *et al* [16] who reported that imiquimod-induced psoriasis-like skin inflammation in mice model is considered to have the same and most closely resemblance with human psoriasis.

Jason *et al.* [18] added that the IMQ mouse model offers scientists several excellent advantages; easy to use, inexpensive, and needs short treatment duration to elicit acute skin inflammation.

Nestle and Nickoloff [29] defined several criteria for an ideal psoriasis model which are: 1) epidermal changes based on keratinocyte hyperproliferation and altered differentiation; 2) papillomatosis (regular and symmetrical extension of rete ridges, separated by elongated dermal papillae); 3) presence of inflammatory cells including T cells, dendritic cells, and neutrophils; 4) altered vascularity. In the present study, gross examination of the skin treated by IMQ cream (group II) showed signs of acute skin inflammation as erythema, scaling and thickening (induration) after 2-3 days from the start of experiment. These signs gradually worsened with continued treatment till the end of the experiment. Similar findings were described by Van der Fits *et al* [39]. The results presented in the current work showed that IMQ-induced skin inflammation clearly and consistently fulfills the previous criteria (1, 2, 3, 4).

These clinical features were explained by Bochenska *et al* [3] who reported that the erythema represents the degree of vasodilatation in the dermis to which multiple cytokines (interlukine1(IL-1) and tumor necrosis factor alpha (TNF- α)) and compounds like (NO, phospholipase A2, metabolites and histamine) from various cellular sources (keratinocytes, dendritic cells, mast cells) contribute. Skin thickness or induration is the result of increased

keratinocytes proliferation due to stimulation by proinflammatory cytokines as well as dermal infiltration by inflammatory cells. Scaling reflects abnormal keratinocyte differentiation and maturation due to increased proliferation and the abnormal cytokine medium. Hence, squamous keratinocytes aberrantly retain intact nuclei (parakeratosis) and release few extracellular lipids that normally cement adhesions of corneocytes. Therefore, poorly adherent stratum corneum is formed and this results in the characteristic scales of psoriasis, a phenomenon typical for psoriasis skin lesions.

While The naked eye observation of the betamethasone treated group (group II) and MSCs treated group (group IV) in the present study showed that the psoriatic erythema, scaling and thickening were highly reduced compared with the IMQ group. However, in group III there were still some scales on the skin surface. While in group IV no erythema or scales were observed with normal hair regrowth.

Examination of hematoxylin and eosin (H&E) -stained sections of IMQ treated group of rats in the present study showed increased epidermal thickening (acanthosis) which was statistically highly significant compared to the control group. Also, retention of nuclei in the stratum corneum(parakeratosis) and absence of the granular layer was observed in contrast to the control group. These findings coincided with those of Sah *et al* [36] and Chamcheu *et al* [4] who added that these histological findings are interestingly mimicking those of human samples of patients with active psoriasis taken in the same study.

Also, in the present study examining H&E stained sections of IMQ treated group showed widening of the intracellular spaces between keratinocytes was obviously observed and this was due to the intercellular edema known as spongiosis that was reported by Murphy *et al* [27] who added that spongiosis was observed in the early stage while it became minimal or absent in the fully developed clinical plaque due to extension of inflammatory cells migration from the papillary capillaries via the thinned supra-papillary plates into the epidermis (exocytosis).

Exocytosis was observed in the H&E-stained sections of IMQ treated group in the present study and confirmed by immunohistochemical staining of CD4 & CD8 cells as some

inflammatory cells traversed into the epidermis through the irregular and discontinuous basement membrane.

Ghoreschi et al. [12] stated that the dermis of psoriatic skin is infiltrated predominantly by CD4-positive T-helper (Th) cells, which produce proinflammatory cytokines such as interferon (IFN)- γ , TNF and IL-17. Also, elevated levels of IL-6, IL-8 and keratinocyte growth factor [transforming growth factor- α (TGF- α)] are found in psoriatic lesions. Thus, an intense cross-talk between immune cells and keratinocytes seems to establish an interactive cytokine network, responsible for the development of psoriasis.

In the present study, there was a statistical increase of the numbers of the inflammatory cells in the papillary dermis of the IMQ treated group which was highly significant compared to the control group. It was found that the inflammatory infiltrate was largely composed of CD4 and CD8 T cells as confirmed by immunohistochemical staining using (CD4 & CD8) antibodies as markers for these cells which revealed positively immune stained CD4 and CD8 cells in the papillary dermis and they were visualized also in the epidermis.

Similar findings were described by Hawkes et al [14]; Ogawa et al [30] who stated that activated CD4 and CD8 lymphocytes were initially considered to be equally important in the inflammation associated with psoriasis because large numbers of activated CD4 and CD8 lymphocytes were identified in the skin and peripheral blood of psoriatic patients.

Disruption of the basement membrane and the impairment of the skin barrier function was described as a feature for psoriasis in the mouse model by Raychaudhuri et al [34] and was confirmed recently by the study of Jabeen et al [17] who evaluated the disruption of skin barrier in the IMQ-treated mouse model by measuring the trans-epidermal water loss (TEWL) which reached a significant high value after 4 days of IMQ application.

The electron microscopic examination of the IMQ treated group in the current work confirmed the light microscopic observations and showed that the intercellular spaces especially between the basal layer were considerably widened losing the desmosomal contacts in between the basal keratinocytes. Also, the resting basement membrane showed large gaps and absence of hemidesmosomes connecting it to the basal layer.

The present ultrastructure findings coincided with Natsumi et al [28] who reported that several gaps of lamina densa of the basement membrane were detected in IMQ psoriasis model mouse.

In the current study, H&E-stained sections of IMQ treated group showed increased angiogenesis and immune cell infiltrations in the underlying dermis. These findings were obviously noticed and confirmed by Masson trichrome stain.

In the present work, there was a statistical increase of the numbers of dermal blood vessels of the IMQ treated group which was highly significant compared to the control group. This increased vascularization was visualized also by immunohistochemical staining using (CD 31) antibody as a marker for endothelial blood vessels which revealed plenty of positively stained new vascular endothelial cells in the wall of the dermal blood vessels mainly in the papillary layer of dermis. The positive immune staining also was seen in some areas of the epidermis.

On the other hand, close examination of (H&E) -stained sections of rats of betamethasone treated group and MSCs treated group in the present study showed some differences between them although both of them showed decrease in the epidermal thickening which was statistically highly significant compared to the IMQ group, but the thickness of the epidermis in betamethasone group was not uniform with some areas of apparent increased thickness with crowded basal layer and no sharp demarcation line between epidermis and dermis. However, the underlying dermis of the 2 groups showed decrease in the newly formed blood vessels and the inflammatory cells which was statistically highly significant compared to the IMQ group. This decreased vascularization was visualized also by immunohistochemical staining using (CD 31) antibody as a marker for endothelial blood vessels which revealed few, sporadic positively stained new vascular endothelial cells in the wall of the dermal blood vessels mainly in the papillary layer.

These findings were explained by Chen et al [7] who reported that corticosteroids are potent anti-inflammatory agents that block several inflammatory pathways and induce apoptosis of inflammatory cells but could not promote the differentiation of keratinocytes and inhibit the

proliferation of keratinocytes as well as suppressing cytokine production by T cells, dendritic cells and keratinocytes. Thus, the mechanism of action of corticosteroids allows it to be only used in combination therapy with other topical agents that may improve their efficacy and safety profile over longer periods.

In group IV (MSCs treated group), sections stained by H&E showed uniform thickness of the epidermis lying on intact basement membrane where a clear border of demarcation was seen between the epidermis and dermis. These findings were confirmed by Masson trichrome stained sections and by the electron microscopic examination that showed no wide intercellular spaces between the epidermal basal layer where the cells connected tightly together by desmosomes and were connected with the basement membrane by hemidesmosomes.

These ultrastructure findings could be explained in view of the study of Shin et al [38] who reported that the electron microscopic analysis revealed that subcutaneous injection of human adipose tissue-derived mesenchymal stem cells (ASC) in an oxazolone-induced atopic dermatitis model remarkably reduced trans-epidermal water loss by restoring normal epidermal barrier functions which are keratinocyte differentiation, epidermis development, and establishment of intact basement membrane.

In the present work, MSCs demonstrated efficacy in reduction of disease severity through regulating multiple pathways. Psoriatic symptoms, higher expression of inflammatory mediators, and the infiltration of immune cells to the skin were all alleviated after MSC administration. This shows that the MSC infusion had immunomodulatory and anti-inflammatory effects, thereby strongly inhibiting the severity and development of psoriasis as reported by other studies like Rokunohe et al. [35] who used adipose tissue derived MSCs, Owczarczyk-Saczonek et al. [31] who used bone marrow derived MSCs, Imai et al. [15] who used human amnion derived MSCs and Chen et al. [6] who used human umbilical cord-derived MSCs.

Immunohistochemical staining examination using (CD4 & CD8) antibodies in the MSCs treated group in the current study revealed negative immune reaction. Similar findings were reported by Sah et al [36]; Lee et al [23] who added that MSCs can exert immunosuppressive effect by

inducing apoptosis in CD8 T cells, inhibiting CD4 T cells proliferation and T helper 17 cell (Th 17) differentiation and induce regulatory T cells (Treg) differentiation.

Th17 cell homeostasis is the relationship with Tregs, whose imbalance may lead to the development of psoriasis as described by Rafei et al [33] who confirmed that MSCs inhibit the activity of the Th 17 cell, reducing the expression of interleukin IL-17 and decreasing inflammatory cell infiltration in the central nervous system.

Park et al [32] found that human embryonic MSCs in experimental autoimmune arthritis suppressed T-cell proliferation, and down-regulated pro-inflammatory cytokine production. Moreover, these therapeutic effects were associated with an increase in CD4 Treg cells, inhibition of Th17 cell formation, and inhibited osteoclast differentiation.

In the current study, it was strongly believed that the beneficial effect of the MSCs on prevention the severity and progression of psoriasis may be due to the regulation of immune cell infiltration especially Th17 cells and by regulating epidermal functions and differentiations as reported by Kim et al [20] who stated that the serum level of the Th1 cytokines (TNF- α , IFN- α , IFN- γ , and IL-27) and Th17 cytokines (IL-17A and IL-23) were dramatically reduced by MSCs, which means that subcutaneous-injection of MSCs inhibit systemic IMQ-induced inflammation. Kim et al [20] added that there was correlation of the data from the skin lesions with the serum data. These results suggested that MSCs suppress the Th1- and Th17-associated cytokines and the psoriatic skin changes induced by IMQ.

The treatment and management of psoriasis is complex and depends on the patient's symptoms. The current clinical management of psoriasis generally involves topical corticosteroids and vitamin D3 analogues. However, the efficacy of topical agents has been reported to be limited for patients with moderate-to-severe psoriasis and is accompanied by side effects with long-term application. Moreover, systemic immunosuppressants including methotrexate and ciclosporin have been reported to carry the risk of teratogenicity and other side effects. More recently, new biological agents including anti-17 (secukinumab, ixekizumab, and brodalumab) and anti-23 (tildrakizumab, guselkumab, and risankizumab) antibodies have been approved for the treatment of psoriatic disease. However, they are expensive and several adverse

reactions have been also reported [14]. Therefore, alternative treatment with more efficacy and safety is important in psoriasis.

A recent comprehensive review discussed by Pengali et al (2020) who reported that six patients affected by psoriasis were described in four clinical studies. Despite significant differences in their therapeutic protocols and clinical outcomes, the MSC-based regimens were efficacious in 100% of the cases. Chen et al [5], reported two cases of patients affected by psoriasis vulgaris treated with umbilical cord derived MSCs (UC-MSCs). Both of them had no recurrence for 4 years. They assumed that MSCs might be involved in the following four aspects: migration to skin lesions, immunomodulation, limitation of autoimmunity. However, they caution that more cases are needed to determine the efficacy of hUC-MSCs and their infusion dose, method, and delivery time.

CONCLUSIONS

The data presented here suggest that the application of hUC-MSCs raises hope for developing a new, safe and effective therapy for psoriatic patients, although it still requires a lot of new research.

Conflict of interest: The authors declare that they have no conflict of interest, commercial associations, or intent of financial gain regarding this research.

REFERENCES

- 1- Akeshita J, Grewal S, Langan SM et al. (2017): Psoriasis and comorbid diseases: epidemiology. *J Am Acad Dermatol*; 76: 377–90.
- 2- Bancroft JD and Gamble M (2008): “Theory and Practice of Histological Techniques”, 6th ed., Churchill Livingstone, London
- 3- Bochenska K., Smolinska E., Moskot M., et al. (2017): Models in the Research Process of Psoriasis. *International Journal Molecular Science*. 18, 2514.

- 4- Chamcheu JC, Chaves-Rodriguez MI, Adhami VM, et al. (2016): Upregulation of PI3K/AKT/mTOR, FABP5 and PPARbeta/delta in human psoriasis and imiquimod-induced murine psoriasiform dermatitis model. *Acta Derm Venereo*; 96:854e6.
- 5- Chen H, Niu JW, Ning HM et al (2016): Treatment of psoriasis with mesenchymal stem cells. *Am J Med*; 129:e13–14.
- 6- Chen M, Peng J, Xie Q et al., (2019): Mesenchymal stem cells alleviate moderate-to-severe psoriasis by reducing the production of type I interferon (IFN-I) by plasmacytoid dendritic cells (pDCs). *Stem Cells Int*: 1–13.
- 7- Chen W., Gong Y., Zhang X., et al. (2017): Decreased Expression of IL-27 in moderate to severe psoriasis and its anti-inflammation role in imiquimod-induced Psoriasis- like mouse model. *Journal of Dermatological Science*, 85:115-123.
- 8- Connick P., Kolappan M., Crawley C., et al., (2012): “Autologous mesenchymal stem cells for the treatment of secondary progressive multiple sclerosis: an open-label phase 2a proof-of-concept study,” *The Lancet Neurology*, vol. 11, no. 2, pp. 150–156
- 9- Conrad C., and Nestle F O., (2006): Animal Models of Psoriasis and Psoriatic Arthritis: An Update. *Current Rheumatology Reports* 8:342–347.
- 10- De la Portilla F., Alba F., García-Olmo D., et al 2013 “Expanded allogeneic adipose-derived stem cells (eASCs) for the treatment of complex perianal fistula in Crohn’s disease: results from a multicenter phase I/IIa clinical trial,” *International Journal of Colorectal Disease*, vol. 28, no. 3, pp. 313–323,
- 11- Drury R., and Wallington E., (1980): *Carleton's Histological Technique*. 5th edition Oxford University Press London, New York and Tronto; 520.
- 12- Ghoreschi K., Weigert C., and Rocken M. (2007) Immunopathogenesis and role of T cells in psoriasis. *Clin. Dermatol.* 25, 574–580.
- 13- Gudjonsson JE, Johnston A, Dyson M, et al., (2007): Mouse models of psoriasis. *J Invest Dermatol* 2007; 127: 1292–1308.
- 14- Hawkes JE., Chan TC., and Krueger JG (2017): “Psoriasis pathogenesis and the development of novel targeted immune therapies,” *Journal of Allergy and Clinical Immunology*, vol. 140, no. 3, pp. 645–653
- 15- Imai Y, Yamahara K, Hamada A et al (2019): Human amnion derived mesenchymal stem cells ameliorate imiquimod induced psoriasiform dermatitis in mice. *J Dermatol*; 46: 276–8.
- 16- Irfan AR., Vivek KB., Jong-Hun Han et al., (2016): Imiquimod-induced psoriasis-like skin inflammation in mouse model. *Bangladesh J Pharmacol.* 11: 849-851
- 17- Jabeen M., Boisgard AS., Danoy A., et al., (2020): Advanced Characterization of Imiquimod-Induced Psoriasis-Like Mouse Model .*Pharmaceutics*, 12, 789
- 18- Jason EH, Johann G. and Nicole LW., (2017): The Snowballing Literature on Imiquimod-Induced Skin Inflammation in Mice: A Critical Appraisal. *Journal of Investigative Dermatology* 137, 546e549
- 19- Kern S, Eichler H, Stoeve J, Kluter H, Bieback K (2006): Comparative analysis of mesenchymal stem cells from bone marrow, umbilical cord blood, or adipose tissue. *Stem Cells*.;24(5):1294–1301.
- 20- Kim CH, Lim CY, Lee JH et al. (2019): Human embryonic stem cells-derived mesenchymal stem cells reduce the symptom of psoriasis in imiquimod-induced skin model. *Tissue Eng Regen Med*; 16: 93–102.
- 21- Kim HS, Yun JW, Shin TH, et al. (2015): Human umbilical cord blood mesenchymal stem cell-derived PGE2 and TGF-beta1 alleviate atopic dermatitis by reducing mast cell degranulation. *Stem Cells*.;33(4):1254–1266.
- 22- Kim KH, Blasco-Morente G, Cuende N, Arias-Santiago S. (2017): Mesenchymal stromal cells: properties and role in management of cutaneous diseases. *J Eur Acad Dermatol Venereol.*;31(3):414–423.

- 23- Lee Y., Saha S., Lee J., et al. (2017): Human umbilical cord blood-derived mesenchymal stem cells ameliorate psoriasis-like skin inflammation in mice. *Biochemistry and Biophysics Reports*, 9:281-288.
- 24- Lowe NJ, Breeding J, Kean C, et al., (1981): Psoriasiform dermatitis in a rhesus monkey. *J Invest Dermatol*; 76:141-2.
- 25- Lowes MA, Suarez-Farinas M, Krueger JG (2014): Immunology of psoriasis. *Annogy of psoriasis. Annu Rev Immunol* 32:227–255
- 26- Mori H., Arita K., Yamaguchi T., et al. (2016): Effects of Topical Application of Betamethasone on Imiquimod-induced Psoriasis-like Skin Inflammation in Mice. *Kobe J. Med. Sci.*, 62(4): 79-88.
- 27- Murphy M., Kerr P., and Grant-Kels J M. (2007): The histopathologic spectrum of psoriasis. *Clinics in Dermatology* 25, 524–528
- 28- Natsumi A., Sugawara K., Yasumizu M., et al., (2018): Re-investigating the Basement Membrane Zone of Psoriatic Epidermal Lesions: Is Laminin-511 a New Player in Psoriasis Pathogenesis?. *Journal of Histochemistry & Cytochemistry* Vol. 66(12) 847-862
- 29- Nestle F O., and Nickoloff B J (2006) : Animal models of psoriasis: a brief update. *J. Eur. Acad. Dermatol. Venereol.* 20(Suppl. 2): 24–27
- 30- Ogawa E., Sato Y., Minagawa A., et al., (2018): Pathogenesis of psoriasis and development of treatment. *Journal of Dermatology* 2018; 45: 264-272
- 31- Owczarczyk-Saczonek A, Krajewska-Włodarczyk M, Kruszewska A et al. (2017): Stem cells as potential candidates for psoriasis cell-replacement therapy. *Int J Mol Sci*;18: E2182.
- 32- Park, M.J.; Park, H.; Cho, M.L., et al (2011): Transforming growth factor beta-transduced mesenchymal stem cells ameliorate experimental autoimmune arthritis through reciprocal regulation of Treg/Th17 cells and osteoclastogenesis. *Arthritis Rheum.* 2011, 63,1668–1680.
- 33- Rafei, M.; Campeau, P.M.; Aguilar-Mahecha, A., et al. (2009): Mesenchymal stromal cells ameliorate experimental autoimmune encephalomyelitis by inhibiting CD4 Th17 T cells in a CC chemokine ligand 2-dependent manner. *Immunology*, 182, 5994–6002.
- 34- Raychaudhuri SK., Maverakis E, Raychaudhuri SP., (2014): Diagnosis and classification of psoriasis. *Autoimmun. Rev.*, 13, 490–495
- 35- Rokunohe A, Matsuzaki Y, Rokunohe D et al. (2016): Immunosuppressive effect of adipose-derived stromal cells on imiquimod-induced psoriasis in mice. *J Dermatol Sci* 82: 50–3.
- 36- Sah SK, Park KH, Yun C-O, et al., (2016): Effects of Human Mesenchymal Stem Cells Transduced with Superoxide Dismutase on Imiquimod-Induced Psoriasis-Like Skin Inflammation in Mice .*Antioxidants & Redox Signaling*Vol. 24, No. 5 233-248.
- 37- Sawilowsky, S. (2005). Misconceptions leading to choosing the t test over the Wilcoxon Mann-Whitney U test for shift in location parameter. *Journal of Modern Applied Statistical Methods*, 4 (2): 598-600.
- 38- Shin KO., Ha DH., Kim JO., et al (2020): Exosomes from Human Adipose Tissue-Derived Mesenchymal Stem Cells Promote Epidermal Barrier Repair by Inducing de Novo Synthesis of Ceramides in Atopic Dermatitis. *Cells* 9, 680 (1-23).
- 39- van der Fits L, Mourits S, Voerman JS, Kant M Boon L, Laman JD, et al. (2009): Imiquimod-induced psoriasis-like skin inflammation in mice is mediated via the IL-23/IL-17 axis. *J Immunol* ;182:5836-45.
- 40- Zanolli MD, Jayo MJ, Jayo JM, et al., (1989): Evaluation of psoriatic plaques that spontaneously developed in a cynomolgus monkey (*Macaca fascicularis*). *Acta Derm Venereol Suppl (Stockholm)* 146:58.

41- Zhou H., Guo M., Bian C. et al., "Efficacy of bone marrowderived mesenchymal stem cells in the treatment of sclerodermatous chronic graft-versus-host disease: clinical report," *Biology of Blood and Marrow Transplantation*, vol. 16, no. 3, pp. 403–412, 2010.

Table 1. Histo-morphometric parameters in the four study groups.

Mean \pm SD of:	Control group	IMQ-treated group	Beta-methasone treated group	MSCs treated group
<u>Epidermal thickness/high power field</u>	<u>0.5636 \pm 0.23</u>	<u>6.28 \pm 1.06</u> ($P < 0.001$) ^a	<u>1.47 \pm 0.28</u> ($P < 0.001$) ^a ($P < 0.001$) ^d	<u>0.8 \pm 0.3</u> ($P = 0.05$) ^b ($P < 0.001$) ^d ($P < 0.001$) ^e
<u>Blood vessels count</u>	<u>14.5 \pm 2.5</u>	<u>29.8 \pm 5.11</u> ($P < 0.001$) ^a	<u>17.2 \pm 2.1</u> ($P < 0.001$) ^a ($P < 0.001$) ^d	<u>15.4 \pm 1.7</u> ($P = 0.36$) ^c ($P < 0.001$) ^d ($P = 0.053$) ^f
<u>Inflammatory cells count</u>	<u>0.67 \pm 0.81</u>	<u>0.83 \pm 0.98</u> ($P < 0.001$) ^a	<u>8 \pm 3.1</u> ($P < 0.001$) ^a ($P < 0.001$) ^d	<u>14.7 \pm 3.27</u> ($P = 0.07$) ^c ($P < 0.001$) ^d ($P < 0.001$) ^e

- a) Highly significant increase in comparison with control group.
- b) Significant increase in comparison with control group.
- c) Non-significant increase in comparison with control group.
- d) Highly significant decrease in comparison with IMQ-treated group.
- e) Highly significant decrease in comparison with betamethasone treated group.
- f) Significant decrease in comparison with betamethasone treated group.

Figure 1. Gross appearance of: (A): the normal control rat's skin showing heavy hair regrowth. (B): the rat's skin that was treated with IMQ cream for 12 days (group II). A well-demarcated erythema with overlying scale- like flakes (scaling) is observed. Note that hair regrowth is very weak. (C): the rat's skin was topically treated by betamethasone cream preceded by IMQ cream application (group III) showing hair regrowth. No erythema is observed but still there are some scales on the skin surface. (D):the rat's skin that received subcutaneous MSCs injection preceded by IMQ cream treatment (group IV) showing normal appearance of the skin with hair regrowth. No erythema or scales are observed.

Figure 2. A light microscopic picture of a section in control rat's skin showing layers of the epidermis consisting of stratum basale (SB) which appears as basophilic columnar cells, Stratum spinosum (SS) appears as polyhedral acidophilic cells. Stratum granulosum (SG) appears containing numerous basophilic keratohyalin granules. Stratum corneum is the most superficial acellular layer and the covering acidophilic keratin scales (K) appears as a basket weave. Uniform thickness of the epidermis is obvious through the whole section. Note the papillary layer (PD) and reticular layer (RD) of the underling dermis showing collagen bundles and few blood vessels (V).(H&E, x400)

Figure 3. A light microscopic picture of a section in control rat's skin showing the papillary layer of dermis (PD) containing fine interlacing collagen fibers (†). The reticular layer of dermis (RD) contains thick wavy collagen fibers (C). The dermis apparently reveals few cellular elements (circle) and blood vessels (V). The epidermis is uniform in thickness with red keratin layer (K) is seen on top. (Masson trichrome, x100)

Figure 4. A light microscopic picture of an immunohistochemically stained sections with antibody for endothelial cells of the blood vessels in control rat's skin showing few, sporadic positively stained new vascular endothelial cells (†) in the wall of the dermal blood vessels mainly in the papillary layer. (anti-CD 31 antibody immune staining with Avidine-Biotin peroxidase method, x400)

Figure 5. A light microscopic picture of an immunohistochemically stained sections with CD 8 antibody in control rat's skin showing almost negative immune reaction with very few, sporadic

positively stained cells (arrow) in the dermis (↑). (anti- CD 8 immune staining with Avidine-Biotin peroxidase method, x400)

Figure 6. A light microscopic picture of an immunohistochemical stained sections of control rat's skin showing negative reaction for CD4 immune staining. (anti- CD 4 antibody immune staining with Avidine-Biotin peroxidase method, x400)

Figure 7. A light microscopic picture of a rat's skin section of the group that was treated with IMQ cream for 12 days (group II). The photo demonstrates epidermal hyperplasia (E). Elongation of the rete ridges (R), collections of immune cell infiltration (↑) in the papillary dermis. Note thinning of the supra-papillary plates (p).(H&E, x100)

Figure 8. A light microscopic picture of a rat's skin section of the group that was treated with IMQ cream for 12 days (group II) showing apparent proliferation of different layers of the epidermis with overcrowding of the cells at the basal layer (B). Mitotic figures are evident (curved arrow). Wide intercellular spaces between basal keratinocytes and gaps in the basement membrane underlying the epidermis and traversing inflammatory cells can be seen (arrowhead). There is no sharp demarcation between the epidermis and dermis (basement membrane is almost not visualized). Notice numerous blood vessels (V) & immune cell infiltration (arrow) in the underlying dermis. (H & E, x400)

Figure 9. A light microscopic picture of a rat's skin section of the group that was treated with IMQ cream for 12 days (group II) showing epidermal hyperplasia (E), elongation of the rete ridges (R). Numerous inflammatory cell infiltrate is seen in the dermis (arrow). (Masson's trichrome, x100)

Figure 10. A light microscopic picture of an immunohistochemically stained sections with antibody for endothelial cells of the blood vessels in rat's skin section of the group that was treated with IMQ cream for 12 days (group II). Plenty of positively stained new vascular endothelial cells (↑) in the wall of the dermal blood vessels are seen mainly in the papillary layer of dermis. Notice also, the positive immune staining can be seen in some areas of the epidermis (E). (anti- CD 31 antibody immune staining with Avidine-Biotin peroxidase method, x400)

Figure 11. A light microscopic picture of an immunohistochemically stained sections with CD 8 antibody in rat's skin sections of the group that was treated with IMQ cream for 12 days (group II). Positively immune stained CD8 cells can be seen in the papillary dermis (arrow). Positive cells are located mainly around and nearby blood vessels (V). CD8 positive immune stained cells can be visualized in the epidermis as well (E). (anti- CD 8 antibody immune staining with Avidine-Biotin peroxidase method, x400)

Figure 12. A light microscopic picture of an immunohistochemically stained sections with CD 4 antibody in rat's skin sections of the group that was treated with IMQ cream for 12 days (group II) showing positively immune stained CD4 cells in the papillary dermis (arrow). Positive cells are located mainly around and nearby blood vessels (V). CD4 positive immune stained cells can be visualized in the epidermis as well (E). (anti- CD 4 antibody immune staining with Avidine-Biotin peroxidase method, x400)

Figure 13. A light microscopic picture of a section in rat's skin of the group that received betamethasone cream preceded by IMQ cream application (group III) showing the 4 layers of the epidermis. The photo displays crowded basal basophilic low columnar cells of stratum basale (SB) with some mitotic figures (short curved arrow). Note the large blood vessel containing many inflammatory cells that is located at the basal layer of the epidermis (V). Stratum spinosum (SS) appears as acidophilic polygonal cells with frequent pyknotic nuclei (double arrow) & vacuolations (arrow head). Stratum granulosum (SG) appears as flat cells filled with many basophilic keratohyalin granules and apparently thick layer of acidophilic stratum corneum (SC). Notice that there is no sharp demarcation line between epidermis & dermis (no visible basement membrane) and travelling inflammatory cells into the epidermis is obvious (oblong shape). The underlying dermis demonstrates frequent blood vessels (V), & some collections of inflammatory cells (↑). (H&E, x 400)

Figure 14. A light microscopic picture of a section in rat's skin of the group that received betamethasone cream preceded by IMQ cream application (group III) showing thick hypertrophied epidermis (E). The underlying papillary layer of dermis (PD) containing fine interlacing collagen fibers (↑). The reticular layer of dermis (RD) contains thick wavy collagen

fibers (C). Numerous transversely cut hair follicles (H) and sebaceous glands (S) are visible. (Masson trichrome, x 100)

Figure 15. A higher magnification of figure (14) showing the epidermis with crowded basal layer, many pyknotic nuclei (arrow head) in spongy layer. The underlying papillary dermis shows inflammatory cells (†) particularly localized around the dermal blood vessels (v). (Masson trichrome, x 400)

Figure 16. A light microscopic picture of an immunohistochemically stained sections with antibody for endothelial cells of the blood vessels in rat's skin of the group that received betamethasone cream preceded by IMQ cream application (group III) showing moderate number of positively stained new vascular endothelial cells (†) in the wall of the dermal blood vessels mainly in the papillary layer. Also, positive immune stained cells are observed in the epidermis (arrow head) (anti-CD 31 antibody immune staining with Avidine-Biotin peroxidase method, x400)

Figure 17. A light microscopic picture of an immunohistochemically stained sections with CD 8 antibody in rat's skin sections of group that received betamethasone cream preceded by IMQ cream application (group III) showing few sporadic positively immune stained CD8 cells in the papillary dermis (arrow). (anti-CD 8 antibody immune staining with Avidine-Biotin peroxidase method, x400)

Figure 18. A light microscopic picture of an immunohistochemically stained sections with CD4 antibody in rat's skin sections of group that received betamethasone cream preceded by IMQ cream application (group III) showing positively immune stained CD4 cells in the papillary dermis (arrow). Positive cells are located mainly around and nearby blood vessels (V). (anti-CD 4 antibody immune staining with Avidine-Biotin peroxidase method, x400)

Figure 19. A light microscopic picture of a section of rat's skin of the group that received subcutaneous MSCs injection preceded by IMQ cream application (group IV). The photo depicts layers of the epidermis consisting of stratum basale (SB) which appears as basophilic columnar cells resting on a straight continuous basement membrane, stratum spinosum (SS) appears as polyhedral acidophilic cells. Stratum granulosum (SG) appears containing numerous basophilic

granules. Stratum corneum (SC) is the most superficial acellular layer. Some keratocytes show pyknotic nuclei (curved arrow), other reveal vaculation (arrowhead). Uniform thickness of the epidermis is obvious through the whole section. Note the papillary layer (PD) and reticular layer (RD) of the underlying dermis which demonstrate few blood vessels (V) & connective tissue cells (arrow). (H&E, x 400)

Figure 20. A light microscopic picture of a section in rat's skin of the group receiving subcutaneous MSCs injection preceded by IMQ cream application (group IV) showing the papillary layer of dermis (PD) containing fine interlacing collagen fibers (†). The reticular layer of dermis (RD) contains thick wavy collagen fibers (C). Sharp demarcation between the epidermis & dermis is evident (arrowhead). (Masson trichrome, x 100)

Figure 21. A light microscopic picture of an immunohistochemically stained sections with antibody for endothelial cells of the blood vessels in rat's skin of the group receiving subcutaneous MSCs injection preceded by IMQ cream application (group IV) showing few, sporadic positively stained new vascular endothelial cells (†) in the wall of the dermal blood vessels mainly in the papillary layer. (anti-CD 31 antibody immune staining with Avidine-Biotin peroxidase method, x400)

Figure 22. A light microscopic picture of an immunohistochemically stained sections with CD 8 antibody in rat's skin of the group receiving subcutaneous MSCs injection preceded by IMQ cream application (group IV) showing negative immune reaction. (anti-CD 8 antibody immune staining with Avidine-Biotin peroxidase method, x400)

Figure 23. A light microscopic picture of an immunohistochemically stained sections with CD4 antibody in rat's skin of the group receiving subcutaneous MSCs injection preceded by IMQ cream application (group IV) showing negative reaction for CD4 immune staining. (anti-CD 4 antibody immune staining with Avidine-Biotin peroxidase method, x400)

Figure 24. A. An electron photomicrograph of a section in the epidermis of rat's skin of of the group that was treated with Aldara cream for 12 days showing apparent proliferation of different layers of the epidermis with overcrowding of the cells of the basal layer. stratum basale (SB) cells resting on a loosely attached basement membrane (BM). The cells appear columnar in

shape with elongated euchromatic nucleus and dense nucleolus; however, some cells appear irregularly in shape (*) Notice the wide intercellular spaces between the basal layer and the large gaps (arrow head) between them and the underlying basement membrane. In stratum spinosum (SS) keratinocytes are polygonal in shape with rounded euchromatic nucleus and electron dense nucleolus. Mitotic figures are evident (thick arrow). In stratum granulosum layer (SG), the cytoplasm of the cells contains few keratohyalin granules (curved arrow). Notice the superficial stratum corneum (SC) with many cytoplasmic and nuclear remnants(parakeratosis) (↑). **B.** After receiving subcutaneous MSCs injection preceded by Aldara cream application showing stratum basale (SB) cells resting on a basement membrane (BM) separating it from the underlying dermis (D). the cells are connected with the basement membrane by hemidesmosomes (arrow head). In stratum spinosum (SS) keratinocytes are polygonal in shape with rounded euchromatic nucleus and electron dense nucleolus. In stratum granulosum(SG) The cells have oblong euchromatic nucleus, the cytoplasm contains keratohyalin granules (curved arrow). Notice the superficial stratum corneum (SC) non-nucleated cells with electron dense patches of keratin. (TEM x 1200)

Figure 25. A. A higher magnification of a part of section of figure 24 A showing stratum basale (SB) cells resting on a basement membrane (BM). The cells appear irregular in shape with tendency of Mitosis and division of its dense nucleolus (↑). Notice the wide intercellular spaces between them (*). The resting basement membrane shows large gaps and absence of hemidesmosomes connecting it to the basal layer (arrowhead). **B.** After subcutaneous MSCs injection preceded by Aldara cream application showing stratum basale (SB) cells resting on a basement membrane (BM). The cells appear columnar in shape with elongated euchromatic nucleus and dense nucleolus. The cells have processes that are connected together by desmosomes (↑) and are connected with the basement membrane by hemidesmosomes (arrow head). (TEM x 4000)

Figure 26. A. An electron photomicrograph of a section in the epidermis of rat's skin of of the group that was treated with Aldara cream for 12 days showing stratum basale cells. The cells appear columnar in shape with elongated euchromatic nucleus and dense nucleolus. The cells show wide intercellular spaces where they lost their desmosomal connections (↑). **B.** After receiving subcutaneous MSCs injection preceded by Aldara cream application showing stratum

basale cells. The cells appear columnar in shape with elongated euchromatic nucleus and dense nucleolus. (TEM x 5000)

Figure 27. A. A higher magnification of a part of section of figure (26A) showing the wide intercellular spaces between the epidermal cells where they lost their desmosomal connections (↑). **B.** After receiving subcutaneous MSCs injection preceded by Aldara cream application showing stratum basale cells. The cells have processes that are connected together tightly by desmosomes (↑). (TEM x 12000)

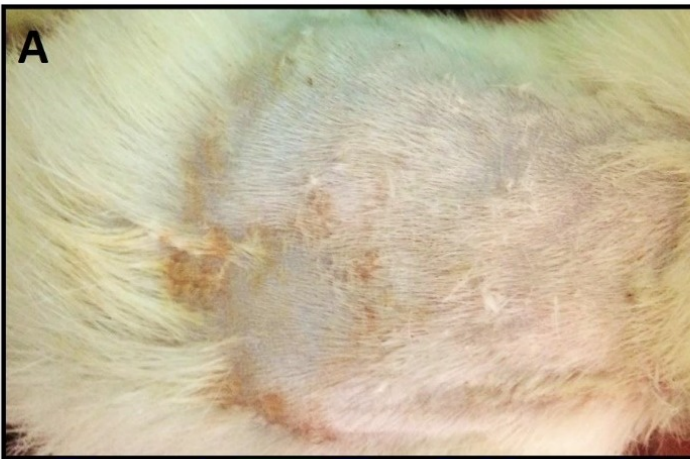

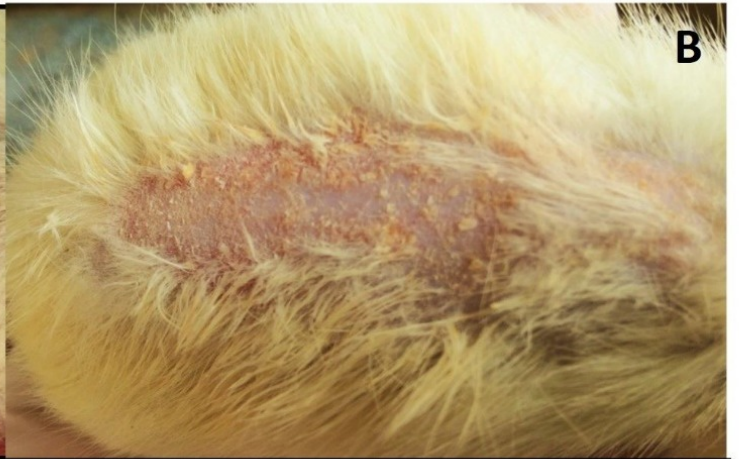

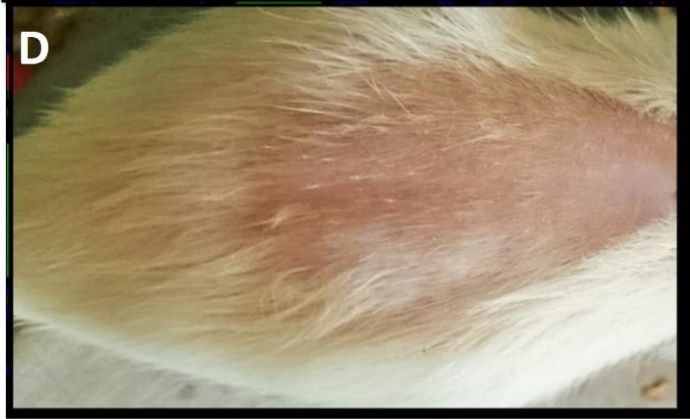

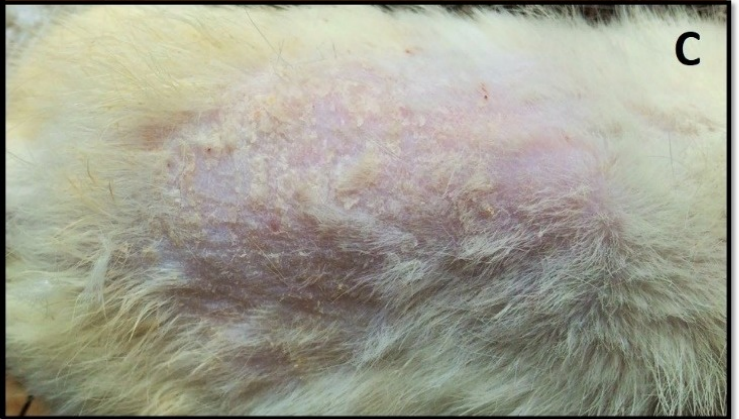

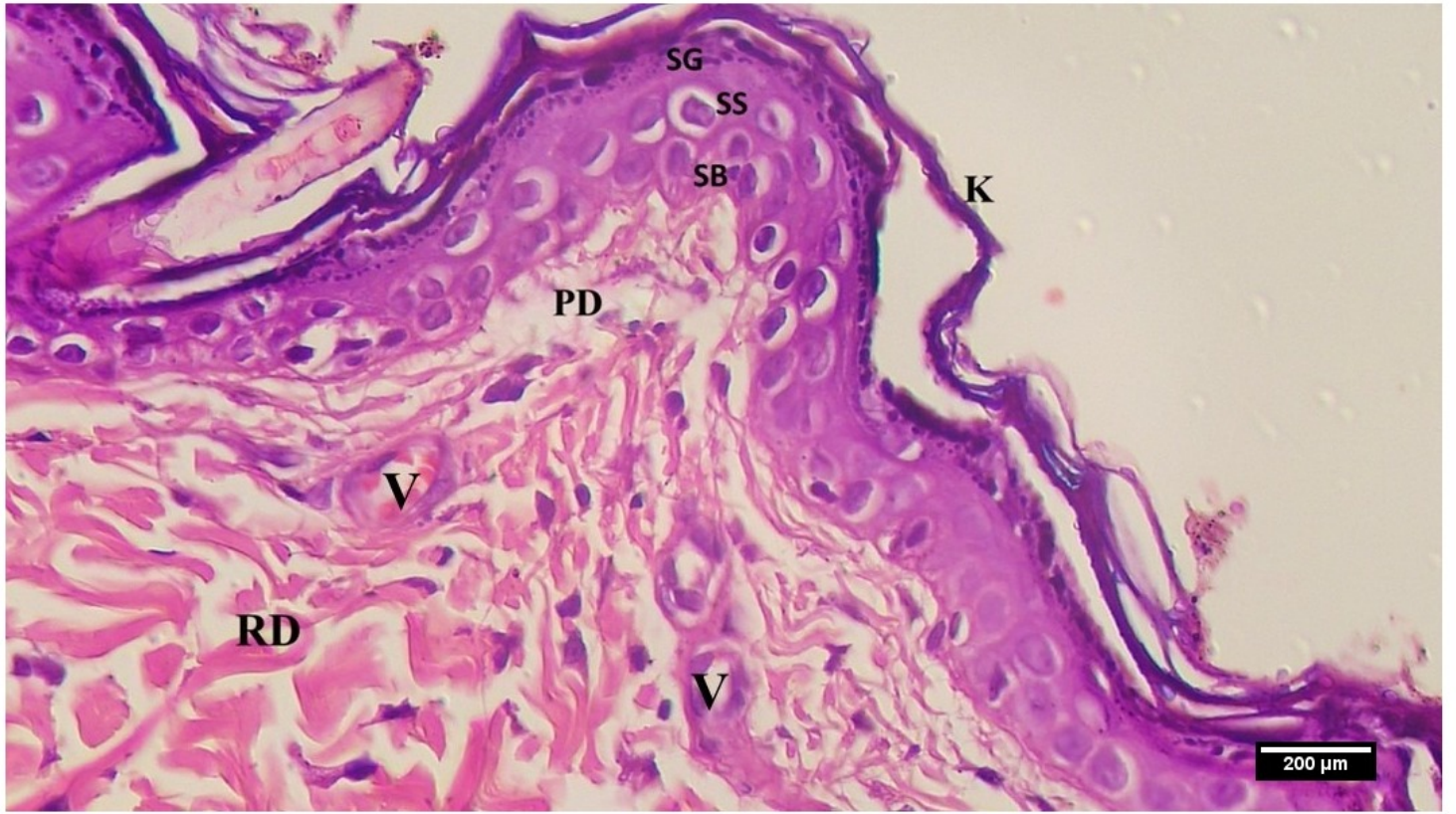

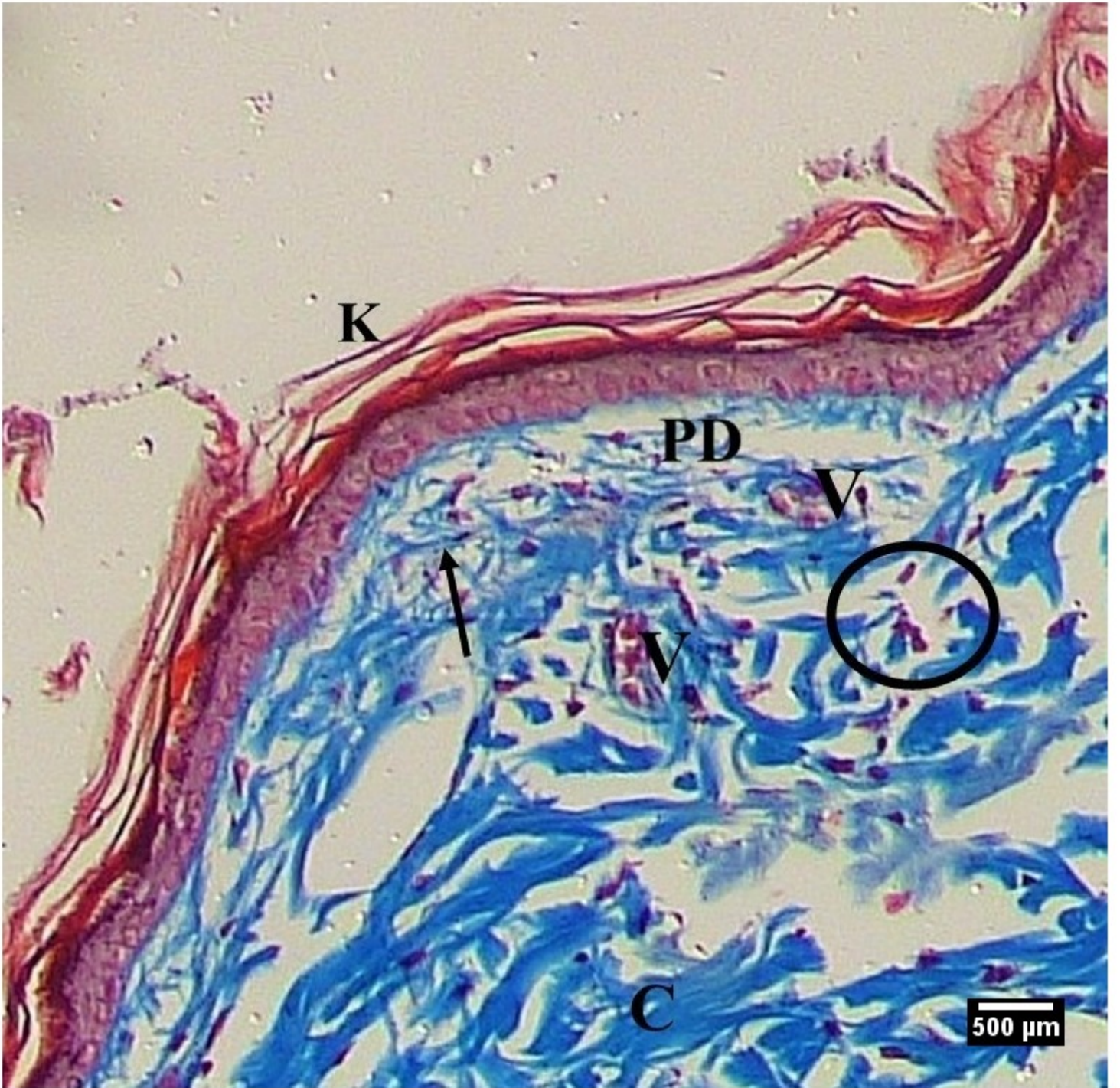

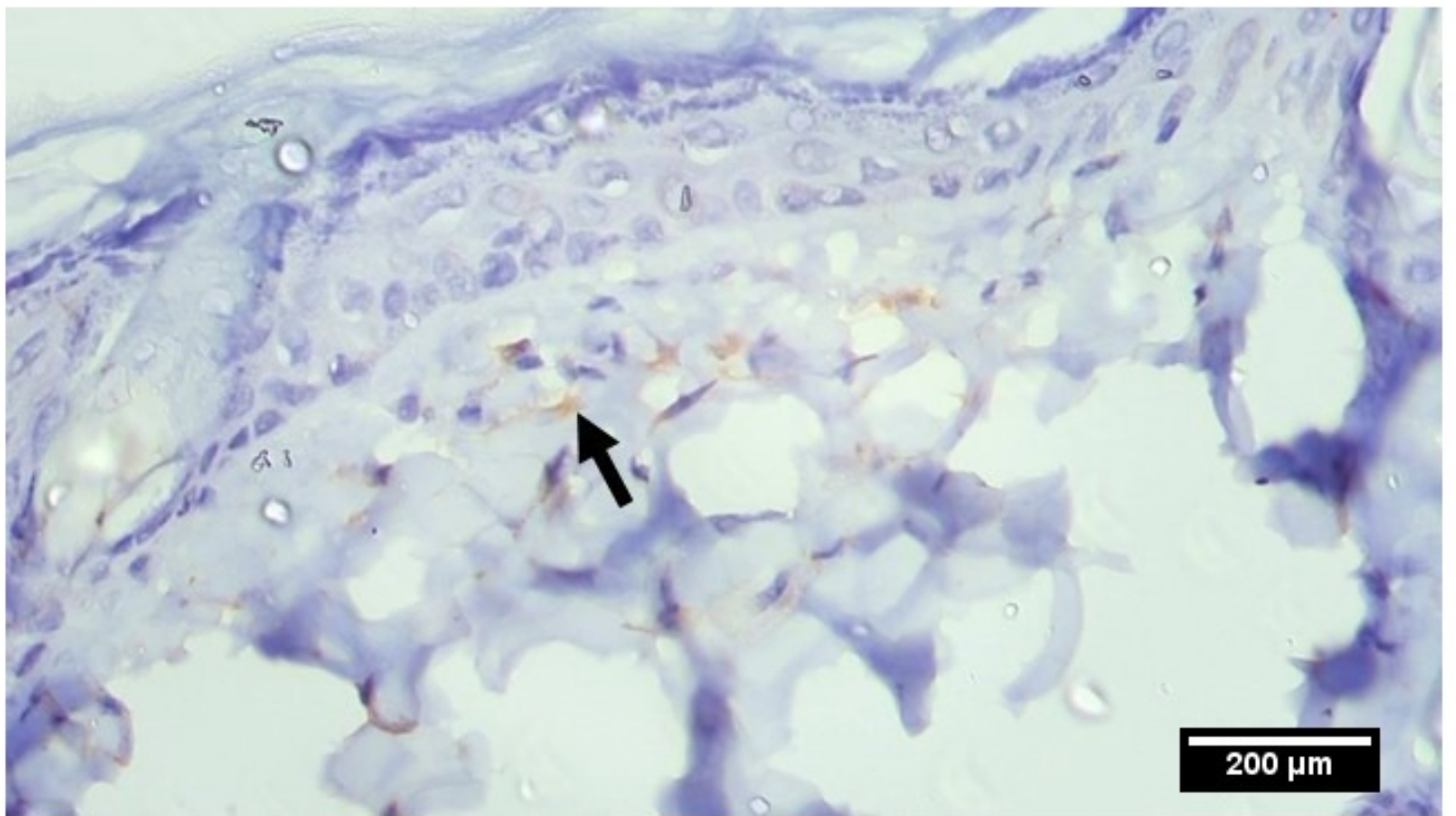

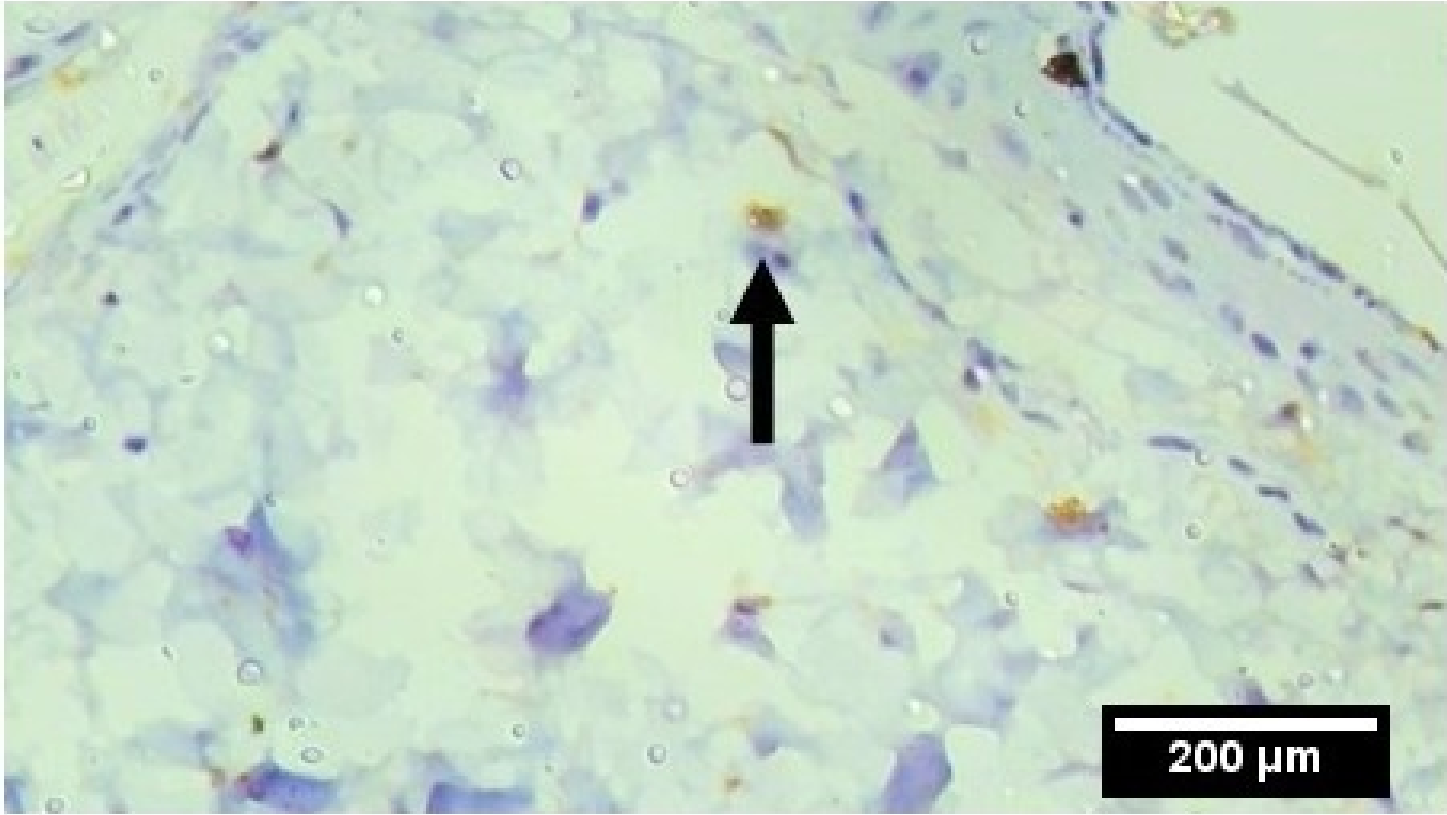

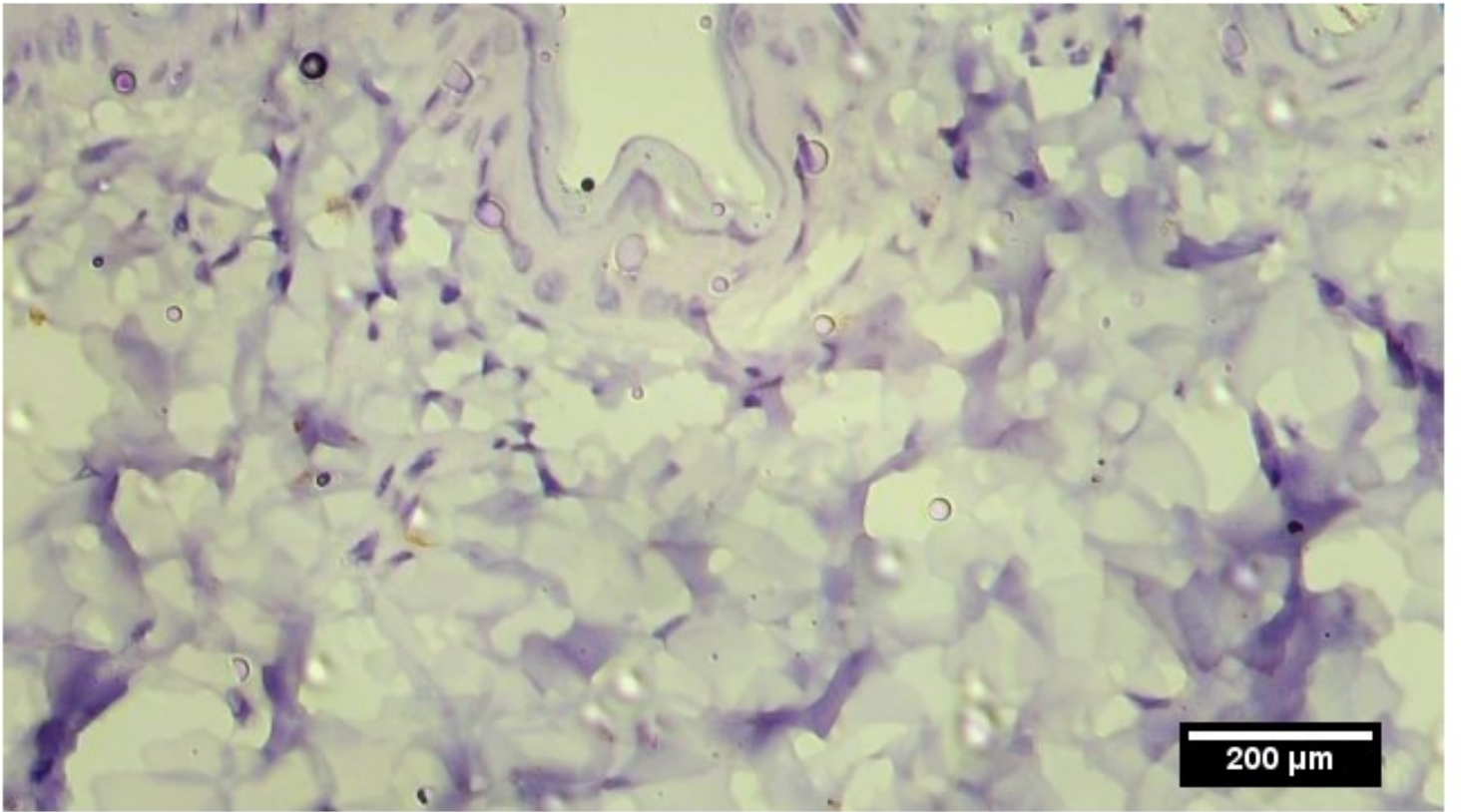

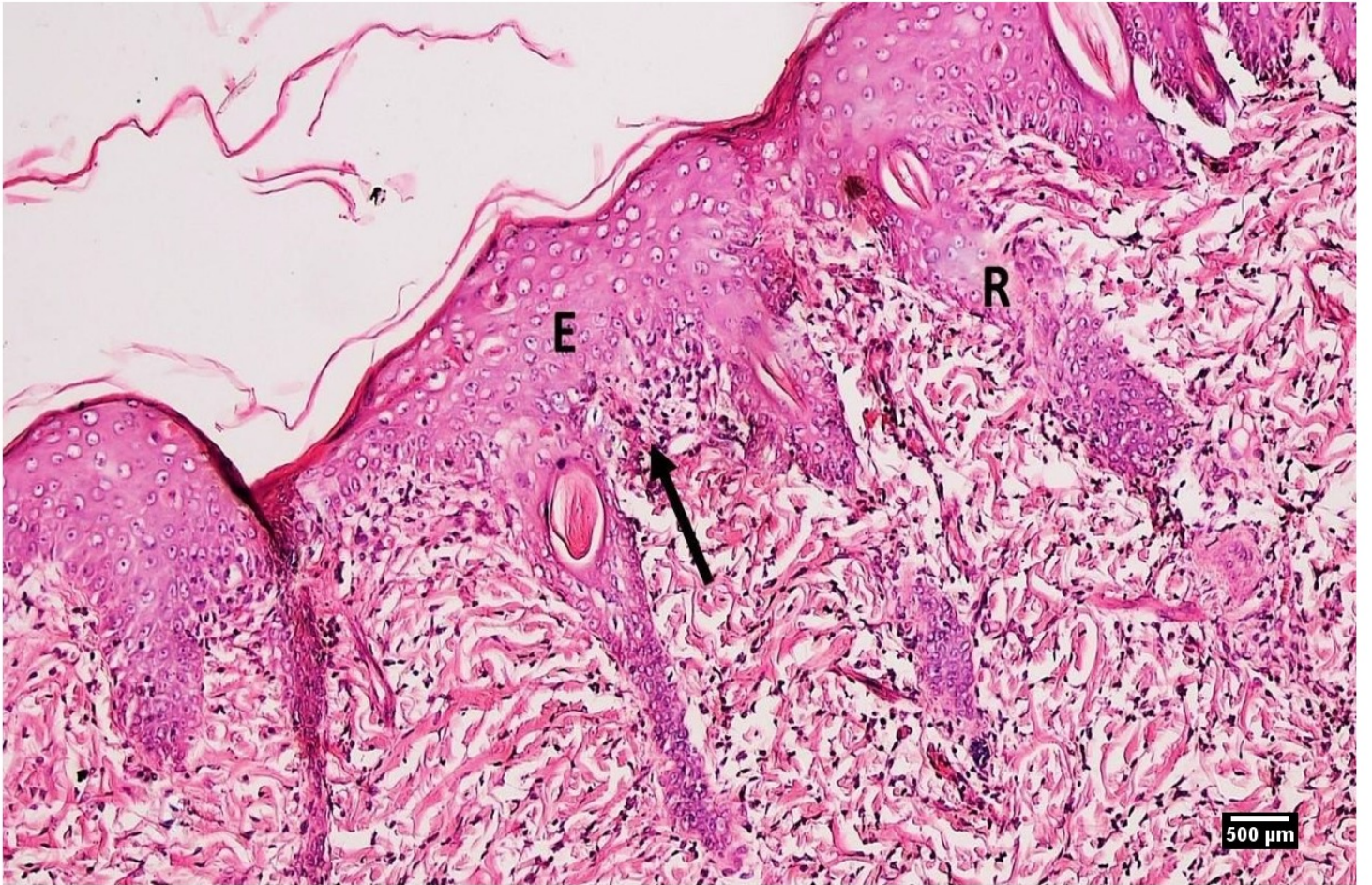

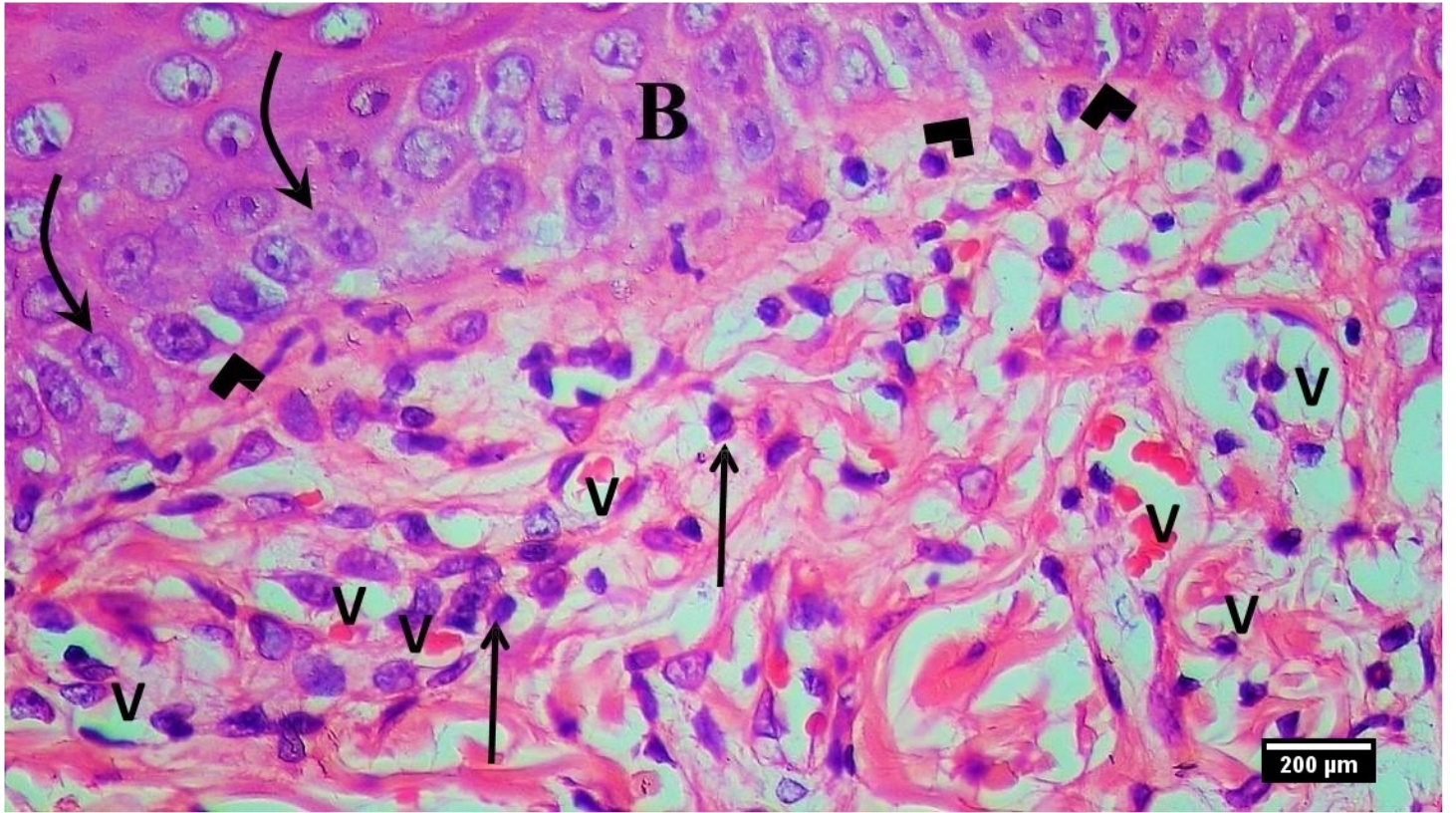

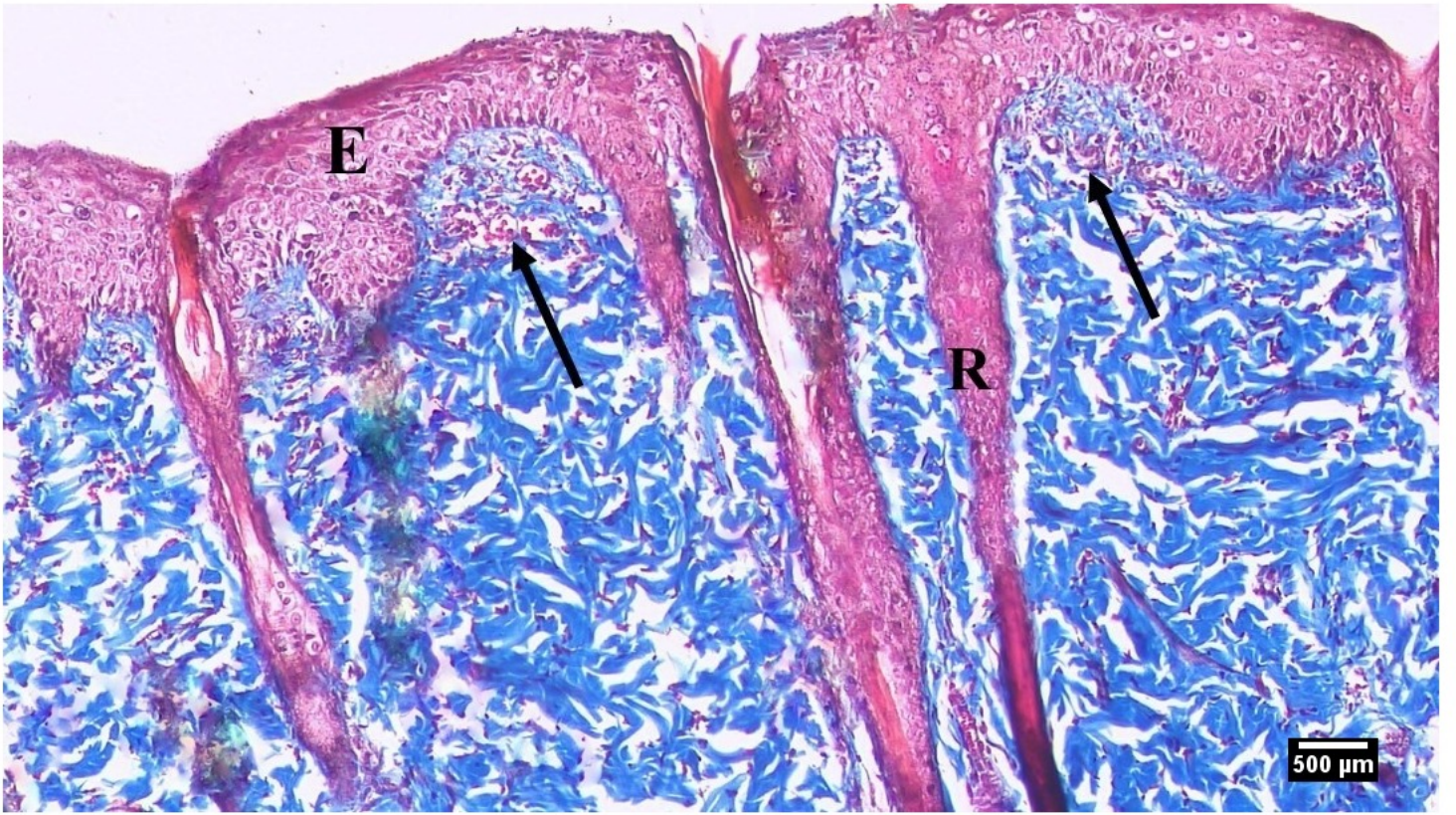

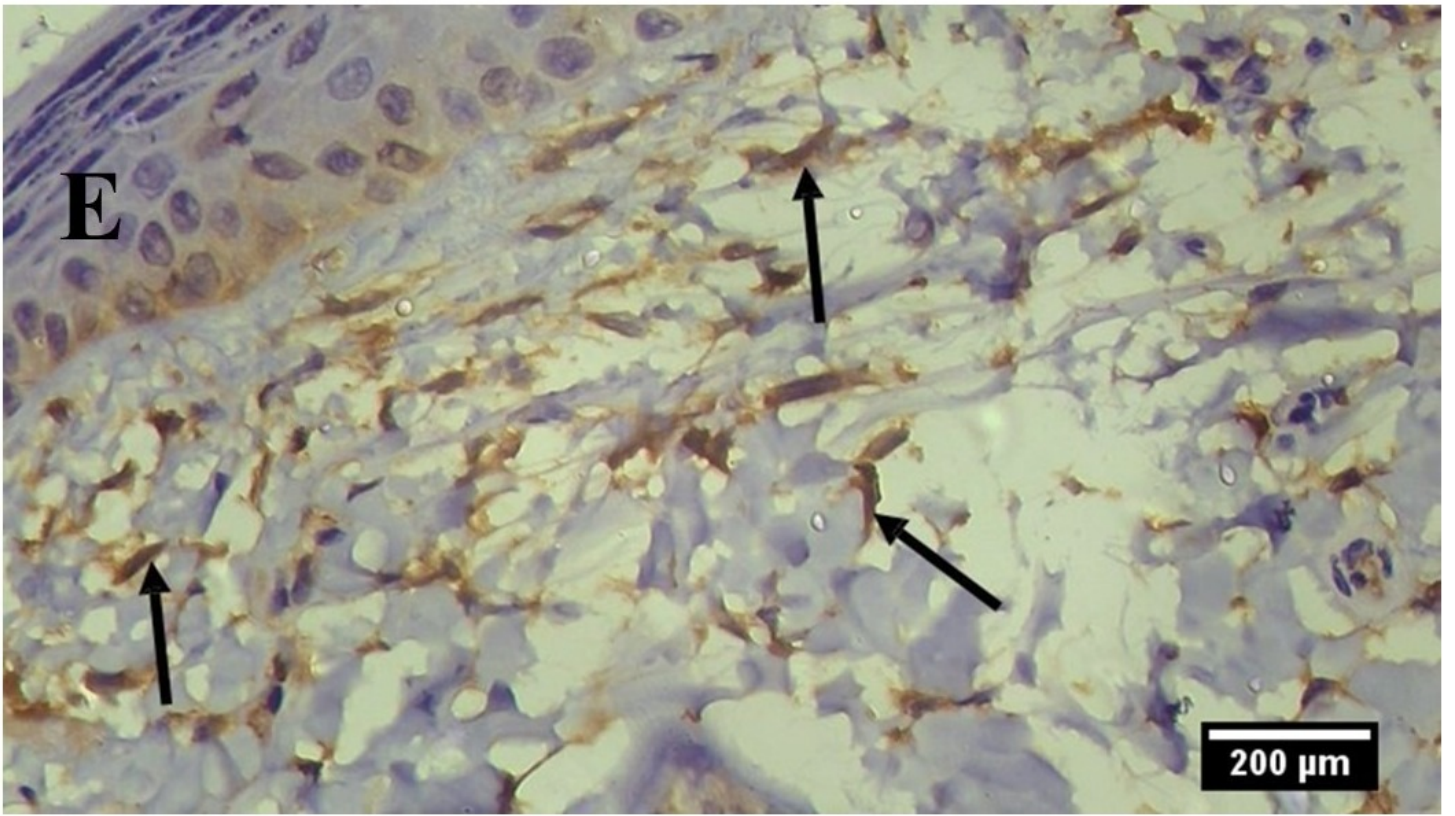

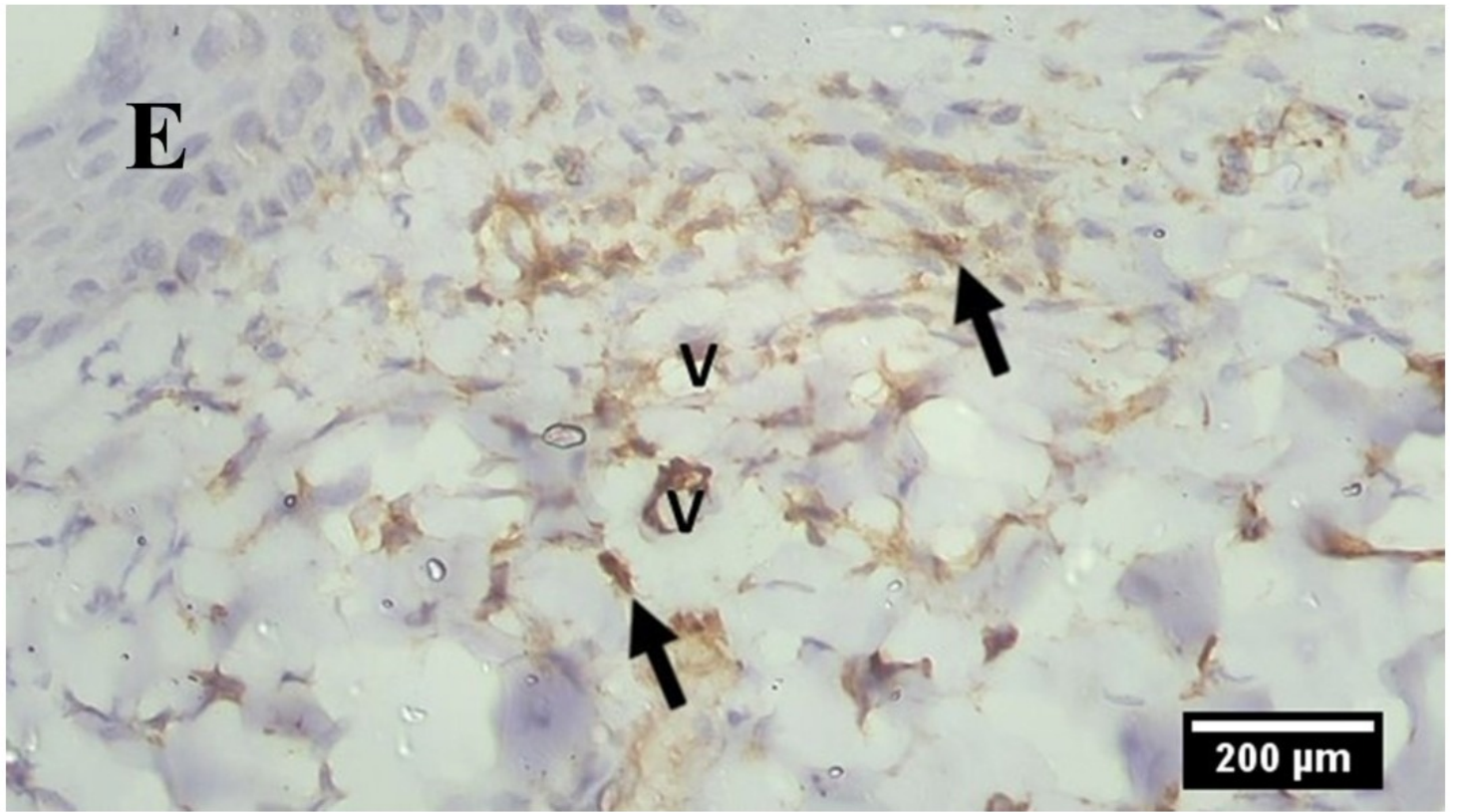

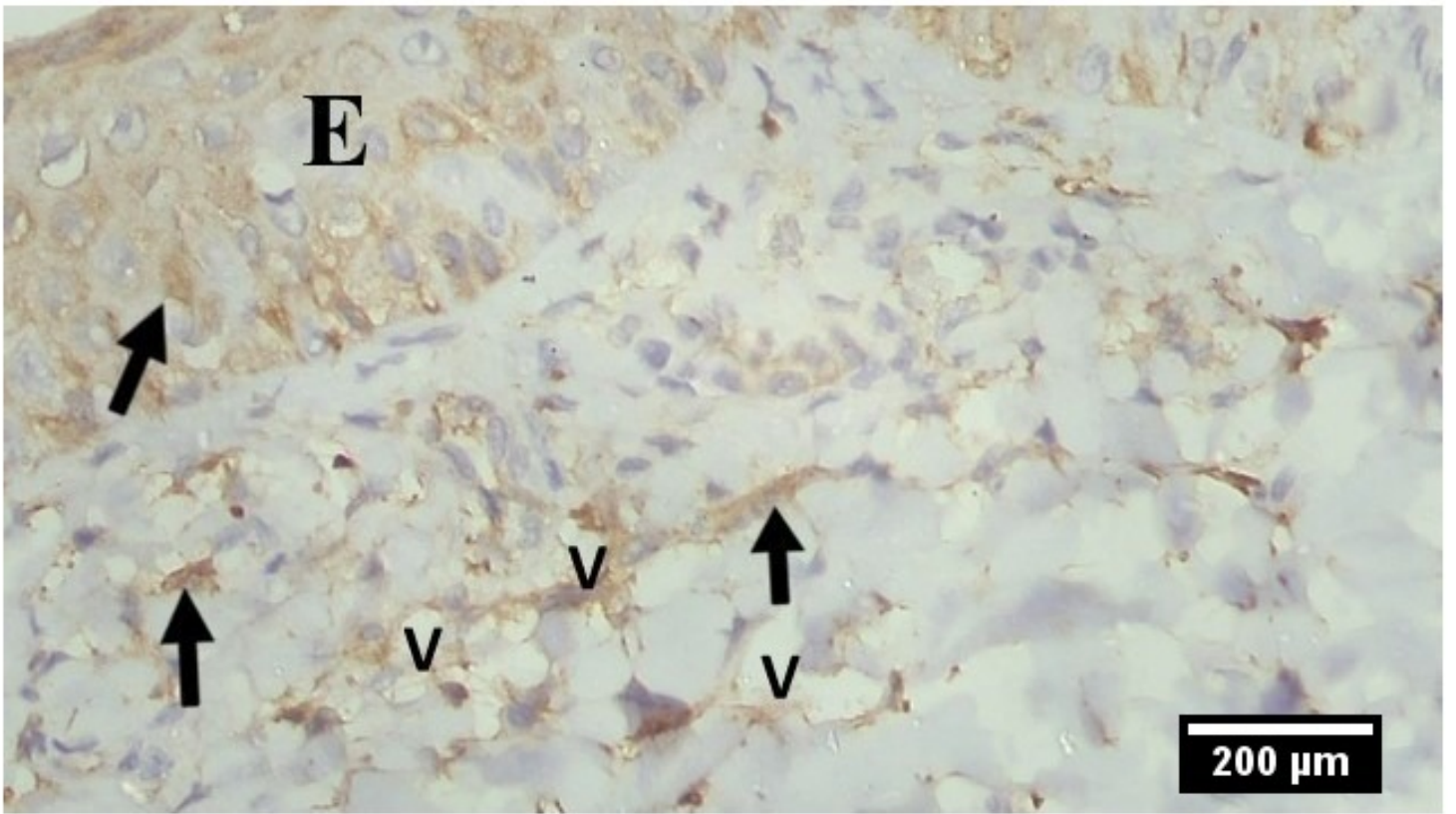

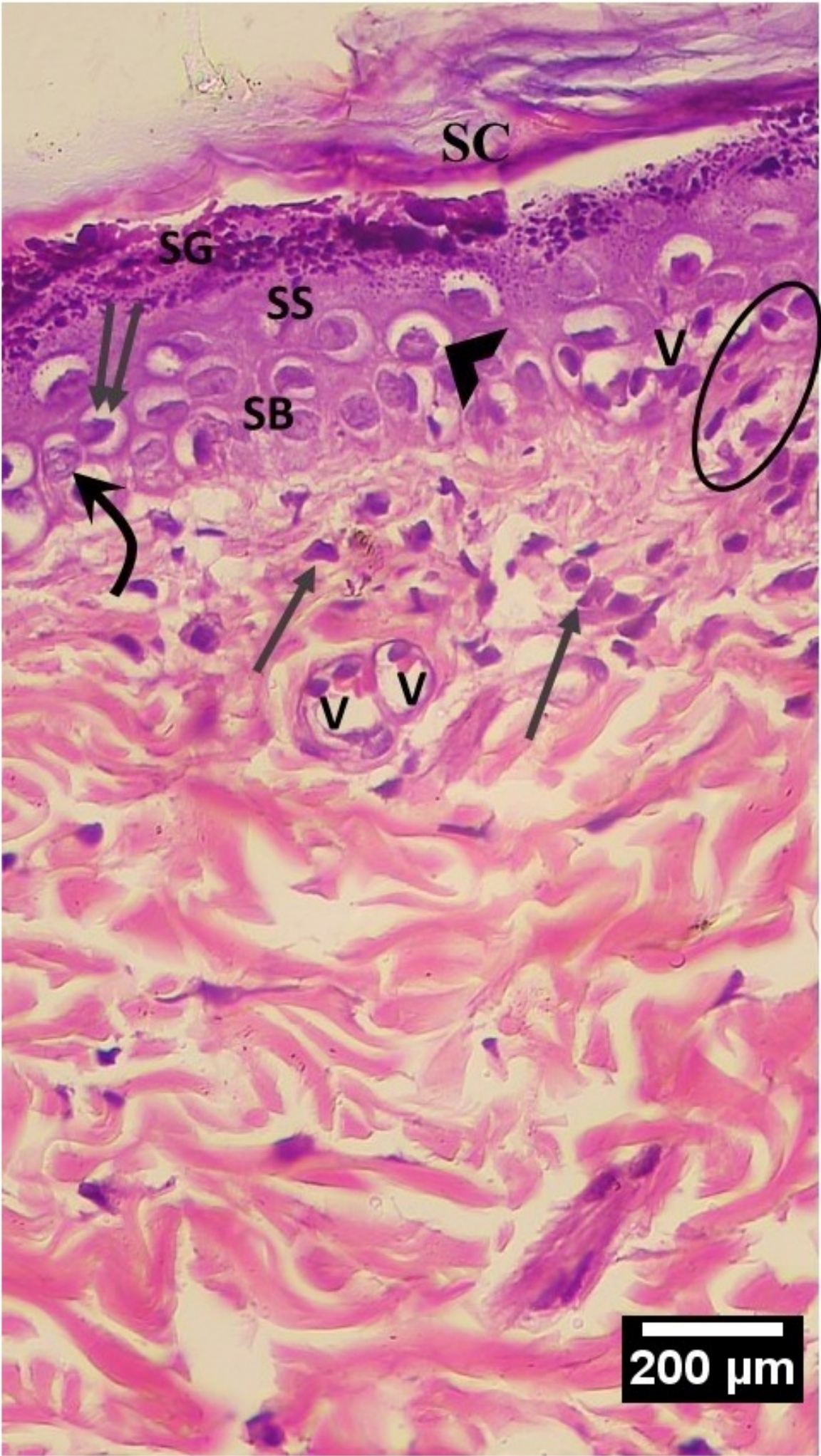

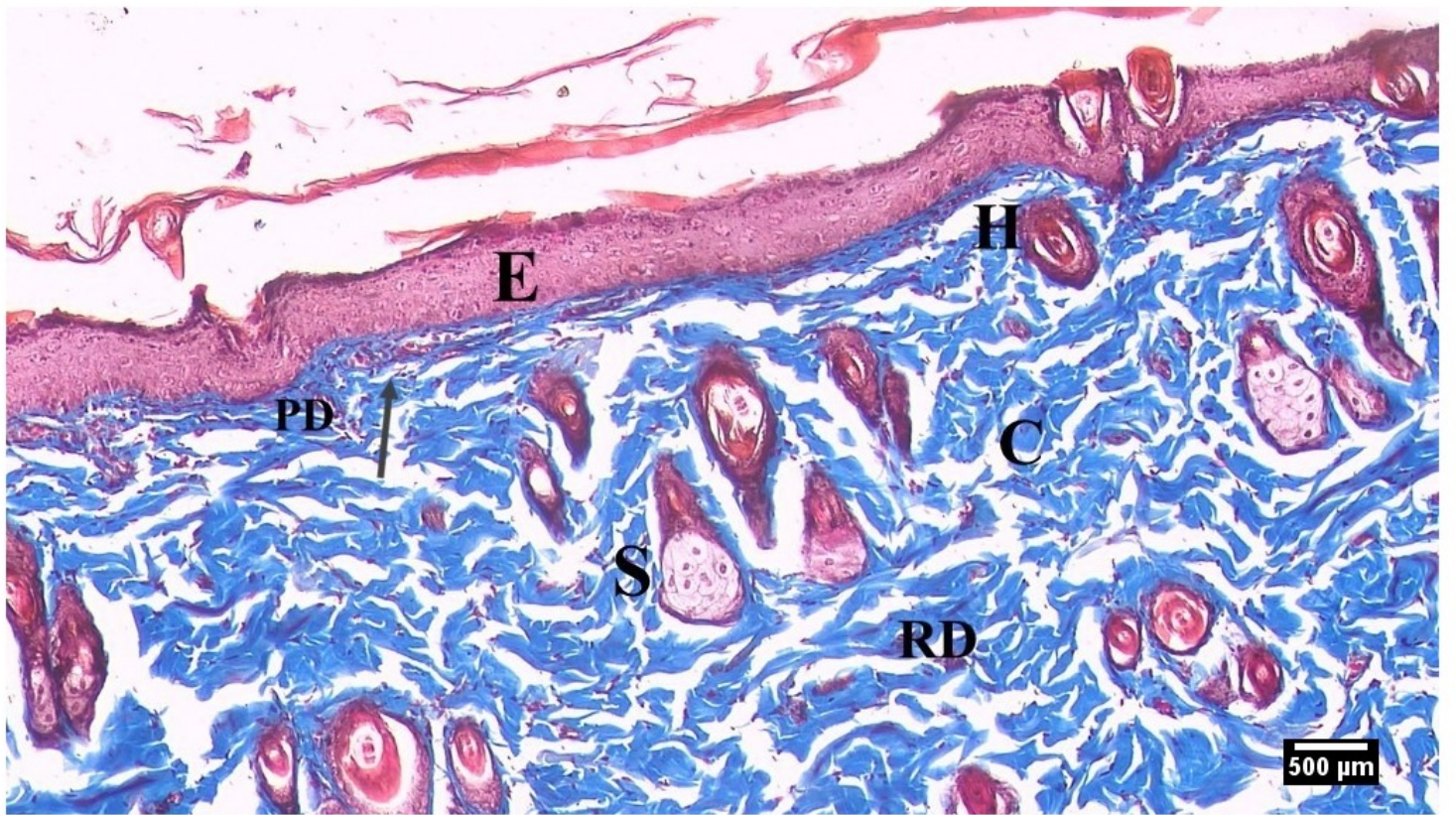

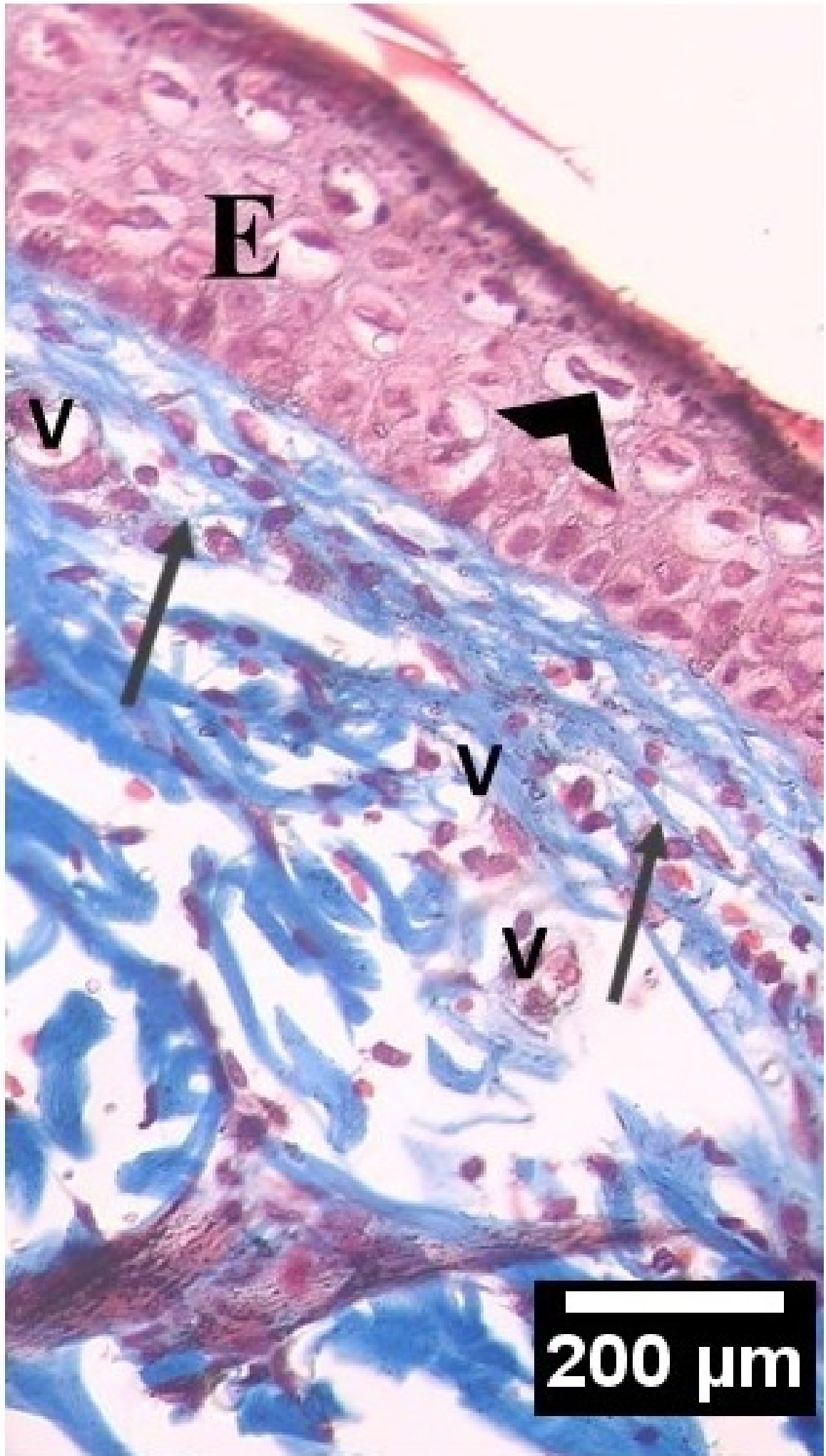

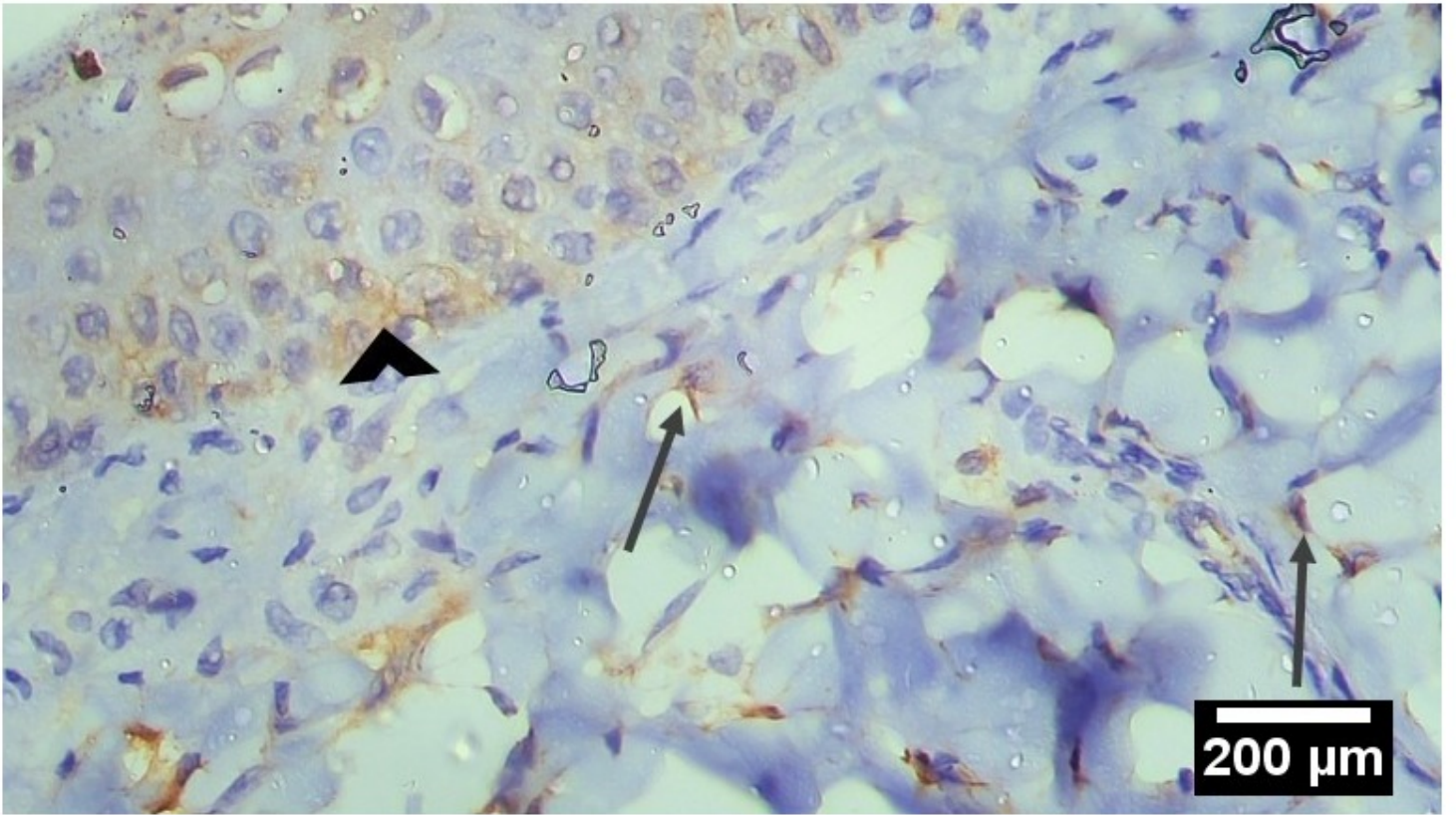

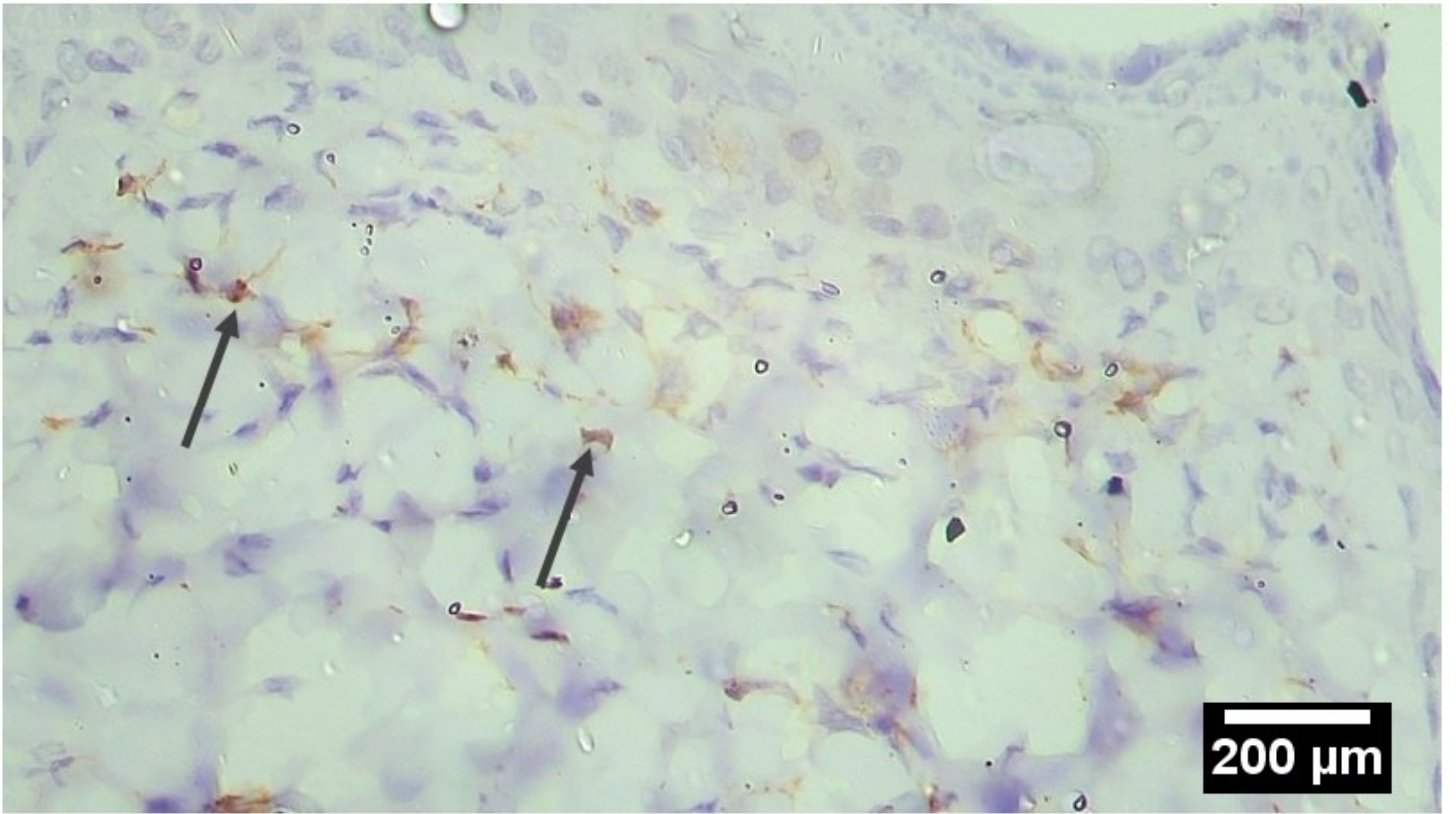

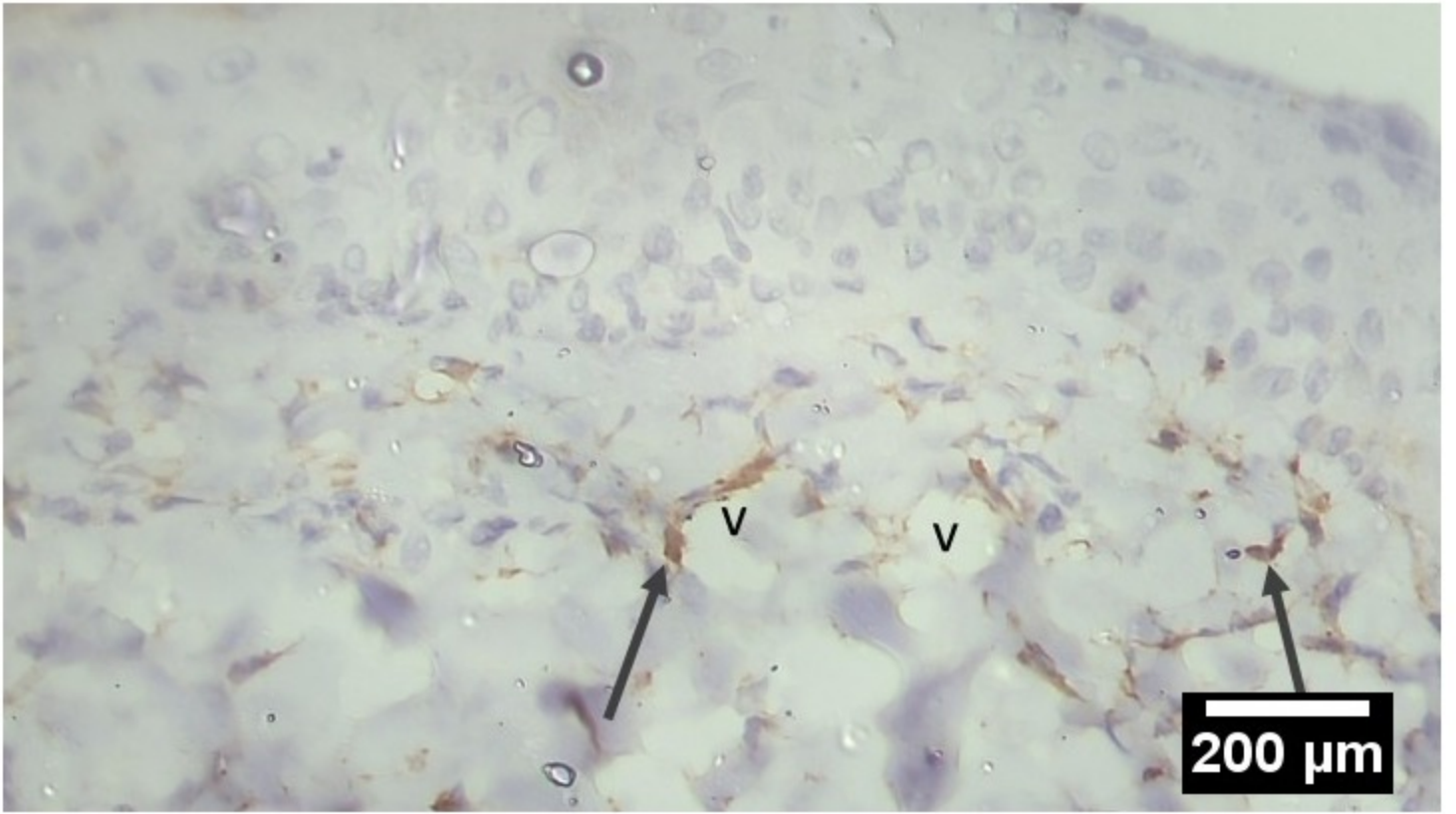

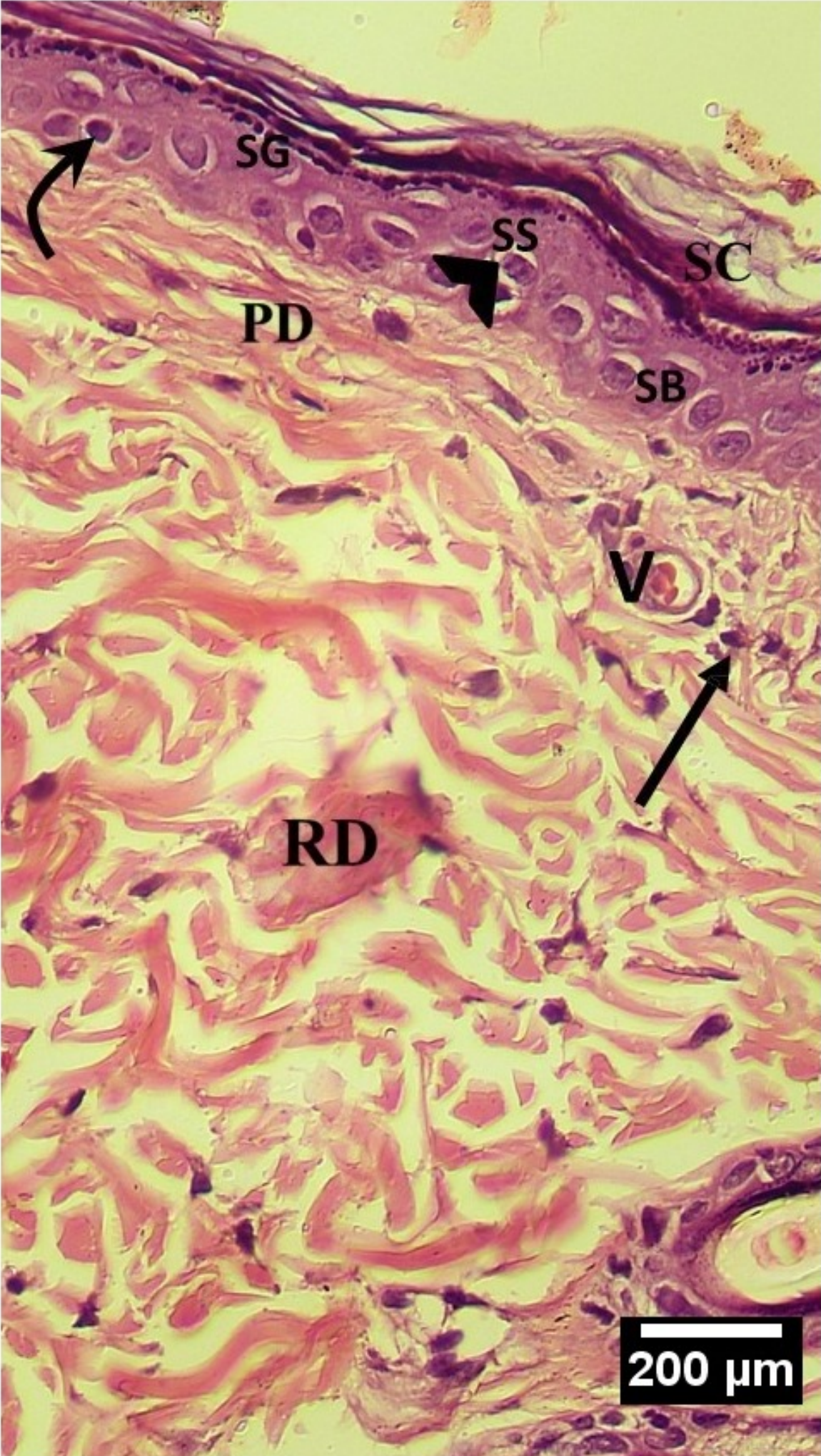

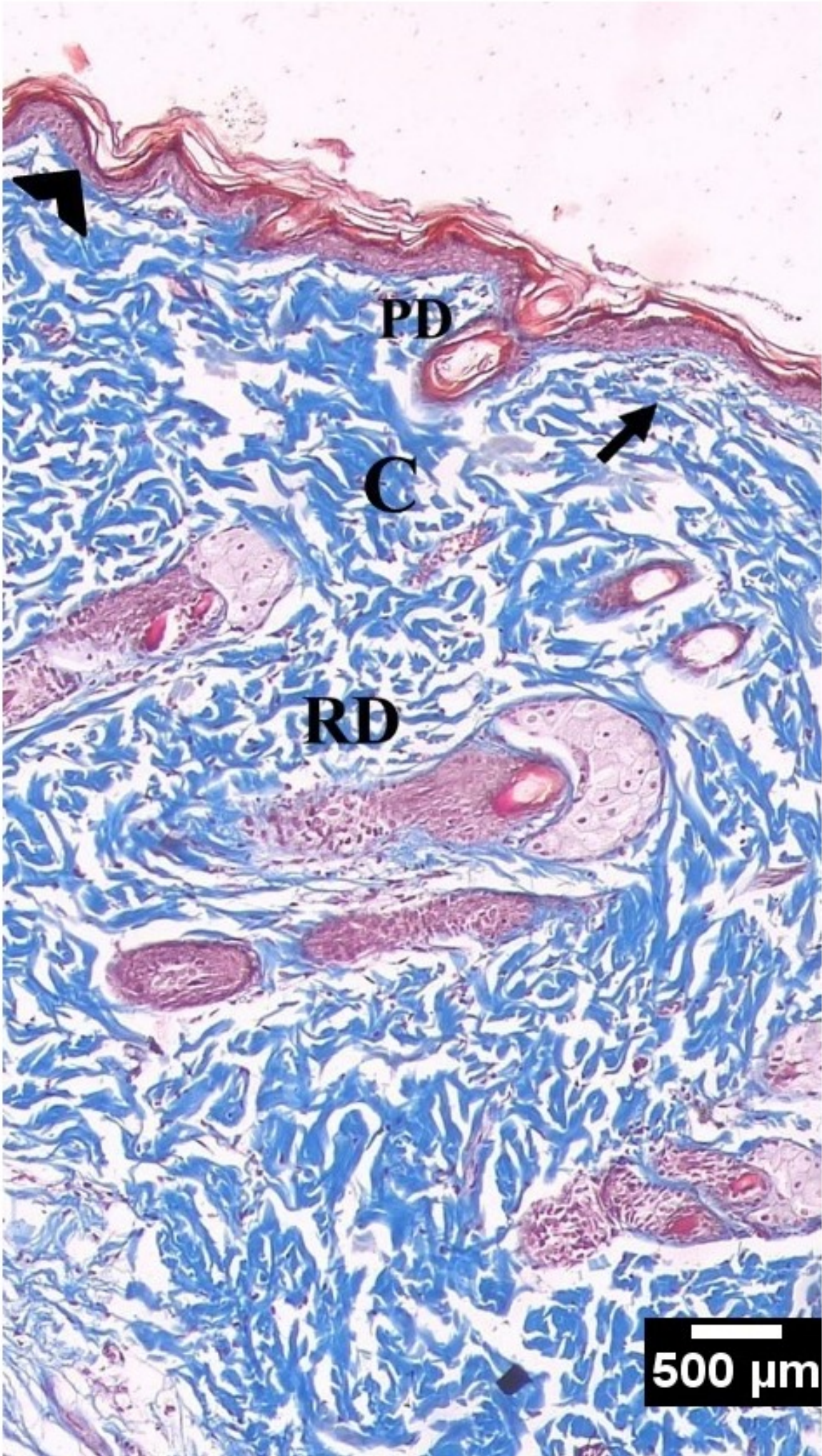

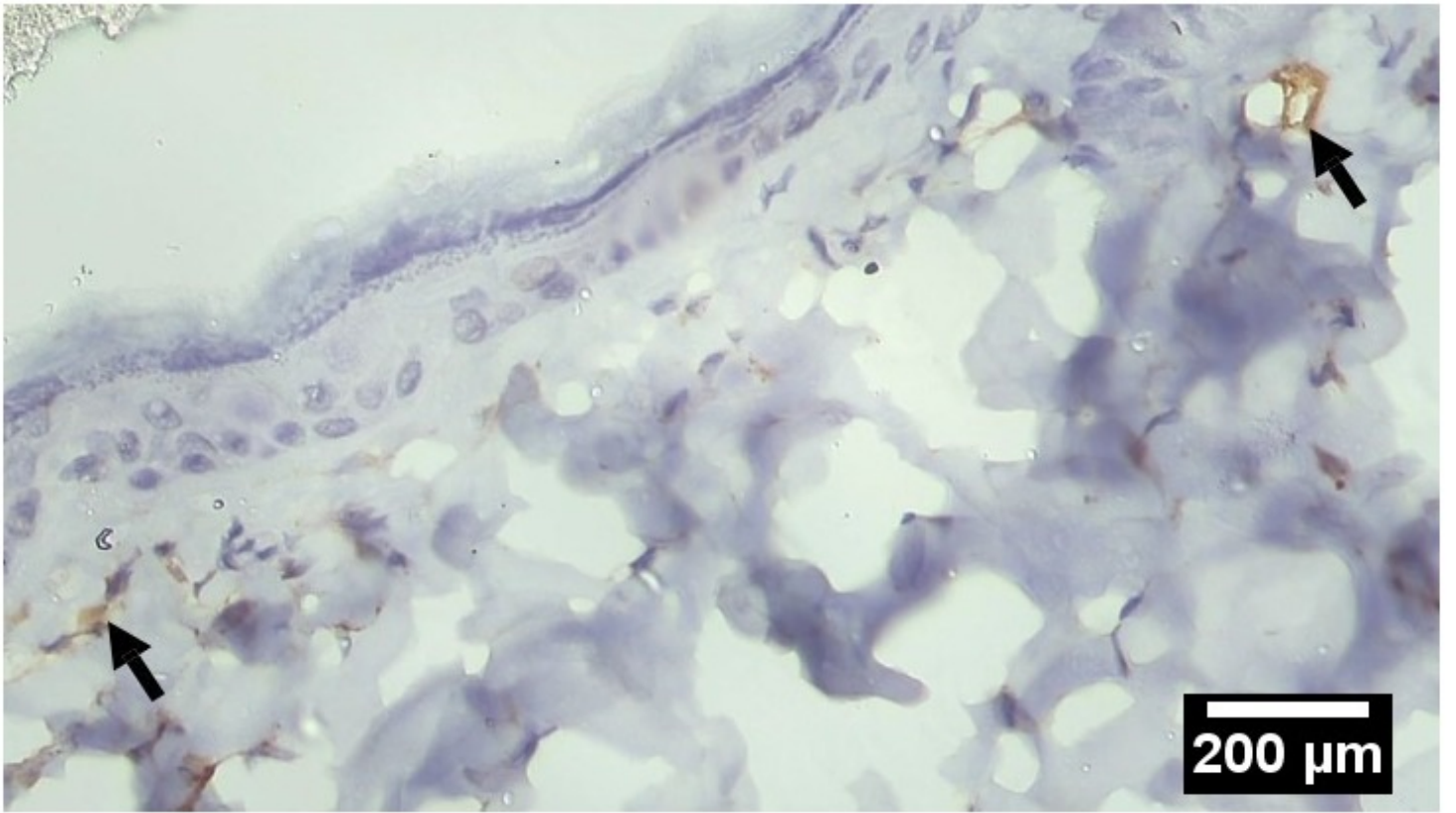

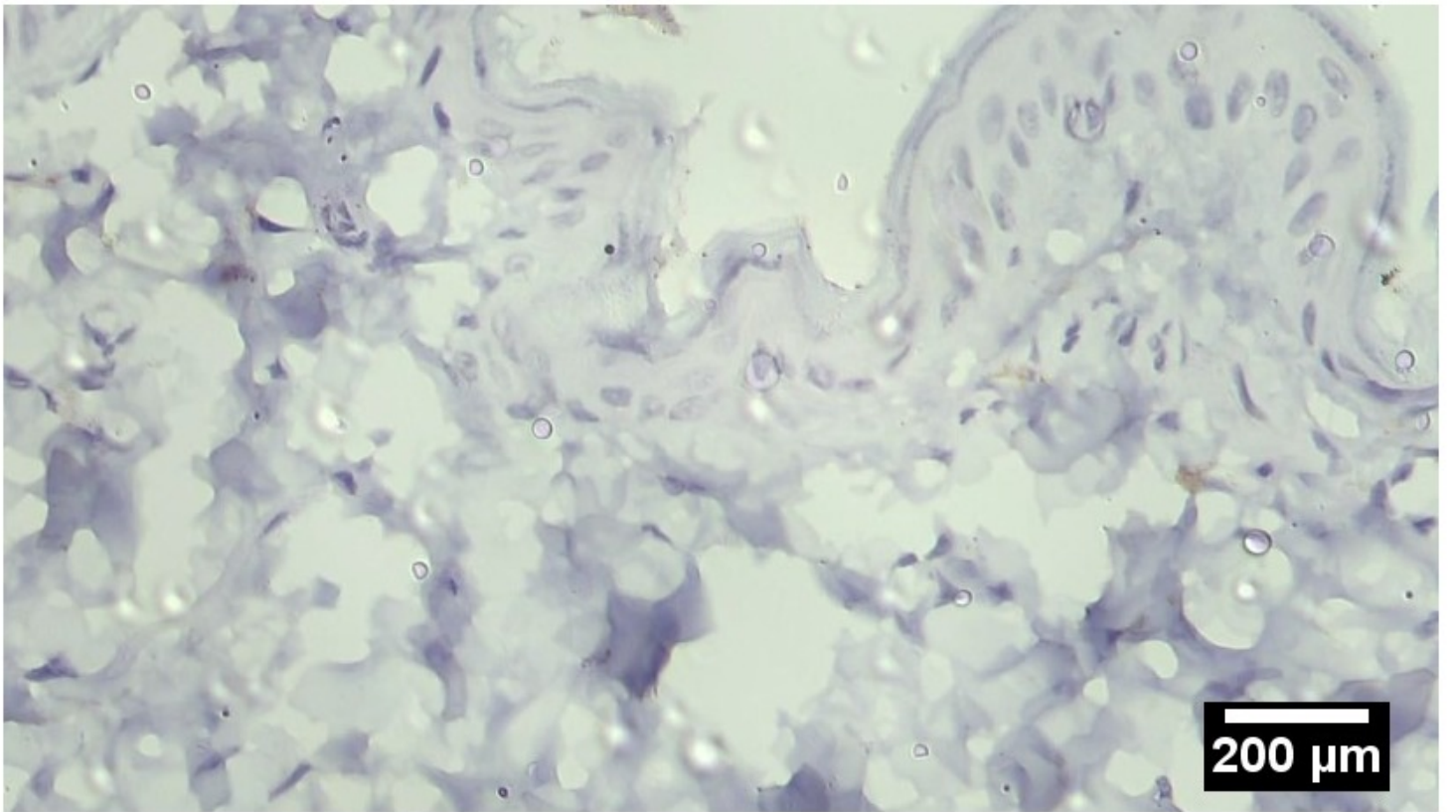

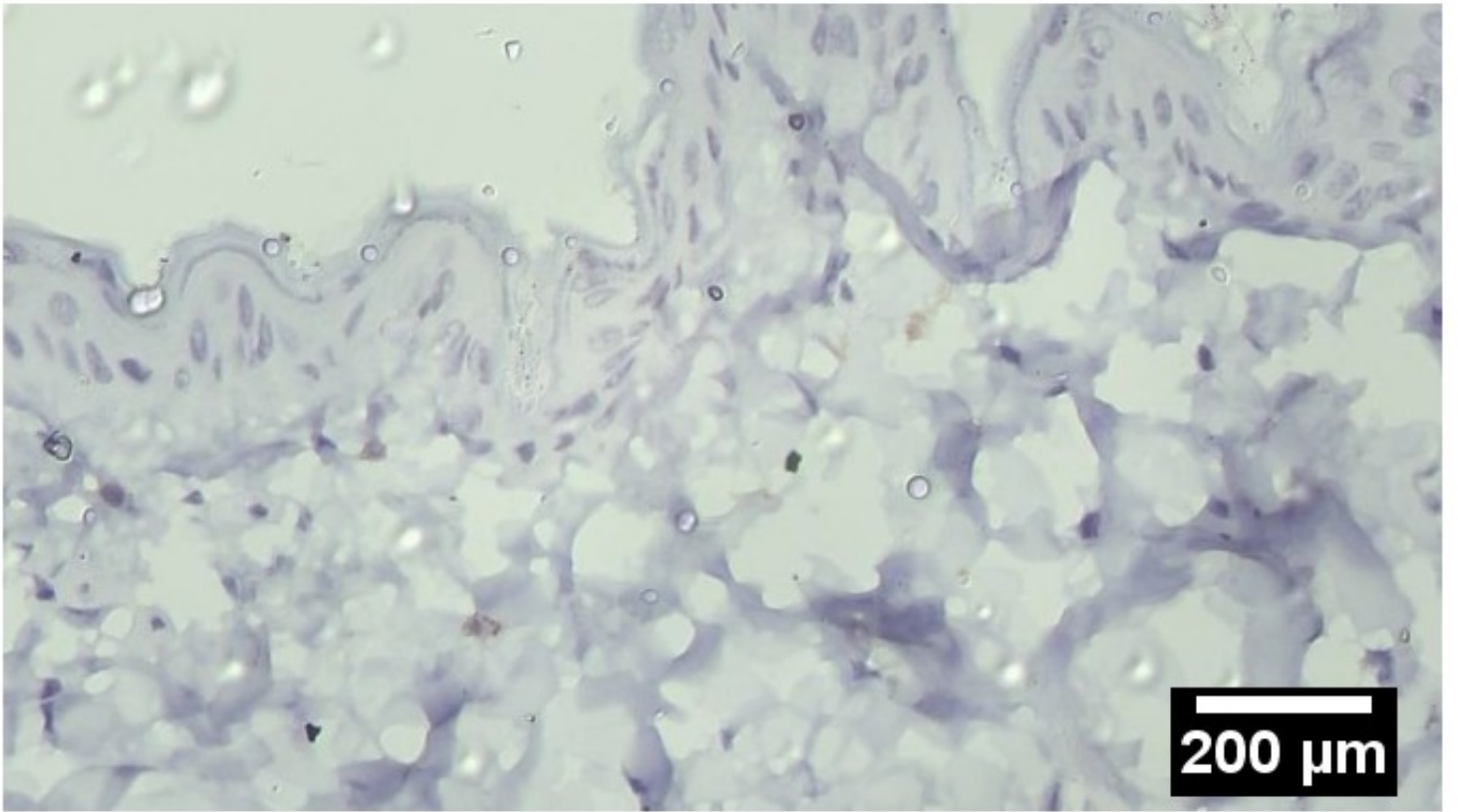

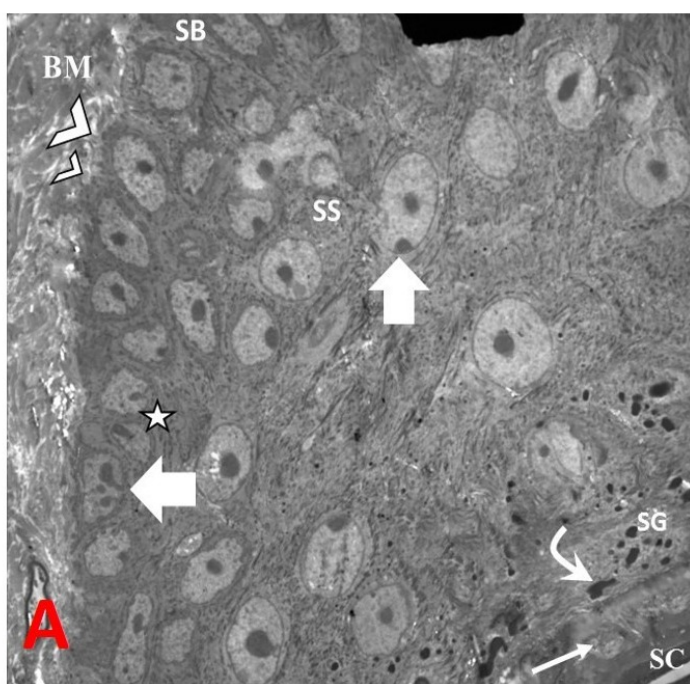

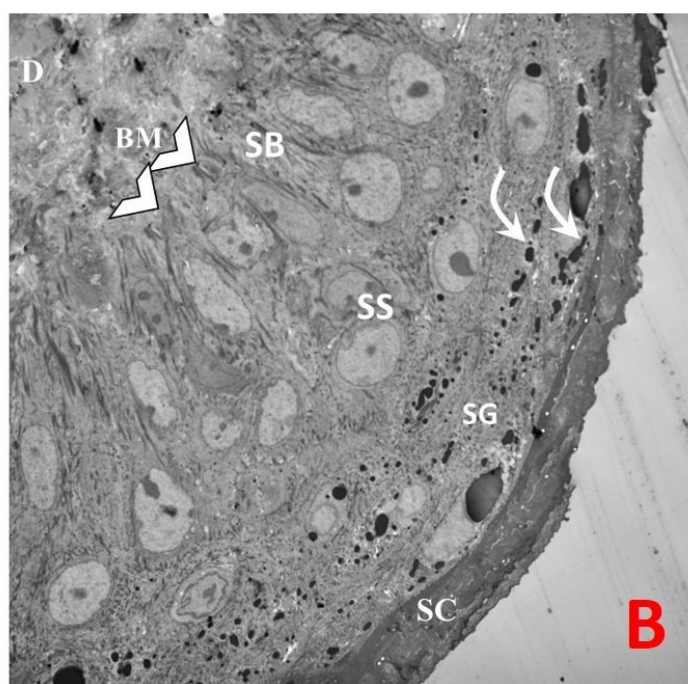

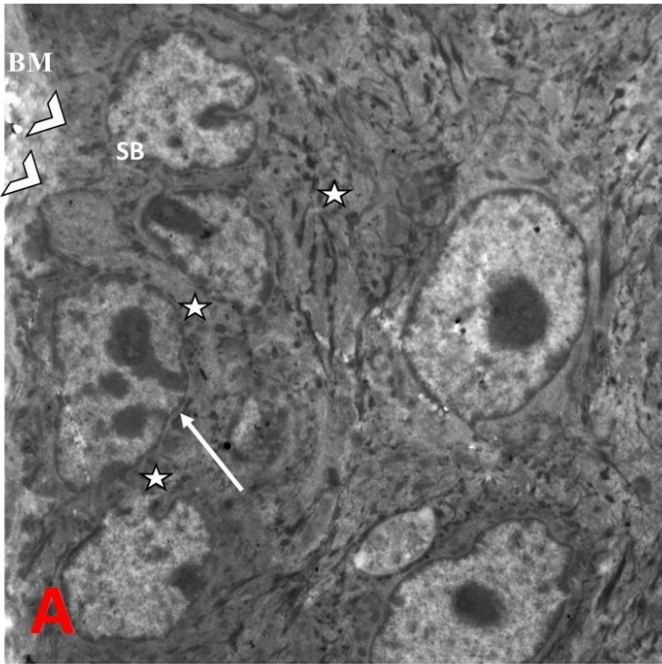

6.tif
Print Mag: 8400x @ 211 mm
TEM Mode: Imaging

2 microns
HV=80.0kV
Direct Mag: 4000x



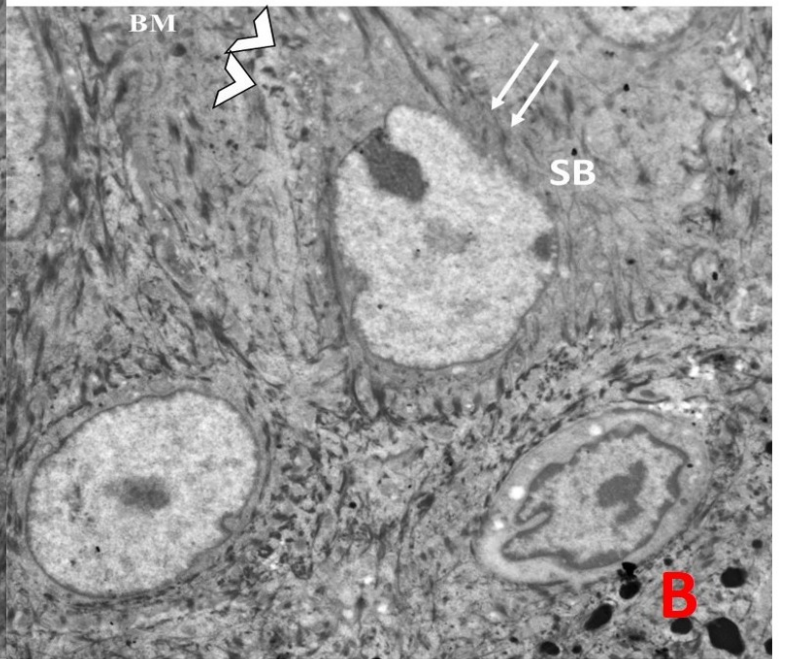

3.tif
Print Mag: 8400x @ 211 mm
TEM Mode: Imaging

2 microns
HV=80.0kV
Direct Mag: 4000x



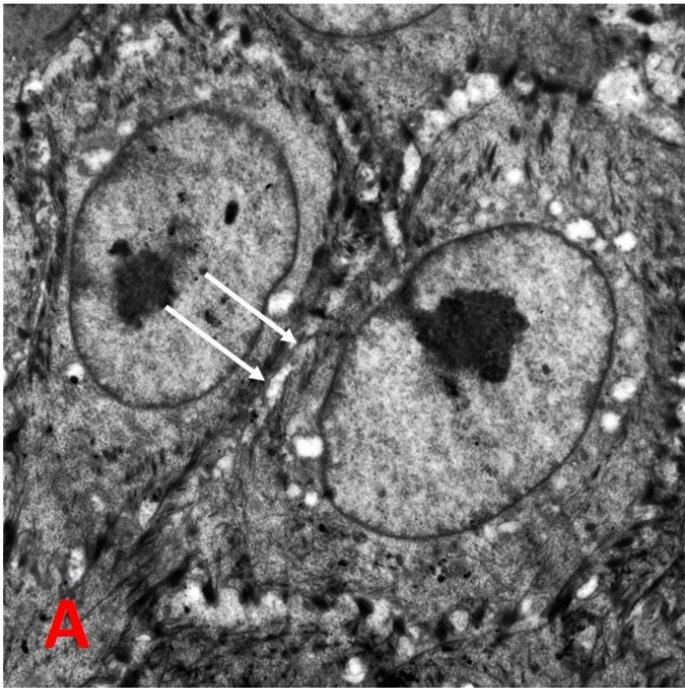

11.tif
Print Mag: 10500x @ 211 mm
TEM Mode: Imaging

2 microns
HV=80.0kV
Direct Mag: 5000x



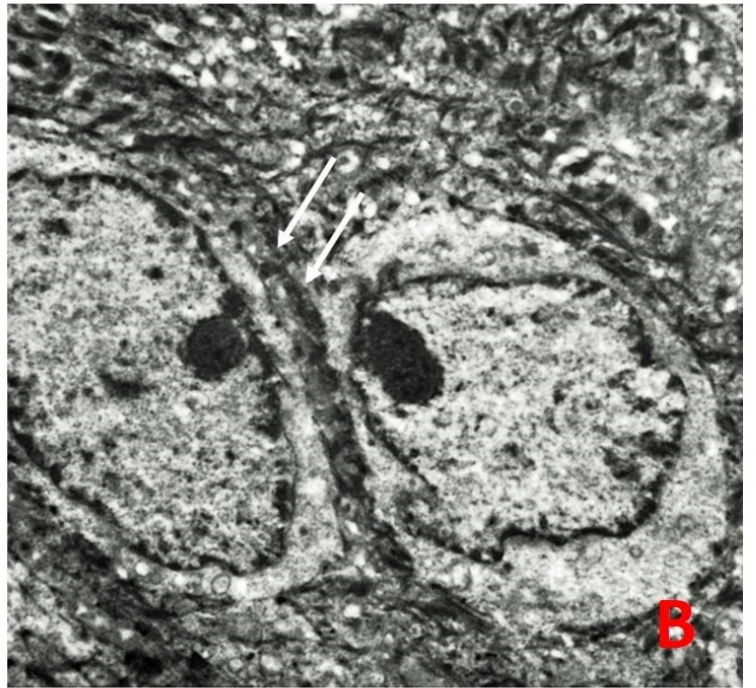

12.tif
Print Mag: 10500x @ 211 mm
TEM Mode: Imaging

2 microns
HV=80.0kV
Direct Mag: 5000x



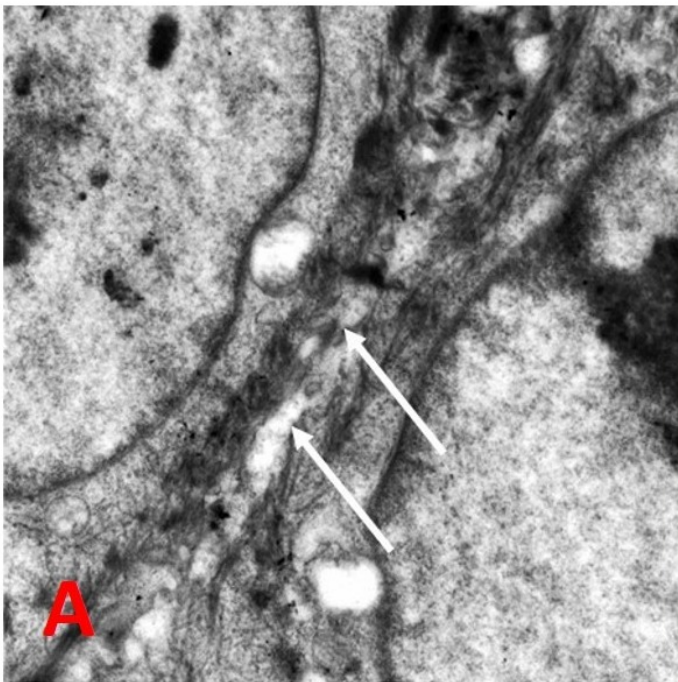

12.tif
Print Mag: 25200x @ 211 mm
TEM Mode: Imaging

500 nm
HV=80.0kV
Direct Mag: 12000x



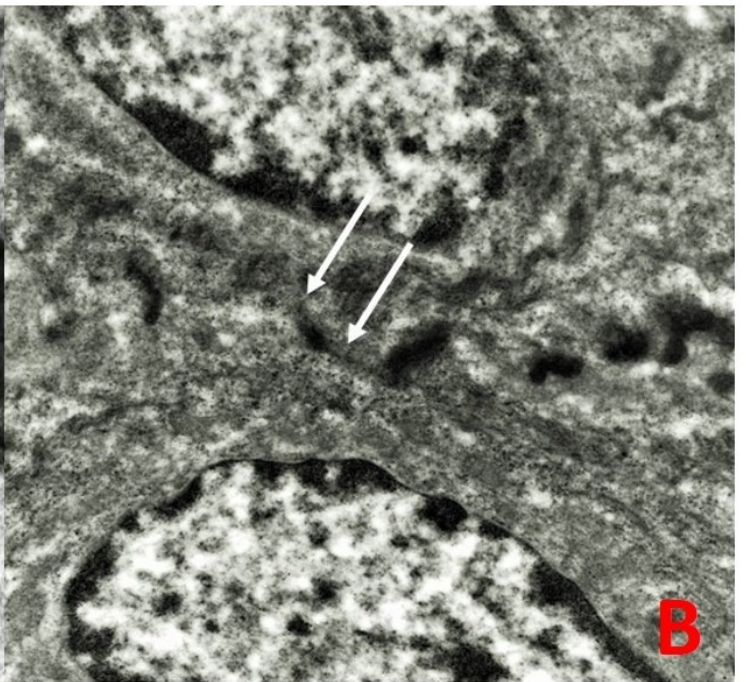

8.tif
Print Mag: 25200x @ 211 mm
TEM Mode: Imaging

500 nm
HV=80.0kV
Direct Mag: 12000x

Mean thickness of the epidermis in micrometer



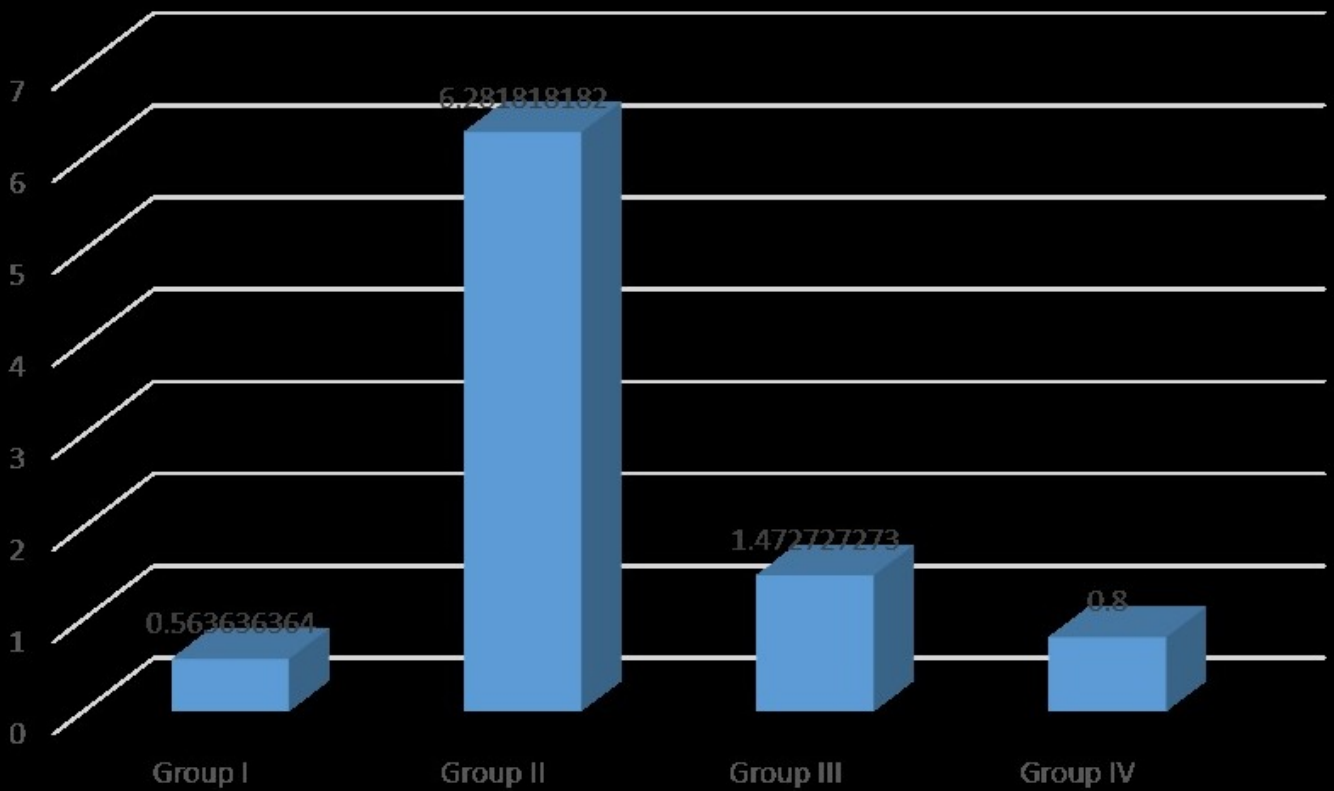

Mean blood vessels count



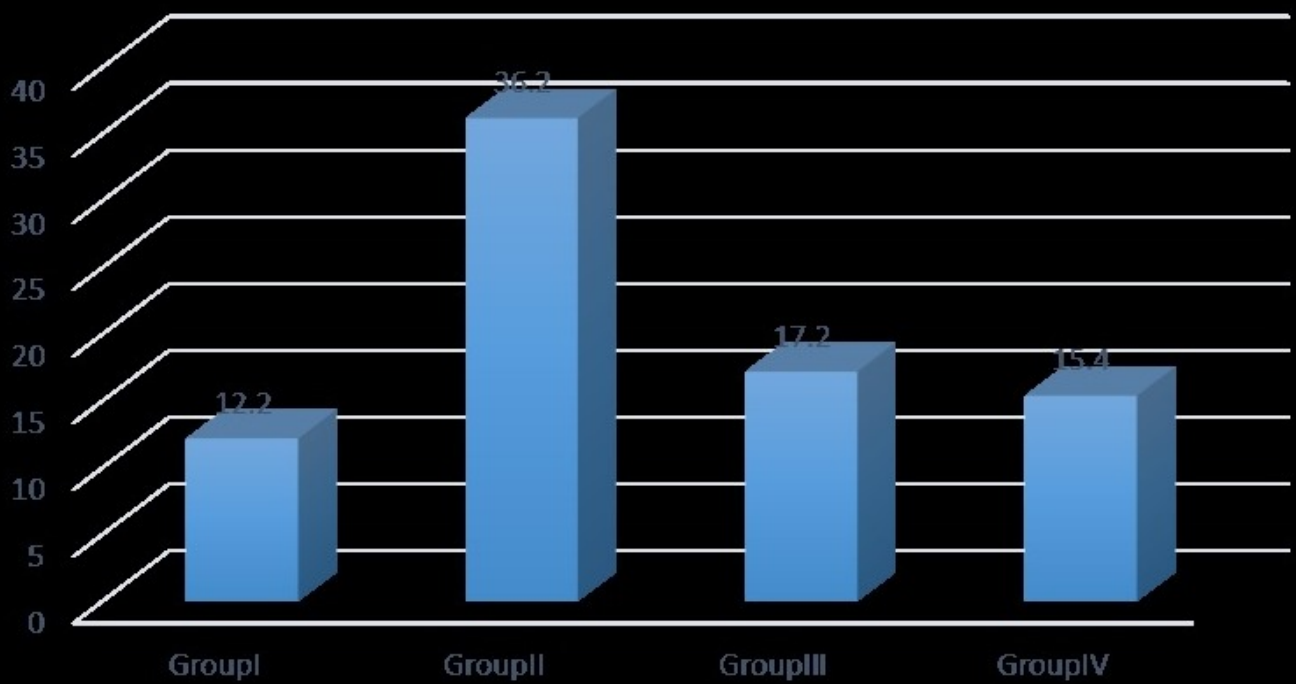

Mean inflammatory cells count

