

# Cone beam computed tomography in the diagnosis of Stafne bone cavity: Report of seven cases and review of the open-access literature.

5	
6	Authors:
7	Dive B MD, DDS <sup>1</sup> ,
8	Aps J DDS, MSc, MSc, PhD, Prof <sup>2</sup> ,
9	Hulyev D, DDS <sup>3</sup> ,
10	Gurniak A, DDS <sup>4</sup> ,
11	Klein-Dębek E, DDS, PhD⁵,
12	Beyls H, DDS <sup>6</sup> ,
13	Hebda A, MS <sup>7</sup> ,
14	Olszewski R DDS, MD, PhD, DrSc, Prof <sup>1;7,*</sup>
15	

16 Affiliations:

1

2

3

- <sup>1</sup> Department of Oral and maxillofacial surgery, Cliniques universitaires saint Luc,
- 18 UCLouvain, Brussels, Belgium
- 19 <sup>2</sup> Artevelde University of Applied Sciences, Ghent, Belgium
- 20 <sup>3</sup> Cabinet Huljev & Joué, Namur, Belgium
- 21 <sup>4</sup> Diagdent, Warszawa, Poland

	2 [Nemesis] Titre de l'article (PUL-En-tête paire)
22	<sup>5</sup> PANORAMIK Centrum Diagnostyczne w Warszawie, ul. Świętokrzyska 18,
23	Warszawa, Poland
24	<sup>6</sup> Private dental practice, Langemark, Belgium
25	<sup>7</sup> Oral and maxillofacial surgery research Lab (OMFS Lab), NMSK, Institut de re-
26	cherche expérimentale et clinique (IREC), UCLouvain, Brussels, Belgium
27	Corresponding author: Pr R. Olszewski, Department of Oral and maxillofacial
28	surgery, Cliniques universitaires saint Luc, OMFS LAB, NMSK, IREC,
29	UCLouvain, Brussels, Belgium, phone+3227645718; fax: +3227645876; ORCID
30	iD:orcid.org/0000-0002-2211-7731
31	
32	Disclaimer: the views expressed in the submitted article are our own and not an
33	official position of the institution or funder.
34	
35	
36	
37	
38	
39	
40	
41	
42	
43	
44	
45	
46	
47	
48	
49	
50	
51	
52	
53	
54	
55	
56	
57	
58	
59	
60	
61	
62	
63	

## Abstract

Stafne bone cavity (SBC) is a rare entity to find on panoramic radiography and on cone beam computed tomography. We reviewed in a systematic way the open-access literature from PubMed and DOAJ. We also proposed a new methodology consisting of collaboration with private practitioners, application of participative science approach, and open science practices, and using social media tool to obtain and describe seven different cases of SBC. We finally propose a new matrix table for classification of anatomical types of SBC already described and those yet to be described in open-access literature.

> Keywords: stafne defect, stafne bone cavity, CBCT, open-access, anatomical variation

#### 104 Introduction

4

105Stafne bone cavity (SBC) or Stafne bone defect [1] represents a non-frequent106anatomical finding, which can be found on mandibular cone beam computed107tomography (CBCT), and panoramic radiographs. Correct identification of the108"lesion" is essential as it does not require any treatment. Incorrect diagnosis may109lead to unnecessary additional radiographic assessment and/or surgical procedures110[2].

Stafne bone cavity (SBC) was first described by Stafne [1] in 1942. He reported 35 111 112 asymptomatic and unilocular radiolucencies located in the posterior region of the mandible, between the mandibular angle and the third molar, slightly above the 113 114 mandibular base and inferior to the mandibular canal [1]. Some authors consider this entity as a pseudocyst in the absence of a real cavity in mandibular bone with no 115 116 epithelial lining found histologically [3]. Anatomically, SBC looks like a well-117 defined defect appearing round or ovoid on the lingual side of the mandible [4-8]. 118 To describe this entity, many other names have been given including lingual mandibular bone depression, static bone cyst, Stafne bone cavity (SBC), aberrant or 119 ectopic salivary gland, static/latent or idiopathic defect, mandibular salivary gland 120 inclusion, lingual mandibular bone depression [5, 9]. Nowadays, pathogenesis is still 121 unclear and may explain etymological difficulties [4, 5, 10]. Stafne suggested that 122 the cavity could be the result of a failure of ossification in an area initially 123 124 constituted by cartilaginous tissue, and be considered as congenital defect due to a 125 defect in osteogenesis [1]. However, the most widely accepted hypothesis is that 126 these cavities develop as a result of a localized pressure atrophy of the lingual 127 surface of the mandible from the adjacent salivary gland (involving submandibular, sublingual or parotid gland) [3, 9]. Sublingual glands are supposed to be related to 128 anterior type of SBC which is situated above the insertion of mylohyoid muscle [3, 129 8]. Submandibular glands are related to the posterior type of SBC [3, 8], and parotid 130 gland may be responsible of SBC in the ascending ramus of the mandible [3]. This 131 132 hypothesis is based on findings reported after surgical exploration and on CT analysis of soft-tissue images [11]. Fat tissue, lymph nodes, vessels, and vascular 133 134 lesions [9], conjunctive tissues could be also found in SBC [9, 11].

SBC are mostly observed in male patients with a predominance of patients
diagnosed between 40 and 70 years-old [6-8]. In a retrospective study performed by
Sisman and al. [9] on 34.221 patients, a prevalence of 0.08 % has been found with a
preferential localization in the lingual molar area [6, 8, 9]. In addition to this most
frequently described posterior type, we may also notice the onset of SBC in the
premolar region above the insertion of mylohyoid muscle (anterior type), and in the
ascending ramus of the mandible (mandibular ramus type) [4, 8].

The differential diagnosis of SBC involves odontogenic cystic lesions,
ameloblastoma, fibrous dysplasia, vascular malformations, giant cell granuloma,
odontogenic keratocyst, aneurysmalbone cyst, eosinophilic granuloma, benign
salivary gland tumours, neurogenic tumours, myxoma, multiple myeloma, and
metastatic diseases [6].

147 In general, SBC are found incidentally on routine panoramic radiography in

148	patients who usually do not present clinical symptoms [4, 5, 7, 10, 11]. The cortical
149	outline of the bone appears thicker than that of odontogenic cysts [5]. The lesion is
150	distributed evenly on both mandibular sides, with a mean supra-centimetric size [4,
151	5]. The most common presentation is unilocular even if multilocular, double
152	unilocular, bilocular or bilateral localization can also occur [4-6, 8, 10]. SBC was
153	shown to be an anatomical rather than a pathological condition, therefore it does not
154	require any therapeutic or surgical treatment [7, 8]. A radiological follow-up is
155	usually performed to ensure the static aspect of the lesion throughout time, and
156	scarcely surgical exploration or biopsy were performed when the diagnosis was
157	uncertain or the case was atypical [4, 5]. The CBCT and MRI [6-8] or CBCT and
158	sialography [6, 8] were also proposed to help in diagnosis in some doubtful cases
159	[6].
160	
161	The aim of this review was to assess the medical literature based only on open

161111111111111111111111111162access articles related to this topic, using only two databases, Pubmed and Directory163of Open access journals (DOAJ), while working from home, in order to mimic the164same situation as a private practitioner would be searching for contributive165information and for CBCT reference images on SBC [12, 13]. Our aim was also to166describe seven different SBC cases from our University clinics and from private167practitioners, and to propose a matrix table for classification of SBC anatomical168types already described and those yet to be described.169

#### 170 Material and methods

Only free full-text articles published about CBCT being used for SBC diagnosis
were included in the PubMed search. Articles about SBC without the use of CBCT,
and articles without open-access were excluded. Searches were carried out for
articles in English and in French, and performed by only one author on 22.02.2021.

175	
176	The search equation on PubMed was performed in three steps:
177	1,stafne,,,"""stafne""[All Fields] OR ""stafnes""[All Fields]",263,14:01:56
178	2,stafne,,Free full text,"(""stafne""[All Fields] OR ""stafne s""[All Fields]) AND
179	(ffrft[Filter])",64,14:02:02
180	3,stafne CBCT,,Free full text,"((""stafne""[All Fields] OR ""stafne s""[All Fields])
181	AND ""CBCT""[All Fields]) AND (ffrft[Filter])",6,14:02:22
182	
183	Six articles corresponded to our inclusion and exclusion criteria [3-5, 9, 1113].
184	For DOAJ the words "stafne" and "CBCT" were selected which resulted in 5
185	articles, using the same inclusion and exclusion criteria as for PubMed database. The
186	same author performed the search on 23.04.2021. This resulted in an additional 5
187	articles that could be included in the review [6-8, 10, 14]. Subsequently, 11 articles
188	were included in the final review on SBC and CBCT.

189 As only 2 cases of SBC on CBCT were found from our University clinic database, a 190 call was made to increase the number of clinical cases, by using social media chan-191 nels (Nemesis group Facebook webpage https://www.facebook.com/groups/562474671044861). This group is opened mainly 192 to dentists from private practice who are interested in publications in Nemesis 193 journal(https://ojs.uclouvain.be/index.php/nemesis/issue/archive). Five more 194 clinical cases were received as a reply to the call [13]. 195

### Clinical cases description

Patient n°1 (male, 49 years-old): unilocular posterior type on the left side of the mandible (Figure 1). The dimensions of the SBC were: mesiodistal 9.3mm, buccolingual 4.8mm, and cranio-caudal 10.6mm. The total volume was 473.18mm<sup>3</sup>.

200

201 202

203

204

205

206 207

208

209

210

211

196

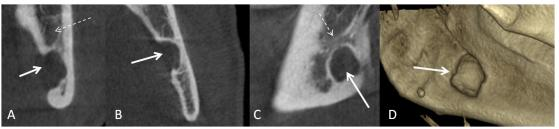

Fig. 1. 2D CBCT reconstruction of a SBC on the left-hand side of the mandible. Fat arrow is showing the SBC and the thin dashed arrow indicates the inferior alveolar nerve. A. Coronal view. B. Axial view. C. Sagittal view. 3D reconstruction.

Patient n°2 (female, 82 years-old): unilocular ascending ramus type on the right lingual side of the mandible (Figures 2, 3). The dimensions of the SBC were: mesiodistal 4.8mm, buccolingual 1.6mm, and cranio-caudal 3.9mm. The total volume was 29.95mm<sup>3</sup>.

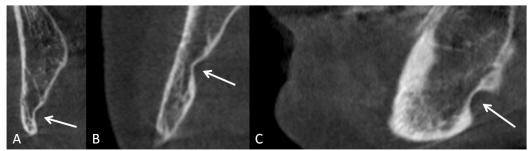

Fig. 2. 2D CBCT reconstruction of a SBC (fat arrows) on the right-hand side of the mandible. A. Coronal view. B. Axial view. C. Sagittal view.

214 215

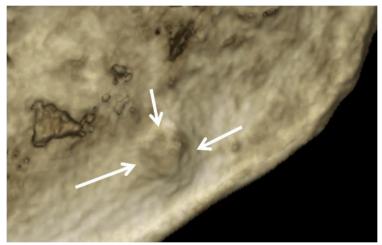

Fig. 3. 3D CBCT reconstruction of the SBC shown in figure 2.

Patient  $n^{\circ}3$  (male, 64 years-old): bilocular posterior type on the right lingual side of the mandible (Figures 4, 5). The dimensions of the SBC were: mesiodistal 15.8mm, buccolingual 3.8mm, and cranio-caudal 8.6mm. The total volume was 516.3mm<sup>3</sup>.

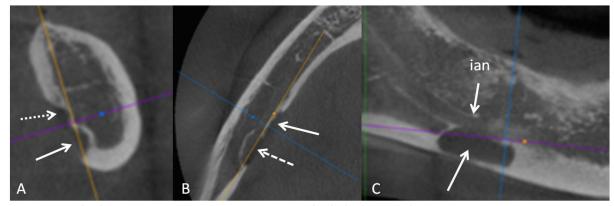

Fig. 4. 2D CBCT reconstruction of a bilocular SBC (fat arrows) on the right-hand side of the mandible. A. Coronal view: Arrow: lower compartment of the SBC. Dotted arrow: upper compartment of the SBC. B. Axial view: Arrow: anterior compartment of the SBC. Dashed arrow: posterior compartment of the SBC. C. Sagittal view. Arrow: SBC. ian: inferior alveolar nerve canal.

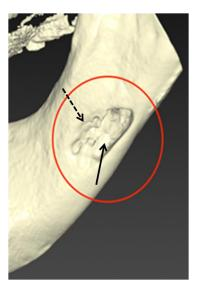

**Fig. 5. 3D CBCT reconstruction of the bilocular SBC shown in figure 4.** Arrow: lower compartment of the SBC. Dashed arrow: upper compartment of the SBC.

Patient n°4 (male, 55 years-old): unilocular posterior type on the right lingual side of the mandible (Figures 6, 7). The dimensions of the SBC were: mesiodistal 10.2mm, buccolingual 4.6mm, and cranio-caudal 6.4mm. The total volume was 300.28mm<sup>3</sup>.

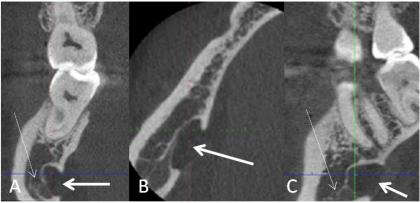

Fig. 6. 2D CBCT reconstruction of a unilocular posterior SBC (fat arrows) on the right-hand side of the mandible. Fat arrow is showing the SBC and the thin dashed arrow indicates the inferior alveolar nerve. A. Coronal view. B. Axial view. C. Sagittal view.

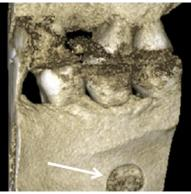

Fig. 7. 3D CBCT reconstruction of a unilocular posterior SBC shown in figure 6 (cropped image).

Patient n°5 (male, 61 years-old) unilocular lateral type on the right lingual side of the mandible (Figures 8-10).

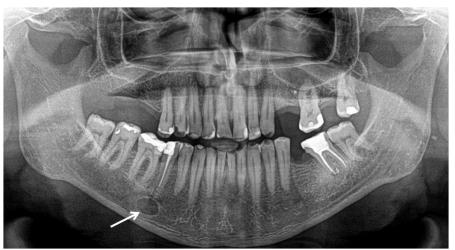

Fig. 8. Panoramic radiography. Arrow: possible diagnosis of SBC on the right side of the mandible.

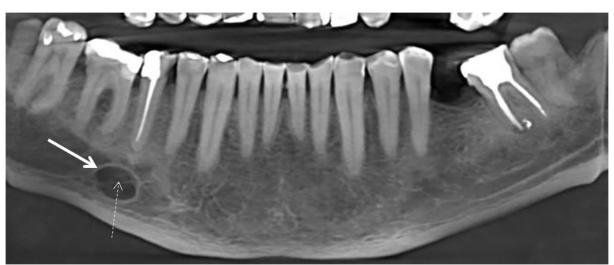

**Fig. 9. 2D CBCT pseudopanoramic reconstruction.** Arrow: well defined cavity apical to teeth roots. Dashed thin arrow: inferior edge of the right inferior alveolar nerve canal is superimposed on the image of the cavity.

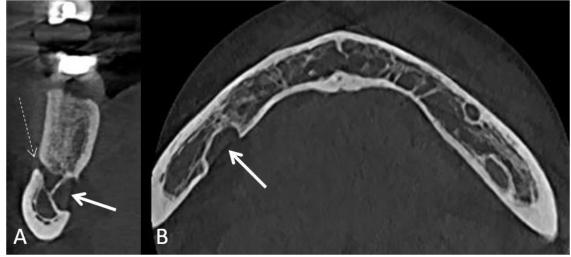

Fig. 10. 2D CBCT reconstruction of a unilocular lateral SBC (fat arrows) on the right-hand side of the mandible. A. Coronal view. Thin arrow: right mental foramen. B. Axial view.

273	Patient n°6 (male, 53 years-old) unilocular, mandibular angle SBC on the right
274	lingual side of the mandible (Figures 11, 12). The dimensions of the SBC we
275	mesiodistal 10.1mm, and the buccolingual length of 7.7mm.

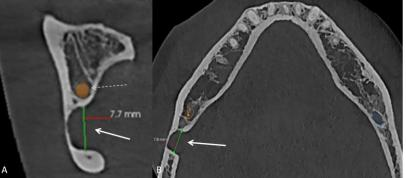

Fig. 11. 2D CBCT reconstruction of deep, unilocular, mandibular angle SBC (fat arrows) on the right-hand side of the mandible. A. Coronal view. Thin dashed arrow: right inferior alveolar nerve canal. B. Axial view.

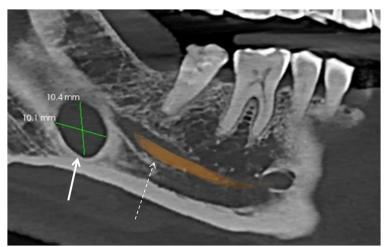

Fig. 12. 2D multi-reformatted sagittal reconstruction. Arrow: ovoid SBC in the area posterior to the dental arch; and below the inferior alveolar nerve canal (thin dashed arrow).

SBC were:

Patient n°7 (male, 43 years-old) unilocular lateral SBC on the left lingual side of the mandible (Figures 13-17). The dimensions of the SBC were: mesiodistal 13.2mm, buccolingual 8.4mm, and cranio-caudal 12.8mm. The total volume was 1419.26mm<sup>3</sup>.

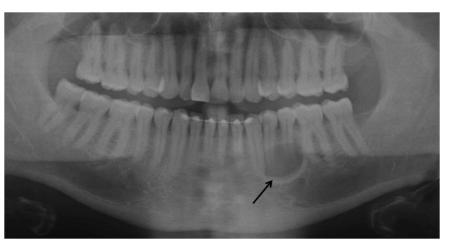

Fig. 13. Panoramic radiography. Arrow: Unilocular radiolucency around the roots of teeth 34 and 35.

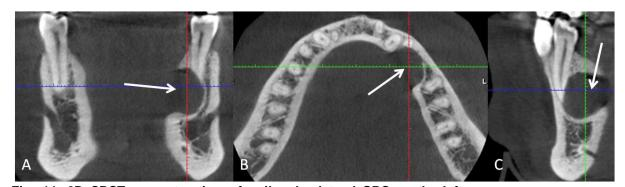

Fig. 14. 2D CBCT reconstruction of unilocular lateral SBC on the lefthand side of the mandible (fat arrows). A. Coronal view. Shape modification of the apex of the tooth 35 (vital) in relation with SBC. B. Axial view. C. Sagittal view. No shape modification of the apex of tooth 34 (vital).

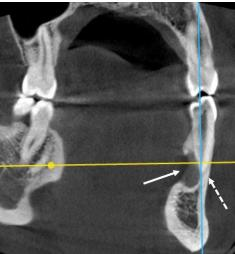

Fig. 15. 2D CBCT reconstruction of unilocular lateral SBC on the lefthand side of the mandible (fat arrow). Coronal view. Dashed arrow: intact
apex of tooth 34 (tooth vital without decay).

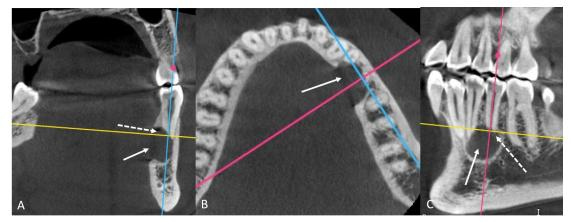

312 313 314

Fig. 16. 2D CBCT reconstruction of unilocular lateral SBC on the lefthand side of the mandible (fat arrow). A. Coronal view. Dotted arrow: modified shape of the apex of the tooth 35. B. Axial view. C. Sagittal view. Dashed arrow: modified shape of the apex of tooth 35 in relation with the SBC.

317 318

315

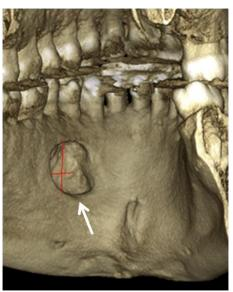

Fig. 17. 3D CBCT reconstruction of the unilocular SBC shown in figures 14-16.

## 322 Discussion

319

320 321

323 SBC is a rare entity to find on panoramic radiography and on CBCT [8, 9, 12]. 324 Vaezi et al. found 10 SBC from 5000 CBCT and their article contains only 2 clinical 325 illustrated cases of SBC on CBCT [8]. Sisman et al. reviewed panoramic 326 radiographs from 34,221 patients, and found only 6 SBC with their article providing 327 with only one case of SCB on CBCT [9]. Adisen reviewed panoramic radiographs 328 from 16,782 patients, and found 14 cases of SBC [14]. However, Adisen et al., [14] 329 shows only 3D CBCT reconstruction of three types of SBC in relation with the 330 inferior alveolar nerve, and without any other clinical illustration [14]. 331

332 Our case series resulted from new methodology consisting of collaboration with 333 private practitioners, application of participative science approach and open science 334 practices. Sharing and collaborating from the early stages of the research is essential 335 for open science. This is why the invitation to participate and share images was 336 posted on Nemesis Facebook group, and not through traditional academic channels. 337 This call to manifest the interest allows reaching dentists from private practice, who 338 shared their unique SBC cases with us. We were able to harvest in a very short time 339 an important additional set of seven SBC cases. 340

In our series, the patient age ranged from 43 to 82 years-old with a mean age of 58
years-old. It corresponds to the range from 40 to 70 years-old already reported in the
open-access literature [6-8]. Our sample consisted of 85.7% male patients, which is

344 345 346 347 348	almost identical to the 85% mentioned by Sisman and al. [9]. Our volume measure- ments of 5 SBC ranged between 29.95mm <sup>3</sup> and 1419.26mm <sup>3</sup> (mean: 547.79mm <sup>3</sup> ) which was greater than what the study by Adisen reported (14 SBC ranging between 160 mm3 and 520 mm3 (mean: 361.7 mm <sup>3</sup> )) [14].
348 349 350 351 352 353 354 355 356 357 358	Different types of classifications of SBC were already proposed. Ariji classification of SBC initially based on CT scan, and reported by Unsal et al., [6] and Vaezi et al. [8] describes 3 types of buccolingual extension of the SBC. Moreover, the latter described SBC by: 1) the shape of SBC: unilocular, bilocular or multilocular shape; 2) the laterality: unilateral or bilateral; and 3) the location: anterior type-below the premolars, and posterior type-below the molars and behind the molars. Adisen et al. proposed a classification based on the relationship with the inferior alveolar nerve (ian) with 3 types: 1) SBC below the ian; 2) SBC above ian; 3) ian going through SBC [14].
359 360 361 362 363 364 365 366 367 368 369 370	Looking at our cases and the cases collected from open-access literature it is possible to add some modifications to these existing classifications. The Type I of Ariji [6, 8] with SBC that are not extending to the buccal cortical plate corresponds to a large range of possible concavities of the mandible with the SBC being very superficial, and close to the lingual cortical plate to being much deeper concavities. We, therefore propose to add a superficial type: a superficial concavity close to the lingual cortical plate. For the relationship with the ian we propose to add two other types: 1) SBC lateral to ian, and 2) SBC outside of the ian area. Regarding their location we suggest 5 types of location in relation with the dental arch, and with the mandibular anatomy: 1) anterior: between the canines; 2) lateral: from canines to second premolar, 3) posterior: first molar to third molar, 4) mandibular angle, posterior of the third molar, 5) ascending ramus.
371 372 373 374	A modification of the root shape in close relationship with the SBC was noticed in one case of our series and in one figure from Asgary et al [3]. We suggest therefore to add the relationship between SBC and teeth roots as part of classification (Table
375 376 377 378 379 380 381 382 383 384 385 386 386 387	1). Reported clinical cases of SBC do not systematically use classifications described above. Moreover, anatomical description itself or the use of only one classification at a time such as the relation with ian or the buccolingual extension of the cavity cannot encompass all the existing types or types still to be discovered. Therefore, we propose a matrix table with a proposal of multiple types of classification applied the clinical case of SBC in the same time. One clinical case can belong to different boxes in the matrix table. This table could be further completed. Other authors could add more types in the same classification or add new classification below the existing ones. As in the periodic table of Mendeleyev there were initially some empty boxes waiting to be completed. Analogically we are leaving empty spaces that could be completed and further published in the open- access. Bilateral cases can show a different presentation on each side, and are to be

added separately to this matrix table. The content of present matrix table is based only on descriptions of SBC in open-access literature, and from authors' interpretation of figures and illustrations in open-access selected articles.

390 391 392

388

389

## Table 1. Matrix table for classification of SBC on CBCT.

	Anterior	Lateral	Posterior	Mandibular	Ascending
	(teeth 33 to 43)	(teeth 33 to 35 and/or 43 to 45)	(teeth 36 to 38 and/or 46 to 48)	angle	ramus
Shape	-	·			
Unilocular	1 case, [15]	1 case [3], patient n°5, patient n°7	1 case [5], 1 case [8], case n°1 [4], case n°2 [4] patient n°1, patient n°4	1 case [5], 1 case [7], patient n°6	patient n°2
Bilocular			1 case [10], patient n°3		
Multilocular			1 case [6], 1 case [11]	1 case [8]	
Laterality					•
Unilateral	1 case [15]	1 case [3], patientn°5, patientn°7,	1 case [6], 1 case [5], 1 case [8], 1 case [10], 1 case [11], case n°1 [4], case n°2 [4], patient n°1, patient n°3, patient n°4	1 case [5], 1 case [7], 1 case [9], patientn°6	patient n°2
Bilateral			•		
Depth (adapted from Airiji [6, 8])					
Type 1 superficial	1 case [15]				patient n°2
Type 2: not extend to buccal cortical plate (Type I of Airiji) [6, 8]		1 case [3], patient n°5, patient n°7,	1 case [8], case n°1 [4], case n°2 [4], patient n°1, patient n°3, patient n°4	1 case [9]	
Type 3: extend to buccal cortical plate (Type II of			1 case [5], 1 case [10]	1 case [5], 1 case [7], patientn°6	

Airiji) [6, 8]					
Type 4:			1 case [6],		
extend			1 case [11]		
beyond			1 0000 [11]		
buccal					
cortical plate					
(Type III of					
Airiji) [6, 8]					
Relationship					
with IAN					
(modified					
from Adisen					
et al, [14])		1	4 [0]	4 [6]	
Type 1: SBC			1 case [6],	1 case [5],	
below ian [14]			1 case [8],	1 case [7],	
			case n°1 [4],	1 case [9],	
			patient n°1,	patient n°6	
			patient n°3		
Type 2: SBC		1 case [3],	patient n°4		
lateral to ian		patient n°5			
Type 3: SBC		patient n°7			
above ian					
[14]					
Type 4: SBC			1 case [10]		
above and					
below ian					
Type 5: ian			1 case [5],		
inside SBC			1 case [11],		
[14]			case n°2[4]		
Type 6: SBC	1 case				patient n°2
outside ian	[15]				r
area	[]				
Relationship					
with dental					
roots					
No	1 case	patient n°5	case n°1 [4],	1 case [5],	patient n°2
involvement	[15]		case n°2 [4],	1 case [7],	20000002
			1 case [5],	1 case [9],	
			1 case [6],	patient n°6	
			1 case [8],		
			1 case [0],		
			1 case [10],		
			patient n°1, patient n°3,		
			patient n°4		
		1 [0]	patientn 4		
Root(s)		1 case [3],			
shape		patient n°7			
modification					
(tooth vital)		1			

393 394 395 396 397 398 399 400 401	Looking at Table 1, the anterior and the ascending ramus locations are the most unusual location presentations. Bilocular and multilocular cases are rare and it appears that bilateral cases were not yet described in open-access literature. The most frequent description is a posterior, unilateral SBC not extending to the buccal cortical plate, below the ian, and without involvement with teeth roots (Table 1). This article could be re-published in versioning if more cases are transmitted. The aim is to share annotated images in the open-access way, allowing all dentists to
402	have access to the scientific literature not hidden behind paywalls. Scientific
403	publications can origin from the private practice and universities open collaboration.
404	This is a way of using collective intelligence and a wealth of data bases for the profit
405	of the whole community.
406	
407	• Acknowledgements: none
408	• Funding sources statement: This study did not receive any funding
409	• Competing interests: Professor R. Olszewski is Editor-in-Chief of NEMESIS.
410	Professor J. Aps is member of Editorial Board of NEMESIS. All other
411	authors declare no conflicts of interest.
412	• Ethical approval: We obtained the approval from our University and Hospital
413	Ethical committee for this study (B403/2019/03DEC/542).
414	• <b>Informed consent</b> : written consent was obtained for the patient n°3. Patients
415	n°1 and 2 were exempted from the informed consent according to the ethical
416	committee approval. There was no need for informed consent for patients n°4-7
417	as all the images are anonymized, and no private data were provided allowing
418	the patient's identification.
	<b>T</b>

## 419 **Authors contribution**:

Author	Contributor role
Dive Benoit	Writing original draft preparation, Writing review and editing
Aps Johan	Data curation, Validation, Writing review and editing
Huljev David	Data curation, Validation, Writing review and editing

Gurniak Anna	Data curation, Validation, Writing review and editing
Klein-Dębek Emilia	Data curation, Validation, Writing review and editing
Beyls Hilde	Data curation, Validation, Writing review and editing
Hebda Aleksandra	Methodology, Validation, Writing original draft preparation, Writing review and editing
Olszewski Raphael	Conceptualization, Investigation, Methodology, Data curation, Resources, Validation, Writing original draft preparation, Supervision, Writing review and editing

420

421

425

428

432

## 422 **References**

423 1. Stafne EC. Bone cavities situated near the angle of the mandible. JADA424 1942;29:1969-1972.

426 2. Aps JKM, Koelmeyer N, Yaqub C. Stafne' bone cyst revisited and renamed: the
427 benign mandibular concavity. Dentomaxillofac Radiol 2020:49:20190475.

3. Asgary S, Emadi N. Cone-beam computed tomography analysis of lingual
mandibular bone depression in the premolar region: A case report. Clin Case Rep
2020;8:523-526.

4. Venkatesh E. Stafne bone cavity and cone-beam computed tomography: a report
of two cases. J Korean Assoc Oral Maxillofac Surg 2015;41:145-148.

436 5. Münevveroğlu AP, Aydın KC. Stafne bone defect: report of two cases. Case Rep
437 Dent 2012;2012:654839.
438

439 440 441 442	6. Unsal G, Karapınar G, Ozcan I, Birke Koca R, Olgaç V, Orhan K. Stafne bone cavity with expansion at posterior mandible: A case report and review of the literature. Oral and MaxillofacialSurgery Cases 2020;6:100132.
442 443 444 445	7. Aydin U, Oguz Y. Stafne bone cavity incidentally "Twice" diagnosed on panoramic radiographs. J Oral Maxillofac Radiol 2014;2:26-29.
446 447 448	8. Vaezi T, Razmara F, Khajavi A, Hoseini Zarch SH. Radiographic evaluation of Stafne bone cyst in patients referred to a radiology center in Mashhad, Iran: A 3-year survey. J Craniomax Res 2018;5:43-49.
449 450 451 452	9. Sisman Y, Miloglu O, Sekerci AE, Yilmaz AB, Demirtas O, Tokmak TT. Radiographic evaluation on prevalence of Stafne bone defect: a study from two centres in Turkey. Dentomaxillofac Radiol2012;41:152-158.
453 454 455 456 457	10. Imanimoghaddam M, Darijani M, Keshavarzi M. Bilocular Stafne bone defect above and below the inferior alveolar canal assessed by Cone Beam Computed Tomography: A case report. Journal of Dental Materials and Technique 2015;4:127- 132.
458 459 460 461	11. Li B, Long X, Cheng Y, Wang S. Cone beam CT sialography of Stafne bone cavity. Dentomaxillofac Radiol. 2011;40:519-523.
462 463 464	12. Olszewski R, Hebda A. Accessibility to the knowledge on anatomical variations from dentomaxillofacialCBCT. Nemesis 2020;10:1-19.
465 466 467 468	13. Hebda A, Theys S, de Roissart J, Perez E, Olszewski R. Contribution of dental private practitioners to publications on anatomical variations using cone beam computed tomography. Nemesis 2020;14:1-54.
469 470 471 472	14. Adisen MZ, Yilmaz S, Misirlioglu M, Atil F. Evaluation of volumetric measurements on CBCT images using stafne bone cavities as an example. Med Oral Patol Oral Cir Bucal 2015;20:e580-586.
472 473 474 475 476 477	15. Shokri A, Baharvand M, Mortazavi H. Is cone-beam computed tomography diagnostic for anterior Stafne bone cyst: Report of a rare case. Dent Hypotheses 2015;6:31-33.