

1 Title: Finite element analysis of changes in tensile strain by airsoft gun impact on eye and
2 deformation rate in eyes of various axial lengths
3
4 Name of authors: Rie Takahashi, Kanno Okamura, Tomoko Tsukahara-Kawamura,
5 Kazuhiro Harada, Yusuke Saeki, Hiroaki Ozaki, Eiichi Uchio
6
7 Affiliations of authors: Department of Ophthalmology, Fukuoka University School of
8 Medicine, Fukuoka, Japan

9 Abstract

10

11 Purpose: We have carried out three-dimensional finite element analysis (FEA) to
12 determine the physical and mechanical response in several ocular injuries. We applied
13 this FEA model to evaluate an airsoft gun impact on an eye and the deformation rate of
14 eyes of various axial lengths at various velocities.

15 Methods: This study was carried out on a human eye model using a FEA program created
16 by Nihon, ESI Group. The airsoft gun pellet was set to impact the eye at initial velocities
17 of 45, 60 and 75 m/s with the addition of variation in axial length of 20 mm (hyperopia),
18 22 mm (emmetropia), 24 mm (myopia) and 26 mm (high myopia). Deformation of the
19 eye was calculated as the decrease rate of the volume of the eyeball and the decrease rate
20 of the axial length.

21 Results: In all emmetropic cases, the cornea reached its strain threshold during the impact,
22 and scleral strain showed a patchy strength distribution in the simulation. The deformation
23 was most evident in the anterior segment, while deformation of the posterior segment was
24 less. The decrease rate of the volume of the eyeball and decrease rate of the axial length
25 were highest in the hyperopic eye, followed by the emmetropic eye and myopic eye, and
26 the high myopic eye showed the lowest decrease rates among the four axial lengths in all

27 impact velocity simulations.

28 Conclusions: These results suggest that hyperopic eyes are most susceptible to
29 deformation by an airsoft gun impact compared with other axial length eye models in this
30 simulation. The considerable deformation by an airsoft gun impact shown in this study
31 might indicate the necessity of ocular protection to avoid permanent eye injury. FEA using
32 a human eyeball model might be a useful method to analyze and predict the mechanical
33 features of ocular injury by an airsoft gun.

34 Key Words

35 airsoft gun; finite element analysis; globe; cornea; rupture; deformation

36

37 Running header: Finite element analysis of airsoft gun impact on eye and deformation

38 rate

39

40 Corresponding author: Eiichi Uchio, MD, PhD, Department of Ophthalmology, Fukuoka

41 University School of Medicine, 7-45-1 Nanakuma, Jonan-ku, Fukuoka 814-0180, Japan,

42 Phone: +81 92 801 1011, Fax +81 92 865 4445, E-mail: euchio@fukuoka-u.ac.jp

43 Introduction

44

45 Airsoft guns are commonly referred to as BB guns or pellet guns, as they also launch
46 spherical projectiles (typically through a smoothbore barrel). Common airsoft gun bullets
47 are 6 mm in diameter (0.24 inch) and are generally made of plastic or other non-metallic
48 materials specifically designed to impart low target damage. Using a BB shot, the
49 effective flight range and maximum speed of a metal bullet with this gun are two times
50 higher than those of plastic bullets with other airsoft guns.¹ BB guns can cause several
51 kinds of ocular injuries in not only the anterior segment but also the posterior segment,
52 including chorioretinitis sclopetaria, intraocular foreign body (IOFB), perforating injury
53 or even rupture, which frequently lead to enucleation (27–93%).²⁻⁶ These characteristics
54 have made this gun potentially vision threatening. Airsoft gun impact can result in severe
55 ocular damage, significant loss of vision, and, in extreme cases, complete loss of the eye.⁷
56 Most injuries require immediate emergency surgery and numerous follow-up surgeries.
57 It is well known that airsoft gun ocular injury is a frequent cause of blunt ocular trauma
58 in children.⁸⁻¹⁰ Ocular injuries caused by airsoft guns including BB guns have been widely
59 reported in the literature recently,^{1-6,8-10} but there are only a few studies evaluating the
60 clinicopathological mechanism of airsoft gun ocular injuries. Two studies have been

61 reported; one evaluated different projectiles in matched experimental eye impact
62 simulations,¹¹ and one performed numerical modeling of paintball impact ocular
63 trauma.¹²

64 Therefore, we planned to study the kinetic phenomenon of airsoft gun impact on a human
65 eye using a simulation method which was applied to our previous several studies.¹³⁻¹⁷ If
66 we are able to reproduce the kinetic phenomena including intraocular deformation caused
67 by an airsoft gun impact sequentially, this will increase understanding of the
68 pathophysiological mechanism of blunt ocular trauma by an airsoft gun. Although
69 wearing effective eye protection has been shown to mitigate or entirely eliminate many
70 ocular injuries, children quite often fail to use proper safety equipment, especially during
71 unsupervised activities where most injuries occur. For this reason, it has been suggested
72 that the most practical solution is the development of a safer airsoft gun bullet, one that
73 greatly reduces the risk and severity of injury during direct impact with the eye. However,
74 before this can be accomplished, a fundamental understanding of the relationship between
75 airsoft gun characteristics (materials and impact parameters) and ocular trauma must be
76 developed.

77 From these factors, in this study, we introduced a simulation model to determine the
78 biomechanical response caused by impacting an airsoft gun on a model eye at various

79 velocities and the deformation rate after an airsoft gun impact on eyes of various axial
80 lengths.

Materials and methods

A model human eye was created and used in simulations with a computer using an FEA program, PAM-GENERIS™ (Nihon ESI, Tokyo, Japan), described elsewhere.¹³ The meshing principles of the model eye is shown in Figure 1-A according to the previous reports.¹³⁻¹⁴ A vitreous model as a solid mass with a hydrostatic pressure of 20 mmHg (2.7 kPa) was also assigned.

A biomechanical head of a dummy was created, assuming that everything excluding the eye was a solid element, to reduce the computing time. The Hybrid III model was modified by replacing the head of the dummy with a biomechanical model of the head in which an eye was inserted.¹⁸⁻¹⁹ An airsoft gun pellet (0.2 g), with 6 mm diameter and higher rigidity than an eyeball, was set to impact the eyeball in a straight position (Figure 1-B) at three different velocities of 45, 60 and 75 m/s. This gun pellet was in accordance with a so-called BB shot.²⁰ The reference point for globe rupture was then calculated to be at a strain of 18.0% and stress of 9.45 MPa for the cornea, and at a strain of 6.8% and stress of 9.49 MPa for the sclera, which exceeded the tensile tolerance based on element deletion method.¹⁴ As for axial length of the eyeball, four axial lengths, 20, 22, 24 and 26 mm, were introduced, and each length was assumed to correspond to hyperopia,

99 emmetropia, myopia and high myopia, respectively. In each model, ocular elements were
100 shortened or elongated according to the proportion against the normal eye (emmetropia)
101 on optic axis direction, but diameters in the frontal view were not changed.

102 Changes in the shape of the eye and the strain induced were calculated by Virtual
103 Performance Solver (VPS) (Nihon ESI) and evaluated by color mapping (Figure 1-C).

104 Deformation of the eye in a cross-sectional view was displayed sequentially in
105 milliseconds in slow motion. Deformation of the eye was calculated in brief as the
106 decrease rate of the volume of the eyeball and the decrease rate of the axial length as the
107 integrated value of all meshes simulated in comparison with the values before the airsoft
108 gun impact.

Results

Because of the three impact velocities of the airsoft gun (45, 60 and 75 m/s) and four axial lengths (20 (hyperopia), 22 (emmetropia), 24 (myopia) and 26 (high myopia) mm), twelve cases were simulated sequentially from the primary impact to the eyeball until 0.2 ms after the primary impact. The results of each simulation are shown in the frontal view, side view and cross-sectional view of the deformed globe in original image, we have gained abundant data from this study, however, it is difficult to display all these results. Thus, maximum strain observed in the frontal view in emmetropia and all simulations in cross-sectional view were presented as follows.

For simplification, strain strength response of the ocular surface, cornea and sclera, was evaluated in a case of normal axial length eye (emmetropia) with an airsoft gun impact. In the case of an impact velocity of 45 m/s, corneal strain reached its threshold (18.0%) at 0.02 ms after the impact in the simulation (Figure 2-A). When the airsoft gun impacted at 60 and 75 m/s, corneal laceration was observed at 0.02 ms (Figure 2-B) and 0.01 ms (Figure 2-C) after the impact in the simulation, respectively. In all these cases, scleral strain showed a patchy strength distribution in the simulation (Figure 2-A, 2-B, 2-C). Ocular deformation after an airsoft gun impact was displayed sequentially in a cross

section at impact velocities of 45 m/s (Figure 3-A), 60 m/s (Figure 3-B) and 75 m/s (Figure 3-C), and the results of four axial length simulations are shown. In each case, the eyeball was shortened after the airsoft gun impact, which was most evident in the cornea, and the deformation continued and extended toward the end of the simulation. Deformation of the vitreous body was less than that of the cornea. The anterior chamber and lens were both susceptible to strong deformation, which seemed to disappear especially in high impact velocity (75 m/s; Figure 3-C). The decrease rate of the volume of the eyeball and decrease rate of the axial length are shown in Tables 1 and 2, respectively. Both rates were highest in the hyperopic eye followed by the emmetropic eye and myopic eye, and those in the highly myopic eye were the lowest among the four axial lengths in all impact velocity simulations (Tables 1 and 2). From these results it was shown that hyperopic eyes are the most susceptible to deformation by an airsoft gun impact compared with other axial length eye models in this simulation.

Discussion

It has been reported that ocular injuries associated with airsoft guns are usually confined to the anterior segment and are not so serious,¹⁰ and common injuries caused by airsoft gun impact include corneal abrasion, hyphema, lens dislocation and cataract.⁸⁻¹⁰ Ocular deformation displayed sequentially in a cross section after the impact in this study showed that axial length shortening after the airsoft gun impact continued and extended toward the end of the simulation, and deformation was most evident in the anterior segment and deformation of the vitreous body was less than that of the cornea (Figure 3). The results of our simulation thus support past clinical reports.⁸⁻¹⁰

However, it has also been pointed out that retinal detachment, choroidal rupture, and globe rupture (commonly leading to complete loss of the eye) are observed in some cases of airsoft gun impact.⁸⁻¹⁰ It is reported that injuries caused especially by a BB shot usually cause severe ocular injuries, including IOFB, perforating injury or even globe rupture, which frequently lead to enucleation (27–93%).^{2-5,9} The present study indicated the possibility of globe rupture due to corneal laceration by a airsoft gun impact at 60 or 75 m/s in the simulation (Figure 2-B, 2-C), and these findings support the recent case series reports of penetrating ocular injury caused by BB shots.⁹ Open globe injuries related to

BB or pellet guns result in devastating visual outcomes, and are often associated with multiple complications and the need for additional surgery and a poor visual prognosis even when treated with modern surgical techniques.⁸ From this study, the decrease rate of the volume of the eyeball and the decrease rate of the axial length were highest in the hyperopic eye followed by the emmetropic eye, meaning that hyperopic eyes are most susceptible to deformation by an airsoft gun impact among axial length eye models in the simulation. However, no study has considered the relationship between axial length and clinical outcome after an impacting foreign body such as from an airsoft gun. Because of the small number of cases of this kind of blunt ocular trauma, this lack of past publications can be understood. Documented clinical profiles of airsoft gun ocular injury indicate that the average age of cases was young,^{8-10,21-24} and considering that the majority of the case series were pediatric cases including immature adolescent eyes, our results might indicate the necessity of ocular protection to avoid permanent eye injury.²³⁻²⁴

The use of airsoft guns is common among children because they look real, are cheap and have no restrictions. The considerable deformation by an airsoft gun impact shown in this study (Figure 3) might suggest that unsupervised access to these guns is likely to be the principle risk factor for these injuries, which implies the importance of political strategies targeting parental education and restriction of children's access to these guns.^{7,25}

There are several limitations of this study. First, in several simulation cases, especially those with high impact velocity, although graphic output continued, there is a possibility that corneoscleral laceration occurred and further simulation might differ from the clinical findings such as globe rupture. Due to the initial setting of this simulation study, visual output cannot be discontinued in the present version of software. A high velocity airsoft gun pellet has a tendency to move into the eyeball due to its high energy (Figure 2-B, 2-C). These results, on the other hand, reflect the possibility of an IOFB injury from an air gun pellet as a small object penetrating injury. The high incidence of globe rupture caused by an airsoft gun also supports this hypothesis,⁸⁻⁹ and further evaluation in a future simulation study is anticipated. Secondly, we introduced the decrease rate of the volume of the eyeball and the decrease rate of the axial length to evaluate the relationship between strength deformation of the eyeball and the development of serious blunt intraocular injury, such as traumatic cataract, retinal detachment or vitreous hemorrhage,⁸⁻¹⁰ while several other factors, such as intraocular pressure, eye position at impact and vitreous liquefaction, might have some effects in airsoft gun injury. However, using our FEA of a model eye enabled us to calculate changes in the eyeball quantitatively in the simulation. Further refinement of computer technology will enable us to carry out more accurate simulation of airsoft gun ocular impact that is closer to the clinical situation, leading to

194 better explanation of clinical results and the mechanism regarding blunt ocular trauma.

195 Disclosure

196

197 The authors report no conflict of interest in this work.

198

199 Acknowledgements

200

201 This work was supported by a Grant-in-Aid for Encouragement of Scientists (15K10911)

202 from the Ministry of Education, Science, Sports and Culture of Japan. We thank Dr. W.

203 Gray for editing this manuscript. This is a post-peer-review, pre-copyedit version of

204 an article published in Clinical Ophthalmology. The final authenticated version

205 is available online at: <https://doi.org/10.2147/OPTH.S249483>.

206

References

1. Fleischhauer JC, Goldblum D, Frueh BE, Koerner F. Ocular injuries caused by airsoft guns. *Arch Ophthalmol*. 1999;117(10):1437-1439.
2. Brown GC, Tasman WS, Benson WE. BB-gun injuries to the eye. *Ophthalmic Surg*. 1985;16(8):505-508.
3. Newman TL, Russo PA. Ocular sequelae of BB injuries to the eye and surrounding adnexa. *J Am Optom Assoc*. 1998;69(9):583-590.
4. Shanon A, Feldman W. Serious childhood injuries caused by air guns. *CMAJ*. 1991;144(6):723-725.
5. Sternberg Jr P, de Juan Jr E, Green WR, Hirst LW, Sommer A. Ocular BB injuries. *Ophthalmology*. 1984;91(10):1269-1277.
6. Kuhn F, Morris R, Witherspoon CD, Mester V. The Birmingham Eye Trauma Terminology system (BETT). *J Fr Ophthalmol*. 2004;27(2):206-210.
7. Schein OD, Enger C, Tielsch JM. The context and consequences of ocular injuries from air guns. *Am J Ophthalmol*. 1994;117(4):501-506.
8. Aziz M, Patel S. BB gun-related open globe injuries. *Ophthalmol Retina*. 2018;2(10):1056-1061.

- 225 9. Ahmadabadi MN, Karkhaneh R, Valeshabad AK, Tabatabai A, Jager MJ, Ahmadabadi
226 EN. Clinical presentation and outcome of perforating ocular injuries due to BB guns: a
227 case series. *Injury*. 2011;42(5):492-495.
- 228 10. Ramstead C, Ng M, Rudnisky CJ. Ocular injuries associated with airsoft guns: a case
229 series. *Can J Ophthalmol*. 2008;43(5):584-587.
- 230 11. Weaver AA, Kennedy EA, Duma SM, Stitzel JD. Evaluation of different projectiles
231 in matched experimental eye impact simulations. *J Biomech Eng*. 2011;133(3):031002.
- 232 12. Gray W, Sponsel WE, Scribbick FW, Stern AR, Weiss CE, Groth SL, Walker JD.
233 Numerical modeling of paintball impact ocular trauma: identification of progressive
234 injury mechanisms. *Invest Ophthalmol Vis Sci*. 2011;52(10):7506-7513.
- 235 13. Uchio E, Ohno S, Kudoh J, Aoki K, Kisielewicz LT. Simulation model of an eyeball
236 based on finite element analysis method on a supercomputer. *Br J Ophthalmol*.
237 1999;3(10):1106-1111.
- 238 14. Uchio E, Ohno S, Kudoh K, Kadonosono K, Andoh K, Kisielewicz LT. Simulation of
239 airbag impact on post-radial keratotomy eye using finite element analysis. *J Cataract*
240 *Refract Surg*. 2001;27(11):1847-1853.
- 241 15. Uchio E, Watanabe Y, Kadonosono K, Matsuoka Y, Goto S. Simulation of airbag
242 impact on eyes with transsclerally fixated posterior chamber intraocular lens using finite

243 element analysis. *J Cataract Refract Surg.* 2004;30(2):483-490.

244 16. Uchio E, Kadonosono K, Matsuoka Y, Goto S. Simulation of airbag impact on eyes
 245 after photorefractive keratectomy by finite element analysis method. *Graefes Arch Clin*
 246 *Exp Ophthalmol.* 2003;241(6):497-504.

247 17. Huang J, Uchio E, Goto S. Simulation of airbag impact on eyes with different axial
 248 lengths after transsclerally fixated posterior chamber intraocular lens by using finite
 249 element analysis. *Clin Ophthalmol.* 2015;9:263-270.

250 18. Buzard KA. Introduction to biomechanics of the cornea. *Refract Corneal Surg.*
 251 1992;8(2):127-138.

252 19. Ruan JS, Prasad P. Coupling of a finite element human head model with a lumped
 253 parameter Hybrid III dummy model: preliminary results. *J Neurotrauma.*
 254 1995;12(4):725-734.

255 20. Jiang B, Zhu F, Cao L, Presley BR, Shen MS, Yang KH. Computational study of
 256 fracture characteristics in infant skulls using a simplified finite element model. *J Forensic*
 257 *Sci.* 2017;62(1):39-49.

258 21. Shuttleworth GN, Galloway P, Sparrow JM, Lane C. Ocular air gun injuries: a one-
 259 year surveillance study in the UK and Eire (BOSU). 2001-2002. *Eye (Lond).*
 260 2009;23(6):1370-1376.

- 261 22. Shuttleworth GN, Galloway PH. Ocular air-gun injury: 19 cases. *J R Soc Med.*
262 2001;94(8):396-399.
- 263 23. Lee R, Fredrick D. Pediatric eye injuries due to nonpowder guns in the United States,
264 2002-2012. *J AAPOS.* 2015;19(2):163-168.
- 265 24. Rudd JC, Jaeger EA, Freitag SK, Jeffers JB. Traumatically ruptured globes in children.
266 *J Pediatr Ophthalmol Strabismus.* 1994;31(5):307-311.
- 267 25. Enger C, Schein OD, Tielsch JM. Risk factors for ocular injuries caused by air guns.
268 *Arch Ophthalmol.* 1996;114(4):469-474.

Table 1. Decrease rate of volume of eyeball at 0.1 ms after impact of airsoft gun

Impact velocity (m/s)	45	60	75
Axial length status			
Emmetropia (22 mm)	20.1%	16.4%	31.8%
Hyperopia (20 mm)	22.4%	28.0%	37.3%
Myopia (24 mm)	17.9%	25.2%	28.6%
High myopia (26 mm)	16.4%	18.7%	23.5%

Table 2. Decrease rate of axial length at 0.1 ms after impact of airsoft gun

Impact velocity (m/s)	45	60	75
Axial length status			
Emmetropia (22 mm)	14.7%	18.5%	24.1%
Hyperopia (20 mm)	17.3%	21.8%	29.6%
Myopia (24 mm)	12.0%	17.4%	24.0%
High myopia (26 mm)	8.1%	12.8%	16.0%

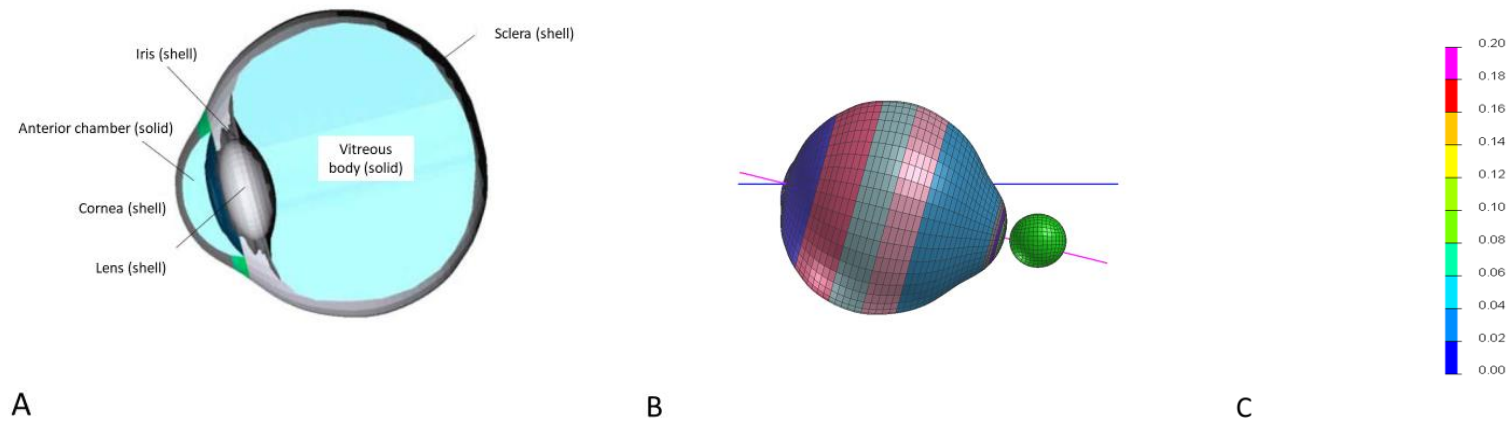

Figure 1

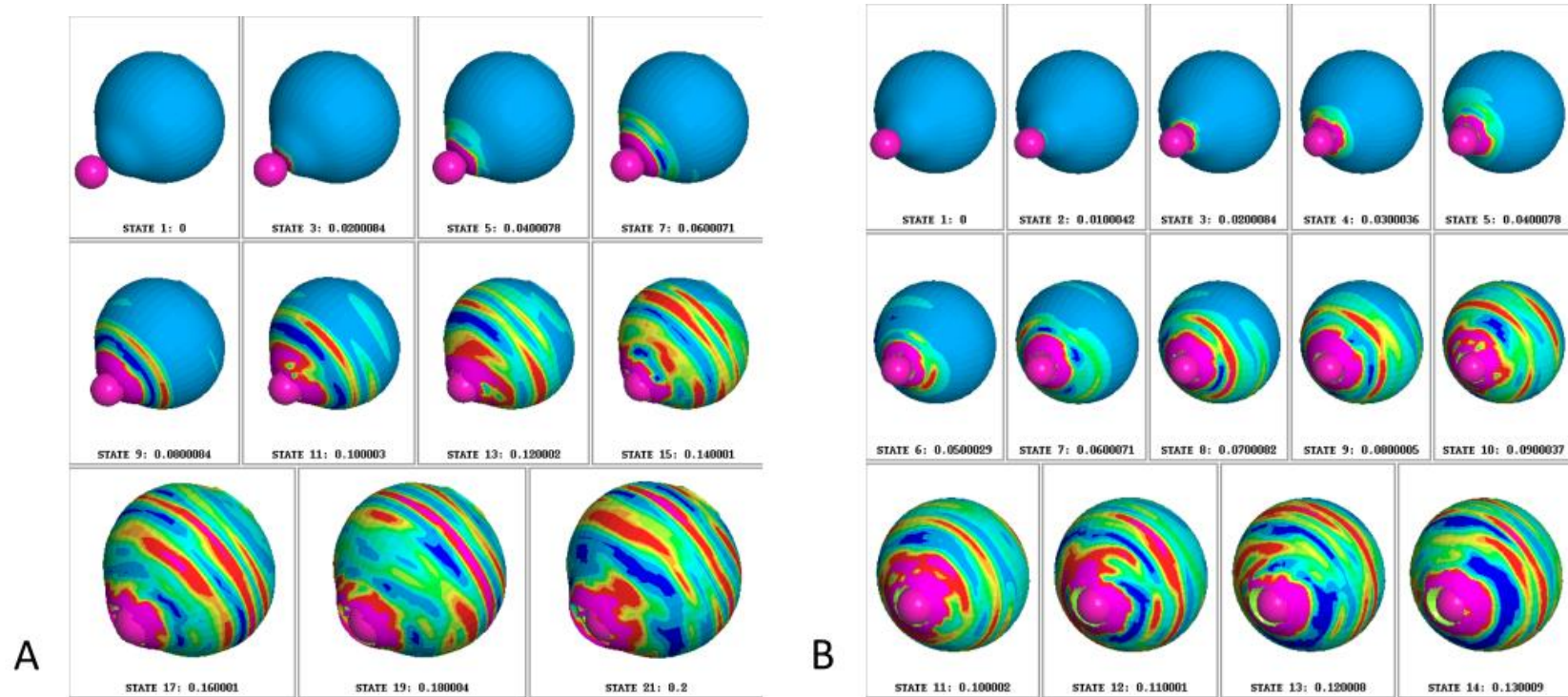

Figure 2

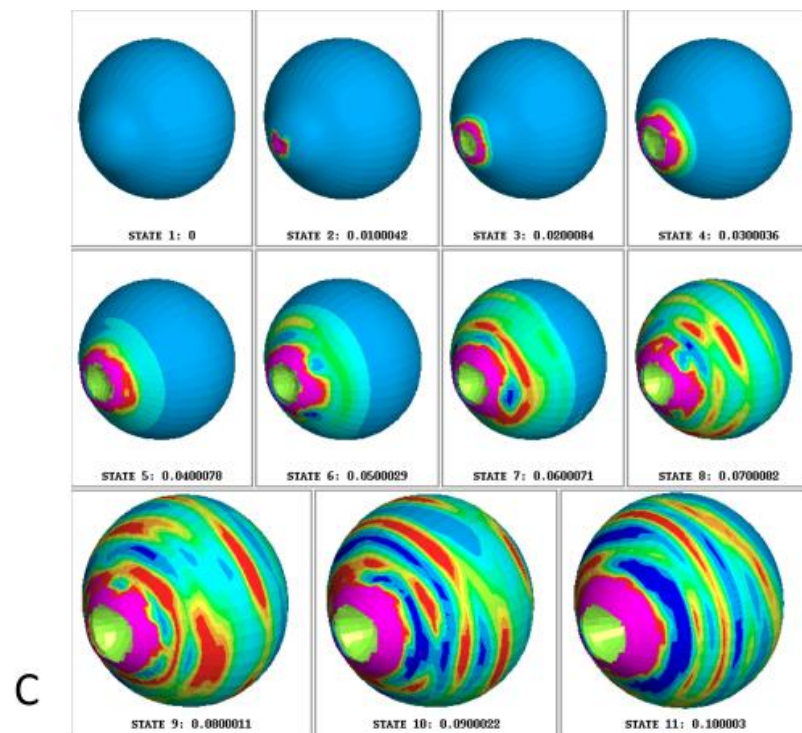

Figure 2-continued

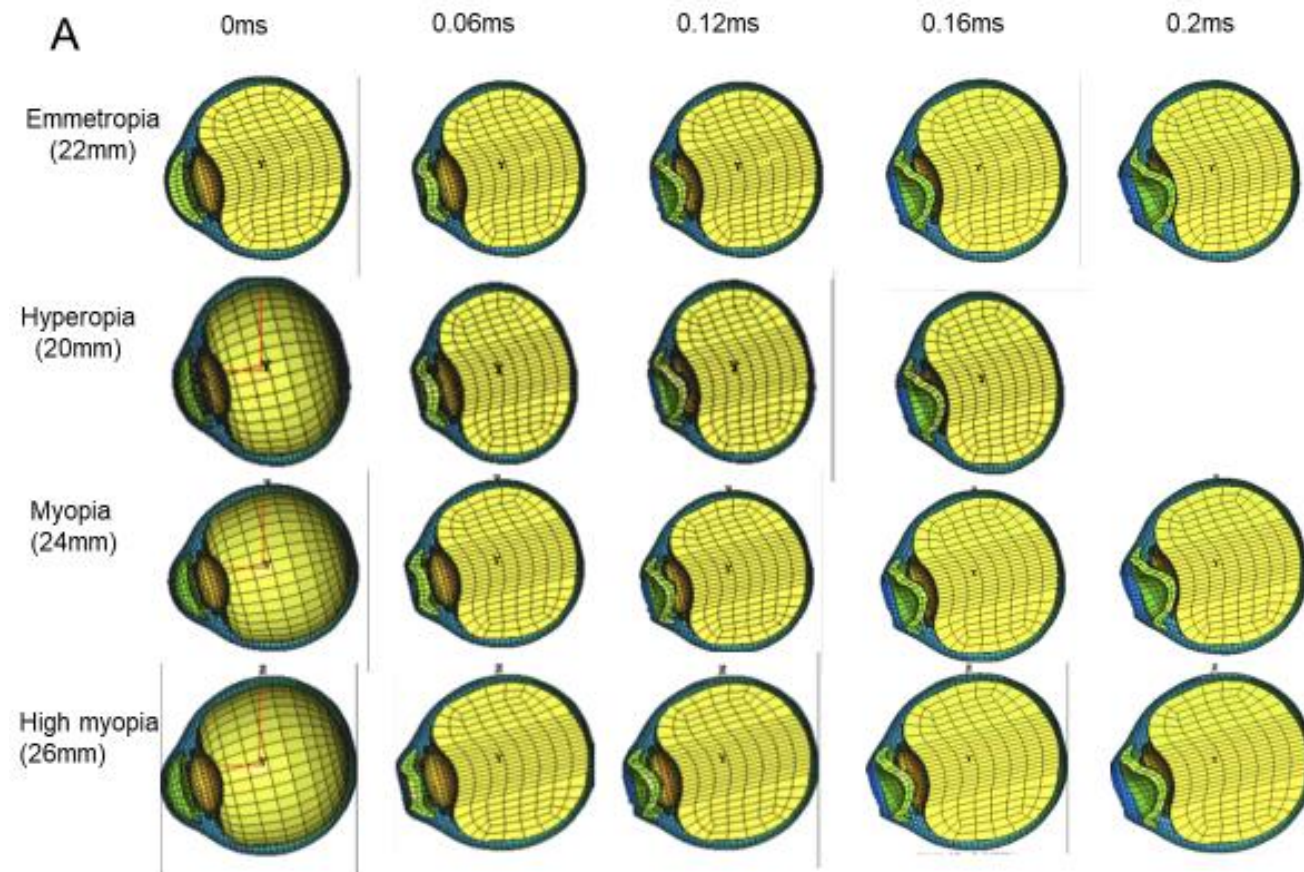

Figure 3

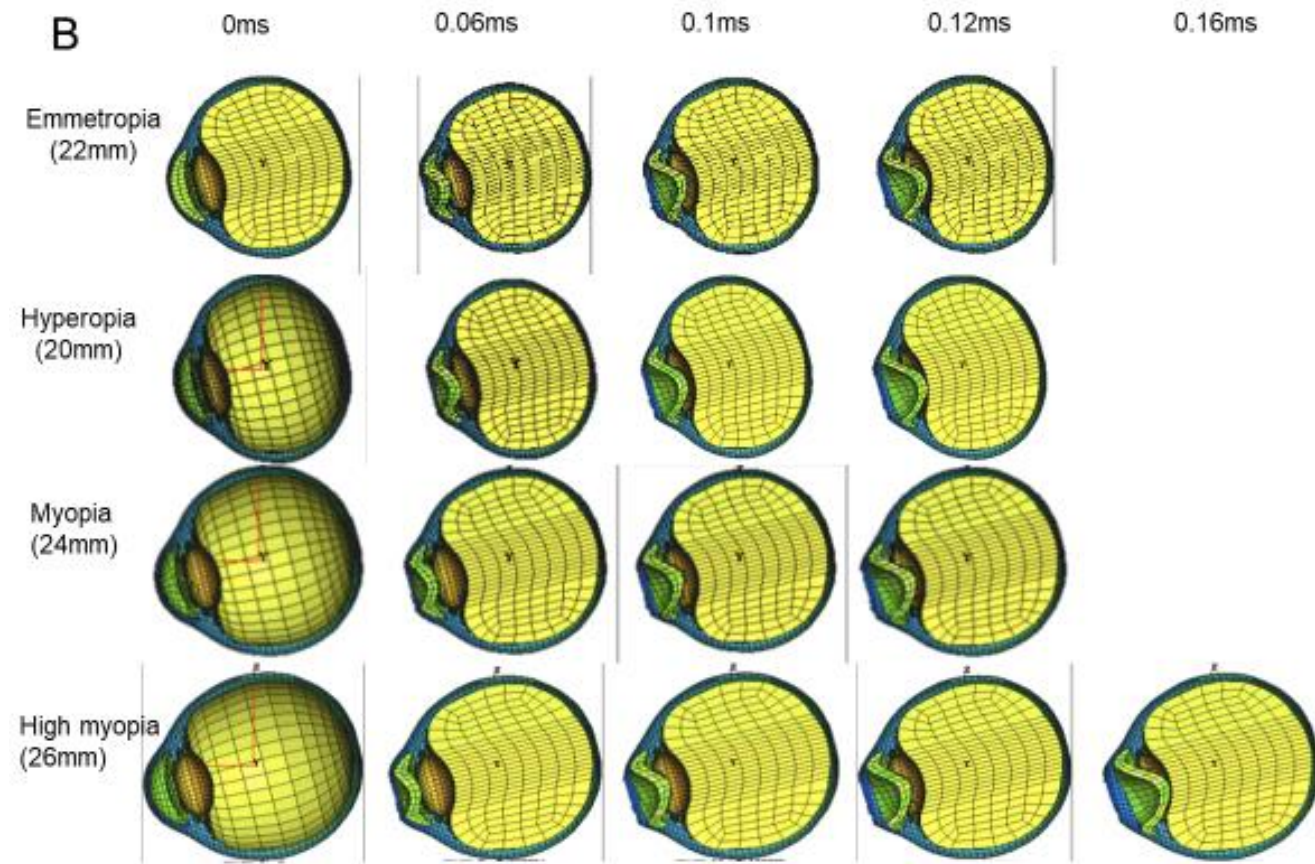

Figure 3-continued

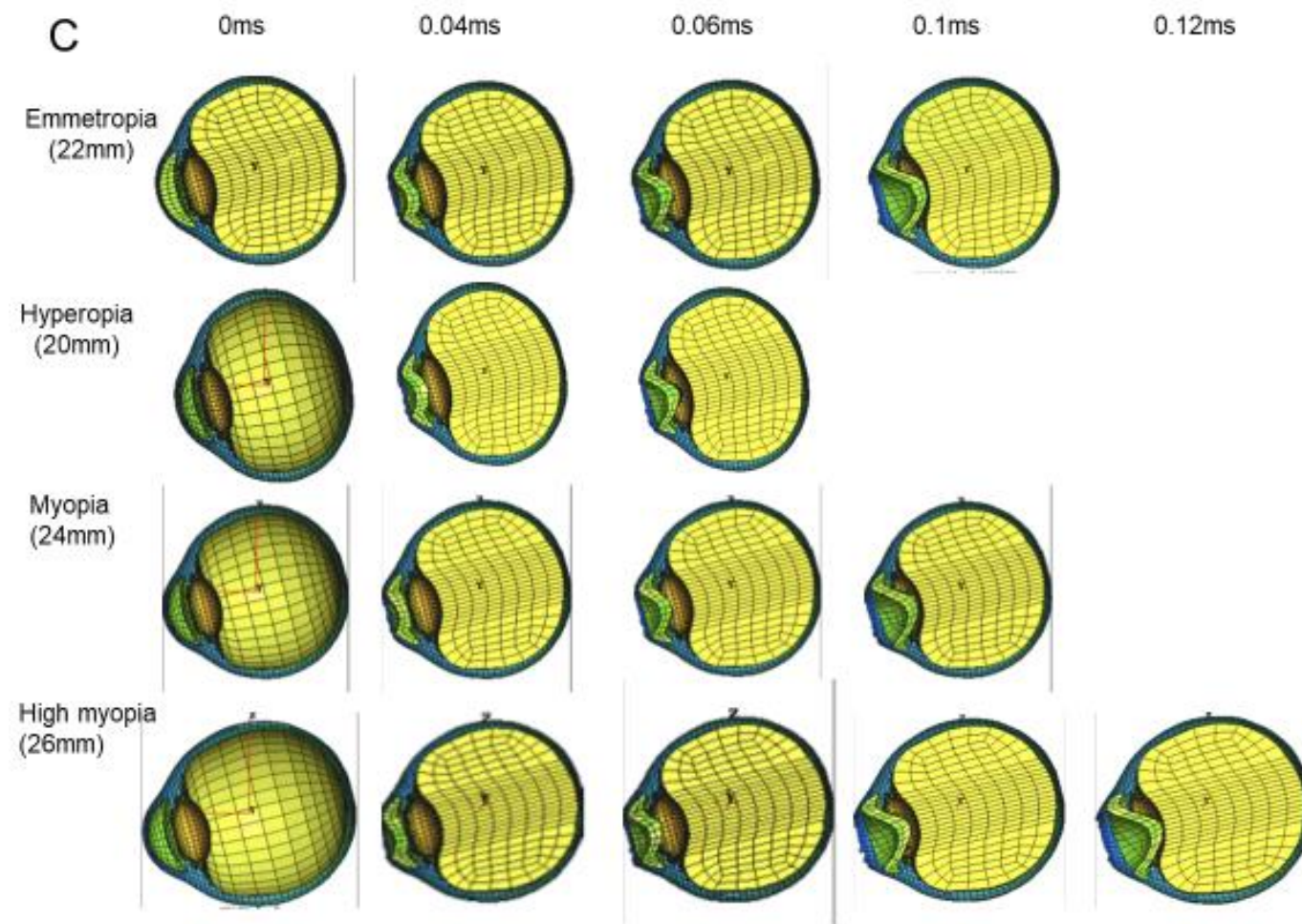

Figure 3-continued