brought to you by CORE

ISSN 2456-3110 Vol 5 · Issue 5 Sept-Oct 2020



Journal of Ayurveda and Integrated Medical Sciences

www.jaims.in

Indexed

An International Journal for Researches in Ayurveda and Allied Sciences





Journal of **Ayurveda and Integrated Medical Sciences**

> **CASE REPORT** Sept-Oct 2020

anatomical study of "Utkshepa Marma" using An **Cadaveric dissection - Case Report**

Dr. Neeraj Tiwari¹, Dr. Rita Marwaha², Dr. Ashok Gupta³

¹Assistant Professor, Department of Rachna Sharir, Shubhdeep Ayurved College, Indore. ²Professor, ³Professor & HOD, Department of Rachna Sharir, Pt. Khushilal Sharma Govt. Ayurved College & Institute, Bhopal, Madhya Pradesh, INDIA.

ABSTRACT

"Marma" consists of the aggregation of Mamsa, Sira, Snayu, Asthi and Sandhi in which particularly Prana by nature stay that is why injury to Marma leads to respective consequences. Acharya Shushruta mentioned "Vishalyaghna Marma" one of the variety of Marma which comes under the Parinama Prakarena. There are total three "Vishalyaghna Marma" situated in the human body in Urdhwajatruqat Pradesh. "Utkshepa Marma" situated above the Shankh Pradesh (temple) at the hairy margin. Injury to this by foreign body, keeps the person alive as long as it is kept within the wound until it falls down on its own accord. If it is drawn out by force the person dies at once due to sudden loss of Vayu, This is the "Vishalyaghna" effect of "Utkshepa Marma". Here study explored the "Utkshepa Marma" in term of regional and cadaveric anatomical approach to find the anatomical structures at the site of Marma which is responsible for "Vishalyaghnatva" condition and reassess the applied anatomy of this Marma discussed in classics as well as reviewed in the light of modern medical science with the help of cadaveric dissection.

Key words: Marma, Prana, Vishalyaghna, Urdhwajatrugat, Utkshepa.

INTRODUCTION

"Marma" is one of the important subjects of Ayurveda. The world "Marma" and its application exist from the Vedic period in India. Different school of thoughts analyzed this subject from different angles and developed their own thoughts.^[1] Charaka is the first documentation which has mentioned Marma in Samhita.^[2] There are three main treatises Charak Samhita, Sushruta Samhita and Ashtanga Samgraha, which are mentioned as references for

Address for correspondence:

Dr. Neeraj Tiwari

Assistant Professor, Department of Rachna Sharir, Shubhdeep Ayurved College, Indore, Madhya Pradesh, INDIA. E-mail: neerajtiwari65@gmail.com

Submission Date: 18/09/2020 Accepted Date: 23/10/2020

Access this article online	
Quick Response Code	
	Website: www.jaims.in
	Published by Maharshi Charaka Ayurveda Organization, Vijayapur, Karnataka (Regd) under the license CC- by-NC-SA

Ayurveda.^[1] All the Acharyas gives descriptions of 107 Marma in the human body.^{[1],[2],[3]} According to Acharya Sushruta, Marma is constituted by confluence of Mamsa, Sira, Snayu, Asthi and Sandhi, where *Prana* rests.^[3] Total numbers of *Marmas* are categorized depending upon the Rachna (structural involved), Shadanda (Regional), Pramana (dimension), Parinama (prognostic) and Sankhya (numerical).

"Vishalyaghna" is a variety of Marma, which is classified under the Parinama Prakarena of Marma. Total three "Vishalyaghna Marma" present in the human body. "Utkshepa Marma" one of the "Vishalyaghna Marma" situated above the Sankh Marma near the hairy margin of the scalp, on both the side of the head. It is half Angul in extent with the "Vishalyaghna effect".[3],[4]

Here an attempt to find the actual anatomical structure at the site of "Utkshepa Marma" which are responsible for "Vishalyaghna" condition with the help of cadaveric dissection.

Dr. Neeraj Tiwari et al. An anatomical study of "Utkshepa Marma" using Cadaveric dissection - Case Report

ISSN: 2456-3110

MATERIALS AND METHODS

Literary and conceptual study had been done with the help of *Bruhatrayees, Laghutrayees* and other *Ayurveda* books including journals, internet websites, previous work done was correlated, analyzed and interpreted with the knowledge of contemporary science on the subject. Dissection of head on cadaver performed to explore the underlying structure on the sites of *"Utkshepa Marma"*. Observations were correlated in the view of *Ayurveda* description of *"Utkshepa Marma"* with the help of modern medical science.

The plan of research work was subdivided into two phases

Literary work

Classical and modern medical science books, thesis, journals including those published on the concept related to subject was reviewed and related information was collected and analyzed scientifically.

Cadaveric study

Cadaveric dissection was conducted as per "Cunningham's Manual of Practical Anatomy" book and with the help of "Grant's Dissector".

"UTKSHEPA MARMA" IN AYURVEDA

Above the *Sankha Asthi* (temporal bone) and at the end of the hair "*Utkshepa Marma*" is situated on each side.^[1-3] these are two in number.^[3] "*Utkshepa Marma*" is predominance of "*Vayu Mahabhuta*".^{[3],[4]}

On the basis of *Rachna*. "Utkshepa Marma" is a "Snayu Marma".^[3] Measurement of this Marma is "Ardhangul".^[3] Acharya Dalhana explained about "Utkshepa Marma" that in structurally it is lack of Mamsa and Sandhi. Rest of three (Sira, Snayu and Asthi) union is an "Utkshepa Marma".^{[3],[4]} About "Utkshepa Marma", Acharya Sharangdhar mentioned in Purva Khanda of Sharangdhar Samhita same as Acharya Sushruta.^[1]

UNDERLYING ANATOMICAL STRUCTURES AT THE SITE OF "UTKSHEPA MARMA"

Superficial temporal region

It is the area between the superior temporal line and the zygomatic arch. This area contains the following seven layers.^{[7],[8]}

- 1. Skin
- 2. Superficial fascia
- 3. Thin extension of epicranial aponeurosis with gives origin to extrinsic muscle of the auricle.

Sept-Oct 2020

CASE REPORT

- 4. Temporal fascia
- 5. Temporalis muscle
- 6. Loose areolar tissue.
- 7. Pericranium.

Above layers covers the pterion point, which is situated in temporal region.

Blood supply of scalp and superficial and deep temporal region

In scalp and superficial temporal region there is superficial temporal artery and Posterior auricular artery, which are the branches of the external carotid artery.

In the deep temporal region the blood supply by the maxillary artery and its branch middle meningeal artery and venous drainage by the middle meningeal vein (sinus).^{[7],[8]}

DISSECTION WORK

The dissections of five cadavers were carried out at P.G. department of Rachna Sharir in Pt. Khushilal Sharma Government (Autonomous) Ayurveda College and Institute, Bhopal as per Cunningham's manual of practical anatomy and Grant's dissector.

The temporal region (*Sankh Pradesh*) is the area between the temporal line and the zygomatic arch. The bony tissue of this region was thin and very delicate. The temporalis muscle, the temporal fascia and a thin extension of the epicranial aponeurosis covered this part. In the temporal region behind the lateral end of the eyebrow and behind 2.5 cm from the frontozygomatic joint and 4 cm above from the midpoint of the zygomatic arch was marked. Here the ptrion point situated. A 4-inch long and 1 mm thick nail had been inserted at marked point in the temporal region with the help of the drainer, until the resistance had stopped. Resistance stopped means nail had been pierced the internal table of the skull Dr. Neeraj Tiwari et al. An anatomical study of "Utkshepa Marma" using Cadaveric dissection - Case Report

ISSN: 2456-3110

CASE REPORT Sept-Oct 2020

bone and reached the level of the middle meningeal vessels. $\ensuremath{^{[9],[10]}}$

Whole process of dissection, study of superficial and deep structures at the site of "*Utkshepa Marma*" had been completely done with the help of dissectors.



Photograph showing the incision at the site of Utkshepa Marma

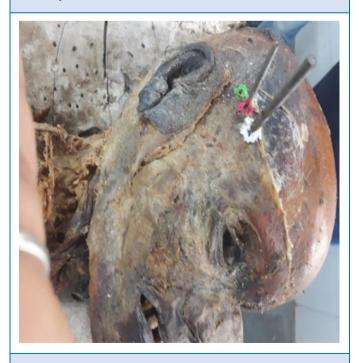

Photograph showing the nailing at the site of Utkshepa Marma



Photograph showing the duramater.



Photograph showing the temporal fascia and temporalis muscle

ISSN: 2456-3110

CASE REPORT Sept-Oct 2020

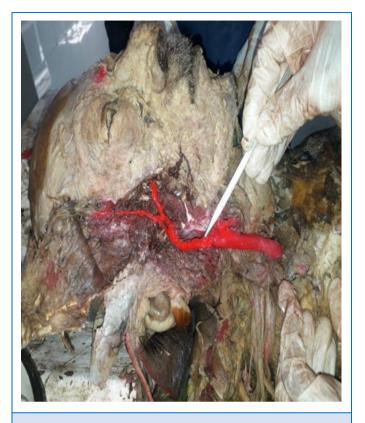

Coloured Photograph showing the maxillary artery and superficial temporal artery.

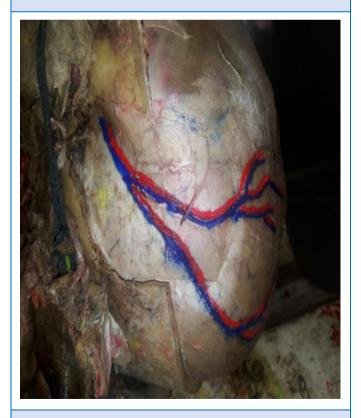

Coloured Photograph showing the middle meningeal vessels at the site of *Utkshepa Marma*.

DISCUSSION

According to Acharya Sushruta, the Marma situated above the Sankh Pradesh (temporal area) at the hair margin ("Shankhyopari Keshante") are known as "Utkshepa Marma".^[3] Description of "Utkshepa Marma" mentioned in other Ayurveda literatures is similar as proclaimed by Acharya Sushruta. One survives if the Shalya remains inside the Marma or it comes out after suppuration but dies if the Shalya is taken out immediately.^{[1],[3]} Observation during dissection it is found that the pterion point at the site of "Utkshepa Marma".

When *Shalya* (foreign body) injuries the site of *"Utkshepa Marma"* or if the *Shalya* penetrates the site of *"Utkshepa Marma"*, During dissection from superficial to deep level researcher had found many probable anatomical structures which may be damaged. Superficially, these are the scalp, temporal fascia, temporalis muscle, suamous part of the temporal bone and pterion point, superficial temporal artery and vein etc.^[9]

Within the calvaria at temporal region researcher found following anatomical structures i.e. anterior branch of middle meningial artery and middle meningeal vein, diploic veins and outer fibrous endosteal and inner meningeal layer of duramater etc.^{[9],[10]}

The middle meningeal vein is a sinus which is connected with the other dural venous sinuses and is responsible for the severe epidural haemorrhage.^[8]

Middle meningeal atery is also responsible for haemorrhagic condition but severity is less than middle meningeal vein.

Acharya Sushruta has considered "Utkshepa Marma" as a Snayu Marma, which seems to be correct due to presence of fibrous endosteal layer of duramater and presence of fibrous temporal fascia. This duramater, due to presence of fibrous layer and fibrous temporal fascia can retain Shalya (foreign body) within it.

The *Parimana* of *"Utkshepa Marma"* is *Ardhangul* which is nearer to 1 cm.^[6] during dissection researcher had been used nail and vernier caliper for

Dr. Neeraj Tiwari et al. An anatomical study of "Utkshepa Marma" using Cadaveric dissection - Case Report

ISSN: 2456-3110

CASE REPORT Sept-Oct 2020

the measurement the depth of anatomical structures which lies within this range. During observation researcher found that all responsible anatomical structures i.e. middle meningeal vessels, duramater, temporal fascia and other related structures within *Ardhangul Parimana*.

CONCLUSION

Based on location, "Utkshepa Marma" can be compared with the structure "Pterion". Parimana of "Utkshepa Marma" is "Ardhangul", which is one cm. approximately; Responsible anatomical structures for "Vishalyaghna" like condition lie within this range. As ancient literature opines, that "Utkshepa Marma" is "Snayu Marma". The fibrous endosteal layer of duramater and temporal fascia resembles with the structures of "Snayu". Traumatic injury at the site of "Utkshepa Marma", the middle meningeal vein, which histologically is a sinus, more prone to laceration, can cause severe haemorrhage leads to death. Middle meningeal artery and anterior temporal diploic vein also responsible for haemorrahage which leads to death. Due to location of middle meningeal vessels, surgical intervention is difficult.

REFERENCES

 Mishra J. N. Marma and its management. 1st edition, Varanasi: Chaukhambha Orientalia; 2005

- Shastri Kashi Nath. Vidyotini Commentary on Charaka Samhita. Varanasi :Chaukhamba Bharti Academy; 2009.
- 3. Shastri Dr. Ambika Dutta. Sushruta Samhita.Varanasi: Chaukhamba Sanskrit Series Office; 2012.
- Ghanekar Dr. Bhaskar Govind. Ayurveda Rahasya Deepika Hindi Commentary on Sushrut Samhita Sharir Sthanam. New Delhi: Mehar Chand Lachmandas Publication; 1998.
- 5. Gupt Kaviraj Atridev. Astanga Hrdayam. Varanasi: Chaukhamba Orientalia; 2012
- Rao G.Prabhakar. Bhaisajya kalpana Vijananam.New delhi:Chaukhamba publication;
- Garg Krishna. B D Chaurasia"s Human Anatomy.4th Edition .New Delhi: CBS Publishers; 2004.. (Volume 3rd)
- Peter L.Williams, H. Bannister Lawerence, M.Berry Martin et al. Gray"s Anatomy.38th Edition. London: Churchill Livingstone;1995.
- Romanes G.J. Cunningham's Manual of Practical Anatomy.15th Edition. New York.Oxford University; 1986
- W.Tank Patrick, Grant's Dissector.15th Edition. India.Wolters Kluwer; 2014

How to cite this article: Dr. Neeraj Tiwari, Dr. Ashok Gupta, Dr. Rita Marwaha. An anatomical study of "Utkshepa Marma" using Cadaveric dissection - Case Report. J Ayurveda Integr Med Sci 2020;5:567-571.

Source of Support: Nil, Conflict of Interest: None declared.

Copyright © 2020 The Author(s); Published by Maharshi Charaka Ayurveda Organization, Vijayapur (Regd). This is an open-access article distributed under the terms of the Creative Commons Attribution License (http://creativecommons.org/licenses/by/4.0), which permits unrestricted use, distribution, and reproduction in any medium, provided the original work is properly cited.
