# Myxoid Neurothekeoma: A Rare Soft Tissue Tumor of Hand in a Male Toddler

### Kafil Akhtar, Sufian Zaheer, Prasenjit Sen Ray, Rana K Sherwani

Department of Pathology, J. N. Medical College, Aligarh Muslim University, Aligarh, Uttar Pradesh, India

#### **ABSTRACT**

Neurothekeomas are rare benign neoplasms, typically occurring in young patients with a remarkable predilection for the female population. Patients usually present with a small nodule in different anatomical sites, commonly involving the face and the upper limb. We report a case of a three-year-old boy, who presented with a nontender nodule on the left thumb. Surgical biopsy and immunostaining confirmed the diagnosis as myxoid neurothekeoma. The rarity of this unusual skin tumor in a toddler prompted the following report.

**KEYWORDS:** Neurothekeoma, soft tissue tumor, toddler

# Address for correspondence:

Dr. Kafil Akhtar,

Department of Pathology, Jawaharlal Nehru Medical College, Aligarh Muslim University, Aligarh, Uttar Pradesh, India. E-mail: drkafilakhtar@gmail.com

Access this article online	
Quick Response Code:	Website: www.nigerianjsurg.com
	<b>DOI:</b> 10.4103/1117-6806.111508

#### **INTRODUCTION**

Nerve sheath myxoma (neurothekeoma) is an uncommon benign soft tissue tumor of the peripheral nerves with fairly distinctive histological features. It is commonly located on the upper extremities or the head and the neck.[1] Histologic variants of neurothekeoma include myxoid, cellular, and mixed tumors. A recent immunohistochemical pattern enables a differentiation between myxoid neurothekeoma, melanocytic tumors, and nervous system tumors.<sup>[2]</sup> We report a rare case of myxoid neurothekeoma in a three-year-old child.

#### CASE REPORT

A three-year-old boy presented with a nontender, left thumb swelling of four-week duration, without any history of trauma. Fine needle aspiration cytology of the mass revealed a few plump-to-oval spindle-shaped cells in a myxoid background. Subsequently, the lesion was surgically excised. Gross examination of the submitted specimen revealed a firm, elastic, tan-colored smooth nodule, measuring  $10 \times 8 \times 6$  mm with a solid homogeneous gray cut surface [Figure 1]. Histopathologic examination revealed a nonencapsulated dermal tumor, composed of multiple, closely situated medium-sized nodules with scattered spindle-shaped cells in a myxoid-rich stroma [Figure 2]. The tumor exhibited strong positivity for S-100 immunohistochemical stain [Figure 3], and focal positivity for neuron-specific enolase (NSE). Based on the histopathologic and immunohistochemical results, the case was diagnosed as nerve sheath myxoma of classical type. The patient was followed up for 10 months with no reports of recurrence.

#### DISCUSSION

Neurothekeomas commonly present as small solitary erythematous nodules on the face and the upper limb. However, other anatomic sites have been reported in the literature, such as oral cavity, cauda equina, lower limb, shoulder, and neck.[3] Clinically, neurothekeomas are slow-growing asymptomatic lesions. They are commonly dermal, but mucosal and submucosal lesions have been described.[3] It is a tumor of the adolescent and young adult, with a female predilection, but is extremely rare in infancy.[4]

Neurothekeoma is a rare benign tumor of the nerve sheath, with a distinct histological presentation. It was described initially by Hakin and Reed, in 1969, as nerve sheath myxoma but the term 'neurothekeoma' was given by Gallager and Helwing.[5]

There are three histologic variants of neurothekeoma: Myxoid (classical or hypocellular), cellular, and mixed type. [6] The myxoid type is characterized by a high degree of myxomatous changes, low cellularity with scattered spindle cells, and is well circumscribed. There may also be multinucleated giant cells and the lesions characteristically stain positively for S-100, collagen type IV, and nerve growth factor receptor but are negative for epithelial membrane antigen or markers of histiocytic differentiation. In contrast, the cellular types of neurothekeoma are not encapsulated and the mixed type shows areas of varied cellularity with focal myxoid regions. Our case is a typical example of a myxoid type of neurothekeoma.

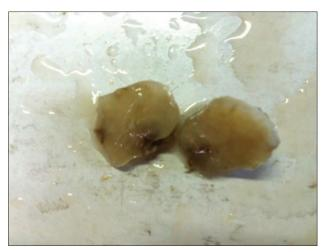

Figure 1: Neurothekeoma: Cut section shows solid homogeneous soft, yellowish gray tissue

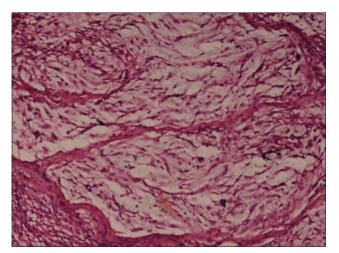

Figure 2: Neurothekeoma: Tissue section shows a nonencapsulated dermal tumor, composed of multiple, medium-sized nodules composed of few oval-to-plump spindle cells, in a myxoid-rich stroma (H and E, ×10)

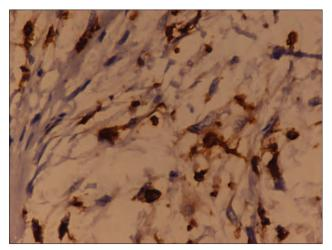

Figure 3: Neurothekeoma: The tumor cells show strong positivity for S-100 immunohistochemical stain

The cell of origin of neurothekeoma is controversial with theories proposing a proliferation of Schwann cells or other perineural cells.<sup>[7]</sup> Dual immunoreactivity for NSE and S-100 protein in a myxoid background supports Schwann cell origin, whereas the absence of S-100 protein and positive epithelial membrane antigen in the cellular type suggests perineural cell lineage. [7] Fetsch, et al. [8] postulated a tendency of neurothekeoma to recruit histiocytic cells and to differentiate into myofibroblasts. Smooth muscle actin (SMA) positivity suggests some similarity to the epithelioid variant of leiomyoma or myofibroblastic proliferations.<sup>[9]</sup> Glial fibrillary acidic protein (GFAP) positivity is rare in neurothekeoma; however, its positivity further supports a peripheral nerve sheath origin, as occasional peripheral nerve sheath tumors may coexpress GFAP and S-100.[10]

Nerve sheath myxoma and neurothekeoma are recently identified as different entities in gene expression profiling, although they might share some morphologic similarities. Gene expression array data strongly supports that nerve sheath myxomas are of peripheral nerve sheath origin and are distinct neoplasms from neurothekeomas. Furthermore, data shows many similarities in gene expression between neurothekeomas and cellular fibrous histiocytomas, supporting recent arguments that these entities may in fact be related.[2,11]

There is an overlapping feature with other neural tissue tumors such as schwannoma, nerve sheath myxoma, and neurofibroma, leading to difficulties in diagnosis. Differential diagnosis of dermal nodule in infancy and young adulthood should include fibrous tumors, histiocytic tumors, lymphocytic tumors, melanocytic tumors, and neural tumors.<sup>[12]</sup> Complete excision is the mainstay of treatment for neurothekeoma. Recurrence of the tumor maybe due to incomplete removal of the original lesion.<sup>[1]</sup> Our patient was followed up for 10 months with no reports of recurrence.

#### CONCLUSION

Neurothekeoma is extremely rare in a toddler. Myxoid neurothekeoma may present as a dermal lesion in the finger. Reporting such a case will increase awareness about this disease, as it should be included in the differential diagnosis of dermal lesions in young children.

## REFERENCES

- Papadopoulos EJ, Cohen PR, Hebert AA. Neurothekeoma: Report of case in an infant with a review of literature. J Am Acad Dermatol 2004;50:129-34.
- Sachiv S, Xinmin L, Scott B, Sarah MD. Differential gene expression profiles of neurothekeomas and nerve sheath myxomas by microarray analysis. Modern Pathol 2011;24:343-54.
- Hurwitz S. Cutaneous tumors in childhood. In: Clinical pediatric dermatology: A textbook of skin disorders of childhood and adolescence. 2<sup>nd</sup> ed. Philadelphia: Saunders; 1993. p. 198-241.
- Al-Buainain H, Pal K, El Shafie H, Mitra DK, Shawarby MA. Myxoid neurothekeoma: A rare soft tissue tumor of hand in a 5 month old infant. Indian J Dermatol 2009;54:59-61.
- Gallager RL, Helwig EB. Neurothekeoma a benign cutaneous tumour of neural origin. Am J Clin Pathol 1980;74:759-64.

- Bhaskar A, Kanvinde R. Neurothekeoma of the hand. J Hand 6. Surg Br 1999;24:631-3.
- 7. Schortinghuis J, Hille JJ, Singh S. Intraoral myxoid nerve sheath tumour. Oral Dis 2001;7:196-9.
- Fetsch JF, Laskin WB, Hallman JR, Lupton GP, Miettinen M. Neurothekeoma: An analysis of 178 tumors with detailed immunohistochemical data and long-term patient follow-up information. Am J Surg Pathol 2007;31:1103-4.
- Calonje E, Wilson-Jones E, Smith NP, Fletcher CD. Cellular 'neurothekeoma': An epithelioid variant of pilar leiomyoma. Morphological and immunohistochemical analysis of a series. Histopathology 1992;20:397-404.
- Katsourakis M, Kapranos N, Papanicolaou SI, Patrikiou A.

- Nerve-sheath myxoma (neurothekeoma) of the oral cavity: A case report and review of the literature. J Oral Maxillofac Surg 1996;54:904-6.
- Barnhill RL, Mihm MC Jr. Cellular neurothekeoma: A distinctive 11. variant of neurothekeoma mimicking nevomelanocytic tumors. Am J Surg Pathol 1990;14:113-20.
- Yamashaita N, Minami S, Yu M. Dermal nerve-sheath myxoma. J Dermatol 1990;17:564-8.

How to cite this article: Akhtar K, Zaheer S, Ray PS, Sherwani RK. Myxoid neurothekeoma: A rare soft tissue tumor of hand in a male toddler. Niger J Surg 2013;19:32-4.

Source of Support: Nil. Conflict of Interest: None declared.

#### Author Institution Mapping (AIM)

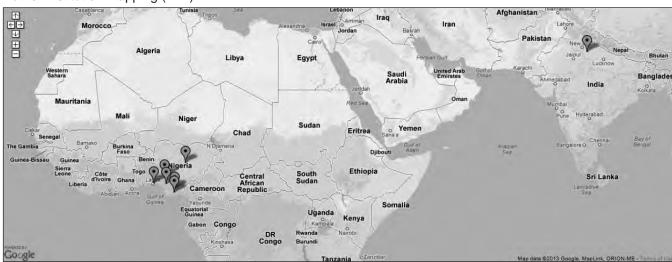

Please note that not all the institutions may get mapped due to non-availability of the requisite information in the Google Map. For AIM of other issues, please check the Archives/Back Issues page on the journal's website.