Neonatal umbilical inflammatory myofibroblastic tumor

Christoph H. Houben^a and Ruth Knüchel-Clarke^b

Inflammatory myofibroblastic tumors represent a tumor class of intermediate malignant potential predominantly seen in children and adolescents. Here is the first description of an inflammatory myofibroblastic tumor at the umbilicus of a neonate. In neonates the main sites of presentation are equally distributed between the thoracic and the abdominal region. In a third of the neonates the tumor is identified on an antenatal scan. The preferred treatment option is resection of the tumor. Spontaneous regression has been described. *Ann Pediatr Surg* 13:160–162 © 2017 Annals of Pediatric Surgery.

Introduction

Inflammatory myofibroblastic tumors (IMTs) are a rare entity of tumors with intermediate malignant potential [1–3]. We present a case of an umbilical IMT in a neonate and summarize the available literature as regards the presentation and management of IMTs in neonates [4–11].

Case study

The baby girl was born at term at home in a northeastern province of Nigeria. Her birth weight was 2.7 kg; her Apgar score remains unknown. An antenatal ultrasound scan was not available because of the very limited healthcare resources in this region. At the end of October 2011, the 5-day-old girl was presented to the regional hospital with a fleshy mass protruding from the umbilical region. Her general examination was unremarkable; there was no evidence of dysmorphic features. The maximal dimensions of the lesion were $\sim 5 \times 3$ cm (Fig. 1). The tumor was removed under local anesthesia (General anesthesia was not readily available in the low-resource setting of northeastern Nigeria.). A small transverse incision to the right of the umbilicus allowed access to the abdominal part of the protruding lesion. The intraabdominal component was smaller than expected and could easily be mobilized. There was no evidence of infiltration into nearby structures (e.g. round ligament/ ductus venosus). Furthermore, we could not identify a patent urachal or omphalomesenteric duct. Postoperative recovery and wound healing were uneventful.

On review of the hematoxylin and eosin-stained histology slides in a German laboratory, spindle cell proliferation accompanied by a mixed inflammatory cell infiltrate was identified. The spindle cells showed increased mitoses, but no atypical mitotic figures. Distinct cellular differentiation such as cartilage or muscle striation was not found. The overall picture represents an IMT (Fig. 2). Paraffin blocks for further immunohistochemical analysis, particularly to identify expression of anaplastic lymphoma kinase (ALK), were not available. Annals of Pediatric Surgery 2017, 13:160-162

Keywords: inflammatory myofibroblastic tumor, neonatal tumor, surgical resection, umbilicus

^aDepartment of Surgery, Federal Medical Center Yola, Adamawa State, Nigeria and ^bInstitute of Pathology, University Hospital RWTH Aachen, Aachen, Germany

Correspondence to Christoph H. Houben, MD, FRCS, Department of Surgery, 7/F Clinical Sciences Building (Rm 93001A), Prince of Wales Hospital, The Chinese University of Hong Kong, Hong Kong SAR, China Tel: +852 26323936; fax: +852 26489384; e-mail: chhouben@web.de

Received 29 October 2014 accepted 25 February 2015

At the first follow-up at around 4 weeks, the baby girl was well and thriving. She continued to develop appropriately at 6 months of age.

Discussion

On review of the literature, eight more neonates with IMT in various locations were identified (Table 1). The most common sites of presentation were the thorax and

Fig. 1

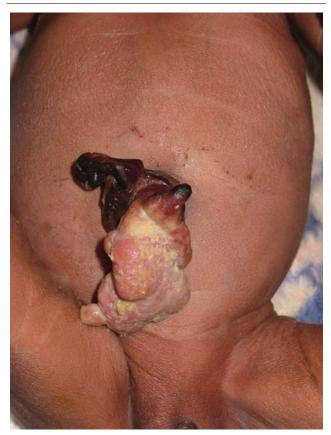

Inflammatory myofibroblastic tumor at the umbilicus of a neonate.

1687-4137 © 2017 Annals of Pediatric Surgery

DOI: 10.1097 /01.XPS.0000462545.01690.7a

Copyright © 2017 Annals of Pediatric Surgery. Unauthorized reproduction of this article is prohibited.

abdomen. Other anatomical regions were the brain, the parapharyngeal region, and the bladder [5,8,10]. Respiratory distress at birth is a leading symptom [4,7-9]. Antenatal identification of the tumor, or indirect signs of a lesion (e.g. hydrops), was observed in a third of the cases [6,7,9].

IMTs are a distinct entity within the group of so-called inflammatory pseudotumors [3]. IMTs are characterized by myofibroblastic spindle cells accompanied by an inflammatory infiltrate of variable degree [12]. IMT was first recognized in lung tissue by Brunn in 1939 and has since been identified in most organ systems [1,12–14]. Historically, IMTs were considered to arise as a result of an exaggerated reactive or reparative process to tissue injury [1]. However, since the identification of abnormalities on chromosome 2p23 leading to p80 and ALK expression in some IMTs, these tumors are considered neoplastic lesions with an intermediate neoplastic potential [10,15–17]. ALK expression is seen in around 50% of the tumors [2,10,15].

Fig. 2

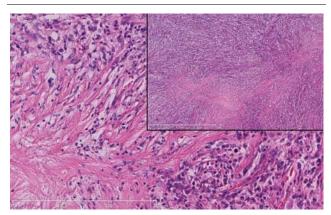

Spindle cell pattern of inflammatory myofibroblastic tumor. (hematoxylin and eosin staining; main picture scale bar $300 \,\mu$ m; top right picture scale bar $1 \,\text{mm}$).

There is evidence for local recurrence occurring in approximately a quarter of the affected patients; metastatic spread is rarely seen [3,17]. Overall, IMTs are most commonly seen in children and young adults, but they can occur throughout life [3,10]. Nearly two-thirds to three-quarters of the lesions are identified in the abdominopelvic region; one-fifth of the IMTs present in the thoracic cavity either affect the lungs directly or are located in the mediastinum [3,10].

The subgroup of neonates with IMT show an equal distribution between thoracic and abdominal presentation; probably a thoracic lesion is easily noticeable through symptoms such as respiratory distress compared with a relatively small abdominal mass (Table 1). Nevertheless, antenatal identification of the tumor was observed in a third of the cases [6,7,9].

The mainstay of treatment is surgical resection [17]. Castañón *et al.* [9] reported a large left-sided thoracic tumor, which was embolized before its successful surgical removal. The 'Italian Cooperative Group Studies' reported experience with chemotherapy in a small group of patients – mainly teenagers – with recurrence, although with variable response [17].

NSAIDs are being suggested as a treatment option because of their anti-inflammatory and antiangiogenic effects [18]. In some instances the use of NSAIDs resulted in tumor regression in older children, whereas others reported no response to NSAIDs [10,19]. Similarly, the anecdotal usage of steroids show mixed results: an elderly patient with a renal IMT showed a good response to steroids [20]. A neonate with a parapharngeal mass received steroids, which had no effect on the lesion; the baby died 5 weeks later of respiratory distress [8].

Spontaneous regression of the thoracic component after excision of the abdominal part of a multifocal IMT has been observed [7].

Table 1 Inflammatory myofibroblastic tumors in neonates

References	Gestation/age/sex	Presentation	Location	Treatment	Follow-up
Alobeid <i>et al.</i> [4]	35 weeks/1 day/female	Respiratory distress	Right thoracic mass	Lobectomy	12 months (NED)
Asanuma <i>et al.</i> [5]	FT/7 days/female	Hematuria	Bladder	Excision	12 months (NED)
Sirvent <i>et al.</i> [6]	39 weeks/4 months/male	Antenatal scan lumbar mass	Lumbar region	Excision	NS
Thompson <i>et al.</i> [7]	39 weeks/1 day/male	Antenatal scan abdominal and thoracic mass	Anterior abdominal wall and thoracic mass	Excision of abdominal tumor and regression of thoracic component	6 years (NED)
Klein <i>et al.</i> [8]	38 weeks/1 day/female	Inspiratory stridor	Pharynx	Steroids only	5 weeks (Died)
Castañón <i>et al.</i> [9]	38 weeks/1 day/male	Antenatal scan hydramnios, respiratory distress	Left thoracic mass	Embolization and excision	20 months (NED)
Coffin <i>et al.</i> [10]	FT/3 weeks/male	Unknown	Brain	Excision	NS
Fragoso et al. [11]	NS/28 days/female	Palpable abdominal mass	Adrenal region	Excision of adrenal mass and kidney	13 years (NED)
This study (2015)	FT/3 days/female	Visible tumor	Umbilicus	Excision	6 months (NED)

Age, age at operation; FT, full term; NED, no evidence of disease; NS, not specified.

Conflicts of interest

There are no conflicts of interest.

References

- Kovach SJ, Fischer AC, Katzman PJ, Salloum RM, Ettinghausen SE, Madeb R, Koniaris LG. Inflammatory myofibroblastic tumors. *J Surg Oncol* 2006; 94:385–391.
- 2 Gleason BC, Hornick JL. Inflammatory myofibroblastic tumours: where are we now? J Clin Pathol 2008; 61:428–437.
- 3 Coffin CM, Alaggio R. Fibroblastic and myofibroblastic tumors in children and adolescents. *Pediatr Dev Pathol* 2012; **15** (Suppl):127–180.
- 4 Alobeid B, Beneck D, Sreekantaiah C, Abbi RK, Slim MS. Congenital pulmonary myofibroblastic tumor: a case report with cytogenetic analysis and review of the literature. *Am J Surg Pathol* 1997; 21:610–614.
- 5 Asanuma H, Nakai H, Shishido S, Tajima E, Kawamura T, Morikawa Y, Kawamura T. Inflammatory pseudotumor of the bladder in neonates. Int J Urol 2000; 7:421-424.
- 6 Sirvent N, Hawkins AL, Moeglin D, Coindre JM, Kurzenne JY, Michiels JF, et al. ALK probe rearrangement in a t(2;11;2)(p23;p15;q31) translocation found in a prenatal myofibroblastic fibrous lesion: toward a molecular definition of an inflammatory myofibroblastic tumor family? *Genes Chromosomes Cancer* 2001; **31**:85–90.
- 7 Thompson RJ, Barrett AM, Dildey P. Congenital multifocal inflammatory pseudotumor: a case report. *J Pediatr Surg* 2003; **38**:E17–E19.
- 8 Klein AM, Schoem SR, Altman A, Eisenfeld L. Inflammatory myofibroblastic tumor in the neonate: a case report. *Otolaryngol Head Neck Surg* 2003; 128:145–147.
- 9 Castañón M, Saura L, Weller S, Prat J, Thio M, Sorolla JP, et al. Myofibroblastic tumor causing severe neonatal distress. Successful surgical resection after embolization. J Pediatr Surg 2005; 40:e9-e12.
- 10 Coffin CM, Hornick JL, Fletcher CD. Inflammatory myofibroblastic tumor: comparison of clinicopathologic, histologic, and immunohistochemical features including ALK expression in atypical and aggressive cases. *Am J Surg Pathol* 2007; **31**:509–520.

- 11 Fragoso AC, Eloy C, Estevão Costa J, Campos M, Farinha N, Lopes JM. Abdominal inflammatory myofibroblastic tumor a clinicopathologic study with reappraisal of biologic behavior. J Pediatr Surg 2011; 46:2076–2082.
- 12 Coffin CM, Watterson J, Priest JR, Dehner LP. Extrapulmonary inflammatory myofibroblastic tumor (inflammatory pseudotumor). A clinicopathologic and immunohistochemical study of 84 cases. Am J Surg Pathol 1995; 19: 859–872.
- 13 Brunn H. Two interesting benign lung tumors of contradictory histopathology. Remarks on the necessity for maintaining the chest tumor registry. J Thorac Cardiovasc Surg 1939; 9:119–131.
- 14 Houben CH, Chan A, Lee KH, Tam YH, To KF, Cheng W, Yeung CK. Inflammatory myofibroblastic tumor of the bladder in children: what can be expected? *Pediatr Surg Int* 2007; 23:815–819.
- 15 Cook JR, Dehner LP, Collins MH, Ma Z, Morris SW, Coffin CM, Hill DA. Anaplastic lymphoma kinase (ALK) expression in the inflammatory myofibroblastic tumor: a comparative immunohistochemical study. *Am J Surg Pathol* 2001; **25**:1364–1371.
- 16 Cessna MH, Zhou H, Sanger WG, Perkins SL, Tripp S, Pickering D, et al. Expression of ALK1 and p80 in inflammatory myofibroblastic tumor and its mesenchymal mimics: a study of 135 cases. *Mod Pathol* 2002; 15:931–938.
- 17 Alaggio R, Cecchetto G, Bisogno G, Gambini C, Calabrò ML, Inserra A, et al. Inflammatory myofibroblastic tumors in childhood: a report from the Italian Cooperative Group studies. *Cancer* 2010; **116**:216–226.
- 18 Applebaum H, Kieran MW, Cripe TP, Coffin CM, Collins MH, Kaipainen A, et al. The rationale for nonsteroidal anti-inflammatory drug therapy for inflammatory myofibroblastic tumors: a Children's Oncology Group study. J Pediatr Surg 2005; 40:999–1003.
- 19 Su W, Ko A, O'Connell T, Applebaum H. Treatment of pseudotumors with nonsteroidal antiinflammatory drugs. J Pediatr Surg 2000; 35:1635–1637.
- 20 Williams ME, Longmaid HE, Trey G, Federman M, Crosson AW. Renal failure resulting from infiltration by inflammatory myofibroblastic tumor responsive to corticosteroid therapy. *Am J Kidney Dis* 1998; **31**:E5.