

Case report

A case of enterobiasis presenting as post-traumatic-stress-disorder (PTSD): a curious case of the infection with predominant mental health symptoms, presenting for the first time in the settings of a refugee camp



Georgios Karamitros^{1,&}, Nikolaos Kitsos², Fotios Athanasopoulos³

¹Medical School, Aristotle University of Thessaloniki, Thessaloniki, Greece, ²Faculty of Medicine, University of Southampton, Southampton, United Kingdom, ³Medical School, University of Patra, Patra, Greece

[&]Corresponding author: Georgios Karamitros, Medical School, Aristotle University of Thessaloniki (AUTH), Administration Building (opposite AHEPA Hospital) University Campus 54124, Thessaloniki, Greece

Key words: Enterobiasis, oxyuriasis, enterobius vermicularis, helminth, refugees

Received: 26/05/2017 - Accepted: 07/06/2017 - Published: 13/06/2017

Abstract

Enterobiasis (oxyuriasis) is a common infection in human caused by *Enterobius vermicularis* (*E. vermicularis*), a human intestinal helminth. Because of the easy way of its transmission among people, it has an extremely high prevalence in overcrowded conditions, such as nurseries and primary schools. Oxyuriasis's symptoms are extremely diverse in children, ranging from nausea, diarrhea, insomnia, irritability, recurrent cellulitis, loss of appetite, nightmares and endometritis. Here we report a curious case of oxyuriasis in the settings of a refugee camp in Greece. The patient was a 10-year old Syrian female, who presented with unusual and vague symptoms like insomnia and irritability. Given the violent background of the Syrian warzone that the patient had escaped, she was firstly diagnosed with post traumatic stress disorder (PTSD) before eventually getting correctly diagnosed with enterobiasis. This infection is the first documented case of enterobiasis in the settings of a refugee camp and can highlight the unsanitary living conditions that refugees have to endure in those camps.

Pan African Medical Journal. 2017; 27:111 doi:10.11604/pamj.2017.27.111.12870

This article is available online at: http://www.panafrican-med-journal.com/content/article/27/111/full/

© Georgios Karamitros et al. The Pan African Medical Journal - ISSN 1937-8688. This is an Open Access article distributed under the terms of the Creative Commons Attribution License (http://creativecommons.org/licenses/by/2.0), which permits unrestricted use, distribution, and reproduction in any medium, provided the original work is properly cited.



Introduction

Enterobiasis (oxyuriasis) is a common infection in human caused by Enterobius vermicularis (E. vermicularis), a human intestinal helminth [1]. The most effective way of transmission of E. vermicularis is the direct contact between infected and non-infected people [2]. In most cases people acquire enterobiasis via the ingestion of eggs, especially in children contamination of their fingers happens usually because of the direct contact with their anus [3]. Because of the extremely easy way of its transmission among people, it has an extremely high prevalence in overcrowded conditions, such as nurseries and primary schools [4]. The prevalence of E vermicularis is evident around the world and especially in developing countries [5-7]. Oxyuriasis is mostly asymptomatic in adults, however its symptoms are extremely diverse in children, ranging from nausea, diarrhea, insomnia, irritability, recurrent cellulitis, loss of appetite, nightmares and endometritis [8, 9]. In extreme cases E. vermicularis can penetrate the submucosa layer of the bowel and can be fatal [10]. After systematic review of the current literature, we did not find any other published case reports indicating the outbreak of enterobiasis in refugees living in refugee camps. Given the versatility of the epidemiology of the refugee camp and the well established difficulties in health provision in the settings of the refugee camp [11], we were motivated to this case study.

Patient and observation

We report a case of oxyuriasis that took place in the refugee camp of Alexandria, Greece. The refugee camp hosts about 390 immigrants originated mostly from Syria and secondary from Iran and Pakistan. The sanitary conditions of the camp are below average thus providing the background for the development of infectious diseases and parasites such as the E. vermicularis. A 10year-old girl from Syria with free medical history, presented to our clinic in mid October, along with her father. The girl did not speak English or Greek, so the communication was very difficult. Finally we managed to find out from her father that the girl suffered from insomnia which started five days ago along with mild diffuse abdominal pain. Her father mentioned that she had lost her appetite. The girl suffered from nausea and vomiting, she was subfebrile (37.2° C) and her abdomen was slightly sensitive. Through her clinical examination we could witness that she was severely malnourished and according to her father she had lost 3 kilos. During the physical examination the abdomen was soft and slightly painful, especially in the lower right quadrant. Mcburney sign was negative. Ultrasonographically, no pathogical signs were found. We also carried out laboratory tests. The complete blood count showed normal Hb, with slight elevation of white blood cell count and eosinophilia $(2x10^{9}/L)$. Urine test (stick and culture), as well as, blood glucose level were within normal limits. Because of the nature of the symptoms of the girl, she has been assigned to a children psychologist.

Her symptoms of insomnia, irritability, food avoidance, decreased appetite and the violent background of war that she escaped in Syria seemed to indicate a mental disorder, most likely post traumatic stress disorder (PTSD). However, after a few days the girl and her father came back to the clinic in the refugee camp complaining that her symptoms have gotten a lot worse. This time, beside the sensitivity and the mild diffuse pain in the lower abdomen, the girl complained for itching at the perianal area. The clinical examination of the girl was within normal limits

(parameters); however the examination of the anal area showed scars from the scratches. The abovementioned findings suggest that the possibility of oxyuriasis was high. A piece of clear adhesive tape was used to collect a specimen from the perianal surface of the girl, for three consecutive mornings. The samples were mounted (adhesive side down) on a glass slide and screened under a light microscope using 109 and 409 magnifications by expert infectious diseases specialists and microbiologists in the AHEPA Hospital in Thessaloniki, Greece. The results of the microscopic examination showed the presence of oval shaped eggs, which is typical for the specific helminth. Samples were also received from the rest of their family members which were negative. With the diagnosis of Enterobiasis, the girl received the appropriate treatment, which consisted of two doses of albendazole, with each dose two weeks apart, in order to avoid reinfection. The post-treatment period was uneventful. After a 3 month follow-up period, the patient remains asymptomatic without any signs of recurrence.

Discussion

There is much research on the prevalence of enterobius vermicularis on children. [1, 12, 13] However, data that correlate the prevalence of this helminth on children living in refugee camps were nonexistent until today. Generally, oxyuriasis is an infection that occurs predominantly in areas and communities where the socioeconomic and environmental conditions are way below average, while the hygiene practice levels are low. In our setting, the refugee camp, despite the efforts of volunteers and personnel, the quality of living conditions are in the best case scenario characterized as borderline. These adverse living standards of the refugee camp have been identified by other research papers as well [11]. The aforementioned conditions and practices create the perfect background for the E vermicularis infection. Overcrowded settings and living in non-apartment shelters as well as the unsanitary conditions and failure to wash hands before meals are some significant factors that can increase the risk of acquiring enterobiasis [14]. Although, in our case, the child that eventually diagnosed with oxyuriasis did not have the typical symptoms and the patient initially presented with mental health symptoms like irritability, insomnia, decreased appetite and food avoidance which had never been described in oxyuriasis. Additionally, given the social background of the patient it was only natural for us to make the assumption that the patient suffered from a mental disorder and diagnose her with PTSD. It is well-mentioned in numerous researches that people and especially those who escape war zones and the terrifying images of war, most of the time, suffer from stress, anxiety and depression [11, 15]. In the literature there has been a controversy about which sex "male or females" are more susceptible to the parasite infections. Some studies suggest that males are at a higher risk because of their habits and outdoor activities [16] but other studies disagree with those findings [17]. In our case the patient was a female.

Enterobiasis can be easily transmitted among family members via contaminated hands or inhalation [12], however in our case the family members were healthy and the samples from their adhesive tapes came back negative. Microscopy for direct egg detection in the stool and species identification remains the gold standard and most commonly used technique for the evaluation of intestinal helminth infections [18]. (Figure 1, Figure 2, Figure 3, Figure 4, Figure 5). The other family members remained healthy and uninfected, most likely because they were educated by the doctors/us to be very cautious and thorough with their personal hygiene in order to avoid the spread of the helminthes. Although,

oxyuriasis is not, in general, considered to be a serious disease, there have been described cases of appendicitis that have been attributed to Enterobius vermicularis [19]. And especially in children the morbidity levels of the disease are significant [8]. Thankfully the two doses of albendazole that were prescribed as treatment to the patient were more than enough to counteract the infection. The post-treatment period was uneventful and there were not any complications until the 3-month follow up of the patient. It has been proposed by the World Health Organization (WHO) and there are sufficient studies which suggest that the annual preventive chemotherapy programs against schistosomiasis and soiltransmitted helminthiasis (like oxyuriasis) are cost effective and can radically prevent those diseases in communities with high prevalence and intensity of helminth infections [20]. Many ministries of health in developing countries have implemented the mass drug administration with a single dose of albendazole (400mg) without first establishing a diagnosis for every child. Given the aforementioned data and considering the fact that the majority of the population in a refugee camp comes from developing countries perhaps it would be advisable to implement those programs of mass drug administration in the settings of the refugee camps as well.

Conclusion

Infection from *E. vermivularis* happens predominantly in children due to poor living conditions and inadequate personal hygiene. This infection is the first documented case of enterobiasis in the settings of a refugee camp and can highlight the unsanitary living conditions that refugees have to endure in those camps. The manifestation of the disease was not typical in our case because it presented mostly with mental symptoms. The initial diagnosis was a false one, because there has been a misinterpretation of the symptoms which were rather vague and general. Doctors and health care providers should always be cautious and consider enterobiasis as an infection in these particular settings.

Competing interests

The authors declare no competing interest.

Authors' contributions

Karamitros Georgios drafted the manuscript, Kitsos Nikolaos helped with literature review and edited the final manuscript, Fotios Athanasopoulos contributed to the literature review. All authors share the idea for this case report and proof read the final manuscript.

Acknowledgements

We would like to thank the Laboratory of Primary Health Care, General Practice and Health Services Research- Medical School, Aristotle University of Thessaloniki, Greece for the scientific support. We would also like to thank Dr Jessica Ögren of the Microbiology laboratory, Region Jönköping County for providing her knowledge and guidance on the subject of helminthiasis

Figures

Figure 1: Microscopic caption of enterobious vermicularis eggs **Figure 2**: Microscopy of the egg of enterobius vermicularis which is approximately 25x60µm in size

Figure 3: Multiple enterobius vermicularis eggs in a microscopic caption

Figure 4: Microscopic image of enterobius vermicularis egg from specimen collected with a clear adhesive tape from the perianal area

Figure 5: Multiple enterobius vermicularis eggs under microscopic examination

References

- Kim DH, Yu HS. Effect of a one-off educational session about enterobiasis on knowledge, preventative practices and infection rates among schoolchildren in South Korea. PLoS One. 2014 Nov 5; 9(11): e112149. PubMed | Google Scholar
- Patsantara GG, Piperaki ET, Tzoumaka-Bakoula C, Kanariou MG. Immune responses in children infected with the pinworm Enterobius vermicularis in central Greece. J Helminthol. 2016 May; 90(3): 337-41.**PubMed | Google Scholar**
- Park JH, Han ET, Kim WH, Shin EH, Guk SM, Kim JL, Chai JY. A survey of Enterobius vermicularis infection among children on western and southern coastal islands of the Republic of Korea. Korean J Parasitol. 2005 Dec; 43(4): 129-34. PubMed | Google Scholar
- Ngg YW, Ng SB, Low JJ. Enterobius vermicularis infestation of the endometrium-a cause of menstrual irregularity and review of literature. Ann acad med Singapore. 2011 Nov; 40(11): 514-5. PubMed |Google Scholar
- Dutto M, Montù D, Raineri G. Enterobiasis in pediatric subjects in North-Western Italy: a study of home remedies. Ann Ig. 2012 Jan-Feb; 24(1): 81-4. PubMed | Google Scholar
- Kim DH, Cho MK, Park MK, Kang SA, Kim BY, Park SK, Yu HS. Environmental factors related to enterobiasis in a southeast region of Korea. Korean J Parasitol. 2013 Feb; 51(1): 139-42. PubMed |Google Scholar
- Neghina R, Dumitrascu V, Neghina AM, Vlad DC, Petrica L, Vermesan D, Tirnea L, Mazilu O, Olariu TR. Epidemiology of ascariasis, enterobiasis and giardiasis in a Romanian western county (Timis), 1993-2006. Acta Trop. 2013 Jan; 125(1): 98-101. PubMed | Google Scholar
- Wang S, Yao Z, Hou Y, Wang D, Zhang H, Ma J, Zhang L, Liu S. Prevalence of Enterobius vermicularis among preschool children in 2003 and 2013 in Xinxiang city, Henan province, Central China. Parasite. 2016; 23: 30. PubMed | Google Scholar
- Afrakhteh N, Marhaba Z, Mahdavi SA, Garoosian S, Mirnezhad R, Vakili ME, Shahraj HA, Javadian B, Rezaei R, Moosazadeh M. Prevalence of enterobius vermicularis amongst kindergartens and preschool children in Mazandaran Province, North of Iran. J parasit dis. 2016 Dec; 40(4): 1332-1336. PubMed |Google Scholar

- 10. Roberts L, Janovy J Jr. Foundations of parasitology. Mcgrawhill, New York. 2000. **Google Scholar**
- Kousoulis AA, Ioakeim-Ioannidou M, Economopoulos KP. Access to health for refugees in Greece: lessons in inequalities. Int J Equity health. 2016 Aug 2; 15(1): 122. PubMed | Google Scholar
- Kim DH, Son HM, Kim JY, Cho MK, Park MK, Kang SY, Kim BY, Yu HS. Parents' knowledge about enterobiasis might be one of the most important risk factors for enterobiasis in children. Korean Journal of parasitology. 2010; 48(2): 121-126. PubMed | Google Scholar
- Peixoto A, Goncalves R, Silva M, Gaspar R, Silva R, Portugal R, Macedo G. Eosinophilic ileocolitis due to enterobius vermicularis infection: a rare cause of anemia. International Journal of colorectal disease. 2015; 31(3): 1. PubMed | Google Scholar
- Amiri SA, Rahimi MT, Mahdavi SA, Moosazadeh M, Ramzani O, Koshk AF, Rosbehan R, Siyadatpanah SA. Prevalence of enterobius vermicularis infection among preschool children, Babol, North of Iran. J parasit dis. 2016 Dec; 40(4): 1558-1562. PubMed | Google Scholar
- 15. Redman EA, Reay HJ, Jones L, Roberts RJ. Self-reported health problems of asylum seekers and their understanding of the national health service: a pilot study. Public health. 2011 Mar;125(3):142-4.**PubMed | Google Scholar**

- Alsubaie ASR, Azazy AA, Omer EO, Al-Shibani LA, Al-Mekhlafi AQ, Al Khawlani FA. Pattern of parasitic infections as public health problem among schoolchildren: a compar-ative study between rural and urban areas. J Taibah Univ Med Sci. 2016; 11: 91-178. Google Scholar
- Azazy AA, Raja'a YA. Malaria and intestinal parasitosis among children presenting to the paediatric centre in Sana'a, Yemen. East mediterr health J. 2003 Sep-Nov; 9(5-6): 1048-53. PubMed | Google Scholar
- Yimer M, Hailu T, Mulu W, Abera B. Evaluation performance of diagnostic methods of intestinal parasitosis in school age children in Ethiopia. BMC Res Notes. 2015 Dec 26; 8: 820. PubMed | Google Scholar
- 19. Allen LN, Tsai AY. Unusual case of appendicitis. BMJ Case rep. 2016 Jun 30. **Google Scholar**
- Clarke NE, Clements AC, Doi SA, Wang D, Campbell SJ, Gray D, Nery SV. Differential effect of mass deworming and targeted deworming for soil-transmitted helminth control in children: a systematic review and meta-analysis. Lancet. 2017 Jan 21; 389(10066): 287-297. PubMed | Google Scholar

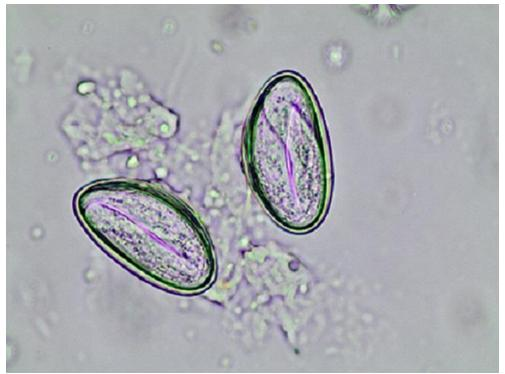

Figure 1: Microscopic caption of enterobious vermicularis eggs

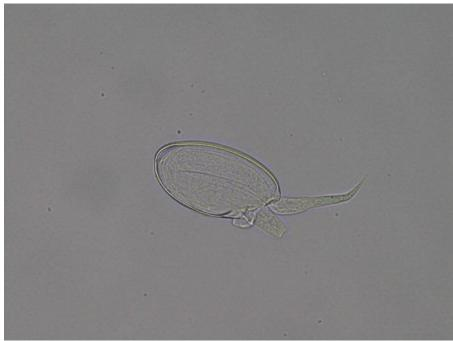

Figure 2: Microscopy of the egg of enterobius vermicularis which is approximately 25x60µm in size

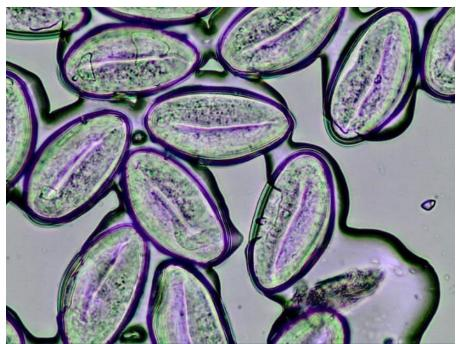

Figure 3: Multiple enterobius vermicularis eggs in a microscopic caption

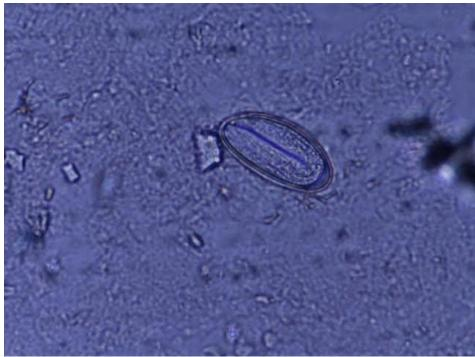

Figure 4: Microscopic image of enterobius vermicularis egg from specimen collected with a clear adhesive tape from the perianal area

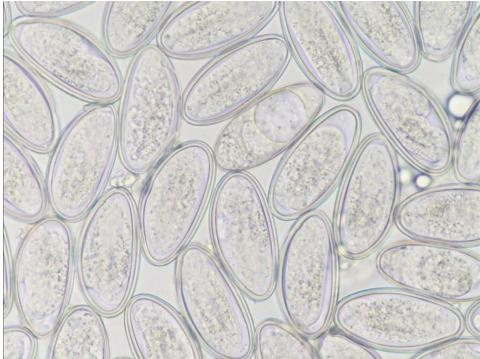

Figure 5: Multiple enterobius vermicularis eggs under microscopic examination