

# Images in medicine

## Avulsion of the tuberosity of the calcaneus, an unusual injury: case report

Abdellatif Benabbouha<sup>1,&</sup>, Abdelouab Jaafar<sup>1</sup>

<sup>1</sup>Service de Chirurgie Orthopédique et Traumatologique I, Hôpital Militaire d'Instruction Mohamed V, Rabat, Maroc

<sup>&</sup>Corresponding author: Abdellatif Benabbouha, Service de Chirurgie Orthopédique et Traumatologique I, Hôpital Militaire d'Instruction Mohamed V, Rabat, Maroc

Key words: Avulsion, tuberosity, calcaneus

Received: 03/02/2016 - Accepted: 17/02/2016 - Published: 25/03/2016

**Pan African Medical Journal. 2016; 23:132 doi:10.11604/pamj.2016.23.132.9022**

This article is available online at: <http://www.panafrican-med-journal.com/content/article/23/132/full/>

© Abdellatif Benabbouha et al. The Pan African Medical Journal - ISSN 1937-8688. This is an Open Access article distributed under the terms of the Creative Commons Attribution License (<http://creativecommons.org/licenses/by/2.0>), which permits unrestricted use, distribution, and reproduction in any medium, provided the original work is properly cited.

### Image in medicine

Avulsion calcaneal tuberosity fracture is an uncommon but potentially serious condition. Recent studies on the epidemiology of these specific fractures have demonstrated that avulsed calcaneal fractures account for 1.3% of all calcaneal fractures. It is therefore understandable that little has been written about these fractures. This type of injuries is usually caused by sudden muscular contraction of the Achilles tendon when the heel is flat on the ground. We report a very rare case of avulsion of the tuberosity of the calcaneus. A 47 year old male was admitted to the emergency department with pain and total functional impotence of his right lower limb after falling on the foot during a football game. The X-ray examination showed a displaced extra-articular fracture of the tuberosity of the calcaneus (A). The fixation of this fracture was carried out using an anterior-lateral approach, the large fragment was stabilized with two Kirschner wires (B). After reduction and healing, the patient recovered fully without clinical weakness of the triceps surae.



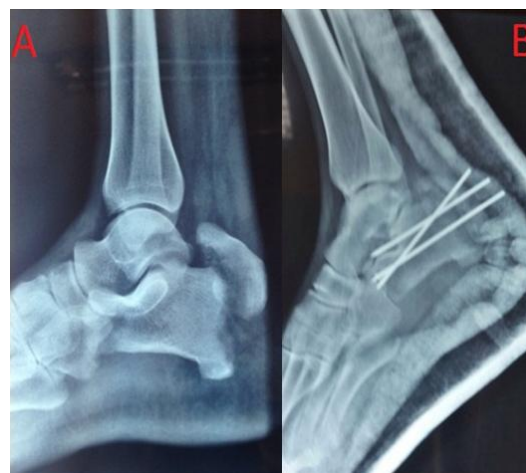

**Figure 1:** (A) radiographs of the right ankle demonstrating fracture of the tuberosity of the calcaneus; (B) X-ray on the first postoperative day