

Case report

Article Patellar aneurysmal bone cyst in children: a case report

Mounir Arroud^{1,8}, Karima Atarraf¹, Lamiae Chater¹, My Abderrahmane Afifi¹

¹Pediatric orthopedic department, Hassan II Hospital, Fes, Morocco

&Corresponding author: Arroud Mounir, Pediatric orthopedic department, Hassan II Hospital, Fes, Morocco, BP 2830 CP 30000 Fes Morocco

Key words: Patellar, aneurysm, cyst, bone, children

Received: 01/02/2012 - Accepted: 29/03/2012 - Published: 18/07/2012

Abstract

An aneurysmal bone cyst is rare in the patella. We report the case of a 9 year-old boy who presented with chronic pain and no previous trauma history. Treatment included curettage of the cyst and filling with a iliac bone graft. Ten months after surgery, the knee was mobile and painless and graft incorporation was good.

Pan African Medical Journal. 2012; 12:77

This article is available online at: http://www.panafrican-med-journal.com/content/article/12/77/full/

© Mounir Arroud et al. The Pan African Medical Journal - ISSN 1937-8688. This is an Open Access article distributed under the terms of the Creative Commons Attribution License (http://creativecommons.org/licenses/by/2.0), which permits unrestricted use, distribution, and reproduction in any medium, provided the original work is properly cited.



Introduction

An aneurysmal bone cyst is a benign aggressive bone lesion first described by Jaffe and Lichtenstein in 1942 [1]. It is typically an expansile osteolytic lesion consisting of blood-filled spaces and channels that are divided by con-nective tissue septa, which may contain osteoid tissue and osteoclastlike giant cells [2]. A neu-rysmal bone cysts comprise less that 1% of all primary bone tumors. There are few reported cases of aneurysmal bone cyst of the patella [3-11]. The most common extrapatellar site is the distal femur and proximal tibia, followed by the spine and pelvis [12]. We report a particularly young patient with an aneurysmal bone cyst of the patella treated by curettage and iliac grafting with good result.

Patient and observation

A 9-year old boy presented to the pediatric department with chronic right knee pain and swelling which had increased during the previous 3 months. There was no history of recent skin or other infections, trauma, fever, or constitutional symptoms or signs. His medical history and family history were non contributory. A physical examination revealed tenderness and swelling over the patella. The patient had a full, active range of knee movement.

Radiographs of the right knee showed an osteolytic lesion involving the hole patella. Endosteal scalloping and cortical thinning with mild expansion and a multi-loculated appearance was observed (**Figure 1**). Sagittal CT scan images showed a multi-loculated lesion in the patella (**Figure 2**).

An open bone biopsy of the patella with intraoperative frozen section was performed. The soft tissues appeared normal, but a thin anterior cortex of the patella was seen and punctured with an elevator. After removal of a large window of thin cortical bone, a large well-defined cavity filled with serosanguinous fluid was found. A rim of tissue that lined the cavity and curettings from within the cavity were sent for histologic analysis. The bony rim was scle¬rotic and intact. The posterior wall of the cavity was cartilaginous, but the patellar cartilage revealed no obvious violation of the joint surface. There was no evidence of malignancy. Intraoperative Gram stain and cultures were negative. The lesion was diagnosed as a bone cyst pending histologic analysis. Based on these intraoperative findings, the lesion was completely curetted. The periphery of the cavity was cauterized and then burred. The defect was packed with autologous iliac graft (**Figure 3**).

Histopathologic examination of the biopsy material revealed empty spaces outlined by thin septa made of spindle cells, randomly scattered benign giant cells, and capillaries in a collagenous matrix. The septa were made of fibrous connective tissue containing fine strands of imma¬ture woven bone. Fiber osteoid was observed in some septa. There were no mitoses or atypical cells. These histologic findings were consistent with an aneurysmal bone cyst.

Ten months after intralesional curettage and bone grafting, our patient returned to full activities without pain. He has regained full range of motion of his knee.

Discussion

Patellar tumors are uncommon, but almost 75% of these diagnosed in children and adults are benign [13]. Giant cell tumor and chondroblastoma are the most common benign patellar neoplasms whereas osteosarcoma is the most fre-quent primary malignancy [13]. Aneurysmal bone cysts account for less than 1% of primary bone tumours and have a predilection for the metaphysis of the long bones of the leg. Only 1 % of all aneurysmal bone cysts occur in the patella.

Most patients with primary patellar tumours are young and active, and give a history of knee pain, swelling, and related trauma.

Radiologically aneurysmal bone cysts appear as an eccentric or central osteolytic lesion with cortical expansion, giving a 'blown-out' appearance with extension into soft tissues. Trabeculae are rude at the periphery of the lesion but become delicate toward the center [14]. Osteolytic lesions are surrounded by bony septa and the surface of the intra-osseous border shows periosteal and new bone formation. Benign chondroblastoma and bony giant cell tumor must be considered in the differential diagnosis of aneurysmal bone cyst since these tumors usually show the same clinical and plain X-ray features.

CT scan and MRI display a better evaluation of internal architecture of the tumor. They demonstrate the presence of mineralization, expansion of the bone and changes in the cortex. They can also evaluate the extraosseous extent of the lesion. However, it is well known that neither CT scan nor MRI adds anything to plain radiographs in establishing the diagnosis of aneurysmal bone cyst [15].

Intralesional curettage and bone grafting are the pre-ferred treatment for benign patella tumors without articular involvement. Total patellectomy or patellar prosthesis is recommended for aggressive lesions that disrupt the patellar articular surface [7,9]. This technique is rarely used in children. Recurrence rates after curettage vary widely from 9% to 71%, with lesions of the humerus and femur most common [16,17]. Some authors have reported higher recurrence rates with aneurysmal bone cysts in children younger than 15 years [18]. The average time between surgery and initial recurrence was 7.6 months [17]. Repeated extended curet—tage and bone graft are recommended in the event of recurrence

Conclusion

Aneurysmal bone cysts is benign tumor that may mimic other tubular bone's benign tumors. Its occurrence in the patella in children is highly exceptional. The classic radiographic appearances are not specific. Consequently, the diagnosis is most often made by histopathological assessment. The preferred treatment is intralesional curettage and bone grafting

Competing interests

The authors declare no competing interests.

Authors' contribution

All the authors have contributed to this work in ways that complies to the ICMJE authorship criteria. The authors have read and approved the final version of this manuscript.

Figures

- Figure 1: Radiography of the right knee showing an osteolytic lesion involving the hole patella
- Figure 2: Sagittal CT scan image showing a multi-loculated lesion in the patella
- Figure 3: Radiography of the right knee showing the iliac graft packing of the patella

References

- 1. Jaffe HL, Lichtenstein L. Solitary unicameral bone cyst With emphasis on roentgen picture, the pathologic appearance and pathogenesis. Arch Surg. 1942;44:1004
- Dormans JP, Pill SG. Fractures through bone cysts: unicameral bone cysts, aneurysmal bone cysts, fibrous cortical defects, and nonossifying fibromas. Instr Course Lect. 2002;51:457-67. This article on PubMed
- 3. Castro MD, Irwin RB. Aneurysmal bone cyst of the patella. Am J Orthop (Belle Mead NJ). 1996 Oct;25(10):717-9. **This article on PubMed**
- 4. Copeland CX Jr, Enneking WF, Robbins WJ. Aneurysmal bone cyst of the patella. A report of two cases. Clin Orthop Relat Res. 1966 Mar-Apr;45:145-50. **This article on PubMed**
- Faris WF, Rubin BD, Fielding JW. Aneurysmal bone cyst of the patella: a case report. J Bone Joint Surg Am. 1978;60:711. This article on PubMed
- Kumar R, Dasan B, Malhotra A. Aneurysmal bone cyst of the patella: three-phase bone scintigraphic findings and differential diagnoses. Clin Nucl Med. 2000 Dec;25(12):1033-4. This article on PubMed
- 7. Linscheid RL, Dahlin DC. Unusual lesions of the patella. J Bone Joint Surg Am. 1966 Oct;48(7):1359-66. This article on PubMed
- 8. Mapelli S, Giraldi A. Aneurysmal bone cyst of the patella. Ital J Orthop Traumatol. 1984 Jun;10(2):267-70. This article on PubMed
- Mercuri M, Casadei R, Ferraro A, de Cristofaro R, Balladelli A, Picci P. Tumours of the patella. Int Orthop. 1991;15(2):115-20. This
 article on PubMed
- 10. Oh JH, Kim HH, Gong HS, Lee SL, Kim JY, Kim WS. Primary aneurysmal bone cyst of the patella: a case report. J Orthop Surg (Hong Kong). 2007 Aug;15(2):234-7. **This article on PubMed**
- 11. Pevny T, Rooney RJ. Case Report 876: Aneurysmal bone cyst of the patella. Skeletal Radiol. 1994 Nov;23(8):664-7. **This article on PubMed**
- 12. Mirra JM. Bone Tumors: Clinical, Radiologic and Pathologic Correlations. Philadelphia, PA: Lea & Febiger;1989:1233-1334
- 13. Mercuri M, Casadei R. Patellar tumors. Clin Orthop Relat Res. 2001 Aug;(389):35-46. This article on PubMed

- 14. Besse BE Jr, Dahlin DC, Ghormley RK, Pugh DG. Aneurysmal bone cysts: additional considerations. Clin Orthop. 1956;7:93-102. **This** article on **PubMed**
- 15. Arroud M, Afifi MA, Chbani L, Riffi AA, Bouabdallah Y. Giant-cell tumor of the fourth metacarpal bone in children: case report. J Pediatr Orthop B. 2010 Jan;19(1):86-9. **This article on PubMed**
- 16. Basarir K, Piskin A, Güçlü B, Yildiz Y, Saqlik Y. Aneurysmal bone cyst recurrence in children: a review of 56 patients. J Pediatr Orthop. 2007 Dec;27(8):938-43. **This article on PubMed**
- 17. Cottalorda J, Kohler R, Sales de Gauzy J, Chotel F, et al. Epidemiology of aneurysmal bone cyst in children: a multicenter study and literature review. J Pediatr Orthop B. 2004 Nov;13(6):389-94. **This article on PubMed**
- 18. Tillman BP, Dahlin DC, Lipscomb PR, Stewart JR. Aneurysmal bone cyst: an analysis of ninety-five cases. Mayo Clin Proc. 1968 Jul;43(7):478-95. **This article on PubMed**

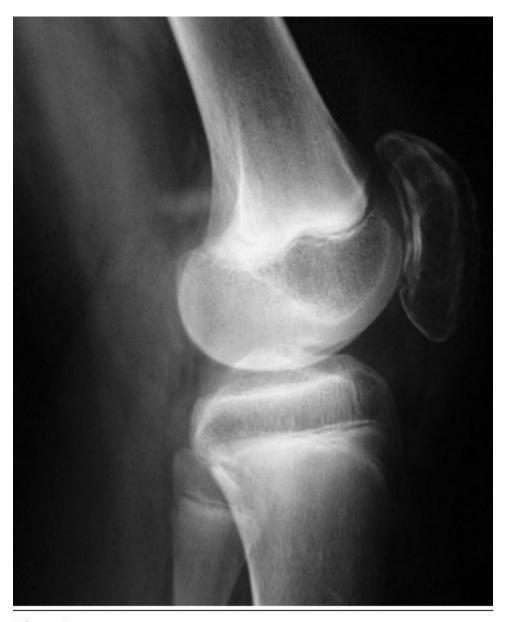

Figure 1 Radiography of the right knee showing an osteolytic lesion involving the hole patella

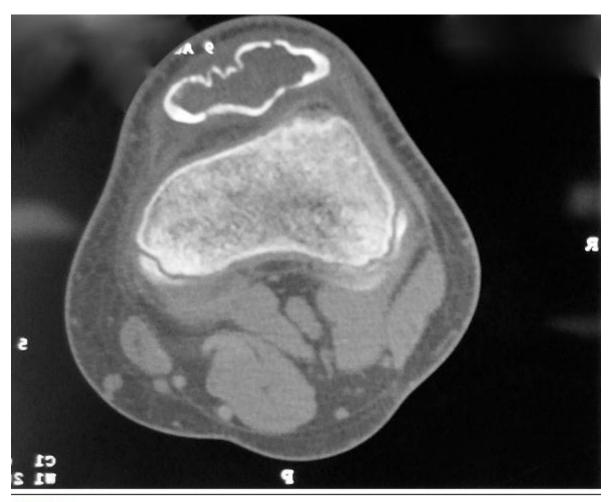

Figure 2 Sagittal CT scan image showing a multi-loculated lesion in the patella

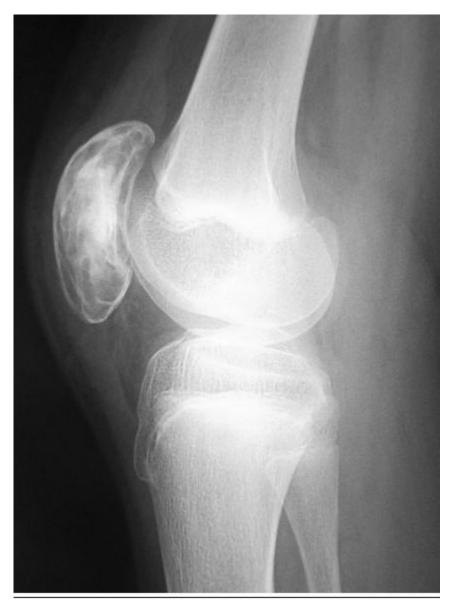

Figure 3
Radiography of the right knee showing the iliac graft packing of the patella