

HOSTED BY



ELSEVIER

Contents lists available at [ScienceDirect](http://www.sciencedirect.com)

The Egyptian Journal of Medical Human Genetics

journal homepage: www.sciencedirect.com

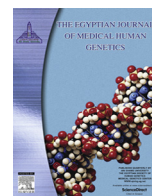

Case Report

Genetic study of the *NOTCH3* gene in CADASIL patientsSeyedeh Parisa Chavoshi Tarzjani^{a,1}, Seyed Abolhassan Shahzadeh Fazeli^{b,c,*},
Mohammad Hossein Sanati^d, Zahra Mirzayee^e ^a Department of Biological Sciences, Tehran North Branch, Islamic Azad University, Vafadar Blvd, Shahid Sadoghi Ave, Hakimieh Exit, Babaei Highway, Tehran 1651153311, Iran^b Iranian Biological Resource Center (IBRC), ACECR, No. 12, 10th Alley, Shahid Sabonchi St, Shahid beheshti Ave, Tehran 1533734716, Iran^c Departments of Molecular and Cellular Biology, Faculty of Basic Sciences and Advanced Technologies in Biology, University of Science and Culture, Bahar Ave, Shahid Ghomoushi Ave, Hemmat Highway, Ashrafi Esfehiani Blvd, Tehran 14619681, Iran^d National Institute for Genetic Engineering and Biotechnology, Pajohesh Blvd, Shahrak elmofofanavari pajooheh Ave, 15th km, Tehran-Karaj Highway, Tehran 1497716316, Iran^e Fazeli-Sanati Genetics Laboratory, Unit 2, No. 115, Ghaemmagham Farahani St., 7th Tir Sq., Tehran, Iran

ARTICLE INFO

Article history:

Received 29 March 2018

Accepted 6 May 2018

Available online 24 May 2018

Keywords:

CADASIL

NOTCH3

Mutation

Exon

ABSTRACT

Background: Cerebral autosomal-dominant arteriopathy with subcortical infarcts and leukoencephalopathy (CADASIL) is a monogenic, hereditary, neurological syndrome characterized by small vessel disease (SVD), stroke, vascular cognitive impairment and dementia. It is caused by mutations in the *NOTCH3* gene, affecting the number of cysteines in the extracellular domain of the receptor, causing protein misfolding and receptor aggregation. The pathogenic role of cysteine-sparing *NOTCH3* missense mutations in patients with typical clinical CADASIL syndrome is unknown. No therapies are available for this condition.

Objective: Genetic study of the *NOTCH3* gene in CADASIL patients who were referred to the Fazeli-Sanati Genetics Laboratory.

Subjects and methods: Peripheral blood samples were collected from 10 CADASIL patients to extract genomic DNA. DNA sequences of exons 2–8, 11–12 and 18–19, where *NOTCH3* mutations are typically located; were amplified by using PCR and analyzed by direct sequencing.

Results: 11 *NOTCH3* exons were analyzed. Homozygous IVS7 + 15A>G mutation were found in five patients, Homozygous IVS7 + 16A>G mutation in one patient, Heterozygous for the Pro109Thr and Pro203His mutations in one patient, which were not reported previously. Heterozygous C395R and R153C mutations were found in two patients. One of the patients has no mutation in 11 analyzed *NOTCH3* exons.

Conclusion: We found four novel mutations (P109T, P203H, IVS7 + 15A>G and IVS7 + 16A>G) and 2 reported *NOTCH3* mutations. Exon 4 and Intron 7 are hotspots in the patients we examined with the *NOTCH3* mutations. These findings broaden the mutational spectrum of CADASIL.

© 2018 Ain Shams University. Production and hosting by Elsevier B.V. This is an open access article under the CC BY-NC-ND license (<http://creativecommons.org/licenses/by-nc-nd/4.0/>).

1. Introduction

Cerebral autosomal dominant arteriopathy with subcortical infarcts and leukoencephalopathy (CADASIL) is an adult-onset inherited small artery disease characterized by non-hypertensive, non-arteriosclerotic, small arterial granular degeneration [1,2].

The main clinical manifestations of CADASIL are progressive white matter lesions and recurrent strokes leading to disability, migraine with aura and dementia with early death [3–6].

In the case of CADASIL the presence of granular osmiophilic material (GOM), in close association with smooth muscle cells, pericytes and endothelial cells are very important for diagnosis [7,8]. The other critical point is analyzing all the exons of the *NOTCH3* gene to find the mutation that causes the pathology [6,9].

The mean age of onset of clinical symptoms is the mid-forties (for stroke onset is approximately 46 years; for dementia, the mean age of onset is 55) [10]. However, in recent studies, 52 years for males and 57 for females have been described [11]. CADASIL has been reported in various populations worldwide [5,12].

Peer review under responsibility of Ain Shams University.

* Corresponding author at: Iranian Biological Resource Center (IBRC), No. 12, 10th Alley, Shahid Sabonchi St, Shahid beheshti Ave, Tehran, Iran.

E-mail addresses: shfazeli@yahoo.com, fazeli@ibrc.ir (S.A. Shahzadeh Fazeli).

¹ 13th Unit, No. 18, Yas Alley, Ostad Hassan banna Ave, Heravi Sq., Tehran 1673943386, Iran.

<https://doi.org/10.1016/j.ejmhg.2018.05.001>

1110-8630/© 2018 Ain Shams University. Production and hosting by Elsevier B.V.

This is an open access article under the CC BY-NC-ND license (<http://creativecommons.org/licenses/by-nc-nd/4.0/>).

Table 1
The *NOTCH3* gene mutations reported in the present study.

| Patient number | Gender | Age | NOTCH3 mutation | Exon | Intron | Homozygous/Heterozygous | Reported/Novel |
|----------------|--------|-----|--|--------|--------|-------------------------|----------------|
| 1 | Male | 71 | IVS7 + 15A>G | | 7 | Homozygous | Novel |
| 2 | Female | 32 | Cys 395 Arg T>C | 7 | | Heterozygous | Reported |
| 3 | Male | 48 | Arg 153 Cys C>T | 4 | | Heterozygous | Reported |
| 4 | Male | 42 | IVS7 + 16A>G | | 7 | Homozygous | Novel |
| 5 | Female | 51 | IVS7 + 15A>G | | 7 | Homozygous | Novel |
| 6 | Male | 70 | IVS7 + 15A>G | | 7 | Homozygous | Novel |
| 7 | Female | 22 | IVS7 + 15A>G | | 7 | Homozygous | Novel |
| 8 | Female | 44 | IVS7 + 15A>G | | 7 | Homozygous | Novel |
| 9 | Female | 26 | No mutation in 11 analyzed <i>NOTCH3</i> exons | – | – | – | – |
| 10 | Female | 57 | Pro109Thr Pro203His | 3 4 | | Heterozygous | Novel |

This disease caused by mutation of the *NOTCH3* gene, leads to degeneration and loss of vascular smooth muscle cells [13–15]. *NOTCH3* gene is located on the 19p13 chromosome, which encodes a transmembrane receptor [6,16]. This single-pass transmembrane receptor consists of three domains: a large extracellular domain (ECD) with 34 tandem epidermal growth factor-like (EGF) repeats encoded by exons 2–24, where *NOTCH3* mutations are typically located; a transmembrane domain; and an intracellular domain (ICD) [7,17,18].

NOTCH3 is composed of 33 exons and 2321 amino acids [13]. The presence of only one mutation in one of the two alleles leads to CADASIL, because the pathogenic mutations are dominant for this disease [19].

The studies done so far indicate that almost all of the pathogenic mutations are missense mutations that result in changes in the number of cysteines, with a strong clustering of mutations in exons 4 [14,19], although some studies indicate that there are mutations associated with CADASIL that do not affect the number of cysteines. However, the pathogenic role of these mutations is uncertain [7]. So far more than 230 mutations have been reported in the *NOTCH3* gene, which is associated with CADASIL [6].

In the present study, we examined the *NOTCH3* gene mutations in ten diagnosed CADASIL patients and report four novel splicing mutations of the *NOTCH3* gene.

2. Subjects and methods

A total of 10 CADASIL patients, who were referred to the Fazel-Sanati Genetics Laboratory for the detection of the *NOTCH3* gene mutations in genomic DNA were chosen. The subjects participated in this study with their written informed consent.

Whole blood was collected by venipuncture in tubes containing EDTA. Genomic DNA was extracted from peripheral blood using routine procedures. The concentration and purity of DNA samples were determined by spectrophotometric analysis.

Sequencing of the exons 2–8 and 11, 12, 18, 19 (both coding regions and intron/exon boundaries), which are mutational hotspots of the *NOTCH3* gene, was undertaken using PCR amplification and direct Sanger sequencing. The amplified PCR products of the *NOTCH3* gene visualized on a 2% agarose gel. <https://blast.ncbi.nlm.nih.gov/> was used to align sequences data with *NOTCH3* reference DNA sequence to identify pathogenic mutations.

3. Results

Ten patients diagnosed with CADASIL were selected for this study. The mean age at the time of collection of CADASIL patients was 46.3 years. Six out of the ten patients were females (60%) and four were males (40%). All of the patients were of Iranian origin.

In the total of ten patients, DNA molecular analysis was performed for 11 exons of the *NOTCH3* gene. Direct sequencing of

exons 2–8, 11, 12 and 18, 19 and intron/exon boundaries in clinically suspected patients identified 6 mutations.

The mutations were: IVS7 + 15A>G, IVS7 + 16A>G, C395R, R153C, P109T and P203H (Table 1). Heterozygous missense mutations were identified in exons 7 and 4 (p.Cys395Arg, p.Arg153Cys); Patient number nine did not involve the mutation in examined exons of the *NOTCH3* gene.

The highest numbers of mutations were found in intron 7 (n = 6), followed by exon 4 (n = 2), Exons 3 and 7, each had one mutation in two patients, and the examined mutations of the *NOTCH3* gene are shown in Table 1. The most common mutation was IVS7 + 15A>G in intron 7.

In total six variants including two known mutations and four novel mutations in ten patients were identified.

4. Discussion

CADASIL is an inherited arteriopathy and a rare neurological disorder in the general population, but the most frequent non-atherosclerotic monogenic hereditary degenerative vascular cerebral disease [13,20,21]. In 1997 the *NOTCH3* gene was found to be the cause of CADASIL that is composed of 33 exons and its product is a 2321 amino acid [13,22,23].

Ten patients with CADASIL from Iranian population were recruited in the present study and performed genetic sequencing of the 11 exons of the *NOTCH3* gene.

In our study we identified four novel mutations, two homozygous mutations IVS7 + 15A>G in intron 7 of the *NOTCH3* gene and two heterozygous mutations predicting amino acid change from proline to threonine at position 109 (Pro109Thr) and proline to histidine at nucleotide 203 (Pro203His). Furthermore we identified 2 heterozygous missense mutations (p.Cys395Arg, p.Arg153Cys) respectively in exons 7 and 4, which do not affect the number of cysteines, unlike almost all of the pathogenic mutations associated with CADASIL syndrome. However one of the patients had no mutation in the considered exons of the *NOTCH3* gene.

Our findings broaden the mutation spectrum of *NOTCH3* and suggest that in patients with CADASIL should consider the sequencing of the 11 exons in *NOTCH3* gene.

In German, Greek, Caucasian and Japanese populations the *NOTCH3* mutations were previously showed to cluster in exons 2–6, especially in exon 4 [24–30]. In Chinese populations higher frequency of mutations were clustered in exons 3, 4, 11 [20,31]. The *NOTCH3* gene analysis revealed mutations on exons 22 in Kashmir and Italian patients [2,32,33].

In Italian studies the highest percentage of mutations were found in exons 3 and 4, but in exons 4 and 11 was noted in the center and characterized by a recurrent mutation p.Arg607Cys [20,34]. In another study a heterozygous deletion mutation was identified in intron 3 (c.341-26_24delAAC) [35].

In a recent report of 29 Korean mutation carriers the exon 11 contributed the most and p.Arg544Cys were relatively common, while the ratio of mutations in exon 4 was extremely low [20,36].

In our study which included patients from Iran, the intron 7 and exon 4 were considered to be a “hot region”. Nevertheless the mutation IVS7 + 15A>G was ranked in the first place of the mutational spectrum in our subjects.

Analyses of four novel mutations were identified in this study in other family members of the patients to confirm these findings and complete investigation of the *NOTCH3* gene, using NGS method, would be needed in future studies.

In addition, for one of the patients who had no mutations in her examined exons, despite the presence of symptoms of CADASIL, analysis of other exons of the *NOTCH3* gene is suggested.

5. Conclusion

We found four novel mutations and 2 reported *NOTCH3* mutations in CADASIL patients that expand the genetic spectrum of this disease. Our work also indicates that *NOTCH3* mutations are clustered in exon 4 and intron 7 in the patients we examined.

Conflict of interest

None.

Acknowledgements

The authors thank the patients for their cooperation in the study. Special thanks to Mr. Bahram Saniei for English editing.

References

- Chabriat H, Vahedi K, Iba-Zizen MT, Joutel A, Nibbio A, Nagy TG, et al. Clinical spectrum of CADASIL: a study of 7 families. Cerebral autosomal dominant arteriopathy with subcortical infarcts and leukoencephalopathy. *Lancet* 1995;346(8980):934–9.
- Abou Al-Shaar H, Qadi N, Al-Hamed MH, Meyer BF, Bohlega S. Phenotypic comparison of individuals with homozygous or heterozygous mutation of *NOTCH3* in a large CADASIL family. *J Neurol Sci* 2016;367:239–43.
- Baudrimont M, Dubas F, Joutel A, Tournier-Lasserre E, Bousser MG. Autosomal dominant leukoencephalopathy and subcortical ischemic stroke. A clinicopathological study. *Stroke* 1993;24(1):122–5.
- Markus HS, Martin RJ, Simpson MA, Dong YB, Ali N, Crosby AH, et al. Diagnostic strategies in CADASIL. *Neurology* 2002;59(8):1134–8.
- Herve D, Chabriat H. Cadasil. *J Geriatr Psychiatry Neurol* 2010;23(4):269–76.
- Joutel A, Corpechot C, Ducros A, Vahedi K, Chabriat H, Mouton P, et al. Notch3 mutations in CADASIL, a hereditary adult-onset condition causing stroke and dementia. *Nature* 1996;383(6602):707–10.
- Muino E, Gallego-Fabrega C, Cullerell N, Carrera C, Torres N, Krupinski J, et al. Systematic review of cysteine-sparing *NOTCH3* missense mutations in patients with clinical suspicion of CADASIL. *Int J Mol Sci* 2017;18(9).
- Ishiko A, Shimizu A, Nagata E, Takahashi K, Tabira T, Suzuki N. Notch3 ectodomain is a major component of granular osmiophilic material (GOM) in CADASIL. *Acta Neuropathol* 2006;112(3):333–9.
- Dieu JH, Veyckemans F. Perioperative management of a CADASIL type arteriopathy patient. *Br J Anaesth* 2003;91(3):442–4.
- Adib-Samii P, Brice G, Martin RJ, Markus HS. Clinical spectrum of CADASIL and the effect of cardiovascular risk factors on phenotype: study in 200 consecutively recruited individuals. *Stroke* 2010;41(4):630–4.
- Moreton FC, Razvi SS, Davidson R, Muir KW. Changing clinical patterns and increasing prevalence in CADASIL. *Acta Neurol Scand* 2014;130(3):197–203.
- Joutel A, Dodick DD, Parisi JE, Cecillon M, Tournier-Lasserre E, Bousser MG. De novo mutation in the *Notch3* gene causing CADASIL. *Ann Neurol* 2000;47(3):388–91.
- Wesolowski W, Dziewulska D, Koziarska M, Izzycka-Swieszewska E. Cerebral autosomal dominant arteriopathy with subcortical infarcts and leukoencephalopathy (CADASIL) – literature review apropos an autopsy case. *Pol J Pathol* 2015;66(3):323–9.
- Chabriat H, Joutel A, Dichgans M, Tournier-Lasserre E, Bousser MG. Cadasil. *Lancet Neurol* 2009;8(7):643–53.
- Sacco S, Degan D, Carolei A. Diagnostic criteria for CADASIL in the international classification of headache disorders (ICHD-II): are they appropriate? *J. Headache Pain* 2010;11(3):181–6.
- Dziewulska D, Lewandowska E. Pericytes as a new target for pathological processes in CADASIL. *Neuropathology* 2012;32(5):515–21.
- Meng H, Zhang X, Yu G, Lee SJ, Chen YE, Prudovsky I, et al. Biochemical characterization and cellular effects of CADASIL mutants of *NOTCH3*. *PLoS One* 2012;7(9):e44964.
- Duering M, Karpinska A, Rosner S, Hopfner F, Zechmeister M, Peters N, et al. Co-aggregate formation of CADASIL-mutant *NOTCH3*: a single-particle analysis. *Hum Mol Genet* 2011;20(16):3256–65.
- Opherck C, Duering M, Peters N, Karpinska A, Rosner S, Schneider E, et al. CADASIL mutations enhance spontaneous multimerization of *NOTCH3*. *Hum Mol Genet* 2009;18(15):2761–7.
- Chen S, Ni W, Yin XZ, Liu HQ, Lu C, Zheng QJ, et al. Clinical features and mutation spectrum in Chinese patients with CADASIL: a multicenter retrospective study. *CNS Neurosci Ther* 2017;23(9):707–16.
- Craggs LJ, Yamamoto Y, Deramecourt V, Kalaria RN. Microvascular pathology and morphometrics of sporadic and hereditary small vessel diseases of the brain. *Brain Pathol* 2014;24(5):495–509.
- Wang T, Baron M, Trump D. An overview of Notch3 function in vascular smooth muscle cells. *Prog Biophys Mol Biol* 2008;96(1–3):499–509.
- Tikka S, Mykkanen K, Ruchoux MM, Bergholm R, Junna M, Poyhonen M, et al. Congruence between *NOTCH3* mutations and GOM in 131 CADASIL patients. *Brain* 2009;132(Pt 4):933–9.
- Schwaag S, Evers S, Schirmacher A, Stogbauer F, Ringelstein EB, Kühlenbaumer G. Genetic variants of the *NOTCH3* gene in migraine – a mutation analysis and association study. *Cephalalgia* 2006;26(2):158–61.
- Mandellos D, Limbitaki G, Papadimitriou A, Anastasopoulos D. Cerebral autosomal dominant arteriopathy with subcortical infarcts and leukoencephalopathy (CADASIL) in a Greek family. *Neurol Sci* 2005;26(4):278–81.
- Konialis C, Hagnefelt B, Kokkali G, Pantos C, Pangalos C. Pregnancy following preimplantation genetic diagnosis of cerebral autosomal dominant arteriopathy with subcortical infarcts and leukoencephalopathy (CADASIL). *Prenat Diagn* 2007;27(11):1079–83.
- Joutel A, Vahedi K, Corpechot C, Troesch A, Chabriat H, Vayssières C, et al. Strong clustering and stereotyped nature of Notch3 mutations in CADASIL patients. *Lancet* 1997;350(9090):1511–5.
- Ueda A, Ueda M, Nagatoshi A, Hirano T, Ito T, Arai N, et al. Genotypic and phenotypic spectrum of CADASIL in Japan: the experience at a referral center in Kumamoto University from 1997 to 2014. *J Neurol* 2015;262(8):1828–36.
- Uyama E, Tokunaga M, Suenaga A, Kotorii S, Kamimura K, Takahashi K, et al. Arg133Cys mutation of Notch3 in two unrelated Japanese families with CADASIL. *Intern Med* 2000;39(9):732–7.
- Oki K, Nagata E, Ishiko A, Shimizu A, Tanaka K, Takahashi K, et al. Novel mutation of the *Notch3* gene in a Japanese patient with CADASIL. *Eur J Neurol* 2007;14(4):464–6.
- Liu X, Zuo Y, Sun W, Zhang W, Lv H, Huang Y, et al. The genetic spectrum and the evaluation of CADASIL screening scale in Chinese patients with *NOTCH3* mutations. *J Neurol Sci* 2015;354(1–2):63–9.
- Rinnoci V, Nannucci S, Valenti R, Donnini I, Bianchi S, Pescini F, et al. Cerebral hemorrhages in CADASIL: report of four cases and a brief review. *J Neurol Sci* 2013;330(1–2):45–51.
- Bianchi S, Zicari E, Naraguccio A, Di Donato I, Pescini F, Nannucci S, et al. CADASIL in central Italy: a retrospective clinical and genetic study in 229 patients. *J Neurol* 2015;262(1):134–41.
- Dotti MT, Federico A, Mazzei R, Bianchi S, Scali O, Conforti FL, et al. The spectrum of *Notch3* mutations in 28 Italian CADASIL families. *J Neurol Neurosurg Psychiatry* 2005;76(5):736–8.
- Bianchi S, Dotti MT, Gallus GN, D'Eramo C, Di Donato I, Bernardi L, et al. First deep intronic mutation in the *NOTCH3* gene in a family with late-onset CADASIL. *Neurobiol Aging* 2013;34(9):2234. e9–12.
- Kim YE, Yoon CW, Seo SW, Ki CS, Kim YB, Kim JW, et al. Spectrum of *NOTCH3* mutations in Korean patients with clinically suspicious cerebral autosomal dominant arteriopathy with subcortical infarcts and leukoencephalopathy. *Neurobiol Aging* 2014;35(3):726. e1–6.