

Niger. J. Physiol. Sci. 34 (June 2019) 011-016 www.njps.com.ng

Coconut Water Prevents Renal and Hepatic Changes in Offspring of Monosodium Glutamate-Treated Wistar Rat Dams

Kunle-Alabi O. T.*, Akindele O. O., Charles K. J. and Raji Y

Laboratory for Reproductive Physiology and Developmental Programming, Department of Physiology, College of Medicine, University of Ibadan, Ibadan, Nigeria.

Summary: Monosodium glutamate (MSG) is a widely-consumed taste enhancer which has been implicated in the aetiology of renal and hepatic dysfunction in adults and their offspring. There is increasing evidence on the therapeutic properties of Coconut Water (CW) in kidney and liver disorders. This study investigated the effects of CW on renal and hepatic functions in offspring of MSG-fed dams. Twelve female Wistar rats (120 – 140 g) were grouped into four as follows; Control (10 ml/Kg distilled water), MSG (0.08 mg/Kg), CW (10 ml/Kg) and MSG+CW. Treatments were given orally daily commencing two weeks prior to mating, throughout mating and gestation until parturition. All dams received standard rodent diet and drinking water *ad libitum* throughout the study. After weaning on Post-Natal Day (PND) 28, serum was obtained from offspring for assay of liver and renal function. Histological analysis of the livers and kidneys were performed on both dams and offspring. There was no significant difference in liver enzymes, urea, creatinine and albumin levels amongst the offspring on PND 28. However, liver and kidney sections from MSG dams and their offspring. These observations suggest that coconut water protects against monosodium glutamate-induced renal and hepatic dysfunction in dams and offspring. **Keywords:** Monosodium glutamate, *Cocos nucifera* water, Foetal programming, Kidney, Liver.

©Physiological Society of Nigeria

*Address for correspondence: mrskalabi@yahoo.com; Mobile: +2348033790310

Manuscript Accepted: April, 2019

INTRODUCTION

Monosodium glutamate (MSG), the sodium salt of glutamic acid, is a commonly used food additive. Though the arguments for and against the safety of MSG have remained inconclusive, but still ongoing (Walker and Lupien, 2000; Ataseven *et al.*, 2016), MSG is generally considered safe for human consumption even during pregnancy and lactation (Walker and Lupien, 2000; Freeman, 2006; Beyreuther *et al.*, 2007). This is quite confusing as there have been reports of sensitivity reactions to MSG (ie. the MSG symptom complex) and its consumption has also been associated with growth retardation, neuronal degeneration and endocrine dysfunctions in neonates (Olney, 1969; Bakke *et al.*, 1978; Yang *et al.*, 1997; Walker and Lupien, 2000).

Changing cultural and societal habits is always a tall order, hence discouraging the consumption of MSG during pregnancy, especially in the absence of conclusive facts, may not be achievable. To forestall any possible side effects to offspring, a more practical solution is to recommend an acceptable antidote to mothers. Coconut water was explored in this study. Coconut water is the liquid endosperm of the *Cocos nucifera* fruit. *Cocos nucifera* is a monospecie palm, commonly found in the tropics and its fruit's endosperm and its fruit's endosperm is a highly nutritious, non-toxic drink (Agyemang-Yeboah, 2011; Prades *et al.*, 2012a). The protective and therapeutic effects of coconut water have been reported in virtually every body system and in several disease states; including those affecting the renal and hepatic systems (DebMandal and Mandal, 2011; Yong *et al.*, 2009). In addition, Coconut water has been reported to prevent the foetal programming effects of harmful maternal diets on renal and hepatic functions of offspring (Lans, 2007; Kunle-Alabi *et al.*, 2015; 2016). Hence, the aim of this study was to investigate the effects of coconut water on the livers and kidneys of offspring from dams fed a nutritional daily dose of monosodium glutamate and their offspring.

MATERIALS AND METHODS

Experimental Animals

All procedures involving animals in this study conformed to the guiding principles for research involving animals as recommended by the guidelines for laboratory animal care of the National Institute of Health (NIH publication no. 85-23, revised 1996). Twelve female Wistar rats weighing 120 - 140 g obtained from the Central Animal House, College of Medicine, University of Ibadan and four provenbreeder male Wistar rats weighing 140 - 150 g obtained from the Laboratory for Reproductive Physiology and Developmental Programming, Department of Physiology, College of Medicine, University of Ibadan were used for the study.

Monosodium Glutamate

Monosodium glutamate (MSG) of approximately 99% purity (Caraway Foods International Nigeria Limited) was used for this study. The MSG was dissolved in distilled water and administered at a dose of 0.08 mg/Kg body weight daily (Zia *et al.*, 2014).

Coconut Water

Coconut fruits were obtained from a local farm in Ibadan, Oyo state, Nigeria and authenticated at the Department of Botany, University of Ibadan, Ibadan, Nigeria. Fresh coconut water was obtained daily by drilling a hole through the germinal pore of each fruit. Coconut water was administered orally at a dose of 10 ml/Kg body weight daily which has previously been reported to protect offspring from the effects of adverse maternal diet (Kunle-Alabi *et al.*, 2015).

Experimental protocol

The female rats were divided into four groups of three rats each and their respective treatments are listed as follows;

- 1. Control (10 mL/Kg distilled water)
- 2. MSG (0.08 mg/Kg monosodium glutamate)
- 3. CW (10 mL/Kg coconut water)
- **4. MSG+CW** (0.08 mg/Kg monosodium glutamate and 10 mL/Kg coconut water).

Treatments were given daily via oral gavage starting two weeks before mating commenced, during mating and throughout the gestation period. All treatments were stopped at parturition.

Mating

The female animals were paired with the proven breeder males at the ratio 1:3 (male to female). Mating was confirmed by the observation of spermatozoa in vaginal smears after which the dams were separated into individual breeding cages.

Sample collection

Dams were allowed to litter naturally at which time (i.e. parturition) all treatments ceased. They were allowed to nurse their own respective offspring until Post-Natal Day (PND) 28 (Oštádalová and Babický, 2012; Lutsyk *et al.*, 2013). On PND 28, one male and one female offspring were randomly selected from each dam and were anesthetised along with the dam using sodium thiopentone (Tanimura *et al.*, 1967; Nasrolahi *et al.*, 2013). Blood was then collected from the offspring through cardiac puncture into plain bottles and centrifuged to obtain serum for analysis. The kidneys and livers of the dams and offspring were and fixed post-mortem and fixed in 10% formalin for histological analysis.

Kidney and Liver Function Tests

Serum levels of aspartate aminotransferase (AST), alanine aminotransferase (ALT), alkaline phosphatase (ALP), urea, creatinine and albumin were determined using spectrophotometry kits according to the manufacturer's instructions (Randox Labs., UK).

Histological analysis

Tissues collected from the dams and offspring were dehydrated in ascending grades of alcohol, cleared in xylene and embedded in paraffin wax. Serial sections of five microns thickness were obtained using a rotatory microtome. The deparaffinised sections were stained routinely with Haematoxylin and Eosin (H&E) and viewed under a light microscope.

Statistical analysis

Data were presented as mean \pm standard error of mean (mean \pm SEM). They were analysed using ANOVA and Fisher's post-hoc test as appropriate on SPSS (version 20) software. Only p values less than 0.05 (p<0.05) were considered statistically significant.

RESULTS

Liver and kidney assays

Maternal intake of monosodium glutamate and/or coconut water before and during pregnancy did not cause any significant alteration in serum alkaline phosphatase, alanine aminotransferase, urea, albumin and creatinine levels (Table 1).

Liver histology of dams and offspring

Histological sections from the livers of dams in Control and CW groups showed normal architecture of the hepatocytes, sinusoids and interstitial tissue (Plate 1). The hepatocytes from liver sections of MSG dams showed signs of degeneration (Plate 1). Liver sections from the MSG offspring showed vacuolation within

Table 1: Effects of maternal monosodium glutamate and coconut water consumption on liver and kidney function assessments of offspring.

Group	AST (IU/L)	ALT (IU/L)	ALP (IU/L)	Urea (mg/dL)	Creatinine (mg/dL)	Albumin (g/dL)
Control	44.2±1.5	31.5±1.3	110.8±3.5	14.7±0.4	0.7 ± 0.1	3.1±0.3
MSG	45.2±1.9	32.5±0.4	116.7±3.6	15.5±0.4	0.7±0.1	3.2±0.1
CW	43.5±2.2	30.2±1.2	106.0±1.9	14.5±0.5	0.7±0.1	3.4±0.2
MSG+CW	46.7±1.4	33.2±0.6	112.3±4.1	15.8±0.5	0.7 ± 0.1	3.4±0.3

MSG – monosodium glutamate, CW = Coconut water, AST – aspartate aminotransferase, ALT – alanine aminotransferase, ALP – alkaline phosphatase. Data represent mean ± SEM. n=6.

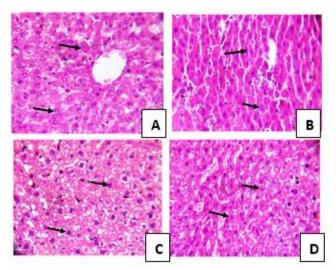

Plate 1: Photomicrographs of longitudinal section of livers from (A) control, (B) Monosodium, (C) Coconut Water and (D) Monosodium+ Coconut Water treated mothers. H&E. Magnification x 400. Hepatocytes (black arrows) appear normal.

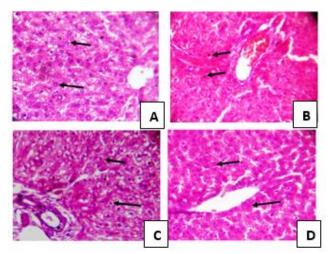

Plate 2: Photomicrographs of longitudinal section of livers from offspring of (A) control, (B) Monosodium, (C) Coconut Water and (D) Monosodium+ Coconut Water treated mothers. H&E. Magnification x 400. Hepatocytes (black arrows) show vacuolation in MSG group and appear normal in other groups.

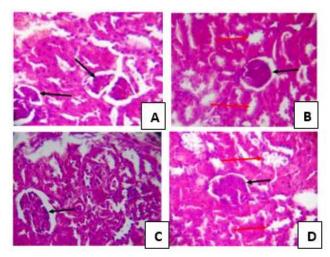

Plate 3: Photomicrographs of transverse section of Kidney from (A) control, (B) Monosodium, (C) Coconut Water and (D) Monosodium+ Coconut Water treated mothers. H&E. Magnification x 400. Glomeruli (black arrows) appear normal. Medullary interstitium shows vascular congestion (red arrows) in MSG and MSG+CW groups.

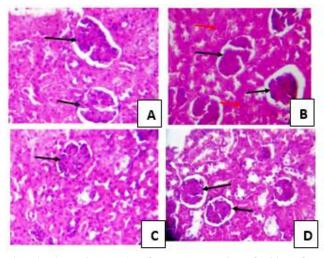

Plate 4: Photomicrographs of transverse section of Kidney from offspring of (A) control, (B) Monosodium, (C) Coconut Water and (D) Monosodium+ Coconut Water treated mothers. Glomeruli (black arrows) appear normal. Medullary interstitium shows disruption in parenchymal architecture (red arrows) in MSG group.

the cytoplasm of the hepatocytes (Plate 2). Kidneys from dams in all groups appeared normal (Plate 3). However, renal tissues from offspring of MSG dams (Plate 4) showed vascular congestion and parenchymal degeneration within the medulla. While the kidneys from offspring of dams in other groups appeared normal (Plate 4).

DISCUSSION

This study investigated the effects of maternal consumption of the popular food additive, monosodium glutamate (MSG), on renal and hepatic functions of dams and offspring, and the actions of coconut water on these effects. Monosodium glutamate is generally believed to be safe for consumption even during the perinatal period (Rezaei et al., 2013; Rogers, 2016). However, other reports have demonstrated the disruption of renal and hepatic functions by monosodium glutamate (Ortiz et al., 2006; Tawfik and Al-Badr, 2012), which suggest a need for plausible protective interventions. The concept of foetal programming of disease in postnatal life postulates that maternal dietary exposures permanently alter the manner in which various phenotypes are expressed (Langley-Evans and McMullen, 2010; Kamimae-Lanning et al., 2015). Hence, the need to explore the effects of maternal monosodium glutamate on renal and hepatic functions of offspring and dosed dam.

The results from the serum assays of markers of renal and hepatic functions [aspartate aminotransferase (AST), alanine aminotransferase (ALT), alkaline phosphatase (ALP), urea, creatinine and albumin], suggest that maternal monosodium glutamate consumption does not cause any adverse effects on renal and hepatic functions of offspring. This corroborates reports that monosodium glutamate is non-toxic and safe for consumption during pregnancy as it is not alleged to cross the placental barrier (Walker and Lupien, 2000; Beyreuther *et al.*, 2007; Rezaei *et al.*, 2013; Rogers, 2016). However, the histological presentations of the kidneys and livers in both the dams treated with monosodium glutamate and their offspring suggest otherwise.

The degenerative changes observed in hepatic and renal tissues of dams and offspring, in the absence of concomitant biochemical derangements, serve as early pointers of degenerative changes. Early detection of systemic disorders, especially those involving the liver and kidneys, is essential to improving prognosis and health outcomes. As an early response, hepatocytes may swell due to fluid influx secondary to insults which could lead to membrane disruption and subsequent release of liver enzymes into the circulation (Hayashi and Fontana, 2014). This is described as hydropic degeneration and is usually characterised by destruction of the cytoplasm due to leakage of hydrolytic enzymes from the lysosomes (Gerlyng et al., 1993). Vacuolation, which is swelling of the cytoplasm of the hepatocytes, might indicate acute and subacute liver injury (Gerlyng et al., 1993; Vásquez et al., 2014). The kidneys play an indispensable role in homeostasis and their function begins almost as soon as they develop (Rosenblum, 2008; Sirin and Susztak, 2012). Thus, the earliest form of detection of systemic disorders is best observed at the cellular level (Korman et al., 1974; Chen et al., 2011; Angulo *et al.*, 2015). However, the impracticability of this may be one of the reasons for the high occurrence of renal and hepatic disorders worldwide. Global statistics show that the prevalence of renal diseases is 8-16% (excluding high-risk populations who have a prevalence >50%) (Jha *et al.*, 2013), while that of hepatic diseases is 25% (Younossi et al., 2016). It is also important to note that the clinical reference ranges for serum levels of liver enzymes are relatively wide and dependent on the level of damage of hepatocytes. Thus, an appreciable degree of liver damage must have occurred for a significant change in the enzyme level can be detected. This suggests that apparently normal biochemical indices, as were observed in this study, are not a reliable depiction of correspondingly normal renal and hepatic functions. Consequently, the kidneys and livers of monosodium glutamate-fed dams and their offspring showed visible lesions which may not be detected using routine clinical tests until later in life, at which time irreversible damage may have occurred.

These results also underscore the fact that monosodium glutamate consumption is detrimental to renal and hepatic functions not only in adults, as has previously been reported (El-Meghawry El-Kenawy *et al.*, 2013; Sharma, 2015), but despite conflicting reports, also in their offspring. This consequently suggests that monosodium glutamate may traverse the

placental barrier and subsequently alter renal and hepatic functions in offspring. Interestingly, Pitkin et al. (1979) had earlier suggested that monosodium glutamate crosses the placental barrier, and more recently, Park and Choi (2016) corroborated this finding. It has been suggested that monosodium glutamate is "metabolically compartmentalised" in the body (Brosnan et al., 2014). This explains, to some extent, its limited impact within the tissues without significant effects on circulating biochemical markers. The mechanisms whereby monosodium glutamate causes damage within kidney and liver tissues is still unclear, however, the induction of oxidative stress has been proposed (Tawfik and Al-Badr, 2012). Sharma (2015) reviewed this proposal and concluded that monosodium glutamate indeed up-regulates oxidative stress possibly via enzymatic activation of cellular (specifically; α-ketoglutarate processes dehydrogenase, glutamate receptors and cystineglutamate antiporter).

The histological analysis also exhibited the renoprotective and hepato-protective effects of coconut water in monosodium glutamate-treated dams and their offspring. The protective properties of coconut water against disorders of the renal and hepatic system have been widely reported (Loki and Rajamohan, 2003; Bhagya et al., 2010; Nwangwa et al., 2012; Pinto et al., 2015). The ability of coconut water to prevent against maternal diet-induced foetal programming of renal function has also been reported (Kunle-Alabi et al., 2016). Coconut water has numerous properties which may enable it perform this function. These include; antioxidant, antiinflammatory and growth modulatory actions (Ajeigbe et al., 2011; Prades, 2012b; Pinto et al., 2015). The mechanisms of foetal programming are highly dynamic and have therefore not been fully elucidated (Chmurzynska, 2010). However, studies have shown that dietary interventions can play a significant role in their prevention (Junien, 2006; Gueant et al., 2013; Kunle-Alabi et al., 2016; 2017).

In conclusion, maternal monosodium glutamate consumption adversely alters renal and hepatic architecture in mothers and offspring. This disruption of the kidney and liver begins early in the life of offspring, and may not be detected until irreversible functional damage has occurred to these organs. Coconut water prevents the kidney and liver damage induced by maternal monosodium glutamate consumption in both mothers and offspring.

REFERENCES

- Agyemang-Yeboah, F. (2011). Health Benefits of Coconut (*Cocos nucifera* Linn.) Seeds and Coconut Consumption. *Nuts and Seeds in Health and Disease Prevention.* 361–367.
- Ajeigbe, K. O., Ndaman, Z. A., Amegor, O. F., Onifade, A. A., Asuk, A. A., Ibironke, G. F., and

Olaleye, S. B. (2011). Anti-Nociceptive and Anti-Inflammatory Potential of Coconut Water (*Cocos nucifera* L.) In Rats and Mice. *Australian Journal of Basic and Applied Sciences*. 5: 1116–1122.

- Angulo, P., Kleiner, D. E., Dam-Larsen, S., Adams, L.
 A., Bjornsson, E. S., Charatcharoenwitthaya, P.,
 Mills, P. R., Keach, J. C., Lafferty, H. D., Stahler,
 A., Haflidadottir, S., and Bendtsen, F. (2015). Liver
 Fibrosis, but No Other Histologic Features, Is
 Associated with Long-term Outcomes of Patients
 with Non-alcoholic Fatty Liver Disease. *Gastroenterology*. 149: 389–397.
- Ataseven, N., Yüzbaşioğlu, D., Keskin, A. Ç., and Ünal, F. (2016). Genotoxicity of monosodium glutamate. *Food and Chemical Toxicology*. *91*: 8– 18.
- Bakke, J. L., Lawrence, N., Bennett, J., Robinson, S., and Bowers, C. Y. (1978). Late Endocrine Effects of Administering Monosodium Glutamate to Neonatal Rats. *Neuroendocrinology*. 26; 220–228.
- Beyreuther, K., Biesalski, H. K., Fernstrom, J. D., Grimm, P., Hammes, W. P., Heinemann, U., Kempski, O., Stehle, P., Steinhart, H., and Walker, R. (2007). Consensus meeting: monosodium glutamate - an update. *European Journal of Clinical Nutrition. 61*: 304–313.
- Bhagya, D., Prema, L., and Rajamohan, T. (2010). Beneficial effects of tender coconut water on blood pressure and lipid levels in experimental hypertension. *Journal of Cell and Tissue Research*. *10*: 2139–2144.
- Brosnan, J. T., Drewnowski, A., and Friedman, M. I. (2014). Is there a relationship between dietary MSG obesity in animals or humans? *Amino acids*. 46: 2075–2087.
- Chen, J., Talwalkar, J. A., Yin, M., Glaser, K. J., Sanderson, S. O., and Ehman, R. L. (2011). Early Detection of Non-alcoholic Steatohepatitis in Patients with Non-alcoholic Fatty Liver Disease by Using MR Elastography. *Radiology*. 259: 749–756.
- Chmurzynska, A. (2010). Fetal programming: Link between early nutrition, DNA methylation, and complex diseases. *Nutrition Reviews*. 68: 87-98
- DebMandal, M., and Mandal, S. (2011). Coconut (*Cocos nucifera* L.: Arecaceae): In health promotion and disease prevention. *Asian Pacific Journal of Tropical Medicine*. 4: 241–247.
- El-Meghawry El-Kenawy, A., Osman, H. E. H., and Daghestani, M. H. (2013). The effect of vitamin C administration on monosodium glutamate induced liver injury. An experimental study. *Experimental and Toxicologic Pathology*. 65: 513–521.
- Freeman, M. (2006). Reconsidering the effects of monosodium glutamate: A literature review. *Journal of the American Academy of Nurse Practitioners*. 18: 482–486.
- Gerlyng, P., Åbyholm, A., Grotmol, T., Erikstein, B., Huitfeldt, H. S., Stokke, T., Seglen, P. O., Brandau,

W., and Jahnen-Dechent, W. (1993). Binucleation and polyploidization patterns in developmental and regenerative rat liver growth. *Cell Proliferation*. 26: 557–565.

- Gueant, J. L., Namour, F., Gueant-Rodriguez, R. M., and Daval, J. L. (2013). Folate and fetal programming: A play in epigenomics? *Trends in Endocrinology and Metabolism.* 24: 279-289.
- Hayashi, P. H., and Fontana, R. J. (2014). Clinical features, diagnosis and natural history of drug-induced liver injury. *Seminars in Liver Disease.* 34: 134-144.
- Jha, V., Garcia-Garcia, G., Iseki, K., Li, Z., Naicker, S., Plattner, B., Saran, R., Wang, A. Y. M., and Yang, C. W. (2013). Chronic kidney disease: Global dimension and perspectives. *Lancet.* 382: 260–272.
- Junien, C. (2006). Impact of diets and nutrients/drugs on early epigenetic programming. *Journal of Inherited Metabolic Disease*. 29: 359–365.
- Kamimae-Lanning, A. N., Krasnow, S. M., Goloviznina, N. A., Zhu, X., Roth-Carter, Q. R., Levasseur, P. R., Jeng, S., McWeeney, S. K., Kurre, P., and Marks, D. L. (2015). Maternal high-fat diet and obesity compromise fetal hematopoiesis. *Molecular Metabolism.* 4: 25–38.
- Korman, M. G., Hofmann, A. F., and Summerskill, W.
 H. J. (1974). Assessment of Activity in Chronic Active Liver Disease. *New England Journal of Medicine*. 290: 1399–1402.
- Kunle-Alabi, O. T., Akindele, O. O., and Raji, Y. (2017). Coconut Water Improves Reproductive Functions in Offspring of High Fat Diet Fed Rats. *West Indian Medical Journal*. DOI: 10.7727/wimj.2016.474.

http://doi.org/10.7727/wimj.2016.474.

- Kunle-Alabi, O. T., Akindele, O. O., and Raji, Y. (2015). Coconut water alters maternal high fat diet induced changes in hormones and pup morphometry of Wistar rats. *African Journal of Medicine and Medical Sciences*. 44: 133–144.
- Kunle-Alabi, O. T., Akindele, O. O., and Raji, Y. (2016). Cardioprotective and renoprotective effects of *Cocos nucifera* water in offspring of high fat diet fed Wistar rat dams. *Journal of Coastal Life Medicine*. 4: 634–638.
- Langley-Evans, S. C., and McMullen, S. (2010). Developmental origins of adult disease. *Medical Principles and Practice*. *19*: 87–98.
- Lans, C. (2007). Ethnomedicines used in Trinidad and Tobago for reproductive problems. *Journal of Ethnobiology and Ethnomedicine*. *3*: 13.
- Loki, A. L., and Rajamohan, T. (2003). Hepatoprotective and antioxidant effect of tender coconut water on carbon tetrachloride induced liver injury in rats. *Indian Journal of Biochemistry and Biophysics*. 40: 354–357.
- Lutsyk, A., Ambarova, N., and Antonyuk, V. (2013). Diabetic alteration versus postnatal maturation of rat

kidney glycoconjugates - Comparative detection by lectin probes. *Folia Histochemica et Cytobiologica*. *51*: 92–102.

- Nasrolahi, O., Khaneshi, F., Rahmani, F., and Razi, M. (2013). Honey and metformin ameliorated diabetesinduced damages in testes of rat; correlation with hormonal changes. *Iranian Journal of Reproductive Medicine*. 11: 1013–1020.
- Nwangwa, E. K., Aloamaka, C. P., and Igweh, J. C. (2012). Attenuating Effects of Cocos nucifera Water on Alcohol-Induced Liver Enzyme Derangement and Hepatopathological Changes. *International Journal of Modern Biology and Medicine*. 1: 132– 144.
- Olney, J. W. (1969). Brain Lesions, Obesity, and Other Disturbances in Mice Treated with Monosodium Glutamate. *Science*. *164*: 719–721.
- Ortiz, G. G., Bitzer-Quintero, O. K., Zárate, C. B., Rodríguez-Reynoso, S., Larios-Arceo, F., Velázquez-Brizuela, I. E., Pacheco-Moisés, F., and Rosales-Corral, S. A. (2006). Monosodium glutamate-induced damage in liver and kidney: A morphological and biochemical approach. *Biomedicine and Pharmacotherapy*. 60: 86–91.
- Oštádalová, I., and Babický, A. (2012). Periodization of the early postnatal development in the rat with particular attention to the weaning period. *Physiological Research.* 61(SUPPL. 1).
- Park, J. H., and Choi, T. S. (2016). Subcutaneous administration of monosodium glutamate to pregnant mice reduces weight gain in pups during lactation. *Laboratory Animals*. 50: 94–99.
- Pinto, I. F. D., Silva, R. P., Filho, A. de B. C., Dantas, L. S., Bispo, V. S., Matos, I. A., Otsuka, F. A. M., Santos, A. C. and Matos, H. R. (2015). Study of Antiglycation, Hypoglycemic, and Nephroprotective Activities of the Green Dwarf Variety Coconut Water (*Cocos nucifera* L.) in Alloxan-Induced Diabetic Rats. *Journal of Medicinal Food. 19*: 802–809.
- Pitkin, R., Reynolds, W., Stegink, L., and Filer, L. (1979). Glutamate Metabolism and Placental Transfer in Pregnancy. *Glutamic Acid: Advances in Biochemistry and Physiology*. 103–110.
- Prades, A., Assa, R. R., Dornier, M., Pain, J. P., and Boulanger, R. (2012a). Characterisation of the volatile profile of coconut water from five varieties using an optimised HS-SPME-GC analysis. *Journal of the Science of Food and Agriculture*. 92: 2471– 2478.
- Prades, A., Dornier, M., Diop, N., and Pain, J. P. (2012b). Coconut water uses, composition and properties: a review. *Fruits*. 67: 87–107.
- Rezaei, R., Knabe, D. A., Tekwe, C. D., Dahanayaka, S., Ficken, M. D., Fielder, S. E., Eide, S., Lovering,

S., and Wu, G. (2013). Dietary supplementation with monosodium glutamate is safe and improves growth performance in postweaning pigs. *Amino Acids*. 44: 911–923.

- Rogers, M. D. (2016). Monosodium glutamate is not likely to be genotoxic. *Food and Chemical Toxicology*. 94: 260–261.
- Rosenblum, N. D. (2008). Developmental biology of the human kidney. *Seminars in Fetal and Neonatal Medicine*. 13; 125–132.
- Sharma, A. (2015). Monosodium glutamate-induced oxidative kidney damage and possible mechanisms: a mini-review. *Journal of Biomedical Science*. 22: 93.
- Sirin, Y., and Susztak, K. (2012). Notch in the kidney: development and disease. *The Journal of Pathology*. 226: 394–403.
- Tanimura, T., Owaki, Y., and Nishimura, H. (1967). Effect of administration of thiopental sodium to pregnant mice upon the development of their offspring. *Okajimas Fol. Anat. Jap.* 43: 219–226.
- Tawfik, M. S., and Al-Badr, N. (2012). Adverse Effects of Monosodium Glutamate on Liver and Kidney Functions in Adult Rats and Potential Protective Effect of Vitamins C and E. *Food and Nutrition Sciences*. *3*: 651–659.
- Vásquez, B., Sandoval, C., Smith, R. L., and del Sol, M. (2014). Effects of early and late adverse experiences on morphological characteristics of Sprague-Dawley rat liver subjected to stress during adulthood. *International Journal of Clinical and Experimental Pathology*. 7: 4627–4635.
- Walker, R., and Lupien, J. R. (2000). The Safety Evaluation of Monosodium Glutamate. *J. Nutr. 130*: 1049S–1052S.
- Yang, W., Drouin, M., Herbert, M., Mao, Y., and Karsh, J. (1997). The monosodium glutamate symptom complex: Assessment in a double-blind, placebo-controlled, randomized study. *Journal of Allergy and Clinical Immunology*. 99: 757–762.
- Yong, J. W. H., Ge, L., Ng, Y. F., and Tan, S. N. (2009). The chemical composition and biological properties of coconut (*Cocos nucifera* L.) water. *Molecules*. 14: 5144–5164.
- Younossi, Z. M., Koenig, A. B., Abdelatif, D., Fazel, Y., Henry, L., and Wymer, M. (2016). Global epidemiology of nonalcoholic fatty liver disease-Meta-analytic assessment of prevalence, incidence, and outcomes. *Hepatology*. 64: 73–84.
- Zia, M. S., Qamar, K., Hanif, R., and Khalil, M. (2014). Effect of monosodium glutamate on the serum estrogen and progesterone levels in female rat and prevention of this effect with diltiazem. J Ayub Med Coll Abbottabad. 2626: 18–20.