Neurogenic Changes in Myasthenia Gravis

H. ISAACS, MARGARET BADENHORST

SUMMARY

Twelve consecutive cases of myasthenia gravis have been studied histologically and histochemically. In addition 8 of these were studied ultramicroscopically, and 7 had nerve terminal and end-plate studies. Eleven of the cases show evidence of one type or another which supports a primary neuropathic aetiology. These findings are in keeping with some recent publications which have been reviewed.

S. Afr. Med. J., 48, 1783 (1974).

Although myasthenia gravis has been known for centuries, the over-all presentation was clarified and established in 1900 by Campbell and Bramwell,1 when they fully described the clinical picture and published a review of the cases reported up to that time. By 1901 Laqueur and Weigert² were aware of the close relationship between the thymic gland and the occurrence of myasthenia gravis. Buzzard^a noted the presence of lymphocytic reaction in myasthenic muscle and coined the term 'lymphorrhage'. From this time surprisingly little progress was made in muscle histology over the next 50 years. By 1955 authorities4 still accepted that the motor nerve terminals and the end-plates were normal, a misconception which, like so many others, is perpetuated by the lack of adequate techniques of the period. The error was corrected when Coërs and Woolf⁵ described the elongated motor end-plates of a case of congenital myasthenia in a 6-yearold patient, and subsequently consistently showed that the motor end-plates were abnormal in myasthenia gravis.

In 1962 Steadl *et al.*^e reported on 1 patient with myasthenia gravis who showed histological evidence of denervation. Since this time reports of neurogenic involvement of muscle in myasthenia gravis have been accumulating, and it is with this background that 12 consecutive cases of myasthenia gravis were subjected to histological and histochemical analysis. In many patients the muscle was also studied ultramicroscopically, and nerve terminal and end-plate studies were carried out.

The 12 patients (7 female), with ages ranging from 11 to 55 years, are tabulated in Table I. The duration of the myasthenia varied between 1 and 28 years. Thymectomy had been performed 14 years previously in case 4, 25 years previously in case 10, within 1 - 2 years in cases 6 and 7 respectively, and within a year in case 9. In this

Department of Physiology, University of the Witwatersrand, Johannesburg

H. ISAACS, M.B. B.CH., DIP. MED, F.R.C.P., M.D., Head of Clinical Neuromuscular Research Unit

MARGARET BADENHORST, Senior Technician

Date received: 16 May 1974.

last case there was evidence of marked thymic hyperplasia and evidence of the patella-nail syndrome (Fig. 1). In no case was there evidence of thymic neoplasia.

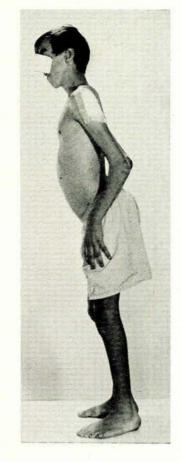

Fig. 1. Many of the muscular skeletal deformities associated with the patella-nail syndrome.

All cases were confirmed as myasthenia gravis by electrical stimulatory studies coupled with the edrophonium response. In all cases electromyography was considered abnormal in that there were abnormal numbers of low voltage motor units, and in the long-standing cases there was an increase in high voltage polyphasic activity indicating reinnervation with extension of motor unit territory. In no case was fibrillation activity recorded.

All patients were treated with neostigmine or pyridostigmine bromide, or both, in the maximum effective dosage up until the time of biopsy. After this the majority of patients were changed to a regimen of prednisolone and/or ACTH therapy.

TABLE I. MUSCLE, NERVE TERMINAL AND END-PLATE FINDINGS

			6.9	Duration of illness at time of									104
Case	Ag e (yr		Sex	biopsy (yrs)	Muscle	Muscle fibre morphology	Infiltration	Evidence of atrophy	Fibre type abnormality	Motor-nerve terminals	End-plates	Electron microscopic features	
1	3	10 F	emale	2	Biceps	Scattered small fibre atrophy	Nil	Scattered small angular fibres	Type 2 fibre atrophy	Multiple innerva- tion of single fibres	Elongated dysplastic multiple. Some small and poorly developed	Loss of myofibrils. Areas of floccu- lar change. Dilated sarcoplasm reticulum. Scattered Z-line material	
2	2	:6 N	Male	10	Deltoid	10 - 170 μm, marked varia- tion in size. Several large round fibres. Increase in in- ternal nuclei. Groupping of	Lymphocytic about de- generating fibres. In- creased fi- brous tis- sue	Large groups of atrophic fibres and single fibre atrophy	Both fibre types involved	Not done	Not done	No EM	
3	2				-	atrophic fibres							
4	23		Female Female	5 15	Deltoid Deltoid	Normal Grouped atrophy	Nil Nil	Nil Grouped atrophy	Nil Both fibre types affected	Not done No increase in branching seen	Not done Most plates are small with few dense bodies	No EM No EM	0.0
5			Male ,	ł	Deltoid	Size 51 - 70 μm, scattered small fibres	Nil	Scattered small fibres	Type 2 fibre atrophy	Normal	17 - 34 μm, occasion- al elongated dys- plastic plates	No EM	TAT .
6	.3	8 1	Male	2	Deltoid	Grouping of small fibres	Nil	Grouping of atro- phic fibres	Both fibre types involved in the atrophic pro- cess	Excessive termi- nal branching TIR 1:30	Some hypoplastic plates, some large, others small and bulbous. Increased ultraterminal bran- ching	Beading of plasma membrane. In- creased glycogen in areas of re- generation. Loss of myofibrils	EDICAL
7	° 1	8 F	emale	4	Deltoid	Marked variation in size 12 - 90 μm, groups of small fibres	Nil	Groups of atrophic fibres	Both type 1 and 2 are involved in the atrophy	Multiple branch- ing of terminal fibres TIR 1:27	Some large hypertro- phic plates, others end in a bulb	Dilated sarcoplasm reticulum, loss of myofibrils, streaming of Z-lines, large areas of fibril destruction. Increased collagen formation with remnants of plasma membrane	JUUKI
8	5	5 F	emale	4	Deltoid	Normal	Nil	Nil	Nil	Not done	Not done	Loss of myofibrils, folding of plasma membranes	AL
9	1	6 N	Vlale	1	Deltoid	Many scattered small fibres. 20 - 100 μm	Nil	Scattered small fibres	Type 2 fibre atrophy and fibre type grouping	Not done	Not done	Loss of myofibrils, streaming and loss of Z-lines	
10	4	15 F	emale'	28	Biceps	Variation in fibre size. Rows of central nuclei, groups of small round fibres	Lymphocytic about iso- lated atro- phic cells	Groups of small cells with occa- sional atrophy of isolated cells	Both fibre types involved	Increased termi- nal branching TIR 1:35. Mul- tiple innerva- tion of single muscle fibres	Large dysplastic plates	Areas of loss of myofibrils. In- creased glycogen and blurring of the Z-lines	
11	3	19 F	-emale	4	Deltoid	Marked variation in size 10 - 100 µm. Large round fibres with central nuclei. Hya- line change and fragmen-	Nil	Nil	The small fibres are of both fibre types and show ex- cessive angu- lation	Not done	Not done	Large number of membranous bodies. Loss of myofibrils. Dilated sarcoplasma reticulum	ISING IC
12	4	15 F	Female	11	Deltoid	tation Size 40 - 55 μm. Normal	Nils	Nil	Nil	Increased termi- nal branching 1:35	Plate size 10 - 70 µm. Marked variation in form and size	Myofibril depletion. Excessive fold- ing of plasma membrane. Stream- ing of Z-lines.	1714

S.A. MEDICAL JOURNAL

31 August 1974

1784

1785

METHODS

Muscle tissue was removed from various sites under local anaesthesia without adrenaline. The muscle was removed by the usual technique, whereby the specimen is secured between two sutures, removed, and then maintained at resting length by tying the sutures over a wooden spatula. The specimen is then covered with gauze soaked in normal saline. At the same time further specimens were removed for electron microscopic study. These were held in clips to maintain the resting length, placed in gluteraldehyde and later embedded in aryldite or epon. Several muscle specimens were removed for motor end-plate and nerve terminal studies, and processed by employing a modified Ranvier method. The muscle for histochemistry was orientated on cork discs held in position by gum tragacanth. The specimens were frozen in isopentane, which had been previously cooled in liquid nitrogen. The sections were cut on a cryostat to a thickness of 10 μ and processed for NAD diaphorase, ATPase, myofibrillar and mitochondrial ATPase and phosphorylase. In addition, routine haematoxylin and eosin sections, a modified trichrome stain⁷ and PAS stains were carried out.

RESULTS

Nine of the 12 cases studied show evidence of neurogenic atrophy when studied both histologically (Fig. 2) and histochemically. In 6 there was obvious grouping of fibre types of normal size (Figs 3 and 4) and groups of small muscle fibres which were seen histochemically or on histology, or both. One of these showed evidence of type 2 fibre atrophy (Fig. 5) (classification of Dubowitz and Pearce⁸). In 2 further cases there was evidence of type 2

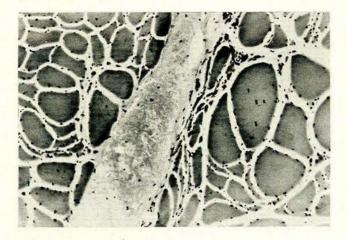

Fig. 2. Haematoxylin and eosin preparation showing grouped atrophy (\times 360).

fibre atrophy, and in 1 there were scattered atrophic and angular-looking cells (Fig. 6).

Nerve end-plate and motor nerve terminal studies were carried out in 7 of the 12 cases, and these revealed abnormalities in all the 7 cases, and provided evidence of

6

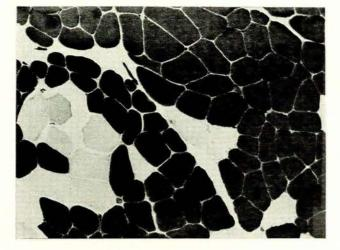

Fig. 3. ATPase preparation showing excessive grouping of type 2 fibres (\times 80).

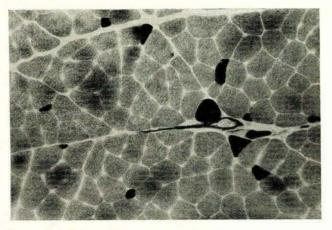

Fig. 4. ATPase preparation showing grouping of the type 1 fibres and angularity and smallness of the type 2 fibres (\times 80).

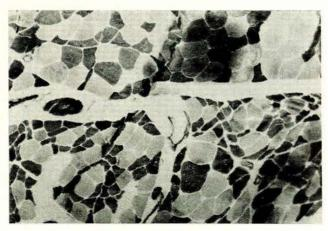

Fig. 5. ATPase preparation showing type 2 fibre atrophy $(\times 80)$.

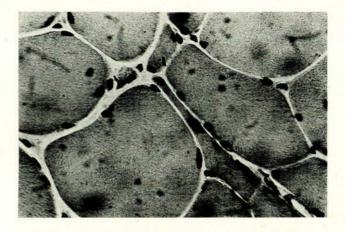

Fig. 6. ATPase preparation showing small atrophic fibres (\times 100).

abnormality in 1 of the 3 cases considered to be normal on histology and histochemistry. The abnormalities consisted of excessive terminal branching with terminal innervation ratios (TIR) in excess of 1:25, which is taken as the upper limit of normal by Coërs *et al.*⁹ The endplates varied from large plates (Fig. 7), to long dysplasticlooking plates with immature branching, to very small plates containing few dense areas, to single bulbous endings on the muscle fibres. There was also evidence of increased ultraterminal branching extending from one end-plate to another, while in other areas multiple innervation of single muscle fibres was noted.

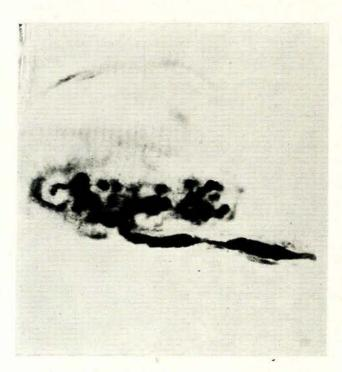

Fig. 7. A large lobulated end-plate (× 360).

Ultramicroscopic examination of the muscle was carried out in 8 of the 12 cases and was found to be abnormal in each case, the prominent abnormality consisting of blurring and streaming of the Z-lines (Fig. 8), loss of myofibrils, areas of complete disappearance of myofibrils with evidence of increased glycogen granules, areas which contained fragments of plasma membrane and large numbers of membranous bodies. In other areas



Fig. 8. Loss of fibrils and particularly the disappearance and blurring of the Z-lines (\times 10 000).

there was evidence of swelling of the sarcoplasmic reticulum and increased deposition of collagen tissue (Figs 9-12). All these features are in keeping with denervation atrophy of the muscle.

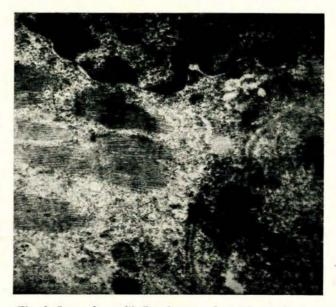

Fig. 9. Loss of myofibrils, glycogen deposition and scattered areas of plasma membrane (\times 14000).

stained for acetylcholinesterase showed poor concentrations of this substance. On an electrophysiological basis, Desmedt14,15 suggested that the defect in myasthenia gravis occurred at a presynaptic level, and he was able to show that animals treated with hemicholinium developed a presynaptic defect similar to that of myasthenia gravis. Castello and Katz16 calculated that acetylcholine is released in basic quanta (500 000 molecules), and Dahlbäck et al.17 showed that there is a diminution in the rate of production of acetylcholine in myasthenia gravis. Elmqvist et al.18 studied neuromuscular transmission in myasthenia gravis and showed that the end-plate potentials had a mean amplitude of 20% less than normal potentials, while the postsynaptic sensitivity to acetylcholine was found to be normal. They concluded that there is a deficiency in the amount of acetylcholine in the quanta released from the motor nerve terminals, thus indicating a primary pathology at the level of the motor nerve terminals. Defects in neuromuscular transmission, similar to those seen in myasthenia gravis, have also been reported in a number of varying conditions, including hyperthyroidism, lupus erythematosus, various malignancies, polymyositis, poliomyelitis, syringomyelia and amylotrophic lateral sclerosis." Although the effect on the myoneural junction is a rare accompaniment of these disorders, it indicates that the end-plate region is vulnerable to a host of different pathologies.

As stated earlier, Steadl et al.6 emphasised the presence of neuropathic lesions in myasthenia, and in 1963 Fenichel and Shy³⁹ studied muscle specimens from 37 patients with myasthenia gravis, and their observations were basically similar to those of Russel.10 The abnormalities were classified into 3 categories - normal, small group lesions (collections of atrophic cells) and leucocytic infiltrations. Fifteen of their cases were normal, 11 showed small group lesions and 12 showed leucocytic infiltration. The white cells involved were dominantly lymphocytic and occurred largely around the small blood vessels, while degenerating fibres were frequently seen in the middle of or next to a lymphorrhage. The authors emphasised that the small group lesions should be considered as evidence of denervation, and further stressed that the group lesions indicated that either multiple terminal axones were involved or that the neurone itself was involved at a point proximal to the terminal sprouting,

In 1964 Brodie and Engel²⁰ reported a case of myasthenia gravis of long standing. This was the first published histochemical study, and this case provided evidence that advanced denervation may occur in the muscle of patients with long-standing myasthenia gravis. Fenichel²¹ stressed the occurrence of both denervation and inflammatory myopathy, and supported the concept of auto-immunity as the basis for the disease as put forward by Simpson²² in 1960.

Brownell *et al.*²³ presented 2 cases of myasthenia gravis, both showing severe neurogenic atrophy of the tongue. These studies revealed a remarkable degree of terminal proliferation of the axones supplying the tongue. Staining of the nerve bundles in the muscle revealed abnormal branching of the terminal axones with considerable elongation of the end-plates. Neurogenic changes were also found in muscles of the extremities, though involvement was slight. The brain and spinal cord were found to be normal, and sections of the median, femoral and popliteal nerves, sympathetic nerves and sympathetic ganglia were reported to be normal.

Oosterhuis and Bethlem24 reported on the muscular pathology as found in 170 patients with myasthenia gravis. This series was analysed in various ways, but of the 10 biopsy specimens taken from atrophic muscles there was evidence of neurogenic changes in 8. One of the remaining 2 biopsy specimens showed lymphocytic infiltration only, and one showed type II fibre atrophy. No relationship with neurogenic change and age, sex, duration of disease, or with drug-resistant ophthalmoplegia could be established. In other biopsies they were able to show a correlation between the presence of thymoma and lymphocytic infiltrates, but no relationship could be established between thymoma and neurogenic changes. These authors also examined the spinal cord and peripheral nerves in 3 cases examined at autopsy, and no abnormalities were found. They concluded that neurogenic changes are found regularly in muscles of patients with myasthenia, and postulated that the denervation occurs at the myoneural junction as a result of a permanent absence of acetylcholine.

With the advent of the electron microscope, structural changes have frequently been demonstrated in the motor nerve endings, and Edwards²⁶ has shown consistent changes in the ultrastructure by way of an increased space between the pre- and postsynaptic membranes, and a general over-all reduction in the area of the postsynaptic membrane. Santa et al.26 confirmed that the nerve terminal and postsynaptic areas were decreased, but found the mean synaptic vesicle diameter and vesicle count to be normal. Growing axon tips, immature-appearing endplates and postsynaptic regions denuded of nerve terminals, were found. They suggest that the size of the acetylcholine quanta must be independent of the vesicle diameter, or the small miniature end-plate potentials in myasthenia gravis are not caused by the small size of quanta released. Whether the nerve terminal becomes abnormal because of an abnormal synapse or vice versa is still to be established.

By combining muscle histology with histochemistry, nerve terminal, end-plate and ultramicroscopy study, evidence of neuronal involvement was found to be present in 11 of our 12 cases. In the remaining case no electron microscopic or nerve terminal study was carried out. There were no specific features in the 12 biopsies which could be attributed to primary muscle fibre disease, and the existence of so-called 'myasthenic myositis' must be questioned. It is not good enough to regard the presence of lymphorrhages as an indication of myositis, since these collections of lymphocytes may occur in response to fibre death due to diverse causes. On the other hand, evidence is accumulating which points to a neurogenic basis for the muscle changes in myasthenia gravis. The isolated muscle nerve terminals and the motor end-plates have borne the brunt of the pathology. The grouped atrophy, on the other hand, seen histologically and especially with histochemistry, is highly suggestive of a lesion in

31 Augustus 1974

the more proximal site of the motor nerve, causing either deficient release of acetylcholine or faulty trophic function, or both.

The accepted immunological basis for the disease, the inadequate response to anticholinesterase therapy and the evidence of progressive denervation, prompted the use of steroids in most of these patients. The results of steroid and immunosuppressant therapy will be presented at a later stage.

This work was made possible by grants to the Neuromuscular Unit by the National Council for the Care of Cripples in South Africa, by the South African Medical Research Council and by the University of the Witwatersrand Senate Research Fund, Funds made available to the National Council by the Rotary Club of Potchefstroom are gratefully acknowledged.

REFERENCES

- 1. Campbell, H. and Bramwell, E. (1900): Brain, 23, 277.
- 2. Laqueur, L. and Weigert, C. (1901): Neurol. Zbl., 20, 594. 3. Buzzard, E. F. (1905): Brain, 28, 438.

- 4. Adams, R. D., Denny-Brown, D. and Peerson, C. M. (1953): Diseases of Muscle, p. 492. London: Cassell.
- Coërs, C. and Woolf, A. L. (1959): The Innervation of Muscle, London: Blackwell Scientific Publications,
- 6. Steadl, R. M., Oswald, A. J. and Kottke, F. J. (1962); Arch. Neurol., 6, 451.
- 7. Engel, W. K. and Cunningham, G. G. (1963): Neurology (Minneap.), 13. 919.
- 8. Dubowitz, V. and Pearce, A. G. E. (1960); Nature (Lond.), 185, 701.

- Datowitz, V. and Pearle, A. O. E. (1960). Natife (1973): J. Neurol. Sci., 19, 351.
 Russel, D. S. (1953): J. Path. Bact., 65, 279.
 Woolf, A. L., Bagnall, H. J., Bauwens, P. and Bickerstaff, E. R. (1956): *Ibid.*, 71, 173.

- (1956): Ibid., 71, 113.
 [2. Walker, Mary B. (1934): Lancet, 1, 1200.
 [3. Bickerstaff, E. R. and Woolf, A. L. (1960): Brain, 83, 10.
 [14. Desmedt, J. E. (1956): J. Physiol. (Paris), 48, 511.
 [15. Idem (1966): Ann. N. Y. Acad. Sci., 135, 209.
 [16. Del Castello, J. and Katz, B. (1956): Progr. Biophys., 6, 121.
 [17. Dahlbäck, O., Elmqvist, D., Johns, T. R., Radner, S. and Thesleff, S. (1961): J. Physiol. (Lond.), 156, 336.
 [18. Elmqvist, D., Jofmann, W. W., Kugelberg, J. and Quastill, D. M. J. (1964): J. Disciplation 1274 (177)
- (1964): J. Physiol., 174, 417.

- (1964): J. Physiol., 174, 417.
 [9] Fenichel, G. M. and Shy, G. M. (1963): Arch. Neurol., 9, 237.
 [20] Brodie, I. A. and Engel, W. K. (1964): *Ibid.*, 11, 350.
 [21] Fenichel, G. M. (1966): Ann. N. Y. Acad. Sci., 135, 62.
 [22] Simpson, J. A. (1960): Scot. Med. J., 5, 419.
 [23] Brownell, B., Oppenheimer, D. R. and Spalding, J. M. K. (1972): J. Neurol. Neurosurg. Psychiat., 35, 311.
 [24] Oosterhuis, H. and Bethlem, J. (1973): *Ibid.*, 36, 244.
 [25] Edwards, W. (1970): *Proceedings of the Sixth International Congress of Neuropathy Revie*, 7, 466.
- of Neuropathy, Paris, p. 746. Amsterdam: Elsevier. 26. Santa, T., Engel, A. G. and Lambert, E. H. (1972); Neurology
- (Minneap.), 22, 71.