Mini Review

Current concepts in the management of anterior urethral strictures

¹I. A. Mungadi and ²N. H. Mbibu

¹Urology Unit Department of Surgery Usmanu Danfodiyo University Teaching Hospital, Sokoto and ²Ahmadu Bello University Teaching Hospital, Zaria Nigeria *Request for reprints to Dr. Isma'ila A. Mungadi Department of Surgery Usmanu Danfodiyo University Teaching Hospital, Sokoto. Nigeria* Email imungadi@yahoo.com

Abstract

Objectives: This review paper presents the current trends in the evaluation and treatment of anterior urethral strictures. Stricture disease is recorded as one of the oldest afflictions of mankind and even in the millennium; it is the one disease associated with rapid turn over in treatment options and continuous evolution of new options. The stricture is still a significant burden on the urologist workload right from initiation of treatment and follows up. It may be associated with significant morbidity and deteriorating quality of life and may be frustrating to treat. Current trends are to discover a long lasting satisfactory treatment suitable in most cases 'the gold standard'.

Methods A review of current concepts in anatomy and the patho-physiologic mechanisms of the anterior stricture has been done. A structured literature search through a MEDLINE search was performed. New urethral substitutes have been compared to other techniques of urethroplasty as seen over the. last decade. Expert surgical consensus and opinion have been reviewed.

Results The anterior urethral stricture is a consequence of major peri-urethral fibrosis and may be very complex if the inflammation is complicated or prolonged. It can be satisfactorily assessed by routine retrograde urethrography and endoscopic assessment for type and complexity. The urethral ultrasound appears to provide more information about the extent of fibrosis and the length of strictures. In review of recent experience, it has proven to be accurate convenient and a cheap complement to already established studies. Oral mucosa, rectal mucosa, bladder mucosa , dermal grafts, tunica vaginalis, tissue culture and synthetic polymers have all been applied over the last decade in the search for the suitable urethral substitute.

The bucccal mucosa is outstanding among several options in the repair of the diseased anterior urethra as popularized by Barbagli. It appears to provide the solution for most situations in the anterior urethral stricture.

Conclusions: The Bucccal mucosal graft(BMG) may as well be the new 'gold standard' in the management of anterior urethral stricture .

Introduction

The anterior urethral stricture is an organic narrowing of the urethra caused by scarring of the urethral epithelium and the spongy erectile tissue of corpus spongiosum. Infection is still an important cause of most inflammation of the male urethra in the developing world and is most commonly due to Neisseria gonorrhea and infrequently caused by Chlamydia, lymphogranuloma venerum, tuberculosis and shistosomiasis¹. The traumatic strictures are becoming increasingly important due to increase in civil violence and injury following road traffic accidents.The inflammatory reaction following trauma is limited and so the fibrosis that is responsible for stricture formation is localized and the stricture is short and formed within a short time from injury. Catheter induced strictures are not uncommon and pathophysiologically resemble trauma induced stricture. Malignant strictures are not common but may be formed in association with urethral and penile tumours. Stricture disease represents a significant part of the workload of the urologist. A multitude of methods have evolved aiming to cure these patients but non has proven to be suitable for all types of strictures. In the last decade advances in imaging and endoscopy and experience with oral mucosa (buccal, lip and lingual) have observed satisfactory reconstruction and outcome in the treatment of all types of anterior strictures on prolonged follow up. The versatility of the buccal mucosal graft represents an emerging threat to many available urethroplasty techniques¹. This paper reviews the current trends in the management of the anterior urethral strictures.

Anatomic definition

The anterior urethra is that part of the urethra below the genitourinary membrane. It is about 15cm long in the adult and is divided into proximal bulbar and distal penile portions at the level of peno-scrotal junction 2 . The urethra runs a central course through the corpus spongiosum in pendulous part of the phallus(fig 1(label2)but lies ventrally at the level of the glans penis fig 1(label1) in the expanded portion of the corpus spongiosus. In the bulbous region the urethra is displaced dorsally fig 1(label3) with the spongiosus thin dorsally and thick ventrally, Fig 1. A dorsal stricturotomy/urethrotomy at this level as in the Barbagli technique is attended with minimal haemorrhage³. The urethra has a multiple supply of blood; proximally from the bulbar and urethral branches of pudendal artery and distally from the aborization of dorsal arteries of the penis in the glans penis⁴.There are perforators and multiple circumflex arteries arising from corpus carvenosous.

Fig1 sectional view of the phallus(atlas)

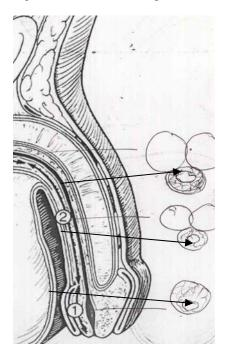

This rich blood supply allows safe division and mobilization of urethra during urethroplasty and relatively good survival of free grafts used on the urethra. The skin derives its blood from the external pudendal artery and the scrotal skin is supplied by both external and internal pudendal. These two sites have for a long time been scavenged for tissue to repair the stricture using very ingenious procedures. Fig1. Urethra runs centrally (arrow 2) through the corpus spongiosus in the penile region but lies

ventrally at the level of the glans (arrow1) in the expanded portion of the corpus spongiosus. In the bulbous region the urethra is displaced dorsally arrow 3) and the spongiosus is notably thin dorsally and thick ventrally. The cushion of the ventral part takes the first impact of a fall stride injury and may ameliorate the outcome. The bulbous urethra is richly populated by urethral glands which are sparsely distributed in the rest of the distal/anterior urethra. They are lined by columnar epithelium and are often described as looking flask like. They are more susceptible to infection compared to the more resilient urothelium or squamous over epithelial urethral lining. Niesseria gonorrhea appears to have an affinity for columnar epithelium where it brings about infective strictures.

Aetio-pathogenesis

Inflammation of the urethra and perineal trauma are the commonest cause of anterior urethral strictures. The so called congenital strictures occur in teenage boys and young adults with no history of trauma or infection ⁵. These short strictures occur between the middle and the proximal thirds of the bulbar urethra and are related to the Cobb's Collar and are often difficult to distinguish from type 111 posterior valves. ⁶⁻⁹. Failed hypospadias repair is an important cause of anterior strictures in children'. These strictures may be located at the external meatus or may be complex and long involving the whole anterior urethra. Repeated failed repair has previously been the commonest cause of 'stricture cripples¹⁰. Balanitis Xerotica obliterans (BXO) the genital forms of Lichen Sclerosis initially affect the prepuce and glans, but can extend to involve the anterior urethra up to the bulbar is not a common encounter in Africans ^{11,12}. This disease is not simply an obliterating balanitis and Lichen Sclerosis is the preferred description.

Evaluation

Thoughtful evaluation is important in the outcome of urethroplasty and has to planned and done meticulously . The first occasion of urethroplasty is commonly the best and the aim is to elect the best option for the situation. Patients initial evaluation should aim at the total assessment to estimate the magnitude of the disease. Some present with periurethral abscess, perineal sepsis or Watering Can Perineum. Some may present in retention of urine from other causes like acute prostatitis, and stone disease. There may be history of poorly treated urethritis ,urinary tract trauma chronic and instrumentation or surgery. Initial assessment may reveal purulent urethral discharge, induration of the multiple urethrocutaneous fistulous perineal tracts draining pus and urine. Rarely these tracts may be malignant fistulae. Its common to see these patients presenting after a long time with a superpubic catheter to divert urine previously due to retained urine or for a fistula ridden perineum. They would have defaulted or are in the waiting list. Urethrogram, urethroscopy and ultrasonography are employed to determine the

location length and density of spongiofibrosis. Static urethrogram are commonly used but a dynamic study gives a better definition ¹⁶. A retrograde and voiding urethrograms in lateral oblique position give good definition of anterior strictures. It is best to delay urethrography in patients with markedly inflamed urethra and acute Watering Can Perineum to avoid extravasations of contrast. With flexible urethroscopy the stricture can be visualised and its distensibility A flexible pediatric cystoscope can assessed. negotiate narrowstrictures without the need for dilatation. Ultrasonography and Magnetic Resonance Imaging (MRI) are increasing being employed to determine the degree of spongiofibrosis. А lubricating jelly or saline is used to distend the urethra and real time sonographic scanning performed. Morey and McAninch found that ultrasonography more accurately defines the extent of spongiofibrosis in bulbar urethra¹⁷. Spongiofibrosis manifest as lack of urethral distensibility. Sonographic staging before treatment of complex or reoperative anterior strictures was found useful in elucidating complicating features such as calculi, urethral hair and stent encrustation which may be useful in guiding reconstruction ¹⁸. MRI may also provide adjunct information about spongiofibrosis, diverticular formation, tumour and pelvic anatomy that may not be obtainable with other modalities ¹⁹. At present, MRI is more relevant in patients with traumatic posterior urethral stricture to determine the extent of prostato-membranous and pelvic distortion ²⁰. The final evaluation of stricture can only be made during surgery assisted by endoscopy and bougienage ¹⁶. A proximal involved segment may appear deceptively normal due to hydro dilation during high pressure voiding. This segment constrict if not included in repairs. Jordan and Schlossberg found it useful to place a suprapubic tube for 6 to 8 weeks to determine the tendency for such hydro dilated segment to constrict ¹⁶.

Treatment

Role of Dilatation

The aim of dilatation is to dynamically stretch the scar and if scaring is limited to epithelium, then dilatation could cure the patient. Inflammatory strictures are still common in developing countries ²¹⁻²⁴. In these there is always some degree patients, of spongiofibrosis limiting cure by dilations. Dilatation is not a procedure to be relegated to the inexperienced. It should not lead to epithelial injury and unless undertaken with gentleness can lead to additional spongiofibrosis. Stretching destroys muscular fibers leading to haemorrhage and more scaring 25, 26. The ancient Egyptians used wooden tubes to dilate strictures ²⁷. But now catheters, metal bougies and balloons are employed. Dilatation should be stopped at 24 Fr²⁷.Balloon dilatation is preferable to bougienage especially when strictures are eccentric because of the differences in physical properties of the strictures²⁸. Balloon dilatation is performed under local anaesthesia. With the help of a guide wire placed in the bladder the balloon is positioned in the stricture region, filled with contrast and inflated under radiologic guidance ²⁹. The success rates of balloon dilatation at 12 months are 40% to 60% ³⁰. Longitudinal forces applied during dilatation with metals or catheter can lead to mucous membrane trauma. The eccentrically active forces of balloon dilatation are less traumatic ³¹.

Visual Internal Urethrotomy

Urethrotomy is a full thickness incision through the scar performed at 12 O'clock position using an optical direct vision urethrotome. A 12 o'clock urethrotomy avoids damage to the cavernous nerves which are at 5 and 7 o'clock to the prostatic urethra, 3 and 9 o'clock to the membranous and 11 and 1 o'clock to the bulbar urethra²⁹. The penile urethra is not related to cavernous nerves. Following adequate urethrotomy the urethra should admit size 24 Fr catheter easily. The urethral catheter should be removed after 3 days. Using pack of 15ml/s as the lower limit of treatment failure, Pansadoro and Emiliozzi found a recurrence rate of 58% in bulbar, 84% in penile and an overall recurrence rate of 68% on 1st urethrotomy. These were a long term follow-up of a large series of 225 patients. They suggested that single strictures, less than 1 cure and in the bulbar region which had a success rate of 77% are the optimal strictures for urethrotomy as the first line. Several studies have shown that urethrotomy offers no advantage over dilatation³³⁻³⁵.A recurrence single following urethrotomy should be treated with other procedures since a second urethrotomy is of limited value even for palliation and a third repeated urethrotomy of no value 34,36. Intralesional corticosteroid injection in combination with urethrotomy has been tried to reduce recurrence but there are no randomized study to support the practice ³⁷. Clean intermittent self catheterization once a week could reduce recurrence rate from 68% to 19% following internal urethrotomy³⁷.Being subjected to intermittent self catheterization is far from satisfactory when cure is the goal. Laser can be employed to effect urethrotomy. The advantage of laser is clean cutting combined with haemostasis. Neodymium-YAG, Argon, Holmium and Calcium-Titanyl-Phosphate(KTP) lasers are in current usage ³⁹ Given the high cost of lasers they have no clinical advantage over conventional urethrotomy at the moment³

Stents

Stents were first used in vascular surgery to reduce endoluminal restricturing after balloon dilatation ⁴³. Metal stents were first used in the urethra by Fabian ⁴⁴. Essentially, stents are self expanding meshwork from biocompatible materials like stainless steel, nitinol or titan ³¹. Non metallic materials such as polyurethane are used for temporary stenting ⁴⁵.Stents are placed endoscopically at least 0.5cm from the external sphincter to avoid incontinence. In the anterior urethra the use of stents is limited to but strictures. The mobility of the pendulous urethra makes it unsuitable for stenting. Studies reporting 90% success for stenting have short follow-up ⁴⁶⁻⁴⁸. However, Milroy and Allen reported that 84% of their 50 patients had open urethral lumen 5 years after implantation ⁴⁹. The complications of stenting are displacement, perineal pain, incontinence, recurrent urinary tract infection, encrustation haematuria and

Urethroplasty

stimulation of spongiofibrosis ⁴⁸.

Dilatation, urethrotomy and stenting have limited results and largely palliative outcome .Therefore, urethroplasty is the standard curative treatment for most urethral strictures.Repair may be effected by excision and end to end anastomosis or by urethral substitution The choice of procedure depends on the type and location of stricture. In general, strictures in the bulbar urethra of 2cm or less are treated by excision and spatulated end to end anastomosis ⁵⁰. Fig2 simple anastomotic urethroplasty



End to end anastomosis of penile strictures or bulbar strictures of more than 3cm may lead to shortening of the urethra and penile curvature at erection ⁵¹. These strictures are treated by substitution urethroplasty using vacularised genital skin or free grafts. Augmented anastomotic repair should be considered when a 2-3cm bulbar stricture excision is necessary ⁵². In this technique, the stricture is excised and dorsally spatulated. The dorsal spatulation is patched but the ventral circumference is anastomosed. This ensures a wide and tension free anastomosis

Anastomotic Urethroplasty

The success rate of anastomotic urethroplasty is in excess of 90% which is sustained on the long term ⁵³. The bulbar urethra is elastic and can be mobilized from its attachment within the bulbospongiosus allowing 2-4cm of stretch to overcome a defect, but 1cm of this length is also lost to spatulation ¹⁰. The key to successful anastomotic repair are adequate mobilization and tension free spatulated anastomosis, (fig 2). Spatulation is important in overcoming any narrowing that may occur at the repair siteThe lowest re-stricture rate and the lowest complication rate are achieved with anastomotic urethroplasty and this should be performed when ever possible ⁵³⁻⁵⁶.

Substitution Urethroplasty

Substitution urethroplasty can be performed using either vascularised genital skin or free graft. Flaps have been regarded to be more reliable because they carry their blood supply. The comprehensive description of penile microcirculation by Quartey led to the dominance of flap in 1980's and early 1990's 57-⁵⁹. This seemed theoretical since current studies could not establish superiority of flaps over grafts in terms of re-stricture rate ⁶⁰. Flap reconstruction is time consuming, the dissection extensive and redeployment of dartos tend to cause penile deforming and scarring. With the advent of buccal mucosa there is renaissance of the graft in urethral reconstruction. Flaps are still favoured in some revision surgeries and in any condition that may interfere with the ability of graft take such as radiotherapy, peripheral vascular disease or persistent local infection ⁶¹. Therefore, the reconstructive urologist must be familiar with both grafts and various flap repairs.

Buccal mucosa graft urethroplasty.

Buccal mucosa graft (BMG) gas emerged as reliable urethral substitute with long term results comparable or superior to penile flaps ^{50,52,62-68}. Buccal mucosa graft is easy to harvest and trim, more resistant to infection than skin, flexible and has thick lamina propria and excellent microvasculature favourable for graft inosculation ¹⁶. The natural location of BMG in oral environment favours easy adaptability in the urethral passage, thus giving long term results 62,63,69-⁷⁰. Buccal mucosa is the recommended substitute in patients with lichen sclerosis (BXO) as it is not involved in this provess⁷¹. Buccal mucosa is now the established materials of choice for patch repair of the bulbar urethra ⁶⁸. The technique of BMG repair has, gradually, outmoded the use of bladder mucosa or appendix for anterior urethral repair. Potential Buccal mucosa donor site are the inner check, the lower lip and under surface of the tongue. The graft may be applied ventrally, in an augmented anastomotic fashion (figure 3), dorsally (figure 4) or for staged repair. Dorsal placement (Barbagli technique) has found favor recently 65,67,72-74

Fig3 BMG anastomotic urethroplasty

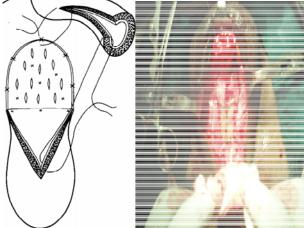

This radical change in urethral substitute repositioning ensures adequate graft bed support provided by the corporal bodies and virtually eliminates graft ballooning and biventricular formation The consequent post void dribbling and ejaculatory dysfunction (scanty ejaculation) are therefore avoided. There appears to be no difference in restricture rate between a dorsally and ventrally placed BMG ^{6,75}

Endourethroplasty

may be performed where urethrotomy alone is inadequate for complex or recurrent strictures. This procedure involves preparation of free graft, endoscopic delivery and fixation in the stricture bed with the aid of balloon catheters or a novel suturing technique described by Naude⁸⁷. Endourethroplasty

References

- Kröpft, D. Verweyen A. Indications and Limits for the use of Buccal Mucosa for Urethral Reconstruction. In: Schreiter F, Jordan GH (eds). Reconstructive Urethral Surgery. Springer, Heidelberg, 2006; 196-202
- 2 Chapple C, Barbagli G, Jordan G, Mundy AR, Rodrigues-Netto N, Pansadoro V, McAninch JW. Consensus statement on urethral trauma. BJU Int. 2004; 93:1195-1202
- 3 Barbagli G, Palminteri E, Guazzoni G, Cavalcanti A. Bulbar Urethroplasty using the dorsal approach: current techniques. Int Braz J Urol 2003; 29: 156-161
- 4 Quartey JKM. Anatomy and Blood Supply of the Urethra and Penis. In: Schreiter F, Jordan GH (eds). Reconstructive Urethral Surgery. Springer, Heidelberg, 2006;12-17
- 5 Leadbetter GW Jr, Leadbetter WF. Urethral Strictures in male children. J Urol 1962; 87: 409-415
- 6 Cranston D, Davies AH, Smith JC. Cobb's Collar a forgotten entity. Br J Urol 1990; 66: 194-296
- 7 Donnellan SM, Costello AJ. Congenital bulbar urethral strictures occurring in three brothers. Aust NZJ Surg 1996; 66: 423-424
- 8 Cobb BG, Ansell JA, Ansel JS. Congenital strictures of the proximal urethral bulb. J Urol 1968; 99:629-631
- 9 Corriere JN. Cobb's Collar a forgotten entity. Br J Urol 1992; 69:220
- 10 Andrich DE, Mundy AR. Urethral Strictures and their Surgical Management. BJU Int 2000;86:571-580
- 11 Barbagli G, Lazzeri M, Palminteri E, Jurini D. Lichen Sclerosis of male genitalia involving anterior Urethra. Lancet 1999; 354-429

has not gained wide acceptance and the number of studies is still limited.

The future of anterior urethral stricture surgery

With refinement of techniques, the scope of endoscopic urethroplasty may broaden. This will appeal to patients seeing that no penile dissections are of endoscopic required. Success substitute replacement requires increasing use of MRI and high resolution Ultrasonography to accurately define the extent of spongiofibrosis and to properly select patients. The future of anterior urethral substitutes seems to lie on Tissue Engineering. Currently buccal mucosa can be cultured and seeded to a scaffold for urethral replacement ^{89 90}. This will obviate the need for tissue transfer in patients with long and complex strictures. With tissue engineering we are no longer limited by the quantity or quality of urethral substitutes available in any given patient

- Barbagli G, Palminteri E, Lazzeri M Turini D. Lichen Sclerosis of the male genitalia. Contemp Urol 2001; 13: 47-48
- 13 Venn SN, Mundy AR. Urethroplasty for balanitis xerotica obliterans. Br J Urol 1998; 81: 735-739
- Staff WG. Urethral Involvement in balanitis xerotica obliterans Br J Urol 1970; 47: 234-239
- 15 Powel JJ. Wojnarowska F. Lichen Sclerosis. Lancet 1999; 353: 1777-1778
- 16 Jordan GH, Schlossberg MS. Surgery of the penis and urethra. In: Walsh PC, Retik AB Vaughan ED, Wein AJ (eds). Campbell's Urology, 8th Edn, Sounders, Philadelphia, 2002; 3886-3954
- 17 Morey AF, McAninch JW, Ultrasound evaluation of the male urethra for assessment of urethra stricture. J Clin Ultrasound 1996; 24: 473-479
- 18 Morey AF, McAninch JW. Sonographic staging of anterior urethral strictures. J Urol 2000; 163: 1070-1075
- 19 Pavliva P, Barozzi I, Menchi I. Imaging the male urethra. Eur Radiol 2003; 13:1583-1596
- 20 Gallentine ML, Morey AF. Imaging of male urethra for stricture disease. Urol Clin North Am 2002; 29: 316-372
- 21 Verbrugge GP. One stage urethroplasty for stricture. Topical Doctor 1987: 17; 117 120
- 22 Kalayi GD, Ahmed A. Urethral Stricture at Ahmadu Bello University Teaching Hospital, Zaria. East Afr Med J 1998: 75; 582 – 585
- 23 Nwofor AME, Ugezu AI. Urethral Stricture Management. Experience at Nnewi, South East Nigeria. Afr J Urol 2004; 2: 107 - 111
- 24 Ogbonna BC. Managing Many Patients with Urethral Stricture: a cost benefit analysis of treatment options. Br J Urol 1998; 81: 741 -744

Current concepts in the management of strictures Mungadi IA et al

- 25 Thompson IM Baker JJ. The histologic effect of dilatation and internal urethrotomy on canine urethra. J Urol 1970; 103: 168 173
- 26 Leverett CL, Halverstadt B, Dilatation and internal urethrotomy: histologic study on the female canine urethra J Urol 1972; 107: 63 -71
- 27 Pansadoro V, Emiliozzi P. Die urethrotomia interna. Urologe A 1998; 37: 335 - 340
- 28 Niesel T, Moore RG, Alfert HJ, Kavoussi R. Alternative endoscopic management in the treatment of urethral strictures. J Endourol 1995; 9g: 31- 39
- 29 Sperling H, Goepel M, Rübben H. The Role of Bougienage, Visual Urethrotomy and Stents today. In: Schreiter F, Jordan GH (eds). Reconstructive Urethral Surgery. Springer, Heidelberg, 2006; 88 – 91
- 30 Mohammed SH, Wirima J. Balloon catheter dilatation of urethral strictures. AJR 1988; 150: 327 – 330
- 31 Geist E, Hartung R. Alternative Endourological Techniques in the Treatment of Urethral Strictures – Review of current literature. In: Schreiter F, Jordan GH (eds). Reconstructive Urethral Surgery. Springer, Heidelberg, 2006; 93 – 103
- 32 Albers P, Fischtner J, Brühl P, Müller SC. Long tern results of internal urethrotomy. J Urol 1996; 156: 1611 - 164
- 33 Steenkamp JW, Heyns CF, De Kock ML. Internal Urethrotomy versus dilatation as treatment for male urethral strictures: a prospective, randomized comparison. J Urol 1997; 157: 98 - 101
- 34 Greenwell TJ, Castle C, Andrich DE, MacDonald JT,Nicol DL,Mundy AR. Repeat urethrotomy and dilatation for the treatment of urethral strictures are neither clinically effective nor cost-effective. J Urol 2004; 172: 275-277
- 35 Pansadoro V, Emiliozzi P. Internal urethrotomy in the management of anterior urethral stricture: Long term follow-up. J Urol 1996; 156: 73 - 75
- 36 Heyns CF, Steenkamp JW, De Kock ML, Whitaker P. Treatment of male urethral strictures: is repeated dilatation or urethrotomy useful? J Urol 1998; 160: 356 -358
- 37 Korhonnen P, Talja M, Ruutu M, Alfthan O. Intralesional corticosteroid injection in combination with internal urethrotomy in the treatment of urethral strictures. Int Urol Nephrol 1990; 22: 263 - 269
- 38 Kjaergaard B, Walter S, Bartholin J, Andersen JT, Nohr S, Beck H, Jensen BN, Lokdam A, Glavind K. Prevention of urethral stricture recurrence using clean intermittent self – catheterization. Br J Urol 1994; 73: 692 - 695

- 39 Klammert R, Schneede P, Kriegmair M. Laser treatment of urethral strictures. Urologe A 1994;33:295-298
- 40 Smith JA, Application of laser in Urologic Surgery. Surg Ann 1991; 23: 81 - 87
- 41 Stein B. Laser physics and tissue interaction. Urol Clin North Am 1986; 13: 365 - 380
- 42 Blioso G, Warner R, Cohen M. Treatment of urethral diseases with Neodymium: YAG laser. Urology 1988; 32: 106 - 110
- 43 Dotter CT, Transluminally placed coilspring endarterial tube graft long-term patency in canine popliteal artery. Invest Radiol 1969; 4: 329 -334
- 44 Fabian KW. The intraprostatic partial catheter (Urological spiral). Urologe A 1980; 19: 236 -238
- 45 Nissenkorn I. A simple nonmetal stent for treatment of urethral strictures: a preliminary report. J Urol 1995; 154: 1117 - 1118
- 46 Sarramon JP, Joffre F, Rischmann P, Rousseau H, Eldin A. Use of wall stent endourethral prosthesis in the treatment of recurrent urethral strictures. Eur Urol 1990; 18: 281 - 285
- 47 Milroy EJG, Chapple CR, Eldin A, Wallsten H. A new stent for the treatment of urethral strictures. Preliminary report. Br J Urol 1989; 63: 392 396
- 48 Askeen MH, Coulange C, Milroy EJG, Sarramon JP. European experience with the urethral wall stent for urethral strictures. Eur Urol 1991; 19: 181 - 185
- 49 Milroy E, Allen A. long tern results of Urolome urethral stent for recurrent urethral strictures. J Urol 1996; 155: 904 - 908
- 50 Santucci RA, Mario LA, McAninch JW. Anastomotic Urethroplasty for bulbar urethral strictures. Analysis of 168 patients. J Urol 2002; 169: 1715 -1719
- 51 Schneiter F, Schönberger B, Olianas R. Reconstruction of Bulbar and Membranous urethra. In: Schreiter F, Jordan GH (eds). Reconstructive Urethral Surgery. Springer, Heidelberg, 2006; 108 - 120
- 52 Guralnick ML, Webster GD. The augmented anastomotic urethroplasty. Indications and outcome in 29 patients. J Urol 2001; 165: 1496 - 1501
- 53 Turner Warwick R. urethral stricture surgery. In mundy AR (ed). Current operative surgery – Urology, London; Balliere Tindal 1988: 160 - 218
- 54 Rosen MA, McAninch JW. Stricture excision and primary anastomosis for reconstruction of anterior urethral stricture. In McAninch JW(ed.) Traumatic and Reconstructive Urology. Philadelphia, WB Sounders, 1996: 565 - 569
- 55 Jakse G, Marberger H. Excisional repair of urethral stricture: follow-up of 90 patients. Urology 1986; 27: 233- 237

- 56 Barbagli G, Palminteri E, Bartoletti R, Selli C, Rizzo M. long term management of anterior and posterior urethroplasty with actuarial evaluation of the success rates. J Urol 1997; 158: 1380 1382
- 57 Quartey JKM. One-stage penile/prepucial cutaneous island flap urethroplasty for urethral stricture. A preliminary report. J Urol 1983;129:284-287
- 58 Quartey JKM. One-stage penile/prepucial island flap urethroplasty for urethral stricture. J Urol 1985; 134: 474 - 487
- 59 Quartey JKM. Microcirculation of the penis and scrotal skin. In Resnick MI, Jordan GH (eds). Atlas of Urol Clin N Am 1997; 5: 3 -4
- 60 Wessells H, McAninch JW. Current controversies in anterior urethral stricture repair: free graft versus pedicle skin flap reconstruction. World J Urol 1998; 16: 175 -180
- Andrich DE, Mundy AR, Use of free grafts for urethroplasty. In: Schreiter F, Jordan GH (eds). Reconstructive Urethral Surgery. Springer, Heidelberg, 2006;176 - 179
- 62 Mc Aninch JW, Morey AF. Penile circular fasciocutaneous skin flaps in a 1-stage reconstruction of complex anterior urethral stricture. J Urol 1998; 159: 1209 - 13
- 63 Andrich DE, Mundy AR. Substitution urethroplasty with buccal mucosal free grafts. J Urol 2001; 165: 1131 - 4
- 64 Kane CJ, Tarman GJ, Summerton DJ, et al. Multi-institutional experience with buccal mucosa only urethroplasty for bulbar urethral reconstruction. J Urol 2002; 167: 1314 -1317
- 65 Andrich DE, Leach CJ, Mundy AR. The Barbagli procedures gives best result for path urethroplasty of the bulbar urethra BJU Int 2001; 88: 385 - 389
- 66 Barbagli G, Palminteri E, Rizzo M. Dorsal onlay graft urethroplasty using penile skin or buccal mucosa in adult bulbourethral strictures. J Urol 1998; 160: 1307 -1309
- 67 Barbagli G, Selli C, Tosto A, Palminteri E. Dorsal free graft urethroplasty J Urol 1996; 155: 123 - 126
- 68 Greenwell TJ, Venn SN, Mundy AR. Changing practice in anterior urethroplasty BJU Int 1999; 83: 631 - 635
- 69 Bhargava S, Chapple CR. Buccal mucosal urethroplasty: is it the new gold standard? BJU Int 2004; 93: 1191 - 3
- 70 Filipas D, Fisch M, Fichtner J, Fitzpatrick J, Berg K, Störkel S, Hohenfellner R, Thürof JW. The histology and immunohistochemistry of free buccal mucosa and full-skin grafts after exposure to urine. BJU Int 1999; 84: 108 - 111

- 71 Venn SN, Mundy AR. Urethroplasty for balanitis xerotica obliterans. BJU 1998; 81: 735 - 737
- 72 Barbagli G, Palminteri E, Rizzo M. Dorsal onlay graft urethroplasty using penile skin or buccal mucosa in adult bulbourethral stricture. J Urol 1998; 160: 1307 - 1309
- 73 Iselin CE, Webster GD. Dorsal onlay urethroplasty for urethral stricture repair. World J Urol 1998; 16: 181 - 183
- 74 Rosenstein DI, Jordan GH. Dorsal onlay graft urethroplasty using buccal mucosa in bulbous urethral reconstruction J Urol 2002; 167:16
- 75 Barbagli G, Palminteri E, Guazzoni G, Montorsi F, Turini D, Lazzeri M. Bulbar urethroplasty using buccal mucosa grafts placed on the ventral dorsal or lateral surface of the urethra. Are results affected by surgical technique? J Urol 2005; 174: 955 -957
- 76 Schreiter F, Noll F. Mesh-Graft urethroplasty using split thickness skin graft or foreskin J Urol 1989; 142: 1223 – 1226.
- 77 Barbagli G, Palminteri E, Lazzeri M, Guazzoni G. Anterior urethral strictures.
 BJU Int 2003; 92: 497 - 505
- 78 Bracka A, Hypospadias repair: the two stage alternative. BJU 1995; 76: 31 41.
- 79 Palminteri E, Lazzeri M, Guazzoni G, et al. New 2 – staged buccal mucosa urethroplasty. J Urol 2002; 167: 130 - 2
- 80 Joseph JV, Andrich DE, Leach CJ et al. Urethroplasty for refractory anterior urethral stricture J Urol 2002; 167: 127 - 129
- 81 Barbagli G, Angelis M, Palminteri E, et al. Failed hypospadias repair presenting in adults. Eur Urol 2006; 49: 887 - 895
- Mundy AR. Results and complications of urethroplasty and its future. BJU 1993; 71: 322 325
- 83 Mundy AR. The long term result of skin onlay urethroplasty. BJU 1995; 75: 59 61
- 84 Petterson S, Asklin B, Bratt CC. Endourethral urethroplasty, a simple method for treatment of urethral strictures by internal urethrotomy and primary split skin grafting. BJU 1978; 50: 257 – 261
- 85 Gaur DD. Endourethral urethroplasty use of a new catheter. J Urol 1983; 130: 905
- 86 Chiou RK. Endourethroplasty in the management of complicated posterior urethral strictures J Urol 1988; 140: 607 -609
- 87 Naude JH. Endoscopic urethroplasty. J Endourol 1988; 2: 395 - 501
- 88 Naude JH. Current concepts in the management of urethral strictures. Ann Surg 1991; 23: 69 – 80
- Bhargava S, Chapple CR, Bullock AJ, Tissue
 Engineered buccal mucosa for substitution urethroplasty. BJU Int 2004; 93: 807 – 11

90 Lauer G, Schimming R, Frankenschimidt A. Intra oral wound closure with tissue engineered mucosa: new perspectives for urethral reconstruction with buccal mucosa grafts. Plast Reconst Surg 2001; 107: 25 - 33