

REVIEW

Safety of oil-based contrast medium for hysterosalpingography: a systematic review



BIOGRAPHY

Inez Roest is a PhD candidate and fertility doctor at the Máxima MC, the Netherlands. Besides caring for her patients, Inez is dedicated to performing research in the field of fertility, especially tubal patency testing.

Inez Roest^{1,2,3,*}, Kimmy Rosielle², Nienke van Welie², Kim Dreyer²,
Marlies Bongers^{1,3}, Velja Mijatovic², Ben W. Mol⁴, Carolien Koks¹

KEY MESSAGE

The most frequently reported complication after an HSG with oil-based contrast is intravasation, occurring in 2.7% of HSG procedures. In total only four cases with serious consequences of oil embolisms in subfertile women were published. Therefore, safety concerns should not be the reason to deny the use of oil-based contrast for tubal testing in women with unexplained subfertility.

ABSTRACT

Recent meta-analyses have shown that a hysterosalpingography (HSG) with oil-based contrast increases pregnancy rates in subfertile women. However, the frequency of complications during or after an HSG with oil-based contrast in subfertile women and/or their offspring is still unclear. This systematic review and meta-analysis, without restrictions on language, publication date or study design, was performed to fill this knowledge gap. The results show that the most frequently reported complication was intravasation of contrast, which occurred in 2.7% with the use of oil-based contrast (31 cohort studies and randomized controlled trials [RCT], 95% CI 1.7–3.8, absolute event rate 664/19,339), compared with 2.0% with the use of water-based contrast (8 cohort studies and RCT, 95% CI 1.2–3.0, absolute event rate 18/1006). In the cohort studies and RCT there were 18 women with an oil embolism (18/19,339 HSG), all without serious lasting consequences. Four cases with serious consequences of an oil embolism were described (retinal oil embolism [$n = 1$] and cerebral complaints [$n = 3$]); these reports did not describe the use of adequate fluoroscopy guidance during HSG. In conclusion, the most frequently reported complication after an HSG with oil-based contrast is intravasation occurring in 2.7%. In total four cases with serious consequences of oil embolisms in subfertile women were published.

¹ Department of Obstetrics and Gynecology, Máxima MC, Veldhoven/Eindhoven, the Netherlands

² Department of Reproductive Medicine, Amsterdam UMC, Vrije Universiteit Amsterdam, Amsterdam Reproduction and Development Amsterdam, the Netherlands

³ School for Oncology and Developmental Biology (GROW), Maastricht University, Maastricht, the Netherlands

⁴ Department of Obstetrics and Gynecology, University of Monash, Melbourne VIC, Australia

© 2021 The Author(s). Published by Elsevier Ltd on behalf of Reproductive Healthcare Ltd. This is an open access article under the CC BY license (<http://creativecommons.org/licenses/by/4.0/>)

*Corresponding author. E-mail address: i.roest@maastrichtuniversity.nl (I. Roest). <https://doi.org/10.1016/j.rbmo.2021.03.014> 1472-6483/© 2021 The Author(s). Published by Elsevier Ltd on behalf of Reproductive Healthcare Ltd.

This is an open access article under the CC BY license (<http://creativecommons.org/licenses/by/4.0/>)

Declaration: IR reports receiving travel fees for presenting at the ASRM 2019 from Guerbet. Guerbet is the manufacturer of Lipiodol® Ultra Fluid. KR has nothing to disclose. NW has nothing to disclose. VM reports receiving travel and speaker's fee as well as research grants from Guerbet. KD reports receiving travel and speaker's fee from Guerbet. MB has nothing to disclose. BWM is supported by a NHMRC Practitioner Fellowship (GNT1082548). BWM reports consultancy for ObsEva, Merck KGaA and Guerbet and travel and research grants from Merck KGaA and Guerbet. CK has nothing to disclose.

KEYWORDS

Complications
Hysterosalpingography
Intravasation
Oil-based contrast
Subfertility

INTRODUCTION

Hysterosalpingography (HSG) to assess tubal patency is an essential part of the work-up for subfertile couples (*National Institute for Health and Care Excellence, 2017*). The first HSG was performed in 1910 by Rindfleisch (*Rindfleisch, 1910*). From 1914 iodized oils were used as an alternative to the water-based contrasts, which were irritating to the peritoneum (*Cary, 1914; Nielsen, 1946; Soules and Spadoni, 1982*). Different iodized oils were introduced, such as Lipiodol®, Iodochlorol, Ethiodol, Jodipin, Jodumbrin and Lipiodol® Ultra Fluid. The oil-based contrasts available today are Lipiodol® Ultra Fluid (Guerbet, Villepinte, France) and Ethiodized Popyseed Oil (Heng Rui Pharmaceuticals, Jiangsu, China), the latter being currently only available in Asia.

Lipiodol was developed in 1901 as a solution containing iodine, and was used for a wide range of indications, including the reduction of struma and infection prevention. After the discovery of its radiological qualities, it was used for visualization of the uterine cavity and Fallopian tubes, but also in myelography, bronchography and later in lymphography. In 1960 a transesterified version of Lipiodol was developed, Lipiodol Ultra Fluid, which had a lower viscosity (*Bonnemain and Guerbet, 1995; Simescu et al., 2002*).

For nearly seven decades, the therapeutic effect of oil-based contrast during HSG in the fertility work-up has been debated. Recently two meta-analyses have shown a favourable effect of oil-based contrast on fertility outcomes, with an OR of 1.47 (95% CI 1.12–1.93) for ongoing pregnancy and 2.18 (95% CI 1.30–3.65) for live birth when comparing HSG with oil-based contrast to water-based contrast (*Fang et al., 2018; Wang et al., 2019*). This generated a worldwide renewed interest in the use of oil-based contrast for fertility enhancement. However, some clinicians are still hesitant about its use because of complications that have been reported in the past.

In 1929 the first report of intravasation of oil-based contrast during HSG was published (*Pujol y Brull et al., 1929*). Intravasation is the inflow of contrast

in the venous or lymphatic system, and is visualized by radiography, ideally with the use of fluoroscopy screening. Even though water-based contrast can also intravasate, only oil-based contrast is known to enter the circulation as droplets because of its hydrophobic qualities. These oil droplets can reach organs such as the lungs or brain as oil emboli and cause inflammation and/or occlusion of the vasculature (*Uzun et al., 2004*). After this first case, more reports of intravasation followed, but most patients had only minor symptoms and recovered after observation. Intravasation was therefore regarded as innocuous (*Soules and Spadoni, 1982*). Currently, intravasation with the use of oil-based contrast is estimated to occur in around 5% of the HSG in the Netherlands (*Roest et al., 2020*).

In spite of this, a recent case report describes a patient falling into a comatose state as a result of an oil embolus after HSG (*Uzun et al., 2004*). Although this might be a rare complication, it does emphasize the importance of safety and knowledge of the complication rates after HSG with the use of oil-based contrast.

As previously mentioned, Lipiodol contains iodine, and the iodine concentration in Lipiodol is higher than in water-based contrast (480 mg iodine/ml in Lipiodol versus 240–300 mg iodine/ml in water-based contrast). Iodine exposure can cause a transient decrease in the synthesis of thyroid hormone (*Wolff and Chaikoff, 1948*). Subclinical hypothyroidism is associated with pregnancy complications (*van den Boogaard et al., 2011*). Furthermore, the HSG procedure has a risk of infection.

The systematic reviews and meta-analyses to date have primarily focused on fertility outcomes and have excluded case reports. This systematic review and meta-analysis included all study types, to provide an overview of the frequency and clinical consequences of all possible complications during or after HSG with the use of oil-based contrast in subfertile women.

MATERIALS AND METHODS

The protocol of this review was prospectively registered on PROSPERO (<https://www.crd.york.ac.uk/prospero/>, registration ID: CRD42018102382,

registration date: 24 July 2018). The methodology used was as described in the Preferred Reporting Items for Systematic Reviews and Meta-Analysis (PRISMA) statement (*Moher et al., 2009*).

Information sources and search strategies

Electronic databases including MEDLINE, EMBASE and the Cochrane Central Register of Controlled Trials (CENTRAL) were searched up to June 2020. Textbooks as well as reference lists of identified publications were also manually screened. The key search items included 'hysterosalpingography', 'oil contrast', 'ethiodized oil', 'ethiodol', 'lipiodol', 'adverse effect', 'side effect', 'complication', 'thyroid', 'intravasation', 'embolization', 'granuloma', 'anaphylaxis', 'pelvic inflammatory disease', and 'adnexitis' (Supplementary Tables 1–3).

Eligibility criteria

All types of studies were included: randomized controlled trials (RCT), prospective and retrospective cohort studies, case series and case reports that report complications occurring during or after HSG with the use of oil-based contrast, with or without comparison to water-based contrast, in women trying to conceive or their offspring. No limitations on language or publication period were applied. Colleagues who were fluent in the foreign languages assisted in translating.

Outcomes

The outcomes included adverse events of HSG with the use of oil-based contrast (versus water-based contrast) in subfertile women and their offspring, such as: intravasation of the contrast medium, embolization of the contrast medium, pelvic inflammatory disease, lipogranuloma formation, retention of contrast, maternal or fetal thyroid dysfunction, and anaphylactic reactions. The clinical consequences included additional treatments, hospital stay, morbidity and mortality.

Study selection, data collection and quality assessment

Study eligibility was evaluated by two reviewers (IR and KR) independently; disagreements between the two reviewers were solved by consensus or by consultation with another reviewer (CK) when necessary. A predesigned form was used to extract the data and assess the quality of the included studies.

The following information was collected: name of the first author, publication year, study design, study population, participants' characteristics, types of contrast, details of interventions and co-interventions, sample sizes and outcomes. Full-text articles of English cohort and randomized studies were screened by a second reviewer (KR).

Risk of bias was assessed for all studies, excluding the case reports/series, in accordance with the quality assessment checklist for prevalence studies (Hoy *et al.*, 2012) (Supplementary Table 4). This checklist contains nine questions, each scored with 0 or 1 points. A total of 0–3 points is classified as an overall low risk of study bias, 4–6 points as moderate risk and 7–9 points as high risk. The risk of bias was assessed by two reviewers independently for the English studies.

Statistical analysis

The prevalence of complications occurring with the use of oil-based contrast was calculated, and where possible comparisons were made to the use of water-based contrast. Meta-analyses were performed using Review Manager Version 5.3. Statistical heterogeneity was estimated by performing a chi-squared test and calculating I^2 . Pooled weighted prevalences and the 95% CI were calculated using the MetaXL tool (Version 5.3, 2016; EpiGear International Pty Ltd, Queensland, Australia). A non-pre-specified sensitivity analysis was performed, selecting the cohorts and RCT to calculate the prevalence of complications. Case reports and case series were included to report all (and rare) complications.

RESULTS

Characteristics of included studies

The search identified 492 records. A total of 8 RCT, 41 cohort studies (4 prospective cohorts, 24 retrospective cohorts, 13 cohort studies which were not further specified) and 59 case reports/case series were included within the review. In these studies, a total of 23,536 HSG procedures were performed with the use of oil-based contrast (23,298 HSG in cohort studies/RCT). Sixteen of the included studies reported on HSG with water-based contrast as well, with a total of 1,975 HSG with water-based contrast (1,973 HSG in cohort studies/RCT) (for flow chart see

Supplementary Figure 1). The included studies were published between 1928 and 2020 (see Supplementary Table 5 for the characteristics of the included studies) (Alper *et al.*, 1986; Aznar *et al.*, 1969; Bang, 1950; Barqawi *et al.*, 2007; Bateman *et al.*, 1980; Bergin, 1951; Bersi, 1977; Binder *et al.*, 1976; Bohm and Seewald, 1972; Böttger and Fleck, 1955; Brent *et al.*, 2006; Brown *et al.*, 1949; Buytaert and Meulyzer, 1977; Charawanamuttu *et al.*, 1973; Claus and Dochez, 1966; Coventry, 1934; Dan *et al.*, 1990; Dreyer *et al.*, 2017; Drukman and Rozin, 1951; Effkemann, 1935; Eisen and Goldstein, 1945; Elliott *et al.*, 1965; Faris and McMurrey, 1947; Feiner, 1942; Flew, 1944; Fochem and Ulm, 1954; Frischkorn, 1958; Geary *et al.*, 1969; Gotoh *et al.*, 2010; Grant *et al.*, 1957; Grosskinsky *et al.*, 1994; Grossmann, 1946; Gunsberger, 1958; Heinen and Schussler, 1966; Hemmeler, 1938; Hirst, 1928; Hohlbein, 1965; Ishizuki *et al.*, 1992; Johnson *et al.*, 2004; Kaneshige *et al.*, 2015; Karshmer and Stein, 1951; Kika, 1954; Kilroe and Hellman, 1933; Kuzavova, 1964; La Sala *et al.*, 1982; Lau, 1969; Levinson, 1963; Li *et al.*, 2018; Lin and Tsou, 1935; Lindequist *et al.*, 1991, 1994; Liu *et al.*, 2010; Ma *et al.*, 2016; Mackey *et al.*, 1971; Madsen, 1942; Malter and Fox, 1972; Meaker, 1934; Mekaru *et al.*, 2008; Miyazaki *et al.*, 2020; Morii *et al.*, 2013; Netter and Weill-Fage, 1950; Nordio, 1938; Norris, 1956; Novak, 1930; Nugent *et al.*, 2002; Nunley *et al.*, 1987; Omoto *et al.*, 2013; Palmer, 1960; Pear and Boyden, 1967; Piatt, 1947; Porcher, 1935; Pujol y Brull *et al.*, 1929; Rasmussen *et al.*, 1987; Riche and Fayot, 1931; Ries, 1929; Robins and Shapira, 1951; Rubin, 1928; Rutherford, 1948; Sappey *et al.*, 1952; Sasaki *et al.*, 2017; Satoh *et al.*, 2015; Schaffer, 1954; Schultze, 1932; Schutte *et al.*, 2006; Schwabe *et al.*, 1983; Shapiro *et al.*, 1957; Slater *et al.*, 1959; So *et al.*, 2017; Solal, 1932; Steiner *et al.*, 2003; Stoll and Zeitz, 1956; Takeyama *et al.*, 2014; Tan *et al.*, 2019; Ueda *et al.*, 2016; Uzun *et al.*, 2004; van Welie *et al.*, 2020; Vara, 1950; Volk, 1936; Weise *et al.*, 1973; Weitzner, 1935; Werner, 1952; Williams, 1944; Witwer *et al.*, 1930; Woltz *et al.*, 1958; Wong *et al.*, 1932; Yamazaki *et al.*, 2019; Zachariae, 1955; Zacharin, 1933).

Quality of evidence of the studies

Of the 49 cohort studies and RCT, 16 studies were classified as low risk, 31 studies as moderate risk and two studies as high risk of study bias. In 18

studies, there was no clear definition of the reported complications. Mainly, there was no predefined definition of intravasation or oil embolism. There is no reliable or valid classification method for intravasation, therefore 44 of the 48 studies were classified as high risk of bias for the reliability and validity of the study instrument that measured the parameter of interest (see Supplementary Table 6 for the classification of all studies).

Intravasation and oil embolisms

Eight studies (three RCT and five cohort studies) compared the frequency of intravasation between HSG with the use of oil-based and water-based contrast (FIGURE 1) (Alper *et al.*, 1986; Barqawi *et al.*, 2007; Frischkorn, 1958; Lindequist *et al.*, 1991, 1994; Liu *et al.*, 2010; Tan *et al.*, 2019; Zachariae, 1955). Rates of intravasation were 2.8% (38/1353) after HSG with oil-based contrast and 1.8% (18/1006) after HSG with water-based contrast (OR 5.05; 95% CI 2.27–11.22; $P < 0.0001$) based on the RCT and 1.23 (95% CI 0.50–3.07; $P = 0.65$) based on the cohort studies), showing that intravasation occurs more frequently with the use of oil-based contrast.

Twenty-three additional cohort studies reported on the prevalence of intravasation with the use of oil-based contrast alone. The overall pooled weighted frequency of intravasation in the 31 RCT and cohort studies with the use of oil-based contrast was 2.7% (95% CI 1.7–3.8, absolute event rate 664/19,339), compared with 2.0% (95% CI 1.2–3.0, absolute event rate 18/1,006) in the eight studies with the use of water-based contrast. When including only studies published from 2000 onwards, the pooled frequency of intravasation with the use of oil-based contrast was 2.8% (95% CI 1.2–5.1, absolute event rate 12/471), compared with 1.8% (95% CI 0.0–5.9, absolute event rate 8/403) with the use of water-based contrast.

In the whole group of HSGs with the use of oil-based contrast performed in RCT and cohort studies, there were 18 women with oil embolisms (18/19,339, 0.1% of HSG; 18/664, 2.7% of cases with intravasation). In six of these cases pulmonary embolisms were described, while the other 12 cases only described the contrast moving rapidly out of the pelvis. The latter were all asymptomatic and serious lasting consequences were not reported (see FIGURE 2).

A. RCTs

Study or Subgroup	OSCM		WSCM		Weight	Odds Ratio M-H, Fixed, 95% CI	Year
	Events	Total	Events	Total			
Alper 1986	6	46	1	60	13.0%	8.85 [1.03, 76.34]	1986
Lindequist 1991	10	103	5	314	38.4%	6.65 [2.22, 19.93]	1991
Lindequist 1994	8	123	3	122	48.5%	2.76 [0.71, 10.66]	1994
Total (95% CI)		272		496	100.0%	5.05 [2.27, 11.22]	
Total events		24	9				
Heterogeneity: $\text{Chi}^2 = 1.27, \text{df} = 2 (P = 0.53); I^2 = 0\%$							
Test for overall effect: $Z = 3.97 (P < 0.0001)$							



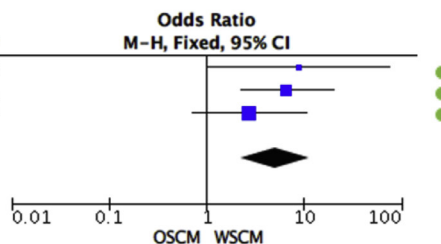

B. Cohort studies

Study or Subgroup	OSCM		WSCM		Weight	Odds Ratio M-H, Fixed, 95% CI	Year
	Events	Total	Events	Total			
Zachariae 1955	6	500	1	55	21.3%	0.66 [0.08, 5.55]	1955
Frischkorn 1958	1	281	0	52	10.0%	0.56 [0.02, 13.97]	1958
Barqawi 2007	2	35	3	40	31.5%	0.75 [0.12, 4.75]	2007
Liu 2010	4	100	5	300	28.7%	2.46 [0.65, 9.34]	2010
Tan 2019	1	165	0	63	8.5%	1.16 [0.05, 28.80]	2019
Total (95% CI)		1081		510	100.0%	1.23 [0.50, 3.07]	
Total events		14	9				
Heterogeneity: $\text{Chi}^2 = 1.87, \text{df} = 4 (P = 0.76); I^2 = 0\%$							
Test for overall effect: $Z = 0.45 (P = 0.65)$							

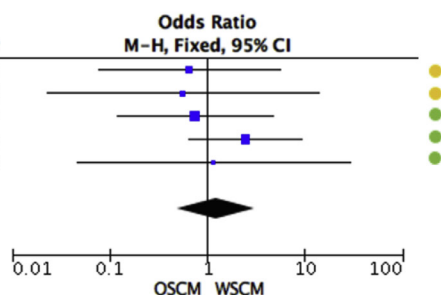

FIGURE 1 Prevalence of intravasation of oil-based contrast versus water-based contrast in HSG for subfertility. Forest plot of meta-analysis reporting on intravasation with the use of oil-based contrast compared with water-based contrast. (A) RCT. (B) Cohort studies. OR and 95% CI. OR < 1 favour oil-based contrast (fewer adverse events); OR > 1 favour water-based contrast (fewer adverse events). The risk of bias of individual studies is represented by coloured dots: green (low risk of bias) and yellow (moderate risk of bias). HSG = hysterosalpingography; OSCM = oil-based contrast media; RCT = randomized controlled trial; WSCM = water-based contrast media.

Additionally, there were 197 cases of intravasation after an HSG with the use of oil-based contrast in the case reports/series. In 22 of these women this led to the formation of an oil embolism (22/197, 11.2%). Four of these women were asymptomatic, 18 were symptomatic. Symptoms included a transient cough and/or dyspnoea and neurological symptoms. Four cases were described of women with serious consequences of an oil embolism (TABLE 1) (Charawanamuttu et al., 1973; Dan et al., 1990; Flew, 1944; Uzun et al., 2004).

When including only the studies (including the case reports) that used fluoroscopy screening, there were 250 women with intravasation after an HSG

with the use of oil-based contrast. In this group there were 16 women with oil embolisms (16/250, 6.4%), of which two had symptoms of coughing and one temporary impaired vision as a result of a retinal oil embolism (3/16, 18.8%). The authors reported that the fluoroscopy images were of poor quality, and over 20 ml of contrast was used during this last procedure (Charawanamuttu et al., 1973).

When excluding the studies with known fluoroscopy guidance, there were 611 women with intravasation after an HSG with the use of oil-based contrast. In this group there were 24 women with oil embolisms (24/611, 3.9%), of which 19 (19/24, 79.2%) had, mostly transient,

pulmonary symptoms. Of the 24 women with oil embolisms there were three women with serious lasting consequences of cerebral complaints after an oil embolism (TABLE 1) (Dan et al., 1990; Flew, 1944; Uzun et al., 2004).

Infection

Two RCT and 18 cohort studies reported on the frequency of infection after HSG with the use of oil-based contrast. The overall pooled frequency of infection was 0.90% (95% CI 0.47–1.50, 70/11,287 women). Two RCT and two cohort studies compared HSG with the use of oil-based contrast to HSG using water-based contrast. The frequency of infection with the use of water-based contrast was 1.9% (95% CI 0.27–4.60, 17/564 women). Including only the studies published in or after 1960, the overall pooled frequency of infection was 0.55% (95% CI 0.23–1.00) after HSG with the use of oil-based contrast and 0.35% (95% CI 0.00–7.30) with the use of water-based contrast. The use of antibiotic prophylaxis was not systematically reported.

Mortality

Five cases of mortality were reported after HSG with the use of oil-based contrast in subfertile women. Four of these cases were infection-related,

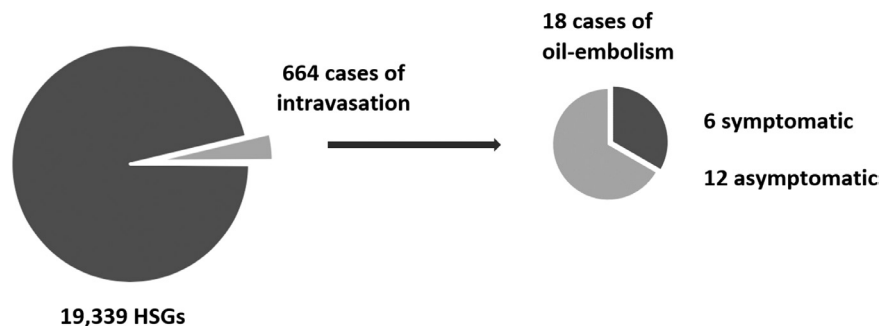

FIGURE 2 Intravasation and oil embolisms in HSG with oil-based contrast for subfertility in cohort studies and RCT. HSG = hysterosalpingography; RCT = randomized controlled trial.

TABLE 1 CHARACTERISTICS OF SERIOUS CONSEQUENCES OF OIL EMBOLISM AFTER HSG

Study	Contrast	Risk factors	Organ system involved	Consequences
<i>Flew, 1944</i>	Lipiodol (not specified)	HSG on day 24 of menstrual cycle; use of fluoroscopy not reported	Pulmonary and cerebrum	Hemiplegia, survived
<i>Charawanamuttu et al., 1973</i>	Lipiodol Ultra Fluid	>20 ml of contrast, poor definition of fluoroscopy images	Pulmonary and retina	3 months of impaired vision
<i>Dan et al., 1990</i>	Lipiodol Ultra Fluid	Use of fluoroscopy not reported	Pulmonary, central nervous system	Comatose for 11 days, afterwards normal mental/motor function
<i>Uzun et al., 2004</i>	Lipiodol (not specified)	Use of fluoroscopy not reported	Pulmonary, central nervous system	Comatose for 10 days, afterwards mental/motor function progressively improved

HSG = hysterosalpingography.

and they were published in the period between 1942 and 1950 (*Bang, 1950; Feiner, 1942; Rutherford, 1948*).

The fifth case described a woman that passed away minutes after a recurrent HSG with 9 ml of lipoiodine under light cyclopropane anaesthesia, possibly due to an allergic reaction to the oil-based contrast or the anaesthesia used (*Faris and McMurrey, 1947*).

Additionally, two cases were reported in 1928 and 1930 where tubal blockage was found on the HSG. These women underwent surgery 1 and 5 days later, and died shortly after, presumably from

infectious complications of the surgery (*Hirst, 1928; Novak, 1930*).

Lipogranuloma and oil remnants

Eleven studies reported on 41 women with lipogranuloma formation after an HSG with the use of different types of oil-based contrast. These included three cohort studies, one case series and seven case reports. The contrasts used were: Lipiodol not further specified (33 cases), oil-based/iodized contrast not further specified (five cases), Jodipin (two cases), Ethiodol (one case). In nine cases histology examination was mentioned, in 32 cases this was not mentioned.

Additionally, there were 85 reports of oil remnants after an HSG with the use of oil-based contrast. These were reported in nine studies; three cohort studies and six case reports. Forty-four cases were discovered within 2 weeks after the procedure, while 41 were discovered up to 27 years after the HSG procedure. Fifty-six cases were diagnosed after laparoscopy; 29 cases were diagnosed after radiology imaging. Histological examination was only reported in one case.

Thyroid dysfunction

TABLE 2 shows four cohort studies and four case reports/series on maternal

TABLE 2 MATERNAL THYROID FUNCTION AFTER HSG

Study design	Procedure	Thyroid function pre-HSG	Outcome
Case reports			
<i>Li et al., 2018</i>	China Oil-based contrast	Unknown	Fourteen women with increased urinary iodine content: 50% (7/14) (subclinical) hypothyroidism. All neonates tested negative during congenital thyroid screening.
<i>Sasaki et al., 2017</i>	Japan Oil-based contrast	Unknown	Case of hypothyroidism, no treatment. Fetal goitre.
<i>Ma et al., 2016</i>	China Oil-based contrast 100 ml	Euthyroid	Hyperthyroidism, no treatment, resolved spontaneously after 1.5 months.
<i>Ishizuki et al., 1992</i>	Japan Lipiodol	Graves' disease	Thyroiditis, goitre, treated with steroids for 2 months.
Cohorts/RCT			
<i>So et al., 2017</i>	Japan Lipiodol Max 5 ml	Euthyroid	Oil-based contrast: 22.6% subclinical hypothyroidism after 1–30 days, 24.4% after 31–180 days. Water-based contrast: 9.5% subclinical hypothyroidism after 1–30 days, 3.6% after 31–180 days.
<i>Kaneshige et al., 2015</i>	Japan Lipiodol 6.1 ml (4.0–9.0)	Euthyroid: 27% goitre palpable	0% hypothyroidism (0/22). 13.6% (3/22) transient subclinical hypothyroidism.
<i>Mekaru et al., 2008</i>	Japan Lipiodol 5–10 ml	76% euthyroid 12% subclinical hypothyroidism 12% subclinical hyperthyroidism	Euthyroid: 4/180 (2.2%) hypothyroidism, 28/180 (15.6%) subclinical hypothyroidism, 2/180 (1.1%) subclinical hyperthyroidism. Subclinical hypothyroidism: 10/28 (35.7%) hypothyroidism, three required thyroid hormone replacement. 1/28 (3.6%) subclinical hyperthyroidism. Subclinical hyperthyroidism: 4/12 (33.3%) normalization, 2/12 (16.7%) unchanged.
<i>Slater et al., 1959</i>	USA Lipiodol	Clinically euthyroid	Oil-based contrast: 80% depression of iodine uptake, increase in protein-bound iodine for 4 months. Water-based contrast: no depression of iodine uptake. Increase in protein-bound iodine for 24–48 h.

HSG = hysterosalpingography.

thyroid function after HSG with the use of oil-based contrast.

Three cases of fetal goitre following an HSG with oil-based contrast were reported. In two of the cases the HSG had been performed in the month of conception (10 ml of Lipiodol and an unknown volume of unspecified oil-based contrast was used); in the third case three HSGs had been performed in the year before conception. In one case intra-amniotic levothyroxine was administered as treatment. After birth, hypothyroidism was diagnosed in one of the newborns, which resolved by day 7. The other neonates were euthyroid. One of the mothers had hypothyroidism during pregnancy; two were euthyroid. In one of the mothers, oil remnants were present in the abdominal cavity on a post-partum X-ray (*Omoto et al., 2013; Sasaki et al., 2017; Yamazaki et al., 2019*).

One retrospective cohort study from Japan (*Satoh et al., 2015*) evaluated the neonatal thyroid function after HSG with the use of Lipiodol. Abnormal congenital thyroid screening was seen in 2.4% (5/212); three cases of subclinical hypothyroidism and two cases of overt hypothyroidism. The median volume of contrast in the group with thyroid dysfunction was significantly higher than the group with normal thyroid function (20 ml [range 10–20 ml] versus 8 ml [range 3–25 ml], $P = 0.033$). However, the volume was only reported for three out of five neonates with abnormal thyroid function test results. Another retrospective cohort study investigated the thyroid function of 140 neonates born after a preconceptional HSG with oil-based contrast, Lipiodol Ultra Fluid ($n = 76$) or water-based contrast, Telebrix Hystero® ($n = 64$). None of the neonates tested positive during the congenital hypothyroidism screening. Furthermore, the volume of contrast used did not influence the thyroid function (median of 9.0 ml of oil-based contrast) (*van Welie et al., 2020*).

Other complications

One case of a tubal rupture, without ill effects, was described. The diagnostic method was not reported (*Witwer et al., 1930*). Additionally, one case report described abdominal pain, like Fitz-Hugh–Curtis syndrome, possibly due to the chemical stimulation of the iodized oil (not further specified) used during an HSG (*Morii et al., 2013*).

HSG performed for non-subfertility indications

The primary intention of this study was to take into account HSGs performed for subfertility. However, in a non-systematic way, the study also identified one case of a massive oil embolism leading to death, published in 1931. A 60-year-old received an HSG with 8 ml Jodipin for postmenopausal blood loss which was suspected for malignancy. A massive oil embolism occurred in the cerebrum, pituitary gland, liver, spleen, kidney and heart, and the patient died within 5 h after the procedure. The use of fluoroscopy screening was not reported. It is likely that no adequate fluoroscopy was performed at the time (*Gajzago, 1931*).

Furthermore, a case report of a woman falling into a comatose state after an HSG was reported. This woman had had two unsuccessful curettage attempts for termination of pregnancy, after which she received an HSG with Lipiodol Ultra Fluid. The endometrium was injured after the several curettages, and so the contrast could flow directly into the bloodstream, leading to a massive intravasation with oil embolisms. After 81 days she was discharged with slight mental deficit (*Ogihara et al., 1991*).

This study also identified case reports of pulmonary oil embolisms after HSG performed in patients with: tubal ligation ($n = 2$) (*Roblee, 1945*), suspected endometrium carcinoma ($n = 1$) (*Breitländer and Hinrichs, 1941*), abdominal pain ($n = 1$) (*Ingersoll and Robbins, 1947*), uterus myomatosus ($n = 2$) (*Hodge and Price, 1969; Keller, 1943*) and missed abortion ($n = 1$) (*Hinaut et al., 1966*).

DISCUSSION

In this review of articles published from 1928 onwards, including a total of 23,536 HSG with the use of oil-based contrast, the most frequently reported complication of HSG performed for subfertility was intravasation of contrast. This occurred in 2.7% of the HSG with the use of oil-based contrast (31 studies, 95% CI 1.7–3.8), compared with 2.0% with the use of water-based contrast (8 studies, 95% CI 1.2–3.0) derived from cohort studies and RCT. Oil embolisms occurred in 0.1% of the HSG performed in cohort studies and RCT. In all studies, including the case

reports, the percentage of symptomatic oil embolisms was strikingly lower in the group with fluoroscopy guidance during HSG compared with no fluoroscopy guidance (19% versus 79%). With the use of fluoroscopy guidance during HSG, no serious consequences of oil embolisms occurred.

The frequency of infection with the use of oil-based contrast was 0.90% (20 studies, 95% CI 0.47–1.50), compared with 1.9% (four studies, 95% CI 0.27–4.60) with the use of water-based contrast.

One case of non-infection-related mortality after an HSG, most likely due to an anaphylactic reaction, was reported in 1947.

There were 85 reports of oil remnants after an HSG. Half of the cases were diagnosed within 2 weeks of the procedure. Furthermore, there were 41 reports of lipogranuloma formation.

Women with subclinical hypothyroidism seem more likely to develop hypothyroidism after an HSG with oil-based contrast (35.7% versus 0–2.2% in euthyroid women), however this is based on only 28 and 202 women, respectively (*Kaneshige et al., 2015; Mekaru et al., 2008; So et al., 2017*). Results on the effect on thyroid function of the offspring are contradictory; a Japanese study showed abnormal congenital thyroid screening in 2.4% whereas a Dutch study did not show any abnormalities (*Satoh et al., 2015; van Welie et al., 2020*).

This is the first systematic review on the safety of HSG with oil-based contrast that includes all study types. Another strength of this systematic review is that no restriction on language or publication date was applied.

However, the systematic review has limitations. First, the quality of the included studies was moderate to low. This is attributable to the design and the publication year of the included studies. In most of the studies the primary outcome was pregnancy-related. Complications were often reported as secondary outcomes.

Second, the development of fluoroscopy guidance during HSG has helped clinicians to diagnose intravasation and oil embolisms, leading to timely

termination of the HSG procedure. This development is suggested as the reason for the increase in reported cases of intravasation and oil embolisms, however as mentioned previously, the percentage of symptomatic oil embolisms has therefore drastically decreased.

Oil embolisms, also known as fat embolisms, have not only been reported in the gynaecological literature. Bone marrow fat embolisms occur in 11–19% of trauma or orthopaedic surgery patients (Mellor and Soni, 2001). Fat embolisms may cause a fat embolism syndrome, with clinical symptoms varying from right heart failure and cardiovascular collapse to hypoxemia, pyrexia, petechial rash and neurological symptoms (Mellor and Soni, 2001). When reaching the lungs, the fatty substance mixes with the locally secreted lipase. Free fatty acids are released, causing inflammation to the pulmonary microvasculature and leading to a shock lung-like or acute respiratory distress syndrome-like syndrome (Duran et al., 2018). Suggested treatment is mainly supportive. Corticosteroids are proposed for their possible beneficial effect on the pulmonary capillary membrane, preventing pulmonary oedema (Mellor and Soni, 2001). The pathogenesis of oil embolisms after the use of oil-based contrast could be similar to that described after a bone marrow fat embolism, however, in the latter case it concerns autologous tissue, while in the case of the use of oil-based contrast it concerns foreign material. In the four cases with severe complications of oil embolisms that are summarized in this review, one case was treated with corticosteroids (Charawanamuttu et al., 1973), but in the other cases only supportive measures were reported.

In this systematic review of HSGs with oil-based contrast for subfertility, four cases of infection-related mortality were identified. It should be noted that these cases were all in the 1940s, when penicillin had been recently introduced and the treatment for infection was completely different from current practice (Bud, 2007). There are also reports in the literature of infection-related mortality following HSG with the use of water-based contrast (Lachmann, 1944). With the increased use and improvements of (prophylactic and therapeutic) antibiotics, the course of these infections has become less severe. The frequency of

acute pelvic inflammatory disease after HSG is nowadays 0.5% with antibiotic prophylaxis and 1.4% without prophylaxis (Li et al., 2018).

There were more than twice the number of reports on oil remnants ($n = 85$) than lipogranuloma formation ($n = 41$) after HSG with the use of oil-based contrast. Lipogranuloma is a pathological diagnosis and may be missed if oil remnants are not sent for pathological examination. Lipogranuloma may result in adhesion formation (Grosskinsky et al., 1994).

After iodine exposure, there is an excess of iodine transportation into the thyroid gland. Through negative feedback, this causes a transient decrease in the synthesis of thyroid hormone, potentially leading to the development of subclinical hypothyroidism. The level of thyroid hormone production will normally be restored within 24–48 h. However, patients with underlying thyroid abnormalities may be unable to escape from this so-called acute Wolff–Chaikoff effect and therefore acquire an iodine-induced (transient) overt hypothyroidism (Wolff and Chaikoff, 1948). This is in line with the results of the cohort study by Mekaru et al. (2008), which showed that 35.7% of women with a subclinical hypothyroidism develop overt hypothyroidism after an HSG with oil-based contrast, compared with 0–2.2% of euthyroid women (Kaneshige et al., 2015; Mekaru et al., 2008). Iodine-induced (transient) hyperthyroidism can also occur in susceptible patients due to activation of quiescent nodules (Wolff and Chaikoff, 1948). This was shown in a case report of a woman with Graves' disease, who developed hyperthyroidism after an HSG (Ishizuki et al., 1992).

Five out of eight studies included in this review, on maternal thyroid dysfunction after HSG, were performed in Japan. The effect of iodinated contrast on the thyroidal gland may vary between Japanese and Caucasian women, possibly because of a different background risk (i.e. iodine-rich diet). The consumption of iodine-rich foods by mothers in Japan has been shown to lead to neonatal hypothyroidism (Nishiyama et al., 2004). This may be reflected in the overall risk for congenital hypothyroidism, which is 0.7% in Japan compared with 0.04% in the Netherlands (Tokyo Health Service Association, 2010; Verkerk et al., 2014). Data on Asian women suggest that

neonatal thyroid dysfunction after HSG is related to the amount of oil-based contrast used during the procedure, although volume of contrast was not reported for all procedures (Sato et al., 2015).

It is unclear whether Caucasian women with an underlying thyroid disease are also at risk of developing hypothyroidism after an HSG with oil-based contrast. Until further studies have been performed, it is suggested that women with overt thyroid disease should not receive an HSG with oil-based contrast. In current practice, routine thyroid screening for women with subfertility varies. According to the NICE guidelines thyroid screening is not recommended as routine measurement in asymptomatic women presenting with subfertility (NICE, 2017). However, the ACOG committee opinion on fertility work-up does recommend routine thyroid testing for all subfertile women (ACOG, 2019). Moreover, the 2017 American Thyroid Association guidelines for the diagnosis and management of thyroid disease during pregnancy and the post-partum period advises maintaining serum TSH concentrations below 2.5 mIU/l pre-conceptually in the subfertility setting (Alexander et al., 2017).

In this systematic review of complications of HSG from 1928 onwards, the most frequently reported complication with oil-based contrast is intravasation, occurring in 2.7%. Only four cases of serious consequences of oil embolisms in subfertile women have been published since 1928. Therefore, safety concerns should not be the reason to deny the use of oil-based contrast for tubal testing in women with unexplained subfertility.

Further studies on the effect of oil-based contrast on maternal and neonatal thyroid function in Caucasian women are suggested. Furthermore, future research should investigate the mechanism of the pregnancy-enhancing effect of oil-based contrast. By gaining knowledge on the mechanism of action, it would be possible to determine which women would benefit most from an HSG with the use of oil-based contrast.

ACKNOWLEDGEMENTS

We would like to thank Mr B de Vries, Clinical Librarian at the Máxima MC

for his assistance in developing the search strategies and his perseverance in retrieving the old manuscripts and Mrs J Dieleman for her statistical assistance. We want to thank our colleagues who helped to translate the non-English articles: Mrs G Bach, Professor JH Barker, Mrs IA Fomichev, Mrs L Jongmans, Dr C Nagata, Dr I Nedelcu, Dr MM Porath, Dr A Romano and Dr R Wang.

This work was an investigator-initiated study and partly funded by Guerbet, France. Guerbet is the manufacturer of Lipiodol® Ultra Fluid. The funders had no influence in the study design, data collection, the analyses performed or the interpretation of the study data.

REFERENCES

- ACOG. **Infertility Workup for the Women's Health Specialist**. ACOG Committee Opinion. *Obstet. Gynecol.* 2019; 133: 377–384. doi:10.1097/aog.00000000000003272
- Alexander, E.K., Pearce, E.N., Brent, G.A., Brown, R.S., Chen, H., Dosiou, C., Grobman, W.A., Laurberg, P., Lazarus, J.H., Mandel, S.J., Peeters, R.P., Sullivan, S. **2017 Guidelines of the American Thyroid Association for the Diagnosis and Management of Thyroid Disease During Pregnancy and the Postpartum**. *Thyroid.* 2017; 27: 315–389. doi:10.1089/thy.2016.0457
- Alper, M.M., Garner, P.R., Spence, J.E.H., Quarrington, A.M. **Pregnancy rates after hysterosalpingography with oil- and water-soluble contrast media**. *Obstet. Gynecol.* 1986; 68: 6–9
- Aznar, R.R., Rojas, A., Zarco, D.D., Guerrero, N.R. **Intravasation as a complication in hysterosalpingography**. *Ginecol. Obstet. Mex.* 1969; 26: 379–387
- Bang, J. **Complications of hysterosalpingography**. *Acta Obstet. Gynecol. Scand.* 1950; 29: 383–399
- Barqawi, R., Bani-Irshaid, I., Bdor, A.-N. **The effects of contrast media in patients undergoing salpingography on pregnancy rates**. *J. Bahrain Med. Soc.* 2007; 19: 133–136
- Bateman, B.G., Nunley, B.G.Jr, Kitchin, J.D. **Intravasation during hysterosalpingography using oil-base contrast media**. *Fertil. Steril.* 1980; 34: 439–443
- Bergin, J.H.E. **The advantages and disadvantages of salpingography with particular reference to the use of diodone viscous**. *Br. J. Radiol.* 1951; 24: 93–102
- Bersi, S. **Granulomatous salpingitis following hysterosalpingography with 'Lipiodol'**. *Pathologica.* 1977; 69: 307–313
- Binder, I., Olanescu, A., Gusti, B.S. **Pulmonary embolism after hysterosalpingography with lipiodol (Rumanian)**. *Rev. Chir. Oncol. Radiol. O.R.L.Oftalmologie Stomatol.–Ser. Radiol.* 1976; 15: 45–49
- Bohm, W., Seewald, H.J. **Studies on tissue reaction and tolerance in hysterosalpingography**. *Zentralblatt für Gynakologie* 1972; 94: 134–138
- Bonnemain, B., Guerbet, M. **The history of Lipiodol (1901–1994) or How a medication may evolve with the times**. *Rev. Hist. Pharm. (Paris)* 1995; 42: 159–170
- Böttger, H., Fleck, A. **Foreign body reactions after hysterosalpingography with lipid-soluble and water-soluble contrast media for roentgenography**. *Zentralbl. Gynakol.* 1955; 77: 1172–1178
- Breitländer, H., Hinrichs, M. **Lungenembolie nach Hysterosalpingographie mittels Jodipin-reaktionsloser Verlauf**. *Zentralbl. Gynakol.* 1941; 3: 124–129
- Brent, K., Hadden, W.E., Weston-Webb, M., Johnson, N.P. **After the FLUSH trial: a prospective observational study of lipiodol flushing as an innovative treatment for unexplained and endometriosis-related infertility**. *Aust. N. Z. J. Obstet. Gynaecol.* 2006; 46: 293–297
- Brown, W.E., Jennings, A.F., Bradbury, J.T. **The absorption of radiopaque substances used in hysterosalpingography**. *Am. J. Obstet. Gynecol.* 1949; 58: 1041–1053
- Bud, R. **2007 Penicillin: Triumph and Tragedy**. Oxford University Press Oxford. doi:10.1017/s002527300003379
- Buytaert, P., Meulyzer, P. **Is there still a place for hysterosalpingography in the exploration of infertility?** *J. Belge Radiol.* 1977; 60: 339–343
- Cary, W.H. **Note on determination of patency of fallopian tubes by the use of collargol and x-ray shadow**. *Am. J. Obs. Dis. Woman Child* 1914; 69: 462–464
- Charawanamuttu, A.M., Hughes-Nurse, J., Hamlett, J.D. **Retinal embolism after hysterosalpingography**. *Br. J. Ophthalmol.* 1973; 57: 166–169
- Claus, E., Dochez, C. **Pulmonary lipiodol miliaria. Complications of hysterosalpingography and of vascular accidents**. *J. Belge Radiol.* 1966; 49: 18–24
- Coventry, W.A. **Accidental injection of the uteroovarian venous system during lipiodol uterosalpingography**. *Am. J. Obstet. Gynecol.* 1934; 27: 912–913
- Dan, U., Oelsner, G., Gruberg, L., Ezra, D., Menczer, J. **Cerebral embolization and coma after hysterosalpingography with oil-soluble contrast medium**. *Fertil. Steril.* 1990; 53: 939–940
- Dreyer, K., Van, R.J., Mijatovic, V., Goddijn, M., Verhoeve, H.R., Van, R.I., Hoek, A., Bourdrez, P., Nap, A.W., Rijnsaardt-Lukassen, H.G.M., Timmerman, C.C.M., Kaplan, M., Hooker, A.B., Gijsen, A.P., Van, G.R., Van, H.C., Sluijmer, A.V., De, Bruin, J., Smeenk, J.M.J., De, Boer, J., Scheenjes, E., Duijn, A.E.J., Mozes, A., Pelinck, M.J., Traas, M.A.F., Van, H.M., Van, U.G., De, K.C., Van, G.N., Twisk, J.W.R., Hompes, P.G.A., Mol, B.W.J. **Oil-based or water-based contrast for hysterosalpingography in infertile women**. *N. Engl. J. Med.* 2017; 376: 2043–2052. doi:10.1056/NEJMoa1612337
- Drukman, A., Rozin, S. **Uterovenous and uterolympathic intravasation in hysterosalpingography**. *J. Obstet. Gynaecol. (Lahore)* 1951; 58: 73–78
- Duran, H., Cardenas-Camarena, L., Bayter-Marin, J.E., Ramos-Gallardo, G., Robles-Cervantes, J.A. **Microscopic and macroscopic fat embolism: solving the puzzle with case reports**. *Plast. Reconstr. Surg.* 2018; 142: 569e–577e. doi:10.1097/PRS.00000000000004810
- Effkemann, G. **Uterovenöser Reflux bei Hysterosalpingographie**. *Arch. fuer Gynaekologie* 1935; 160: 586–588
- Eisen, D., Goldstein, J. **Lipiodol intravasation during uterosalpingography with pulmonary complications**. *Radiology* 1945; 45: 603–607. doi:10.1148/45.6.603
- Elliott, G.B., Brody, H., Elliott, K.A. **Implications of 'lipoid salpingitis'**. *Fertil. Steril.* 1965; 16: 541–548. doi:10.1016/S0015-0282(16)35653-9
- Fang, F., Bai, Y., Zhang, Y., Faramand, A. **Oil-based versus water-based contrast for hysterosalpingography in infertile women: a systematic review and meta-analysis of randomized controlled trials**. *Fertil. Steril.* 2018; 110: 15–160. doi:10.1016/j.fertnstert.2018.03.021
- Faris, A.M., McMurrey, A. **Uterosalpingography report of a fatality**. *Texas J. Med.* 1947; 42: 592–597
- Feiner, D. **A comparative study of tubal insufflation and Lipiodol injection in sterility**. *Am. J. Obstet. Gynecol.* 1942; 43: 639–652
- Flew, J.D. **Section of Obstetrics and Gynaecology**. *Proc. R. Soc. Med.* 1944; 37: 425

- Fochem, K., Ulm, R. **Studies on the tissue reaction in hysterosalpingographies with water-soluble contrast media.** Fortschr. Geb. Röntgenstr. 1954; 80: 635–638
- Frischkorn, R. **Embolism danger in use of oily contrast media with a study on the problem of contrast media in hysterosalpingography.** Schweiz. Med. Wochenschr. 1958; 88: 1267–1269
- Gajzago, E. **Ein im Anschluss an Hysterographie durch Ölembolie verursachter Todesfall.** Zentralbl. Gynakol. 1931; 55: 543–544
- Geary, W.L., Holland, J.B., Weed, J.C. **Uterosalpingography.** Am. J. Obstet. Gynecol. 1969; 104: 687–692
- Gotoh, M., Yamaguchi, S., Hyodou, H., Oosuga, J., Kamei, Y., Hujij, T. **A case of long-term residual oily contrast agent like as intra-abdominal foreign bodies.** Kanto Soc. Obstet. Gynecol. 2010; 47: 366
- Grant, I.W., Callam, W.D., Davidson, J.K. **Pulmonary oil embolism following hysterosalpingography.** J. Fac. Radiol. Radiol. (Great Britain) 1957; 8: 410–415
- Grosskinsky, C.M., Clark, R.L., Wilson, P.A., Novotny, D.B. **Pelvic granulomata mimicking endometriosis following the administration of oil-based contrast media for hysterosalpingography.** Obstet. Gynecol. 1994; 83: 890–892
- Grossmann, M. **Pulmonary oil embolism.** Br. J. Radiol. 1946; 19: 178–180
- Gunsberger, F. **Case of embolism caused by iodized oil in hysterosalpingography.** Med. Arh. 1958; 12: 49–52
- Heinen, G., Schussler, R. **On the problem of accidental blood vessel filling in hysterosalpingography.** Geburtshilfe Frauenheilkd 1966; 26: 1178–1183
- Hemmeler, G. **Lipidolembolie in Gehirn und Lungen nach Hysterosalpingographie.** Schweiz. Med. Wochenschr. 1938; 25: 717–719
- Hinaut, G., Bonhomme, J., Merlat-Guitard, M., Mignon, M., Morel, B. **Embolie graisseuse provoquée par une hystérogaphie.** J. Fr. Med. Chir. Thorax. 1966; 21: 227–232
- Hirst, J.C. **The technic of intrauterine lipiodol injections in gynecologic diagnosis.** Am. J. Obstet. Gynecol. 1928; 15: 797–799
- Hodge, J., Price, A.H. **The management of massive pulmonary embolism following hysterosalpingography.** J. S. C. Med. Assoc. 1969; 65: 315–319
- Hohlbein, R. **Gefass-influx mit ol-embolie bei hysterosalpinographie.** Zentralbl. Gynakol. 1965; 87: 370–374
- Hoy, D., Brooks, P., Woolf, A., Blyth, F., March, L., Bain, C., Baker, P., Smith, E., Buchbinder, R. **Assessing risk of bias in prevalence studies: modification of an existing tool and evidence of interrater agreement.** J. Clin. Epidemiol. 2012; 65: 934–939. doi:10.1016/j.jclinepi.2011.11.014
- Ingersoll, F.M., Robbins, L.L. **Oil embolism following hysterosalpingography.** Am. J. Obstet. Gynecol. 1947; 53: 307–311
- Ishizuki, Y., Hirooka, Y., Murata, Y., Tanigawa, S. **A case of chronic thyroiditis with transient painful thyroiditis occurring after the administration of lipiodol.** Nippon Naibunpi Gakkai Zasshi 1992; 68: 1089–1095
- Johnson, N.P., Farquhar, C.M., Hadden, W.E., Suckling, J., Yu, Y., Sadler, L. **The FLUSH trial – flushing with lipiodol for unexplained (and endometriosis-related) subfertility by hysterosalpingography: a randomized trial.** Hum. Reprod. 2004; 19: 2043–2051. doi:10.1093/humrep/deh418
- Kaneshige, T., Arata, N., Harada, S., Ohashi, T., Sato, S., Umehara, N., Saito, T., Saito, H., Murashima, A., Sago, H. **Changes in serum iodine concentration, urinary iodine excretion and thyroid function after hysterosalpingography using an oil-soluble iodinated contrast medium (lipiodol).** J. Clin. Endocrinol. Metab. 2015; 100: 469. doi:10.1210/jc.2014-2731
- Karshmer, N., Stein, W. **Oil embolism during hysterosalpingography.** Am. J. Obstet. Gynecol. 1951; 61: 458–460. doi:10.1016/0002-9378(51)90272-4
- Keller, R. **Injections vasculaires accidentelles de lipiodol survenant au cours de l'hysterosalpingographie.** Gynecol. Obstet. (Paris) 1943; 47: 27–41
- Kika, K. **A clinical analysis of the 'angiograms' found in the course of hysterosalpingography with special reference to tuberculosis of the female genitals.** Am. J. Obstet. Gynecol. 1954; 67: 56–63
- Kilroe, J.C., Hellman, A.M. **Entrance of lipiodol into ovarian and other veins during uterography.** Am. J. Obstet. Gynecol. 1933; 25: 152–153
- Kuzavova, N.I. **Intravasation during hysterosalpingography.** Vestn. Rentgenol. Radiol. 1964; 39: 51–54
- La Sala, G., Ghirardini, G., Valli, F., Margini, F. **Intravasation during hysterosalpingography using low viscosity oil base contrast media.** Clin. Exp. Obstet. Gynecol. 1982; 9: 257–259
- Lachmann, A. **Et Dodsfall efter Hysterosalpingografi.** Nord. Med. 1944; 22: 929–931
- Lau, H.U. **Accidental demonstration of the vessels in hysterosalpingography.** Zentralbl. Gynakol. 1969; 91: 273–277
- Levinson, J.M. **Pulmonary oil embolism following hysterosalpingography.** Fertil. Steril. 1963; 14: 21–27
- Li, H.-M., Sung, F.-C., Li, S.-C., Huang, Y.-K., Chang, Y., Chang, C.-C., Huang, S.-J., Lin, C.-L., Kao, C.-H. **The effect of antibiotic prophylaxis for acute pelvic inflammatory disease after hysterosalpingography: a retrospective cohort study.** Curr. Med. Res. Opin. 2018; 34: 1271–1276. doi:10.1080/03007995.2017.1417243
- Li, R., Liu, Y., Ma, L., Qiu, L., Han, J. **Excessive exposure to iodine in pregnancy merits attention: A pilot follow-up study.** Int. J. Gynecol. Obstet. 2018; 143: 175–176
- Lin, Y.Y., Tsou, S.H. **The escape of Lipiodol into the utero-ovarian venous system in hysterosalpingography: with special emphasis on the pulmonary complications.** Chinese Med. J. 1935; 49: 1241–1250
- Lindequist, S., Justesen, P., Larsen, C., Rasmussen, F. **Diagnostic quality and complications of hysterosalpingography: Oil- versus water-soluble contrast media – a randomized prospective study.** Radiology 1991; 179: 69–74
- Lindequist, S., Rasmussen, F., Larsen, C. **Use of iotrolan versus ethiodized poppy-seed oil in hysterosalpingography.** Radiology 1994; 191: 513–517
- Liu, L.-X., Zhao, J.-H., Zhang, G.-F. **Comparison of iodized oil with soluble iodized agents in hysterosalpingography and the evaluation of modified hysterosalpingography.** J. Interv. Radiol. 2010; 19: 574–577
- Ma, G., Mao, R., Zhai, H. **Hyperthyroidism secondary to hysterosalpingography: an extremely rare complication: a case report.** Medicine (Baltimore) 2016; 95: e5588. doi:10.1097/MD.0000000000005588
- Mackey, R.A., Glass, R.H., Olson, L.E., Vaidya, R. **Pregnancy following hysterosalpingography with oil and water soluble dye.** Fertil. Steril. 1971; 22: 504–507
- Madsen, V. 1942. **Kliniske studier over hyaterosalpingografi** 48.
- Malter, I.J., Fox, R.M. **Prolonged oviduct retention of iodized contrast medium.** Obstet. Gynecol. 1972; 40: 221–224
- Meaker, S.R. **Accidental injection of iodized oil into uterine veins.** Am. J. Obstet. Gynecol. 1934; 28: 568–571
- Mekaru, K., Kamiyama, S., Masamoto, H., Sakumoto, K., Aoki, Y. **Thyroid function after hysterosalpingography using an oil-soluble iodinated contrast medium.** Gynecol. Endocrinol. 2008; 24: 498–501. doi:10.1080/09513590802246364
- Mellor, A., Soni, N. **Fat embolism.** Anaesthesia 2001; 56: 145–154
- Miyazaki, Y., Yamamoto, T., Hyakudomi, R., Taniura, T., Hirayama, T., Takai, K., Hirahara, N., Tajima, Y. **Case of inflammatory granuloma in inguinal hernia sac after hysterosalpingography with oily contrast medium.** Int. J. Surg. Case Rep. 2020; 72: 215–218. doi:10.1016/j.ijscr.2020.05.084
- Moher, D., Liberati, A., Tetzlaff, J., Altman, D.G., Altman, D., Antes, G., Atkins, D., Barbour, V., Barrowman, N., Berlin, J.A., Clark, J., Clarke, M., Cook, D., D'Amico, R., Deeks, J.J., Devereaux, P.J., Dickersin, K., Egger, M., Ernst, E., Gotzsche, P.C., Grimshaw, J., Guyatt, G., Higgins, J., Ioannidis, J.P.A., Kleijnen, J., Lang, T., Magrini, N., McNamee, D., Moja, L., Mulrow, C., Napoli, M., Oxman, A., Pham, B., Rennie, D., Sampson, M., Schulz, K.F., Shekelle, P.G., Tovey, D., Tugwell, P. **Preferred Reporting Items for Systematic Reviews and Meta-Analyses: The PRISMA Statement.** PLoS Med. 2009; 6:e1000097. doi:10.1371/journal.pmed.1000097
- Morii, K., Yamamoto, T., Kishida, H., Okushin, H. **Fitz-Hugh–Curtis syndrome-like findings: chemical stimulation by the contrast agent.** Intern. Med. 2013; 52: 2587–2588. doi:10.2169/internalmedicine.52.1173
- National Institute for Health and Care Excellence (NICE). 2017 **Fertility problems: assessment and treatment.** <https://www.nice.org.uk/guidance/cg156>
- Netter, A., Weill-Fage, J.C. **Accidental injection of lipiodol into the paravertebral lymphatics, with a digression on certain lumbo-sacral pains in women.** Bull. Mem. Soc. Med. Hop. Paris. 1950; 6: 91
- Nielsen, P.H. **Injuries caused by hysterosalpingography.** Acta Obstet. Gynecol. Scand. 1946; 26: 565–597
- Nishiyama, S., Miki, T., Okada, T., Nakamura, K., Kotani, T., Hishinuma, A. **Transient hypothyroidism or persistent hyperthyrotropinemia in neonates born to mothers with excessive iodine intake.** Thyroid. 2004; 14: 1077–1083. doi:10.1089/thy.2004.14.1077
- Nordio, A. **Quadri radiologici rari di isterografia. Liquido opaco nei vasi uterini.** Atti della Soc. Ital. di Ostet. e Ginecol. 1938; 34: 565–567
- Norris, S. **The hysteroqram in study of sterility.** Can. Med. Assoc. J. 1956; 75: 1016–1020

- Novak, J. **Salpingographie oder Tubendurchblasung?** Zentralbl. Gynakol. 1930; 54: 3013–3017
- Nugent, D., Watson, A.J., Killick, S.R., Balen, A.H., Rutherford, A.J. **A randomized controlled trial of tubal flushing with lipiodol for unexplained infertility.** Fertil. Steril. 2002; 77: 173–175. doi:10.1016/S0015-0282%2801%2902925-9
- Nunley, W.C., Bateman, B.G., Kitchin, J.D.III, Pope, T.L. **Intravasation during hysterosalpingography using oil-base contrast medium – a second look.** Obstet. Gynecol. 1987; 70: 309–312
- Ogihara, T., Miyao, H., Katoh, H., Ikenaga, H., Michikawa, N., Ohkubo, N., Kasahara, M., Iyori, S. **Adverse reactions to lipiodol ultra fluid: report of an accidental case.** Keio J. Med. 1991; 40: 94–96
- Omoto, A., Kurimoto, C., Minagawa, M., Shozu, M. **A case of fetal goiter that resolved spontaneously after birth.** J. Clin. Endocrinol. Metab. 2013; 98: 3910–3911. doi:10.1210/jc.2013-1066
- Palmer, A. **Ethiodol hysterosalpingography for the treatment of infertility.** Fertil. Steril. 1960; 11: 311–315. doi:10.1016/s0015-0282(16)33788-8
- Pear, B.L., Boyden, F.M. **Intraperitoneal lipid granuloma.** Radiology 1967; 89: 47–51
- Piatt, A.D. **Intravasation of lipiodol during uterosalpingography.** Ohio State Med. J. 1947; 43: 821–824
- Porcher, M.P. **Un incident de salpingographie.** Bull. Mem. la Soc. d'Electroradiologie Medicale Fr. 1935; 23: 146–147
- Pujol y Brull, A., Vanrell, J. **Carulla Riera, V. L'injection accidentelle du systeme veineux utero-ovarien au cours de l'hystérogographie sur le vivant.** J. Radiol. d'electrologie 1929; 13: 38–44
- Rasmussen, F., Justesen, P., Nielsen, D.T. **Therapeutic value of hysterosalpingography with lipiodol ultra fluid.** Acta Radiol. 1987; 28: 319–322
- Riche, V., Fayot, G. **Le lipiodiagnostic en gynécologie.** Gynecol. Obstet. (Paris) 1931; 24: 540–542
- Ries, E. **Effect of lipiodol injection on the tubes.** Am. J. Obstet. Gynecol. 1929; 17: 728–730
- Rindfleisch, W. **Darstellung des cavum uteri.** Berliner Klin. Wochenschrift 1910; 47: 780–781
- Robins, S., Shapira, A., 1951. **Uterotubography.** 715–754
- Roblee, M.A. **Lipiodol pulmonary emboli following hysterosalpingography.** South. Med. J. 1945; 38: 89–94
- Roest, I., van Welie, N., Mijatovic, V., Dreyer, K., Bongers, M., Koks, C., Mol, B.W. **Complications after hysterosalpingography with oil- or water-based contrast: results of a nationwide survey.** Hum. Reprod. Open 2020; 1: 2020. doi:10.1093/hropen/hoz045
- Rubin, I.C. **Diagnostic use of intra-uterine iodized oil injection combined with the X-rays, as compared to peruterine CO₂ insufflations.** Radiology 1928; 11: 115–125
- Rutherford, R.N. **The therapeutic value of repetitive Lipiodal tubal insufflations.** West. J. Surgery, Obstet. Gynecol. 1948; 56: 145–154
- Sappey, P., Fabre, H., Jouffrey, A. **Accidental vascular injection of lipiodol in the course of hysterosalpingography.** Gynecol. Obstet. (Paris) 1952; 51: 298–300
- Sasaki, Y., Kikuchi, A., Murai, M., Kanasugi, T., Isurugi, C., Oyama, R., Sugiyama, T. **Fetal goiter associated with preconception hysterosalpingography using an oil-soluble iodinated contrast medium.** Ultrasound Obstet. Gynecol. 2017; 49: 275–276. doi:10.1002/uog.15902
- Satoh, M., Aso, K., Katagiri, Y. **Thyroid dysfunction in neonates born to mothers who have undergone hysterosalpingography involving an oil-soluble iodinated contrast medium.** Horm. Res. Paediatr. 2015; 84: 370–375. doi:10.1159/000439381
- Schaffer, B. **Post-hysterosalpingographical giant-cell granuloma of the fallopian tubes.** Obstet. Gynecol. Lat. Am. 1954; 12: 562–565
- Schultze, G.K.F. **Schädigungen und Gefahren bei der Hysterosalpingographie.** Zeitschrift für Geburtshilfe und Gynaekologie 1932; 101: 413–436
- Schutte, J.M., Oonk, M.H., van der Ploeg, J.M. **Diagnosis image (258). A women with a 'bullet' in the abdomen.** Ned. Tijdschr. Geneesk. 2006; 150: 143
- Schwabe, M.G., Shapiro, S.S., Haning, R.V. **Hysterosalpingography with oil contrast medium enhances fertility in patients with infertility of unknown etiology.** Fertil. Steril. 1983; 40: 604–606
- Shapiro, J.H., Rubinstein, B., Jacobson, H.G., Popei, H.M. **Pulmonary oil embolism: a complication of hysterosalpingography.** Am. J. Roentgenology, Radium Ther. Nucl. Med. 1957; 77: 1055–1058
- Simescu, M., Varcui, M., Nicolaescu, E., Gnat, D., Podoba, J., Mihaescu, M., Delange, F. **Iodized oil as a complement to iodized salt in schoolchildren in endemic goiter in Romania.** Horm. Res. 2002; 58: 78–82
- Slater, S., Paz-Carranza, J., Solomons, E., Perlmutter, M. **Effect of hysterosalpingography on assay of thyroid function.** Fertil. Steril. 1959; 10: 144–149
- So, S., Yamaguchi, W., Tajima, H., Nakayama, T., Tamura, N., Kanayama, N., Tawara, F. **The effect of oil and water-soluble contrast medium in hysterosalpingography on thyroid function.** Gynecol. Endocrinol. 2017; 33: 682–685. doi:10.1080/09513590.2017.1307960
- Solal, R. **Injection accidentelle de la veine iliaque au cours d'une hysterosalpingographie. Soc. d'obstetrique.** Gynecol. 1932; 21: 725–731
- Soules, M.R., Spadoni, L.R. **Oil versus aqueous media for hysterosalpingography: A continuing debate based on many opinions and few facts.** Fertil. Steril. 1982; 38: 1–11
- Steiner, A.Z., Meyer, W.R., Clark, R.L., Hartmann, K.E. **Oil-soluble contrast during hysterosalpingography in women with proven tubal patency.** Obstet. Gynecol. 2003; 101: 109–113. doi:10.1016/S0029-7844%2802%2902390-6
- Stoll, P., Zeitz, H. **Injuries caused by contrast media after hysterosalpingography with iodipin; histologic examination of 33 excised tubes.** Dtsch. Med. Wochenschr. 1956; 81: 1557–1560
- Takeyama, K., Ishikawa, R., Nakayama, K., Suzuki, T. **Intraperitoneal residual contrast agent from hysterosalpingography detected following cesarean section.** Tokai J. Exp. Clin. Med. 2014; 39: 69–71
- Tan, Y., Zheng, S., Lei, W., Wang, F., Jiang, S., Zeng, T., Zhou, B., Hong, F. **Ethiodized poppyseed oil versus ioversol for image quality and adverse events in hysterosalpingography: a prospective cohort study.** BMC Med. Imaging 2019; 19: 50. doi:10.1186/s12880-019-0346-0
- Tokyo Health Service Association: Activity Report 2010; 39: 133.
- Ueda, M., Koshiyama, M., Sato, Y. **Prophylactic corticosteroids in pulmonary oil embolism after hysterosalpingography.** J. Obstet. Gynaecol. (Lahore) 2016; 36: 137–138. doi:10.3109/01443615.2015.1041892
- Uzun, O., Findik, S., Danaci, M., Katar, D., Erkan, L. **Pulmonary and cerebral oil embolism after hysterosalpingography with oil soluble contrast medium.** Respirology 2004; 9: 134–136. doi:10.1111/j.1440-1843.2003.00524.x
- van den Boogaard, E., Vissenberg, R., Land, J.A., van Wely, M., van der Post, J.A., Goddijn, M., Bisschop, P.H. **Significance of (sub) clinical thyroid dysfunction and thyroid autoimmunity before conception and in early pregnancy: a systematic review.** Hum. Reprod. Update 2011; 17: 605–619. doi:10.1093/humupd/dmr024
- van Welie, N., Roest, I., Portela, M., van Rijswijk, J., Koks, C., Lambalk, C.B., Dreyer, K., Mol, B.W.J., Finken, M.J.J., Mijatovic, V. **Thyroid function in neonates conceived after hysterosalpingography with iodinated contrast.** Hum. Reprod. 2020; 35: 1159–1167. doi:10.1093/humrep/deaa049
- Vara, P. **Venograms found in connection with hysterosalpingography.** Ann. Chir. Gynaecol. Fenn. 1950; 39: 228–238.
- Verkerk, P.H., van Trotsenburg, A.S., Hoorweg-Nijman, J.J., Oostdijk, W., van Tijn, D.A., Kempers, M.J., van den Akker, E.L., Loeber, J.G., Elvers, L.H., Vulsma, T. **Neonatal screening for congenital hypothyroidism: more than 30 years of experience in the Netherlands.** Ned. Tijdschr. Geneesk. 2014; 158: A6564
- Volk, W. **Leistung und Gefahren der Hysterosalpingographie.** Zeitschrift für Geburtshilfe und Gynaekologie 1936; 113: 339–372
- Wang, R., van Welie, N., van Rijswijk, J., Johnson, N.P., Norman, R.J., Dreyer, K., Mijatovic, V., Mol, B.W. **The effectiveness of tubal flushing with different contrast media on fertility outcomes: a systematic review and network meta-analysis.** Ultrasound Obstet. Gynecol. 2019; 54: 172–181. doi:10.1002/uog.20238
- Weise, W., Buttner, H.H., Echtermeyer, H. **Fourteen-year-old contrast media deposits in both Fallopian tubes following hysterosalpingography.** Zentralbl. Gynakol. 1973; 95: 457–462
- Weitzner, G. **Entrance of iodized oil into the venous circulatory system during uterography.** J. Am. Med. Assoc. 1935; 104: 545–546
- Werner, H. **On the problem of harmfulness of the contrast oil in hysterosalpingography.** Zentralbl. Gynakol. 1952; 74: 1952–1954
- Williams, E. **Venous intravasation during uterosalpingography.** Br. J. Obstet. Gynaecol. 1944; 17: 13–17. doi:10.1148/53.3.410
- Witwer, E.R., Cushman, H.P., Leucutia, T. **The present status of hysterosalpingography.** Am. J. Roentgenol. Radium Ther. 1930; 23: 125–159
- Wolff, J., Chaikoff, I.L. **Plasma inorganic iodide as a homeostatic regulator of thyroid function.** J. Biol. Chem. 1948; 174: 555–564
- Woltz, J.H., Bradford, W.Z., Bradford, W.B., McCoy, J.B. **Complications of hysterosalpingography.** Am. J. Obstet. Gynecol. 1958; 76: 736–741

Wong, A.I.H., Wu, C., Chien, M.H **The escape of lipiodol into the utero-ovarian venous system in hystero-salpingography.** Chin. Med. J. (Engl). 1932; 46: 162–167

Yamazaki, T., Hyodo, M., Takelshi, N. **A case of intra-amniotic levothyroxine treatment for fetal goiter after preconceptual**

hysterosalpingography using an oil-soluble iodinated contrast medium. J. Obstet. Gynaecol. Res. 2019; 45: 1703

Zachariae, F. 1955 **Venous and Lymphatic Intravasation in Hysterosalpingography.** doi:10.3109/00016345509158073

Zacharin, D. **Accidents in pyelography and hysterosalpingography: the venous escape of radiographic contrast media.** Med. J. Aust. 1933; 2: 449–450

Received 27 October 2020; received in revised form 17 February 2021; accepted 16 March 2021.