



LJMU Research Online

Thompson, J, Power, R, Mercieca-Spiteri, B, Magnussen, J, Pardey, M, Buck, LT, Stock, J, McLaughlin, R, Stoddart, S and Malone, C

Analysis of periosteal lesions from commingled human remains at the Xagħra Circle hypogeum reveals the first case of probable scurvy from Neolithic Malta

<http://researchonline.ljmu.ac.uk/id/eprint/15458/>

Article

Citation (please note it is advisable to refer to the publisher's version if you intend to cite from this work)

Thompson, J, Power, R, Mercieca-Spiteri, B, Magnussen, J, Pardey, M, Buck, LT, Stock, J, McLaughlin, R, Stoddart, S and Malone, C Analysis of periosteal lesions from commingled human remains at the Xagħra Circle hypogeum reveals the first case of probable scurvy from Neolithic Malta.

LJMU has developed [LJMU Research Online](http://researchonline.ljmu.ac.uk) for users to access the research output of the University more effectively. Copyright © and Moral Rights for the papers on this site are retained by the individual authors and/or other copyright owners. Users may download and/or print one copy of any article(s) in LJMU Research Online to facilitate their private study or for non-commercial research. You may not engage in further distribution of the material or use it for any profit-making activities or any commercial gain.

The version presented here may differ from the published version or from the version of the record. Please see the repository URL above for details on accessing the published version and note that access may require a subscription.

For more information please contact researchonline@ljmu.ac.uk

<http://researchonline.ljmu.ac.uk/>

Thompson Jess (Orcid ID: 0000-0002-9389-0545)

Analysis of periosteal lesions from commingled human remains at the Xaghra Circle hypogeum reveals the first case of probable scurvy from Neolithic Malta

Jess E. Thompson ^a	jet71@cam.ac.uk ORCID: 0000-0002-9389-0545
Ronika K. Power ^{a,b}	ronika.power@mq.edu.au ORCID: 0000-0002-1092-8131
Bernardette Mercieca-Spiteri ^c	bernardette.mercieca@gov.mt
John S. Magnussen ^d	john.magnussen@mq.edu.au ORCID: 0000-0002-4422-276X
Margery Pardey ^d	Margery.pardey@mq.edu.au ORCID: 0000-0002-5675-7606
Laura T. Buck ^{a,e}	l.buck@ljmu.ac.uk ORCID: 0000-0002-1768-9049
Jay T. Stock ^{f,g}	jstock8@uwo.ca ORCID: 0000-0003-0147-8631
T. Rowan McLaughlin ^{h,i}	r.mclaughlin@qub.ac.uk ORCID: 0000-0003-4923-1339
Simon Stoddart ^a	ss16@cam.ac.uk ORCID: 0000-0002-5480-7075
Caroline Malone ^h	c.malone@qub.ac.uk: 0000-0002-7710-0013

^a McDonald Institute for Archaeological Research, University of Cambridge, UK

^b Department of History and Archaeology, Macquarie University, Australia

^c Superintendence of Cultural Heritage, Malta

^d Department of Clinical Medicine, Faculty of Medicine, Health and Human Sciences, Macquarie University, Australia

^e School of Biological and Environmental Sciences, Liverpool John Moores University, UK

^f Department of Anthropology, Western University, Canada

^g Department of Archaeology, Max Planck Institute for the Science of Human History, Jena, Germany

^h School of Natural and Built Environment, Queen's University Belfast, Northern Ireland

ⁱ The British Museum, London, UK

Corresponding author email: jet71@cam.ac.uk

Keywords:

Micro-CT; periosteal lesions; commingled remains; scurvy; Neolithic; Mediterranean; palaeopathology; vitamin C deficiency

Running Title: First case of probable scurvy from Neolithic Malta

Research Highlights

- This study integrates macroscopic analysis with micro-CT imaging to aid differential diagnosis of periosteal lesions in an assemblage of commingled human remains.
- The elements likely derive from one young child who presents lesions which are suggestive and diagnostic of scurvy, possibly co-morbid with iron-deficiency anaemia and rickets.
- This is the first case of probable scurvy identified from a Neolithic context on the Maltese islands.

This article has been accepted for publication and undergone full peer review but has not been through the copyediting, typesetting, pagination and proofreading process which may lead to differences between this version and the Version of Record. Please cite this article as doi: 10.1002/oa.3040

Abstract

Objectives

Palaeopathological analysis is key for characterising population health at the individual level and across large assemblages but is rarely exploited to unite the remains of disarticulated individuals. This study explores the potential for individual identification through differential diagnosis of periosteal lesions in a commingled deposit, both to ascertain the number of individuals represented and provide a differential diagnosis.

Materials and Methods

The late Neolithic Xagħra Circle hypogeum on Gozo contains the remains of more than 800 individuals, most of which were transformed to a collective disarticulated assemblage. Across the excavated population, pathological observations are strikingly low. In one specific 1x1 m area in a single stratigraphic context, fragmented and disarticulated cranial and post-cranial non-adult bones were identified that displayed periosteal new bone formation. To aid differential diagnosis, macroscopic analysis, taphonomic analysis, and micro-CT (μ CT) imaging were integrated.

Results

This approach, when combined with osteobiographical analyses, reveals that the elements most likely derive from one individual, a young child, who presents a probable case of scurvy. The potential for micronutrient co-morbidities are also explored, but without further microscopic study it cannot be determined if this individual also experienced iron-deficiency anaemia and/or rickets.

Discussion

In the context of the Mediterranean and Europe in later prehistory, reported cases of scurvy are currently low and often reveal periods of environmental instability and resource insufficiency. Our finding of non-adult scurvy in late 3rd millennium BC Malta contributes to a developing picture of an increasingly unstable palaeoenvironment and declining population health at this time, although it may also indicate an individual case of poor childhood health within this broader context.

1. Introduction

Despite their ubiquitous presence in skeletal collections, differential diagnosis of periosteal lesions is especially challenging because of their wide range of potential aetiologies (Ortner 2003, p. 206; Weston, 2012). In deposits of commingled remains, differential diagnosis is limited by our inability to recognise discrete individuals across which pathogenic processes can be traced. Typically, only uncommon or more severe pathological lesions are likely to yield a diagnosis and lead to individual identification (e.g. Cunha, 2006). Within large assemblages of human remains, palaeopathological analysis is commonly used to characterise population health; only rarely have pathological lesions provided the opportunity to unite the remains of disarticulated individuals (González-Reimers et al., 2015; Ortner, 2003). Here, we assess periosteal lesions from a range of disarticulated and fragmented bones found within one specific 1x1 m area in one archaeological context at the collective deposition site of the Xagħra Circle (Gozo). The high number of non-adult elements displaying periosteal lesions within this area allows us to explore the potential of macroscopic and microscopic analysis of pathological lesions to produce differential diagnoses which constrain the number of identifiable individuals.

The human remains from the Xagħra Circle hypogeum, dating to the late Neolithic ‘Temple Period’ of Maltese prehistory (3800–2200 cal BC), have recently undergone detailed re-analysis, including aDNA, dental anthropology and modification, isotopes ($\delta^{15}\text{N}$, $\delta^{13}\text{C}$, $\delta^{18}\text{O}/^{16}\text{O}$, $\delta^{87}\text{Sr}/^{86}\text{Sr}$), funerary taphonomy, long bone cross-sectional geometry, and palaeopathology (Stoddart et al. in press). The complete assemblage of more than 200,000 bone fragments was visually examined (by RKP and BMS) to identify all examples of severe palaeopathological lesions and trauma (Mercieca-Spiteri et al. in press). Within the full assemblage, periosteal lesions were markedly low, but a notable concentration occurred in one archaeological context (960), dated toward the end of the site’s use (Power et al. in press a). From this context, 6 skeletal elements presenting periosteal lesions were selected for detailed analysis due to their deposition within a discrete 1x1 m area. We employed macroscopic observation, taphonomic analysis and μCT imaging to aid differential diagnosis. This approach demonstrates the significant role of palaeopathological analysis in the study of commingled assemblages.

1.1 Archaeological context of the Xaghra Circle hypogeum

The late Neolithic period on the Maltese islands (3800–2200 cal BC) is commonly known as the ‘Temple Period’ because of the construction of large monumental buildings which hosted communal gatherings and feasts (Barratt, Malone, McLaughlin, & Parkinson, 2020). Throughout this time, collective deposition was practised in rock-cut tombs, caves and hypogea, with the scale of deposition increasing from 2900 cal BC (Malone et al., 2019). The Xaghra Circle hypogeum (Figure 1a) comprises a series of interconnecting caves and niches used for complex multi-stage funerary rituals (Malone et al., 2009). Radiocarbon dating has revealed that deposition of the dead peaked between 2600–2500 cal BC and tapered off by 2300 cal BC (Malone et al., 2019). All human bone was excavated in 1x1 m grid squares and planned to scale at each level (usually 10 cm depth), providing high resolution spatial data on the *in situ* position of many of the skeletal remains (Malone et al., 2009). Based on the representation of crania, the excavated remains produced an estimate of 822 deposited individuals (Stoddart et al., 2009a, p. 319). Given that the hypogeum is not fully excavated, and the process of successive deposition has suppressed the identifiable minimum number of individuals (Robb 2016), the original number of individuals deposited could have been substantially larger. To our knowledge, the Xaghra Circle is one of the largest and longest used Neolithic burial sites in Europe and is of international importance.

Visitors to the hypogeum descended first into the central area of the West Cave referred to as the ‘Shrine’. The Shrine area contained some primary interments, and was furnished with megalithic shelving (possibly displaying crania) and screens (Malone et al., 2019; Stoddart, Malone, Mason, Trump, & Trump, 2009b; Thompson et al., 2020). Later deposits in the Shrine in contexts (960) and (1206) are characterised by predominantly disarticulated remains (Stoddart et al. 2009b, pp. 145–9) and small bones are under-represented, indicating a variety of depositional modes, including disturbed primary interments, the clustering of crania, and selective removal of bone (Thompson 2020).

The original analysis of the excavated assemblage noted a low prevalence of pathological lesions (Stoddart et al., 2009a), suggesting that the majority of the interred population were more likely to have died from acute conditions (Power et al., in press a). The highest incidences of pathological lesions were observed in contexts (783) and (960), formed during the Late use phase of the site (Stoddart et al., 2009a). Recent analyses reveal increased evidence for enamel hypoplasia between 2550–2500 cal BC (Power et al., in press b), contemporary with these

contexts and concomitant with dietary and subsistence practice changes (McLaughlin et al., 2020). Increased attention has recently been paid to evidence for osteoporosis in the Circle population, including vertebral crush fractures (Power et al., in press b). These indicators of general nutritional and environmental stress, coalescing several centuries prior to the end of the site's use, provide the social and physiological context under which the elements considered below are interpreted.

2. Materials and Methods

2.1 Remains presenting periosteal lesions

Within the Shrine area, context (960) contained almost 12,000 fragments of human bone, and only one articulated skeleton remained undisturbed following their deposition (Stoddart et al. 2009b, 149). This context is dated between 2500–2400 cal BC, although some remains were residual and dated as early as 2850 cal BC (Malone et al., 2019). We infer that part of the deposit represents the clearance of remains initially placed much earlier in other areas of the hypogeum. From this context, numerous adult and non-adult bone fragments exhibiting extensive periosteal new bone formation were identified post-excavation. This study concentrates on the non-adult remains excavated from one specific 1x1 m area (Figure 1b).

Periosteal lesions were observed on 10 fragments representing 6 elements (Table 1). In the adjacent 1x1 m area, further bone fragments exhibiting periosteal lesions, deriving from multiple adult individuals, were found (for differential diagnosis, see Power et al., in press a). Most of the non-adult remains are cranial and represent the facial skeleton. It is not possible to directly re-fit the right orbit or left zygoma to the largest portions of the frontal bone, but based on both morphology and depositional location, it is highly probable they derive from one individual. Portions of a right and left rib and ulna are also present. All elements (except the right rib, for which this information is lacking) were assigned the same unit number upon excavation, indicating their close spatial association.

Mandibular dental eruption indicates an age at death of 2 years (± 8 months) (Ubelaker, 1989). This individual corresponds to the age range for which AlQahtani, Hector, & Liversidge (2010) admit a smaller available sample size from the reference material used to develop their dental eruption chart (6 months–2 years). The dental development of this individual is more advanced than that represented by the midpoint age 1.5 years, yet the apices of the deciduous anterior dentition cannot be assessed with reference to the midpoint age 2.5 years because of post-mortem loss. Assessed via μ CT, the roots of the deciduous left second molar are $\frac{1}{4}$ developed

(Figure 2a), the deciduous right first molar is erupted with the roots $\frac{3}{4}$ developed, the crown of the permanent right first premolar has completed development (Figure 2b), and the crown of the permanent right first molar is complete (Figure 2c). Almost complete closure of the metopic suture alongside closure of the anterior fontanelle and mandibular symphysis suggests a minimum age of 2–4 years, and the proportions of the zygoma are characteristic of individuals of 2–3 years of age (Scheuer & Black 2000, pp. 108, 124). The morphology of the extant rib shafts demonstrate torsion and suggest the individual was between 1–3 years of age at death (Scheuer and Black 2000, p. 241).

2.2 Macroscopic and micro-CT analysis

The lesions were observed macroscopically and using a hand lens (x10 magnification). Details of the affected element, side, location, and type of lesion were recorded (Buikstra & Ubelaker, 1994; Weston, 2012). The lesions were defined as active when observed to be raised, discoloured, and extensively vascularised (Mann & Hunt, 2012, p. 157). Healed lesions were observed to be more continuous in colour and texture with the surrounding unaffected cortex. The maximum extent of the lesions was measured to the nearest 0.1 mm using digital callipers on flat planes and to the nearest millimetre using a hand tape on irregular surfaces. Post-mortem fragmentation and taphonomic erosion truncated the lesions on all fragments, obfuscating full observation. Brief summaries of the lesions are included below (see Power et al., in press for full macroscopic and radiological descriptions). Given the disarticulated nature of these elements, the often non-specific aetiology of periosteal lesions, and the challenges of distinguishing between normal and pathological periosteal bone deposition in infants and young children (Rittermard et al., 2019), all elements were scanned via micro-computed tomography (μ CT), to enable visualisation of the internal bone microstructure.

These elements were transported from the National Museum of Archaeology, Valletta, Malta (by BMS) with the permission of Heritage Malta and the Superintendence of Cultural Heritage, Malta, to carry out μ CT scanning at the Cambridge Biotomography Centre, University of Cambridge, UK. Scans were taken with a Nikon Metrology XT H 225 ST (by LTB) and have voxel sizes ranging from 0.06 to 0.12 μm^3 (to two decimal places). The resulting scans were processed using 3D Slicer (Fedorov et al., 2012), RadiAnt (Medixant, Promienista, Poland) and AW Server (GE Medical Systems, Milwaukee, USA) at the Macquarie Medical Imaging Unit, Macquarie University Hospital (by MP and JSM). Analysis and differential diagnoses were carried out collaboratively (JSM, RKP and JET).

3. Macroscopic and radiological observations of pathology

Ten fragments representing a minimum of six skeletal elements of at least one young child presented multifocal periosteal lesions (Table 2). There were no observations of fracture, cloaca or sequestra on any fragments, although it cannot be ruled out that such features were present on the elements or fragments which have not been preserved. The similar developmental stage of the non-adult remains, as well as the remarkably consistent presentation of the lesions macroscopically and radiologically, suggests they could derive from a single individual, but this cannot be verified without biomolecular analyses. In the following descriptions, macroporosity is defined as pores >1 mm in diameter, while micropores are <1 mm in diameter.

3.2.1 Frontal bone (FB0039, FB0040) and zygoma (FB0041)

The inner and outer tables of the frontal squama are well-preserved although the condition of the cortex on the left supra-orbital margin deteriorated toward the midline (Figure 3a), and the outer table is irregular and thin in the region of the right supra-orbital margin (Figure 3b). Superior to the frontonasal suture, the outer table of the frontal bone presents a diffuse, poorly demarcated lesion characterised by small radiolucent holes when viewed via μ CT, although only sparse macroporosity is observed macroscopically (Figure 3c), and the trabeculae are in good condition. The appearance of radiolucent holes is referred to as “moth-eaten” in radiological descriptions, describing a true permeative process of bone (Brant & Helms, 2012). Extensive deposits of plaque-like finely woven bone, spicules and microporosity are present on the lateral aspects of the right and left supraorbital margins (Figures 3d-e) and across the surface of the right and left orbital roofs (Figures 3f-g). Micro-CT revealed the greatest degree of spiculation close to, and involving, the frontal sinus. In cross-section, alongside pronounced spiculation, the cortices surrounding the frontal sinus presented similar lesions as described for the outer table: diffuse poorly-demarcated small radiolucent holes, and the trabeculae were eroded (Figure 3h). Extensive lesions across the zygoma comprised dense spiculated bone, occasionally perpendicular to the cortex on the anterior aspect, while the posterior (internal) surface presented diffuse microporosity (Figures 4a-b). Considerable cortical demineralisation is evident via μ CT, but the trabeculae are relatively well-preserved, and the margins of nutrient foramina and vascular channels remain intact.

3.2.2 Mandible (FB0042)

On the mandible, focal areas of reactive bone were present alongside micro- and macro-porosity and associated with cortical bone degradation. Small spiculations are preserved on the anterior aspect of the mandibular corpus, superficial to the alveoli containing the developing permanent canines. Both right and left mandibular angles display periosteal new bone on the buccal and lingual aspects (Figure 4c-g). The lesions are more widespread on the left side, particularly on the buccal aspect. When viewed via μ CT, extensive bone loss on the buccal surface of the right ramus was observed and, on the left ramus, the cortices of the inner and outer table are demineralised and thinned. Both healing and active lesions are present, with periosteal new bone located close to the alveoli on the buccal aspect of the posterior dentition and expressed bilaterally. Most deciduous dentition appears to have been lost post-mortem (lower left incisors, canine and first molar, lower right incisors, canine and second molar), as there is no evidence of alveolar resorption.

3.2.3 Left rib (FB0043) and right rib (FB0044)

Both ribs display healing or healed lesions on the external aspect, with active woven bone on the pleural surfaces. The right rib presents widespread but subtle circumferential spiculated deposits of new bone (Figure 5a). The left rib presents patchy new bone deposition almost circumferentially with involvement of the pleural (Figure 5b) and external surfaces on the medial and lateral ends of the extant portion of the element. Lesions on the pleural surface are spiculated towards the lateral aspect of the extant fragment, with separation in parts between the cortex and the new bone identified via μ CT.

3.2.4 Ulna (FB0045)

Thick deposits of woven bone envelope the full extent of the ulna fragment (maximum length 55.5 mm), which is encircled with radiating spiculations presenting a 'frosted' appearance when observed macroscopically (Figure 5c). On the distal third of the diaphysis, μ CT imaging showed that segments of the periosteal new bone are elevated from the underlying cortex (Figure 5d-f). As a result of taphonomic erosion of the distal metaphysis, the element cannot be assessed for diagnostic radiological features, including Pelkan spurs, Wimberger's ring, metaphyseal white lines ('white line of Frankel') and the Trümmerfeld zone. No healthy cortex remains and there has been significant cortical bone loss. Post-depositional taphonomic processes have eroded most of the trabeculae, although some are preserved toward the distal

portion of the extant diaphysis; as such, the degree of trabecular involvement cannot be characterised.

4. Differential diagnosis

Periosteal new bone forms as a result of numerous processes which stimulate and inflame the periosteum, with diverse aetiologies such as circulatory and haematological disorders, joint, infectious, metabolic and neoplastic diseases, skeletal dysplasias, and trauma (Aufderheide & Rodriguez-Martin, 1998; Mann & Hunt, 2012; Ortner, 2003; Rana et al., 2009; Weston, 2008, 2012). The location, severity, expression and distribution of periosteal lesions may indicate their pathogenesis (Pinheiro, Cunha, Cordeiro, & Vieira, 2004), although Weston (2008; 2009) reports that the morphology of periosteal lesions relates more closely to healing status and chronicity than aetiology. In infants and children, however, new bone formation is an ongoing process as part of normal appositional growth, usually resulting in the deposition of smooth, single layers of bone (Lewis, 2018; Weston, 2012). As the periosteum is loosely attached to the cortex, it is more susceptible to lifting and can remodel more rapidly and aggressively than in adults (Jones, 1998; Rittemard et al., 2019; Shopfner, 1966).

Clinically, periosteal lesions are classified as benign or aggressive based on their appearance (Rana et al., 2009; Richardson, 2001). Similar lesions may be observed across both benign and aggressive cases, but benign processes are generally associated with solid and thick periosteal new bone. Aggressive and rapid new bone formation often presents as spiculated hair-on-end or sunburst deposits of bone perpendicular or angulated to the original cortex. Proliferative lesions may be attributed to inflammatory processes or subperiosteal haematoma (Ortner, 2003, p. 88). Unilateral distribution of lesions often indicates localised processes, such as infection, trauma or tumour, whereas bilateral lesions are more likely to be systemic (Ortner, 2003, pp. 206–7; Rana et al., 2009; Weston, 2012, p. 504).

Of key importance for differential diagnoses are knowledge of the individual's age, sex, and health status (Weston, 2008). Given the age estimate of 2–4 years for all non-adult elements, and the similar presentation of the periosteal lesions, they are considered as representing one young child. The distribution of the lesions, including bilateral involvement of the orbital roofs, supra-orbital margins, and mandibular rami, intrusion into the frontal sinus, as well as the spiculated character of the reactive bone, indicates an infectious, neoplastic or metabolic pathogenesis (Brickley & Ives, 2008; Ortner, 2003; Rana et al., 2009). Intra- or peri-cranial

infection, metastatic neuroblastoma, meningitis, infantile cortical hyperostosis (ICH), iron-deficiency anaemia, leukaemia, tuberculosis, and chronic vitamin (C and D) deficiencies are all considerations for differential diagnosis. Their diagnostic features are summarised in Table 3 and compared with the location and types of lesions identified on these elements. No fractures are observed on the extant remains; however, the absence of the majority of the skeletal elements means that trauma cannot be entirely discounted (Caffey, 1946, 1974).

4.2.1 Frontal bone (FB0039, FB0040) and zygoma (FB0041)

Considered in isolation, the lesions on the fragmented frontal bone might accord with an aetiology of intra-cranial infection originating in the regions of greatest spiculation: the cone of the orbit, sinus and/or ethmoid. Intra-cranial infections in rare cases can develop suppurative complications, including meningitis and subdural empyema (Farmer & Wise, 1973; Skelton et al., 1992). Lesions are observed on the meninges as plaque-like deposits with capillary impressions and micropores, suggesting healing was underway at the time of death. Granulations associated with tubercular meningitis and lytic lesions characteristic of tuberculosis are not observed (Lewis, 2018, pp. 144, 156; Ortner, 2003, p. 94). Involvement of the skull is occasionally seen in cases of ICH which can recur past infancy in children of 2–4 years of age and beyond (Swerdloff, Ozonoff, & Gyepes, 1970). ICH can provoke deposition of pitted and layered new bone on the cranium, although most often affects the mandible, clavicle, ribs and long bones (Lewis, 2018, p. 145; Lewis & Gowland, 2009). The elements considered here do not present cortical hyperostosis.

The orbital roof lesions may suggest a metastasising secondary bone tumour, such as neuroblastoma. However, no osteoclastic activity is discerned, and the lesions do not present the ‘hair-on-end’ appearance typical of metastatic deposits (Ortner, 2003, pp. 536–7). Bilateral diffuse microporosity across the orbital roof is consistent with grade 1 *cribra orbitalia* (Stuart-Macadam, 1985), the aetiology of which includes genetic and acquired anaemias, infectious disease, subperiosteal inflammation, and B₁₂/folate deficiency (Brickley, 2018; Oxenham & Cavill, 2010; Stuart-Macadam, 1992; Walker et al., 2009; Wapler et al., 2004). Similar to findings by Rivera and Lahr (2017), this individual presents no evidence of marrow hyperplasia, with cortical thinning and diploic expansion only observed in the regions of the most prolific lesions.

The active, disorganised periosteal new bone and microporosity in the orbital roofs indicates extensive subperiosteal bleeding following intraocular haematoma. Bilateral intraocular

haematomas can be caused by micro-trauma as a result of scurvy (Sloan, Kulwin, & Kersten, 1999), as well as major head trauma. The proliferative lesion in the anterior cranial fossa is consistent with subdural haematoma which, alongside the healing plaque-like lesions occupying the frontal squama, suggests this individual experienced multiple episodes of vitamin C deficiency. Diffuse capillary impressions and porotic lesions across the frontal squama indicate an inflammatory response to extravasated blood (Brickley & Mays, 2019; Snoddy et al., 2018; Stark, 2014). Such extensive bleeding can lead to iron-deficiency anaemia, sometimes noted to be co-morbid with scurvy (Buckley, 2000; Clark et al., 1992; Fain, 2005). Furthermore, cranial vault and orbital roof porosity are associated with vitamin D deficiency (rickets) as a consequence of the failure of osteoid to mineralise (Mays et al., 2006; Ortner & Mays, 1998); when healing, mineralisation commences and may result in the presentation of spiculated new bone (Brickley & Ives, 2008, p. 103).

Woven bone on the zygoma is observed on locations associated with *Mm. masseter, temporalis, orbicularis oculi, zygomaticus minor* and *major*, as well as branches of numerous arteries implicated in the movement of the face and mouth, indicating extensive subperiosteal haematomata (Snoddy et al., 2018, p. 879). Snoddy et al. (2018, p. 887) deem bilateral haemorrhage in the orbital roof diagnostic of scurvy, subperiosteal new bone and porosity on the endocranial surface suggestive, and lesions on the antero-lateral and posterior aspect of the zygoma suggestive when bilateral. The contralateral zygoma is unobservable, but the expression and location of the lesions are highly consistent with a scorbutic aetiology.

4.2.2 Mandible (FB0042)

Mandibular lesions are associated with many of the aetiologies previously discussed, including ICH, leukaemia, tuberculosis, rickets and scurvy. The lack of cortical hyperostosis and layered subperiosteal new bone rules out ICH, while lytic destruction and pitting characteristic of leukaemia and tuberculosis is not observed (Imamura et al., 2004; Lewis, 2018, pp. 145, 206). The mandibular rami retain a normal morphology and no evidence of enamel hypoplasia or caries is recorded on the extant dentition. Bilateral concentrations of woven periosteal new bone on the lateral and medial aspects of the ascending ramus, between the mental foramen and mental eminence, and in the region of the mylohyoid groove, are characteristic of subperiosteal haematomata caused by micro-trauma of the facial muscles. These include *Mm. mentalis, masseter*, and the *medial* and *lateral pterygoid*, essential for movement of the lower

lip, mastication, and speech. Bilateral deposits of subperiosteal new bone on the medial surface of the rami are diagnostic of scurvy (Snoddy et al., 2018, p. 890).

4.2.3 Left rib (FB0043) and right rib (FB0044)

Lesions on the pleural surfaces of the extant ribs could indicate a respiratory infection (Davies-Barrett, Antoine, & Roberts, 2019), although the lack of lytic lesions on the extant portions of the ribs is inconsistent with a diagnosis of tuberculosis (Ortner, 2003, pp. 246, 376). Subperiosteal new bone deposition on the ribs is occasionally noted in scorbutic non-adults (Buckley et al., 2014; Snoddy et al., 2017). On the external surface, this may be attributed to micro-trauma associated with movement involving the *Mm. serratus anterior* and *pectoralis major* (Snoddy et al., 2018, p. 880), while lesions on the pleural surface form as a result of subperiosteal haemorrhage following expansion and contraction of the lungs. When bilateral, rib lesions are suggestive of scurvy (Snoddy et al., 2018, p. 891).

4.2.4 Ulna (FB0045)

The fragmented ulna presents the most severe example of proliferative new bone deposition alongside subperiosteal haematoma amongst the non-adult elements. Widespread subperiosteal new bone on long bone diaphyses and/or metaphyses are diagnostic of scurvy when present alongside cranial lesions (Brickley and Ives, 2008, p. 57; Snoddy et al., 2018, pp. 891–2). Snoddy et al. (2018, p. 892) note that long bone lesions due to scurvy are expected to be bilateral, but subperiosteal haemorrhage occurring following trauma is unlikely to be symmetrical (Stark 2014, p. 19). New bone deposition on the extant element traverses several muscle attachment sites, including *Mm. flexor digitorum profundus*, *pronator quadratus*, *extensor carpi ulnaris*, and *extensor pollicis longus*. The fragmentation of the distal metaphysis means that diagnostic radiological features of scurvy cannot be assessed (Brickley & Ives, 2008, pp. 62–63; Lewis, 2018, p. 217). The extent of spiculated new bone on this ulna exceeds many cases of long bone lesions in scorbutic non-adults in the bioarchaeological literature (Brown & Ortner, 2011; Buckley et al., 2014; Geber & Murphy, 2012; Ortner et al., 2001; Snoddy et al., 2017). Klaus (2014) presents two cases of non-adult scurvy with proliferative long bone lesions and Fain (2005, p. 126) reports radiographic evidence of diaphyseal ‘sheathing’ of long bones. The extant ulna presents a rarely-observed case of long bone diaphyseal periosteal reaction alongside cortical thickening which, given its severity of expression, likely indicates a chronic process.

5. Discussion

The distribution and expression of lesions indicates a probable case of chronic scurvy, perhaps also alongside vitamin D and iron deficiencies. If it is not accepted that all elements derive from the same individual, the cranial elements still present a possible case of scurvy (Snoddy et al., 2018). It is important to emphasise that, observed in cross-section through μ CT, the character of the lesions on the rib and ulna fragments were similar to those on the skull elements. In addition to lesions both suggestive and diagnostic of scurvy, we report lesions in locations which have received less attention in the palaeopathological literature to date. These include the bilateral proliferative lesions on the supero-lateral aspect of the supra-orbital margin, lesions on the anterior zygoma, bilateral woven bone and porosity on the anterior margin of the mylohyoid groove, within the mandibular foramen, and circumferential ‘frosted’ spiculations on the ulna diaphysis. Similar mandibular lesions have previously been observed (see Brickley, 2000, p. 187; Brickley & Ives, 2006, p. 166; Brown & Ortner, 2011, p. 200) but do not demonstrate subperiosteal new bone extending as far inferiorly on the mylohyoid groove as the present example. This young child appears to have experienced a severe and chronic case of vitamin C deficiency, resulting in more proliferative lesions – especially on the zygoma and ulna – than many presented in the available bioarchaeological literature. Below, we consider the possible causes of scurvy in this individual, the presentation of co-morbid nutrient deficiencies, and the wider evidence of scurvy from the 5th–3rd millennia BC.

5.1 Scurvy: causes, consequences, and co-morbidities

Vitamin C is a cofactor for several enzymes involved in collagen hydroxylation, and is therefore essential for the formation of collagen and osteoid (Fain, 2005). Adequate vitamin C intake is crucial to ensure continued normal bone growth, blood formation, immune function, and the metabolism of iron and folate (Jacob & Sotoudeh, 2002; Lipschitz et al., 1971; Popovich et al., 2009). As humans cannot synthesise ascorbic acid, it must be obtained solely through vitamin C-rich foods, especially fresh produce such as citrus fruits and dark green vegetables; protein-rich foods such as milk, fish and meat contain very little vitamin C (Brickley and Ives, 2008, pp. 41–4; Fain, 2005). The nutritional content of fresh produce is significantly reduced when foods are cooked (Fain, 2005), likewise when animal milk is pasteurised and heat-treated (Brickley & Ives, 2008, p. 45). The recommended daily intake of vitamin C for 1–3 year olds is 15 mg (NIH 2020). It is thought that if the bodily pool of vitamin C reaches <300 mg, scorbutic symptoms can commence any time between 29–90 days

(Brickley & Ives, 2008, p. 45) and 6–10 months after the onset of dietary deficiency (Jaffe, 1972).

The role of ascorbic acid as a co-factor in at least 15 enzymes means that chronic dietary deficiency can lead to the failure of multiple physiological functions and, if untreated, is fatal (Padayatty & Levine, 2016). As observed in clinical settings, the consequences of scurvy include behavioural and soft tissue changes with visible and painful effects: loss of appetite; failure to gain weight; fatigue; depression; irritability; weakness; gingival bleeding and swollen gums (eventually leading to periodontal disease and AMTL); pinpoint bleeding in the skin (petechiae) and/or bruising (purpura) (Fain, 2005; Hirschmann & Raugi, 1999). Perhaps most severe is the increased tendency for chronic bleeding in subperiosteal and joint spaces because of both normal muscular use and trauma. This causes intense joint and muscle pain, swelling and haematoma, and can lead to restricted mobility, reducing individuals to resting on their back in a ‘frog position’, with their limbs semi-flexed and externally rotated (Popovich et al., 2009). The resumption of osteoblastic activity, in the form of periosteal new bone deposition, usually indicates the restoration of sufficient vitamin C to the diet. Lesions may still form if the dietary intake is less than the recommended intake, since diets are usually only completely deficient in vitamin C during starvation (Brickley & Mays, 2019, p. 533). Cortical porosity caused by capillary proliferation can be produced while in a totally vitamin C-deficient state.

Scurvy is often observed to be co-morbid with other micro-nutrient deficiencies, resulting in complicated disease presentation as each affects (and may inhibit) the pathophysiology of the other. Importantly for this discussion, the biology of vitamin C, D and iron absorption and function are linked. As discussed above, extensive bleeding in chronic scurvy because of the weakening of blood vessel walls may exacerbate or lead to iron-deficiency anaemia, which can in turn inhibit the intestinal absorption of minerals, potentially exacerbating or causing rickets (Fain, 2005; Brickley & Ives, 2008, p. 113). As is clear from Table 3, many osseous characteristics of scurvy and rickets present similarly, especially on the costochondral junction of the rib and on long bone metaphyses, regions which are not available to observe for this individual. The presentation of both scurvy and rickets, when they co-occur, depends on the order in which they each develop, their healing status, and severity, and one disease usually dominates the other (Schattmann, Bertrand, Vatteoni, & Brickley, 2016). Clinical research has observed that, in infants, the skeletal features of scurvy are more likely to be observable and may mask those of rickets (Cheadle, 1878; Bromer & Harvey, 1948). Bioarchaeological research into their co-occurrence has shown that rickets may be identified radiographically or

microscopically, while scurvy is clearer to observe macroscopically (Schattmann et al., 2016). At the very least, the spiculated periosteal new bone observed on the ectocranial surface and orbital roofs of this individual are observed in cases of both scurvy and rickets and may suggest that nutritional co-morbidities were experienced by this child.

Given the young age of this individual, we must consider whether vitamin C deficiency resulted from direct dietary insufficiency, perhaps because of a lack of dietary diversity or seasonal/cyclical famine (Brickley, 2000), or from complications associated with breastfeeding or weaning. Additionally, vitamin D is mostly synthesised through exposure of the skin to UVB rays, with natural dietary sources mostly limited to eggs and oily fish (Brickley and Ives, 2008, p. 83; Holick, 2003). Although human breastmilk is high in vitamin C (Grewar 1965), breastfeeding almost doubles the daily metabolic requirements for adults, to approximately 120 mg (NIH 2020). If this child was breastfed by a vitamin C-deficient individual, their intake would be significantly reduced. In contrast, breastmilk is low in vitamin D, and it is therefore essential that breastfeeding individuals maintain healthy levels of vitamin D through exposure to sunlight (Pettifor, 2004). The process of weaning can result in micro-nutrient deficiencies if the weaning diet is not carefully balanced (Davies & O'Hare, 2004; Tontisirin et al., 2002). Crucial for a nutritious weaning diet are the availability of appropriate substitute animal-based dairy products and dietary diversity (Iannotti & Lesorogol, 2014; Scrimshaw, 2003). Cereal-rich diets can lead to reduced calcium intake as cereal phytates bind to calcium, and the resulting imbalance affects vitamin D synthesis (Pettifor, 2004). Scarcity of dairy products and other staple foods, as well as an over-reliance on cereals, has rapid adverse effects on the diet and health of vulnerable individuals.

5.2 Scurvy in prehistory

In a brief review of the literature, focussed mostly on the regions surrounding the Maltese islands, namely Europe and Africa, we found that Prehistoric cases of scurvy are not reported as commonly as might be expected. This may be because osseous lesions are thought to develop only in response to a periodic or chronic lack of vitamin C intake (Crandall & Klaus, 2014). Until recently, identification of prehistoric cases of non-adult scurvy was largely hampered by two main issues: i) the difficulties associated with distinguishing pathological new bone deposition from normal growth processes; and ii) the common practice of collective deposition across much of Europe and beyond from the second half of the 5th millennium BC, resulting in fragmented remains and incomplete skeletons. The exception to this are the numerous cases of prehistoric scurvy in the Americas identified by Ortner and colleagues through exhaustive

analyses of museum collections of crania (Ortner et al., 2001; Ortner, Kimmerle, & Diez, 1999). Increased bioarchaeological analyses of commingled assemblages in the past two decades has revealed the presence of chronic nutritional deficiencies, including of vitamin C, at apparently low prevalence rates in many regions from the Neolithic to the Early Bronze Age (Table 4).

Most identified cases in the literature present scurvy in neonates and infants. This is particularly so in the review of palaeopathological lesions from several early Neolithic chambered tombs and long barrows in Britain and Orkney where possible or probable cases of scurvy have recently come to light (Cuthbert, 2019; Lawrence, 2012). However, the apparently greater prevalence of scurvy in Neolithic Orkney, including in possibly more than a dozen adults, may be attributed to difficulties in obtaining adequate nutrition on a seasonal basis on the islands, as well as poor weaning foods and undernourished pregnant and/or nursing individuals (Lawrence, 2012, p. 539). Similar conclusions were reached for the high prevalence of scurvy in perinates at the site of Quiani 7 in the Atacama desert, where nutritious foods may have been periodically scarce during the agricultural transition (Snoddy et al., 2017).

5.3 The Maltese context

The above review reveals an apparent lack of scurvy in the prehistoric central Mediterranean. This young child from the Xagħra Circle may therefore currently represent the earliest probable case of scurvy in this region. In the context of prehistoric Malta, infants and children may have been weaned onto diets which were low in dairy or contained non-fermented dairy products. Zooarchaeological finds of relatively large numbers of young sheep from prehistoric sites in Malta suggest dairying was an important part of the economy, but the availability and distribution of dairy cannot be ascertained (McLaughlin et al., 2020). It is quite probable that the Neolithic population experienced periodic scarcity of fresh fruits and vegetables, for example on a seasonal basis, and were heavily reliant on cereal foods. The young age of the child, the extent of skeletal lesions, and the evidence for mixed healing stages lead us to hypothesise that they either experienced chronic, recurrent vitamin C deficiency, or a consistently low dietary intake. Rickets, if present, may have been a late onset in this child, perhaps as they became too ill to move freely and spend time outside.

Chronologically, the context within which this individual was deposited aligns with the declining phase of the 'Temple culture'. Wider palaeoenvironmental evidence indicates increased aridification and soil erosion from the mid-late third millennium BC (French et al.,

2018). The archaeobotanical and zooarchaeological evidence do not indicate specific incidences of resource stress or famine (McLaughlin et al., 2020), although dietary isotopic evidence reveals decreasing $\delta^{15}\text{N}$ over time (McLaughlin et al. in press). Other indicators of nutritional and environmental stress, such as *cribra orbitalia*, porotic hyperostosis and enamel hypoplasia, are markedly low in incidence and prevalence across the excavated population from the Circle, although incidences of enamel hypoplasia increase from 2500 cal BC onwards (Power et al., in press b; Stoddart et al., 2009a). The apparently unique nature of these lesions precludes population level inferences. However, it is axiomatic that infant and child mortality and morbidity provide insight into overall population health by virtue of their physiological sensitivity (Hewlett, 1991; Lewis, 2007; Power, 2012; Saunders & Barrans, 1999). This child may signal an increasingly unstable livelihood for the Gozitan population during the final stages of the remarkably resilient ‘Temple culture’.

Beyond the insights these diagnoses provide regarding physiological, dietary and palaeoenvironmental conditions in mid-third millennium BC Gozo, the spatial proximity of these elements within the dense deposit of the Shrine area is striking. Taphonomic analysis provided evidence for the redistribution of remains throughout the Circle hypogeum (Stoddart et al., 2009a; Thompson, 2020; Thompson et al., in press) and clusters of similar elements were noted during excavation, such as groups of crania, loose teeth, and long bones in the Deep Zone (Stoddart et al., 2009b, p. 137). Given these indicators for the grouping of elements, it is possible that the visible difference of these pathological elements was acknowledged, leading to their careful placement near to each other when redistributed following initial deposition.

6. Conclusions

The aim of this study was to combine macroscopic and radiological analyses of periosteal lesions on disarticulated remains to both ascertain the number of individuals represented and provide a differential diagnosis. The disarticulated remains were deposited in a discrete 1x1 m deposit in the Xaghra Circle hypogeum and, upon analysis, proved to be consistent in age, likely deriving from a single individual of 2–4 years old at death. Macroscopic and radiological analyses of the lesions across the extant elements were observed to be largely consistent in character, including raised and spiculated new bone deposits indicating subperiosteal haematomata in both orbital roofs and on the distal ulna, and healing lesions incorporating microporosity on the endocranial surface, posterior aspect of the zygoma, mandibular corpus, and both extant ribs. Given the distribution and character of the lesions, this young child

experienced chronic scurvy, possibly co-morbid with rickets and/or iron-deficiency anaemia, and represents an early case of this disease in the Mediterranean region. In context, this finding may fit into an already-identified pattern of declining population health during the late third millennium BC in Malta, but may also signal an individual case of poor childhood health or neglect.

This study highlights the importance of implementing palaeopathological analyses on commingled and disarticulated material. The integration of macroscopic analyses and μ CT imaging supports recent appeals for multiple scales of observation to further the dialogue between palaeopathological and clinical studies (Stark, 2014). In this case, we have presented details of radiological observations which may be associated with scurvy on the extant cranial and post-cranial remains from this individual. As has been previously noted, the diagnostic radiological signs of scurvy are located in the area of the metaphyses and epiphyses, which are often not observable on archaeological remains as a result of poor preservation (Brickley & Mays, 2019). Such an approach can, as we have demonstrated, lead to the posthumous reunification of individuals, while recording lesion presence and incidence levels even in commingled deposits can shed light on the experience of health, disease and care in the past. Further research is warranted to contextualise the evidence presented here, and we hope that our approach leads to renewed efforts to analyse population health from contemporary commingled assemblages in the central Mediterranean region.

Declarations

Conflict of interest

The authors declare no known conflict of interest.

Data availability statement

The data that support the findings of this study are available on request from the corresponding author, with permission of Heritage Malta and the Superintendence of Cultural Heritage Malta.

Author contributions

Jess E. Thompson: Conceptualization; formal analysis; funding acquisition; writing-original draft; writing-review and editing. **Ronika K. Power:** Conceptualization; supervision; formal analysis; writing-original draft; writing-review and editing. **Bernadette Mercieca-Spiteri:** Supervision; resources; writing-review and editing. **John S. Magnussen:** Formal analysis; data curation; resources; writing-review and editing. **Margery Pardey:** Data curation; resources; writing-review and editing. **Laura T. Buck:** Resources; data curation; writing-review and editing. **Jay T. Stock:** Resources; writing-review and editing. **T. Rowan McLaughlin:** Formal

analysis; writing-review and editing. **Simon Stoddart:** Supervision; writing-review and editing. **Caroline Malone:** Funding acquisition; supervision; writing-review and editing.

Acknowledgements

We are grateful to Sharon Sultana at Heritage Malta and Anthony Pace (former Superintendent) at the Superintendence of Cultural Heritage Malta for access to the Xagħra Circle assemblage and permission to transport these remains from Malta for Micro-CT scanning at the Cambridge Biotomography Centre. We acknowledge the resources provided by the Cambridge Biotomography Centre and Macquarie Medical Imaging. We are thankful to anonymous peer reviewers for their helpful comments on a previous version of this paper; any errors remain our own.

Funding

This research was carried out during Jess Thompson's PhD, funded by the Arts and Humanities Council and supported by the Archaeology and Anthropology Fund, Magdalene College, Cambridge, as part of the *Fragility and Sustainability in Restricted Island Environments* Project (FRAGSUS: www.qub.ac.uk/sites/FRAGSUS). FRAGSUS was funded by an Advanced Investigator Grant (323727) from the European Research Council and led by Caroline Malone.

References

- Aksoy, M., Camil, N., & Erdem, S. (1966). Roentgenographic bone changes in chronic iron deficiency anemia. *Blood*, 27, 677–686.
- AlQahtani, S. J., Hector, M. P., & Liversidge, H. M. (2010). Brief communication: The London atlas of human tooth development and eruption. *American Journal of Physical Anthropology*, 142(3), 481–490. <https://doi.org/10.1002/ajpa.21258>
- Aufderheide, A. C., & Rodriguez-Martin, C. (1998). *The Cambridge Encyclopaedia of Human Paleopathology*. Cambridge: Cambridge University Press.
- Barratt, R., Malone, C., McLaughlin, R., & Parkinson, E. (2020). Hypogea and the clubhouse: Neolithic Malta's houses of the living and houses of the dead. In A. Barclay, D. Field, & J. Leary (Eds.), *Houses of the Dead?* (pp. 15–38.). Oxford: Oxbow Books.
- Blank, E. (1975). Recurrent Caffey's cortical hyperostosis and persistent deformity. *Pediatrics*, 55(6), 856–860.
- Brant, W. E., & Helms, C. (2012). *Fundamentals of Diagnostic Radiology* (4th Editio). Philadelphia: Lippincott, Williams and Wilkins.
- Brickley, M. B. (2018). *Cribra orbitalia* and porotic hyperostosis: A biological approach to diagnosis. *American Journal of Physical Anthropology*, 167(4), 896–902. <https://doi.org/10.1002/ajpa.23701>
- Brickley, M. B., & Mays, S. (2019). Metabolic disease. In J. E. Buikstra (Ed.), *Ortner's Identification of Pathological Conditions in Human Skeletal Remains* (Third Edit, pp. 531–566). London: Academic Press.
- Brickley, M., & Ives, R. (2006). Skeletal manifestations of infantile scurvy. *American Journal of Physical Anthropology*, 129, 163–172.

- Brickley, M., & Ives, R. (2008). *The Bioarchaeology of Metabolic Bone Disease*. Oxford: Elsevier.
- Bromer, R. S., & Harvey, R. M. (1948). The roentgen diagnosis of rickets associated with other skeletal diseases of infants and children. *Radiology*, 51(1), 1–10.
<https://doi.org/10.1148/51.1.1>
- Brown, M., & Ortner, D. J. (2011). Childhood scurvy in a medieval burial from Mačvanska Mitrovica, Serbia. *International Journal of Osteoarchaeology*, 21(2), 197–207.
<https://doi.org/10.1002/oa.1124>
- Buckley, H.R., Kinaston, R., Halcrow, S. E., Foster, A., Spriggs, M., & Bedford, S. (2014). Scurvy in a tropical paradise? Evaluating the possibility of infant and adult vitamin C deficiency in the Lapita skeletal sample of Teouma, Vanuatu, Pacific islands. *International Journal of Paleopathology*, 5, 72–85.
- Buckley, Hallie R. (2000). Subadult health and disease in prehistoric Tonga, Polynesia. *American Journal of Physical Anthropology*, 113(4), 481–505.
[https://doi.org/10.1002/1096-8644\(200012\)113:4<481::AID-AJPA4>3.0.CO;2-1](https://doi.org/10.1002/1096-8644(200012)113:4<481::AID-AJPA4>3.0.CO;2-1)
- Buikstra, J. E., & Ubelaker, D. H. (1994). *Standards for Data Collection from Human Skeletal Remains*. Fayetteville: Arkansas Archaeological Survey Research Series No. 44.
- Caffey, J. (1946). Multiple fractures in the long bones of infants suffering from chronic subdural hematoma. *American Journal of Roentgenology*, 56(2), 163–173.
<https://doi.org/10.1007/s11999-010-1666-0>
- Caffey, J. (1974). The whiplash shaken infant syndrome: Manual shaking by the extremities with whiplash-induced intracranial and intraocular bleedings, linked with residual permanent brain damage and mental retardation. *Pediatrics*, 54(4), 396–403.
- Caffey, J., & Silverman, W. A. (1945). Infantile cortical hyperostosis. Preliminary report on a new syndrome. *American Journal of Roentgenology and Radium Therapy*, 54(1), 1–16.
- Castilla, M., Carretero, J.-M., Gracia, A., & Arsuage, J.-L. (2014). Evidence of rickets and/or scurvy in a complete Chalcolithic child skeleton from the El Portalón site (Sierra de Atapuerca, Spain). *Journal of Anthropological Sciences: Reports*, 92, 257–271.
<https://doi.org/10.4436/JASS.92005>
- Cheadle, W. B. (1878). On three cases of scurvy supervening on rickets in young children. *The Lancet*, 112(2881), 685–687. [https://doi.org/10.1016/S0140-6736\(02\)43922-0](https://doi.org/10.1016/S0140-6736(02)43922-0)
- Clark, N. G., Sheard, N. F., & Kelleher, J. F. (2009). Treatment of Iron-Deficiency Anemia Complicated by Scurvy and Folic Acid Deficiency. *Nutrition Reviews*, 50(5), 134–137.
<https://doi.org/10.1111/j.1753-4887.1992.tb01304.x>
- Crandall, J. J., & Klaus, H. D. (2014). Advancements, challenges, and prospects in the paleopathology of scurvy: Current perspectives on vitamin C deficiency in human skeletal remains. *International Journal of Paleopathology*, 5, 1–8.
<https://doi.org/10.1016/J.IJPP.2014.04.005>
- Cunha, E. (2006). Pathology as a Factor of Personal Identity in Forensic Anthropology. In A. Schmitt, E. Cunha, & J. Pinheiro (Eds.), *Forensic Anthropology and Medicine: Complementary Sciences From Recovery to Cause of Death* (pp. 333–358). New Jersey: Humana Press.

- Cuthbert, G. S. (2019). *Enriching the Neolithic: The Forgotten People of the Barrows*. University of Exeter.
- Davies-Barrett, A. M., Antoine, D., & Roberts, C. A. (2019). Inflammatory periosteal reaction on ribs associated with lower respiratory tract disease: A method for recording prevalence from sites with differing preservation. *American Journal of Physical Anthropology*, 168(3), 530–542. <https://doi.org/10.1002/ajpa.23769>
- Fain, O. (2005). Musculoskeletal manifestations of scurvy. *Joint Bone Spine*, 72(2), 124–128. <https://doi.org/10.1016/j.jbspin.2004.01.007>
- Farmer, T. W., & Wise, G. R. (1973). Subdural empyema in infants, children and adults. *Neurology*, 23(3), 254–254. <https://doi.org/10.1212/WNL.23.3.254>
- Fedorov, A., Beichel, R., Kalpathy-Cramer, J., Finet, J., Fillion-Robin, J.-C., Pujol, S., ... Kikinis, R. (2012). 3D Slicer as an Image Computing Platform for the Quantitative Imaging Network. *Magnetic Resonance Imaging*, 30(9), 1323–1341. Retrieved from <http://www.slicer.org>
- French, C., Taylor, S., McLaughlin, R., Cresswell, A., Kinnaird, T., Sanderson, D., ... Malone, C. (2018). A Neolithic palaeo-catenas for the Xaghra Upper Coralline Limestone plateau of Gozo, Malta, and its implications for past soil development and land use. *Catena*, 171, 337–358. <https://doi.org/https://doi.org/10.1016/j.catena.2018.07.039>
- Geber, J., & Murphy, E. (2012). Scurvy in the Great Irish Famine: Evidence of vitamin C deficiency from a mid-19th century skeletal population. *American Journal of Physical Anthropology*, 148(4), 512–524. <https://doi.org/10.1002/ajpa.22066>
- González-Reimers, E., Trujillo-Mederos, A., Machado-Calvo, M., Castañeyra-Ruiz, M., Ordóñez, A. C., & Arnay-de-la-Rosa, M. (2015). A skeletal case of hypertrophic osteoarthropathy from the Canary Islands dating from 1000 BP. *International Journal of Paleopathology*, 11, 1–6. <https://doi.org/10.1016/j.ijpp.2015.07.001>
- Hewlett, B. S. (1991). Demography and childcare in preindustrial societies. *Journal of Anthropological Research*, 47, 1–37. <https://doi.org/10.1086/jar.47.1.3630579>
- Hirschmann, J. V., & Raugi, G. J. (1999). Adult scurvy. *Journal of the American Academy of Dermatology*, 41(6), 895–906. [https://doi.org/10.1016/s0190-9622\(99\)70244-6](https://doi.org/10.1016/s0190-9622(99)70244-6)
- Holick, M. F. (2003). Vitamin D: A millenium perspective. *Journal of Cellular Biochemistry*, 88(2), 296–307. <https://doi.org/10.1002/jcb.10338>
- Iannotti, L., & Lesorogol, C. (2014). Dietary intakes and micronutrient adequacy related to the changing livelihoods of two pastoralist communities in Samburu, Kenya. *Current Anthropology*, 55(4), 475–482. <https://doi.org/10.1086/677107>
- Imamura, M., Kakihara, T., Yamamoto, K., Imai, C., Tanaka, A., & Uchiyama, M. (2004). Primary tuberculous osteomyelitis of the mandible. *Pediatrics International*, 46(6), 736–739. <https://doi.org/10.1111/j.1442-200x.2004.01992.x>
- Jaffe, H. L. (1972). *Metabolic, Degenerative, and Inflammatory Diseases of Bones and Joints*. Philadelphia: Lea and Febiger.
- Jones, E. (1998). Skeletal growth and development as related to trauma. In N. E. Green & M. F. Swiontkowski (Eds.), *Skeletal Trauma in Children* (pp. 1–16). Philadelphia: W.B. Saunders Company.

- Lawrence, D. M. (2012). *Orkney's First Farmers: Reconstructing biographies from osteological analysis to gain insights into life and society in a Neolithic community on the edge of Atlantic Europe*. University of Bradford.
- Lewis, M. (2004). Endocranial lesions in non-adult skeletons: Understanding their aetiology. *International Journal of Osteoarchaeology*, 14, 82–97.
- Lewis, M. (2007). *The Bioarchaeology of Children: Perspectives from Biological and Forensic Anthropology*. Cambridge: Cambridge University Press.
- Lewis, M. (2018). *Palaeopathology of Children. Identification of Pathological Conditions in the Human Skeletal Remains of Non-Adults*. London: Academic Press.
- Lewis, M., & Gowland, R. (2009). Infantile Cortical Hyperostosis: cases, causes and contradictions. In M. Lewis & M. Clegg (Eds.), *Proceedings of the Ninth Annual Conference of the British Association for Biological Anthropology and Osteoarchaeology* (pp. 43–51). Oxford: Archaeopress BAR International Series 1981.
- Lipschitz, D. A., Bothwell, T. H., Seftel, H. C., Wapnick, A. A., & Charlton, R. W. (1971). The role of ascorbic acid in the metabolism of storage iron. *British Journal of Haematology*, 20(2), 155–163. <https://doi.org/10.1111/j.1365-2141.1971.tb07024.x>
- Malone, C., Cutajar, N., McLaughlin, T. R., Mercieca-Spiteri, B., Pace, A., Power, R. K., ... Whittle, A. (2019). Island questions: the chronology of the Brochtorff Circle at Xaghra, Gozo, and its significance for the Neolithic sequence on Malta. *Archaeological and Anthropological Sciences*, 11(8), 4251–4306. <https://doi.org/10.1007/s12520-019-00790-y>
- Malone, C., Stoddart, S., Trump, D., Bonanno, A., Gouder, T., & Pace, A. (2009). *Mortuary Customs in Prehistoric Malta: Excavations at the Brochtorff Circle at Xaghra (1987-1994)*. Cambridge: McDonald Institute for Archaeological Research.
- Mann, R. W., & Hunt, D. R. . (2012). *Photographic Regional Atlas of Bone Disease: A Guide to Pathologic and Normal Variation in the Human Skeleton*. Springfield: Charles C Thomas Ltd.
- Masson, M. (2014). *The Osteological Evidence of Neolithic Populations from the Southern Great Plain of Hungary* (Szegedi Tudományegyetem). Szegedi Tudományegyetem, Szeged, Hungary. <https://doi.org/10.14232/phd.2218>
- Mays, S. (2008). A likely case of scurvy from early bronze age Britain. *International Journal of Osteoarchaeology*, 18(2), 178–187. <https://doi.org/10.1002/oa.930>
- Mays, S., Brickley, M., & Ives, R. (2006). Skeletal manifestations of rickets in infants and young children in a historic population from England. *American Journal of Physical Anthropology*, 129(3), 362–374. <https://doi.org/10.1002/ajpa.20292>
- McLaughlin, R., McCormick, F., Hamilton-Dyer, S., Bates, J., Morales-Mateos, J., French, C., Chatzimpaloglou, P., ... Malone, C. (2020). Economy, environment and resources in prehistoric Malta. In C. Malone, R. Grima, R. McLaughlin, E. Parkinson, S. Stoddart, & N. Vella (Eds.), *Temple Places: Excavating Cultural Sustainability in Prehistoric Malta* (pp. 281–307). Cambridge: McDonald Institute for Archaeological Research.
- McLaughlin, R., Power, R. K., Mercieca-Spiteri, B., Parkinson, E., Lightfoot, E., Varalli, A., Thompson, J. E., ... Malone, C. (in press). An isotopic study of palaeodiet at Xaghra and Xemxija. In S. Stoddart, R. K. Power, J. E. Thompson, B. Mercieca-Spiteri, R.

- McLaughlin, A. Pace, & C. Malone (Eds.), *Temple P*. Cambridge: McDonald Institute for Archaeological Research.
- Mercieca-Spiteri, B., Power, R. K., Parkinson, E., Thompson, J. E., O'Connell, T., & Stock, J. (in press). New approaches to the bioarchaeology of complex multiple interments. In S. Stoddart, R. K. Power, J. E. Thompson, B. Mercieca-Spiteri, R. McLaughlin, A. Pace, & C. Malone (Eds.), *Temple People: Bioarchaeology, Resilience and Culture in Prehistoric Malta*. Cambridge: McDonald Institute for Archaeological Research.
- Neuhauser, E. B. D. (1970). Infantile cortical hyperostosis and skull defects. *Postgraduate Medicine*, 48(6), 57–59.
- Ortner, D. J. (2003). *Identification of Pathological Conditions in Human Skeletal Remains*. London: Academic Press.
- Ortner, D. J., Butler, W., Cafarella, J., & Milligan, L. (2001). Evidence of probable scurvy in subadults from archeological sites in North America. *American Journal of Physical Anthropology*, 114(4), 343–351. <https://doi.org/10.1002/ajpa.1046>
- Ortner, D. J., & Ericksen, M. F. (1997). Bone Changes in the Human Skull Probably Resulting from Scurvy in Infancy and Childhood. *International Journal of Osteoarchaeology*, 7(3), 212–220. [https://doi.org/10.1002/\(sici\)1099-1212\(199705\)7:3<212::aid-oa346>3.0.co;2-5](https://doi.org/10.1002/(sici)1099-1212(199705)7:3<212::aid-oa346>3.0.co;2-5)
- Ortner, D. J., Kimmerle, E. H., & Diez, M. (1999). Probable evidence of scurvy in subadults from archeological sites in Peru. *American Journal of Physical Anthropology*, 108(3), 321–331. [https://doi.org/10.1002/\(SICI\)1096-8644\(199903\)108:3<321::AID-AJPA7>3.0.CO;2-7](https://doi.org/10.1002/(SICI)1096-8644(199903)108:3<321::AID-AJPA7>3.0.CO;2-7)
- Ortner, D. J., & Mays, S. (1998). Dry-bone manifestations of rickets in infancy and early childhood. *International Journal of Osteoarchaeology*, 8(1), 45–55. [https://doi.org/10.1002/\(SICI\)1099-1212\(199801/02\)8:1<45::AID-OA405>3.0.CO;2-D](https://doi.org/10.1002/(SICI)1099-1212(199801/02)8:1<45::AID-OA405>3.0.CO;2-D)
- Oxenham, M. F., & Cavill, I. (2010). Porotic hyperostosis and cribra orbitalia: the erythropoietic response to iron-deficiency anaemia. *Anthropological Science*, 118(3), 119–200. <https://doi.org/10.1537/ase.100302>
- Padayatty, S. J., & Levine, M. (2016). Vitamin C: the known and the unknown and Goldilocks. *Oral Diseases*, Vol. 22, pp. 463–493. <https://doi.org/10.1111/odi.12446>
- Papathanasiou, A. (2005). Health status of the Neolithic population of Alepotrypa Cave, Greece. *American Journal of Physical Anthropology*, 126, 377–390. <https://doi.org/10.1002/ajpa.20140>
- Pettifor, J. M. (2004). Nutritional rickets: deficiency of vitamin D, calcium, or both? *The American Journal of Clinical Nutrition*, 80(6), 1725S–1729S. <https://doi.org/10.1093/ajcn/80.6.1725S>
- Pinheiro, J., Cunha, E., Cordeiro, C., & Vieira, D. N. (2004). Bridging the gap between forensic anthropology and osteoarchaeology: a case of vascular pathology. *International Journal of Osteoarchaeology*, 14, 137–144. <https://doi.org/10.1002/oa.718>
- Pitre, M. C., Stark, R. J., & Gatto, M. C. (2016). First probable case of scurvy in ancient Egypt at Nag el-Qarmila, Aswan. *International Journal of Paleopathology*, 13(11–19), 11–19. <https://doi.org/10.1016/j.ijpp.2015.12.003>

- Popovich, D., McAlhany, A., Adewumi, A. O., & Barnes, M. M. (2009). Scurvy: Forgotten But Definitely Not Gone. *Journal of Pediatric Health Care*, 23(6), 405–415. <https://doi.org/10.1016/j.pedhc.2008.10.008>
- Power, R. K. (2012). *From the Cradle to the Grave: Child, Infant and Foetal Burials in the Egyptian Archaeological Record from the Early Dynastic Period to the Middle Kingdom (ca. 3300–1650 BC)*. Macquarie University.
- Power, R. K., Mercieca-Spiteri, B., McLaughlin, R., Thompson, J. E., Carruthers, J., Massingham, S., ... Magnussen, J. (in press b). Dental pathology in the Xaghra Hypogeum: Oral health, activity and intervention in Neolithic Malta. In S. Stoddart, R. K. Power, J. E. Thompson, B. Mercieca-Spiteri, R. McLaughlin, A. Pace, & C. Malone (Eds.), *Temple People: Bioarchaeology, Resilience and Culture in Prehistoric Malta*. Cambridge: McDonald Institute for Archaeological Research.
- Power, R. K., Mercieca-Spiteri, B., Thompson, J. E., McLaughlin, R., Carruthers, J., Vogel, H., ... Magnussen, J. (in press a). General pathology in the Xaghra Hypogeum: Biocultural insights into population health, trauma and care in Neolithic Malta. In S. Stoddart, R. K. Power, J. E. Thompson, B. Mercieca-Spiteri, T. R. McLaughlin, A. Pace, & C. Malone (Eds.), *Temple People: Bioarchaeology, Resilience and Culture in Prehistoric Malta*. Cambridge: McDonald Institute for Archaeological Research.
- Rana, R. S., Wu, J. S., & Eisenberg, R. L. (2009). Periosteal reaction. *American Journal of Roentgenology*, 193(4), W259–W272. <https://doi.org/10.2214/AJR.09.3300>
- Richardson, M. (2001). *Online Musculoskeletal Radiology Book*. University of Washington. Retrieved from <https://rad.washington.edu/about-us/academic-sections/musculoskeletal-radiology/teaching-materials/online-musculoskeletal-radiology-book/>
- Rittemard, C., Colombo, A., Desbarats, P., Dutailly, B., Dutour, O., & Coqueugniot, H. (2019). The periosteum dilemma in bioarcheology: Normal growth or pathological condition? – 3D discriminating microscopic approach. *Journal of Archaeological Science: Reports*, 24, 236–243. <https://doi.org/10.1016/j.jasrep.2018.12.012>
- Rivera, F., & Lahr, M. M. (2017). New evidence suggesting a dissociated etiology for *cribra orbitalia* and porotic hyperostosis. *American Journal of Physical Anthropology*, 164(1), 76–96. <https://doi.org/10.1002/ajpa.23258>
- Robb, J. (2016). What can we really say about skeletal part representation, MNI and funerary ritual? A simulation approach. *Journal of Archaeological Science: Reports*, 10, 684–692. <https://doi.org/10.1016/j.jasrep.2016.05.033>
- Saunders, S. R., & Barrans, L. (1999). What can be done about the infant category in skeletal samples? In R. D. Hoppa & C. M. Fitzgerald (Eds.), *Human Growth in the Past: Studies from Bones and Teeth* (pp. 183–209). Cambridge: Cambridge University Press.
- Schattmann, A., Bertrand, B., Vatteoni, S., & Brickley, M. (2016). Approaches to co-occurrence: Scurvy and rickets in infants and young children of 16–18th century Douai, France. *International Journal of Paleopathology*, 12, 63–75. <https://doi.org/10.1016/j.ijpp.2015.12.002>
- Scheuer, L., & Black, S. (2000). *Developmental Juvenile Osteology*. London: Academic Press.
- Schultz, M. (1987). The human skeletal remains from late PPNB Basta Southern Jordan. A

- preliminary report, in: H. J. Nissen, M Muheisen, H. G. Gebel: Report on the first two seasons of excavations at Basta (1986-1987). *Annual of the Department of Antiquities of Jordan*, 31, 96–97. Retrieved from <http://publication.doa.gov.jo/Publications/ViewChapterPublic/1790>
- Schultz, M. (1993). *Vestiges of Non-Specific Inflammation in Prehistoric and Historic Skulls: A Contribution to Palaeopathology*. Aesch: Anthropologische Beitrage.
- Scrimshaw, N. S. (2003). A Note from the Outgoing Editor. *Food and Nutrition Bulletin*, 24(3), 246–246. <https://doi.org/10.1177/156482650302400302>
- Shopfner, C. E. (1966). Periosteal bone growth in normal infants: A preliminary report. *American Journal of Roentgenology*, 97(1), 154–163. <https://doi.org/10.2214/ajr.97.1.154>
- Skelton, R., Maixner, W., & Isaacs, D. (1992). Sinusitis-induced subdural empyema. *Archives of Disease in Childhood*, 67(12), 1478–1480. <https://doi.org/10.1136/ad.67.12.1478>
- Sloan, B., Kulwin, D. R., & Kersten, R. C. (1999). Scurvy causing bilateral orbital hemorrhage. *Archives of Ophthalmology*, 117(6), 842–843. <https://doi.org/10.1001/archoph.117.6.842>
- Snoddy, A. M. E., Buckley, H. R., Elliott, G. E., Standen, V. G., Arriaza, B. T., & Halcrow, S. E. (2018). Macroscopic features of scurvy in human skeletal remains: A literature synthesis and diagnostic guide. *American Journal of Physical Anthropology*, 167(4), 876–895. <https://doi.org/10.1002/ajpa.23699>
- Snoddy, A. M. E., Halcrow, S. E., Buckley, H. R., Standen, V. G., & Arriaza, B. T. (2017). Scurvy at the agricultural transition in the Atacama desert (ca 3600–3200 BP): nutritional stress at the maternal-foetal interface? *International Journal of Paleopathology*, 18, 108–120. <https://doi.org/10.1016/j.ijpp.2017.05.011>
- Stark, R. J. (2014). A proposed framework for the study of paleopathological cases of subadult scurvy. *International Journal of Paleopathology*, 5, 18–26. <https://doi.org/10.1016/j.ijpp.2014.01.005>
- Stoddart, S., Barber, G., Duhig, C., Mann, G., O’Connell, T., Lai, L., ... Malone, C. (2009). The human and animal remains. In C. Malone, S.Stoddart., D.Trump., A. Bonanno, T. Gouder, & A.Pace. (Eds.), *Mortuary Customs in Prehistoric Malta: Excavations at the Brochtorff Circle at Xagħra (1987-1994)* (pp. 315–340). Cambridge: McDonald Institute for Archaeological Research.
- Stoddart, S., Malone, C., Mason, S., Trump, B., & Trump, D. (2009). Tarxien phase levels: spatial and stratigraphic analysis and reconstruction. In C. Malone, S. Stoddart, A. Bonanno, D. Trump, T. Gouder, & A. Pace (Eds.), *Mortuary Customs in Prehistoric Malta: Excavations at the Brochtorff Circle at Xagħra (1987-1994)* (pp. 109–218). Cambridge: McDonald Institute for Archaeological Research.
- Stoddart, S., Power, R. K., Thompson, J. E., Mercieca-Spiteri, B., McLaughlin, R., Pace, A., & Malone, C. (in press). *Temple People: Bioarchaeology, Resilience and Culture in Prehistoric Malta*. Cambridge: McDonald Institute for Archaeological Research.
- Stuart-Macadam, P. (1985). Porotic hyperostosis: Representative of a childhood condition. *American Journal of Physical Anthropology*, 66(4), 391–398.

<https://doi.org/10.1002/ajpa.1330660407>

- Stuart-Macadam, P. (1992). Porotic hyperostosis: A new perspective. *American Journal of Physical Anthropology*, 87(1), 39–47. <https://doi.org/10.1002/ajpa.1330870105>
- Swerdlhoff, B. A., Ozonoff, M. B., & Gyepes, M. T. (1970). Late recurrence of infantile cortical hyperostosis (Caffey's disease). *American Journal of Roentgenology*, 108, 461–467. <https://doi.org/10.2214/ajr.108.3.461>
- Thompson, J. E. (2020). *Heads, shoulders, knees and toes: Exploring bodies, body parts and personhood in late Neolithic Malta through funerary taphonomy* (University of Cambridge). University of Cambridge. <https://doi.org/10.17863/CAM.50091>
- Thompson, J. E., Parkinson, E. W., McLaughlin, T. R., Barratt, R., Power, R. K., Mercieca-Spiteri, B., ... Malone, C. (2020). Placing and remembering the dead in late Neolithic Malta: bioarchaeological and spatial analysis of the Xagħra Circle hypogeum, Gozo. *World Archaeology*, 52, 71–89. <https://doi.org/https://doi.org/10.1080/00438243.2019.1745680>
- Thompson, J. E., Power, R. K., Mercieca-Spiteri, B., McLaughlin, T. R., Robb, J., Stoddart, S., & Malone, C. (in press). Reconstructing deathways at the Xagħra Circle and Xemxija Tombs through funerary taphonomy. In S. Stoddart, R. K. Power, J. E. Thompson, B. Mercieca-Spiteri, R. McLaughlin, A. Pace, & C. Malone (Eds.), *Temple People: Bioarchaeology, Resilience and Culture in Prehistoric Malta*. Cambridge: McDonald Institute for Archaeological Research.
- Ubelaker, D. H. (1989). *Human Skeletal Remains: Excavation, Analysis, Interpretation*. Washington: Taraxacum.
- Walker, P. L., Bathurst, R. R., Richman, R., Gjerdrum, T., & Andrushko, V. A. (2009). The causes of porotic hyperostosis and cribra orbitalia: A reappraisal of the iron-deficiency-anemia hypothesis. *American Journal of Physical Anthropology*, 139(2), 109–125. <https://doi.org/10.1002/ajpa.21031>
- Wapler, U., Crubézy, E., & Schultz, M. (2004). Is cribra orbitalia synonymous with anemia? Analysis and interpretation of cranial pathology in Sudan. *American Journal of Physical Anthropology*, 123(4), 333–339. <https://doi.org/10.1002/ajpa.10321>
- Weston, D. A. (2008). Investigating the specificity of periosteal reactions in pathology museum specimens. *American Journal of Physical Anthropology*, 137, 48–59. <https://doi.org/10.1002/ajpa.20839>
- Weston, D. A. (2009). Brief communication: Paleohistopathological analysis of pathology museum specimens: Can periosteal reaction microstructure explain lesion etiology? *American Journal of Physical Anthropology*, 140(1), 186–193. <https://doi.org/10.1002/ajpa.21081>
- Weston, D. A. (2012). Nonspecific infection in paleopathology: Interpreting periosteal reactions. In A. L. Grauer (Ed.), *A Companion to Paleopathology* (pp. 492–512). Oxford: Wiley-Blackwell.



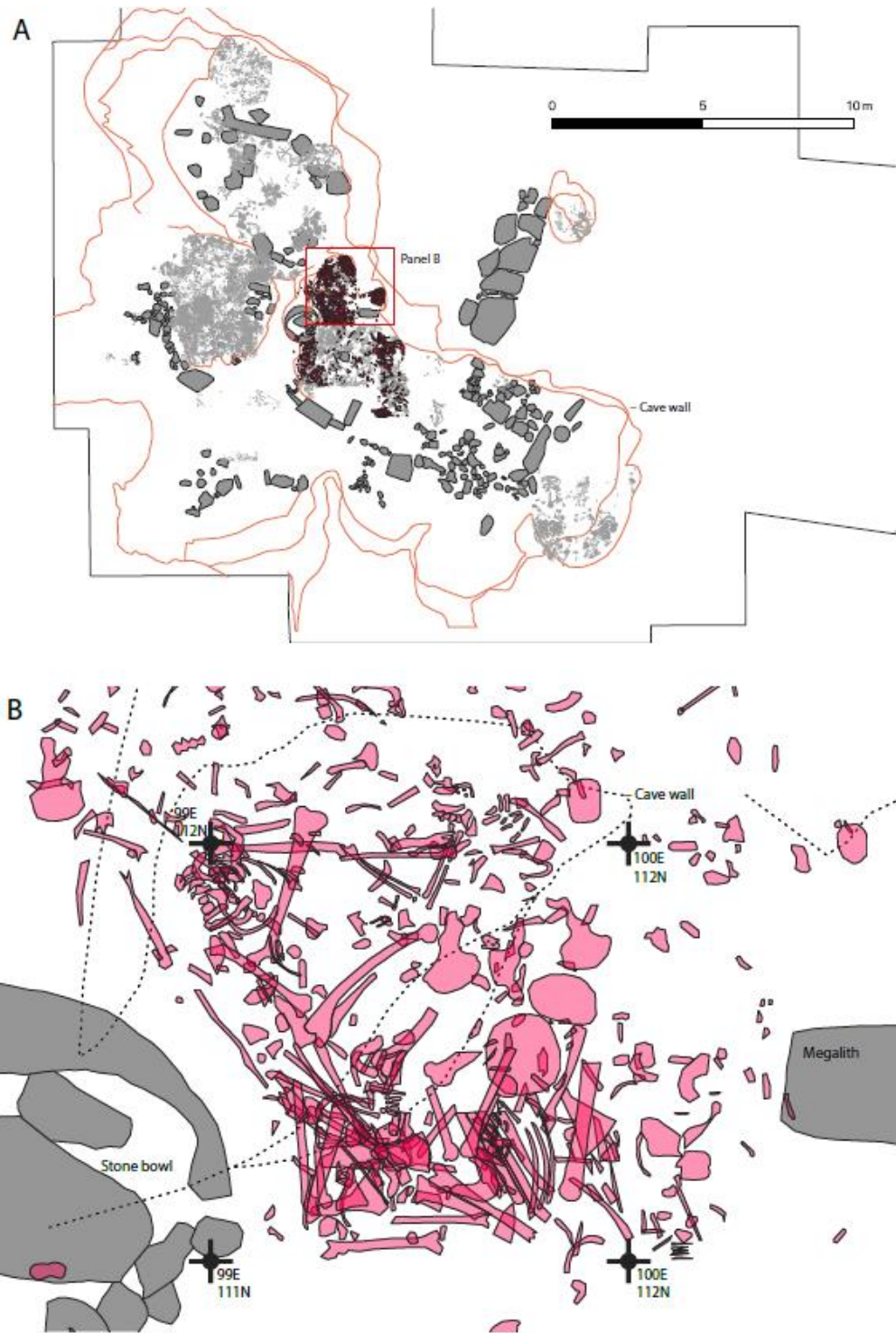

Fig. 1: Plan of the excavated limits of the Xaghra Circle hypogeum, displaying a: location of megaliths and human remains excavated in the latter years; b: area under study in context (960) from the central 'shrine' zone. Map by Rowan McLaughlin

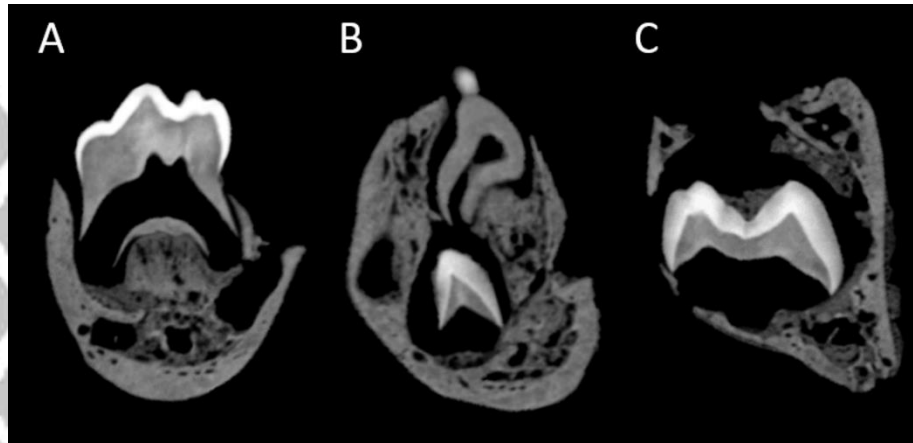

Fig. 2: μ CT cross-sections of the mandible (FB0042), showing a: eruption of the deciduous left second molar; b: eruption of the deciduous right first molar and development of the permanent right first premolar; c: development of the permanent right first molar. Cross-sectional images produced by John S. Magnussen

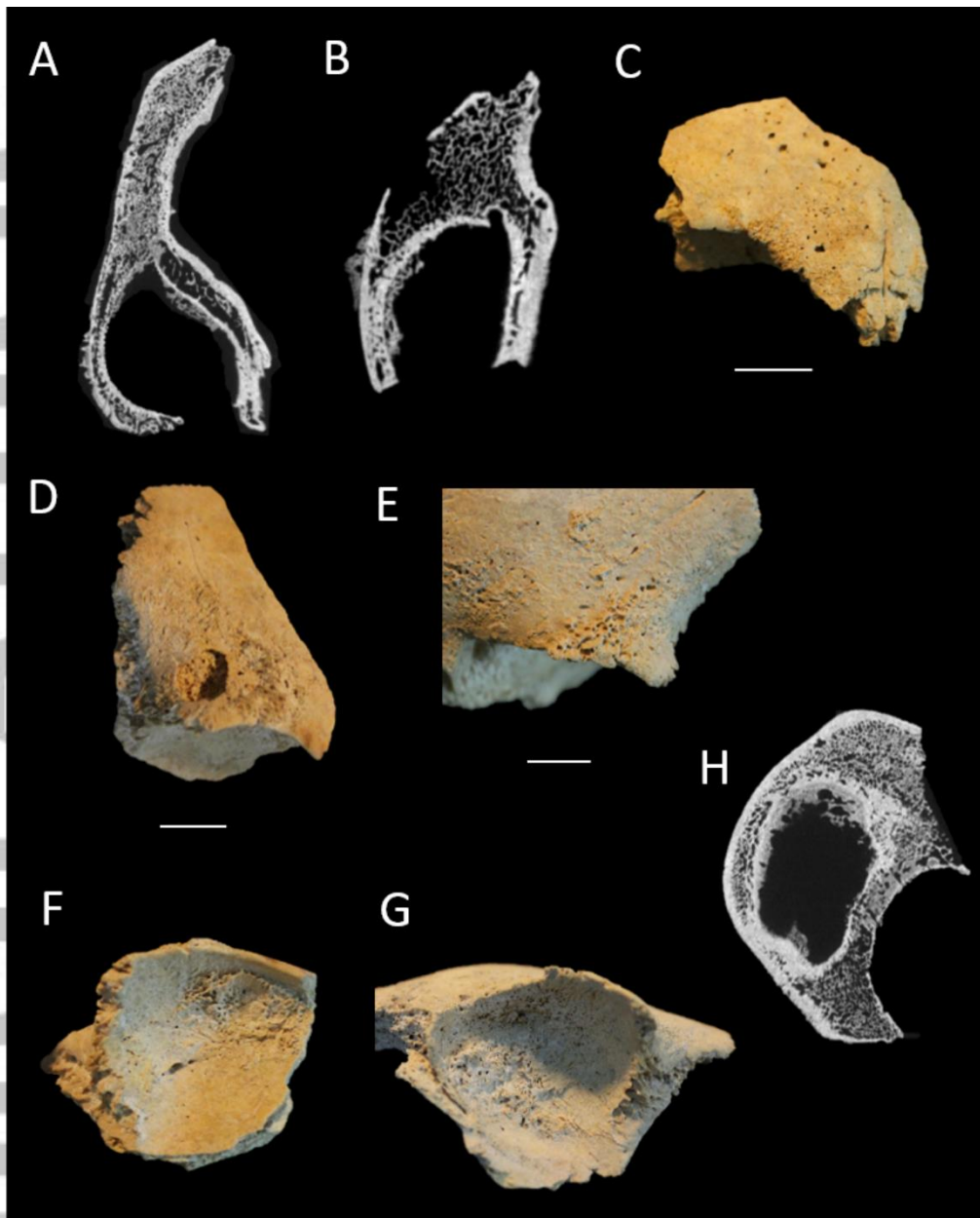

Fig. 3: Images of non-adult cranial elements displaying periosteal lesions diagnostic and suggestive of scurvy, a: μ CT sagittal cross-section of through the glabella and left orbit (FB0039); b: μ CT sagittal cross-section through lateral aspect of right orbit (FB0040); c: fragment of frontal bone displaying glabella region, frontonasal suture and extant medial portion of right supraorbital margin (FB0039); d: lateral aspect of right supraorbital margin (FB0039); e: lateral aspect of left supraorbital margin (FB0040); f: inferior view of left orbital roof (FB0039); g: inferior view of right orbital roof (FB0040); h: μ CT orthogonal plane cross-section of left frontal sinus (FB0039). Scale bar: 1 cm (photographs only). Photographs by Jess E. Thompson and cross-sectional images produced by John S. Magnussen.

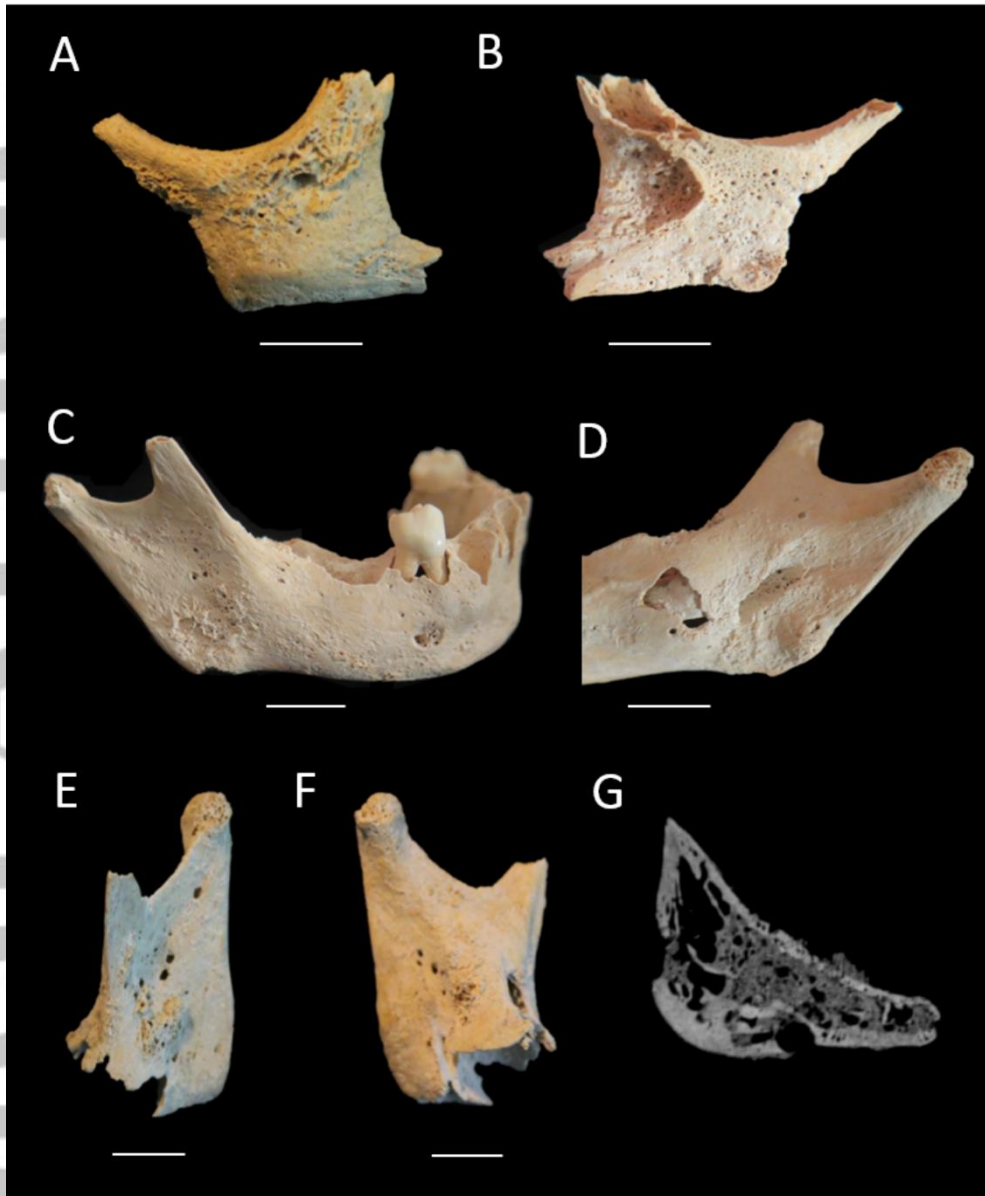

Fig. 4: Images of non-adult elements displaying periosteal lesions diagnostic and suggestive of scurvy, a: anterior view of left zygoma (FB0042); b: posterior view of left zygoma; c: right lateral view of mandible (FB0042); d: right medial view of mandible; e: antero-lateral view of left mandibular ramus; f: medial view of left mandibular ramus; g: μ CT sagittal cross-section through right ramus. Scale bar: 1 cm (photographs only). Photographs by Jess E. Thompson and cross-sectional images produced by John S. Magnussen.

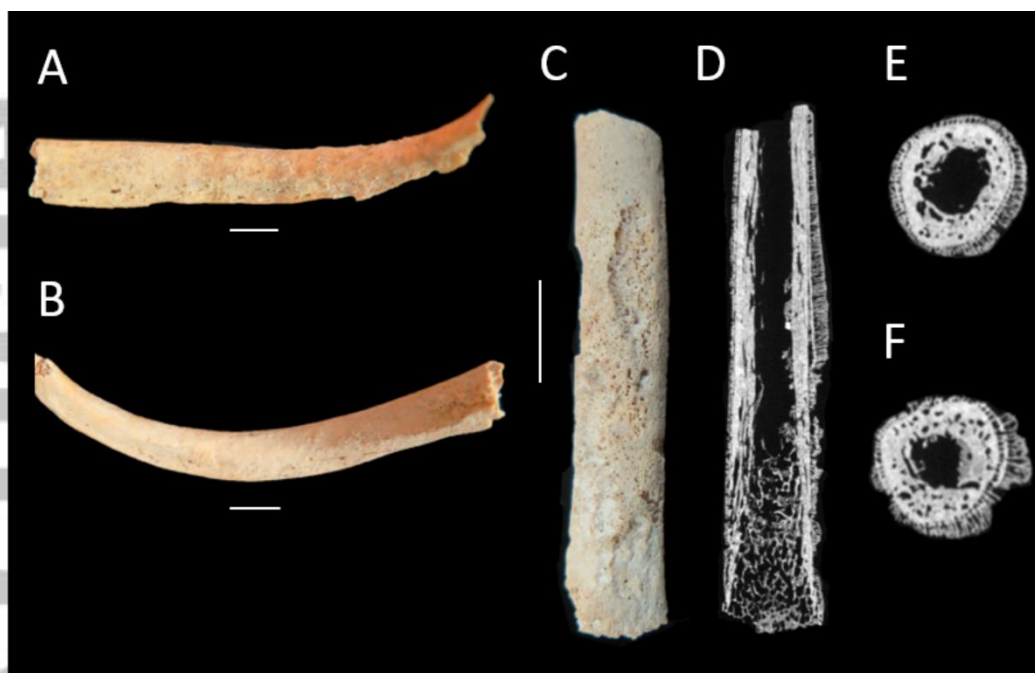

Fig. 5: Images of non-adult post-cranial elements displaying periosteal lesions diagnostic and suggestive of scurvy, a: internal aspect of right rib (FB0044); b: internal aspect of left rib (FB0043); c: distal ulna fragment (FB0045); d: μ CT sagittal cross-section of ulna; e: transverse cross-section of ulna at proximal aspect of extant element; f: transverse cross-section of ulna at mid-point of extant portion of element. Scale bar: 1 cm (photographs only). Photographs by Jess E. Thompson and cross-sectional images produced by John S. Magnussen.

Table 1: Summary of non-adult pathological elements from context (960).

Element & ID	Side	Preservation	Description	Age
Frontal FB0039 & FB0040	Axial	Fair	Several fragments of frontal which refit. Some taphonomic damage to lesions and element	Young child
Zygoma FB0041	Left	Fair	Complete except for fragmented frontal process	Young child
Mandible FB0042	Axial	Good	Two fragments which refit	Young child
Rib FB0043	Left	Good	Middle-lower order rib diaphysis	Young child
Rib FB0044	Right	Fair	Lower order rib diaphysis	Young child
Ulna FB0045	Unknown	Fair	Fragment of distal third of diaphysis	Young child

Table 2: Summary of lesion/s location, type and healing status on all non-adult elements.

†=lesion only visible via micro-CT.

Element	Side	Bilateral?	Lesion/s location	Lesion type	Healing status
Frontal	Axial	Yes	Floor of anterior cranial fossa; frontal sinus†; orbital roofs; surrounding supra-orbital margins, endocranial aspect of frontal squama	Proliferative	Active
Zygoma	Left	Unknown	Full extent of anterior, posterior and superior aspects	Mixed	Mixed
Mandible	Axial	Yes	Anterior and lateral aspects of the corpus; right coronoid process; buccal and lingual aspects of the rami, including gonial angle and mylohyoid groove	Mixed	Mixed
Rib (middle-lower order)	Left	Unknown	Pleural and external aspects of corpus	Mixed	Mixed
Rib (lower order)	Right	Unknown	Pleural, external and superior aspects of corpus	Mixed	Mixed
Ulna	Unknown	Unknown	Encircling extant portion of the distal half of the diaphysis. Localised elevations from the cortex indicate subperiosteal haematoma†	Proliferative	Active

Table 3: Differential diagnosis for non-adult elements.

Aetiology	Diagnostic and characteristic features	Features present?	References
Intra-cranial infection	Localised sclerosis surrounding a central sequestrum	No	Ortner 2003, pp. 192–194
Metastatic neuroblastoma	Metastases display hair-on-end appearance on the cranium and layered appearance on long bones and are often lytic	No	Ortner 2003, pp. 536–537
Non-specific meningitis	Endocranial lesions surrounding the meninges. May be associated with epidural haematoma	Yes	Lewis 2004; Schultz 1993
	Chronic cases may be associated with osteopenia or disuse atrophy	No	Lewis 2004
Infantile cortical hyperostosis (ICH)	Periosteal new bone deposition in individuals before 1 year of age. The condition may reoccur for several years with manifestations including interosseous bridging, mandibular asymmetry, radial head dislocation, and tibial bowing	No features of recurrent ICH are observed on the available elements	Aufderheide & Rodriguez-Martin 1998, p. 364; Blank 1975; Caffey & Silverman 1945; Lewis 2018, pp. 145–147; Ortner 2003, p. 417; Rana et al. 2009;
	Woven periosteal new bone deposited in concentric layers, separated from the cortex. Lesions commonly on mandible, scapula, clavicle, ulna and ribs. Long bone lesions spare the epiphyses. Cortical thickness doubles or triples in size and the medullary cavity can widen. Cranial lesions may also result in thickened cortex and result in delayed fontanelle closure	No. Lesions represent reactive spicular bone growth. Cortical thickness is increased on the ulna, but the medullary cavity has not widened	
	In cases of multiple lesions, they are likely to be asymmetrical on the long bones	Uncertain. Lesions are symmetrical where they can be assessed	
	Affected bones may become osteoporotic	No	
Iron-deficiency anaemia	Porous hypertrophic cranial lesions, especially on the ectocranial surface of the frontal and parietal bones and orbital vaults, and occasionally on the zygomae. Resorption of the outer table, marrow hyperplasia and enlargement of the diploë are also common	Pitting in the orbital roofs alongside periosteal new bone deposition is present, but is not associated with resorption or marrow hyperplasia	Aksoy et al. 1966; Ortner 2003, pp. 369–372; Stuart-Macadam 1989, p. 215
	Post-cranial changes include osteoporosis, especially in the elbow, and coarse trabecular striations	No	

Leukaemia	Diffuse osteolytic lesions and porosity, enlargement of vascular foramina, and fine periosteal new bone especially on long bones and ribs. Can be associated with cortical resorption	No, the new bone deposition is not associated with any lytic lesions	Lewis 2018, pp. 206–207; Ortner 2003, p. 376
	Radiolucent band on metaphyseal side of growth plate	Metaphyses are absent	
	Generalised osteopenia	No	
Tuberculosis	Cranial lesions in children commonly involve round lytic foci, sometimes with a sequestrum. Resorption of the inferior lateral orbital margin, maxilla, zygoma or mandibular angle may also be seen	No, there is no evidence of infection or resorption	Lewis 2018, pp. 155–164; Ortner 2003, pp. 227–263
	Granulomata in one or more joints, leading to necrosis. Long bone lesions marked by involucrum and sequestrum, with osteoporosis in affected limb/s	No	
	Vertebral body abscesses, lytic lesions and necrosis	Vertebrae are absent	
	Periosteal new bone and lytic lesions on the pleural surface of the ribs.	No. Lesions evident on pleural surfaces but are not lytic	
	Periosteal reactive bone (<i>spina ventosa</i>) on the tubular bones of the extremities	Extremities are absent	
Vitamin C deficiency (scurvy)	Porosity and/or periosteal new bone deposition on the cranium, usually bilateral because of subdural/subperiosteal haemorrhages: endocranial aspect of calvarium; ectocranial aspect of parietals and/or squamous temporals; sphenoid (greater wing, lesser wing, pterygoid plates, foramen rotundum); orbital vaults; zygomae (lateral and posterior); maxillae (anterior, posterior and palatal surfaces); occipital (inferior aspect of <i>pars basilaris</i>)	Yes. Porosity and new bone deposition on all extant cranial elements, including the frontal squama, orbits and zygoma	Brickley & Ives 2006; Brickley & Ives 2008, p. 57; Lewis 2018, pp. 213–218; Ortner & Ericksen 1997; Ortner et al. 1999; Ortner et al. 2001; Ortner 2003, pp. 284–287; Snoddy et al. 2018
	Porosity and/or periosteal new bone deposition on mandible, usually bilateral because of subperiosteal haemorrhages: medial aspect; coronoid process; mylohyoid line; alveolar processes and sockets. Dentition may be loosening and/or lost ante-mortem and may exhibit enamel hypoplasia	Yes, periosteal lesions on the lateral and medial aspect of the rami and corpus. No evidence of AMTL	
	Porosity and/or periosteal new bone deposition on supraspinous and infraspinous fossae of scapulae	Scapulae are absent	

	Fracture and/or enlargement of ribs ('scorbutic rosary') adjacent to costochondral junction. Periosteal new bone deposition on antero-lateral aspect of shaft	Yes, periosteal lesions observed on the pleural and external surfaces of the extant ribs	
	Porosity and/or new bone deposition on the pelvis, especially the visceral surface of the ilium	Pelvis is absent	
	New bone deposition on long bone metaphyses and diaphyses, especially because of bilateral ossified haematomata. Metaphyseal cupping/flaring	Yes, extensive new bone deposition on ulna with evidence of subperiosteal haematomata on diaphysis. Metaphyses absent	
Vitamin D deficiency (rickets)	Delayed fontanelle closure. Craniotabes. Expansion of diploë and thinning of inner and outer tables. Frontal and parietal bossing. Spiculated new bone deposition and or/porosity on cranial vault and orbits	Spicular new bone deposition is observed on the cranium. Fontanelles are closed, therefore delay cannot be assessed	Brickley & Ives 2008, pp. 103–105; Lewis 2018, pp. 209–213; Mays et al. 2006; Ortner 2003, pp. 393–398; Ortner & Mays 1998
	Medial angulation of the mandibular ramus. Delayed eruption of dentition, enamel hypoplasia and caries	No. Dental eruption does not appear to be delayed	
	Vertebral body compression. Kyphosis or scoliosis, often of T9–L3	Vertebrae are absent	
	Alteration of rib neck angle. Abnormal flattening or curvature of the ribs. Enlargement and beading of costochondral rib junction ('rachitic rosary'). Periosteal new bone deposition on anterior surface. Pigeon chest deformity	Extant portions of ribs are normal in morphology. New bone deposition is on the pleural and external surfaces, and the costochondral junction is not present to assess	
	Abnormal curvature/concavity of ilium. Deformity due to delayed growth	Pelvis is absent	
	Flaring, cupping and fraying of long bone distal metaphyses. Bending deformities (<i>valgus</i> and <i>varus</i>), angulation of the femoral neck and/or knees. Periosteal new bone deposition mid-diaphysis. Generalised osteopenia, growth stunting, fractures, and cortical thinning or thickening may also be observed	Extant portion of ulna diaphysis displays no evidence of bending deformity, and distal metaphysis is not preserved. Cortical thickening is observed	

Table 4: Scurvy in non-adults and adults from Neolithic to Early Bronze Age contexts.

Site	Period	Evidence	Reference
Basta, Jordan	PPNB, 7550–5040 cal BC	“at least one or possibly two children”, but diagnostic evidence not presented	Schultz, 1987
Hódmezővásárhely –Gorzsa, Hungary	Early Neolithic, 5950–5400 BC	Neonate: diffuse porosity on the cranium, mandible, scapulae, clavicae and long bones, alongside <i>cribra orbitalia</i> . Infant (6 months): porosity and proliferative new bone deposition on the cranium, scapulae and long bones	Masson, 2014
Nag-el-Carmila, Egypt	Predynastic, 3800–3600 BC	Infant (1 year±4 months): diffuse bilateral subperiosteal lesions on cranial elements, humeri, radii and femora	Pitre, Stark, & Gatto, 2016
Alepotrypa Cave, Greece	Late Neolithic, 5000–3200 BC	9 non-adults and 36 adults with porotic hyperostosis and <i>cribra orbitalia</i> , some of which may be attributed to scurvy, possibly co-morbid with anaemia, although no diagnostic evidence is presented	Papathanasiou 2005
El Portalón, Spain	Chalcolithic , 3080–3070 BC	Child (6–7 years): two periods of growth interruption (1–3 years and 3–5 years), the latter of which was suggested to be the result of scurvy. Porosity on ectocranial surface, sphenoid, palate, maxillary alveoli, mandible. <i>Cribr orbitalia</i> in left orbit.	Castilla, Carretero, Gracia, & Arsuage, 2014
West Tump long barrow, England	Early Neolithic, 3770–3630 BC	Infant: new bone deposition on orbital roof	Smith and Brickley, 2009, pp. 120–121
Fromefield long barrow, England	Early Neolithic	Neonate: new bone deposition on the palate and extensive postcranial porosity	Cuthbert, 2019, p. 117
Belas Knap long barrow, England	Early Neolithic, 3900–3500 BC	Infant: new bone deposition on orbital roof	Cuthbert, 2019, p. 113
Hazleton North long barrow, England	Early Neolithic, 3695–3620 cal BC	Two infants and two children. Infant 1: porosity and new bone in orbital roof. Infant 2 (9 months): porosity across maxilla and internal surface of mandible.	Cuthbert, 2019, pp. 113–5

		<p>Child 1 (5–6 years): porosity on ectocranial surface of frontal bone, palate, and orbit.</p> <p>Child 2 (8 years): bilateral orbital roof porosity; porosity on temporal bone and sphenoid</p>	
Isbister ('Tomb of the Eagles'), South Ronaldsay, Orkney	Early Neolithic, 3380–2835 cal BC	Neonate with diffuse postcranial periosteal lesions. At least 4 older children and 15 adults present porosity on the greater wing of the sphenoid.	Lawrence, 2012
Barrow Clump, England	Early Bronze Age, 2200–1970 cal BC	Child (2 years): porosity and new bone deposition on endo- and ectocranial surfaces, porosity on sphenoid, new bone deposition on orbital roofs, porosity on maxilla and mandible, woven bone on left tibia	Mays, 2008
Quiani 7, South America	Early Formative Period, 1650–1250 BC	<p>T15 (32–36 weeks prenatal weeks): porous new bone on sphenoid, mandible long bones and ilia, and thick new bone on all ribs, craniotables, possible osteopenia</p> <p>T17 (F, 20–34 years): porosity and new bone on maxillae, sphenoid, orbital roofs and interior mandible.</p> <p>T17a (40 prenatal weeks): porous new bone in orbital roofs, lateral mandible, sphenoid, scapulae, endocranial surface of cranial elements, thick new bone on lateral shafts of ribs, porous new bone on all long bone diaphyses and ilia, possible osteopenia.</p> <p>T18 (38–40 prenatal weeks): porous new bone on endocranial surface of parietal, lateral and anterior mandible, scapulae, thick new bone on lateral shafts of ribs, porous new bone on all long bone diaphyses, possible osteopenia</p> <p>T19 (1.5 months): porous new bone on sphenoid, right orbital roof, microporosity on maxillae, thick new bone on lateral shafts of ribs, porous new bone on all long bone diaphyses, endochondral porosity, craniotables, porotic hyperostosis, possible osteopenia</p>	Snoddy, Halcrow, Buckley, Standen, & Arriaza, 2017