# ARTICLE IN PRESS

Hellenic Journal of Cardiology xxx (xxxx) xxx

Contents lists available at ScienceDirect



Hellenic Journal of Cardiology

journal homepage: http://www.journals.elsevier.com/ hellenic-journal-of-cardiology/

## Correspondence

# Uncovered non-apposed side-branch struts in a bifurcation lesion: a nidus for late stent thrombosis

Keywords: Optical coherence tomography shear rate 3D reconstruction acute coronary syndrome

A 67-year-old patient was admitted with acute lateral ST-elevation myocardial infarction. The patient had a history of a bifurcation procedure to his left anterior descending (LAD) and 1<sup>st</sup> diagonal (D1) vessels 5 years ago, because of stable angina symptoms. The technique used was main branch (LAD) cross-over stenting with a Firebird-2<sup>™</sup> (Microport Shanghai, China) 3.5  $\times$  13 mm drug-eluting stent without post stent kissing balloon inflation (KBI). The angiographic results were excellent (online video 1). The patient received dual antiplatelet treatment (DAPT) for 14 months - when he had an unremarkable routine follow-up angiogram (online video 2); and then, he continued aspirin treatment until the event. Urgent coronary angiography at the event demonstrated a filling defect at the ostium of D1 (Panels B<sub>1-2</sub>, online video 3). To further assess this defect, optical coherence tomography (OCT) was performed in both LAD and D1. OCT in the LAD demonstrated a wellexpanded stent; there was no strut malapposition and all the struts were well covered - apart from these at the orifice of D1 (Panels A1-3, online video 4). OCT in D1 showed a diseasefree vessel with a thrombus at its ostium starting from the struts of the stent implanted in the LAD (Panels C<sub>1-3</sub>, online video 5). In view of these findings, kissing balloon inflation was performed in LAD and D1 (3.75  $\times$  10 mm in LAD with 2.0  $\times$  15 mm in D1), to open the orifice of D1 and appose the struts over the side branch to the vessel wall. The patient was discharged with dual antiplatelet therapy for one year and standard secondary prevention therapy; up to now, he is symptom-free at three years follow-up.

To elucidate the pathophysiological mechanisms leading to this event, anatomical model reconstruction of the LAD-D1 vessels was performed from the OCT and angiographic data acquired at the time of the event (Panel D). The model was then used to perform a computational blood flow simulation, from which the shear stress and shear rate distribution were estimated (Panels  $E_{1-4}$ ). As shown

in Panels E<sub>2-4</sub>, the uncovered struts at the ostium of D1 caused flow separation that resulted in increased shear rate (>5000 s<sup>-1</sup>) in this area; while distally to the carina, at the D1, there was an area of recirculation zones and low shear stress (<1 Pa) values (online videos 6–8).

A high shear rate leads to the accumulation of platelets and adhesion molecules toward the vessel wall – creating a prothrombotic environment and changing the globular structure of the von Willebrand factor, leading to its elongation that facilitates platelet adhesion. Moreover, a low shear stress environment causes endothelial dysfunction and acute inflammation that promotes platelet aggregation and thrombosis.<sup>1</sup>

In our case, the struts at the orifice of D1 appear to create flow disturbances and high shear rate with further recirculation zones at the vicinity of this segment that resulted in low shear stress values at the wall of D1, near the carina. We hypothesize that this hemodynamic environment and possible external triggers that increased blood thrombogenicity led to an event at 5 years post stent implantation.<sup>2</sup>

The optimal treatment strategy of this patient is open to debate. Prolonged dual antiplatelet therapy can be considered in patients with acute coronary syndrome; but not in this case, as the index procedure was performed for stable angina symptoms.<sup>3,4</sup> In addition, registry data have failed to demonstrate a prognostic benefit of KBI after single stent implantation in the main vessel and its major side branch.<sup>5</sup> Based on this evidence, the 15<sup>th</sup> consensus document from the European Bifurcation Club does not recommend routine KBI in this setting.<sup>6</sup> Moreover, bench studies have shown that the recrossing location of the side branch guidewire has significant implications on stent apposition post KBI. Recrossing through the proximal cell at the orifice of the side branch is associated with strut deflection leading to an unfavorable hemodynamic milieu, while distal cell recrossing is related to better vessel coverage and strut apposition.<sup>7</sup> The OPTIMUM study that randomized 110 patients to angiography and distal wire recrossing under the OCT guidance showed a better stent apposition at the bifurcation site in the OCT-guided group.<sup>8</sup> Further research is required to examine whether this approach improves shortand long-term outcomes before advocating OCT-guided KBI after single stent percutaneous coronary intervention in a bifurcation lesion.

## Funding

Chongying Jin is funded by the Natural Science Foundation of Zhejiang Province of China (Nos. LY17H020007); AR, AB, and CB are funded by Barts NIHR Biomedical Research Centre, London, UK.

### https://doi.org/10.1016/j.hjc.2021.07.002

Please cite this article as: C. Jin, R. Torii, A. Ramasamy *et al.*, Uncovered non-apposed side-branch struts in a bifurcation lesion: a nidus for late stent thrombosis, Hellenic Journal of Cardiology, https://doi.org/10.1016/j.hjc.2021.07.002

Peer review under responsibility of Hellenic Society of Cardiology.

<sup>1109-9666/© 2021</sup> Hellenic Society of Cardiology. Publishing services by Elsevier B.V. This is an open access article under the CC BY-NC-ND license (http://creativecommons.org/licenses/by-nc-nd/4.0/).

## **ARTICLE IN PRESS**

### C. Jin, R. Torii, A. Ramasamy et al.

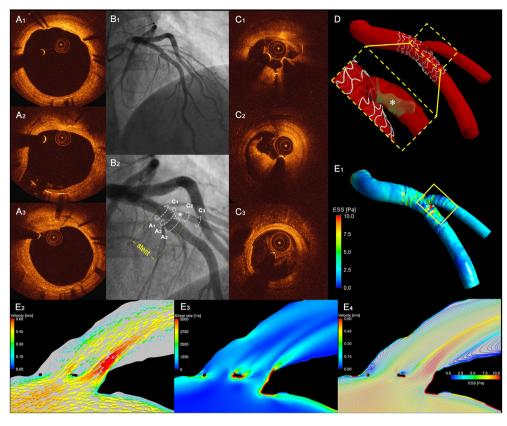

**Panel.** A<sub>1</sub>-A<sub>3</sub>: OCT images showing a fully covered stent in the LAD coronary artery and uncovered non-apposed struts at the ostium of the D1;  $B_1-B_2$ : Coronary angiography at the time of the event; the location of thrombus is indicated with an asterisk;  $C_1-C_3$ : OCT images showing a disease-free diagonal and the presence of thrombus starting from the uncovered stent struts; **D**: Three-dimensional reconstruction of the stented segment; the asterisk indicates the presence of thrombus;  $E_1$ : Color-coded display of the time- averaged shear stress distribution; high values are noted in the carina;  $E_2-E_4$ : Velocity profiles at the bifurcation site; the protruding struts created flow separations that resulted in high shear rate values in this location; distal to the protruding struts, flow stagnation and recirculation zones are noted in the diagonal that created a low shear stress environment.

## **Conflicts of interest**

All authors have no conflicts of interest to declare related to this article.

## Appendix A. Supplementary data

Supplementary data to this article can be found online at https://doi.org/10.1016/j.hjc.2021.07.002.

#### References

- Ng J, Bourantas CV, Torii R, et al. Local Hemodynamic Forces After Stenting: Implications on Restenosis and Thrombosis. Arterioscler Thromb Vasc Biol. 2017;37(12):2231–2242.
- Woodhouse PR, Khaw KT, Plummer M, Foley A, Meade TW. Seasonal variations of plasma fibrinogen and factor VII activity in the elderly: winter infections and death from cardiovascular disease. *Lancet.* 1994;343(8895):435–439.
- Neumann FJ, Sousa-Uva M, Ahlsson A, et al. 2018 ESC/EACTS Guidelines on myocardial revascularization. *Eur Heart J.* 2019;40(2):87–165.
- Veron-Esquivel D, Batiz-Armenta F, Cazares-Diazleal AC, et al. Validation of DAPT score for prolonged dual antiplatelet therapy in patients with acute myocardial infarction. *Hellenic J Cardiol.* 2019;60(5):296–302.
- Nishida K, Toyofuku M, Morimoto T, et al. Prognostic impact of final kissing balloon technique after crossover stenting for the left main coronary artery: from the AOI-LMCA registry. *Cardiovasc Interv Ther.* 2019;34(3):197–206.
- Burzotta F, Lassen JF, Lefèvre T, et al. Percutaneous coronary intervention for bifurcation coronary lesions: the 15th consensus document from the European Bifurcation Club. *Euro Interven*. 2021;16(16):1307–1317.
- 7. Foin N, Torii R, Alegria E, et al. Location of side branch access critically affects results in bifurcation stenting: Insights from bench modeling and computational flow simulation. *Int J Cardiol.* 2013;168(4):3623–3628.

 Onuma Y, Kogame N, Sotomi Y, et al. A Randomized Trial Evaluating Online 3-Dimensional Optical Frequency Domain Imaging-Guided Percutaneous Coronary Intervention in Bifurcation Lesions. *Circ Cardiovasc Interv.* 2020;13(12), e009183.

### Chongying Jin<sup>#</sup>

Department of Cardiology, Sir Run Run Shaw Hospital, School of Medicine, Zhejiang University, Zhejiang, China

Department of Cardiology, Barts Heart Centre, Barts Health NHS Trust, London, UK

Centre for Cardiovascular Medicine and Devices, William Harvey Research Institute, Queen Mary University London, UK

## Ryo Torii#

Department of Mechanical Engineering, University College London, London, UK

Anantharaman Ramasamy

- Department of Cardiology, Barts Heart Centre, Barts Health NHS Trust, London, UK
  - Centre for Cardiovascular Medicine and Devices, William Harvey Research Institute, Queen Mary University London, UK

#### Pieter Kitslaar

Division of Image Processing, Department of Radiology, Leiden University Medical Center, Leiden, The Netherlands

## Guosheng Fu

Department of Cardiology, Sir Run Run Shaw Hospital, School of Medicine, Zhejiang University, Zhejiang, China

Please cite this article as: C. Jin, R. Torii, A. Ramasamy *et al.*, Uncovered non-apposed side-branch struts in a bifurcation lesion: a nidus for late stent thrombosis, Hellenic Journal of Cardiology, https://doi.org/10.1016/j.hjc.2021.07.002

# **ARTICLE IN PRESS**

Hellenic Journal of Cardiology xxx (xxxx) xxx

Institute of Cardiovascular Sciences, University College London, London, UK

\* Corresponding author: Christos Bourantas, MD PhD, Consultant Cardiologist, Barts Heart Centre, Barts Heart Centre, West Smithfield, London EC1A 7BE, UK.,Phone: +44 20 7377 7000. *E-mail address:* cbourantas@gmail.com (C.V. Bourantas).

> 18 February 2021 Available online xxx

C. Jin, R. Torii, A. Ramasamy et al.

Andreas Baumbach Department of Cardiology, Barts Heart Centre, Barts Health NHS Trust, London, UK

Centre for Cardiovascular Medicine and Devices, William Harvey Research Institute, Queen Mary University London, UK

Yale University School of Medicine, New Haven, USA

Christos V. Bourantas<sup>\*</sup> Department of Cardiology, Barts Heart Centre, Barts Health NHS Trust, London, UK

Centre for Cardiovascular Medicine and Devices, William Harvey Research Institute, Queen Mary University London, UK

<sup>#</sup> The first two authors contributed equally to the preparation of this article.