



University of Kentucky
UKnowledge

Internal Medicine Faculty Publications

Internal Medicine

6-21-2019

Thalidomide for the Treatment of Metastatic Hepatic Epithelioid Hemangioendothelioma: A Case Report with a Long Term Follow-up

Felipe Salech
University of Chile, Chile


Sebastián Valderrama
Pontificia Universidad Católica de Chile, Chile

Bruno Nervi
Pontificia Universidad Católica de Chile, Chile

Juan Carlos Rodriguez
Pontificia Universidad Católica de Chile, Chile

Danny Oksenberg
University of Chile, Chile

Follow this and additional works at: https://uknowledge.uky.edu/internalmedicine_facpub

 Part of the [Gastroenterology Commons](#), [Hepatology Commons](#), and the [Internal Medicine Commons](#)
See next page for additional authors

[Right click to open a feedback form in a new tab to let us know how this document benefits you.](#)

Repository Citation

Salech, Felipe; Valderrama, Sebastián; Nervi, Bruno; Rodriguez, Juan Carlos; Oksenberg, Danny; Koch, Alvaro; Smok, Gladys; Duarte, Ignacio; Pérez-Ayuso, Rosa María; Jarufe, Nicolás; Martínez, Jorge; Soza, Alejandro; Arrese, Marco; and Riquelme, Arnoldo, "Thalidomide for the Treatment of Metastatic Hepatic Epithelioid Hemangioendothelioma: A Case Report with a Long Term Follow-up" (2019). *Internal Medicine Faculty Publications*. 254.

https://uknowledge.uky.edu/internalmedicine_facpub/254

This Article is brought to you for free and open access by the Internal Medicine at UKnowledge. It has been accepted for inclusion in Internal Medicine Faculty Publications by an authorized administrator of UKnowledge. For more information, please contact UKnowledge@lsv.uky.edu.

Thalidomide for the Treatment of Metastatic Hepatic Epithelioid Hemangioendothelioma: A Case Report with a Long Term Follow-up

Digital Object Identifier (DOI)

[https://doi.org/10.1016/S1665-2681\(19\)31596-0](https://doi.org/10.1016/S1665-2681(19)31596-0)

Notes/Citation Information

Published in *Annals of Hepatology*, v. 10, issue 1.

Copyright © 2011 Fundación Clínica Médica Sur, A.C.

This is an open access article under the CC BY-NC-ND license (<https://creativecommons.org/licenses/by-nc-nd/4.0/>).

Authors

Felipe Salech, Sebastián Valderrama, Bruno Nervi, Juan Carlos Rodriguez, Danny Oksenberg, Alvaro Koch, Gladys Smok, Ignacio Duarte, Rosa María Pérez-Ayuso, Nicolás Jarufe, Jorge Martínez, Alejandro Soza, Marco Arrese, and Arnoldo Riquelme

Thalidomide for the treatment of metastatic hepatic epithelioid hemangioendothelioma: A case report with a long term follow-up

Felipe Salech,^{*} Sebastián Valderrama,[†] Bruno Nervi,[‡] Juan Carlos Rodríguez,[†]
 Danny Oksenberg,[§] Alvaro Koch,^{||} Gladys Smok,[¶] Ignacio Duarte,^{**} Rosa María Pérez-Ayuso,^{††}
 Nicolás Jarufe,^{‡‡} Jorge Martínez,^{‡‡} Alejandro Soza,^{††} Marco Arrese,^{††} Arnoldo Riquelme^{††,*}

^{*} Department of Medicine, [§] Gastroenterology, and [¶] Pathology,
 University of Chile Clinical Hospital, Santiago, Chile. [†] Departments of Internal Medicine, [‡] Hemato-oncology, ^{**} Pathology, ^{††} Gastroenterology,
 and ^{‡‡} Digestive Surgery, School of Medicine, Pontificia Universidad Católica de Chile. ^{||} Division of Digestive Diseases and Nutrition,
 Department of Internal Medicine, University of Kentucky College of Medicine

ABSTRACT

Hepatic epithelioid hemangioendothelioma (HEH) is an unusual, low-grade malignant vascular tumor of the liver. Here we describe a case of a 40-year-old woman who presented with abdominal pain in the upper right quadrant and giant hepatomegaly, in which imaging studies and a fine-needle liver biopsy confirmed the presence of a large EHE with an isolated lung metastasis. After balancing all possible therapeutic modalities the patient was treated conservatively with thalidomide (300 mg/day). The drug was well tolerated with minimal toxicity and the patient continues on therapy 109 months after treatment was started with no disease progression. Current therapeutic options for HEH are discussed in light of the clinical case with particular emphasis on anti-angiogenic therapies.

Key words. Hepatic tumors. Anti-angiogenic therapy. Endothelial tumors.

INTRODUCTION

Epithelioid hemangioendotheliomas are rare, low-grade malignant neoplasms of endothelial origin that belong to a group of soft tissue vascular tumors with an intermediate clinical course between benign hemangioma and angiosarcoma. This group of tumors was first described by Weiss and Enzinger in 1982¹ and has been observed in both soft tissues and solid organs including liver, lungs, bones, spleen and brain. Although the liver is among the commonest viscera where the tumor has been found, primary hepatic epithelioid hemangioendothelioma (HEH) is considered an extremely rare neoplasm with a reported incidence of less than 0.1 per 100,000 population and less than 200 cases reported

in the literature. The first series of 32 HEH patients was reported in 1984 by Ishak. *et al.*²

Presentation, clinical course and prognosis of HEH can vary widely.³ Although some patients with HEH will present with exclusive hepatic disease, the majority have multifocal disease at diagnosis with extensive intrahepatic tumor burden and extrahepatic metastases.⁴ Given the low frequency of the disease and its variable natural history, there are no current guidelines for management and therapeutic interventions are generally decided on a case by case analysis. In patients with limited intrahepatic disease, local resection is the treatment of choice, with liver transplantation being an alternative in patients with significant tumor burden.⁵⁻⁷ In metastatic disease, treatment options include chemotherapy, radiotherapy, hormone therapy, thermoablation, percutaneous ethanol injection and follow-up with no therapy.^{3,8}

In this report, we describe a case of a patient with HEH metastatic to the lungs who was treated with oral thalidomide therapy and presented no evidence of disease progression after 109 months of follow-up. In light of this case, we discuss current therapeutic options for HEH with emphasis on

Correspondence and reprint request: Arnoldo Riquelme, MD.
 Department of Gastroenterology
 Pontificia Universidad Católica de Chile,
 Marcoleta 367, Santiago, Casilla 114-D
 Tel/Fax number: 56-2-3543820 / 56-2-6397780
 E-mail: arnoldoriquelme@gmail.com

Manuscript received: September 27, 2010.
 Manuscript accepted: November 02, 2010.

using anti-angiogenic therapy which seems to have been successful in arresting the progression of the disease in the current case.

CASE REPORT

A 40-year-old Caucasian woman with HEH was evaluated at the Liver Unit of the Pontificia Universidad Católica de Chile in June 2001. She presented with abdominal pain in the upper right quadrant, asthenia, anorexia and weight loss (15 Kg in six months) and a Karnofsky index of 70 due to limited physical activity that rendered her unable to work with varying amount of assistance needed on daily basis. She had received oral contraceptives for the previous seven years and she had no history of alcohol abuse. The physical examination was remarkable for giant hepatomegaly up to the right pelvis and splenomegaly 8 cm below costal margin. Body weight was 44 kg, she was 1.65 m tall and her body mass index (BMI) was 16.2 kg/m². Laboratory studies showed slightly increased (less than two-times upper normal limit) alkaline phosphatase and γ -glutamyl-transpeptidase. Other standard hematological and biochemical tests were normal. An abdominal CT scan showed diffuse liver enlargement with a single mass that infiltrated extensively the right lobe of the liver with extension into the left lobe. The patient had a secondary lesion in her left lung as well as splenic metastases. An upper endoscopy was normal. A fine-needle liver biopsy was performed and histopathological examination (Figure 1) showed marked cellular atypia and positive staining for the endothelial markers CD31 and CD34 confirming the vascular nature of the tumor and contributing to the diagnosis of HEH. The single lung nodule suspicious for metastasis was excised using a videothoracoscopic approach and histological examination confirmed the diagnosis of epithelioid hemangioendothelioma. After evaluation in the liver clinic, the patient was considered unsuitable for liver transplantation due to confirmed metastatic HEH and not a candidate for loco-regional therapies due to the large tumor burden. Thus and based on its anti-angiogenic effects, thalidomide-based therapy was offered. The starting dose of thalidomide was 200 mg per day, which was increased up to 300 mg per day after a month. The treatment was well tolerated without significant toxicity and with no evidence of peripheral neuropathy. After 3 months of therapy, she reported relief of abdominal pain and a subjective reduction in hepatosplenomegaly. After six months of receiving thalidomide, the patient was

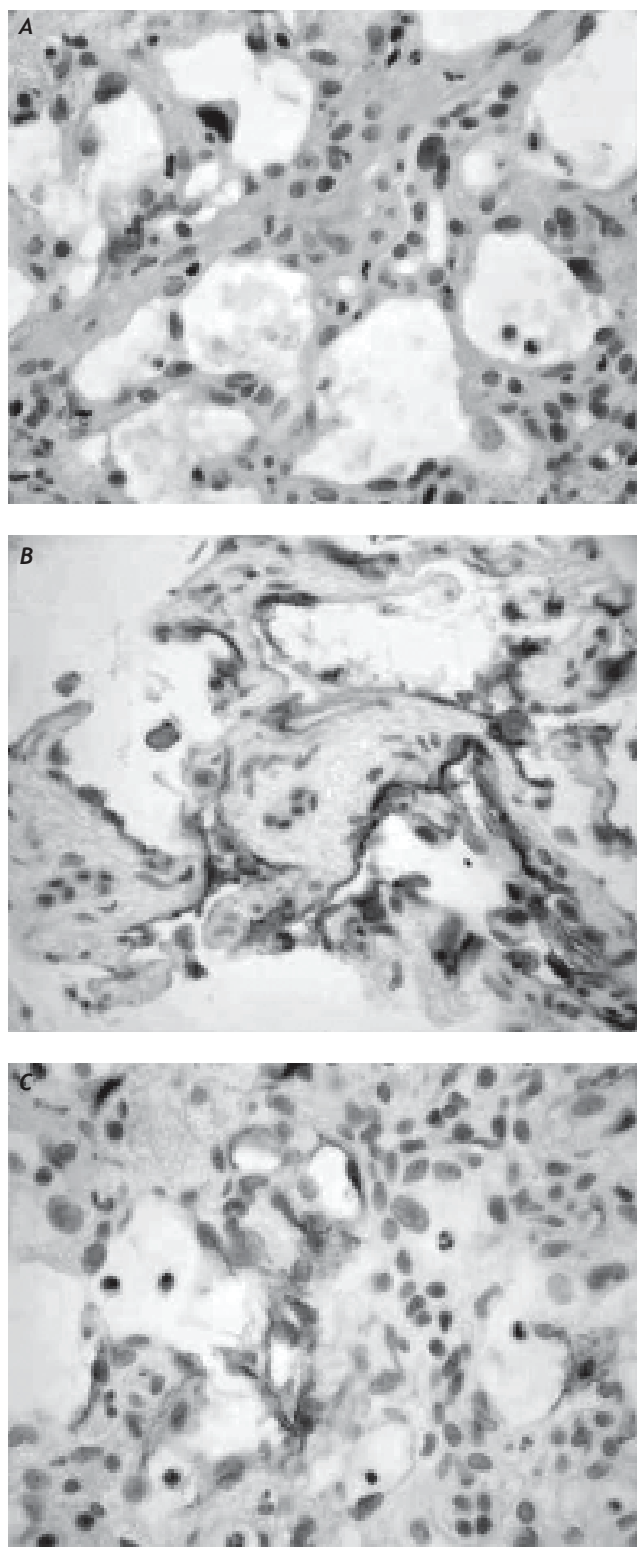

Figure 1. A: Liver tissue involved with epithelioid hemangioendothelioma with significant cytologic atypia (hematoxylin and eosin X 400). B and C: Positive immunohistochemical staining for the endothelial markers CD 31 and CD34 respectively. (X 400).

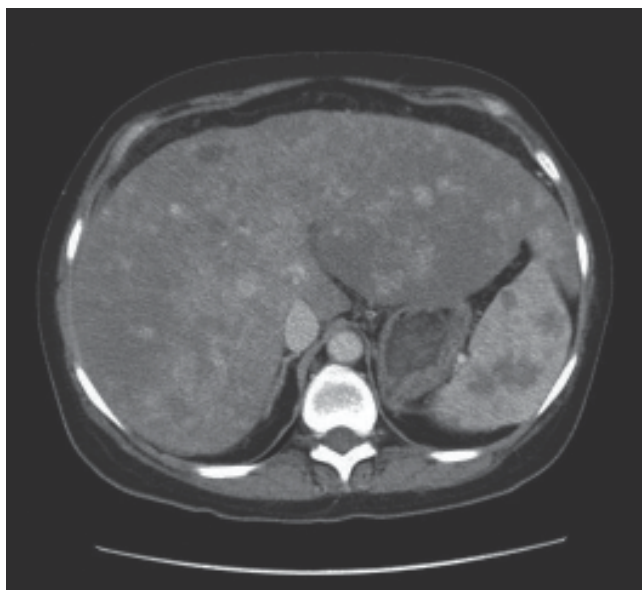

Figure 2. Contrast-enhanced CT scan of the abdomen after 91 months of treatment with thalidomide in a patient with hepatic epithelioid hemangioendothelioma. The tumor burden diminished after therapy compared with baseline CT. Characteristic findings show diffuse hepatosplenomegaly with multiple focal hypervascular, with a target pattern of enhancement in larger lesions in the liver and hypovascular lesions in the spleen.

asymptomatic recovering her normal weight of 62 kg with a BMI of 22.8 kg/m². Physical activity was completely normal with a Karnofsky index of 100 and a successful return to work life. Serial abdominal CT scans performed during the follow-up (at 6, 12, 24, 36, 48 and 91 months). The last CT scan performed after 91 months of treatment showed reduction of the tumor burden of up to 50% of the initial volume (Figure 2). No evidence of recurrent pulmonary metastases was found. After 109 months, the patient remains clinically stable and continues receiving thalidomide at a dose of 300 mg per day with no significant side effects.

DISCUSSION

Epithelioid hemangioendothelioma is an uncommon vascular tumor of the liver with an unpredictable malignant potential and an intermediately aggressive biological course in between benign hemangioma and the highly malignant angiosarcoma.^{3,8} Its etiology and risk factors are not clearly known, but some possible etiologic factors include exposition to oral contraceptives, vinyl chloride, asbestos and the radioactive compound thorium dioxide, major trauma to the liver, viral hepatitis,

primary biliary cirrhosis and alcohol consumption.³ Clinical presentation may vary from asymptomatic to the manifestations of portal hypertension or hepatic failure.^{1,2} At the time of diagnosis, up to 25% of patients are asymptomatic, incidentally diagnosed by radiology images, such as ultrasound, CT scan or MRI of the abdomen.⁹ Common clinical manifestations are right upper quadrant pain, hepatomegaly and weight loss. Physical examination may be normal or reveal hepatomegaly, splenomegaly, jaundice or signs of portal hypertension. In a recent review of 434 HEH cases reported in literature the most common clinical manifestations were right upper quadrant pain (48.6%), hepatomegaly (20.4%), and weight loss (15.6%).³ Most of these signs and symptoms previously described were present in our patient at the time of the diagnosis, but jaundice and portal hypertension were absent.

Laboratory parameters are abnormal in 84% of the patients, with altered liver chemistry tests being most the most common finding.³ Tumor markers (alpha-fetoprotein, carcinoembryonic antigen, and CA 19-9) are characteristically normal and are suitable for ruling out other primary or metastatic liver tumors.

Imaging studies in HEH patients may show solitary or diffuse nodular lesions with variable features on different techniques that suggest the diagnosis.^{9,10} The use of dual-time-point hepatic FDG-PET/CT imaging has also been recently shown to be useful for HEH diagnosis.¹¹ However, definitive diagnosis of HEH requires histopathologic examination.¹³ In general, open wedge or core biopsy is sufficient to encompass the architectural features of HEH. Then, diagnosis is confirmed, as it was in our patient, by immunohistochemical demonstration of endothelial differentiation (Figure 1). In fact, immunohistochemistry staining is positive for endothelial cell surface markers such as CD31, CD34 and factor VIII-related antigen in nearly all cases of HEH (4). Other markers such as the angiogenic vascular endothelial growth factor (VEGF) and its receptors have been found in HEH.¹²

The natural history of the disease is not well understood. Analysis of untreated patients from large series reveals a 5-year survival of only 5%.³ This poor prognosis contrast with isolated reports of no progression or even spontaneous regression of the tumor,¹³ emphasizing the unpredictable malignant potential of HEH. No standard therapeutic strategies are at present established for HEH. Management of the disease depends of the presence of dissemination at the time of the diagnosis.

Clinical series report that at the time of diagnosis roughly 27% of the patients already have disseminated disease.⁴ Tumors restricted to the liver are candidates to surgery, either local resection or liver transplant.^{3,7} At the time of the diagnosis only 9% of patients presents with tumors susceptible to be handled with local resection, consequently liver transplantation has become the treatment of choice in patients with HEH, with clinical series showing encouraging results using this option with survival rates of 73% at 10 years.⁷ HEH is classically considered chemo and radiotherapy resistant and, therefore, these approaches are not considered useful in HEH.¹² In our patient, the presence of extrahepatic disease led us to exclude transplantation as a treatment option and the use of thalidomide as anti-angiogenic therapy was intuitively proposed.¹⁴ At that time, no literature on the topic was available. More recently, at least two reports on the use of thalidomide in patients with EHE have been published. Mascarenhas reported the case of a man of 52 years-old with hemangioendothelioma of the liver with pulmonary metastases, successfully treated with the use of thalidomide¹⁵ and Kassam and Mandell¹⁶ incorporated thalidomide to a chemotherapeutic scheme aiming to achieve an anti-angiogenic effect. In our case we observed a reduction in liver size and a significant improvement of the performance status of the patient and no deterioration after more than nine years of follow-up.

Experimental data suggest that the anti-angiogenic potential of thalidomide is related to the inhibition of VEGF pathway.¹⁴ The fact that VEGF and its receptor has been shown to be present in HEH provide a rationale for the use of thalidomide in HEH.¹² In fact, to target the VEGF pathway with newly-developed agents such as bevacizumab as well as sunitinib, sorafenib, and pazopanib represent promising therapeutic approaches for HEH.^{17,18} Obviously, more studies are needed to confirm the utility of these agents as well as to identify which patients will benefit from them. Nevertheless, given the rarity of HEH and long term follow up needed to observe the progression of the disease or appearance of new lesions, it seems unlikely that controlled studies will be available soon. Based on our limited experience, we suggest that, considering its cost and safety profile, thalidomide is a reasonable option of treatment in patients with metastatic HEH compared with other anti-angiogenic drugs such as bevacizumab.

REFERENCES

1. Lauffer JM, Zimmermann A, Krahenbuhl L, Triller J, Baer HU. Epithelioid hemangioendothelioma of the liver. A rare hepatic tumor. *Cancer* 1996; 78: 2318-27.
2. Ishak KG, Sesterhenn IA, Goodman ZD, Rabin L, Stromeyer FW. Epithelioid hemangioendothelioma of the liver: a clinicopathologic and follow-up study of 32 cases. *Hum Pathol* 1984;15: 839-52.
3. Mehrabi A, Kashfi A, Fonouni H, Schemmer P, Schmied BM, Hallscheidt P, Schirmacher P, et al. Primary malignant hepatic epithelioid hemangioendothelioma: a comprehensive review of the literature with emphasis on the surgical therapy. *Cancer* 2006; 107: 2108-21.
4. Makhoul HR, Ishak KG, Goodman ZD. Epithelioid hemangioendothelioma of the liver: a clinicopathologic study of 137 cases. *Cancer* 1999; 85: 562-82.
5. Rodriguez JA, Becker NS, O'Mahony CA, Goss JA, Aloia TA. Long-term outcomes following liver transplantation for hepatic epithelioid hemangioendothelioma: the UNOS experience from 1987 to 2005. *J Gastrointest Surg* 2008; 12: 110-16.
6. Grossman EJ, Millis JM. Liver transplantation for non-hepatocellular carcinoma malignancy: Indications, limitations, and analysis of the current literature. *Liver Transpl* 2010; 16: 930-42.
7. Lerut JP, Orlando G, Adam R, Schiavo M, Klempnauer J, Mirza D, Boleslawski E, et al. The place of liver transplantation in the treatment of hepatic epithelioid hemangioendothelioma: report of the European liver transplant registry. *Ann Surg* 2007; 246: 949-957; discussion 957.
8. Woodall CE, Scoggins CR, Lewis AM, McMasters KM, Martin RC. Hepatic malignant epithelioid hemangioendothelioma: a case report and review of the literature. *Am Surg* 2008; 74: 64-8.
9. Lin J, Ji Y. CT and MRI diagnosis of hepatic epithelioid hemangioendothelioma. *Hepatobiliary Pancreat Dis Int* 2010; 9: 154-8.
10. Matsushita M, Shimizu S, Nagasawa M, Katayama M, Masui T, Souda K, Kobayashi Y, et al. Epithelioid hemangioendothelioma of the liver: imaging diagnosis of a rare hepatic tumor. *Dig Surg* 2005; 22: 416-18.
11. Kitapci MT, Akkas BE, Gullu I, Sokmensuer C. FDG-PET/CT in the evaluation of epithelioid hemangioendothelioma of the liver: the role of dual-time-point imaging. A case presentation and review of the literature. *Ann Nucl Med* 2010; 24: 549-53.
12. Emamaullee JA, Edgar R, Toso C, Thiesen A, Bain V, Bigam D, Kneteman N, et al. Vascular endothelial growth factor expression in hepatic epithelioid hemangioendothelioma: Implications for treatment and surgical management. *Liver Transpl* 2010; 16: 191-7.
13. Otrrock ZK, Al-Kutoubi A, Kattar MM, Zaatari G, Soweid A. Spontaneous complete regression of hepatic epithelioid haemangioendothelioma. *Lancet Oncol* 2006; 7: 439-41.
14. Matthews SJ, McCoy C. Thalidomide: a review of approved and investigational uses. *Clin Ther* 2003; 25: 342-95.
15. Mascarenhas RC, Sanghvi AN, Friedlander L, Geyer SJ, Beasley HS, Van Thiel DH. Thalidomide inhibits the growth and progression of hepatic epithelioid hemangioendothelioma. *Oncology* 2004; 67: 471-5.
16. Kassam A, Mandel K. Metastatic hepatic epithelioid hemangioendothelioma in a teenage girl. *J Pediatr Hematol Oncol* 2008; 30: 550-2.
17. Belmont L, Zemoura L, Couderc LJ. Pulmonary epithelioid haemangioendothelioma and bevacizumab. *J Thorac Oncol* 2008; 3: 557-8.
18. Park MS, Ravi V, Araujo DM. Inhibiting the VEGF-VEGFR pathway in angiosarcoma, epithelioid hemangioendothelioma, and hemangiopericytoma/solitary fibrous tumor. *Curr Opin Oncol* 2010; 22: 351-5.