

eCommons@AKU

Medical College Documents

Medical College, Pakistan

March 2014

Is surgical spinal decompression for supratentorial GBM symptomatic drop down metastasis warranted? A case report and review of literature

Muhammad Babar Khan *Aga Khan University*

Muhammad Riaz *Aga Khan University*

Muhammad Ehsan Bari *Aga Khan University*

Follow this and additional works at: https://ecommons.aku.edu/pakistan_fhs_mc_mc Part of the <u>Neurology Commons</u>, and the <u>Surgery Commons</u>

Recommended Citation

Khan, M. B., Riaz, M., Bari, M. E. (2014). Is surgical spinal decompression for supratentorial GBM symptomatic drop down metastasis warranted? A case report and review of literature. *Surgical Neurology International*, *5*(1), 1-5. **Available at:** https://ecommons.aku.edu/pakistan_fhs_mc_mc/20

Case Report

Is surgical spinal decompression for supratentorial GBM symptomatic drop down metastasis warranted? A case report and review of literature

Muhammad Babar Khan, Muhammad Riaz, Muhammad Ehsan Bari

Section of Neurosurgery, Department of Surgery, Aga Khan University Hospital, Karachi, Pakistan

E-mail: Muhammad Babar Khan - babarkhan08@gmail.com; Muhammad Riaz - Muhammad.riyaz@aku.edu; *Muhammad Ehsan Bari - Ehsan.bari@aku.edu *Corresponding author

Received: 12 November 13 Accepted: 17 February 14 Published: 27 March 14

This article may be cited as:

Khan MB, Riaz M, Bari ME. Is surgical spinal decompression for supratentorial GBM symptomatic drop down metastasis warranted? A case report and review of literature. Surg Neurol Int 2014;5:40.

Available FREE in open access from: http://www.surgicalneurologyint.com/text.asp?2014/5/1/40/129558

Copyright: © 2014 Khan MB. This is an open-access article distributed under the terms of the Creative Commons Attribution License, which permits unrestricted use, distribution, and reproduction in any medium, provided the original author and source are credited.

Abstract

Background: Symptomatic spinal metastasis from an intracranial primary glioblastoma multiforme (GBM) is very rare. Our literature search identified a total of 42 such patients of which 11 were treated with surgical decompression for spinal metastasis with only one such report from the pediatric age group. Previous studies have reported variable outcomes after surgical management.

Case Description: We report the case of a 16-year-old boy who underwent surgical spinal decompression for spinal metastasis after intracranial GBM. The patient regained motor and autonomic function following surgery and reported improvement in pain. We also present findings from a literature review using the PubMed database from 1985 to June 2013 on this subject and compare radiation therapy with surgical decompression as palliative modalities in such patients.

Conclusion: There are no evidence-based guidelines available on the subject and no treatment regimen has yet demonstrated survival benefit in these patients. Surgical decompression may be a better option for patients with focal resectable lesions and who are medically stable to tolerate the procedure.

Key Words: Decompression, glioblastoma multiforme, laminectomy, metastasis, palliation, spinal cord compression, surgery



INTRODUCTION

Glioblastoma multiforme (GBM) is the most common primary malignant brain tumor.^[3,22] It arises mostly from astrocytes but may also derive from oligodendrocytes.^[11] The peak incidence is at 54 years of age and increases thereafter.^[11] The incidence among 18- to 24-year-olds is about 1 per million and it is even lesser in younger children.^[11] The reported incidence of extra cranial metastasis in these tumors is between 0.4% and 0.5%.^[15] Leptomeningeal and spinal metastasis are even rarer with a relatively poor prognosis.^[12,21,24] Our literature search identified a total of 42 reported cases of spinal drop down metastasis following GBM and only 11 of these patients underwent a surgical spinal decompression. There has only been one such case reported from the pediatric age group.^[11] We report the case of a 16-year-old boy who was initially diagnosed and treated for a left parietooccipital GBM and then developed spinal metastasis for which he underwent surgical spinal decompression. We also review the literature on the efficacy of spinal surgical decompression on clinical outcomes in these patients and report and compare outcomes in patients who received surgical decompression with those who did not.

CASE REPORT

This 16-year-old male child presented with spontaneous onset of headache, nausea, and slight drowsiness since 2 weeks. The neurological examination revealed intact higher mental functions and no cerebellar signs. However, there was a bitemporal heteronymous hemianopia confirmed by perimetry. Power in right upper and lower limb was 4/5 according to Medical Research Council (MRC) scale with positive pronator drift.^[17] The gait was otherwise normal. Magnetic resonance imaging (MRI) showed a left parietooccipital lesion with intraventricular extension [Figure 1]. Both solid and cystic components were present with calcifications marked on the medial aspect. The patient underwent a craniotomy with neuronavigation-guided biopsy of the mass and gross total excision. Intraoperatively, a soft-firm mildly vascular lesion was identified, which was clearly demarcated in most dimensions. A frozen section confirmed the diagnosis of World Health Organization (WHO) grade IV GBM and this was consistent with the final histopathology report. The tumor was Glial fibrillary acidic protein (GFAP)

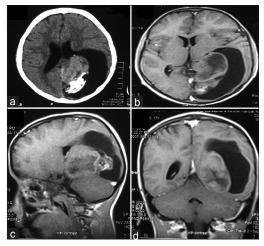

Figure 1: (a) CT scan head; (b-d)TI-contrast enhanced MRI showing a left parietooccipital lesion with intraventricular extension. Both solid and cystic components can be appreciated with calcifications on the medial aspect

and s-100 positive and 40% of the cells showed nuclear positivity with MIB-1 antibody to the Ki-67 antigen (MIB-1). Postoperatively, the patient developed a subtle sensory aphasia. The rest of the hospital course was unremarkable and the patient was discharged in stable condition. The patient received postoperative local radiotherapy with a total dose of 54 grays (Gy).

Eight months later the patient presented with acute onset bilateral lower limb paraplegia. There was a complete loss of sensation in dermatome thoracic 7 (T-7) and T-8. Abdominal and cremasteric reflexes were absent. The power was 0/5 with increased spasticity and 3 + reflexes and normal bulk in both the lower limbs.^[17,25] The Babinski's sign was positive bilaterally and the patient had lost bladder control. An MRI showed recurrence of GBM with multifocal cranial deposits [Figure 2] and spinal MRI showed an intradural extramedullary mass measuring 1.1×5.0 cm in anterioposterior (AP) and craniocaudal dimensions at T-5 to T-7 level with significant cord compression [Figure 3].

The patient underwent a T5-T7 laminectomy and excision of metastatic mass. Intraoperatively, a fragile highly vascular intradural extramedullary mass was noticed and sent for histopathology analysis. The histopathological examination of the mass revealed multiple fragments of a cellular tumor with hemangiopericytomatous vasculature. The cells revealed hyperchromatic round to oval nuclei with scant cytoplasm [Figure 4]. Increased mitotic figures and glycogen were also seen. On immunohistochemical staining, the mass was focally positive for GFAP, epithelial membrane antigen (EMA), cluster of differentiation 99 (CD 99) and Vimentin [Figure 5]. The MIB-1 was raised and a diagnosis of metastatic GBM was made. Postoperatively, the patient showed recovery of autonomic function and the power was 3/5 in both the lower limbs, which gradually improved to 5/5 over the next one month. The patient was given postoperative radiotherapy with a total dose of 28 Gy.

Three months later, the patient presented to the emergency room (ER) with fever of 39°C and seizures since 3 days. He also complained of urinary and fecal incontinence. We evaluated him for these complaints with urine culture, which grew *Escherichia coli* and *Psuedomonas* and the patient was given appropriate

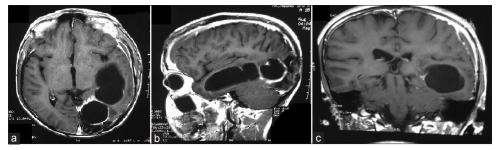

Figure 2: (a-c) TI-contrast enhanced MRI head performed 6 months postoperatively suggestive of recurrent disease

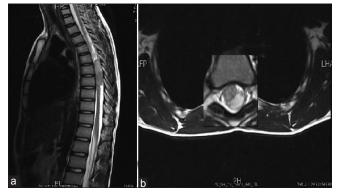

Figure 3: (a) Sagittal section T-2 MRI showing lesion at T5-T7 levels resulting in significant cord compression. (b) Axial section T-2 MRI (with magnification tool of PACS) showing an intradural extra-medullary mass compressing the spinal cord

supportive care and antibiotics and discharged from the hospital once in stable condition.

Three weeks later, the patient presented with severe pain in right arm and loss of sensation, which now involved both the upper arms. The family signed a do not resuscitate (DNR) form and the patient passed away 2 days later following cardiopulmonary arrest after significant brain stem herniation and extension of GBM.

DISCUSSION

The incidence of symptomatic spinal metastasis from a primary intracranial metastasis has been reported between 1% and 2.7%.^[2,21,24] The exact number maybe even higher as GBM is a rapidly progressive disease in which many patients probably die before spinal metastasis become symptomatic. Technological advances have slightly improved the life expectancy of patients with GBM and increased use of MRI may lead to a higher incidence being reported in the future.

The exact mechanism for intramedullary spread remains unclear.^[20] A probable pathway of dissemination includes invasion of the basement membrane and choroid plexus. This theory is supported by reports in literature where increased incidence is associated with tumor presence proximal to ventricular structures and craniotomies.^[7] However, dissemination has been known to occur even without a craniotomy^[1,10,16] and many studies have found that tumor proximity to ventricular system is not an independent risk factor for spinal metastasis.[6,20] The immunocompromised status from adjuvant radiation and chemotherapy may render these patients more prone to metastatic disease.^[20] The spread of GBM has also been reported along white matter tracts.^[8] Mutations in the tumor suppressor gene PTEN, higher MIB-1 labeling index and GFAP expression have been associated with a higher risk for intramedullary metastasis.^[13,15,20] Neurological symptoms such as back pain, gait disorders, sensory and motor deficits are common in patients with drop metastasis

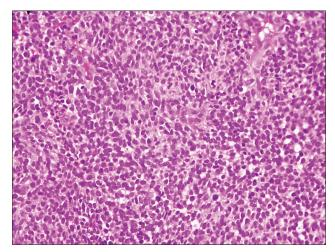

Figure 4: Sheets of atypical cells with hyperchromatic nuclei and increased mitosis (H and E stain, ×400)

and depend on the segment of the cord affected and the long tracts, which are compromised.^[23] The most common neurological deficit is paraperesis.^[23] Spinal metastasis is reported to occur 5-13 months after the diagnosis of primary intracerebral glioma.^[10,21] The median time from diagnosis of GBM to death is less than 2 years.^[20] The median time from diagnosis of spinal metastasis to death was one month, with only one patient surviving for 5 months.^[21] Our patient passed away within a year of diagnosis of GBM and about 4 months after symptomatic spinal metastasis, which is consistent with reports in literature.

The overall survival after a diagnosis of GBM has only marginally improved over the decades. The addition of temozolomide has improved the 5 year survival rate to about 10% as opposed to 1.9% with radiation alone.^[22] Despite temozolamide, 70% of the patients die within 2 years of diagnosis.^[22] Our patient did not receive adjuvant chemotherapy with temozloamide despite recommendation because of financial constraints. This raises questions as to the extent of palliative measures that should be adopted in resource-deprived developing countries and severely hampers our ability to care for these very sick patients.

Consensus exists that younger age and good neurological status at presentation confer better outcomes.^[21] Adjuvant chemotherapy, radiotherapy, and total tumor resection have been shown to increase life expectancy in patients with GBM.^[21] The molecular genetics of GBM may be the most important determinant of patient outcomes. Patients with O6-methylguanine-DNA methyltransferase (MGMT) promoter methylation have a 2-year survival of 48.9% and 5-year survival of 13.8%, as compared with 14.8% and 8.3%, respectively, among those with unmethylated MGMT.^[14]

Many authors have recommended the use of steroids.^[20,23] We also administered steroids to our patient. The outcomes following steroid administration are variable and mostly depend on the outcomes of adjuvant radiotherapy and treatment with temozolomide.

Surgical Neurology International 2014, 5:40

However, it seems reasonable to use steroids in acute settings till appropriate guidelines become available.

At present no evidence-based radiation schedule exists for spinal metastasis of GBM.^[23] Authors have previously described using radiation doses of 20, 21, 30, and 39 Gy. This has generally been of limited advantage in terms of regaining lost function or survival benefit.^[10,12,19,20,23] However, some authors have reported good palliative outcomes in terms of pain relief.^[12]

Surgical spinal decompression with laminectomy has only been described in some case reports^[4,5,9,11,23,24] [Table 1].

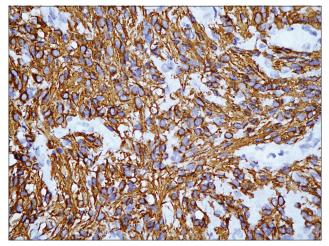

Figure 5: The tumor cells are diffusely positive for GFAP immunostain (×400)

Out of the 11 cases that we found during our literature search, there were 5 male and 5 female patients (gender of 1 patient was not mentioned). The median age at the time of surgery was 34 years (inter-quartile range; IOR = 43.5). Three patients received chemotherapy for their spinal metastasis, while eight patients received radiation therapy. Overall, good palliative outcomes were described in six (54.5%) patients, three (27.3%) patients did not have improvement in symptoms, while the outcomes could not be determined for two (18.2%) patients. At the same time, we identified 31 patients who received radiation therapy or concomitant chemoradiotherapy (CCRT) for their spinal metastasis. Out of these 31 patients, pain relief was significant in only 6 patients (19.4%), no improvement was noticed in 16 patients (51.6%), while outcomes could not be determined for 9 patients (29%). In comparison, less than 20% of the patients who underwent radiation therapy alone reported improvement in symptoms. Our patient also reported significant improvement in symptoms following a surgical spinal decompression. However, this sample size is too small for any meaningful statistical analysis. Moreover, the reports are compiled over more than 25 years and the efficacy of radiation and chemotherapy has changed over time. Also there may be a selection bias favoring those patients for surgical decompression who have focal resectable lesions and are in a relatively better medical condition. In our opinion, treatment should be individualized for every case till uniform evidence-based guideline becomes available on the subject.

Table 1: Previous reports of spinal metastasis with GBM and outcomes ^{[2,4,5,9-11,18,23}	le 1: Previous reports o
---------------------------------------------------------------------------------------------------	--------------------------

Author (year)	Age (sex)	Spinal segment effected	Symptoms	Chemotherapy	Radiotherapy	Improvement in symptoms
Khan <i>et al.</i> (current report)	16, M	Thoracic	Paraplegia, loss of sensation in T7-T8	No	Yes	Yes
Amitendu <i>et al</i> ., 2012	63, F	Lumbar	Bilateral sciatica, lower limb weakness, lower limb weakness	No	No	Yes
	27, M	Sacral	Right sided sciatica	No	No	Yes
Tinchon et al., 2012	Not known	Thoracic	Paraparesis, autonomic dysfunction and sensory level	Yes	Yes	Yes
Arzbaecher <i>et al.</i> , 2007	63, F	Thoracic	Paraplegia, T6 sensory level, absent lower extremity reflexes, gait ataxia, and bowel incontinence	Yes	Yes	No
Jahraus <i>et al.,</i> 2003	6, F	Cervical, Thoracic and Lumbar	Bilateral lower extremity paraperesis	Yes	Yes	No
Hubner <i>et al.</i> , 2001	36, F	Cervical, Lumbar and Sacral	Paraparesis, Bladder incontinence	No	No	Unknown
Hamilton <i>et al</i> ., 1993	70, M	Thoracic	Urinary incontinence, paresthesia and lower limb weakness, sensory level at T10	No	Yes	Yes
Vertosick et al., 1990	21, F	Thoracic	Paraparesis	No	Yes	No
Onda <i>et al.</i> , 1986	42, M	Cervical	Weakness of lower extremities, flaccid paraplegia, sensory impairment below T9, dysuria	No	Yes	Unknown
Bukeo <i>et al.</i> , 1985	32, M	Thoracic	Paraplegia, urinary incontinence	No	Yes	Unknown

GBM: Glioblastoma multiforme

http://www.surgicalneurologyint.com/content/5/1/40

CONCLUSION

No evidence-based guidelines have yet been developed due to the rare incidence of spinal metastasis from a GBM and no treatment regimen has yet demonstrated survival benefit. Treatment modalities need to be individualized to the needs and resources of the patients and hospitals. Surgical decompression may be a better option for patients with resectable focal lesions who are medically stable to tolerate the procedure.

REFERENCES

- Alatakis S, Malham GM, Thien C. Spinal leptomeningeal metastasis from cerebral glioblastoma multiforme presenting with radicular pain: Case report and literature review. Surg Neurol 2001;56:33-7.
- Amitendu S, Mak SK, Ling JM, Ng WH.A single institution experience of the incidence of extracranial metastasis in glioma. J Clin Neurosci 2012;19:1511-5.
- Ammerman JM, Kerr PB, Roberti F. Acute tetraplegia and cardiac arrest following high cervical leptomeningeal metastasis of giant cell glioblastoma. J Clin Neurosci 2011;18:1133-5.
- Arzbaecher J. Spinal metastasis in glioblastoma multiforme: A case study. J Neurosci Nurs 2007;39:21-6.
- Bukeo T, Matsumoto Y, Nishimoto A, Tabuchi K. Spinal epidural metastasis of glioblastoma multiforme: A case report. No Shinkei Geka 1985;13:87-90.
- Elliott JP, Keles GE, Waite M, Temkin N, Berger MS. Ventricular entry during resection of malignant gliomas: Effect on intracranial cerebrospinal fluid tumor dissemination. J Neurosurg 1994;80:834-9.
- Fakhrai N, Czech T, Diekmann K, Fazeny-Dorner B, Birner P, Hainfellner JA, et al. Glioblastoma with spinal seeding. Strahlenther Onkol 2004;180:455-7.
- Geer CP, Grossman SA. Interstitial fluid flow along white matter tracts: A potentially important mechanism for the dissemination of primary brain tumors. J Neurooncol 1997;32:193-201.
- 9. Hamilton M, Tranmer B, Hagen N. Supratentorial glioblastoma with spinal cord intramedullary metastasis. Can J Neurol Sci 1993;20:65-8.
- Hubner F, Braun V, Richter HP. Case reports of symptomatic metastases in four patients with primary intracranial gliomas. Acta Neurochir 2001;143:25-9.

- Jahraus CD, Dishop MK, Bayliff SL, Lee C, St Clair WH. Atypical presentation and progression of glioblastoma multiforme in a 6-year-old girl: Multidisciplinary case report. J Pediatr Hematology Oncol 2003;25:243-7.
- Karaca M, Andrieu MN, Hicsonmez A, Guney Y, Kurtman C. Cases of glioblastoma multiforme metastasizing to spinal cord. Neurol India 2006;54:428-30.
- Kato H, Fujimura M, Kumabe T, Ishioka C, Kanamaru R, Yoshimoto T. PTEN gene mutation and high MIB-1 labeling index may contribute to dissemination in patients with glioblastoma. J Clin Neurosci 2004;11:37-41.
- Lun M, Lok E, Gautam S, Wu E, Wong ET. The natural history of extracranial metastasis from glioblastoma multiforme. J Neurooncol 2011;105:261-73.
- Maslehaty H, Cordovi S, Hefti M. Symptomatic spinal metastases of intracranial glioblastoma: Clinical characteristics and pathomechanism relating to GFAP expression. J Neurooncol 2011;101:329-33.
- Megele R, Gruss P, Buhrmann K. Is extracranial metastatic malignant glioma iatrogenic?. Neurochirurgia 1989;32:157-9.
- Medical Research Council. Aids to the examination of the peripheral nervous system, Memorandum no. 45, Her Majesty's Stationery Office, London. 1981.
- Onda K, Tanaka R, Takeda N. Spinal metastases of cerebral glioblastoma: The value of computed tomographic metrizamide myelography in the diagnosis. Surg Neurol 1986;25:399-405.
- Scoccianti S, Detti B, Meattini I, Iannalfi A, Sardaro A, Leonulli BG, et al. Symptomatic leptomeningeal and intramedullary metastases from intracranial glioblastoma multiforme: A case report. Tumori 2008;94:877-81.
- Shahideh M, Fallah A, Munoz DG, Loch Macdonald R. Systematic review of primary intracranial glioblastoma multiforme with symptomatic spinal metastases, with two illustrative patients. J Clin Neurosci 2012;19:1080-6.
- Stark AM, Nabavi A, Mehdorn HM, Blomer U. Glioblastoma multiforme-report of 267 cases treated at a single institution. Surg Neurol 2005;63:162-9.
- Stupp R, Hegi ME, Mason WP, van den Bent MJ, Taphoorn MJ, Janzer RC, et al. Effects of radiotherapy with concomitant and adjuvant temozolomide versus radiotherapy alone on survival in glioblastoma in a randomised phase III study: 5-year analysis of the EORTC-NCIC trial. Lancet Oncol 2009;10:459-66.
- Tinchon A, Oberndorfer S, Marosi C, Ruda R, Sax C, Calabek B, et al. Malignant spinal cord compression in cerebral glioblastoma multiforme: A multicenter case series and review of the literature. J Neurooncol 2012;110:221-6.
- Vertosick FT Jr, Selker RG. Brain stem and spinal metastases of supratentorial glioblastoma multiforme: A clinical series. Neurosurgery 1990;27:516-21.
- 25 Walker K. Deep Tendon Reflexes. 3rd ed. Clinical Methods: The History, Physical, and Laboratory Examinations. Boston: Butterworths; 1990.