

8-1-2012

Fractionated Stereotactic Radiosurgery Alone for the Treatment of a Papillary Craniopharygioma

Tyler J. Kenning, MD

Thomas Jefferson University, tyler.kenning@jefferson.edu

James J. Evans, MD

*Thomas Jefferson University, James.evans@jefferson.edu*Follow this and additional works at: <http://jdc.jefferson.edu/jhnj> Part of the [Neurology Commons](#)[Let us know how access to this document benefits you](#)

Recommended Citation

Kenning, MD, Tyler J. and Evans, MD, James J. (2012) "Fractionated Stereotactic Radiosurgery Alone for the Treatment of a Papillary Craniopharygioma," *JHN Journal*: Vol. 7: Iss. 1, Article 1.Available at: <http://jdc.jefferson.edu/jhnj/vol7/iss1/1>

This Article is brought to you for free and open access by the Jefferson Digital Commons. The Jefferson Digital Commons is a service of Thomas Jefferson University's [Center for Teaching and Learning \(CTL\)](#). The Commons is a showcase for Jefferson books and journals, peer-reviewed scholarly publications, unique historical collections from the University archives, and teaching tools. The Jefferson Digital Commons allows researchers and interested readers anywhere in the world to learn about and keep up to date with Jefferson scholarship. This article has been accepted for inclusion in *JHN Journal* by an authorized administrator of the Jefferson Digital Commons. For more information, please contact: JeffersonDigitalCommons@jefferson.edu.

Fractionated Stereotactic Radiosurgery Alone for the Treatment of a Papillary Craniopharyngioma

Tyler J. Kenning, MD; James J. Evans, MD

Neurosurgery Department, Thomas Jefferson University, Philadelphia, Pennsylvania

Abstract

The use of radiation treatment (RT) is usually reserved for residual or recurrent craniopharyngiomas, and the role of RT alone and not as an adjunctive therapy to surgery has not been clearly defined. The authors describe a case of a 50-year-old man presenting with a large suprasellar craniopharyngioma with extension into the third ventricle, producing acute hydrocephalus. A ventriculoperitoneal shunt was performed concurrently with an endoscopic biopsy. Treatment with fractionated stereotactic radiosurgery (FSR) resulted in near resolution of the lesion with no evidence of recurrence over six years. A review of RT for the treatment of craniopharyngiomas without surgical resection is performed.

Introduction

Craniopharyngiomas are histologically benign extraaxial epithelial tumors that arise from embryologic remnants of Rathke's pouch.¹² These rare lesions have an estimated incidence of 1.5 per million people per year, but comprise 10-15% of all pediatric brain tumors.^{7,21} Despite their benign histology, craniopharyngiomas cause significant morbidity from damage to the hypothalamus, optic apparatus, and endocrine system. Aggressive treatment is advocated, but the optimal treatment is often debated.

Radical resection is often utilized as a first line treatment due to the frequently large size of these lesions at presentation and associated mass effect.^{6,24} Such surgery, however, can carry a high risk of morbidity with hypothalamic and endocrine dysfunction.²⁶ For this reason, many favor subtotal resection with preservation of adjacent anatomical structures and adjuvant therapies for residual tumor.^{11,18} The use of radiotherapy in isolation for the treatment of craniopharyngiomas is infrequent.

Case Report

A 50-year-old man suffering from two months of headache and neck pain presented to the emergency department with a dramatic deterioration of his vision, limb paresis, and seizures. Cranial imaging demonstrated a 3.7 x 2.5 X 3.2

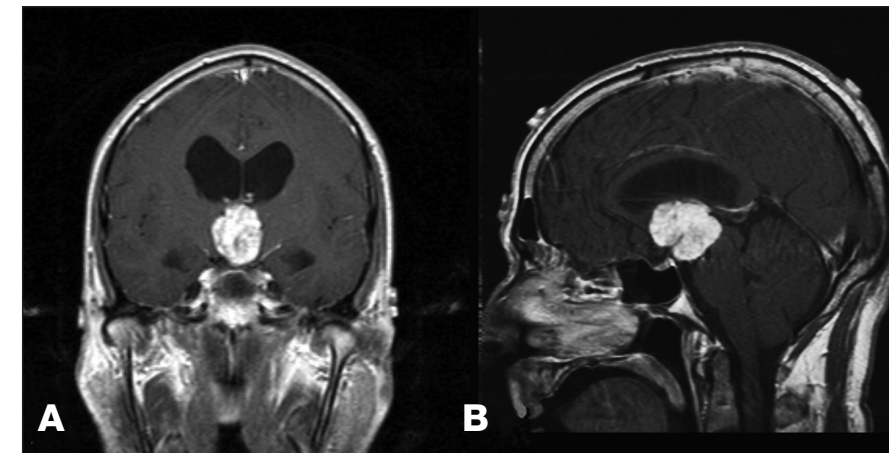

Figure 2

(A) Coronal and (B) sagittal cranial T1WI MRI with gadolinium showing an enhancing suprasellar mass consistent with craniopharyngioma

cm, solid suprasellar mass with extension into the third ventricle, producing acute hydrocephalus (Figures 1 and 2). Through a right frontal burrhole, placement of a ventriculoperitoneal shunt was performed concurrently with an endoscopic biopsy of the third ventricular mass tumor (Figure 3). Intraoperatively, a yellow-colored frond-like mass with a consistency similar to choroid plexus was seen filling the right foramen of Monro. Pathology was consistent with a papillary craniopharyngioma.

The patient was subsequently treated with fractionated stereotactic radiosurgery (FSR) for a total of 54 Gy to the 88% isodose line in thirty 1.8 Gy fractions. Within a month of FSR completion, the tumor volume was reduced by nearly half and continued to diminish on each following imaging study. With six years of follow-up, the lesion continues to demonstrate near resolution with no recurrence and further treatment has not been necessary (Figure 4).

Discussion

The treatment of craniopharyngiomas is highly controversial. This controversy is further fueled by the myriad therapeutic modalities available: cystic drainage, intracavitary chemotherapy, limited resection or gross total resection (GTR), and radiation therapy. The greatest debate exists between those favoring radical surgical excision and those believing that subtotal resection followed by adjuvant therapy is best to spare the potential morbidity associated with aggressive surgery. While criticisms of surgical treatment are

largely based on the results of open approaches, the role of endoscopic endonasal resection in limiting that morbidity is unclear (Figure 5).

Radiotherapy is most often used as an adjunctive treatment for craniopharyngiomas, either in the setting of residual tumor after a subtotal resection or for tumor recurrence. Published series report a local control rate of 79-95% in these patients.^{2,13,14,18,19,22,23} In a review of their craniopharyngioma patients with long-term follow-up, Karavitaki et al. divided 121 patients into four groups: 1) GTR, 2) GTR plus RT, 3) sub-total resection (STR), and 4) STR plus RT. In this cohort, the ten year recurrence-free survival rates were 100%, 100%, 38%, and 77%, respectively.¹¹ These results have been reproduced in the literature examining the newer techniques of fractionated radiation therapy. Typically, 45-55 Gy in 1.8-2.0 Gy fractions are utilized and ten year local control rates for surgery with postoperative FSR are 57-89% compared to 31-42% with surgery alone.²⁵

The effect of radiotherapy for craniopharyngiomas appears to be affected by the consistency of the lesion with more solid tumors having the highest average control rate of 90%. Tumors that are either cystic or mixed have rates of 88% and 60%, respectively.²⁵ The impact of histology on radiation effect is somewhat less clear. While some groups have not found a significant difference between adamantinomatous and papillary craniopharyngiomas, Inoue et al. did find a better response in the latter.^{4,10,15}

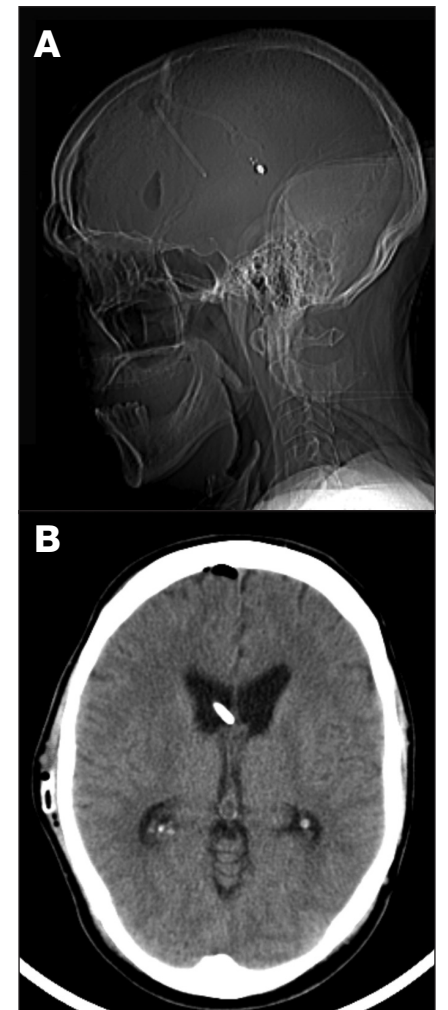

Figure 3

Cranial CT following ventriculoperitoneal shunt placement and endoscopic biopsy

Most reports on radiotherapy discuss craniopharyngioma stability and local tumor control. Few studies describe the effect on tumor size. Significant lesion reduction has been documented after fractionated external radiation^{3,8} and stereotactic radiosurgery.²⁷ In our reported patient, we observed significant tumor shrinkage within one month and this effect has been sustained currently for six years, demonstrating FSR as a possible alternative for initial therapy in select cases. Despite this result, we continue to utilize and recommend surgery as the first line treatment for craniopharyngiomas. We reserve FSR for patients with a significant residual tumor residual or with recurrence. Despite its appeal as a

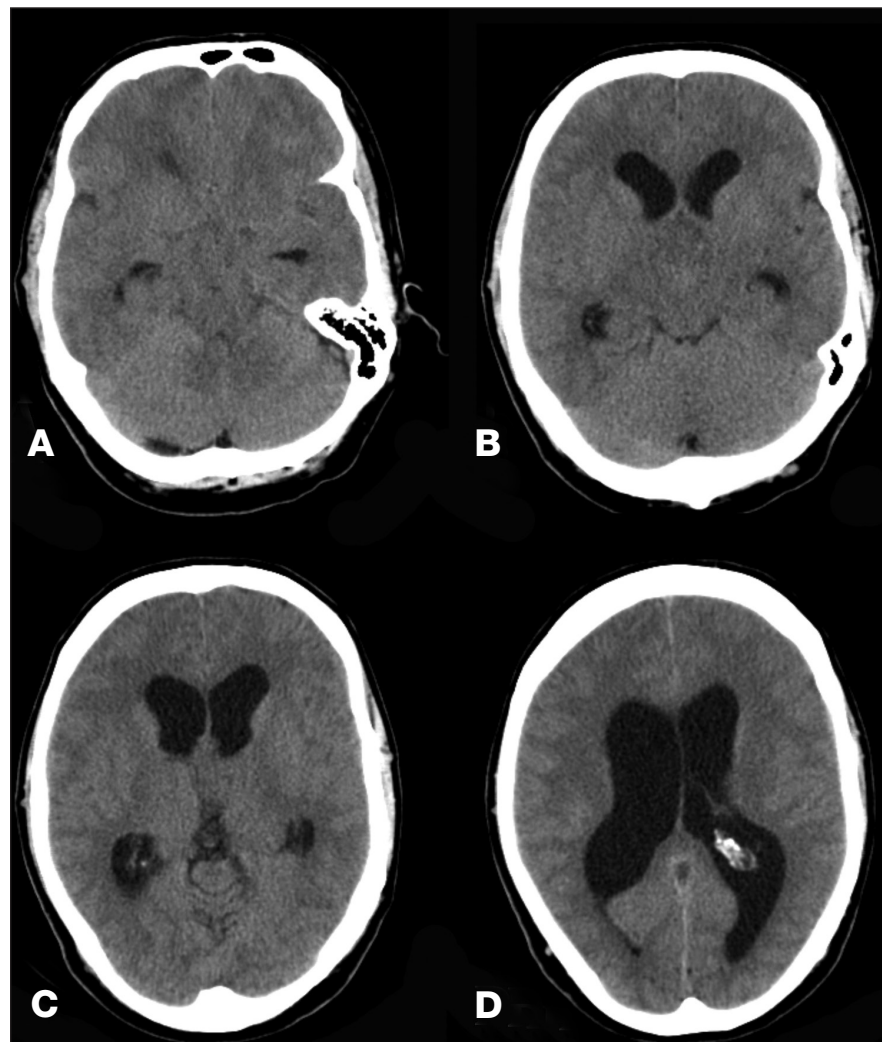

Figure 1

Cranial CT upon initial presentation, demonstrating an isodense third ventricular mass with lateral ventricular dilatation

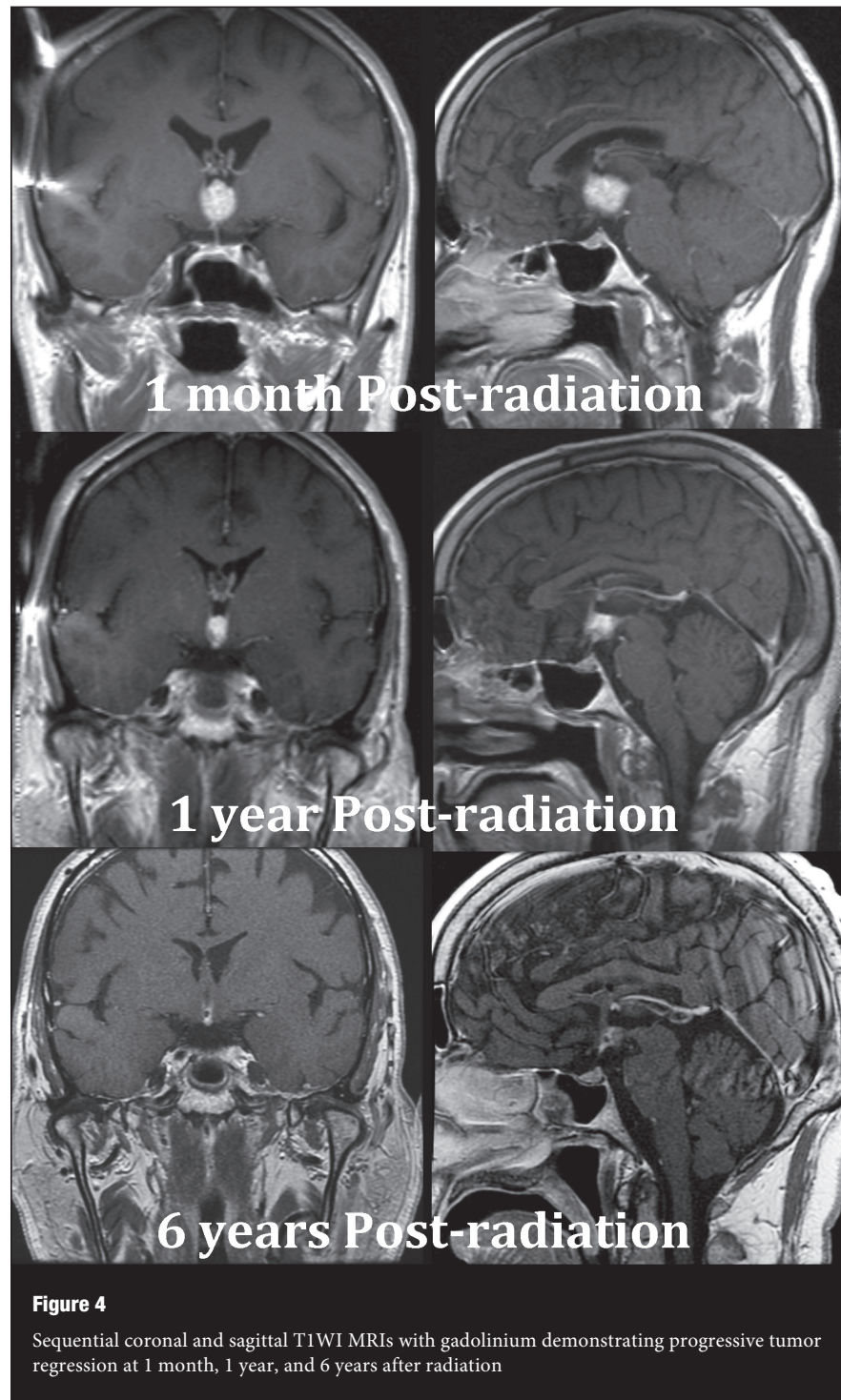

Figure 4
Sequential coronal and sagittal T1WI MRIs with gadolinium demonstrating progressive tumor regression at 1 month, 1 year, and 6 years after radiation

Conclusions

While surgery remains the initial treatment of choice for craniopharyngiomas, the debate between GTR versus STR and even open versus endoscopic endonasal approaches continues to persist. Radiotherapy is often reserved for residual or recurrent disease, but we have been able to show that, when necessary, FSR can be effective as an initial treatment. After establishment of a tissue diagnosis, solid papillary craniopharyngiomas may be the most suitable for radiotherapy if surgical resection is not feasible.

References

1. Agha A, Sherlock M, Brennan S, O'Connor SA, O'Sullivan E, Rogers B, et al. Hypothalamic-pituitary dysfunction after irradiation of nonpituitary brain tumors in adults. *J Clin Endocrinol Metab* 90: 6355-6360
2. Cabezedo Artero JM, Vaquero Crespo J, Bravo Zabalgoitia G. Status of vision following surgical treatment of craniopharyngiomas. *Acta Neurochir* 73: 165-77, 1984
3. Constine LS, Randall SH, Rubin P, McDonald J. Craniopharyngiomas: fluctuation in cyst size following surgery and radiation therapy. *Neurosurgery* 24: 53-9, 1989
4. Crotty TB, Scheithauer BW, Young WF, Davis DH, Shaw EG, Miller GM, Burger PC. Papillary craniopharyngioma: a clinicopathological study of 48 cases. *J Neurosurg* 83: 206-214, 1995
5. Darzy KH, Shalet SM. Hypopituitarism after cranial irradiation. *J Endocrinol Invest* 28: 78-87, 2005
6. Fahlbusch R, Honegger J, Paulus W. Surgical treatment of craniopharyngiomas: experience with 168 patients. *J Neurosurg* 90: 237-50, 1999
7. Haupt R, Magnani C, Pavanello M, Caruso S, Dama E, Garre ML. Epidemiologica aspects of craniopharyngioma. *J Pediatr Endocrinol Metab* 19: 289-93, 2006
8. Honegger J, Grabenbauer GG, Paulus W, Fahlbusch R. Regression of a large solid papillary craniopharyngioma following fractionated external radiotherapy. *J Neurooncol* 41: 261-6, 1999
9. Honegger J, Tatagiba M. Craniopharyngioma surgery. *Pituitary* 11: 361-373, 2008
10. Inoue HK, Nakamura M, Ono N, Kohga H, Kakegawa T, Naitou I, Tamada J, Handa I. Radiosensitive squamous cell craniopharyngioma: clinical and pathological comparison with the adamantinomatous type. *Brain Tumor Pathol* 10: 27-31, 1993
11. Karavitaki N, Brufani C, Warner JT, et al. Craniopharyngiomas in children and adults: systemic analysis of 121 cases with long-term follow-up. *Clin Endocrinol* 62: 397-409, 2005
12. Karavitaki N, Cudlip S, Adams CB, Wass JA. Craniopharyngiomas. *Endocr Rev* 27: 371-97, 2006
13. Kobayashi T, Kida Y, Mori Y, et al. Long-term results of gamma knife surgery for the treatment of craniopharyngioma in 98 consecutive cases. *J Neurosurg* 103: 482-8, 2005
14. Karavitaki N, Wass JA. Craniopharyngiomas. *Endocrinol Metab Clin North Am* 37: 173-93
15. Manaka S, Teramoto A, Takakura K. The efficacy of radiotherapy for craniopharyngioma. *J Neurosurg* 62: 648-656, 1985
16. McCollough WM, Marcus RB Jr, Rhoton AL Jr, Ballinger WE, Million RR. Long-term follow-up of radiotherapy for pituitary adenoma: the absence of late recurrence after greater than or equal to 4500 cGy. *Int J Radiat Oncol Biol Phys* 21: 607-614, 1991
17. Merchant TE. Craniopharyngioma radiotherapy: endocrine and cognitive effects. *J Pediatr Endocrinol* 19: 439-46, 2006

“less invasive” treatment, radiation is not a benign treatment. It can result in growth hormone deficit in pediatric patients, neurocognitive impairment, and optic neuropathy.^{9,17,20} Radiation effects

to the hypothalamic-pituitary-adrenal axis may produce diabetes insipidus, panhypopituitarism, hypogonadism, hypothalamic obesity, and sleep disturbance.^{1,5,16}

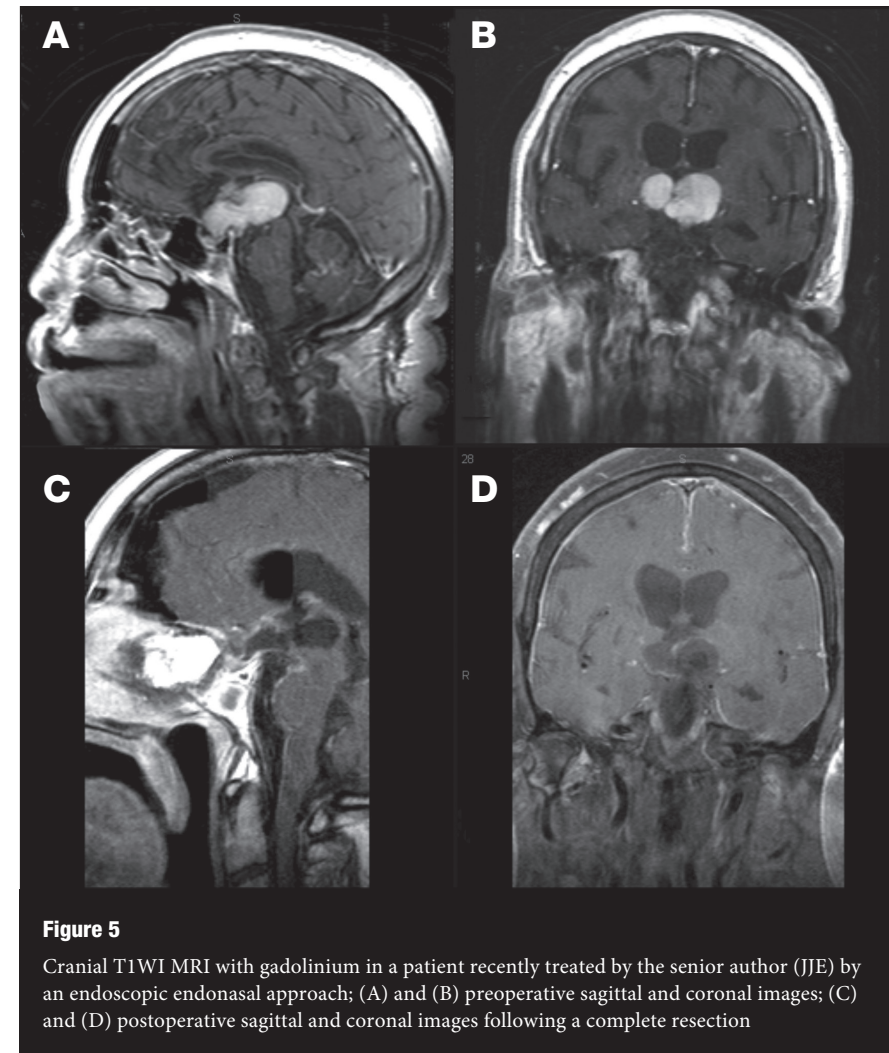

Figure 5
Cranial T1WI MRI with gadolinium in a patient recently treated by the senior author (JJE) by an endoscopic endonasal approach; (A) and (B) preoperative sagittal and coronal images; (C) and (D) postoperative sagittal and coronal images following a complete resection

18. Merchant TE, Kiehna EN, Sanford RA, et al. Craniopharyngioma: the St. Jude Children's Research Hospital experience 1984-2001. *Int J Radiat Oncol Biol Phys* 53: 533-42, 2002
19. Minniti G, Saran F, Traish D, et al. Fractionated stereotactic conformal radiotherapy following conservative surgery in the control of craniopharyngiomas. *Radiother Oncol* 82: 90-5, 2007
20. Movsas B, Movsas TZ, Steinberg SM, Okunieff P. Long-term visual changes following pituitary irradiation. *Int J Radiat Oncol Biol Phys* 33: 599-605, 1995
21. Rickert CH, Paulus W. Epidemiology of central nervous system tumors in childhood and adolescence based on the new WHO classification. *Childs Nerv Syst* 17: 503-11, 2001
22. Schulz-Ertner D, Frank C, Herfarth K, et al. Fractionated stereotactic radiotherapy for craniopharyngiomas. *Int J Radiat Oncol Biol Phys* 54: 1114-20, 2002
23. Smeets RI, Williams JR, Kwok B, Teo C, Stening W. Modern radiotherapy approaches in the management of craniopharyngiomas. *J Clin Neurosci* 18: 613-7, 2011
24. Van Effenterre R, Boch AL. Craniopharyngiomas in adults and children: a study of 122 surgical cases. *J Neurosurg* 97: 3-11, 2002
25. Veeravagu A, Lee M, Jiang B, Chang SD. The role of radiotherapy in the treatment of craniopharyngiomas. *Neurosurg Focus* 28: E11, 2010
26. Yasargil MG, Curcic M, Kis M, Siegenthaler G, Teddy PJ, Roth P. Total removal of craniopharyngiomas: approaches and long-term results in 144 patients. *J Neurosurg* 73: 3-11, 1990
27. Yomo S, Hayashi M, Chernov M, Tamura N, Izawa M, Okada Y, et al. Stereotactic radiosurgery of residual or recurrent craniopharyngioma: new treatment concept using Leksell gamma knife model C with automatic positioning system. *Stereotact Funct Neurosurg* 87: 360-7, 2009

Brain power

Jefferson
Hospital for Neuroscience

1-800-JEFF-NOW