

Diagnostic accuracy of mid-trimester antenatal ultrasound for multicystic dysplastic kidneys

Scala C¹ MD, McDonnell S² MD, Murphy F² MD, Leone Roberti Maggiore U^{3,4} MD, Khalil A¹ MD MRCOG, Bhide A¹ MD MRCOG, Thilaganthan B¹ MD PhD MRCOG, Papageorghiou AT¹ MD MRCOG.

1. Fetal Medicine Unit, St George's, University of London
2. Department of Paediatric Surgery, St George's Healthcare NHS Trust
3. Academic Unit of Obstetrics and Gynaecology, IRCCS AOU San Martino - IST, Largo R. Benzi 10, 16132, Genoa, Italy.
4. Department of Neurosciences, Rehabilitation, Ophthalmology, Genetics, Maternal and Child Health (DiNOGMI), University of Genoa, Italy.

Corresponding author:

Dr Carolina Scala

Fetal Medicine Unit

St George's University of London

Cranmer Terrace,

London SW17 0RE

Telephone: +442032998256

Fax: +442077339534

Email: carolinascala@icloud.com; carolina.scala@libero.it

Keywords: Sensitivity, specificity, renal disease, pregnancy

The Authors report no conflict of interest.

No specific funding was obtained for this study.

This article has been accepted for publication and undergone full peer review but has not been through the copyediting, typesetting, pagination and proofreading process, which may lead to differences between this version and the Version of Record. Please cite this article as doi: 10.1002/uog.17305

ABSTRACT

Objectives: To establish the diagnostic accuracy of obstetric ultrasound at a tertiary fetal medicine centre in the prenatal detection of unilateral and bilateral MCDK in fetuses where this condition was suspected; and to undertake a systematic review of the literature on this topic.

Methods: Retrospective observational study of all cases with an antenatal diagnosis of either unilateral or bilateral MCDK referred to a regional tertiary fetal medicine unit between 1997 and 2015. Postnatal diagnosis was confirmed by postnatal ultrasound reports or postmortem examination. The accuracy for prenatal ultrasound in the diagnosis of MCDK was calculated. We also performed a review of the literature using a systematic search strategy, regarding the prenatal diagnosis and diagnostic accuracy of MCDK.

Results: We included 144 women in the analysis; 37 (25.7%) opted for pregnancy termination (due to unilateral MCDK with additional abnormalities, bilateral suspected MCDK or severe obstructive uropathy). In 126 women all pre- and postnatal data were available, including 104 livebirths; 19 who opted for TOP and where PM was available; and 3 that had an intrauterine fetal death. Two infants died shortly after birth, (due to known bilateral MCDK and known cranial vault defect). The overall number of postnatally confirmed MCDK was 100: of these 98 were diagnosed prenatally (true positive), while 2 were thought to be hydronephrosis prenatally (false negative) and the diagnosis of MCDK was made after birth. In 9 cases the initial antenatal diagnosis of suspected MCDK was revised, either later in pregnancy (n=2) or postnatally (n=7). The overall diagnostic accuracy of MCDK reported in the existing literature was found to range from 53.3 to 100%. MCDK was isolated in the majority of cases, while in 29% of cases was found to be associated with other renal and extra-renal fetal abnormalities.

Conclusions: Our study suggests that the diagnostic accuracy for the use of antenatal ultrasound to detect postnatal MCDK was about 91% and can therefore be used to guide antenatal counselling. However, prenatal or postnatal revision of the diagnosis occurs in about 7% of cases and parents should be counselled appropriately.

INTRODUCTION

Multicystic dysplastic kidney disease (MCDK) is defined as a non-heritable form of renal dysplasia that usually leads in a non-functioning organ due to an abnormal kidney development¹. Several decades ago Potter et al. suggested that MCDK could be due to a primary failure of renal mesenchyme induction, resolving in the complete absence of nephrons²; however, this theory has been challenged because kidneys affected do sometimes contain some recognizable glomeruli and proximal tubules³. An alternative view is that disruption of normal nephrogenesis could, at least in part, be explained by impairment of fetal urine flow very early in fetal life, and MCDK is generally attached to an 'atretic', non-patent ureter^{4,5}.

Antenatally, MCDK is one of the commonest renal anomalies detected on prenatal ultrasound with an incidence between 1 in 1000 to 1 in 4300 live births^{6,7}. The classical sonographic appearance is the presence of multiple, hypoechoic, non-communicating cysts with no identifiable normal renal parenchyma^{7,8}. Exploration of the renal fossa in some cases reveals no renal artery, renal vein, ureter or cysts, suggesting that renal agenesis and dysplastic kidneys may be at different ends of a spectrum of renal malformation. This is further supported by the finding that, in about 15% of cases with multicystic kidneys, there is contralateral renal agenesis. The condition is usually detected at the mid-trimester scan and although demonstration as early as 15 weeks of gestation has been reported⁹, such early detection is unusual: overall detection rates of genitourinary abnormalities during the first trimester of pregnancy are about 34%; the reported detection rates specifically for MCDK are only about 14 %^{10,11}.

Unilateral MCDK with no associated fetal abnormalities and a normal contralateral kidney is associated with an excellent prognosis; in contrast, bilateral MCDK means that fetal and neonatal renal function is absent, with associated anhydramnios and pulmonary hypoplasia, a condition generally considered incompatible with extra-uterine life¹²⁻¹⁴; this demonstrates the importance of accurate characterisation of MCDK. Although the appearance of MCDK is characteristic, it may be confused with

other renal anomalies, in particular hydronephrosis with calyceal involvement^{6,15}. The purpose of this study was to establish the diagnostic accuracy of prenatal ultrasound after initial referral for suspected MCDK using a cohort design in our centre; and by undertaking a review of the literature regarding the prenatal diagnosis and diagnostic accuracy of MCDK.

METHODS

Assessment of our cases

This is a retrospective study of all cases with an antenatal diagnosis of either unilateral or bilateral MCDK referred to our tertiary fetal medicine unit at St George's hospital, London. All cases were identified from the computerized ultrasound database (Viewpoint, Viewpoint Corporation, GE Healthcare, Austria) over an 18-year period from May 1997 to September 2015. This database includes women identified during routine screening in our local population; as well as referrals from all units within the south west London population. All women identified had the antenatal diagnosis of MCKD confirmed by a senior fetal medicine consultant; the doctors scanning the women were not blinded to the suspected antenatal diagnosis.

The postnatal diagnosis was confirmed by findings documented on postnatal ultrasound or postmortem reports. This information was gathered by reviewing information in case notes, radiology databases and electronically recorded clinic letters, either in our hospital or in the referring unit. In some children no cystic renal tissue was seen on postnatal scan, rather absence of renal tissue. Given the natural history of MCDK, this was interpreted as confirmation of the antenatal diagnosis rather than misdiagnosed renal agenesis. All other postnatal diagnoses were considered as the "gold standard". Clinicians performing postnatal imaging; and those collecting outcome data were not blinded to the antenatal diagnosis of MCKD.

Cases were defined as false negative where a diagnosis of MCDK was established postnatally and where antenatal reports had suspected a renal abnormality; the only exception was when unilateral MCDK was suspected in the contralateral kidney (i.e. there was a right-left error). Finally, in women who opted for a termination of

pregnancy (TOP) but declined post-mortem, it was not possible to establish a postnatal diagnosis.

From these data, the accuracy for the antenatal ultrasound diagnosis of MCDK by ultrasound was calculated.

Systematic review

A systematic search strategy was developed and undertaken in PubMed, EMBASE and Scopus to identify citations reporting the diagnostic accuracy of antenatal ultrasound for MCDK. We used medical subject heading (MeSH) terms and key words, and word variants for “Multicystic dysplastic kidney disease” and “prenatal diagnosis”. The search and selection criteria were restricted to the English language. Reference lists of relevant articles and reviews were hand searched for additional reports. The inclusion criteria were studies reporting data on the prenatal diagnosis and diagnostic accuracy of MCDK. Two authors (CS, ULRM) reviewed all the abstracts independently. Agreement about potential relevance was reached by consensus, and full text copies of those papers were obtained. Two reviewers (CS, ULRM) independently extracted relevant data regarding study characteristics and pregnancy outcome. Inconsistencies were discussed by the reviewers and if needed a third author (ATP) and consensus reached. Only full text articles were considered eligible for the inclusion. Case reports, and conference abstracts were also excluded.

RESULTS

During the study period 189 patients were seen in the unit for suspected unilateral or bilateral MCDK (Figure 1). In 45 cases no further pregnancy nor postnatal follow up was undertaken and these were excluded from the subsequent analysis; in all but one of these the diagnosis was unilateral suspected MCDK, while in 1 case there was an associated cardiac abnormality but the woman moved abroad. There were no major

differences in maternal and ultrasound characteristics of patients with and without follow-up (Table 1).

Diagnosis

In 144 cases data were available and these were included in the analysis (Figure 1). The median gestational age (GA) at the time of the initial scan was 22.0 weeks (IQR 21.4-23.7). The median number of follow up scans was 2 (2-3). In 101 (69.4%) there was unilateral suspected MCDK while in 25 (17.4%) there was bilateral suspected MCDK. Associated abnormalities were present in 28 of the 144 cases (21 in the unilateral group and 7 in the bilateral group, Table 2).

Outcomes

Of the 144 women, 37 (25.7%) opted for TOP: in 11 women this was due to unilateral suspected MCDK with additional abnormalities conferring a poor prognosis; in 23 there was bilateral suspected MCDK (of these 7 were non-isolated: 4 cases of Meckel Gruber syndrome were found, in 1 case there was VACTERL and in one case mosaic trisomy 13 was found, Table 2), while in the remaining 3 cases the initial diagnosis was a severe obstructive uropathy.

Of the 144 cases, a TOP was performed and no postmortem examination was available in 18; in the remaining 126 cases all pre- and postnatal data were available. This included 104 livebirths; 19 women who opted for TOP and where PM was available (included in the 37, above); and 3 women (2.4%) where an intrauterine fetal death occurred: one for unknown reasons at 36 weeks in a diabetic mother, with a birthweight of 3.5kg; one in a fetus with IUGR at 32 weeks; and one in a fetus with preterm prelabour rupture of the membrane and obstructive uropathy at 31 weeks of gestation. Of the 104 liveborn infants two (1.8%) died shortly after birth: both were expected, where the parents elected to continue with the pregnancy: one with lethal pulmonary hypoplasia secondary to bilateral MCDK and anhydramnios, and one with a cranial vault defect.

The diagnostic accuracy for MCDK

Of the 126 cases, the overall number of postnatally confirmed MCDK was 100: of these 98 were diagnosed prenatally (true positive), while 2 were thought to be hydronephrosis prenatally (false negative) and the diagnosis of MCDK was made after birth.

In 9 cases the initial antenatal diagnosis of suspected MCDK was revised (false positive): In 2 of these this was revised later in pregnancy to moderate hydronephrosis during the third trimester of pregnancy and confirmed postnatally; while in the remaining 7 cases the diagnosis was revised postnatally (Table 3, Figure 1 and Figure 2).

The screening characteristics for ultrasound in relation to the diagnosis of MCDK are shown in Table 4. Overall, the diagnostic accuracy for the use of antenatal ultrasound to detect postnatal MCDK was 91.2%.

Systematic review

The literature review yielded 252 possible citations. After reviewing title or abstract, 207 were excluded, as they did not meet the selection criteria. The remaining 45 full-text manuscripts were retrieved and a total of 7 eligible studies were included in the systematic review, (Figure 3, Flow chart).

The characteristics of the included studies are presented in Table 5. The overall diagnostic accuracy of MCDK reported ranged widely between 53.3 and 100%. Prenatal diagnosis was made mainly during the third trimester of pregnancy (mean GA was 26 weeks). The condition was isolated in the majority of cases, while in 29% of the cases was found to be associated with other renal or extra-renal anomalies. In total, 653 (77.6%) fetuses were liveborn, 19 (2.3%) suffered an IUD, and 3 (0.4%) fetuses died shortly after birth because of associated abnormalities; while 166 (19.7%) underwent a TOP (Table 5).

DISCUSSION

The data from this study showed that the antenatal prediction of unilateral or bilateral MCDK appears accurate in about 91.2% of cases. However, in an important number of cases (7.2%) the diagnosis was revised, either later in pregnancy; or postnatally. Although the prognosis was thus largely unaltered, parents should be made aware of this information at the time of the diagnosis at the mid-trimester anomaly scan. Moreover, it needs to be highlighted that in some cases the revised diagnosis of hydronephrosis might be the consequence of the prolonged urinary obstruction in an originally multicystic kidney, making a possible evolution of the disease a revised diagnosis¹⁶. In addition, our data suggest that, despite the high accuracy of antenatal prediction of MCDK, both follow up antenatal scans and postnatal imaging still needed in infants diagnosed antenatally^{17,18}.

Chromosomal abnormalities and syndromes were found in approximately 7% of pregnancies referred with suspected MCDK, and this is in line with the prevalence reported in the current literature^{19,20}. The presence of other associated malformations was found in almost 1 in 5 cases with MCDK. This is similar to the study by Eckoldt et al.²¹, who reported 23.4% of fetuses with MCKD had associated extra-renal malformations of other organ systems. The frequency of women who underwent a TOP for lethal abnormalities in addition to those that end in an IUD/NND because of renal complications was 25%, similar to the prevalence in previous reports 30%²² (Table 5). This association with anomalies highlights the need for detailed antenatal assessment for co-existing renal or extra-renal anomalies. This, more than any other factor, will alter antenatal counselling – at one end of the spectrum an isolated unilateral MCKD with a normal contralateral kidney conferring an excellent prognosis and at the other, lethal multi-organ syndromes or chromosomal abnormalities that are incompatible with life. Hence, referral to a tertiary centre should always be considered unless a high level of local expertise is available.

A previous study of 85 cases of antenatally diagnosed MCDK suggested that prenatal ultrasound is associated with a sensitivity of 53%. Our data suggest a diagnostic accuracy of 92.3%, and one possible explanation for this difference could be the improvement during the last 10 years of the level of the operator skills in fetal medicine and better ultrasound technology available nowadays. Nevertheless, we cannot exclude the possibility of missed diagnoses or referral bias as contributing to

this difference, thought this is unlikely due to the structured referral pathways in the entire region for both fetal medicine and nephrology services.

The strengths of our study are the large number of included cases, detailed antenatal assessment in a specialist fetal medicine centre and postnatal assessment using a unified protocol. However, our study has certain limitations. Firstly, we assumed that postnatal imaging is the gold standard by which renal tract anomalies can be diagnosed. Given the larger object of interest and clearer views postnatally we think this is a reasonable assumption²³. Secondly, we had a loss-to-follow up rate of 23.8% and this may have biased the data we are able to report. Nevertheless, maternal and scan characteristics for the cases lost to follow-up were similar to those with follow up, suggesting a random (rather than systematic) loss; thus we have no reason to suspect that these data would vary greatly. Finally, because we are a tertiary referral centre that serves a large number of hospitals in London, we have no information on cases where MCDK was diagnosed postnatally but had not been suspected antenatally. While this prevents us from being able to properly calculate the number of false negative cases and specificity, we can still calculate diagnostic accuracy data on those with an antenatal diagnosis. We believe that the characteristic appearance and reported high detection rates of renal anomalies makes significant under-diagnosis unlikely.

CONCLUSION

Our data show that antenatal diagnosis of MCDK is accurate when compared against postnatal imaging and can therefore be used to guide antenatal counselling. The overall diagnostic accuracy of antenatal diagnosis of MCDK was 91.2%. In about 19.4% of cases MCDK was associated with renal and extra-renal abnormalities highlighting the need for expert evaluation. In 7.2% of cases the initial diagnosis was revised, either pre- or postnatally; hydronephrosis was the common differential diagnosis. Thus, parents should be counselled that there is a small risk of revision of diagnosis, but that – in unilateral disease – this should not alter postnatal outcome. In view of our findings it seems reasonable to recommend detailed anatomical assessment at initial diagnosis; a repeat ultrasound in later pregnancy; and postnatal diagnostic work-up.

References:

1. Bloom DA, Brosman S. The multicystic kidney. *J Urol* 1978; 120: 211–215
2. Potter EL. Normal and Abnormal Development of the Kidney. Chicago: Year Book Medical Publishers, 1972.
3. Shibata S, Shigeta M, Shu Y, Watanabe T, Nagata M. Initial pathological events in renal dysplasia with urinary tract obstruction in utero. *Virchows Arch* 2001; 439: 560–570.
4. Woolf AS, Price KL, Scambler PJ, Winyard PJ. Evolving concepts in human renal dysplasia. *J Am Soc Nephrol* 2004; 15: 998–1007
5. Woolf AS. Unilateral multicystic dysplastic kidney. *Kidney Int* 2006; 69: 190–193
6. Sarhan OM, Alghanbar M, Alsulaim A, Alharbi B, Alotay A, Nakshabandi Z. Multicystic dysplastic kidney: impact of imaging modality selection on the initial management and prognosis. *J Pediatr Urol.* 2014; 10:645–9.
7. Onal B, Kogan BA. Natural history of patients with multicystic dysplastic kidney-what followup is needed? *J Urol.* 2006; 176:1607–11.
8. Wood 3rd CG, Stromberg 3rd LJ, Harmath CB, Horowitz JM, Feng C, Hammond NA, Casalino DD, Goodhartz LA, Miller FH, Nikolaidis P. CT and MR imaging for evaluation of cystic renal lesions and diseases. *Radiographics.* 2015; 35:125–41.
9. Sanders RC (ed). The genitourinary tract in Structural Fetal Abnormalities. The Total Picture. 1996. Mosby: St. Louis.
10. Rossi AC, Prefumo F. Accuracy of ultrasonography at 11-14 weeks of gestation for detection of fetal structural anomalies: a systematic review. *Obstet Gynecol.* 2013 Dec; 122:1160-7.
11. Syngelaki A, Chelemen T, Dagklis T, Allan L, Nicolaidis KH. Challenges in the diagnosis of fetal non-chromosomal abnormalities at 11-13 weeks. *Prenat Diagn.* 2011; 31:90-102.
12. Wachsman J, Phipps L. Report of the Multicystic Kidney Registry: preliminary findings. *J Urol* 1993; 150:1870–2.

13. Krzemien G, Roszkowska-Blaim M, Kostro I, Wojnar J, Karpińska M, Sekowska R. Urological anomalies in children with renal agenesis or multicystic dysplastic kidney. *J Applied Genetics* 2006; 47:171–6.
14. Schreuder MF, Westland R, van Wijk JA. Unilateral multicystic dysplastic kidney: a meta-analysis of observational studies on the incidence, associated urinary tract malformations and the contralateral kidney. *Nephrol Dial Transplant*. 2009; 24:1810-8
15. Aubertin G, Cripps S, Coleman G, McGillivray B, Yong SL, Van Allen M, Shaw D, Arbour L. Prenatal diagnosis of apparently isolated unilateral multicystic kidney: implications for counselling and management. *Prenat Diagn*. 2002; 22:388-94.
16. Nagata M, Shibata S, Shu Y. Pathogenesis of dysplastic kidney associated with urinary tract obstruction in utero. *Nephrol Dial Transplant*. 2002;17 Suppl 9:37- 8.
17. Rizzo N, Gabrielli S, Pilu G, Perolo A, Cacciari A, Domini R, Bovicelli L. Prenatal diagnosis and obstetrical management of multicystic dysplastic kidney disease. *Prenat Diagn* 1987;7: 109–118.
18. Riccabona M, Ring E, Petritsch G: Farbdopplerultraschall in der Differentialdiagnose der angeborenen zystischen Nierenanomalien. *Z Geburtshilfe Perinatol* 1993; 197:150–152.
19. Lazebnik N, Bellinger MF, Ferguson JE II, Hogge JS, Hogge WA. Insights into the pathogenesis and natural history of fetuses with multicystic dysplastic kidney disease. *Prenat Diagn* 1999;19:418–423.
20. Nicolaides KH, Cheng HH, Abbas A, Snijders RJ, Gosden C. Fetal renal defects: Associated malformations and chromosome defects. *Data Diagn Ther* 1992; 7:1–11.
21. Eckoldt F, Woderich R, Smith RD, Heling KS. Antenatal diagnostic aspects of unilateral multicystic kidney dysplasia--sensitivity, specificity, predictive values, differential diagnoses, associated malformations and consequences. *Fetal Diagn Ther*. 2004; 19:163-9.
22. Wiesel A, Queisser-Luft A, Clementi M, Bianca S, Stoll C; EUROSCAN Study Group. Prenatal detection of congenital renal malformations by fetal ultrasonographic examination: an analysis of 709,030 births in 12 European countries. *Eur J Med Genet*. 2005 Apr-Jun; 48(2): 131-44.
23. Whittam BM, Calaway A, Szymanski KM, Carroll AE, Misseri R, Kaefer M, Rink RC, Karmazyn B, Cain MP. Ultrasound diagnosis of multicystic dysplastic kidney: is a confirmatory nuclear medicine scan necessary? *J Pediatr Urol*. 2014; 10:1059-62.

Figure Legends

Figure 1. Details on the population analysed in the study.

Figure 2. A and B prenatal features of hydronephrosis; C and D prenatal features of MCDK.

Figure 3. Folow chart of the included studies in the sytematic review.

Table 1: Maternal and scan characteristics of patients with and without follow-up; figures are median (IQR); mean (\pm standard deviation) or n (%) as indicated.

	Patients with follow-up data (n 144)	Patients lost at follow-up (n 45)
Gravida	2 (\pm 1.55)	2 (\pm 2.04)
Parity	1 (0-2)	1(1-2)
BMI	24.6 (\pm 4.6)	25.3 (\pm 5.2)
Number of prenatal scan	2(2-3)	2 (1-2)
Mean GA at diagnosis	21.4 (20.5-22.6)	21.8 (20.4-25.8)
Number of TOP/IUD/NND	38 (26.3%)	NA
Side of MCDK	-Left MCDK 55 (38.2%) -Right MCDK 47 (32.6%) -Bilateral MCDK 25 (17.4%)	-Left MCDK 18 (40%) -Right MCDK 27 (60%) -Bilateral MCDK 0 (0%)
Associated anomalies	28 (19.4%)	1 (2.2%)

BMI: body mass index; TOP: termination of pregnancy; IUD: intrauterine death; NND: neonatal death; MCDK: multicystic dysplastic kidneys

Table 2. Individual characteristics, ultrasound findings and post-natal diagnosis of fetuses with non-isolated MCDK
NOTE TO EDITOR: THIS COULD BE AN ONLINE ONLY TABLE

Case (n)	Pregnancy	GA at scan (weeks)	MCDK	Associated prenatal findings	Outcome	GA outcomes	Associated postnatal findings
1	Singleton	21+6	Left MCDK	None	Livebirth	36+0	17q12 micro deletion
2	Singleton	21+0	Left MCDK	None	Livebirth	38+4	Right hydronephrosis
3	Singleton	21+6	Right MCDK	None	Livebirth	39+3	Left duplex kidney
4	Singleton	21+1	Left MCDK	None	Livebirth	41+3	Left hydronephrosis
5	Singleton	23+6	Right MCDK	None	Livebirth	39+5	Left hydronephrosis
6	Singleton	23+0	Right MCDK	None	Livebirth	N/A	Right ureterocele
7	Singleton	23+0	Right MCDK	None	Livebirth	38+4	Left hydronephrosis
8	Singleton	19+3	Right MCDK	Suspected duodenal obstruction/atresia	Livebirth	38+0	Duodenal atresia
9	Singleton	19+5	Left MCDK	Polyhydramnios	Livebirth	39+4	Fetal macrosomia
10	Singleton	21+2	Left MCDK	SGA	IUD	32+0	SGA
11	Singleton	22+0	Left MCDK	Anencephaly	NND	NA	No PM assessment

							available
12	Singleton	13+2	Bilateral MCDK	Ecephalocele, polydactyly	Termination	13+6	Meckel-Gruber syndrome
13	Singleton	13+0	Bilateral MCDK	Ecephalocele	Termination	13+2	Meckel-Gruber syndrome
14	Singleton	19+3	Bilateral MCDK	Ecephalocele, anhydramnios	Termination	20+0	Meckel-Gruber syndrome
15	Singleton	21+3	Bilateral MCDK	Ecephalocele, anhydramnios	Termination	22+0	Meckel-Gruber syndrome
16	Singleton	21+4	Bilateral MCDK	Tetralogy of Fallot and lumbar scoliosis	Termination	22+1	Vacterl syndrome
17	Singleton	18+0	Left MCDK	Right kidney agenesis	Termination	18+2	Vacterl syndrome
18	Singleton	17+0	Bilateral MCDK	2 vessel cord	Termination	17+0	Vacterl syndrome
19	Singleton	21+1	Right MCDK	Tetralogy of Fallot, bilateral talipes	Termination	23+5	22q11 deletion
20	Singleton	20+4	Left MCDK	Major cardiac abnormality	Termination	21+0	Mitral atresia, agenesis of the right kidney, small bilateral cervical ribs
21	Singleton	15+4	Left MCDK	Agenesis of the right kidney	Termination	NA	Left MCDK and agenesis of the right kidney
22	Singleton	22+5	Left MCDK	Major cardiac	Termination	23+0	Double outlet

				abnormality			right ventricle, VSD, pulmonary stenosis, small mitral valve
23	Singleton	16+4	Bilateral MCDK	Mosaic trisomy 13	Termination	17+6	Mosaic trisomy 13
24	Singleton	20+2	Left MCDK	Kyphoscoliosis and lumbar spina bifida	Termination	NA	No PM assessment available
25	Singleton	20+4	Left MCDK	Ascites and anhydramnios	Termination	21+0	No PM assessment available
26	Singleton	22+4	Right MCDK	Agenesis of the left kidney	Termination	NA	No PM assessment available
27	Singleton	21+5	Left MCDK	Agenesis of the right kidney	Termination	NA	No PM assessment available
28	Singleton	20+5	Right MCDK	Agenesis of the left kidney	Termination	21+3	No PM assessment available

IUD: intrauterine death; NND: neonatal death; MCDK: multicystic dysplastic kidneys; IUGR: intrauterine fetal growth restriction; PM: post-mortem

Table 3: Individual characteristics, ultrasound findings and post-natal diagnosis of fetuses with a postnatal revision of the MCDK diagnosis
NOTE TO EDITOR: THIS COULD BE AN ONLINE ONLY TABLE

Case (n)	Pregnancy	GA at scan (weeks)	MCDK	Associated prenatal findings	Outcome	GA outcomes	Postnatal findings
1	Singleton	19+0	Right MCDK	None	Livebirth	41+0	Single cyst right kidney
2	Singleton	20+4	Right MCDK	None	Livebirth	39+1	Bilateral dysplastic kidneys
3	Singleton	21+1	Left MCDK	None	Livebirth	41+3	Left reflux
4	Singleton	21+0	Right MCDK	None	Livebirth	41+4	Right duplex Kidney
5	Singleton	21+3	Left MCDK	None	Livebirth	38+1	Adult type polycystic disease with infantile onset
6	Singleton	24+0	Right MCDK	None	Livebirth	38+2	Right hydronephrosis, ureterocoele
7	Singleton	32+6	Right MCDK	None	Livebirth	39+2	Right Duplex kidney

MCDK: multicystic dysplastic kidneys

Table 4. Overall predictive accuracy of ultrasound in detecting MCDK (95% Confidence intervals).

	Sensitivity	Specificity	PPV	NPV
MCDK	98.00% (92.96-99.76)	65.38 % (44.33-82.79)	91.59% (84.63-96.08)	89.47% (66.86-98.70)

MCDK: multicystic dysplastic kidneys; PPV: positive predictive value; NPV: negative predictive value

Table 5. General characteristics of the 7 studies reporting prenatal detection of MCDK included in the systematic review
NOTE TO EDITOR: THIS COULD BE AN ONLINE ONLY TABLE

First author	Study design	MCDK	Mean GA at scan (weeks)	Associated prenatal findings (n, %)	Prenatal diagnostic accuracy (n, %)	Outcomes (n, %)
Winding L et al. (2014)	Multicentre retrospective study	601	21	157 (26.1%)	527/601 (87.7%)	446 (74%): livebirths 14 (2%): IUD 141 (23%): TOP
Moralioğlu S. et al. (2013)	Retrospective study	68	NA	15 (22%)	64/68 (94.1%)	68 (100%): livebirths
Eckoldt F. et al. (2004)	Retrospective study	107	NA	60 (56%)	56/107 (53.3%)	70 (82.4%): livebirths 3 (3.5%): IUD 12 (14.1%): TOP
Chang LW. et al. (2002)	Retrospective study	28	27	7 (25%)	28/28 (100%)	16 (57.1%): livebirths 2 (7.1%): IUD 10 (35.8%): TOP
Van Eijk L. et al. (2002)	Retrospective study	38	NA	10 (26.3%)	38/38 (100%)	30 (100%): livebirths
Avni EF. et al. (1987)	Retrospective study	13	28	NA	13/13 (100%)	13 (100%)
Rizzo N. et al. (1987)	Retrospective study	16	27	5 (41.7%)	12/12 (75%)	10 (62.4%): livebirths 3 (18.8%): NND 3 (18.8%): TOP
Total		871	25.8	254	738	653 (77.6%): livebirths 19 (2.3%): IUD 3 (0.4%): NND 166 (19.7%): TOP

IUD: intrauterine death; NND: neonatal death; MCDK: multicystic dysplastic kidneys; TOP termination of pregnancy

Figure1: Details on the population analysed in the study



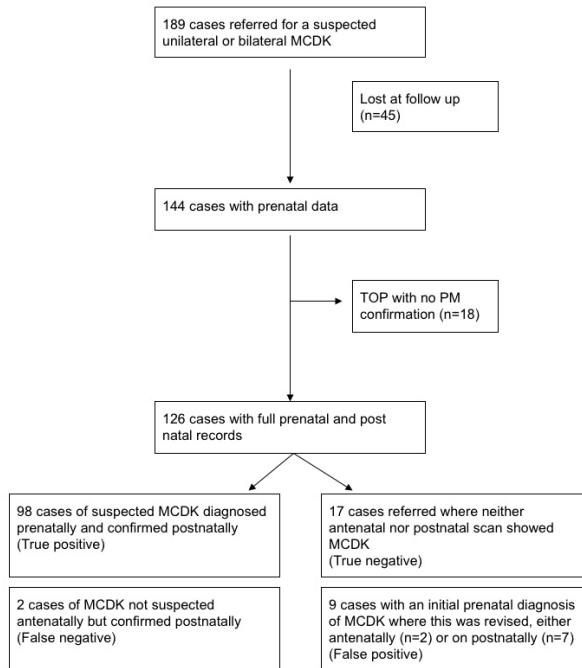

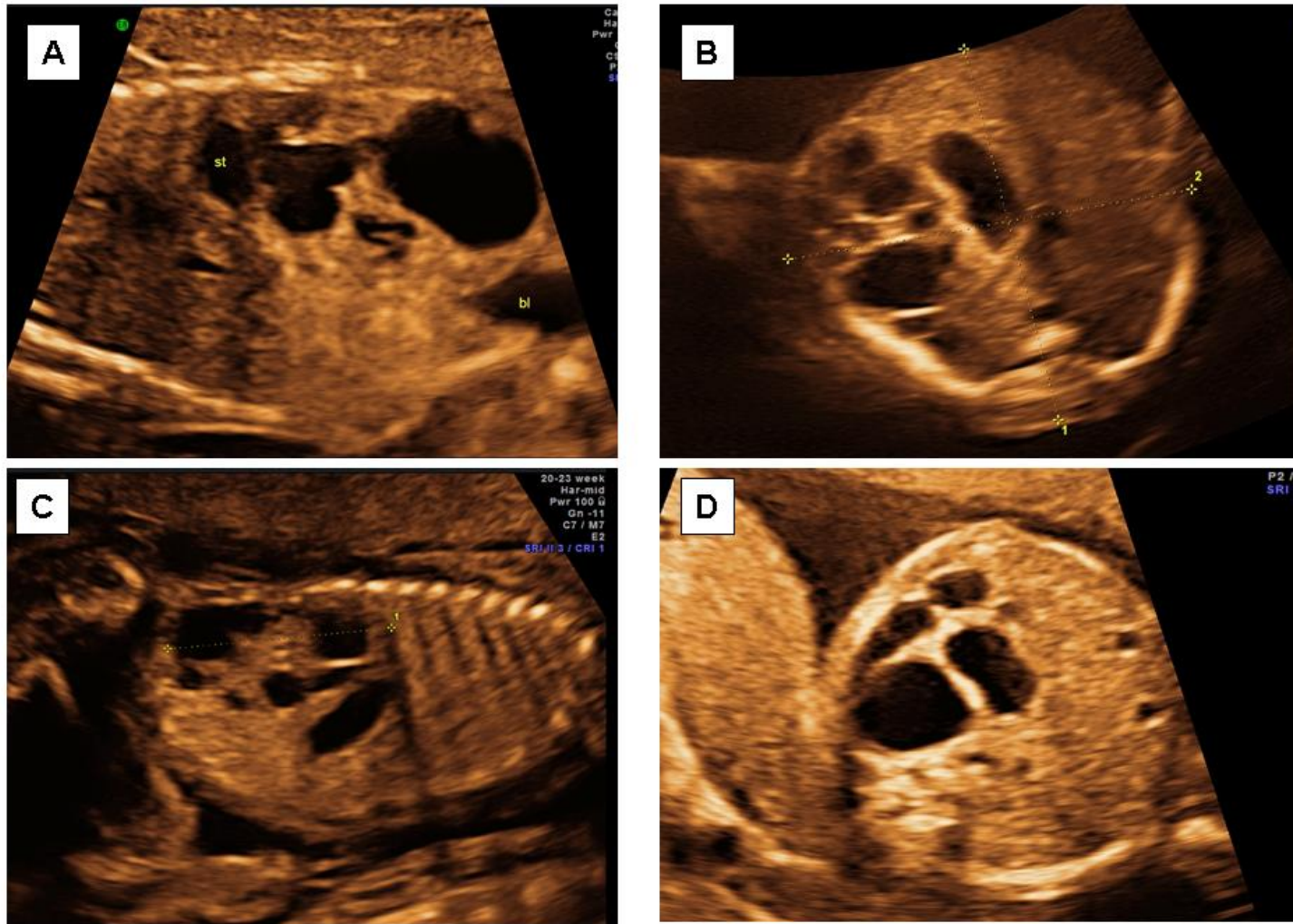

Figure 2. A and B prenatal features of hydronephrosis; C and D prenatal features of MCDK

Figure 3. Flow chart of the included studies in the systematic review

