

This is a repository copy of *Multi-contrast submillimetric 3 Tesla hippocampal subfield segmentation protocol and dataset*.

White Rose Research Online URL for this paper:
<https://eprints.whiterose.ac.uk/103323/>

Version: Published Version

Article:

Kulaga-Yoskovitz, Jessie, Bernhardt, Boris C, Hong, Seok-Jun et al. (6 more authors) (2015) Multi-contrast submillimetric 3 Tesla hippocampal subfield segmentation protocol and dataset. Scientific data. 150059. pp. 1-9. ISSN 2052-4463

<https://doi.org/10.1038/sdata.2015.59>

Reuse

This article is distributed under the terms of the Creative Commons Attribution (CC BY) licence. This licence allows you to distribute, remix, tweak, and build upon the work, even commercially, as long as you credit the authors for the original work. More information and the full terms of the licence here:

<https://creativecommons.org/licenses/>

Takedown

If you consider content in White Rose Research Online to be in breach of UK law, please notify us by emailing eprints@whiterose.ac.uk including the URL of the record and the reason for the withdrawal request.

SCIENTIFIC DATA

OPEN

SUBJECT CATEGORIES

- » Brain imaging
- » Magnetic resonance imaging
- » Brain
- » Neurology
- » Neuroscience

Multi-contrast submillimetric 3 Tesla hippocampal subfield segmentation protocol and dataset

Jessie Kulaga-Yoskovitz^{1,*}, Boris C. Bernhardt^{1,2,*}, Seok-Jun Hong¹, Tommaso Mansi³, Kevin E. Liang¹, Andre J.W. van der Kouwe⁴, Jonathan Smallwood⁵, Andrea Bernasconi^{1,*} & Neda Bernasconi^{1,*}

Received: 10 August 2015
Accepted: 07 October 2015
Published: 10 November 2015

The hippocampus is composed of distinct anatomical subregions that participate in multiple cognitive processes and are differentially affected in prevalent neurological and psychiatric conditions. Advances in high-field MRI allow for the non-invasive identification of hippocampal substructure. These approaches, however, demand time-consuming manual segmentation that relies heavily on anatomical expertise. Here, we share manual labels and associated high-resolution MRI data (MNI-HISUB25; submillimetric T1- and T2-weighted images, detailed sequence information, and stereotaxic probabilistic anatomical maps) based on 25 healthy subjects. Data were acquired on a widely available 3 Tesla MRI system using a 32 phased-array head coil. The protocol divided the hippocampal formation into three subregions: subicular complex, merged Cornu Ammonis 1, 2 and 3 (CA1-3) subfields, and CA4-dentate gyrus (CA4-DG). Segmentation was guided by consistent intensity and morphology characteristics of the densely myelinated molecular layer together with few geometry-based boundaries flexible to overall mesiotemporal anatomy, and achieved excellent intra-/inter-rater reliability (Dice index $\geq 90/87\%$). The dataset can inform neuroimaging assessments of the mesiotemporal lobe and help to develop segmentation algorithms relevant for basic and clinical neurosciences.

Design Type(s)	repeated measure design • digital curation
Measurement Type(s)	nuclear magnetic resonance assay
Technology Type(s)	MRI Scanner
Factor Type(s)	
Sample Characteristic(s)	Homo sapiens • hippocampal formation

¹Neuroimaging of Epilepsy Laboratory, Department of Neurology and Neurosurgery and McConnell Brain Imaging Centre, McGill University, Montreal, Quebec, Canada H3A2B4. ²Max-Planck Institute for Human Cognitive and Brain Sciences, Department of Social Neuroscience, Leipzig 04303, Germany. ³Medical Imaging Technologies, Healthcare Technology Center, Siemens Medical Solution USA, Inc., Princeton, New Jersey 08540, USA. ⁴Department of Radiology, Athinoula A. Martinos Center for Biomedical Imaging, Massachusetts General Hospital, Charlestown, Massachusetts 02129, USA. ⁵Department of Psychology, York University, York YO105DD, UK. *These authors contributed equally to this work. Correspondence and requests for materials should be addressed to N.B. (email: neda@bic.mni.mcgill.ca).

Background & Summary

The hippocampus has been a focus of neuroscience research for decades. Highly segregated connective properties have promoted its use as a model system. The hippocampus plays an important role in multiple cognitive processes, particularly declarative memory^{1,2}; its structural compromise is a hallmark of prevalent neurological and psychiatric disorders, such as temporal lobe epilepsy³, Alzheimer's disease^{4,5}, depression⁶, and schizophrenia⁷.

Prior to the advent of sophisticated histological staining techniques⁸, the hippocampal formation was described as a single entity despite its complex histo-morphology. Since the description by Ramon y Cajal⁹, several histological subdivisions have been proposed¹⁰⁻¹². Similarly, neuroimaging studies have generally considered the hippocampus as a single structure, constrained by limited spatial resolution¹³. Developments in high-field MRI at 3 Tesla and beyond, together with the use of phased-array head coils, offer new opportunities to appraise its internal structure by unveiling strata rich in white matter, and improved identification of the hippocampal sulcus, which separates Cornu Ammonis (CA) and subiculum from the dentate gyrus (DG). Paralleling advances in hardware, a number of studies have provided MRI-based guidelines to manually segment hippocampal subfields¹⁴⁻²³. While substantial progress has been made, challenges remain, particularly when attempting to separate individual CA subfields from one another, which compromises reliability within and across analysts. From a practical perspective, manual segmentations require anatomical expertise and are often prohibitively time-consuming.

Here, we share a dataset containing manual segmentations of hippocampal subfields together with submillimetric multi-spectral images in 25 healthy individuals. To facilitate local implementation and independent verification, we share detailed MR sequence information as well; importantly, all data were acquired in a clinically-feasible scan time on a widely available 3 Tesla MRI system.

Opting for high reliability, segmentations were based on a protocol that divided the hippocampal formation into consistently identifiable subregions, guided by intensity and morphology of the densely myelinated molecular layer, together with few geometry-based boundaries flexible to overall mesiotemporal anatomy. Specifically, we combined presubiculum, parasubiculum, and subiculum proper into a single label (subiculum), joined CA1, 2, and 3 (CA1-3), and merged CA4 with the DG (CA4-DG). While segmentation relied primarily on T1-weighted (T1w) data, T2-weighted (T2w) images offered

Subjects	Age	Gender
S01	24	Female
S02	21	Female
S03	26	Male
S04	30	Male
S05	22	Female
S06	30	Female
S07	31	Female
S08	40	Male
S09	28	Female
S10	29	Male
S11	32	Male
S12	26	Female
S13	29	Male
S14	46	Male
S15	27	Female
S16	27	Male
S17	27	Female
S18	43	Female
S19	29	Male
S20	30	Female
S21	53	Female
S22	29	Female
S23	28	Male
S24	38	Male
S25	34	Male

Table 1. Samples, subjects and data outputs.

additional guidance. We provide the full set of multispectral images in high-resolution native and stereotaxic (MNI152) space, the manual labels, together with a probabilistic atlas that can inform functional and structural imaging assessments of the hippocampal formation. Moreover, our datasets can be used to develop new protocols, validate existing ones and design automated algorithms relevant for basic as well as clinical neurosciences.

Methods

Participants

We studied 25 healthy individuals (12 males; 21–53 years, mean \pm s.d. age = 31.2 ± 7.5 years; Table 1), recruited through advertisement. All participants had normal or corrected-to-normal vision; none of them suffered from neurological, psychiatric, or somatic diseases. The Ethics Committee of the Montreal Neurological Institute and Hospital approved the study and written informed consent was obtained from all participants in accordance with the standards of the Declaration of Helsinki. Participants gave their written informed consent prior to scanning and received a monetary compensation.

Scan parameters

MRI data were acquired on a 3 Tesla Siemens TimTrio scanner using a 32-channel head coil. We obtained two sets of T1w images: a 3D magnetization-prepared rapid-acquisition gradient echo (MPRAGE) with millimetric resolution (repetition time (TR) = 2,300 ms; echo time (TE) = 2.98 ms; inversion time (TI) = 900 ms; flip angle = 9° ; matrix size = 256×256 ; field-of-view (FOV) = 256×256 mm²; 176 sagittal slices with 1 mm slice thickness resulting in $1 \times 1 \times 1$ mm³ voxels; iPAT = 2, acquisition time = 5.30 min), and a submillimetric 3D MPRAGE (TR = 3,000 ms; TE = 4.32 ms; TI = 1,500 ms; flip angle = 7° ; matrix size = 336×384 ; FOV = 201×229 mm²; 240 axial slices with 0.6 mm slice thickness resulting in $0.6 \times 0.6 \times 0.6$ mm³ voxels; acquisition time = 16.48 min; to increase the signal-to-noise ratio, two identical scans were acquired, motion corrected, and averaged into a single volume). T2w images were obtained using a 2D turbo spin-echo sequence (TR = 10,810 ms; TE = 81 ms; flip angle = 119° ; matrix size = 512×512 ; FOV = 203×203 mm², 60 coronal slices angled perpendicular to the hippocampal long axis, slice thickness = 2 mm, resulting in $0.4 \times 0.4 \times 2.0$ mm³ voxels; acquisition time = 5.47 min).

Pre-processing

MRI data files were converted from DICOM to MINC (*.mnc) format using dcm2mnc with dicom header anonymization. Images underwent automated correction for intensity non-uniformity and intensity standardization²⁴. Millimetric and submillimetric T1w MRI volumes were linearly registered to the high-resolution MNI-ICBM152 template^{25,26}. T2w images were linearly registered to the millimetric T1w MRI in native space; the resulting transformation matrix was concatenated with the matrix that mapped the millimetric T1w image to the MNI space, thereby linearly mapping T2w images to this template. During the final registration of submillimetric T1w and T2w data to MNI space, images were resampled to a resolution of $0.4 \times 0.4 \times 0.4$ mm³, yielding a voxel volume of 0.064 mm³. To reduce interpolation artifacts given the anisotropic resolution of the T2w data, we applied a non-local up-sampling method that recovers high frequency information using a data-adaptive patch-based reconstruction together with a subsampling coherence constraint²⁷. MNI-space structural scans were subsequently anonymized by zeroing out the voxels in the vicinity of the facial surface, teeth, and auricles following a previously described procedure²⁸. For data sharing, images were converted to NIFTI (*.nii) format using mnc2nii. Please see Fig. 1 for a schematic overview of the preprocessing steps and data quality.

Protocol description

A single rater (JKY), blinded to case identities, carried out all segmentations using a 3D viewer (<http://www.bic.mni.mcgill.ca/ServicesSoftwareVisualization/>). Subfield segmentation took approximately 16 h per individual (8 h per hemisphere). Boundaries were based on anatomical descriptions of the hippocampus by Duvernoy²⁹ and Insausti³⁰. As spatial relationships between subfields vary along the hippocampal long axis, landmarks are separately described for the hippocampal head (Fig. 2a–e), body (Fig. 2f), and tail (Fig. 2g–j). These segments were defined as in our previous protocol³¹.

Segmentations were primarily performed on coronal T1w images, with cross-referencing to sagittal/axial views. T2w data eased the identification of the densely myelinated and thick molecular layer of the subiculum (forming its superior border). This layer is hyperintense on T1w and hypointense on T2w images (Fig. 2b–i, k); it is contiguous with, but distinct from the thinner molecular layer of CA1 (ref. 30). The second landmark is the molecular layer of the DG and that of CA fused across the vestigial hippocampal sulcus; this ensemble is visible as a T1w-hyperintense/T2w-hypointense band (Fig. 2c–i). The molecular layers, along with residual vascular cavities that follow the sulcal route, consistently appear on T2w images and separate the DG from the subiculum (inferiorly and medially) and the CA (inferiorly, laterally, and superiorly). We included alveus and fimbria in the CA1-3 label.

a) Hippocampal head. The hippocampal head includes the subiculum, CA1-3, and small portions of the DG. Its rostral-most section is composed of the subiculum only³⁰ (Fig. 2a). Here, the alveus surrounds

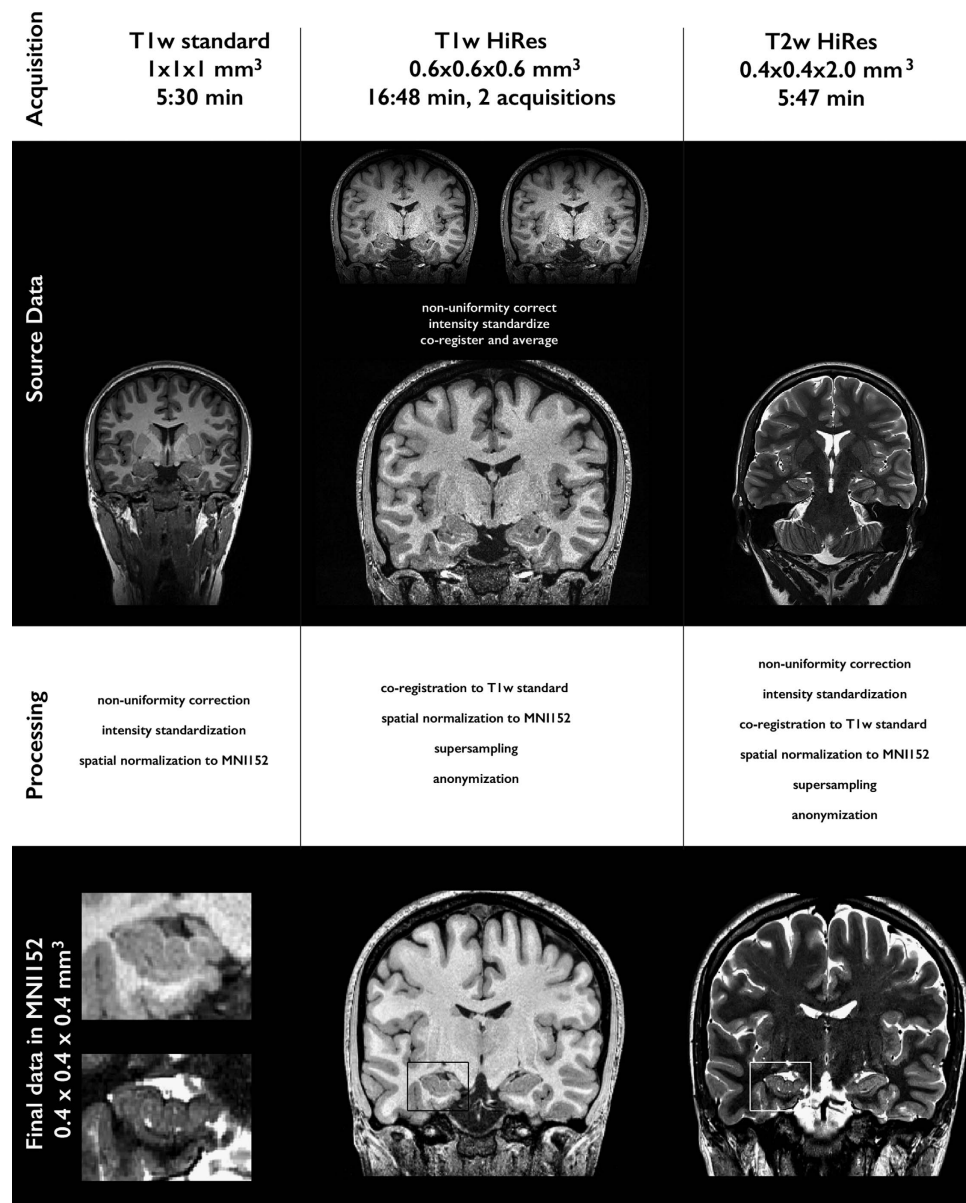

Figure 1. Dataset: schematic illustration of image acquisition, native data, image processing and final processed data.

the subiculum, separating it from the overlying amygdala; cross-referencing to the sagittal view confirmed this boundary. The inferior subicular boundary is formed by parahippocampal white matter running along the entire rostro-caudal extent of the hippocampus. Perforant projections from the entorhinal cortex to the subiculum occasionally blurred this boundary; in this case, we identified the subiculum by cross-referencing to axial/sagittal views. As the exact boundary between subiculum and infero-medial entorhinal cortex cannot be visualized on MRI, it was defined by extending a straight line along the gray-white matter border at the crown of the parahippocampal gyrus until it reached the cerebro-spinal fluid in the ambient cistern³².

When CA1 first becomes visible, it runs parallel to the subiculum; for a few slices, the molecular layer of the subiculum separates both structures, with CA1-3 on the top (Fig. 2b). More posteriorly, given the overlap (rather than sharp transition) between the pyramidal layers of CA1 and subiculum³⁰, we drew a line along the hippocampal sulcus pointing towards the fundus of the collateral sulcus (Fig. 2b,c). This often-oblique line has been previously used to describe this boundary¹⁹.

The hippocampal head exhibits 3–4 digitations before turning medially to form the posterior uncus. Each digitation encapsulates an extension of the DG. At the level of the head, however, the DG molecular layer that would have allowed for its identification cannot be visualized. For consistency, we merged CA

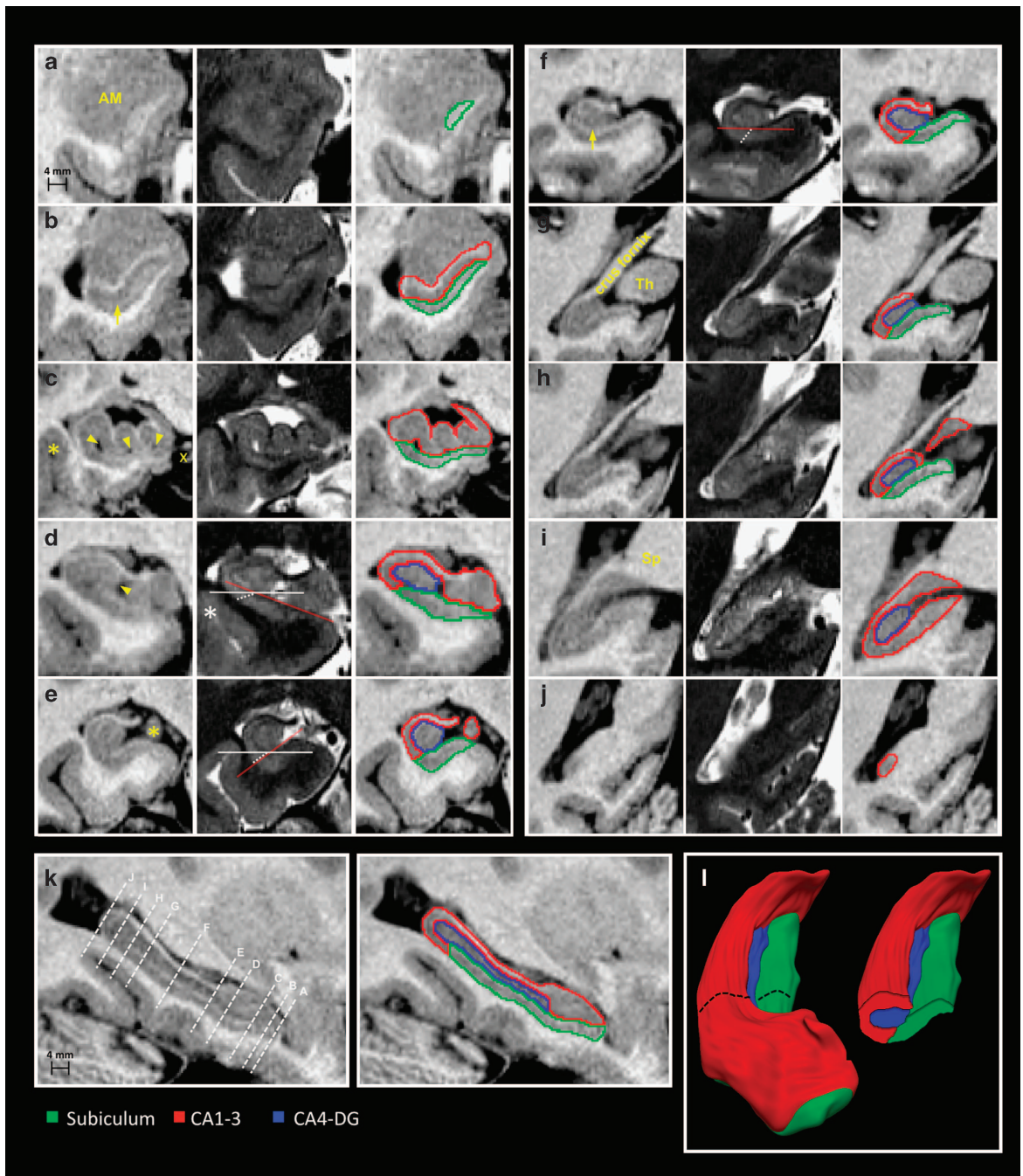

Figure 2. Anatomical boundaries of hippocampal subfields on T1- and T2-weighted MRI. Sections displaying critical landmarks are shown. (a,j) are the most rostral and caudal coronal sections. (a) The rostral-most tip of the hippocampus is composed of the subiculum; at this level, the alveus surrounds the subiculum, separating it from the overlying amygdala (AM). (b) When CA1 first becomes visible, it runs parallel to the subiculum; the structures are separated by the subicular molecular layer (arrow). (c) Vertical digitations of CA1-3 (arrowheads point to cavities within the hippocampal sulcus; x indicates the ambient cistern); the supero-lateral subicular interface with CA1 is drawn along a line following the hippocampal sulcus, directed towards the fundus of the collateral sulcus (asterisk). (d) The rostral-most portion of CA4-DG is set at the section where the medial portion of the DG, the margo denticulatus, becomes visible (arrowhead). (e) Junction between head and body, at the level of the uncus apex (asterisk). (f) Hippocampal body; the arrow points to the molecular layer of the subiculum. (g) Rostral portion of hippocampal tail: the crus fornix is fully visible and well demarcated from the thalamus (Th). (h) The caudal slice of the subiculum is set to the posterior-most section on which the thalamus can be identified. (i) Middle segment of the tail. The subiculum is replaced by CA1-3, at the level at which the crus fornix fuses with the splenium (Sp) of the corpus callosum. (j) Terminal segment of the tail. (k) Sagittal hippocampal section displaying planes of the coronal cuts. (l) 3D surface rendering of hippocampal subfields with a coronal cut at the level of the body. On coronal sections, the orientation of the hippocampal body varies across individuals, modifying the spatial relationships between subiculum and CA1. In d, the hippocampus is oriented clockwise. In e, it is oriented counter-clockwise and in f it has a horizontal position. The red line follows the slope of the superior border of the subiculum, the solid white line represents the horizontal axis, and the dashed white line is placed at the boundary between subiculum and CA1.

and DG at this level (Fig. 2c). We could reliably segment CA4-DG at the junction of head and body, where the medial surface of the DG (known as margo denticulatus) becomes visible (Fig. 2d).

b) Hippocampal body. Head and body interface at the caudal end of the uncus³¹ (Fig. 2e,f). Here, the margo denticulatus of the DG has a characteristic toothed appearance and is separated from the overhanging fimbria by the fimbriodentate sulcus. Coronally, the orientation of the hippocampal body varies along its rostral-caudal direction both across and within individuals. The term malrotation has been coined to describe this abnormal shifting/rotations of the long hippocampal axis relative to the horizontal plane^{33,34}, which likely affects the relative boundary between subiculum and CA1. To determine this border, we adapted our guidelines based on the position of the hippocampus on coronal slices: (1) if the left hippocampus was oriented counter-clockwise (clockwise for the right hippocampus), the boundary was defined as the extension of the line corresponding to the superior subicular border (Fig. 2e); (2) if the hippocampus was horizontally positioned, the border was defined as a line drawn from the lateral-most point of the subicular molecular layer at a 45 degrees angle until it reached the underlying white matter (Fig. 2f); (3) if the left hippocampus was oriented clockwise (counter-clockwise for the right), the border followed a line drawn from the lateral-most point of the subicular molecular layer towards the fundus of the collateral sulcus (Fig. 2d). Inferior and medial boundaries of the subiculum remained the same as in the head.

CA and DG form two U-shaped interlocking laminae, one fitting into the other, and separated from each other by the hippocampal sulcus. For consistency, voxels corresponding to the fused molecular layers of the CA1-3 and DG were assigned to CA4-DG. As the CA3-CA4 boundary cannot be resolved on MRI, the superior border of CA4-DG was drawn as the horizontal continuation of the hippocampal sulcus, from its most medially visible point towards the fimbriodentate sulcus.

c) Hippocampal tail. The junction between body and tail was set as the rostral-most slice at which the crus fornix becomes fully visible (Fig. 2g)³¹. In the initial segment of the tail, the CA1-subiculum boundary was determined to be the infero-lateral extension of the superior subicular border (Fig. 2g,h). Inferior and medial borders of the subiculum were defined as in the body. In the initial portion of the tail, CA1 is deeply located, hidden by the subiculum; more posteriorly, it appears at the surface of the parahippocampal gyrus, progressively replacing the subiculum. The exact posterior subicular border is not visible on MRI: we consistently chose it to be the posterior-most coronal slice on which the thalamus could be seen (Fig. 2h,i), verified on sagittal view. We excluded the isthmus of the cingulate gyrus, which replaces the subiculum in the middle and terminal segments of the tail, by excluding grey matter inferior to the hippocampal sulcus, best visualized sagittally. The hippocampal sulcus separates the DG from the subiculum in the initial segment, and from CA1-3 in the initial and middle segments. Furthermore, the fused molecular layers of CA and DG allowed us to visualize the caudal border of the DG on the sagittal view.

The posterior hippocampal end belongs to CA1-3 (Fig. 2j) and faces the cerebrospinal fluid of the lateral ventricle medially and of the atrium laterally. This boundary was best seen sagittally (Fig. 2k). While fimbria and alveus were included in CA1-3, we excluded the crus fornix (Fig. 2g). The latter joins the splenium of the corpus callosum.

Code availability

All MRI preprocessing employed standard routines (non-uniformity correction, intensity normalization, image registration). We used minc tools that are freely available on github (<https://github.com/BIC-MNI/minc-tools>). Similar processing can also be achieved using tools provided by other freely available packages, such as FreeSurfer (<http://freesurfer.net>) or FSL (<http://fsl.fmrib.ox.ac.uk/>). The patch-based up-sampling technique for T2w-images is available on P. Coupé's website (<https://sites.google.com/site/pierrickcoupe/softwares/super-resolution-for-3d-mri/monomodal>). Defacing was based on publically available code (https://surfer.nmr.mgh.harvard.edu/fswiki/mri_deface).

Data Records

The submillimetric 3 Tesla dataset are highly suitable for the development and cross-validation of future manual or automatic segmentation protocols. MRI data and subfield segmentations of all participants, detailed scan parameters, as well as stereotaxic probabilistic maps are available on Dryad (Data Citation 1) and NITRC (Data Citation 2). A README file with a detailed description of the content of all downloads is available there as well. MRI data files were converted from to DICOM to MINC format (using `dcm2mnc`) before processing, and to NIfTI (using `mnc2nii`) after processing. For every subject, high-resolution T1w and T2w data are available in 0.4 mm isotropic MNI152 space as well as in their native spaces. For registration purposes, the $1 \times 1 \times 1 \text{ mm}^3$ T1w data is also provided in native and stereotaxic space. Labels in NIfTI format of the subiculum, CA1-3 and CA4-DG are provided in the high-resolution MNI152 space. We furthermore provide probabilistic anatomical maps of each subfield in $1 \times 1 \times 1 \text{ mm}^3$ MNI152 space. To anonymize data, centre-specific study and participant codes have been removed using an automated procedure. MRI data have been de-faced. All participants were given sequential integer IDs with an 'S' prefix.

Subject	T1w MNI	T2w MNI	T1w native	T2w native
S01	7.23	4.76	3.48	4.95
S02	3.85	5.08	3.14	4.18
S03	3.27	3.90	2.97	4.36
S04	5.23	4.46	3.16	4.21
S05	4.28	4.82	3.26	4.66
S06	5.34	5.36	3.14	4.73
S07	5.03	4.07	3.14	4.02
S08	4.71	4.49	3.12	4.49
S09	5.46	4.61	3.40	3.97
S10	4.37	3.80	2.74	3.56
S11	4.47	5.01	2.75	4.49
S12	5.84	4.56	3.12	4.86
S13	4.15	4.18	2.78	3.68
S14	5.44	3.63	2.97	3.29
S15	5.55	3.86	3.16	4.00
S16	4.86	4.58	2.83	5.50
S17	3.69	5.30	3.15	4.91
S18	4.86	4.44	3.18	4.25
S19	3.89	4.07	2.83	4.24
S20	5.54	3.71	3.00	3.52
S21	4.17	4.21	2.75	4.97
S22	4.84	5.62	3.43	5.83
S23	4.72	4.20	2.83	4.01
S24	3.84	4.82	2.89	4.39
S25	3.84	5.71	2.73	5.48

Table 2. Contrast-to-noise estimates.

	Subiculum	CA1-3	CA4-DG	Whole hippocampus
Intra-rater				
Dice (%)	90.5 ± 1.6 (89.5–91.3)	92.9 ± 1.0 (92.3–93.4)	90.0 ± 1.9 (89.0–90.9)	92.6 ± 0.6 (95.9–96.8)
ICC	0.94	0.91	0.96	0.92
inter-rater				
Dice (%)	87.1 ± 5.3 (84.3–89.2)	90.3 ± 3.6 (88.4–91.7)	87.6 ± 4.8 (85.0–89.3)	94.3 ± 2.2 (93.1–95.2)
ICC	0.73	0.91	0.90	0.95

Table 3. Intra- and inter-rater reliability assessment.

Technical Validation

Contrast-to-noise ratio

To obtain a quantitative index of MRI data quality, we estimated Contrast-to-Noise ratio (CNR), similar to the approach carried out in a recently published study²¹. In short, an eroded mask of the CA1-3 was compared with an equivalently-sized mask of the temporal lobe white matter inferior to it. The CNR was estimated using the following formula:

$$CNR = \frac{\overline{WM} - \overline{GM}}{\sqrt{\text{var}(WM) + \text{var}(GM)}}$$

where \overline{WM} and \overline{GM} are the mean intensities in the WM and GM masks; $\text{var}(\cdot)$ is the intensity variance. We calculated the CNR for each subject in native T1w and T2w space, as well as in the MNI space on which segmentations were performed. For native T1w and T2w data, mean ± s.d. (range) CNR estimates across the sample were: 3.04 ± 0.23 (2.73–3.48) and 4.42 ± 0.64 (3.29–5.83). For supersampled and MNI space data, corresponding values were 4.74 ± 0.86 (3.27–7.73) and 4.53 ± 0.59 (3.63–5.71). Please see Table 2 for a subject-by-subject listing.

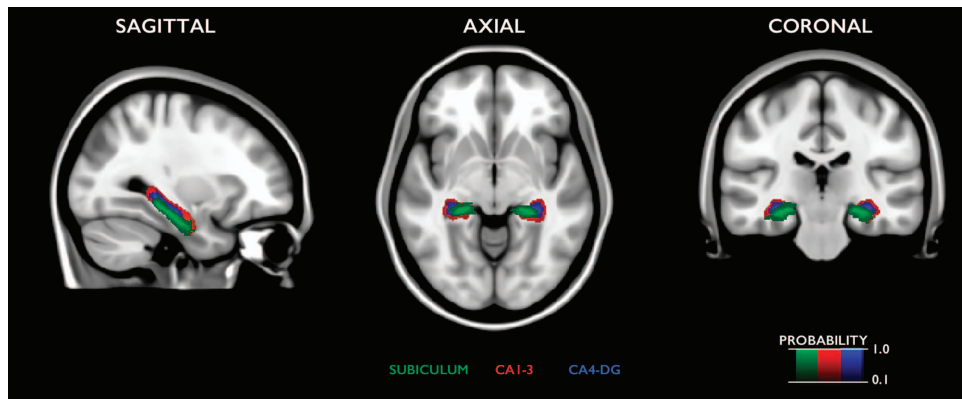

Figure 3. Statistical probabilistic atlas of hippocampal subfields overlaid on the MNI152 template.

Intra- and inter-rater reliability

JKY segmented subfields of 10 hippocampi (5 left, 5 right) from 10 different subjects twice, 6 months apart. We assessed inter-rater reliability comparing subfield delineations of 10 hippocampi segmented by JKY and another observer (KL), blinded to each other's segmentation. Reliability was quantified using Dice overlap indices between two labels³⁵, $D = 2 \times |M_1 \cap M_2| / (|M_1| + |M_2|) \times 100\%$, where M_1 is the 1st label, M_2 the 2nd label; $M_1 \cap M_2$ is the intersection of M_1 and M_2 ; $| \cdot |$ is the volume operator. We also calculated intra-class correlations (ICC). The Dice index quantifies the overlap of two labels geometrically, whereas ICC calculates statistical similarity. To approximate the actual distribution of reliability values, we employed 1,000 bootstrap-based subsamplings and computed 95% confidence intervals.

Table 3 displays mean \pm s.d. as well as bootstrap confidence interval of Dice indices for individual subfields. Overall, indices were ≥ 90 and 87% for intra- and inter-rater reliability, respectively. The ICC ranged from 0.91 to 0.96 within and from 0.73 to 0.91 between raters.

Probabilistic anatomical maps

For each MNI152-space subfield label, we generated statistical anatomical maps that outline the probability of subfield location across participants (Fig. 3).

Usage Notes

The procedures we employed in this study resulted in a high-resolution 3 Tesla dataset containing submillimetric MRI data in native and MNI152 space, together with manual labels of three hippocampal subfields in MNI152 space. Data are shared in documented standard formats, such as NIfTI or plain text files, to enable further processing in arbitrary analysis environments with no imposed dependencies on proprietary tools. Exam card printouts from the scanner are also available for local implementation of the image acquisition protocol. All processing performed on the released data article were produced by openly accessible software on standard computer workstations. Data are available on a curated open access repository (Data Citation 1) and on NIRTIC (Data Citation 2).

References

- Dede, A. J. O., Squire, L. R. & Wixted, J. T. A novel approach to an old problem: Analysis of systematic errors in two models of recognition memory. *Neuropsychologia* **52**, 51–56 (2014).
- Pohlack, S. *et al.* Bigger is better! Hippocampal volume and declarative memory performance in healthy young men. *Brain Struct. Funct.* **219**, 255–267 (2014).
- Blümcke, I. *et al.* International consensus classification of hippocampal sclerosis in temporal lobe epilepsy: A Task Force report from the ILAE Commission on Diagnostic Methods. *Epilepsia* **54**: 1315–1324 (2013).
- Van Hoesen, G. W., Hyman, B. T. in *Progress in Brain Research* Vol. 83 (eds Zimmer J., Storm-Mathisen J. & Ottersen, O. P.) 445–457 (Elsevier, 1990).
- Whitwell, J. L. *et al.* Neuroimaging correlates of pathologically defined subtypes of Alzheimer's disease: a case-control study. *The Lancet Neurology* **11**, 868–877 (2012).
- Videbech, P. & Ravnkilde, B. Hippocampal Volume and Depression: A Meta-Analysis of MRI Studies. *American Journal of Psychiatry* **161**, 1957–1966 (2004).
- Wright, I. C. *et al.* Meta-Analysis of Regional Brain Volumes in Schizophrenia. *American Journal of Psychiatry* **157**, 16–25 (2000).
- Bentivoglio, M. & Swanson, L. W. On the fine structure of the pes Hippocampi major (with plates XIII–XXIII). *Brain Research Bulletin* **54**, 461–483 (2001).
- Ramón y Cajal, S. *Histologie du système nerveux de l'homme & des vertébrés* (Maloine, 1911).
- Rose, M. Die Sogennante. Riechrinde beim Menschen und beim Affen. II. Teil des 'Allocortex bei Tier und beim Mensch'. *Journal für Psychologie und Neurologie* **34**, 261–401 (1927).
- Vogt, O. V. C. Sitz und Wesen der Krankheiten im Lichte der topistischen Hirnforschung und des Variierens der Tiere. I. Teil: Befunde der topistischen Hirnforschung als Beitrag zur Lehre vom Krankheitssitz. *J Psychol Neurol* **47**, 237–457 (1937).
- Lorente De Nó, R. Studies on the structure of the cerebral cortex. II. Continuation of the study of the ammonic system. *Journal für Psychologie und Neurologie* **46**, 113–177 (1934).

13. Konrad, C. *et al.* Defining the human hippocampus in cerebral magnetic resonance images—an overview of current segmentation protocols. *Neuroimage* **47**, 1185–1195 (2009).
14. Mueller, S. G. *et al.* Measurement of hippocampal subfields and age-related changes with high resolution MRI at 4T. *Neurobiol. Aging* **28**, 719–726 (2007).
15. La Joie, R. *et al.* Differential effect of age on hippocampal subfields assessed using a new high-resolution 3T MR sequence. *Neuroimage* **53**, 506–514 (2010).
16. Malykhin, N. V., Lebel, R. M., Coupland, N. J., Wilman, A. H. & Carter, R. In vivo quantification of hippocampal subfields using 4.7 T fast spin echo imaging. *Neuroimage* **49**, 1224–1230 (2010).
17. Henry, T. R. *et al.* Hippocampal Sclerosis in Temporal Lobe Epilepsy: Findings at 7 T. *Radiology* **261**, 199–209 (2011).
18. Bonnici, H. *et al.* Multi-voxel pattern analysis in human hippocampal subfields. *Frontiers in Human Neuroscience* **6**, 290 (2012).
19. Bender, A. R., Daugherty, A. M. & Raz, N. Vascular Risk Moderates Associations between Hippocampal Subfield Volumes and Memory. *Journal of Cognitive Neuroscience* **25**, 1851–1862 (2013).
20. Wisse, L. E. M. *et al.* Subfields of the hippocampal formation at 7T MRI: In vivo volumetric assessment. *NeuroImage* **61**, 1043–1049 (2012).
21. Winterburn, J. L. *et al.* A novel in vivo atlas of human hippocampal subfields using high-resolution 3 T magnetic resonance imaging. *NeuroImage* **74**, 254–265 (2013).
22. Goubran, M. *et al.* In vivo normative atlas of the hippocampal subfields using multi-echo susceptibility imaging at 7 Tesla. *Human Brain Mapping* **35**, 3588–3601 (2014).
23. Rhindress, K., Ikuta, T., Wellington, R., Malhotra, A. & Szeszko, P. Delineation of hippocampal subregions using T1-weighted magnetic resonance images at 3 Tesla. *Brain Struct. Funct.* **220**, 3259–3272 (2014).
24. Sled, J. G., Zijdenbos, A. P. & Evans, A. C. A nonparametric method for automatic correction of intensity nonuniformity in MRI data. *IEEE Trans. Med. Imaging* **17**, 87–97 (1998).
25. Fonov, V. *et al.* Unbiased average age-appropriate atlases for pediatric studies. *NeuroImage* **54**, 313–327 (2011).
26. Collins, D. L., Neelin, P., Peters, T. M. & Evans, A. C. Automatic 3D intersubject registration of MR volumetric data in standardized Talairach space. *J Comput. Assist Tomogr.* **18**, 192–205 (1994).
27. Manjon, J. V. *et al.* Non-local MRI upsampling. *Medical image analysis* **14**, 784–792 (2010).
28. Bischoff-Grethe, A. *et al.* A technique for the deidentification of structural brain MR images. *Human brain mapping* **28**, 892–903 (2007).
29. Duvernoy, H. M. *The human hippocampus: functional anatomy, vascularization, and serial sections with MRI* (Springer, 2005).
30. Insausti, R. & Amaral, D. G. in *The human nervous system* (Academic Press, 2004).
31. Bernasconi, N. *et al.* Mesial temporal damage in temporal lobe epilepsy: a volumetric MRI study of the hippocampus, amygdala and parahippocampal region. *Brain: a journal of neurology* **126**, 462–469 (2003).
32. Bernasconi, N. *et al.* Entorhinal cortex in temporal lobe epilepsy: a quantitative MRI study. *Neurology* **52**, 1870–1876 (1999).
33. Bernasconi, N., Kinay, D., Andermann, F., Antel, S. & Bernasconi, A. Analysis of shape and positioning of the hippocampal formation: an MRI study in patients with partial epilepsy and healthy controls. *Brain: a journal of neurology* **128**, 2442–2452 (2005).
34. Baulac, M. *et al.* Hippocampal developmental changes in patients with partial epilepsy: Magnetic resonance imaging and clinical aspects. *Ann. Neurol.* **44**, 223–233 (1998).
35. Zijdenbos, A. P., Dawant, B. M., Margolin, R. A. & Palmer, A. C. Morphometric analysis of white matter lesions in MR images: method and validation. *IEEE Trans. Med. Imaging* **13**, 716–724 (1994).

Data Citations

1. Kulaga-Yoskovitz *et al.* *Dryad*. <http://dx.doi.org/10.5061/dryad.gc72v> (2015).
2. Kulaga-Yoskovitz *et al.* *NITRC*. <http://www.nitrc.org/projects/mni-hisub25> (2015).

Acknowledgements

This work was supported by the Canadian Institutes of Health Research (CIHR MOP-57840 and CIHR MOP-123520).

Author Contributions

J.K.Y.: Study and Protocol design, performed manual segmentations, writing of manuscript. B.C.B.: Study design, data preparation, technical validation, writing of manuscript. S.H.: Image processing, technical validation, provided conceptual discussion. T.M.: Image processing, provided conceptual discussion. K.E.L.: Inter-rater reliability. A.W.J.K.: Devised MRI acquisition procedure, provided conceptual discussion. J.S.: Provided conceptual discussion. A.B.: Study design, revised the manuscript, provided conceptual discussion, obtained funding. N.B.: Study and protocol design, data acquisition, writing of manuscript, obtained funding, study supervision

Additional Information

Competing financial interests: The authors declare no competing financial interest.

How to cite this article: Kulaga-Yoskovitz, J. *et al.* Multi-contrast submillimetric 3 Tesla hippocampal subfield segmentation protocol and dataset. *Sci. Data* 2:150059 doi: 10.1038/sdata.2014.59 (2015).



This work is licensed under a Creative Commons Attribution 4.0 International License. The images or other third party material in this article are included in the article's Creative Commons license, unless indicated otherwise in the credit line; if the material is not included under the Creative Commons license, users will need to obtain permission from the license holder to reproduce the material. To view a copy of this license, visit <http://creativecommons.org/licenses/by/4.0>

Metadata associated with this Data Descriptor is available at <http://www.nature.com/sdata/> and is released under the CC0 waiver to maximize reuse.