



This is a repository copy of *Lung MRI with hyperpolarised gases : current & future clinical perspectives*.

White Rose Research Online URL for this paper:
<https://eprints.whiterose.ac.uk/176562/>

Version: Published Version

Article:

Stewart, N.J., Smith, L.J., Chan, H.-F. et al. (16 more authors) (2021) Lung MRI with hyperpolarised gases : current & future clinical perspectives. *The British Journal of Radiology*, 94. 20210207. ISSN 0007-1285

<https://doi.org/10.1259/bjr.20210207>

Reuse

This article is distributed under the terms of the Creative Commons Attribution (CC BY) licence. This licence allows you to distribute, remix, tweak, and build upon the work, even commercially, as long as you credit the authors for the original work. More information and the full terms of the licence here:
<https://creativecommons.org/licenses/>

Takedown

If you consider content in White Rose Research Online to be in breach of UK law, please notify us by emailing eprints@whiterose.ac.uk including the URL of the record and the reason for the withdrawal request.



eprints@whiterose.ac.uk
<https://eprints.whiterose.ac.uk/>

Received:
11 February 2021

Revised:
26 April 2021

Accepted:
12 May 2021

© 2021 The Authors. Published by the British Institute of Radiology under the terms of the Creative Commons Attribution 4.0 Unported License <http://creativecommons.org/licenses/by/4.0/>, which permits unrestricted use, distribution and reproduction in any medium, provided the original author and source are credited.

Cite this article as:

Stewart NJ, Smith LJ, Chan H-F, Eaden JA, Rajaram S, Swift AJ, et al. Lung MRI with hyperpolarised gases: current & future clinical perspectives. *Br J Radiol* 2021; **94**: 20210207.

FUNCTIONAL IMAGING IN THE LUNG SPECIAL FEATURE: REVIEW ARTICLE

Lung MRI with hyperpolarised gases: current & future clinical perspectives

¹NEIL J STEWART, PhD, ¹LAURIE J SMITH, PhD, ¹HO-FUNG CHAN, PhD, ¹JAMES A EADEN, MBChB, ¹SMITHA RAJARAM, MBChB, ¹ANDREW J SWIFT, MBChB, PhD, ¹NICHOLAS D WEATHERLEY, MBChB, PhD, ¹ALBERTO BIANCARDI, PhD, ¹GUILHEM J COLLIER, PhD, ²DAVID HUGHES, MD, ²GILL KLAFKOWSKI, MD, ¹CHRISTOPHER S JOHNS, MBChB, PhD, ²NOREEN WEST, MD, ²KELECHI UGONNA, MD, ³STEPHEN M BIANCHI, MBChB, PhD, ³ROD LAWSON, MA, PhD, ³IAN SABROE, MBBS, PhD, ¹HELEN MARSHALL, PhD and ^{1,4}JIM M WILD, PhD

¹POLARIS, Department of Infection, Immunity & Cardiovascular Disease, University of Sheffield, Sheffield, UK

²Sheffield Children's NHS Foundation Trust, Sheffield, UK

³Directorate of Respiratory Medicine, Sheffield Teaching Hospitals NHS Trust, Sheffield, UK

⁴Insigneo Institute of In Silico Medicine, Sheffield, UK

Address correspondence to: Jim M Wild
E-mail: j.m.wild@sheffield.ac.uk

ABSTRACT

The use of pulmonary MRI in a clinical setting has historically been limited. Whilst CT remains the gold-standard for *structural* lung imaging in many clinical indications, technical developments in ultrashort and zero echo time MRI techniques are beginning to help realise non-ionising *structural* imaging in certain lung disorders. In this invited review, we discuss a complementary technique – hyperpolarised (HP) gas MRI with inhaled ³He and ¹²⁹Xe – a method for *functional* and *microstructural* imaging of the lung that has great potential as a clinical tool for early detection and improved understanding of pathophysiology in many lung diseases. HP gas MRI now has the potential to make an impact on clinical management by enabling safe, sensitive monitoring of disease progression and response to therapy. With reference to the significant evidence base gathered over the last two decades, we review HP gas MRI studies in patients with a range of pulmonary disorders, including COPD/emphysema, asthma, cystic fibrosis, and interstitial lung disease. We provide several examples of our experience in Sheffield of using these techniques in a diagnostic clinical setting in challenging adult and paediatric lung diseases.

INTRODUCTION

Pulmonary MRI has historically had limited clinical impact due to the poor image signal-to-noise and short T2* caused by magnetic susceptibility differences between air and lung parenchyma. Whilst CT remains the gold-standard for structural lung imaging in many clinical indications, the advent of ultrashort and zero echo time (UTE/ZTE) acquisition techniques has enabled ¹H pulmonary MRI to advance to a point such that it is now recommended clinically for certain disorders.¹ Hyperpolarised (HP) gases, ³He and ¹²⁹Xe, as inhaled MRI contrast agents offer a wealth of complementary information about the function and microstructure of the lung and have great potential as a clinical tool for early detection and understanding of patho-physiology of certain lung diseases. HP gas MRI is now poised to impact upon clinical management through

safe, sensitive monitoring of disease progression and response to therapy.

In this invited review, we briefly introduce HP gas MRI techniques and what aspects of lung function they probe. Then, focusing on the substantial evidence base gathered to date, we review HP gas MRI studies in patients with a range of pulmonary disorders, including emphysema, asthma, cystic fibrosis, and interstitial lung disease. Finally, we review our experience of using the technique in Sheffield in a diagnostic clinical setting.

HP gas MRI methodology

Gases are intrinsically low spin density and conventional polarisation by the scanner's magnetic field generally provides a weak signal for imaging, although encouraging

results with thermally polarised fluorinated gases are emerging for imaging lung ventilation.^{2,3} However, for certain gases such as ^3He and ^{129}Xe , the MR signal can be boosted by 4–5 orders of magnitude through hyperpolarisation, typically achieved through spin-exchange optical pumping with a high-powered laser.⁴ Once hyperpolarised, these gases can be delivered to a patient in up to 1 L doses via a plastic bag. MR image acquisition is usually performed during a short breath-hold (<15 s) after inhalation from the bag, and throughout which vital signs are monitored.

We now briefly review the different aspects of lung function, physiology and microstructure that the method can be used to investigate.

Ventilation: Direct MR imaging of HP gas in the lungs provides a measure of gas density and allows the visualisation of the distribution and heterogeneity of lung ventilation; *i.e.* the delivery of inspired gas to the alveoli and distal airways. Ventilation abnormalities/defects – signal voids in the image – reflect the absence of HP gas in affected regions of the lung and can be caused by obstruction or constriction of the airways.

Ventilation biomarkers: Ventilation defect percentage (VDP); the percentage of low/zero intensity pixels in the image, or its inverse, the ventilated volume percentage (VV%), are the most commonly used biomarkers of ventilation (Figure 1a). Ventilation heterogeneity can be further quantified by calculating the coefficient of variation (CV)^{5,6} (Figure 1b), or classifying pixels into defect, low, normal and high ventilation bins.⁷

Microstructure (Diffusion-weighted MRI): Both ^3He and ^{129}Xe gases are 4–5 orders of magnitude more diffusive than water molecules in bodily tissues, and are therefore well suited for diffusion-weighted MRI. Inhaled gas atoms diffuse in the acinar airspace through random Brownian motion, and encounter the alveolar walls several times over a time-scale of ~milliseconds (Figure 2a). This leads to a diffusion restriction dependent on the acinar microstructure, and which can be probed by HP gas diffusion-weighted MRI.

Biomarkers of microstructure: The apparent diffusion coefficient (ADC) can be mapped voxel-by-voxel providing regional information on alveolar airspace size⁹; its mean value across the lungs provides a simple, sensitive biomarker (Figure 2b). Multiple b-value diffusion-weighted MRI with theoretical modelling of the complex gas diffusion signal allows quantification of various acinar airway morphological parameters including the surface-area-to-volume ratio, alveolar radii and mean diffusive length scale (LmD) (Figure 2c).^{10–12}

Gas exchange (Dissolved-phase ^{129}Xe MRI): Xenon is moderately soluble in lung parenchyma and blood (Figure 3a) and ^{129}Xe exhibits distinct resonances in the tissue and blood plasma (TP) and separately, the red blood cells (RBCs) in the pulmonary capillaries that are chemically shifted from the gaseous ^{129}Xe in the alveolar airspace.¹⁴ MR spectroscopy (MRS),^{15,16} chemical shift saturation recovery (CSSR)¹⁷ and chemical shift imaging

Figure 1. a) Example HP gas ventilation image (red) overlaid on a ^1H MRI anatomical image (green). VDP is derived by identifying low / no signal voxels (defects; pink) and calculating their volume percentage of the whole of the lungs as determined from ^1H MRI. (b) HP gas ventilation images of the lungs of a healthy child and a child with CF, exhibiting homogeneous and heterogeneous ventilation, respectively. CV is derived by sliding a kernel (in this case 3×3) over the image and calculating the coefficient of variation for the central voxel in the window. The mean, median or interquartile range of the resulting CV histogram can be quoted. CF, cystic fibrosis; CV, coefficient of variation; HP, hyperpolarised; VDP, ventilation defect percentage.



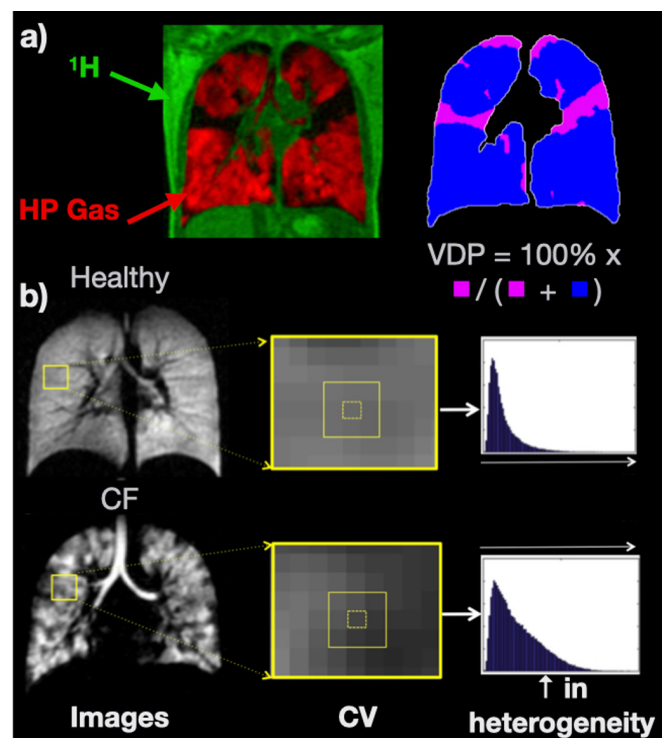

techniques^{13,18} allow the investigation of gas exchange function by directly measuring the ^{129}Xe MR signal in each of these compartments.

Gas exchange biomarkers: The signal ratios of ^{129}Xe in different physiochemical compartments; RBC:TP, RBC:Gas, TP:Gas are used as quantitative gas exchange biomarkers (Figure 3b), and can be used to distinguish RBC transfer (indicative of *true* gas exchange) from parenchymal tissue thickening. Diffusion modelling of time resolved ^{129}Xe spectroscopic techniques allows quantification of various alveolar morphological parameters.

A summary of the different imaging biomarkers that can be derived from HP gas MRI, and their reference values in healthy subjects, is presented in Table 1.

Practicalities of HP gas MRI

From a practical perspective, the following requirements must be met to perform HP gas MRI in a clinical setting: (1) regulatory-approved gas polariser (>£350k); (2) licence for gas manufacture

Figure 2. (a) cartoon of HP gas diffusion in the lungs of a healthy subject and a patient with COPD; diffusion is more *restricted* in the former, while emphysematous tissue destruction leads to *less-restricted (freer)* diffusion in the latter, *i.e.* increased ADC. (b) HP ^{129}Xe ADC maps, indicating significantly increased ADC in a patient with COPD compared with a healthy subject. (c) representative diffusion-weighted HP ^{129}Xe MRI-derived morphological maps of the mean alveolar diffusion length scale, depicting increased alveolar size in patients with IPF and COPD in comparison to healthy subjects (adapted from⁸). As is clear from the ADC and LmD maps obtained from the lungs of the COPD patient in b) and c); these metrics can only be calculated for ventilated areas of the lung. ADC, apparent diffusion coefficient; COPD, chronic obstructive pulmonary disease; HP, hyperpolarised; IPF, idiopathic pulmonary fibrosis.

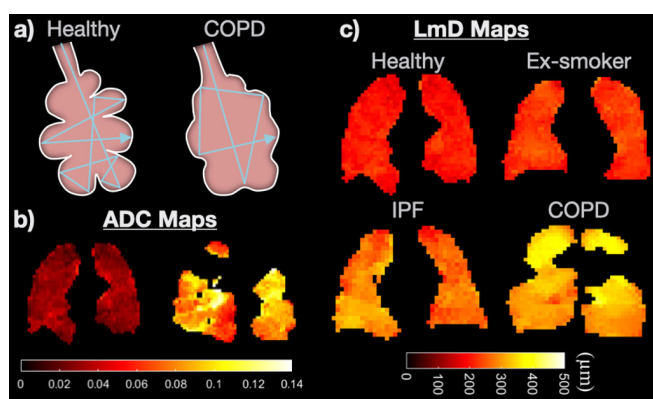

and inhalation (may initially be a research licence as an investigative medicinal product, but ultimately, approval from the MHRA, FDA or other regulatory body is needed for diagnostic use); (3) multinuclear (broadband) MRI scanner (1.5 T or 3 T) and vendor support; (4) radiofrequency transmit-receive coils for the nuclei of interest (>£35k); (5) NHS or other healthcare institution referral pathway.

From the perspective of raw materials, ^{129}Xe -isotope enriched xenon costs around £180/L and doses of 500–1000 mL are typically needed. However, use of the 26% ^{129}Xe natural abundance mixture is much cheaper (~£25/L) and provides adequate results for ventilation imaging (the most common clinically-requested scan in our institution).²² Whilst the initial outlay for several of these components can be significant, a scalable health-care economics model for patient scanning with HP ^{129}Xe MRI is potentially achievable in the context of a regional hub in a large teaching hospital setting, when viewed alongside the NHS tariff costs for other specialist imaging and comprehensive lung function testing.

A HP gas lung MRI protocol can take around 15–30 min to complete, including the time required for set-up of the ^3He or ^{129}Xe radiofrequency coil. In total, between 2 and 5 doses of gas are typically delivered; one small dose (~few 10 of mL) for calibration of the acquisition parameters – including flip angle and Larmor resonance frequency of the gas nuclei – and the remaining main dose(s) (500–1000 mL) for ventilation,

Figure 3. a) Schematic of xenon diffusion from the alveolar (gas) phase into the lung tissue and blood. (b) Simulated ^{129}Xe MR spectra in healthy human lungs, indicating the chemically-shifted (δ) gas, TP and RBC resonances. In the inset, the difference in the dissolved phase (TP and RBC) part of the spectrum typically observed in the lungs of patients with IPF compared with healthy subjects is shown; notably, an increased TP resonance relative amplitude and reduced RBC resonance relative amplitude. These chemically shifted signals can be separately imaged via chemical shift imaging pulse sequences to obtain signal ratio maps; c) representative signal ratio maps obtained from a patient with IPF; yellow arrows indicate a region of reduced RBC transfer (gas exchange) that was normally ventilated (reproduced from Collier et al.¹³). IPF, idiopathic pulmonary fibrosis; RBC, red blood cell; TP, tissue and blood plasma.



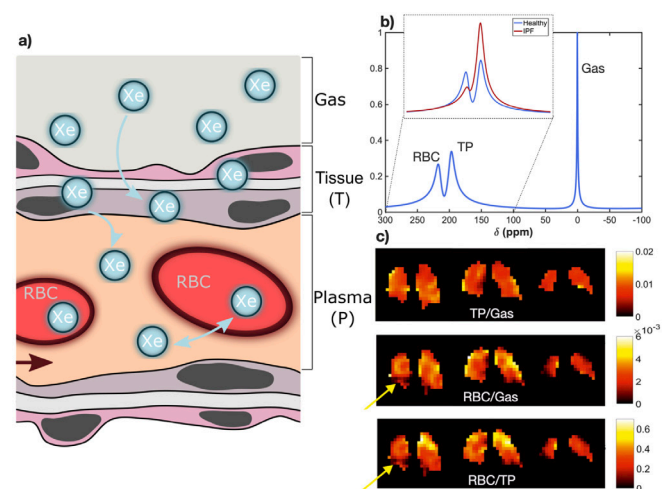

diffusion-weighted and/or dissolved-phase imaging. The choice of scans to perform depends on the diagnosis/symptoms of the patient, as discussed in the following sections. For example, in asthma, which is characterised by airway inflammation, ventilation imaging alone is usually sufficiently sensitive to airway obstruction and additional HP gas acquisitions may not add clinically significant information. In contrast, acquisition of dissolved-phase imaging data will be of a priority in patients where gas-exchange limitation is known/anticipated. The HP gas protocol is usually combined with a ^1H pulmonary MRI protocol, which can take an additional 10–30 min to complete and may include some or all of the following: anatomical scans including spoiled gradient echo-, turbo spin echo or steady-state free precession-based sequences; ultrashort echo time scans for high-resolution structural imaging; non-contrast and/or contrast-enhanced perfusion scans; dynamic ^1H MRI and possibly oxygen-enhanced imaging. In our experience, these methods can be performed equally well on both 1.5 T and 3 T scanner platforms that are typical for the bulk of clinical practice, with the former generally more forgiving for thoracic applications.^{22–25} As the HP gas portion of the scan is most time critical (due to the dose timing of the hyperpolarisation process) and costly to repeat, it is conventional to perform this prior to the ^1H portion and certainly before any paramagnetic intravenous contrast agents have been administered. The signal enhancement induced by the hyperpolarisation process is non-permanent and

Table 1. Summary of key clinical metrics that can be derived from HP gas MRI

Biomarker	Description	Healthy reference values
VDP (VV)	Ventilation defect percentage (Ventilated volume): percentage of total lung volume that is not ventilated (or opposite) → metric of ventilation	0 ~ 5% ^b (95 ~ 100%) (ref ^{5,19})
CV (VH _i)	Coefficient of variation (Ventilation heterogeneity index): metrics of regional ventilation heterogeneity	Mean CV <15% (ref ²⁰) IQR CV <10% (ref ⁵) ^c
ADC	Apparent diffusion coefficient: describes how far gas can diffuse in a given time before being impeded → metric of alveolar size	³ He: 0.190 ± 0.017 cm ² .s ⁻¹ ¹²⁹ Xe: 0.038 ± 0.003 cm ² .s ⁻¹ (ref ⁶)
LmD	Mean diffusive length scale: comparable to histology mean linear intercept → metric of alveolar size	³ He: 212 ± 24 μm ¹²⁹ Xe: 205 ± 23 μm (ref ⁶)
RBC/TP RBC/Gas TP/Gas	Ratios of ¹²⁹ Xe signal in RBC vs tissue plasma vs gas phase (alveoli) of the lungs: RBC/TP: metric of gas exchange function and parenchymal tissue thickening; RBC/Gas: metric of gas exchange and perfusion; TP/Gas: metric of tissue thickening	~0.47 ~3.6×10 ⁻³ ~7.5×10 ⁻³ (ref ^{13 a})

ADC, apparent diffusion coefficient; CV, coefficient of variation; IQR, interquartile range; SNR, signal-to-noise ratio; RBC, red blood cell; TP, tissue and blood plasma; VDP, ventilation defect percentage; VH_i, Ventilation heterogeneity index; VV, ventilated volume.

^aThese values are appropriate for the IDEAL method described in Collier et al¹³ (for other gas exchange imaging methods, values may differ, see e.g. Wang et al²¹)

^bThese values depend on the exact analysis technique and are provided as a guide only.

^cThese values vary with analysis technique, image SNR, and statistic (mean, median, IQR, etc.) chosen

decays according to the longitudinal relaxation time (T₁) of the gas. This is of the order of hours in an oxygen-free environment and a stable magnetic field, but reduces to ~10s of seconds in the lungs. Ideally, doses of HP gas should be stored in a magnetic field prior to delivery; it is practical to situate the polariser in a room proximal to the MR scanner or otherwise use a magnetic container to transport the gas over larger distances.

Both ³He and ¹²⁹Xe are considered safe for inhalation in the relatively small dosages used for MRI. In 100 individuals with a range of lung conditions, Lutey et al reported no serious adverse events and no effect on vital signs from the ³He breath-hold MRI procedure, other than a small post-imaging decrease in mean heart rate and a transient mean decrease in SpO₂ of ~4% within the first minute after inhalation.²⁶ Unlike helium, xenon has anaesthetic properties at a sustained minimum alveolar concentration (MAC) of between 63 and 71%,^{27,28} however the doses and short breath-hold durations used in HP ¹²⁹Xe lung MRI yield a transient alveolar concentration far below this. A number of safety and tolerability studies in adults and children with a variety of pulmonary disorders have reported no serious

or severe adverse events after ¹²⁹Xe breath-hold.^{29–31} As with ³He, transient decreases in SpO₂ of a few percentage points after ¹²⁹Xe breath-hold are commonly observed, but resolve within 1–2 min. Many adult patients report mild transient symptoms including dizziness, paresthesia and euphoria that fully resolve within a few minutes after inhalation.²⁹

We note that a significant proportion of the historical literature is occupied by research on ³He due to its relatively high gyromagnetic ratio (high intrinsic MR signal). However, ³He is not naturally abundant, its availability has become severely regulated, and costs have risen to the point that it is not an economically viable agent for widespread clinical use.³² For this reason, coupled with the fact that dissolved-phase MRI of pulmonary gas exchange is exclusively possible with ¹²⁹Xe, which is of great clinical interest, the HP gas MRI field has generally transitioned to the use of ¹²⁹Xe over the last 5–10 years. A comparison of the key properties of the two gases relevant to their application in lung MRI is shown in Table 2; most notably highlighting the lower diffusivity of ¹²⁹Xe.

Table 2. Key Properties of HP Gas Nuclei

Property	¹ H	³ He	¹²⁹ Xe
Isotopic abundance (%)	99.99	1.4 × 10 ⁻⁴	26.44 (natural abundance) 80–90 (¹²⁹ Xe-enriched)
Gyromagnetic ratio (MHz/T)	42.58	-32.44	-11.78
Self-diffusion coefficient (cm ² /s) ^d	2 × 10 ⁻⁵	2.05	0.06
Diffusion coefficient in air (cm ² /s) ^d	-	0.86	0.14
Approximate Cost (£/L)	-	500	150 (¹²⁹ Xe-enriched) 25 (natural abundance)

^dDiffusion coefficients taken from Chen et al³³

Figure 4. Patient A (13 years): clinical diagnosis of PCD; referred due to questionable clinical benefit of their standard physiotherapy. At baseline, spirometry showed a mixed obstructive/restrictive defect, suggesting an obstructive pattern with a significant gas-trapping component. Pre-physiotherapy ^{129}Xe ventilation images (a) show clear evidence of ventilation defects in the lung bases at baseline. Physiotherapy was performed using a PEP device. Post-physiotherapy ^{129}Xe MRI (b) exhibited a marked reduction in the degree of ventilation defects, although some abnormalities remained. Whilst VDP decreased from 9.0 to 3.5%, there was no clear change in VH_i . Post-physiotherapy spirometry showed an increase in FEV_1 of 8.4%, but no change in FVC. Complementary ^1H SPGR imaging at RV (far right panel) indicated a visible decrease in gas trapping in the locations where ventilation defects improved, though some remaining gas trapping was evident. Complementary structure-function (^1H - ^{129}Xe) MRI helped assess the benefits of performing the physiotherapy regime in this patient. Despite small improvements in FEV_1 , a clear improvement in regional ventilation and a significant reduction in VDP was observed. FVC, forced vital capacity; PEP, positive expiratory pressure; VDP, ventilation defect percentage.



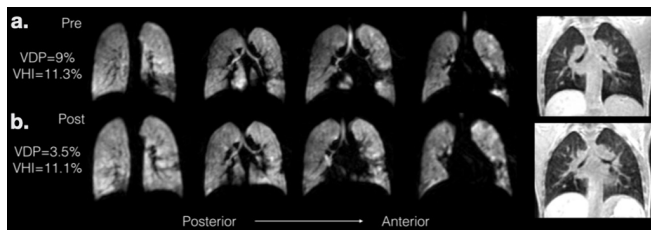

In the following sections, we review the respiratory disease areas where the technique has made a clinical research impact.

COPD & emphysema

Chronic obstructive lung disease (COPD) is a leading cause of mortality worldwide. Underdiagnosis, comorbidities and a lack of treatment access, all contribute to a significant healthcare burden.³⁴ Emphysema is a form of COPD characterised by irreversible damage to the alveolar walls, leading to impaired gas exchange. Hyperpolarised gas MRI offers a sensitive means to characterise and stage emphysema, and may provide clinical utility in both early and late disease; in identifying early disease and suitable patients for early interventions, and also guiding targeted therapies such as endobronchial valves and lung volume reduction surgery.

Ventilation

HP gas ventilation MRI is highly sensitive to airway obstruction, and exhibits significant ventilation abnormalities in patients with emphysema, and COPD more broadly. The safety of HP gas ventilation MRI in smokers, patients with COPD and candidates for lung volume reduction surgery (LVRS) is well documented.^{26,29} ^{129}Xe tends to exhibit increased VDP in participants with COPD when compared with ^3He ,^{6,35} and regions of high ^{129}Xe VDP have been reported to correlate with emphysema on CT.³⁶ Direct visualisation of collateral ventilation – a proposed response mechanism to compensate for airflow obstruction – has

Figure 5. Patients B and C: Two patients with a clinical diagnosis of Fanconi Anaemia who had previously received a bone-marrow transplant. Both patients presented with similar symptoms of shortness of breath on exertion. Due to the underlying diagnosis and ionising radiation risk, the clinical team were reluctant to request a clinical CT. Both patients reported respiratory symptoms. Patient B (5 years) was unable to perform spirometry with adequate technique. Patient C had normal spirometry and TL_{CO} . These patients exhibited quite different patterns of underlying ventilation; Patient B had significant ventilation defects present throughout the lungs, whilst Patient C exhibited homogeneous ventilation. Patient B therefore had underlying respiratory pathology matching the documented symptoms, whilst Patient C had normal spirometry, T_{LCO} and ^{129}Xe ventilation MRI. The MR images in these two similar cases demonstrated different outcomes and allowed bespoke management plans to be created.



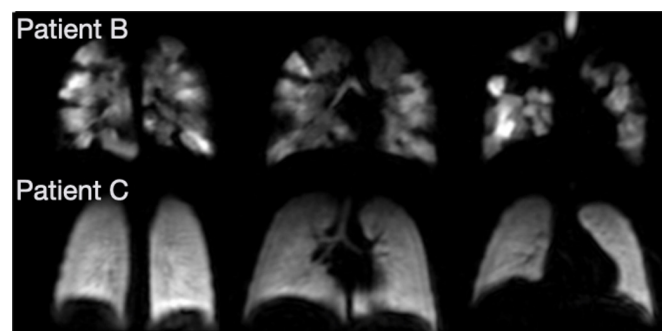

been reported using HP ^3He .³⁷ In a three-centre study, HP ^3He ventilation MRI correctly categorised patients with COPD and revealed structure-function abnormalities upon comparison to CT.³⁸ Complementary use of HP gas ventilation MRI and CT identified basal-lung predominant ventilation defects and apical-lung predominant CT emphysema, with utility for characterisation of COPD grades.³⁹ VDP is more sensitive to bronchodilator therapy in COPD than the gold-standard spirometry measurement of airflow obstruction; FEV_1 (forced expiratory volume in 1 sec).⁴⁰ Furthermore, HP gas ventilation MRI can depict the regional heterogeneity in bronchodilator response over the lungs, whereas spirometry measurements only provide information on the whole-lung *average* function. Moreover, HP gas MRI ventilation metrics show improved sensitivity to longitudinal lung function decline in COPD when compared to FEV_1 .⁴¹ In a comprehensive single-site study of several MRI and CT biomarkers, only VDP longitudinal change correlated with St. George's Respiratory Questionnaire on COPD quality of life.⁴² HP gas ventilation MRI is predictive of exacerbations in mild/moderate COPD⁴³ and when combined with other imaging metrics such as ADC (see below), is predictive of FEV_1 decline in smokers.⁴⁴ Quantitative ventilation MRI with HP gases holds some promise for guiding LVRS⁴⁵ and via the visualisation of collateral ventilation, is likely to have clinical utility for this purpose in the future. Moreover, the method may be useful in aiding the differentiation of asthma from COPD patients with pre- and post-bronchodilator reversibility ventilation imaging⁴⁶ alongside spirometric evaluation.

Figure 6. Patient D: clinical diagnosis of non-CF bronchiectasis. The patient suffered from a chronic productive cough and amongst other treatments had a two-week course of IV antibiotics three months prior to referral for MRI. The patient's FEV₁ was static at >90%-predicted and historically did not change after antibiotics, making it difficult to determine the treatment efficacy. The patient was therefore referred for pre- and post-therapy ventilation MRI during their next two-week course of IV antibiotics. Large ventilation defects were evident in both lungs in baseline ventilation images (FEV₁ = 94%). Post-therapy, the patient's FEV₁ decreased to 89%-predicted, whilst ventilation images exhibited almost complete resolution of the large ventilation defects that were present at baseline (white arrows), although a new ventilation defect was present in the basal right lung (grey arrow). These images helped reassure the clinical team as to the efficacy of the current treatment regime. This case highlights the sensitivity and benefit of regional lung function assessment offered by HP gas MRI in children on therapy, and the relative insensitivity of FEV₁ to detect these changes. CF, cystic fibrosis;



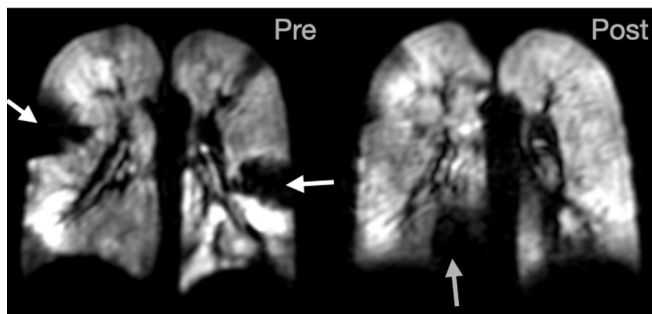

Alveolar microstructure

In patients with emphysema, alveolar tissue destruction leads to less-restricted (freer) diffusion and in-turn, an elevation in the global mean value of ADC; both ³He^{9,47} and ¹²⁹Xe^{6,35,48} ADC values are approximately twice that in healthy lungs. HP gas diffusion biomarkers agree well with the histologically-derived alveolar mean linear intercept (Lm) – the gold-standard measurement of alveolar size – in *ex vivo* human lungs.^{49–51} In addition, significant correlations between diffusion biomarkers and existing clinical measures for diagnosing and quantifying emphysema,^{52–55} including FEV₁,^{6,47,56} transfer factor of the lungs for carbon monoxide (TL_{CO})^{6,35,48} and quantitative CT measures^{35,56–58} have been reported. When compared to CT mean lung density and emphysema index (–950 HU), ADC is more effective in separating patients with COPD and healthy controls, and correlates more strongly with TL_{CO}.^{38,59} The sensitivity of HP gas diffusion-weighted MRI in detecting early/mild emphysematous lung disease has clinical promise. Diffusion biomarkers are significantly elevated in ex-smokers with COPD compared to age-matched never-smokers.^{56,60–62} Moreover, asymptomatic smokers (with normal spirometry) demonstrate subclinical differences to never-smokers; more heterogeneous distribution of ADC^{62,63} and reduction in alveolar sleeve depth (outer radius of the alveolar shell when modelling acinar airways as cylinders).⁶¹ Diffusion biomarkers also demonstrate sensitivity to age-related acinar changes or senile “emphysema”⁶⁴ and show increased alveolar enlargement from childhood⁶⁵ to

Figure 7. Patient E: clinical diagnosis of CF monitored longitudinally. At the patient's routine clinical review, a chest X-ray and CT showed a right-upper lobe collapse and the patient was diagnosed with ABPA. After standard clinical management, a repeat CT scan at 6 months was performed, which still showed the right-upper lobe collapse. At this stage, the patient had never reported any clinical symptoms and spirometry had always remained unchanged at 90–95% predicted. The patient was therefore referred for MRI assessment of both ventilation and structure. A large ventilation defect was present in the right-upper lobe on ventilation MRI and did not ventilate at TLC, suggesting complete obstruction. ¹H MRI images depicted the cause of the ventilation defect; a large mass of mucus-filled airways in the right-upper lobe. Upon reviewing these images, the clinical team decided to perform a bronchoscopy and repeat the MRI assessment. Repeat MRI was performed approximately 2 weeks post-bronchoscopy and showed that the large ventilation defect remained at end inspiratory tidal volume, but with some improved ventilation compared with pre-bronchoscopy, especially at TLC. ¹H structural MRI demonstrated the removal of a large mass of mucus, though the mucus-affected airways remained damaged and functionally impaired. This case study highlights the complementary nature of ¹²⁹Xe functional and ¹H structural MRI and their promise in clinical assessment of bronchoscopy success as an alternative to repeat CT, especially when spirometry has limited clinical value. Key: from left-to-right; ¹²⁹Xe ventilation MRI at end inspiratory tidal volume, ¹²⁹Xe MRI at TLC, ¹H ultra-short echo MRI, ¹H spoiled gradient echo MRI at TLC. ABPA, allergic bronchopulmonary aspergillosis; CF, cystic fibrosis; TLC, total lung capacity.



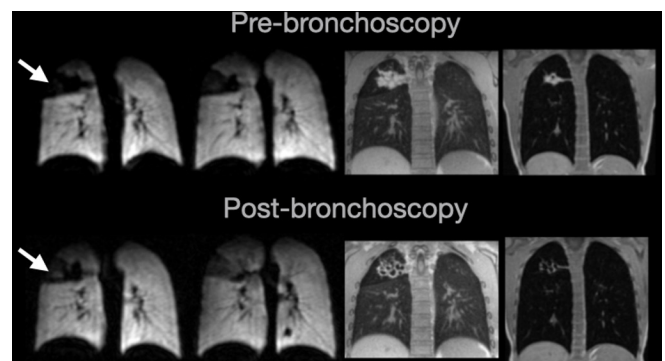

adulthood.^{66–68} HP gas diffusion-weighted MRI is well-suited to longitudinal monitoring of COPD/emphysema disease progression as it is non-ionising. In ex-smokers with COPD, significant increases in ADC were observed after 2 years in the absence of significant change in FEV₁.⁴¹ The development of quantitative metrics such as a HP gas MRI emphysema index⁵⁸ shows promise for longitudinal studies as an easily-interpretable metric of emphysema severity with comparable diagnostic performance to CT-based emphysema indices and TL_{CO}. Recent developments in spatial co-registration of images from HP diffusion-weighted MRI and CT have facilitated quantitative multi parametric response mapping (mPRM),⁶⁹ which has revealed subclinical emphysema and small airways disease in ex-smokers without COPD that was not detectable with CT or MRI alone.⁷⁰

Figure 8. Patient F: LVRS case study. 59-year-old ex-smoker with GOLD Stage 3 COPD, with significant limitation to daily life and severe hyperinflation. The patient had completed pulmonary rehabilitation and was under consideration for lung volume reduction with endobronchial valves and a complementary HP gas MRI and CT clinical work-up was requested. a. HP ^3He ventilation MRI, showing no ventilation in the right upper lobe and reduced ventilation in the left upper lobe. b. Dynamic contrast enhanced perfusion MRI, showing no perfusion in the upper lobes. c. Unenhanced CT image, indicating upper lobe-predominant bullous emphysema. d. ^3He delayed ventilation images (three time-points during the same breath-hold), showing wash-in of MRI signal in the right upper lobe over time, consistent with collateral ventilation, which was confirmed by Chartis (gas catheter bronchoscopy). Based on these images, a decision was made to insert endobronchial valves into the left upper lobe and successful lobar collapse was seen post-procedure. After the procedure, the patient reported a significant improvement in symptoms and was able to perform the usual activities of daily living. The complementary use of multimodality imaging in the work-up for this LVRS candidate helped to prevent a likely unsuccessful right-sided procedure and provided reassurance that the left upper lobe was a viable target. COPD, chronic obstructive pulmonary disease; LVRS, lung volume reduction surgery.



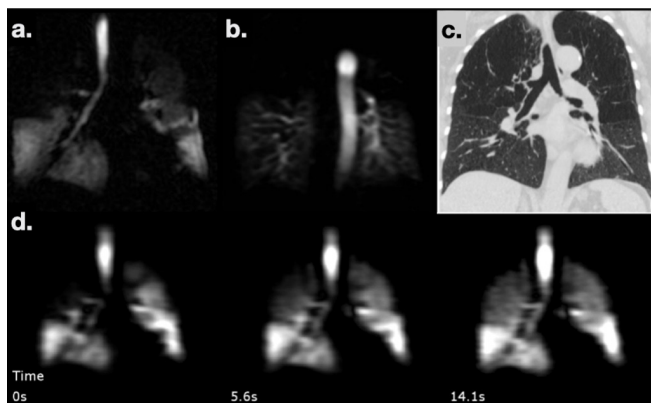

Interstitial lung disease

Interstitial lung disease (ILD) includes a heterogeneous range of chronic lung conditions characterised by inflammation and/or scarring of the lung interstitium. Idiopathic pulmonary fibrosis (IPF) – one of the most common ILDs – is a progressive, ultimately fatal disease of unknown aetiology. ILD is usually characterised as a restrictive lung function disorder most commonly assessed by the spirometry metric, forced vital capacity (FVC). Imaging – particularly high-resolution CT (HRCT) – plays a key role in the diagnosis of IPF and its distinction from other ILDs. However, the reproducibility and sensitivity of FVC and TL_{CO} to detect lung disease remains challenging, and most CT scans remain qualitative. HP ^{129}Xe MRI, alongside quantitative HRCT is poised to play an important future role offering objective, reproducible, and sensitive imaging biomarkers, in the monitoring of ILD progression, prognosis and assessment of response to novel treatments.

Gas exchange

HP ^{129}Xe MRS provides sensitive global metrics of gas exchange, such as the ratio of ^{129}Xe MR signal in the RBCs to that in the

Figure 9. Patient G: difficult asthma in a patient with normal spirometry. Patient was diagnosed with atopic eosinophilic asthma with a high symptom burden yet normal spirometry. Medications at the time of the clinically requested MRI scan were extensive; including mepolizumab 100 mg every 4 weeks, flutiform 250/10 two puffs twice a day, prednisolone 5mgs once daily and tiotropium. Mepolizumab was seen to somewhat alleviate their asthma symptoms and reduced the number of courses of steroids resulting in a marked improvement in quality of life. However, a lower zone wheeze remained and despite long-term steroids, they still required 4–5 rescue courses of additional prednisolone in the previous 2 months. Ventilation MRI showed small and moderate defects and as a result, the decision was made to intensify patient therapy.



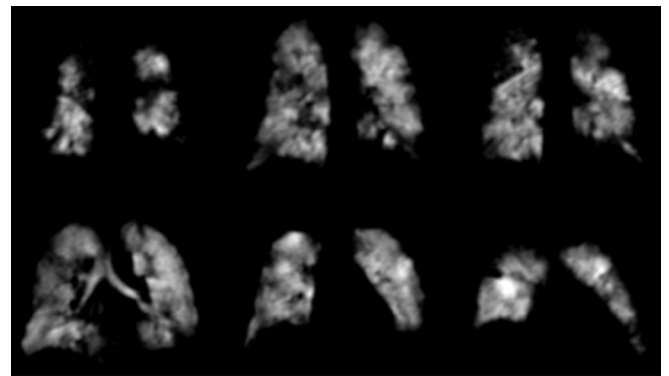

TP (RBC:TP), which is significantly reduced in patients with IPF compared to healthy volunteers ($p < 0.0002$)¹⁶ and strongly correlates with TL_{CO} . A pilot study using a ^{129}Xe time-resolved spectroscopic technique reported a statistically significant difference in alveolar septal thickness between healthy volunteers and patients with IPF and scleroderma (SSc), but no distinction between patient groups.¹⁷ Recently, ^{129}Xe MRS was reported to have improved sensitivity to 12 month change in patients with IPF ($p = 0.001$) compared to FVC ($p = 0.048$) and TL_{CO} ($p = 0.881$).⁷¹ Whilst MRS provides a simple, sensitive global metric, regional gas exchange impairment in IPF can be visualised by HP ^{129}Xe spectroscopic imaging methods.^{13,21,72} Regions of reduced RBC transfer (RBC:Gas or RBC:TP) are observed predominantly in peripheral and basal lung regions, corresponding spatially with fibrosis on CT^{18,72} though correlation with CT fibrosis scoring has been weak to date.⁷² HP ^{129}Xe gas exchange imaging metrics correlate strongly with TL_{CO} ^{13,21,72} and show sensitivity to longitudinal IPF disease progression.⁷³ HP ^{129}Xe MRI offers a means to discriminate gas exchange impairment resulting from tissue thickening (TP:Gas) and other mechanisms, and has been utilised to characterise cardiopulmonary function in a range of disorders including COPD, IPF, left heart failure (LHF) and pulmonary arterial hypertension (PAH).⁷⁴ A novel means to quantify cardio-pulmonary-vascular involvement via detecting cardiogenic oscillations in ^{129}Xe RBC MR signal by spectroscopy¹⁵ and imaging⁷⁵ has revealed increased modulation of RBC signal in IPF.^{13,75} Increased RBC signal oscillations were also found in patients with LHF, suggesting changes in capillary blood volume during the cardiac cycle and secondary to post-capillary PH.⁷⁴

Figure 10. Patient H: Patient in their 60s with difficult ILD. Also diagnosed with fatty liver disease and cirrhosis. CT showed some evidence of unclassifiable ILD and gas transfer was extremely low (TL_{CO} of 26%-predicted). The patient did not meet the diagnostic criteria for hepatopulmonary syndrome and had been assessed for pulmonary hypertension. A 1H and HP gas MRI work-up was requested to determine the relative contribution of any ILD or PH or shunting due to hepatopulmonary syndrome, to inform a decision regarding liver transplantation. There was no evidence of shunt on dynamic contrast enhanced MRI angiography. There was mild-to-moderate ILD in the lower lobes with reticular disease seen on UTE (a), normal perfusion on DCE MRI (b) and no substantial ventilation defects on ^{129}Xe ventilation imaging (c). The mean RBC/TP (whole-lung average of the map in d.) was low (0.13 compared to 0.47 in healthy volunteers), and RBC/gas was similarly low (0.0017 compared to 0.0036), while TP/gas was high (0.0134 compared to 0.0075), indicating severe interstitial thickening/endothelial diffusion-block and significant gas transfer limitation. MRI assessment supported pulmonary function gas transfer results and confirmed that gas exchange deficiency was the predominant disease process despite discordance with the apparent severity of ILD visible on CT. Key: from left-to-right: a. 1H UTE MRI, b. contrast-enhanced perfusion, c. Low resolution ^{129}Xe ventilation imaging (obtained during a gas exchange imaging acquisition), d. Map of RBC/TP signal intensities, a metric of gas exchange. ILD, interstitial lung disease; RBC, red blood cell; TP, tissue and blood plasma; UTE, ultrashort time.



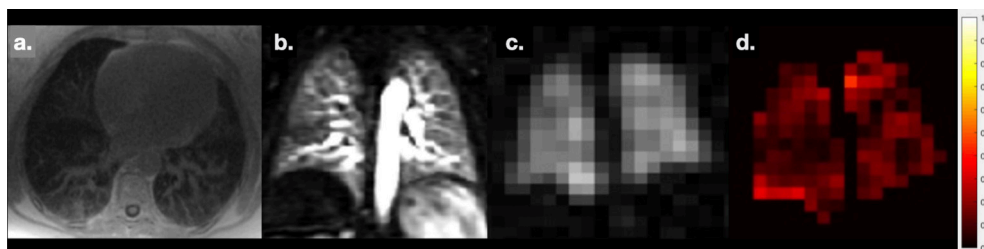

There have been no published reports of the use of HP gas ventilation MRI in ILD, however, we note that gas exchange imaging techniques inherently acquire (low-resolution) ventilation images without the need for a separate breath-hold. Recently, HP 3He gas diffusion-weighted MRI revealed that both ADC and LmD correlate with TL_{CO} , carbon monoxide transfer coefficient (K_{CO}) and regional fibrosis on CT in patients with IPF.⁷⁶ LmD increased significantly over 12 months, whilst other metrics did not. Increased ADC and LmD measurements may reflect reduced acinar integrity due to microstructural changes in the lung, secondary to fibrosis. We anticipate the complementary use of HP gas MRI techniques alongside novel methods for quantitative CT that show prognostic value in IPF,⁷⁷ to reveal the mechanisms behind the observed changes in alveolar microstructure,

and further understand gas exchange structure-function characteristics. Furthermore, the unique ability to measure gas transfer limitation when combined with DCE perfusion MRI for direct quantitative assessment of lung perfusion, provides unique insight in to distinguishing diffusion block from perfusion deficit. This powerful combination will be of use in phenotyping the overlap of interstitial and pulmonary vascular lung pathophysiology, and recent pilot studies have shown these methods to be sensitive to such mechanisms in post-COVID lung disease.⁷⁸

Asthma

One of the most common respiratory conditions worldwide, asthma is a chronic airway disease that accounts for a UK healthcare burden of at least £1.1 billion each year.⁷⁹ Clinical efforts

Figure 11. Patient I: Undifferentiated airways disease. A 71-year-old ex-smoker with progressive breathlessness on minor exertion and hypothyroidism. Spirometry was supra-normal with no acute reversibility to salbutamol. No gas trapping or hyperexpansion. Normal echocardiogram. CT showed minor emphysema, disproportionate to the extent of abnormality in gas transfer (TL_{CO} 47.9%). No acute or chronic clot on CT pulmonary angiography. 1H perfusion MRI showed minor abnormalities. HP gas ventilation MRI showed multiple predominantly segmental ventilation defects most prominent in the right upper lobe (white arrows). MRI determined that there were substantial ventilation abnormalities despite normal spirometry, alongside relatively normal perfusion, and therefore poor local V/Q matching.

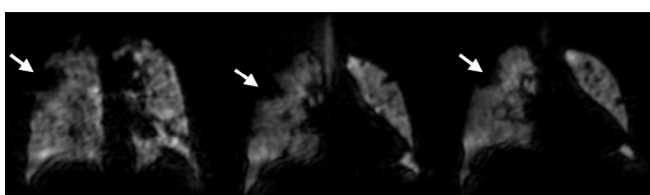

Figure 12. Patient J: Referred around ten months after having COVID-19. The patient had an acute infection post-COVID and persistent breathlessness; "long-COVID". 1H structural and perfusion imaging revealed no apparent abnormalities (a). HP ^{129}Xe ventilation imaging showed a homogeneous pattern of ventilation (b) with no substantial defects, however, significant gas transfer impairment was indicated by a mean RBC/TP (mean of map in c.) of 0.15 (c.f. healthy -0.47) and elevated TP/Gas. Of topical note, preliminary reports of HP gas MRI in patients post-COVID-19 have been recently published⁷⁸ and similar studies are underway at our centre to investigate long-term effects on lung function. RBC, red blood cell; TP, tissue and blood plasma.



are focused on improving patient management and preventative medicine.⁸⁰ There is significant variability in the clinical, physiological and pathological presentation⁸¹ and different phenotypes can have different responses to therapy.⁸² In asthma, hyperpolarised gas MRI offers a unique, sensitive means to visualise the extent of airways disease, its reversibility, and the functional response of the lungs to therapy and may find future utility in assessment of novel biologics for personalised medicine.

Ventilation defects visualised by hyperpolarised gas MRI, depicting regions of airflow obstruction in asthma, increase with clinical asthma severity,^{83,84} and are associated with age, airway hyperresponsiveness and airway remodelling.⁸⁵ Several studies have reported correlations between numbers of ventilation defects (or VDP) and spirometric indices, including FEV₁^{83,84,86–89} and FEV₁/FVC.^{83,84,86,87,89,90} VDP increases after methacholine (bronchoprovocation) challenge⁹¹ or exercise⁹⁰ and decreases after bronchodilator inhalation.⁹¹ Ventilation defects have also been associated with increased airway resistance,^{85,91} fractional exhaled nitric oxide (FeNO; a marker of inflammation)^{85,91} and lung clearance index (LCI), a measure of ventilation heterogeneity.⁹² Patients with severe, poorly-controlled asthma and low quality of life have been reported to have increased ventilation heterogeneity and VDP,⁹² and in a larger population with a wide range of severity, VDP correlated inversely with asthma control.⁸⁷ Increased VDP is associated with asthma exacerbations, leading to hospitalization (including in patients with mild/moderate disease)⁸⁶ and with exacerbation frequency over 2 years following MRI.⁸⁷

HP gas MRI ventilation abnormalities have also been reported to correlate with blood eosinophil count,^{86,87} post-bronchodilator sputum eosinophils,⁹³ and more invasive, yet sensitive metrics such as localised bronchoscopy and neutrophils in bronchoalveolar lavage fluid.⁹⁴ HP gas MRI and CT provide highly complementary information in the identification of structure-function phenotypes of asthma. In particular, regions of air trapping⁹⁴ and mucous plugging⁹⁵ on CT have been reported to show significant overlap with ventilation defects. In a recent study, higher VDP in patients with >10 missing airway subsegments quantified by CT total airway count was reported.⁹⁶ Several studies have revealed a spatial heterogeneity in location of ventilation abnormalities in patients with asthma at baseline,^{84,90,94} and increased abnormalities in posterior regions following exercise.⁹⁰ Despite the variable nature of airflow obstruction in asthma, the location of ventilation defects often persists over time.⁹⁷ A recent 6 year follow-up study found that ventilation defects remained localised, and did not significantly change in size in ~70% of patients with asthma; in the remaining ~30% of patients, defects were larger at follow-up.⁹⁸

HP gas MRI has been utilised to visualise not only response to bronchodilator,^{89,99} but also to novel and existing treatments, including bronchial thermoplasty¹⁰⁰ and the anti-inflammatory drug montelukast.⁹⁰ A recent report demonstrated that HP gas ventilation MRI can be used to guide bronchial thermoplasty treatment.¹⁰¹ In the past year, the first report of HP gas MRI to assess biologic treatment of persistent post-bronchodilator

ventilation abnormalities⁹³ in severe asthma with uncontrolled sputum eosinophilia was published¹⁰²; a first step towards HP gas MRI for personalised medicine. In our recent experience of using ¹²⁹Xe ventilation MRI clinically in a real-world population of patients with difficult asthma, we found that it provided unique information on disease severity and bronchodilator reversibility, which aided in the clinical evaluation of asthma.¹⁰³ Evidence of airways obstruction on MRI supported the use of further treatment in patients where the clinical picture was unclear, whilst conversely, well-preserved ventilation on MRI alongside poor spirometry and/or symptom control suggested the possibility of coexisting breathing control issues or laryngeal disorders.

Paediatric asthma is likely to be a future area of research focus.¹⁰⁴ Of particular note, the safety and tolerability of HP gas MRI in 66 children with asthma reported no serious adverse events and three minor adverse events (2.3%; including headache, dizziness and mild hypoxia).¹⁰⁵ Preliminary reports have shown that VDP and the number of defects per slice are predictive of asthma outcomes, including clinical asthma severity, corticosteroid use, and health-care utilisation.^{106,107} We anticipate future use of HP gas ventilation MRI in the identification of patients prone to exacerbations, and/or those suitable for personalised treatments.

Cystic fibrosis

Cystic fibrosis (CF) is a hereditary disease caused by a mutation in the cystic fibrosis transmembrane conductance regulator (CFTR) gene. Lung disease is the primary cause of morbidity and mortality in patients with CF, and is progressive throughout life, beginning soon after birth. Significant scientific breakthroughs have enabled the production of highly effective CFTR modulator therapies that are now becoming available for a large proportion of patients,¹⁰⁸ however, the health-care burden of CF remains high, and clinical care is often complex. There is a clinical need to be able to identify early changes in lung disease to prevent further deterioration. Hyperpolarised gas MRI techniques may be ideally placed to identify early disease and moreover provide a sensitive, safe means to monitor longitudinal disease progression and therapy response.

HP gas ventilation MRI procedures are safe and well-tolerated in adult and paediatric patients with CF.³¹ Ventilation abnormalities in patients with CF have been investigated by both static¹⁰⁹ and dynamic¹¹⁰ MRI and abnormalities typically present as heterogeneous and patchy. The technique is repeatable, with a minor change in VDP on the same day¹¹¹ and at 7 day and 4 week follow-up, and ventilation defects located in the same spatial regions.^{112,113} Zonal analysis of ventilation MRI metrics shows good agreement with HRCT score in adults with CF.¹¹⁴ CF exhibits several characteristic structural abnormalities (e.g. mucus plugging, bronchiectasis, bronchial wall thickening) and recently, some agreement in the spatial location of structural ¹H MRI and functional ¹²⁹Xe ventilation MRI abnormalities has been reported.¹¹⁵ When combined, these methods may offer a non-invasive means to predict clinical outcomes in paediatric CF.¹¹⁶ VDP exhibits a strong correlation with LCI,^{5,117} a metric of ventilation heterogeneity – derived from the multiple breath washout (MBW) pulmonary function test – that shows greater

sensitivity than conventional spirometry in the detection of mild CF.¹¹⁸ Furthermore, an analogous metric of ventilation heterogeneity to LCI (a so-called ventilation heterogeneity index (VH_I)) can be derived from HP gas ventilation MRI, and exhibits good agreement with MBW metrics including LCI.⁵ Recently, an imaging analogue of the MBW pulmonary function test has been shown to be feasible using multiple breath HP gas MRI in CF.¹¹⁹

Ventilation abnormalities on HP gas MRI appear to be a characteristic of the earliest measurable changes to lung function in CF. Several studies have demonstrated how in patients with clinically stable lung disease and normal values for FEV₁, that ventilation abnormalities are already present.^{20,117,120} The sensitivity of ventilation MRI to CF pathophysiology has been found to be superior to CT, conventional MRI or LCI, and in several cases, ventilation abnormalities on MRI in the absence of abnormality on CT have been observed.²⁰ Several studies have reported the high sensitivity of HP gas ventilation MRI to detect a therapeutic response in CF, such as bronchodilator and airway clearance treatment,¹²¹ chest physiotherapy,^{122,123} exercise,¹²⁴ antibiotics¹²⁵ and ivacaftor,¹²⁶ and we anticipate clinical utilisation in this manner in the future. Moreover, recent reports have highlighted the high sensitivity of HP gas ventilation MRI to mild functional change in CF over a 1–2 year period where spirometry (FEV₁) showed no significant change.^{111,127} In particular, VDP was found to have a higher median longitudinal change than LCI and FEV₁ and relative changes in VH_I significantly correlated with those of LCI.¹¹¹ In the same report, based on observational follow-up of CF patients at an average of 16 months, thresholds for significant clinical changes in VDP were reported, as well as estimates for clinical trial population sizes.¹¹¹

Clinical utility: our preliminary experience

HP gas MRI holds the potential to play a clinical role in a range of pulmonary conditions including and additional to those listed above. In 2015, our centre was authorised by the UK MHRA to manufacture HP gases for clinical MRI indications, and since then we have had more than 500 referrals from clinicians around the UK, to assist with difficult diagnoses and provide additional clinical information. Qualitative imaging data is generated as a technical report (see Supporting Information) that is used as the basis of a multidisciplinary team (MDT) meeting composed of: respiratory physicians, adult/paediatric chest radiologists, MRI physicists, physiologists and radiographers, and from which a qualitative radiological report is also drawn. In the future, defining an accurate clinical reporting terminology of these images will likely require consensus-building work with systematic qualitative radiological interpretation of the imaging features observed. In terms of clinical reporting, we believe it is critical to

report HP gas MR imaging biomarkers as non-subjective, quantitative metrics, and, for clinical utility, to ensure that images are interpreted within an MDT setting so that all staff involved build-up experience with the images and metrics.

In the following, we present several patient case studies that highlight the clinical utility of the HP gas method.

Paediatric lung disorders

Of our referrals to date, around 20% have been paediatric patients. Many of these patients had limited clinical imaging prior to referral due to concerns over ionising radiation exposure. Example clinical case studies are shown in the following figures (Figure 4, Figure 5, Figure 6, Figure 7).

Adult lung disorders

Example clinical case studies are shown in the following figures (Figure 8, Figure 9, Figure 10, Figure 11, Figure 12).

Future perspectives

HP gas MRI is a high sensitivity, safe and tolerable, non-ionising method for interrogation of pulmonary function, with avenues for clinical application in; (i) early (subclinical) detection, (ii) longitudinal monitoring, (iii) evaluation of treatment response. The method has great potential in drug development studies and is already established in pharmaceutical research and development pipelines. From a clinical perspective its use in characterisation of regional lung function in rare and difficult lung diseases, where CT and lung function tests have limited sensitivity and utility, are the likely areas of immediate clinical impact.

From a practical perspective, there remains a need for inter-vendor, inter site standardisation of HP gas MRI techniques – in particular, novel gas exchange imaging methods – that will be facilitated by multi site studies over the next few years (see: <https://cpir.cchmc.org/XeMRITC>). In parallel, improvements in the availability of regulatory approved gas polarisation apparatus will allow increased accessibility of the technique in the future. Although an increasing number of multinuclear capable MR scanners are sold each year, recognition of the clinical potential of the technique by the MRI scanner vendors is still required to expedite further dissemination of this technology.

ACKNOWLEDGEMENTS

The authors thank all members of the POLARIS group at the University of Sheffield. This review did not receive any specific grant from funding agencies in the public, commercial, or not-for-profit sectors.

REFERENCES

- Hatabu H, Ohno Y, Gefter WB, Parraga G, Madore B, Lee KS, et al. Expanding applications of pulmonary MRI in the clinical evaluation of lung disorders: Fleischner Society position paper. *Radiology* 2020; 297: 286–301. doi: <https://doi.org/10.1148/radiol.20201138>
- Gutberlet M, Kaireit TF, Voskrebenzev A, Lasch F, Freise J, Welte T, et al. Free-breathing dynamic ¹⁹F Gas MR imaging for mapping of regional lung ventilation in

- patients with COPD. *Radiology* 2018; **286**: 1040–51. doi: <https://doi.org/10.1148/radiol.2017170591>
3. Halaweish AF, Moon RE, Foster WM, Soher BJ, McAdams HP, MacFall JR, et al. Perfluoropropane gas as a magnetic resonance lung imaging contrast agent in humans. *Chest* 2013; **144**: 1300–10. doi: <https://doi.org/10.1378/chest.12-2597>
 4. Norquay G, Collier GJ, Rao M, Stewart NJ, Wild JM. ^{129}Xe -Rb spin-exchange optical pumping with high photon efficiency. *Phys Rev Lett* 2018; **121**: 153201. doi: <https://doi.org/10.1103/PhysRevLett.121.153201>
 5. Smith LJ, Collier GJ, Marshall H, Hughes PJC, Biancardi AM, Wildman M, et al. Patterns of regional lung physiology in cystic fibrosis using ventilation magnetic resonance imaging and multiple-breath washout. *Eur Respir J* 2018; **52**: 18008210811 2018. doi: <https://doi.org/10.1183/13993003.00821-2018>
 6. Stewart NJ, Chan H-F, Hughes PJC, Horn FC, Norquay G, Rao M, et al. Comparison of ^3He and ^{129}Xe MRI for evaluation of lung microstructure and ventilation at 1.5T. *J Magn. Reson. Imaging* 2018; **48**: 632–42. doi: <https://doi.org/10.1002/jmri.25992>
 7. He M, Driehuis B, Que LG, Huang YT, Hyperpolarized U. ^{129}Xe MRI to quantify the pulmonary ventilation distribution. *Acad Radiol* 2016; **23**: 1521–31.
 8. Chan H-F, Collier GJ, Weatherley ND, Wild JM. Comparison of in vivo lung morphometry models from 3D multiple b-value ^3He and ^{129}Xe diffusion-weighted MRI. *Magn Reson Med* 2019; **81**: 2959–71. doi: <https://doi.org/10.1002/mrm.27608>
 9. Saam BT, Yablonskiy DA, Kodibagkar VD, Leawoods JC, Gierada DS, Cooper JD, et al. MR imaging of diffusion of (^3He) gas in healthy and diseased lungs. *Magn Reson Med* 2000; **44**: 174–9. doi: [https://doi.org/10.1002/1522-2594\(200008\)44:2<174::AID-MRM2>3.0.CO;2-4](https://doi.org/10.1002/1522-2594(200008)44:2<174::AID-MRM2>3.0.CO;2-4)
 10. Chan H-F, Stewart NJ, Parra-Robles J, Collier GJ, Wild JM. Whole lung morphometry with 3D multiple b-value hyperpolarized gas MRI and compressed sensing. *Magn Reson Med* 2017; **77**: 1916–25. doi: <https://doi.org/10.1002/mrm.26279>
 11. Chan H-F, Stewart NJ, Norquay G, Collier GJ, Wild JM. 3D diffusion-weighted ^{129}Xe MRI for whole lung morphometry. *Magn Reson Med* 2018; **79**: 2986–95. doi: <https://doi.org/10.1002/mrm.26960>
 12. Yablonskiy DA, Sukstanskii AL, Leawoods JC, Gierada DS, Bretthorst GL, Lefrak SS, et al. Quantitative in vivo assessment of lung microstructure at the alveolar level with hyperpolarized ^3He diffusion MRI. *Proc Natl Acad Sci U S A* 2002; **99**: 3111–6. doi: <https://doi.org/10.1073/pnas.052594699>
 13. Collier GJ, Eaden JA, Hughes PJC, Bianchi SM, Stewart NJ, Weatherley ND, et al. Dissolved ^{129}Xe lung MRI with four-echo 3D radial spectroscopic imaging: quantification of regional gas transfer in idiopathic pulmonary fibrosis. *Magn Reson Med* 2021; **85**: 2622–33. doi: <https://doi.org/10.1002/mrm.28609>
 14. Ebner L, Kammerman J, Driehuis B, Schiebler ML, Cadman RV, Fain SB. The role of hyperpolarized ^{129}Xe in MR imaging of pulmonary function. *Eur J Radiol* 2017; **86**: 343–52. doi: <https://doi.org/10.1016/j.ejrad.2016.09.015>
 15. Bier EA, Robertson SH, Schrank GM, Rackley C, Mammarrappallil JG, Rajagopal S, et al. A protocol for quantifying cardiogenic oscillations in dynamic ^{129}Xe gas exchange spectroscopy: The effects of idiopathic pulmonary fibrosis. *NMR Biomed* 2019; **32**: e4029. doi: <https://doi.org/10.1002/nbm.4029>
 16. Kaushik SS, Freeman MS, Yoon SW, Liljeroth MG, Stiles JV, Roos JE, et al. Measuring diffusion limitation with a perfusion-limited gas--hyperpolarized ^{129}Xe gas-transfer spectroscopy in patients with idiopathic pulmonary fibrosis. *J Appl Physiol* 2014; **117**: 577–85. doi: <https://doi.org/10.1152/jappphysiol.00326.2014>
 17. Stewart NJ, Leung G, Norquay G, Marshall H, Parra-Robles J, Murphy PS, et al. Experimental validation of the hyperpolarized ^{129}Xe chemical shift saturation recovery technique in healthy volunteers and subjects with interstitial lung disease. *Magn Reson Med* 2015; **74**: 196–207. doi: <https://doi.org/10.1002/mrm.25400>
 18. Kaushik SS, Robertson SH, Freeman MS, He M, Kelly KT, Roos JE, et al. Single-breath clinical imaging of hyperpolarized (^{129}Xe) in the airspaces, barrier, and red blood cells using an interleaved 3D radial 1-point Dixon acquisition. *Magn Reson Med* 2016; **75**: 1434–43. doi: <https://doi.org/10.1002/mrm.25675>
 19. He M, Kaushik SS, Robertson SH, Freeman MS, Virgincar RS, McAdams HP, et al. Extending semiautomatic ventilation defect analysis for hyperpolarized (^{129}Xe) ventilation MRI. *Acad Radiol* 2014; **21**: 1530–41. doi: <https://doi.org/10.1016/j.acra.2014.07.017>
 20. Marshall H, Horsley A, Taylor CJ, Smith L, Hughes D, Horn FC, et al. Detection of early subclinical lung disease in children with cystic fibrosis by lung ventilation imaging with hyperpolarised gas MRI. *Thorax* 2017; **72**: 760–2. doi: <https://doi.org/10.1136/thoraxjnl-2016-208948>
 21. Wang Z, Robertson SH, Wang J, He M, Virgincar RS, Schrank GM, et al. Quantitative analysis of hyperpolarized ^{129}Xe gas transfer MRI. *Med Phys* 2017; **44**: 2415–28. doi: <https://doi.org/10.1002/mp.12264>
 22. Stewart NJ, Norquay G, Griffiths PD, Wild JM. Feasibility of human lung ventilation imaging using highly polarized naturally abundant xenon and optimized three-dimensional steady-state free precession. *Magn Reson Med* 2015; **74**: 346–52. doi: <https://doi.org/10.1002/mrm.25732>
 23. Deppe MH, Parra-Robles J, Ajraoui S, Parnell SR, Clemence M, Schulte RF, et al. Susceptibility effects in hyperpolarized (^3He) lung MRI at 1.5T and 3T. *J Magn Reson Imaging* 2009; **30**: 418–23. doi: <https://doi.org/10.1002/jmri.21852>
 24. Parra-Robles J, Ajraoui S, Marshall H, Deppe MH, Xu X, Wild JM. The influence of field strength on the apparent diffusion coefficient of ^3He gas in human lungs. *Magn Reson Med* 2012; **67**: 322–5. doi: <https://doi.org/10.1002/mrm.23187>
 25. Xu X, Norquay G, Parnell SR, Deppe MH, Ajraoui S, Hashoian R, et al. Hyperpolarized ^{129}Xe gas lung MRI-SNR and $T2^*$ comparisons at 1.5 T and 3 T. *Magn Reson Med* 2012; **68**: 1900–4. doi: <https://doi.org/10.1002/mrm.24190>
 26. Lutey BA, Lefrak SS, Woods JC, Tanoli T, Quirk JD, Bashir A, et al. Hyperpolarized ^3He MR imaging: physiologic monitoring observations and safety considerations in 100 consecutive subjects. *Radiology* 2008; **248**: 655–61. doi: <https://doi.org/10.1148/radiol.2482071838>
 27. Cullen SC, Eger EI, Cullen BF, Gregory P, Cullen Stuart C, Edmond E I. Observations on the anesthetic effect of the combination of xenon and halothane. *Anesthesiology* 1969; **31**: 305–9. doi: <https://doi.org/10.1097/0000542-200104000-00003>
 28. Nakata Y, Goto T, Ishiguro Y, Terui K, Kawakami H, Santo M, et al. Minimum alveolar concentration (MAC) of xenon with sevoflurane in humans. *Anesthesiology* 2001; **94**: 611–4. doi: <https://doi.org/10.1097/0000542-200104000-00014>
 29. Driehuis B, Martinez-Jimenez S, Cleveland ZI, Metz GM, Beaver DM, Nouis JC, et al. Chronic obstructive pulmonary disease: safety and tolerability of hyperpolarized ^{129}Xe MR imaging in healthy volunteers and patients. *Radiology* 2012; **262**: 279–89. doi: <https://doi.org/10.1148/radiol.11102172>

30. Shukla Y, Wheatley A, Kirby M, Svenningsen S, Farag A, Santyr GE, et al. Hyperpolarized ^{129}Xe magnetic resonance imaging: tolerability in healthy volunteers and subjects with pulmonary disease. *Acad Radiol* 2012; **19**: 941–51. doi: <https://doi.org/10.1016/j.acra.2012.03.018>
31. Walkup LL, Thomen RP, Akinyi TG, Watters E, Ruppert K, Clancy JB, et al. Feasibility, tolerability and safety of pediatric hyperpolarized ^{129}Xe magnetic resonance imaging in healthy volunteers and children with cystic fibrosis. *Pediatr Radiol* 2016; **46**: 1651–62. doi: <https://doi.org/10.1007/s00247-016-3672-1>
32. Shea DA, Morgan DL. The helium-3 shortage: supply, demand, and options for Congress (Technical Report). *Congressional Research Service, Library of Congress* 2010; **R41419:7-5700**.
33. Chen XJ, Möller HE, Chawla MS, Cofer GP, Driehuys B, Hedlund LW, et al. Spatially resolved measurements of hyperpolarized gas properties in the lung in vivo. Part I: diffusion coefficient. *Magn Reson Med* 1999; **42**: 721–8. doi: [https://doi.org/10.1002/\(SICI\)1522-2594\(199910\)42:4<721::AID-MRM14>3.0.CO;2-D](https://doi.org/10.1002/(SICI)1522-2594(199910)42:4<721::AID-MRM14>3.0.CO;2-D)
34. Quaderi SA, Hurst JR. The unmet global burden of COPD. *Glob Health Epidemiol Genom* 2018; **3**: e4. doi: <https://doi.org/10.1017/ghg.2018.1>
35. Kirby M, Svenningsen S, Owringi A, Wheatley A, Farag A, Ouriadov A, et al. Hyperpolarized ^3He and ^{129}Xe MR imaging in healthy volunteers and patients with chronic obstructive pulmonary disease. *Radiology* 2012; **265**: 600–10. doi: <https://doi.org/10.1148/radiol.12120485>
36. Kirby M, Svenningsen S, Kanhere N, Owringi A, Wheatley A, Coxson HO, et al. Pulmonary ventilation visualized using hyperpolarized helium-3 and xenon-129 magnetic resonance imaging: differences in COPD and relationship to emphysema. *J Appl Physiol* 2013; **114**: 707–15. doi: <https://doi.org/10.1152/japplphysiol.01206.2012>
37. Marshall H, Deppe MH, Parra-Robles J, Hillis S, Billings CG, Rajaram S, et al. Direct visualisation of collateral ventilation in COPD with hyperpolarised gas MRI. *Thorax* 2012; **67**: 613–7. doi: <https://doi.org/10.1136/thoraxjnl-2011-200864>
38. van Beek EJR, Dahmen AM, Stavngaard T, Gast KK, Heussel CP, Krummenauer F, et al. Hyperpolarised ^3He MRI versus HRCT in COPD and normal volunteers: PHIL trial. *Eur Respir J* 2009; **34**: 1311–21. doi: <https://doi.org/10.1183/09031936.00138508>
39. Pike D, Kirby M, Eddy RL, Guo F, Capaldi DPI, Ouriadov A, et al. Regional heterogeneity of chronic obstructive pulmonary disease phenotypes: pulmonary (3)He magnetic resonance imaging and computed tomography. *COPD* 2016; **13**: 601–9. doi: <https://doi.org/10.3109/15412555.2015.1123682>
40. Kirby M, Mathew L, Heydarian M, Etemad-Rezai R, McCormack DG, Parraga G. Chronic obstructive pulmonary disease: quantification of bronchodilator effects by using hyperpolarized ^3He MR imaging. *Radiology* 2011; **261**: 283–92. doi: <https://doi.org/10.1148/radiol.11110403>
41. Kirby M, Mathew L, Wheatley A, Santyr GE, McCormack DG, Parraga G. Chronic obstructive pulmonary disease: longitudinal hyperpolarized (3)He MR imaging. *Radiology* 2010; **256**: 280–9. doi: <https://doi.org/10.1148/radiol.10091937>
42. Kirby M, Eddy RL, Pike D, Svenningsen S, Coxson HO, Sin DD, et al. MRI ventilation abnormalities predict quality-of-life and lung function changes in mild-to-moderate COPD: longitudinal TINCan study. *Thorax* 2017; **72**: 475–7. doi: <https://doi.org/10.1136/thoraxjnl-2016-209770>
43. Kirby M, Pike D, Coxson HO, McCormack DG, Parraga G, Hyperpolarized PG. Hyperpolarized (3)He ventilation defects used to predict pulmonary exacerbations in mild to moderate chronic obstructive pulmonary disease. *Radiology* 2014; **273**: 887–96. doi: <https://doi.org/10.1148/radiol.14140161>
44. Baron RJ, Hamedani H, Kadlecck SJ, Duncan IF, Xin Y, Siddiqui S, et al. A model for predicting future FEV1 decline in smokers using hyperpolarized ^3He magnetic resonance imaging. *Acad Radiol* 2019; **26**: 383–94. doi: <https://doi.org/10.1016/j.acra.2018.06.024>
45. Adams CJ, Capaldi DPI, Di Cesare R, McCormack DG, Parraga G. Canadian Respiratory Research Network On the potential role of MRI biomarkers of COPD to guide bronchoscopic lung volume reduction. *Acad Radiol* 2018; **25**: 159–68. doi: <https://doi.org/10.1016/j.acra.2017.08.010>
46. Horn FC, Marshall H, Collier GJ, Kay R, Siddiqui S, Brightling CE, et al. Regional ventilation changes in the lung: treatment response mapping by using hyperpolarized gas MR imaging as a quantitative biomarker. *Radiology* 2017; **284**: 854–61. doi: <https://doi.org/10.1148/radiol.2017160532>
47. Salerno M, de Lange EE, Altes TA, Truwit JD, Brookeman JR, Mugler JP. Emphysema: hyperpolarized helium 3 diffusion MR imaging of the lungs compared with spirometric indexes--initial experience. *Radiology* 2002; **222**: 252–60. doi: <https://doi.org/10.1148/radiol.2221001834>
48. Kaushik SS, Cleveland ZI, Cofer GP, Metz G, Beaver D, Nouis J, et al. Diffusion-weighted hyperpolarized ^{129}Xe MRI in healthy volunteers and subjects with chronic obstructive pulmonary disease. *Magn Reson Med* 2011; **65**: 1154–65. doi: <https://doi.org/10.1002/mrm.22697>
49. Thomen RP, Quirk JD, Roach D, Egan-Rojas T, Ruppert K, Yussen RD, et al. Direct comparison of ^{129}Xe diffusion measurements with quantitative histology in human lungs. *Magn Reson Med* 2017; **77**: 265–72. doi: <https://doi.org/10.1002/mrm.26120>
50. Woods JC, Choong CK, Yablonskiy DA, Bentley J, Wong J, Pierce JA, et al. Hyperpolarized ^3He diffusion MRI and histology in pulmonary emphysema. *Magn Reson Med* 2006; **56**: 1293–300. doi: <https://doi.org/10.1002/mrm.21076>
51. Yablonskiy DA, Sukstanskii AL, Woods JC, Gierada DS, Quirk JD, Hogg JC, et al. Quantification of lung microstructure with hyperpolarized ^3He diffusion MRI. *J Appl Physiol* 2009; **107**: 1258–65. doi: <https://doi.org/10.1152/japplphysiol.00386.2009>
52. Gevenois PA, Yernault JC. Can computed tomography quantify pulmonary emphysema? *Eur Respir J* 1995; **8**: 843–8.
53. Gould GA, MacNee W, McLean A, Warren PM, Redpath A, Best JJ, et al. CT measurements of lung density in life can quantitate distal airspace enlargement--an essential defining feature of human emphysema. *Am Rev Respir Dis* 1988; **137**: 380–92. doi: <https://doi.org/10.1164/ajrccm/137.2.380>
54. Rabe KF, Hurd S, Anzueto A, Barnes PJ, Buist SA, Calverley P, et al. Global strategy for the diagnosis, management, and prevention of chronic obstructive pulmonary disease: gold executive summary. *Am J Respir Crit Care Med* 2007; **176**: 532–55. doi: <https://doi.org/10.1164/rccm.200703-456SO>
55. Uppaluri R, Mitsa T, Sonka M, Hoffman EA, McLennan G. Quantification of pulmonary emphysema from lung computed tomography images. *Am J Respir Crit Care Med* 1997; **156**: 248–54. doi: <https://doi.org/10.1164/ajrccm.156.1.9606093>
56. Quirk JD, Lutley BA, Gierada DS, Woods JC, Senior RM, Lefrak SS, et al. In vivo detection of acinar microstructural changes in early emphysema with (3)He lung morphometry. *Radiology* 2011; **260**: 866–74. doi: <https://doi.org/10.1148/radiol.11102226>
57. Matin TN, Rahman N, Nickol AH, Chen M, Xu X, Stewart NJ, et al. Chronic Obstructive

- Pulmonary Disease: Lobar Analysis with Hyperpolarized ^{129}Xe MR Imaging. *Radiology* 2017; **282**: 857–68. doi: <https://doi.org/10.1148/radiol.2016152299>
58. Tafti S, Garrison WJ, Mugler JP, Shim YM, Altes TA, Mata JF, et al. Emphysema Index based on hyperpolarized ^3He or ^{129}Xe diffusion MRI: performance and comparison with quantitative CT and pulmonary function tests. *Radiology* 2020; **297**: 201–10. doi: <https://doi.org/10.1148/radiol.2020192804>
 59. Diaz S, Casselbrant I, Piitulainen E, Magnusson P, Peterson B, Wollmer P, et al. Validity of apparent diffusion coefficient hyperpolarized ^3He -MRI using MSCT and pulmonary function tests as references. *Eur J Radiol* 2009; **71**: 257–63. doi: <https://doi.org/10.1016/j.ejrad.2008.04.013>
 60. Kirby M, Ouriadov A, Svenningsen S, Owringi A, Wheatley A, Etemad-Rezai R, et al. Hyperpolarized ^3He and ^{129}Xe magnetic resonance imaging apparent diffusion coefficients: physiological relevance in older never- and ex-smokers. *Physiol Rep* 2014; **2**: e1206816 07 2014. doi: <https://doi.org/10.14814/phy2.12068>
 61. Paulin GA, Ouriadov A, Lessard E, Sheikh K, McCormack DG, Parraga G. Noninvasive quantification of alveolar morphometry in elderly never- and ex-smokers. *Physiol Rep* 2015; **3**: e12583. doi: <https://doi.org/10.14814/phy2.12583>
 62. Swift AJ, Wild JM, Fichelle S, Woodhouse N, Fleming S, Waterhouse J, et al. Emphysematous changes and normal variation in smokers and COPD patients using diffusion ^3He MRI. *Eur J Radiol* 2005; **54**: 352–8. doi: <https://doi.org/10.1016/j.ejrad.2004.08.002>
 63. Fain SB, Panth SR, Evans MD, Wentland AL, Holmes JH, Korosec FR, et al. Early emphysematous changes in asymptomatic smokers: detection with ^3He MR imaging. *Radiology* 2006; **239**: 875–83. doi: <https://doi.org/10.1148/radiol.2393050111>
 64. Gillooly M, Lamb D. Airspace size in lungs of lifelong non-smokers: effect of age and sex. *Thorax* 1993; **48**: 39–43. doi: <https://doi.org/10.1136/thx.48.1.39>
 65. Altes TA, Mata J, de Lange EE, Brookeman JR, Mugler JP. Assessment of lung development using hyperpolarized helium-3 diffusion MR imaging. *J Magn Reson Imaging* 2006; **24**: 1277–83. doi: <https://doi.org/10.1002/jmri.20723>
 66. Fain SB, Altes TA, Panth SR, Evans MD, Waters B, Mugler JP, et al. Detection of age-dependent changes in healthy adult lungs with diffusion-weighted ^3He MRI. *Acad Radiol* 2005; **12**: 1385–93. doi: <https://doi.org/10.1016/j.acra.2005.08.005>
 67. Quirk JD, Sukstanskii AL, Woods JC, Lutey BA, Conradi MS, Gierada DS, et al. Experimental evidence of age-related adaptive changes in human acinar airways. *J Appl Physiol* 2016; **120**: 159–65. doi: <https://doi.org/10.1152/jappphysiol.00541.2015>
 68. Waters B, Owers-Bradley J, Silverman M. Acinar structure in symptom-free adults by Helium-3 magnetic resonance. *Am J Respir Crit Care Med* 2006; **173**: 847–51. doi: <https://doi.org/10.1164/rccm.200411-1595OC>
 69. Capaldi DPI, Zha N, Guo F, Pike D, McCormack DG, Kirby M, et al. Pulmonary imaging biomarkers of gas trapping and emphysema in COPD: (^3He) MR imaging and CT parametric response maps. *Radiology* 2016; **279**: 597–608. doi: <https://doi.org/10.1148/radiol.2015151484>
 70. MacNeil JL, Capaldi DPI, Westcott AR, Eddy RL, Barker AL, McCormack DG, et al. Pulmonary imaging phenotypes of chronic obstructive pulmonary disease using multiparametric response maps. *Radiology* 2020; **295**: 227–36. doi: <https://doi.org/10.1148/radiol.2020191735>
 71. Weatherley ND, Stewart NJ, Chan H-F, Austin M, Smith LJ, Collier G, et al. Hyperpolarised xenon magnetic resonance spectroscopy for the longitudinal assessment of changes in gas diffusion in IPF. *Thorax* 2019; **74**: 500–2. doi: <https://doi.org/10.1136/thoraxjnl-2018-211851>
 72. Wang JM, Robertson SH, Wang Z, He M, Virgincar RS, Schrank GM, et al. Using hyperpolarized ^{129}Xe MRI to quantify regional gas transfer in idiopathic pulmonary fibrosis. *Thorax* 2018; **73**: 21–8. doi: <https://doi.org/10.1136/thoraxjnl-2017-210070>
 73. Rankine LJ, Wang Z, Wang JM, He M, McAdams HP, Mammarrappallil J, et al. ^{129}Xe gas exchange magnetic resonance imaging as a potential prognostic marker for progression of idiopathic pulmonary fibrosis. *Ann Am Thorac Soc* 2020; **17**: 121–5. doi: <https://doi.org/10.1513/AnnalsATS.201905-413RL>
 74. Wang Z, Bier EA, Swaminathan A, Parikh K, Nouis J, He M, et al. Diverse cardiopulmonary diseases are associated with distinct xenon magnetic resonance imaging signatures. *Eur Respir J* 2019; **54**: 190083112 12 2019. doi: <https://doi.org/10.1183/13993003.00831-2019>
 75. Niedbalski PJ, Bier EA, Wang Z, Willmering MM, Driehuys B, Cleveland ZI. Mapping cardiopulmonary dynamics within the microvasculature of the lungs using dissolved ^{129}Xe MRI. *J Appl Physiol* 2020; **129**: 218–29. doi: <https://doi.org/10.1152/jappphysiol.00186.2020>
 76. Chan H-F, Weatherley ND, Johns CS, Stewart NJ, Collier GJ, Bianchi SM, et al. Airway microstructure in idiopathic pulmonary fibrosis: assessment at hyperpolarized ^3He diffusion-weighted MRI. *Radiology* 2019; **291**: 223–9. doi: <https://doi.org/10.1148/radiol.2019181714>
 77. Maldonado F, Moua T, Rajagopalan S, Karwoski RA, Raghunath S, Decker PA, et al. Automated quantification of radiological patterns predicts survival in idiopathic pulmonary fibrosis. *Eur Respir J* 2014; **43**: 204–12. doi: <https://doi.org/10.1183/09031936.00071812>
 78. Li H, Zhao X, Wang Y, Lou X, Chen S, Deng H, et al. Damaged lung gas exchange function of discharged COVID-19 patients detected by hyperpolarized ^{129}Xe MRI. *Sci Adv* 2021; **7**: eabc8180. doi: <https://doi.org/10.1126/sciadv.abc8180>
 79. Mukherjee M, Stoddart A, Gupta RP, Nwaru BI, Farr A, Heaven M, et al. The epidemiology, healthcare and societal burden and costs of asthma in the UK and its member nations: analyses of standalone and linked national databases. *BMC Med* 2016; **14**: 113. doi: <https://doi.org/10.1186/s12916-016-0657-8>
 80. Society BT. British guideline on the management of asthma. *British guideline on the management of asthma*. *Thorax* 2019; **69**: i1–92.
 81. Haldar P, Pavord ID, Shaw DE, Berry MA, Thomas M, Brightling CE, et al. Cluster analysis and clinical asthma phenotypes. *Am J Respir Crit Care Med* 2008; **178**: 218–24. doi: <https://doi.org/10.1164/rccm.200711-1754OC>
 82. Castro M, Fain SB, Hoffman EA, Gierada DS, Erzurum SC, Wenzel S, et al. Lung imaging in asthmatic patients: the picture is clearer. *J Allergy Clin Immunol* 2011; **128**: 467–78. doi: <https://doi.org/10.1016/j.jaci.2011.04.051>
 83. de Lange EE, Altes TA, Patrie JT, Gaare JD, Knake JJ, Mugler JP, et al. Evaluation of asthma with hyperpolarized helium-3 MRI: correlation with clinical severity and spirometry. *Chest* 2006; **130**: 1055–62. doi: <https://doi.org/10.1378/chest.130.4.1055>
 84. Zha W, Kruger SJ, Cadman RV, Mummy DG, Evans MD, Nagle SK, et al. Regional heterogeneity of lobar ventilation in asthma using hyperpolarized Helium-3 MRI. *Acad Radiol* 2018; **25**: 169–78. doi: <https://doi.org/10.1016/j.acra.2017.09.014>
 85. Svenningsen S, Kirby M, Starr D, Coxson HO, Paterson NAM, McCormack DG, et al. What are ventilation defects in asthma?

- Thorax* 2014; **69**: 63–71. doi: <https://doi.org/10.1136/thoraxjnl-2013-203711>
86. Mummy DG, Kruger SJ, Zha W, Sorkness RL, Jarjour NN, Schiebler ML, et al. Ventilation defect percent in helium-3 magnetic resonance imaging as a biomarker of severe outcomes in asthma. *J Allergy Clin Immunol* 2018; **141**: 1140–1. doi: <https://doi.org/10.1016/j.jaci.2017.10.016>
 87. Mummy DG, Carey KJ, Evans MD, Denlinger LC, Schiebler ML, Sorkness RL, et al. Ventilation defects on hyperpolarized helium-3 MRI in asthma are predictive of 2-year exacerbation frequency. *J Allergy Clin Immunol* 2020; **146**: 831–9. doi: <https://doi.org/10.1016/j.jaci.2020.02.029>
 88. Samee S, Altes T, Powers P, de Lange EE, Knight-Scott J, Rakes G, et al. Imaging the lungs in asthmatic patients by using hyperpolarized helium-3 magnetic resonance: assessment of response to methacholine and exercise challenge. *J Allergy Clin Immunol* 2003; **111**: 1205–11. doi: <https://doi.org/10.1067/mai.2003.1544>
 89. Svenningsen S, Kirby M, Starr D, Leary D, Wheatley A, Maksym GN, et al. Hyperpolarized (3) He and (129) Xe MRI: differences in asthma before bronchodilation. *J Magn Reson Imaging* 2013; **38**: 1521–30. doi: <https://doi.org/10.1002/jmri.24111>
 90. Kruger SJ, Niles DJ, Dardzinski B, Harman A, Jarjour NN, Ruddy M, et al. Hyperpolarized Helium-3 MRI of exercise-induced bronchoconstriction during challenge and therapy. *J Magn Reson Imaging* 2014; **39**: 1230–7. doi: <https://doi.org/10.1002/jmri.24272>
 91. Costella S, Kirby M, Maksym GN, McCormack DG, Paterson NAM, Parraga G. Regional pulmonary response to a methacholine challenge using hyperpolarized (3)He magnetic resonance imaging. *Respirology* 2012; **17**: 1237–46. doi: <https://doi.org/10.1111/j.1440-1843.2012.02250.x>
 92. Svenningsen S, Nair P, Guo F, McCormack DG, Parraga G. Is ventilation heterogeneity related to asthma control? *Eur Respir J* 2016; **48**: 370–9. doi: <https://doi.org/10.1183/13993003.00393-2016>
 93. Svenningsen S, Eddy RL, Lim HF, Cox PG, Nair P, Parraga G. Sputum eosinophilia and magnetic resonance imaging ventilation heterogeneity in severe asthma. *Am J Respir Crit Care Med* 2018; **197**: 876–84. doi: <https://doi.org/10.1164/rccm.201709-1948OC>
 94. Fain SB, Gonzalez-Fernandez G, Peterson ET, Evans MD, Sorkness RL, Jarjour NN, et al. Evaluation of structure-function relationships in asthma using multidetector CT and hyperpolarized He-3 MRI. *Acad Radiol* 2008; **15**: 753–62. doi: <https://doi.org/10.1016/j.acra.2007.10.019>
 95. Svenningsen S, Haider E, Boylan C, Mukherjee M, Eddy RL, Capaldi DPI, et al. CT and functional MRI to evaluate airway mucus in severe asthma. *Chest* 2019; **155**: 1178–89. doi: <https://doi.org/10.1016/j.chest.2019.02.403>
 96. Eddy RL, Svenningsen S, Kirby M, Knipping D, McCormack DG, Liciskai C, et al. Is computed tomography airway count related to asthma severity and airway structure and function? *Am J Respir Crit Care Med* 2020; **201**: 923–33. doi: <https://doi.org/10.1164/rccm.201908-1552OC>
 97. de Lange EE, Altes TA, Patrie JT, Battiston JJ, Juersvich AP, Mugler JP, et al. Changes in regional airflow obstruction over time in the lungs of patients with asthma: evaluation with 3He MR imaging. *Radiology* 2009; **250**: 567–75. doi: <https://doi.org/10.1148/radiol.2502080188>
 98. Eddy RL, Svenningsen S, Liciskai C, McCormack DG, Parraga G. Hyperpolarized helium 3 MRI in mild-to-moderate asthma: prediction of Postbronchodilator reversibility. *Radiology* 2019; **293**: 212–20. doi: <https://doi.org/10.1148/radiol.2019190420>
 99. Altes TA, Powers PL, Knight-Scott J, Rakes G, Platts-Mills TA, de Lange EE, et al. Hyperpolarized 3He MR lung ventilation imaging in asthmatics: preliminary findings. *J Magn Reson Imaging* 2001; **13**: 378–84. doi: <https://doi.org/10.1002/jmri.1054>
 100. Thomen RP, Sheshadri A, Quirk JD, Kozlowski J, Ellison HD, Szczesniak RD, et al. Regional ventilation changes in severe asthma after bronchial thermoplasty with (3)He MR imaging and CT. *Radiology* 2015; **274**: 250–9. doi: <https://doi.org/10.1148/radiol.14140080>
 101. Hall CS, Quirk JD, Goss CW, Lew D, Kozlowski J, Thomen RP, et al. Single-session bronchial thermoplasty guided by ¹²⁹Xe magnetic resonance imaging: a pilot randomized controlled clinical trial. *Am J Respir Crit Care Med* 2020; **202**: 524–34. doi: <https://doi.org/10.1164/rccm.201905-1021OC>
 102. Svenningsen S, Eddy RL, Kjarsgaard M, Parraga G, Nair P. Effects of Anti-T2 biologic treatment on lung ventilation evaluated by MRI in adults with prednisone-dependent asthma. *Chest* 2020; **158**: 1350–60. doi: <https://doi.org/10.1016/j.chest.2020.04.056>
 103. Mussell G, Marshall H, Smith L, Biancardi A, Hughes P, Swift A. Correlations of ventilation heterogeneity and spirometry in asthma; initial experience with hyperpolarised gas MRI in a clinical setting. *Eur Respir J* 2019; **54**(suppl 63): PA3163.
 104. Cadman RV, Lemanske RF, Evans MD, Jackson DJ, Gern JE, Sorkness RL, et al. Pulmonary 3He magnetic resonance imaging of childhood asthma. *J Allergy Clin Immunol* 2013; **131**: 369–76. doi: <https://doi.org/10.1016/j.jaci.2012.10.032>
 105. Tsuchiya N, Schiebler ML, Evans MD, Cadman RV, Sorkness RL, Lemanske RF, et al. Safety of repeated hyperpolarized helium 3 magnetic resonance imaging in pediatric asthma patients. *Pediatr Radiol* 2020; **50**: 646–55. doi: <https://doi.org/10.1007/s00247-019-04604-0>
 106. Altes TA, Mugler JP, Ruppert K, Tustison NJ, Gersbach J, Szepietery S, et al. Clinical correlates of lung ventilation defects in asthmatic children. *J Allergy Clin Immunol* 2016; **137**: 789–96. doi: <https://doi.org/10.1016/j.jaci.2015.08.045>
 107. Lin NY, Roach DJ, Willmering MM, Walkup LL, Hossain MM, Desirazu P, et al. ¹²⁹Xe MRI as a measure of clinical disease severity for pediatric asthma. *J Allergy Clin Immunol* 2020; **20** Nov 2020. doi: <https://doi.org/10.1016/j.jaci.2020.11.010>
 108. Mall MA, Mayer-Hamblett N, Rowe SM. Cystic fibrosis: emergence of highly effective targeted therapeutics and potential clinical implications. *Am J Respir Crit Care Med* 2020; **201**: 1193–208. doi: <https://doi.org/10.1164/rccm.201910-1943SO>
 109. Donnelly LF, MacFall JR, McAdams HP, Majure JM, Smith J, Frush DP, et al. Cystic fibrosis: combined hyperpolarized 3He-enhanced and conventional proton MR imaging in the lung—preliminary observations. *Radiology* 1999; **212**: 885–9. doi: <https://doi.org/10.1148/radiology.212.3.r99se20885>
 110. Koumellis P, van Beek EJR, Woodhouse N, Fichelle S, Swift AJ, Paley MNJ, et al. Quantitative analysis of regional airways obstruction using dynamic hyperpolarized 3He MRI—preliminary results in children with cystic fibrosis. *J Magn Reson Imaging* 2005; **22**: 420–6. doi: <https://doi.org/10.1002/jmri.20402>
 111. Smith LJ, Horsley A, Bray J, Hughes PJC, Biancardi A, Norquay G. The assessment of short and long term changes in lung function in CF using (129)Xe MRI. *Eur Respir J* 2020; **56**.
 112. Kirby M, Svenningsen S, Ahmed H, Wheatley A, Etemad-Rezai R, Paterson NAM, et al. Quantitative evaluation of hyperpolarized helium-3 magnetic resonance imaging of lung function

- variability in cystic fibrosis. *Acad Radiol* 2011; **18**: 1006–13. doi: <https://doi.org/10.1016/j.acra.2011.03.005>
113. O'Sullivan B, Couch M, Roche JP, Walvick R, Zheng S, Baker D, et al. Assessment of repeatability of hyperpolarized gas Mr ventilation functional imaging in cystic fibrosis. *Acad Radiol* 2014; **21**: 1524–9. doi: <https://doi.org/10.1016/j.acra.2014.07.008>
 114. McMahon CJ, Dodd JD, Hill C, Woodhouse N, Wild JM, Fische S, et al. Hyperpolarized 3helium magnetic resonance ventilation imaging of the lung in cystic fibrosis: comparison with high resolution CT and spirometry. *Eur Radiol* 2006; **16**: 2483–90. doi: <https://doi.org/10.1007/s00330-006-0311-5>
 115. Thomen RP, Walkup LL, Roach DJ, Higano N, Schapiro A, Brody A, et al. Regional structure-function in cystic fibrosis lung disease using hyperpolarized ¹²⁹Xe and ultrashort echo magnetic resonance imaging. *Am J Respir Crit Care Med* 2020; **202**: 290–2. doi: <https://doi.org/10.1164/rccm.202001-0031LE>
 116. Willmering MM, Roach DJ, Kramer EL, Walkup LL, Cleveland ZI, Woods JC. Sensitive structural and functional measurements and 1-year pulmonary outcomes in pediatric cystic fibrosis. *J Cyst Fibros* 2020;04 Dec 2020. doi: <https://doi.org/10.1016/j.jcf.2020.11.019>
 117. Kanhere N, Couch MJ, Kowalik K, Zanette B, Rayment JH, Manson D, et al. Correlation of Lung Clearance Index with Hyperpolarized ¹²⁹Xe Magnetic Resonance Imaging in Pediatric Subjects with Cystic Fibrosis. *Am J Respir Crit Care Med* 2017; **196**: 1073–5. doi: <https://doi.org/10.1164/rccm.201611-2228LE>
 118. Aurora P, Gustafsson P, Bush A, Lindblad A, Oliver C, Wallis CE, et al. Multiple breath inert gas washout as a measure of ventilation distribution in children with cystic fibrosis. *Thorax* 2004; **59**: 1068–73. doi: <https://doi.org/10.1136/thx.2004.022590>
 119. Couch MJ, Morgado F, Kanhere N, Kowalik K, Rayment JH, Ratjen F, et al. Assessing the feasibility of hyperpolarized ¹²⁹Xe multiple-breath washout MRI in pediatric cystic fibrosis. *Magn Reson Med* 2020; **84**: 304–311. doi: <https://doi.org/10.1002/mrm.28099>
 120. Thomen RP, Walkup LL, Roach DJ, Cleveland ZI, Clancy JP, Woods JC, Hyperpolarized WJC. Hyperpolarized ¹²⁹Xe for investigation of mild cystic fibrosis lung disease in pediatric patients. *J Cyst Fibros* 2017; **16**: 275–82. doi: <https://doi.org/10.1016/j.jcf.2016.07.008>
 121. Mentore K, Froh DK, de Lange EE, Brookeman JR, Paget-Brown AO, Altes TA. Hyperpolarized HHe 3 MRI of the lung in cystic fibrosis: assessment at baseline and after bronchodilator and airway clearance treatment. *Acad Radiol* 2005; **12**: 1423–9. doi: <https://doi.org/10.1016/j.acra.2005.07.008>
 122. Bannier E, Cieslar K, Mosbah K, Aubert F, Duboeuf F, Salhi Z, et al. Hyperpolarized 3He Mr for sensitive imaging of ventilation function and treatment efficiency in young cystic fibrosis patients with normal lung function. *Radiology* 2010; **255**: 225–32. doi: <https://doi.org/10.1148/radiol.09090039>
 123. Woodhouse N, Wild JM, van Beek EJR, Hoggard N, Barker N, Taylor CJ. Assessment of hyperpolarized 3He lung MRI for regional evaluation of Interventional therapy: a pilot study in pediatric cystic fibrosis. *J Magn Reson Imaging* 2009; **30**: 981–8. doi: <https://doi.org/10.1002/jmri.21949>
 124. Smith LJ, Marshall H, Bray J, Wildman M, West N, Horsley A, et al. The effect of acute maximal exercise on the regional distribution of ventilation using ventilation MRI in CF. *J Cyst Fibros* 2020;16 Aug 2020. doi: <https://doi.org/10.1016/j.jcf.2020.08.009>
 125. Rayment JH, Couch MJ, McDonald N, Kanhere N, Manson D, Santyr G, et al. Hyperpolarised ¹²⁹Xe magnetic resonance imaging to monitor treatment response in children with cystic fibrosis. *Eur Respir J* 2019; **53**: 180218802 05 2019. doi: <https://doi.org/10.1183/13993003.02188-2018>
 126. Altes TA, Johnson M, Fidler M, Botfield M, Tustison NJ, Leiva-Salinas C, et al. Use of hyperpolarized helium-3 MRI to assess response to ivacaftor treatment in patients with cystic fibrosis. *J Cyst Fibros* 2017; **16**: 267–74. doi: <https://doi.org/10.1016/j.jcf.2016.12.004>
 127. Smith L, Marshall H, Aldag I, Horn F, Collier G, Hughes D, et al. Longitudinal assessment of children with mild cystic fibrosis using hyperpolarized gas lung magnetic resonance imaging and lung clearance index. *Am J Respir Crit Care Med* 2018; **197**: 397–400. doi: <https://doi.org/10.1164/rccm.201705-0894LE>